



J Cardiovasc Thorac Res, 2021, 13(1), 15-22
doi: 10.34172/jcvtr.2020.59
<http://jcvtr.tbzmed.ac.ir>



Review Article

Coagulopathy: Another side effect of coronavirus infection

Fatemeh Sadoughi¹, Parisa Maleki Dana¹, Jamal Hallajzadeh^{2*}, Zatoollah Asemi^{1*}, Mohammad Ali Mansournia³, Bahman Yousefi⁴

¹Research Center for Biochemistry and Nutrition in Metabolic Diseases, Kashan University of Medical Sciences, Kashan, Iran

²Department of Biochemistry and Nutrition, Research Center for Evidence-Based Health Management, Maragheh University of Medical Sciences, Maragheh, Iran

³Department of Epidemiology and Biostatistics, School of Public Health, Tehran University of Medical Sciences, Tehran, Iran

⁴Stem Cell Research Center, Tabriz University of Medical Sciences, Tabriz, Iran

Article info

Article History:

Received: 30 May 2020

Accepted: 2 November 2020

published: 23 December 2020

Keywords:

SARS

COVID-19

CoV

Heparin

DIC

PIC

VTE

Abstract

Recently, coronavirus disease 2019 (COVID-19) has been considered as a major health problem around the globe. This severe acute respiratory syndrome has a bunch of features, such as high transmission rate, which are adding to its importance. Overcoming this disease relies on a complete understanding of the viral structure, receptors, at-risk cells or tissues, and pathogenesis. Currently, researches have shown that besides the lack of a proper anti-viral therapeutic method, complications provided by this virus are also standing in the way of decreasing its mortality rate. One of these complications is believed to be a hematologic manifestation. Commonly, three kinds of coagulopathies are detected in COVID-19 patients: disseminated intravascular coagulation (DIC), pulmonary embolism (PE), and deep vein thrombosis (DVT). In this paper, we have reviewed the relation between these conditions and coronavirus-related diseases pathogenesis, severity, and mortality rate.

Introduction

During the past two decades, members of coronaviridae family have caused severe global economic and health problems on a large scale. Three species of coronaviruses called SARS-CoV-1, Middle East Respiratory Syndrome (MERS), and SARS-CoV-2 are responsible for three outbreaks which occurred in 2002, 2012, and 2019, respectively.¹⁻³ According to statistics, MERS, SARS, and COVID-19 or 2019-nCoV have the mortality rate of 35%,¹ 11%,³ and 4.3% to 14.6%,² respectively. However, the importance of these diseases is not only related to the respiratory disturbance, the number of deaths, or the high transmission rate of these viruses.² The fact that other organs of our body such as brain, heart, and kidneys are also prone to be affected by coronaviruses is making the process of treatment more complicated and the disease prognosis poorer. In this regard, cardiovascular, metabolic, renal, and nervous system disorders have been observed in patients infected with coronaviruses.⁴⁻⁹ Currently, the association of these viruses has been reported with a life-threatening condition: coagulopathy.¹⁰

The name of coagulopathy is attributed to a condition which the balance between pro-coagulant and anti-coagulant factors is impaired and therefore, blood loses its

ability of clot formation or clot degradation. In other words, coagulopathy can also be defined as whether excessive bleeding or clotting.¹¹ Noteworthy, in some conditions such as disseminated intravascular coagulation (DIC), in contrast to thrombocytopenia, fibrin deposition can also occur.¹² Some factors such as trauma, sepsis, consumption of some drugs, and genetic diseases are able to induce this condition by altering the amounts of plasma proteins involved in the process of coagulation.¹³⁻¹⁷ Regardless of the etiology of this condition, internal hemorrhage, organ dysfunction, and thrombotic obstruction followed by excessive bleeding are the reasons why this condition can be lethal.^{12,13}

Overall, the orientation of a great amount of evidence has changed towards the diseases caused by coronaviruses not only for preventing more deaths to happen but also for enhancing the life quality of survivors which are the majority of the infected population. To that end, we have conducted a review on coagulation disorders which are one of the complications provided by coronaviruses. This paper might be a great help for facilitating the treatment process, decreasing the mortality rate, and increasing the life quality of CoV-related diseases.



*Corresponding Authors: Jamal Hallajzadeh Email: Jamal.hallaj@yahoo.com, Zatoollah Asemi, Email: asemi_r@yahoo.com

© 2021 The Author(s). This is an open access article distributed under the terms of the Creative Commons Attribution License (<http://creativecommons.org/licenses/by/4.0>), which permits unrestricted use, distribution, and reproduction in any medium, provided the original work is properly cited.

Discussion

Coronaviruses and pathogenesis: mechanisms

Generally, coronaviruses have the capability of infecting a number of animal species but the ones we are discussing only affect mammals.¹⁸ Although, before investigating the mechanisms of coronavirus pathogenesis, it is necessary to have a complete understanding of their structure and components. In general, all coronaviruses are composed of a positive RNA and two other ingredients that are made up of proteins: capsid and envelope.¹⁹ Attachment, entrance, replication, and overall every step of the viral pathogenesis relies on proteins.²⁰ In the coronavirus structure, five different proteins exist: nucleocapsid, membrane, envelope, spike, and envelope-associated hemagglutinin-esterase proteins.^{18,20} Among all these proteins, spike proteins have the most important roles in receptor binding, membrane fusion, entry, and immune response induction.¹⁸

The genus of coronavirus contains four genera: alpha, beta, gamma, and delta. These subgroups are different in some properties, such as the kind of receptor they recognize.²⁰ However, members of a common subgroup might also recognize distinct receptors.¹⁸ For instance, SARS-CoV-1, SARS-CoV-2, and MERS-CoV are all attributed to the beta subgroup of coronaviruses. However, the first two viruses recognize angiotensin-converting enzyme 2 (ACE2) which is a zinc peptidase but the last one binds to dipeptidyl peptidase 4 (DPP4).²¹⁻²³ These receptors have a significant role in our understanding of coronavirus pathogenesis. ACE2 is a homolog of angiotensin-converting enzyme and is able to generate angiotensin 1-9 from angiotensin I and angiotensin 1-7 from angiotensin II.²⁴ These functions are allowing ACE2 to have an impact on the renin-angiotensin system; thereby, affecting the cardiac and renal function.^{24,25} However, the expression of this enzyme is not limited to heart and kidneys and it also can be found in lungs and colon.²⁵ Recently, researches have shown that post-CoV-infection lung failure and cardiovascular diseases (CVDs) are happening due to the down-regulation of ACE2.^{26,27}

SARS-CoV-2 and coagulopathy

The need for understanding all the aspects of coronavirus influence on diverse cells and organs of our body in addition to the complex treatment process for COVID-19 patients has oriented investigation towards revealing the effect of coronaviruses on other systems than the respiratory system. In this regard, the coagulation process has been detected to be disturbed by COVID-19.

Mechanisms

Despite the incompleteness of our knowledge on the exact mechanisms by which COVID-19 is causing coagulopathy, evidence suggest that ACE2, intensified inflammation, and complement activation are three major basics of this event.

Inflammation

It seems that intensified inflammation is the reason of the activation of coagulation cascade in COVID-19 patients. It is assumed primary origin of coagulopathy is in the pulmonary system and is caused by diffuse bilateral inflammation.²⁸ This condition which is different from DIC is called pulmonary intravascular coagulopathy (PIC).²⁹

After infection, a condition occurs in the patient's body which is caused by the over-production of some proinflammatory cytokines and is called cytokine storm or macrophage activation syndrome (MAS).^{29,30} It is approved that cytokine storm plays a pivotal role in causing damages to diverse organs and systems of our body after being infected by SARS-CoV-2.³⁰ Micro-thrombosis and haemorrhage are two of these damages which are locally occurring in pulmonary vessels.²⁹ Thus, MAS is the major basic of causing PIC in COVID-19 patients.

Moreover, DIC is also observed in these patients which has lower dependency to MAS than PIC is attributed to the systemic activation of macrophages.²⁹

ACE2

Considering the expression pattern of ACE2 on endothelial cells of different organs, SARS-CoV-2 might also cause coagulopathy by its receptor.³¹ It is reported that after the binding of SARS-CoV-2 to ACE2 endothelitis can be observed heart, kidneys, and liver along with lungs.³¹ Triggered hypercoagulable state after endothelitis occurs due to excessive thrombin production and fibrinolysis shutdown.

However, still, it is not completely clear that endothelium dysfunction happens due to whether ACE2 or inflammation and therefore, further investigations are needed for clarifying the exact role of ACE2 in coagulopathy.

Complement activation

There is only one study investigating the role of complement activation in coagulopathy pathogenesis and this means that there is a lot of room for more examinations. In this study, microvascular injury was detected in 5 COVID-19 patients which had "deposits of terminal complement components C5b-9 (membrane attack complex), C4d, and mannose binding lectin (MBL)-associated serine protease (MASP)2" in their pulmonary tissue.³²

After all, the association of complement with coagulopathy in COVID patients is not definite.

Prevalence and varieties of coagulation disorders

In general, it seems that there is a relation between pneumonias and coagulopathies regardless to the reason causing pneumonia.³³ Interestingly, comparing coagulation states in COVID and non-COVID patients has shown that SARS-CoV-2 is able to increase the number of serum platelets to a higher level than other pathogens

and thereby, twofold the risk of coagulopathy.³³

Till now, the most observed coagulopathies in COVID-19 patients are disseminated intravascular coagulation, pulmonary embolism, and deep vein thrombosis which will be discussed in this section individually.

DIC and PIC

According to current evidence, DIC is not a common condition provided by coronaviruses in patients receiving low molecular weight heparin. However, PIC is suggested to be more important in these patients because cannot be alleviated by heparin.³⁴

Lodigiani and colleagues are one of the researcher groups which worked on coagulopathy and observed that only 8 patients out of 388 (2.2%) were detected with DIC.³⁵ The low prevalence of overt DIC in COVID-19 patients is also regarded by some other studies.³⁶⁻³⁸

Noteworthy, Tang et al³⁹ perused 183 patients and identified that one survivor coupled with 15 non-survivors (out of the total 21) had diagnostic criteria for overt DIC.

In another point of view, there are some unclear racial differences which are altering the risk of being involved with PIC in COVID-19 patients: Caucasian and African-Americans are at a higher risk for having PIC.³⁴

Léonard-Lorant and colleagues also reported that 30% of the COVID-19 patients enrolled in their study were diagnosed with acute pulmonary embolism.⁴⁰

Venous thromboembolism

Besides DIC and PIC, venous thromboembolism (VTE) can also be observed in nearly 25% of COVID-19 patients.^{41,42} Zhang et al⁴³ have reported three cases of COVID-19 with augmented partial thromboplastin time, levels of fibrinogen, and d-dimer. As well, they also found IgA, anti- β 2-glycoprotein I IgA and IgG in these patients' blood samples.⁴³ Lodigiani et al³⁵ also reported that in 7.7% of the patients they examined, Thromboembolic events were detectable. In this study two diagnostic approaches were used: VTE imaging tests and Computed tomography pulmonary angiography.³⁵ Although it seems that in ICU patients with SARS-CoV-2 infection, VTE can be more observed (as shown by a study: 47%⁴⁴). It is proposed that thrombosis prophylaxis should be more considered in ICU patients.⁴⁴

Another interesting result of their study was the time of thromboembolism diagnosis. "Half of the thromboembolic events were diagnosed within 24 h of hospital admission" They reported.³⁵

Both cardiac and respiratory failures are considered as risk factors for VTE⁴⁵ and thus, it is not still clear that in COVID-19 patients with an underlying cardiac disease VTE occurs because of either of these reasons or both.

Pulmonary embolism

Investigating died COVID-19 patients shows that one-

third of these patients can die directly from pulmonary embolism.⁴⁶ Other studies have also showed a closed number to this statistic.^{47,48}

It is shown that D-dimer and c-reactive protein levels are different in COVID patients who develop pulmonary embolism.⁴⁹ An investigation hypothesized "the development of PTE in COVID-19 might be a pulmonary artery thrombosis due to severe lung inflammation and hypercoagulability rather than thromboembolism" for explaining pulmonary embolism in these patients.⁴⁹ In contrast, another study declared that severe manifestations of COVID-19 is more associated with local thrombi in lungs rather than emboli.⁵⁰

Arterial thromboembolism

Arterial thrombosis is not as common as venous thrombosis³⁵ and there are not a great deal of evidence discussing it. However, due to its life-threatening consequences its role in COVID patients' outcome cannot be neglected. A study on 11 patients detected thrombosis in both small and mid-sized arteries of lungs.⁵¹ They also expressed that secondary to this event, liver, pancreas, adrenal glands, and kidneys might get involved which highlights the importance of arterial thrombosis in these patients.⁵¹

Lower limb is another organ in which arterial thrombosis can be observed. Leg ischemia happening due to lower-extremity arterial thrombosis can be a sign of a greater clot burden in patients and therefore, a poorer prognosis.⁵²

Cerebrovascular thrombotic events

In COVID-19, lungs, heart, and kidneys are not the only essential organs which are at the risk of thromboembolic events. Cerebral venous thrombosis (CVT) is another complication which is also providing a poor prognosis in these patients.^{53,54} Multi cerebral vessels seem to be involved by SARS-CoV-2; for instance, straight sinus, deep medullary veins, vein of Galen, and internal cerebral veins are confirmed to get engaged by thrombotic events and hemorrhage.⁵⁵ Ischemic stroke and nonfocal neurological presentations have also been detected in a great percentage of infected people.⁵³ The mechanisms of these events are not completely clear, to our knowledge, but it seems that diffuse endothelial inflammation might have a role in this.

Coagulopathy-related cardiovascular complications in COVID-19

In addition to the issues caused by coagulopathy itself, recent investigations have demonstrated that cardiovascular complications are likely to occur secondary to coagulopathy.

Cardiac injury. In this regard, Zhang et al⁵⁶ screened 110 COVID-19 patients and examined different cardiovascular markers in these patients. They identified that there is a relation between cardiac injury in these

patients with elevated amounts of D-dimer.⁵⁶ Their study has created a bridge between cardiac injury and coagulopathy in COVID-19 patients. Furthermore, they declared that cardiac injury defined by elevated D-dimer is also increasing the in-hospital mortality of this disease.⁵⁶ Wang et al⁵⁷ showed that in COVID-19 patients if elevated D-dimer and cardiac injury get synchronized, worse in-hospital outcomes would be observed.

For more clarifying the mechanisms underlying SARS-CoV-2's effect on infarction, a case-report study used biopsy on a COVID-19 patient and found that this virus is not only able to localize in lung tissue but also can be load up in other tissues either by viremia or infected macrophages⁵⁸. This mechanism has been approved by other studies, too.⁴⁶ However, this is not the only explanation and vascular-related complications including microthrombi, coronary spasm, and direct vascular injury might also be involved.⁵⁹

Myocardial infarction

Myocardial infarction (MI) is one of the frequent complications in COVID-19 patients. Investigations show that myocardial infarction shows a relation with ST-segment elevation.^{59,60} It seems that D-dimer levels and troponin are also higher in these patients after infarction.⁵⁹ On the other hand, patients with an underlying ST-segment elevated infarction are in a higher risk of establishing multivessel thrombosis.⁶⁰ It is also possible that chronic impairment of systemic endothelial in patients who already have cardiovascular diseases is worsening the outcome of COVID-19 patients.⁶¹

Right ventricular dysfunction

Right ventricular dysfunction (RVD) is another complication of COVID-19 which shows a significant relation to mortality of this disease.⁶²⁻⁶⁴ A research on 110 COVID-19 patients shows that right ventricular dilation can be detected in 31% of these patients.⁶² Although, Pagnesi et al⁶⁵ did not identify any relation between the severity of COVID-19 and RVD and concluded the opposite.

Considering the mechanisms, generally right ventricular dysfunction or ischaemia can also happen due to pulmonary embolism⁶⁶; however, confirming this statement in COVID-19 patients needs more investigation. As well, Argulian et al⁶² listed these mechanisms for explaining this association: "thrombotic events, hypoxemic vasoconstriction, cytokine milieu, and direct viral damage".

Proposed diagnostic approaches

Tang et al⁶⁷ have facilitated the diagnosis of coagulopathy in COVID-19 patients by revealing that D-dimer levels should be measured in these patients instead of platelet count. Although, several studies have tested prothrombin and partial thromboplastin time and were also successful.³⁶

They found that non-survivors of COVID-19 have a D-dimer average of 2.12 µg/mL and survivors show a D-dimer average of 0.61 µg/mL.⁶⁷ Another study also approved the association of poor prognosis with high levels of D-dimer in COVID-19 patients.³³

In this regard, several studies have also detected higher levels of D-dimer in patients with exacerbated COVID-19.⁶⁸⁻⁷⁰ However, elevated D-dimer is rare in patients with mild COVID-19.^{71,72} Conversely, Porfida and Pola have declared that D-dimer elevation can be the result of some other features of COVID-19 instead of coagulopathy.⁷³

Management strategies

Besides the usage of anticoagulant drugs on COVID-19 patients for determining the efficacy of these drugs, it is also possible to prove the coagulant-inducing property of SARS-CoV-2. Llitjos and colleagues monitored COVID-19 patients who used these drugs from their admission and found that venous thromboembolism is occurring in these patients, as well.⁴¹ Tang et al⁶⁷ examined heparin on 449 patients with severe COVID-19 and found that heparin can decrease the mortality rate of these patients. However, they found that heparin is not effective on all COVID-19 patients. Indeed, only patients experiencing sepsis-induced coagulopathy or patients who show increased D-dimer have a good response to heparin treatment.⁶⁷ Contrastingly, Yin et al³³ also treated COVID-19 patients with heparin (low-molecular-weight (LMWH) and unfractionated heparin (UFH)) but did not observe any differences in 28-day mortality due to heparin administration.

Wang et al⁷⁴ tried tissue plasminogen activator on three COVID-19 patients and observed an initial improvement in their partial pressure of oxygen/FiO₂ (P/F) ratio. Although, this result was temporary and thus, further investigations are needed for the confirmation of this drug's efficacy. Poggiali et al⁷⁵ used Low-molecular-weight heparin prophylaxis for preventing VTE and were not successful.

Conclusion

Since 2002, three outbreaks have happened due to coronavirus infection. Besides the severe acute respiratory syndrome which is their common point, accumulative research has revealed that some other organs or systems of our body can also get involved during coronavirus infection (Figure 1). One of the most lethal post-infection complications is coagulopathy.

Recommendation

In this review, we have gathered all the evidence on this subject and we suggest the following:

1. A great body of evidence has demonstrated that in patients with exacerbated COVID-19, coagulation tests show an imbalance. This means that coagulopathy

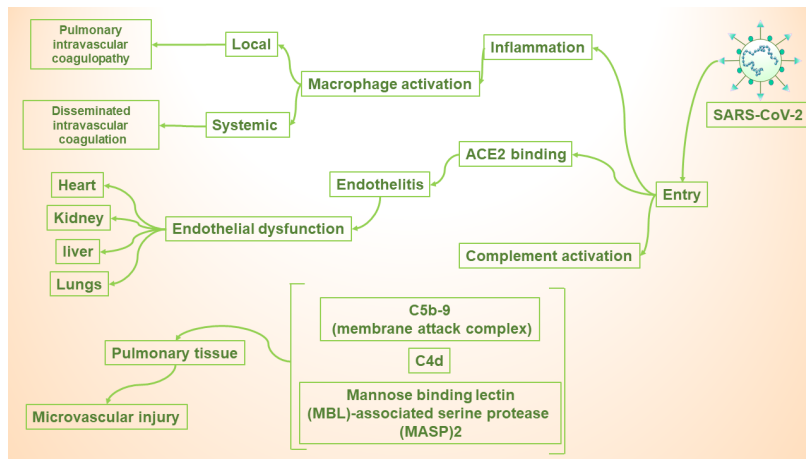

Figure 1. Schematic representation of coronavirus-related diseases pathogenesis, severity, and mortality rate

plays a pivotal role in disease severity and mortality. On the other hand, this fact might be explainable by induced inflammation and the functions and expression sites of ACE2, a SARS-CoV-2 receptor.

2. Disseminated intravascular coagulation, pulmonary embolism, and deep vein thrombosis are three major coagulopathies occurring in COVID-19 patients due to viral infection.
3. Due to the effect of coagulopathy on COVID-19 mortality rate, we suggest that physicians should have this condition in mind and be more vigilant and monitor COVID patients regularly with coagulation tests. Furthermore, it is approved that D-dimer and fibrinogen levels, as well as prothrombin time, are more effective than platelet count; thus, they would provide an earlier diagnosis. Furthermore, more tests such as compression ultrasound and echocardiography should be used more widely in these patients in both early and late stages.⁷⁵
4. In the treatment point of view, two drugs have been suggested: heparin and tissue plasminogen activator. However, there are antithetical studies about the efficacy of heparin and there are not enough researches using tissue plasminogen activator. Hence, still, more investigations are needed for coming to a definite conclusion about treating COVID-related coagulopathy.

Competing interests

The authors declare no conflict of interest.

Funding

None.

References

1. Al-Omari A, Rabaan AA, Salih S, Al-Tawfiq JA, Memish ZA. MERS coronavirus outbreak: Implications for emerging viral infections. *Diagn Microbiol Infect Dis.* 2019;93(3):265-285. doi:10.1016/j.diagmicrobio.2018.10.011

2. Sun J, He WT, Wang L, Lai A, Ji X, Zhai X, et al. COVID-19: epidemiology, evolution, and cross-disciplinary perspectives. *Trends Mol Med.* 2020;26(5):483-495. doi:10.1016/j.molmed.2020.02.008
3. Chan-Yeung M, Xu RH. SARS: epidemiology. *Respirology.* 2003;8(Suppl 1):S9-14. doi:10.1046/j.1440-1843.2003.00518.x
4. Baig AM, Khaleeq A, Ali U, Syeda H. Evidence of the COVID-19 virus targeting the CNS: tissue distribution, host-virus interaction, and proposed neurotropic mechanisms. *ACS Chem Neurosci.* 2020;11(7):995-998. doi:10.1021/acscchemneuro.0c00122
5. Wu Y, Xu X, Chen Z, Duan J, Hashimoto K, Yang L, et al. Nervous system involvement after infection with COVID-19 and other coronaviruses. *Brain Behav Immun.* 2020;87:18-22. doi:10.1016/j.bbi.2020.03.031
6. Chen C, Chen C, Yan JT, Zhou N, Zhao JP, Wang DW. [Analysis of myocardial injury in patients with COVID-19 and association between concomitant cardiovascular diseases and severity of COVID-19]. *Zhonghua Xin Xue Guan Bing Za Zhi.* 2020;48(7):567-571. doi:10.3760/cma.j.cn112148-20200225-00123
7. Clerkin KJ, Fried JA, Raikhelkar J, Sayer G, Griffin JM, Masoumi A, et al. COVID-19 and cardiovascular disease. *Circulation.* 2020;141(20):1648-1655. doi:10.1161/circulationaha.120.046941
8. Guo T, Fan Y, Chen M, Wu X, Zhang L, He T, et al. Cardiovascular implications of fatal outcomes of patients with coronavirus disease 2019 (COVID-19). *JAMA Cardiol.* 2020;5(7):811-818. doi:10.1001/jamacardio.2020.1017
9. Cheng Y, Luo R, Wang K, Zhang M, Wang Z, Dong L, et al. Kidney disease is associated with in-hospital death of patients with COVID-19. *Kidney Int.* 2020;97(5):829-838. doi:10.1016/j.kint.2020.03.005
10. Klok FA, Kruip M, van der Meer NJM, Arbous MS, Gommers D, Kant KM, et al. Incidence of thrombotic complications in critically ill ICU patients with COVID-19. *Thromb Res.* 2020;191:145-147. doi:10.1016/j.thromres.2020.04.013
11. Tripodi A, Mannucci PM. The coagulopathy of chronic liver disease. *N Engl J Med.* 2011;365(2):147-156. doi:10.1056/NEJMra1011170
12. Hunt BJ. Bleeding and coagulopathies in critical care. *N Engl*

- J Med.** 2014;370(9):847-859. doi:10.1056/NEJMra1208626
13. Gonzalez E, Moore EE, Moore HB. Management of trauma-induced coagulopathy with thrombelastography. **Crit Care Clin.** 2017;33(1):119-134. doi:10.1016/j.ccc.2016.09.002
 14. Peralta R, Thani HA, Rizoli S. Coagulopathy in the surgical patient: trauma-induced and drug-induced coagulopathies. **Curr Opin Crit Care.** 2019;25(6):668-674. doi:10.1097/mcc.0000000000000676
 15. Petros S. Trauma-induced coagulopathy. **Hamostaseologie.** 2019;39(1):20-27. doi:10.1055/s-0039-1677853
 16. Levi M, van der Poll T. Coagulation and sepsis. **Thromb Res.** 2017;149:38-44. doi:10.1016/j.thromres.2016.11.007
 17. Samuels JM, Moore HB, Moore EE. Coagulopathy in severe sepsis: interconnectivity of coagulation and the immune system. **Surg Infect (Larchmt).** 2018;19(2):208-215. doi:10.1089/sur.2017.260
 18. Li F. Structure, function, and evolution of coronavirus spike proteins. **Annu Rev Virol.** 2016;3(1):237-261. doi:10.1146/annurev-virology-110615-042301
 19. Brian DA, Baric RS. Coronavirus genome structure and replication. **Curr Top Microbiol Immunol.** 2005;287:1-30. doi:10.1007/3-540-26765-4_1
 20. Schoeman D, Fielding BC. Coronavirus envelope protein: current knowledge. **Virol J.** 2019;16(1):69. doi:10.1186/s12985-019-1182-0
 21. Li W, Moore MJ, Vasilieva N, Sui J, Wong SK, Berne MA, et al. Angiotensin-converting enzyme 2 is a functional receptor for the SARS coronavirus. **Nature.** 2003;426(6965):450-454. doi:10.1038/nature02145
 22. Yang Y, Du L, Liu C, Wang L, Ma C, Tang J, et al. Receptor usage and cell entry of bat coronavirus HKU4 provide insight into bat-to-human transmission of MERS coronavirus. **Proc Natl Acad Sci U S A.** 2014;111(34):12516-12521. doi:10.1073/pnas.1405889111
 23. Lan J, Ge J, Yu J, Shan S, Zhou H, Fan S, et al. Structure of the SARS-CoV-2 spike receptor-binding domain bound to the ACE2 receptor. **Nature.** 2020;581(7807):215-220. doi:10.1038/s41586-020-2180-5
 24. Santos RAS, Sampaio WO, Alzamora AC, Motta-Santos D, Alenina N, Bader M, et al. The ACE2/angiotensin-(1-7)/MAS axis of the renin-angiotensin system: focus on angiotensin-(1-7). **Physiol Rev.** 2018;98(1):505-553. doi:10.1152/physrev.00023.2016
 25. Imai Y, Kuba K, Ohto-Nakanishi T, Penninger JM. Angiotensin-converting enzyme 2 (ACE2) in disease pathogenesis. **Circ J.** 2010;74(3):405-410. doi:10.1253/circj.cj-10-0045
 26. Zheng YY, Ma YT, Zhang JY, Xie X. COVID-19 and the cardiovascular system. **Nat Rev Cardiol.** 2020;17(5):259-260. doi:10.1038/s41569-020-0360-5
 27. Kuba K, Imai Y, Rao S, Gao H, Guo F, Guan B, et al. A crucial role of angiotensin converting enzyme 2 (ACE2) in SARS coronavirus-induced lung injury. **Nat Med.** 2005;11(8):875-879. doi:10.1038/nm1267
 28. McGonagle D, O'Donnell JS, Sharif K, Emery P, Bridgewood C. Immune mechanisms of pulmonary intravascular coagulopathy in COVID-19 pneumonia. **Lancet Rheumatol.** 2020;2(7):e437-e445. doi:10.1016/s2665-9913(20)30121-1
 29. McGonagle D, Sharif K, O'Regan A, Bridgewood C. The role of cytokines including interleukin-6 in COVID-19 induced pneumonia and macrophage activation syndrome-like disease. **Autoimmun Rev.** 2020;19(6):102537. doi:10.1016/j.autrev.2020.102537
 30. Jose RJ, Manuel A. COVID-19 cytokine storm: the interplay between inflammation and coagulation. **Lancet Respir. Med** 2020;8(6):e46-e47. doi:10.1016/s2213-2600(20)30216-2
 31. Varga Z, Flammer AJ, Steiger P, Haberecker M, Andermatt R, Zinkernagel AS, et al. Endothelial cell infection and endotheliitis in COVID-19. **Lancet.** 2020;395(10234):1417-1418. doi:10.1016/s0140-6736(20)30937-5
 32. Magro C, Mulvey JJ, Berlin D, Nuovo G, Salvatore S, Harp J, et al. Complement associated microvascular injury and thrombosis in the pathogenesis of severe COVID-19 infection: a report of five cases. **Transl Res.** 2020;220:1-13. doi:10.1016/j.trsl.2020.04.007
 33. Yin S, Huang M, Li D, Tang N. Difference of coagulation features between severe pneumonia induced by SARS-CoV2 and non-SARS-CoV2. **J Thromb Thrombolysis.** 2020;1-4. doi:10.1007/s11239-020-02105-8
 34. Fogarty H, Townsend L, Ni Cheallaigh C, Bergin C, Martin-Loeches I, Browne P, et al. COVID19 coagulopathy in Caucasian patients. **Br J Haematol.** 2020;189(6):1044-1049. doi:10.1111/bjh.16749
 35. Lodigiani C, Iapichino G, Carenzo L, Cecconi M, Ferrazzi P, Sebastian T, et al. Venous and arterial thromboembolic complications in COVID-19 patients admitted to an academic hospital in Milan, Italy. **Thromb Res.** 2020;191:9-14. doi:10.1016/j.thromres.2020.04.024
 36. Klok FA, Kruip M, van der Meer NJM, Arbous MS, Gommers D, Kant KM, et al. Incidence of thrombotic complications in critically ill ICU patients with COVID-19. **Thromb Res.** 2020;191:145-147. doi:10.1016/j.thromres.2020.04.013
 37. Panigada M, Bottino N, Tagliabue P, Grasselli G, Novembrino C, Chantarangkul V, et al. Hypercoagulability of COVID-19 patients in intensive care unit: a report of thromboelastography findings and other parameters of hemostasis. **J Thromb Haemost.** 2020;18(7):1738-1742. doi:10.1111/jth.14850
 38. Helms J, Tacquard C, Severac F, Leonard-Lorant I, Ohana M, Delabranche X, et al. High risk of thrombosis in patients with severe SARS-CoV-2 infection: a multicenter prospective cohort study. **Intensive Care Med.** 2020;46(6):1089-1098. doi:10.1007/s00134-020-06062-x
 39. Tang N, Li D, Wang X, Sun Z. Abnormal coagulation parameters are associated with poor prognosis in patients with novel coronavirus pneumonia. **J Thromb Haemost.** 2020;18(4):844-847. doi:10.1111/jth.14768
 40. Léonard-Lorant I, Delabranche X, Séverac F, Helms J, Pautet C, Collange O, et al. Acute pulmonary embolism in patients with COVID-19 at CT angiography and relationship to D-dimer levels. **Radiology.** 2020;296(3):E189-E191. doi:10.1148/radiol.2020201561
 41. Llitjos JF, Leclerc M, Chochois C, Monsallier JM, Ramakers M, Auvray M, et al. High incidence of venous thromboembolic events in anticoagulated severe COVID-19 patients. **J Thromb Haemost.** 2020;18(7):1743-1746. doi:10.1111/jth.14869
 42. Cui S, Chen S, Li X, Liu S, Wang F. Prevalence of venous thromboembolism in patients with severe novel coronavirus pneumonia. **J Thromb Haemost.** 2020;18(6):1421-1424.

- doi:10.1111/jth.14830
43. Zhang Y, Xiao M, Zhang S, Xia P, Cao W, Jiang W, et al. Coagulopathy and antiphospholipid antibodies in patients with Covid-19. **N Engl J Med.** 2020;382(17):e38. doi:10.1056/NEJMc2007575
 44. Middeldorp S, Coppens M, van Haaps TF, Foppen M, Vlaar AP, Müller MCA, et al. Incidence of venous thromboembolism in hospitalized patients with COVID-19. **J Thromb Haemost.** 2020;18(8):1995-2002. doi:10.1111/jth.14888
 45. Anderson FA Jr, Spencer FA. Risk factors for venous thromboembolism. **Circulation.** 2003;107(23 Suppl 1):19-16. doi:10.1161/01.cir.0000078469.07362.e6
 46. Wichmann D, Sperhake JP, Lütgehetmann M, Steurer S, Edler C, Heinemann A, et al. Autopsy findings and venous thromboembolism in patients with COVID-19: a prospective cohort study. **Ann Intern Med.** 2020;173(4):268-277. doi:10.7326/m20-2003
 47. Grillet F, Behr J, Calame P, Aubry S, Delabrousse E. Acute pulmonary embolism associated with COVID-19 pneumonia detected with pulmonary CT angiography. **Radiology.** 2020;296(3):E186-E188. doi:10.1148/radiol.2020201544
 48. Léonard-Lorant I, Delabranche X, Séverac F, Helms J, Pauzet C, Collange O, et al. Acute pulmonary embolism in patients with COVID-19 at CT angiography and relationship to D-dimer Levels. **Radiology.** 2020;296(3):E189-E191. doi:10.1148/radiol.2020201561
 49. Cavagna E, Muratore F, Ferrari F. Pulmonary Thromboembolism in COVID-19: venous thromboembolism or arterial thrombosis? **Radiol Cardiothorac Imaging.** 2020;2(4):e200289. doi:10.1148/ryct.2020200289
 50. Cattaneo M, Bertinato EM, Bircocchi S, Brizio C, Malavolta D, Manzoni M, et al. Pulmonary embolism or pulmonary thrombosis in COVID-19? is the recommendation to use high-dose heparin for thromboprophylaxis justified? **Thromb Haemost.** 2020;120(8):1230-1232. doi:10.1055/s-0040-1712097
 51. Lax SF, Skok K, Zechner P, Kessler HH, Kaufmann N, Koelblinger C, et al. Pulmonary arterial thrombosis in COVID-19 with fatal outcome: results from a prospective, single-center, clinicopathologic case series. **Ann Intern Med.** 2020;173(5):350-361. doi:10.7326/m20-2566
 52. Goldman IA, Ye K, Scheinfeld MH. Lower-extremity arterial thrombosis associated with COVID-19 is characterized by greater thrombus burden and increased rate of amputation and death. **Radiology.** 2020;297(2):E263-E269. doi:10.1148/radiol.2020202348
 53. Katz JM, Libman RB, Wang JJ, Sanelli P, Filippi CG, Gribko M, et al. Cerebrovascular complications of COVID-19. **Stroke.** 2020;51(9):e227-e231. doi:10.1161/strokeaha.120.031265
 54. Pranata R, Huang I, Lim MA, Wahjoepramono EJ, July J. Impact of cerebrovascular and cardiovascular diseases on mortality and severity of COVID-19-systematic review, meta-analysis, and meta-regression. **J Stroke Cerebrovasc Dis.** 2020;29(8):104949. doi:10.1016/j.jstrokecerebrovasdis.2020.104949
 55. Cavalcanti DD, Raz E, Shapiro M, Dehkharghani S, Yaghi S, Lillemoe K, et al. Cerebral venous thrombosis associated with COVID-19. **AJNR Am J Neuroradiol.** 2020;41(8):1370-1376. doi:10.3174/ajnr.A6644
 56. Zhang F, Yang D, Li J, Gao P, Chen T, Cheng Z, et al. Myocardial injury is associated with in-hospital mortality of confirmed or suspected COVID-19 in Wuhan, China: a single center retrospective cohort study. **medRxiv.** 2020. doi:10.1101/2020.03.21.20040121
 57. Wang X, Du B, Li J, Wang S, Wang X, Guo M, et al. D-dimer surge and coagulation disorders in COVID-19 related pneumonia patients with cardiac injury: a case series. **Medicine (Baltimore).** 2020;99(31):e21513. doi:10.1097/md.00000000000021513
 58. Tavazzi G, Pellegrini C, Maurelli M, Belliato M, Sciutti F, Bottazzi A, et al. Myocardial localization of coronavirus in COVID-19 cardiogenic shock. **Eur J Heart Fail.** 2020;22(5):911-915. doi:10.1002/ejhf.1828
 59. Bangalore S, Sharma A, Slotwiner A, Yatskar L, Harari R, Shah B, et al. ST-segment elevation in patients with COVID-19 - a case series. **N Engl J Med.** 2020;382(25):2478-2480. doi:10.1056/NEJMc2009020
 60. Choudry FA, Hamshere SM, Rathod KS, Akhtar MM, Archbold RA, Guttman OP, et al. High thrombus burden in patients with COVID-19 presenting with ST-segment elevation myocardial infarction. **J Am Coll Cardiol.** 2020;76(10):1168-1176. doi:10.1016/j.jacc.2020.07.022
 61. De Lorenzo A, Escobar S, Tibiriçá E. Systemic endothelial dysfunction: a common pathway for COVID-19, cardiovascular and metabolic diseases. **Nutr Metab Cardiovasc Dis.** 2020;30(8):1401-1402. doi:10.1016/j.numecd.2020.05.007
 62. Argulian E, Sud K, Vogel B, Bohra C, Garg VP, Talebi S, et al. Right ventricular dilation in hospitalized patients with COVID-19 infection. **JACC Cardiovasc Imaging.** 2020;13(11):2459-2461. doi:10.1016/j.jcmg.2020.05.010
 63. Li Y, Li H, Zhu S, Xie Y, Wang B, He L, et al. Prognostic value of right ventricular longitudinal strain in patients with COVID-19. **JACC Cardiovasc Imaging.** 2020;13(11):2287-2299. doi:10.1016/j.jcmg.2020.04.
 64. Rath D, Petersen-Urbe Á, Avdiu A, Witzel K, Jaeger P, Zdanyte M, et al. Impaired cardiac function is associated with mortality in patients with acute COVID-19 infection. **Clin Res Cardiol.** 2020:1-9. doi:10.1007/s00392-020-01683-0
 65. Pagnesi M, Baldetti L, Beneduce A, Calvo F, Gramagna M, Pazzanese V, et al. Pulmonary hypertension and right ventricular involvement in hospitalised patients with COVID-19. **Heart.** 2020;106(17):1324-1331. doi:10.1136/heartjnl-2020-317355
 66. Hepburn-Brown M, Darvall J, Hammerschlag G. Acute pulmonary embolism: a concise review of diagnosis and management. **Intern Med J.** 2019;49(1):15-27. doi:10.1111/imj.14145
 67. Tang N, Bai H, Chen X, Gong J, Li D, Sun Z. Anticoagulant treatment is associated with decreased mortality in severe coronavirus disease 2019 patients with coagulopathy. **J Thromb Haemost.** 2020;18(5):1094-1099. doi:10.1111/jth.14817
 68. Chen T, Wu D, Chen H, Yan W, Yang D, Chen G, et al. Clinical characteristics of 113 deceased patients with coronavirus disease 2019: retrospective study. **BMJ.** 2020;368:m1091. doi:10.1136/bmj.m1091

69. Zhou F, Yu T, Du R, Fan G, Liu Y, Liu Z, et al. Clinical course and risk factors for mortality of adult inpatients with COVID-19 in Wuhan, China: a retrospective cohort study. **Lancet.** 2020;395(10229):1054-1062. doi:10.1016/s0140-6736(20)30566-3
70. Wang D, Hu B, Hu C, Zhu F, Liu X, Zhang J, et al. Clinical characteristics of 138 hospitalized patients with 2019 novel coronavirus-infected pneumonia in Wuhan, China. **JAMA.** 2020;323(11):1061-1069. doi:10.1001/jama.2020.1585
71. Hu Z, Song C, Xu C, Jin G, Chen Y, Xu X, et al. Clinical characteristics of 24 asymptomatic infections with COVID-19 screened among close contacts in Nanjing, China. **Sci China Life Sci.** 2020;63(5):706-711. doi:10.1007/s11427-020-1661-4
72. Guan WJ, Ni ZY, Hu Y, Liang WH, Ou CQ, He JX, et al. Clinical Characteristics of coronavirus disease 2019 in China. **N Engl J Med.** 2020;382(18):1708-1720. doi:10.1056/NEJMoa2002032
73. Porfidia A, Pola R. Venous thromboembolism in COVID-19 patients. **J Thromb Haemost.** 2020;18(6):1516-1517. doi:10.1111/jth.14842
74. Wang J, Hajizadeh N, Moore EE, McIntyre RC, Moore PK, Veress LA, et al. Tissue plasminogen activator (tPA) treatment for COVID-19 associated acute respiratory distress syndrome (ARDS): a case series. **J Thromb Haemost.** 2020;18(7):1752-1755. doi:10.1111/jth.14828
75. Poggiali E, Bastoni D, Ioannilli E, Vercelli A, Magnacavallo A. Deep vein thrombosis and pulmonary embolism: two complications of COVID-19 pneumonia? **Eur J Case Rep Intern Med.** 2020;7(5):001646. doi:10.12890/2020_001646