

PDF hosted at the Radboud Repository of the Radboud University Nijmegen

The following full text is a publisher's version.

For additional information about this publication click this link.

<http://hdl.handle.net/2066/153458>

Please be advised that this information was generated on 2019-06-01 and may be subject to change.



Mutations in a TGF- β Ligand, *TGFB3*, Cause Syndromic Aortic Aneurysms and Dissections

Aida M. Bertoli-Avella, MD, PhD,*†‡ Elisabeth Gillis, MSc,† Hiroko Morisaki, MD, PhD,§ Judith M.A. Verhagen, MD,* Bianca M. de Graaf, BSc,* Gerarda van de Beek, BSc,† Elena Gallo, PhD,|| Boudewijn P.T. Kruithof, PhD,¶ Hanka Venselaar, PhD,*** Loretha A. Myers, BSc,|| Steven Laga, MD,†† Alexander J. Doyle, MD, PhD,||†‡§§ Gretchen Oswald, MS, CGC,||†† Gert W.A. van Cappellen, PhD,||††¶¶ Itaru Yamanaka, PhD,## Robert M. van der Helm, BSc,* Berna Beverloo, PhD,* Annelies de Klein, PhD,* Luba Pardo, MD, PhD,*** Martin Lammens, MD, PhD,††† Christina Evers, MD,††† Koenraad Devriendt, MD, PhD,§§§ Michiel Dumoulein, MD,|||| Janneke Timmermans, MD,¶¶¶ Hennie T. Bruggenwirth, PhD,* Frans Verheijen, PhD,* Inez Rodrigus, MD,†† Gareth Baynam, MD,#### Marlies Kempers, MD, PhD,†††† Johan Saenen, MD, PhD,†††† Emeline M. Van Craenenbroeck, MD, PhD,†††† Kenji Minatoya, MD, PhD,§§§§ Ritsu Matsukawa, MD, PhD,|||||| Takuro Tsukube, MD, PhD,|||||| Noriaki Kubo, MD, PhD,¶¶¶¶ Robert Hofstra, PhD,* Marie Jose Goumans, PhD,¶ Jos A. Bekkers, MD, PhD,#### Jolien W. Roos-Hesselink, MD, PhD,‡ Ingrid M.B.H. van de Laar, MD, PhD,* Harry C. Dietz, MD,||††***** Lut Van Laer, PhD,† Takayuki Morisaki, MD, PhD,§†††† Marja W. Wessels, MD, PhD,* Bart L. Loeys, MD, PhD† †††

ABSTRACT

BACKGROUND Aneurysms affecting the aorta are a common condition associated with high mortality as a result of aortic dissection or rupture. Investigations of the pathogenic mechanisms involved in syndromic types of thoracic aortic aneurysms, such as Marfan and Loeys-Dietz syndromes, have revealed an important contribution of disturbed transforming growth factor (TGF)- β signaling.

OBJECTIVES This study sought to discover a novel gene causing syndromic aortic aneurysms in order to unravel the underlying pathogenesis.

METHODS We combined genome-wide linkage analysis, exome sequencing, and candidate gene Sanger sequencing in a total of 470 index cases with thoracic aortic aneurysms. Extensive cardiological examination, including physical examination, electrocardiography, and transthoracic echocardiography was performed. In adults, imaging of the entire aorta using computed tomography or magnetic resonance imaging was done.

RESULTS Here, we report on 43 patients from 11 families with syndromic presentations of aortic aneurysms caused by *TGFB3* mutations. We demonstrate that *TGFB3* mutations are associated with significant cardiovascular involvement, including thoracic/abdominal aortic aneurysm and dissection, and mitral valve disease. Other systemic features overlap clinically with Loeys-Dietz, Shprintzen-Goldberg, and Marfan syndromes, including cleft palate, bifid uvula, skeletal overgrowth, cervical spine instability and clubfoot deformity. In line with previous observations in aortic wall tissues of patients with mutations in effectors of TGF- β signaling (*TGFB1/2*, *SMAD3*, and *TGFB2*), we confirm a paradoxical up-regulation of both canonical and noncanonical TGF- β signaling in association with up-regulation of the expression of TGF- β ligands.

CONCLUSIONS Our findings emphasize the broad clinical variability associated with *TGFB3* mutations and highlight the importance of early recognition of the disease because of high cardiovascular risk. (J Am Coll Cardiol 2015;65:1324–36) © 2015 by the American College of Cardiology Foundation. Open access under CC BY-NC-ND license



From the *Department of Clinical Genetics, Erasmus University Medical Center, Rotterdam, the Netherlands; †Center of Medical Genetics, Faculty of Medicine and Health Sciences, University of Antwerp and Antwerp University Hospital, Antwerp, Belgium; ‡Department of Cardiology, Erasmus University Medical Center, Rotterdam, the Netherlands; §Departments of Bioscience and Genetics, and Medical Genetics, National Cerebral and Cardiovascular Center, Suita, Osaka, Japan; ||McKusick-Nathans Institute of Genetic Medicine, Johns Hopkins University School of Medicine, Baltimore, Maryland; ¶Department of Molecular Cell Biology,

The transforming growth factor (TGF)- β pathway plays an important role in many medically relevant processes, including immunologic maturity, inflammation, cancer, and fibrosis, as well as skeletal, vascular, and hematopoietic homeostasis (1). With the discovery of dysregulated TGF- β signaling in *Fbn1* knockout mice, the TGF- β pathway was revealed as a key player in the pathogenesis of thoracic aortic aneurysm development in Marfan syndrome (MFS; [Mendelian In-

SEE PAGE 1337

heritance in Man (MIM 154700)] (2,3). MFS is a multisystemic disease characterized by cardiovascular, ocular, and skeletal features caused by mutations in the *FBN1* gene (4). More recently, we and others identified pathogenic mutations in the genes encoding the TGF- β receptor (TGFR) subunits TGFBR1 and TGFBR2 (5,6), the signaling transducer SMAD3 (7), the ligand TGFB2 (8,9), and the inhibitor SKI (10), occurring predominantly in patients with syndromic presentations of thoracic aortic aneurysms and dissections (TAAD), designated Loeys-Dietz syndrome (LDS1 [MIM 609192] [11]; LDS2 [MIM 610168] [11]; LDS3 [MIM 613795] [also known as aneurysms-osteoarthritis syndrome] [7,12,13], LDS4 [MIM 614816]

[8]), and Shprintzen-Goldberg syndrome (SGS [MIM 82212]) (13,14). The finding of human mutations in a ligand, receptors, a signaling transducer, and an inhibitor of the TGF- β pathway confirms the essential role of TGF- β signaling in aortic aneurysm development.

Recently, de novo mutations in the gene encoding the TGFB3 ligand (*TGFB3*) were reported in 2 girls exhibiting a syndrome affecting body growth (either short or tall stature) accompanied by skeletal features reminiscent of MFS or LDS, but without significant vascular involvement (15–17). Here, we report that *TGFB3* mutations cause a syndromic form of aortic aneurysms and dissections, characterized by cardiovascular, craniofacial, cutaneous, and skeletal anomalies that significantly overlap with other TGF- β vasculopathies, particularly those within the LDS clinical spectrum.

METHODS

PATIENTS. All patients or relatives provided written informed consent for participation in this study and, if applicable, publication of photographs. Family 1

ABBREVIATIONS AND ACRONYMS

LAP = latency-associated peptide
LDS = Loeys-Dietz syndrome
LOF = loss of function
MFS = Marfan syndrome
MIM = Mendelian Inheritance in Man
SNP = single nucleotide polymorphism
TAAD = thoracic aortic aneurysms and dissections
TGF = transforming growth factor
TGFR = transforming growth factor beta receptor

Leiden University Medical Center, Leiden, the Netherlands; #Nijmegen Center for Molecular Life Sciences (NCMLS), Radboud University Nijmegen Medical Center, Nijmegen, the Netherlands; **Center for Molecular and Biomolecular Informatics (CMBI), Nijmegen, the Netherlands; ††Department of Cardiac Surgery, Antwerp University Hospital, Antwerp, Belgium; ‡‡Howard Hughes Medical Institute, Baltimore, Maryland; §§William Harvey Research Institute, Queen Mary University of London, London, United Kingdom; |||Erasmus Optical Imaging Centre, Erasmus University Medical Center, Rotterdam, the Netherlands; ¶¶Department of Pathology, Erasmus University Medical Center, Rotterdam, the Netherlands; #Department of Bioscience and Genetics, National Cerebral and Cardiovascular Center, Suita, Osaka, Japan; ***Department of Dermatology, Erasmus University Medical Center, Rotterdam, the Netherlands; †††Department of Pathology, Antwerp University Hospital, University of Antwerp, Antwerp, Belgium; ‡‡‡Institute of Human Genetics, Heidelberg University, Heidelberg, Germany; §§§Center for Human Genetics, Leuven, Belgium; ||||Department of Cardiology, AZ Groeninge Kortrijk, Kortrijk, Belgium; ¶¶¶Department of Cardiology, Radboud University Medical Centre, Nijmegen, the Netherlands; ###Genetic Services of Western Australia, Subiaco, Western Australia, Australia; ****School of Paediatrics and Child Health, The University of Western Australia, Crawley, Western Australia, Australia; ††††Department of Human Genetics, Radboud University Medical Centre, Nijmegen, the Netherlands; ‡‡‡†Department of Cardiology, University Hospital Antwerp, Antwerp, Belgium; §§§§Department of Cardiovascular Surgery, National Cerebral and Cardiovascular Center, Suita, Osaka, Japan; |||||Department of Cardiovascular Surgery, Japanese Red Cross Kobe Hospital, Kobe, Japan; ¶¶¶¶Department of Pediatrics, Urakawa Red Cross Hospital, Urakawa, Hokkaido, Japan; ####Department of Cardiothoracic Surgery, Erasmus University Medical Center, Rotterdam, the Netherlands; *****Department of Pediatrics, Division of Pediatric Cardiology, Johns Hopkins University School of Medicine, Baltimore, Maryland; and the †††††Department of Molecular Pathophysiology, Osaka University Graduate School of Pharmaceutical Sciences, Suita, Osaka, Japan. This research was supported by funding from the University of Antwerp (Lanceringproject), the Fund for Scientific Research, Flanders (FWO, Belgium) [G.0221.12], The Dutch Heart Foundation, the Fondation Leducq, the Howard Hughes Medical Institute, the William S. Smilow Center for Marfan Syndrome Research, the Marfan Foundation and the National Institutes of Health (R01-AR41135), the Ministry of Education, Culture, Sports, Science and Technology of Japan, and the Ministry of Health, Labour and Welfare of Japan. Dr. Loeys is senior clinical investigator of the Fund for Scientific Research, Flanders (FWO, Belgium); and holds a starting grant from the European Research Council (ERC). Ms. Gillis holds a grant from the Special Research Funding of the University of Antwerp (BOF-UA). Dr. Lammens has collaborated in studies funded by AstraZeneca, BioMérieux-Novartis, ArgenX, and Labcorp; and has received educational grants from Biocartis and Pfizer. All other authors have reported that they have no relationships relevant to the contents of this paper to disclose. Dr. Bertoli-Avella, Ms. Gillis, and Dr. H. Morisaki are joint first authors. Drs. T. Morisaki, Wessels, and Loeys are joint senior authors.

Listen to this manuscript's audio summary by JACC Editor-in-Chief Dr. Valentin Fuster.

You can also listen to this issue's audio summary by JACC Editor-in-Chief Dr. Valentin Fuster.

was investigated by the department of Clinical Genetics (Erasmus University Medical Center, Rotterdam, the Netherlands) and Center for Medical Genetics (Antwerp University Hospital/University of Antwerp, Belgium) after previous surgical interventions. Clinical geneticists (M.W.W., B.L.L.) examined family members, with special attention to skeletal, joint, skin, and craniofacial features. Medical records from deceased patients were obtained for review. Extensive cardiological examination, including physical examination, electrocardiography, and transthoracic echocardiography, was performed. In adults, imaging of the entire aorta using computed tomography or magnetic resonance imaging was performed. Measurements of the aortic diameter were obtained at the level of the aortic annulus, sinuses of

Valsalva, sinotubular junction, proximal ascending aorta, aortic arch, descending aorta, and suprarenal and infrarenal abdominal aorta. An aneurysm was defined as an arterial diameter >1.96 SDs above the predicted diameter (18,19). Proband from families 2 through 8 and 9 through 11 were referred for molecular and/or clinical evaluation to Antwerp (Belgium) or Osaka (Japan), respectively.

Screening of the entire coding region of *TGFB3* was performed in 470 additional probands (120 probands had whole-exome sequencing), presenting both with syndromic and nonsyndromic forms of TAAD. The majority of these patients had been screened previously for all known TAAD genes. Family members of mutation-positive patients were ascertained and submitted to clinical investigations.



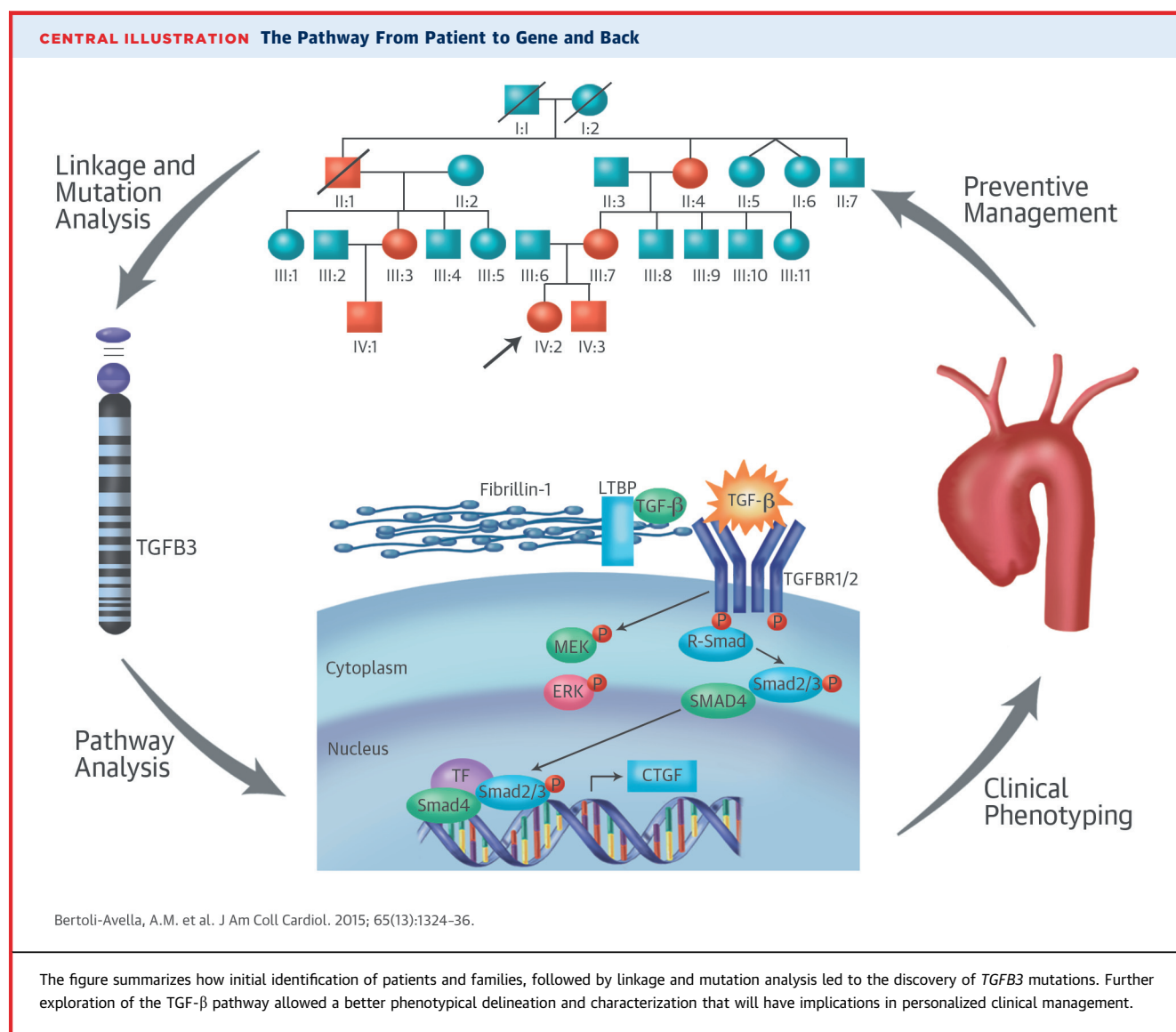

GENOTYPING AND LINKAGE ANALYSIS. Genomic DNA was extracted from peripheral blood samples (Gentra Systems, Qiagen, Hilden, Germany). RNA from 2 patients (I-II:12 and III:11) ([Figure 1](#)) was extracted from peripheral blood (collected in PAXgene tubes, PreAnalytiX, Qiagen) according to the manufacturer's protocol (PreAnalytiX, Qiagen).

Genome-wide genotyping was conducted using DNA from 6 family members ([Figure 1](#), family 1) with Illumina Human SNP-Cyto12 Arrays (Illumina, San Diego, California), containing >262,000 genomic markers, as recommended by the manufacturer. The statistical package, easyLINKAGE Plus v5.08 ([20](#)), Merlin v1.0.1 software (Abecasis Lab, University of Michigan), was used to perform single-point and multipoint parametric linkage analysis as previously described ([21,22](#)). Logarithm of odds scores were obtained using a dominant model of inheritance, with 90% penetrance and disease allele frequency of 1:1,000. Allele frequencies of genotyped single nucleotide polymorphisms (SNPs) were set to codominant, and spacing of 0.25 Mb to 0.15 Mb between SNPs was used. Haplotype blocks containing 100 SNPs were constructed with Merlin (option BEST) and they were visualized using HaploPainter (v1.042, H. Thiele, University of Cologne, Germany).

SEQUENCING AND MUTATION ANALYSIS. Exome sequencing was performed for 120 patients after TruSeq Exome enrichment on HiSeq (Illumina). In 350 other probands, bidirectional Sanger sequencing of exons and exon-intron boundaries was undertaken using polymerase chain reaction primers designed by Primer3 software (v. 4.0.0, S. Rozen, Howard Hughes Medical Institute and the National Institutes of Health, National Human Genome Research Institute) ([Online Table 1](#)). Polymerase chain reaction products were purified and sequenced using BigDye Terminator chemistry v3.1 on an ABI Prism3130xl (Applied Biosystems, Foster City, California). Sequences were aligned (SeqScape v2.5 software, Applied Biosystems) and compared with consensus sequences obtained from the human genome databases (Ensembl and NCBI). For annotation of DNA and protein changes, the Mutation Nomenclature guidelines from the Human Genome Variation Society were followed ([23](#)). To describe mutations at the cDNA level, the A from the ATG start codon of the reference sequences is numbered as 1 (mRNA NM_003239.2 and protein NP_003230.1).

IN SILICO ANALYSIS OF NOVEL VARIANTS. The effects of the mutations on protein structure and function were predicted using SIFT BLink (v.5.2.2) and Mutation Taster2. Population frequencies in controls

were obtained from dbSNP, Exome Variant Server (EVS) ([24](#)), 1000Genomes ([25](#)), and Genome of the Netherlands ([26](#)). To assess the putative effects on splicing, the Splice Site Prediction by Neural Network ([27](#)), the NetGene2 ([28](#)) and Alamut Software Suite were used. Protein IDs used for conservation were gi|148342461 (ABQ59024.1), gi|135685 (P17125.1), gi|18266825 (P16047.2), gi|135682 (P17247.1), gi|52138563 (NP_919367.2), gi|410898023 (XP_003962498.1), gi|351050916 (CCD74236.1), gi|17137520 (NP_477340.1), gi|135674 (P01137.2), and gi|48429157 (P61812.1).

HOMOLOGY MODELING. A homology model was built using the experimentally solved structure of TGFB1 (PDB file [[29](#)] 3rjr, 60% identity) as a template. The model was built using an automatic YASARA script ([30](#)) with standard parameters. The model contains a homodimer of residues 14 to 412.

IMMUNOHISTOCHEMISTRY. The protocol for staining of formalin-fixed, paraffin-embedded sections was adapted from Baschong et al. ([31](#)) with modifications (Detailed Methods, [Online Appendix](#)). Slides were stained overnight at 4°C with anti-pSmad2 antibody (clone A5S, 1:100, Millipore, Billerica, Massachusetts) and anti-pERK1/2 (clone D13.14.4E, 1:100, Cell Signaling Technology, Danvers, Massachusetts) in 0.1% Triton/TBS buffer, washed 3 × 10 min in Perm/Staining buffer, and then stained with anti-rabbit Alexa594 (Molecular Probes, Life Technologies, Carlsbad, California) at 1:200 for 1 h at RT. Slides were then washed 3 × 10 min in Perm/Staining buffer and mounted with Hard Set VECTASHIELD Mounting Media (Vector Laboratories, Burlingame, California) with 2-(4-amidinophenyl)-1H-indole-6-carboxamide (DAPI). Images were acquired on a Zeiss Axio-Examiner (Carl Zeiss, Oberkochen, Germany) with 710NLO-Meta multiphoton confocal microscope at 25× magnification.

IN SITU RNA WITH ACD RNASCOPE PROBES. The ACD RNAscope probe Hs-TGFB1 probe (Advanced Cell Diagnostics [ACD], Hayward, California) was used to detect human *TGFB1* transcript in conjunction with the RNAscope 2.0 HD Reagent Kit (RED) from ACD (Detailed Methods, [Online Appendix](#)).

HISTOLOGY. Slides were histologically examined after hematoxylin-eosin, Elastica van Gieson (elastin), Alcian blue (proteoglycans), or Masson's trichrome (collagen) staining using standard techniques.

RESULTS

We studied a large Dutch family (family 1) with clinical features overlapping with MFS and LDS consistent with an autosomal dominant inheritance pattern.

FIGURE 1 Overview of Families With *TGF β 3* Mutations



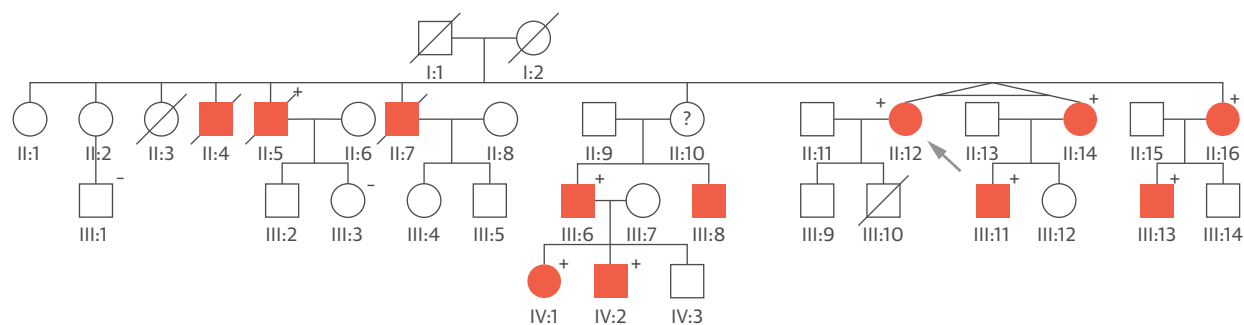

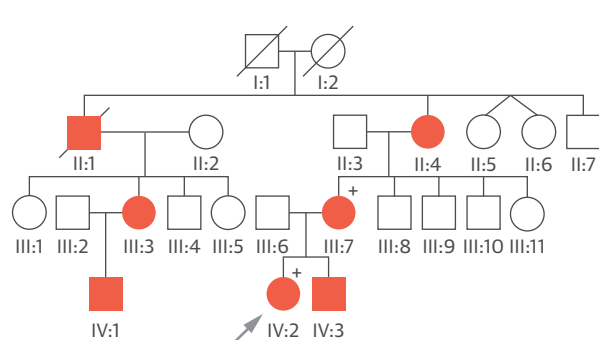

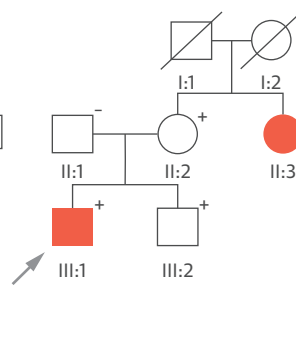

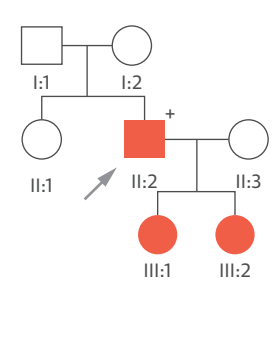

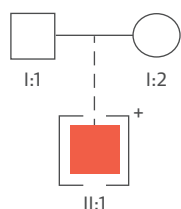

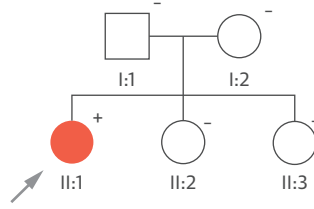

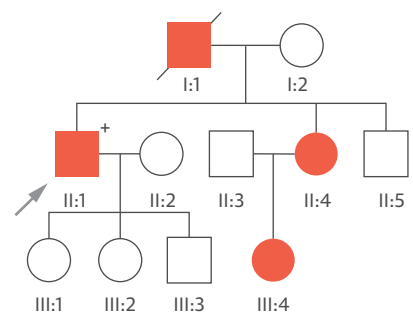

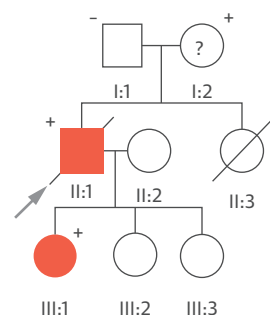

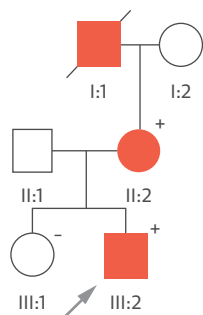

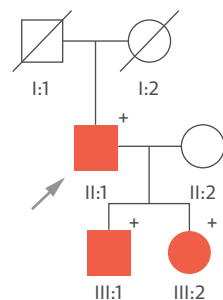

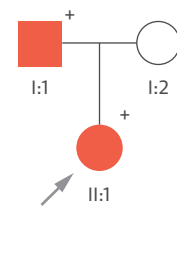

The causal *TGF β 3* mutation is shown for each family. Probands are indicated with an arrow. Circle: female; square: male; open symbol: unaffected; solid symbol: affected; diagonal line: deceased; brackets: adopted; question mark: clinical affection status unknown. Plus and minus signs indicate presence or absence of a *TGF β 3* mutation, respectively.

Seven family members, between 40 and 68 years of age, presented with aneurysms and dissections, mainly involving the descending thoracic and abdominal aorta (**Figure 1**, **Online Table 2**). Three patients died from aortic dissection and rupture of the descending thoracic or abdominal aorta (I-II:4, II:5, and II:7) (**Figure 1**), confirmed by autopsy in 2 cases (I-II:4, age 57 years and II:5, 56 years). In addition, 4 members had mitral valve abnormalities, ranging from mild prolapse to severe regurgitation requiring surgical intervention. Craniofacial abnormalities were rather subtle, including a long face, high-arched

palate, and retrognathia (**Figure 2**). Pectus deformity and scoliosis were frequently observed (**Figure 2**). Other recurrent findings included velvety skin, varices, and hiatal hernia. Several family members presented with autoimmune features including (HLA-B27 positive) spondyloarthritis, Graves' disease, and celiac disease.

Sequencing of all known TAAD genes (*ACTA2*, *COL3A1*, *EFEMP2*, *FBN1*, *FLNA*, *MYH11*, *MYLK*, *NOTCH1*, *PRKG1*, *SKI*, *SLC2A10*, *SMAD3*, *TGFB2*, *TGFB1*, *TGFB2*) failed to identify a causal mutation. Linkage analysis using SNP genotypes from

FIGURE 2 Phenotypic Characteristics of Patients With a *TGFB3* Mutation

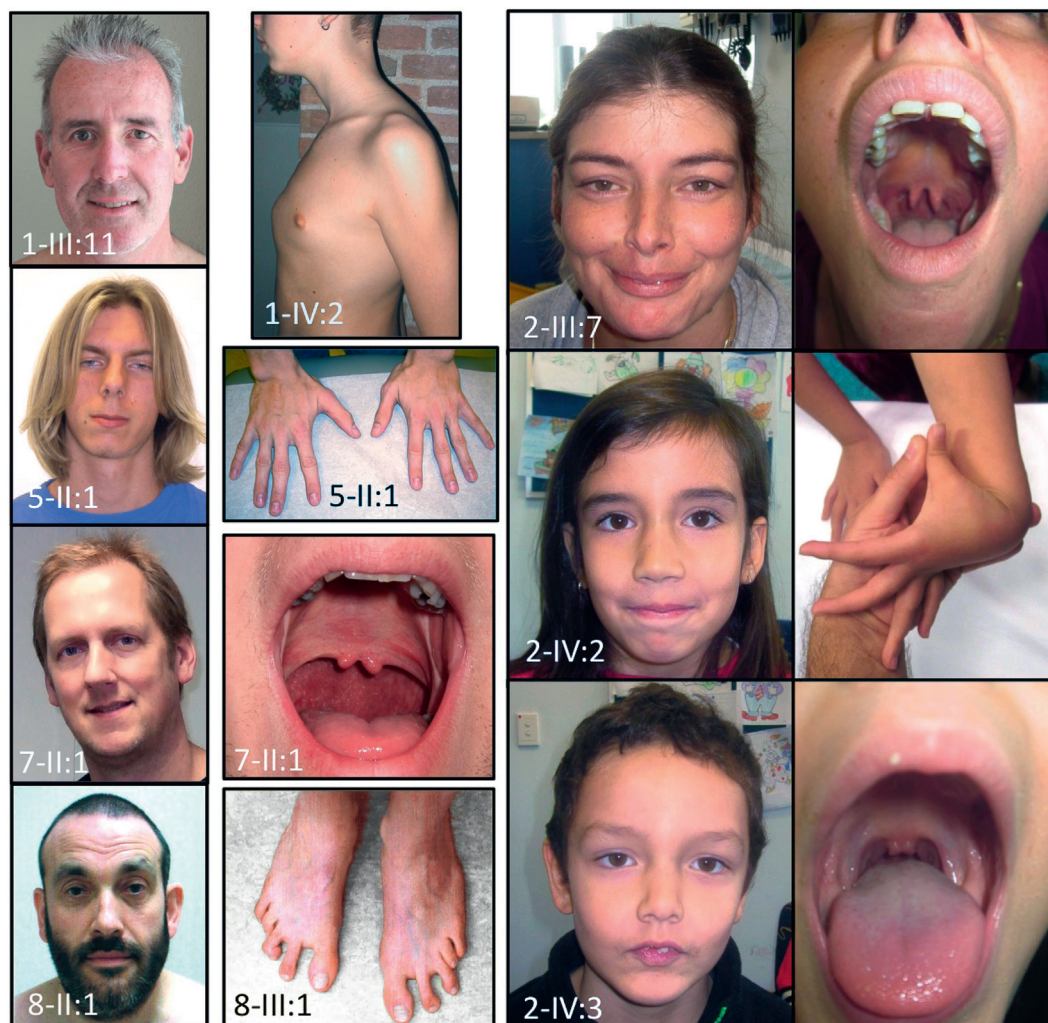

Observed clinical features include: long face (I-III:11, 5-II:1, 7-II:1, 8-II:1); pectus carinatum (I-IV:2); hypertelorism (2-III:7, 2-IV:2, 2-IV:3, 7-II:1, 8-II:1); bifid uvula (2-III:7, 2-IV:3, 7-II:1); joint hypermobility (2-IV:2); arachnodactyly (5-II:1); and metatarsus adductus (8-III:1). All affected individuals or parents gave permission to publish these photographs.

6 patients of the family identified 2 large genomic regions on chromosomes 14 and 15 shared by all affected patients (Online Figure 1). Detailed inspection of the genes in the regions identified several candidates, most prominently the *TGFB3* gene on 14q24. Subsequent Sanger sequencing of all 7 exons and intron boundaries identified a heterozygous intronic variant affecting the highly conserved (PhastCons: 1, PhyloP: 4.97) canonical donor splice site of exon 4 (c.754+2T>C), which is absent from variant databases (Variant Server, Genome of the Netherlands, 1000Genomes). Sequencing of the cDNA for 2 patients (I-II:12 and III:11) confirmed skipping of exon 4, leading to an in-frame deletion of 108 nucleotides (Online Figure 2). At the protein level, a deletion of 36 amino acids is expected (p.Glu216_Lys251del). This *TGFB3* mutation (c.754+2T>C) segregated with the clinical phenotype and was also present in 1 young individual (I-IV:1, 17 years old) without documented cardiovascular

features (Figure 1, Online Table 2), but with mild systemic manifestations including craniofacial features, easy bruising, and scoliosis.

To further investigate the role of *TGFB3* in TAAD etiology, DNA samples from 350 syndromic and non-syndromic TAAD probands were Sanger sequenced for mutations in all exon-intron boundaries and the coding region of *TGFB3*. Additionally, in 120 TAAD patients, a targeted analysis of TAAD candidate genes after whole-exome sequencing was performed. This revealed additional heterozygous *TGFB3* mutations in 10 other probands (7 from Sanger sequencing and 3 from the exome sequencing cohort): 4 different missense mutations, p.Asp263His (family 3), p.Arg300Trp (families 2, 4, 5, 11), p.Ile322Thr (family 10), p.Leu401Pro (family 8); 1 nonsense mutation, p.Tyr365* (family 6); and 2 single-base deletions leading to a frameshift and premature stop codon, p.Leu386Argfs*21 (family 7) and p.Asn235Metfs*11 (family 9) (Figure 3). All

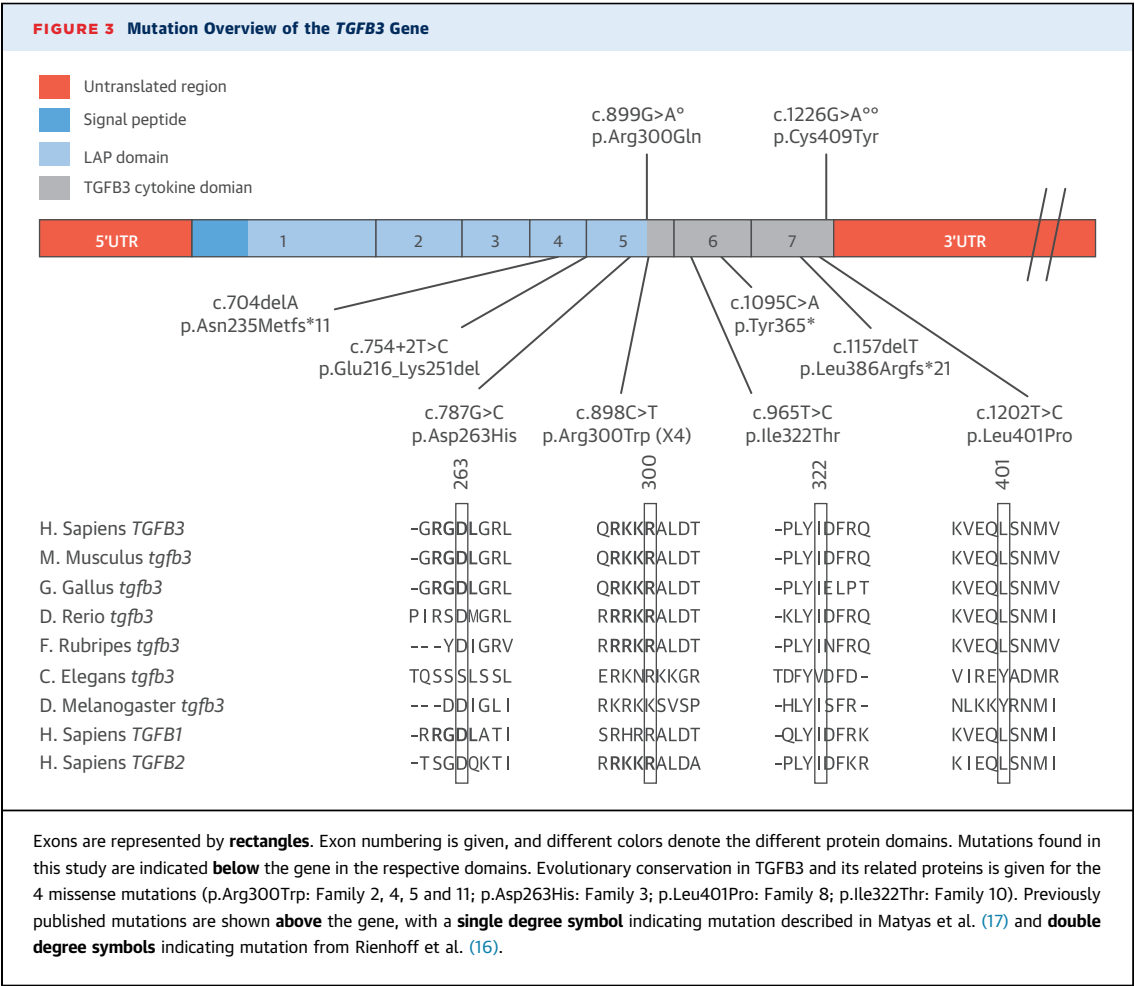

missense mutations were predicted as deleterious by SIFT (32) and as disease causing by Mutation Taster (33). The 2 missense mutations in exon 5 (p.Asp263His and p.Arg300Trp) both affect highly conserved amino acids of the latency-associated peptide (LAP) domain, which are also conserved among the TGFB1, TGFB2, and TGFB3 proteins (Figure 3). The p.Asp263His alteration disrupts the Arg-Gly-Asp (RGD) motif, which is essential for binding to the $\alpha_v\beta_3$, $\alpha_v\beta_6$, $\alpha_v\beta_1$, and $\alpha_v\beta_5$ integrins (34–36). Mutations of the RGD motif in LAP β_3 were demonstrated to abolish binding to $\alpha_v\beta_3$, $\alpha_v\beta_5$, and $\alpha_v\beta_6$ (36). The second missense mutation in exon 5, p.Arg300Trp, affects the last amino acid of the LAP domain, disrupting the last residue of the RKKR minimal recognition motif of the furin or related protease cleavage site (37). Mutations affecting similar amino acids in TGFB2 have been shown to be causal in syndromic forms of aortic aneurysms (8). The 2 other missense mutations, p.Ile322Thr and p.Leu401Pro, affect highly conserved amino acids located in the region of the active cytokine. The 3 other mutations create premature stop codons, either in the LAP domain or in the active TGFB3 (cytokine) domain, leading to nonsense-mediated decay or truncated proteins, which probably lose their cytokine activity.

The causal nature of the TGFB3 mutations was further supported by de novo occurrence (family 6) (Figure 1) and absence from controls (all mutations) in EVS, 1000Genomes, and the Genome of the Netherlands. Although p.Tyr365* in family 6 occurred de novo, we previously identified a SMAD3 variant (p.Ala250Thr) of unknown significance in the proband. This SMAD3 variant was also present in the proband's mother, who presented with variable connective tissue findings and mild cardiovascular involvement, making its precise contribution to pathogenesis unclear.

We studied the molecular effects of these mutations in more detail using a homology model of the TGFB3 dimer. Asp263 is located in a surface loop where it is accessible for integrins (Figure 4). Mutation p.Glu216_Lys251del results in deletion of a central beta-strand and subsequent surface loop in the LAP domain (Figure 4). This will severely affect this domain's conformation, including the position of the RGD motif, and thereby affect dimerization and inhibition of the TGFB3 domain.

Missense mutations p.Arg300Trp, p.Ile322Thr, and p.Leu401Pro are also predicted to alter TGFB3 function. Besides participating in the cleavage site, Arg300 is involved in several ionic interactions that



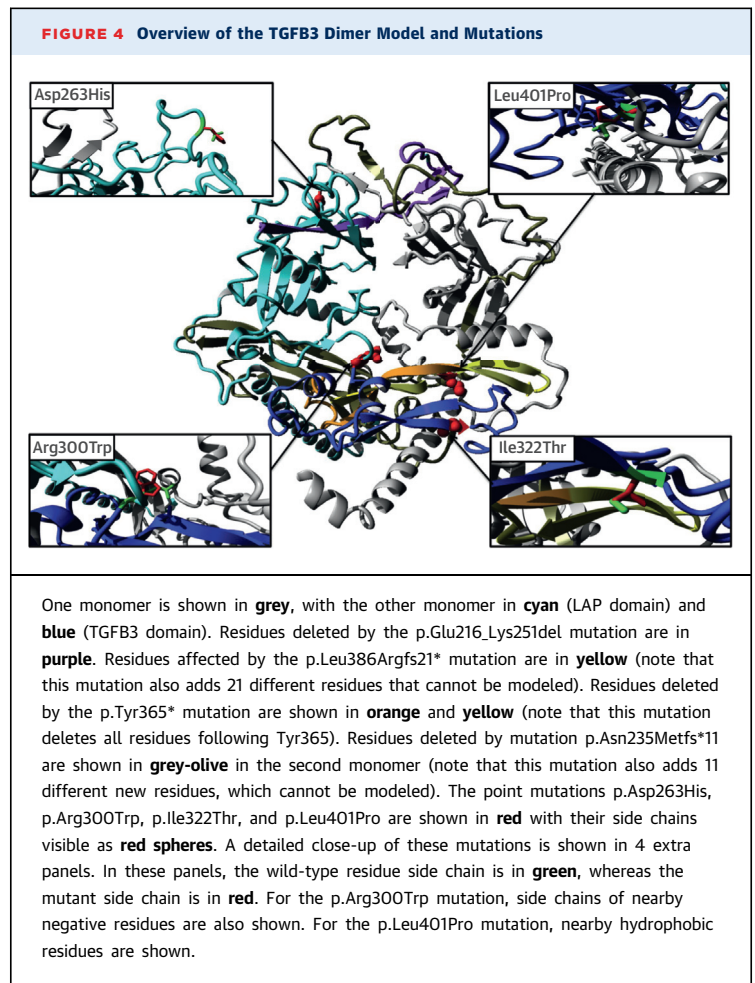

will be lost with the substitution to tryptophan, and this bulky residue will likely induce steric rearrangements. Ile322Thr is predicted to alter the positioning of Arg325, an important amino acid residue for binding with TGFBR2. In addition, hydrophobic contacts with the N-terminal helix in the LAP domain will be affected by the substitution with threonine (hydrophilic). Substitution from Leu401 to proline is predicted to change the hydrophobic interactions with residues of both the LAP and TGFB3 domain.

The clinical phenotypes in the 10 additional families demonstrate significant overlap with Loeys-Dietz syndrome (Online Tables 3 to 6). Vascular involvement ranges from no cardiovascular abnormalities at age 64 (3-II:2) to type A (median age of 51 years, range 40 to 80 years) or type B aortic dissection (median age of 44.5 years, range 30 to 57), abdominal aortic dissection and death as a result of cerebral aneurysm dissection at age 55 (2-II:1) (Table 1). So far, no examples of early arterial

TABLE 1 Patient Characteristics

Affected Individuals (n = 43)*	
Sex, M/F	23/20
Age, yrs	34 (3-74)
Age at death, yrs	56 (40-80)
Age at dissection, yrs	47.5 (30-80)
Cardiovascular findings	
Type A dissections, age, yrs	4 (51; 40-80)
Type B dissections, age, yrs	6 (44.5; 30-57)
Aortic aneurysm†, age, yrs	6 (34; 3-68)
Abdominal aortic surgery‡	2
Disease beyond aorta§	3
Skeletal findings	
Tall stature	12
Arachnodactyly	16
Pectus deformity	8
Kyphoscoliosis	11
Joint hypermobility	9
Loeys-Dietz features	
Hypertelorism	14
Bifid uvula	11
Cleft palate	5

Values are n, median (range), or n (median; range). *Not all patients were evaluated for all features. †Four aneurysms affected the sinuses of Valsalva, and 2 only affected the ascending aorta. ‡Surgery was performed on 1 patient at age 43 years and 1 at 50 years. §Cerebral, iliac, or subclavian arteries (n = 1 for each location).

dissection or dissection at small aortic dimension were observed. Other cardiovascular features include mitral valve disease, ranging from mild insufficiency to chorda rupture necessitating surgery, and persistent foramen ovale and atrial or ventricular septal defects. Disease beyond the aorta, with iliac and subclavian artery aneurysms, was only identified in 2 patients (1-II:12 and 1-III:13). No striking aortic or arterial tortuosity was observed.

Typical LDS findings such as hypertelorism, bifid uvula and cleft palate, cervical spine instability, and club foot deformity are commonly observed (Figure 2, Tables 1, 2, and Online Tables 3 to 6). Other recurrent features include dolichocephaly, high-arched palate, retrognathia (with surgery in case 3-III:1), tall stature, joint hypermobility, arachnodactyly, pectus deformity, and inguinal hernia (Table 1, Figure 2). No evidence for ectopia lentis was found in the medical records. Early-onset osteoarthritis was only reported in 2 individuals (10-II:1 and 11-II:1). The clinical features from 43 identified patients belonging to 11 families are summarized in Table 1. We observed a striking intrafamilial and interfamilial clinical variability with typical LDS features in some, but complete absence in others.

We subsequently investigated the effect of the p.Asp263His mutation on aortic wall architecture

TABLE 2 Comparison of Phenotypical Characteristics of Patients With TGFB1/2, SMAD3, TGFB2, and TGFB3 Mutations

Phenotype	TGFB1 TGFB2	SMAD3	TGFB2	TGFB3
Hypertelorism	✓	✓	✓	✓
Bifid uvula/cleft palate	✓	✓	✓	✓
Exotropia	✓	✓	✓	✓
Craniosynostosis	✓	✓	×	×
Cervical spine instability	✓	✓	×	✓
Retrognathia surgery	✓	✓	✓	✓
Scoliosis/spondylolisthesis	✓	✓	✓	✓
Clubfoot	✓	✓	✓	✓
Osteoarthritis	✓	✓	×	✓
Dural ectasia	✓	✓	✓	?
Pneumothorax	✓	✓	✓	×
Hernia	✓	✓	✓	✓
Dissection at young age	✓	✓	✓	?
Disease beyond root	✓	✓	✓	✓
Cerebral hemorrhage	✓	✓	✓	✓
Arterial tortuosity	✓	✓	✓	×
Autoimmune findings	✓	✓	✓	✓

A check mark indicates presence of the clinical feature, an X indicates absence of the clinical feature, and a question mark indicates presence of a clinical feature is unknown.

and TGF- β signaling. Microscopic examination of the dissected aortic wall, obtained at the time of surgery (3-III:1), showed elastic fiber fragmentation with higher collagen and proteoglycan deposition (Figures 5A to 5C). These histopathological findings are highly reminiscent of both MFS and LDS (8). Retrieved pathology reports from 2 patients (1-II:4 and II:5) carrying the p.Glu216_Lys251del mutation (family 1) also described extensive elastic fiber fragmentation with “pseudo cyst formation” in the medial layer of the dissected aorta and “aortic medial degeneration.” In families 9 and 10, only mild elastic fiber fragmentation was observed.

To investigate TGF- β signaling in the aortic wall of a patient carrying a TGFB3 mutation (p.Asp263His), we performed immunohistochemical analysis of aortic tissue (Figures 5D to 5F). Very similar to what has been detected in TGFB2-deficient aortic walls of humans and mice (8), we observed evidence of paradoxically enhanced TGF- β signaling in the aortic wall of a TGFB3 mutant patient, as shown by increased pSMAD2 (canonical TGF- β signaling), pERK (noncanonical TGF- β signaling), and elevated TGFB1 messenger RNA (Figures 5D to 5F).

DISCUSSION

During mouse embryonic development, *Tgfb3* is expressed in several tissues, including cardiovascular, pulmonary, skin, and craniofacial structures.

FIGURE 5 Cardiovascular Pathology and Immunohistochemical Analysis of TGFB Family Proteins in a Human Subject With *TGFB3* Mutation (3-III:1; p.Asp263His)



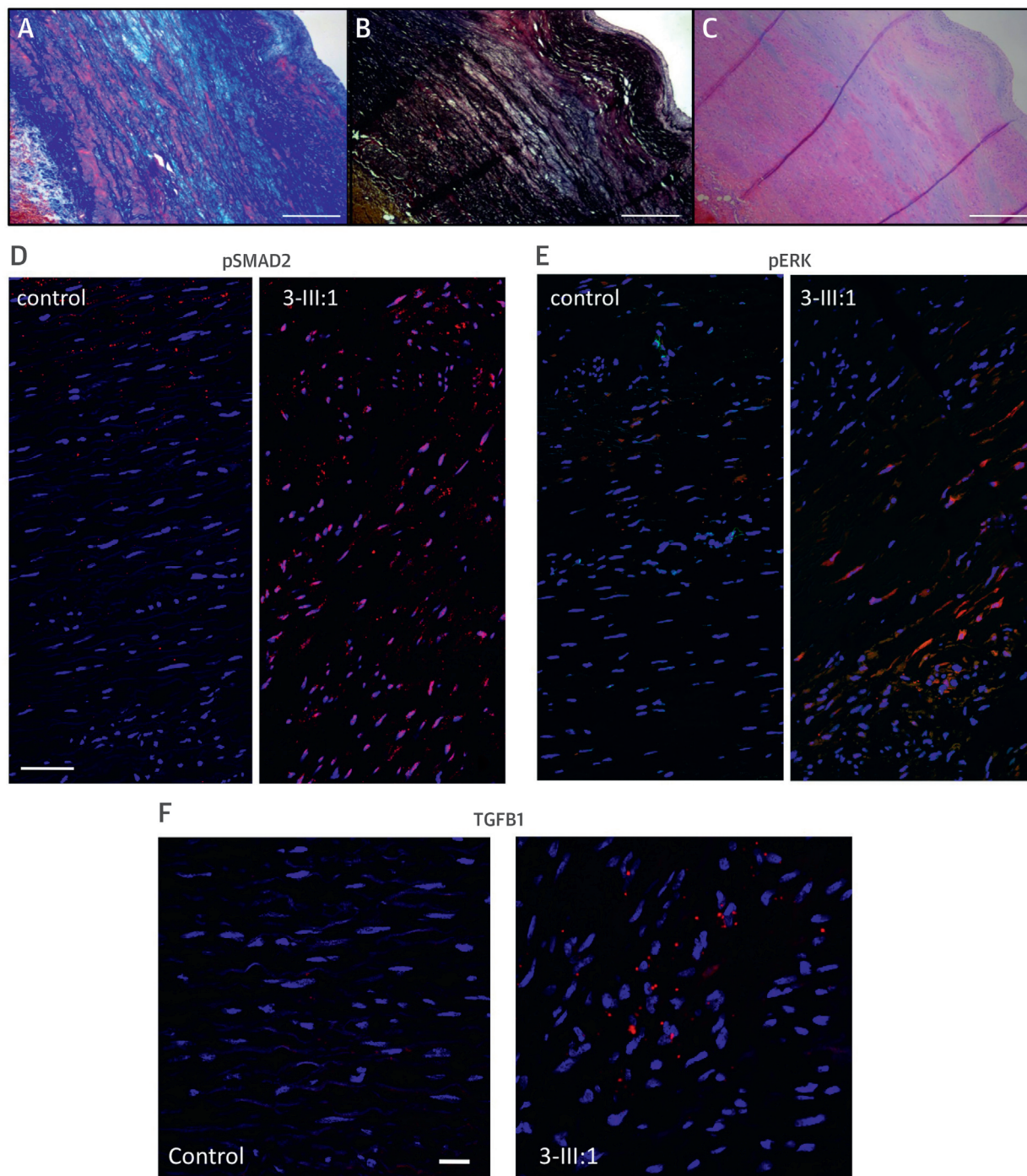

(A) Masson trichrome staining shows increased deposition of collagen (dark blue) and loss of smooth muscle fibers (red) in the media. (B) Elastin stain (Elastica van Gieson) shows loss of elastin fibers (black). (C) Hematoxylin-eosin staining shows deposition of proteoglycan (light blue) in the media. (A-C) Scale bar indicates 2 mm. (D-F) Cross sections of the media of the aortic wall of patient 3-III:1 and a matched control. Red staining corresponds to pSmad2 (D); pERK (E); and TGFB1 (F). Scale bars indicate 50 μ m (D-E), 20 μ m (F). Blue staining shows cell nuclei (DAPI), colocalization is purple. Red staining not colocalized with DAPI is nonspecific.

Although *Tgfb3* is expressed in overlapping fashion with *Tgfb2* in the cardiovascular system, most attention has been paid to its role in palatogenesis, as *Tgfb3* knockout mice die at birth because of cleft palate (38,39). No major cardiac developmental defects have been reported in *Tgfb3*-deficient mice (38,40,41). Although minor abnormalities at the aortic arch level, as well as in position and curvature of the aortic arches and myocardial architecture, were described in the *Tgfb3* knockout mice, no data are available on the aortic sizes of conditional knockout or haploinsufficient animals (39,40). Of interest, the presence of aortic aneurysms and ruptures recapitulating the human phenotype were previously overlooked upon the initial phenotypic description of *Tgfb2* haploinsufficient and *Smad3* knockout mouse models (8,30).

Because we observed 3 truncating mutations and an in-frame splice site mutation, we hypothesize that the *TGFB3* mutations lead to loss of function (LOF) of *TGFB3*. In addition, 2 missense mutations, located in the LAP domain, alter critical residues that are relevant for *TGFB3* activation by integrins and *TGFB3* processing (35,42). Mice carrying a missense mutation affecting the RGD integrin-binding motif of *Tgfb1* recapitulate the phenotype of *Tgfb1* knockout mice (43), suggesting that the *TGFB3* mutation disrupting the RGD (p.Arg263His) might also lead to LOF. Similarly, molecular analyses and predictions based on the *TGFB3* dimer model confirm that most *TGFB3* mutations reported here cause LOF. Although it was previously hypothesized that patients with LOF mutations in *TGFB3* lack cardiovascular phenotypes (16), we clearly demonstrate that *TGFB3* LOF mutations associate with aortic and other arterial aneurysms/dissections and mitral valve disease, and recognize an extremely variable cardiovascular phenotype in the *TGFB3* cohort described here. The relatively young age of previously reported patients with *TGFB3* mutations (8 [16] and 10.5 years of age [17]) might explain the lack of obvious cardiovascular disease. On the basis of expression studies of the mutant *TGFB3* protein in a *Xenopus* model, Rienhoff et al. (16) hypothesized that the mutated, inactivated allele (p.Cys409Tyr) leads to a nonfunctional protein, decreasing both canonical and noncanonical TGF- β signaling. By contrast, our experiments on human aortic tissue reveal a signature of increased TGF- β signaling. These findings confirm our prior experience that mutational hits in the *TGFB1/2* receptors, the *SMAD3* signal transducer, or the *TGFB2* ligand lead to a paradoxical

increase in TGF- β signaling, as evidenced here by increased immunohistochemical signals for pSMAD2, pERK, and *TGFB1* (5,7,8). Shifts in balances between canonical (pSMAD2) and non-canonical (pERK) cascades, classic, and alternative (BMP-driven) TGF- β superfamily cascades, as well as shifts in ligand expression (*TGFB1* vs. *TGFB2* or *TGFB3*) seem likely to be important contributing factors (44,45).

TGFB3 mutations also appear to have opposing effects on height, as 1 patient in this study (3-III:1, p.Asp263His) has short stature and received growth hormone therapy during puberty, and the patient reported by Rienhoff et al. (16) (p.Cys409Tyr) presented with short stature (5th percentile), whereas others (several patients in this study and the patient reported by Matyas et al. [17]) presented with tall stature. *TGFB3* mutations affecting residue Arg300 are associated with cleft palate and/or bifid uvula in our patients (Online Tables 3, 4, and 6) and in the patient reported by Matyas et al. (17). Our study confirms the association of *TGFB3* mutation with overt cleft palate in humans and endorses its important role in palatogenesis.

Although our experience is limited to 43 patients in 11 families, our findings warrant comprehensive cardiovascular imaging of the patients. Thus far, no strong evidence has emerged for early aortic dissection in *TGFB3* mutant patients, but as the phenotypical spectrum associated with *TGFB1/2*, *SMAD3*, and *TGFB2* has now been demonstrated to be extremely wide, we cannot rule out the occurrence of early catastrophic events. We recommend yearly echocardiographic evaluation of the aortic root in all mutation carriers, complemented with at least 1 baseline imaging of the complete aorta and side branches. Frequency of follow-up should be guided by initial findings, family history, and experience still to be gained. Depending on family history and future knowledge, additional imaging of the brain vessels might be indicated. Furthermore, the true incidence and full spectrum of autoimmune manifestations in *TGFB3* mutation carriers should be determined in follow-up studies.

STUDY LIMITATIONS. Not all clinical features are acquired in all patients. Further studies are needed to fully characterize the phenotypical spectrum we identified here. The predicted effects of the mutations in the homology model of *TGFB3* are theoretical and should be complemented with additional protein studies, and the immunohistochemistry studies are

hampered by limited availability of patients' aortic wall tissues.

CONCLUSIONS

We demonstrate that mutations in the *TGFB3* ligand are responsible for a syndromic form of aortic aneurysmal disease. Consistent with our previous findings in *TGFB1/2*, *SMAD3*, and *TGFB2* mutation carriers, our study also provides evidence for a paradoxical increase in TGF- β signaling in the aorta. The clinical histories of the patients in our cohort warrant life-long and widespread cardiovascular surveillance in patients with *TGFB3* mutations (**Central Illustration**). Further research explaining the wide clinical variability is strongly indicated.

ACKNOWLEDGMENTS The authors are grateful to the families and patients that participated in this study. The authors acknowledge Christoph Hermans (Department of Pathology, Antwerp University Hospital) for technical support, Josephina Meester (Center for Medical Genetics, University of Antwerp) and Tom de Vries Lentsch (Erasmus University Medical Center) for helping with the artwork, Akiko Yoshida and Razia Sultana (Departments of Bioscience and Genetics, National Cerebral and Cardiovascular Center, Suita, Osaka, Japan) for genetic analysis, and Tatsuya Oda, Hiroshi Tanaka and Hiroaki Sasaki (Department of Cardiovascular Surgery, National Cerebral and Cardiovascular Center, Suita, Osaka, Japan) for patient management.

REPRINT REQUESTS AND CORRESPONDENCE: Dr. Aida M. Bertoli-Avella, Department of Clinical Genetics, Erasmus University Medical Center, Wytemaweg 80, 3015 CN Rotterdam, the Netherlands. E-mail: a.bertoliavella@erasmusmc.nl OR Dr. Bart L. Loeys, Center of Medical Genetics, Faculty of Medicine and Health Sciences, University of Antwerp/Antwerp University Hospital, Prins Boudewijnlaan 43, 2650 Antwerp (Edegem), Belgium. E-mail: Bart.Loeys@uantwerp.be.

PERSPECTIVES

COMPETENCY IN MEDICAL KNOWLEDGE: Mutations in genes encoding components of the TGF- β signaling pathway can cause aortic and arterial aneurysm and dissection.

COMPETENCY IN PATIENT CARE 1: Screening for *TGFB3* mutations should be added to the expanding array of genetic testing for patients with unexplained aortic aneurysmal disease or arterial dissection.

COMPETENCY IN PATIENT CARE 2: Vascular imaging should be extended beyond the aortic root in patients with genetic mutations affecting TGF- β signaling because aneurysmal disease may involve more distal portions of the aorta and its arterial branches.

TRANSLATIONAL OUTLOOK: Further studies are needed to assess the safety and efficacy of such treatments as angiotensin receptor blocking drugs, which inhibit TGF- β activity, for prevention of aortic and arterial aneurysm expansion and dissection in patients with mutations involving TGF- β signaling pathways.

REFERENCES

1. Massague J. TGF β signalling in context. *Nat Rev Mol Cell Biol* 2012;13:616–30.
2. Neptune ER, Frischmeyer PA, Arking DE, et al. Dysregulation of TGF- β activation contributes to pathogenesis in Marfan syndrome. *Nat Genet* 2003;33:407–11.
3. Habashi JP, Judge DP, Holm TM, et al. Losartan, an AT1 antagonist, prevents aortic aneurysm in a mouse model of Marfan syndrome. *Science* 2006;312:117–21.
4. Dietz HC, Cutting GR, Pyeritz RE, et al. Marfan syndrome caused by a recurrent de novo missense mutation in the fibrillin gene. *Nature* 1991;352:337–9.
5. Loeys BL, Chen J, Neptune ER, et al. A syndrome of altered cardiovascular, craniofacial, neurocognitive and skeletal development caused by mutations in *TGFB1* or *TGFB2*. *Nat Genet* 2005;37:275–81.
6. Mizuguchi T, Collod-Beroud G, Akiyama T, et al. Heterozygous *TGFB2* mutations in Marfan syndrome. *Nat Genet* 2004;36:855–60.
7. van de Laar IM, Oldenburg RA, Pals G, et al. Mutations in *SMAD3* cause a syndromic form of aortic aneurysms and dissections with early-onset osteoarthritis. *Nat Genet* 2011;43:121–6.
8. Lindsay ME, Schepers D, Bolar NA, et al. Loss-of-function mutations in *TGFB2* cause a syndromic presentation of thoracic aortic aneurysm. *Nat Genet* 2012;44:922–7.
9. Boileau C, Guo DC, Hanna N, et al. *TGFB2* mutations cause familial thoracic aortic aneurysms and dissections associated with mild systemic features of Marfan syndrome. *Nat Genet* 2012;44:916–21.
10. Doyle AJ, Doyle JJ, Bessling SL, et al. Mutations in the TGF- β repressor *SKI* cause Shprintzen-Goldberg syndrome with aortic aneurysm. *Nat Genet* 2012;44:1249–54.
11. Loeys BL, Schwarze U, Holm T, et al. Aneurysm syndromes caused by mutations in the TGF- β receptor. *N Engl J Med* 2006;355:788–98.
12. van de Laar IM, van der Linde D, Oei EH, et al. Phenotypic spectrum of the *SMAD3*-related aneurysms-osteoarthritis syndrome. *J Med Genet* 2012;49:47–57.
13. van der Linde D, van de Laar IM, Bertoli-Avella AM, et al. Aggressive cardiovascular phenotype of aneurysms-osteoarthritis syndrome caused by pathogenic *SMAD3* variants. *J Am Coll Cardiol* 2012;60:397–403.
14. Shprintzen RJ, Goldberg RB. A recurrent pattern syndrome of craniosynostosis associated with arachnodactyly and abdominal hernias. *J Craniofac Genet Dev Biol* 1982;2:65–74.
15. Rienhoff HY Jr. Response to “De novo mutation of the *TGFB3* latency-associated peptide domain in a patient with overgrowth and Loeys-Dietz syndrome features”. *Am J Med Genet A* 2014;164A:2144–5.
16. Rienhoff HY Jr., Yeo CY, Morissette R, et al. A mutation in *TGFB3* associated with a syndrome of low muscle mass, growth retardation, distal arthrogryposis and clinical features overlapping with Marfan and Loeys-Dietz syndrome. *Am J Med Genet A* 2013;161A:2040–6.

17. Matyas G, Naef P, Tollens M, et al. De novo mutation of the latency-associated peptide domain of TGFB3 in a patient with overgrowth and Loey-Dietz syndrome features. *Am J Med Genet A* 2014;164A:2141–3.
18. Campens L, Demulier L, De Groote K, et al. Reference values for echocardiographic assessment of the diameter of the aortic root and ascending aorta spanning all age categories. *Am J Cardiol* 2014;114:914–20.
19. Rogers IS, Massaro JM, Truong QA, et al. Distribution, determinants, and normal reference values of thoracic and abdominal aortic diameters by computed tomography (from the Framingham Heart Study). *Am J Cardiol* 2013;111:1510–6.
20. Hoffmann K, Lindner TH. easyLINKAGE-Plus—automated linkage analyses using large-scale SNP data. *Bioinformatics* 2005;21:3565–7.
21. van de Laar I, Wessels M, Frohn-Mulder I, et al. First locus for primary pulmonary vein stenosis maps to chromosome 2q. *Eur Heart J* 2009;30:2485–92.
22. Thiele H, Nurnberg P. HaploPainter: a tool for drawing pedigrees with complex haplotypes. *Bioinformatics* 2005;21:1730–2.
23. den Dunnen JT, Antonarakis ST. Mutation nomenclature extensions and suggestions to describe complex mutations. *Hum Mutat* 2000;15:7–12.
24. Exome Variant Server, NHLBI GO Exome Sequencing Project (ESP), Seattle, Washington. Available at: <http://evs.gs.washington.edu/EVS/>. Accessed January 27, 2015.
25. The 1000 Genomes Project Consortium, Abecasis GR, Auton A, Brooks LD, et al. An integrated map of human genetic variation from 1,092 human genomes. *Nature* 2012;491:56–65.
26. Swertz MA, Dijkstra M, Adamusiak T, et al. The MOLGENIS toolkit: rapid prototyping of biosoftware at the touch of a button. *BMC Bioinformatics* 2010;11 Suppl 12:S12.
27. Reese MG, Eeckman FH, Kulp D, et al. Improved splice site detection in Genie. *J Comput Biol* 1997;4:311–23.
28. Brunak S, Engelbrecht J, Knudsen S. Prediction of human mRNA donor and acceptor sites from the DNA sequence. *J Mol Biol* 1991;220:49–65.
29. Shi M, Zhu J, Wang R, et al. Latent TGF- β structure and activation. *Nature* 2011;474:343–9.
30. Krieger E, Vriend G. YASARA View—molecular graphics for all devices—from smartphones to workstations. *Bioinformatics* 2014;30:2981–2.
31. Baschong W, Suetterlin R, Laeng RH. Control of autofluorescence of archival formaldehyde-fixed, paraffin-embedded tissue in confocal laser scanning microscopy (CLSM). *J Histochem Cytochem* 2001;49:1565–72.
32. Ng PC, Henikoff S. Predicting deleterious amino acid substitutions. *Genome Res* 2001;11:863–74.
33. Schwarz JM, Cooper DN, Schuelke M, et al. MutationTaster2: mutation prediction for the deep-sequencing age. *Nat Methods* 2014;11:361–2.
34. Munger JS, Harpel JG, Giancotti FG, et al. Interactions between growth factors and integrins: latent forms of transforming growth factor- β are ligands for the integrin $\alpha\text{v}\beta 1$. *Mol Biol Cell* 1998;9:2627–38.
35. Annes JP, Rifkin DB, Munger JS. The integrin $\alpha\text{v}\beta 6$ binds and activates latent TGF β 3. *FEBS Lett* 2002;511:65–8.
36. Ludbrook SB, Barry ST, Delves CJ, et al. The integrin $\alpha\text{v}\beta 3$ is a receptor for the latency-associated peptides of transforming growth factors β_1 and β_3 . *Biochem J* 2003;369:311–8.
37. Constam DB. Regulation of TGF β and related signals by precursor processing. *Semin Cell Dev Biol* 2014;32C:85–97.
38. Kaartinen V, Voncken JW, Shuler C, et al. Abnormal lung development and cleft palate in mice lacking TGF- $\beta 3$ indicates defects of epithelial-mesenchymal interaction. *Nat Genet* 1995;11:415–21.
39. Azhar M, Schultz Jel J, Grupp I, et al. Transforming growth factor beta in cardiovascular development and function. *Cytokine Growth Factor Rev* 2003;14:391–407.
40. Doetschman T, Georgieva T, Li H, et al. Generation of mice with a conditional allele for the transforming growth factor beta3 gene. *Genesis* 2012;50:59–66.
41. Azhar M, Runyan RB, Gard C, et al. Ligand-specific function of transforming growth factor beta in epithelial-mesenchymal transition in heart development. *Dev Dyn* 2009;238:431–42.
42. Worthington JJ, Klementowicz JE, Travis MA. TGF β : a sleeping giant awoken by integrins. *Trends Biochem Sci* 2011;36:47–54.
43. Yang Z, Mu Z, Dabovic B, et al. Absence of integrin-mediated TGF $\beta 1$ activation in vivo recapitulates the phenotype of TGF $\beta 1$ -null mice. *J Cell Biol* 2007;176:787–93.
44. Lindsay ME, Dietz HC. Lessons on the pathogenesis of aneurysm from heritable conditions. *Nature* 2011;473:308–16.
45. Gallo EM, Loch DC, Habashi JP, et al. Angiotensin II-dependent TGF- β signaling contributes to Loey-Dietz syndrome vascular pathogenesis. *J Clin Invest* 2014;124:448–60.

KEY WORDS Loey-Dietz syndrome, gene, TGF- β pathway, thoracic aortic aneurysm

APPENDIX For supplemental tables and figures, and an expanded methods section, please see the online version of this article.