

BRIEF REPORT



OXFORD

Fungal Burden and Raised Intracranial Pressure Are Independently Associated With Visual Loss in Human Immunodeficiency Virus-Associated Cryptococcal Meningitis

Sile F. Molloy,^{1,2} Brad Ross,¹ Cecilia Kanyama,³ Sayoki Mfinanga,^{4,5} Sokoine Lesikari,⁴ Robert S. Heyderman,^{6,7,8} Newton Kalata,^{7,8} Jayne Ellis,^{7,8,9} Charles Kouanfack,¹⁰ Duncan Chanda,¹¹ Elvis Temfack,^{12,13} Shabir Lakhi,¹⁴ Anand Moodley,¹⁵ Adrienne K. Chan,^{16,17} Joep J. van Oosterhout,^{18,19} Yacouba Mapoure,¹² Peter Mwaba,²⁰ David G. Lalloo,⁵ Duolao Wang,⁵ Olivier Lortholary,^{21,22} Shabbir Jaffar,⁵ Mina C. Hosseini,^{3,23} Angela Loyse,^{1,2} Thomas S. Harrison,^{1,2} and Tihana Bicanic^{1,2}

¹Centre for Global Health, Institute of Infection and Immunity, St George's University of London, London, United Kingdom, ²Clinical Academic Group in Infection, St George's University Hospital, London United Kingdom, ³UNC Project, Kamuzu Central Hospital, Lilongwe, Malawi, ⁴National Institute for Medical Research, Muhimbili Centre, Dar es Salaam, Tanzania, ⁵Liverpool School of Tropical Medicine, Liverpool, United Kingdom, ⁶University College London, London, United Kingdom, ⁷Malawi-Liverpool-Wellcome Trust Clinical Research Programme, Blantyre, Malawi, ⁸College of Medicine, Queen Elizabeth Hospital, Blantyre, Malawi, ⁹The Hospital for Tropical Diseases, University College Hospital, London United Kingdom, ¹⁰Hôpital Central Yaoundé/Site ANRS Cameroun, Yaoundé, Cameroon, ¹¹Institute for Medical Research and Training, University Teaching Hospital, Lusaka, Zambia, ¹²Douala General Hospital, Douala, Cameroon, ¹³National Public Health Laboratory, Yaoundé, Cameroon, ¹⁴University Teaching Hospital, Lusaka, Zambia, ¹⁵Department of Neurology, University of the Free State, Bloemfontein, South Africa, ¹⁶Dignitas International, Zomba Central Hospital, Zomba, Malawi, ¹⁷Division of Infectious Diseases, Department of Medicine, Sunnybrook Health Sciences Centre, University of Toronto, Toronto, Canada, ¹⁸Partners in Hope, Lilongwe Malawi, ¹⁹David Geffen School of Medicine, University of California, Los Angeles, USA, ²⁰Department of Internal Medicine and Directorate of Research and Post Graduate Studies, Lusaka Apex Medical University, Lusaka, Zambia, ²¹Institut Pasteur, Molecular Mycology Unit, Centre National de la Recherche Scientifique, Paris, France, ²²Paris Descartes University, Necker Pasteur Center for Infectious Diseases and Tropical Medicine, Institut Imagine, Assistance Publique – Hôpitaux de Paris, Paris, France, ²³University of North Carolina, Chapel Hill, North Carolina, USA

Among 472 patients with human immunodeficiency virus-associated cryptococcal meningitis, 16% had severe visual loss at presentation, and 46% of these were 4-week survivors and remained severely impaired. Baseline cerebrospinal fluid opening pressure ≥ 40 cmH₂O (adjusted odds ratio [aOR], 2.56; 95% confidence interval [CI], 1.36–4.83; $P = .02$) and fungal burden >6.0 log₁₀ colonies/mL (aOR, 3.01; 95% CI, 1.58–5.7; $P = .003$) were independently associated with severe visual loss.

Keywords. cryptococcal meningitis; fungal burden; HIV; raised intracranial pressure; visual loss.

Human immunodeficiency virus (HIV)-associated cryptococcal meningitis (CM) is the most common cause of adult meningitis in sub-Saharan Africa, and it accounts for ~180 000 deaths/year globally [1]. In addition to headache, CM often presents with altered mental status, raised intracranial pressure (ICP), and hearing and visual loss [2], with survivors often experiencing neurological sequelae [3–5]. In CM, visual loss is usually bilateral, can be sudden or gradual in onset, occurs before or during antifungal treatment, and—especially without intervention—is frequently irreversible [3, 5, 6]. Evaluation of visual acuity in encephalopathic patients is challenging: the few CM cohorts (HIV and non-HIV) that systematically examined visual acuity report a prevalence of 33%–46% for any visual impairment ($<6/6$ Snellen chart), with profound visual loss ($<6/60$) occurring in 13% of patients [5–7].

Proposed mechanisms of visual loss include direct optic nerve infiltration by cryptococci (demonstrated on autopsy as well as tissue biopsy), inflammatory arachnoiditis, or optic nerve compression through raised ICP or a more localized optic nerve compartment syndrome [5], with both fungal burden and raised ICP implicated in its pathophysiology [3, 8]. Prior, small retrospective cohorts (<100 patients) suggested that high fungal burden (cerebrospinal fluid [CSF] cryptococcal antigen titer >1024) or raised ICP (CSF opening pressure [OP] >30 cmH₂O) are associated with visual loss in CM, but they have been too small to undertake multivariable analyses [3, 6]. In this study, we report on the prevalence, risk factors, and reversibility of visual loss in a large prospective CM patient multicountry cohort in sub-Saharan Africa [9].

METHODS

Anonymized data from the Advancing Cryptococcal Meningitis Treatment in Africa ([ACTA] ISCRTN 45035509) trial formed the dataset for this preplanned substudy [9]. Between 2013 and 2016, 678 adults with HIV CM were randomized to receive oral fluconazole plus flucytosine or amphotericin B-based therapy for 1 or 2 weeks. Patients had protocol-specified lumbar punctures (LPs) on day 1, 7, and 14 with OP measurements and therapeutic CSF drainage according to guidelines [10].

Visual acuity (VA) was measured at baseline (≤ 3 days from enrollment) and at 4 weeks using the standardized logMAR chart in surviving patients whose conscious level permitted assessment. The score, ranging from 0 (able to read all letters on the smallest line) to 1.375 (unable to read any letters), was recorded for each eye. Those unable to read any letters were assessed for finger counting, hand movement, and light perception. Those without light perception were considered blind. Patients were classified into 6 categories: (1) near-normal vision

Received 6 November 2020; editorial decision 29 January 2021; accepted 3 February 2021.

Correspondence: Tihana Bicanic, MBChB, MD (Res), Institute of Infection and Immunity, St George's University of London, Cranmer Terrace, London SW17 0RE, United Kingdom (tbicanic@sgul.ac.uk).

Open Forum Infectious Diseases® 2021

© The Author(s) 2021. Published by Oxford University Press on behalf of Infectious Diseases Society of America. This is an Open Access article distributed under the terms of the Creative Commons Attribution License (<http://creativecommons.org/licenses/by/4.0/>), which permits unrestricted reuse, distribution, and reproduction in any medium, provided the original work is properly cited. DOI: 10.1093/ofid/ofab066

(score <0.5), (2) moderate visual loss (score ≥ 0.5 but <1.0), (3) finger counting (score ≥ 1.0 and able to count fingers), (4) hand motion perception, (5) light perception, or (6) no light perception. When VA varied between the left and right eye (9.3%, 44 of 472), data for the worst eye were analyzed. Patients did not routinely undergo computed tomography brain or fundoscopy to assess for papilloedema or other ocular pathology.

Data were analyzed using Stata v15 (StataCorp, College Station, Texas, United States), using Kruskal-Wallis tests for continuous variables, chi-squared tests for categorical variables and quantile regression to test for trend across the 6 visual acuity categories. Based on proposed pathophysiological mechanisms, univariable and multivariable logistic regression was used to investigate the association between baseline visual loss and CSF white cell count (WCC), OP, and fungal burden, adjusted a priori for age, Sex, CD4 count, and antiretroviral therapy status (naive or exposed) were not associated with visual loss, and no other measured variables were hypothesized to confound the relationship. For analysis of the association among VA, CSF, OP, and fungal burden, VA was dichotomized into near-normal/moderate vision (categories 1 and 2) and severe visual loss (categories 3–6), similar to definitions in [4].

To assess impact of antifungal therapy and therapeutic LPs on reversibility of visual impairment, rate of clearance of infection, number of LPs performed, total CSF volume removed, and change in OP over 2 weeks' treatment was compared (1) between those with repeat measurements at 4 weeks in whom acuity deteriorated and those who improved and (2) in those that remained severe versus improved from severe.

Patient Consent Statement

Written informed consent was obtained from all participants in ACTA. Ethical approval was granted by the London School of Hygiene and Tropical Medicine Research Ethics Committee

and by national research ethics committees and regulatory bodies in Malawi, Zambia, Cameroon, and Tanzania.

RESULTS

Baseline Data

Of 678 ACTA participants, VA was measured in 472 (69.6%) at baseline. Seventy-five patients (15.9%) had severe visual loss with 20 (4%) classed as blind. One fifth (15 of 75) of those with severe visual loss also reported hearing loss.

Overall, 206 (47.1%) patients had raised baseline ICP (OP ≥ 25 cmH₂O) and median fungal burden was 4.9 log₁₀ colonies/mL (interquartile range, 3.7–5.8) (Supplementary Table 1). *Cryptococcus neoformans* was the predominant species causing CM in this African cohort (337 of 382 sequenced isolates). Due to difficulties in measuring VA in unconscious patients, the VA cohort had less abnormal mental status (Glasgow Coma Scale <15) (12.5% vs 50.5%, $P < .001$) and lower median OP (19 vs 25 cmH₂O, $P < .001$), but no significant differences in median fungal burden (4.9 vs 5.1 log₁₀ colonies/mL, $P = .74$), compared with the entire trial cohort.

Association Among Severe Baseline Visual Loss, Opening Pressure, and Fungal Burden

Across 6 categories from near-normal to blind, decreasing VA was associated with both increased OP and higher fungal burden at baseline ($P = .02$ and $P < .008$, respectively) (Figure 1a and b). High OP and fungal burdens were also associated, with 55 (25.6%) patients with fungal burden above the median (≥ 4.9 log₁₀ colonies/mL) also experiencing high OP (>40 cmH₂O), compared with 33 (15.4%) with lower fungal burden ($P = .009$).

In multivariable analyses, age, baseline CSF pressure (<25 cm vs ≥ 40 cmH₂O [adjusted odds ratio {aOR}, 2.56; 95% confidence interval {CI}, 1.36–4.83; $P = .02$]), and fungal burden

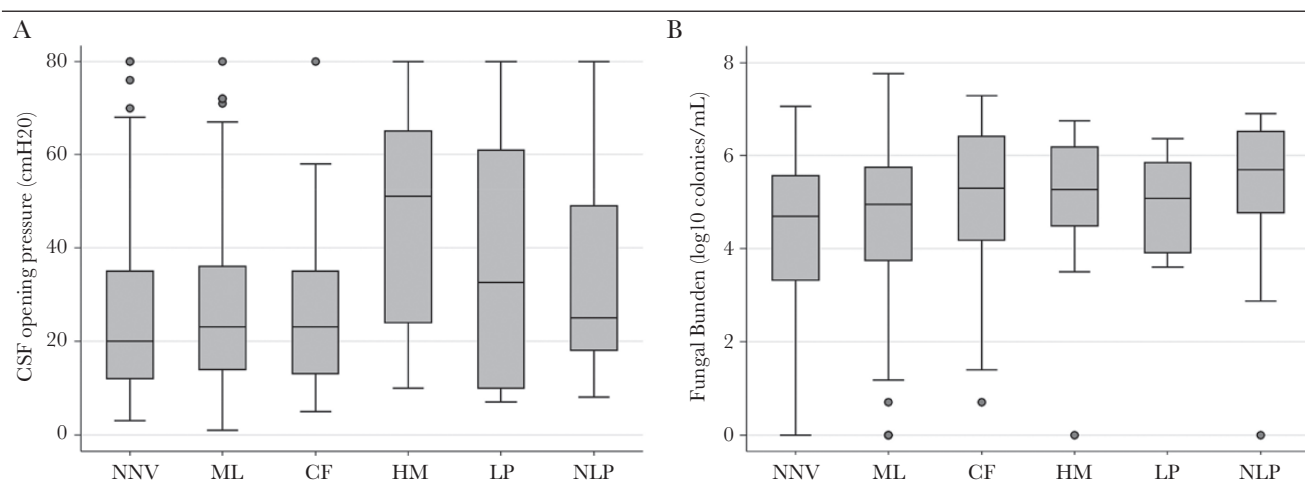

Figure 1. (a) Box plot (median, interquartile range, range) of baseline cerebrospinal fluid (CSF) opening pressure by visual acuity group at presentation. (b) Box plot of baseline fungal burden by visual acuity group at presentation. CF, count fingers; HM, hand motion; LP, light perception; ML, moderate loss; NN, near normal; NNV, near-normal vision; NV, no vision (blind); PL, perceives light.

Table 1. Univariable and Multivariable Analysis for the Association Between Age, Baseline CSF Opening Pressure, Baseline CSF Fungal Burden, and CSF White Cell Count and Severe Visual Loss at Presentation

	Visual Acuity at CM Presentation, no. (%)					
Variable (Baseline)	Normal or Moderate Loss	Severe Loss	Unadjusted OR (95% CI)	PValue	Adjusted OR (95% CI)	PValue*
Age						
<50 year	356 (89.7)	41 (10.3)	1		1	
≥50 years	61 (81.3)	14 (18.7)	1.99 (1.03–3.87)	.04	2.47 (1.22–5.05)	.04
CSF Opening Pressure (cmH ₂ O)						
<25	200 (86.6.0)	31 (13.4)	1		1	
25–39	98 (85.2)	17 (14.8)	1.12 (0.59–2.12)		1.28 (0.66–2.47)	
≥40	66 (72.5)	25 (27.5)	2.44 (1.35–4.43)	.003	2.56 (1.36–4.83)	.02
Fungal Burden (log ₁₀ colonies/mL)						
<5.0	206 (88.4)	27 (11.6)	1		1	
5.0–5.9	113 (84.3)	21 (15.7)	1.42 (0.77–2.62)		1.31 (0.69–2.47)	
>6.0	62 (70.5)	26 (29.5)	3.20 (1.74–5.88)	.001	3.01 (1.58–5.70)	.003
White Cell Count (×10 ⁹ /L)						
<10	249 (82.2)	54 (17.8)	1		1	
≥10	126 (86.3)	20 (13.7)	0.73 (0.42–1.28)	.27	0.70 (0.39–1.25)	.22

Abbreviations: CI, confidence interval; CM, cryptococcal meningitis; CSF, cerebrospinal fluid; OR, odds ratio.

*Adjusted for each variable in the table.

([<5 vs >6.0 log₁₀ colonies/mL] aOR, 3.01; 95% CI, 1.58–5.7; $P = .003$) were independently associated with severe visual loss (Table 1). There was no association between baseline central nervous system inflammation (CSF WCC >10 × 10⁹/L) and visual loss on either univariable or multivariable analyses.

Changes in Visual Acuity Over Time

Paired VA data were available for 336 of 472 (71.2%) patients at baseline and week 4. Of these, 171 (50.9%) had normal vision, 128 (38.1%) had moderate vision, and 37 (11.0%) had severe visual loss at baseline. Death before follow-up was the main reason for missing data at 4 weeks (98 of 136, 72.1%).

Visual acuity remained unchanged over time for 210 (62.5%) patients. No significant differences were observed in rate of clearance of infection, number of LPs performed, total volume of CSF removed, and change in OP over the first 2 weeks of treatment between the group remaining the same, those in whom VA deteriorated ($n = 51$, 15.2%), and those that improved ($n = 75$, 22.3%) ($P > .1$, all comparisons) (Supplementary Table 2).

Of 37 (11%) patients with severe visual loss at baseline, 12 (32.4%) improved to near-normal, 8 (21.6%) improved to moderate, and 17 (46.0%) remained severe. Again, there were no significant differences in the above parameters between patients remaining severely impaired and those improving (Supplementary Table 3), although numbers for comparison were low.

DISCUSSION

This prospective study within a large African trial is the first to demonstrate an independent association of both fungal

burden and raised ICP, in addition to age, with visual loss at presentation with HIV-CM. At presentation, 16% of patients had severe visual loss and 4% were blind: in those with repeat measurements at 4 weeks, after fungicidal treatment regimens and aggressive management of raised ICP, 54% of patients with severe baseline visual loss improved to near-normal or moderate vision, whereas 46% remained severely impaired.

In a case series comprising both HIV-infected and uninfected patients ($n = 49$), the authors proposed dichotomous mechanisms of visual loss, optic neuritis due to fungal infiltration accounting for early rapid visual loss, and optic nerve compression due to raised ICP accounting for a slower onset. Interventions aimed at reducing ICP were the only ones associated with any success [3]. In a study of immunocompetent adults with *Cryptococcus gattii* meningitis, in which ICP was not consistently measured or managed, 37% of 57 survivors remained blind, compared with 5% in our cohort [6]. The uniformity of our cohort, in terms of use of fungicidal regimens and pressure management, may not have permitted us to show a significant impact of rate of clearance or changes in pressure-related parameters on reversibility of visual loss.

In the most comprehensive mechanistic study of visual loss in HIV-CM [5] researchers observed frequent optic nerve conduction and visual field defects compatible with raised ICP and no evidence of optic neuritis on MRI. The authors present evidence for an optic nerve compartment syndrome, caused by cryptococcal plugging of channels between the intracranial and the peri-optic subarachnoid space, as an additional cause of optic nerve dysfunction in CM [8]. In practice, these mechanisms

may well overlap [8]: our prior work [2] and findings from this study suggest a relationship between fungal burden and raised pressure at the highest extremes of each. These 2 factors likely converge in an individual patient, possibly more susceptible due to neuroanatomical variation, rendering them either temporarily or—in the absence of intervention—permanently visually impaired.

CONCLUSIONS

Limitations of our cohort include the lack of visual assessment at baseline or reversibility at 4 weeks in the sickest of patients who subsequently die, possibly underestimating the prevalence of visual loss. We did not capture self-reported visual impairment predating CM onset, which may have impacted on baseline VA, nor were we able to exclude other conditions that can impair vision in this advanced HIV cohort (eg, cytomegalovirus retinitis). Nonetheless, our findings underscore the importance of interventions targeted at both fungal burden and raised ICP in mitigating visual loss, and they underline the need for continued efforts towards earlier diagnosis and treatment of CM, given that approximately half of those with severe impairment failed to improve despite fungicidal regimens and aggressive management of raised CSF pressure.

Supplementary Data

Supplementary materials are available at Open Forum Infectious Diseases online. Consisting of data provided by the authors to benefit the reader, the posted materials are not copyedited and are the sole responsibility of the authors, so questions or comments should be addressed to the corresponding author.

Acknowledgments

We thank the following: all of the patients and their families and the nursing and clinical teams at each trial site; Andrew Nunn, Halima Dawood, Andrew Kitua, and William Powderly for serving on the data and safety monitoring committee; and Graeme Meintjes, Calice Talom, Newton Kumwenda, and Maryline Bonnet for serving on the trial steering committee.

Author contributions. S. F. M. and T. B. conceived of and designed the study. B. R. performed the data analyses, together with S. F. M., with statistical input from D. W. and S. J. C. K., S. F. M., S. Le., R. H., N. K., J. E., C. K.,

D. C., E. T., S. La., A. K. C., J. J. v. O., Y. M., P. M., D. G. L., O. L., M. C. H., A. L., and T. S. H. led on and conducted the parent clinical trial, enrolling patients, performing visual acuity assessments, and collecting the clinical data. A. M. advised on visual acuity assessments. S. F. M. and T. B. interpreted the data and wrote the paper, with input from all authors.

Financial support. The Advancing Cryptococcal Meningitis Treatment for Africa trial was supported by grants from the Medical Research Council, United Kingdom (Grant Number 100504) and the French Agency for Research on AIDS and Viral Hepatitis (ANRS Grant number 12275).

Potential conflict of interests. T. B. has received speaking fees from Gilead Sciences and Pfizer and research funding from Gilead Sciences unrelated to the submitted work. T. S. H. reports nonfinancial support from Immuno-Mycologics during the conduct of the study, grants and personal fees from Gilead Sciences, personal fees from Viamet, and personal fees from Pfizer outside the submitted work. O. L. reports grants and personal fees from Gilead Sciences, personal fees from Merck, personal fees from Astellas, personal fees from Pfizer, and personal fees from Novartis outside the submitted work. All authors have submitted the ICMJE Form for Disclosure of Potential Conflicts of Interest. Conflicts that the editors consider relevant to the content of the manuscript have been disclosed.

References

1. Rajasingham R, Smith RM, Park BJ, et al. Global burden of disease of HIV-associated cryptococcal meningitis: an updated analysis. *Lancet Infect Dis* **2017**; 17:873–81.
2. Bicanic T, Brouwer AE, Meintjes G, et al. Relationship of cerebrospinal fluid pressure, fungal burden and outcome in patients with cryptococcal meningitis undergoing serial lumbar punctures. *AIDS* **2009**; 23:701–6.
3. Rex JH, Larsen RA, Dismukes WE, et al. Catastrophic visual loss due to *Cryptococcus neoformans* meningitis. *Medicine (Baltimore)* **1993**; 72:207–24.
4. Loyse A, Moodley A, Rich P, et al. Neurological, visual, and MRI brain scan findings in 87 South African patients with HIV-associated cryptococcal meningoencephalitis. *J Infect* **2015**; 70:668–75.
5. Moodley A, Rae W, Bhigjee A, et al. Early clinical and subclinical visual evoked potential and Humphrey's visual field defects in cryptococcal meningitis. *PLoS One* **2012**; 7:e52895.
6. Seaton RA, Verma N, Naraqi S, et al. Visual loss in immunocompetent patients with *Cryptococcus neoformans* var. *gattii* meningitis. *Trans R Soc Trop Med Hyg* **1997**; 91:44–9.
7. Jarvis JN, Bicanic T, Loyse A, et al. Determinants of mortality in a combined cohort of 501 patients with HIV-associated cryptococcal meningitis: implications for improving outcomes. *Clin Infect Dis* **2014**; 58:736–45.
8. Moodley A, Rae W, Bhigjee A. Visual loss in HIV-associated cryptococcal meningitis: a case series and review of the mechanisms involved. *South Afr J HIV Med* **2015**; 16:305.
9. Molloy SF, Kanyama C, Heyderman RS, et al.; ACTA Trial Study Team. Antifungal combinations for treatment of cryptococcal meningitis in Africa. *N Engl J Med* **2018**; 378:1004–17.
10. Perfect JR, Dismukes WE, Dromer F, et al. Clinical Practice Guidelines for the Management of Cryptococcal Disease: 2010 update by the Infectious Disease Society of America. *Clin Infect Dis* **2010**; 50:291–322.