

cancers

ISSN 2072-6694 www.mdpi.com/journal/cancers

Review

Current Therapeutic Strategies and Novel Approaches in Osteosarcoma

Kosei Ando ^{1,2,3,*}, Marie-Françoise Heymann ^{1,2,3,4}, Verena Stresing ^{1,2,4}, Kanji Mori ⁵, Françoise Rédini ^{1,2,3,4} and Dominique Heymann ^{1,2,3,4}

- ¹ INSERM, UMR 957, 1 Rue Gaston Veil, 44035 Nantes, France;
 E-Mails: mfheymann@chu-nantes.fr (M.-F.H.); verena.stresing@univ-nantes.fr (V.S.);
 francoise.redini@univ-nantes.fr (F.R.); dominique.heymann@univ-nantes.fr (D.H.)
- ² Physiopathologie de la Résorption Osseuse et Therapie des Tumeurs Osseuses Primitives, Université de Nantes, Nantes Atlantique Universités, 1 Rue Gaston Veil, 44035 Nantes, France;
- ³ Equipe Labellisee Ligue 2012, Nantes, 44035 France
- ⁴ Nantes University Hospital, Nantes 44035, France
- ⁵ Department of Orthopaedic Surgery, Shiga University of Medical Science, Tsukinowa-cho, Seta, Otsu, Shiga 520-2192, Japan; E-Mail: kanchi@belle.shiga-med.ac.jp
- * Author to whom correspondence should be addressed; E-Mail: andokercgv@gmail.com; Tel.: +33-(0)-240-412-895; Fax: +33-(0)-272-641-132.

Received: 22 March 2013; in revised form: 28 April 2013 / Accepted: 9 May 2013 / Published: 24 May 2013

Abstract: Osteosarcoma is the most frequent malignant primary bone tumor and a main cause of cancer-related death in children and adolescents. Although long-term survival in localized osteosarcoma has improved to about 60% during the 1960s and 1970s, long-term survival in both localized and metastatic osteosarcoma has stagnated in the past several decades. Thus, current conventional therapy consists of multi-agent chemotherapy, surgery and radiation, which is not fully adequate for osteosarcoma treatment. Innovative drugs and approaches are needed to further improve outcome in osteosarcoma patients. This review describes the current management of osteosarcoma as well as potential new therapies.

Keywords: osteosarcoma; chemotherapy; surgery; radiotherapy; multidisciplinary treatment; emerging drugs

1. Introduction

Osteosarcoma, the most common primary malignant bone tumor, usually arises in the metaphysis of long bones such as the distal femur, proximal tibia, and proximal humerus during the second decade of life. A second smaller peak occurs between 60 to 80 years [1,2]. Overall, osteosarcoma has a moderate incidence rate, with 10 to 26 per million new cases worldwide each year [3].

The 5-year survival in osteosarcoma in the first half of the 20th century was less than 20% [4]. These patients were mainly treated by limb amputation and most of them died of lung metastases [5]. Since then, long-term survival for patients with localized osteosarcoma has improved to approximately 60% due to the newly-introduced multi-agent chemotherapy together with gradually-improved surgical techniques in the 1970s (Figure 1), but has remained largely unchanged since then (Figure 1). By contrast, the long-term survival of patients with metastatic osteosarcoma still remains at 25–30% [6–8]. In fact, the main chemotherapeutic agents used for the treatment of the metastatic disease have not changed much over the course of the past 30 years [9]. The present review focuses on summarizing current strategies for osteosarcoma treatment and gives an overview of novel therapeutic developments in the field of bone sarcomas [10].

Figure 1. Five year overall survival of localized osteosarcoma (from Allison et al. [9]).

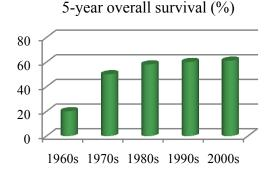

2. Current Therapies

Therapeutic approaches are generally based on various factors: tumor entity, tumor stage, age, gender, general condition, quality of life, life expectancy, *etc.* Today, there are three major therapeutic options for patients suffering from osteosarcoma: surgery, chemotherapy, and palliative radiotherapy. The standard treatment associates both neoadjuvant and adjuvant chemotherapies and surgical treatment. Radiotherapy is administered with a surgical resection in some cases.

2.1. Surgical Treatment

Currently, surgery remains an indispensable part of osteosarcoma treatment together with chemotherapy. Jaffe *et al.* reported that only 10% of patients with osteosarcoma were cured exclusively with chemotherapy and highlighted the significance of surgery in osteosarcoma treatment [11]. The aim of surgery must be a complete tumor removal with a wide margin of normal tissue in order to avoid local recurrence and improve overall survival. Today, the extent of surgical resection and its optimal margin is

determined according to Enneking's tumor staging (Table 1). The surgical treatment of osteosarcoma consists of several options such as amputation, limb-salvage with endoprosthetic or biological reconstruction, rotationplasty, *etc.* The choice of these options depends on tumor grade, location, and response to neoadjuvant chemotherapy [12]. However, in spite of the advanced surgical techniques in the modern era, the local recurrence rate in patients with non-metastatic osteosarcoma has been reported as high as 46% [13]. Thus, surgical procedures should be conducted together with conventional chemotherapy for both local tumor and micro-metastases control [14,15].

Taking into account the various factors including type, grade, and location of tumor, tumor response to chemotherapy, functional outcome and patients' preference, surgeons are required to determine the optimal surgical procedure for patients with osteosarcoma. The family of the patient should also positively participate in this decision making process [16].

Stage	Site	Grade	Metastasis
IA	Intracompartmental	Low	No
IB	Extracompartmental	Low	No
IIA	Intracompartmental	High	No
IIB	Extracompartmental	High	No
III	Any	Any	Regional or distant

Table 1. Enneking's surgical staging system of bone sarcoma [17].

2.1.1. Amputation

Amputation was the main and standard therapeutic option for patients with osteosarcoma before the 1970s, and the 5-year overall survival rate with amputation alone was 5–23% [18,19]. Today, amputation is not a first choice anymore owing to advances made in chemotherapy, surgical techniques, surgical devices, and diagnostic methods. In fact, approximately 90% of patients currently undergo wide resection with limb-sparing surgery [20,21]. There is no difference in survival rate between patients undergoing limb-salvage procedures and amputations, whereas there is a high trend of local recurrence with limb-salvage [16,21,22]. If the tumor cannot be removed with safe margins, amputation should be taken into account as another surgical option [23] (Table 2).

 Table 2. Enneking's criteria for surgical procedures [17].

Margin	Dissection -	Surgical option	
		Limb-salvage	Amputation
Intralesional	Within tumor, intracapsular	Intracapsular, piece meal	Intracapsular
Marginal	Within reactive zone, extracapsular	Marginal en bloc	Marginal
Wide	Beyond reactive zone; Intracompartmental through normal tissue	Wide en bloc	Wide through-bone
Radical	Extracompartmental, normal tissue	Radical en bloc	Radical extra-articular

Several complications are caused by amputation: wound necrosis, infection, overgrowth of bone in children, neuroma, stump pain, and phantom limb pain [16,24]. In particular phantom limb pain, the sensation that the amputated extremity is still present with burning and cramping pain, which is specific to amputations, has been reported [24]. This symptom can be induced by multiple factors: pre-amputation pain, age, chemotherapy in bone tumors, *etc.* [25,26].

2.1.2. Limb-Salvage Surgery

Limb-salvage surgery is currently the gold standard in osteosarcoma treatment. The aim of limb-salvage surgery is to maximally preserve a limb with a satisfactory function and to avoid the psychological and cosmetic problems caused by amputations [27]. Recent advances in chemotherapy, surgery and diagnosis have enabled a major shift from amputation to limb-salvage surgery in tumor resection [28–30]. Furthermore, there is no difference in disease-free survival between limb-salvage surgery and amputation in patients with high-grade osteosarcoma [21,23]. However, it is important to keep in mind that limb-salvage surgery carries a higher risk of local recurrence than amputation [21,23]. Thus, limb-reconstruction should be considered carefully. The tumor mass should be completely resected including the reactive zone [31]. At present, surgeons determine the resection margins, which are defined as intralesional, marginal, wide, and radical, according to the Enneking's criteria (Table 2) [32,33]. These margins are associated with the local recurrence risk together with the efficacy of chemotherapy [23,34]. In summary, limb-salvage surgery should be recommended under conditions that the safe surgical margins can be achieved and that this surgical treatment will be performed by experienced surgeons [13].

2.1.3. Limb Reconstruction

The options available for reconstruction after limb-salvage tumor resection include endoprosthetic replacement, allografts, autografts, and rotationplasty [20,30,35].

Endoprosthetic reconstruction, the most common option in limb-salvage surgeries, is an attractive alternative to other surgical options and plays a key role in keeping the patients' quality of life. This surgical technique can provide early mobilization, stability, and weight-bearing for patients [12,36], and has been reported to result in a better and more predictable outcome than allograft reconstruction [37].

On the other hand, the disadvantages of endoprosthesis surgery have to be considered, such as infection, loosening of prosthesis, joint stiffness, limb-shortening or lengthening and implant fracture. In particular, infection associated with endoprosthesis is a serious problem among these complications. Infections at the surgical site were observed in 11% of adult patients with bone tumors treated with endoprosthetic reconstruction [38], while the infection rate in children has been reported to be about 20% [39]. Once an infection has occurred, urgent treatment must be conducted with both intensive debridement and optimal antibiotic therapy during the acute phase. Furthermore, a two-stage revision surgery, with about 70% success rate, should be performed in the chronic phase. In some cases, an amputation will ultimately be necessary [40].

Autografts are commonly performed using vascularized fibula grafts to fill diaphyseal bone defects after wide tumor resection. The fibula is more suitable for the reconstruction of the upper limbs than that of the lower limbs; because the fibula alone does not have enough strength to sustain the body weight, leading to a high risk of fractures. Thus, in the case of lower limb reconstruction, the vascularized fibula is normally inserted into the allograft such as the tibia in order to reinforce its total bone grafting [41]. This combination grafting has shown excellent results in bone union and limb function [42]. Furthermore, tumor-bearing bones have been used successfully as another option for autografts [43,44]. First, the tumor-bearing bone is removed and sterilized by extracorporeal irradiation [43] or pasteurization [44]. Then, this sterilized bone is re-implanted back into place to replace the bone defect.

Allografts from a bone bank can be used for the reconstruction of bone defects after limb-salvage resection of malignant bone tumors with satisfactory long-term results [45,46]. Allograft reconstruction in children has several advantages such as biological integration and joint preservation compared with metal implants. However, its complications include infection [46], fracture [47], and nonunion of the host-allograft junction [48]. These complications normally occur within the first three years after surgery [49].

Rotationplasty was designed for the reconstruction of bone defects around the knee following above-knee amputation. Currently, this surgical technique is recognized as an option standing between amputation and limb-salvage surgery. Rotationplasty can be usually applied to tumors located in the femur or proximal tibia especially in patients with remaining growth potential. First, the distal femur with the tumor is removed; the distal part of lower leg and ankle are preserved. Second, the tibia and foot are rotated 180° and attached to the femoral stump. Consequently, the ankle is at the appropriate height of the contralateral knee [24], playing a role as a functional "knee" joint, so that the patients are comfortable with below knee artificial prosthesis [50]. The major disadvantage is the cosmetic problem, which can be unacceptable especially to adolescents and females [51]. Informed consent based on sufficient discussion with the patient and the patients' family should be required.

2.1.4. Local Recurrence after Surgery

Although there is no difference in disease-free survival between limb-salvage surgery and amputation in patients with high-grade osteosarcoma, limb-salvage surgery increases the risk of local recurrence [21,23]. Local recurrence is directly correlated to the surgical margins and the degree of tumor necrosis following chemotherapy. Picci *et al.* reported that local recurrence rate in a limb-salvage or amputation surgery group was 7% or 2.4%, respectively, in patients with high-grade osteosarcoma [52]. Bacci *et al.* reported that local relapse occurred in 5% of surgically-treated patients with osteosarcoma who had an inadequate surgical margin [53]. In this study, amputation/disarticulation or 2nd limb-salvage surgery with chemotherapy was conducted in the local recurrence group.

2.1.5. Lung Metastasectomy

Patients with metastatic osteosarcoma at diagnosis, commonly located in the lung, have a poor prognosis. Several papers have demonstrated that the overall survival of patients with metastatic osteosarcoma ranges from 10–50% [7,54,55], depending on the localization and the number of metastatic foci [56,57]. Lung metastasectomy has been shown to increase or prolong survival in osteosarcoma patients with lung metastasis [58–60], and surgical resection plays an important role in the management of such patients. In fact, the 5-year survival of patients with complete lung metastasectomy was 12–23%, whereas that of patients without aggressive surgical resection was 2.6% [61,62]. Almost

all of those patients will die of their disease without aggressive resection. Therefore, complete lung metastasectomy should be performed to prolong survival of the patients whenever possible.

2.2. Chemotherapy

2.2.1. Standard Chemotherapy

Chemotherapy is the most common treatment for patients with osteosarcoma since the 1970s. Since chemotherapy or surgery alone is not effective enough for osteosarcoma treatment, a combination of them is usually applied [11]. The current standard regimens consist of neoadjuvant and adjuvant chemotherapy. Neoadjuvant chemotherapy, introduced in 1978 [14], can induce tumor necrosis in the primary tumor, facilitate surgical resection, and eradicate micrometastases [31].

Tumor necrosis is usually assessed as follows: Grade I (no necrosis), II (50% to 95%), III (more than 95% but less than 100%), and IV (100%) [14]. Patients with tumor necrosis of more than 90% are classified as good responders to chemotherapy, whereas those with less than 90% as poor responders. The degree of tumor necrosis following neoadjuvant chemotherapy, known to be a prognostic marker, is useful to verify the effectiveness of the chemotherapy treatment [27,63]. Moreover, the survival rate is usually estimated by the histologic response of the tumor to the neoadjuvant chemotherapy at the time of surgical resection [53,64]. Thus, drugs for adjuvant chemotherapy should be selected based on the degree of tumor necrosis induced by neoadjuvant chemotherapy. The current standard protocol for multi-agent chemotherapy (MAP) consists of doxorubicin, cisplatin and high-dose methotrexate (MTX) with leukovorin-rescue, ±ifosfamide [65] (Table 3), which provides approximately 70% overall survival for patients with primary osteosarcoma [66]. Indeed, doxorubicin and methotrexate have been applied as successful chemotherapy agents for patients with localized osteosarcoma [67-70]. Moreover, the addition of cisplatin and ifosfamide to doxorubicin and MTX has significantly improved the clinical results of osteosarcoma treatment [71,72]. A meta-analysis has demonstrated that multi-agent regimens including MAP \pm ifosfamide have significant better outcomes than 2-drug regimens, whereas there is no significant difference between MAP and MAP with ifosfamide [73]. By contrast, other agents such as vincristine, bleomycin, and dactinomycin were reported to be ineffective [74,75].

Agent	Mechanism of action		
Doxorubicin	Doxorubicin intercalates at point of local uncoiling of the DNA double helix		
	and inhibits the synthesis of DNA and RNA.		
Cisplatin	Cisplatin, binding to tumor DNA, inhibits the DNA synthesis via the DNA		
	crosslinks.		
Methotrexate	Methotrexate is a folate antimetabolite and inhibits the synthesis of purine and		
	thymidylic acid by binding dihydrofolate reductase.		
Ifosfamide	Ifosfamide causes crosslinking of DNA strands, which inhibits the synthesis of		
	DNA and protein.		

Table 3. Standard chemotherapeutic agents in osteosarcoma [31].

2.2.2. Novel Chemotherapies

Pemetrexed (PMX), a new-generation antifolate-drug that targets multiple enzymes in folate metabolism, has a wider range of action than MTX [76]. PMX is currently approved as first or second line treatment alone or in combination with cisplatin for malignant tumors [77–79]. However, even though PMX was less toxic, it did not induce apoptosis more effectively than MTX in OS cell lines *in vitro* [80]. In the same vein, a phase II study of PMX conducted in patients with high-grade, advanced, or refractory osteosarcoma to assess response rate and toxicity (NCT00523419) showed that PMX was well-tolerated but did not enhance anti-tumor activity [81,82].

In another approach, liposomal muramyl tripeptide phosphatidyl ethanolamine (L-MTP-PE) is the first new agent approved for the treatment of nonmetastatic osteosarcoma in the last 30 years. This agent is a potent stimulator of macrophages and monocytes, and induces the secretion of several cytokines including interleukin-1, -6, and tumor necrosis factor- α . A recent randomized trial demonstrated that L-MTP-PE with MAP and ifosfamide significantly improved the 6-year overall survival of patients with primary osteosarcoma from 70% to 78% [83]. Therefore, the combination of L-MTP-PE and MAP with ifosfamide is strongly expected to become a "routine" agent for the treatment of patients with osteosarcoma [84].

2.2.3. Metastatic Osteosarcoma

Patients with metastatic osteosarcoma at initial diagnosis still show a poor prognosis, basically related to the number and localization of the metastases. The treatment for metastatic osteosarcoma patients with a poor response to the standard chemotherapy remains an unsolved problem. The overall survival rate of these patients ranges from 10% to 50% [7,54,55], while that of patients with localized osteosarcoma is around 60% to 70% [27,85,86]. So far, studies with the multi-agent chemotherapy MAP \pm ifosfamide have shown to be effective for patients with osteosarcoma and have resulted in 2-year progression-free survival rates of 39% and 58% for patients with lung and bone metastatic osteosarcoma, respectively [56]; however, a long-term follow-up is needed. Under the present circumstances, there is no satisfactory alternative to vigorous multi-agent chemotherapy including new agents, primary tumor control, and complete metastasectomy for the treatment of metastatic osteosarcoma [87].

2.3. Radiotherapy

2.3.1. Photon and Proton/Carbon Ion Radiotherapy

Currently, conventional photon radiotherapy at a dose of 50–60 gray (Gy) plays only a minor role in the multi-disciplinary approach involving surgery and chemotherapy to maximize tumor control [88,89]. Since osteosarcoma is a relatively radio-resistant tumor, the use of radiotherapy is limited in the treatment of primary osteosarcoma and is usually not applied as a first-choice [90]. Thus, photon radiotherapy is commonly applied only in patients with unresectable or inaccessible osteosarcoma occurring in axial sites including the head, neck, spine, and pelvis as a palliative option [88,91]. Conventional radiotherapy in combination with surgery and chemotherapy has been reported to improve long-term survival in osteosarcoma of the spine or the pelvis [92,93]. Irradiation has been conducted to suppress tumor viability and decrease the local relapse as a neoadjuvant, adjuvant setting [94,95].

Recent reports have also demonstrated the efficacy of heavy ion radiotherapy for patients with osteosarcoma [96,97]. Heavy ion particles including carbon ions or protons offer a higher physical selectivity and biological effectiveness compared to photon radiotherapy [98]. Kamada *et al.* demonstrated 3-year local control and overall survival rates of 73% and 45%, respectively, in patients with bone and soft tissue sarcomas treated with carbon ion radiotherapy, including 15 patients with unresectable osteosarcoma of the pelvis (10 patients) or the spine (5 patients). The total dose ranged from 52.8 to 73.6 Gy [99]. Proton therapy was conducted in a total of 55 patients with unresectable or partially-resected osteosarcoma in a study carried out at Massachusetts General Hospital [96]. This study demonstrated that the local control (LC) rates at 3 and 5 years were 82 and 67%, respectively. The mean dose was 68.4 Gy. Moreover, the 5-year LC and overall survival rates for 78 patients with unresectable osteosarcoma of the trunk were 61% and 32%, respectively [97]. Thus, carbon ion/proton radiotherapy in combination with a standard therapy can offer better local control for patients with unresectable or partially-resected osteosarcoma.

On the other hand, extracorporeal irradiation (ECI), first described in 1968 [100], has been used in reimplantation of the tumor-bearing bone as an innovative technique [100–103]. This biological limb reconstruction normally consists of en bloc tumor resection, extracorporeal irradiation of the resected pathological bone, and reimplantation of the irradiated bone. The use of irradiated bone can provide the anatomical precision of the reimplanted bone segment, avoid immunological rejection, and reduce the risk of postoperative infection [100–103].

2.3.2. Prophylactic Irradiation for Lung Metastasis

Prophylactic irradiation for patients with lung metastatic osteosarcoma was reported as a postoperative treatment in the late 1970s [104–107]. Most of the previous studies reported no benefit with prophylactic pulmonary irradiation for the patients [104,105,108,109]; whereas only one study has demonstrated an overall survival of 66% in 41 patients with osteosarcoma treated with both chemotherapy and 20 Gy of prophylactic lung irradiation [110]. In addition, there are serious complications with prophylactic lung irradiation including downregulated respiratory function and opportunistic infections due to the decreased immunocompetence [110]. Taken together, prophylactic lung irradiation has not demonstrated a clear benefit to date.

2.3.3. Palliative Radiotherapy for Painful Bone Metastases

Radiation therapy can be used as an effective, palliative option for painful bone metastases. Samarium-153 ethylene diamine tetramethylene phosphonate (153Sm-EDTMP) is a bone-seeking radiopharmaceutical for palliation of bone metastases introduced in 1998 used at a standard palliative dose of 1 mCi/kg [111]. This therapeutic option has demonstrated palliative benefit for patients with bone metastatic osteosarcoma [112,113]. In the case of high-dose treatment with 153Sm-EDTMP (maximum 30 mCi/kg) autologous stem cell rescue is necessary to avoid myeloablation. Lower doses (1 mCi/kg) of 153Sm-EDTMP, combined with bisphosphonates, chemotherapy \pm radiation may provide better palliation of bone metastases in osteosarcoma [111]. In summary, 153Sm-EDTMP may be

considered as a palliative therapy in bone metastatic osteosarcoma, although further evaluations in controlled clinical trials are needed to elucidate its benefit [111,114].

3. Emerging Therapies and New Therapeutic Targets

New strategies and innovative therapeutic approaches are needed to further improve survival in patients with osteosarcoma. The understanding of the tumor microenvironment and identification of new potential targets will lead to a next-generation standard therapy for osteosarcoma treatment. At present, several new therapeutic agents targeting signal transduction pathways of the bone metabolism or the immune system, as well as novel drug delivery systems have been evaluated or are currently undergoing evaluation for efficiency and toxicity in clinical trials.

3.1. Immunomodulation

3.1.1. Interferons (IFNs)

Interferons (IFNs) are a group of cytokines with pleiotropic effects such as immunostimulation, antiangiogenic activity and direct antitumor effect [115], and their efficacy in osteosarcoma has been shown *in vitro* and *in vivo* [116–119]. However, little has been shown on the efficacy of IFNs in osteosarcoma in patients. A Scandinavian study showed a 10-year metastases-free survival rate of 43% in patients with high-grade osteosarcoma that had been treated with IFN- α for 3–5 years [120]. In addition, the 5-year disease-free survival was 63% in a pilot study of patients with non-metastatic osteosarcoma treated with IFN- α for 3–5 years [121]. On the other hand, there were no advantages between IFN- β and standard chemotherapy in a German study with localized osteosarcoma [122]. Currently, the efficacy of IFN- α in high-grade osteosarcoma is being investigated by the international collaboration EURAMOS-1 and these results remain to be published.

3.1.2. Granulocyte-Macrophage Colony-Stimulating Factor (GM-CSF)

Granulocyte-macrophage colony-stimulating factor (GM-CSF) is another immunomodulatory cytokine that has been tested in osteosarcoma. In a phase I study, aerosolized GM-CSF was shown to be feasible, safe, and effective in some patients with melanoma or Ewing sarcoma [123]. Furthermore, GM-CSF was well-tolerated in a phase II trial of patients with first isolated pulmonary recurrence of osteosarcoma. By contrast, GM-CSF had no immunostimulatory effects on the tumor relapse and lung metastases [124].

3.2. Intracellular Signal Pathway

3.2.1. Src

Src is a tyrosine kinase involved in osteoclast activity. Src activates tumor cell-motility and invasion [125]. Small molecule therapy with inhibition of the Src kinase pathway can induce anti-proliferative and pro-apoptotic activity in osteosarcoma cell lines and xenograft models [126,127]. Thus, Src may be a promising therapeutic target for the treatment of osteosarcoma. A tyrosine kinase inhibitor (dasatinib) has been shown to suppress the function of Src *in vitro*. However, dasatinib has

shown no effect on tumor growth and metastasis in osteosarcoma *in vivo* [128]. At present, the Src tyrosine kinase inhibitor AZD0530 (saracatinib), a Src inhibitor for c-Src and v-Abl, is being investigated in a phase II clinical trial in lung metastatic osteosarcoma with complete metastasectomy by the Sarcoma Alliance Research through the Collaboration Global Cooperative Network (SARC012, NCT00752206).

3.2.2. Mammalian Target of Rapamycin (mTOR)

The mammalian target of rapamycin (mTOR), a serine-threonine protein kinase, induces the progression from the G1 to the S phase of the cell cycle [129]. This protein kinase is involved in the regulation of protein synthesis and its signal pathway is considered an attractive therapeutic target for the treatment of tumors including osteosarcoma [130]. Indeed, inhibition of the mTOR pathway has been shown to be effective in a model of murine osteosarcoma [129,131]. Furthermore, rapamycin monotherapy has been shown to be effective on osteosarcoma and several other human tumor xenograft models *in vivo* [132]. The mTOR inhibitor ridaforolimus has been studied in a phase II trial of patients with advanced bone and soft tissue sarcomas. This study showed that single-agent ridaforolimus improved progression-free survival in advanced sarcomas including osteosarcoma [133]. Currently, there are several ongoing clinical trials using mTOR inhibitors in patients with osteosarcoma. The results from these studies may provide the useful insight concerning the potential therapeutic value of mTOR inhibitors in osteosarcoma treatment.

3.2.3. Hedgehog (Hh)

The Hedgehog (Hh) signaling pathway regulates multiple processes including cell proliferation and differentiation during embryonic and postnatal development [134]. There are three different Hh pathway ligands in mammals, Sonic Hh, Indian Hh, and Desert Hh, which bind to the transmembrane receptor patched (PTCH) to drive the Hh signaling pathway. PTCH normally inhibits Smoothened (SMO) activation in the inactive state [135]. Hh ligands binding to PTCH induce SMO activation and downstream signaling of the Hh pathway. Recently, aberrant activation of the Hh pathway has been reported in various cancers [136]. Several Hh inhibitors have shown potential as anti-cancer agents in *in vivo* experiments [137,138] and some clinical trials [139–141]. Inhibition of Hh signaling has also been shown to down-regulate cell proliferation in murine osteosarcoma cells [142]. Therefore, Hh inhibitors, which are effective in SMO inactivation, may be considered as novel therapeutic agents in osteosarcoma.

3.3. Tyrosine Kinase Receptors

3.3.1. Insulin-like Growth Factor Receptor (IGF-R)

The insulin-like growth factor receptor (IGF-R) is a membrane tyrosine kinase receptor. There are two subtypes of IGFR: IGF-1R and IGF-2R. IGF-R expression at the mRNA level has been detected in osteosarcoma cell lines: in particular, IGF-2R was overexpressed in all tested osteosarcoma cell lines [143,144]. Increase of IGF-1R expression is correlated with tumor metastases and overall survival in patients with osteosarcoma [145].

There are several human monoclonal antibodies (mAbs) against IGF-1R available, and some of them have been or are currently being investigated in phase I/II clinical trials including patients with osteosarcoma. In a phase I study with the monoclonal antibody RG1507, an IGF-1R antagonist, patients with osteosarcoma showed a positive response to treatment with the antibody [146]. Moreover, a phase II trial with RG1507 (NCT00615680) targeting IGF-R in osteosarcoma and other sarcomas is still ongoing [147]. The human mAb SCH 717454 (robatumumab) was not effective *in vitro* but significantly increased event-free survival *in vivo* in several models with solid tumors including osteosarcoma [148]. A phase II study with robatumumab is ongoing for patients with relapsed osteosarcoma or Ewing's sarcoma (NCT00617890). Cixutumumab is a human mAb targeting membrane-bound IGF-1R. This agent inhibits IGF-1 and its downstream signaling. A Phase I study (NCT00609141) of cixutumumab for young patients with relapsed/refractory osteosarcoma and other solid tumors aimed to determine the optimal dose, toxicity, and pharmacokinetics has been completed recently but has not been published yet. In addition, cixutumumab is administered to patients with relapsed or refractory solid tumors including osteosarcoma to determine its response rate and side effects such as toxicity in an ongoing phase II study (NCT00831844).

3.3.2. Human Epidermal Growth Factor Receptor 2 (HER-2)

Human epidermal growth factor receptor 2 (HER-2) was highly expressed in about 40% of osteosarcoma patient samples [149]. Increased expression of HER-2 was found to occur more frequently in patients who presented with metastases at the time of diagnosis and at relapse. Expression of HER-2 also correlated with worse tumor necrosis grade at the time of resection and with a worse event-free survival [149]. For patients with cytoplasmic HER-2 expression, no association of high HER-2 expression with the response to preoperative chemotherapy or prognosis has been found [150]. A phase II trial (NCT00023998) of trastuzumab, a mAb targeting HER-2, was initiated in patients with metastatic osteosarcoma from 2001 to 2010. Trastuzumab was administered together with conventional chemotherapy. This study demonstrated that there was no significant difference in event-free and overall survival between the HER-2-positive group treated with trastuzumab and the HER-2-negative group treated with cytotoxic chemotherapy alone [151].

3.3.3. Vascular Endothelial Growth Factor (VEGF)

Vascular endothelial growth factor (VEGF) expression has been reported to be involved in pulmonary metastasis development and decrease of both overall and event-free survival in patients with osteosarcoma. In addition, VEGF receptor (VEGFR) has been shown to be overexpressed in osteosarcoma cell lines [143]. In particular, VEGFR-3 has been shown to be inversely correlated with both overall and event-free survival [144]. A phase II trial of sorafenib, a VEGF inhibitor, has been conducted in patients with relapsed and unresectable high-grade osteosarcoma. The progression-free survival was 4 months, the overall response and disease control rates were 14% and 49%, respectively [152].

3.3.4. Platelet-Derived Growth Factor (PDGF)

Platelet-derived growth factor (PDGF) and its receptor (PDGFR) are known to activate cell proliferation and differentiation of both osteoblasts and osteoclasts [153]. In osteosarcoma, PDGF/PDGFR signaling is correlated with tumor growth and progression [154]. At present, there are two contradictory reports about the correlation between PDGF and tumor prognosis in osteosarcoma [155,156]. Imatinib mesylate (STI-571), a tyrosine kinase inhibitor, has been considered to be a possible target for a novel treatment of osteosarcoma [157]. However, imatinib has shown little efficacy on patients with refractory osteosarcoma in a phase II study (NCT00031915) [158].

3.4. Drug Delivery System

Modification in the delivery system of current chemotherapy agents may result in clinical benefits. Liposomal encapsulation of doxorubicin has been shown to be effective *in vitro* and *in vivo* [159,160]. Furthermore, the efficacy of SLIT cisplatin has been investigated, in particular in osteosarcoma patients [67]. The sustained release lipid inhalation targeting (SLIT) cisplatin can provide a prolonged therapeutic effect of cisplatin in the lung. A Phase I/II clinical trial with SLIT cisplatin (NCT00102531) was initiated in 2005 in patients with relapsed/progressive osteosarcoma metastatic to the lung. Early results show promising activity and suggest that SLIT cisplatin is well tolerated; however, final results remain to be published [161]. In addition, a phase II clinical trial (NCT01650090) using SLIT cisplatin in osteosarcoma patients with complete surgical resection following one or two prior pulmonary relapses was initiated in 2012. The results of these studies will provide new insights into the clinical benefits of this therapeutic approach.

3.5. Bone Metabolism

3.5.1. Bisphosphonates

Bisphosphonates, which inhibit osteoclast-mediated bone resorption, have been shown to suppress pulmonary metastasis and improve overall survival in an osteosarcoma model *in vivo* [162]. Several different types of bisphosphonates have been studied *in vitro* and in osteosarcoma models *in vivo* [163,164]. For example, Alendronate inhibits cell invasion and induces cell apoptosis in human osteosarcoma cell lines [165]. In turn, there are conflicting results about the efficacy of zoledronate, which is a third-generation bisphosphonate, in osteosarcoma models *in vivo*. Zoledronate downregulated tumor growth and lung metastasis in some models with osteosarcoma [166,167], whereas in others, it inhibited neither primary tumor growth nor did it reduce lung metastasis in spite of inhibiting osteolysis and tumor-induced bone formation [168,169].

Recently, two clinical trials with zoledronate for osteosarcoma treatment have been initiated. A phase I/II trial (NCT00742924) of zoledronate, together with conventional chemotherapy including ifosfamide and etoposide, has recently been completed in patients with newly-diagnosed metastatic osteosarcoma. The aim of this study was to determine the optimal dose of zoledronate to minimize side-effects. The results remain to be published. In addition, a phase II/III trial (NCT00691236) of zoledronate used as a

single agent or together with adjuvant chemotherapy in high-grade osteosarcoma is ongoing. The response to zoledronate and disease-free survival will be evaluated.

3.5.2. RANK/RANKL/OPG Axis

Osteosarcoma is strongly associated with a deregulated balance of the molecular triad receptor activator of nuclear factor- $\kappa\beta$ (RANK), its ligand (RANKL) and the decoy receptor osteoprotegerin (OPG), leading to pathological bone remodeling and metabolism [170,171]. In a recent study, functional RANK expression has been reported in several human osteosarcoma cell lines [172]. Furthermore, RANKL has been shown to be expressed in patients with osteosarcoma, and the 5-year event-free survival was poor (less than 20%) in patients with high RANKL expression [173]. Moreover, OPG indirectly induced both the prevention of tumor-induced osteolysis and the inhibition of tumor-associated development that improved overall survival rate *in* osteosarcoma *in vivo* [174]. In addition, inhibition of RANK in osteosarcoma cell lines has been demonstrated to reduce cell motility and invasion [175]. Thus, the RANK/RANKL/OPG axis possibly plays a role in the development of osteosarcoma, and may be a novel therapeutic target in RANK-positive osteosarcoma.

Denosumab, which inhibits bone resorption by osteoclasts, is a humanized monoclonal antibody to RANKL for the treatment of osteoporosis and bone metastasis [176,177]. There is currently no ongoing clinical trial with denosumab for the treatment of osteosarcoma. However, the efficacy of denosumab has been demonstrated in clinical trials of giant cell tumor of bone [178]. Indeed, a recent study showed that denosumab was able to reduce tumor size by more than 90% in all patients with RANK-positive giant cell tumors [179]. A phase II trial of denosumab (NCT00680992) is currently being conducted in patients with recurrent or unresectable giant cell tumor of bone. These results may become a trigger for the development of innovative treatments for patients suffering from osteosarcoma.

4. Future Perspectives

The prognosis of localized osteosarcoma has dramatically improved in the second half of the last century with the introduction of multi-modal treatments including vigorous surgery, multi-agent chemotherapy, and radiation therapy. However, survival rates have not improved after that. Furthermore, the prognosis of metastatic and recurrent osteosarcoma still remains poor. Thus, novel therapeutic agents are clearly required, and various clinical studies with new agents have been conducted recently or are ongoing. However, they have not been successful yet in further improving survival rates for patients with localized or metastatic osteosarcoma.

One reason for this is that new drugs are usually tested in patients with refractory osteosarcoma such as metastatic or recurrent disease or osteosarcoma resistant to standard treatment. Also, the number of patients with osteosarcoma is small due to its rarity. Consequently, clinical trials evaluating the potential of innovative therapies compared to conventional options take long time periods before significant results can be obtained. Therefore, large multicenter and international collaborations are required in order to facilitate the development of innovative drugs and therapeutic approaches. Another challenge is that osteosarcoma is a heterogeneous and chaotic tumor with a variety of genetic behaviors and clinical features, resulting in a prognosis variability between individuals [180]. Thus, the optimal therapeutic approach should be more precisely defined for each subgroup of osteosarcoma populations with a precise stratification of the patients. Further investigations are required to establish a novel standard treatment for patients with osteosarcoma.

Conflict of Interest

The authors declare no conflict of interest.

Acknowledgments

The first author received a postdoctoral fellowship from the Région des Pays de La Loire (France).

References

- 1. Meyers, P.A.; Gorlick, R. Osteosarcoma. Pediatr. Clin. North Am. 1997, 44, 973–989.
- 2. Dorfman, H.D.; Czerniak, B. Bone cancers. *Cancer* 1995, 75, 203–210.
- 3. Stiller, C.A. International patterns of cancer incidence in adolescents. *Cancer Treat. Rev.* 2007, *33*, 631–645.
- 4. Coventry, M.B.; Dahlin, D.C. Osteogenic sarcoma—A critical analysis of 430 cases. J. Bone Joint Surg. Am. 1957, 39, 741–757.
- Marcove, R.C.; Mike, V.; Hajek, J.V.; Levin, A.G.; Hutter, R.V. Osteogenic sarcoma under the age of twenty-one—A review of one hundred and forty-five operative cases. *J. Bone Joint Surg. Am.* 1970, *52*, 411–423.
- Bacci, G.; Ferrari, S.; Bertoni, F.; Ruggieri, P.; Picci, P.; Longhi, A.; Casadei, R.; Fabbri, N.; Forni, C.; Versari, M.; *et al.* Long-term outcome for patients with nonmetastatic osteosarcoma of the extremity treated at the istituto ortopedico rizzoli according to the istituto ortopedico rizzoli/osteosarcoma-2 protocol: An updated report. *J. Clin. Oncol.* 2000, *18*, 4016–4027.
- Kager, L.; Zoubek, A.; Potschger, U.; Kastner, U.; Flege, S.; Kempf-Bielack, B.; Branscheid, D.; Kotz, R.; Salzer-Kuntschik, M.; Winkelmann, W.; *et al.* Primary metastatic osteosarcoma: Presentation and outcome of patients treated on neoadjuvant cooperative osteosarcoma study group protocols. *J. Clin. Oncol.* 2003, *21*, 2011–2018.
- Bielack, S.; Kempf-Bielack, B.; Schwenzer, D.; Birkfellner, T.; Delling, G.; Ewerbeck, V.; Exner, G.U.; Fuchs, N.; Gobel, U.; Graf, N.; *et al.* Neoadjuvant therapy for localized osteosarcoma of extremities. Results from the cooperative osteosarcoma study group coss of 925 patients. *Klin. Padiatr.* 1999, *211*, 260–270.
- Allison, D.C.; Carney, S.C.; Ahlmann, E.R.; Hendifar, A.; Chawla, S.; Fedenko, A.; Angeles, C.; Menendez, L.R. A meta-analysis of osteosarcoma outcomes in the modern medical era. *Sarcoma* 2012, 2012, 704872.
- Heymann, D.; Rédini, F. Bone sarcomas: Pathogenesis and new therapeutic approaches. *IBMS BoneKEy* 2011, *8*, 402–414.
- 11. Jaffe, N.; Carrasco, H.; Raymond, K.; Ayala, A.; Eftekhari, F. Can cure in patients with osteosarcoma be achieved exclusively with chemotherapy and abrogation of surgery? *Cancer* **2002**, *95*, 2202–2210.

- 12. Marina, N.; Gebhardt, M.; Teot, L.; Gorlick, R. Biology and therapeutic advances for pediatric osteosarcoma. *Oncologist* **2004**, *9*, 422–441.
- Bacci, G.; Ferrari, S.; Mercuri, M.; Longhi, A.; Fabbri, N.; Galletti, S.; Forni, C.; Balladelli, A.; Serra, M.; Picci, P. Neoadjuvant chemotherapy for osteosarcoma of the extremities in patients aged 41–60 years: Outcome in 34 cases treated with adriamycin, cisplatinum and ifosfamide between 1984 and 1999. *Acta Orthop.* 2007, 78, 377–384.
- Rosen, G.; Caparros, B.; Huvos, A.G.; Kosloff, C.; Nirenberg, A.; Cacavio, A.; Marcove, R.C.; Lane, J.M.; Mehta, B.; Urban, C. Preoperative chemotherapy for osteogenic sarcoma: Selection of postoperative adjuvant chemotherapy based on the response of the primary tumor to preoperative chemotherapy. *Cancer* 1982, 49, 1221–1230.
- 15. Bruland, O.S.; Hoifodt, H.; Saeter, G.; Smeland, S.; Fodstad, O. Hematogenous micrometastases in osteosarcoma patients. *Clin. Cancer Res.* **2005**, *11*, 4666–4673.
- 16. Marulanda, G.A.; Henderson, E.R.; Johnson, D.A.; Letson, G.D.; Cheong, D. Orthopedic surgery options for the treatment of primary osteosarcoma. *Cancer Control* **2008**, *15*, 13–20.
- 17. Enneking, W.F.; Spanier, S.S.; Goodman, M.A. A system for the surgical staging of musculoskeletal sarcoma. *Clin. Orthop. Relat. Res.* **1980**, *153*, 106–120.
- Patel, S.J.; Lynch, J.W., Jr.; Johnson, T.; Carroll, R.R.; Schumacher, C.; Spanier, S.; Scarborough, M. Dose-intense ifosfamide/doxorubicin/cisplatin based chemotherapy for osteosarcoma in adults. *Am. J. Clin. Oncol.* 2002, 25, 489–495.
- 19. Friedman, M.A.; Carter, S.K. The therapy of osteogenic sarcoma: Current status and thoughts for the future. *J. Surg. Oncol.* **1972**, *4*, 482–510.
- 20. Grimer, R.J. Surgical options for children with osteosarcoma. Lancet Oncol. 2005, 6, 85–92.
- Simon, M.A.; Aschliman, M.A.; Thomas, N.; Mankin, H.J. Limb-salvage treatment versus amputation for osteosarcoma of the distal end of the femur. J. Bone Joint Surg. Am. 1986, 68, 1331–1337.
- 22. Rougraff, B.T.; Simon, M.A.; Kneisl, J.S.; Greenberg, D.B.; Mankin, H.J. Limb salvage compared with amputation for osteosarcoma of the distal end of the femur. A long-term oncological, functional, and quality-of-life study. *J. Bone Joint Surg. Am.* **1994**, *76*, 649–656.
- 23. Grimer, R.J.; Taminiau, A.M.; Cannon, S.R. Surgical outcomes in osteosarcoma. J. Bone Joint Surg. Br: 2002, 84, 395–400.
- Nagarajan, R.; Neglia, J.P.; Clohisy, D.R.; Robison, L.L. Limb salvage and amputation in survivors of pediatric lower-extremity bone tumors: What are the long-term implications? *J. Clin. Oncol.* 2002, *20*, 4493–4501.
- 25. Smith, J.; Thompson, J.M. Phantom limb pain and chemotherapy in pediatric amputees. *Mayo Clin. Proc.* **1995**, *70*, 357–364.
- 26. Krane, E.J.; Heller, L.B. The prevalence of phantom sensation and pain in pediatric amputees. *J. Pain Symptom Manage.* **1995**, *10*, 21–29.
- Bielack, S.S.; Kempf-Bielack, B.; Delling, G.; Exner, G.U.; Flege, S.; Helmke, K.; Kotz, R.; Salzer-Kuntschik, M.; Werner, M.; Winkelmann, W.; *et al.* Prognostic factors in high-grade osteosarcoma of the extremities or trunk: An analysis of 1,702 patients treated on neoadjuvant cooperative osteosarcoma study group protocols. *J. Clin. Oncol.* 2002, *20*, 776–790.

- 28. Arndt, C.A.; Rose, P.S.; Folpe, A.L.; Laack, N.N. Common musculoskeletal tumors of childhood and adolescence. *Mayo Clin. Proc.* **2012**, *87*, 475–487.
- Bielack, S.; Jurgens, H.; Jundt, G.; Kevric, M.; Kuhne, T.; Reichardt, P.; Zoubek, A.; Werner, M.; Winkelmann, W.; Kotz, R. Osteosarcoma: The coss experience. *Cancer Treat. Res.* 2009, 152, 289–308.
- Gosheger, G.; Gebert, C.; Ahrens, H.; Streitbuerger, A.; Winkelmann, W.; Hardes, J. Endoprosthetic reconstruction in 250 patients with sarcoma. *Clin. Orthop. Relat. Res.* 2006, 450, 164–171.
- Wittig, J.C.; Bickels, J.; Priebat, D.; Jelinek, J.; Kellar-Graney, K.; Shmookler, B.; Malawer, M.M. Osteosarcoma: A multidisciplinary approach to diagnosis and treatment. *Am. Fam. Physician* 2002, 65, 1123–1132.
- 32. Ferrari, S.; Smeland, S.; Mercuri, M.; Bertoni, F.; Longhi, A.; Ruggieri, P.; Alvegard, T.A.; Picci, P.; Capanna, R.; Bernini, G.; *et al.* Neoadjuvant chemotherapy with high-dose ifosfamide, high-dose methotrexate, cisplatin, and doxorubicin for patients with localized osteosarcoma of the extremity: A joint study by the italian and scandinavian sarcoma groups. *J. Clin. Oncol.* 2005, *23*, 8845–8852.
- Gherlinzoni, F.; Picci, P.; Bacci, G.; Campanacci, D. Limb sparing *versus* amputation in osteosarcoma. Correlation between local control, surgical margins and tumor necrosis: Istituto rizzoli experience. *Ann. Oncol.* 1992, *3*, 823–827.
- 34. Ceelen, W.P.; Morris, S.; Paraskeva, P.; Pattyn, P. Surgical trauma, minimal residual disease and locoregional cancer recurrence. *Cancer Treat. Res.* **2007**, *134*, 51–69.
- 35. Kotz, R.I.; Windhager, R.; Dominkus, M.; Robioneck, B.; Muller-Daniels, H. A self-extending paediatric leg implant. *Nature* **2000**, *406*, 143–144.
- 36. Maronna, U. The blauth total knee endoprosthesis. Eighteen years' experience in practice. *Int. Orthop.* **1993**, *17*, 17–19.
- Wunder, J.S.; Leitch, K.; Griffin, A.M.; Davis, A.M.; Bell, R.S. Comparison of two methods of reconstruction for primary malignant tumors at the knee: A sequential cohort study. *J. Surg. Oncol.* 2001, 77, 89–99.
- 38. Jeys, L.M.; Grimer, R.J.; Carter, S.R.; Tillman, R.M. Periprosthetic infection in patients treated for an orthopaedic oncological condition. *J. Bone Joint Surg. Am.* **2005**, *87*, 842–849.
- Gaur, A.H.; Liu, T.; Knapp, K.M.; Daw, N.C.; Rao, B.N.; Neel, M.D.; Rodriguez-Galindo, C.; Brand, D.; Adderson, E.E. Infections in children and young adults with bone malignancies undergoing limb-sparing surgery. *Cancer* 2005, *104*, 602–610.
- 40. Grimer, R.J.; Belthur, M.; Chandrasekar, C.; Carter, S.R.; Tillman, R.M. Two-stage revision for infected endoprostheses used in tumor surgery. *Clin. Orthop. Relat. Res.* **2002**, *395*, 193–203.
- 41. Ceruso, M.; Falcone, C.; Innocenti, M.; Delcroix, L.; Capanna, R.; Manfrini, M. Skeletal reconstruction with a free vascularized fibula graft associated to bone allograft after resection of malignant bone tumor of limbs. *Handchir. Mikrochir. Plast. Chir.* **2001**, *33*, 277–282.
- 42. Manfrini, M. The role of vascularized fibula in skeletal reconstruction. *Chir. Organi Mov.* 2003, 88, 137–142.

- Uyttendaele, D.; de Schryver, A.; Claessens, H.; Roels, H.; Berkvens, P.; Mondelaers, W. Limb conservation in primary bone tumours by resection, extracorporeal irradiation and re-implantation. *J. Bone Joint Surg. Br.* **1988**, *70*, 348–353.
- Morello, E.; Vasconi, E.; Martano, M.; Peirone, B.; Buracco, P. Pasteurized tumoral autograft and adjuvant chemotherapy for the treatment of canine distal radial osteosarcoma: 13 cases. *Vet. Surg.* 2003, *32*, 539–544.
- Mankin, H.J.; Gebhardt, M.C.; Jennings, L.C.; Springfield, D.S.; Tomford, W.W. Long-term results of allograft replacement in the management of bone tumors. *Clin. Orthop. Relat. Res.* 1996, 324, 86–97.
- Ortiz-Cruz, E.; Gebhardt, M.C.; Jennings, L.C.; Springfield, D.S.; Mankin, H.J. The results of transplantation of intercalary allografts after resection of tumors. A long-term follow-up study. *J. Bone Joint Surg. Am.* 1997, 79, 97–106.
- 47. Berrey, B.H., Jr.; Lord, C.F.; Gebhardt, M.C.; Mankin, H.J. Fractures of allografts. Frequency, treatment, and end-results. *J. Bone Joint Surg. Am.* **1990**, *72*, 825–833.
- 48. Hornicek, F.J.; Gebhardt, M.C.; Tomford, W.W.; Sorger, J.I.; Zavatta, M.; Menzner, J.P.; Mankin, H.J. Factors affecting nonunion of the allograft-host junction. *Clin. Orthop. Relat. Res.* **2001**, *1*, 87–98.
- 49. Mankin, H.J.; Springfield, D.S.; Gebhardt, M.C.; Tomford, W.W. Current status of allografting for bone tumors. *Orthopedics* **1992**, *15*, 1147–1154.
- 50. Kotz, R.; Salzer, M. Rotation-plasty for childhood osteosarcoma of the distal part of the femur. *J. Bone Joint Surg. Am.* **1982**, *64*, 959–969.
- Zeltzer, L.; Kellerman, J.; Ellenberg, L.; Dash, J.; Rigler, D. Psychologic effects of illness in adolescence. II. Impact of illness in adolescents—Crucial issues and coping styles. *J. Pediatr.* 1980, 97, 132–138.
- Picci, P.; Sangiorgi, L.; Bahamonde, L.; Aluigi, P.; Bibiloni, J.; Zavatta, M.; Mercuri, M.; Briccoli, A.; Campanacci, M. Risk factors for local recurrences after limb-salvage surgery for high-grade osteosarcoma of the extremities. *Ann. Oncol.* 1997, *8*, 899–903.
- 53. Bacci, G.; Longhi, A.; Fagioli, F.; Briccoli, A.; Versari, M.; Picci, P. Adjuvant and neoadjuvant chemotherapy for osteosarcoma of the extremities: 27 year experience at rizzoli institute, Italy. *Eur. J. Cancer* **2005**, *41*, 2836–2845.
- Meyers, P.A.; Heller, G.; Healey, J.H.; Huvos, A.; Applewhite, A.; Sun, M.; LaQuaglia, M. Osteogenic sarcoma with clinically detectable metastasis at initial presentation. J. Clin. Oncol. 1993, 11, 449–453.
- Harris, M.B.; Gieser, P.; Goorin, A.M.; Ayala, A.; Shochat, S.J.; Ferguson, W.S.; Holbrook, T.; Link, M.P. Treatment of metastatic osteosarcoma at diagnosis: A pediatric oncology group study. *J. Clin. Oncol.* 1998, *16*, 3641–3648.
- Goorin, A.M.; Harris, M.B.; Bernstein, M.; Ferguson, W.; Devidas, M.; Siegal, G.P.; Gebhardt, M.C.; Schwartz, C.L.; Link, M.; Grier, H.E. Phase II/III trial of etoposide and high-dose ifosfamide in newly diagnosed metastatic osteosarcoma: A pediatric oncology group trial. *J. Clin. Oncol.* 2002, 20, 426–433.

- 57. Ferguson, W.S.; Harris, M.B.; Goorin, A.M.; Gebhardt, M.C.; Link, M.P.; Shochat, S.J.; Siegal, G.P.; Devidas, M.; Grier, H.E. Presurgical window of carboplatin and surgery and multidrug chemotherapy for the treatment of newly diagnosed metastatic or unresectable osteosarcoma: Pediatric oncology group trial. *J. Pediatr. Hematol. Oncol.* 2001, *23*, 340–348.
- Bacci, G.; Mercuri, M.; Briccoli, A.; Ferrari, S.; Bertoni, F.; Donati, D.; Monti, C.; Zanoni, A.; Forni, C.; Manfrini, M. Osteogenic sarcoma of the extremity with detectable lung metastases at presentation. Results of treatment of 23 patients with chemotherapy followed by simultaneous resection of primary and metastatic lesions. *Cancer* 1997, *79*, 245–254.
- 59. Briccoli, A.; Rocca, M.; Salone, M.; Bacci, G.; Ferrari, S.; Balladelli, A.; Mercuri, M. Resection of recurrent pulmonary metastases in patients with osteosarcoma. *Cancer* **2005**, *104*, 1721–1725.
- 60. Marcove, R.C.; Lewis, M.M. Prolonged survival in osteogenic sarcoma with multiple pulmonary metastases. A case report and review of the literature. *J. Bone Joint Surg. Am.* **1973**, *55*, 1516–1520.
- 61. Harting, M.T.; Blakely, M.L. Management of osteosarcoma pulmonary metastases. *Semin. Pediatr. Surg.* **2006**, *15*, 25–29.
- 62. Ward, W.G.; Mikaelian, K.; Dorey, F.; Mirra, J.M.; Sassoon, A.; Holmes, E.C.; Eilber, F.R.; Eckardt, J.J. Pulmonary metastases of stage iib extremity osteosarcoma and subsequent pulmonary metastases. *J. Clin. Oncol.* **1994**, *12*, 1849–1858.
- 63. Glasser, D.B.; Lane, J.M.; Huvos, A.G.; Marcove, R.C.; Rosen, G. Survival, prognosis, and therapeutic response in osteogenic sarcoma. The memorial hospital experience. *Cancer* **1992**, *69*, 698–708.
- 64. Picci, P.; Bacci, G.; Campanacci, M.; Gasparini, M.; Pilotti, S.; Cerasoli, S.; Bertoni, F.; Guerra, A.; Capanna, R.; Albisinni, U.; *et al.* Histologic evaluation of necrosis in osteosarcoma induced by chemotherapy. Regional mapping of viable and nonviable tumor. *Cancer* **1985**, *56*, 1515–1521.
- 65. Bielack, S.; Carrle, D.; Casali, P. Osteosarcoma: Esmo clinical recommendations for diagnosis, treatment and follow-up. *Ann. Oncol.* **2009**, *20*, iv137–iv139.
- 66. Chou, A.J.; Gorlick, R. Chemotherapy resistance in osteosarcoma: Current challenges and future directions. *Expert Rev. Anticancer Ther.* **2006**, *6*, 1075–1085.
- Campanacci, M.; Bacci, G.; Bertoni, F.; Picci, P.; Minutillo, A.; Franceschi, C. The treatment of osteosarcoma of the extremities: Twenty year's experience at the istituto ortopedico rizzoli. *Cancer* 1981, 48, 1569–1581.
- 68. Enneking, W.F. Advances and treatment of primary bone tumors. J. Fla. Med. Assoc. 1979, 66, 28–30.
- Rosenburg, S.A.; Chabner, B.A.; Young, R.C.; Seipp, C.A.; Levine, A.S.; Costa, J.; Hanson, T.A.; Head, G.C.; Simon, R.M. Treatment of osteogenic sarcoma. I. Effect of adjuvant high-dose methotrexate after amputation. *Cancer Treat. Rep.* 1979, 63, 739–751.
- Rosen, G.; Murphy, M.L.; Huvos, A.G.; Gutierrez, M.; Marcove, R.C. Chemotherapy, en bloc resection, and prosthetic bone replacement in the treatment of osteogenic sarcoma. *Cancer* 1976, 37, 1–11.
- 71. De Kraker, J.; Voute, P.A. Experience with ifosfamide in paediatric tumours. *Cancer Chemother*. *Pharmacol.* **1989**, *24*, S28–S29.

- 72. Bacci, G.; Ferrari, S.; Longhi, A.; Picci, P.; Mercuri, M.; Alvegard, T.A.; Saeter, G.; Donati, D.; Manfrini, M.; Lari, S.; *et al.* High dose ifosfamide in combination with high dose methotrexate, adriamycin and cisplatin in the neoadjuvant treatment of extremity osteosarcoma: Preliminary results of an italian sarcoma group/scandinavian sarcoma group pilot study. *J. Chemother.* 2002, *14*, 198–206.
- Anninga, J.K.; Gelderblom, H.; Fiocco, M.; Kroep, J.R.; Taminiau, A.H.; Hogendoorn, P.C.; Egeler, R.M. Chemotherapeutic adjuvant treatment for osteosarcoma: Where do we stand? *Eur. J. Cancer* 2011, 47, 2431–2445.
- 74. Meyers, P.A.; Heller, G.; Healey, J.; Huvos, A.; Lane, J.; Marcove, R.; Applewhite, A.; Vlamis, V.; Rosen, G. Chemotherapy for nonmetastatic osteogenic sarcoma: The memorial sloan-kettering experience. *J. Clin. Oncol.* **1992**, *10*, 5–15.
- 75. Avella, M.; Bacci, G.; McDonald, D.J.; di Scioscio, M.; Picci, P.; Campanacci, M. Adjuvant chemotherapy with six drugs (adriamycin, methotrexate, cisplatinum, bleomycin, cyclophosphamide and dactinomycin) for non-metastatic high grade osteosarcoma of the extremities. Results of 32 patients and comparison to 127 patients concomitantly treated with the same drugs in a neoadjuvant form. *Chemioterapia* **1988**, *7*, 133–137.
- 76. Rollins, K.D.; Lindley, C. Pemetrexed: A multitargeted antifolate. Clin. Ther. 2005, 27, 1343–1382.
- Vogelzang, N.J.; Rusthoven, J.J.; Symanowski, J.; Denham, C.; Kaukel, E.; Ruffie, P.; Gatzemeier, U.; Boyer, M.; Emri, S.; Manegold, C. Phase III study of pemetrexed in combination with cisplatin *versus* cisplatin alone in patients with malignant pleural mesothelioma. *J. Clin. Oncol.* 2003, *21*, 2636–2644.
- Scagliotti, G.V.; Parikh, P.; von Pawel, J.; Biesma, B.; Vansteenkiste, J.; Manegold, C.; Serwatowski, P.; Gatzemeier, U.; Digumarti, R.; Zukin, M. Phase III study comparing cisplatin plus gemcitabine with cisplatin plus pemetrexed in chemotherapy-naive patients with advanced-stage non-small-cell lung cancer. J. Clin. Oncol. 2008, 26, 3543–3551.
- Ciuleanu, T.; Brodowicz, T.; Zielinski, C.; Kim, J.H.; Krzakowski, M.; Laack, E.; Wu, Y.-L.; Bover, I.; Begbie, S.; Tzekova, V. Maintenance pemetrexed plus best supportive care *versus* placebo plus best supportive care for non-small-cell lung cancer: A randomised, double-blind, phase 3 study. *Lancet* 2009, *374*, 1432–1440.
- 80. Bodmer, N.; Walters, D.; Fuchs, B. Pemetrexed, a multitargeted antifolate drug, demonstrates lower efficacy in comparison to methotrexate against osteosarcoma cell lines. *Pediatr. Blood Cancer* **2008**, *50*, 905–908.
- Duffaud, F.; Egerer, G.; Ferrari, S.; Rassam, H.; Boecker, U.; Bui-Nguyen, B. A phase II trial of second-line pemetrexed in adults with advanced/metastatic osteosarcoma. *Eur. J. Cancer* 2012, 48, 564–570.
- Warwick, A.B.; Malempati, S.; Krailo, M.; Melemed, A.; Gorlick, R.; Ames, M.M.; Safgren, S.L.; Adamson, P.C.; Blaney, S.M. Phase 2 trial of pemetrexed in children and adolescents with refractory solid tumors: A children's oncology group study. *Pediatr: Blood Cancer* 2012, 60, 237–241.

- Meyers, P.A.; Schwartz, C.L.; Krailo, M.D.; Healey, J.H.; Bernstein, M.L.; Betcher, D.; Ferguson, W.S.; Gebhardt, M.C.; Goorin, A.M.; Harris, M.; *et al.* Osteosarcoma: The addition of muramyl tripeptide to chemotherapy improves overall survival—A report from the children's oncology group. *J. Clin. Oncol.* 2008, *26*, 633–638.
- 84. Ando, K.; Mori, K.; Corradini, N.; Redini, F.; Heymann, D. Mifamurtide for the treatment of nonmetastatic osteosarcoma. *Expert Opin. Pharmacother.* **2011**, *12*, 285–292.
- Hudson, M.; Jaffe, M.R.; Jaffe, N.; Ayala, A.; Raymond, A.K.; Carrasco, H.; Wallace, S.; Murray, J.; Robertson, R. Pediatric osteosarcoma: Therapeutic strategies, results, and prognostic factors derived from a 10-year experience. *J. Clin. Oncol.* **1990**, *8*, 1988–1997.
- Rosen, G.; Holmes, E.C.; Forscher, C.A.; Lowenbraun, S.; Eckardt, J.J.; Eilber, F.R. The role of thoracic surgery in the management of metastatic osteogenic sarcoma. *Chest Surg. Clin. N. Am.* 1994, *4*, 75–83.
- Mori, K.; Ando, K.; Heymann, D. Liposomal muramyl tripeptide phosphatidyl ethanolamine: A safe and effective agent against osteosarcoma pulmonary metastases. *Expert Rev. Anticancer Ther.* 2008, *8*, 151–159.
- Machak, G.N.; Tkachev, S.I.; Solovyev, Y.N.; Sinyukov, P.A.; Ivanov, S.M.; Kochergina, N.V.; Ryjkov, A.D.; Tepliakov, V.V.; Bokhian, B.Y.; Glebovskaya, V.V. Neoadjuvant chemotherapy and local radiotherapy for high-grade osteosarcoma of the extremities. *Mayo Clin. Proc.* 2003, 78, 147–155.
- Delaney, G.; Jacob, S.; Featherstone, C.; Barton, M. The role of radiotherapy in cancer treatment: Estimating optimal utilization from a review of evidence-based clinical guidelines. *Cancer* 2005, 104, 1129–1137.
- 90. Schwarz, R.; Bruland, O.; Cassoni, A.; Schomberg, P.; Bielack, S. The role of radiotherapy in oseosarcoma. *Cancer Treat. Res.* **2009**, *152*, 147–164.
- DeLaney, T.F.; Park, L.; Goldberg, S.I.; Hug, E.B.; Liebsch, N.J.; Munzenrider, J.E.; Suit, H.D. Radiotherapy for local control of osteosarcoma. *Int. J. Radiat. Oncol. Biol. Phys.* 2005, 61, 492–498.
- Ozaki, T.; Flege, S.; Kevric, M.; Lindner, N.; Maas, R.; Delling, G.; Schwarz, R.; von Hochstetter, A.R.; Salzer-Kuntschik, M.; Berdel, W.E.; *et al.* Osteosarcoma of the pelvis: Experience of the cooperative osteosarcoma study group. *J. Clin. Oncol.* 2003, *21*, 334–341.
- Ozaki, T.; Flege, S.; Liljenqvist, U.; Hillmann, A.; Delling, G.; Salzer-Kuntschik, M.; Jurgens, H.; Kotz, R.; Winkelmann, W.; Bielack, S.S. Osteosarcoma of the spine: Experience of the cooperative osteosarcoma study group. *Cancer* 2002, *94*, 1069–1077.
- 94. Lee, E.S. Treatment of bone sarcoma. Proc. R. Soc. Med. 1971, 64, 1179–1180.
- 95. Phillips, T.L.; Sheline, G.E. Radiatio herapy of malignant bone tumors. *Radiology* **1969**, *92*, 1537–1545.
- Ciernik, I.F.; Niemierko, A.; Harmon, D.C.; Kobayashi, W.; Chen, Y.L.; Yock, T.I.; Ebb, D.H.; Choy, E.; Raskin, K.A.; Liebsch, N. Proton-based radiotherapy for unresectable or incompletely resected osteosarcoma. *Cancer* 2011, *117*, 4522–4530.
- 97. Matsunobu, A.; Imai, R.; Kamada, T.; Imaizumi, T.; Tsuji, H.; Tsujii, H.; Shioyama, Y.; Honda, H.; Tatezaki, S.I. Impact of carbon ion radiotherapy for unresectable osteosarcoma of the trunk. *Cancer* **2012**, *118*, 4555–4563.

- 98. Blakely, E.A.; Kronenberg, A. Heavy-ion radiobiology: New approaches to delineate mechanisms underlying enhanced biological effectiveness. *Radiat. Res.* **1998**, *150*, 126–145.
- Kamada, T.; Tsujii, H.; Tsuji, H.; Yanagi, T.; Mizoe, J.-E.; Miyamoto, T.; Kato, H.; Yamada, S.; Morita, S.; Yoshikawa, K. Efficacy and safety of carbon ion radiotherapy in bone and soft tissue sarcomas. J. Clin. Oncol. 2002, 20, 4466–4471.
- 100. Spira, E.; Lubin, E. Extracorporeal irradiation of bone tumors. A preliminary report. *Isr. J. Med. Sci.* **1968**, *4*, 1015–1019.
- 101. Araki, N.; Myoui, A.; Kuratsu, S.; Hashimoto, N.; Inoue, T.; Kudawara, I.; Ueda, T.; Yoshikawa, H.; Masaki, N.; Uchida, A. Intraoperative extracorporeal autogenous irradiated bone grafts in tumor surgery. *Clin. Orthop. Relat. Res.* **1999**, *368*, 196–206.
- 102. Hong, A.; Stevens, G.; Stalley, P.; Pendlebury, S.; Ahern, V.; Ralston, A.; Estoesta, E.; Barrett, I. Extracorporeal irradiation for malignant bone tumors. *Int. J. Radiat. Oncol. Biol. Phys.* 2001, 50, 441–447.
- 103. Yamamoto, T.; Akisue, T.; Marui, T.; Nagira, K.; Kurosaka, M. Osteosarcoma of the distal radius treated by intraoperative extracorporeal irradiation. *J. Hand Surg. Am.* **2002**, *27*, 160–164.
- 104. Weichselbaum, R.R.; Cassady, J.R.; Jaffe, N.; Filler, R.M. Preliminary results of aggressive multimodality therapy for metastatic osteosarcoma. *Cancer* **1977**, *40*, 78–83.
- 105. Giritsky, A.S.; Etcubanas, E.; Mark, J.B. Pulmonary resection in children with metastatic osteogenic sarcoma: Improved survival with surgery, chemotherapy, and irradiation. J. Thorac. Cardiovasc. Surg. 1978, 75, 354–362.
- 106. Rab, G.T.; Ivins, J.C.; Childs, D.S., Jr.; Cupps, R.E.; Pritchard, D.J. Elective whole lung irradiation in the treatment of osteogenic sarcoma. *Cancer* **1976**, *38*, 939–942.
- 107. Breur, K.; Cohen, P.; Schweisguth, O.; Hart, A.M. Irradiation of the lungs as an adjuvant therapy in the treatment of osteosarcoma of the limbs. An EORTC randomized study. *Eur. J. Cancer* 1978, 14, 461–471.
- 108. Gilchrist, G.S.; Pritchard, D.J.; Dahlin, D.C.; Ivins, J.C.; Taylor, W.F.; Edmonson, J.H. Management of osteogenic sarcoma: A perspective based on the mayo clinic experience. *Natl. Cancer Inst. Monogr.* **1981**, *56*, 193–199.
- Whelan, J.S.; Burcombe, R.J.; Janinis, J.; Baldelli, A.M.; Cassoni, A.M. A systematic review of the role of pulmonary irradiation in the management of primary bone tumours. *Ann. Oncol.* 2002, *13*, 23–30.
- 110. French Bone Tumor Study Group. Age and dose of chemotherapy as major prognostic factors in a trial of adjuvant therapy of osteosarcoma combining two alternating drug combinations and early prophylactic lung irradiation. *Cancer* **1988**, *61*, 1304–1311.
- 111. Anderson, P.M.; Wiseman, G.A.; Dispenzieri, A.; Arndt, C.A.; Hartmann, L.C.; Smithson, W.A.; Mullan, B.P.; Bruland, O.S. High-dose samarium-153 ethylene diamine tetramethylene phosphonate: Low toxicity of skeletal irradiation in patients with osteosarcoma and bone metastases. *J. Clin. Oncol.* 2002, *20*, 189–196.
- 112. Bruland, O.S.; Skretting, A.; Solheim, O.P.; Aas, M. Targeted radiotherapy of osteosarcoma using 153 sm-edtmp. A new promising approach. *Acta Oncol.* **1996**, *35*, 381–384.
- 113. Anderson, P.; Nunez, R. Samarium lexidronam (153sm-edtmp): Skeletal radiation for osteoblastic bone metastases and osteosarcoma. *Expert Rev. Anticancer Ther.* **2007**, *7*, 1517–1527.

- 114. Franzius, C.; Bielack, S.; Flege, S.; Eckardt, J.; Sciuk, J.; Jurgens, H.; Schober, O. High.-activity samarium-153-edtmp therapy followed by autologous peripheral blood stem cell support in unresectable osteosarcoma. *Nuklearmedizin* **2001**, *40*, 215–220.
- 115. Whelan, J.; Patterson, D.; Perisoglou, M.; Bielack, S.; Marina, N.; Smeland, S.; Bernstein, M. The role of interferons in the treatment of osteosarcoma. *Pediatr. Blood Cancer* 2010, 54, 350–354.
- Einhorn, S.; Strander, H. Is interferon tissue specific?—Effect of human leukocyte and fibroblast interferons on the growth of lymphoblastoid and osteosarcoma cell lines. *J. Gen. Virol.* 1977, *35*, 573–577.
- 117. Strander, H.; Einhorn, S. Effect of human leukocyte interferon on the growth of human osteosarcoma cells in tissue culture. *Int. J. Cancer* **1977**, *19*, 468–473.
- 118. Brosjo, O.; Bauer, H.C.; Brostrom, L.A.; Nilsson, O.S.; Reinholt, F.P.; Tribukait, B. Growth inhibition of human osteosarcomas in nude mice by human interferon-alpha: Significance of dose and tumor differentiation. *Cancer Res.* **1987**, *47*, 258–262.
- 119. Mori, K.; Rédini, F.; Gouin, F.; Cherrier, B.; Heymann, D. Osteosarcoma: Current status of immunotherapy and future trends (review). *Oncol. Rep.* **2006**, *15*, 693–700.
- Muller, C.R.; Smeland, S.; Bauer, H.C.; Saeter, G.; Strander, H. Interferon-alpha as the only adjuvant treatment in high-grade osteosarcoma: Long term results of the karolinska hospital series. *Acta Oncol.* 2005, 44, 475–480.
- 121. Strander, H.; Bauer, H.C.; Brosjo, O.; Fernberg, J.O.; Kreicbergs, A.; Nilsonne, U.; Silfversward, C.; Signomklao, T.; Soderlund, V. Long-term adjuvant interferon treatment of human osteosarcoma. A pilot study. *Acta Oncol.* **1995**, *34*, 877–880.
- 122. Winkler, K.; Beron, G.; Kotz, R.; Salzer-Kuntschik, M.; Beck, J.; Beck, W.; Brandeis, W.; Ebell, W.; Erttmann, R.; Göbel, U. Neoadjuvant chemotherapy for osteogenic sarcoma: Results of a cooperative german/austrian study. *J. Clin. Oncol.* **1984**, *2*, 617–624.
- 123. Anderson, P.M.; Markovic, S.N.; Sloan, J.A.; Clawson, M.L.; Wylam, M.; Arndt, C.A.; Smithson, W.A.; Burch, P.; Gornet, M.; Rahman, E. Aerosol granulocyte macrophage-colony stimulating factor: A low toxicity, lung-specific biological therapy in patients with lung metastases. *Clin. Cancer Res.* **1999**, *5*, 2316–2323.
- 124. Arndt, C.A.; Koshkina, N.V.; Inwards, C.Y.; Hawkins, D.S.; Krailo, M.D.; Villaluna, D.; Anderson, P.M.; Goorin, A.M.; Blakely, M.L.; Bernstein, M.; *et al.* Inhaled granulocyte-macrophage colony stimulating factor for first pulmonary recurrence of osteosarcoma: Effects on disease-free survival and immunomodulation. A report from the children's oncology group. *Clin. Cancer Res.* **2010**, *16*, 4024–4030.
- 125. Yeatman, T.J. A renaissance for src. Nat. Rev. Cancer 2004, 4, 470-480.
- 126. Shor, A.C.; Keschman, E.A.; Lee, F.Y.; Muro-Cacho, C.; Letson, G.D.; Trent, J.C.; Pledger, W.J.; Jove, R. Dasatinib inhibits migration and invasion in diverse human sarcoma cell lines and induces apoptosis in bone sarcoma cells dependent on src kinase for survival. *Cancer Res.* 2007, 67, 2800–2808.

- 127. Manetti, F.; Santucci, A.; Locatelli, G.A.; Maga, G.; Spreafico, A.; Serchi, T.; Orlandini, M.; Bernardini, G.; Caradonna, N.P.; Spallarossa, A.; *et al.* Identification of a novel pyrazolo [3,4-d] pyrimidine able to inhibit cell proliferation of a human osteogenic sarcoma in vitro and in a xenograft model in mice. *J. Med. Chem.* 2007, *50*, 5579–5588.
- 128. Hingorani, P.; Zhang, W.; Gorlick, R.; Kolb, E.A. Inhibition of src phosphorylation alters metastatic potential of osteosarcoma in vitro but not *in vivo*. *Clin. Cancer Res.* 2009, 15, 3416–3422.
- Vilella-Bach, M.; Nuzzi, P.; Fang, Y.; Chen, J. The fkbp12-rapamycin-binding domain is required for fkbp12-rapamycin-associated protein kinase activity and g1 progression. *J. Biol. Chem.* 1999, 274, 4266–4272.
- 130. Ory, B.; Moriceau, G.; Redini, F.; Heymann, D. Mtor inhibitors (rapamycin and its derivatives) and nitrogen containing bisphosphonates: Bi-functional compounds for the treatment of bone tumours. *Curr. Med. Chem.* **2007**, *14*, 1381–1387.
- 131. Wan, X.; Mendoza, A.; Khanna, C.; Helman, L.J. Rapamycin inhibits ezrin-mediated metastatic behavior in a murine model of osteosarcoma. *Cancer Res.* **2005**, *65*, 2406–2411.
- 132. Houghton, P.J.; Morton, C.L.; Kolb, E.A.; Gorlick, R.; Lock, R.; Carol, H.; Reynolds, C.P.; Maris, J.M.; Keir, S.T.; Billups, C.A.; *et al.* Initial testing (stage 1) of the mtor inhibitor rapamycin by the pediatric preclinical testing program. *Pediatr. Blood Cancer* 2008, *50*, 799–805.
- 133. Chawla, S.P.; Staddon, A.P.; Baker, L.H.; Schuetze, S.M.; Tolcher, A.W.; D'Amato, G.Z.; Blay, J.Y.; Mita, M.M.; Sankhala, K.K.; Berk, L.; *et al.* Phase II study of the mammalian target of rapamycin inhibitor ridaforolimus in patients with advanced bone and soft tissue sarcomas. *J. Clin. Oncol.* 2012, *30*, 78–84.
- 134. McMahon, A.P.; Ingham, P.W.; Tabin, C.J. 1 Developmental roles and clinical significance of hedgehog signaling. *Curr. Top. Dev. Biol.* 2003, *53*, 1–114.
- Lum, L.; Beachy, P.A. The hedgehog response network: Sensors, switches, and routers. *Science* 2004, *304*, 1755–1759.
- Rubin, L.L.; de Sauvage, F.J. Targeting the hedgehog pathway in cancer. *Nat. Rev. Drug Discov.* 2006, *5*, 1026–1033.
- 137. Lin, T.L.; Matsui, W. Hedgehog pathway as a drug target: Smoothened inhibitors in development. *Oncotargets Ther.* **2012**, *5*, 47.
- 138. Xu, F.-G.; Ma, Q.-Y.; Wang, Z. Blockade of hedgehog signaling pathway as a therapeutic strategy for pancreatic cancer. *Cancer Lett.* **2009**, *283*, 119–124.
- Rudin, C.M.; Hann, C.L.; Laterra, J.; Yauch, R.L.; Callahan, C.A.; Fu, L.; Holcomb, T.; Stinson, J.; Gould, S.E.; Coleman, B. Treatment of medulloblastoma with hedgehog pathway inhibitor gdc-0449. *N. Engl. J. Med.* 2009, *361*, 1173–1178.
- 140. Von Hoff, D.D.; LoRusso, P.M.; Rudin, C.M.; Reddy, J.C.; Yauch, R.L.; Tibes, R.; Weiss, G.J.; Borad, M.J.; Hann, C.L.; Brahmer, J.R. Inhibition of the hedgehog pathway in advanced basal-cell carcinoma. *N. Engl. J. Med.* **2009**, *361*, 1164–1172.
- 141. Tang, J.Y.; Mackay-Wiggan, J.M.; Aszterbaum, M.; Yauch, R.L.; Lindgren, J.; Chang, K.; Coppola, C.; Chanana, A.M.; Marji, J.; Bickers, D.R. Inhibiting the hedgehog pathway in patients with the basal-cell nevus syndrome. *N. Engl. J. Med.* **2012**, *366*, 2180–2188.

- 142. Paget, C.; Duret, H.; Ngiow, S.F.; Kansara, M.; Thomas, D.M.; Smyth, M.J. Studying the role of the immune system on the antitumor activity of a hedgehog inhibitor against murine osteosarcoma. *Oncoimmunology* **2012**, *1*, 1313–1322.
- 143. Hassan, S.E.; Bekarev, M.; Kim, M.Y.; Lin, J.; Piperdi, S.; Gorlick, R.; Geller, D.S. Cell surface receptor expression patterns in osteosarcoma. *Cancer* **2012**, *118*, 740–749.
- 144. Abdeen, A.; Chou, A.J.; Healey, J.H.; Khanna, C.; Osborne, T.S.; Hewitt, S.M.; Kim, M.; Wang, D.; Moody, K.; Gorlick, R. Correlation between clinical outcome and growth factor pathway expression in osteogenic sarcoma. *Cancer* 2009, *115*, 5243–5250.
- 145. Wang, Y.H.; Han, X.D.; Qiu, Y.; Xiong, J.; Yu, Y.; Wang, B.; Zhu, Z.Z.; Qian, B.P.; Chen, Y.X.; Wang, S.F.; *et al.* Increased expression of insulin-like growth factor-1 receptor is correlated with tumor metastasis and prognosis in patients with osteosarcoma. *J. Surg. Oncol.* **2012**, *105*, 235–243.
- 146. Bagatell, R.; Herzog, C.E.; Trippett, T.M.; Grippo, J.F.; Cirrincione-Dall, G.; Fox, E.; Macy, M.; Bish, J.; Whitcomb, P.; Aikin, A.; *et al.* Pharmacokinetically guided phase 1 trial of the igf-1 receptor antagonist rg1507 in children with recurrent or refractory solid tumors. *Clin. Cancer Res.* 2011, 17, 611–619.
- 147. Kolb, E.A.; Kamara, D.; Zhang, W.; Lin, J.; Hingorani, P.; Baker, L.; Houghton, P.; Gorlick, R. R1507, a fully human monoclonal antibody targeting igf-1r, is effective alone and in combination with rapamycin in inhibiting growth of osteosarcoma xenografts. *Pediatr. Blood Cancer* 2010, 55, 67–75.
- 148. Kolb, E.A.; Gorlick, R.; Houghton, P.J.; Morton, C.L.; Lock, R.B.; Tajbakhsh, M.; Reynolds, C.P.; Maris, J.M.; Keir, S.T.; Billups, C.A.; *et al.* Initial testing of dasatinib by the pediatric preclinical testing program. *Pediatr. Blood Cancer* **2008**, *50*, 1198–1206.
- Gorlick, R.; Huvos, A.G.; Heller, G.; Aledo, A.; Beardsley, G.P.; Healey, J.H.; Meyers, P.A. Expression of her2/erbb-2 correlates with survival in osteosarcoma. J. Clin. Oncol. 1999, 17, 2781–2788.
- 150. Kilpatrick, S.E.; Geisinger, K.R.; King, T.S.; Sciarrotta, J.; Ward, W.G.; Gold, S.H.; Bos, G.D. Clinicopathologic analysis of her-2/neu immunoexpression among various histologic subtypes and grades of osteosarcoma. *Mod. Pathol.* 2001, *14*, 1277–1283.
- 151. Ebb, D.; Meyers, P.; Grier, H.; Bernstein, M.; Gorlick, R.; Lipshultz, S.E.; Krailo, M.; Devidas, M.; Barkauskas, D.A.; Siegal, G.P.; *et al.* Phase II trial of trastuzumab in combination with cytotoxic chemotherapy for treatment of metastatic osteosarcoma with human epidermal growth factor receptor 2 overexpression: A report from the children's oncology group. *J. Clin. Oncol.* 2012, *30*, 2545–2551.
- 152. Grignani, G.; Palmerini, E.; Dileo, P.; Asaftei, S.D.; D'Ambrosio, L.; Pignochino, Y.; Mercuri, M.; Picci, P.; Fagioli, F.; Casali, P.G.; *et al.* A phase ii trial of sorafenib in relapsed and unresectable high-grade osteosarcoma after failure of standard multimodal therapy: An. italian sarcoma group study. *Ann. Oncol.* 2012, *23*, 508–516.
- 153. Zhang, L.; Leeman, E.; Carnes, D.C.; Graves, D.T. Human osteoblasts synthesize and respond to platelet-derived growth factor. *Am. J. Physiol.* **1991**, *261*, C348–C354.
- 154. Sulzbacher, I.; Traxler, M.; Mosberger, I.; Lang, S.; Chott, A. Platelet-derived growth factor-aa and -alpha receptor expression suggests an autocrine and/or paracrine loop in osteosarcoma. *Mod. Pathol.* 2000, 13, 632–637.

- 155. Kubo, T.; Piperdi, S.; Rosenblum, J.; Antonescu, C.R.; Chen, W.; Kim, H.S.; Huvos, A.G.; Sowers, R.; Meyers, P.A.; Healey, J.H.; *et al.* Platelet-derived growth factor receptor as a prognostic marker and a therapeutic target for imatinib mesylate therapy in osteosarcoma. *Cancer* **2008**, *112*, 2119–2129.
- 156. Sulzbacher, I.; Birner, P.; Dominkus, M.; Pichlhofer, B.; Mazal, P.R. Expression of platelet-derived growth factor-alpha receptor in human osteosarcoma is not a predictor of outcome. *Pathology* **2010**, *42*, 664–668.
- 157. McGary, E.C.; Weber, K.; Mills, L.; Doucet, M.; Lewis, V.; Lev, D.C.; Fidler, I.J.; Bar-Eli, M. Inhibition of platelet-derived growth factor-mediated proliferation of osteosarcoma cells by the novel tyrosine kinase inhibitor sti571. *Clin. Cancer Res.* 2002, *8*, 3584–3591.
- 158. Bond, M.; Bernstein, M.L.; Pappo, A.; Schultz, K.R.; Krailo, M.; Blaney, S.M.; Adamson, P.C. A phase II study of imatinib mesylate in children with refractory or relapsed solid tumors: A children's oncology group study. *Pediatr. Blood Cancer* 2008, 50, 254–258.
- Wu, D.; Wan, M. Methylene diphosphonate-conjugated adriamycin liposomes: Preparation, characteristics, and targeted therapy for osteosarcomas *in vitro* and *in vivo*. *Biomed. Microdevices* 2012, *14*, 497–510.
- 160. Alberts, D.S.; Muggia, F.M.; Carmichael, J.; Winer, E.P.; Jahanzeb, M.; Venook, A.P.; Skubitz, K.M.; Rivera, E.; Sparano, J.A.; DiBella, N.J.; *et al.* Efficacy and safety of liposomal anthracyclines in phase I/II clinical trials. *Semin. Oncol.* 2004, *31*, 53–90.
- O'Day, K.; Gorlick, R. Novel therapeutic agents for osteosarcoma. *Expert Rev. Anticancer Ther.* 2009, 9, 511–523.
- Ory, B.; Heymann, M.F.; Kamijo, A.; Gouin, F.; Heymann, D.; Redini, F. Zoledronic acid suppresses lung metastases and prolongs overall survival of osteosarcoma-bearing mice. *Cancer* 2005, 104, 2522–2529.
- 163. Lamoureux, F.; Trichet, V.; Chipoy, C.; Blanchard, F.; Gouin, F.; Redini, F. Recent advances in the management of osteosarcoma and forthcoming therapeutic strategies. *Expert Rev. Anticancer Ther.* 2007, 7, 169–181.
- 164. Heymann, D.; Ory, B.; Gouin, F.; Green, J.R.; Rédini, F. Bisphosphonates: New therapeutic agents for the treatment of bone tumors. *Trends Mol. Med.* **2004**, *10*, 337–343.
- 165. Cheng, Y.Y.; Huang, L.; Lee, K.M.; Li, K.; Kumta, S.M. Alendronate regulates cell invasion and mmp-2 secretion in human osteosarcoma cell lines. *Pediatr. Blood Cancer* **2004**, *42*, 410–415.
- Dass, C.R.; Choong, P.F. Zoledronic acid inhibits osteosarcoma growth in an orthotopic model. *Mol. Cancer Ther.* 2007, *6*, 3263–3270.
- Moriceau, G.; Ory, B.; Mitrofan, L.; Riganti, C.; Blanchard, F.; Brion, R.; Charrier, C.; Battaglia, S.; Pilet, P.; Denis, M.G. Zoledronic acid potentiates mtor inhibition and abolishes the resistance of osteosarcoma cells to rad001 (everolimus): Pivotal role of the prenylation process. *Cancer Res.* 2010, 70, 10329–10339.
- 168. Labrinidis, A.; Hay, S.; Liapis, V.; Ponomarev, V.; Findlay, D.M.; Evdokiou, A. Zoledronic acid inhibits both the osteolytic and osteoblastic components of osteosarcoma lesions in a mouse model. *Clin. Cancer Res.* 2009, 15, 3451–3461.

- Labrinidis, A.; Hay, S.; Liapis, V.; Findlay, D.M.; Evdokiou, A. Zoledronic acid protects against osteosarcoma-induced bone destruction but lacks efficacy against pulmonary metastases in a syngeneic rat model. *Int. J. Cancer* 2010, *127*, 345–354.
- 170. Theoleyre, S.; Wittrant, Y.; Tat, S.K.; Fortun, Y.; Redini, F.; Heymann, D. The molecular triad opg/rank/rankl: Involvement in the orchestration of pathophysiological bone remodeling. *Cytokine Growth Factor Rev.* **2004**, *15*, 457–475.
- 171. Grimaud, E.; Soubigou, L.; Couillaud, S.; Coipeau, P.; Moreau, A.; Passuti, N.; Gouin, F.; Redini, F.; Heymann, D. Receptor activator of nuclear factor kappab ligand (rankl)/osteoprotegerin (opg) ratio is increased in severe osteolysis. *Am. J. Pathol.* **2003**, *163*, 2021–2031.
- 172. Mori, K.; Le Goff, B.; Berreur, M.; Riet, A.; Moreau, A.; Blanchard, F.; Chevalier, C.; Guisle-Marsollier, I.; Leger, J.; Guicheux, J.; *et al.* Human osteosarcoma cells express functional receptor activator of nuclear factor-kappa B. *J. Pathol.* **2007**, *211*, 555–562.
- 173. Lee, J.A.; Jung, J.S.; Kim, D.H.; Lim, J.S.; Kim, M.S.; Kong, C.B.; Song, W.S.; Cho, W.H.; Jeon, D.G.; Lee, S.Y.; *et al.* Rankl expression is related to treatment outcome of patients with localized, high-grade osteosarcoma. *Pediatr. Blood Cancer* **2011**, *56*, 738–743.
- 174. Lamoureux, F.; Richard, P.; Wittrant, Y.; Battaglia, S.; Pilet, P.; Trichet, V.; Blanchard, F.; Gouin, F.; Pitard, B.; Heymann, D.; *et al.* Therapeutic relevance of osteoprotegerin gene therapy in osteosarcoma: Blockade of the vicious cycle between tumor cell proliferation and bone resorption. *Cancer Res.* 2007, *67*, 7308–7318.
- 175. Beristain, A.G.; Narala, S.R.; di Grappa, M.A.; Khokha, R. Homotypic rank signaling differentially regulates proliferation, motility and cell survival in osteosarcoma and mammary epithelial cells. *J. Cell. Sci.* **2012**, *125*, 943–955.
- 176. Anderson, P.; Kopp, L.; Anderson, N.; Cornelius, K.; Herzog, C.; Hughes, D.; Huh, W. Novel bone cancer drugs: Investigational agents and control paradigms for primary bone sarcomas (ewing's sarcoma and osteosarcoma). *Expert Opin. Investig. Drugs* 2008, 17, 1703–1715.
- 177. Gobin, B.; Baud'huin, M.; Isidor, B.; Heymann, D.; Heymann, M.F. Monoclonal antibodies targeting rankl in bone metastasis treatment. In *Monoclonal Antibodies in Oncology*; Uckum, F.M., Ed.; eBook Future Medicine Ltd., 2013; Chapter 5, 42–53.
- 178. Heymann, D. Anti-rankl therapy for bone tumours: Basic, pre-clinical and clinical evidences. *J. Bone Oncol.* **2012**, *1*, 2–11.
- 179. Branstetter, D.G.; Nelson, S.D.; Manivel, J.C.; Blay, J.Y.; Chawla, S.; Thomas, D.M.; Jun, S.; Jacobs, I. Denosumab induces tumor reduction and bone formation in patients with giant-cell tumor of bone. *Clin. Cancer Res.* 2012, *18*, 4415–4424.
- 180. Ando, K.; Mori, K.; Verrecchia, F.; Marc, B.; Rédini, F.; Heymann, D. Molecular alterations associated with osteosarcoma development. *Sarcoma* **2012**, *2012*, 523432.

© 2013 by the authors; licensee MDPI, Basel, Switzerland. This article is an open access article distributed under the terms and conditions of the Creative Commons Attribution license (http://creativecommons.org/licenses/by/3.0/).