

eCommons@AKU

Section of Internal Medicine

Department of Medicine

2-1-2021

Bilateral systematised epidermolytic epidermal nevus: A case report

Sabeika R. Kerawala Aga Khan University, sabeika.kerawala@aku.edu

Najam-Us-Saher Rizvi Aga Khan University, najamussaher.rizvi@aku.edu

Saadia Tabassum Aga Khan University, saadia.tabassum@aku.edu

Follow this and additional works at: https://ecommons.aku.edu/pakistan_fhs_mc_med_intern_med



Part of the Dermatology Commons, and the Internal Medicine Commons

Recommended Citation

Kerawala, S. R., Rizvi, N., Tabassum, S. (2021). Bilateral systematised epidermolytic epidermal nevus: A case report. Sultan Qaboos University Medical Journal, 21(1), e124-e12.

Available at: https://ecommons.aku.edu/pakistan_fhs_mc_med_intern_med/184

Revision Req. 3 Jun 20; Revision Recd. 25 Jun 20 Accepted 7 Jul 20

https://doi.org/10.18295/squmj.2021.21.01.018

CASE REPORT

Bilateral Systematised Epidermolytic Epidermal *Nevus*

A case report

*Sabeika R. Kerawala, Najam-us-Saher Rizvi, Saadia Tabassum

سبيكة رضا كيراوالا، نجم الساهر رضوى، سعدية تبسم

ABSTRACT: Verrucous epidermal nevi (VEN) are benign congenital hamartomas consisting of keratinocytes. Histological examination mostly exhibits hyperkeratosis, acanthosis, papillomatosis and, rarely, the features of epidermolytic hyperkeratosis (EHK). We report a case of a 6-year-old boy who presented at Aga Khan University Hospital, Karachi, Pakistan with bilaterally symmetrical linear epidermal nevi following Blaschko's lines and showing epidermolytic hyperkeratosis on histology. The patient was treated with topical keratolytics and emolients which led to considerable improvement. To the best of the authors' knowledge, this is the first report of VEN from Pakistan.

Keywords: Verrucous Epidermal Nevus; Mosaicism; Epidermolytic Hyperkeratoses; Hamartoma; Case Report; Pakistan.

الملخص: لوحمات البشروية الثؤلولية هي أورام عابية خلقية حميدة تتكون من الخلايا الكيراتينية. يعرض علم الأنسجة في الغالب فرط التقرن والشواك والورم الحليمي وبنادرا ما تكون سمات فرط التقرن الحال للبشرة. نعرض هنا تقرير حالة لصبي يبلغ من العمر 6 سنوات مصاب بوحمة بشروية خطية متناظرة ثنائية تتبع خطوط بلاشكو ويظهر فيها فرط التقرن الحال للبشرة بحسب النسجيات. على حد علمنا، يعتبر هذا التقرير الأول للوحمات البشروية الثولولية من باكستان.

الكلمات المفتاحية، وحمة بشروية ثولولية؛ فسيسائية؛ فرط التقرن الحال للبشرة؛ ورم عابى؛ تقرير حالة؛ باكستان.

PIDERMAL NEVI ARE CONGENITAL HAMARtomas of embryonal ectodermal origin. Verrucous epidermal nevi (VEN) are composed of hamartomatous proliferation of keratinocytes.1 VENs are characterised by skin-coloured to tan verrucous papules and plaques arranged in a blaschkoid pattern [Table 1]. The term systematised is used for linear lesions present on more than one site according to Levers classification of epidermal nevus.² Bilaterally symmetric VEN is also called ichthyosis hystrix. The characteristic histopathology of epidermal nevi exhibits varying acanthosis degrees, papillomatosis and hyperkeratosis and, infrequently, epidermolytic hyperkeratosis.3 Epidermolytic epidermal nevi are rare and are thought to exhibit a mosaic form of the congenital ichthyosis, bullous ichthyosiform erythroderma (BIE). We present a case of a 6-year-old boy with bilaterally symmetrical VEN following the Blaschko's lines but sparing the face and palmoplantar skin. Histology showed features of epidermolytic hyperkeratosis. This report intends to highlight the rarity of the clinical presentation and characteristic histology of this case.

Case Report

A 6-year-old boy presented to the dermatology clinic in Karachi, Pakistan with a warty eruption involving his axillae, genitalia, hands and legs but sparing the face, scalp, palms and soles. He was born healthy, full-term and via vaginal delivery from a non-consanguineous marriage. There was no history of collodion membrane, erythroderma or blistering at birth. He had four other siblings, none of whom were affected. He had no hearing loss or other developmental delay. After two months, he developed lesions initially involving only one knee and it progressively spread to other parts of the body during a span of six years.

On examination, thick, dry, adherent, hyperpigmented verrucous scaly plaques were present on his neck, *axilla*, *dorsum* of hands and ankles, cubital *fossa*, flexural and extensor surfaces of elbows and knees [Figures 1 and 2]. The rash had a bilaterally symmetrical distribution. The lesion was more prominent on the left lower half of the anterior trunk extending along the mid-line of the genitalia. At all sites, the lesions followed Blaschko's lines. The palms, soles, face, hair and nails were normal. There was no history of mental retardation or any skeletal abnormalities. A biopsy of the

Department of Dermatology, Aga Khan University Hospital, Karachi, Pakistan *Corresponding Author's e-mail: sabeikaraza@gmail.com

Table 1: Lesions following a blaschkoid pattern

	-
Macules and patches	Papules and plaques
Incontinentia pigmenti	Lichen striatus
Hypomelanosis of Ito	Adult blaschkitis
Linear and whorled nevoid hypermelanosis	Darier's disease
Nevus depigmentosis	Linear VEN
Linear fixed drug eruption	Inflammatory linear VEN Linear psoriasis Linear lichen planus
	r

VEN = verrucous epidermal nevi.

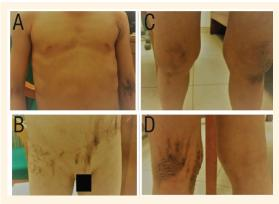

Figure 1: Verrucous hyperpigmented linear plaques in a 6-year-old boy involving (A) bilateral cubital fossae, axillae, (B) lower abdomen and (C & D) flexural and extensor surfaces of knee joints.

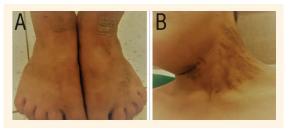

Figure 2: Hyperpigmented papules and plaques on the (A) dorsum of feet and (B) neck following Blaschko's lines.

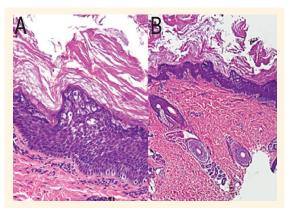

Figure 3: Haemtoxylin and eosin stains showing epidermolytic hyperkeratosis in a 6-year-old boy with (A) focal coronoid *lamella* at x100 magnification and (B) papillomatosis of the epidermis at x40 magnification.

plaque from the area below the knee showed marked hyperkeratosis, focal coronoid lamella and papillomatosis of the epidermis. The upper layers of the epidermis showed a prominent granular layer, perinuclear vacuolisation and abundant keratohyalin granules in the cytoplasm of keratinocytes. The nuclei were basophilic while the deeper part of the epidermis had usual lining and scattered melanocytes at the basal layer. However, the dermis was unremarkable [Figure 3].

Based on the above constellation of clinical features and histopathologic findings, a diagnosis of ichthyosis hystrix type of epidermal nevus (systematised type of epidermal nevus) was made. The presence of focal coronoid lamella, previously thought to be specific for porokeratosis, has also been reported in linear epidermal nevus.4 The patient was prescribed topical keratolytics in combination with emollients that led to considerable improvement. Prior consent was obtained from the patient's father for publication of this case.

Discussion

Epidermal nevi may be sebaceous, apocrine, eccrine, follicular or keratinocytic. All epidermal nevi are the expressions of a somatic mutation in the genes that regulate cell growth and division. Approximately 60% of the epidermal nevi are linear VEN, also called keratinocytic nevi.⁵ The term systematised linear epidermal nevus is used for linear nevi present on more than one body part.²

Recently, keratinocytic epidermal nevi are subclassified, based on histology, into epidermolytic and non-epidermolytic.⁶ The term epidermolytic hyperkeratosis, or granular degeneration of the epidermis, refers to a distinctive pattern of compact hyperkeratosis, perinuclear vacuolisation of keratinocytes of the upper layers of epidermis and coarse keratohyalin granules.⁷ This histologic pattern was seen in several congenital and acquired clinical disorders. The congenital conditions $include \, bullous \, congenital \, ich thy osi form \, erythroderma$ of Brocq, ichthyosis bullosa of Siemens, epidermolytic palmoplantar keratoderma of Vörner and epithelial nevi. EHK is present in about 5–10% of epidermal nevi and tends to be more warty.7

VEN may occur as part of an epidermal nevus syndrome that includes central nervous system and skeletal abnormalities; however, a literature review showed that the epidermolytic variant of epidermal nevus does not have any extracutaneous features.8 Mishra et al. reported epidermolytic epidermal nevus in a 3-year-old boy who had no history of blistering at birth and had no extracutaneous features.9 Similar findings were evident in the current case.

Paller et al. found mutations in the K10 gene in lesional skin of patients with epidermolytic epidermal

nevus, while their offspring who had generalised EHK also had this mutation in 50% of all cell types examined. 10 Tsubota *et al.* reported *K1* gene mutation in a Japanese boy with extensive epidermal nevi with EHK.11 These findings led to the idea that a post-zygotic mutation in one of the BIE genes, keratin 1 or keratin 10, occurs in a clone of cells in VEN. 10-12 Mutation analysis was not available at the hospital where the patient presented and therefore was not performed.

BIE is a rare autosomal dominant disorder of keratinisation which is characterised by blisters and erythroderma at birth. As the child grows, these are gradually replaced by hyperkeratotic pigmented plaques mostly on the joints, scalp and neck. Despite their histologic alikeness to BIE, patients with epidermolytic VEN do not have blistering at birth, which was also evident in the current case.¹² Patients with this type of epidermal nevus may have offspring that have features of classic BIE.1

The clinical features of epidermolytic VEN resemble non-epidermolytic VEN, the verrucous stage of incontinentia pigmenti, ichthyosis bullosa of Siemens and ichthyosis hystrix of Curth and Macklin.9 The lesions of incontinentia pigmenti follow Blaschko's lines and progress through four different clinical stages (i.e. bullous, verrucous, hyperpigmentation and hypopigmentation). It shows eosinophilic spongiosis on histology. Ichthyosis bullosa of Siemens is a rare hyperkeratotic blistering condition caused by a mutation in the keratin 2e gene. It is a mild variant of BIE and especially involves the flexural sites. Areas of skin peeling showing the "mauserung phenomenon" is typical.13 Ichthyosis hystrix of Curth and Macklin exhibits extensive spiky hyperkeratosis with palmoplantar keratoderma and the histology shows hyperkeratosis, binucleate keratinocytes and papillomatosis without epidermolysis.¹⁴

Treatment of systematised epidermal nevus is largely symptomatic. Topical therapies with corticosteroids, retinoic acid, 5-fluorouracil, calcipotriol and podophyllin have been reported.⁷ Abdel Aal and Happle et al. studied the effect of oral retinoids in systematised VEN and found improvement with etretinate within a month and complete regression in 80 days. 15,16 Surgical excision, carbon dioxide laser and cryotherapy treatment have shown recurrences.7

Conclusion

We reported a rare case of bilateral symmetrical VEN with epidermolytic hyperkeratosis on histology. The nevi are always sporadic and not transmitted to the next generation; however, if the mutation occurs in gonadal cells, the offspring of patients with VEN can develop bullous icthyosiform erythroderma. Therefore,

the patient should be counselled at an appropriate age. Extensive skin involvement is also associated with an increased risk of germ-line transmission.

References

- Moss C, Shahidullah H, Burns T, Breathnach S, Cox N, Griffiths C. Rook's Textbook of Dermatology. New Jersey, USA: Blackwell Publishing Ltd, 2010. P. 58-60.
- Dhanaraj M, Ramalingam M. Systematised epidermal nevus - A case report. J Clin Diagn Res 2015; 9:WD01. https://doi. org/10.7860/JCDR/2015/9190.5510.
- Boyd AS. Tumors of the epidermis. In: Barnhill RL, Crowson AN, Magro CM, Piepkorn MW, Eds. Dermatopathology, 3rd ed. New York, USA: McGraw Hill Medical, 2010. Pp. 556.
- Tiwary AK, Mishra DK. A unique porokeratotic variant of inflammatory linear verrucous epidermal nevus. Indian J Paediatr Dermatol 2017; 18:237. https://doi.org/10.4103/2319-7250 206088
- Rogers M, McCrossin I, Commens C. Epidermal nevi and the epidermal nevus syndrome. A review of 131 cases. J Am Acad Dermatol 1989; 20:476-88. https://doi.org/10.1016/s0190-9622(89)70061-x.
- Inamadar AC, Palit A, Ragunatha S. Textbook of paediatric dermatology. New Delhi, India: Jaypee Hights Medical Pub Inc, 2014. P. 470.
- Sarifakioglu E, Yenidunya S. Linear epidermolytic verrucous epidermal nevus of the male genitalia. Pediatr Dermatol 2007; 24:447-8. https://doi.org/10.1111/j.1525-1470.2007.00481.x.
- Asch S, Sugarman JL. Epidermal nevus syndromes: New insights into whorls and swirls. Pediatr dermatol 2018; 35:21-9. https://doi.org/10.1111/pde.13273.
- Mishra V, Saha A, Bandyopadhyay D, Das A. Bilateral systematized epidermolytic verrucous epidermal nevus: A rare entity. Indian J Dermatol 2015; 60:397-9. https://doi.org/10.4103/001 9-5154.160495.
- 10. Paller AS, Syder AJ, Chan YM, Yu QC, Hutton E, Tadini G, et al. Genetic and clinical mosaicism in a type of epidermal nevus. N Engl J Med 1994; 331:1408-15. https://doi.org/10.1056/ nejm199411243312103.
- 11. Tsubota A, Akiyama M, Sakai K, Goto M, Nomura Y, Ando S, et al. Keratin 1 gene mutation detected in epidermal nevus with epidermolytic hyperkeratosis. J Invest Dermatol 2007; 127:1371-4. https://doi.org/10.1038/sj.jid.5700712.
- 12. Moss C, Jones DO, Blight A, Bowden PE. Birthmark due to cutaneous mosaicism for keratin 10 mutation. Lancet 1995; 345:596. https://doi.org/10.1016/s0140-6736(95)90510-3.
- Whittock NV, Ashton GH, Griffiths WA, Eady RA, McGrath JA. New mutations in keratin 1 that cause bullous congenital ichthyosiform erythroderma and keratin 2e that cause ichthyosis bullosa of Siemens. Br J Dermatol 2001; 145:330-5. https://doi. org/10.1046/j.1365-2133.2001.04327.x.
- Richard G, Ringpfeil F. Ichthyoses, erythrokeratodermas, and related disorders. In: Bolognia JL, Jorizzo JL, Rapini RP, Eds. Dermatology. Philadelphia, USA: Mosby/Elsevier, 2008. Pp. 912 - 16
- 15. Abdel Aal MA. Treatment of systematized verrucous epidermal naevus by aromatic retinoid (Ro. 10–9359). Clin Exp Dermatol 1983; 8:647-50. https://doi.org/10.1111/j.1365-2230.1983.tb01835.x.
- 16. Happle R, Kastrup W, Macher E. Systemic retinoid therapy of systematized verrucous epidermal nevus (with 1 colour plate). Dermatologica 1977; 155:200-5. https://doi.org/10.1159/0002