CLINICAL IMAGE

Small bowel obstruction caused by a fast-growing desmoid tumor

David Martin¹ | Ismail Labgaa^{1,2} | David Petermann² | Luca Di Mare²

¹Department of Visceral Surgery, University Hospital CHUV and University of Lausanne, Lausanne, Switzerland ²Department of General and Visceral Surgery, EHC Hospital, Morges,

Correspondence

Switzerland

2318

David Martin, Department of Visceral Surgery, University Hospital CHUV and University of Lausanne, Rue du Bugnon 46, 1011 Lausanne, Switzerland. Email: david.martin@chuv.ch

Abstract

Desmoid tumors are rare tumors which can cause intestinal obstructions. Surgical wide excision is currently the treatment of choice, with the goal of achieving free resection margins.

KEYWORDS

desmoid, obstruction, small bowel, tumor

1 | INTRODUCTION

Desmoid tumors are rare and benign but can be locally aggressive. In the majority of cases, they are asymptomatic and difficult to diagnose based on clinical and radiological criteria. Diagnosis is usually made on histopathology. Surgical wide excision is currently the treatment of choice.

2 | CASE REPORT

A 52-year-old healthy patient presented with abdominal pain, nausea, and vomiting. Physical examination revealed abdominal distension and diffuse tenderness. Laboratory tests were unremarkable. An abdominal CT scan revealed a mesenteric mass measuring 9 × 6 cm in the pelvis and small bowel mechanical obstruction (Figure 1). This mass was not visible on a prior abdominal CT scan 2 years before. An exploratory laparoscopy was performed after failure of conservative treatment with a nasogastric tube for 48 hours. The mass was in contact with last ileal loop. A mini-laparotomy was performed with small segmental resection and manual end-to-end anastomosis (Figure 2). The patient was discharged on postoperative day 4, and at follow-up at 1 month, he had no complaints. Macroscopically, the

lesion was a voluminous well-defined nodular formation. Histopathological examination revealed richly vascularized fusocellular proliferation with elongated nuclei without atypia. This picture was compatible with a desmoid tumor, confirmed after molecular analysis (mutation CTNNB1 at 37.9%).

3 | DISCUSSION

Desmoid tumors are rare, benign, fibromatous lesions that are the result of abnormal proliferation of myofibroblasts. ¹ Most intra-abdominal desmoid tumors affect small bowel mesentery, usually measure between 5 and 10 cm, and occur in a wide age range of patients without gender or race predilection. ¹⁻³ These tumors are common in familial adenomatous polyposis (FAP) and are characterized by their propensity for slow growth and invasion of adjacent organs, but do not show metastatic tendency. ^{4,5} Desmoid tumors causing bowel obstruction have been reported but remain a rare finding. ⁶ Surgical wide excision is currently the treatment of choice, with the goal of achieving free resection margins. ^{1,7}

CONFLICT OF INTEREST

The authors declare that they have no conflicts of interest.

This is an open access article under the terms of the Creative Commons Attribution-NonCommercial-NoDerivs License, which permits use and distribution in any medium, provided the original work is properly cited, the use is non-commercial and no modifications or adaptations are made.

© 2020 The Authors. Clinical Case Reports published by John Wiley & Sons Ltd

wileyonlinelibrary.com/journal/ccr3 Clin Case Rep. 2020;8:2318–2319.

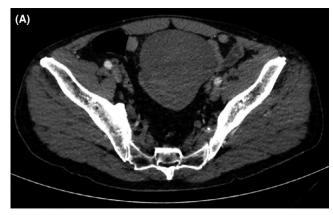

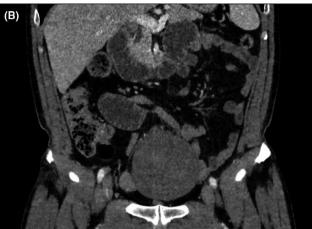

FIGURE 1 CT scan revealing a 9×6 cm mass in the pelvis in contact with small bowel (A: axial; B:coronal)

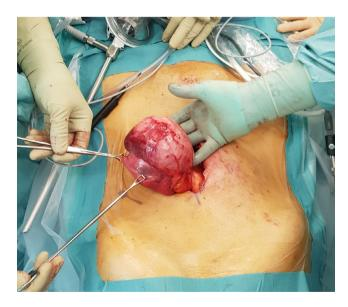

FIGURE 2 Mini-laparotomy showing a tumor mass in contact with the ileal loop

AUTHOR CONTRIBUTIONS

All authors were involved in drafting the article or revising it, and approved the final version to be published.

ETHICAL APPROVAL

The Regional Committee for Medical and Health Research Ethics (CER-VD) did not require ethical approval for reporting individual cases.

ORCID

David Martin https://orcid.org/0000-0003-1585-5231

Ismail Labgaa https://orcid.org/0000-0003-4286-2170

REFERENCES

- Sakorafas GH, Nissotakis C, Peros G. Abdominal desmoid tumors. Surg Oncol. 2007;16(2):131-142.
- Faria SC, Iyer RB, Rashid A, Ellis L, Whitman GJ. Desmoid tumor of the small bowel and the mesentery. AJR Am J Roentgenol. 2004;183(1):118.
- 3. Misiak P, Piskorz L, Wcislo S, Jablonski S, Brocki M. Giant mesentery fibromatosis presenting as acute abdomen case report. *Contemp Oncol.* 2013;17(5):468-469.
- 4. Shields CJ, Winter DC, Kirwan WO, Redmond HP. Desmoid tumours. *Eur J Surg Oncol*. 2001;27(8):701-706.
- Xuereb S, Xuereb R, Buhagiar C, Gauci J, Magri C. A case report of desmoid tumour-a forgotten aspect of FAP? *Int J Surg Case Rep*. 2017;30:122-125.
- Jambhekar A, Robinson S, Zafarani P, Rucinski J, Gudavalli P. Intestinal obstruction caused by desmoid tumours: a review of the literature. *JRSM Open*. 2018;9(5):2054270418763340.
- Disher AC, Biswas M, Miller TQ, Kuvhenguhwa A. Atypical desmoid tumor of the abdomen: a case report. *J Natl Med Assoc*. 1993;85(4):309-311.

How to cite this article: Martin D, Labgaa I, Petermann D, Di Mare L. Small bowel obstruction caused by a fast-growing desmoid tumor. *Clin Case Rep.* 2020;8:2318–2319. https://doi.org/10.1002/ccr3.3162