French Institute for Livestock Raising and Veterinary Medicine in	J. DOMENECH*
Tropical Countries (IEMVT)	
BP 25, PAITA,	
New Caledonia	
French Overseas Scientific and Technical	B. BOCCAS
Research Organisation (ORSTOM),	F. PELLEGRIN
Laboratoire de Phytopathologie,	D. LAURENT

F. KOHLER

J. MAGNOL

C. LAMBERT

Toulouse National School of Veterinary Sciences, (IENVT), Laboratoire d'Histologie et d'Anatomie

Pathologique, Chemin des Capelles 31076,

Toulouse, France

BP A5, Noumea,

New Caledonia

Leucoencephalomalacia of horses is a mycotoxicosis due to the ingestion of seeds contaminated with the fungus Fusarium moniliforme, which is distributed widely throughout the world (Biester and Schwarte 1939; Rodriguez 1945; Iwanoff et al 1957; Badiali et al 1968; Wilson and Maronpot 1971; Kellerman et al 1972; Marasas et al 1976; Pienaar et al 1981; Magnol et al 1983; Nelson et al 1983; Nyack and Padmore 1983).

The first diagnosed outbreak of the disease in New Caledonia occurred in a Noumea riding club in 1981. The horses were fed on a ration containing a high proportion of locally grown maize and the onset of disease coincided with the feeding of a new batch of this maize. Forty-five horses were affected, showing anorexia, loss of condition, prostration, liver dysfunction and evidence of central nervous disorder, namely alternating periods of excitement and drowsiness, incoordination, aimless circling, muscular tremors, paralysis of the lower lip, standing in a corner of the pen with lowered head and apparent blindness. Five horses died 10 to 28 days after the onset of clinical signs.

A necropsy was performed on one of these horses. The liver was severely congested. A softened, oedematous area approximately 5cm in diameter and surrounded by a haemorrhagic zone was present in the left cerebral hemisphere. On histological examination the lesion appeared as an area of oedema of the white substance, without necrosis of the neuroglial cells. There were numerous perivascular haemorrhages. Foci of hepatocyte necrosis, with moderate inflammatory reactions, were present in the liver. Chemical analyses did not reveal significant quantities of mercury, lead or arsenic.

For the detection of fungi whole seeds of maize were immersed in a 2% aqueous solution of calcium hypochlorite, then crushed and placed in a wet incubating chamber for 48 h at 26°C. Where the maize had been crushed prior to being fed to horses, incubation was done directly, without previous superficial disinfection. Mucorales were recovered from 25% of the samples, Penicillium sp from 33% and Fusarium moniliforme from all. Fusarium spp were classified according to Nelson et al (1983).

When feeding of the affected maize was discontinued the clinical signs shown by surviving horses became less severe, but some remained very weak for several weeks.

In 1983 a second episode occurred, affecting a 15-year-old stallion that had been fed for 2 weeks from a fresh, locally produced batch of maize. In this instance the development of the disease was extremely rapid, with death occurring 24 h

*Present address: IEMVT, 10 rue Pierre Curie, 94704, Maisons-Alfort, France.

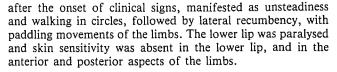

The major lesion found at necropsy was a focus of liquefaction of the white matter in the right cerebral hemisphere (Figure 1). Histological examination revealed, under a normal cortex, extensive colliquative necrosis of the white matter, associated with scattered haemorrhagic foci, and generalised oedema. The Virchow-Robin spaces were infiltrated by red cells, lymphocytes and a few polymorphonuclear leucocytes. Congestive and haemorrhagic lesions were also observed in the liver, mesentery and intestine.

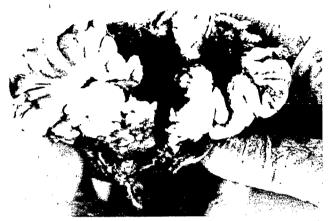

Figure 1. Grossly affected brain of horse with leucoencephalomalacia, showing necrotic lesion in right cerebral hemisphere and dilated lateral ventricle.

Fungi isolated from the crushed maize fed to the horse were various Mucorales and Penicillium sp (10% of seeds), Aspergillus flavus (20%), and F. moniliforme (100%). The conidian production of the Fusarium, after 36 h incubation at 26°C, was estimated at 3 x 107 conidia/g of maize, which indicated massive infestation of the seed.

Fusarium spp are soil fungi that frequently infect maize in New Caledonia, F. moniliforme being very common, while F. graminearum occasionally has also been isolated (Nelson et al 1983). Maize is generally sown in 2 seasons, from November to March, or from April to October. When sowings in the former season are made late the harvest takes place during the cooler months (June to August) period that is particularly conducive to the development of moulds.

In the episodes described maize had been harvested at the end of June and was heavily infested with F. moniliforme. Storage of the crushed seeds in too humid an atmosphere subsequently led to abundant mycelial growth and the production of the toxin responsible for equine leucoencephalomalacia. There are some 10,000 horses in New Caledonia, but until recently relatively few have been fed on maize, hence the prevalence of leucoencephalomalacia has been low. However, the increased keeping of horses for recreational riding and the planned increase in the cultivation of cereals for livestock production may well result in an increase in prevalence. More research is needed on the biology and control of F. moniliforme under New Caledonian conditions and on its toxins

This study was partly supported by Cordet committee funds, (Secretariat d'Etat aux Dom-Tom, Project no. C 78 "Agronomie''). The authors express gratitude to Mrs D. Martin and M. Soyer (Veterinary Medicine, New Caledonia), D. Richard and P. Perreau (IEMVT, Maisons-Alfort), M. Lebars (INRA, France), Ph Lucet, J. Gueslain and E. Bouchard (IEMVT/ Pasteur Institute, Noumea), Professor Hurtrel (Veterinary School, Maisons-Alfort), E. Plateau (Central Veterinary Laboratory, Paris), M. Debray and M. Gerard (Orstom, Noumea) for their assistance.

Australian Veterinary Journal, Vol. 62, No. 12, December, 1985

Cote: $B \times 5668$

Fonds Documentaire ORSTOM



References

References Badiali, C., Mamdouh, H. A-Y., Radwan, A. I., Hamoy, F. M. and Heldebrandt, P. K. (1968)—*Am. J. vet. Res.* 29: 20. Biester, H. E. and Schwarte, L. H. (1939)—*N. Am. Vet.* 20: 17. Iwanoff, X, Chang-Kuo, Y. and Shin-Chien, F. (1957)—*Arch. exp. Vet. Med.* 11: 1035. Kellerman, T. S., Marasas, W. F. O., Pienaar, J. G. and Naude, T. W. (1972)—*Onderstepoort J. vet. Res.* 39: 205. Magnol, J. P., Le Bars, J. and Quere, J. P. (1983)—*Rev. Med. vet.* 134: 297. Marasas, W. F. O., Kellerman, T. S., Pienaar, J. G. and Naude, T. W. (1976)—*Onderstepoort J. vet. Res.* 43: 113. Nelson, P. E., Toussoun, T. A. and Marasas, W. F. O. (1983)— *Fusarium Species*, Pennsylvania State University Press, University Park, Pennsylvania. Park, Pennsylvania.

Nyack, B. and Padmore, C. L. (1983)—*Eq. Practice* 5: 33.
Pienaar, J. G., Kellerman, T. S. and Marasas, W. F. O. (1981)—*J. s. afr. vet. med. Ass.* 52: 21.
Rodriguez, J. A. (1945)—*An. Soc rur. Argent.* 69: 305.
Wilson, B. J. and Maronpot, R. R. (1971)—*Vet. Rec.* 88: 484.

(Accepted for publication 1 July 1985)

Australian Veterinary Journal, Vol. 62, No. 12, December, 1985

423