

4-1-2021

The Limping Child

Bob Wiley, MD

Follow this and additional works at: <https://jdc.jefferson.edu/fmlectures>

 Part of the [Family Medicine Commons](#), [Pediatrics Commons](#), and the [Primary Care Commons](#)

[Let us know how access to this document benefits you](#)

This Article is brought to you for free and open access by the Jefferson Digital Commons. The Jefferson Digital Commons is a service of Thomas Jefferson University's [Center for Teaching and Learning \(CTL\)](#). The Commons is a showcase for Jefferson books and journals, peer-reviewed scholarly publications, unique historical collections from the University archives, and teaching tools. The Jefferson Digital Commons allows researchers and interested readers anywhere in the world to learn about and keep up to date with Jefferson scholarship. This article has been accepted for inclusion in Department of Family & Community Medicine Presentations and Grand Rounds by an authorized administrator of the Jefferson Digital Commons. For more information, please contact: JeffersonDigitalCommons@jefferson.edu.

THE LIMPING CHILD

Bob Wiley, PGY-2

April 1, 2021

DISCLOSURES

- None



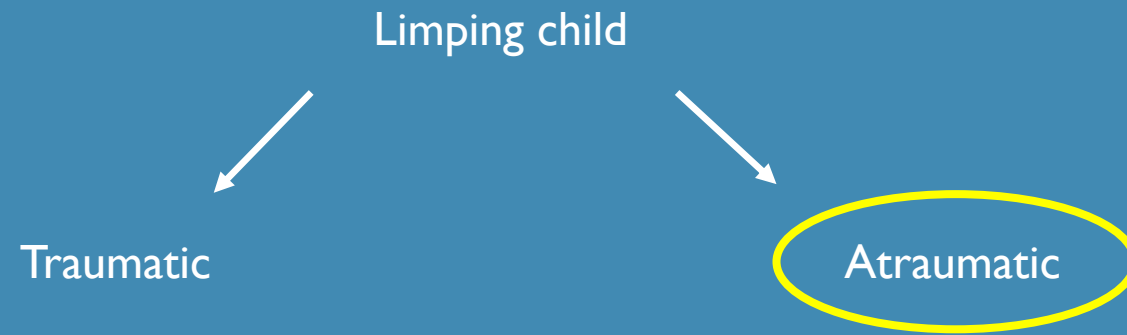

LEARNING OBJECTIVES

- Review the definition of limp
- Describe the approach to initial evaluation of a limping child, including key items in the history and physical exam
- Appreciate the broad differential that one must keep when evaluating a limping child
- Understand the different types of limp and how they can be used to formulate a differential
- Recognize red flag signs and symptoms which require more urgent evaluation
- Use cases to demonstrate some of the common presentations that are seen by the GP

WHAT WE WILL NOT COVER

- Fractures or other traumatic causes of limp
- Every possible etiology of atraumatic limp
- In-depth discussion of treatment plans
- Normal gait biomechanics
- Gait assessment

LIMP DEFINITIONS

- An abnormality in gait that is caused by pain, weakness, or deformity
- Any deviation from normal age-appropriate gait pattern



The limping child: epidemiology, assessment and outcome

S. U. Fischer, T. F. Beattie

Published Online: 1 Nov 1999 | <https://doi.org/10.1302/0301-620X.81B6.0811029>

PDF/EPUB



Tools



Share

We investigated the epidemiology, assessment and outcome of acute atraumatic limp in 243 children under the age of 14 years presenting to a paediatric accident and emergency department (AED) over a period of six months. Data were collected at presentation and medical notes were re-examined after 18 to 21 months.

The incidence of limp was 1.8 per thousand. The male:female ratio was 1.7:1 and the median age 4.35 years. Limp was mainly right-sided (54%) and painful (80%); 33.7% of the children had localised pain in the hip. A preceding illness was found in 40%. The main diagnosis was 'irritable hip'/transient synovitis (39.5%); Perthes' disease accounted for 2%. Most patients (77%) were managed entirely in the AED.

Acute atraumatic limp is a common problem in children presenting to the AED. Most can be safely managed there if guidelines are followed and will have a benign outcome. Further studies are needed to identify the role of preceding illness in the aetiology of acute atraumatic limp.

RED FLAGS

- Fever
- Severe pain
- Severely limited ROM
- Refusal to bear weight
- Focal bony tenderness
- Recurrent nighttime pain

Life-threatening and common causes of limp in children

Life-threatening and other emergency conditions
■ Bacterial (septic) arthritis
■ Compartment syndrome
■ Developmental dysplasia of the hip
■ Infections with referred pain to the lower extremities*
■ Malignancy [¶]
■ Occult fracture (child abuse)
■ Osteomyelitis
■ Pyomyositis
■ Slipped capital femoral epiphysis
■ Spontaneous hemarthrosis (hemophilia)
■ Testicular torsion
■ Vasooclusive crisis (sickle cell disease)
Common conditions
■ Acute myositis (benign myositis of childhood)
■ Infection such as cellulitis, cutaneous abscess, or perirectal abscess
■ Fracture
■ Lyme arthritis (endemic regions)
■ Osteochondrosis ^Δ
■ Plantar wart
■ Soft tissue injury [◊]
■ Traction apophysitis [§]
■ Transient synovitis
Other conditions
■ Idiopathic avascular necrosis of the hip (Legg-Calvé-Perthes disease)
■ Joint hypermobility syndrome
■ Neuromuscular disease [⌘]
■ Nonmalignant tumors
■ Oligoarticular juvenile idiopathic arthritics and other rheumatic diseases
■ Osteochondritis dissecans
■ Other bone conditions [*]
■ Other inflammatory arthritis [†]
■ Somatic syndrome disorder (conversion disorder)
■ Spinal column conditions ^{**}
■ Stress fractures

IT ALL STARTS WITH A GOOD HISTORY

- Age
- Acuity
- Recent trauma history
- Describe the limp
- Presence of pain
 - PQRST
- Chronic medical conditions
- FHx
- Baseline level of activity
 - Participation in sports
- Presence of other symptoms:
 - Constitutional symptoms (ie: Fever, night sweats)
 - Rash
- Recent illnesses
- Current medications
 - Abx? Immunosuppressants?

The location of pain does not necessarily reflect the location of pathology.

PHYSICAL EXAM

- Vitals, BMI
- General appearance
- Resting Limb position
- Palpate both legs
 - focal tenderness
 - masses
- Hips, Knees, Ankles
- Feet
- Spine, Back
- Nervous system → gait exam
- Abdomen, Pelvis
- GU
- Skin → areas of erythema, swelling, or deformity

PHYSICAL EXAM PEARLS

- Have parent/caregiver take them for a walk
 - Refusing to walk or stand → don't force it
- Examine area of pain last
- Inspect the child's shoes
- Examine both sides every time

TYPES OF LIMP

- Antalgic (most common)
 - Trendelenburg
 - Toe-walking
 - Steppage
 - Stooping
 - Vaulting

Trendelenburg gait in a boy with slipped capital femoral epiphysis (SCFE)

A. Normal

B. Affected



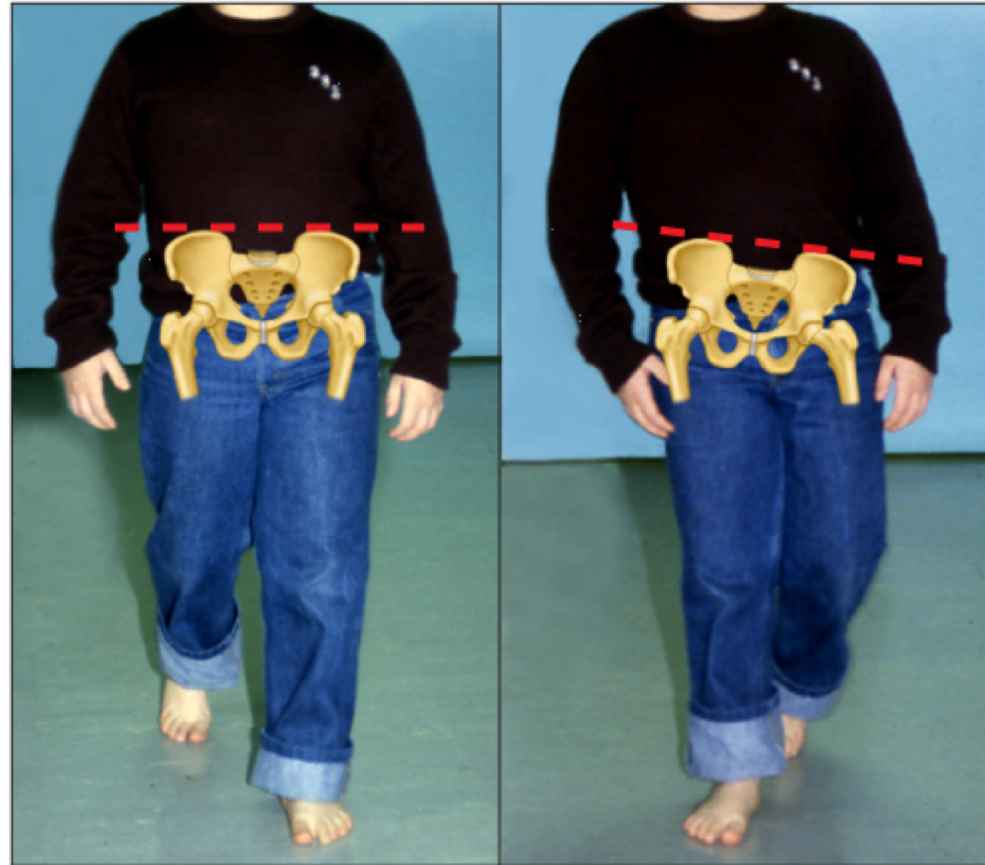

(A) When stepping on the unaffected side, the pelvis remains level.

(B) When stepping on the affected side, the pelvis tilts downward toward the unaffected side, and there is a subtle shift of the torso.

Courtesy of William Phillips, MD.

Causes of limp by gait abnormality in children

Type of limp	Characteristics	Possible etiology
Antalgic gait	Most common; short-stance phase caused by pain in the weight-bearing extremity	Fracture (including toddler or Salter I fracture), unilateral slipped capital femoral epiphysis, apophysitis, soft tissue injury, transient synovitis, osteomyelitis, septic or other arthritis, foot foreign body, osteochondritis dissecans, hemarthrosis, vasoocclusive crisis, benign or malignant tumor, painful foot lesions (eg, plantar wart, hand-foot-mouth disease, or immunoglobulin A vasculitis [Henoch-Schönlein purpura])
Trendelenburg gait	Downward pelvic tilt during the swing phase caused by weakness or spasm in the contralateral gluteus medius muscle	Legg-Calvé-Perthes, unilateral slipped capital femoral epiphysis (moderate to severe chronic slip), or developmental dysplasia of the hip
Steppage gait	Seen with a foot drop; presents with exaggerated hip and knee flexion during the swing phase to clear the dropped foot from the floor	Neurologic diseases which cause loss of dorsiflexion of the ankle
Toe-walking gait	Child walks on his/her toes caused by heel pain or by increased flexor muscle tone in the lower leg	Mild cerebral palsy, Sever disease, heel foreign body, idiopathic, tethered spinal cord
Vaulting gait	The knee is hyperextended and locked at the end of the stance phase of the gait and the child vaults over the extremity	Limb length discrepancy or abnormal knee mobility
Stooping gait	Patient shuffles with hip flexed due to irritation of the psoas muscle by intraabdominal inflammation	Appendicitis, pelvic inflammatory disease, psoas muscle abscess

For a description of the normal pediatric gait cycle, refer to UpToDate topics on limp in children.

Causes of limp in children by location of abnormality

Lower extremity (bone)	Lower extremity (soft tissue)
Osteomyelitis	Contusion (superficial or deep [muscle])
Fracture, including occult fracture (child abuse) and stress fracture	Muscle strain
Traction apophysitis	Ligament sprain
Sinding-Larsen-Johansson disease (inferior patella)	Tendinopathy
Sever disease (calcaneus)	Compartment syndrome
Osgood-Schlatter disease (tibial tuberosity)	Benign acute myositis
Iselin disease (base of the 5th metatarsal)	Foot injury (foreign body, blisters, puncture wound, abrasions, or lacerations)
Osteochondrosis	Hand, foot, and mouth disease (painful vesicles on the plantar foot)
Freiberg disease (head of the 2nd metatarsal)	Intramuscular vaccination
Köhler disease (navicular bone of the foot)	Insect bite or sting (eg, fire ant, bee, wasp, or yellow jacket)
Slipped capital femoral epiphysis	Superficial infection (eg, cellulitis, cutaneous abscess, or perirectal abscess)
Idiopathic avascular necrosis of the hip (Legg-Calvé-Perthes disease)	Pyomyositis
Benign and malignant tumors	Spinal column
Leukemia	Spondylolysis and spondylolisthesis
Metastatic neuroblastoma	Closed spinal dysraphism with tethered cord
Osteogenic sarcoma	Herniated vertebral disc
Ewing sarcoma	Spinal epidural abscess
Osteoid osteoma	Discitis
Limb length discrepancy	Skeletal tuberculosis (Pott disease)
Pathologic varus (bow legs)	Neuromuscular
Pathologic valgus (knock knees)	Cerebral palsy
Tarsal coalition	Peripheral neuropathy
Torsional deformities	Muscular dystrophy
Vasculocclusive crisis (sickle cell disease)	Myasthenia gravis
Lower extremity (joint)	Tick paralysis
Transient synovitis of the hip	Complex regional pain syndrome (reflex sympathetic dystrophy)
Bacterial (septic) arthritis	Spinal cord tumor
Lyme arthritis (endemic regions)	Intra-abdominal
Osteochondritis dissecans	Appendicitis
Developmental dysplasia of the hip	Pelvic inflammatory disease
Oligoarticular juvenile idiopathic arthritis (JIA) and other rheumatic diseases (eg, systemic lupus erythematosus, systemic JIA)	Pelvic abscess
Immunoglobulin A vasculitis (Henoch-Schönlein purpura)	Psoas abscess
Serum sickness and serum sickness-like reactions	Iliac adenitis
Reactive arthritis	Other
Acute rheumatic fever	Testicular torsion
Joint hypermobility syndrome	Somatic symptom disorder (conversion disorder)
Hemarthrosis (causes include trauma, hemophilia, and, rarely, pigmented villonodular synovitis)	

CASES

CASE #1

KC is a 3 yo Caucasian F with no significant PMH presenting with 2 days of progressively worsening limp. Parents deny history of recent trauma. She has been hesitant to walk for the past 2 days and is now almost entirely refusing to put weight on her left leg. Last night she spiked a temperature of 101.9F which improved somewhat after Tylenol. This morning she barely touched her breakfast. Her mother is concerned that she looks “miserable” and is becoming increasingly irritable. She has had no known sick contacts.

CASE #1

Vitals:

T 101.5F

HR 140

BP 101/54

RR 22

SpO₂ > 97% on RA

Heart Rate (beats/min)			Respiratory Rate (breaths/min)	
Age	Awake	Asleep	Age	Normal
Neonate (<28 d)	100-205	90-160	Infant (<1 y)	30-53
Infant (1-12 mos)	100-190			
Toddler (1-2 y)	98-140	80-120	Toddler (1-2 y)	22-37
Preschool (3-5 y)	80-120	65-100	Preschool (3-5 y)	20-28
School-age (6-11 y)	75-118	58-90	School-age (6-11 y)	18-25
Adolescent (12-15 y)	60-100	50-90	Adolescent (12-15 y)	12-20
Reference: PALS Guidelines, 2015				
Blood Pressure (mmHg)				
Age		Systolic	Diastolic	Systolic Hypotension
Birth (12 h)	<1 kg	39-59	16-36	<40-50
	3 kg	60-76	31-45	<50
Neonate (96 h)		67-84	35-53	<60
Infant (1-12 mos)		72-104	37-56	<70
Toddler (1-2 y)		86-106	42-63	<70 + (age in years × 2)
Preschool (3-5 y)		89-112	46-72	
School-age (6-9 y)		97-115	57-76	
Preadolescent (10-11 y)		102-120	61-80	<90
Adolescent (12-15 y)		110-131	64-83	

CASE #1

Physical Exam

General: Uncomfortable, in moderate distress. Ill-appearing

HEENT: No rhinorrhea. TMs wnl. Pharynx clear, no tonsillar enlargement

CV: Tachy. Warm and well-perfused

Pulm, Abd, Skin exams wnl



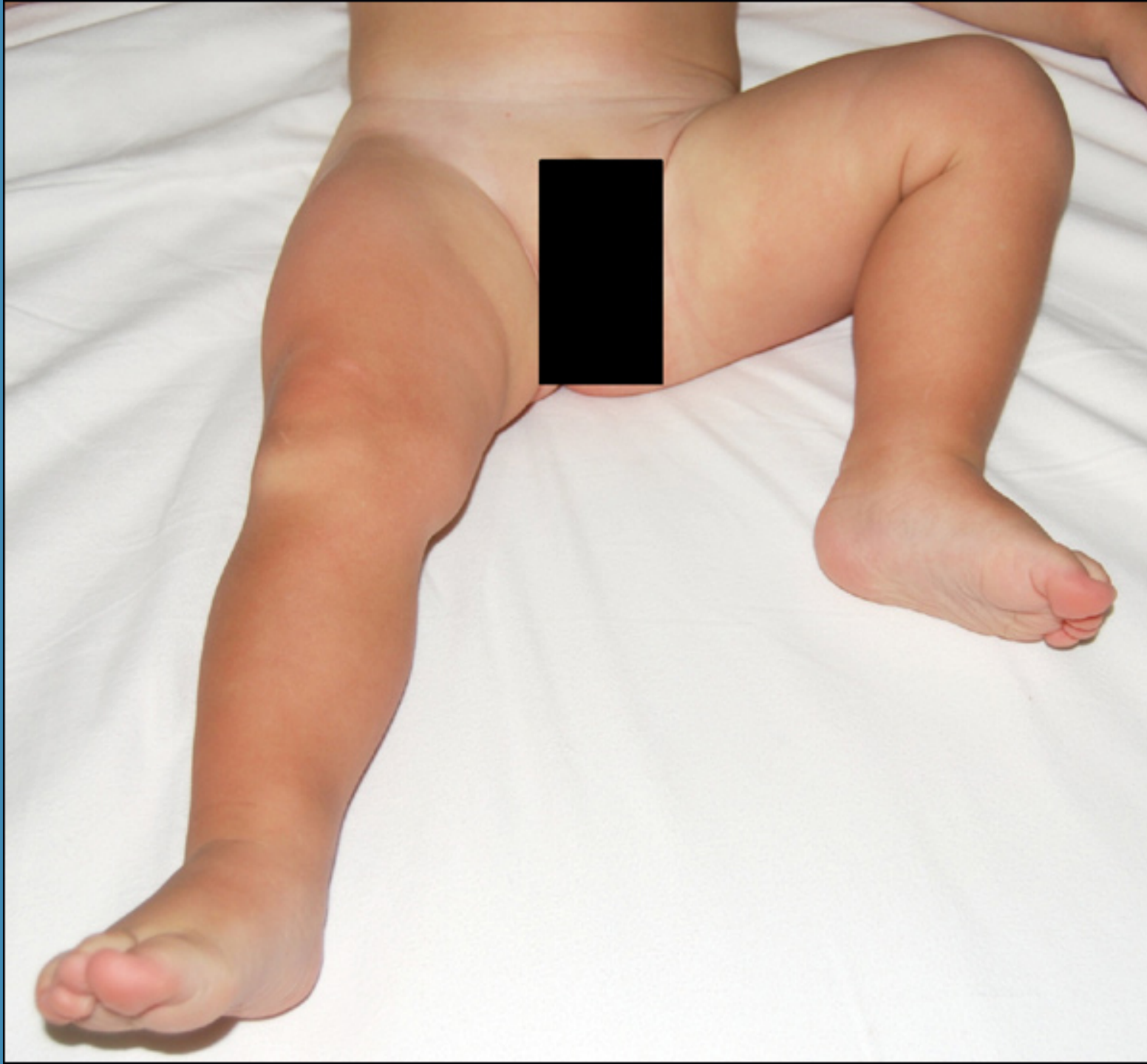

WORKUP?

LABS

WBC 19.2, 82% neutrophils

Hgb 13.6

ESR 57 (Ref: 0-13)

CRP 13 (Ref: 0-0.9)

IMAGING



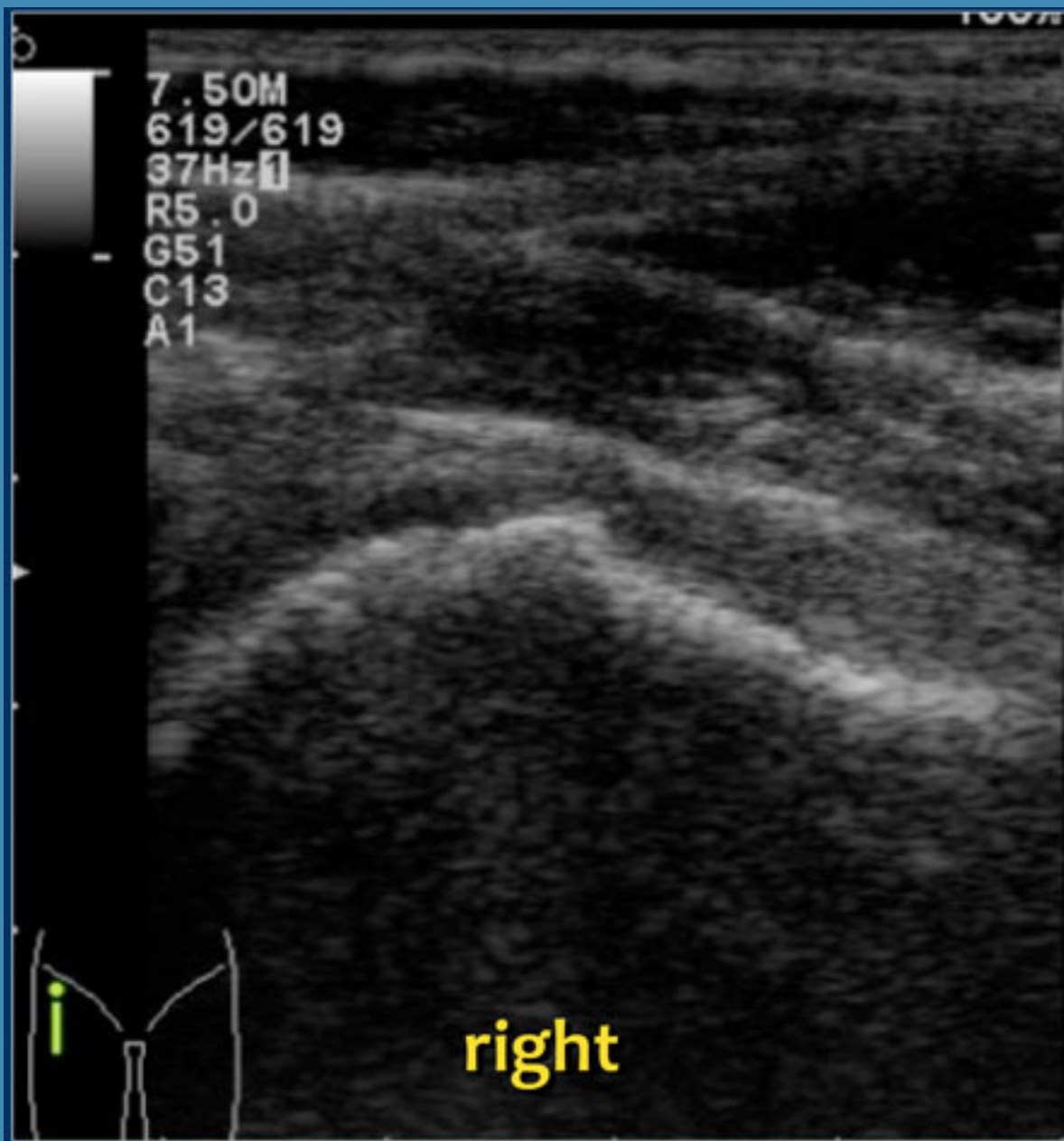

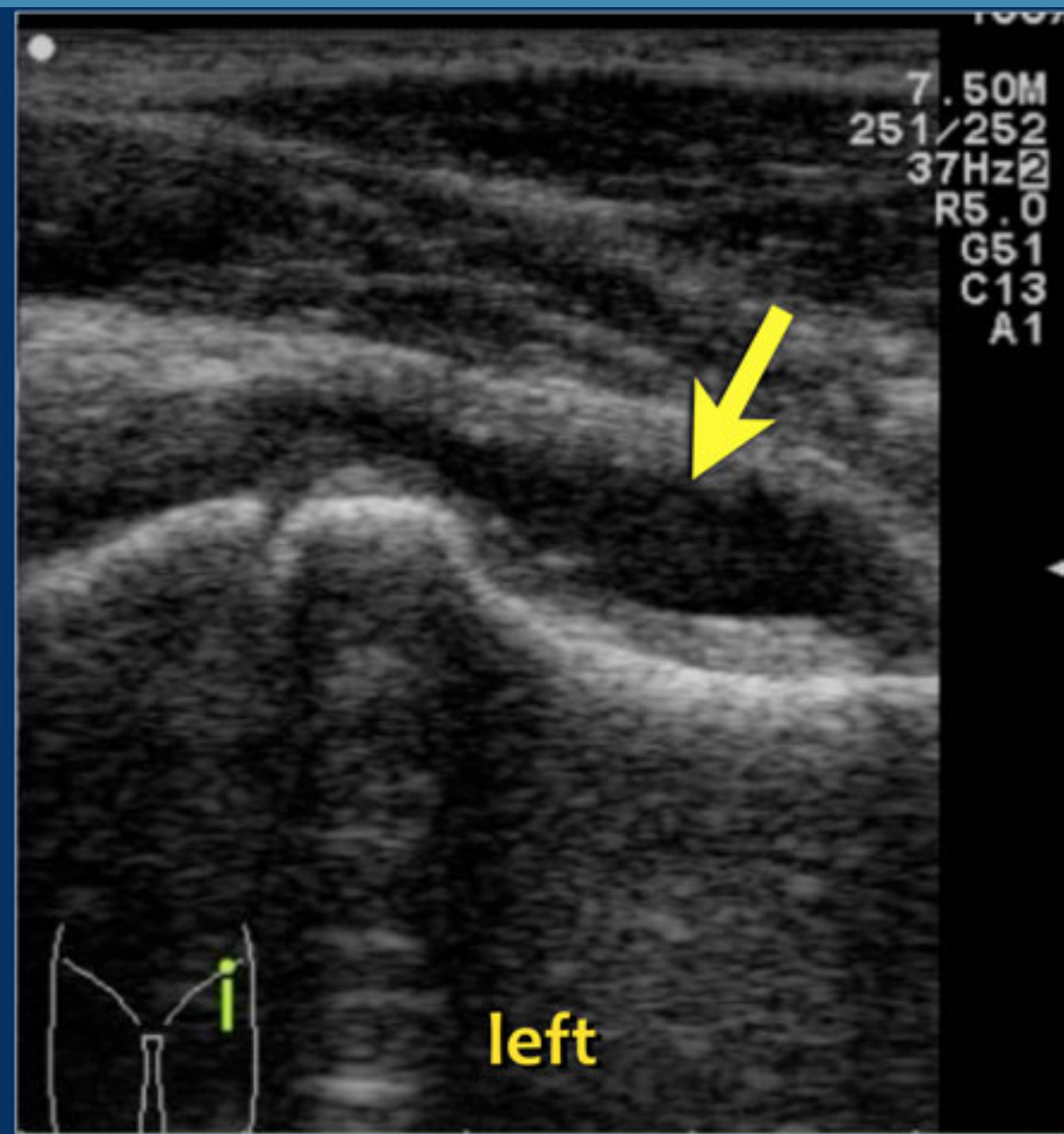

WHAT IS THE MOST LIKELY CAUSE OF
LIMP IN THIS PATIENT?

SEPTIC ARTHRITIS

KC is a 3 yo Caucasian F with no significant PMH presenting with 2 days of progressively worsening limp. Parents deny history of recent trauma. She has been hesitant to walk for the past 2 days and is now almost entirely refusing to put weight on her left leg. Last night she spiked a temperature of 101.9F which improved somewhat after Tylenol. This morning she barely touched her breakfast. Her mother is concerned that she looks “miserable” and is becoming increasingly irritable. She has had no known sick contacts.

SEPTIC ARTHRITIS

- Pathologic invasion of the joint space with subsequent inflammation
- Most often from hematogenous spread
- 90% of cases are monoarticular
- Hips and knees most common

SEPTIC ARTHRITIS

- 1 in 100,000 in developed countries
 - Average age 3-6 yo
 - M > F (2:1)
- Risk factors:
 - Trauma
 - Immunocompromised

SEPTIC ARTHRITIS

- Medical emergency
 - Acute onset (< 48 hrs)
 - Exquisite joint pain, severely limited ROM, refusal to bear weight
 - Fever, malaise, poor appetite, irritability
 - Hip kept flexed, abducted, and externally rotated
-
- Urgent Ortho c/s for synovial fluid aspiration
 - Gram staining, culture, glucose, and cell count

CASE #2

CT is a 6 yo M with no significant PMH presenting with a limp x 1 day. Yesterday evening the patient began complaining of mild L anterior thigh pain. This morning, the pain worsened and patient had difficulty climbing steps. During the afternoon, he would not bear weight on the LLE. Temp at home 100.1 F. Presented to PCP who referred patient to ED for further evaluation.

Patient has been in his usual state of health. Mother denies any recent illnesses. Slightly decreased appetite. Mother notes patient had a fall on the playground 2 weeks ago but otherwise denies trauma.

CASE #2

Vitals:

T 98.7F

HR 96

BP 85/59

RR 26

Spo2 100% on RA

Heart Rate (beats/min)			Respiratory Rate (breaths/min)	
Age	Awake	Asleep	Age	Normal
Neonate (<28 d)	100-205	90-160	Infant (<1 y)	30-53
Infant (1-12 mos)	100-190			
Toddler (1-2 y)	98-140	80-120	Toddler (1-2 y)	22-37
Preschool (3-5 y)	80-120	65-100	Preschool (3-5 y)	20-28
School-age (6-11 y)	75-118	58-90	School-age (6-11 y)	18-25
Adolescent (12-15 y)	60-100	50-90	Adolescent (12-15 y)	12-20
Reference: PALS Guidelines, 2015				
Blood Pressure (mmHg)				
Age		Systolic	Diastolic	Systolic Hypotension
Birth (12 h)	<1 kg	39-59	16-36	<40-50
	3 kg	60-76	31-45	<50
Neonate (96 h)		67-84	35-53	<60
Infant (1-12 mos)		72-104	37-56	<70
Toddler (1-2 y)		86-106	42-63	<70 + (age in years × 2)
Preschool (3-5 y)		89-112	46-72	
School-age (6-9 y)		97-115	57-76	
Preadolescent (10-11 y)		102-120	61-80	<90
Adolescent (12-15 y)		110-131	64-83	



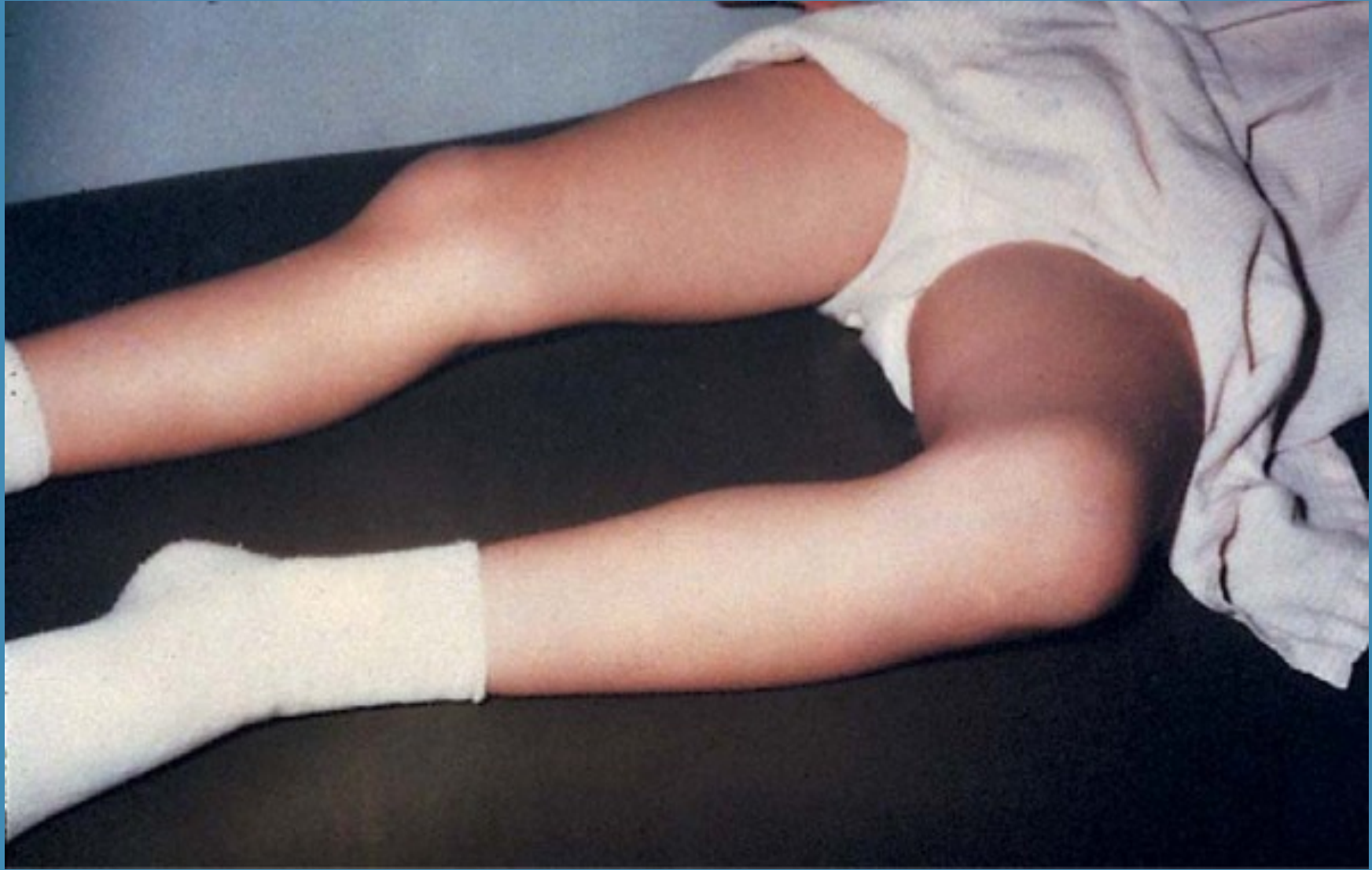

CASE #2

Physical exam:

Gen: NAD, comfortable lying in bed. Overall well-appearing
CV, Pulm, Abd, Back exams all normal.

MSK: Pain elicited in anterior thigh upon L hip flexion. L hip ROM limited by pain, resistant to passive movements. Pain worst with internal rotation. FABER negative. L knee mildly swollen with bruising over the patella. No knee swelling or tenderness, full ROM without pain. R hip and knee with full ROM, no pain.

Gait: Walking on L toes, barely putting weight on LLE

WORKUP?

LABS

WBC 8.8, PMNs 64.7%

Hgb 13.4

CRP 1.3 (Ref: 0-0.9)

ESR 6 (Ref: 0-13)

Lyme negative

IMAGING

XRAY HIP/PELVIS

Image Type: ORIGINALPRIMARY
Image Number: 1
Series Number: 1
Series Description: AP Pelvis (M)
Series Date: 2021-01-19

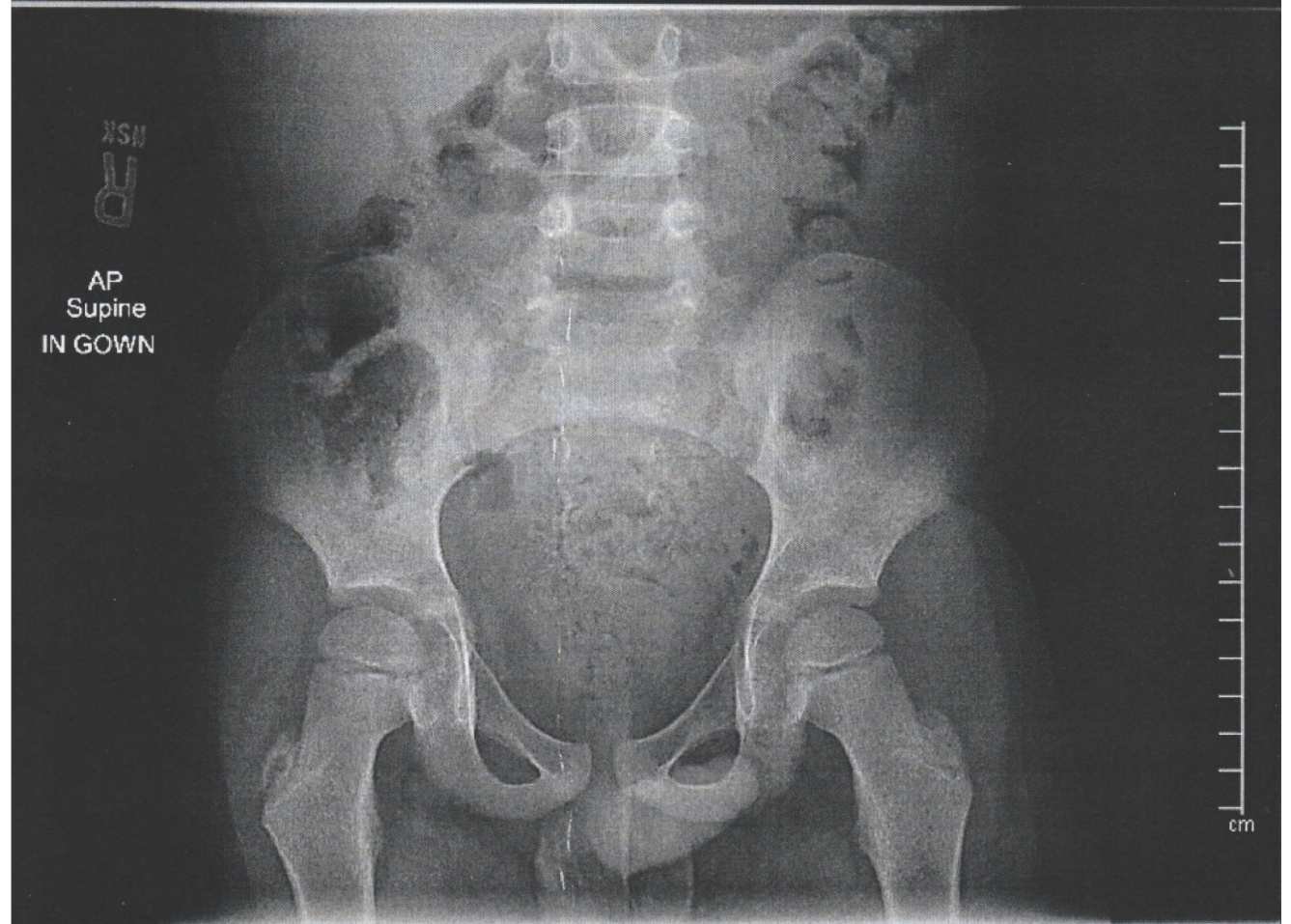

CR
Philips Medical Systems
DigitalDiagnost
70.00 kV : mAs
1720x2361
Window/Level: 32767/16383
Calibration Type: UNKNOWN

XRAY HIP/PELVIS



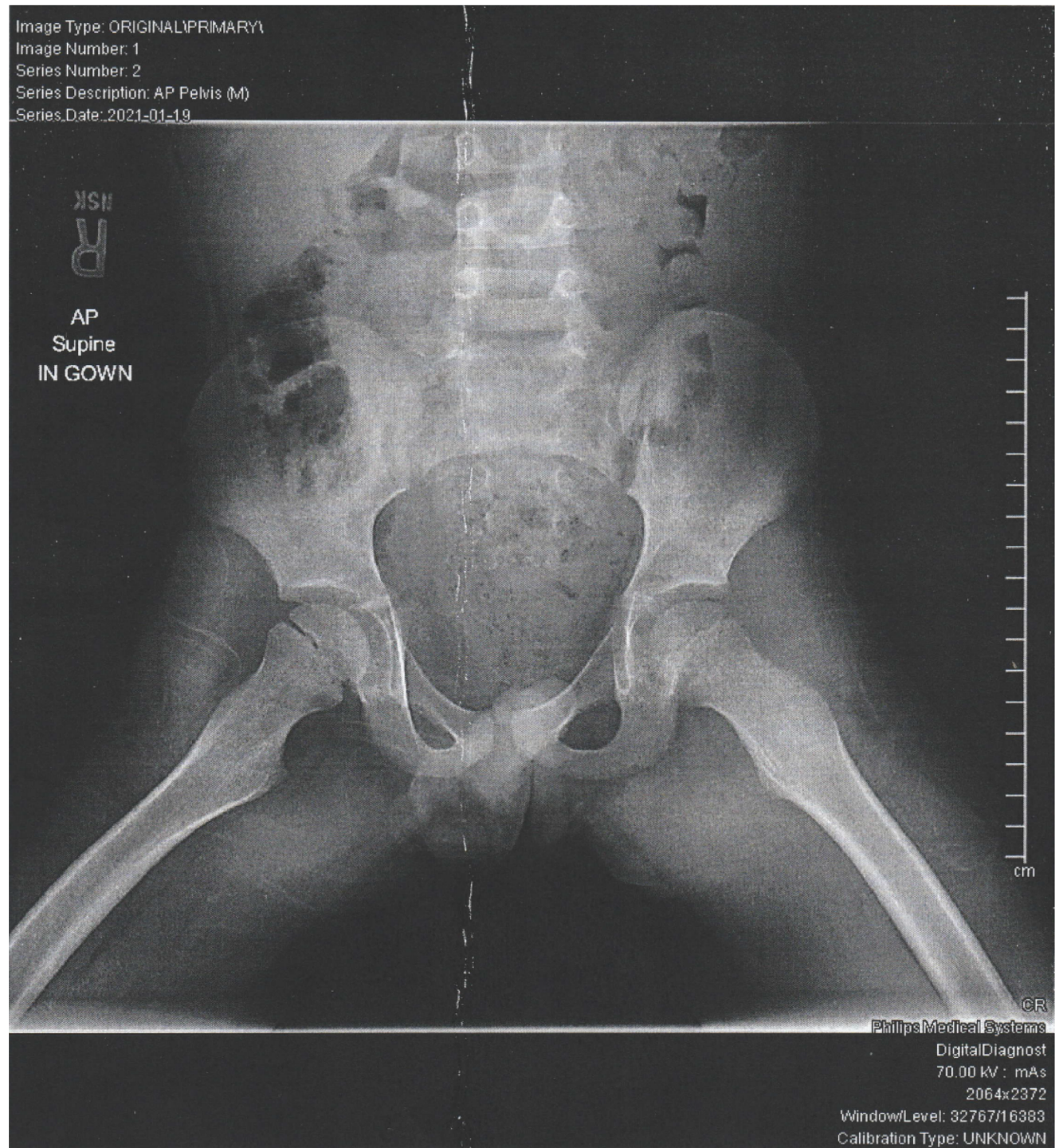

HIP ULTRASOUND



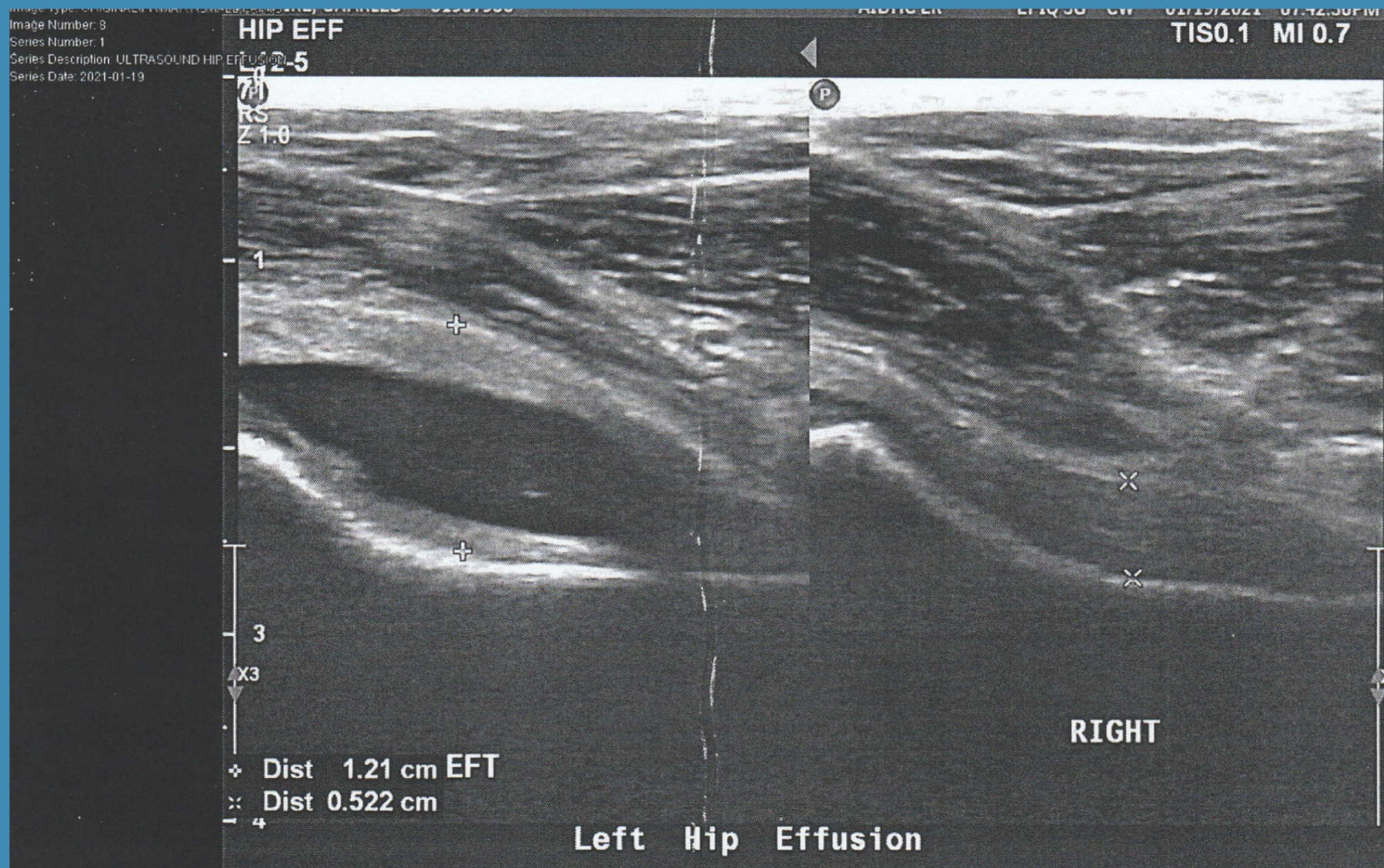

WHAT IS THE MOST LIKELY CAUSE OF
THIS PATIENT'S LIMP?

TRANSIENT SYNOVITIS

CT is a 6 yo M with no significant PMH presenting with a limp x 1 day. Yesterday evening the patient began complaining of mild L anterior thigh pain. This morning, the pain worsened and patient had difficulty climbing steps. During the afternoon, he would not bear weight on the LLE. Temp at home 100.1 F. Presented to PCP who referred patient to ED for further evaluation.

Patient has been in his usual state of health. Mother denies any recent illnesses. Some decreased appetite. Mother notes patient had a fall on the playground 2 weeks ago but otherwise denies trauma.

TRANSIENT SYNOVITIS

- Acute hip pain due to synovial inflammation and joint effusion
- Often unknown etiology, however preceding viral illness common
- Benign, self-limited

TRANSIENT SYNOVITIS

- 3-8 yo
- M > F (2:1)
- 3% of pediatric population
- Risk factors:
 - Recent viral URI
 - Recent GI, GU infections

TRANSIENT SYNOVITIS

- Acute onset (< 48 hrs)
 - Afebrile, non-toxic appearing
 - Mostly unilateral
 - Uncomfortable but able to bear some weight
 - Some ROM
-
- Antalgic gait
 - Hip flexed, abducted, and externally rotated
 - Internal rotation of hip particularly painful

KOCHER CRITERIA

Kocher Criteria	No (0 points)	Yes (1 point)
Non-Weight Bearing	<input type="checkbox"/>	<input type="checkbox"/>
Temp > 38.5° C (101.3° F)	<input type="checkbox"/>	<input type="checkbox"/>
ESR > 40 mm/hr	<input type="checkbox"/>	<input type="checkbox"/>
WBC >12,000 cells/mm ³	<input type="checkbox"/>	<input type="checkbox"/>

Points	Likelihood of Septic Arthritis
0	0.20%
1	3%
2	40%
3	93%
4	99%

TRANSIENT SYNOVITIS

- Conservative management
- Resolution within 1-2 weeks
- For our patient:
 - Kocher score = 0
 - Pain and limp improved after Toradol
 - Discharged home w/ outpatient follow up

CASE #3

ML is a 12 yo Hispanic M with no significant PMH presenting with worsening limp for the past 6 months. He has also noted stable L knee pain during this time. The knee pain is worsened by activity, although he was able to play soccer with his friends yesterday. He cannot recall a specific event that started the pain. No known trauma. He has otherwise been in his usual state of health with no recent illnesses.

CASE #3

Vitals:

AVSS

BMI 33

Physical Exam:

Gen: Well-appearing. Obese

Abd, back, neuro exams normal.

MSK: L knee without obvious swelling. No erythema or joint line tenderness, although there is reproducible tenderness at the proximal tibia. Hip, knee, and ankle with full ROM. Pain elicited with resisted knee extension. No joint laxity.

Gait: Mildly antalgic but intermittently normal

WORKUP?

LABS

IMAGING

L



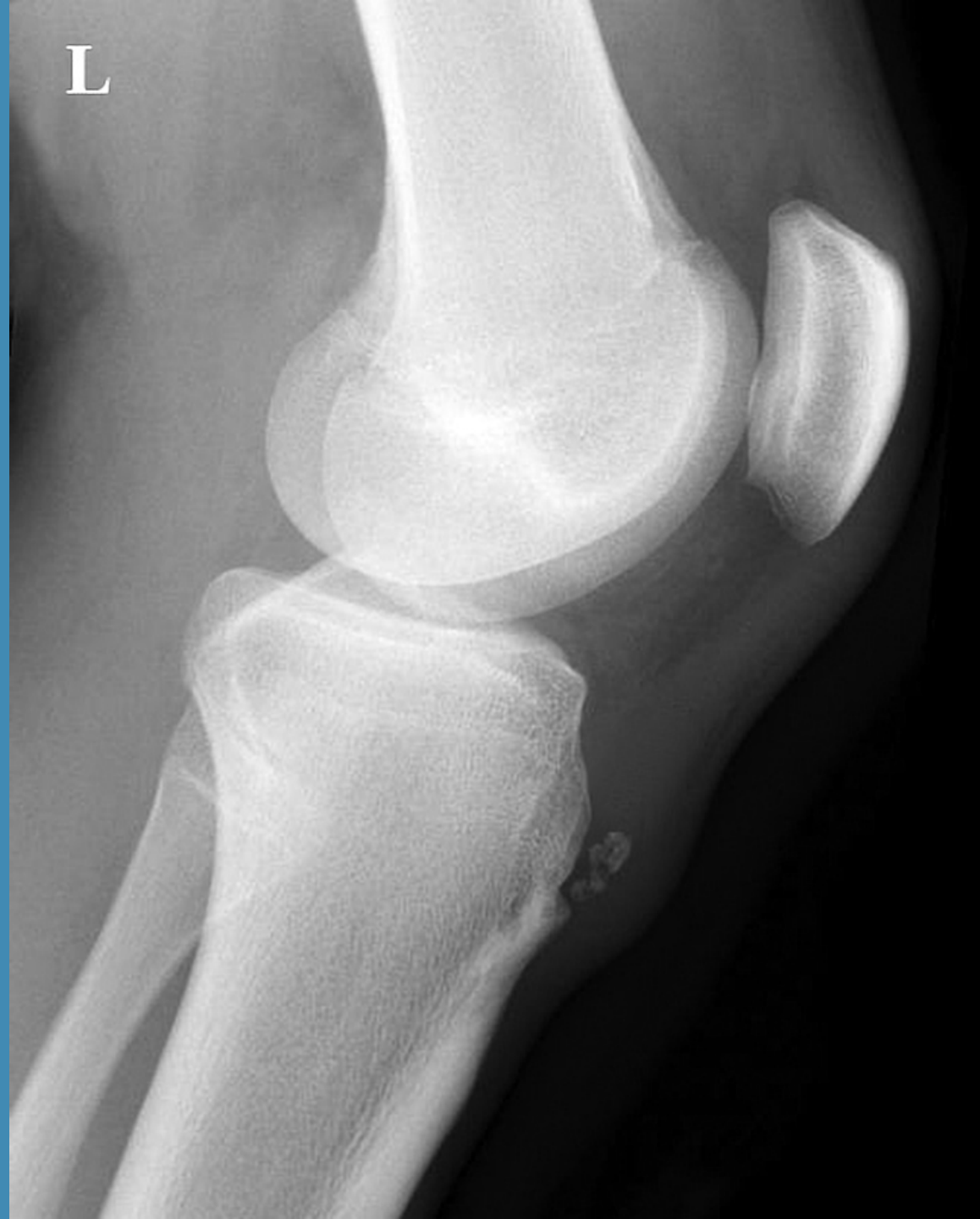

WHAT IS THE MOST LIKELY CAUSE OF
THIS PATIENT'S LIMP?

OSGOOD-SCHLATTER DISEASE

ML is a 12 yo Hispanic M with no significant PMH presenting with worsening limp for the past 6 months. He has also noted stable L knee pain during this time. The knee pain is worsened by activity, although he was able to play soccer with his friends yesterday. He cannot recall a specific event that started the pain. No known trauma. He has otherwise been in his usual state of health with no recent illnesses.

OSGOOD-SCHLATTER DISEASE

- Apophysitis of the tibial tuberosity
- Overuse injury
- Pain worsened by activity (running, jumping) or kneeling.
Improved with rest
- Swelling and focal tenderness at tibial tuberosity
- Clinical diagnosis





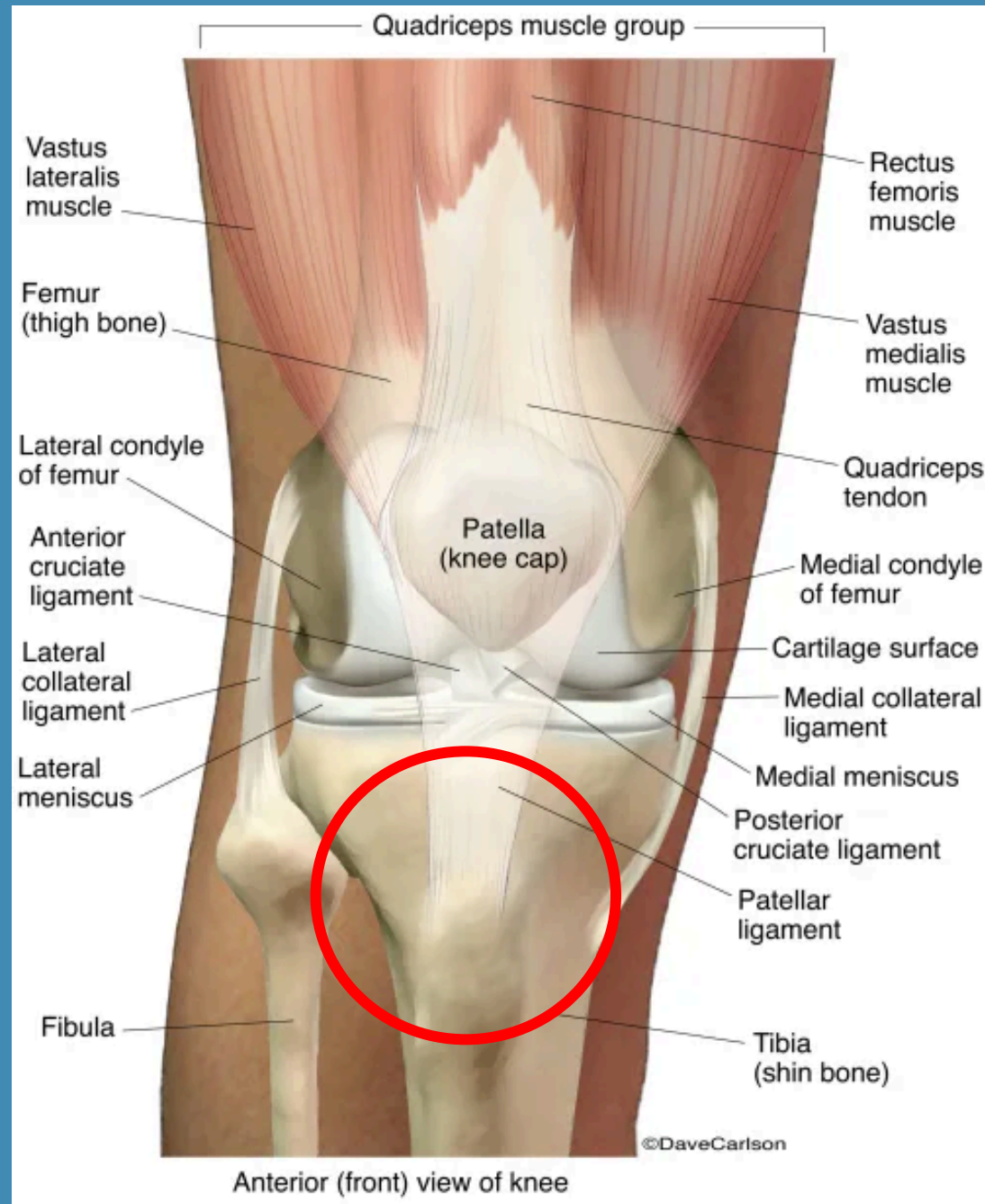

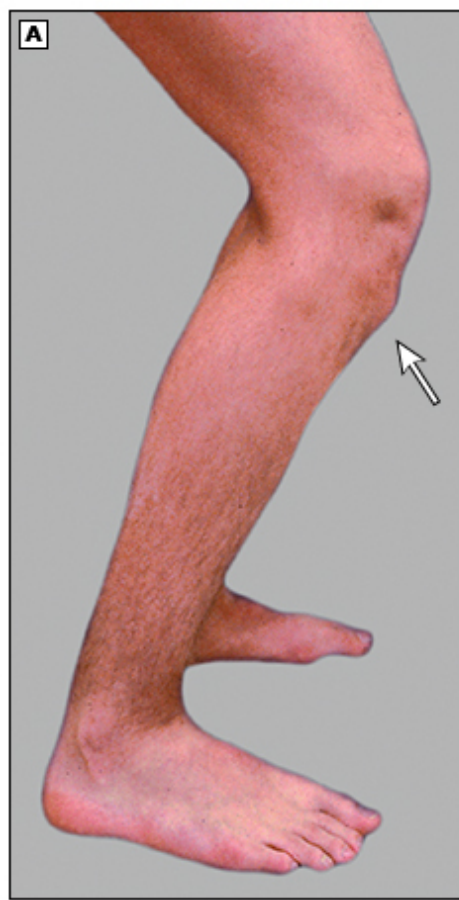

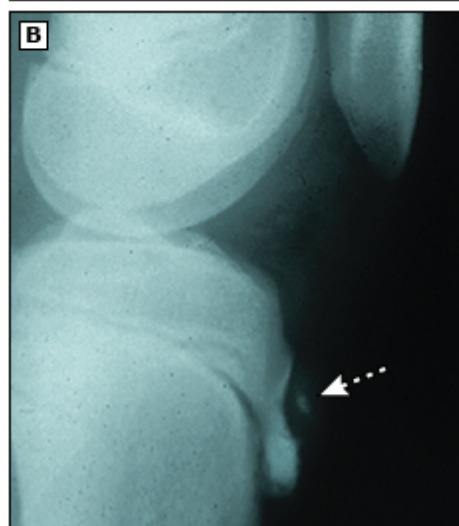

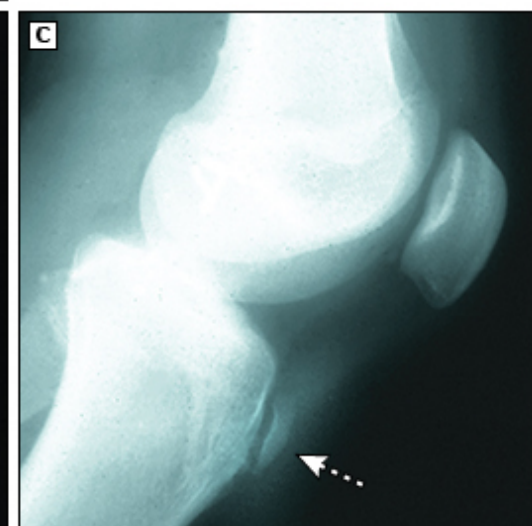

OSGOOD-SCHLATTER DISEASE

- Age 8-15 yo
- Occurs in up to 20% of active athletes
- Bilateral in 20-30%

OSGOOD-SCHLATTER DISEASE

- Self-limited
- Conservative management
 - Rest/activity modification
 - Ice
 - NSAIDs
 - Maybe some PT
 - Lidocaine injection or Surgery for refractory cases
- Symptoms may wax and wane x 12-18 months before complete resolution

CASE #4

FM is a 15 yo Caucasian F with a history of Asthma who presents with an intermittent limp for the past 2-3 months. She plays lacrosse for her high school and tells you she began having R knee pain after running into one of the opposing players during a game a few months ago. Since that time she has had a deep, aching pain on the upper part of her R knee. This is associated with minor swelling. The pain is worsened slightly by activity but she notices it even while sitting and watching TV. Occasionally the pain has awakened her from sleep. She notes that she sometimes feels “warm” but has not checked her temperature at home. She continues to play lacrosse but now becomes more quickly fatigued.

CASE #4

Vitals:

Afebrile, VSS

Physical exam:

Gen: Mildly uncomfortable

CV, Pulm, Abd, Neuro, Back exams all normal

MSK: L hip and knee exams normal. R hip with full ROM, no pain with log roll. R knee without effusion or joint line tenderness. No laxity. Full ROM. Focal area of swelling and tenderness approx 5 cm superior to superior pole of patella. No overlying erythema.

WORKUP?

LABS

WBC 5.6

Hgb 10.9

ESR, CRP wnl

LDH 412 (Ref: 110-283 U/L)

Alk Phos 503 (Ref: 82-331 U/L)

IMAGING







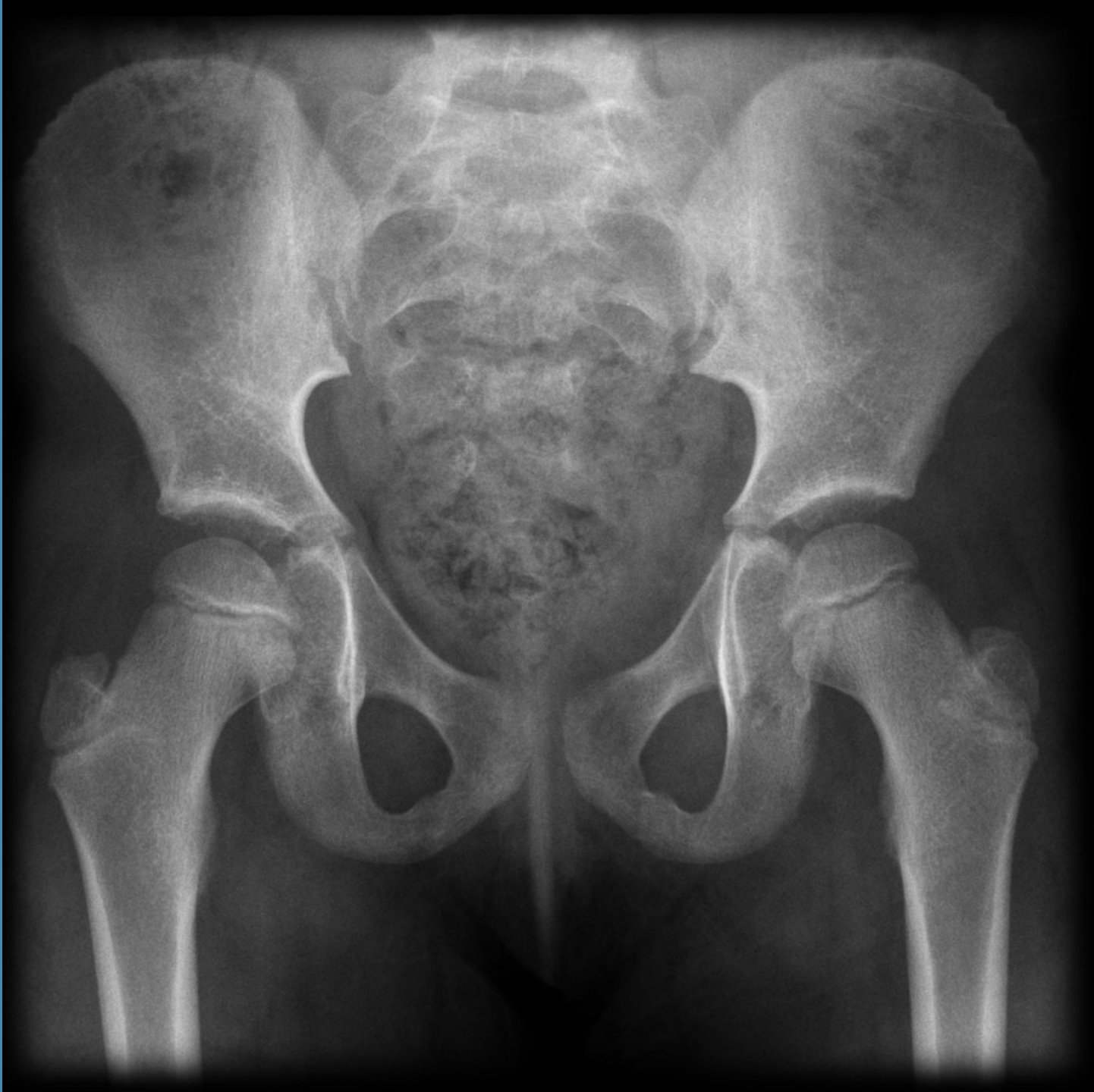

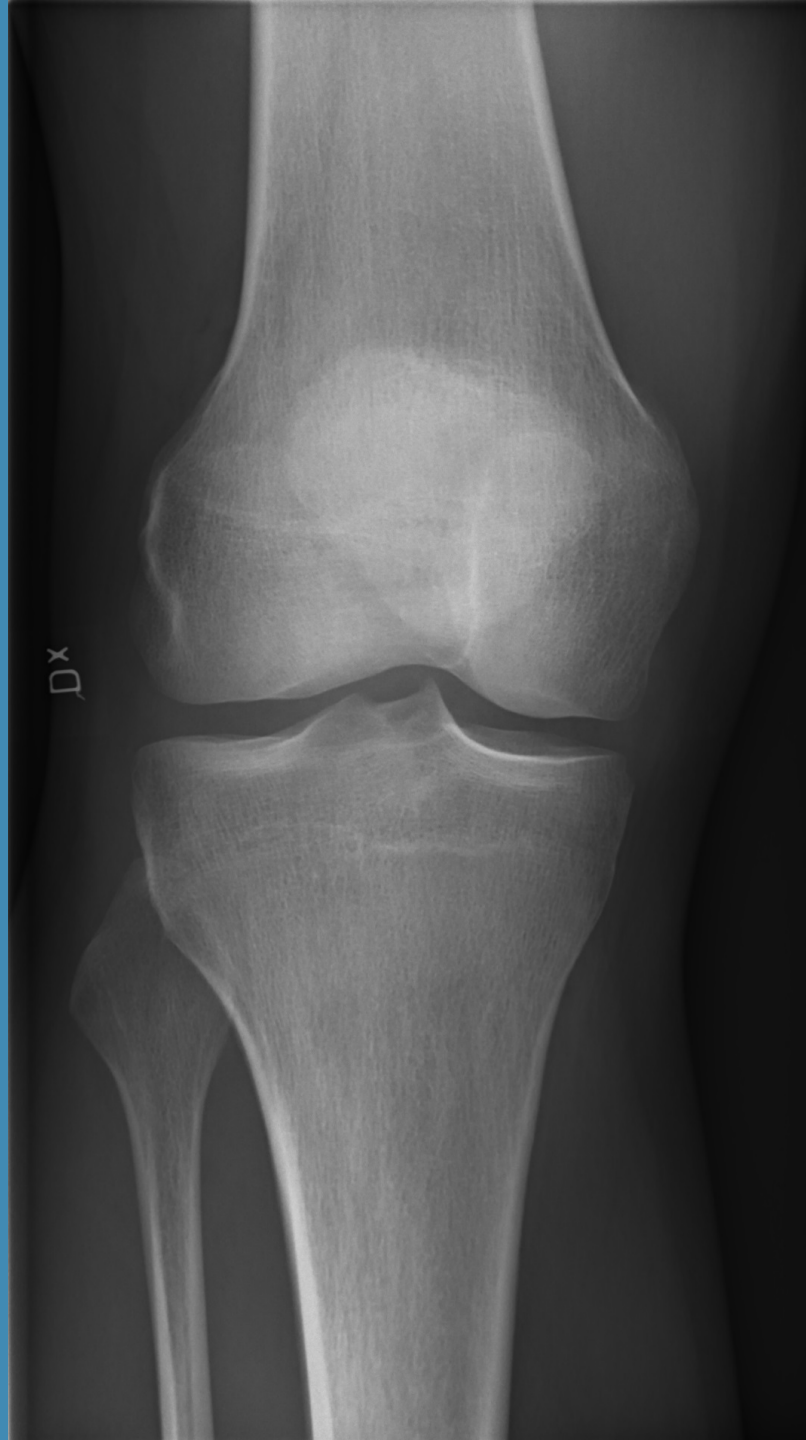

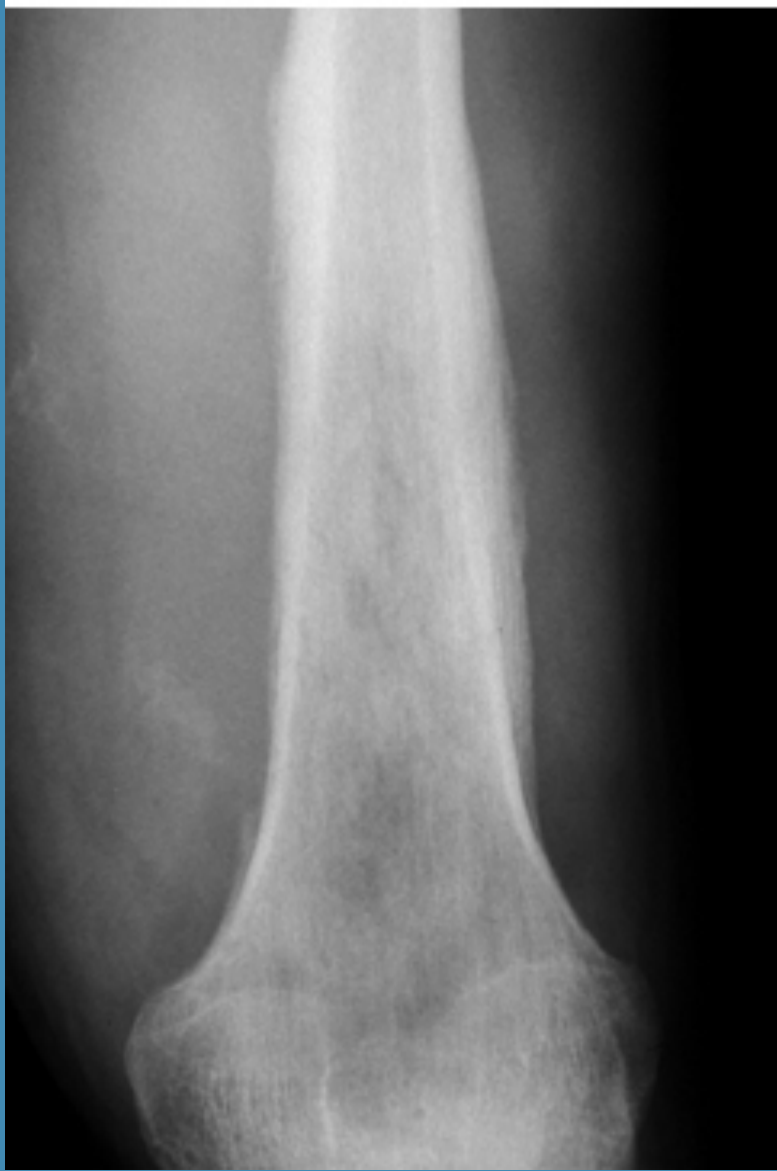

AP



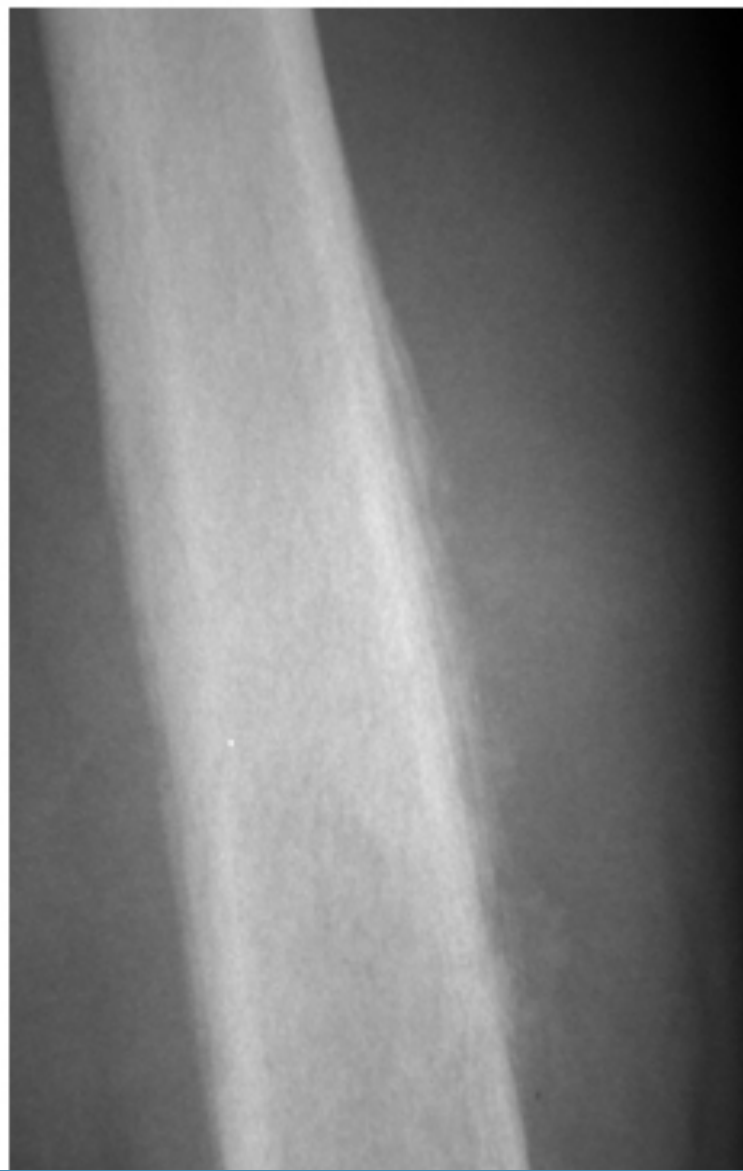

Lateral



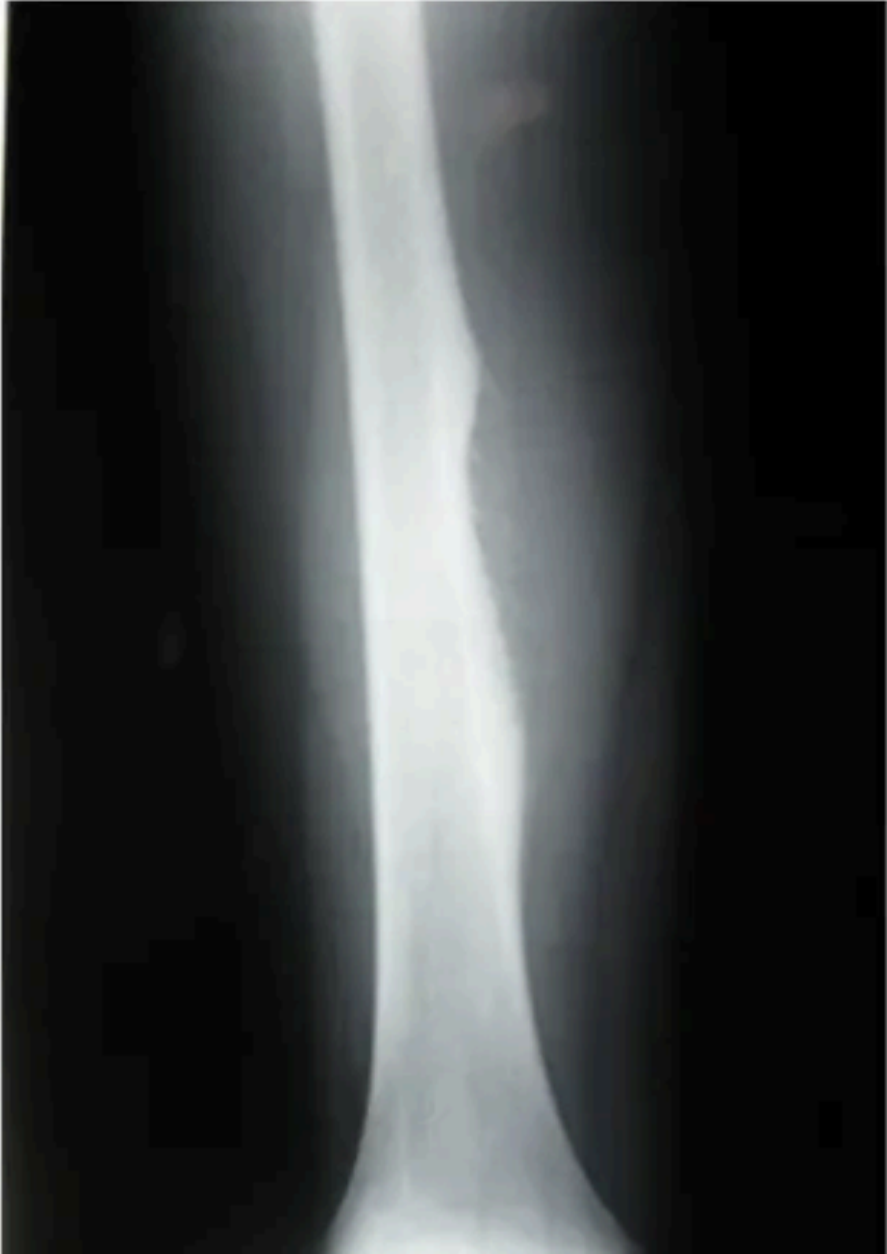

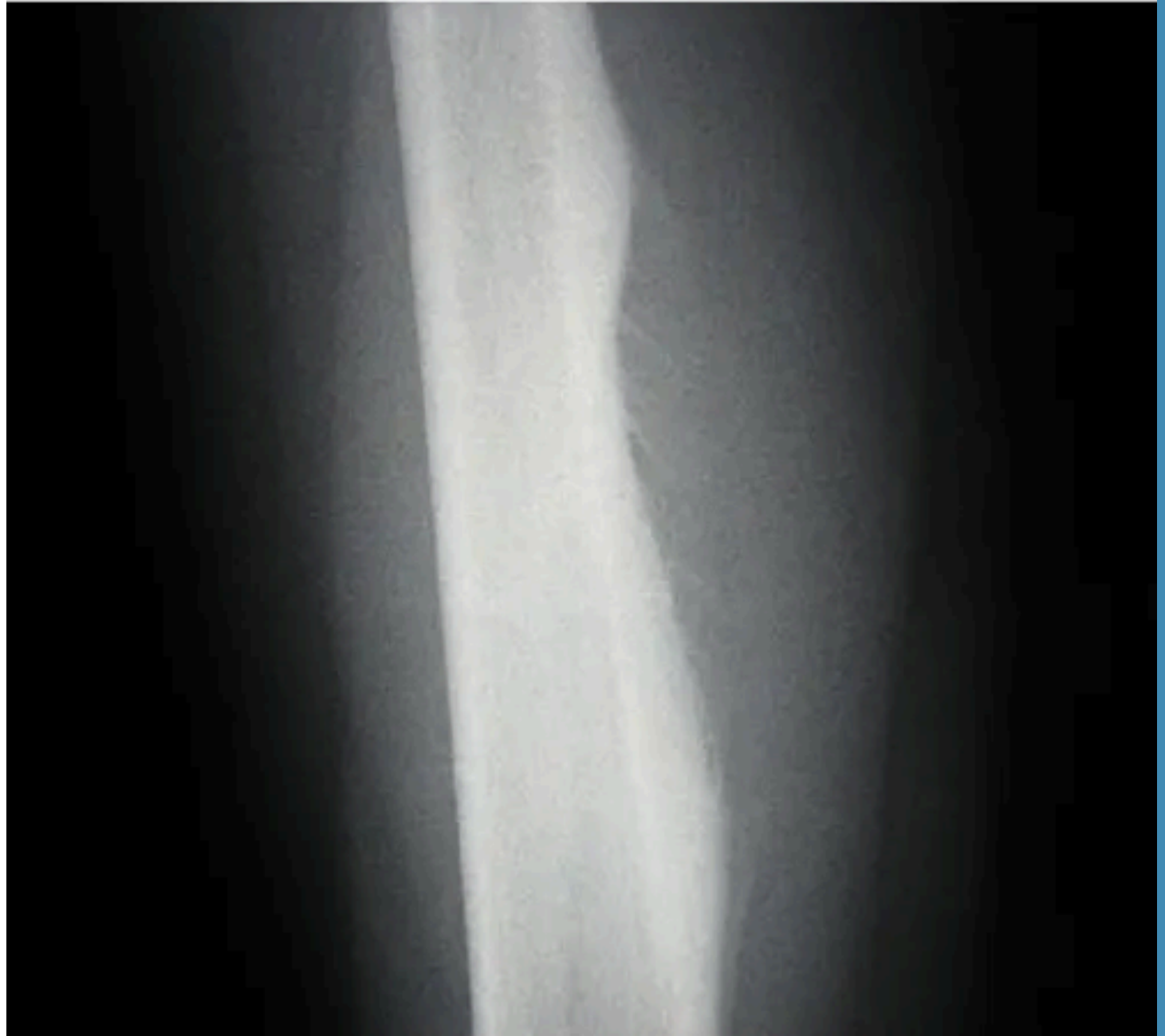

WHAT IS THE MOST LIKELY CAUSE OF
THIS PATIENT'S LIMP?

EWING SARCOMA

FM is a 15 yo Caucasian F with a history of Asthma who presents with an intermittent limp for the past 2-3 months. She plays lacrosse for her high school and tells you she began having R knee pain after running into one of the opposing players during a game a few months ago. Since that time she has had a deep, aching pain on the upper part of her R knee. This is associated with minor swelling. The pain is worsened slightly by activity but she even notices it while sitting and watching TV. Occasionally the pain has awakened her from sleep. She notes that she sometimes feels “warm” but has not checked her temperature at home. She continues to play lacrosse but now becomes more quickly fatigued.

EWING SARCOMA

- *EWSR1-FL11* caused by t(11,22)
 - Present in 85% of cases
- 2-3 per 1,000,000
- Accounts for:
 - 2.6% of pediatric cancers
- Can occur in any bone
 - Pelvis, long bones, chest wall, spine

EWING SARCOMA

- Localized bone pain at rest or at night → malignancy
 - Fever, fatigue, weight loss, night sweats
 - LDH, Alk Phos as prognostic indicators
-
- MRI +/- PET, biopsy, refer to Oncology

CASE #5

JV is a 14 yo Hispanic M with a history of Obesity and Hypothyroidism presenting with a persistent limp. The limp has been present for about 1 month and is associated with a dull, aching pain in his R groin radiating to his R anterior thigh. The patient denies any traumatic event. Activities such as walking and jumping make the pain worse. He denies any recent illness and otherwise feels well.

CASE #5

Vitals:

AVSS

BMI 32

Physical Exam:

Gen: Comfortable lying in bed. NAD
CV, Pulm, Abd, Back exams all normal.

MSK: Log roll on R weakly positive.
Decreased ROM on internal rotation
and hip flexion. Weakness on R hip
abduction. + Drehmann Sign. R knee
exam normal.

Gait: Antalgic gait with shortened
stance phase on the R. Able to bear
weight. Excessive tilting of the torso to
the R when planted with R foot



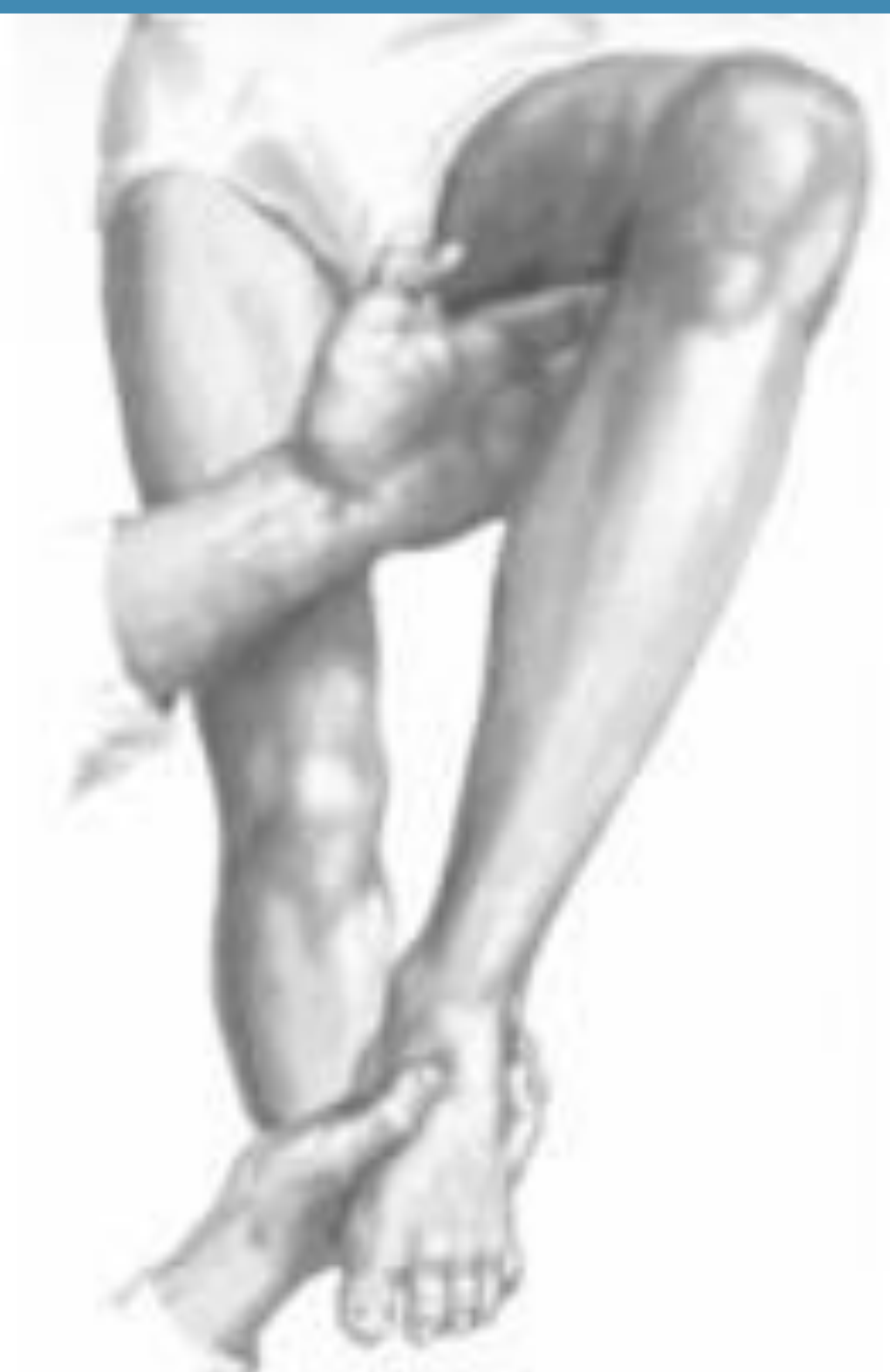

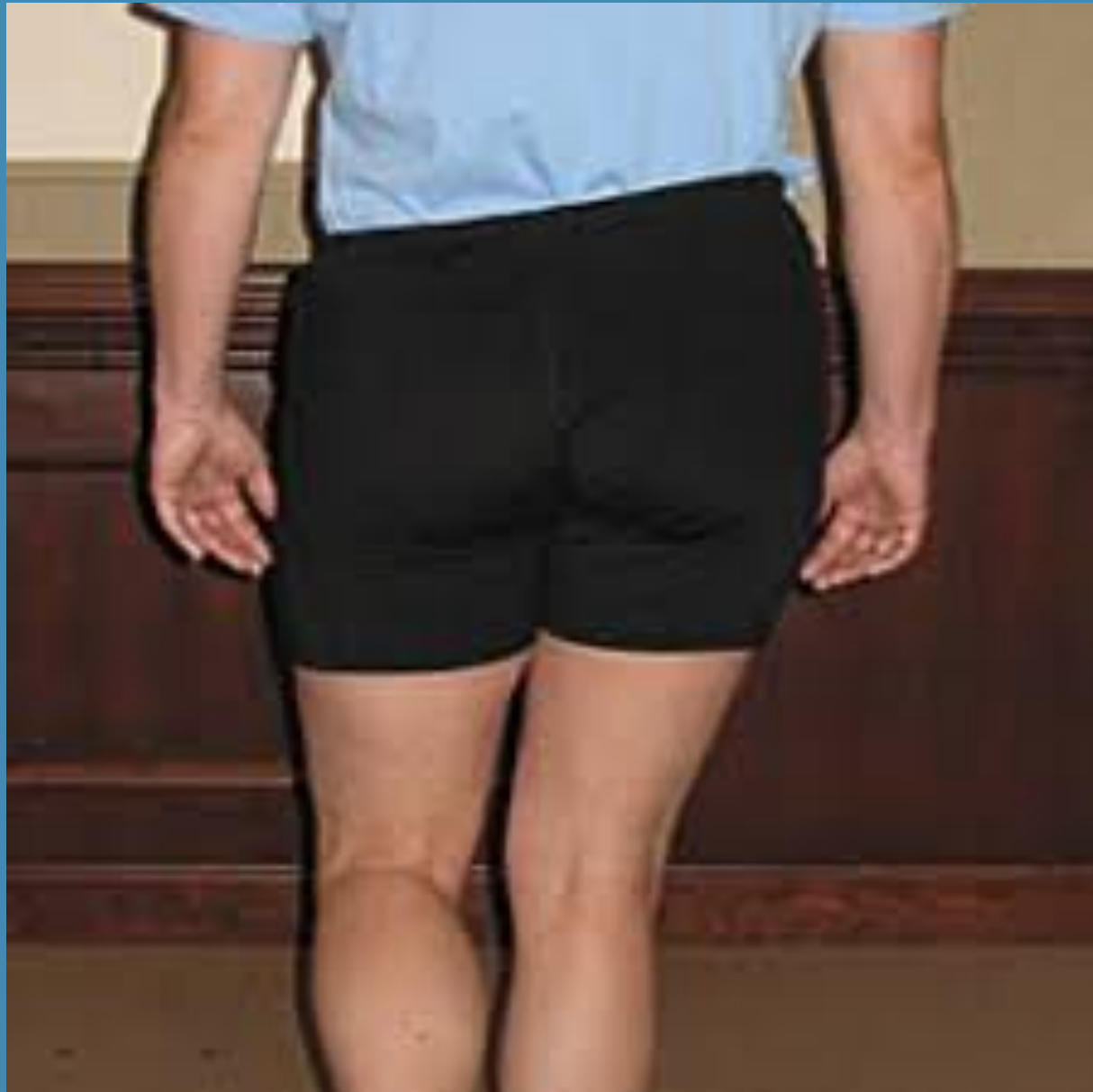

WORKUP?

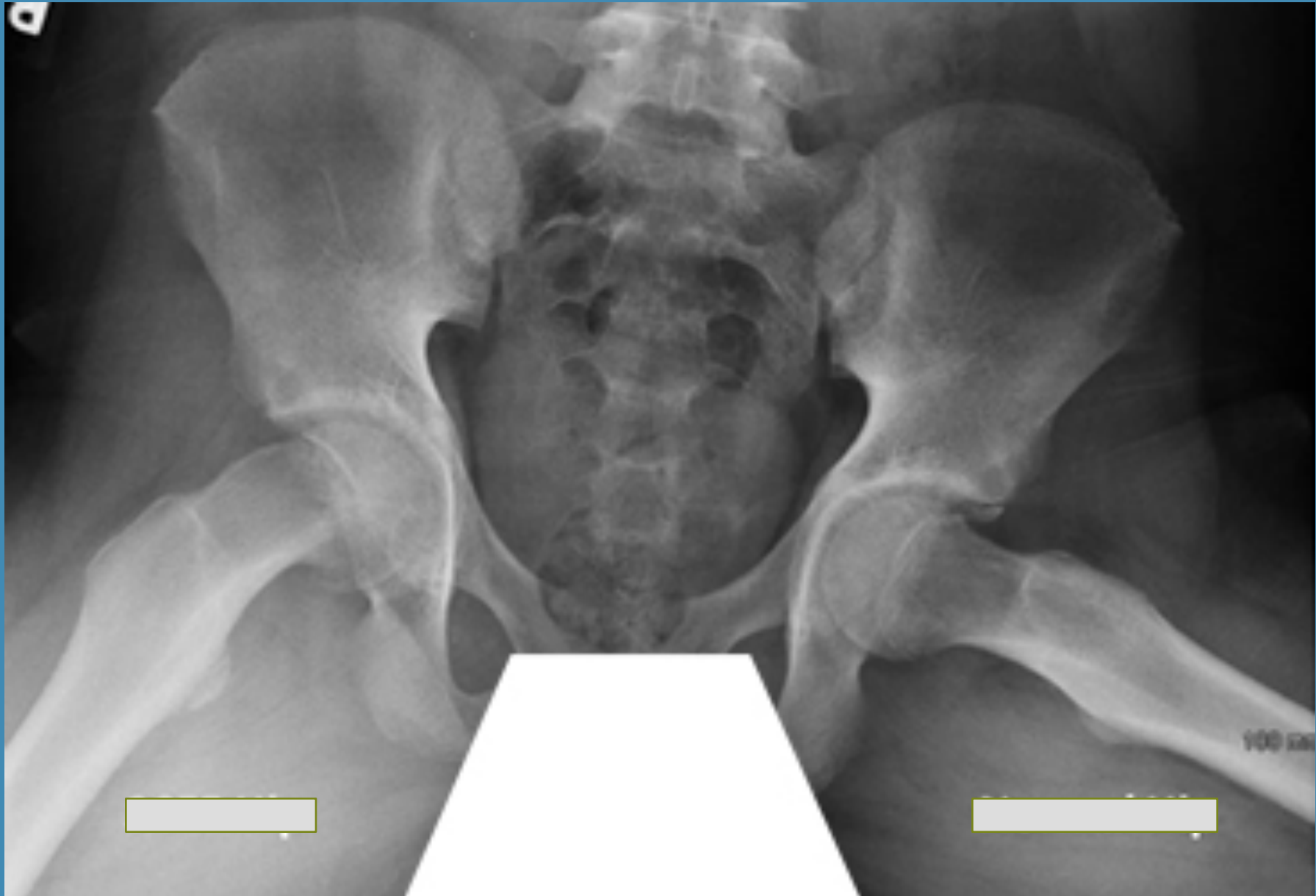

WHAT IS THE MOST LIKELY CAUSE OF
THIS PATIENT'S LIMP?

Slipped Capital Femoral Epiphysis (unstable)



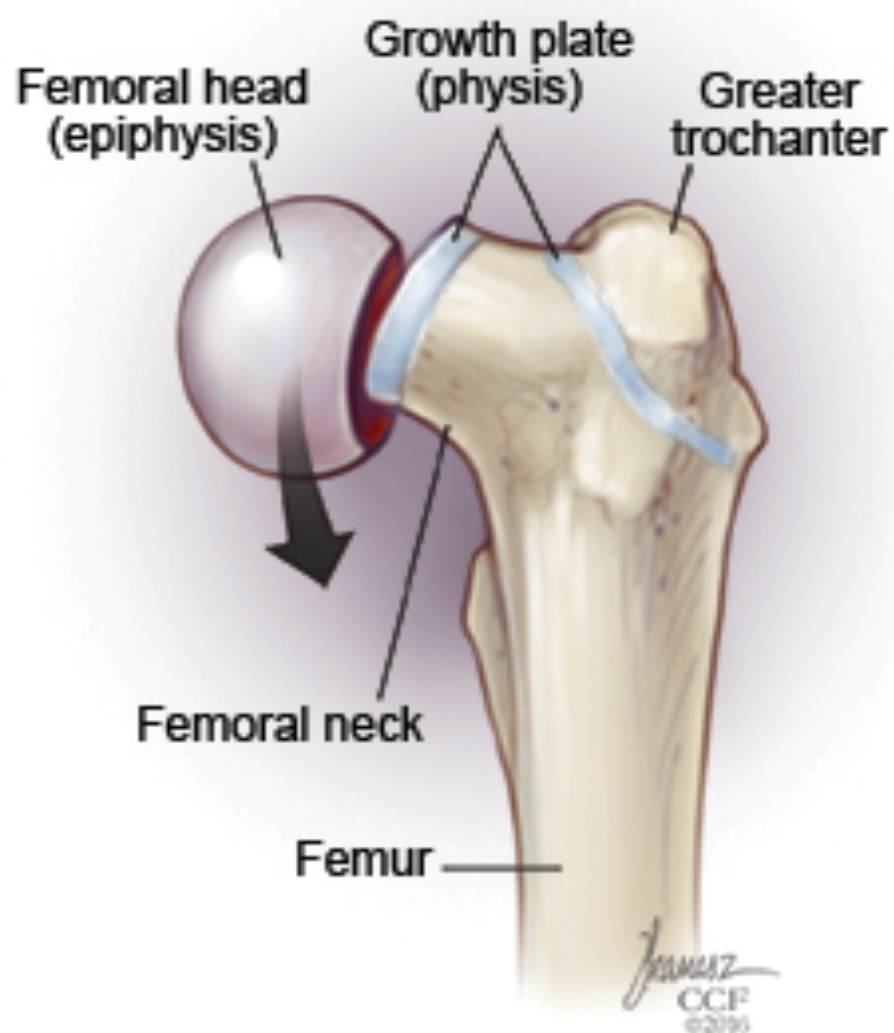

KLEIN'S LINE





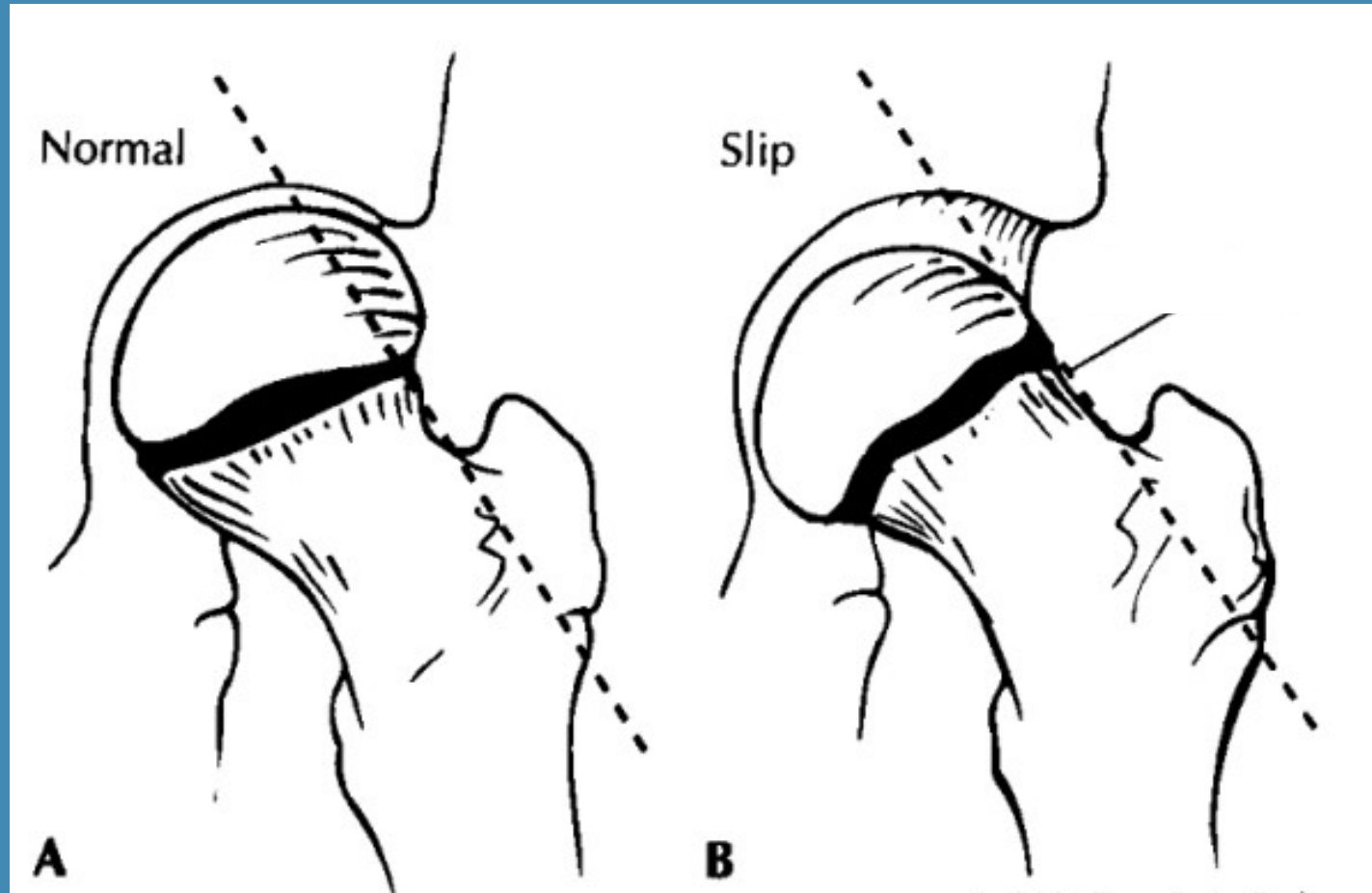

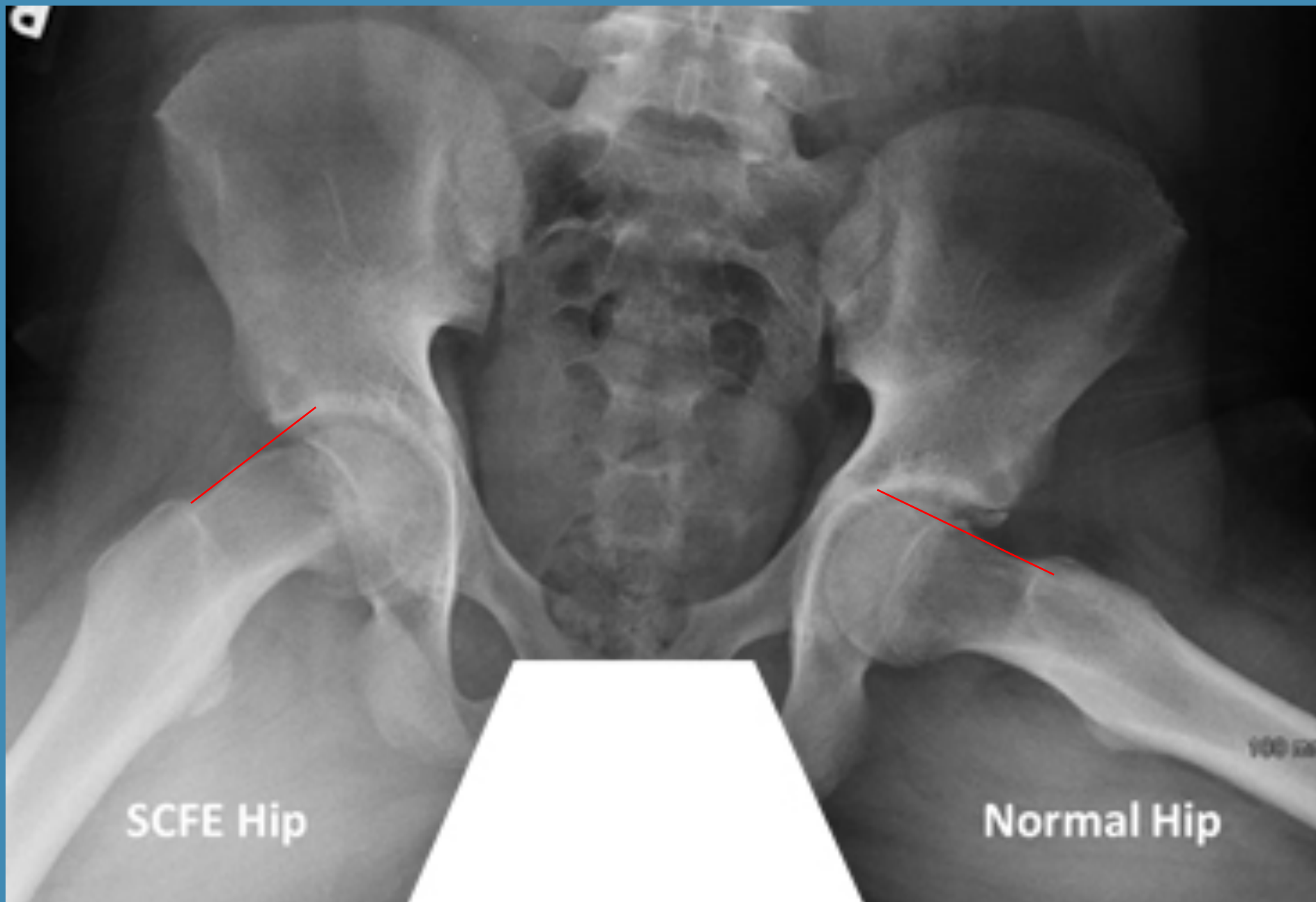

SLIPPED CAPITAL FEMORAL EPIPHYSIS

DISPLACEMENT OF
THE FEMORAL HEAD DUE
TO DISRUPTION OF THE
GROWTH PLATE

PAINFUL LIMP WITH REFERRED PAIN
TO THE THIGH OR KNEE

MOST COMMONLY
SEEN IN ADOLESCENT
OBESE MALES

"ICE CREAM
FALLING OFF ITS CONE"
ON RADIOGRAPHS

TREATMENT:
PERCUTANEOUS
SCREW FIXATION

© 2014 Jorge Muniz

www.medcomic.com



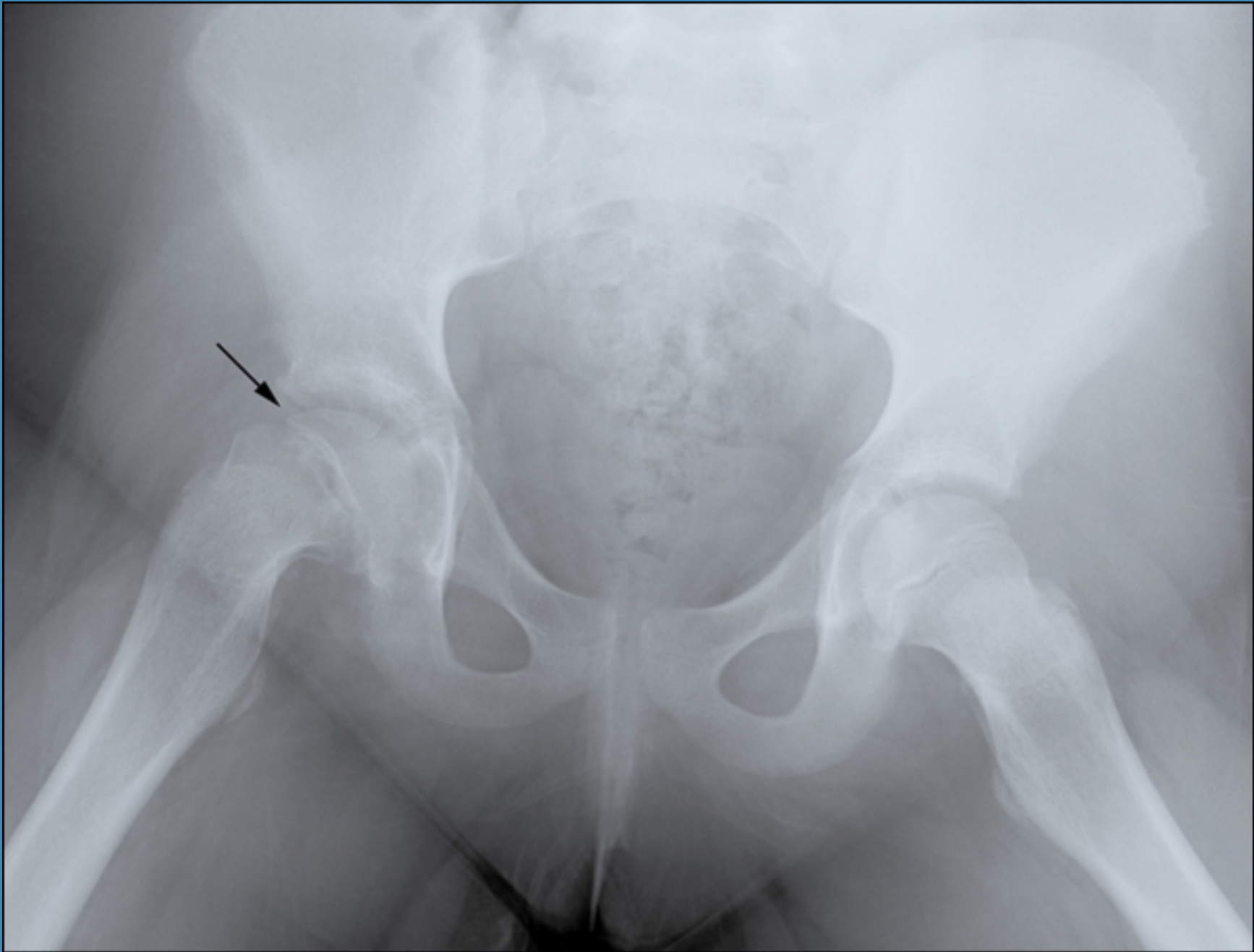

SCFE

- Age 8-16 yo
- M > F (2:1.4)
- AA, Hispanic, Pacific Islander
- Pain worse with flexion and internal rotation
- Risk factors:
 - Obesity
 - Growth spurt (adolescence)
 - Endocrine disorders affecting bone metabolism (ie: Hypothyroidism, GH deficiency)

SCFE

JV is a 14 yo Hispanic M with a history of Obesity and Hypothyroidism presenting with a persistent limp. The limp has been present for about 1 month and is associated with a dull, aching pain in his R groin radiating to his R anterior thigh. The patient denies any traumatic event. Activities such as walking and jumping make the pain worse. He denies any recent illness and otherwise feels well.

SCFE

- Involuntary external rotation upon flexion of hip (Drehmann Sign)
- Get X-rays → Klein's Line, "Ice cream falling off cone"
 - Bilateral AP and Frog Leg views
- Urgent Ortho eval
 - Screw fixation
- Complications:
 - Avascular necrosis
 - Osteoarthritis

CASE #6

SM is a 7 yo Caucasian F with no significant PMH presenting with recent onset of limp. Her grandmother notes that she was in her usual state of health until about 4-5 days ago when she had a fever to 102.2F at home associated with dry cough, runny nose, headache, decreased appetite, and malaise. Yesterday she suddenly began limping and is now very hesitant to walk or climb stairs. She has been lying down most of the day and notes worsening aching in her back and arms. Denies any recent trauma.

CASE #6

Vitals:

T 100.1 F

HR 110

BP 95/62

RR 20

SpO2 97% on RA

Heart Rate (beats/min)			Respiratory Rate (breaths/min)	
Age	Awake	Asleep	Age	Normal
Neonate (<28 d)	100-205	90-160	Infant (<1 y)	30-53
Infant (1-12 mos)	100-190			
Toddler (1-2 y)	98-140	80-120	Toddler (1-2 y)	22-37
Preschool (3-5 y)	80-120	65-100	Preschool (3-5 y)	20-28
School-age (6-11 y)	75-118	58-90	School-age (6-11 y)	18-25
Adolescent (12-15 y)	60-100	50-90	Adolescent (12-15 y)	12-20
Reference: PALS Guidelines, 2015				
Blood Pressure (mmHg)				
Age		Systolic	Diastolic	Systolic Hypotension
Birth (12 h)	<1 kg	39-59	16-36	<40-50
	3 kg	60-76	31-45	<50
Neonate (96 h)		67-84	35-53	<60
Infant (1-12 mos)		72-104	37-56	<70
Toddler (1-2 y)		86-106	42-63	<70 + (age in years × 2)
Preschool (3-5 y)		89-112	46-72	
School-age (6-9 y)		97-115	57-76	
Preadolescent (10-11 y)		102-120	61-80	<90
Adolescent (12-15 y)		110-131	64-83	

CASE #6

Physical Exam:

Gen: Mildly ill-appearing but NAD

HEENT: TM wnl bilaterally. PERRLA. + clear rhinorrhea. Mild pharyngeal erythema without exudate. No tonsillar swelling or exudate.

CV: RRR. Pulses 2+ throughout

Pulm: CTAB

Abd: Soft, non-tender

Skin: Warm and moist. No rashes

CASE #6

Physical Exam (continued):

MSK: Hips with full ROM, no pain. Knees without effusion or joint line tenderness, full ROM. Bilateral calves swollen and exquisitely tender to palpation. No asymmetric swelling or erythema. + Homan's Sign bilaterally. Ankles without tenderness, full ROM.

Neuro: Strength 5/5 throughout except 4/5 on plantarflexion. DTRs 2+.

Gait: ...



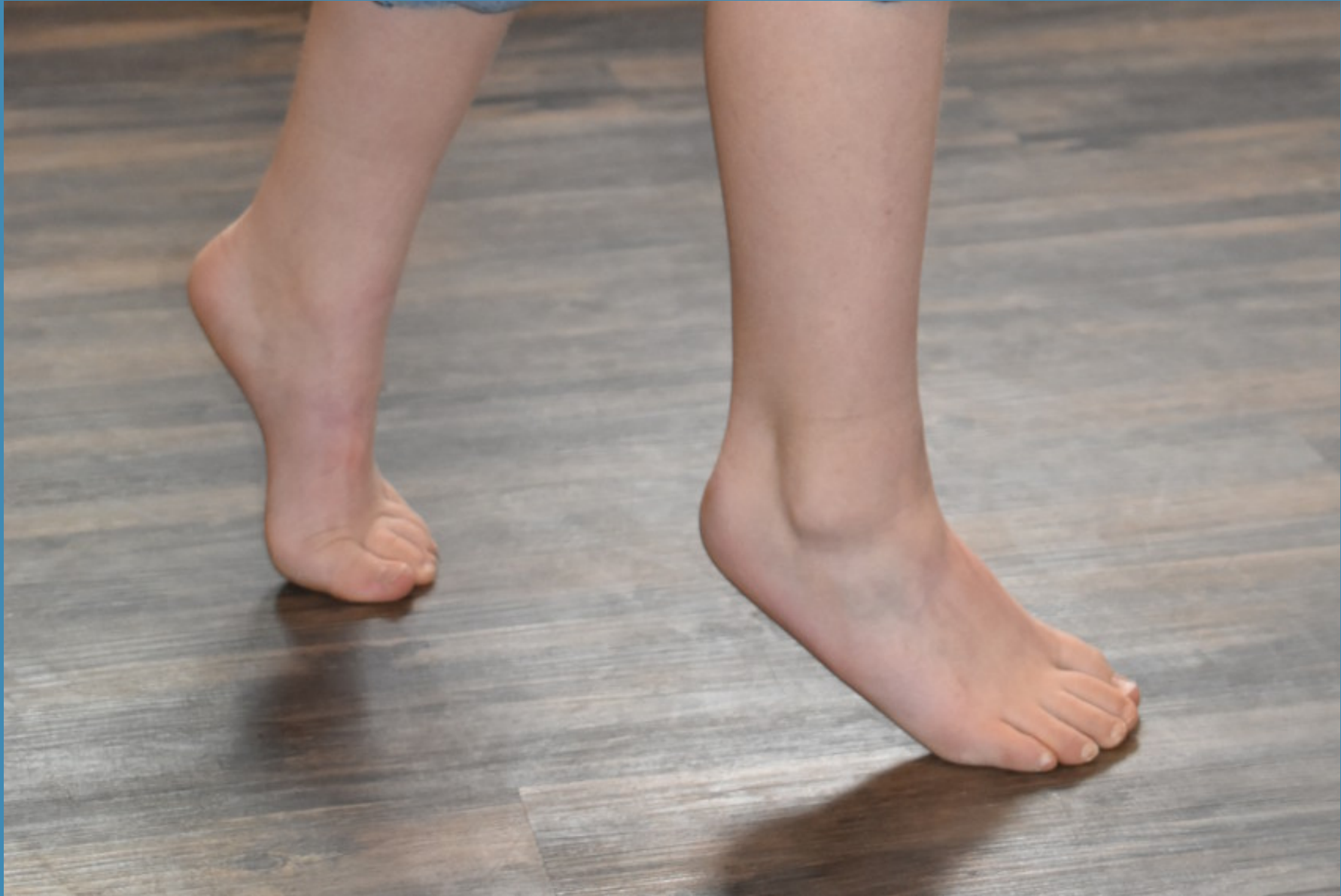

WORKUP?

WHAT IS THE MOST LIKELY CAUSE OF
THIS PATIENT'S LIMP?

BENIGN ACUTE CHILDHOOD MYOSITIS

SM is a 7 yo Caucasian F with no significant PMH presenting with recent onset of limp. Her grandmother notes that she was in her usual state of health until about 4-5 days ago when she had a fever to 102.2F at home associated with dry cough, runny nose, headache, decreased appetite, and malaise. Yesterday she suddenly began limping and is now very hesitant to walk or climb stairs. She has been lying down most of the day and notes worsening aching in her back and arms. Denies any recent trauma.

BENIGN ACUTE CHILDHOOD MYOSITIS

- Pathogenesis largely unknown
- Self-limited
- Usually presents as viral URI symptoms resolve
- Severe complications:
 - Rhabdo (3%)
 - Myoglobinuric renal failure
- Clinical recovery in 3-10 days

CASE #7

RW is a 12 yo Caucasian M with no significant PMH presenting with a chronic limp. 6 months ago he began to have a vague, achy pain in both knees exacerbated by activity. This pain has progressively worsened and his knees are now very stiff. Per his mother he has been walking with a noticeable limp. His knees will sometimes lock and “give out” on him. There is no swelling but his knees will often click when walking or running. There was no known traumatic event. He plays baseball and can now barely run around the bases. Denies systemic symptoms such as F/C, rash, unexpected weight change. No other joints are involved.

CASE #7

AVSS

Physical Exam:

Gen: Well-appearing

MSK: Hips full ROM without pain. Knees without swelling, erythema, or warmth. + tenderness at lateral aspects of medial femoral condyles with knees flexed. + clicking with knee flexion. Lachmans negative. No laxity on varus/valgus. Ankles without significant findings.

Neuro: Strength 5/5 throughout. DTRs 2+

Gait: Keeps legs as straight as possible while ambulating. Antalgic gait

WORKUP?



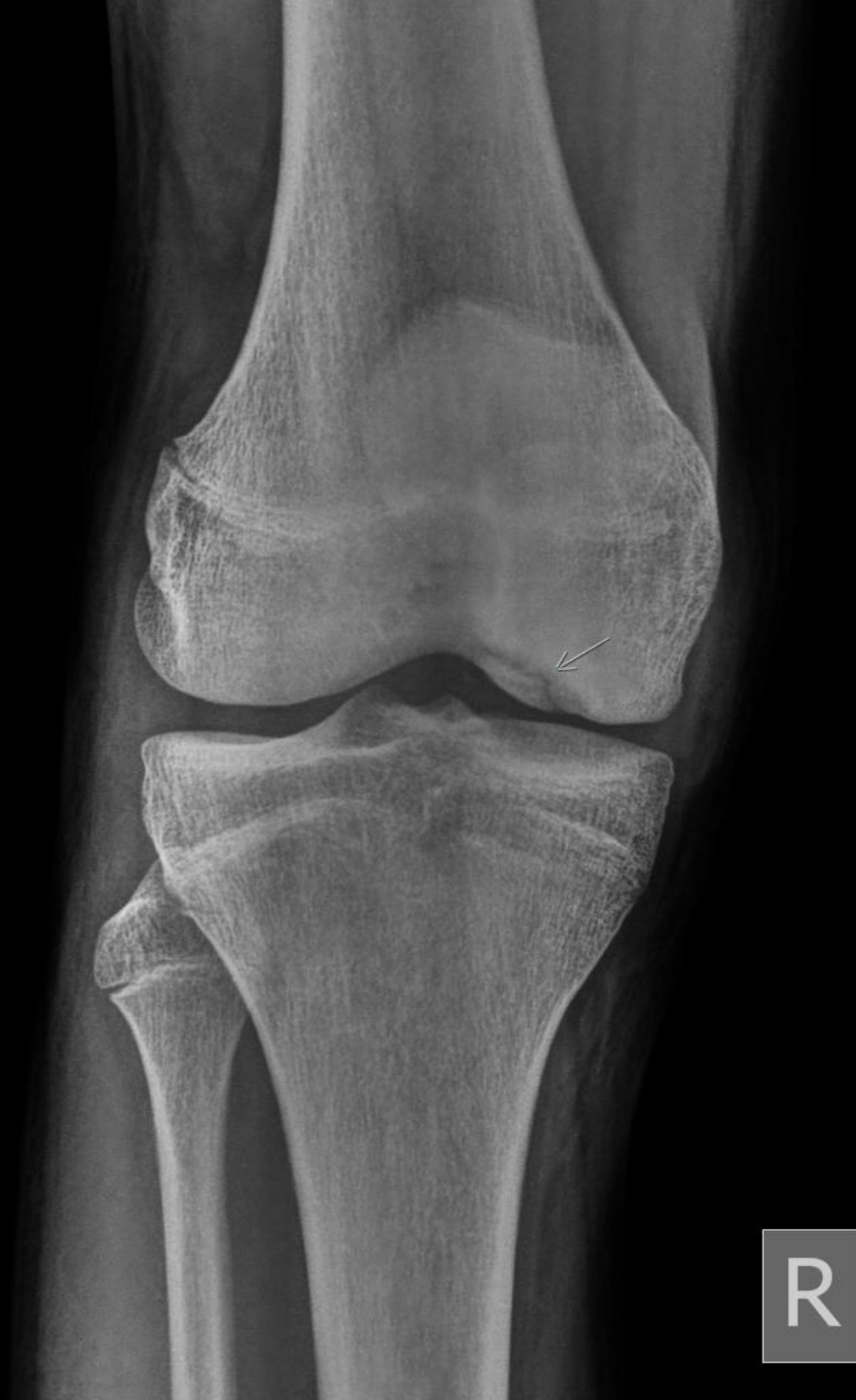

R



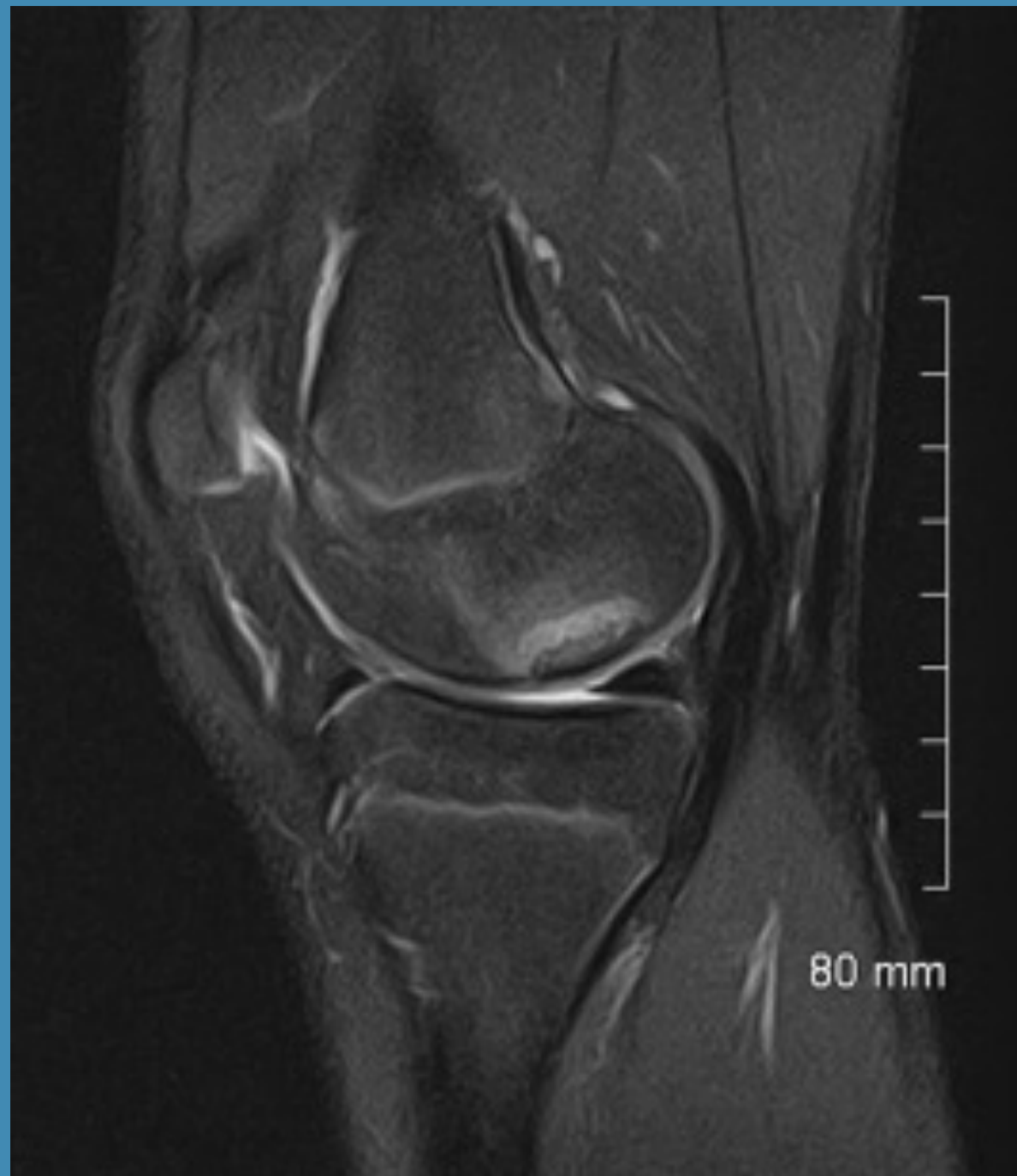

WHAT IS THE MOST LIKELY CAUSE OF
THIS PATIENT'S LIMP?

OSTEOCHONDRITIS DISSECANS

- Detachment of bone/cartilage fragment within a joint
- Knees >> ankles, elbows
- Risk factors:
 - Sports, physical activity
 - Obesity
 - Vit D deficiency





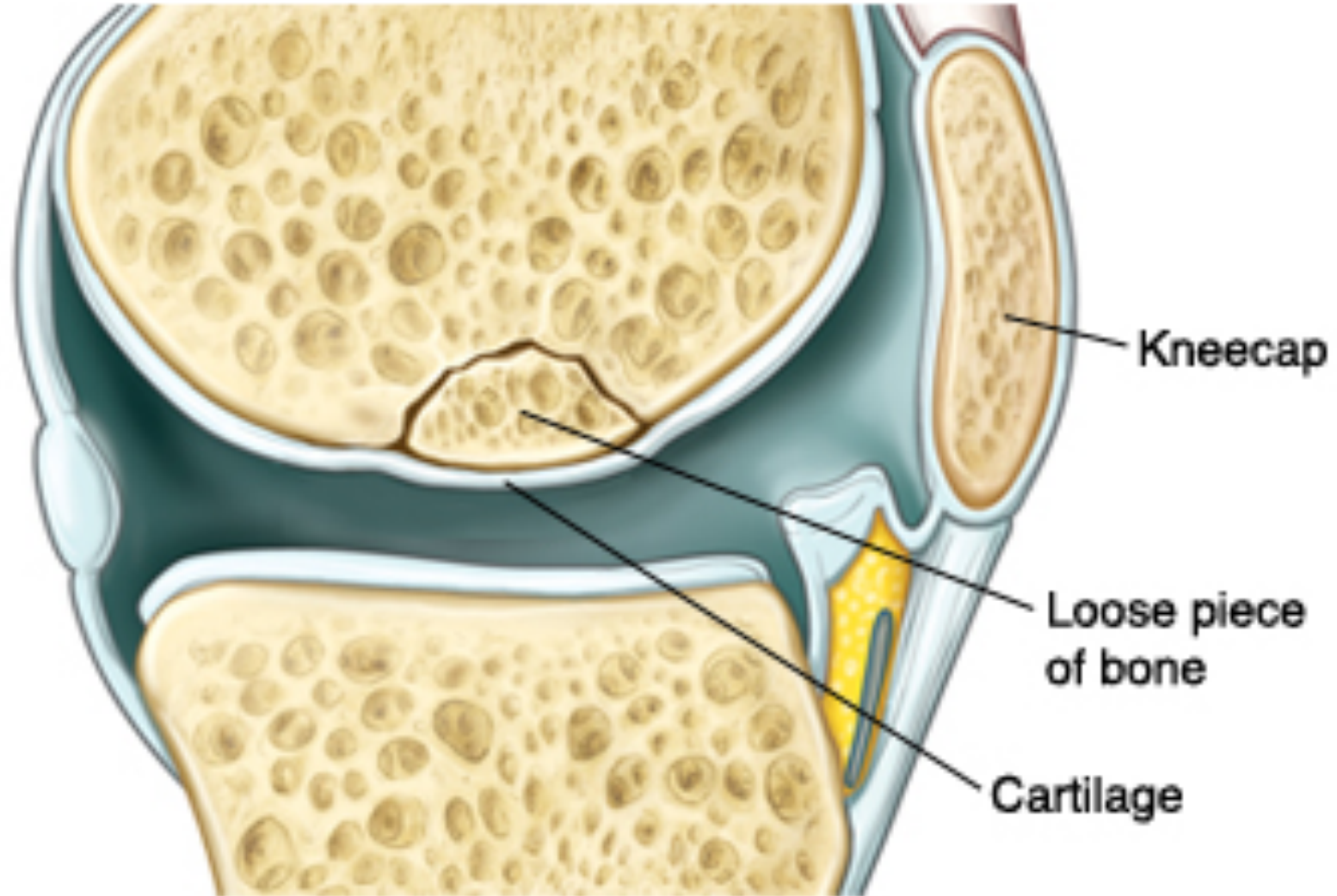

Patient: WILEY, ROBERT

D.O.B: 12/18/1991

Dictated: 10/15/2004 7:04 P

Date of Visit: 10/15/2004

Transcribed: 10/18/2004 5:50 A

Location: HA-SP

CLINIC NOTE

Bobby comes in today in follow up. He is a 12-year-old boy who has had trouble with both of his knees.

We had diagnosed him with bilateral small OCDs about the posterior and lateral aspects of each of his medial femoral condyles. He presents for follow up. We have been treating him with anti-inflammatories, and activity restriction as necessary to avoid any pain and swelling with this knees. Overall, Bobby is feeling better today. He has been back to playing both football and baseball around the neighborhood with his friends without much pain in his knees. He has been taking anti-inflammatories only intermittently. Overall, he feels that he is much improved.

On exam today, Bobby is in no acute distress. Examination of his right knee shows full range of motion. There is no effusion today. He is ligamentously stable. Examination of his left knee similarly shows full range of motion. There is no effusion. He is ligamentously stable.

ASSESSMENT/PLAN: Bobby Wiley is a 12-year-old boy with most likely bilateral medial femoral condyle OCDs. He is slowly improving with our conservative treatment plan. Our plan at this point would be to allow him to continue with activity as tolerated. I have encouraged him to take it easy if he does develop pain and swelling. I will see him back in three to four months, or earlier if he has any problems. He came in today with his mom and his sister. All of their questions were answered today.

03:05
160.0
D
AT1
d1_5 / 180

ROBERT (RIGHT)

SL 3.0 BW 160.0
FoV 160*160 M/ND
512*512s I
Sag>Cor(-2.1) A1/SAT1
W 1998 EX
C 970 *tse2d1_5 / 180

WILEY, ROBERT (RIGHT)
Symphony 2399289
MR 2002B *12/18/91;12Y
FFS STUDY 1
+LPH 7/7/04
↓ 11:30:01 AM
4 IMA 17 / 24

AL
5cm

MF 1.20
TR 1800.0
TE 35.0
TA 03:05
SP R88.3 BW 160.0
SL 3.0 M/ND
FoV 160*160
512*512s I
Sag>Cor(-2.1) A1/SAT1
W 1998 EX
C 970 *tse2d1_5 / 180

GHT)

H

WILEY, ROBERT (RIGHT)
Symphony 2399289
MR 2002B *12/18/91;12Y
FFS STUDY 1
+LPH 7/7/04
↓ 11:30:00 AM
4 IMA 22 / 24

SL 3.0 BW 160.0
FoV 160*160 M/ND
512*512s I
Sag>Cor(-2.1) A1/SAT1
W 1998 EX
C 970 *tse2d1_5 / 180

WILEY, ROBERT (RIGHT)
Symphony 2399289
MR 2002B *12/18/91;12Y
FFS STUDY 1
+LPH 7/7/04
↓ 11:30:00 AM
4 IMA 18 / 24

AL
5cm

MF 1.20
TR 1800.0
TE 35.0
TA 03:05
SP R84.5 BW 160.0
SL 3.0 M/ND
FoV 160*160
512*512s I
Sag>Cor(-2.1) A1/SAT1
W 1998 EX
C 970 *tse2d1_5 / 180

WILEY, ROBERT (RIGHT)
Symphony 2399289
MR 2002B *12/18/91;12Y
FFS STUDY 1
+LPH 7/7/04
↓ 11:30:01 AM
4 IMA 23 / 24

H

TA 02:38
BW 130.0
M/ND
A2/FS
EX
*tse2d1rs7 / 180

WILEY, ROBERT (RIGHT)
2399289
*12/18/91;12Y
STUDY 1
7/7/04
11:26:21 AM
3 IMA 13 / 17

RA

MF 0.97

TR 2270.0
TE 30.0
TA 02:38
BW 130.0
M/ND

A2/FS
EX
*tse2d1rs7 / 180

WILEY, ROBERT (RIGHT)
2399289
*12/18/91;12Y
STUDY 1
7/7/04
11:26:22 AM
3 IMA 17 / 17

SL 4.0 BW 130.0
FoV 160*160 M/ND
436*512 I
Cor>Sag(0.9) A2/FS
W 802 EX
C 404 *tse2d1rs7 / 180

Symphony 2399289
MR 2002B *12/18/91;12Y
FFS
+LPH
STUDY 1
7/7/04
11:26:23 AM
3 IMA 14 / 17

RA

5cm

MF 0.97

SP A73.4
SL 4.0 BW 130.0
FoV 160*160 M/ND
436*512 I
Cor>Sag(0.9) A2/FS
W 802 EX
C 404 *tse2d1rs7 / 180

Symphony
MR 2002B
FFS
+LPH
→

FoV 160*160
436*512 I
Cor>Sag(0.9)
W 802
C 404

Symphony
MR 2002B
FFS
+LPH

SP A
SL
FoV 160
436*
Cor>Sag
W
C

OSTEOCHONDRITIS DISSECANS

- Xrays are often diagnostic
 - Get bilateral
 - Tunnel, sunrise/merchant views
- MRI can sometimes be used to clarify lesion characteristics

OSTEOCHONDRITIS DISSECANS

- For stable cases in skeletally immature children:
 - NSAIDs, ice
 - Rest, activity modification
 - PT
 - Slowly increase joint-loading
- Complications:
 - Premature OA

Causes of limp in children by location of abnormality

Lower extremity (bone)	Lower extremity (soft tissue)
Osteomyelitis	Contusion (superficial or deep [muscle])
Fracture, including occult fracture (child abuse) and stress fracture	Muscle strain
Traction apophysitis	Ligament sprain
Sinding-Larsen-Johansson disease (inferior patella)	Tendinopathy
Sever disease (calcaneus)	Compartment syndrome
Osgood-Schlatter disease (tibial tuberosity)	Benign acute myositis
Iselin disease (base of the 5th metatarsal)	Foot injury (foreign body, blisters, puncture wound, abrasions, or lacerations)
Osteochondrosis	Hand, foot, and mouth disease (painful vesicles on the plantar foot)
Freiberg disease (head of the 2nd metatarsal)	Intramuscular vaccination
Köhler disease (navicular bone of the foot)	Insect bite or sting (eg, fire ant, bee, wasp, or yellow jacket)
Slipped capital femoral epiphysis	Superficial infection (eg, cellulitis, cutaneous abscess, or perirectal abscess)
Idiopathic avascular necrosis of the hip (Legg-Calvé-Perthes disease)	Pyomyositis
Benign and malignant tumors	Spinal column
Leukemia	Spondylolysis and spondylolisthesis
Metastatic neuroblastoma	Closed spinal dysraphism with tethered cord
Osteogenic sarcoma	Herniated vertebral disc
Ewing sarcoma	Spinal epidural abscess
Osteoid osteoma	Discitis
Limb length discrepancy	Skeletal tuberculosis (Pott disease)
Pathologic varus (bow legs)	Neuromuscular
Pathologic valgus (knock knees)	Cerebral palsy
Tarsal coalition	Peripheral neuropathy
Torsional deformities	Muscular dystrophy
Vasooclusive crisis (sickle cell disease)	Myasthenia gravis
Lower extremity (joint)	Tick paralysis
Transient synovitis of the hip	Complex regional pain syndrome (reflex sympathetic dystrophy)
Bacterial (septic) arthritis	Spinal cord tumor
Lyme arthritis (endemic regions)	Intra-abdominal
Osteochondritis dissecans	Appendicitis
Developmental dysplasia of the hip	Pelvic inflammatory disease
Oligoarticular juvenile idiopathic arthritis (JIA) and other rheumatic diseases (eg, systemic lupus erythematosus, systemic JIA)	Pelvic abscess
Immunoglobulin A vasculitis (Henoch-Schönlein purpura)	Psoas abscess
Serum sickness and serum sickness-like reactions	Iliac adenitis
Reactive arthritis	Other
Acute rheumatic fever	Testicular torsion
Joint hypermobility syndrome	Somatic symptom disorder (conversion disorder)
Hemarthrosis (causes include trauma, hemophilia, and, rarely, pigmented villonodular synovitis)	

Torsion of undescended testis in a 14-month-old child refusing to bear weight

Ryan M Knight ¹, Peter J Cuenca

Affiliations + expand

PMID: 22224149 PMCID: [PMC3236161](#) DOI: [10.5811/westjem.2011.3.2126](#)

[Free PMC article](#)

Abstract

In this report, we discuss a case of a 14-month-old male presenting in the emergency department with refusal to bear weight on his left leg. Plain radiographic studies revealed no evidence of effusion, fracture, or dislocation. Laboratory studies were significant for an elevated white blood cell count, erythrocyte sedimentation rate, and C-reactive protein. Further studies included unremarkable ultrasound of the left hip and normal magnetic resonance imaging (MRI) of both hips. An incidental finding on MRI was a left inguinal mass concerning an incarcerated hernia. Ultrasound of this mass demonstrated a left undescended testis within the inguinal canal and possible incarcerated paratesticular inguinal hernia. The final pathologic diagnosis of a torsed gangrenous left testicle within the inguinal canal was confirmed during surgery.

Diagnosis of a Child with an Antalgic Gait

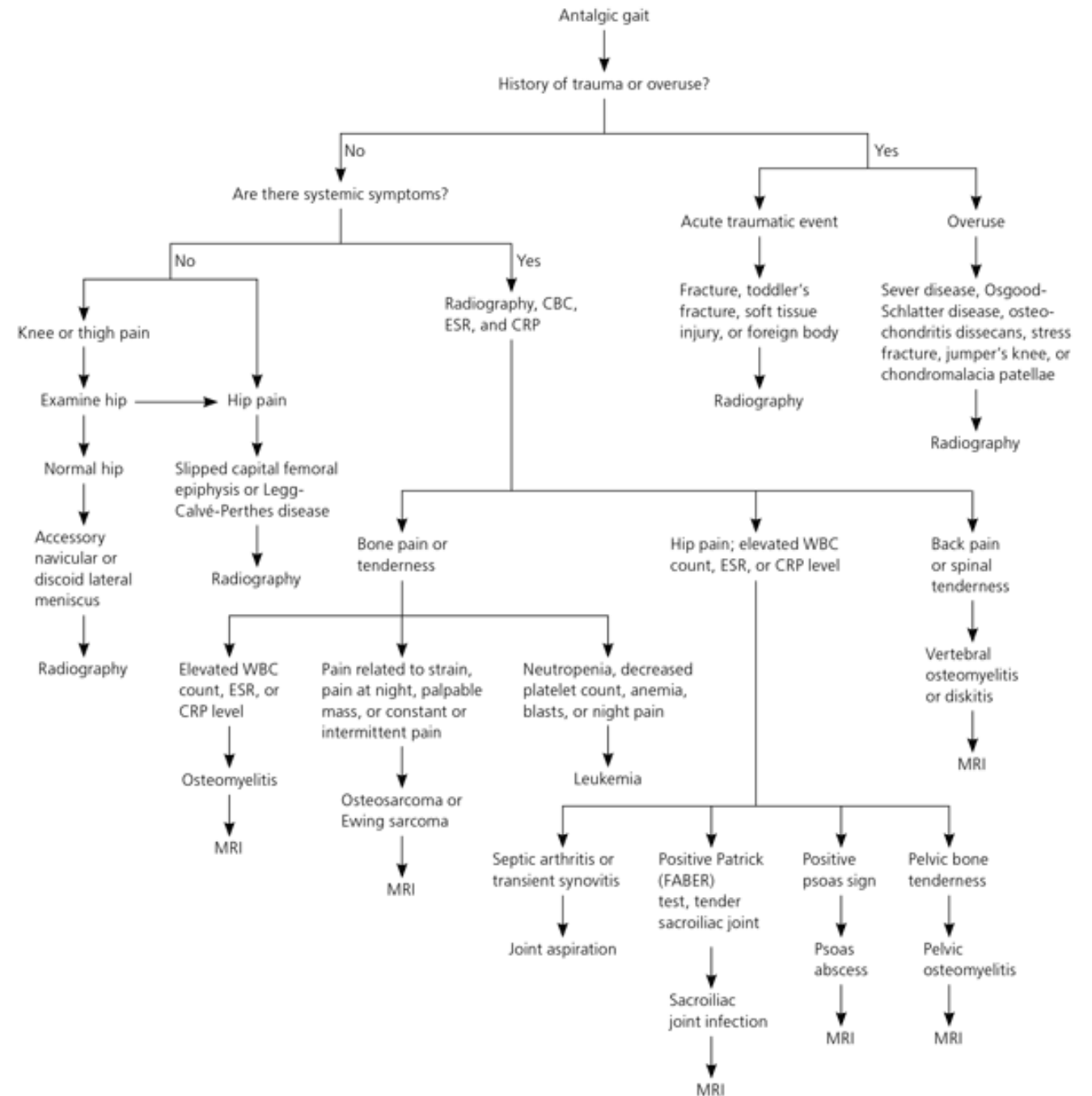

Figure 1.

Diagnostic approach to a limping child with an antalgic gait. (CBC = complete blood count; CRP = C-reactive protein; ESR = erythrocyte sedimentation rate; MRI = magnetic resonance imaging; WBC = white blood cell.)

Adapted with permission from Sawyer JR, Kapoor M. The limping child: a systematic approach to diagnosis. Am Fam Physician. 2009;79(3):217.

Diagnosis of a Child with a Non-antalgic Gait

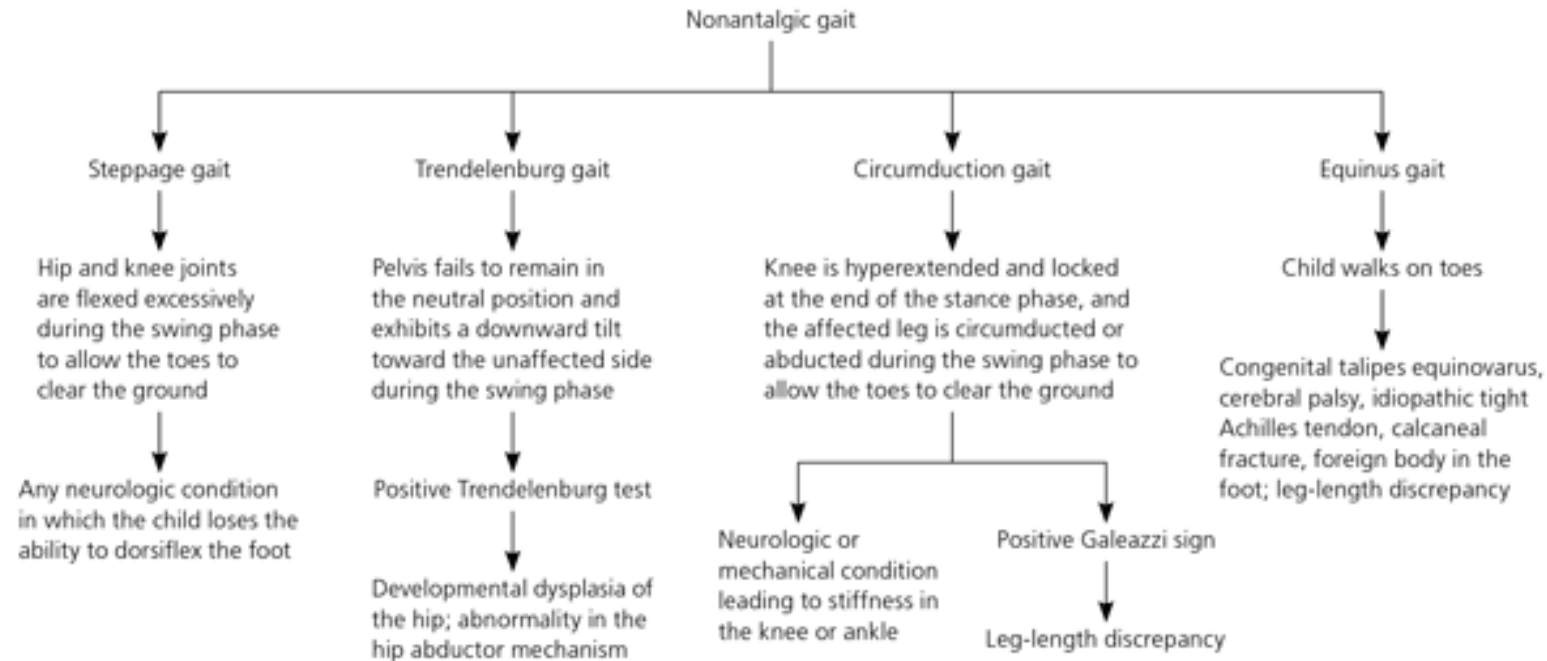

Figure 2. Diagnostic approach to a limping child with a non-antalgic gait. Adapted with permission from Sawyer JR, Kapoor M. *The limping child: a systematic approach to diagnosis*. Am Fam Physician. 2009;79(3):216.

SUMMARY

- Limp is any deviation from an age-appropriate gait
- Atraumatic limp in a child is common
- First rule out life- or limb-threatening conditions
- Keep initial differential very broad to include things other than the lower extremity
- Type of limp can point towards certain diagnoses
- Use epidemiology to your advantage
- Tailor labs/imaging to suspected pathology
- When in doubt get CBC, ESR, CRP, and Xrays

QUESTIONS?

WORKS CITED

- Clark, Mark C. "Evaluation of the Child with a Limp." *UpToDate*, 5 June 2019, www.uptodate.com/contents/evaluation-of-the-child-with-a-imp?search=limp+in+children&source=search_result&selectedTitle=1~142&usage_type=default&display_rank=1.
- Fischer SU, Beattie TF. "The limping child: epidemiology, assessment and outcome". *J Bone Joint Surg Br.* 1999 Nov;81(6):1029-34. doi: 10.1302/0301-620x.81b6.9607. PMID: 10615981.
- Clark, Mark C. "Overview of the Causes of Limp in Children." *UpToDate*, 25 Jan. 2021, www.uptodate.com/contents/overview-of-the-causes-of-imp-in-children?search=limp+in+children&source=search_result&selectedTitle=2~142&usage_type=default&display_rank=2#H849842891.
- DynaMed. Limping in Children. EBSCO Information Services. Accessed March 16, 2021. <https://www.dynamed.com/approach-to/limping-in-children>
- Fischer SU, Beattie TF. The limping child: epidemiology, assessment and outcome. *J Bone Joint Surg Br.* 1999 Nov;81(6):1029-34. doi: 10.1302/0301-620x.81b6.9607. PMID: 10615981.
- Milla SS, Coley BD, Karmazyn B, Dempsey-Robertson ME, Dillman JR, Dory CE, Garber M, Hayes LL, Keller MS, Meyer JS, Paidas C, Raske ME, Rigsby CK, Spottswood S, Strouse PJ, Widmann RF, Wootton-Gorges SL. ACR Appropriateness Criteria® limping child--ages 0 to 5 years. *J Am Coll Radiol.* 2012 Aug;9(8):545-53. doi: 10.1016/j.jacr.2012.04.017. PMID: 22863462.
- Naranje S, Kelly DM, Sawyer JR. A Systematic Approach to the Evaluation of a Limping Child. *Am Fam Physician.* 2015 Nov 15;92(10):908-16. PMID: 26554284.
- Sawyer JR, Kapoor M. The limping child: a systematic approach to diagnosis. *Am Fam Physician.* 2009 Feb 1;79(3):215-24. PMID: 19202969.
- Novak, Chris. "Pediatric Vital Signs Reference Chart." *PedsCases*, 10 July 2018, www.pedscases.com/pediatric-vital-signs-reference-chart.
- DynaMed [Internet]. Ipswich (MA): EBSCO Information Services. 1995 - . Record No. T921096, *Septic Arthritis in Children*; [updated 2018 Nov 30, cited 3/17/21]. Available from <https://www.dynamed.com/topics/dmp~AN~T921096>. Registration and login required.
- DynaMed [Internet]. Ipswich (MA): EBSCO Information Services. 1995 - . Record No. T115596, *Transient Synovitis of the Hip*; [updated 2018 Nov 30, cited 3/17/21]. Available from <https://www.dynamed.com/topics/dmp~AN~T115596>. Registration and login required.
- DynaMed [Internet]. Ipswich (MA): EBSCO Information Services. 1995 - . Record No. T115095, *Osgood-Schlatter Disease*; [updated 2018 Nov 30, cited 3/17/21]. Available from <https://www.dynamed.com/topics/dmp~AN~T115095>. Registration and login required.
- DynaMed [Internet]. Ipswich (MA): EBSCO Information Services. 1995 - . Record No. T115433, *Slipped Capital Femoral Epiphysis (SCFE)*; [updated 2018 Nov 30, cited 3/20/21]. Available from <https://www.dynamed.com/topics/dmp~AN~T115433>. Registration and login required.
- Miller, Marc L. "Overview of Viral Myositis." *UpToDate*, 6 Jan. 2021, www.uptodate.com/contents/overview-of-viral-myositis?search=acute+myositis&source=search_result&selectedTitle=1~150&usage_type=default&display_rank=1.
- Knight RM, Cuenca PJ. Torsion of undescended testis in a 14-month-old child refusing to bear weight. *West J Emerg Med.* 2011 Nov;12(4):515-9. doi: 10.5811/westjem.2011.3.2126. PMID: 22224149; PMCID: PMC3236161.