

Prospective multicentre study of carotid artery stenting using the MER™ Stent – the OCEANUS study – 30-day and one-year follow-up results

Piotr Pieniążek^{1,2}, Przemysław Nowakowski^{3,4}, Krzysztof Ziaja⁵, Adam Kobayashi⁶, Wojciech Uchto³, Jakub Sulżenko⁷, Roman Machnik¹, Łukasz Tekieli^{1,8}, Dariusz Stańczyk⁵, Krzysztof Plens⁹, Wojciech Zasada⁹, Artur Dziewierz¹⁰, Damian Ziaja¹¹

¹Department of Vascular Surgery Division on Endovascular Therapy, John Paul II Hospital, Krakow, Poland

²Department of Cardiac and Vascular Disease, Institute of Cardiology, Jagiellonian University, School of Medicine, Krakow, Poland

³Department of Vascular Surgery, American Heart of Poland, Chrzanow, Poland

⁴University of Technology, Katowice, Poland

⁵Department of General and Vascular Surgery, Angiology, and Phlebology, Medical University of Silesia, Katowice, Poland

⁶Institute of Psychiatry and Neurology, 2nd Department of Neurology, Warsaw, Poland

⁷Cardiocentre, University Hospital Kralovske Vinohrady and Third Faculty of Medicine, Charles University Prague, Czech Republic

⁸Department of Interventional Cardiology, Institute of Cardiology, Jagiellonian University, Medical College, Krakow, Poland

⁹KCRI, Krakow, Poland

¹⁰2nd Department of Cardiology, Institute of Cardiology, Jagiellonian University Medical College, Krakow, Poland

¹¹Department of Physiotherapy, School of Health Science in Katowice, Medical University of Silesia, Katowice, Poland

Adv Interv Cardiol 2020; 16, 1 (59): 1–9
DOI: <https://doi.org/10.5114/aic.2019.91364>

Abstract

Introduction: Constant technological progress in the field of carotid stenting translates into improved short- and long-term results of endovascular treatment. The introduction of a new generation, self-expanding, open-cell stent has provided a new treatment option in endovascular management of carotid stenosis.

Aim: To evaluate 30-day and 1-year clinical outcomes of non-consecutive patients with high risk of carotid endarterectomy, who underwent 5F cylinder-tapered MER™ open-cell carotid stent implantation.

Material and methods: It was a single-arm, prospective study conducted in four experienced catheterisation centres. The use of embolic protection devices was mandatory. The primary endpoint was stroke in 30-day follow-up. The secondary endpoints were 30-day and 1-year cumulative incidence of death, stroke and myocardial infarction, 1-year target vessel revascularisation, procedural success (residual stenosis ≤ 30%), restenosis rate (%DS ≥ 50%), and Serious Adverse Device Effect (SADE) rate in 1-year follow-up.

Results: In total 100 patients were recruited for the study, with the majority being males ($n = 61$). The mean age was 68.3 ± 8.2 years, and most of the patients were asymptomatic ($n = 56$). In 55 (55%) patients direct stenting was performed, with the use of proximal protection devices in 19 (19%) patients. Mean internal carotid artery/common carotid artery stenosis before and after stent implantation was $81.98 \pm 9.15\%$ and $12.52 \pm 8.70\%$, respectively ($p < 0.001$). Procedural success was achieved in all cases. One ischaemic stroke was observed at 30 days (1%, primary endpoint). At 1-year follow-up two myocardial infarctions and three deaths occurred with no additional stroke.

Conclusions: The OCEANUS study indicated the safety and efficacy of the MER™ stent during 30-day and 1-year follow-up in both symptomatic and asymptomatic patients. The majority of patients were event-free. However, larger cohort studies are needed to evaluate MER™ stents in detail.

Key words: carotid artery stenosis, carotid artery stenting, self-expanding carotid stents, open-cell stent.

Summary

The OCEANUS study confirmed the safety and efficacy of the MER™ stent during 30-day and 1-year follow-up in both symptomatic and asymptomatic patients. The majority of patients were event-free. However, larger cohort studies are needed to evaluate MER™ stents in detail.

Corresponding author:

Piotr Pieniążek MD, PhD, Department of Cardiac and Vascular Disease, Institute of Cardiology, Jagiellonian University Medical College, the John Paul II Hospital, 80 Pradnicka St, Krakow, Poland, phone: +48 601 45 09 26, e-mail: kardio@kki.krakow.pl

Received: 9.08.2019, **accepted:** 3.10.2019.

Introduction

Carotid artery stenting (CAS) with distal and proximal cerebral protection devices is an established method of invasive treatment of atherosclerotic stenosis of carotid arteries. The most important randomised controlled trial, the CREST trial, demonstrated similar immediate and long-term outcomes of CAS and carotid endarterectomy (CEA) [1, 2].

Conditions that determine a good result of CAS include operator experience, as well as the proper selection of stents and protection devices based on the patient's clinical condition, atherosclerotic plaque morphology, and the anatomy of the carotid artery [3–5].

Two types of self-expanding stents are used in conventional CAS: open-cell and closed-cell. However, balloon-expandable metal stents are preferred for the treatment of ostial common carotid artery (CCA) stenosis and brachiocephalic trunk stenosis. Another option is the use of so-called mesh-covered stents, which may be a solution to eliminate late embolic complications after CAS [6, 7]. However, these stents still require further long-term evaluation. The continuous progress and reduction of periprocedural complications are possible thanks to the use of new types of protection devices and stents. Importantly, centres performing CAS should be equipped with stents of different designs because the use of only one stent type and one protection device type (usually filter) in all treated patients is not a recommended strategy [3–5].

The criteria of an acceptable complication rate (a composite of death, stroke, and myocardial infarction) for interventional treatment of carotid artery stenosis with cut-off values of 6% in symptomatic patients and 3% in asymptomatic patients are still valid [8, 9]. Therefore, each new device should be compared in terms of safety against this accepted performance goal in centres with documented high volume and extensive experience in CAS procedures.

Aim

The aim of this study was to evaluate the short- and long-term safety and efficacy of a new generation, self-ex-

panding, open-cell MER™ stent in a group of 100 patients who underwent internal carotid artery stenting.

Material and methods

Setting

Between October 2016 and May 2017, 100 patients underwent carotid artery stenting with different protection devices, with implantation of a new generation, self-expanding nitinol stent (MER™). The study was conducted in four centres performing CAS in Poland. The Ethics Committee at the Beskid Medical Chamber in Bielsko-Biala, Poland approved the study (opinion number: 2015/03/26/2 dated 26.03.2015). The study was registered at ClinicalTrials.gov (NCT03133429).

Qualification and periprocedural medication

All patients provided written, informed consent. Prior to the procedure all patients underwent Doppler ultrasound examination of the carotid arteries. Some patients were scanned with angio-CT of the aortic arch and brain-supplying arteries at the operator's discretion. Symptomatic patients with $\geq 50\%$ stenosis or asymptomatic patients with $\geq 80\%$ stenosis of ICA were enrolled. All patients were qualified for the procedure by the neurologist and underwent neurological assessment by the same neurologist directly after CAS, at discharge, and at 30 days after the procedure. All patients received dual antiplatelet therapy (aspirin 75 mg/day + clopidogrel 75 mg/day) once daily for at least 3 days before the procedure. Post-procedural antiplatelet therapy included clopidogrel for 3 months and lifelong aspirin.

Device

The MER™ carotid self-expanding stent manufactured by the Balton Company is made of nitinol alloy. The outline of the stent is obtained by means of laser work. A stent is placed at the end of a rapid-exchange 0.014 inch delivery system. After being released from the delivery system, the stent opens up, taking the form of a cylinder. Thanks to its properties, it restores the desirable shape of the lumen of the vessel. The stent is placed between two markers at the distal end of the delivery system. The MER device is pictured in Figure 1.

Procedure

All hypotensive, diuretic, and anti-arrhythmic drugs were withheld on the day of the procedure, and all patients received 500 ml of isotonic saline before and during the procedure. In all patients, CAS was performed with the use of cerebral protection devices.

Self-expanding open-cell nitinol MER™ carotid stents (Balton, Poland) were implanted in all patients.

During the procedure, patients received unfractionated heparin to maintain activated clotting time of

Figure 1. The MER™ device

250–300 s. All patients, except those with an implanted pacemaker, received 0.5–1.0 mg of atropine before stent implantation. Fifty-five patients underwent direct stent implantation. Post-dilation was performed in all patients to optimise the angiographic result of the procedure (residual stenosis $\leq 30\%$). All patients underwent pre- and postprocedural intracranial angiography to exclude periprocedural embolic complications. In most patients (after initial femoral artery angiography) the arterial puncture site was closed using a closure device.

Follow-up

An ultrasound examination was performed before discharge and at 30 days, and 6 and 12 months to check the implanted stent. A neurological consultation was done to assess any neurological incidents that occurred during 30-day and 1-year follow-up.

In addition, data on the occurrence of myocardial infarction and death were collected. The primary endpoint was the 30-day and 1-year major adverse event (MAE) defined as cumulative incidence of death, stroke, and myocardial infarction.

Statistical analysis

Categorical variables are presented as numbers and percentages; continuous variables are expressed as mean \pm standard deviation (SD). Differences between groups were compared using Student's or Welch's *t*-test depending on the equality of variances for normally distributed continuous variables. The Mann-Whitney *U*-test was used for non-normally distributed variables. Normality was assessed by the Shapiro-Wilk test. Equality of variances was assessed using Levene's test. Categorical variables were compared by Pearson's χ^2 test, or by Fisher's exact test if 20% of cells had an expected count of less than five. To analyse event-free survival in selected risk groups, Kaplan-Meier curves were drawn. Log-rank statistics were used to test the differences in the outcomes between the groups. Statistical analyses were performed with JMP®, version 14.0.0 (SAS Institute Inc., Cary, NC, USA) and R, version 3.4.1 (R Core Team. R: A language and environment for statistical computing. R Foundation for Statistical Computing. Vienna, Austria, 2017. <https://www.r-project.org/>). A *p*-value less than 0.05 was considered as statistically significant. This was an observational study, and no formal power calculations were performed to determine the sample size.

Results

Mean age of enrolled patients was 68.5 \pm 8.2 years, and 44 (44%) patients had a history of neurological incidents during the 6 months preceding CAS (Table I).

Mean maximal carotid artery stenoses before and after the procedure were 81.98 \pm 9.15% and 12.52 \pm 8.70%, respectively (*p* < 0.001).

Procedural details are shown in Table II. Proximal protection devices were used in 19 (19%) patients. Procedural success defined as residual carotid artery stenosis $\leq 30\%$ was achieved in 97 (97%) patients. In 2 cases, additional stent implantation was needed. In all patients, stent implantation was followed by stent post-dilation. An additional stent post-dilation with a 0.5 mm larger balloon was performed in 2 (2%) patients due to angiographic criteria of plaque prolapse through the stent struts. Debris in the protection devices was estimated in one centre. Embolic material was found in 15/47 (32%) patients.

Representative cases of CAS with the MER™ stent are shown in Figures 2 and 3.

There was a single case of a major stroke at day four post procedure. No periprocedural or in-hospital myocardial infarctions or deaths were observed. There were no cases of death, myocardial infarction, or stroke between discharge and day 30 (Table II, Figure 4). Doppler ultrasound assessment of the implanted stents confirmed optimal stent apposition with maintained patency of all stents at 1 year in surviving patients. During 1-year follow-up 1 patient developed in-stent restenosis that required a repeated procedure. The optimal clinical and angiographic effect was achieved in this case. There were 3 deaths at 1-year follow-up: 1 due to complications after myocardial infarction, 1 due to complications during treatment of acute leg ischaemia, and 1 due to suicide. Finally, Kaplan-Meier survival function showed 97% 1-year overall survival and 99% stroke-free survival. Major adverse event (MAE)-free survival was 94% during 1-year follow-up. No differences between symptomatic and asymptomatic patients were observed (Figure 4), but with 1 event in 100 patients the study was not powered for any statistical evaluation of the potential stent behaviour difference in symptomatic vs. asymptomatic carotid stenosis.

Discussion

In a cohort of 100 unselected patients qualified for CAS, we confirmed a good safety and efficacy profile of the implantation of a new MER™ CAS device. More importantly, the achieved results met the established performance goals for percutaneous carotid procedures.

The number of CAS procedures is growing, and new stents, as well as protective devices or access modes (e.g. direct transcarotid access), have proven high efficacy in percutaneous treatment of atherosclerotic changes in the brain-supplying arteries [9–11]. Several years of experience in CAS and the growing significance of proximal devices used for CAS have caused a marked reduction of the periprocedural complication rate and a shift from periprocedural towards postprocedural complications [12].

Table I. Baseline characteristics of the studied group and comparison between asymptomatic and symptomatic subjects

Variable	Asymptomatic (n = 56)	Symptomatic (n = 44)	Total (n = 100)	P-value
Demographic and clinical characteristics:				
Male gender	33 (58.9%)	28 (63.6%)	61 (61.0%)	0.63
Age [years]	68.40 ±7.83	68.32 ±8.7	68.36 ±8.20	0.73
Hypercholesterolaemia	43 (76.8%)	28 (63.6%)	71 (71.0%)	0.15
Family history of stroke	3 (5.4%)	8 (18.2%)	11 (11.0%)	0.06
Current or former smoker	27 (48.2%)	30 (68.2%)	57 (57.0%)	0.0453*
Diabetes mellitus	19 (33.9%)	20 (45.5%)	39 (39.0%)	0.24
Arterial hypertension	52 (92.9%)	39 (88.6%)	91 (91.0%)	0.50
SBP [mm Hg]	153.98 ±24.45	150.50 ±21.24	152.45 ±23.04	0.46
DBP [mm Hg]	76.77 ±10.46	80.43 ±11.88	78.38 ±11.20	0.23
Previous TIA	5 (8.9%)	14 (31.8%)	19 (19.0%)	0.0038*
Time since previous TIA:				0.0012*
< 6 months	0 (0.0%)	12 (85.7%)	12 (63.2%)	
6–12 months	0 (0.0%)	1 (7.1%)	1 (5.2%)	
≥ 12 months	5 (100.0%)	1 (7.1%)	6 (31.6%)	
Ipsilateral TIA	4 (80.0%)	12 (85.7%)	16 (84.2%)	1.00
Amaurosis fugax	0 (0.0%)	4 (28.6%)	4 (21.1%)	0.53
Previous stroke	13 (23.2%)	30 (68.2%)	43 (43.0%)	< 0.0001*
Time since previous stroke:				< 0.0001
< 6 months	0 (0%)	27 (90.0%)	27 (62.8%)	
6–12 months	4 (30.8%)	0 (0%)	4 (9.3%)	
≥ 12 months	9 (69.2%)	3 (10.0%)	12 (27.9%)	
Stroke type:				–
Ischaemic	13 (100.0%)	30 (100.0%)	43 (100.0%)	
Haemorrhagic	0 (0.0%)	0 (0.0%)	0 (0.0%)	
Ipsilateral stroke	3 (23.1%)	26 (86.7%)	29 (67.4%)	0.0001*
Hemiparesis or hemiplegia	8 (66.7%)	24 (80.0%)	32 (76.2%)	0.43
Previous MI	15 (26.8%)	10 (22.7%)	25 (25.0%)	0.64
Previous PCI	22 (39.3%)	10 (22.7%)	32 (32.0%)	0.07
Previous CABG	11 (19.6%)	2 (4.6%)	13 (13.0%)	0.0259*
Laboratory tests:				
Hgb [g/dl]	13.59 ±1.29	14.32 ±1.29	13.91 ±1.33	0.0060*
Serum creatinine [mg/dl]	1.00 ±0.27	1.05 ±0.30	1.02 ±0.28	0.31
eGFR [ml/min/1.73 m ²]	73.48 ±18.80	66.66 ±18.30	70.75 ±18.79	0.07
PLT [× 1000/μl]	238.46 ±59.84	256.89 ±79.94	246.57 ±69.64	0.36
RBC [× 10 ⁶ /mm ³]	4.52 ±0.43	4.72 ±0.47	4.61 ±0.46	0.0311*
TSH [μIU/ml]	1.89 ±2.08	1.44 ±1.05	1.74 ±1.80	0.63
ALT [IU/l]	21.59 ±8.65	32.85 ±31.97	25.63 ±20.76	0.33

SBP – systolic blood pressure, DBP – diastolic blood pressure, TIA – transient ischemic attack, MI – myocardial infarction, PCI – percutaneous coronary intervention, CABG – coronary artery bypass grafting, Hgb – haemoglobin, eGFR – estimated glomerular filtration rate, PLT – platelets, RBC – red blood count, TSH – thyroid stimulating hormone, ALT – alanine aminotransferase, ASA – aspirin, ACEI – angiotensin convertase enzyme inhibitor. * P-value less than 0.05.

Table II. Procedure summary and comparison between asymptomatic and symptomatic subjects

Variable	Asymptomatic (n = 56)	Symptomatic (n = 44)	Total (n = 100)	P-value
Duplex ultrasound				
%DS (NASCET)	77.00 ±8.75	75.38 ±10.69	76.29 ±9.63	0.30
Procedural data:				
Femoral access site	56 (100.0%)	44 (100.0%)	100 (100.0%)	–
Target lesion:				0.06
CCA	5 (8.9%)	0 (0.0%)	5 (5.0%)	
ICA	51 (91.1%)	44 (100.0%)	95 (95.0%)	
Baseline %DS (angiography)	82.38 ±7.18	81.48 ±11.24	81.98 ±9.15	0.62
RVD [mm]	5.70 ±0.82	5.59 ±1.05	5.65 ±0.93	0.93
Lesion length [mm]	18.58 ±8.32	15.48 ±7.68	17.22 ±8.15	0.09
Calcification	22 (39.3%)	26 (59.1%)	48 (48.0%)	0.0491*
EPD used	56 (100.0%)	44 (100.0%)	100 (100.0%)	–
EPD device:				0.13
Emboshield	4 (7.1%)	1 (2.3%)		
FilterWire	15 (26.8%)	16 (36.4%)		
Mo.Ma	13 (21.2%)	6 (13.6%)		
Robin	3 (5.4%)	7 (15.9%)		
SpiderFX	15 (26.8%)	13 (29.6%)		
WIRION	6 (10.7%)	1 (2.3%)		
Proximal protection	13 (23.2%)	6 (13.6%)	19 (19.0%)	0.22
Direct stenting	26 (46.4%)	29 (65.9%)	55 (55.0%)	0.05
Postdilatation	56 (100.0%)	44 (100.0%)	100 (100.0%)	–
%DS post procedure (angiography)	12.80 ±6.58	12.16 ±10.88	12.52 ±8.70	0.20
Procedural success (%DS ≤ 30%)	56 (100.0%)	41 (93.2%)	97 (97.0%)	0.08
Periprocedural complications:				
Death	0 (0.0%)	0 (0.0%)	0 (0.0%)	–
Periprocedural stroke	0 (0.0%)	0 (0.0%)	0 (0.0%)	–
Periprocedural TIA	0 (0.0%)	0 (0.0%)	0 (0.0%)	–
Periprocedural MI	0 (0.0%)	0 (0.0%)	0 (0.0%)	–
Dissection	0 (0.0%)	1 (2.3%)	1 (1.0%)	0.44
Perforation	0 (0.0%)	0 (0.0%)	0 (0.0%)	–
Need for 2 nd stent implantation	0 (0.0%)	2 (4.6%)	2 (2.0%)	0.19
Vascular access site complications	0 (0.0%)	0 (0.0%)	0 (0.0%)	–

%DS – % diameter stenosis, NASCET – North American Symptomatic Carotid Endarterectomy, CCA – common carotid artery, ICA – internal carotid artery, Fr – French, RVD – reference vessel diameter, EPD – embolic protection device, TIA – transient ischaemic attack, MI – myocardial infarction. * P-value less than 0.05.

It is estimated that 2/3 of all complications that occur after the CAS procedure are caused by migration of embolic material through the stent cells. Therefore, adequate stent apposition to the atherosclerotic plaque and artery wall is crucial and can be best obtained with the use of open-cell stents.

A second key element is to continuing dual antiplatelet therapy for three months and acetylsalicylic acid lifelong. The size of the self-expandable MER™ stent cell is approximately 6.2 mm², so it fits lower value of all open-cell-design stents. This is a great advantage in stent design if one compares the cell area with that of the Accu-

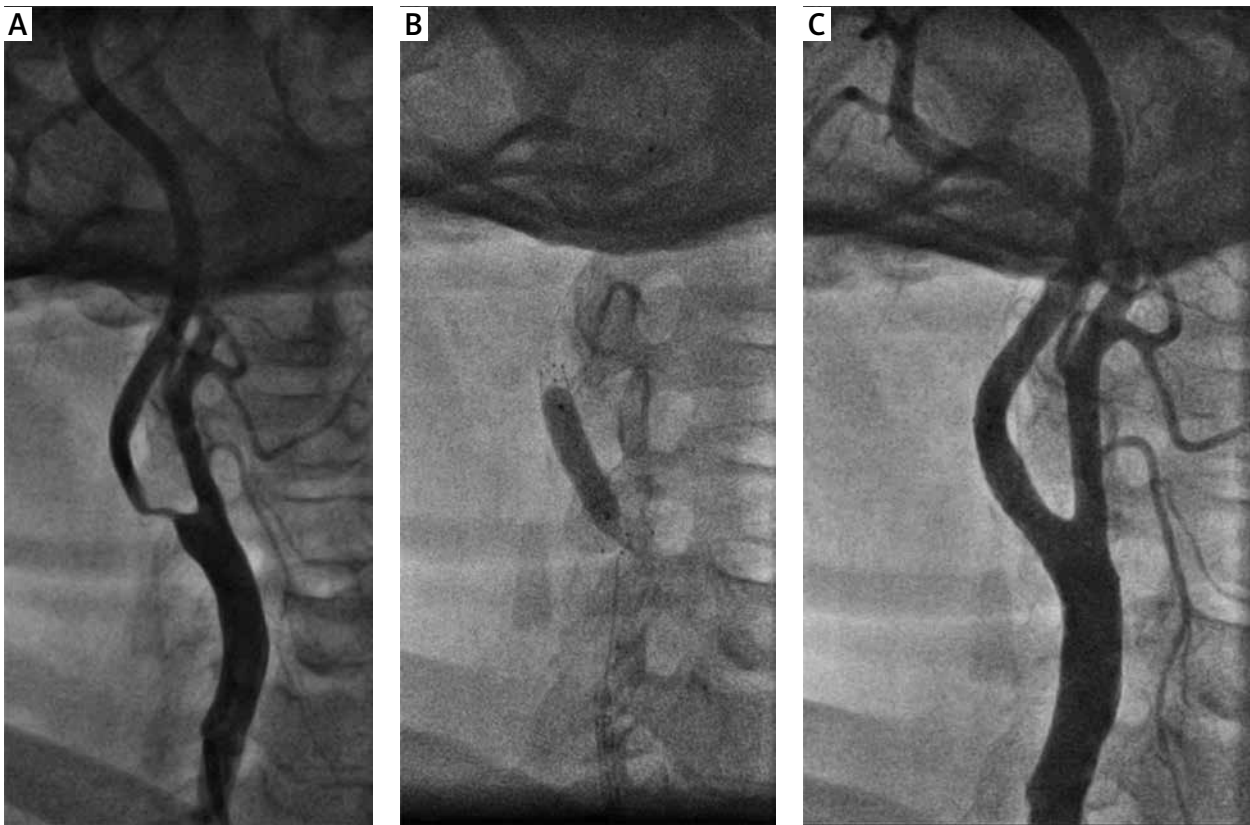

Figure 2. A – Symptomatic 80% right internal carotid artery stenosis. B – Protection with SpiderFX and MER™ stent 6–8 × 30 mm implantation followed by 5.0 × 20 mm balloon postdilatation. C – Excellent angiographic stent apposition with no residual stenosis

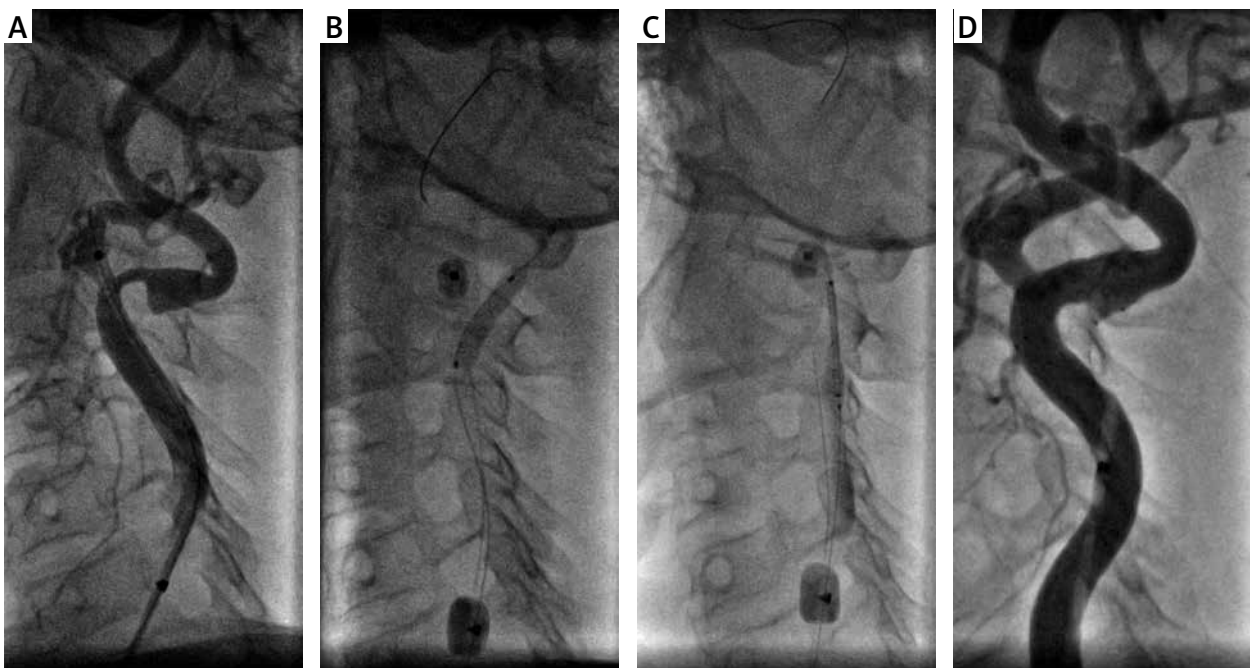

Figure 3. A – Tight symptomatic left internal carotid artery stenosis with severe double angulation > 90°. The use of an 0.014 inch Grandslam support guidewire required due to the extreme angulation of the artery. B – Proximal protection with 8 Fr Mo.Ma – predilatation with 3.0 × 20 mm coronary balloon catheter. C – MER™ stent 7.0 × 20 mm implantation. D – Final optimal angiographic result

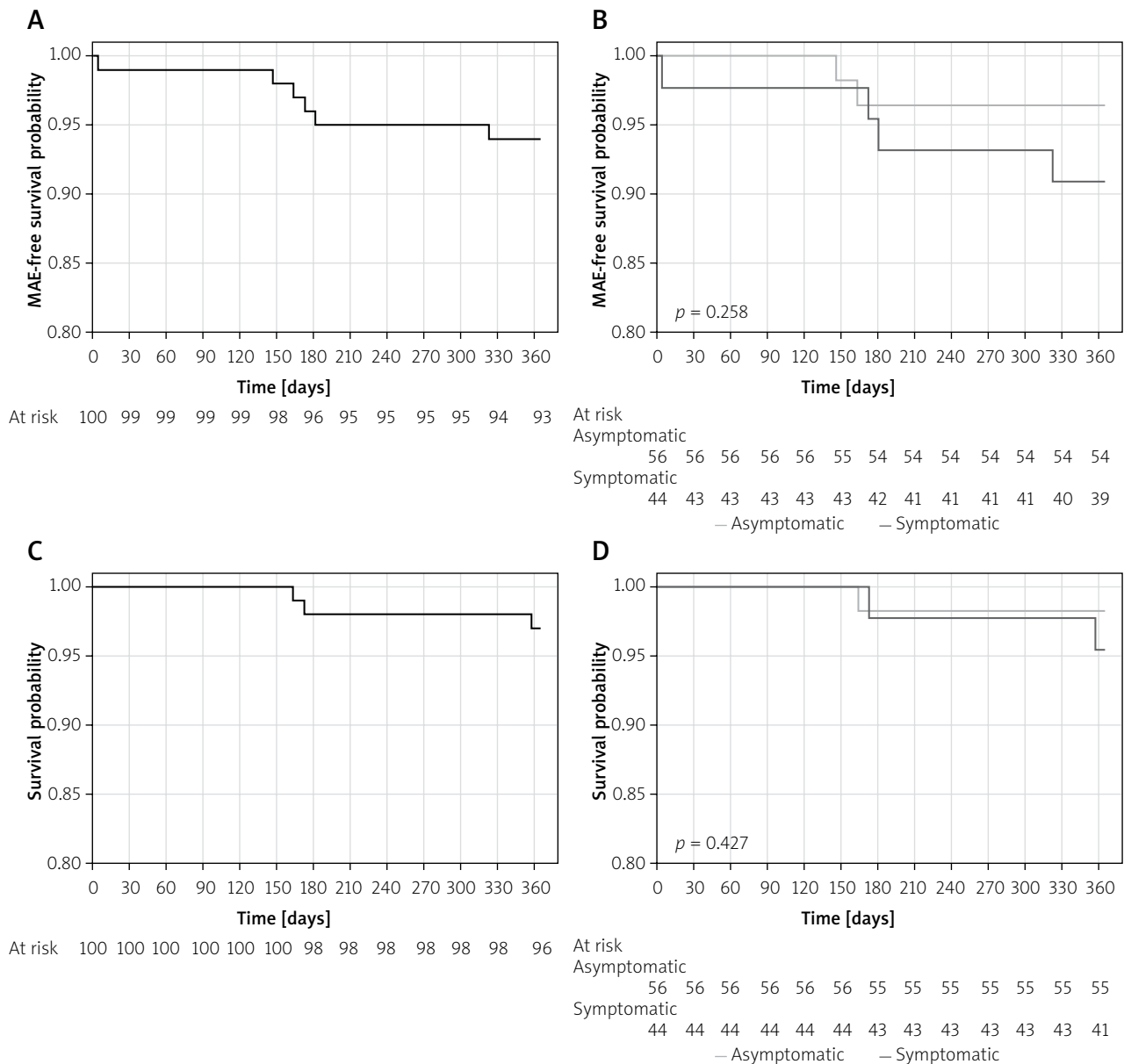

Figure 4. One-year Kaplan-Meier event-free survival curves for patients undergoing carotid artery stenting with MER™ stents. **A** – MAE-free survival for all patients. **B** – MAE-free survival for the symptomatic and asymptomatic patients. **C** – Overall survival. **D** – Survival for the symptomatic versus asymptomatic patients

link (Abbott) stent, at 11.48 mm². This characteristic may influence the size of embolic material and therefore the clinical consequences caused by migration of atherosclerotic plaque parts to the cerebral circulation.

Bosiers *et al.* [13] demonstrated that the use of open-cell stents is related to a higher risk of complications in comparison to closed-cell stents. However, our previous studies did not demonstrate differences in immediate and long-term results of CAS between both types of stents if cerebral protection devices and closed-cell stents were used in symptomatic patients and in patients with high-risk lesions [3]. It should be noted that open-cell stents adapt better to tortuous segments of carotid arteries, and therefore they have a well-established position as first-

choice stents in patients with tortuous and calcified carotid arteries treated with the endovascular method [14].

In a 2-year observation, Muller-Hulsbeck *et al.* found no difference in complications between open- and closed-cell stents implanted in the carotid arteries [15]. Recently published results of the largest meta-analysis presented by De Vriest *et al.* [16] showed no differences in 30-day and long-term complication rates between open- and closed-cell stents.

Today we have a new generation of mesh stents, which can be used safely in high-risk lesions. First reports with Roadsaver and CGuard mesh stents are extremely promising due to their very low 30-day complication rates [6, 7, 17].

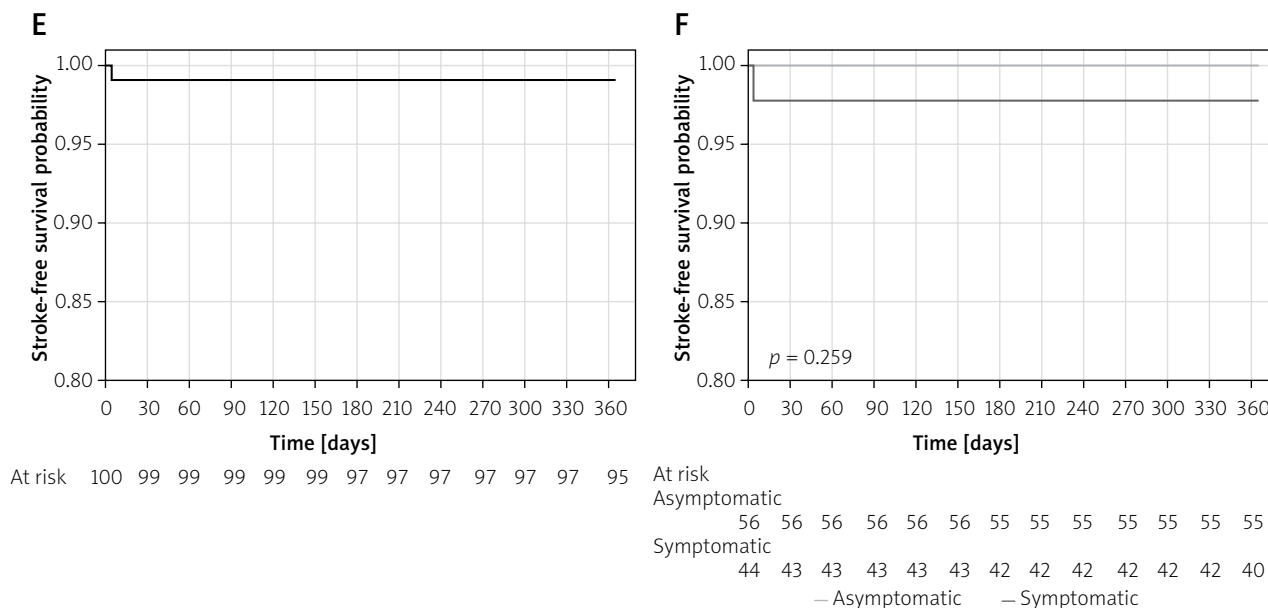

Figure 4. Cont. **E** – Freedom from stroke for all patients. **F** – Freedom from stroke for symptomatic and asymptomatic patients

MAE – major adverse event; cumulative incidence of death, stroke, and myocardial infarction.

In our study using the open-cell MER™ stent, we confirmed a very low complication rate of 1% during 30-day follow-up. It should be noted that one major stroke was diagnosed in a symptomatic patient shortly after an ischaemic incident, with new neurological symptoms at day four after CAS procedure, with partial aphasia that persisted for over 24 h after the incident.

MER™ stents have relatively small area cells, at 6.2 mm², which could also have influenced the good results of the procedure in the analysed group. During 11 months of follow-up we did not observe any additional strokes. Only 3 deaths were observed, including one due to suicide and another one due to complicated treatment of leg ischaemia.

Nowadays, it is difficult to perform CAS solely with the use of closed-cell stents. The properties of nitinol self-expandable stents are frequently crucial for correct conduction of a CAS procedure. However, the selection of stent used for CAS should be based on the morphology of the atherosclerotic plaque and on the anatomy of the narrowed artery [3, 4, 14]. The MER™ stent could replace the Cristallo Ideale (Medtronic) hybrid stent, which was withdrawn from the market several years ago. Also, the use of the Paladin (ContegoMedical) system with the open-cell carotid stent is an option in high-risk lesions [18].

The great advantage of the MER™ stent is its crossing profile. All sizes of these stents are 5 Fr compatible, which allows the use of a 6 Fr guiding catheter or 5 Fr shuttle sheath. Recently, we have observed a lot of interest in CAS procedures from the radial approach [19]. It is important that this stent can be used from the radial

access even for the treatment of very tortuous common or internal carotid arteries.

The 1-year in-stent restenosis rate in our group is lower than the average presented in literature (1% vs. 4.6–6.3%) [20]. The explanation for this finding may be the open-cell design of the stent, which provides adequate stent apposition and routine post-dilatation, giving optimal stent expansion and lumen gain.

A high rate of direct stenting may be a theoretical advantage. However, Lauricella *et al.* have recently presented data showing that target-diameter predilatation (without further postdilatation) may be associated with a significantly lower rate of macroscopic debris in protection devices [21].

Results from this multi-centre study indicate that MER™ stent-supported carotid angioplasty may be a safe and durable procedure.

Limitations

The main limitation of the study is the fact that it was a one arm, non-blinded, non-randomised study, so a head-to-head comparison of different treatment strategies was not possible.

Moreover, no pre-procedural and post-procedural diffusion-weighted magnetic resonance cerebral imaging [22] was performed, so we could not define the effect of CAS procedures in this study on post-CAS cerebral embolism [23]. Finally, visualisation in this study was limited to the clinically routine techniques of duplex Doppler and angiography, so we could not evaluate in detail the lumen of the artery post-procedure [24, 25].

Conclusions

Carotid artery stenting with nitinol open-cell MER™ 5F stents is safe. The rate of periprocedural and 30-day complications is lower than the rates accepted by ESC guidelines. The results of 1-year follow-up are favourable and may support the use of this stent in the majority of symptomatic and asymptomatic patients scheduled for CAS.

Conflict of interest

This study was sponsored by Balton, Warsaw, Poland. PP and AK received lecture honoraria and travel grants from Balton. No other conflicts of interest exist in relation to the presented data.

References

- Brott TG, Hobson RW, Howard G, et al. Stenting versus endarterectomy for treatment of carotid-artery stenosis. *N Engl J Med* 2010; 363: 11-23.
- Pieniżek P. A new era for the stenting of the carotid arteries in the light of the CREST study. *Kardiol Pol* 2010; 68: 1086-7.
- Pieniżek P, Musiałek P, Kablak-Ziembicka A, et al. Carotid artery stenting with patent and lesion tailored selection of the neuro-protection system and stent type: early and 5-year results from a prospective academic registry of 535 consecutive procedures (TARGET-CAS). *J Endovasc Therapy* 2008; 3: 249-62.
- Cremonesi A, Gieowarsing S, Spagnolo B, et al. Safety, efficacy and long-term durability of endovascular therapy for carotid artery disease: the tailored-carotid artery stenting. Experience of a single high volume center (tailored – CASE Registry). *Eurointervention* 2009; 5: 589-98.
- Bosiers M, Deloose K, Verbist J, et al. What practical Factor guide the choice of stent and protection device during carotid angioplasty. *Eur J Vasc Endovasc Surg* 2008; 35: 637-43.
- Machnik R, Paluszek P, Tekieli Ł, et al. Mesh-covered (Roadsaver) stent as a new treatment modality for symptomatic or high-risk carotid stenosis. *Adv Interv Cardiol* 2017; 13: 130-4.
- Musiałek P, Mazurek A, Trystula M, et al. Novel PARADIGM in carotid revascularisation: Prospective evaluation of All-comer perCutaneous cArotID revascularisation in symptomatic and Increased-risk asymptomatic carotid artery stenosis using CGuard™ MicroNet-covered embolic prevention stent system. *EuroIntervention* 2016; 12: e658-70.
- Bates ER, Babb JD, Casey DE, et al. ACCF/SCAI/ SVMB/SIR/ASITN 2007 clinical expert consensus document on carotid stenting. *J Am Coll Cardiol* 2007; 49: 126-70.
- Aboyans V, Ricco JB, Bartelink MEL, et al. 2017 ESC Guidelines on the Diagnosis and Treatment of Peripheral Arterial Diseases, in collaboration with the European Society for Vascular Surgery (ESVS): Document covering atherosclerotic disease of extracranial carotid and vertebral, mesenteric, renal, upper and lower extremity arteries Endorsed by: the European Stroke Organization (ESO) The Task Force for the Diagnosis and Treatment of Peripheral Arterial Diseases of the European Society of Cardiology (ESC) and of the European Society for Vascular Surgery (ESVS). *Eur Heart J* 2018; 39: 763-816.
- Musiałek P, Hopkins LN, Siddiqui AH. One swallow does not a summer make but many swallows do: accumulating clinical evidence for nearly-eliminated peri-procedural and 30-day complications with mesh-covered stents transforms the carotid revascularisation field. *Adv Interv Cardiol* 2017; 13: 95-106.
- Brott TG, Helperin JL, Abbara S, et al. ASA/ACCF/AHA/AANN/ACR/ASNR/CNS/SAIP/SCAI/ISIR/SNTS/SVM/SVS Guidelines on the management of the patients with extracranial carotid and vertebral artery disease. *Catheter Cardiovasc Interv* 2013; 81: E76-123.
- Cremonesi A, Setacci C, Maneti R, et al. Carotid angioplasty and stenting; lesion related treatment strategy. *Eurointervention* 2005; 1: 289-95.
- Bosiers M, de Donato G, Deloose K, et al. Does free cell area influence the outcome in carotid artery stenting? *Eur J Endovasc Surg* 2007; 33: 135-41.
- Schillinger M, Minar E. Matching carotid anatomy with carotid stents. *J Cardiovasc Surg* 2008; 49: 723-7.
- Muller-Hulsbeck S, Preus H, Elhott H, et al. CAS which stent for which lesion. *J Cardiovasc Surg* 2009; 50: 767-72.
- De Vries EE, Meershoek AJA, Vonken EJ, et al. A meta-analysis of the effect of stent design on clinical and radiologic outcomes of carotid artery stenting. *J Vasc Surg* 2019; 69: 1952-61.
- Schofer J, Musiałek P, Bijuklic K, et al. A prospective, multi-center study of a novel mesh-covered carotid stent: the CGuard CARENET Trial (Carotid Embolic Protection Using MicroNet). *JACC Cardiovasc Interv* 2015; 8: 1229-34.
- Langhoff R, Schofer J, Scheinert D, et al. Double filtration during carotid artery stenting using a novel post-dilation balloon with integrated embolic protection. *JACC Cardiovasc Interv* 2019; 12: 395-403.
- Ruzsa Z, Sasko K. Transradial/transbrachial carotid artery stenting with proximal or distal protection: a promising technique for the reduction of vascular complications and stroke. *J Endovasc Ther* 2016; 23: 561-5.
- Touzé E, Trinquart L, Felgueiras R, et al. A clinical rule (sex, contralateral occlusion, age, and restenosis) to select patients for stenting versus carotid endarterectomy: systematic review of observational studies with validation in randomized trials. *Stroke* 2013; 44: 3394-400.
- Lauricella A, Berchiolli R, Moratto R, et al. Impact of plaque dilation before carotid artery stent deployment. *J Vasc Surg* 2020; 71: 842-53.
- Schofer J, Musiałek P, Bijuklic K, et al. A prospective, multi-center study of a novel mesh-covered carotid stent: the CGuard CARENET Trial (Carotid Embolic Protection Using MicroNet). *JACC Cardiovasc Interv* 2015; 17: 1229-34.
- Schofer J, Arendt M, Tübler T, et al. Late cerebral embolization after emboli-protected carotid artery stenting assessed by sequential diffusion-weighted magnetic resonance imaging. *JACC Cardiovasc Interv* 2008; 1: 571-7.
- Musiałek P, Pieniżek P, Tracz W, et al. Safety of embolic protection device-assisted and unprotected intravascular ultrasound in evaluating carotid artery atherosclerotic lesions. *Med Sci Monit* 2012; 18: MT7-18.
- Kotsugi M, Takayama K, Myouchin K, et al. Carotid artery stenting: investigation of plaque protrusion incidence and prognosis. *JACC Cardiovasc Interv* 2017; 24: 824-31.