

Scarlatiniform Rash Caused by *Mycoplasma pneumoniae*

Arooj Mohammed ¹, Sahand Rahnema-Moghadam ²

1. Miscellaneous, Indiana University School of Medicine, Indianapolis, USA 2. Dermatology, Indiana University School of Medicine, Indianapolis, USA

Corresponding author: Arooj Mohammed, asmohamm@umail.iu.edu

Abstract

Mycoplasma pneumoniae is a significant cause of acute respiratory disease in children and young adults. We describe a case of a 15-year-old boy who presented with an unusual scarlatiniform rash in the setting of a positive *Mycoplasma pneumoniae* IgM but negative anti-streptolysin antibody. While mycoplasma infections with cutaneous manifestations such as scarlatiniform exanthema have been described in textbooks, there are no reports in the primary literature. We wish to highlight the recognition of alternate presentations of mycoplasma, and briefly discuss the role of molecular mimicry in its pathogenesis.

Categories: Dermatology, Infectious Disease

Keywords: mycoplasma pneumonia, scarlatiniform rash, pastia's lines, doxycycline, molecular mimicry, infection

Introduction

A 15-year-old boy presented to the dermatology clinic during the transition between summer and fall seasons with a red, diffuse papular rash on his chest, face, arms, and legs. He also displayed photophobia, pulsating headaches, nuchal rigidity, malaise, and myalgias in the upper back and shoulders. A fever with a temperature of 104°F (40°C) prompted a visit to the ED, where the patient was prescribed clindamycin for possible scarlet fever given the appearance of his rash, but his symptoms did not improve. He continued to have malaise, myalgias, nuchal rigidity, and skin eruption. On questioning, a week or two before the onset of rash and urethritis he had a cough, myalgias, and generalized malaise, though he was still able to go to school. He had a dog that would go outside and had been treated for fleas. He would sometimes go camping but had not since the summer.

Case Presentation

Inspection and palpation of the skin revealed diffuse plaques of erythema throughout the arms, trunk, and back along with some rough papules. At the tongue, there was white pseudomembranous exudate that was easily wiped away; furthermore there were enlarged fungiform papilla of the tongue and circumoral pallor (Figure 1).

Received 06/10/2020

Review began 06/20/2020

Review ended 06/24/2020

Published 06/28/2020

© Copyright 2020

Mohammed et al. This is an open access article distributed under the terms of the Creative Commons Attribution License CC-BY 4.0., which permits unrestricted use, distribution, and reproduction in any medium, provided the original author and source are credited.

How to cite this article

Mohammed A, Rahnema-Moghadam S (June 28, 2020) Scarlatiniform Rash Caused by *Mycoplasma pneumoniae*. Cureus 12(6): e8881. DOI 10.7759/cureus.8881

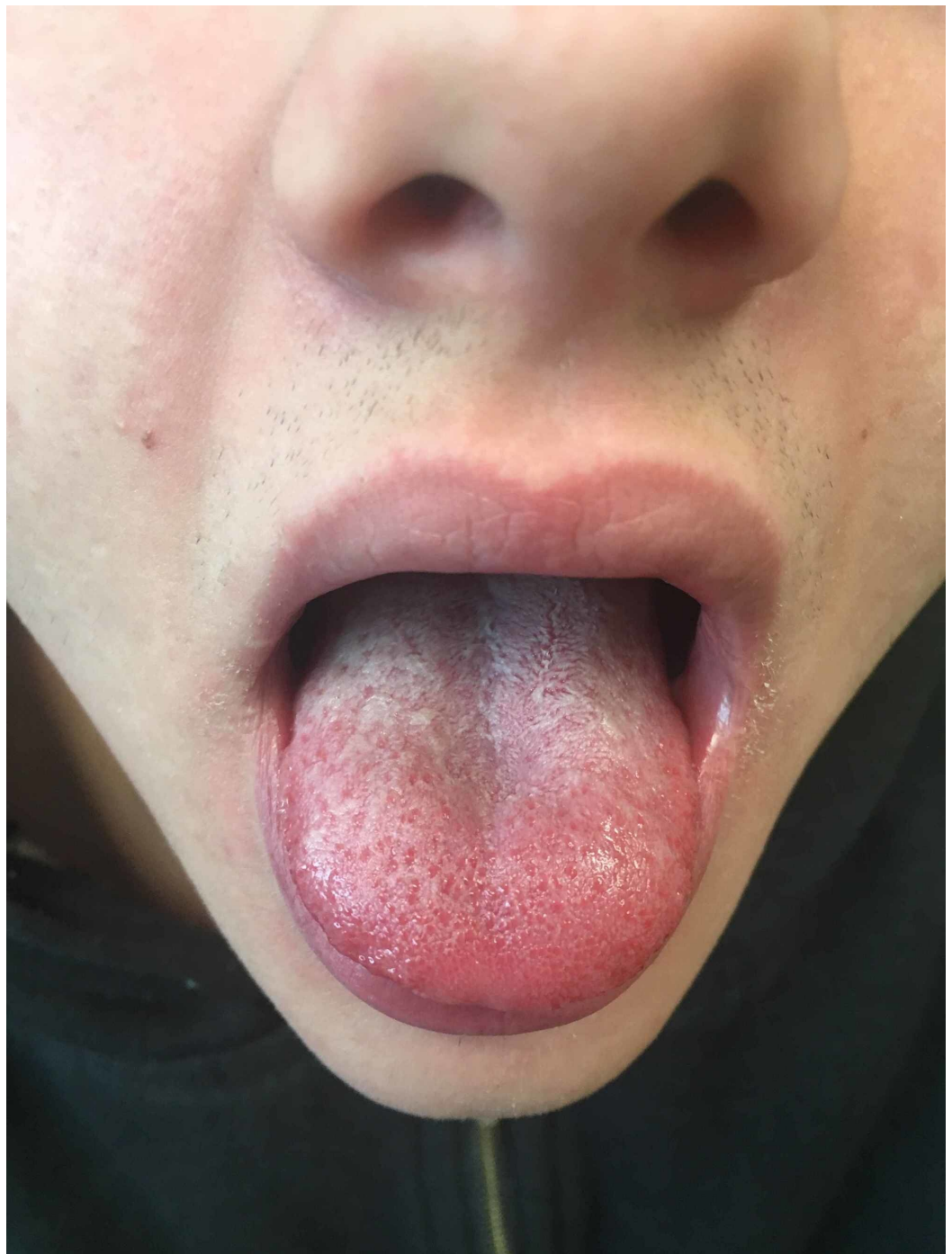

FIGURE 1: Enlarged fungiform papilla.

Enlarged fungiform papilla at an inflamed tongue with white exudate that was able to be scraped off. Circumoral pallor is present at the upper cutaneous lip.

At the arms, there was a linear array of petechiae at the antecubital fossa, and scattered petechiae to the lower extremities -- all dull rather than bright red (Figure 2).

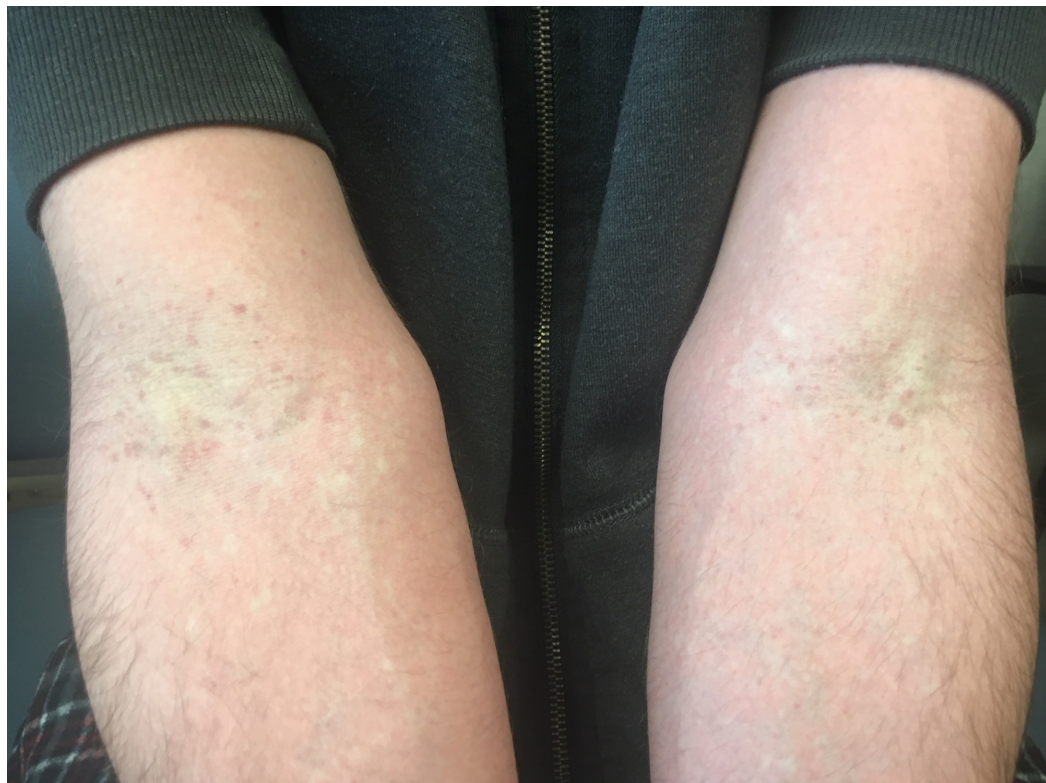

FIGURE 2: Petechiae.

Petechiae at the antecubital fossa-analogous to Pastia's lines.

Laboratory investigations showed low leukocytes, platelets, sodium, and elevated creatinine and aspartate aminotransferase (AST). Anti-streptolysin antibodies (ASO) were checked to evaluate for scarlet fever and were normal. Blood and throat cultures were also negative. The patient's constitutional symptoms, myalgias, and headaches that developed acutely during the summer/fall suggested an atypical organism as the cause of infection. Given the patient's exposure to pets with flea problems, a rickettsial illness such as murine typhus was considered as were atypical pneumonia organisms. However, testing for Q-fever, *Chlamydia pneumoniae*, *C. psittaci*, *C. trachomatis*, and rickettsial disease were all negative. Testing for *Mycoplasma pneumoniae* IgM was found positive. Doxycycline 100 mg twice daily was prescribed for a seven-day course. Within 48 hours, the patient's exanthema, enanthem, and constitutional symptoms had resolved.

Discussion

In children and young adults, *Mycoplasma pneumoniae* is a significant cause of acute respiratory disease and may account for an estimated 50% of summer pneumonias [1]. Skin eruptions occur during the course of infection, with the most described being Stevens-Johnson like syndrome (SJS) of *Mycoplasma* induced rash and mucositis (MIRM). Erythema nodosum and Gianotti-Crosti syndrome have also been reported, as well as isolated mucositis without skin lesions [Fuchs syndrome, or *Mycoplasma pneumoniae*-associated mucositis (MPAM)] [2]. While scarlatiniform mycoplasma infections have been described in textbooks, there are no reports in the primary literature [2]. These varied morphologies may result from the distinct pathophysiology responsible for mucocutaneous diseases associated with *Mycoplasma*.

Potential mechanisms of *Mycoplasma*-induced skin disease include direct cytotoxic injury to

epithelial cells, immune complex-mediated vascular injury, or autoimmune attack. Exposure to *M. pneumoniae* is theorized to result in the development of autoantibodies against mycoplasma p1-adhesion molecules, which share extensive sequence homology to mucosal keratinocyte antigens [3-5]. This molecular mimicry is thought to go along with the finding that Mycoplasma has been isolated from the respiratory tract rather than cutaneous lesions in MPAM, supporting an autoimmune response theory over one of direct pathologic effect [6].

Erythromycin, tetracyclines (particularly doxycycline), and fluoroquinolones administered for 7-14 days are equally effective in treating *M. pneumoniae* infections. Tetracyclines are efficacious for most mycoplasmas and chlamydia infections and are the treatment of choice for rickettsial disease [2]. Given the pathophysiology of an autoimmune reaction leading to Mycoplasma associated eruptions, antibiotics may treat an infection but may not alter the course of eruption [6].

Conclusions

In this case, we aimed to highlight a rare presentation of *M. pneumoniae* as a scarlatiniform rash and discuss the role of molecular mimicry in its pathogenesis. Clinicians should be aware of this unique manifestation and consider this in the differential diagnosis of patients admitted with scarlatiniform rash.

Additional Information

Disclosures

Human subjects: Consent was obtained by all participants in this study. **Conflicts of interest:** In compliance with the ICMJE uniform disclosure form, all authors declare the following: **Payment/services info:** All authors have declared that no financial support was received from any organization for the submitted work. **Financial relationships:** All authors have declared that they have no financial relationships at present or within the previous three years with any organizations that might have an interest in the submitted work. **Other relationships:** All authors have declared that there are no other relationships or activities that could appear to have influenced the submitted work.

References

1. Bolognia JL, Schaffer JV, Cerroni L: Fungal Diseases. 4th Ed. Elsevier Limited, Amsterdam; 2018.
2. James W, Berger T, Elston D, Neuhaus I: Diseases resulting from fungi and yeasts . Andrews' Diseases of the Skin. 12th ed. Elsevier, Amsterdam; 2016. 285-318.
3. Baseman JB, Tully JG: Mycoplasmas: sophisticated, reemerging, and burdened by their notoriety. *Emerg Infect Dis.* 1997, 3:21-32.
4. Canavan TN, Mathes EF, Frieden I, Shinkai K: Mycoplasma pneumoniae-induced rash and mucositis as a syndrome distinct from Stevens-Johnson syndrome and erythema multiforme: a systematic review. *J Am Acad Dermatol.* 2015, 72:239-245. [10.1016/j.jaad.2014.06.026](https://doi.org/10.1016/j.jaad.2014.06.026)
5. Bressan S, Mion T, Andreola B, Bisogno G, Dalt LD: Severe Mycoplasma pneumoniae-associated mucositis treated with immunoglobulins. *Acta Paediatrica.* 2011, 100:238-240. [10.1111/j.1651-2227.2011.02342.x](https://doi.org/10.1111/j.1651-2227.2011.02342.x)
6. Meyer Sauter PM, Goetschel P, Lautenschlager S: Mycoplasma pneumoniae and mucositis - part of the Stevens-Johnson syndrome spectrum. *JDDG.* 2012, 10:740-745. [10.1111/j.1610-0387.2012.07951.x](https://doi.org/10.1111/j.1610-0387.2012.07951.x)