REVIEW



Jejunal obstruction due to rare internal hernia between skeletonized external iliac artery and vein as late complication of laparoscopic hysterectomy with pelvic lymphadenectomy—case report and review of literature

Felix Frenzel¹ · Sebastian Hollaender² · Peter Fries¹ · Russalina Stroeder³ · Jonas Stroeder¹

Received: 20 February 2020 / Accepted: 28 July 2020 / Published online: 7 August 2020 © The Author(s) 2020

Abstract

Background Internal herniation of small intestine in the lesser pelvis alongside iliac vasculature is a rare occurrence. Skeletonization of iliac vessels during pelvic lymph node dissection (LND), as part of surgical staging or treatment of patients with uterine, ovarian or urogenital cancer, is a strict prerequisite for orifice formation.

Case presentation A 68-year-old woman presented at the emergency department with complaints of constipation for the last 3 days and acute-onset abdominal pain, nausea and vomiting since few hours. She had a history of laparoscopic hysterectomy, bilateral salpingo-oophorectomy and para-aortic and pelvic LND 7 years ago. A distended abdomen with diffuse tenderness on palpation was noted. A CT scan demonstrated bowel obstruction secondary to an incarcerated hernia underneath an elongated right external iliac artery. During an emergency exploratory laparotomy, the incarcerated bowel was reduced and the hernial orifice closed with a running suture. The patient had an uneventful postoperative period and was discharged on the fifth postoperative day.

Discussion This rare internal hernia can manifest with non-specific symptoms of small bowel obstruction at any given point after index surgery, sometimes even after several years free of complaints. Contrast-enhanced computed tomography is the method of choice for fast and reliable diagnosis and helps in planning the necessary emergency laparotomy.

Conclusion This life-threatening complication adds to the current controversy of pelvic and para-aortic lymphadenectomy in patients with endometrial cancer. Primary closure of peritoneal defects should be considered to potentially prevent internal hernias, especially when elongated iliac vessels are present.

Keywords Internal hernia \cdot Lymphadenectomy \cdot Small bowel obstruction \cdot Iliac vessels \cdot Case report

Electronic supplementary material The online version of this article (https://doi.org/10.1007/s00404-020-05724-x) contains supplementary material, which is available to authorized users.

Felix Frenzel felix.frenzel@uks.eu

- ¹ Clinic for Diagnostic and Interventional Radiology, Saarland University Medical Center, 66421 Homburg, Saar, Germany
- ² Clinic for General, Abdominal and Vascular Surgery, Saarland University Medical Center, 66421 Homburg, Saar, Germany
- ³ Clinic for Gynecology and Obstetrics, Saarland University Medical Center, 66421 Homburg , Saar, Germany

Introduction

Internal hernias originate from passage of intestinal structures, usually small intestine, through congenital or acquired apertures within the boundaries of the peritoneal cavity. Clinical complaints result from obstruction of intestinal loops, which may end up necrotic due to incarceration if left untreated. Similar to external hernias, they oftentimes present with signs of severe passage disorder: acute or subacute onset abdominal pain, nausea and vomiting as far as fecal vomiting. However, they can as well remain asymptomatic for a long time or present with intermittent or constant vague epigastric pain. Left paraduodenal herniation of jejunal loops through Landzert's fossa is the most common form of internal hernia [1].

Herniation of small intestinal loops in the lesser pelvis alongside the iliac vessels is a rare entity that has only been reported in eight cases in English-language literature today (Table 1). Removal of retroperitoneally located iliac vessels' peritoneal coverage ("skeletonization") is the prerequisite for hernial orifice formation and a consequence of pelvic lymphadenectomy (LND). The dissection of pelvic and para-aortic lymph nodes is a standard procedure in many operative cancer treatments and common in prostate, bladder, ovarian or cervical cancer. Small bowel obstruction (SBO) due to herniation underneath an exposed common iliac artery (CIA) was initially reported in 1978 following open pelvic LND during treatment of testicular teratocarcinoma [2]. Except for open LND in one patient with ovarian cancer, three further patients had a history of laparoscopic pelvic LND for treatment of cervical cancer, while three patients underwent robot-assisted pelvic LND for urological malignancies. Herniation was reported underneath external or common iliac artery as well as the space between right obturator nerve and umbilical artery in one patient.

Latency between surgery and onset of abdominal symptoms was variable in all prior cases published, ranging from 3 months to 4 years. We report the first case of a patient who underwent surgery for endometrial cancer, had an unusually long latency until onset of symptoms and featured a yet unreported orifice of herniation between the external iliac artery (EIA) and vein (EIV).

Case summary

A 68-year-old severely obese lady (BMI 37,6 kg/m²) presented with a few-hours history of acute-onset abdominal pain, nausea and vomiting in our clinic's internal medicine emergency department. She reported symptoms of constipation for 3 days prior to arriving at our clinic. Her medical and surgical history was empty apart from treatment of endometrioid endometrial adenocarcinoma with deep myometrial invasion (pT1b pN0 (0/30), L0, V0, R0; FIGO IB; Grade 2). She had undergone laparoscopic hysterectomy with bilateral salpingo-oophorectomy (H-BSO), para-aortic and pelvic LND as well as adjuvant vaginal brachytherapy over 3 weeks (7 Gy, 5 Gy, 5 Gy) 7 years ago in 2011. There was no abdominal surgery of any cause or abdominal complaints in the meantime.

Clinical examination revealed a distended abdomen with diffuse tenderness on palpation of the hypogastric region and slight muscular guarding. Initial abdominal X-ray revealed no classical signs of mechanical ileus. An abdominal sonography reported no pathological findings. Lab test indicated systemic infection with raised C-reactive protein (62 mg/l) and procalcitonin levels (0.1 ng/ml) as well as elevated leukocyte count $(13.8 \times 10^{3}/\mu)$. First of all, antibiotic treatment

for nitrite negative urinary tract infection was initiated due to leukocyturia (500/µl) and microhematuria in urine strip testing. A return-flow enema was performed due to the reported constipation.

Because of inflammatory markers continuing to rise (CRP 214 mg/l; PCT 0.45 ng/ml) under antibiotic therapy and in absence of pain relief despite the enema, a diagnostic contrast-enhanced computed tomography (CT) of the abdomen was performed the next day (Online Resource 1).

CT revealed mechanical SBO in the lower right abdomen with significant dilation, wall edema and contrast-enhancement of distal loops of jejunum and proximal loops of ileum. The cause was identified to be a herniation of the proximal ileum between the EIA and EIV in the right iliac fossa with consecutive significant stenosis of the bowel lumen, abrupt change of caliber and total collapse of the terminal ileum (Fig. 1). Strikingly, the right hemiabdomen showed a "dirty fat" sign with extensive streaky infiltration of visceral fat and enlarged lymph nodes as well as significant amounts of diffuse ascites with emphasis on the right paracolic gutter, caecum and perihepatic space. This raised suspicion of a generalized peritonitis, showing inflammatory involvement of the right ureter and giving an explanation to the positive urine test strip.

The same day, the decision for exploratory laparotomy was made to confirm the radiologic findings. Intraoperatively, the parietal peritoneum presented macroscopically reddened and showed vascular injections in the right upper and lower abdomen. A conventional abdominal lavage using 10 L of Ringer's lactate solution was performed to remove ubiquitous cloudy ascites and to decrease bacterial counts in diluted peritoneal fluid. Inspection of the right iliac fossa revealed a distended, gangrenous ileum loop caused by incarceration due to an internal herniation of the ileum between the skeletonized EIA and EIV (Fig. 2). Thorough inspection of the small intestine revealed no signs of perforation. There were no adhesions after former surgery that might have facilitated the herniation and no signs of actinic enteritis that would mimic the diagnosis. However, the ipsi- and contralateral iliac sites of lymphadenectomy showed striking anatomical differences. The right EIA was distinctly elongated and formed an arch, creating a significant free space between EIA and normal EIV which allowed the intestinal loop to become trapped underneath the artery. On the left side, the iliac vessels did not show any anatomical abnormalities. Left EIA and EIV were running side-byside and their adventitia did adhere, creating no preformed herniation orifice.

The incarcerated loop was removed from the hernial orifice and a segmental resection of 50 cm ileum was performed approximately 200 cm distally to the ligament of Treitz with primary side-to-side jejuno-ileal anastomosis. A running suture with resolvable suture material (PDS Gauge

| Patient | Cancer | Index operation | Operative approach | Obstructing vessel | latency ^a | Treatment of obstruction | Author | Year |
|------------------|--|---|--------------------|--|----------------------|--|--------------------------------|------|
| 52 years, male | Testicular terato-carin- coma | Radical retroperitoneal LND, periaortic and inguinal irradiation | Open | Right CIA | 4 months | Open bowel resection (ileum), ileostomy, closure of orifice with free peritoneal graft | Guba et al. [2] | 1978 |
| 7 years, female | 67 years, female Cervical cancer | Extended hysterectomy and pelvic LND | Laparoscopic | Right EIA | 3 months | Open bowel resection and peritoneal closure | Kim et al. [5] | 2008 |
| 56 years, female | Serous papillary adeno- carcinoma (ovary) | Total abdominal hyster- ectomy, omentectomy, appendectomy, radical retroperitoneal LND | Open | Left EIA | 4 years | Laparoscopic release of bowel obstruction, no bowel resection or orifice repair | Dumont et al. [15] | 2013 |
| 9 years, female | 39 years, female Cervical carcinoma | RVT with pelvic LND (Dargent's operation) | Laparoscopic | Right CIA | 2 years | Open bowel resection (ileum) with primary side-to-side anastomo- sis, orifice closure with collagen patch | Ardelt et al. [16] | 2014 |
| 50 years, male | Squamous cell carcinoma (bladder) | Partial cystectomy and ePLND | Robot-assisted | Right CIA | 5 months | Open bowel resection (ileum), cover of iliac artery with peritoneal flaps | Pridjian et al. [17] | 2015 |
| 50 years, male | Prostate cancer | Radical prostatectomy and ePLND, radiother- apy of prostatic bed and left iliacal axis | Robot-assisted | Left EIA (elongated) | 1 year | Open bowel resection, resection of elongated EIA (both with end- to-end anastomosis), fixation of artery to lateral peritoneum, fibrin sealant patch | Viktorin-Baier et al. [4] 2016 | 2016 |
| 64 years, male | Prostate cancer | Prostatectomy with ePLND | Robot-assisted | Right EIA | 1 year | Open bowel resection (ileum) with primary anastomosis | Kambiz et al. [18] | 2018 |
| 8 years, female | 38 years, female Cervical cancer | Extended hysterectomy and pelvic LND | Laparoscopic | Space between right obturator nerve and umbilical artery | 6 months | Laparoscopic release of bowel obstruction, resection of umbilical artery | Minami et al. [19] | 2018 |
| 68 years, female | Endometrial adeno- carcinoma | H-BSO, pelvic and para- aortic LND, adjuvant vaginal brachytherapy | Laparoscopic | Between right EIA and EIV | 7 years | Open bowel resection (ileum) with primary end-to-end anastomosis, orifice closure with run- ning suture | This paper | 2020 |

Fig. 1 CT scan. a Axial view showing herniation of ileum with abrupt reduction of caliber (arrowheads) between external iliac artery (+) and external iliac vein (*). b Coronal view, showing the site of herniation (arrowheads). Distension of proximal jejunal loops due to small bowel obstruction. Perihepatic and inter-enteric ascites in the right hemiabdomen as secondary finding

Fig. 2 Intraoperative sight. **a** Ileum proximal (<) to herniation between the external iliac artery (+) and external iliac vein (*). The herniated ileum loop (>) presents clear signs of incarceration. **b** Demonstration of the hernial orifice between the external iliac artery (+) and external iliac vein (*) after reposition and resection of the incarcerated ileum loop

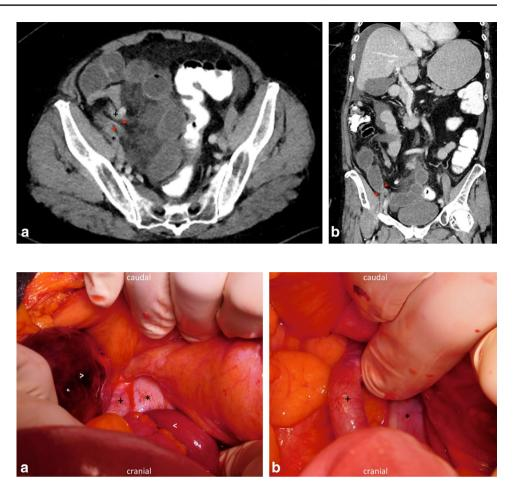

5–0) was used for primary closure of the hernial orifice to prevent future re-herniation.

The patient's aftercare was uneventful with rapid recovery of abdominal symptoms and inflammatory parameters. She was discharged 5 days after surgery in good general condition with normal bowel activity and antibiotic treatment (Ceftriaxone/Metronidazole) completed 8 days after surgery.

Discussion

The most common cause of postoperative bowel obstruction is adhesions. Different forms of internal or abdominal wall hernias are much rarer conditions, each with a challenging diagnosis and high mortality rate, exceeding 50 % in some series [1]. Regarding our case's clinical and anatomical features, an appropriate but rare differential diagnosis to an adhesive ileus is the obturator hernia. This "little old lady's hernia" occurs especially in elderly female and post-pregnancy patients (such as the average population submitted to pelvic LND) with recent weight loss (similarly to the loss of fatty tissue during LND) [3].

Strangulation of small bowel loops by an external or common iliac artery is an even rarer, but nevertheless important

differential diagnosis for ileus in patients with history of surgical procedures that involve pelvic LND. The removal of lymphatic tissue and the resulting defect in the peritoneum frequently create a significant free space between the arching retroperitoneal vessels, which is increased even further in patients with severe kinking and elongation of pelvic arteries [4]. Several authors showed different approaches to prevent recurrence of internal hernias using free peritoneal grafts, collagen patches or fibrin sealants to cover exposed vessels (Table 1). While transperitoneal LND is a standard procedure during surgical treatment of urogenital cancer, there are no established guidelines or recommendations regarding primary closure or non-closure of the peritoneum to prevent internal hernias. In spite of theoretical advantages, preventive peritoneal closure after pelvic LND is uncommon. In cervical and endometrial cancer, there has been no difference in postoperative morbidity for closure vs. non-closure [4]. Still, covering of exposed pelvic vasculature should at least be discussed in patients with tortuous, elongated iliac arteries, which could be causal lesions of an internal hernia [4, 5].

Furthermore, this rare complication adds to the controversy of pelvic and para-aortic LND as part of the surgical staging in patients with endometrial cancer, as recommended by the "Fédération Internationale de Gynécologie et d'Obstétrique" (FIGO) since 1988. According to their 2018 cancer report, as a minimum, any enlarged or suspicious lymph nodes should be removed in all patients. For highrisk patients (grade 3, deep myometrial invasion, cervical extension, serous or clear cell histology), complete pelvic LND and resection of any enlarged para-aortic nodes is recommended [6]. Lymphatic metastases are one of the most important prognostic factors and LND may be beneficial by identifying lymph node positive patients in need of adjuvant treatment, including radiotherapy and chemotherapy. However, over 30 years since their first recommendation by the FIGO, the role of systematic lymph node staging, as well as its therapeutic benefits, remain highly controversial. In 2008–2009, findings of two large independent randomized trials suggested that pelvic LND merely adds increased morbidity without unambiguous influence on survival outcomes [7, 8]. In 2017, a review by Frost et al. showed no benefit for LND in overall and recurrence-free survival but a significantly higher risk of surgery-related systemic morbidity and lymphedema or lymphocyst formation [9]. While LND may even clear metastases, lymphatic dissemination is relatively uncommon in endometrial cancer, so in theory only the minority of patients should benefit from LND. This hypothesis is supported by a current study by Ignatov et al., who showed that systematic pelvic and para-aortic LND did not improve the survival of patients with early stage I and II endometrioid (type I) endometrial cancer at intermediate and high risk of recurrence [10]. In women undergoing H-BSO and pelvic LND for type I endometrial cancer, two independent studies from Li et al. and Pauly et al. in 2020 found no improvement of surgical outcomes or prognosis following an additional para-aortic LND [11, 12], suggesting that the extent of LND does not impact the disease-specific survival. In patients with type I endometrial cancer, pelvic LND alone might be sufficient from a diagnostic perspective because skip metastases in para-aortic lymph nodes are rarely seen [11].

However, in patients with early-stage non-endometrioid (type II) endometrial carcinoma and carcinosarcoma which tend to metastasize in pelvic and para-aortic lymph nodes more frequently, systematic pelvic and para-aortic LND independently and significantly prolonged the patients' survival [13].

The concern about a potential overtreatment of many patients (especially those with type I endometrial cancer), who oftentimes are burdened with an adverse surgical risk profile due to obesity, old age and other co-morbidities led to sentinel node mapping being increasingly utilized for endometrial cancer staging in the recent years [14].

In 2019, a meta-analysis of six comparative studies displayed non-inferiority of sentinel node mapping to standard LND in detection of para-aortic nodal involvement and recurrence rates while even suggesting a possible superiority in detection of pelvic lymph node involvement [14]. Anticipated further randomized studies will allow to asses this method's long-term effectiveness.

Right now, systematic pelvic and para-aortic LND is recommended for high-risk patients (FIGO Stage \geq IB, Grade 3). In our case, it was performed for Grade 2 endometrioid endometrial adenocarcinoma (FIGO IB), where it is neither absolutely necessary nor dissuaded.

Conclusion

SBO due to herniation beneath skeletonized pelvic vasculature is an odd complication that further adds to the morbidity of patients after pelvic LND. This uncommon complication may be considered as differential diagnosis in patients who present with signs of bowel obstruction and have a positive history of lower pelvic surgery including operative treatment of prostate, bladder, ovarian, cervical or endometrial cancer. The latency between the index operation and symptomatic herniation shows a wide range of variation according to former case reports and may be even misleadingly long, as our case demonstrates. This circumstance reinforces the weight of a thorough and reflective anamnesis allowing for a shortened diagnostic process and urgent surgical intervention, which both are imperative to treating patients with this particular complication. While this hernia was initially overlooked in our patient in an ultrasound examination due to its uncommon location, contrast-enhanced computed tomography, being the diagnostic method of choice, showed unmistakable results.

Takeaway message

Clinicians should be aware of the existence of rare iatrogenic hernias through artificial orifices due to the inevitable separation of pelvic vessels during lymphadenectomy.

Acknowledgements Open Access funding provided by Projekt DEAL.

Author contributions FF: data collection, data analysis, manuscript writing. SH: data collection, other (surgical procedure). PF: data collection, data analysis. RS: project development, manuscript editing, other (patient recruitment). JS: project development, manuscript editing. All authors read and approved the final manuscript.

Compliance with ethical standards

Conflict of interest The authors declare that they have no conflict of interest.

Open Access This article is licensed under a Creative Commons Attribution 4.0 International License, which permits use, sharing,

adaptation, distribution and reproduction in any medium or format, as long as you give appropriate credit to the original author(s) and the source, provide a link to the Creative Commons licence, and indicate if changes were made. The images or other third party material in this article are included in the article's Creative Commons licence, unless indicated otherwise in a credit line to the material. If material is not included in the article's Creative Commons licence and your intended use is not permitted by statutory regulation or exceeds the permitted use, you will need to obtain permission directly from the copyright holder. To view a copy of this licence, visit http://creativecommons.org/licenses/by/4.0/.

References

- Martin LC, Merkle EM, Thompson WM (2006) Review of internal hernias: radiographic and clinical findings. AJR Am J Roentgenol 186(3):703–717
- 2. Guba AM Jr et al (1978) Iatrogenic internal hernia involving the iliac artery. Ann Surg 188(1):49–52
- Conti L et al (2018) Bowel obstruction in obturator hernia: a challenging diagnosis. Int J Surg Case Rep 42:154–157
- Viktorin-Baier P et al (2016) Internal hernia underneath an elongated external iliac artery: a complication after extended pelvic lymphadenectomy and robotic-assisted laparoscopic prostatectomy. Urol Case Rep 8:9–11
- Kim KM et al (2008) A strangulated internal hernia behind the external iliac artery after a laparoscopic pelvic lymphadenectomy. Surg Laparosc Endosc Percutaneous Tech 18(4):417–419
- Amant F et al (2018) Cancer of the corpus uteri. Int J Gynaecol Obstetr Off Org Int Feder Gynaecol Obstetr 143(Suppl 2):37–50
- Bogani G et al (2014) Role of pelvic and para-aortic lymphadenectomy in endometrial cancer: current evidence. J Obstetr Gynaecol Res 40(2):301–311
- Todo Y, Sakuragi N (2012) Systematic lymphadenectomy in endometrial cancer. J Obstetr Gynaecol Res 39(2):471–477
- Frost JA et al (2017) Lymphadenectomy for the management of endometrial cancer. Cochrane Database Syst Rev 10:CD007585

- 10. Ignatov A et al (2020) Systematic lymphadenectomy in early stage endometrial cancer. Arch Gynecol Obstet 302:231–239
- Li L et al (2020) Para-aortic lymphadenectomy did not improve overall survival among women with type I endometrial cancer. Int J Gynecol Obstetr 150(2):163–168
- Pauly L, Benoit L, Koskas M (2020) Impact of extent of lymphadenectomy on survival in patients with endometrial cancer: a matched cohort study. Anticancer Res 40(3):1563–1570
- Vatansever D et al (2020) Effect of lymphadenectomy on survival in early-stage type II endometrial carcinoma and carcinosarcoma. J Oncol 1295613:6
- 14. Bogani G et al (2019) Sentinel node mapping vs. lymphadenectomy in endometrial cancer: a systematic review and meta-analysis. Gynecol Oncol 153:676–683
- Dumont KA, Wexels JC (2013) Laparoscopic management of a strangulated internal hernia underneath the left external iliac artery. Int J Surg Case Rep 4(11):1041–1043
- Ardelt M et al (2014) Post-operative internal hernia through an orifice underneath the right common iliac artery after Dargent's operation. Hernia J Hernias Abdom Wall Surg 18(6):907–909
- Pridjian A, Myrick S, Zeltser I (2015) Strangulated internal hernia behind the common iliac artery following pelvic lymph node dissection. Urology 86(5):e23–e24
- Kambiz K, Lepis G, Khoury P (2018) Internal hernia secondary to robotic assisted laparoscopic prostatectomy and extended pelvic lymphadenectomy with skeletonization of the external iliac artery. Urol Case Rep 21:47–49
- Minami H et al (2018) Laparoscopic repair of bowel herniation into the space between the obturator nerve and the umbilical artery after pelvic lymphadenectomy for cervical cancer. Asian J Endosc Surg 11(4):409–412

Publisher's Note Springer Nature remains neutral with regard to jurisdictional claims in published maps and institutional affiliations.