

Title	A Case of Ovarian Pregnancy Diagnosed by MRI
Author(s)	Io, Shingo
Citation	Case Reports in Obstetrics and Gynecology (2015), 2015
Issue Date	2015
URL	http://hdl.handle.net/2433/214330
Right	© 2015 Shingo Io et al. This is an open access article distributed under the Creative Commons Attribution License, which permits unrestricted use, distribution, and reproduction in any medium, provided the original work is properly cited.
Type	Journal Article
Textversion	publisher

Case Report

A Case of Ovarian Pregnancy Diagnosed by MRI

Shingo Io,^{1,2} Masaaki Hasegawa,² and Takashi Koyama³

¹Department of Gynecology and Obstetrics, Kyoto University, 54 Kawahara-cho, Shogoin, Sakyo-ku, Kyoto 606-8507, Japan

²Department of Obstetrics and Gynecology, Kurashiki Central Hospital, Japan

³Department of Diagnostic Radiology, Kurashiki Central Hospital, Japan

Correspondence should be addressed to Shingo Io; shinio@kuhp.kyoto-u.ac.jp

Received 23 July 2015; Accepted 13 September 2015

Academic Editor: Giovanni Monni

Copyright © 2015 Shingo Io et al. This is an open access article distributed under the Creative Commons Attribution License, which permits unrestricted use, distribution, and reproduction in any medium, provided the original work is properly cited.

Ovarian pregnancy is a rare form of ectopic pregnancy, causing a great diagnostic challenge. We report a case of ovarian pregnancy in a 42-year-old woman, in whom MRI successfully demonstrated the implantation in the ovary. Transvaginal ultrasonography showed an echogenic mass in the right ovary but failed to demonstrate tubal pregnancy. T2-weighted MR images disclosed a gestational sac structure in the right ovary, which exhibited heterogeneous high intensity intermingled with punctate foci of distinct low intensity. MRI may be a useful tool for diagnosing ovarian pregnancy, by demonstrating a gestational sac in the ovary.

1. Introduction

Ovarian pregnancy is a rare event with an estimated incidence of 1% to 6% of all ectopic pregnancies [1–4]. The distinction of ovarian pregnancy from the much more common ectopic pregnancy occurring in the fallopian tube usually depends on findings from transvaginal ultrasonography (TV-US). Reported TV-US features in ovarian pregnancy include a cyst on the ovary with a wide echogenic outside ring, fluid collection surrounding the ovary, and an absence of hematosalpinx [1, 2, 5, 6]. However, this condition is still a diagnostic challenge, and laparoscopy is usually required for the diagnosis [2]. Magnetic resonance imaging (MRI) has served as a problem-solving modality in ectopic pregnancies by providing excellent tissue contrast for an implantation site, even when it is unclear on TV-US [7–12]. As far as we know, there are no reports concerning the MRI findings of ovarian pregnancy. Hereby, we report MRI findings in a case of ovarian pregnancy.

2. Case Presentation

A 42-year-old woman, gravida 1, para 1, presented to her local clinic complaining of amenorrhea for six weeks with a positive pregnancy test. She did not complain of any abdominal pains and vaginal bleeding. She had a history of

delivery by cesarean section 5 years ago. She did not have any past history of pelvic inflammatory disease or insertion of an intrauterine device.

TV-US performed at her local clinic showed an empty uterine cavity and normal adnexa size at sixth week. At eighth week, TV-US revealed hematoma on the right adnexa, and she was referred to our hospital with suspected ectopic pregnancy based on a serum beta human chorionic gonadotropin level of 16,265 mIU/mL. A serum alpha-fetoprotein level was within normal limit. TV-US in our hospital showed an echogenic mass in the right enlarged ovary (Figure 1(a)) and a normal endometrium. Color Doppler US revealed blood flow in the mass. However, we could not exclude tubal pregnancy, since the right fallopian tube was poorly seen.

Pelvic MRI was performed for the purpose of precise localization of the implantation site. T2-weighted MR images disclosed a gestational sac (GS) structure, which exhibited a heterogeneous high intensity intermingled with punctate foci of distinct low intensity on T2-weighted images, incarcerated to the posterior surface of the right ovary (Figure 1(b)). The mass formed a “beak sign” in the ovary [13], in the absence of a dilated fallopian tube. T1-weighted images revealed foci of high intensity in the mass (Figure 1(c)), corresponding to the low intensity on T2-weighted images, suggesting hemorrhage.

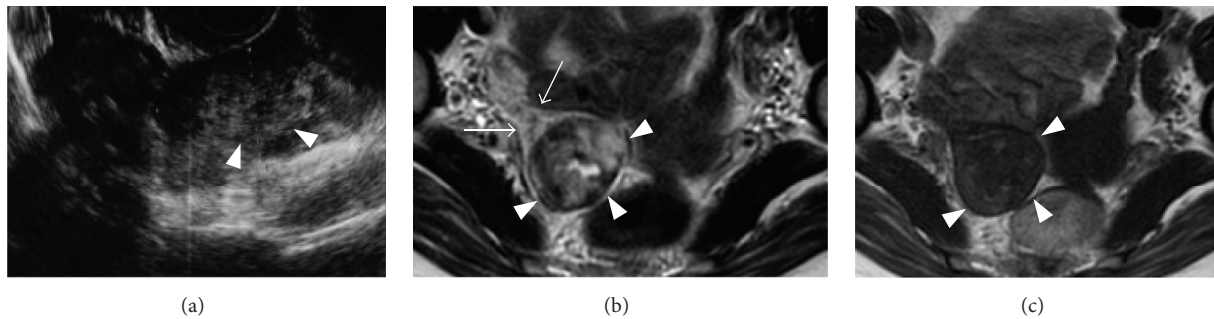

FIGURE 1: (a) Transvaginal ultrasonography reveals an echogenic mass (arrowhead) incarcerated to the right ovary and a normal endometrium. (b) Axial T2-weighted MR image shows a GS structure of heterogeneous high intensity (arrowhead), containing punctate foci of distinct low intensity. The GS is incarcerated to the right ovary, forming a “beak sign” (arrows). (c) Axial T1-weighted MR image showed GS structure (arrowhead) containing punctate foci of high intensity.

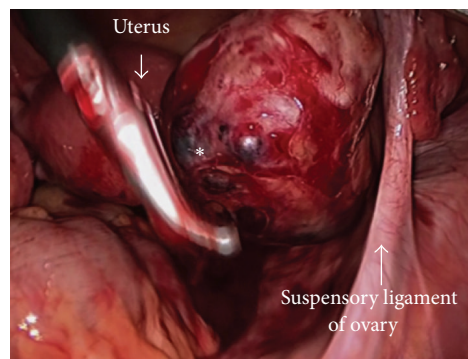

FIGURE 2: Laparoscopic image demonstrates an ectopic GS (*) incarcerated to the posterior surface of the right ovary.

Subsequently performed laparoscopy revealed an unruptured right ovarian pregnancy, with a GS structure attached to the posterior surface of the ovary (Figure 2). Unilateral salpingoophorectomy was performed on the right side, because she did not desire to bear any further children and prefer salpingoophorectomy rather than ovarian wedge resection. Postoperative pathological analysis confirmed right ovarian gestation, demonstrating both chorionic villi and trophoblasts, and neighboring corpus luteum (Figure 3). The patient had an uneventful postoperative period and was discharged without complications.

3. Discussion

TV-US is a highly accurate modality for the diagnosis of ectopic pregnancies [8, 14, 15]. The most important TV-US finding indicating tubal pregnancy is an adnexal mass that is distinguishable from the ovary [16]. The tubal ring sign, which is an echogenic ring surrounding an extrauterine GS, is also known as the second most common sign of tubal pregnancy [16]. However, TV-US may occasionally fail to detect extrauterine GS in the presence of tubal hematoma or hemoperitoneum, and extrauterine GS can mimic corpus luteum cysts or theca lutein cysts [8].

On the other hand, the diagnosis of ovarian pregnancy by TV-US is difficult. Choi et al. suggested that the rate of accurate preoperative diagnosis of ovarian pregnancy by TV-US examination was only 18% [2]. In the current case, TV-US revealed an echogenic mass in the enlarged ovary. It was suggested that the mass, which was inseparable from the ovary, was an atypical feature for tubal pregnancy. We were unconvinced of ovarian pregnancy, because it is rare and the fallopian tube was poorly seen.

MRI is useful tool for accurately localizing the implantation site, especially when TV-US findings are insufficient or equivocal [7–12]. A MRI finding indicating an ectopic pregnancy is the presence of extrauterine GS structures that typically appear as mass high intensity containing foci of distinct low intensity on T2-weighted images which represent hemorrhage. In tubal pregnancy, the recognition of wall enhancement of dilated tubal structure is another important finding to indicate tubal pregnancy. In our case, MRI successfully demonstrated a GS structure incarcerated to the ovary.

An important differential diagnosis of this condition is corpus luteum, which is frequently associated with pregnancy. Different from a GS, corpus luteum cysts usually have a thin wall that shows slightly increased intensity on T1-weighted images and that does not contain acute hematomas of distinct low intensity on T2-weighted images [8].

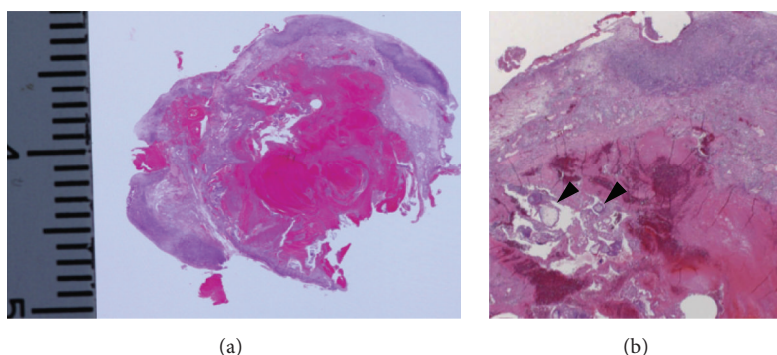

FIGURE 3: (a) Postoperative pathology, corresponding to the MR image, illustrates chorionic villous structures surrounded by ovarian stroma. (b) Photomicrograph shows chorionic villous structures (arrowhead) (H&E stain, 40x magnification).

In conclusion, when findings on TV-US are inconclusive for suspecting ovarian pregnancy, MRI may be a useful tool for diagnosing ovarian pregnancy, by demonstrating a gestational sac in the ovary.

Conflict of Interests

The authors declare that they have no conflict of interests.

References

- [1] C. Comstock, K. Huston, and W. Lee, "The ultrasonographic appearance of ovarian ectopic pregnancies," *Obstetrics & Gynecology*, vol. 105, no. 1, pp. 42–45, 2005.
- [2] H. J. Choi, K. S. Im, H. J. Jung, K. T. Lim, J. E. Mok, and Y. S. Kwon, "Clinical analysis of ovarian pregnancy: a report of 49 cases," *European Journal of Obstetrics & Gynecology and Reproductive Biology*, vol. 158, no. 1, pp. 87–89, 2011.
- [3] R. J. Joseph and L. M. Irvine, "Ovarian ectopic pregnancy: aetiology, diagnosis, and challenges in surgical management," *Journal of Obstetrics and Gynaecology*, vol. 32, no. 5, pp. 472–474, 2012.
- [4] B. Kraemer, E. Kraemer, E. Guengoer et al., "Ovarian ectopic pregnancy: diagnosis, treatment, correlation to Carnegie stage 16 and review based on a clinical case," *Fertility and Sterility*, vol. 92, no. 1, pp. 392.e13–392.e15, 2009.
- [5] W. Honigl and O. Reich, "Vaginal ultrasound in ovarian pregnancy," *Ultraschall in der Medizin*, vol. 18, no. 5, pp. 233–236, 1997.
- [6] O. Nwanodi and N. Khulpateea, "The preoperative diagnosis of primary ovarian pregnancy," *Journal of the National Medical Association*, vol. 98, no. 5, pp. 796–798, 2006.
- [7] H. K. Ha, J. K. Jung, S. J. Kang et al., "MR imaging in the diagnosis of rare forms of ectopic pregnancy," *American Journal of Roentgenology*, vol. 160, no. 6, pp. 1229–1232, 1993.
- [8] K. Tamai, T. Koyama, and K. Togashi, "MR features of ectopic pregnancy," *European Radiology*, vol. 17, no. 12, pp. 3236–3246, 2007.
- [9] A. Takahashi, J. Takahama, N. Marugami et al., "Ectopic pregnancy: MRI findings and clinical utility," *Abdominal Imaging*, vol. 38, no. 4, pp. 844–850, 2013.
- [10] M. Koroğlu, A. Kayhan, F. N. Soylu et al., "MR imaging of ectopic pregnancy with an emphasis on unusual implantation sites," *Japanese Journal of Radiology*, vol. 31, no. 2, pp. 75–80, 2013.
- [11] S.-I. Hamada, O. Naka, N. Moride, K. Higuchi, and H. Takahashi, "Ultrasonography and magnetic resonance imaging findings in a patient with an unruptured interstitial pregnancy," *European Journal of Obstetrics Gynecology and Reproductive Biology*, vol. 73, no. 2, pp. 197–201, 1997.
- [12] M. L. Kataoka, K. Togashi, H. Kobayashi, T. Inoue, S. Fujii, and J. Konishi, "Evaluation of ectopic pregnancy by magnetic resonance imaging," *Human Reproduction*, vol. 14, no. 10, pp. 2644–2650, 1999.
- [13] M. Nishino, K. Hayakawa, M. Minami, A. Yamamoto, H. Ueda, and K. Takasu, "Primary retroperitoneal neoplasms: CT and MR imaging findings with anatomic and pathologic diagnostic clues," *Radiographics*, vol. 23, no. 1, pp. 45–57, 2003.
- [14] G. Condous, E. Okaro, A. Khalid et al., "The accuracy of transvaginal ultrasonography for the diagnosis of ectopic pregnancy prior to surgery," *Human Reproduction*, vol. 20, no. 5, pp. 1404–1409, 2005.
- [15] D. L. Brown and P. M. Doubilet, "Transvaginal sonography for diagnosing ectopic pregnancy: positivity criteria and performance characteristics," *Journal of Ultrasound in Medicine*, vol. 13, no. 4, pp. 259–266, 1994.
- [16] E. P. Lin, S. Bhatt, and V. S. Dogra, "Diagnostic clues to ectopic pregnancy," *Radiographics*, vol. 28, no. 6, pp. 1661–1671, 2008.

