

Title	Spontaneous rupture of renal angiomyolipoma
Author(s)	Kurokawa, Kohei; Ebihara, Kazunori; Sugiyama, Sumio; Suzuki, Yoshihiko; Kusaba, Teruo; Nakazato, Yohichi; Kobayashi, Mikio; Yamanaka, Hidetoshi
Citation	泌尿器科紀要 (1991), 37(4): 377-380
Issue Date	1991-04
URL	http://hdl.handle.net/2433/117159
Right	
Type	Departmental Bulletin Paper
Textversion	publisher

SPONTANEOUS RUPTURE OF RENAL ANGIOMYOLIPOMA

Kohei Kurokawa, Kazunori Ebihara, Sumio Sugiyama,
Yoshihiko Suzuki and Teruo Kusaba

From the Department of Urology, Radiology and Surgery, National Takasaki Hospital

Yohichi Nakazato, Mikio Kobayashi and Hidetoshi Yamanaka

From the Department of Pathology and Urology, Gunma University School of Medicine

We report a case of renal angiomyolipoma with retroperitoneal hemorrhage treated by enucleation in a 47-year-old male. The mass in the anterior side of the left kidney, revealed by sonography and CT, was diagnosed as angiomyolipoma with a retroperitoneal hematoma caused by its spontaneous rupture. Removal of hematoma and enucleation of the tumor were performed after the diagnosis.

Diagnosis and treatment of ruptured renal angiomyolipoma are discussed.

Key words: Retroperitoneal hemorrhage, Renal angiomyolipoma, Enucleation

INTRODUCTION

Renal angiomyolipoma (AML), which can be easily diagnosed by imaging, is dealt with mainly by conservative treatment^{1,2)}. However, when there is spontaneous rupture, the kidney is seldom preserved probably because of certain emergency features involved³⁾.

We report a case of renal AML accompanied by spontaneous rupture, a characteristic complication, and treated by enucleation. We have also reviewed the relevant literature.

CASE REPORT

The patient was a 47-year-old male truck driver. He was admitted to a neighboring hospital for severe left flank pain. He had previously passed a left ureter stone. Sonography indicated a mass on the anterior side of the left kidney. The following day he was transferred to our hospital and was suspected of having aneurysmal rupture.

There was no adenoma sebaceum on the face. The abdomen was swollen, and a mass the size of a child's head was detected along with acute tenderness in the left flank. Decreased intestinal peristalsis was noted. Peripheral blood examination

showed leukocytosis (WBC 15,600/mm³) and anemia (RBC 275 10/mm³, Hb 8.6 g/dl, Ht 26.6%). A biochemical test indicated total protein of 5.4 g/dl, lactic dehydrogenase, 340 IU/l, creatinine, 1.4 mg/dl, blood urea nitrogen, 29.6 mg/dl. Urinalysis showed no abnormalities. Drip infusion pyelography (DIP) confirmed slight dilatation of left renal calices and pelvis and they were slightly compressed from below (Fig. 1, left). Sonography indicated on the ventral side of the lower pole of the left kidney, an echogenic tumor with a partial transsonic area at the center as



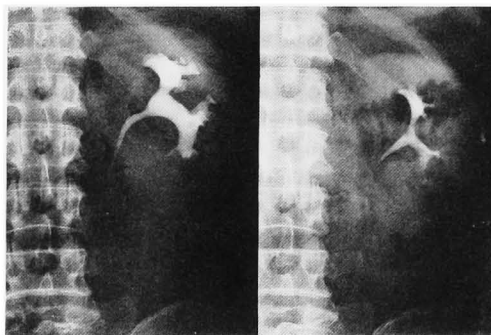

Fig. 1. Left: Preoperative DIP shows slight dilatation of left renal calices and pelvis, and their slight compression from below. Right: Postoperative DIP shows no dilatation of renal calices or pelvis.

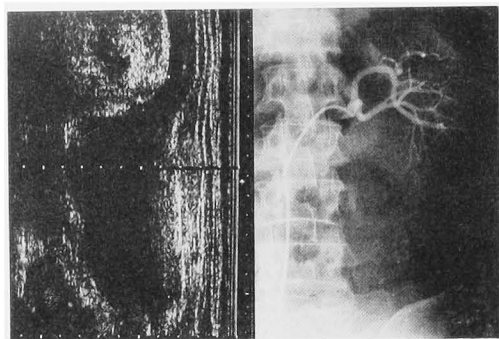

Fig. 2. Left: Preoperative sonography indicates, on the ventral side of the lower pole of the left kidney, an echogenic mass having a partially transsonic area at its center as well as a transsonic area extending from the circumference of the tumor to the iliac crest. Right: Selective renal arteriography shows a tortuous coarse, feeding vessels at the area corresponding to the lesion of the lower pole, but there is no indicating bleeding.

well as a transsonic area extending from the circumference of the tumor to the iliac crest (Fig. 2, left). Computed tomography (CT) indicated, on the ventral side of the lower pole of the left kidney, a low absorption lesion of about 8 cm in diameter, with a high absorption area extending from the circumference of the lesion to the iliac crest (Fig. 3, A). These findings suggested left renal AML with retroperitoneal hemorrhage due to spontaneous rupture. Subsequent selective renal arteriography (AG) showed a tortuous coarse feeding vessel in the area corresponding to the above lesion of the lower pole, but no indication of bleeding. Thus embolization was not necessary (Fig. 2, right).

The anemia was improved by conducting a 5-unit blood transfusion, and the operation was performed ten days after its onset. Laparotomy by left subcostal arched incision indicated a hematoma the size of a child's head along the aorta in the retroperitoneum. After putting a clamp on the renal artery and vein, we exposed the anterior surface of the hematoma from the outside of the descending colon. It was removed and washed, in two steps. A yellow colored goose-egg size tumor subsequently became evident in the

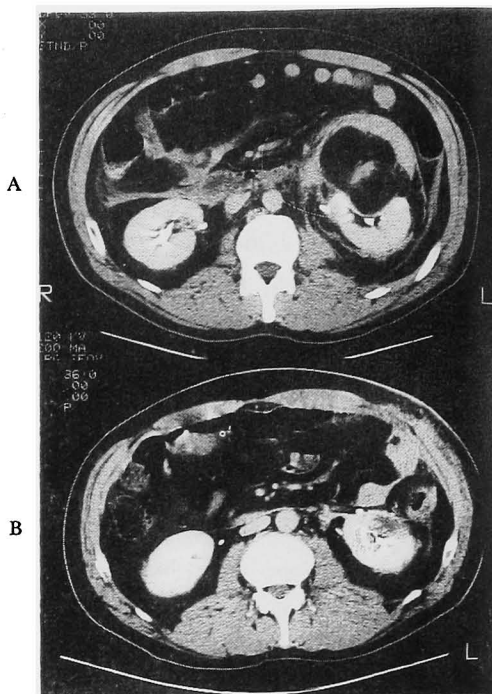

Fig. 3. A: Preoperative CT scan indicates, on the ventral side of the lower pole of the left kidney, a low absorption lesion of about 8 cm-diameter, having a high absorption area extending from the circumference of the lesion to the iliac crest. B: Postoperative CT scan shows a partial area of insufficient contrast on the lesion, and no residual tumor is evident.

lower pole of the left kidney. A portion of the tumor was quickly diagnosed, and AML was confirmed pathologically. The tumor was enucleated. (Ischemic interval, 33 min; blood loss including hematoma, 1,904 ml; operating time, 195 min).

Histologically, the tumor tissue consisted of adipose tissue, rich in blood vessels, with sporadic smooth muscle cell hyperplasia perivascularly. Constitutive cells showed neither atypical nor nuclear divisional imaging (Fig. 4).

Temporarily postoperative ileus occurred, but was relieved conservatively. Postoperative DIP showed no dilatation and the left renal calices and pelvis were outlined well (Fig. 1, right). CT revealed a area with poor contrast on the ventral side of the lower pole of the left kidney, but no residual tumor (Fig. 3A).

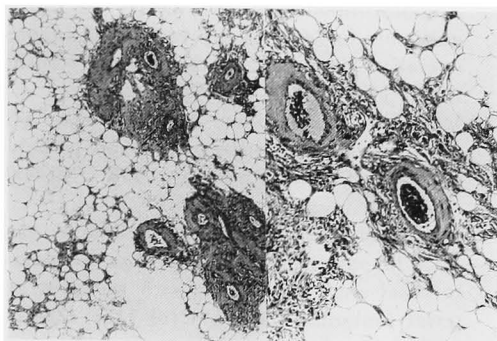

Fig. 4. Microscopic appearance of the tumor (left HE, $\times 44$; right HE, $\times 130$). The tumor tissue is composed of adipose tissue, rich in blood vessels, with sporadic smooth muscle cell hyperplasia perivascularly. Constitutive cells show neither atypical nor nuclear divisional imaging.

DISCUSSION

An increasing number of cases of renal AML have been reported owing to the improvement in imaging techniques such as CT and sonography. Now we find difficulty in regarding this disease as a very rare one. However, since we occasionally encounter cases which may rupture spontaneously or can be difficult to be differentiated from renal cell carcinoma, this disease still remains to be clinically a very important entity.

Spontaneous rupture of renal AML often occurs with flank pain in the affected side, nausea, vomiting, shock and other conditions and is included in the category of the so-called acute abdomen. Therefore, laparotomy is often performed under the preoperative diagnosis of perforated peritonitis due to appendicitis⁴⁾, torsion of ovarian cyst⁵⁾, and others, resulting in nephrectomy.

The incidence of spontaneous rupture of renal AML was reported to be 16.5% (32 out of 194 cases) by Amano et al.³⁾ in Japan and 14.2% (15 out of 105 cases) by Mounded et al.⁶⁾ in Europe and America. Oesterling et al.¹⁾, who classified renal AML according to tumor size, reported an incidence of 90 tumors with hemorrhagic sign out of 178 cases (51%) and that of 10 out of 75 cases (13%) above and below

4 cm. On the other hand, McDougal et al.⁷⁾ reported 78 cases of renal rupture associated with perirenal hematoma. Forty five cases (57.7%) were tumorous, and 26 of them were malignant (including 15 cases of renal cell carcinoma). They found 9 cases of renal AML among the remaining 19 cases of benign tumor. Therefore, although spontaneous rupture of the tumor is a characteristic finding, renal AML should not be regarded as the main underlying disease, but rather as a malignant tumor that should be given serious consideration.

In the case of an emergency operation as mentioned here, renal conservation is hardly possible even if renal AML is strongly suspected^{2,5)}. This may be mainly because renal AML can not be depicted accurately by the actual image diagnosis, as shown by the existence of those cases which have been difficult to distinguish preoperatively from renal cell carcinoma^{8,9)} and because spontaneous rupture itself of a renal tumor is rather among the findings suggestive of the malignancy.

We believe that when spontaneous rupture of renal AML is strongly suspected by sonography, CT and when the general condition of the patient is stable, we should try to avoid the emergency operation which is possible through such treatments transfusion and others after determining the site of bleeding by arteriography (embolization¹⁰⁾, if necessary). After these measures have been taken, we should proceed to the surgery and upon pathological determination of renal AML, should try to conserve the kidney, if possible, by partial nephrectomy⁴⁾ or enucleation¹¹⁾, as in the case of renal AML without rupture.

REFERENCES

- 1) Oesterling JE, Fishman EK, Goldman SM, et al.: The management of renal angiomyolipoma. *J Urol* **135**: 1121-1124, 1986
- 2) Yano S, Morihisa K, Hatanaka Y, et al.: A case of renal angiomyolipoma treated by enucleation. *Rinsho Hinyokika* **43**: 1079-1078, 1989
- 3) Amano M, Okunobo T, Kawahara H, et al.:

- Renal angiomyolipoma: report of two cases. Including spontaneous rupture. *Acta Urol Jpn* **30**: 1813-1825, 1984
- 4) Hori T, Hakariya H and Kida H: A case of angiomyolipoma found by retroperitoneal bleeding. *Nishinohon J Urol* **44**: 1265-1268, 1982
 - 5) Endo S, Kikuchi T, Matsumoto N, et al.: A case of spontaneous rupture of renal angiomyolipoma detected by computed tomography. *Progress in Abdominal Emergency Medicine* **9**: 347-350, 1989
 - 6) Mounded IM, Tolia BM, Bernie JE, et al.: Symptomatic renal angiomyolipoma. Report of 8 cases, 2 with spontaneous rupture. *J Urol* **119**: 684-688, 1978
 - 7) McDougal WS, Kursh ED and Persky L: Spontaneous rupture of the kidney with perirenal hematoma. *J Urol* **114**: 181-184, 1975
 - 8) Hirano S, Kobashi K, Mikawa I, et al.: Angiomyolipoma of the kidney in distinguishable from renal cell carcinoma in preoperative diagnosis: a case report. *Nishinohon J Urol* **48**: 1885-1888, 1986
 - 9) Hartman DS, Goldman SM, Friedman AC, et al.: Angiomyolipoma: ultrasonic-pathologic correlation. *Radiology* **138**: 451-458, 1981
 - 10) Moorhead JD, Fritzsche PH and Hadley HL: Management of hemorrhage secondary to renal angiomyolipoma with selective arterial embolization. *J Urol* **117**: 122-123, 1977
 - 11) Kawashima K, Kurokawa K, Takahashi H, et al.: Multiple angiomyolipomas of the kidney: a case report treated by enucleation. *Rinsho Hinyokika* **41**: 1049-1051, 1987

(Received on April 12, 1990)
(Accepted on December 27, 1990)

和文抄録

後腹膜出血にて発症した腎血管筋脂肪腫

国立高崎病院泌尿器科 (医長: 海老原和典)

黒川 公平, 海老原和典

国立高崎病院放射線科 (医長: 鈴木良彦)

杉山 純夫, 鈴木 良彦

国立高崎病院外科 (医長: 白井 龍)

草 場 輝 夫

群馬大学医学部第一病理学教室 (主任: 石田陽一教授)

中 里 洋 一

群馬大学医学部泌尿器科学教室 (主任: 山中英寿教授)

小林 幹男, 山中 英寿

後腹膜出血を伴う腎血管筋脂肪腫にたいして、核出術を行いえた1例を報告した。症例は47歳男性で、左側腹部痛を主訴に入院した。画像診断上、腎血管筋脂肪腫とその破裂による後腹膜血腫がもっとも疑われ

た。迅速診断の上、血腫除去と核出術が行われた。

破裂を伴う腎血管筋脂肪腫の診断・治療等につき考察した。

(泌尿紀要 37: 377-380, 1991)