

2010

Images of Diseases

Claire B. Andreasen

Iowa State University, candreas@iastate.edu

Steven D. Sorden

Iowa State University

Follow this and additional works at: http://lib.dr.iastate.edu/vpath_pubs



Part of the [Large or Food Animal and Equine Medicine Commons](#), [Veterinary Infectious Diseases Commons](#), and the [Veterinary Pathology and Pathobiology Commons](#)

The complete bibliographic information for this item can be found at http://lib.dr.iastate.edu/vpath_pubs/74. For information on how to cite this item, please visit <http://lib.dr.iastate.edu/howtocite.html>.

This Book Chapter is brought to you for free and open access by the Veterinary Pathology at Iowa State University Digital Repository. It has been accepted for inclusion in Veterinary Pathology Publications and Papers by an authorized administrator of Iowa State University Digital Repository. For more information, please contact digirep@iastate.edu.

Images of Diseases

Abstract

The chapter contains annotated color images of emerging diseases and exotic diseases in wild and domesticated animals.

Keywords

zoonoses, infectious diseases, parasitology, animal diseases

Disciplines

Large or Food Animal and Equine Medicine | Veterinary Infectious Diseases | Veterinary Pathology and Pathobiology

Comments

This is Section 3 of *Emerging and Exotic Diseases of Animals* (Fourth edition, 2010): 322. Posted with permission.

SECTION 3

Claire B. Andreasen, DVM, PhD, Diplomate ACVP

Steven D. Sorden, DVM, PhD, Diplomate ACVP

Department of Veterinary Pathology

College of Veterinary Medicine

Iowa State University

Ames, IA 50011

Emerging and Exotic Diseases of Animals IMAGES OF DISEASES

We are grateful to the many institutions and individuals that made this project possible by contributing images, technical assistance, editing, and feedback. Project directors include: Dr. Steve Sorden and Dr. Claire Andreasen, who had responsibility for annotation and collection of images with assistance from Dr. Aaron Lehmkuhl, Department of Veterinary Pathology (VPTH), College of Veterinary Medicine (CVM), Iowa State University (ISU); and Dr. James Roth, Director of the Center for Food Security and Public Health (CFSPH) CVM ISU. Additional collaborators include: Dr. Terrell Blanchard and Dr. Dale Dunn, Armed Forces Institute of Pathology (AFIP); Dr. Samia Merwally (USDA-APHIS), Dr. Thomas McKenna (formerly USDA-APHIS), and Dr. Beth Lautner (USDA-APHIS, Director, NVSL, IA.; and formerly Director, Plum Island Animal Disease Center, N.Y.). For technical assistance: The staff of the CFSPH, Ms. Deb Hoyt, student assistants, and numerous faculty in VPTH. Image acquisition was funded by a USDA Cooperative State Research, Education, and Extension Service (CREES) Higher Education Challenge Grant "A Digital Image Database to Enhance Foreign Animal Disease Education" (grant # 2005-38411-15859).

We are grateful to the following institutions for contributing images. In the subsequent pages, each institution is acknowledged for image contribution (abbreviations listed below). Where appropriate, the individual who contributed the image also is acknowledged.

Armed Forces Institute of Pathology (AFIP), Education Branch,
Division of Research and Education, Department of Veterinary
Pathology, Washington, D.C.

California Animal Health and Food Safety Laboratory System
(CAHFSLS), CA

Canadian Cooperative Wildlife Health Centre (CCWHC), University
of Saskatchewan, Saskatoon, Saskatchewan, Canada

Central Livestock Hygiene Service Center, Sairama pref., Japan

Commonwealth Scientific and Industrial Research Organisation
(CSIRO), Australia. Animal Health Laboratory, East Geelong, Victoria,
Australia

Cornell University, CVM, Aquatic Animal Health Program, Ithaca, NY

African Horse Sickness	333	Japanese Encephalitis	333
African Swine Fever	333	Leishmaniasis (cutaneous and visceral)	333
Akabane	334	Louping Ill	333
Anthrax	333	Lumpy Skin Disease	333
Aujeszky's Disease	333	Maedi-Visna	333
Avian Influenza	333	Malignant Catarrhal Fever	333
Baylisascariasis	333	Melioidosis	333
Bluetongue	333	Monkeypox	333
Botulism	333	Mycoplasmosis, Avian	333
Bovine Babesiosis	333	(Mycoplasma gallisepticum)	333
Bovine Tuberculosis	333	Newcastle Disease	333
Brucellosis	333	Ovine Pulmonary Adenocarcinoma	333
Chlamydiosis, Avian	333	(Adenomatosis)	333
Chlamydiosis, Mammalian	333	Paratuberculosis	333
Classical Swine Fever	333	Plague	333
Contagious Bovine Pleuropneumonia	333	Q Fever	333
Contagious Equine Metritis	333	Rabbit Hemorrhagic Disease	333
Dourine	333	Rift Valley Fever	333
Echinococcosis	333	Rinderpest	333
Enterohemorrhagic <i>Escherichia coli</i>	333	Screwworm Myiasis	333
Infections	333	Sheep & Goat Pox	333
Epizootic Lymphangitis	340	Swine Vesicular Disease	333
Equine Infectious Anemia	340	Theileriosis	333
Equine Piroplasmosis	341	Ticks (Exotic)	333
Equine Viral Arteritis	341	Transmissible Spongiform	333
Foot and Mouth Disease	341	Encephalopathies	333
Fowl Typhoid and Pullorum Disease	343	Trypanosomiasis, African	333
Glanders	344	Trypanosomiasis, American	333
Heartwater	344	(Chagas Disease)	333
Hemorrhagic Septicemia	346	Tularemia	333
Hendra Virus Infection	347	Vesicular Stomatitis	333
Influenza	347	Viral Hemorrhagic Septicemia	333

Cornell University, CVM, Department of Clinical Sciences, Ithaca, NY

Elizabeth Macarthur Agricultural Institute (EMAI), NSW, Australia

Federal Research Institute for Animal Health, Riems, Germany

Kansas State University, Department of Diagnostic Medicine and Pathobiology, College of Veterinary Medicine (KSU CVM), Manhattan, KS

Kasetsart University, Department of Pathology, Faculty of Veterinary Medicine, Bangkok, Thailand

Institute of Animal Pathology, University of Bern, Switzerland

Iowa State University, College of Veterinary Medicine (ISU CVM), Ames, IA.

Department of Veterinary Pathology (VPTH), ISU CVM, Ames, IA.

Veterinary Diagnostic Laboratory (VDL), ISU CVM, Ames, IA

National Institute of Animal Health, Aomori, Japan

Noah's Arkive, University of Georgia, Athens, GA

USDA Plum Island Animal Disease Center (PIADC), Greenport, NY

USDA-ARS Southeast Poultry Research Laboratory, Athens, GA

University of Edinburgh, Scotland

University of Kentucky, Lexington, KY

University of Melbourne, Australia



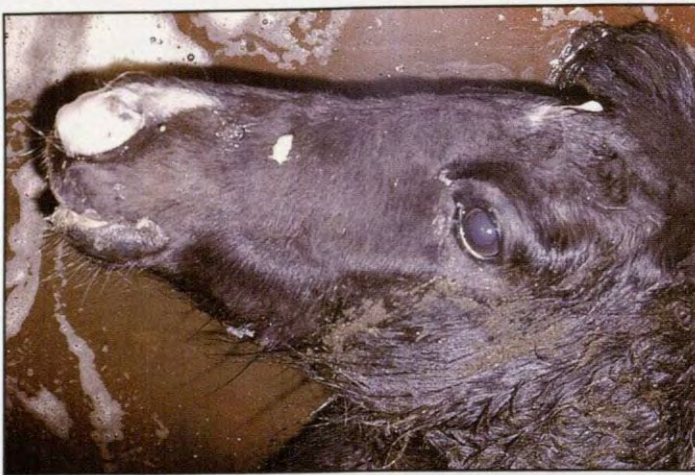

African Horse Sickness

Horse. Abundant froth draining from the nostrils reflects severe pulmonary edema.

Source: PIADC



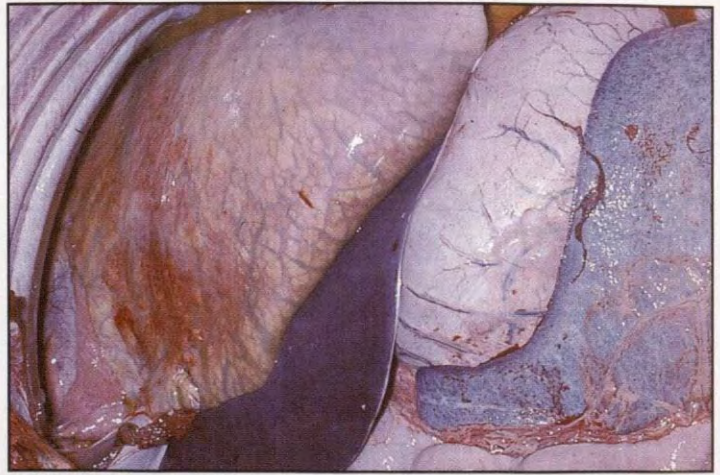

African Horse Sickness

Horse. The lung exhibits severe interlobular edema. There are petechiae on the pulmonary pleura and the splenic capsule.

Source: PIADC



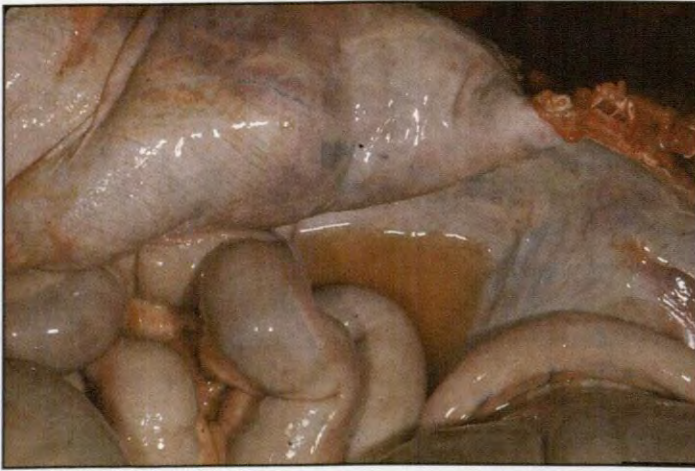

African Horse Sickness

Horse, peritoneal cavity. There is excessive straw-colored fluid (hydropertoneum).

Source: PIADC



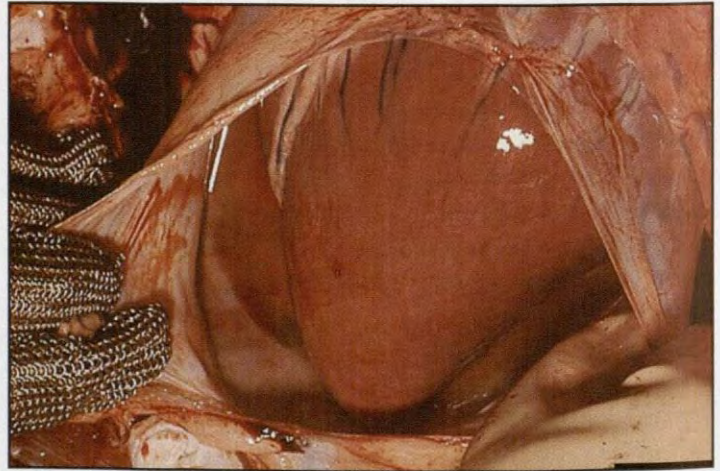

African Horse Sickness

Horse, heart. The pericardial sac contains excessive, slightly turbid straw-colored fluid (hydropericardium).

Source: PIADC



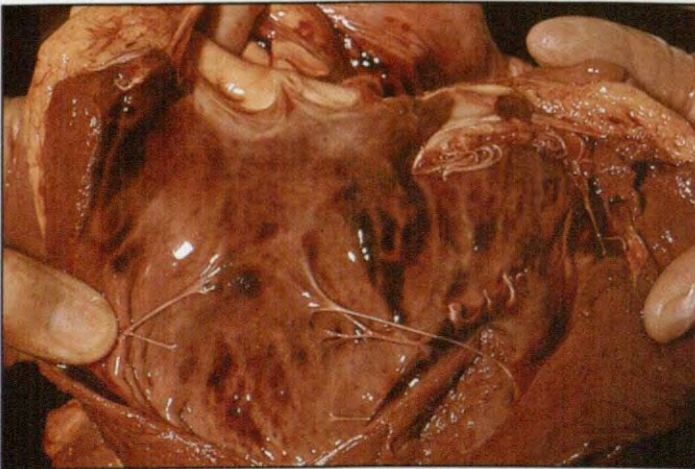

African Horse Sickness

Horse, heart. There are many subendocardial hemorrhages.

Source: PIADC



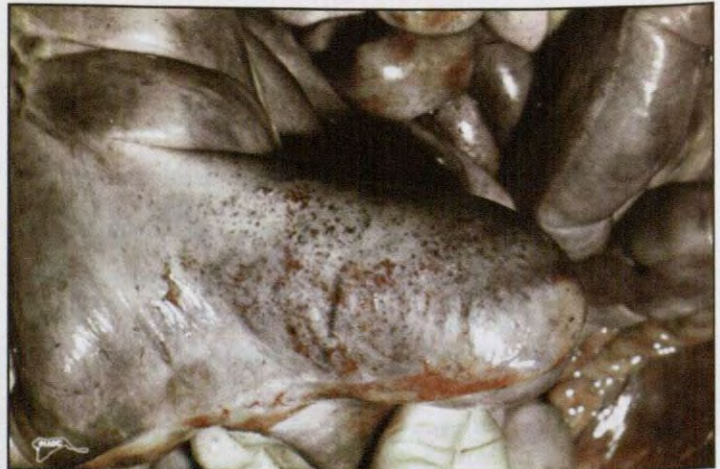

African Horse Sickness

Horse, cecum. There are serosal petechiae on the apex of the cecum.

Source: Noah's Arkive, PIADC



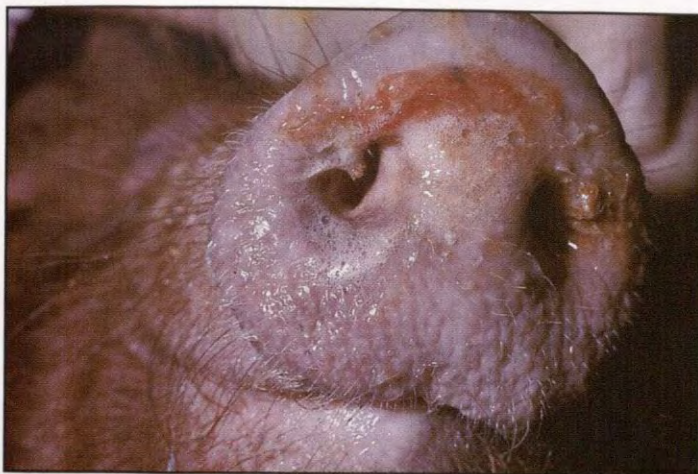

African Swine Fever

Pig. There is bloody, mucoid, foamy nasal discharge.

Source: PIADC



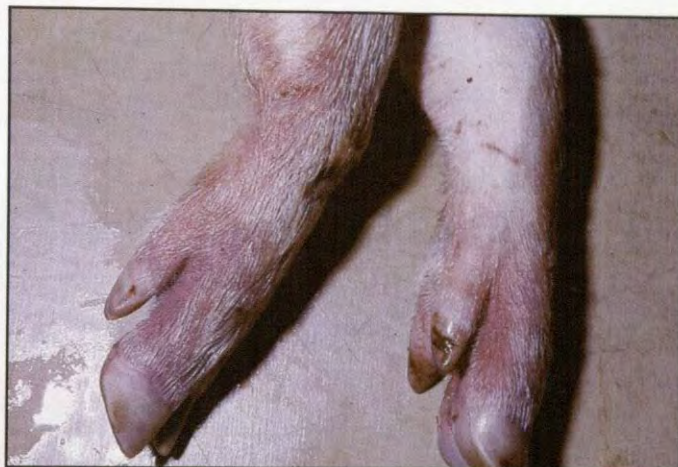

African Swine Fever

Pig, limbs. There is marked hyperemia of the distal limbs.

Source: PIADC



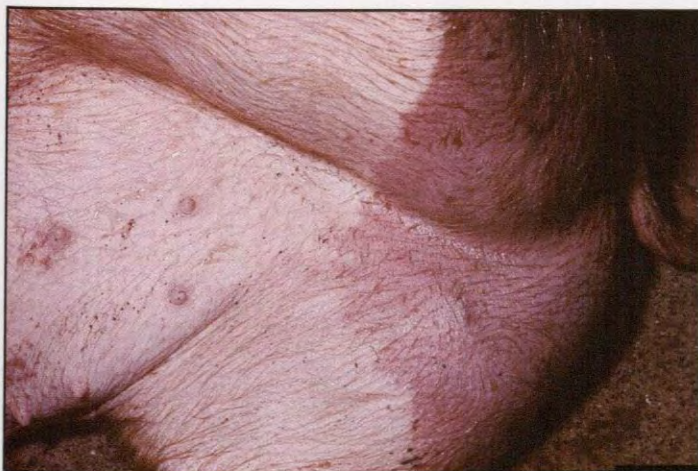

African Swine Fever

Pig, perineal skin. There is a large sharply demarcated zone of hyperemia.

Source: PIADC



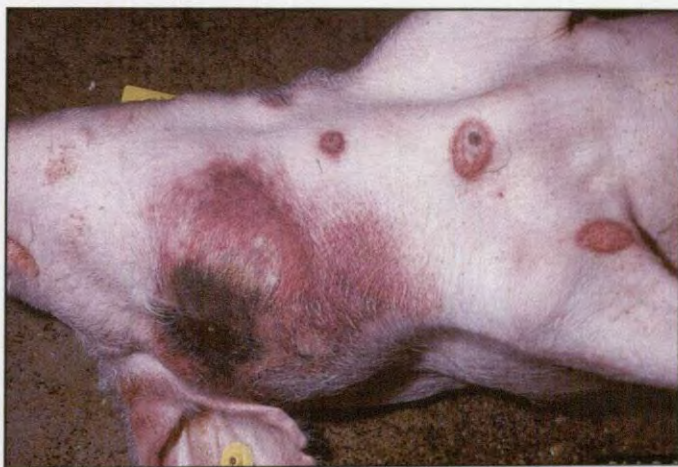

African Swine Fever

Pig. There are multiple sharply demarcated foci of cutaneous hemorrhage and/or necrosis; hemorrhagic lesions may contain dark red (necrotic) centers.

Source: PIADC



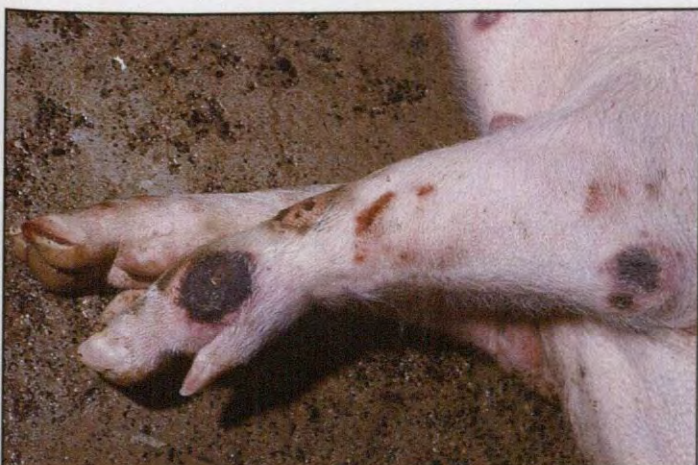

African Swine Fever

Pig. There are multiple sharply demarcated foci of cutaneous hemorrhage and/or necrosis; hemorrhagic lesions may contain dark red (necrotic) centers.

Source: PIADC



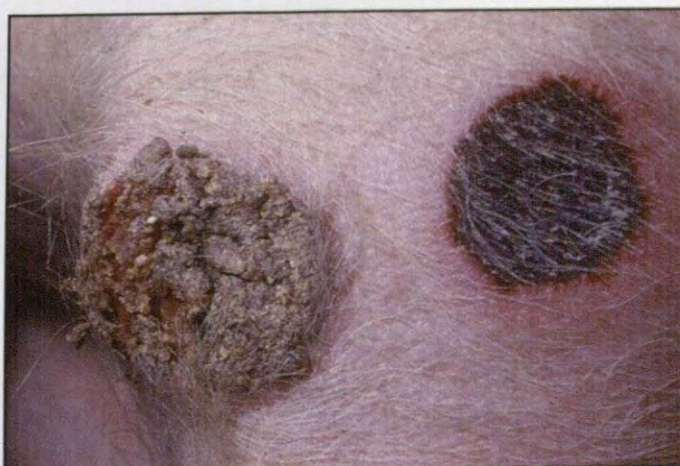

African Swine Fever

Pig, skin. Necrotic exudate is sloughing from the lesion on the left. There is a rim of hyperemia around the focus of hemorrhage and necrosis (infarct) on the right.

Source: PIADC



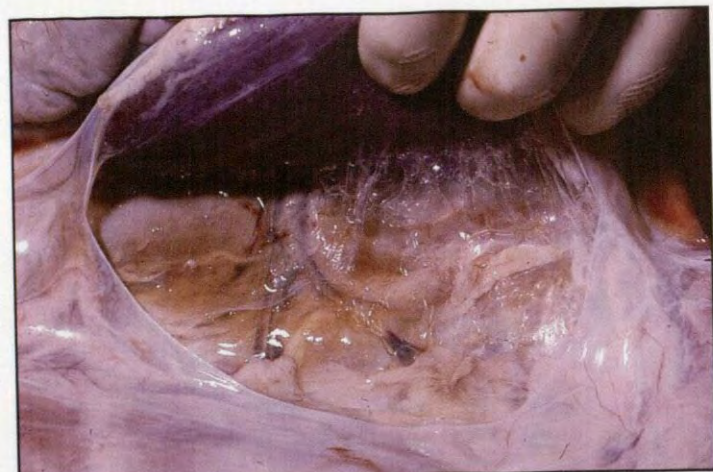

African Swine Fever

Pig, kidney. There is moderate perirenal (retroperitoneal) edema.

Source: PIADC



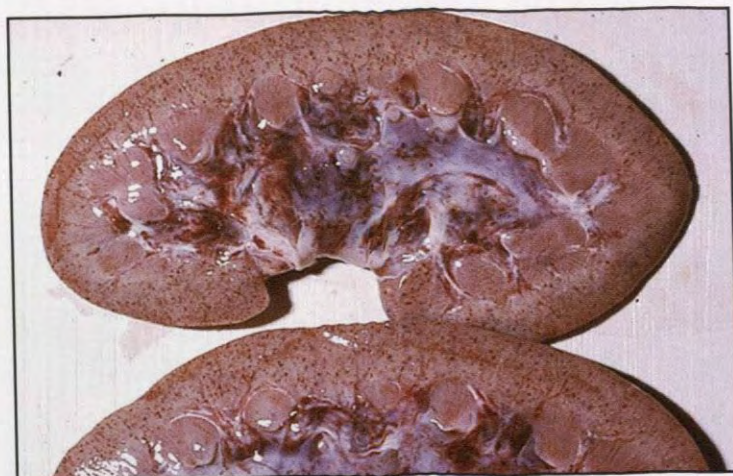

African Swine Fever

Pig, kidney. Petechiae are disseminated throughout the cortex, and there are larger coalescing pelvic hemorrhages.

Source: PIADC



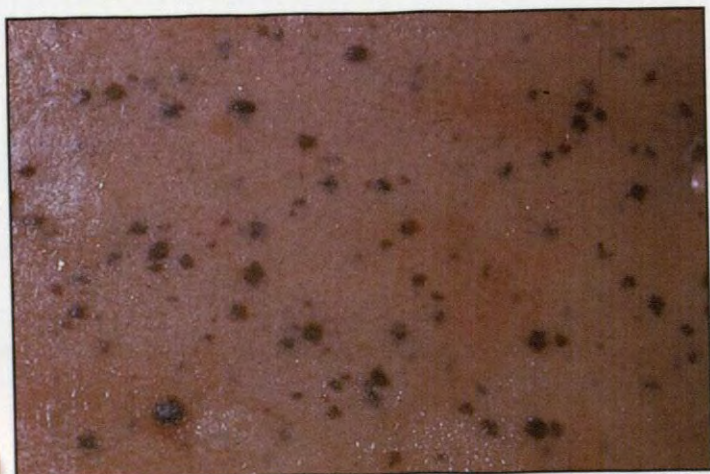

African Swine Fever

Pig, kidney. Close-up of cortical petechiae.

Source: PIADC



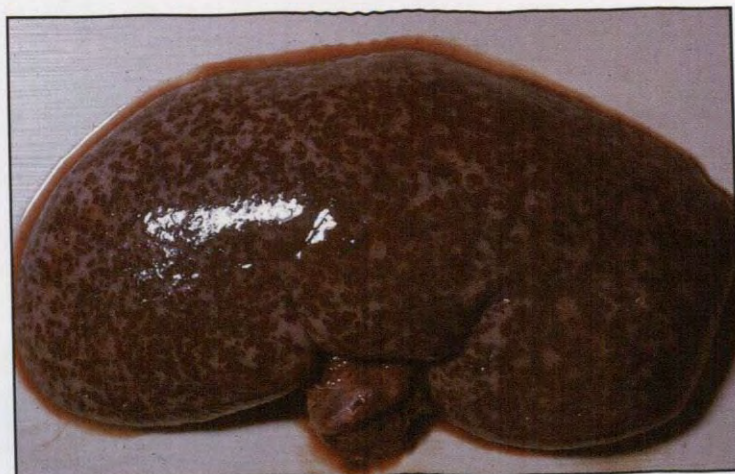

African Swine Fever

Pig, kidney. The cortex contains numerous coalescing petechiae and ecchymoses.

Source: PIADC



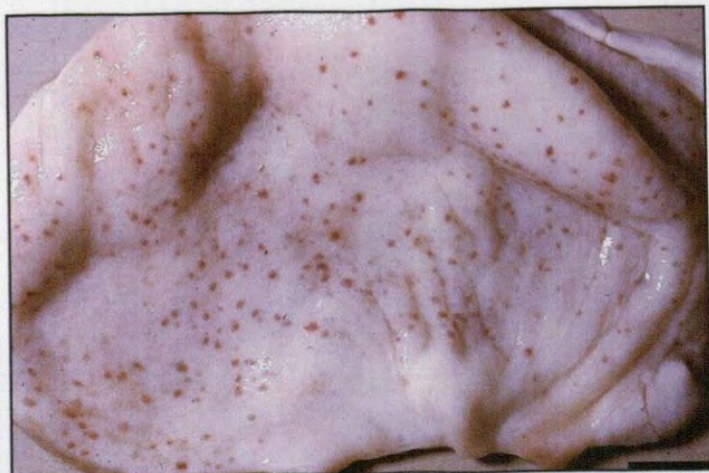

African Swine Fever

Pig, urinary bladder. There are disseminated mucosal petechiae.

Source: PIADC



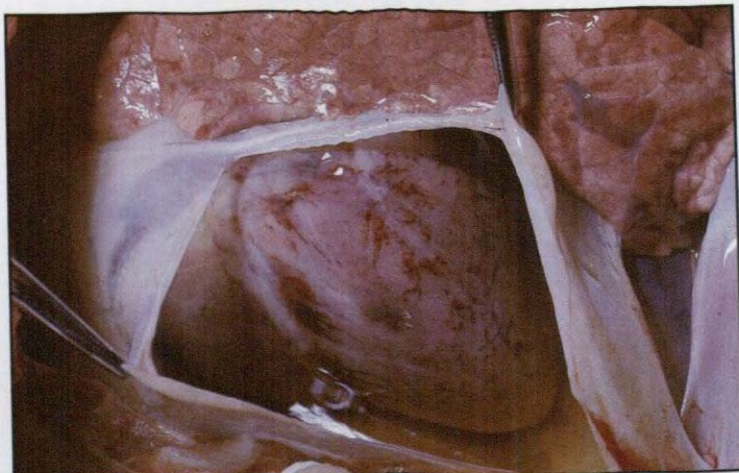

African Swine Fever

Pig, heart. There is abundant straw-colored pericardial fluid (hydropericardium), and multifocal epicardial hemorrhage.

Source: PIADC



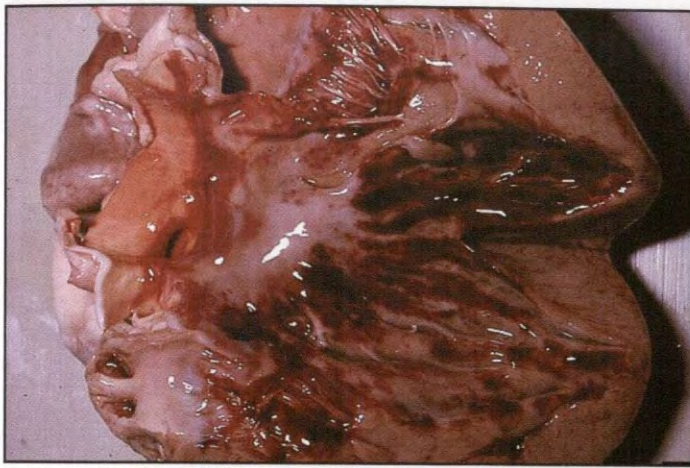

African Swine Fever

Pig, heart. Subendocardial hemorrhage.

Source: PIADC



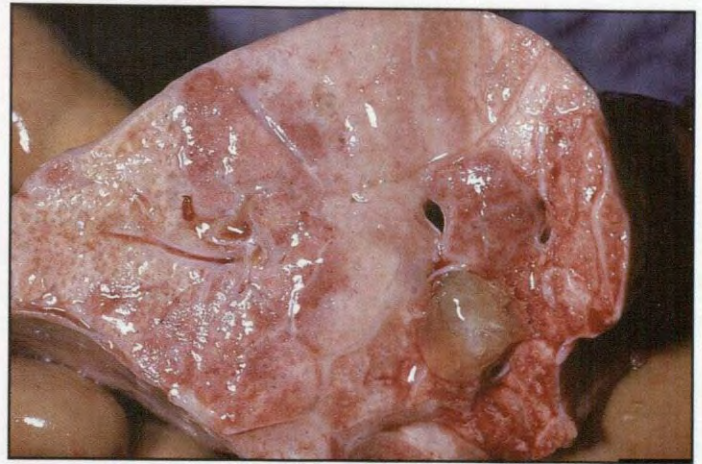

African Swine Fever

Pig, lung. The lung is noncollapsed and edematous; there is dorsal hemorrhage and ventral tan consolidation.

Source: PIADC



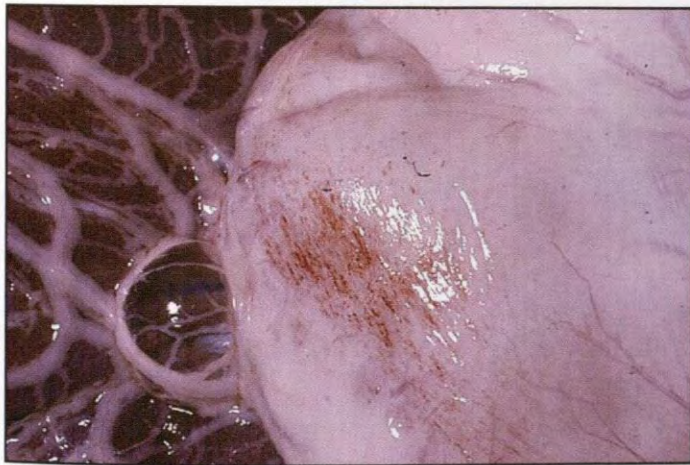

African Swine Fever

Pig, stomach. There is "paintbrush" hemorrhage on the serosa.

Source: PIADC



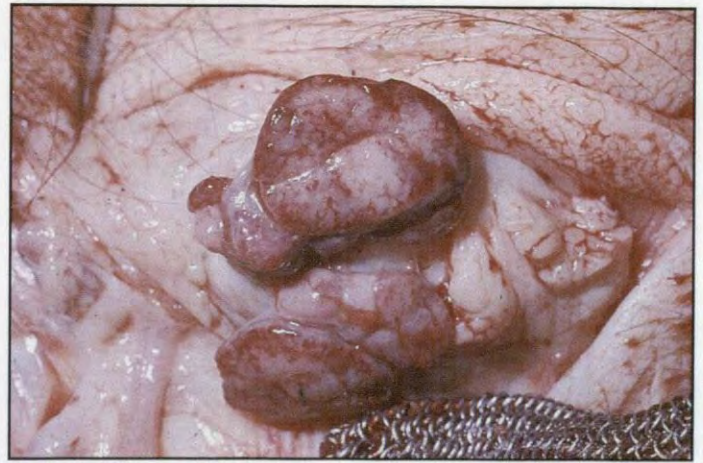

African Swine Fever

Pig, mandibular lymph node. There is moderate peripheral (medullary) hemorrhage.

Source: PIADC



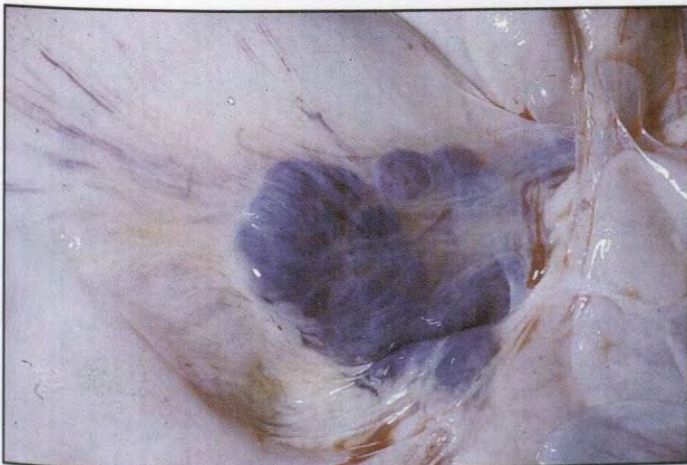

African Swine Fever

Pig, stomach. The hepatogastric lymph node is markedly enlarged and hemorrhagic, and the adjacent lesser omentum is edematous.

Source: PIADC



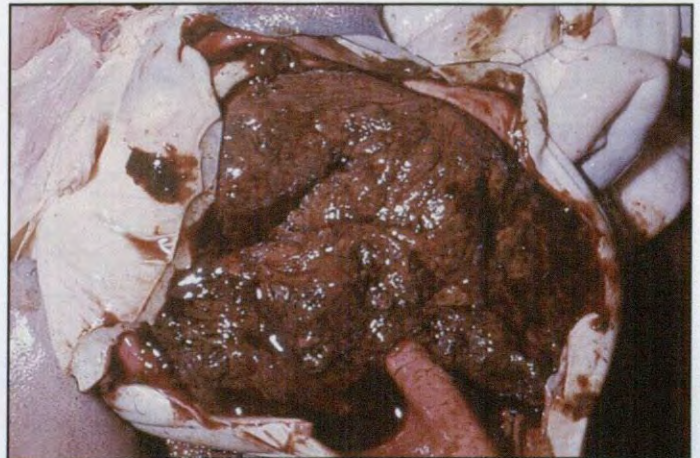

African Swine Fever

Pig, stomach. The stomach is filled with clotted blood, and the wall is markedly edematous.

Source: PIADC



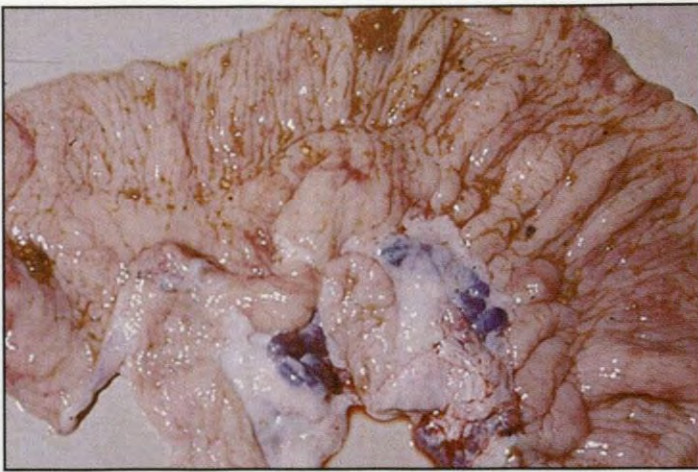

African Swine Fever

Pig, cecum. Mucosa is markedly edematous and hyperemic, and lymph nodes are hemorrhagic.

Source: PIADC



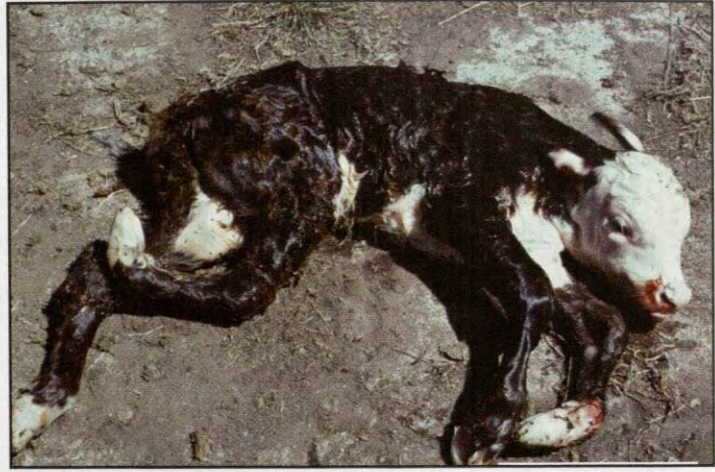

Akabane

Bovine neonate. This live calf cannot stand due to severe arthrogryposis, primarily affecting the hindlimbs.

Source: Dr. P. Mansell, University of Melbourne



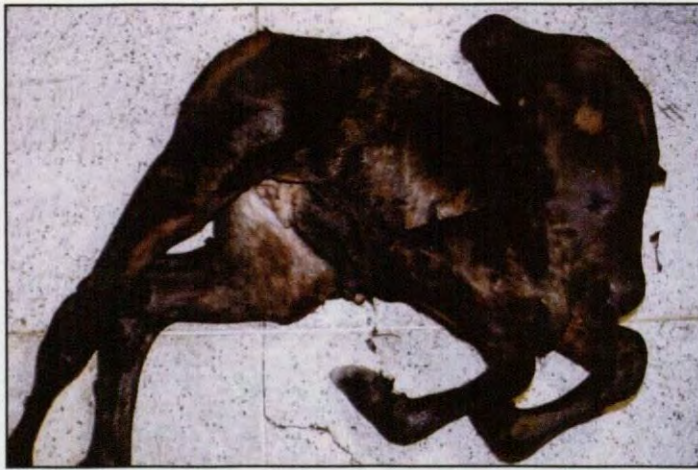

Akabane

Bovine neonate (Aino). This stillborn calf exhibits torticollis and arthrogryposis.

Source: Dr. K. Kawashima, National Institute of Animal Health, Japan



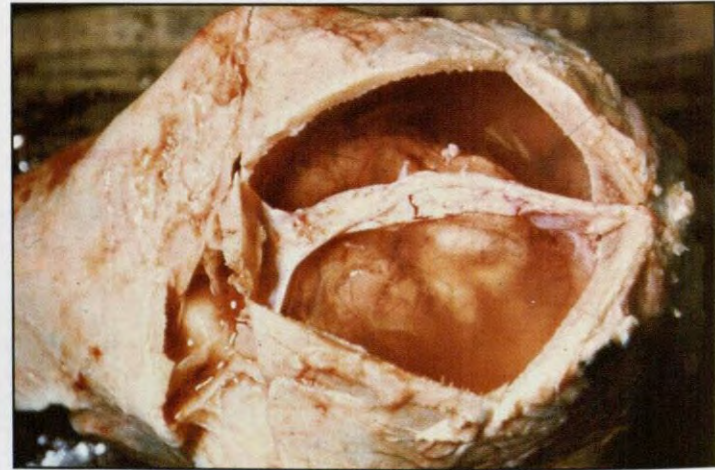

Akabane

Bovine neonate, brain. The entire brain is reduced in size (microencephaly), and surrounded by cerebrospinal fluid.

Source: Dr. K. Kawashima, National Institute for Animal Health, Japan



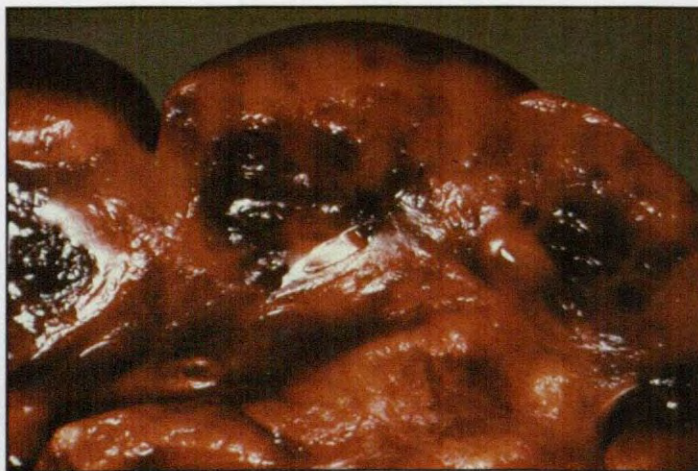

Anthrax

Bovine, lymph node. The node is hyperemic and contains multiple dark foci of hemorrhage.

Source: AFIP



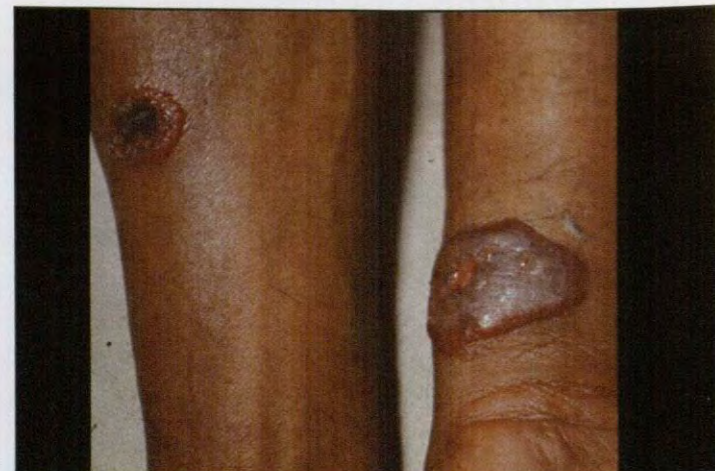

Anthrax

Human, skin. Lesions are raised and have necrotic centers.

Source: AFIP



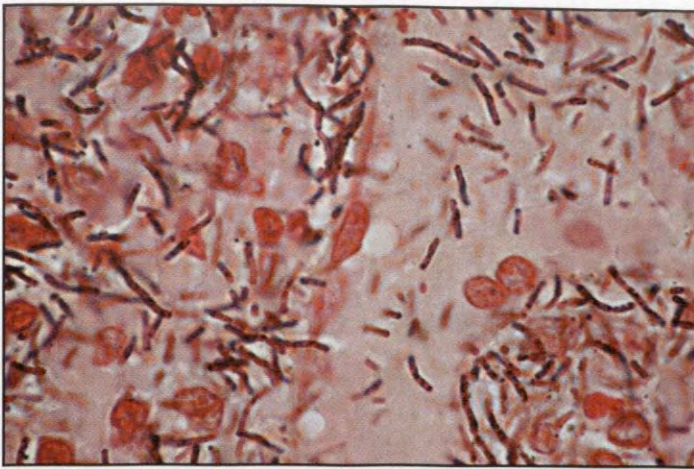

Anthrax

Bacillus anthracis is a large, blunt- to square-ended bacterial rod that forms short chains.

Source: ISU CVM



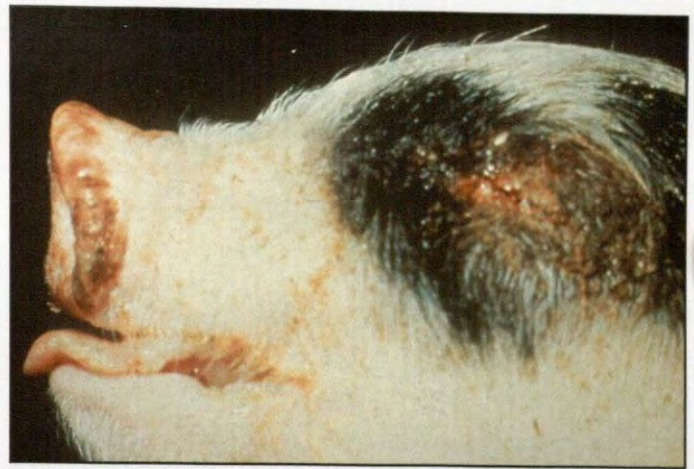

Aujeszky's Disease/Pseudorabies

Pig, head. The mucosal membranes around the eye and nares are crusted, and the eye has periorbital serous exudate.

Source: AFIP



Avian Influenza

Chicken, head. The comb and wattles are congested and markedly edematous.

Source: Dr. D. Swayne, USDA



Avian Influenza

Chicken, shanks. The shanks are swollen (edema) and extensively reddened (hemorrhage).

Source: Dr. D. Swayne, USDA



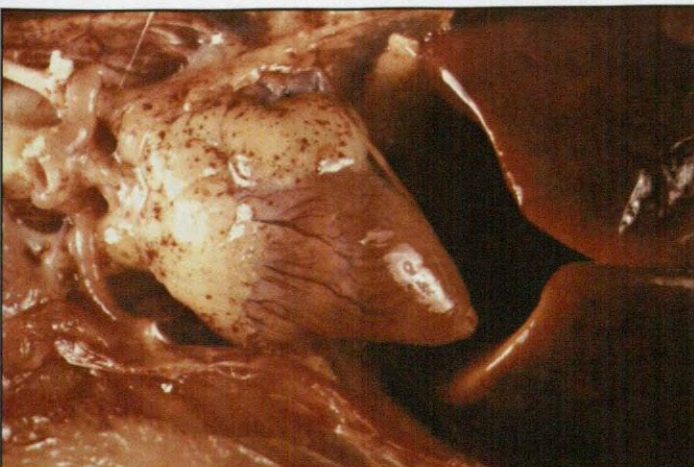

Avian Influenza

Chicken, heart. There are numerous epicardial petechiae.

Source: Dr. D. Swayne, USDA



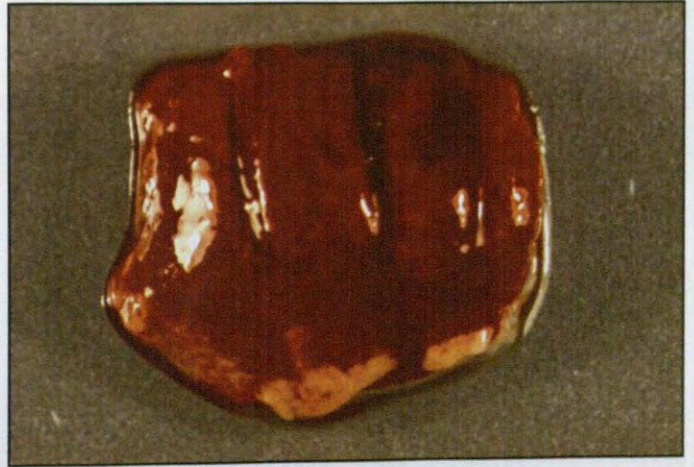

Avian Influenza

Chicken, lung. The lung is diffusely reddened, wet, and swollen (congestion and edema).

Source: Dr. D. Swayne, USDA



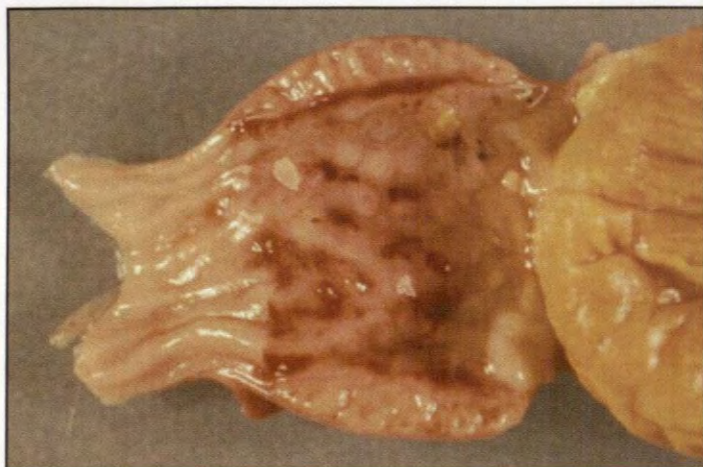

Avian Influenza

Chicken, proventriculus. There are multiple hemorrhages on the mucosal surface of the proventriculus.

Source: Dr. D. Swayne, USDA



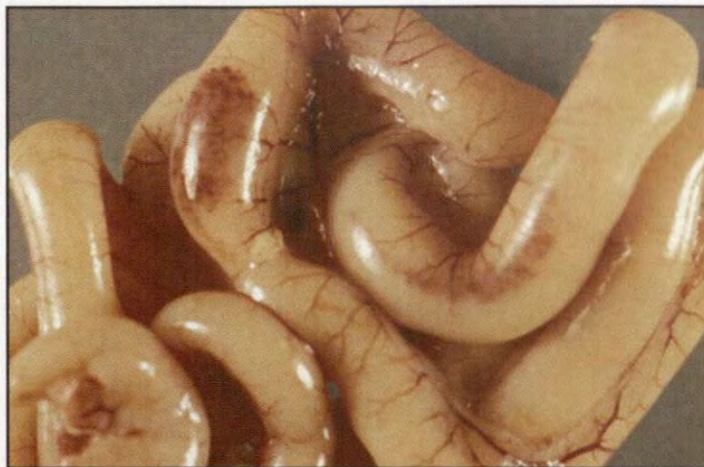

Avian Influenza

Chicken, intestine. There are serosal hemorrhages over the Peyer's patches.

Source: Dr. D. Swayne, USDA



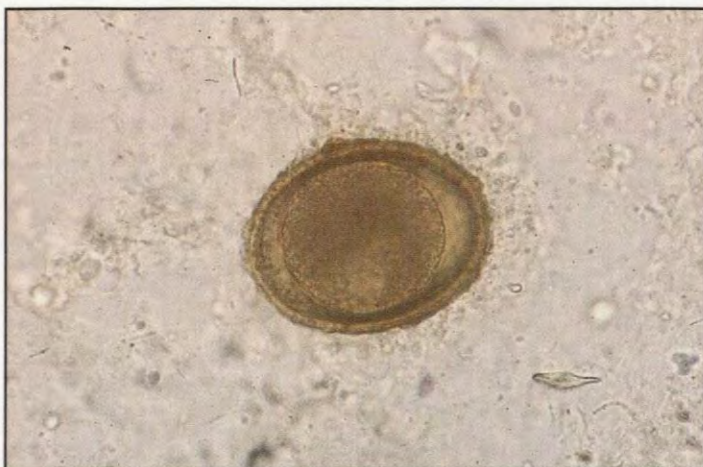

Baylisascariasis

Raccoon, feces. *Baylisascaris procyonis* eggs are typical ascarid eggs with thick, finely pitted shells; slightly smaller than *Toxocara canis* eggs.

Source: PIADC



Baylisascariasis

Raccoon, intestine. A partially opened small intestine contains many adult *B. procyonis*.

Source: Dr. A. Hamir, ARS, USDA



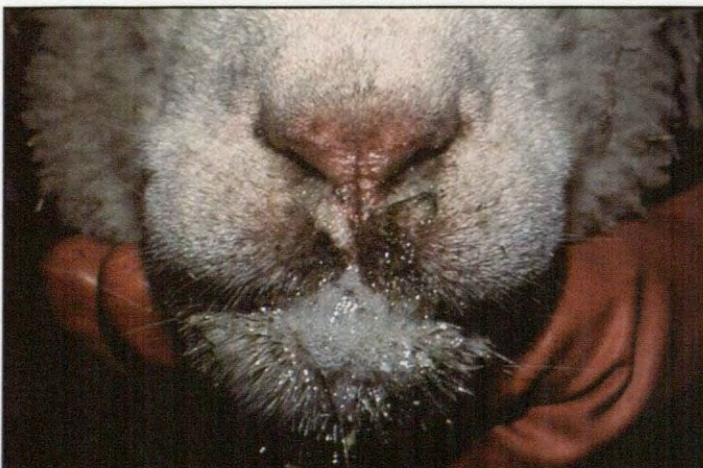

Bluetongue

Sheep. There is bilateral nasal exudate, erosion of the nasal planum, and excessive salivation.

Source: PIADC



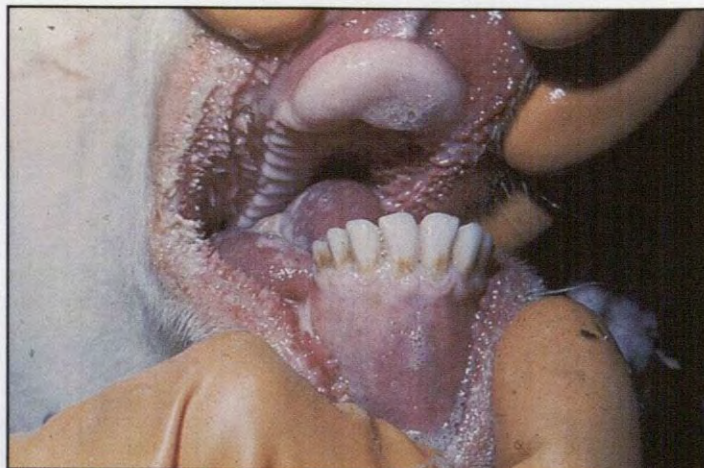

Bluetongue

Sheep, mouth. There is linear erosion and reddening of the right buccal mucosa.

Source: PIADC



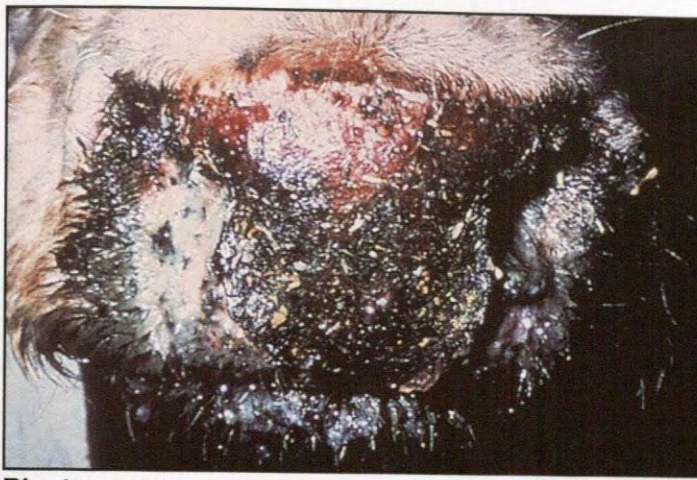

Bluetongue

Bovine. The muzzle is covered by an adherent crust, and the underlying (eroded) tissue is hyperemic.

Source: PIADC



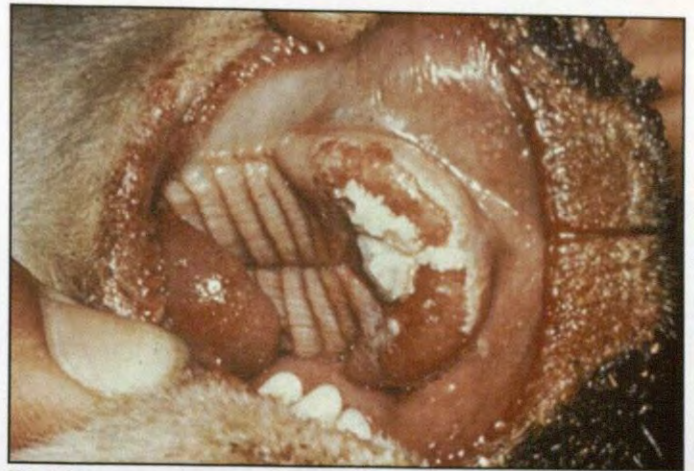

Bluetongue

Sheep, mouth. Most of the dental pad is eroded; the remaining pale mucosa is necrotic.

Source: AFIP



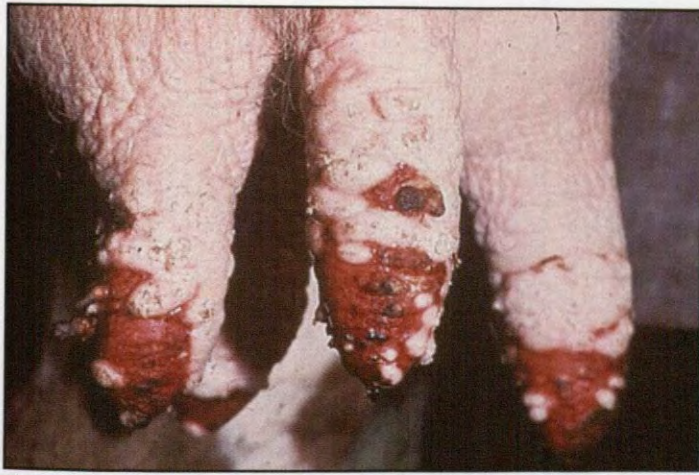

Bluetongue

Bovine, mammary gland. There is extensive coalescing ulceration of the teat skin.

Source: PIADC



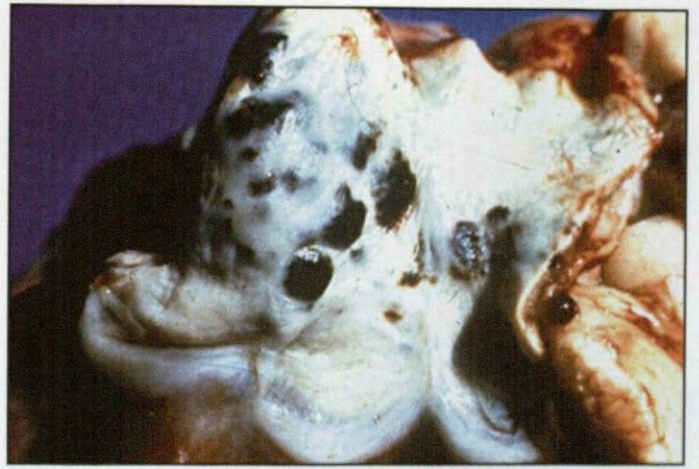

Bluetongue

Sheep, pulmonary artery. There are multiple ecchymoses on the intimal surface.

Source: AFIP



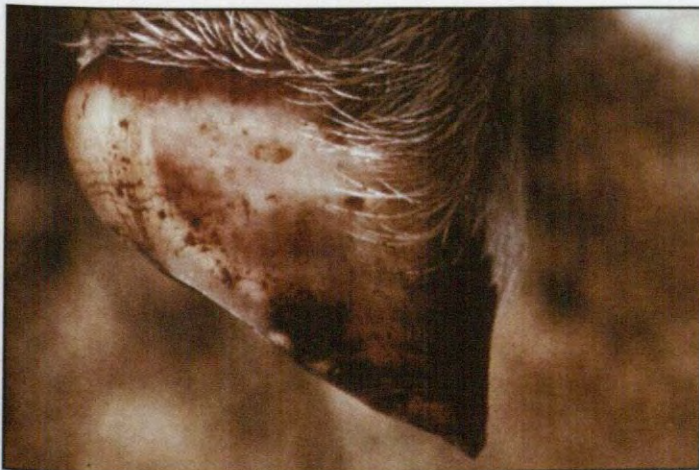

Bluetongue

Sheep, foot. There are multiple petechiae in the hoof wall, and there is marked hyperemia of the coronary band.

Source: AFIP



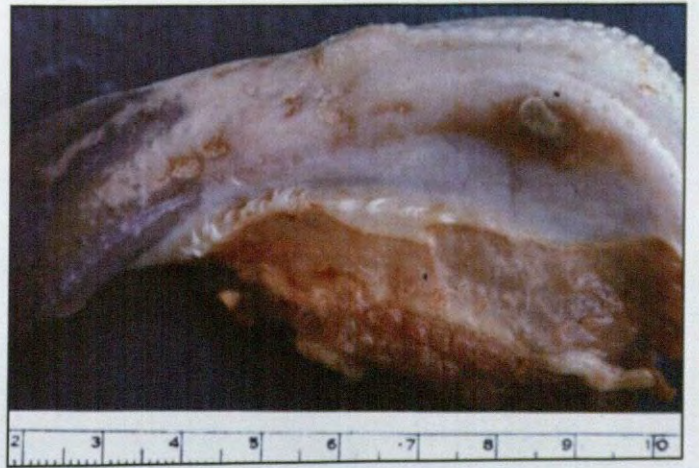

Bluetongue

Sheep, tongue. The lateral mucosa contains several ulcers that are covered by exudate and surrounded by zones of hyperemia.

Source: PIADC



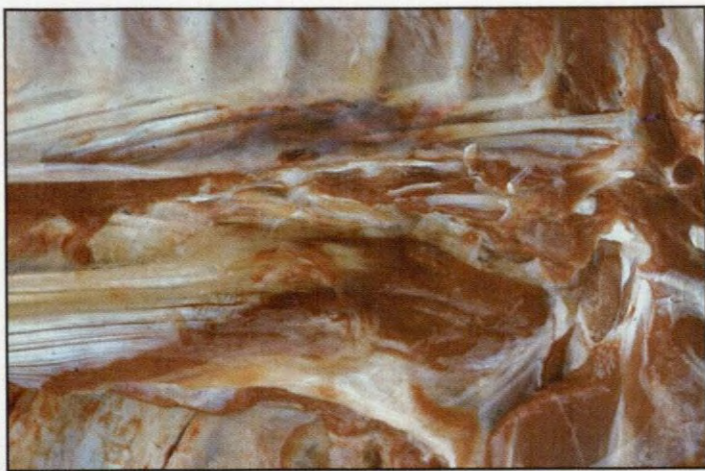

Bluetongue

Sheep, skeletal muscle. There is a focus of hemorrhage on the tendons. Pale areas are consistent with myodegeneration.

Source: AFIP



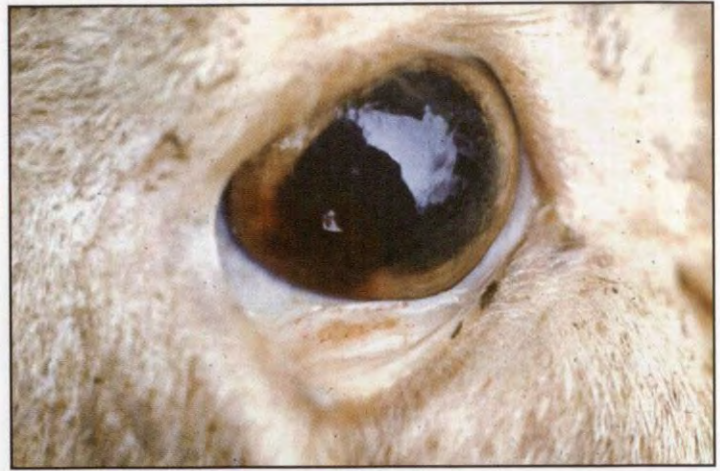

Bluetongue

Sheep, eye. There are foci of bulbar and palpebral conjunctival hemorrhage.

Source: AFIP



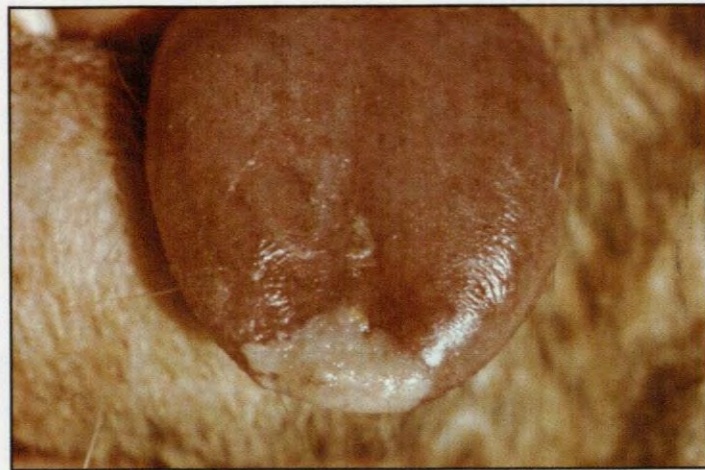

Bluetongue

Sheep, tongue. There are disseminated mucosal petechiae, and a single large vesicle on the tip.

Source: AFIP



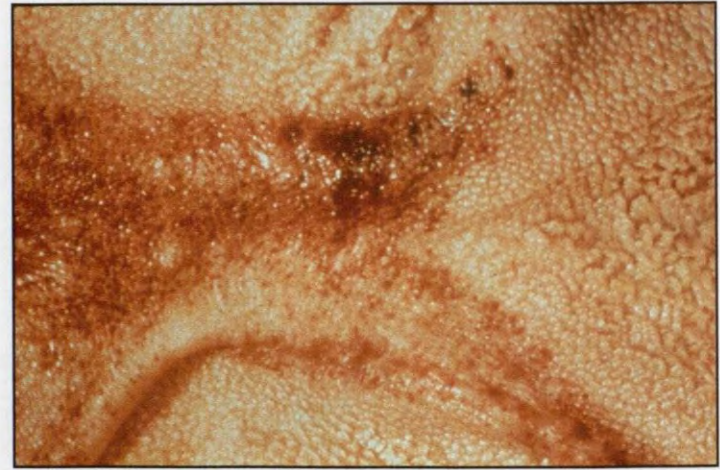

Bluetongue

Sheep, rumen. There are multiple mucosal hemorrhages centered on the pillars.

Source: AFIP



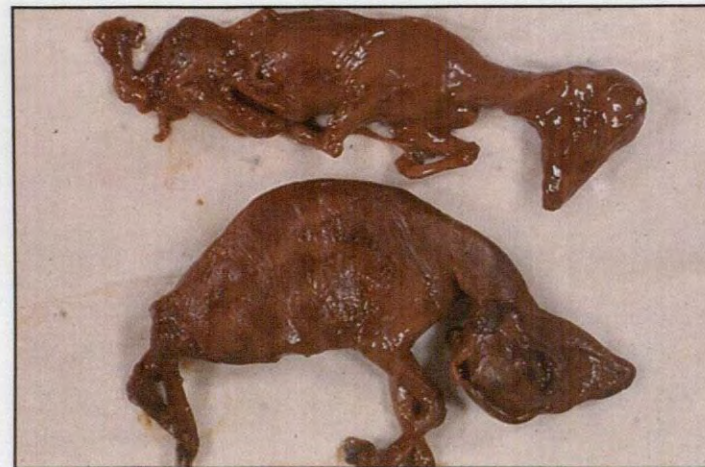

Bluetongue

Sheep, fetuses. The larger of these aborted macerated fetuses exhibits torticollis.

Source: PIADC



Botulism

Mink. Flaccid paralysis characteristic of botulism.

Source: AFIP



Botulism

Duck. Flaccid paralysis characteristic of botulism.

Source: AFIP



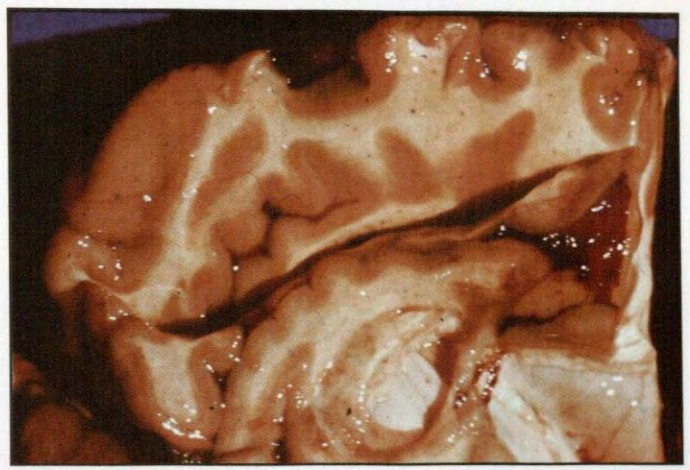

Bovine Babesiosis

Bovine, brain. The cerebral cortex is diffusely reddened ("cerebral flush").

Source: AFIP



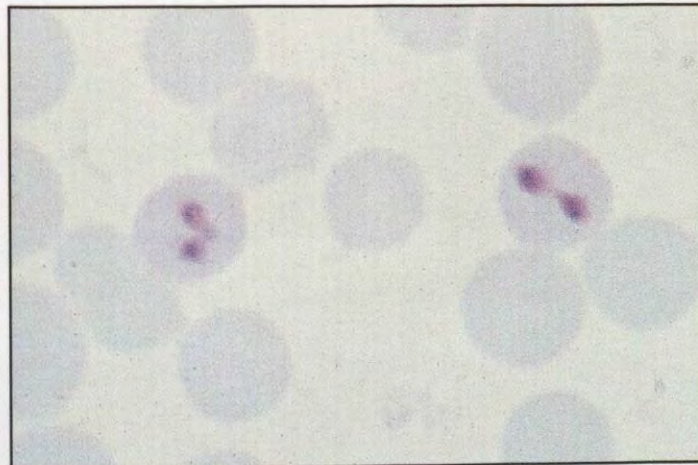

Bovine Babesiosis

Bovine, blood smear. Two erythrocytes contain pairs of ovoid *Babesia bovis*.

Source: AFIP



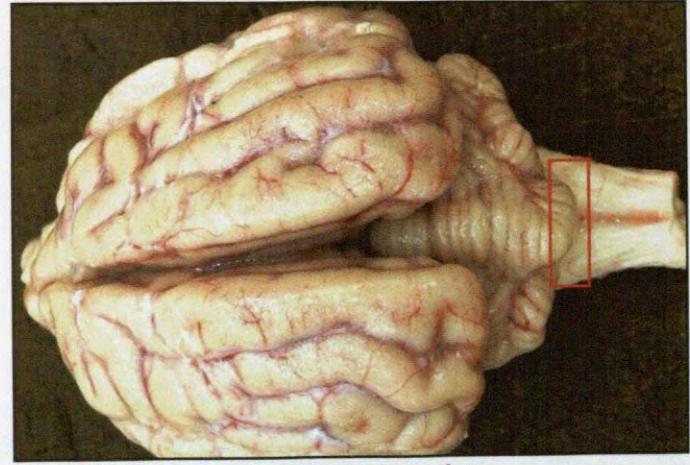

Bovine Spongiform Encephalopathy

Brain. The red box indicates the region of the obex, the portion of the brainstem that is required for BSE diagnosis.

Source: Dr. S. Sorden, ISU CVM, VPTH



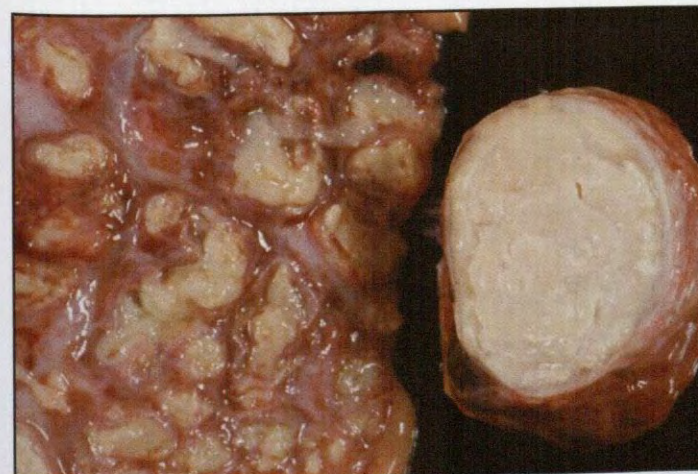

Bovine Tuberculosis

Elk, lung and lymph node. Lung contains multiple coalescing foci of caseous necrosis surrounded by thin pale fibrous tissue capsules (tubercles).

Source: Dr. G. Wobeser, CCWHC



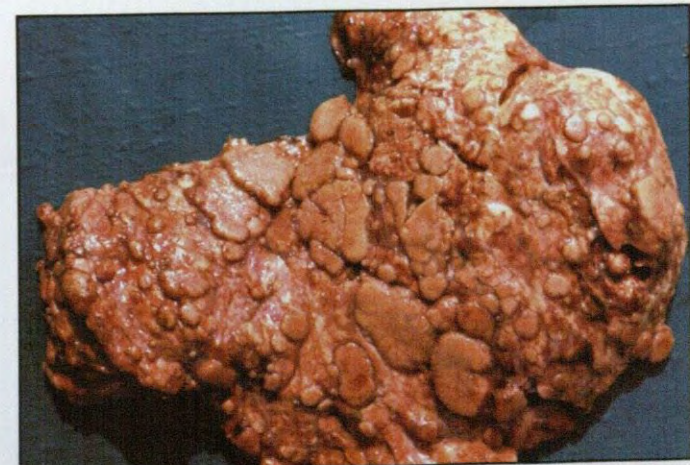

Bovine Tuberculosis

Bovine, lung. Lung parenchyma is almost entirely replaced by variably-sized, coalescing, raised pale nodules.

Source: AFIP



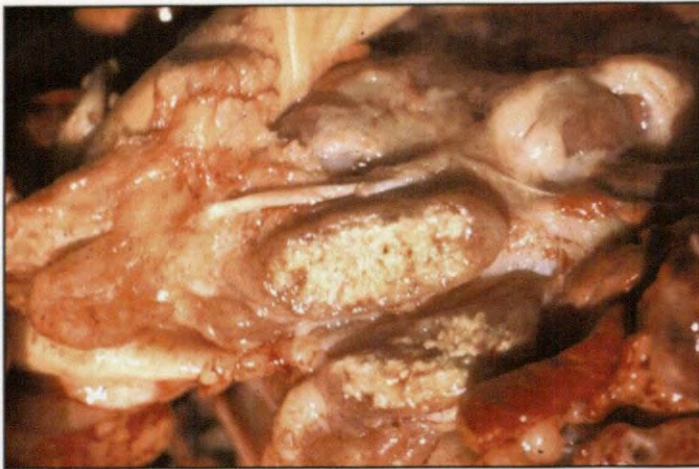

Bovine Tuberculosis

Pig, tracheobronchial lymph nodes. The center of the sectioned node is replaced by caseous, mineralized debris.

Source: AFIP



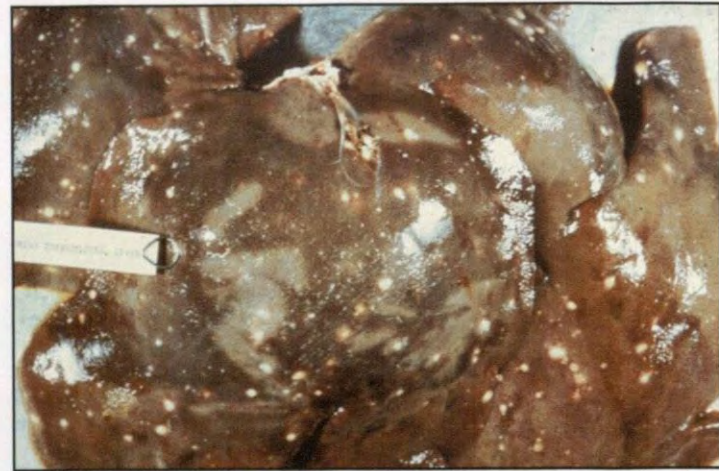

Bovine Tuberculosis

Pig, liver. Pale, slightly raised granulomas are disseminated throughout all liver lobes.

Source: AFIP



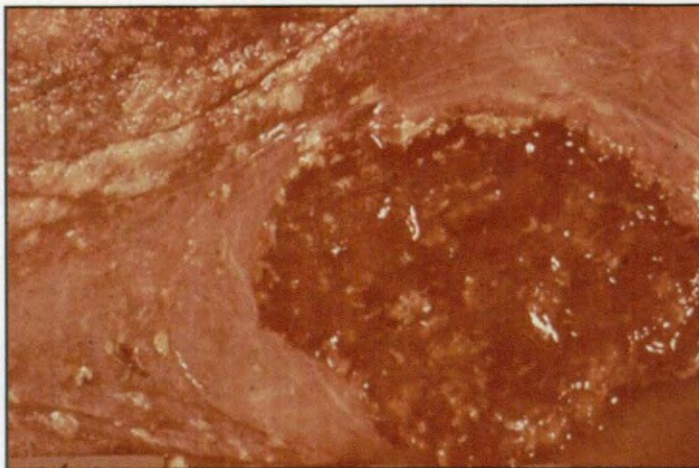

Brucellosis

Bovine, placenta. Numerous pale clumps of exudate are scattered over the cotyledon and adjacent chorion.

Source: AFIP



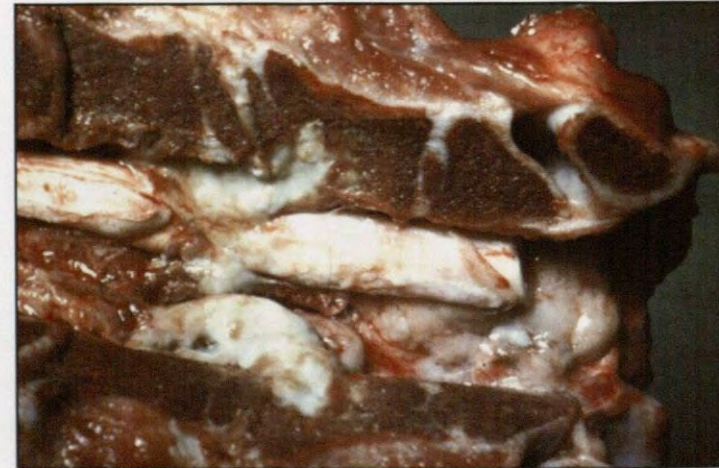

Brucellosis

Bovine, vertebrae. Purulent exudate within a vertebra extends into the adjacent spinal canal.

Source: AFIP



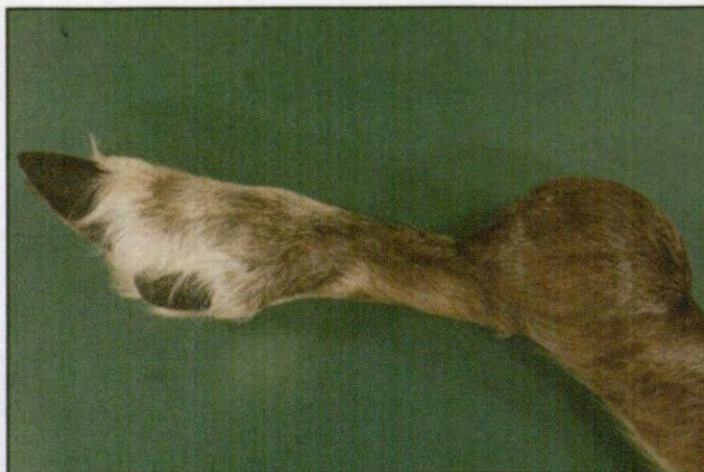

Brucellosis

Caribou, carpus, *B. suis* biovar 4. The carpal bursa is markedly swollen and fluctuant.

Source: Dr. G. Wobeser, CCWHC



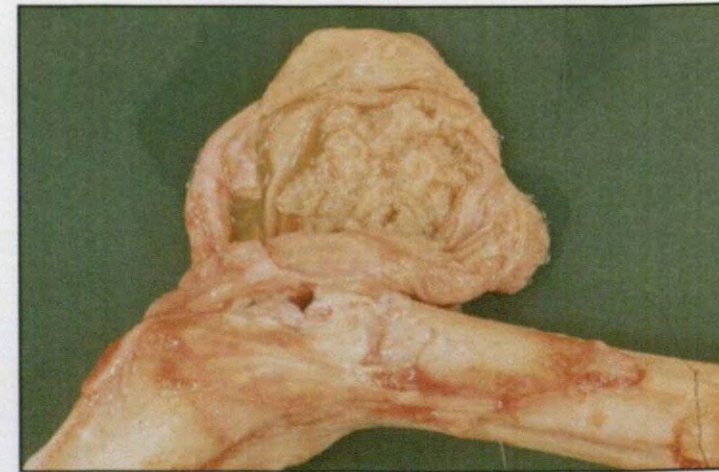

Brucellosis

Caribou, carpus, *B. suis* biovar 4. The carpal bursa contains purulent exudate.

Source: Dr. G. Wobeser, CCWHC



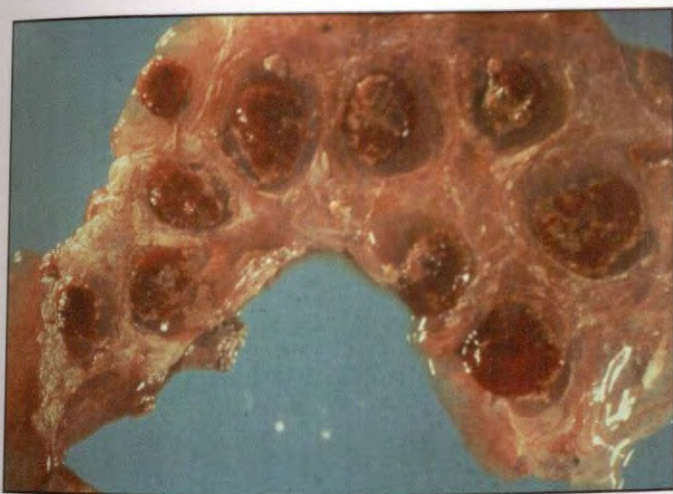

Brucellosis

Bovine, placenta. The placenta contains numerous hemorrhagic cotyledons.

Source: AFIP



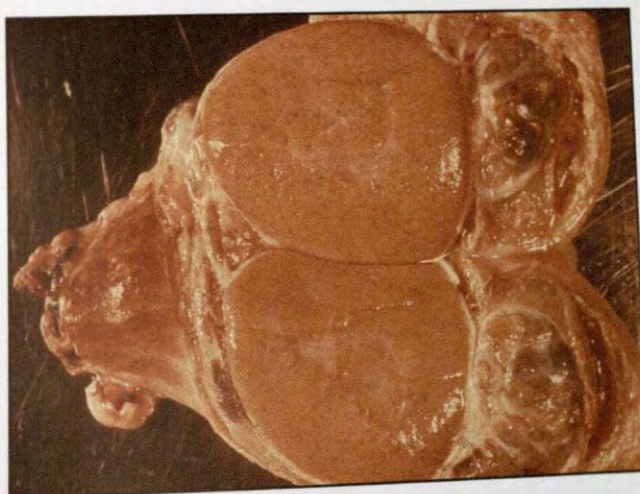

Brucellosis

Sheep, testis (bisected). The epididymis is markedly enlarged and contains bands of fibrous tissue (chronic epididymitis). In this case, the testis itself is relatively unaffected.

Source: AFIP



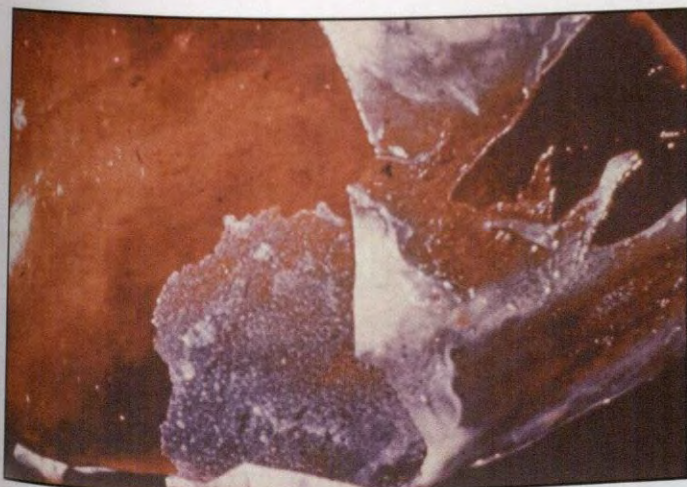

Chlamydiosis, avian

Avian, liver. Sheets of fibrinous exudate partially cover the capsular surface of the liver.

Source: AFIP



Chlamydiosis, mammalian

Koala, eye. Reddened conjunctiva with a focal erosion and serous exudate.

Source: AFIP



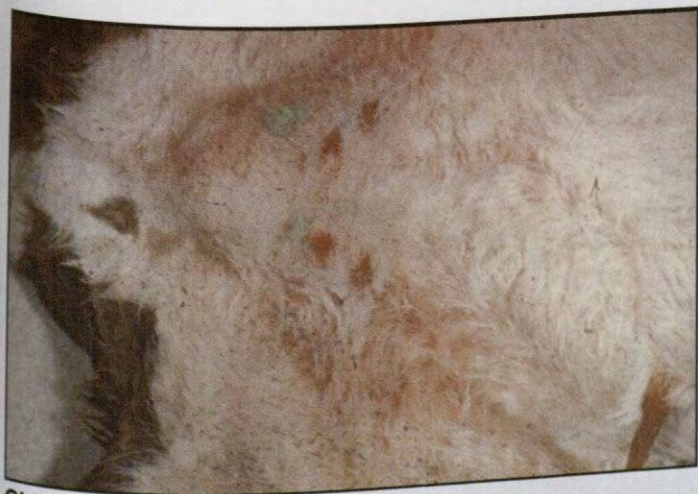

Chlamydiosis, mammalian

Bovine, skin, fetus. Ulcerated reddened foci on the skin of an aborted fetus due to *Chlamydia psittaci*.

Source: AFIP



Chlamydiosis, mammalian

Bovine, kidney. Diffuse petechial hemorrhages are present in the kidney.

Source: AFIP



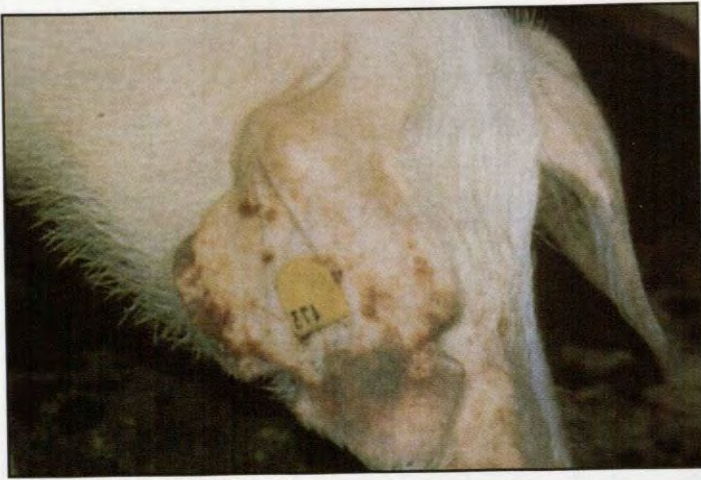

Classical Swine Fever

Pig. The distal pinnae contain coalescing dark red foci of hemorrhage and necrosis (infarction).

Source: USDA



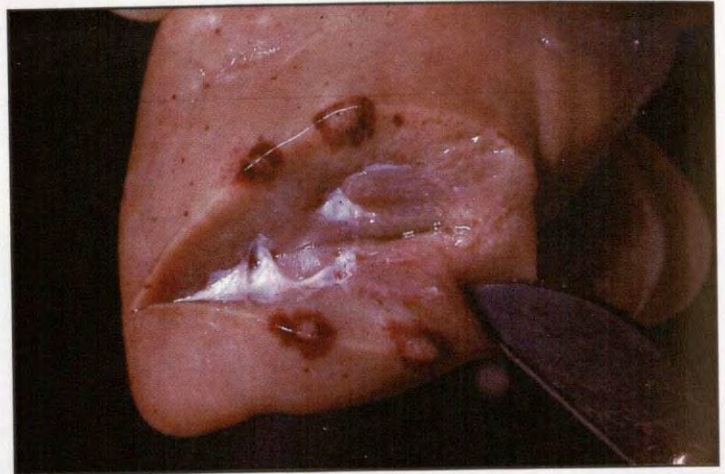

Classical Swine Fever

Pig, kidney. The cortex contains multiple petechiae and pale infarcts surrounded by hemorrhage.

Source: PIADC



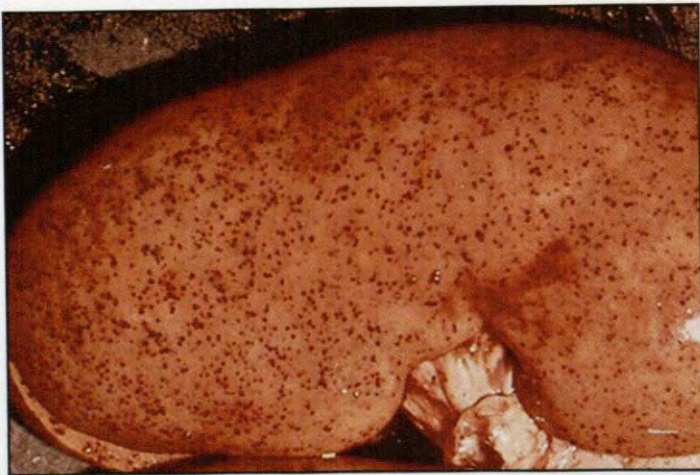

Classical Swine Fever

Pig, kidney. There are numerous disseminated cortical petechiae ("turkey egg kidney").

Source: PIADC



Classical Swine Fever

Pig, kidney. The cortex contains disseminated petechiae. Calyces are moderately dilated (hydronephrosis) and contain hemorrhages.

Source: PIADC



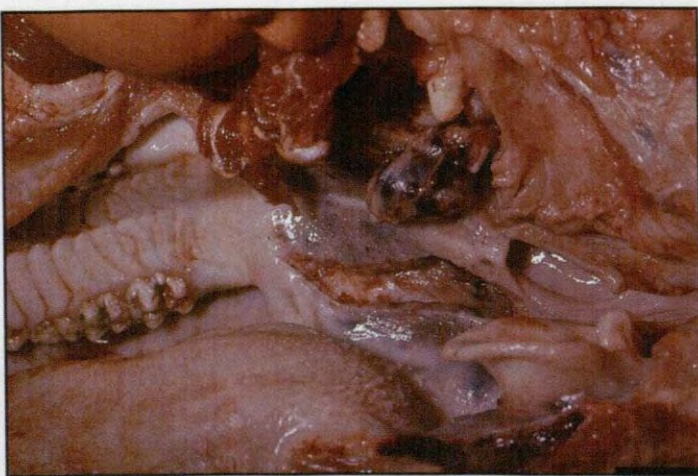

Classical Swine Fever

Pig, retropharyngeal lymph node. The lymph node is markedly enlarged and hemorrhagic; the tonsil contains multiple poorly demarcated hemorrhages.

Source: PIADC



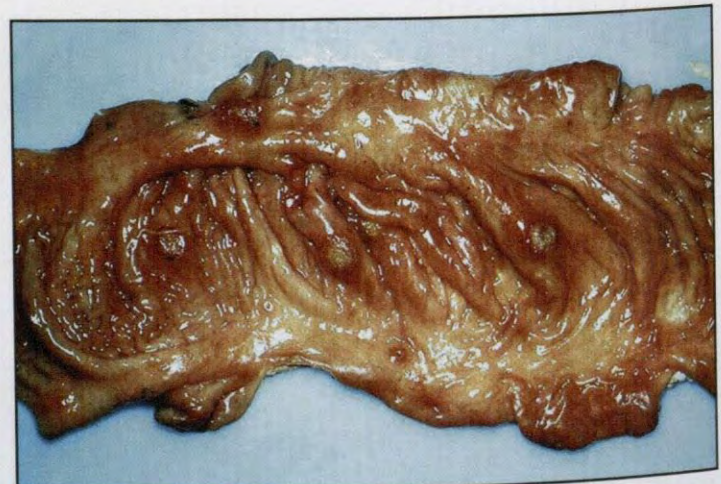

Classical Swine Fever

Pig, colon. The mucosa is reddened and contains multiple discrete ('button') ulcers surrounded by zones of hemorrhage

Source: Dr. R. Panciera, Noah's Arkive, Oklahoma State University



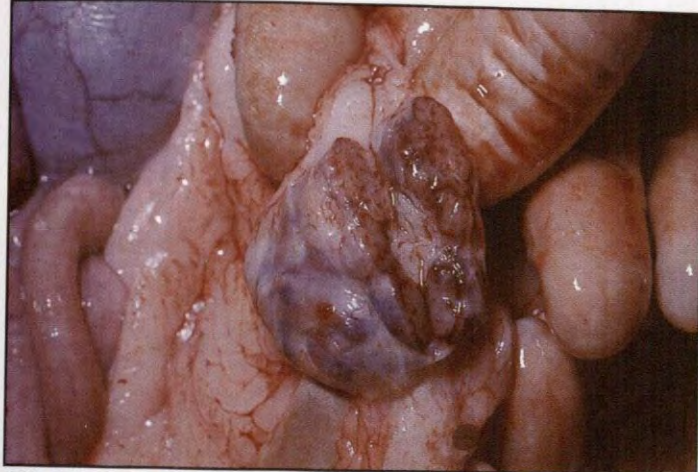

Classical Swine Fever

Pig, inguinal lymph node. There are petechial and peripheral (medullary sinus) hemorrhages.

Source: PIADC



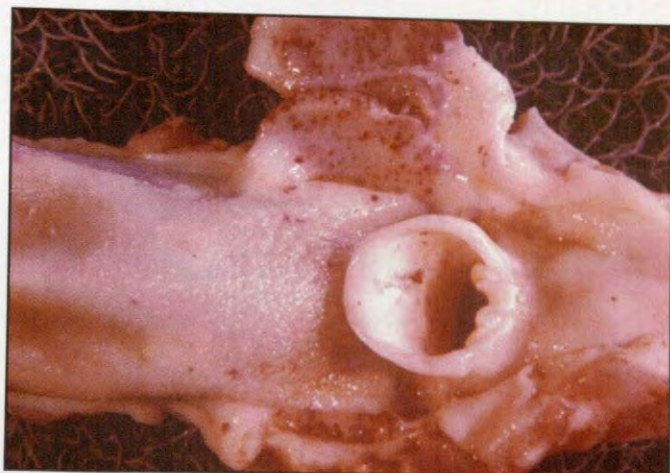

Classical Swine Fever

Pig, pharynx and larynx. There are coalescing foci of petechial hemorrhage (and necrosis) in the palatine tonsils and adjacent pharyngeal and laryngeal mucosa.

Source: Dr. W. Wajjwalku, Kasetsart University, Thailand



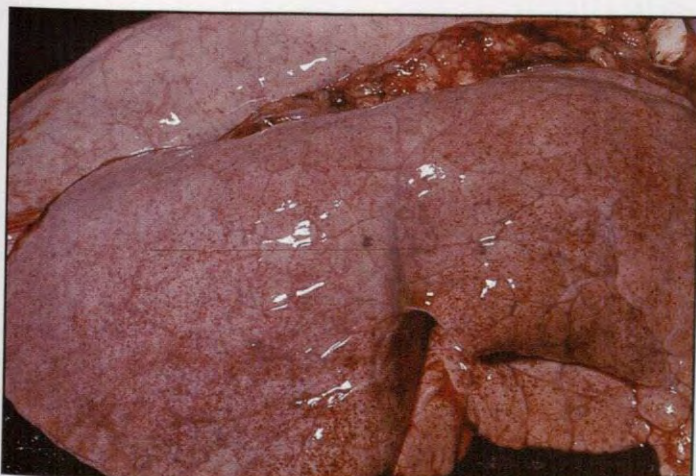

Classical Swine Fever

Pig, lungs. There are numerous disseminated pleural petechiae, and there is mild interlobular edema.

Source: PIADC



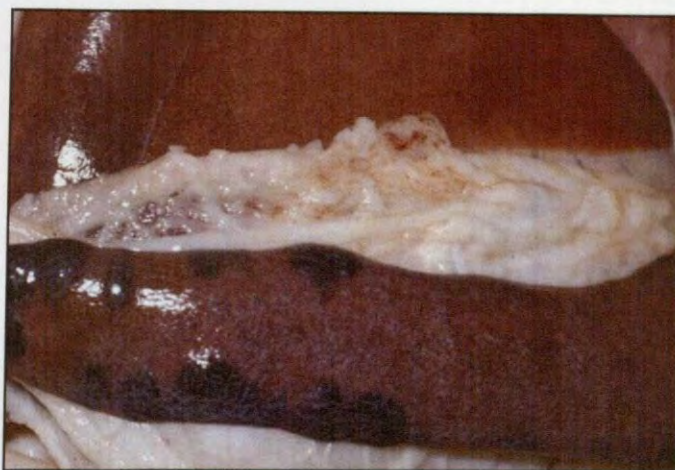

Classical Swine Fever

Pig, spleen. There are multiple coalescing, swollen dark red infarcts along the margins.

Source: Dr. D. Gregg, Noah's Arkive, PIADC



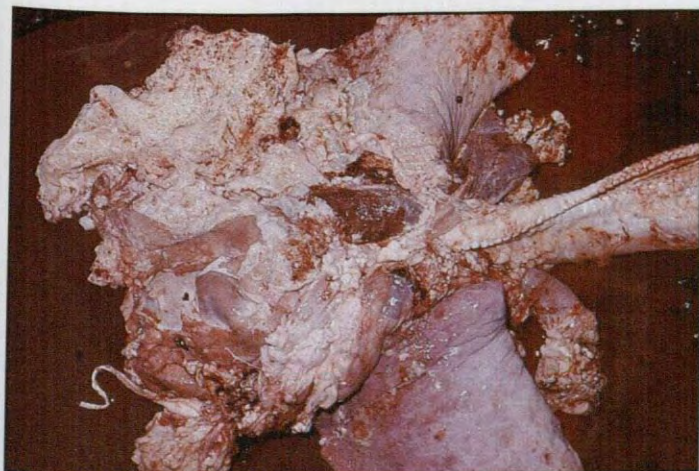

Contagious Bovine Pleuropneumonia

Bovine, lung. Most of the pleural surface is covered by abundant fibrin and fibrous tissue.

Source: PIADC



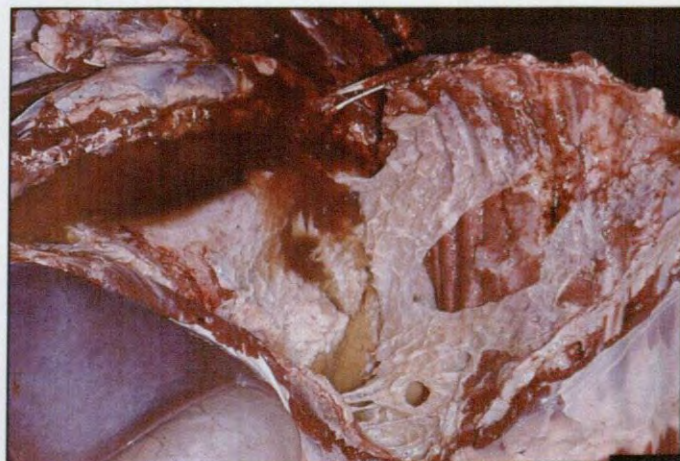

Contagious Bovine Pleuropneumonia

Bovine, pleural cavity. Large sheets of fibrin cover the costal and diaphragmatic pleura, and form pockets containing straw-colored fluid.

Source: PIADC



Contagious Bovine Pleuropneumonia

Bovine, pleural cavity. There is a thick plaque (adhesion) of fibrous tissue on the costal pleura.

Source: PIADC



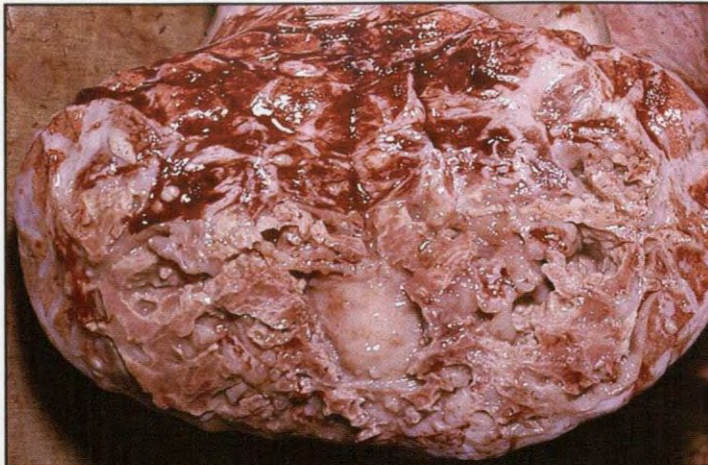

Contagious Bovine Pleuropneumonia

Bovine, lung. Most of the parenchyma is dull and tan (necrotic); partially surrounded by a fibrous capsule, this necrotic zone is termed a sequestrum.

Source: PIADC



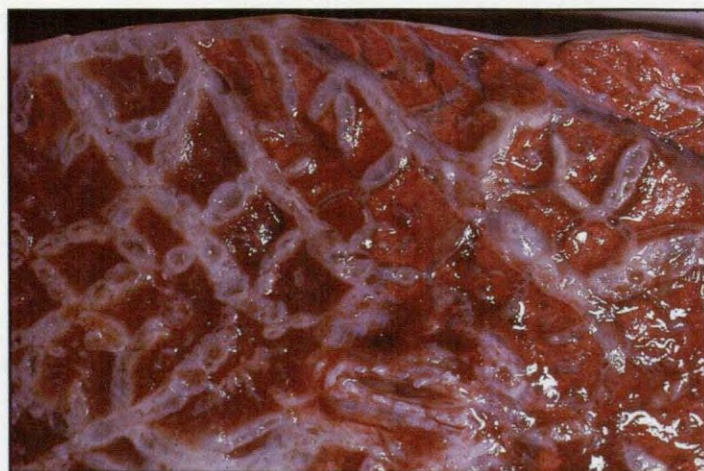

Contagious Bovine Pleuropneumonia

Bovine, lung. Interlobular septa are markedly thickened by fibrous tissue, and also contain small depressions (air pockets = emphysema).

Source: PIADC



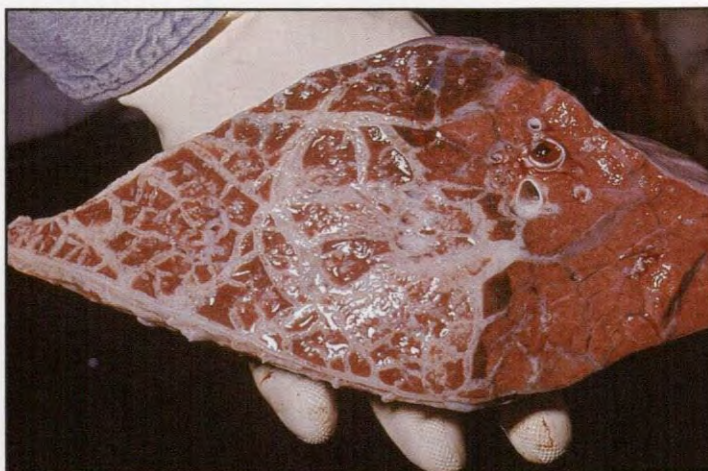

Contagious Bovine Pleuropneumonia

Bovine, lung. In the ventral portion of this lung (left side of the image), interlobular septa and the pleura are markedly thickened with fibrous tissue.

Source: PIADC



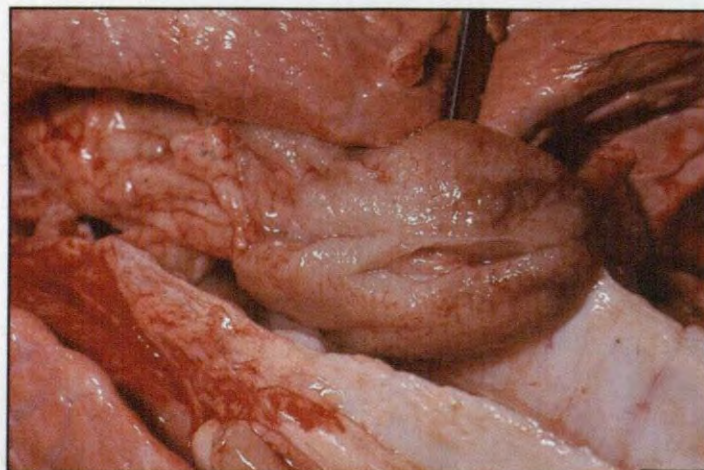

Contagious Bovine Pleuropneumonia

Bovine, tracheobronchial lymph node. This bisected node is enlarged (hyperplasia) and contains a focal area of hemorrhage.

Source: PIADC



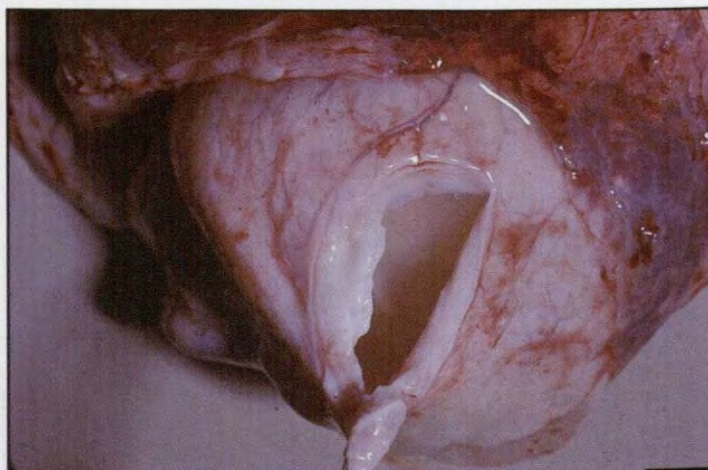

Contagious Bovine Pleuropneumonia

Bovine, heart. The pericardial wall is markedly thickened and the pericardial sac contains abundant pale tan, turbid fluid.

Source: PIADC



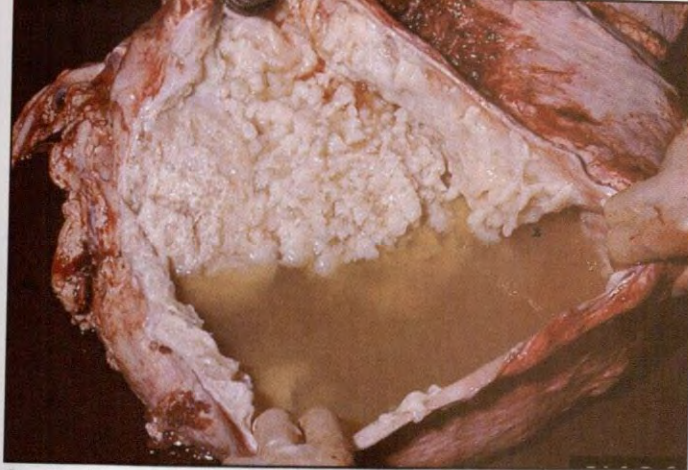

Contagious Bovine Pleuropneumonia

Bovine, heart. The pericardial sac is distended with abundant turbid, tan fluid, and abundant fibrin coats the pericardial surfaces.

Source: PIADC



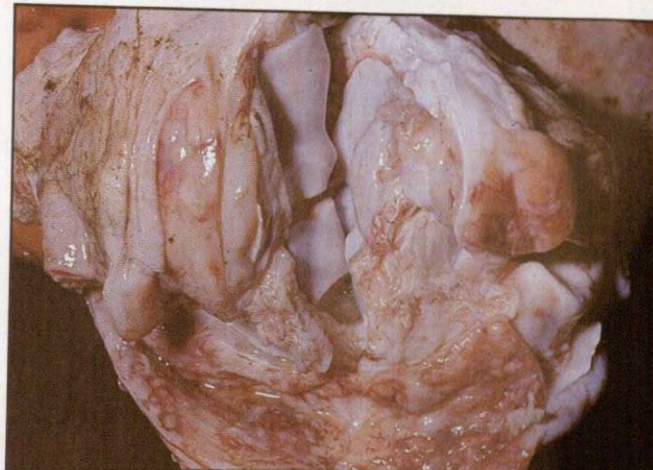

Contagious Bovine Pleuropneumonia

Bovine, carpus. The joint capsule and extensor tendon sheath are thickened and contain excessive fluid.

Source: PIADC



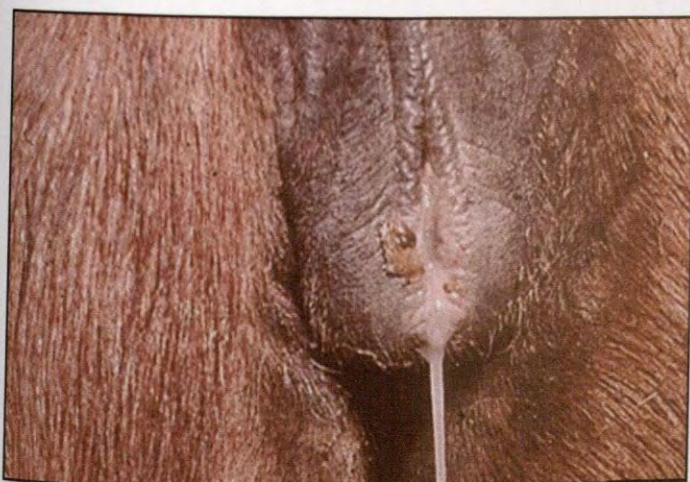

Contagious Equine Metritis

Horse, vulva. Mucopurulent exudate drains from the vulva.

Source: PIADC



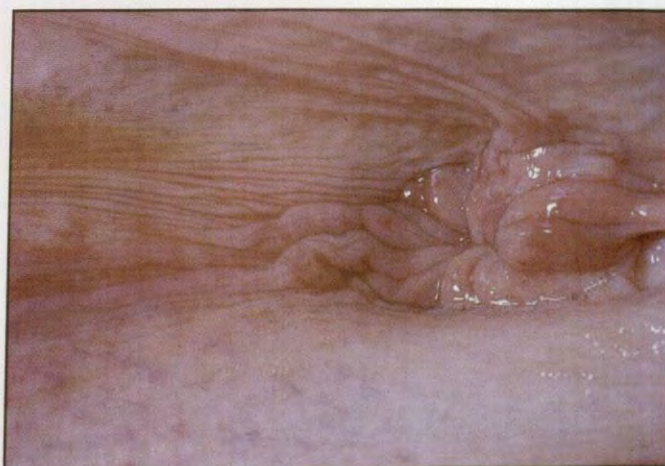

Contagious Equine Metritis

Horse, vagina. There is straw-colored fluid within the cranial vagina.

Source: PIADC



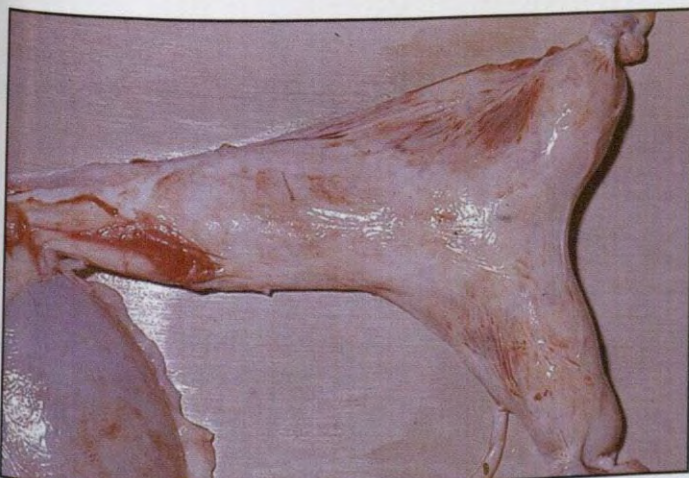

Contagious Equine Metritis

Horse, uterus. The uterine horns and body are mildly distended (with mucopurulent exudate).

Source: PIADC



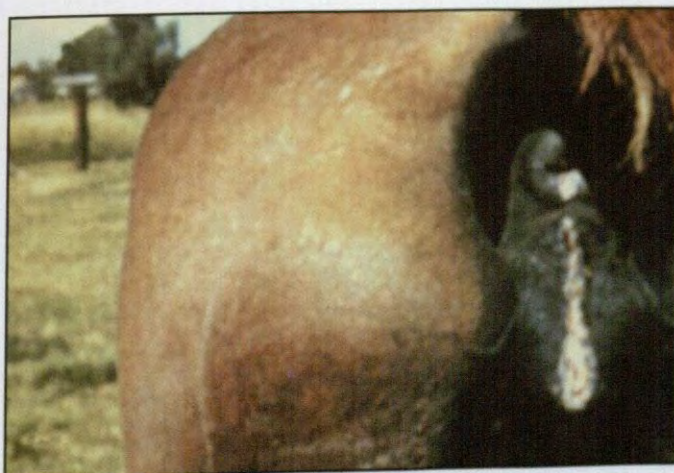

Dourine

Horse, rump. Vulvar thickening and edema, often gelatinous, due to *Trypanosoma equiperdum*.

Source: AFIP



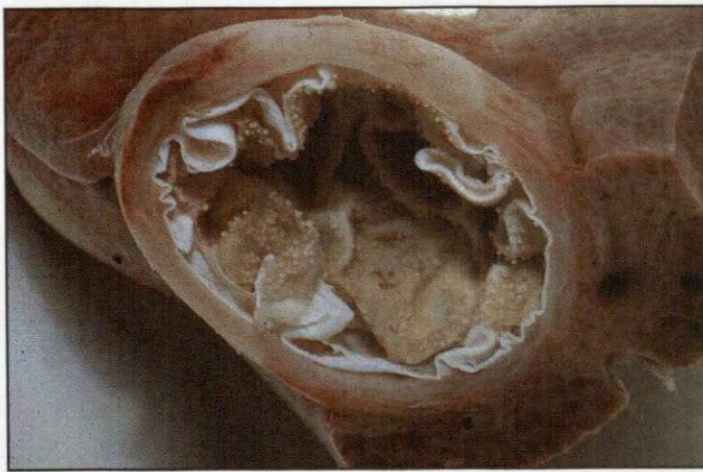

Echinococcosis

Liver. Cross-section of cyst due to echinococcosis.
Source: ISU CVM, VPTH



Echinococcosis

Skunk, liver. The inner surface of the cyst is lined by hydatid sand and surrounded by a thick capsule of fibrous connective tissue.
Source: ISU, CVM



Echinococcosis

Human, liver. Multiple thin-walled hydatid cysts project from the capsular surface of the liver.
Source: AFIP



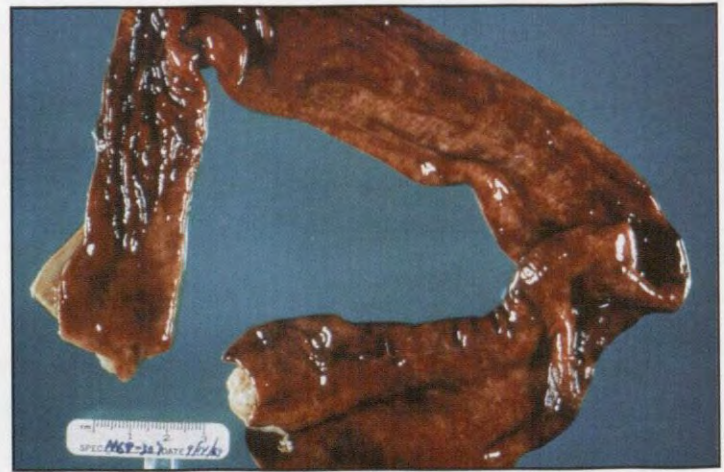

Enterohemorrhagic *Escherichia coli*

Canine, small intestine. hemorrhagic enteritis due to *E. coli* 0157:H7.
Source: AFIP



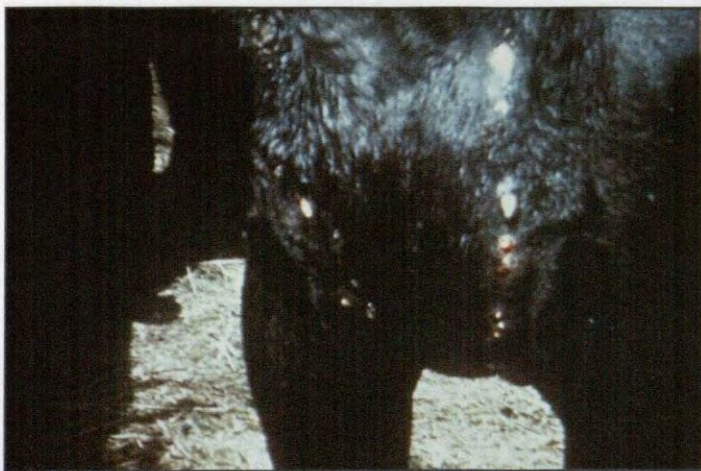

Epizootic Lymphangitis

Horse, skin. The thoracic (brisket area) skin and subcutaneous tissue are thickened with purulent foci (abscesses).
Source: AFIP



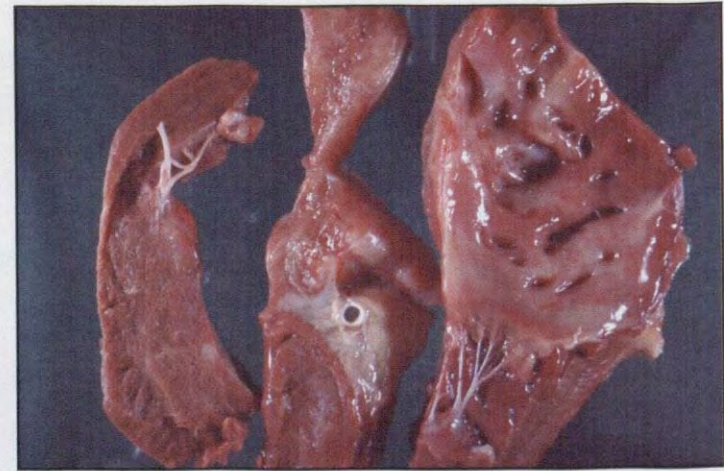

Equine Infectious Anemia

Horse, heart. Pale cardiac muscle, focal white areas of myocardial degeneration, and reddened hemorrhagic areas (possible hypoxia during death).
Source: ISU CVM



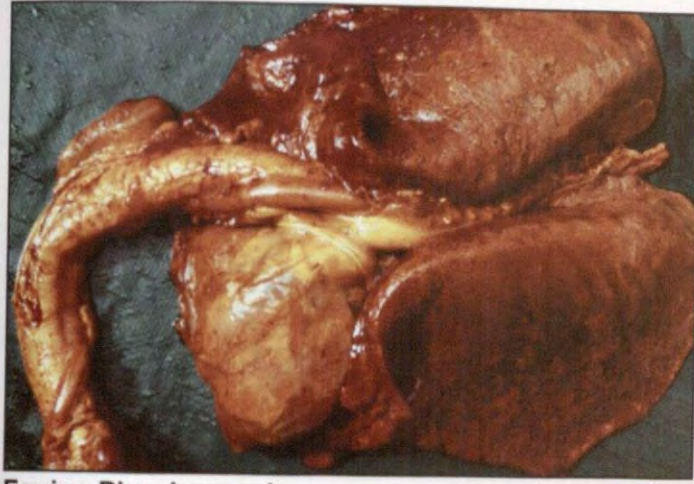

Equine Piroplasmosis

Horse, heart and lungs. The trachea and pericardial fat are icteric. Lungs are irregularly congested with consolidation of the right cranioventral lung.
Source: AFIP



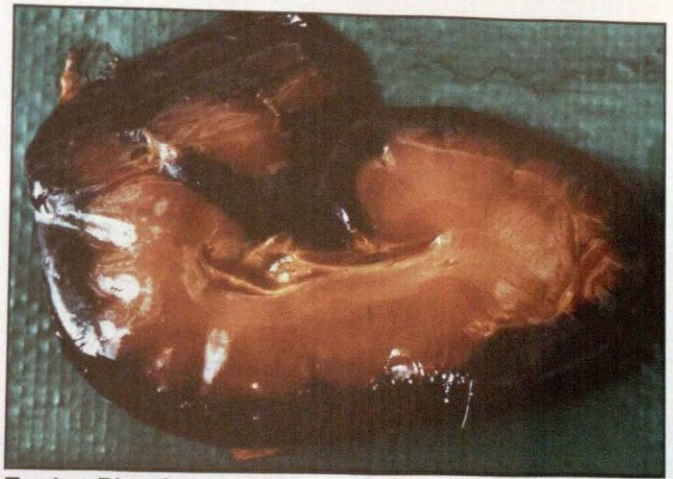

Equine Piroplasmosis

Horse, kidney. The cortex is dark red due to hemoglobinemia; medulla and pelvis are icteric.
Source: AFIP



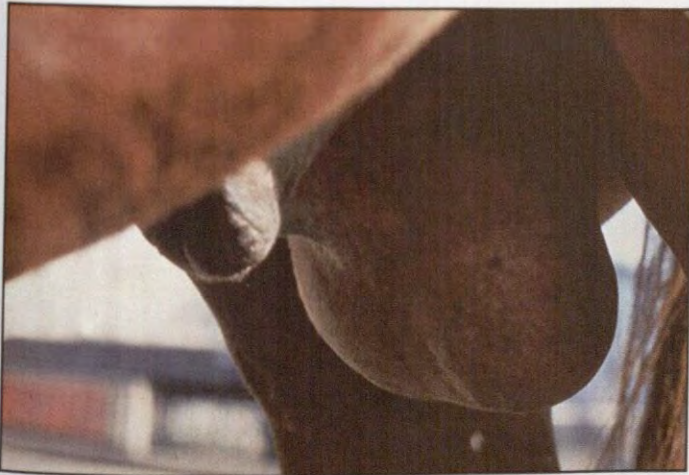

Equine Viral Arteritis

Horse scrotum. Scrotal edema occurring in equine viral arteritis.
Source: Dr. R.C. Giles, University of Kentucky, Noah's Arkive



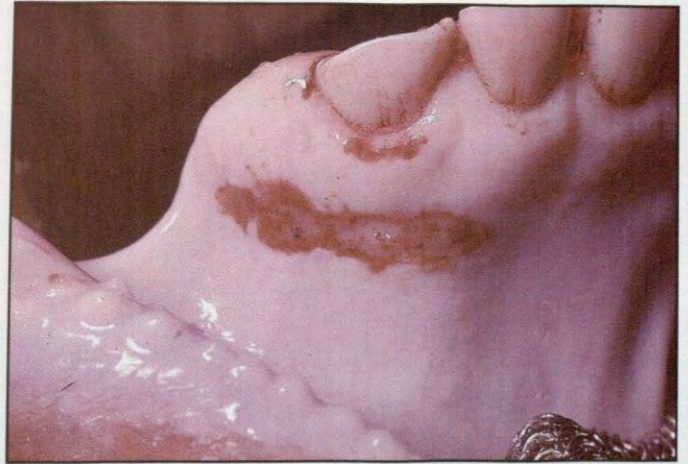

Foot and Mouth Disease

Bovine, gingiva. There is an elongate erosion (ruptured vesicle) ventral to the incisors.
Source: PIADC



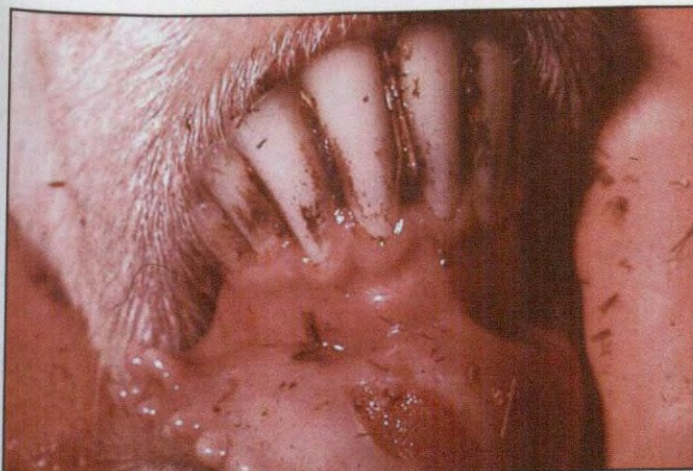

Foot and Mouth Disease

Goat, oral mucosa. There is a large erosion (ruptured vesicle) on the rostral mandibular buccal mucosa.
Source: PIADC



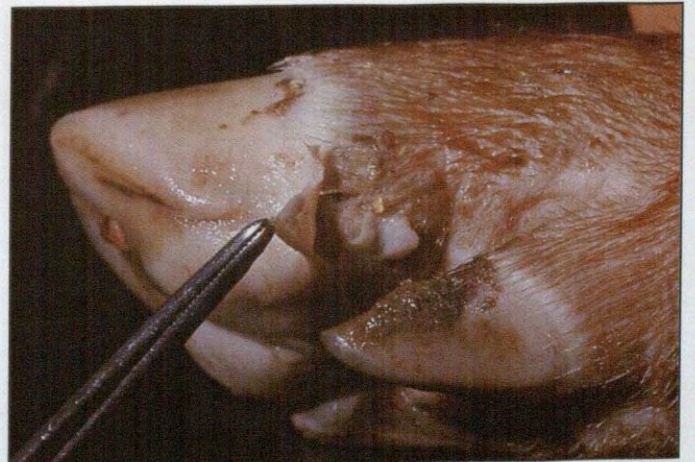

Foot and Mouth Disease

Pig, foot. There is a ruptured vesicle on the caudal-lateral coronary band, with undermining of the heel.
Source: PIADC



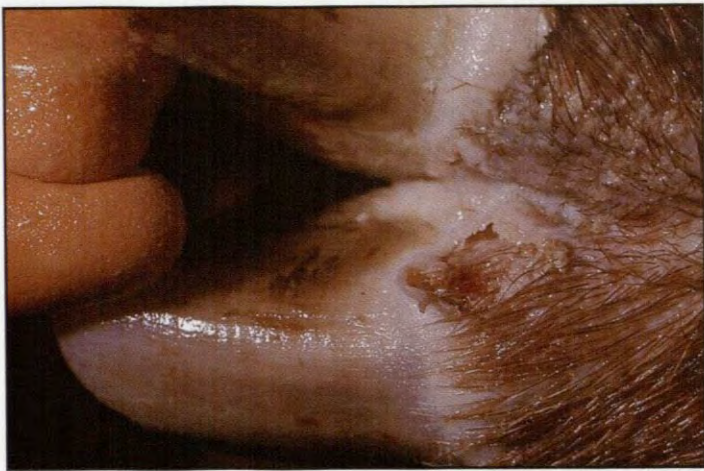

Foot and Mouth Disease

Pig, foot. A ruptured vesicle of the coronary band extends into the interdigital skin.

Source: PIADC



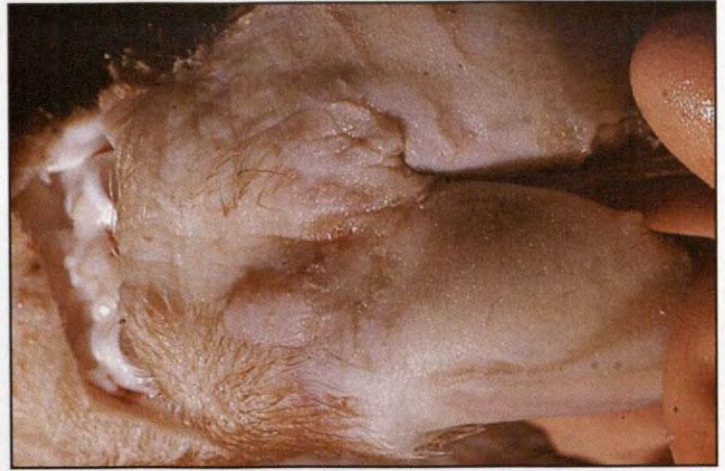

Foot and Mouth Disease

Pig, foot. There is an intact vesicle on the caudal coronary band of the left claw, and a cleft (ruptured vesicle) on the heel bulb of the right claw.

Source: PIADC



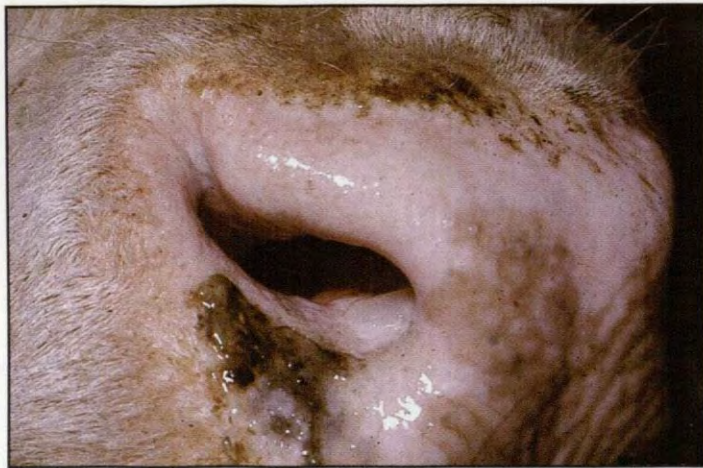

Foot and Mouth Disease

Bovine, muzzle. Within the naris, the ventromedial mucosa contains an intact vesicle.

Source: PIADC



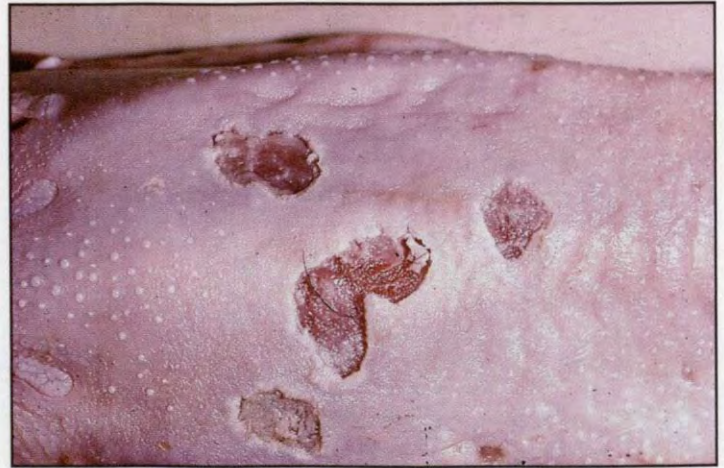

Foot and Mouth Disease

Bovine, tongue. There are multiple large mucosal erosions and ulcers.

Source: PIADC



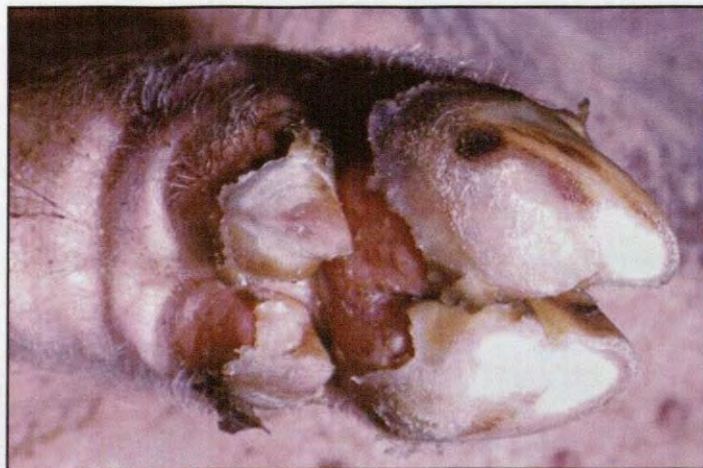

Foot and Mouth Disease

Pig, foot. Large clefts at the coronary bands precede sloughing of the claws.

Source: Dr. D. Gregg, Noah's Arkive, PIADC



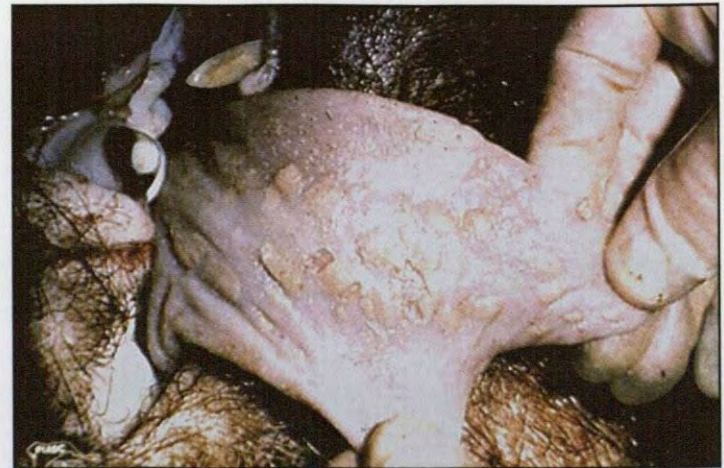

Foot and Mouth Disease

Pig, tongue. Many ("dry") vesicles are ruptured and lack fluid.

Source: Foreign Animal Diseases "The Grey Book" USAHA



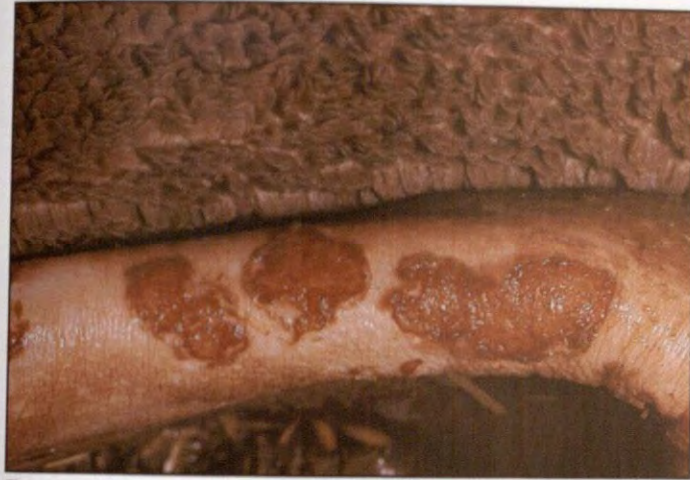

Foot and Mouth Disease

Rumen mucosa, higher magnification. There are several irregularly shaped erosions (ruptured vesicles) on the pillar.

Source: PIADC



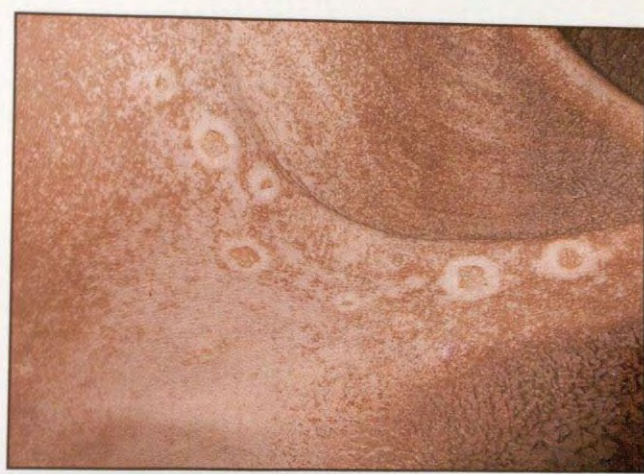

Foot and Mouth Disease

Rumen mucosa, dorsal sac, low magnification. There are several erosions (ruptured vesicles) on the pillars. The pale margins are undermined epithelium.

Source: PIADC



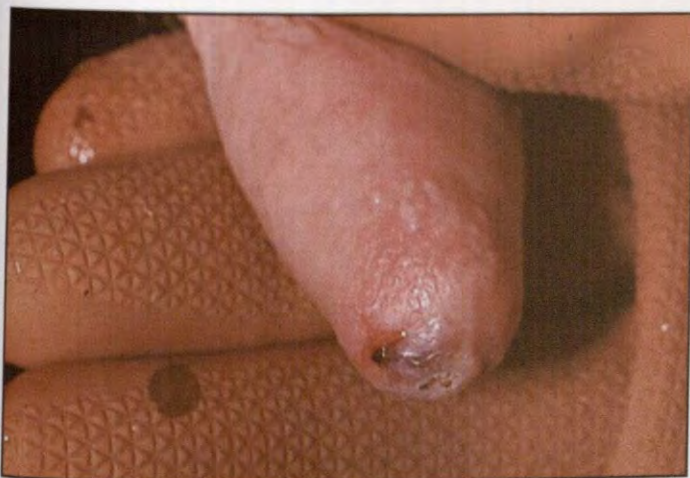

Foot and Mouth Disease

Bovine, teat. There is a ruptured vesicle on the end of the teat.

Source: PIADC



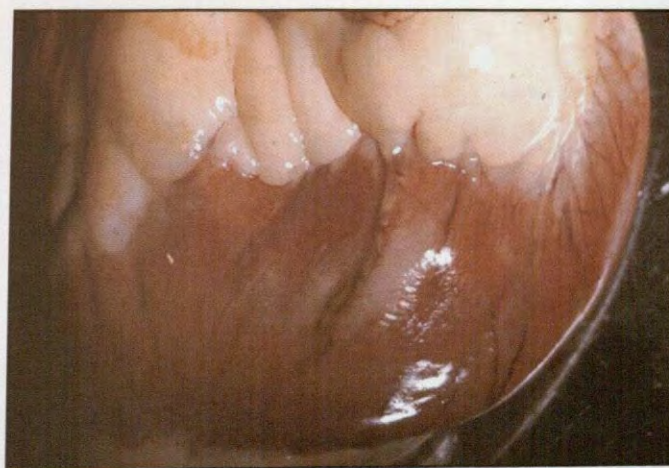

Foot and Mouth Disease

Sheep, heart. There is a pale area of myocardial necrosis visible from the epicardial surface.

Source: Dr. D. Gregg, Noah's Arkive, PIADC



Fowl Typhoid and Pullorum Disease

Avian liver, spleen. Liver is pale with diffuse yellow-brown (bronze) discoloration; splenic congestion and enlargement.

Source: Dr. Andreasen, CVM



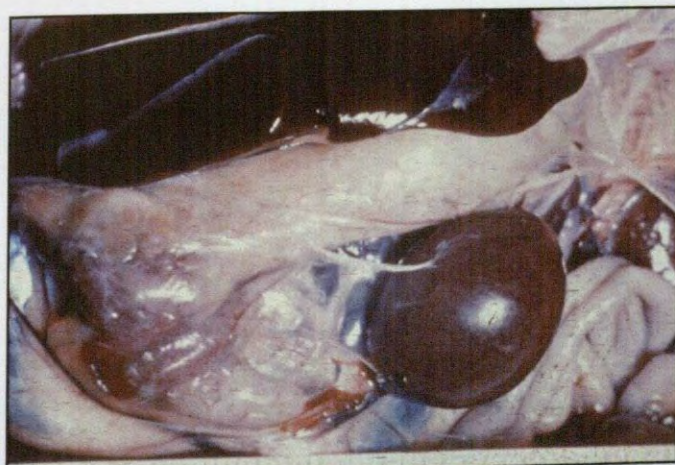

Fowl Typhoid and Pullorum Disease

Avian, abdominal cavity. Liver with focal pale edges (top of abdominal cavity) and enlarged, rounded spleen with white pin-point multifocal lesions due to *Salmonella gallinarum*.

Source: AFIP



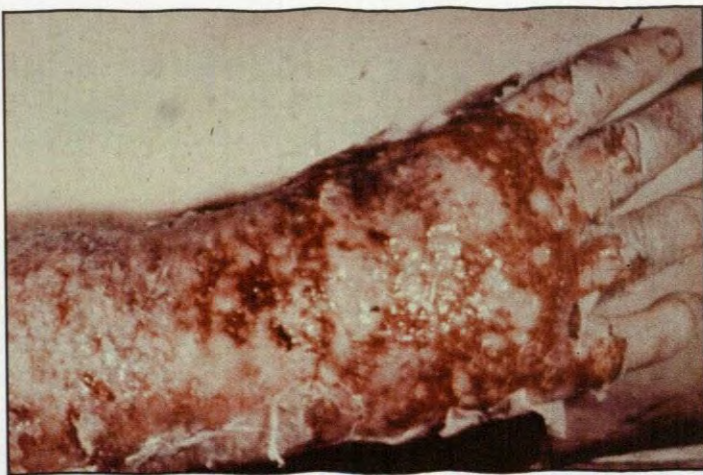

Glanders

Human, skin. There is extensive ulceration and sloughing of the skin of the forearm and hand. Ulcers may be connected by lymphatic vessels ("Farcy pipes") full of thick purulent exudate.
Source: AFIP



Heartwater

Goat. The neck is extended, consistent with dyspnea.
Source: PIADC



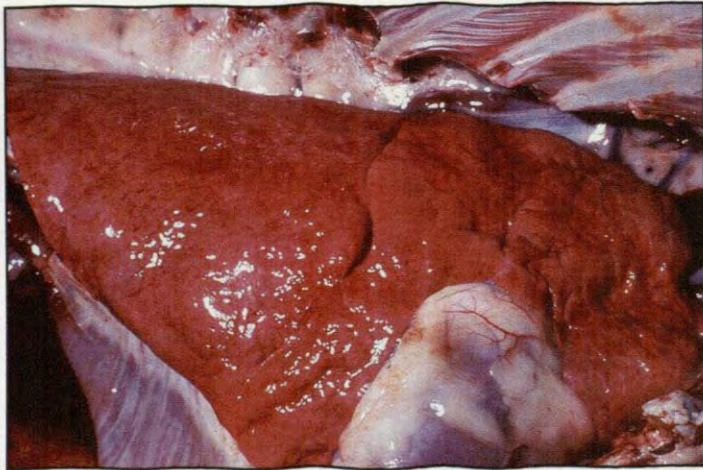

Heartwater

Goat, thoracic viscera. There are many pleural hemorrhages, and the lung is moderately noncollapsed (edema).
Source: PIADC



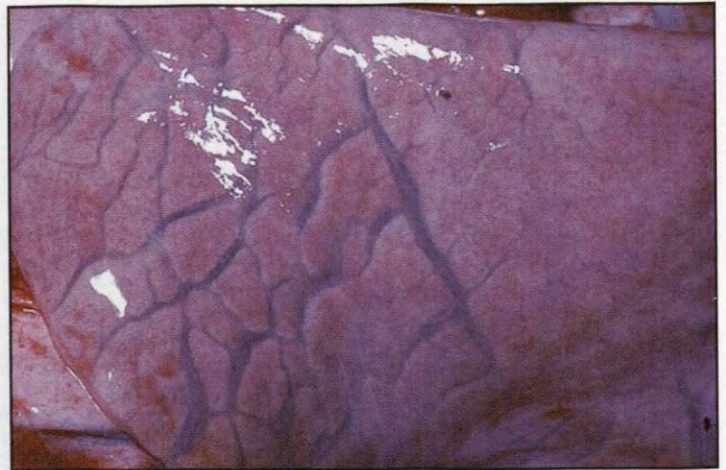

Heartwater

Sheep, lung. There is severe interlobular edema.
Source: PIADC



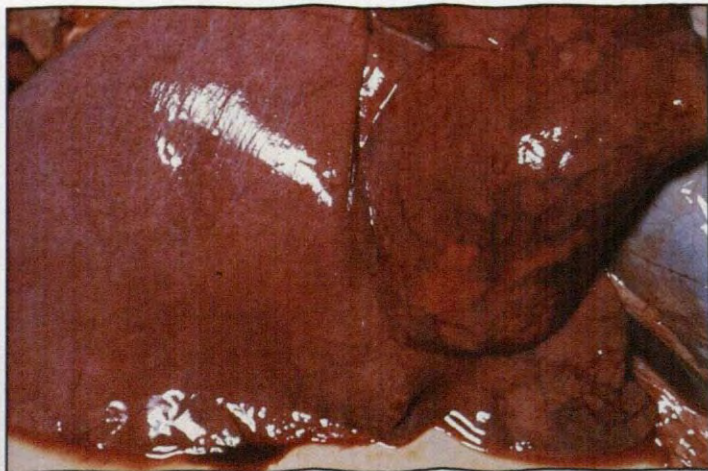

Heartwater

Sheep, lung. Interlobular septa are distended with edema fluid.
Source: PIADC



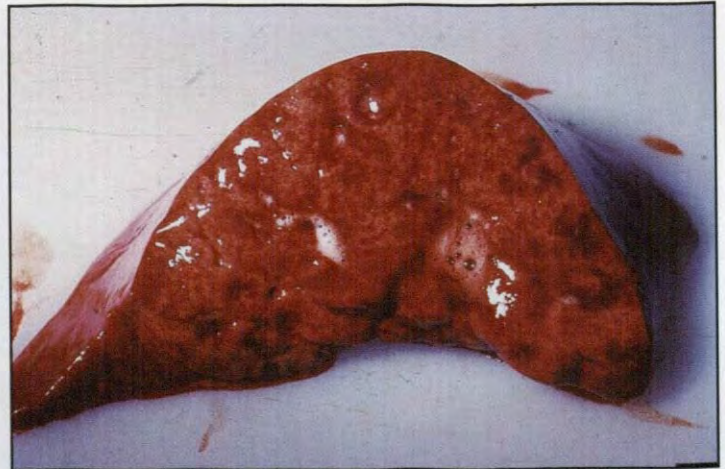

Heartwater

Sheep, lung. The lung is noncollapsed and hyperemic, and the bronchi contain frothy fluid (pulmonary edema).
Source: PIADC



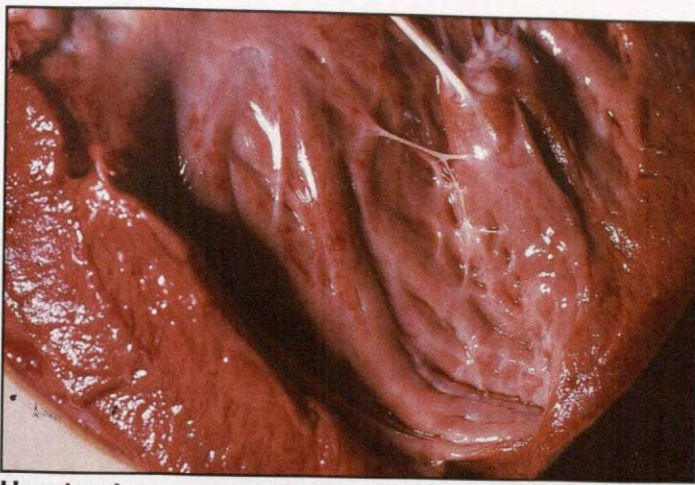

Heartwater

Goat, heart. There are many small hemorrhages on the endocardial surface.

Source: PIADC



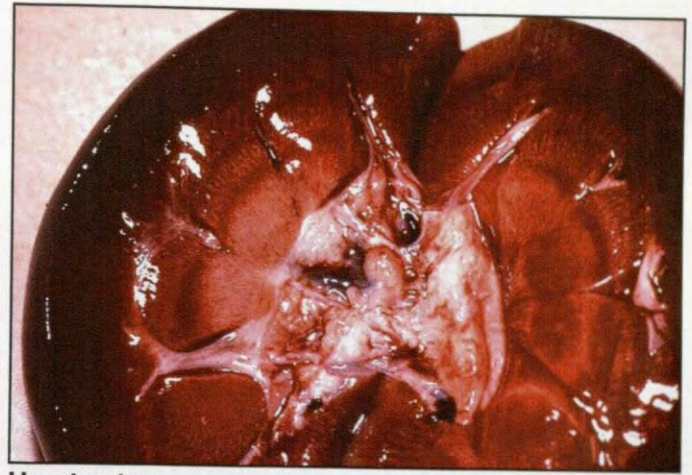

Heartwater

Sheep, kidney. Section reveals numerous fine linear radial hemorrhages; hemorrhages coalesce in the papillae.

Source: PIADC



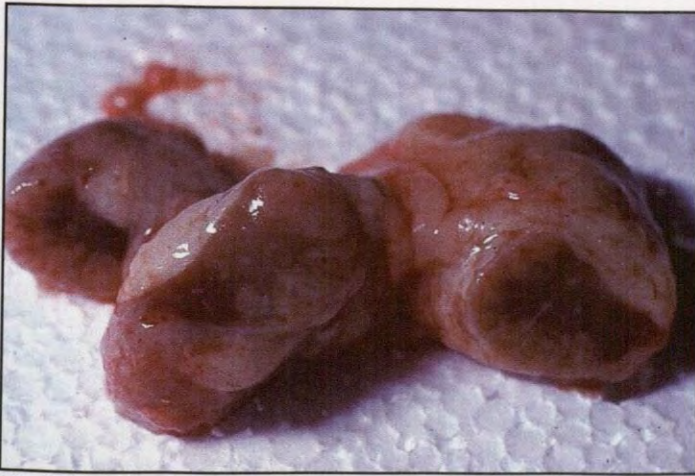

Heartwater

Goat, precapsular lymph node. There are multiple barely discernable petechiae in the cortex.

Source: PIADC



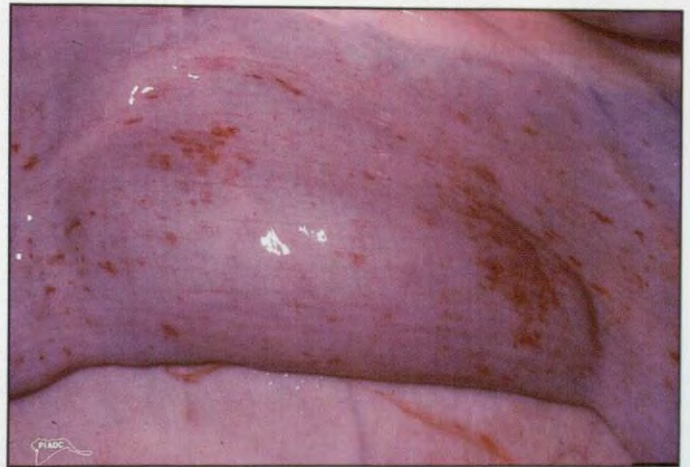

Heartwater

Goat, abomasum. There are multiple petechial and paintbrush serosal hemorrhages.

Source: PIADC



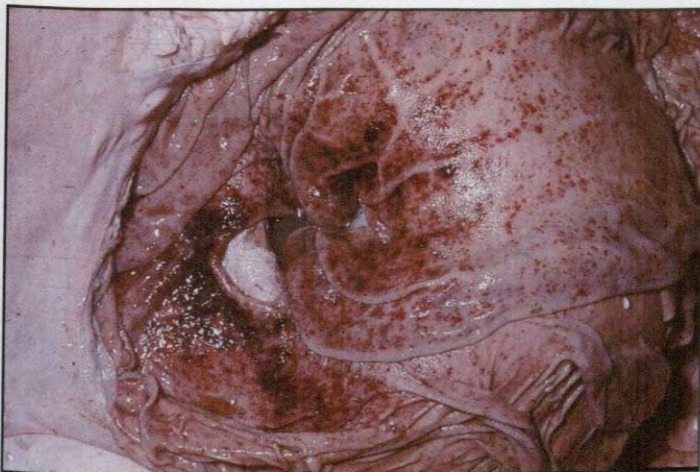

Heartwater

Small ruminant, abomasum. The mucosa contains disseminated petechial and coalescing ecchymotic hemorrhages.

Source: PIADC



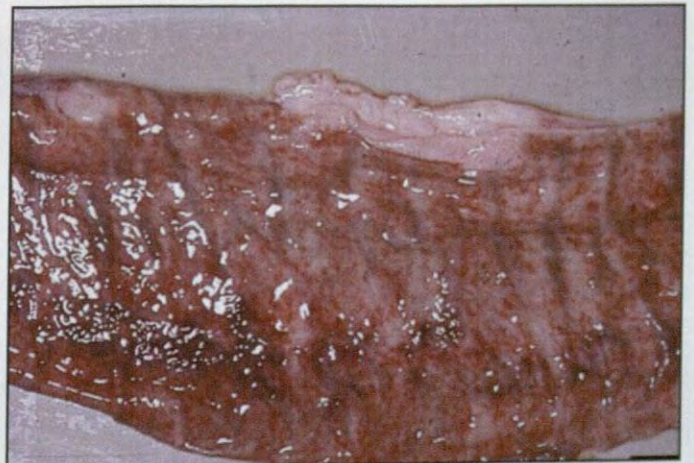

Heartwater

Small ruminant, small intestine. The mucosa contains numerous petechiae and ecchymoses.

Source: PIADC



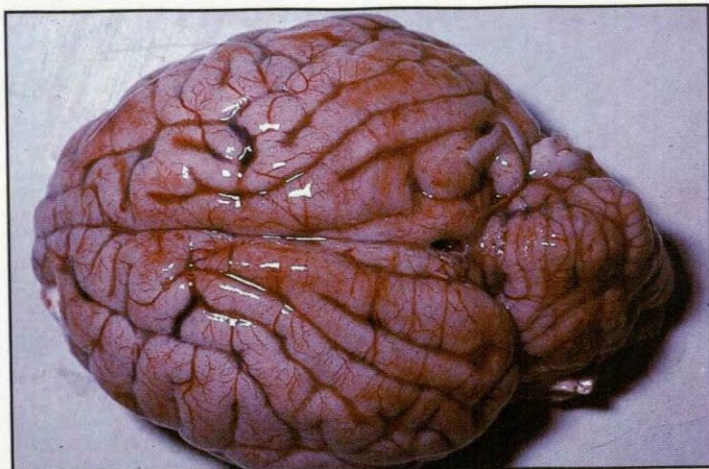

Heartwater

Sheep, brain. The leptomeninges are congested and contain many small hemorrhages. Gyri are flattened (cerebral edema).

Source: PIADC



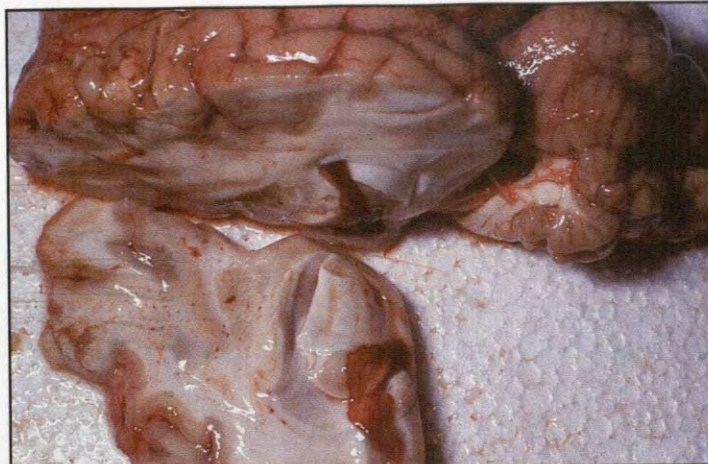

Heartwater

Goat, brain. The cerebrum contains multiple petechiae and a few ecchymoses. The swollen, hemorrhagic choroid plexus protrudes from the lateral ventricle.

Source: PIADC



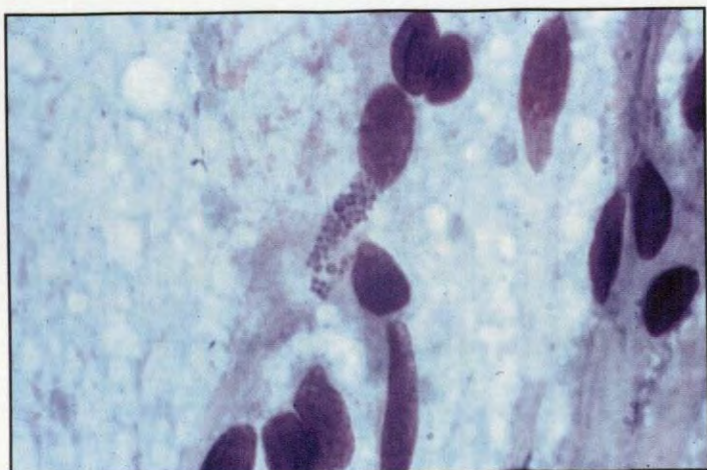

Heartwater

Goat, brain smear. An endothelial cell contains a morula (cluster) of *Ehrlichia ruminantium*.

Source: PIADC



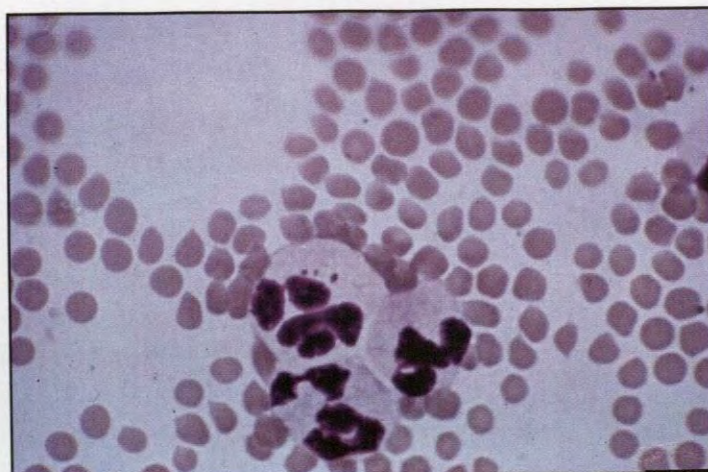

Heartwater

Goat, peripheral blood smear. A neutrophil contains a few *Ehrlichia ruminantium*.

Source: PIADC



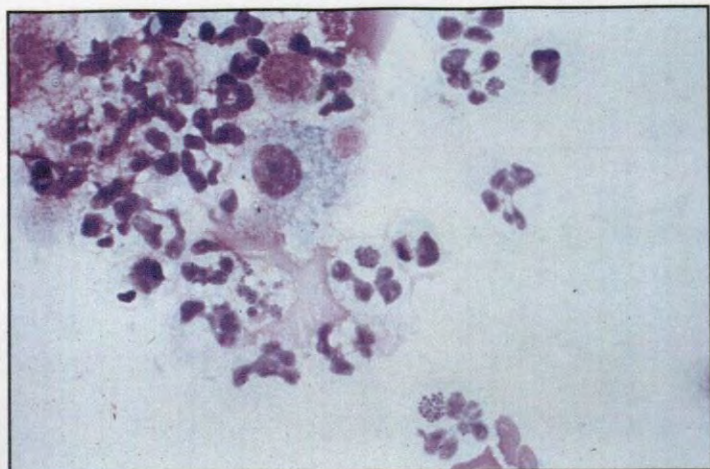

Heartwater

Goat, buffy coat smear. Several neutrophils contain *E. ruminantium* morulae.

Source: PIADC



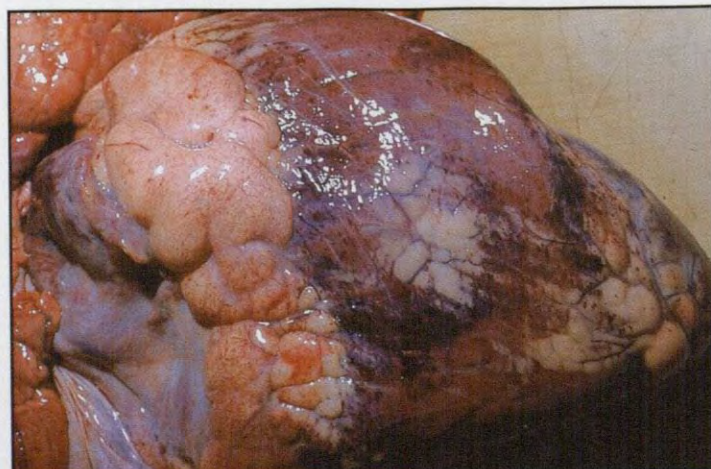

Hemorrhagic Septicemia

Bovine, heart. There are numerous often coalescing petechiae on the epicardium.

Source: PIADC



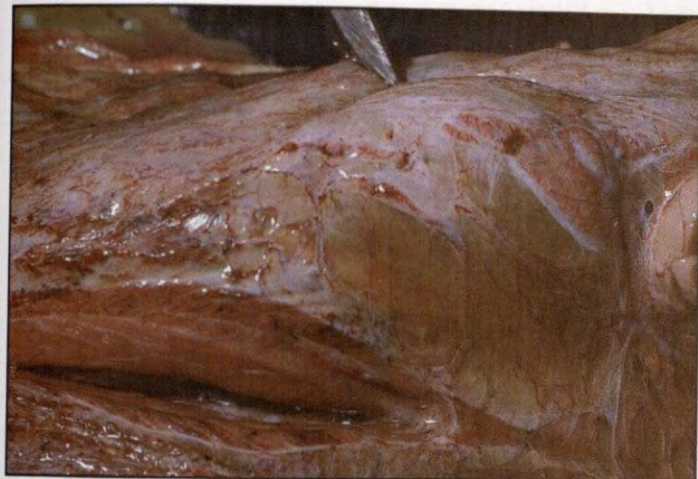

Hemorrhagic Septicemia

Bovine, submandibular region. There is severe subcutaneous/fascial edema and multifocal hemorrhage. The parotid gland exhibits interlobular edema.
Source: PIADC



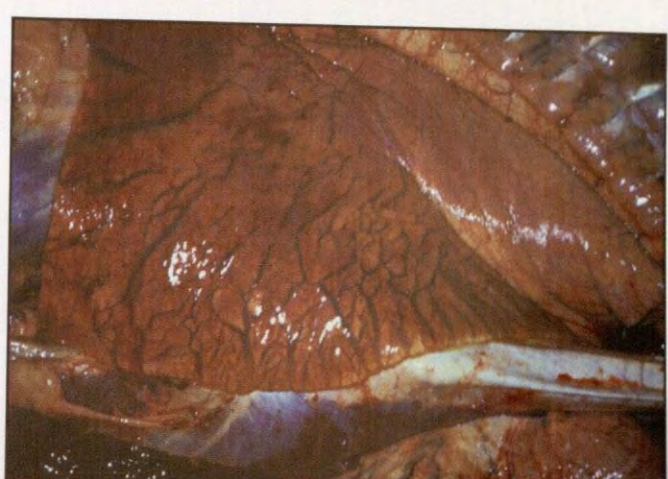

Hendra

Horse, lung. There is severe interlobular edema.
Source: Dr. M. Williamson, CSIRO, Australia



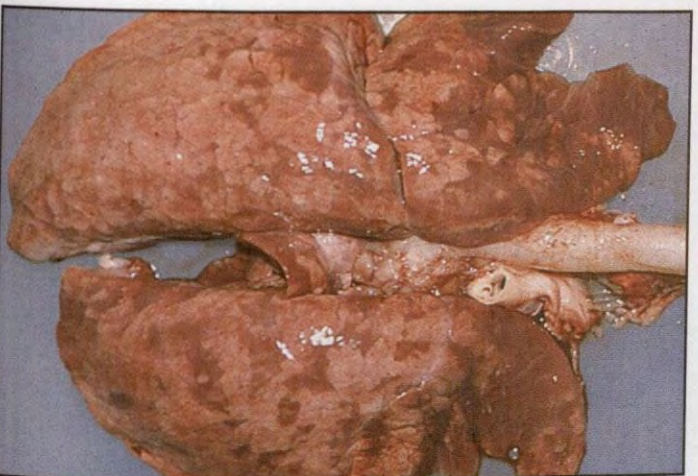

Influenza

Pig, lungs. There is diffuse tan consolidation of cranial lobes, and multifocal lobular consolidation of the caudal lobes.
Source: Dr. B. Janke, ISU CVM, VDL



Japanese Encephalitis

Pig, fetuses. The litter consists of five large (full-term) stillborn fetuses and two small mummified fetuses.
Source: Dr. K. Kawashima, Central Livestock Hygiene Service Center Saitama pref., Japan



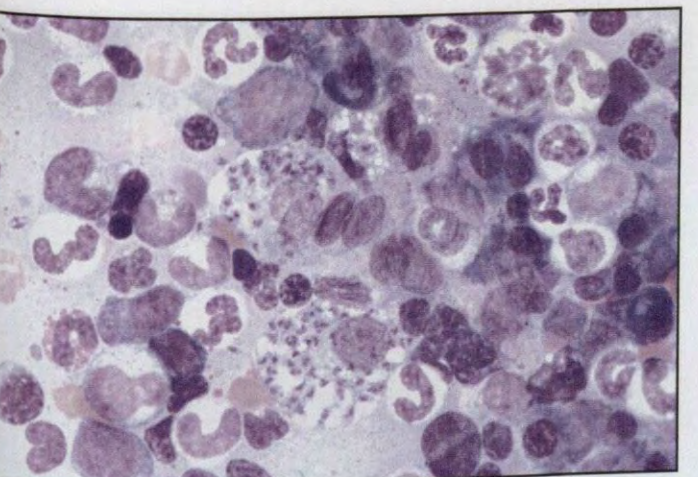

Leishmaniasis

Dog, bone marrow. The bone marrow contains hematopoietic precursors and macrophages with numerous intracytoplasmic *Leishmania* sp.
Source: Dr. C. Andreasen, ISU CVM, VPTH



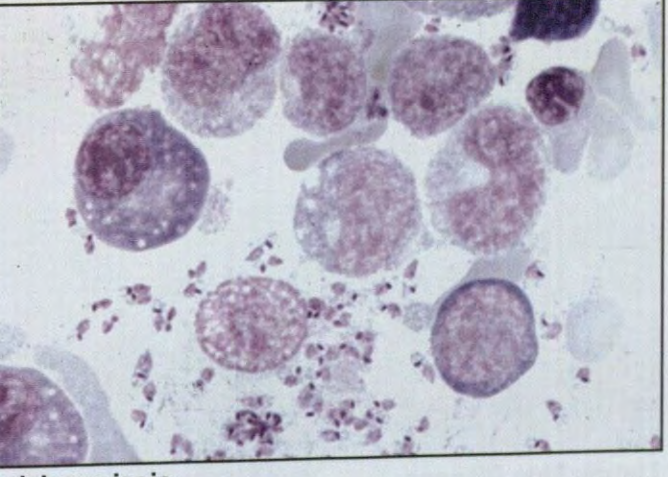

Leishmaniasis

Dog, bone marrow. Higher magnification of bone marrow demonstrating intracellular and extracellular *Leishmania* sp.
Source: Dr. C. Andreasen, ISU CVM, VPTH



Louping Ill

Sheep. Sheep with neurologic deficits that is unable to stand.
Source: AFIP



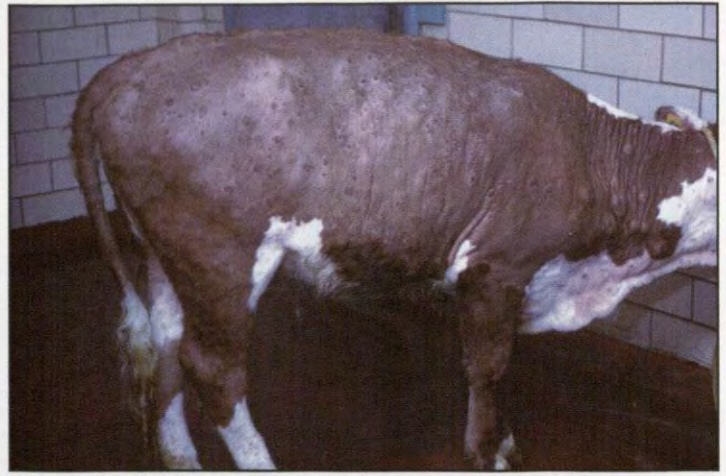

Lumpy Skin Disease

Bovine, skin. There are disseminated cutaneous papules with necrotic centers (sitfasts).
Source: Noah's Arkive, PIADC



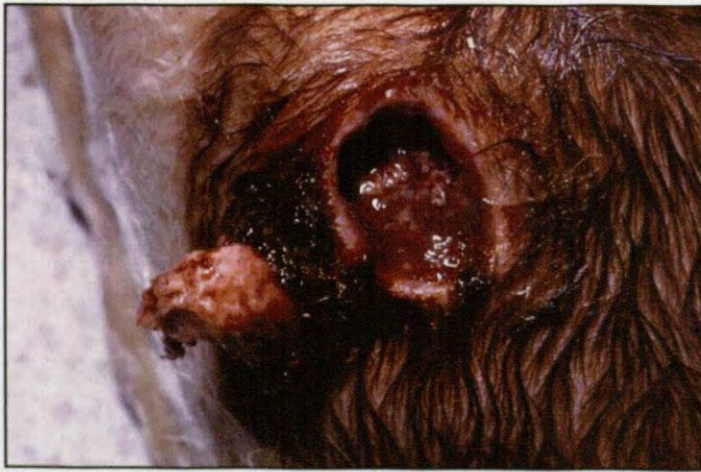

Lumpy Skin Disease

Bovine, skin. There is hemorrhagic exudate subjacent to the necrotic center (sitfast) of a papule.
Source: Noah's Arkive, PIADC



Lumpy Skin Disease

Bovine, skin. Multiple subcutaneous nodules elevate the skin.
Source: PIADC



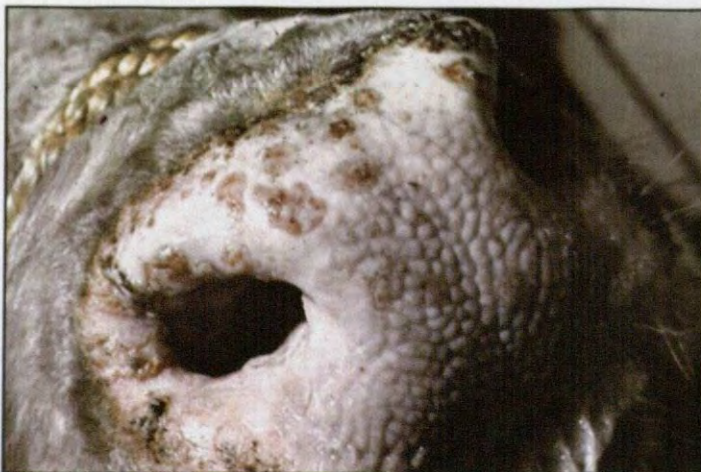

Lumpy Skin Disease

Bovine, muzzle. There are multiple sharply-demarcated slightly raised papules, often with eroded surfaces, that extend into the nares.
Source: Noah's Arkive, PIADC



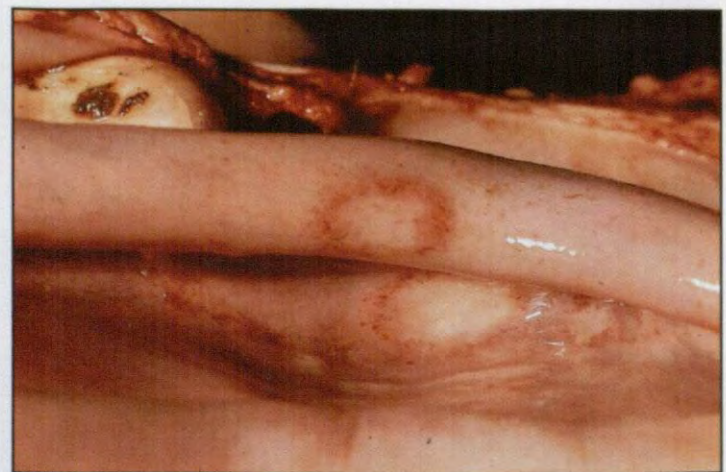

Lumpy Skin Disease

Bovine, nasal turbinate. Early pox lesions are slightly pale round foci rimmed by petechiae.
Source: PIADC



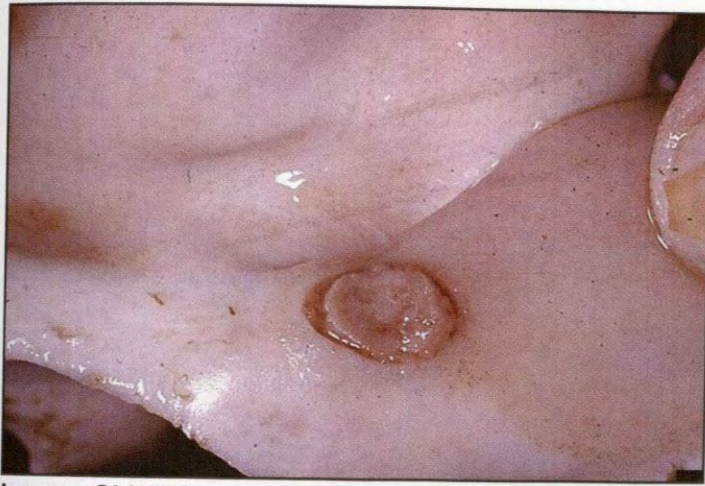

Lumpy Skin Disease

Bovine, nasal turbinate. The centers of well-developed pox are necrotic.

Source: PIADC



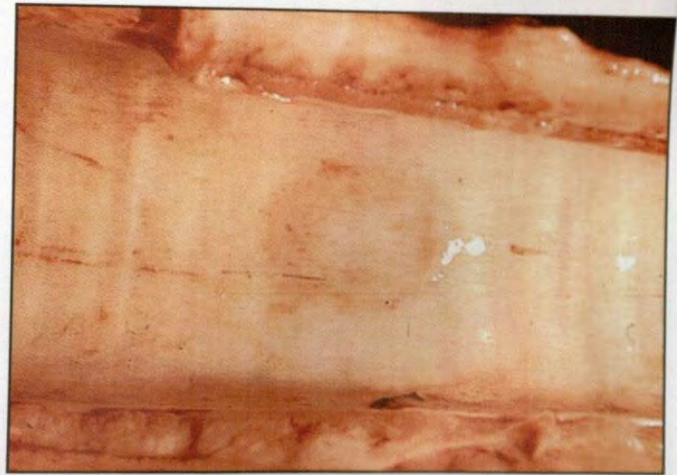

Lumpy Skin Disease

Bovine, trachea. The mucosa contains a poorly demarcated round focus rimmed by mild hemorrhage (early pox lesion).

Source: PIADC



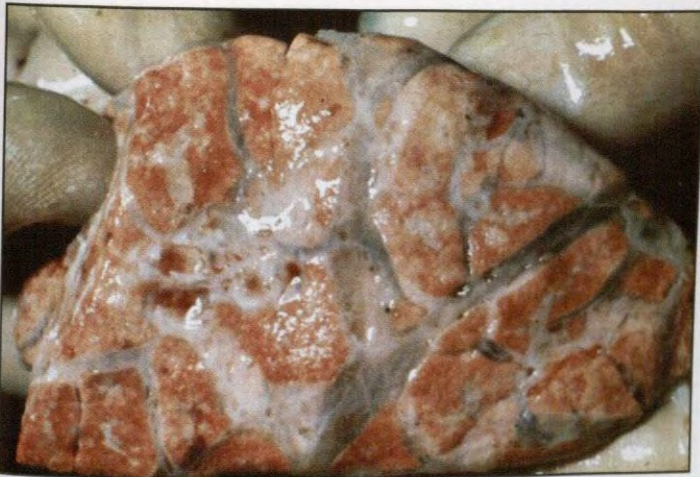

Lumpy Skin Disease

Bovine, lung. There is marked generalized interlobular edema, and there is a small cluster of red nodules on the left side of the specimen.

Source: Noah's Arkive, PIADC



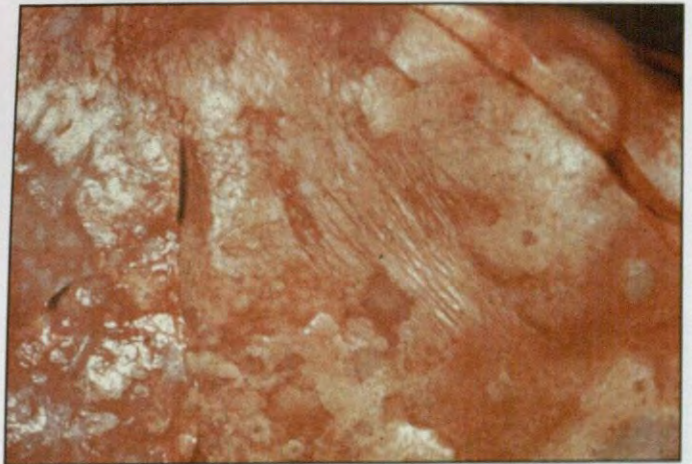

Maedi-Visna

Sheep, lung. Lung fails to deflate and contains coalescing multifocal gray-white nodules/plaques (proliferative lymphocytes and pneumocytes) with adjacent atelectatic depressed parenchyma (red-pink).

Source: AFIP



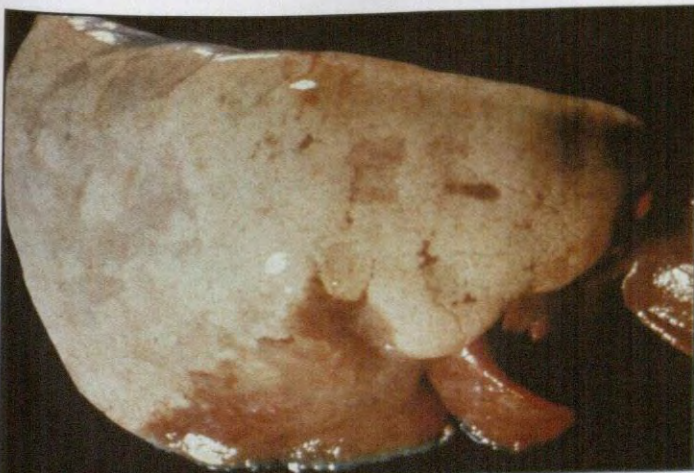

Maedi-Visna

Sheep, lung. Lung fails to deflate with pale gray coalescing proliferative areas and cranioventral atelectasis (reddish area).

Source: AFIP



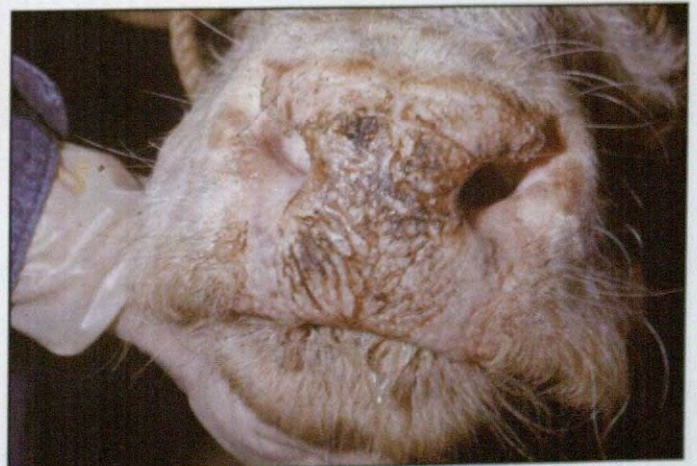

Malignant Catarrhal Fever

Bovine, muzzle. Multiple shallow erosions are filled with dried nasal exudate.

Source: PIADC



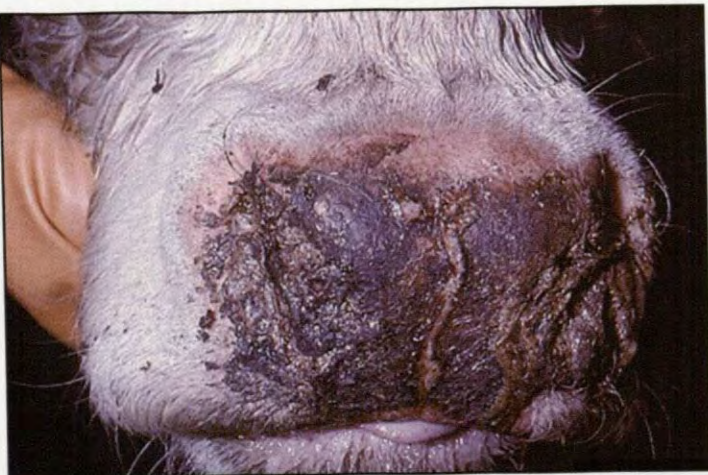

Malignant Catarrhal Fever

Bovine. There is diffuse superficial necrosis of the muzzle.
Source: PIADC



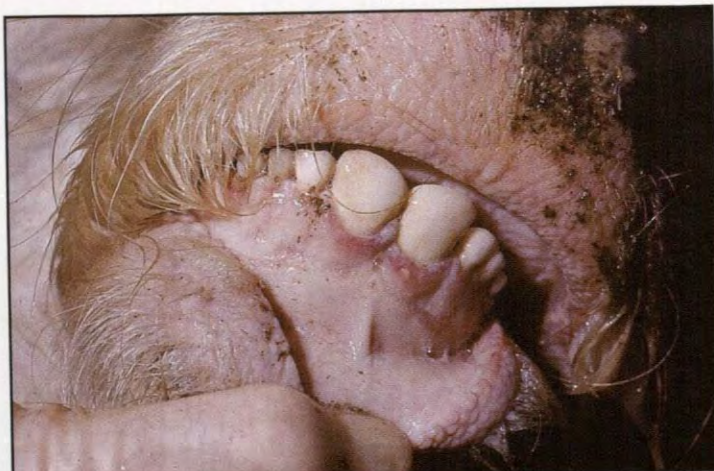

Malignant Catarrhal Fever

Bovine, oral mucosa. There is gingival hyperemia and focal erosion.
Source: PIADC



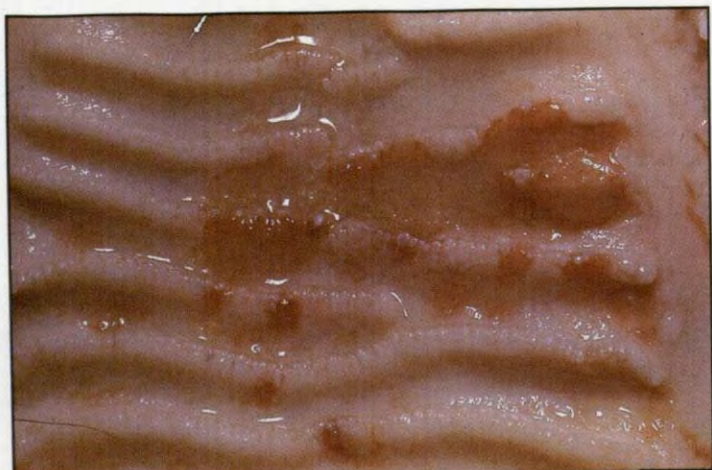

Malignant Catarrhal Fever

Bovine, hard palate. There are multiple coalescing mucosal erosions.
Source: PIADC



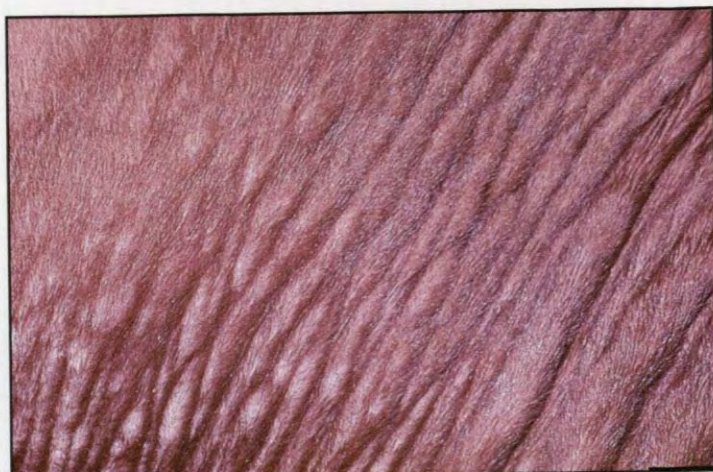

Malignant Catarrhal Fever

Bovine, skin. There are numerous raised plaques (multifocal dermatitis).
Source: PIADC



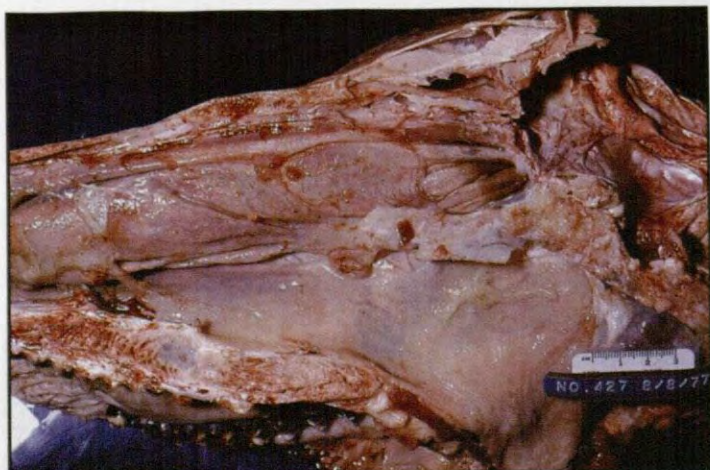

Malignant Catarrhal Fever

Bovine, head, sagittal section. Mucoid exudate multifocally covers the nasal and pharyngeal mucosa.
Source: PIADC



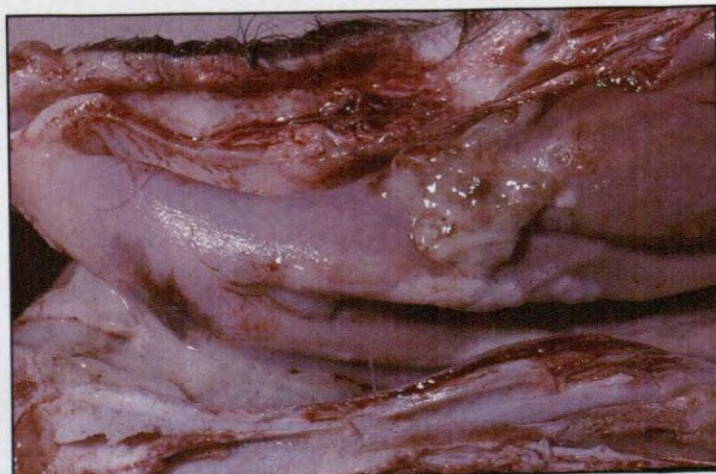

Malignant Catarrhal Fever

Bovine, nasal turbinate. There is a small amount of mucoid exudate.
Source: PIADC



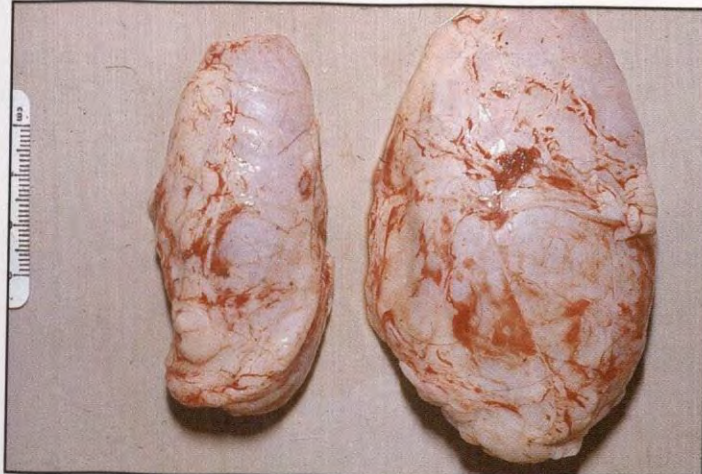

Malignant Catarrhal Fever

Bovine, prescapular lymph nodes: Moderately (left) to markedly enlarged (right) due to MCF.

Source: PIADC



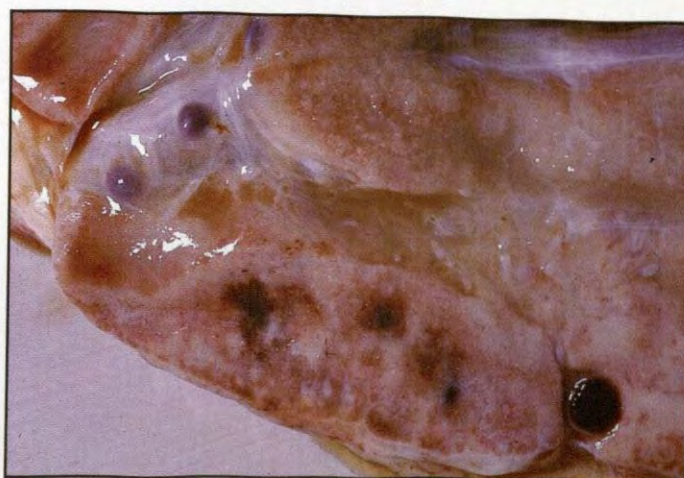

Malignant Catarrhal Fever

Bovine, prescapular lymph node. There are foci of hemorrhage (and necrosis) in the cortex, and the medulla is edematous.

Source: PIADC



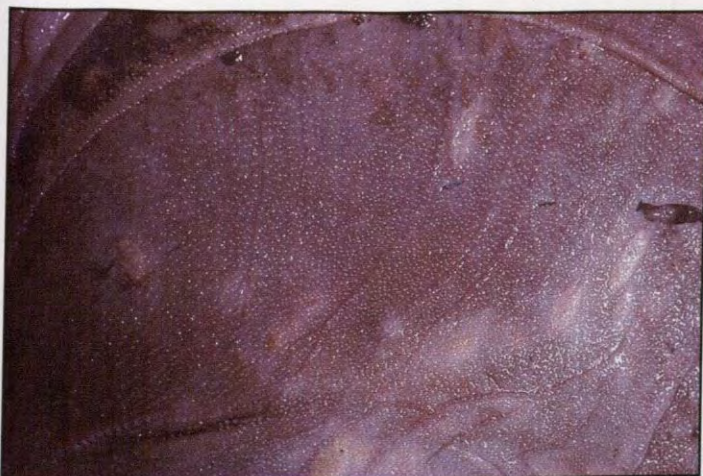

Malignant Catarrhal Fever

Bovine, omasum. Omasal leaves contain multiple pale foci of necrosis; on the right there are several ulcers.

Source: PIADC



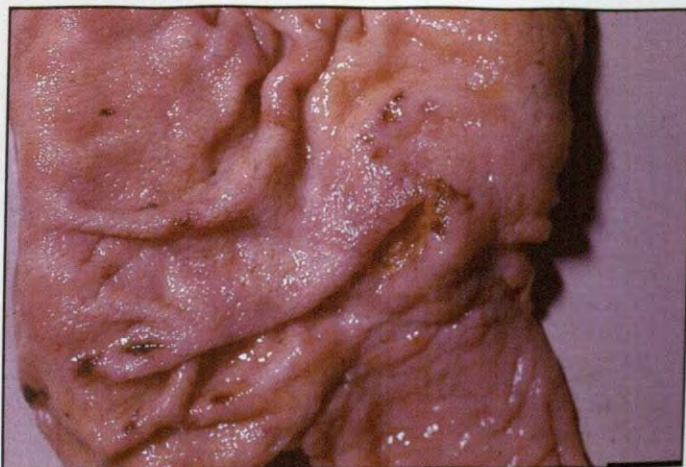

Malignant Catarrhal Fever

Bovine, cecum and ileum. There are scattered small foci of mucosal hemorrhage and erosion.

Source: PIADC



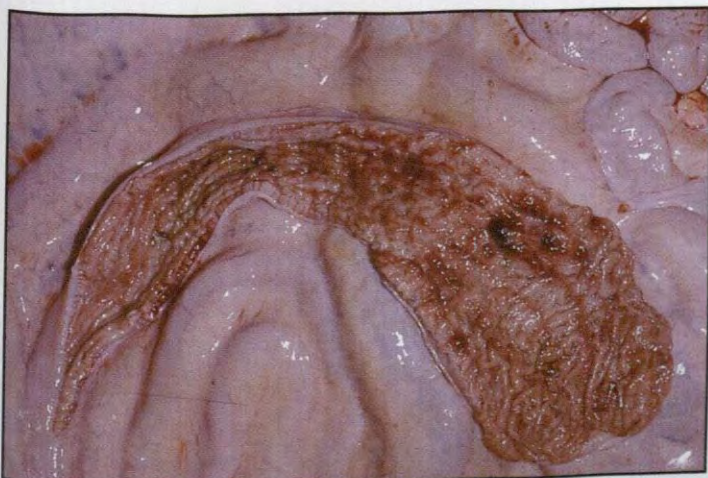

Malignant Catarrhal Fever

Bovine, spiral colon. There are multiple mucosal hemorrhages.

Source: PIADC



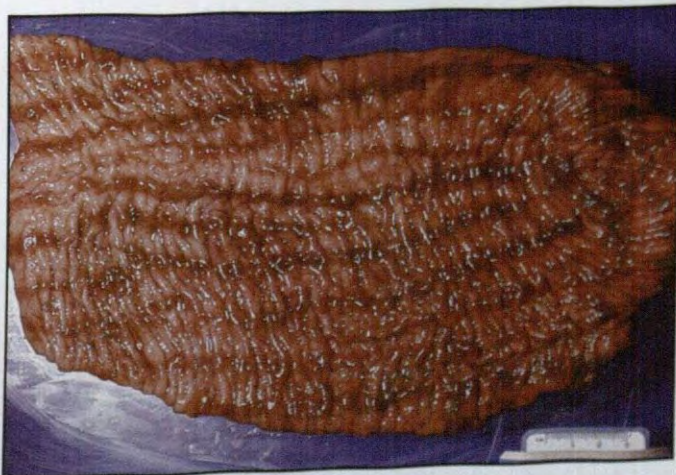

Malignant Catarrhal Fever

Bovine, colon. There is severe longitudinal linear congestion of the mucosa.

Source: PIADC



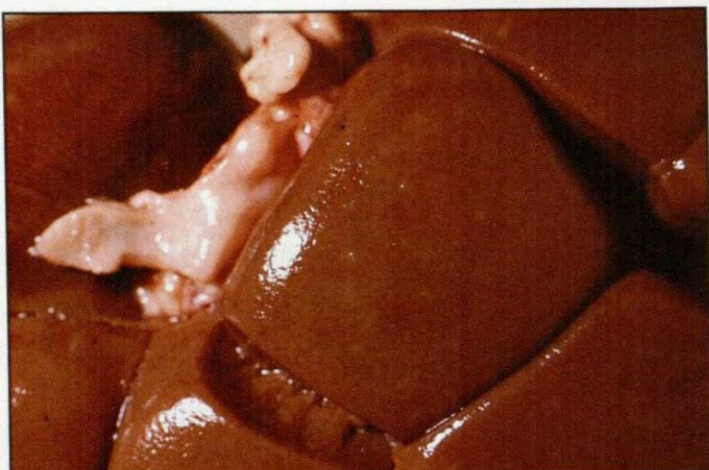

Malignant Catarrhal Fever

Bovine, kidney. Multiple pale foci in the cortex are foci of interstitial nephritis.

Source: PIADC



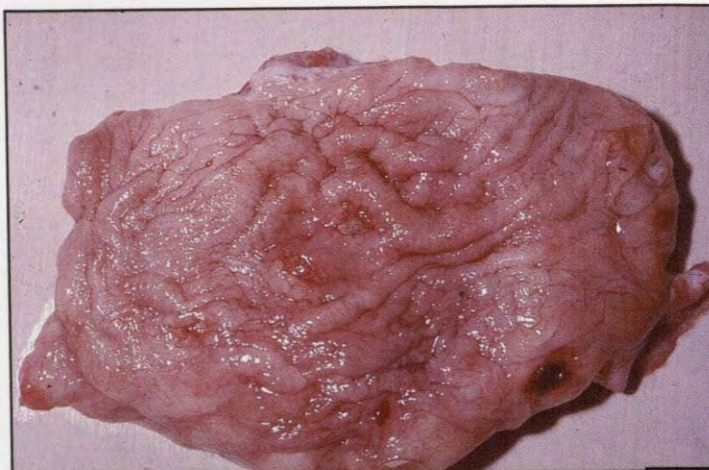

Malignant Catarrhal Fever

Bovine, urinary bladder. The mucosal surface contains several small erosions and one large hemorrhagic ulcer.

Source: PIADC



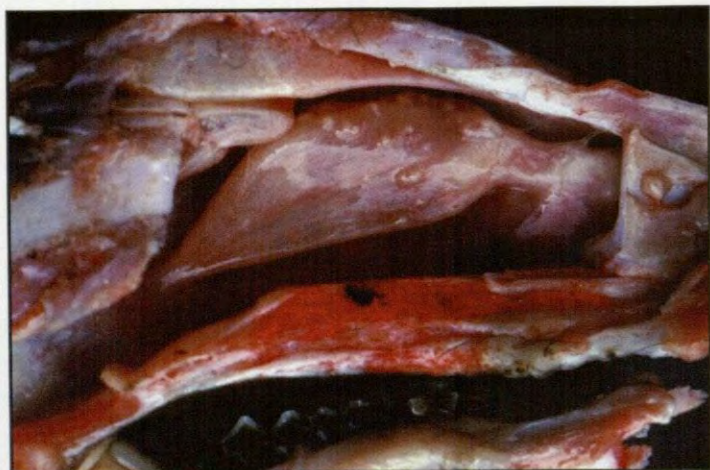

Melioidosis

Goat, nasal turbinates. There are multiple raised pale nodules (abscesses) on the nasal mucosa.

Source: Dr. K. Kawashima, National Institute of Animal Health, Japan



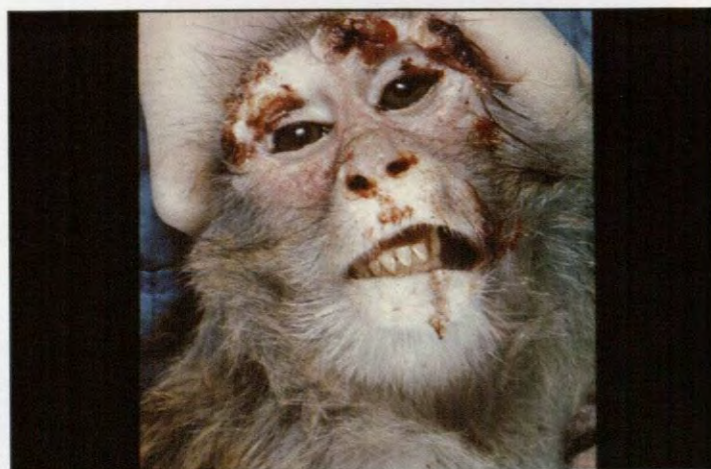

Monkeypox

Rhesus macaque, monkeypox. There are multiple hemorrhagic papules on the forehead and eyelids.

Source: AFIP



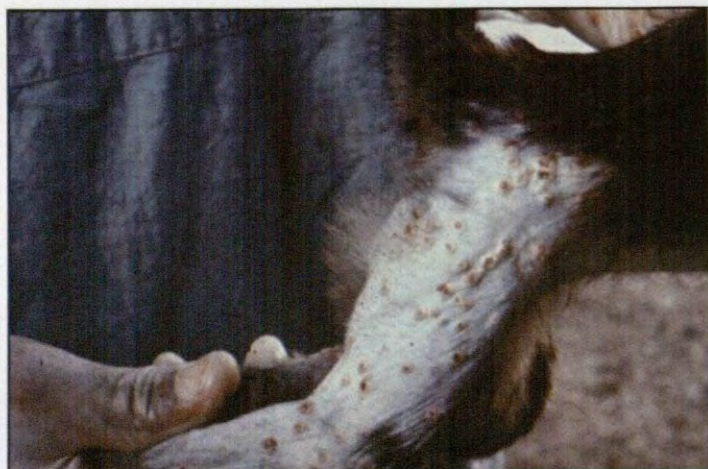

Monkeypox

Primate, hindlimb, monkeypox. There are numerous discrete papules with red, depressed centers.

Source: AFIP



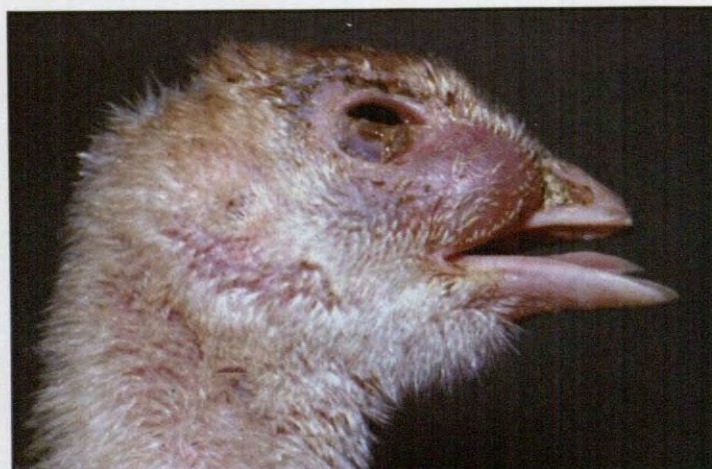

Mycoplasmosis, Avian

Turkey, head. Purulent sinusitis.

Source: Dr. N. Cheville, ISU CVM.



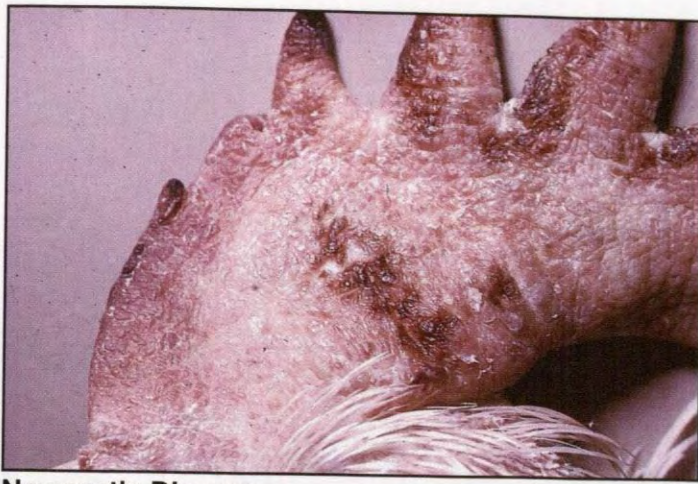

Newcastle Disease

Chicken, comb. The comb is markedly edematous and contains multiple foci of hemorrhage.

Source: PIADC



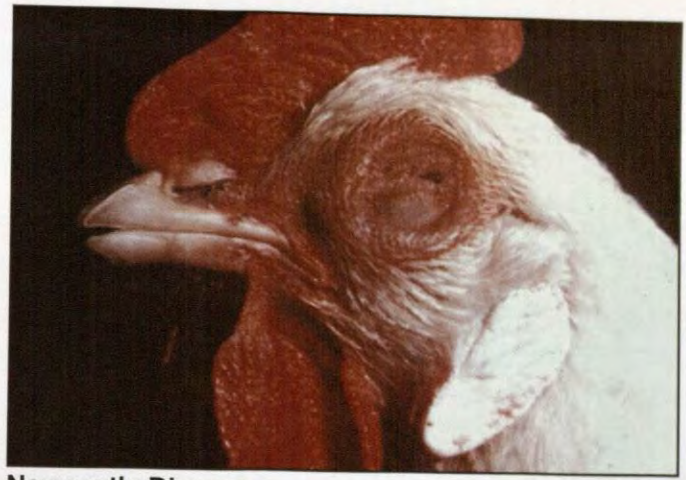

Newcastle Disease

Chicken. There is a marked hemorrhage of the comb, wattle, and adjacent skin.

Source: AFIP



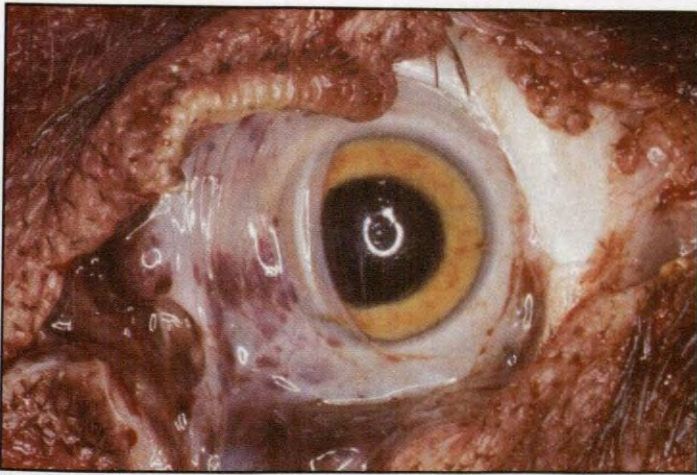

Newcastle Disease

Chicken, eye. Conjunctival hemorrhage is most severe in the nictitans.

Source: CAHFSLS



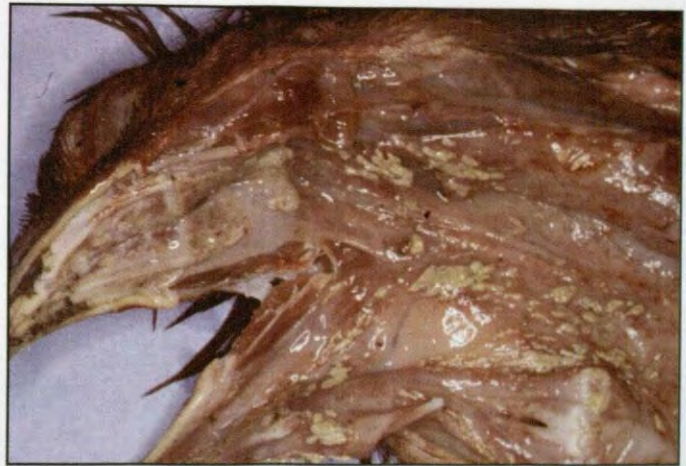

Newcastle Disease

Chicken, oral cavity. Numerous clumps of fibrinonecrotic exudate adhere to foci of necrosis in the oral, pharyngeal, and esophageal mucosa.

Source: CAHFSLS



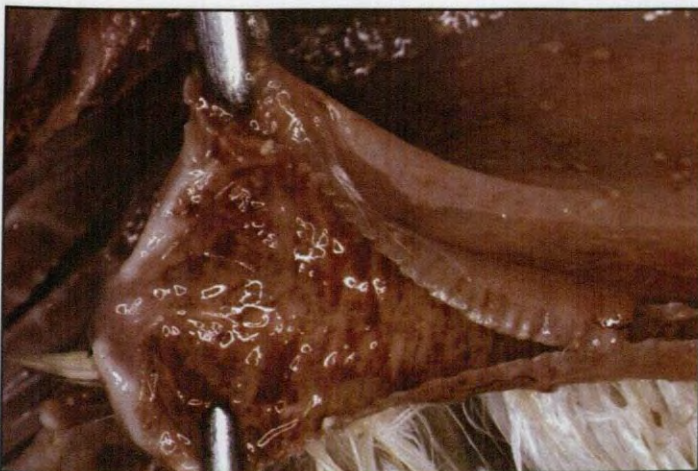

Newcastle Disease

Chicken, trachea. Tracheal and laryngeal mucosa contain many foci of hemorrhage and small clumps of fibrinonecrotic exudate.

Source: CAHFSLS



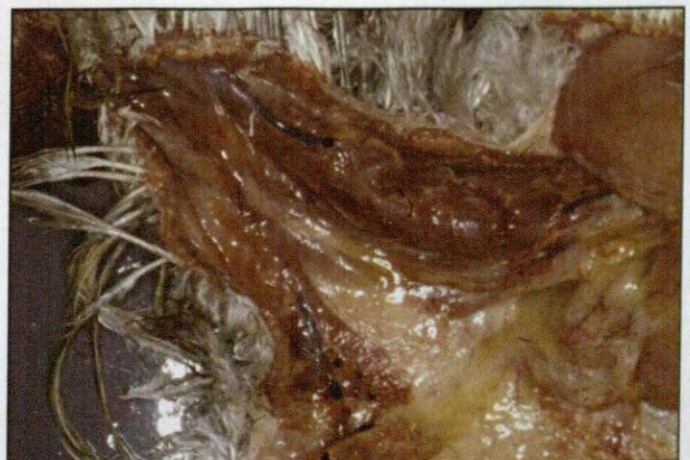

Newcastle Disease

Chicken, subcutis. There is marked subcutaneous edema in the neck, extending to the thoracic inlet.

Source: CAHFSLS



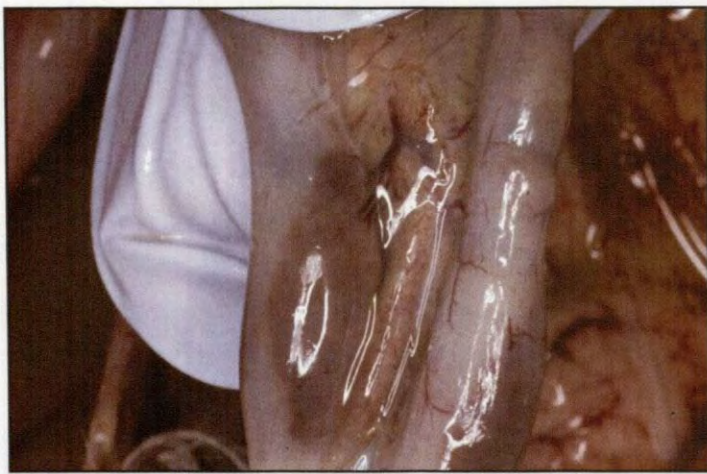

Newcastle Disease

Chicken, ceca. Hyperemic, necrotic cecal tonsils are visible from the serosal surface.

Source: CAHFSLS



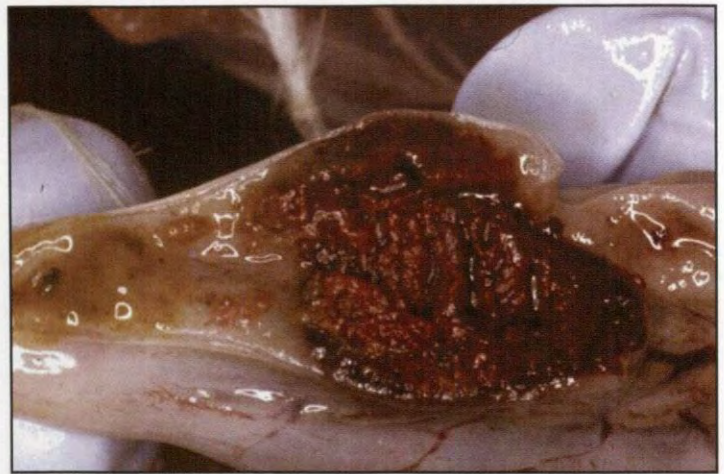

Newcastle Disease

Chicken, ceca. The cecal tonsil is red-brown, thickened, and friable (necrotic).

Source: CAHFSLS



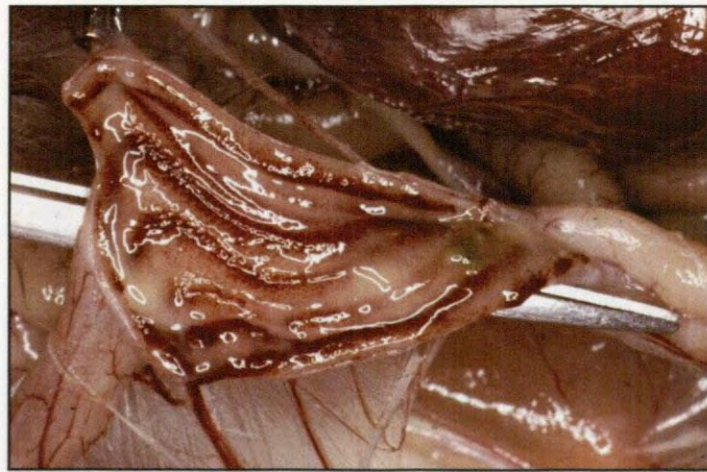

Newcastle Disease

Chicken, rectum. There are multiple linear mucosal hemorrhages.

Source: CAHFSLS



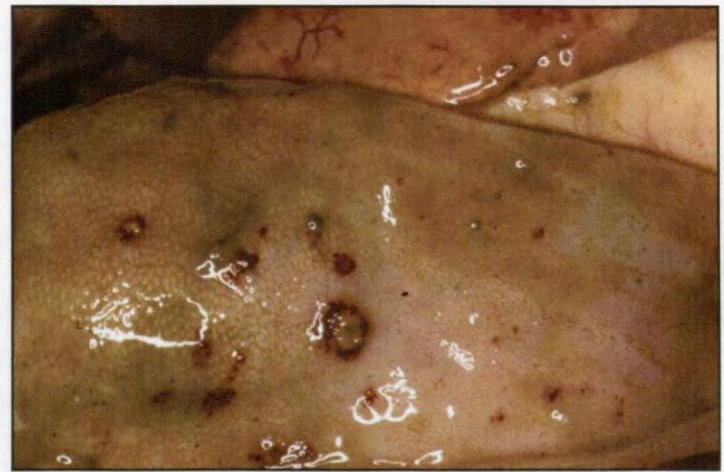

Newcastle Disease

Chicken, colon. The mucosa contains multiple sharply demarcated foci of hemorrhage and necrosis.

Source: CAHFSLS



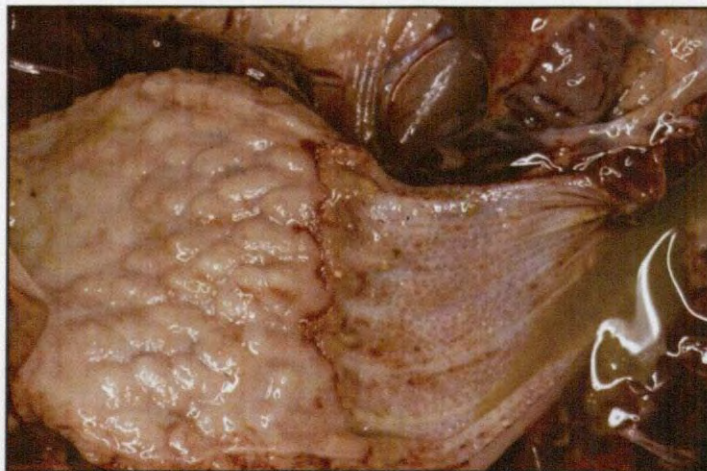

Newcastle Disease

Chicken, proventriculus. The proximal mucosa is eroded and covered by a fibrinonecrotic (diphtheritic) membrane.

Source: CAHFSLS



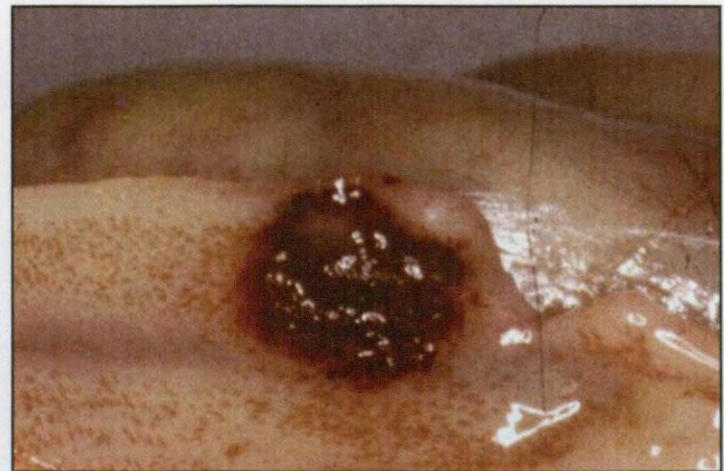

Newcastle Disease

Chicken, cecal tonsil necrosis.

Source: CAHFSLS



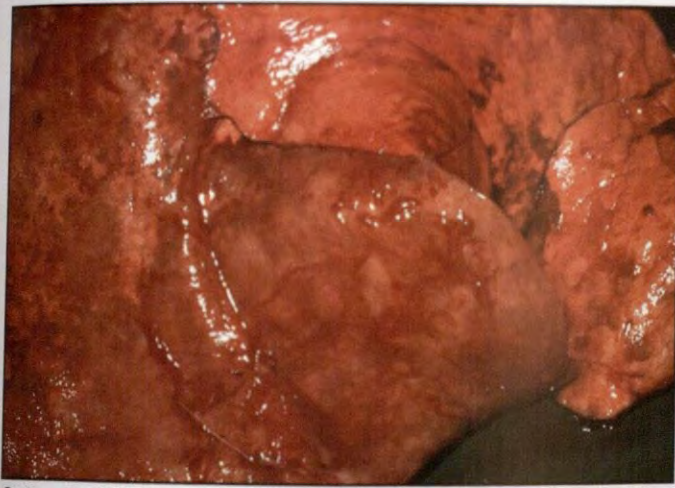

Ovine Pulmonary Adenocarcinoma (Adenomatosis)

Sheep, lung. The lungs fail to deflate and are mottled with coalescing to diffuse proliferative areas (pale pink) with red areas of atelectasis.

Source: Dr. C. Clarke, University of Edinburgh, Noah's Arkive.



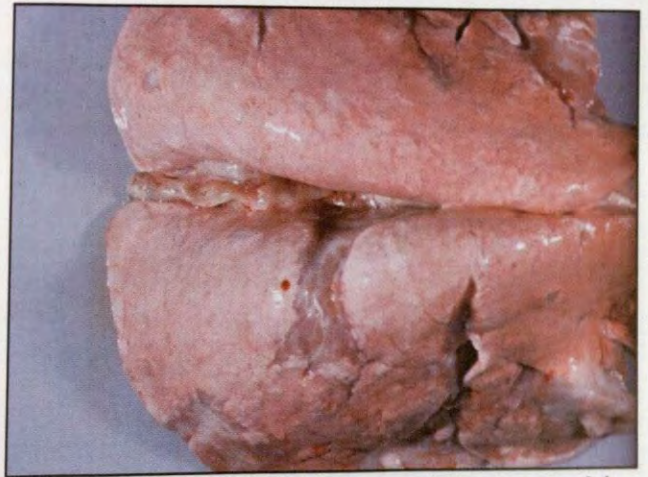

Ovine Pulmonary Adenocarcinoma (Adenomatosis)

Sheep, lung. The lungs fail to deflate and the ventral edges of the lungs contain multiple white proliferative and fibrotic coalescing nodules.

Source: Dr. C. von Tscharner, Institute of Animal Pathology, Vetsuisse Faculty, University of Bern, Switzerland, Noah's Arkive



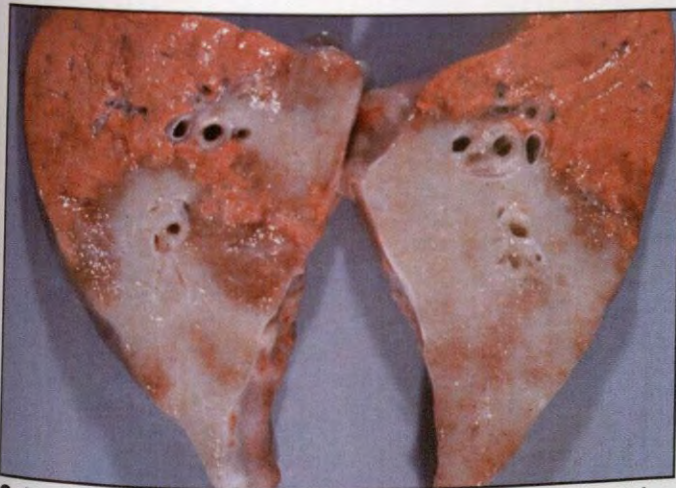

Ovine Pulmonary Adenocarcinoma (Adenomatosis)

Sheep, lung. The cut surface of the lung has large, firm, gray coalescing proliferative and fibrotic masses that are sharply demarcated.

Source: Dr. C. von Tscharner, Institute of Animal Pathology, Vetsuisse Faculty, University of Bern, Switzerland, Noah's Arkive



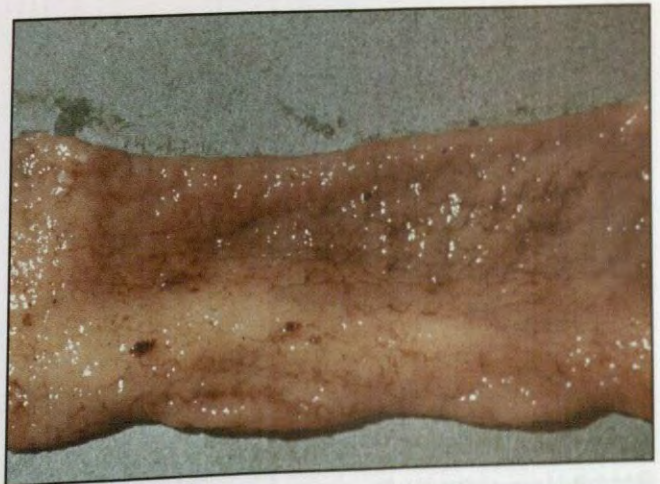

Paratuberculosis

Sheep, intestine. The mucosal surface of the intestine contains a roughened cobblestone appearance due to granulomatous infiltrates.

Source: AFIP



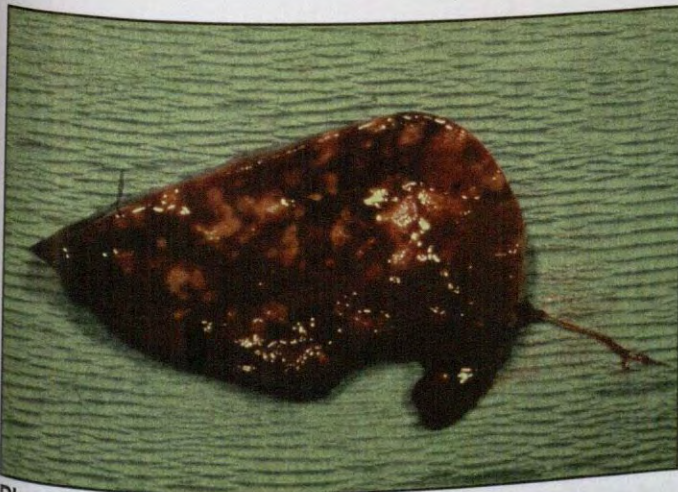

Plague

Primate, liver. The liver has multifocal to coalescing white lesions due to *Yersinia pestis*.

Source: AFIP



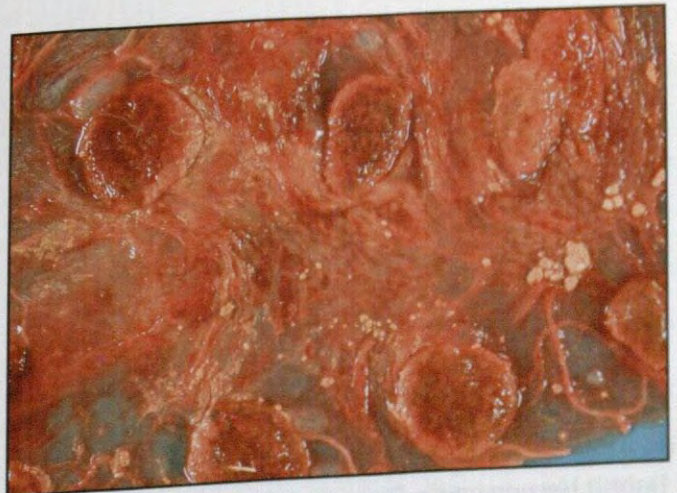

Q Fever

Goat, placenta. The intercotyledonary placenta is thickened, opaque, and multifocally covered by tan exudate. Margins of several cotyledons are tan (necrosis), and centers are mottled red-brown (congestion and exudation).

Source: Dr. J. Arzt, PIADC



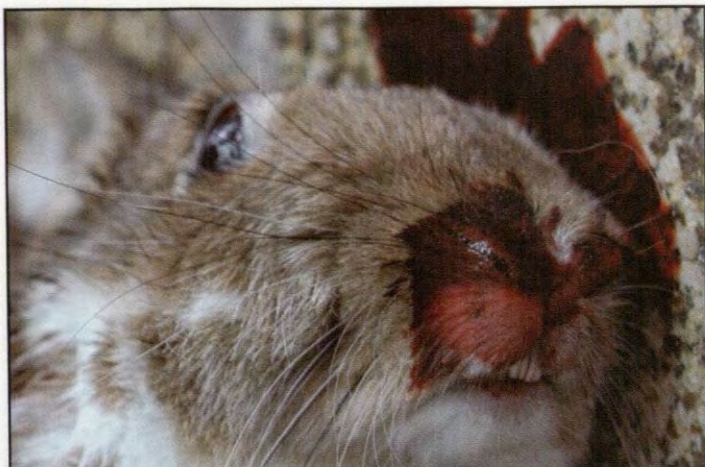

Rabbit Hemorrhagic Disease

Rabbit. Severe epistaxis.

Source: Dr. J.P. Teifke, Federal Research Institute for Animal Health Riems, Germany



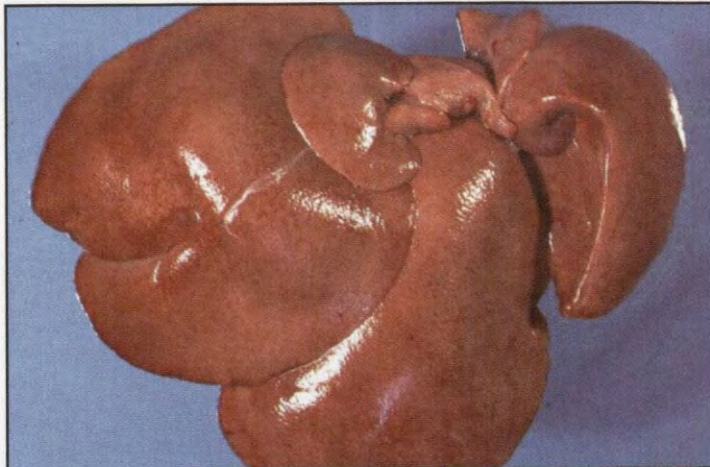

Rabbit Hemorrhagic Disease

Rabbit, liver. All liver lobes are swollen, pale and have a reticular pattern.

Source: Dr. J.P. Teifke, Federal Research Institute for Animal Health Riems, Germany



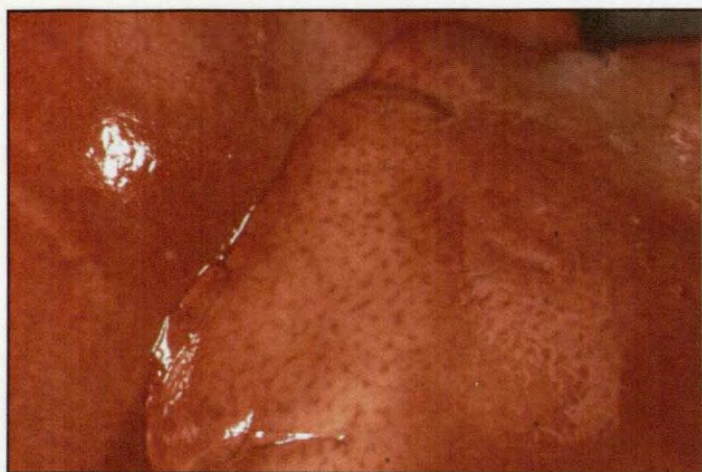

Rabbit Hemorrhagic Disease

Rabbit, liver. There is a large area of pallor (necrosis) with a prominent reticular pattern.

Source: Dr. J.P. Teifke, Federal Research Institute for Animal Health Riems, Germany



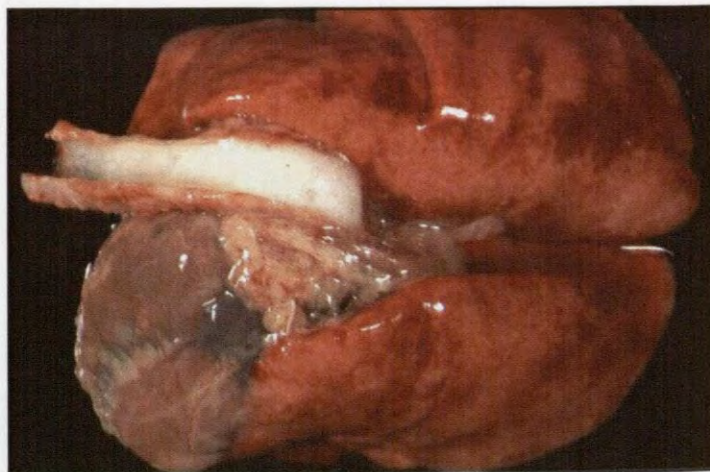

Rabbit Hemorrhagic Disease

Rabbit, lungs. The trachea is filled with foam, and the lungs are mottled and noncollapsed (severe pulmonary edema).

Source: Dr. J.P. Teifke, Federal Research Institute for Animal Health Riems, Germany



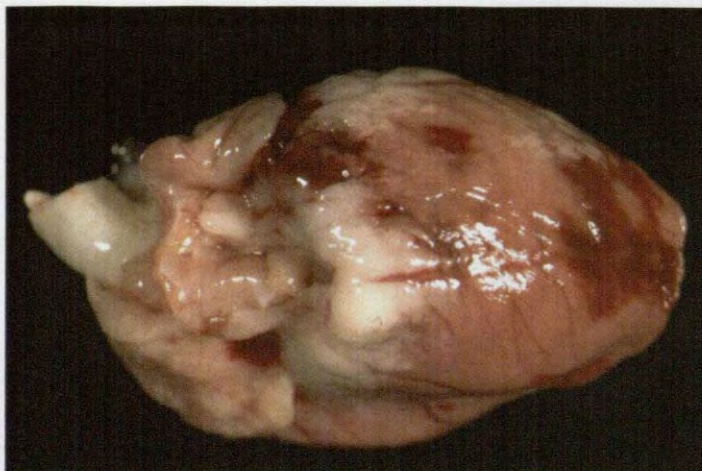

Rabbit Hemorrhagic Disease

Rabbit, heart. There are multiple epicardial hemorrhages.

Source: Dr. J.P. Teifke, Federal Research Institute for Animal Health Riems, Germany



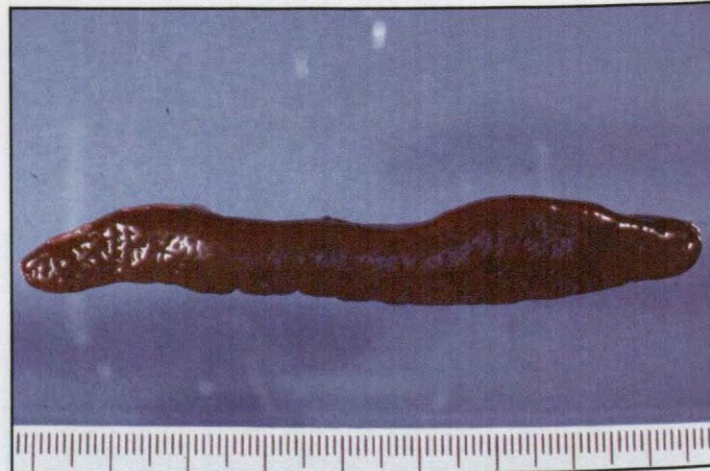

Rabbit Hemorrhagic Disease

Rabbit, spleen. The spleen is markedly enlarged and congested.

Source: Dr. J.P. Teifke, Federal Research Institute for Animal Health Riems, Germany



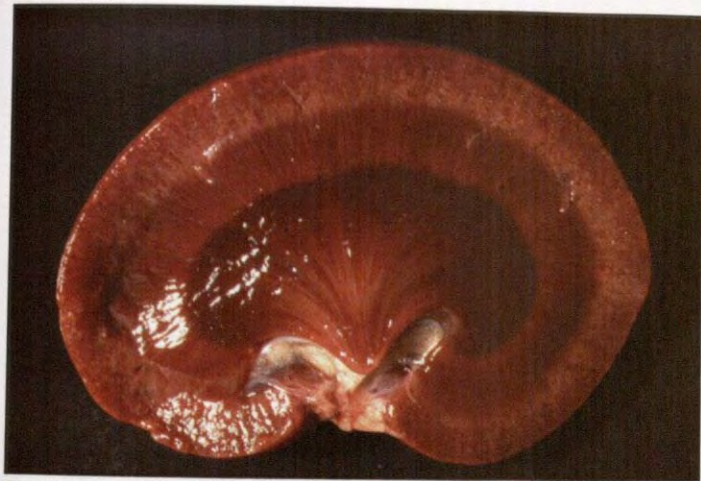

Rabbit Hemorrhagic Disease

Rabbit, kidney. There are petechiae throughout the cortex, and the medulla is severely congested.

Source: Dr. J.P. Teifke, Federal Research Institute for Animal Health Riems, Germany



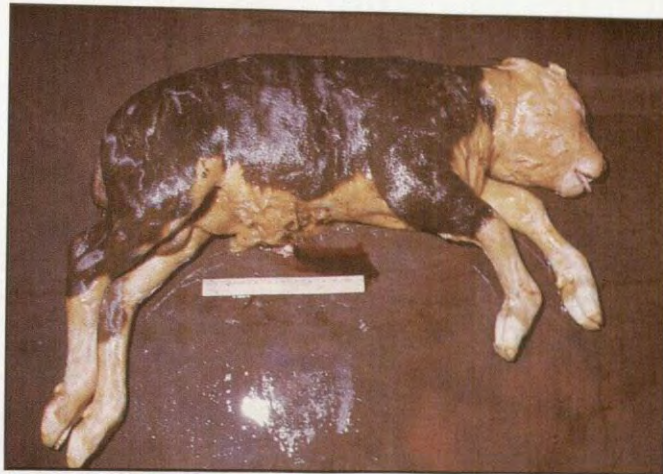

Rift Valley Fever

Bovine, fetus. The skin of this emphysematous fetus is stained with meconium.

Source: PIADC



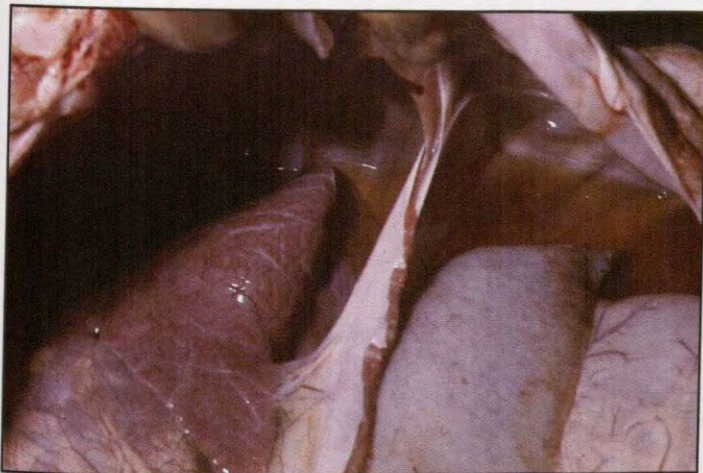

Rift Valley Fever

Sheep, fetus. Both the pleural and peritoneal cavities contain excessive clear, straw-colored fluid.

Source: PIADC



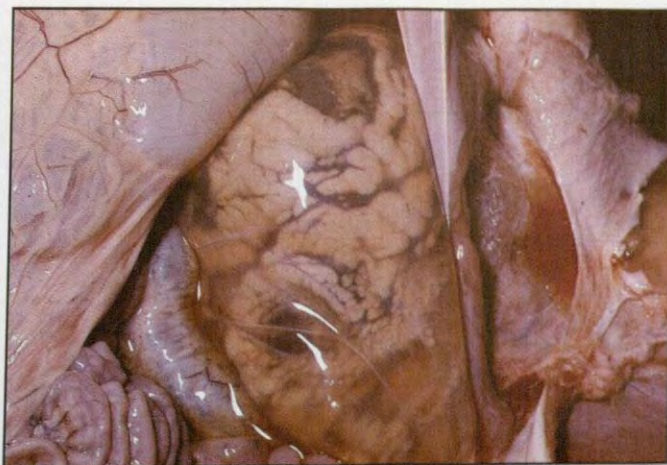

Rift Valley Fever

Sheep, fetus, kidney. There is severe perirenal edema.

Source: PIADC



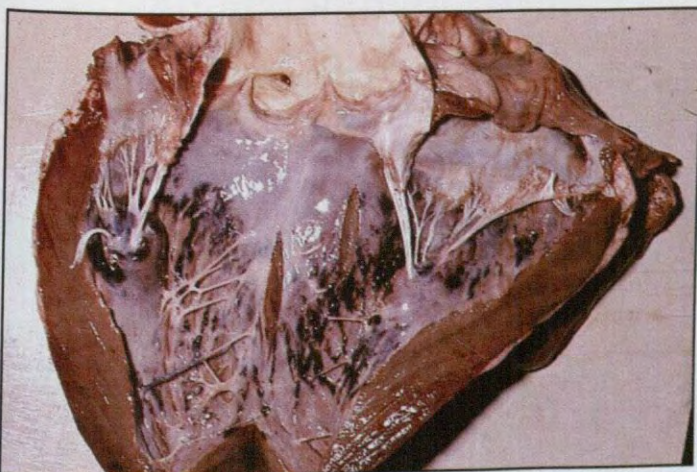

Rift Valley Fever

Sheep, heart. The ventricular endocardium contains many hemorrhages.

Source: PIADC



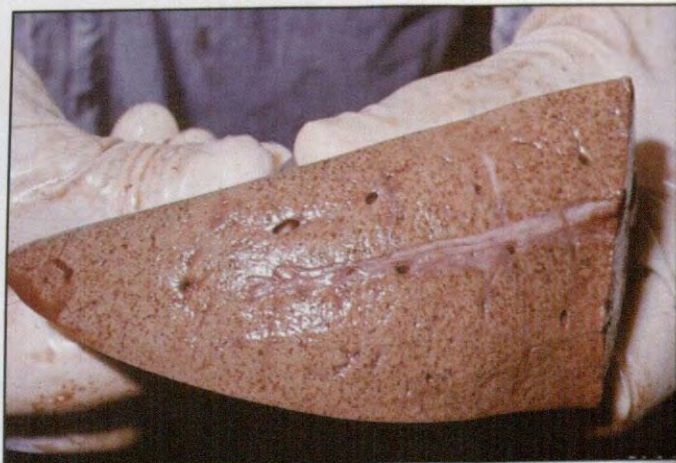

Rift Valley Fever

Sheep, liver. The cut surface of this swollen liver is pale and contains many petechiae.

Source: PIADC



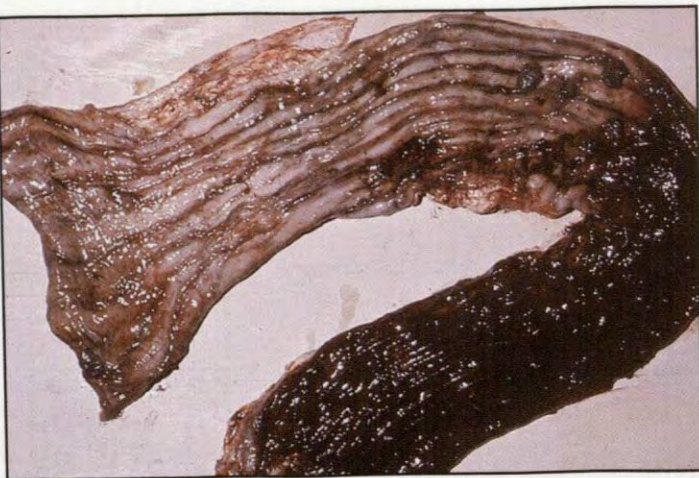

Rift Valley Fever

Sheep, colon. There is severe locally extensive mucosal hemorrhage.
Source: PIADC



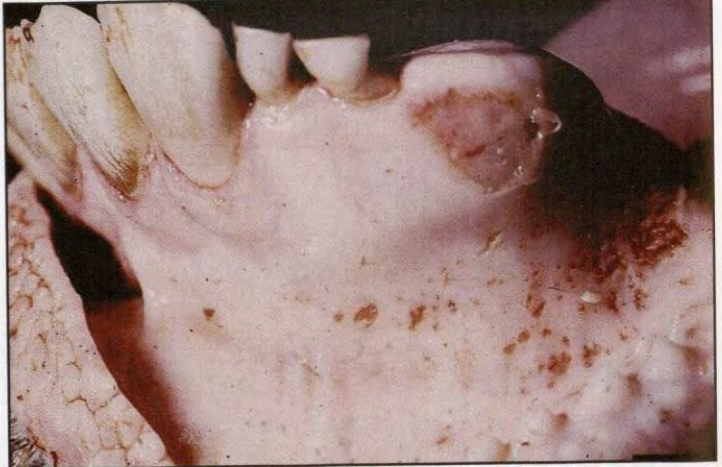

Rinderpest

Bovine, oral mucosa. There are numerous small gingival erosions.
Source: PIADC



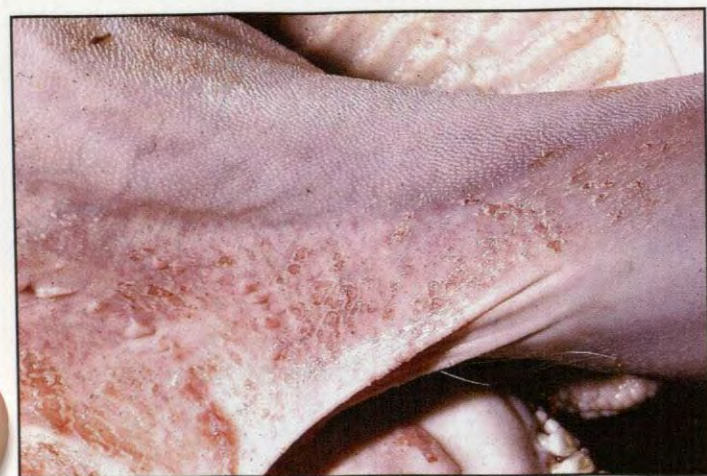

Rinderpest

Bovine, oral mucosa. There are numerous coalescing erosions on the ventrolateral lingual mucosa.
Source: PIADC



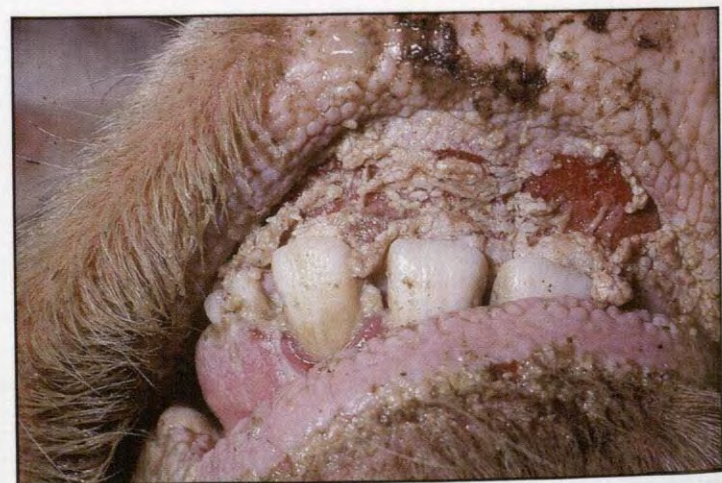

Rinderpest

Bovine, oral mucosa. There is severe diffuse necrosis/coalescing ulceration of the dental pad; mandibular mucosa contains smaller erosions.
Source: PIADC



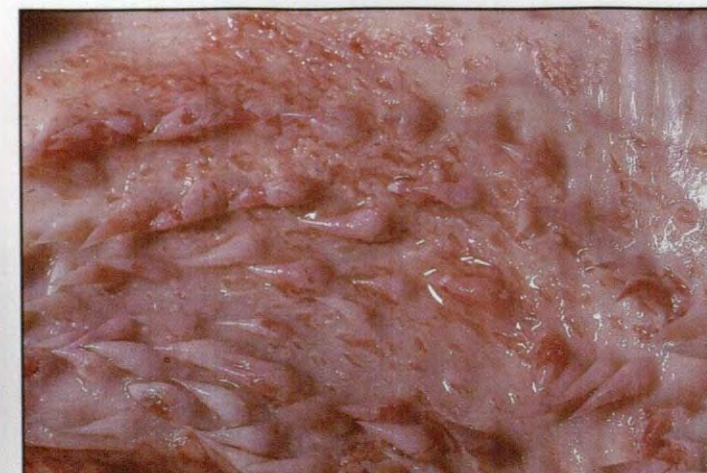

Rinderpest

Bovine, oral mucosa. There are numerous erosions on and between the buccal papillae.
Source: PIADC



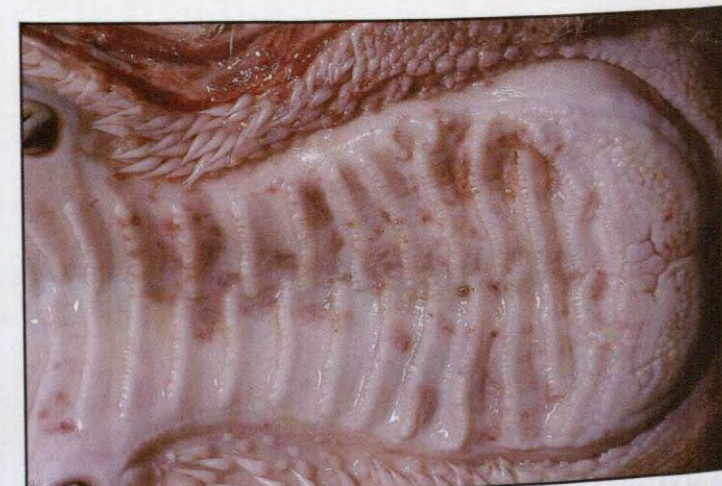

Rinderpest

Bovine, hard palate. The mucosa contains many small, coalescing, pale to dark red erosions or foci of necrosis.
Source: PIADC



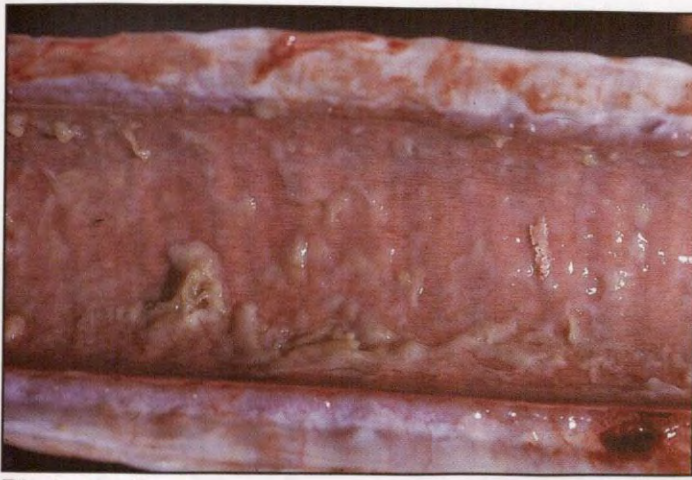

Rinderpest

Bovine, trachea. The mucosa is hyperemic and covered by abundant mucopurulent exudate.

Source: PIADC



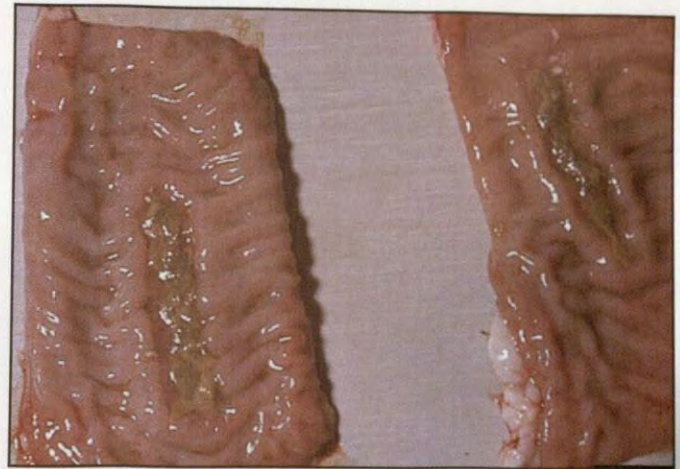

Rinderpest

Bovine, ileum. Peyer's patches are depressed and covered by fibronecrotic exudate.

Source: PIADC



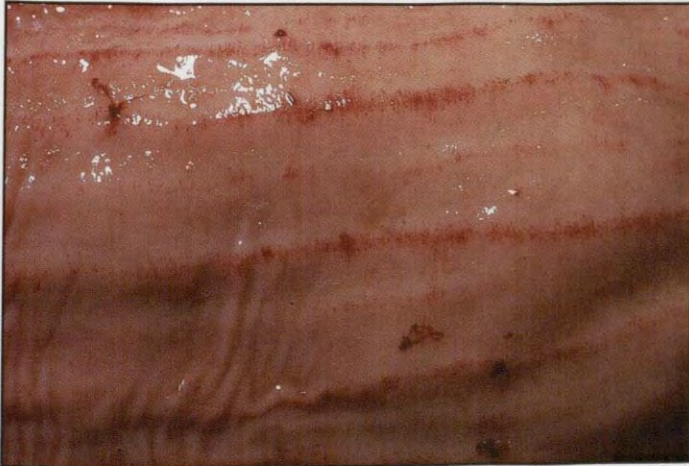

Rinderpest

Bovine, colon. There are many petechiae on the crests of the mucosal folds, and there are several small blood clots on the mucosal surface.

Source: PIADC



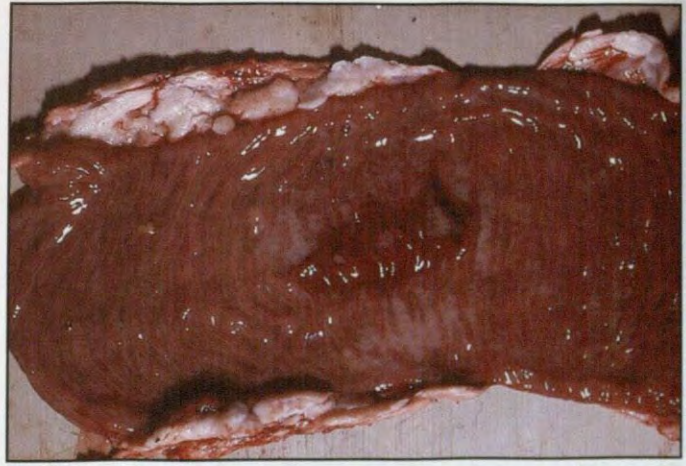

Rinderpest

Bovine, ileum. The mucosa is hemorrhagic and edematous, and the Peyer's patch is depressed (necrosis).

Source: PIADC



Rinderpest

Bovine, colon. The mucosa contains multiple longitudinal linear hemorrhages.

Source: PIADC



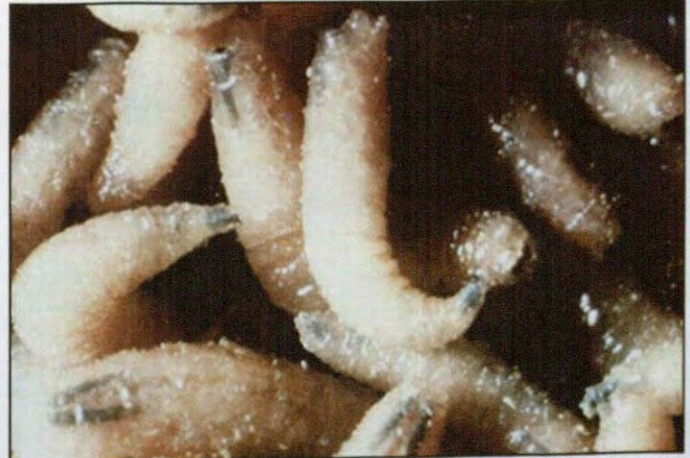

Screwworm Myiasis

Screwworm. Third instar screwworm larvae have dark tracheal tubes.

Source: Foreign Animal Diseases "The Grey Book" USAHA



Screwworm Myiasis

Screwworm fly. The head of the adult fly is red-orange.
Source: Foreign Animal Diseases "The Grey Book" USAHA



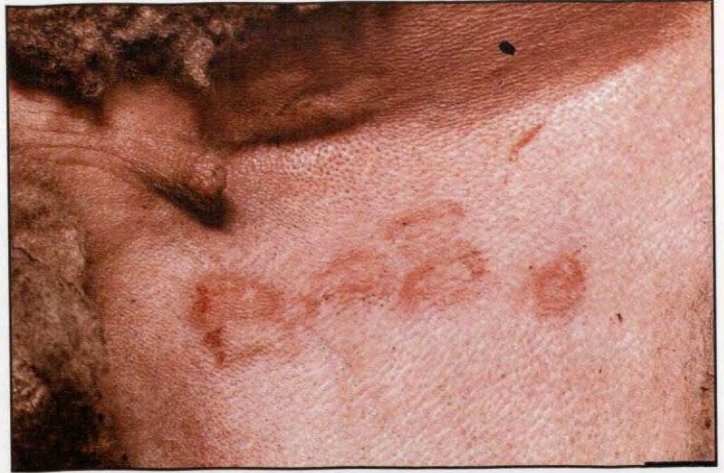

Sheep Pox and Goat Pox

Sheep, inguinal skin. Several coalescing macules contain petechiae.
Source: PIADC



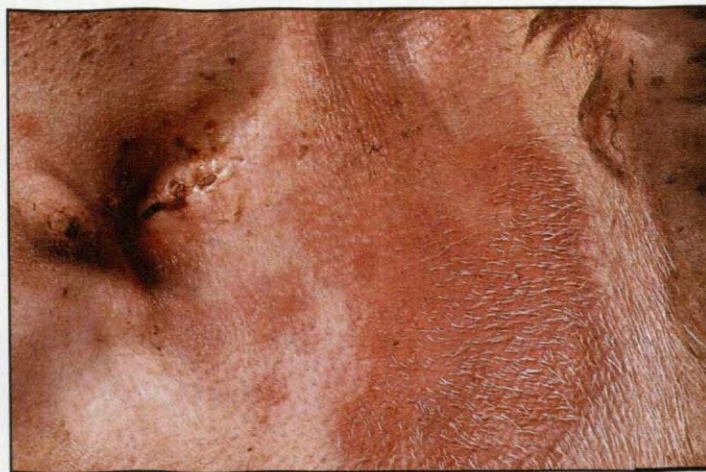

Sheep Pox and Goat Pox

Sheep, inguinal skin. There are several coalescing macules.
Source: PIADC



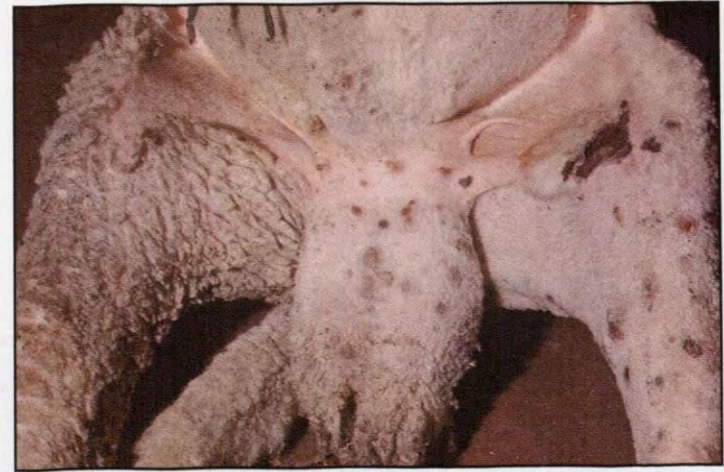

Sheep Pox and Goat Pox

Sheep, scrotum and inguinal skin. There are multiple red brown papules. There are two hemorrhagic ulcers on the medial aspect of the stifle.
Source: PIADC



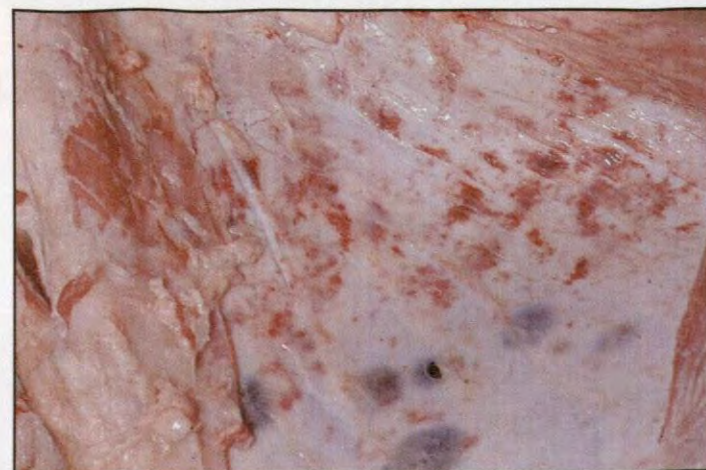

Sheep Pox and Goat Pox

Sheep, subcutis. There are numerous hemorrhages, and several dark red round foci of hemorrhage and necrosis (beneath cutaneous pox).
Source: PIADC



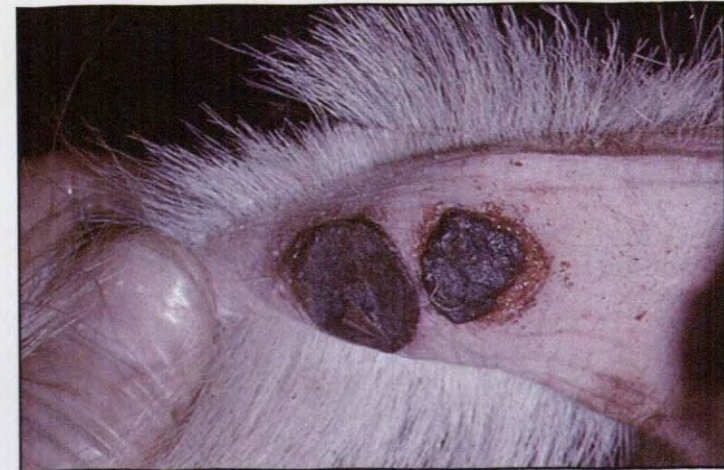

Sheep Pox and Goat Pox

Goat. Two pox on the ventral tail have desiccated, dark red, undermined (necrotic and sloughing) centers.
Source: PIADC



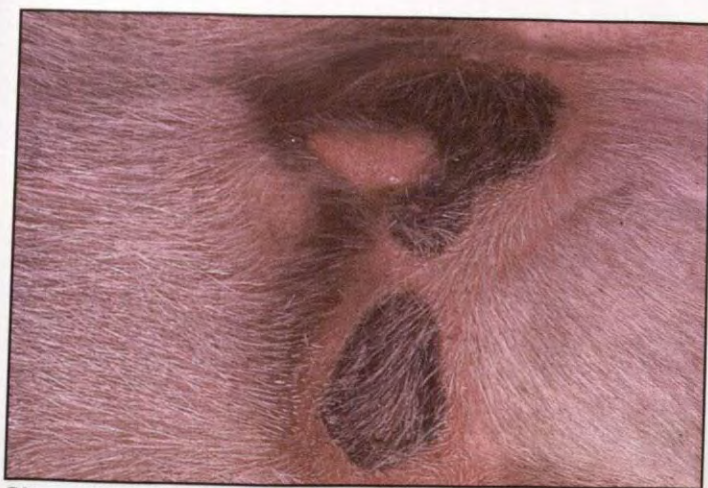

Sheep Pox and Goat Pox

Goat, udder. The skin contains two sharply demarcated necrotic foci (subacute pox).

Source: PIADC



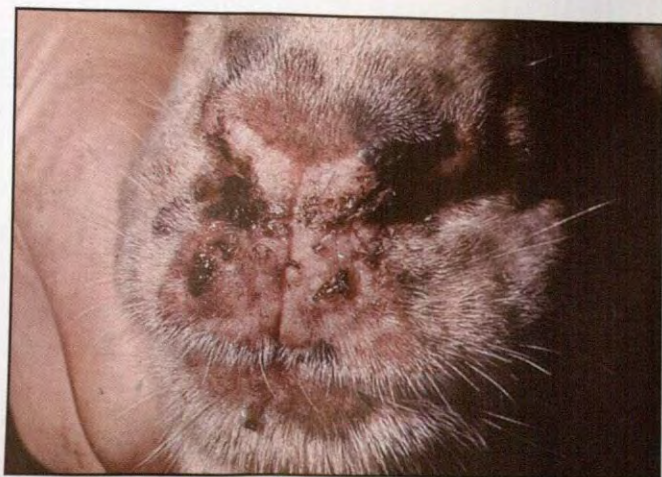

Sheep Pox and Goat Pox

Goat, muzzle. The muzzle contains several papules and is partially covered by hemorrhagic nasal exudate.

Source: PIADC



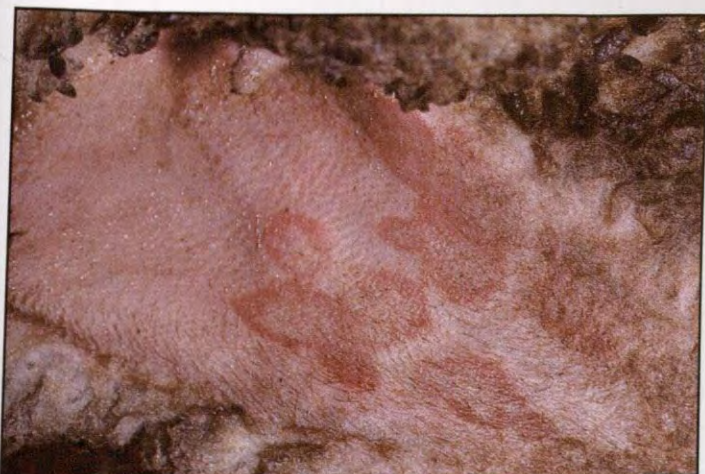

Sheep Pox and Goat Pox

Sheep, skin. Several coalescing pox have pale tan (necrotic) centers.

Source: PIADC



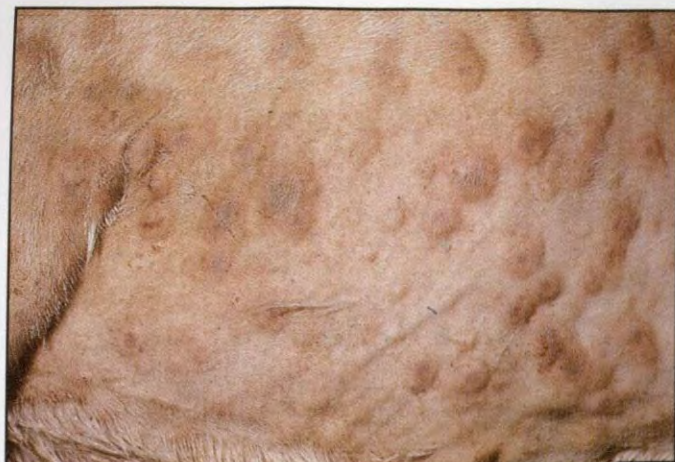

Sheep Pox and Goat Pox

Goat, skin. There are multiple coalescing papules (pox) that often have tan, dry (necrotic) centers.

Source: PIADC



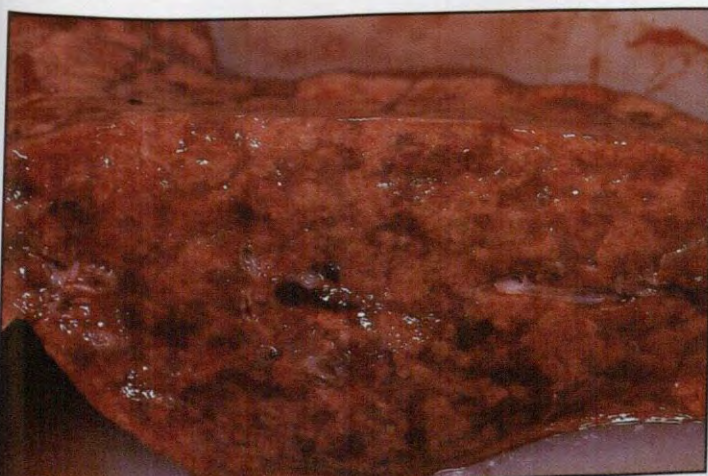

Sheep Pox and Goat Pox

Small ruminant, lung. There are numerous, small, coalescing, red-tan, consolidated foci (pneumonia).

Source: PIADC



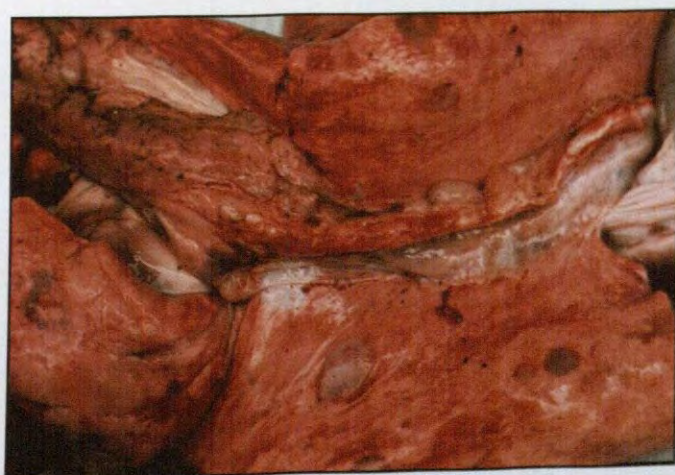

Sheep Pox and Goat Pox

Small ruminant, lungs. The lungs contain multiple discrete tan to red-brown nodules (multifocal interstitial pneumonia). Mediastinal lymph nodes are enlarged.

Source: PIADC



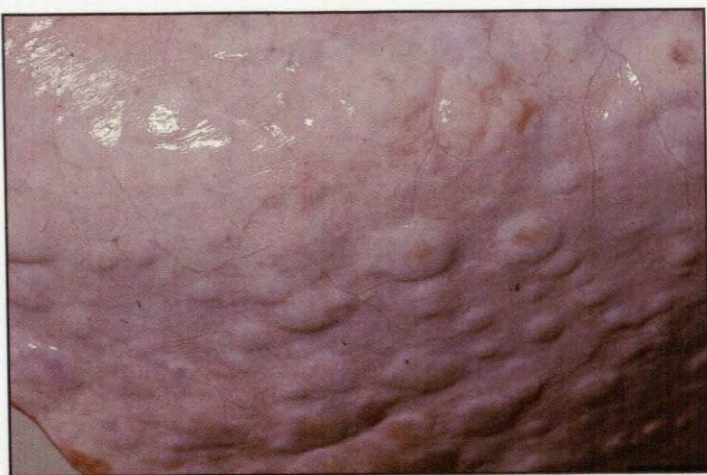

Sheep Pox and Goat Pox

Small ruminant, lung. There are numerous raised pale nodules (multifocal pneumonia).

Source: PIADC



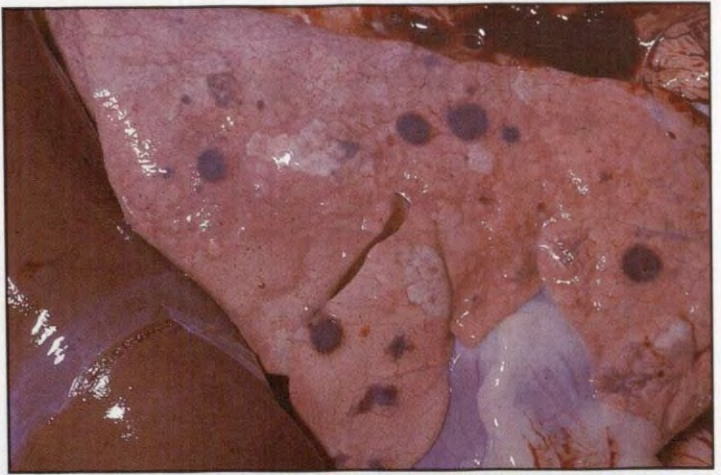

Sheep Pox and Goat Pox

Small ruminant, lung. There are multiple discrete, round, red-brown foci of consolidation (pneumonia).

Source: PIADC



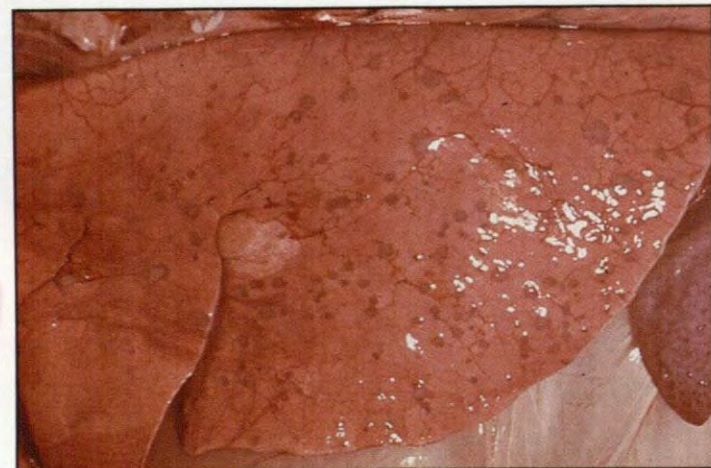

Sheep Pox and Goat Pox

Sheep, lung. The numerous widely disseminated discrete round tan foci are foci of pneumonia; a few have pale (necrotic) centers.

Source: PIADC



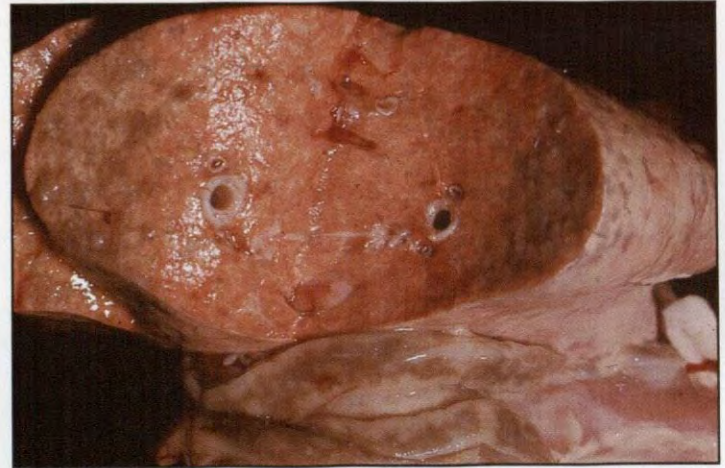

Sheep Pox and Goat Pox

Goat, lung. There are multiple coalescing tan foci of consolidation (pneumonia), and the adjacent lymph node is markedly enlarged.

Source: PIADC



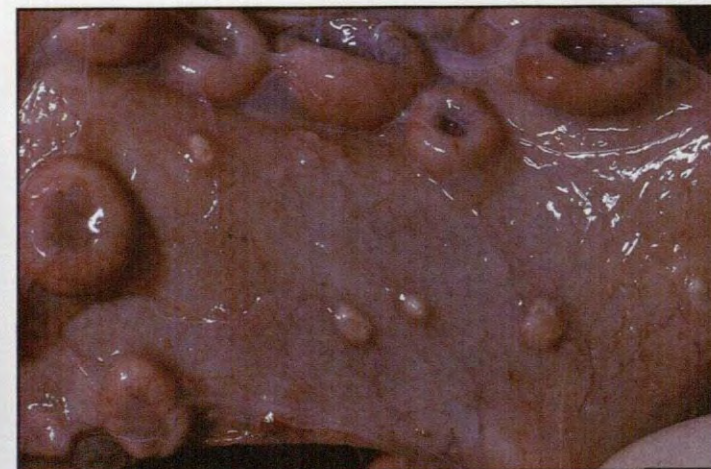

Sheep Pox and Goat Pox

Small ruminant, uterus. The endometrium contains several tan papules (pox) among the caruncles.

Source: PIADC



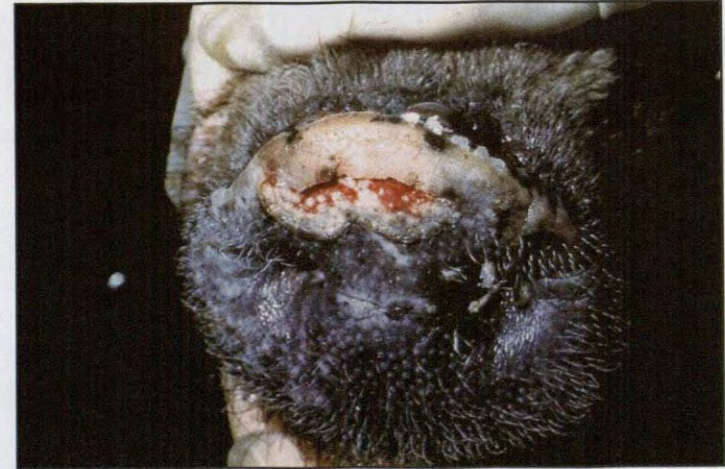

Swine Vesicular Disease

Pig, skin. There is a deep ulcer on the dorsum of the snout.

Source: ISU CVM



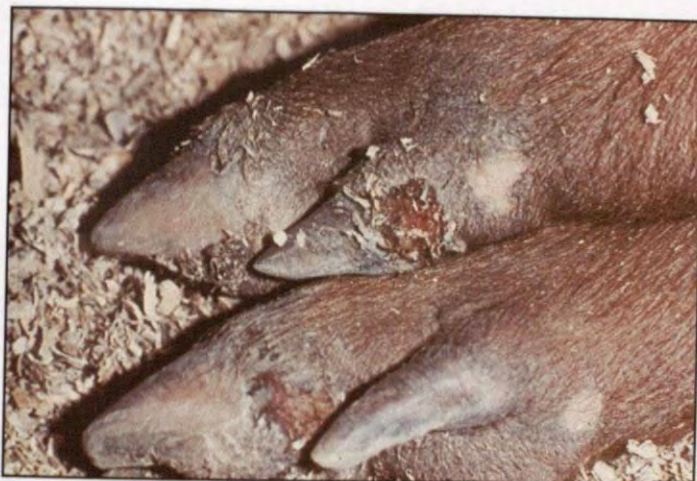

Swine Vesicular Disease

Pig, feet. There are multiple large erosions/ulcers of the coronary bands.

Source: PIADC



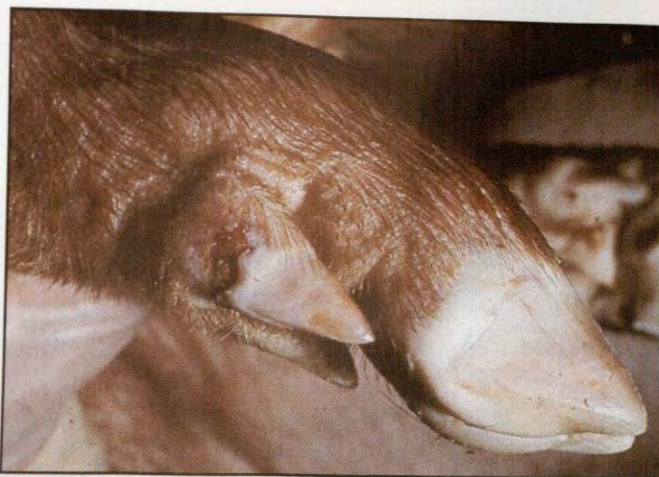

Swine Vesicular Disease

Pig, foot. The wall of the dewclaw is undermined adjacent to an ulcer at the coronary band.

Source: PIADC



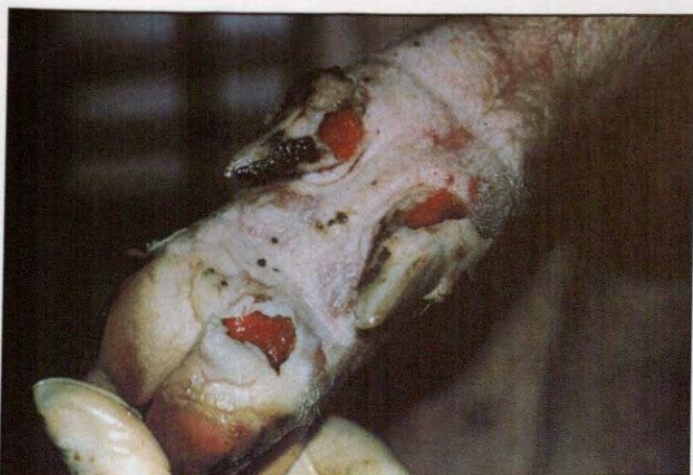

Swine Vesicular Disease

Pig, foot. A claw and both dewclaws have ulcers at the coronary bands.

Source: ISU CVM



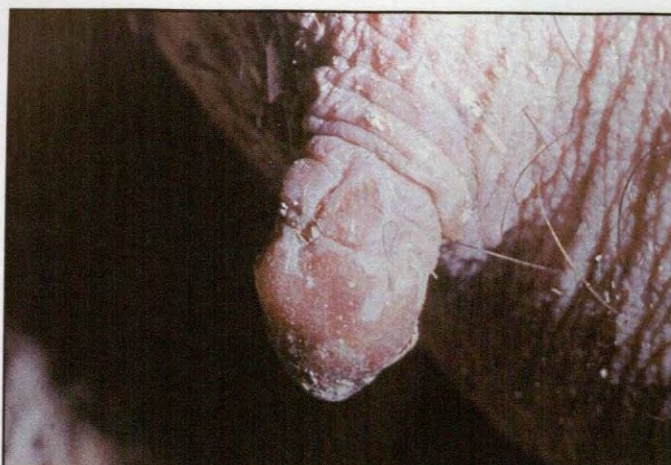

Swine Vesicular Disease

Pig, skin. There are coalescing erosions on the teat.

Source: ISU CVM



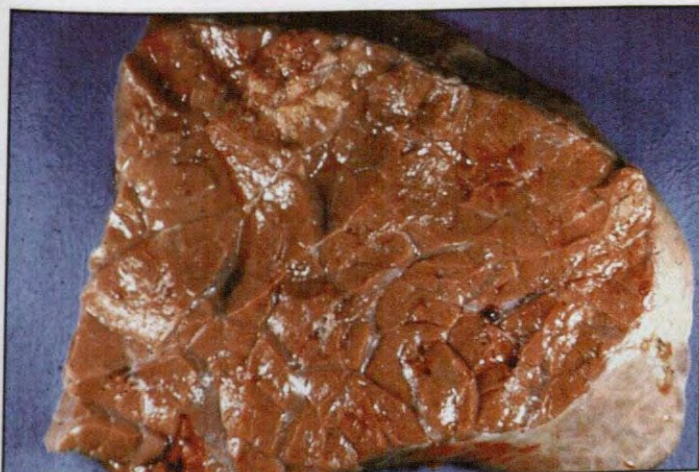

Theileriosis

Bovine, lung. The lung tissue is diffusely tan-brown, and lobules are noncollapsed and rubbery (interstitial pneumonia).

Source: PIADC



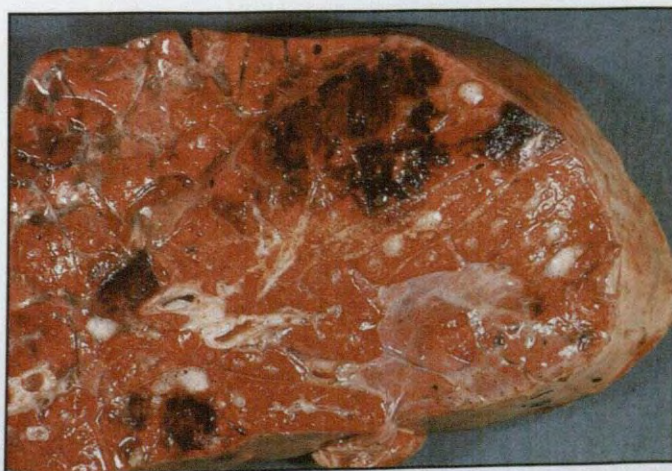

Theileriosis

Bovine, lung. Lung tissue is noncollapsed, contains multiple foci of hemorrhage, and there is fluid/foam within bronchi and interlobular septa.

Source: PIADC



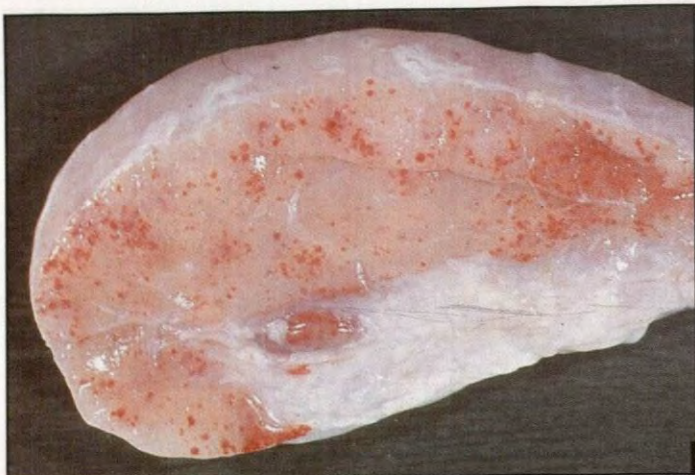

Theileriosis

Bovine, popliteal lymph node. The node is enlarged and diffusely pale, and contains numerous petechiae.

Source: PIADC



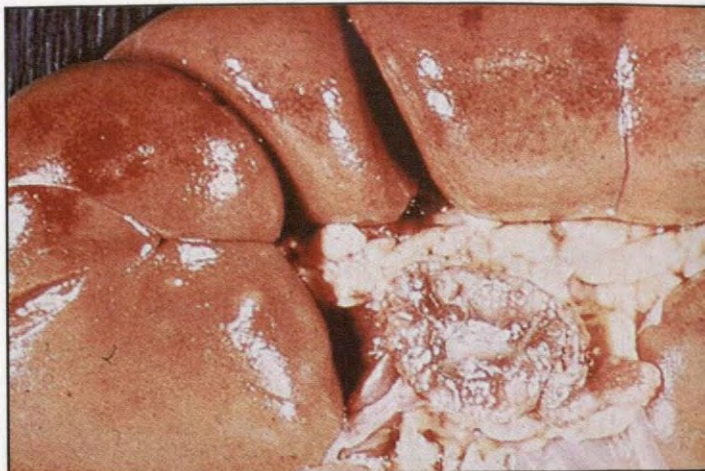

Theileriosis

Bovine, kidney. There are multiple petechiae on the surface of the cortex. The lymph node near the hilus is markedly enlarged.

Source: PIADC



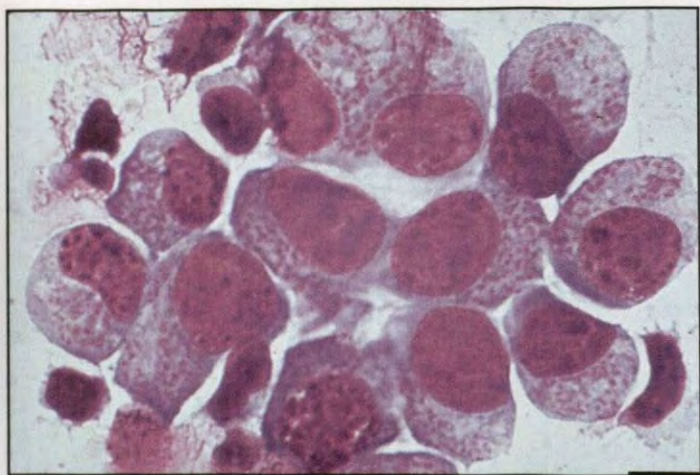

Theileriosis

Bovine lymphoblasts contain intracytoplasmic *Theileria parva*.

Source: PIADC



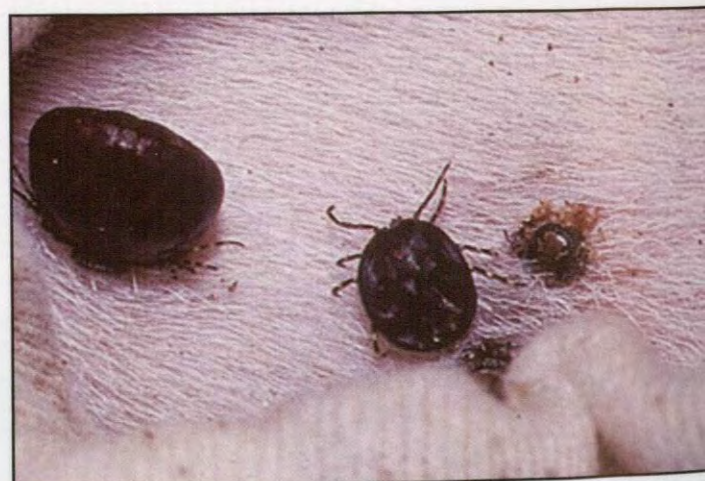

Ticks (exotic)

Amblyomma variegatum - Ticks, skin. Ticks feeding on goat skin. Can transmit the agent of heartwater (*Ehrlichia ruminantium*).

Source: PIADC



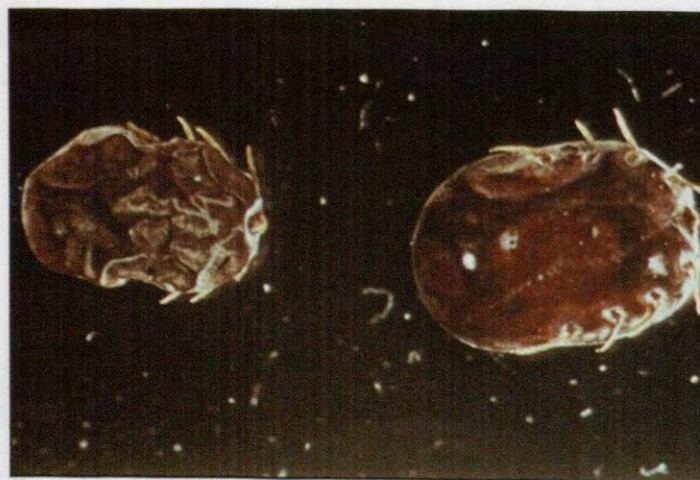

Ticks (exotic)

Rhipicephalus annulatus (*Boophilus annulatus*) - Cattle tick, arthropod. Known to transmit babesiosis and anaplasmosis.

Source: AFIP



Ticks (exotic)

Rhipicephalus appendiculatus - Tick, arthropod. Brown ear tick and vector of theileriosis.

Source: PIADC



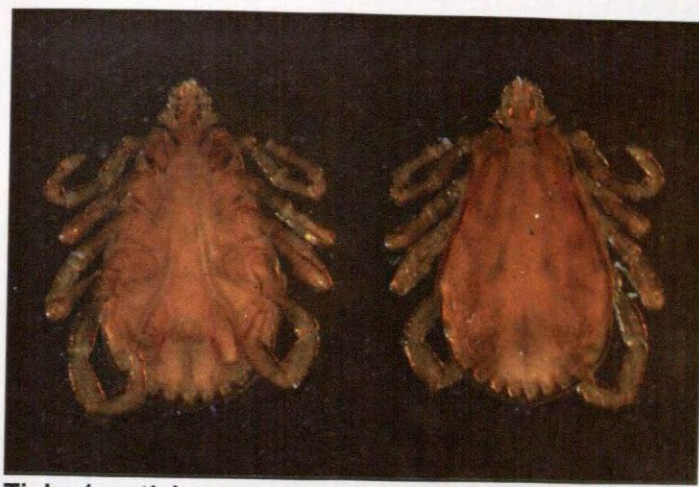

Ticks (exotic)

Rhipicephalus microplus - Tick, arthropod. Known to transmit babesiosis and anaplasmosis.

Source: Dr. J. Ostojic, ISU, CVM, VPTH



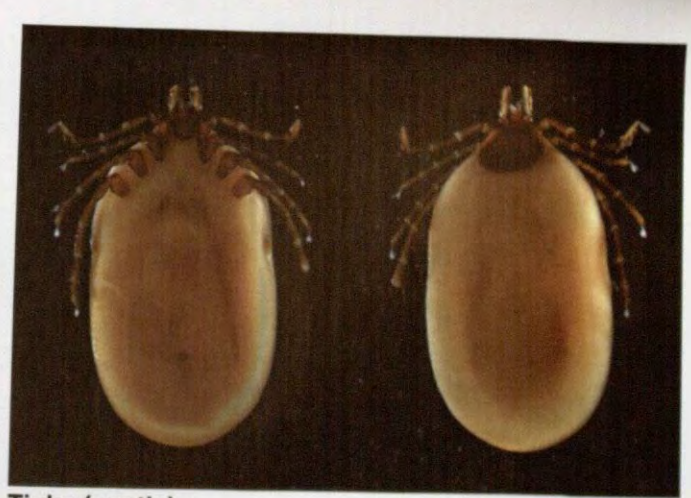

Ticks (exotic)

Ixodes ricinus - Tick, arthropod. Can transmit agents of babesiosis, louping ill, and other diseases.

Source: Dr. J. Ostojic, ISU, CVM, VPTH



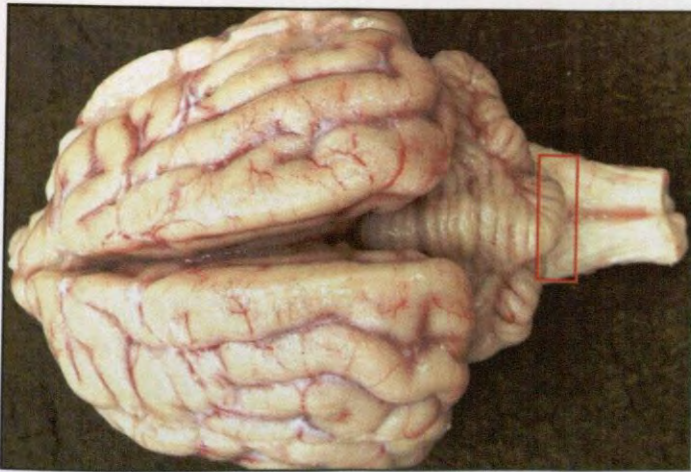

Transmissible Spongiform Encephalopathies

Brain. The red box indicates the region of the obex, the portion of the brainstem that is required for TSE diagnosis.

Source: Dr. S. Sorden, ISU CVM, VPTH



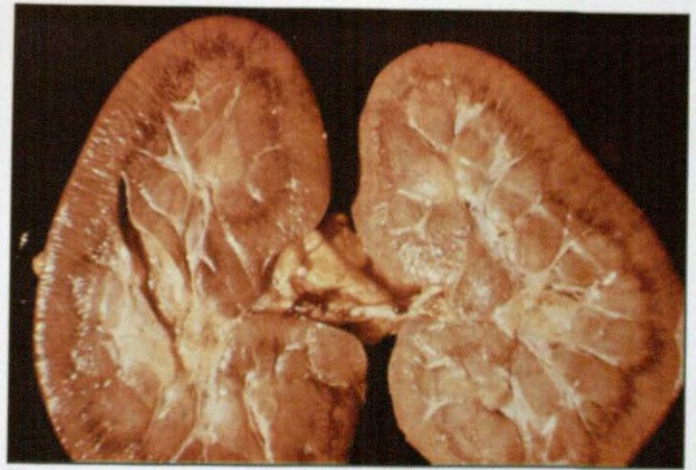

Trypanosomiasis, African

Horse, kidney. Cortex is pale and there are multiple petechial hemorrhages at the corticomedullary junction.

Source: AFIP



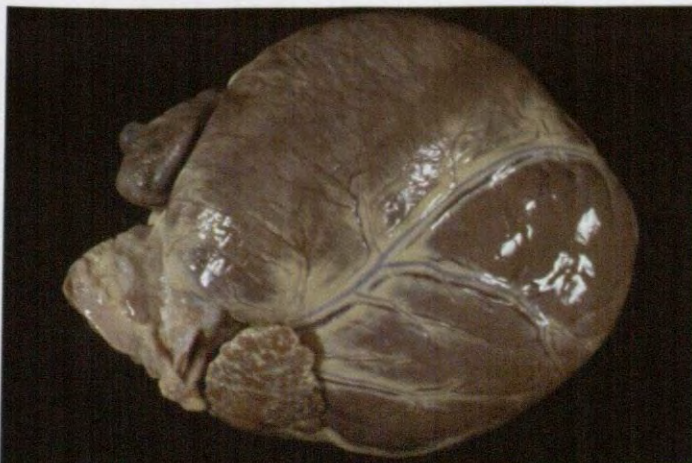

Trypanosomiasis, American (Chaga's Disease)

Dog, heart. There are multiple white linear streaks on the surface of the right and left ventricles corresponding to myocardial necrosis and myocarditis.

Source: Dr. S. Barr, Cornell University, CVM, Dept of Clinical Sciences



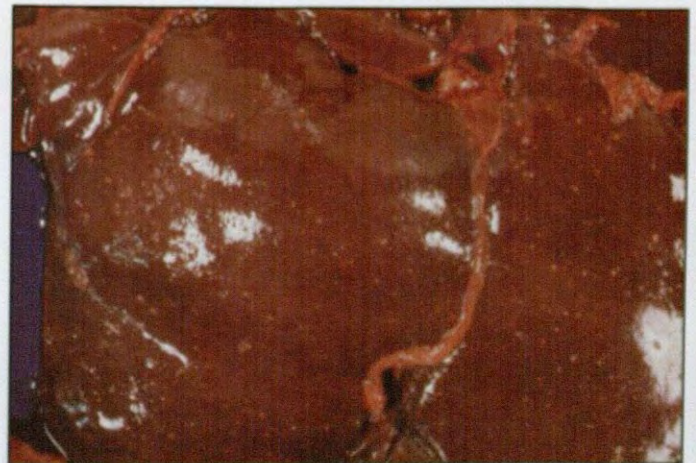

Tularemia

Beaver, liver. There are disseminated small pale foci of necrotizing hepatitis.

Source: Dr. G. Wobeser, CCWHC



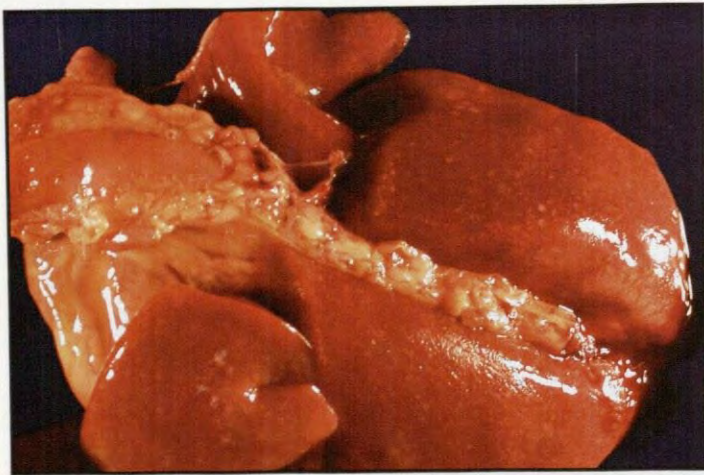

Tularemia

Cat, lung. Numerous <1 mm diameter pale foci are disseminated throughout all lung lobes.

Source: Dr. J. Nietfeld, KSU CVM



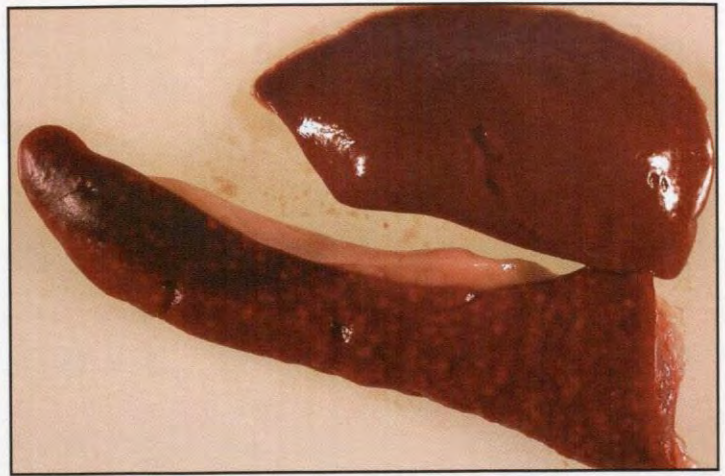

Tularemia

Cat, spleen and liver. Numerous ~1 mm diameter pale foci are disseminated throughout the spleen; fewer pale foci are discernible in the liver lobe.

Source: Dr. J. Nietfeld, KSU CVM



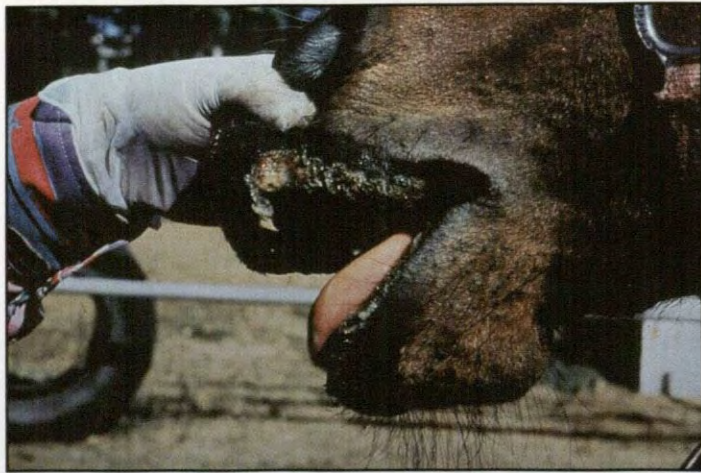

Vesicular Stomatitis

Horse, mouth. There is extensive erosion of the lips at the mucocutaneous junction.

Source: ISU CVM



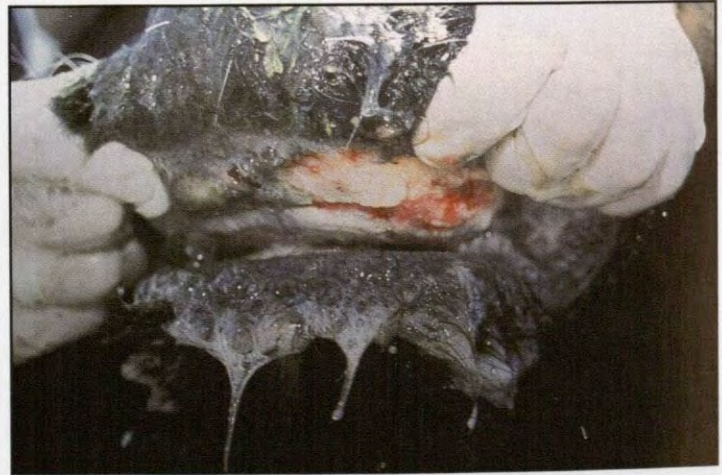

Vesicular Stomatitis

Bovine, mouth. There is extensive ulceration of the dental pad, and severe salivation.

Source: ISU CVM



Vesicular Stomatitis

Pig, skin. There is a large vesicle (bull's-eye) on the dorsal snout.

Source: ISU CVM



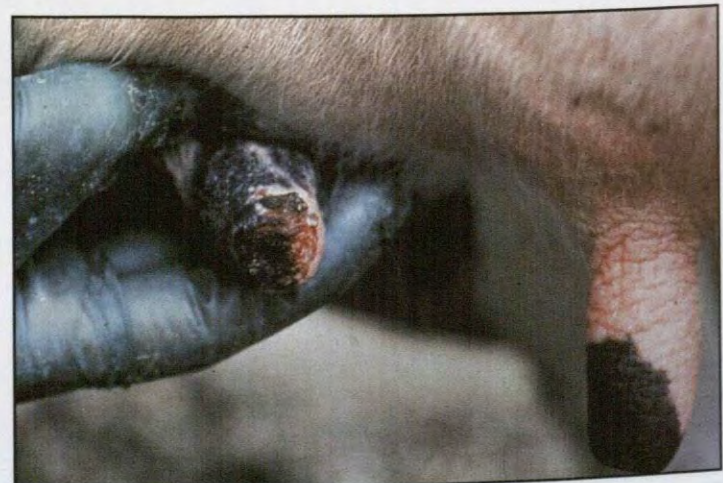

Vesicular Stomatitis

Bovine, mammary gland. The distal teat is severely eroded and hemorrhagic.

Source: ISU CVM



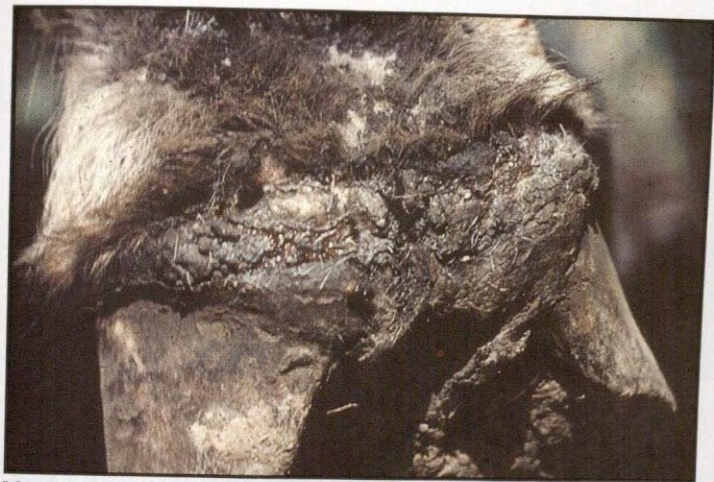

Vesicular Stomatitis

Bovine, foot. The coronary band at the heels is thickened, multi-focally eroded, and covered by dried necrotic exudate.

Source: PIADC.



Viral Hemorrhagic Septicemia

Fish, whole body. The external surface of the fish (gizzard shad) contains numerous ecchymotic hemorrhages.

Credit: Dr. P. Bowser, Aquatic Animal Health Program, CVM, Cornell University