CURRENT PROBLEMS ON OPERATIVE STRATEGY FOR COMPLICATED COLON DIVERTICULAR DISEASE

Sakakushev B., B. Hadzhiev, A. Todorov, I. Ivanov

Medical University Plovdiv, University Hospital St. George, Clinic of General Surgery with Coloproctology

ABSTRACT

Perfora ton of complicated diverticular disease of the colon with generalized perito ni to is common life-threaten ingemergency requiring surgical interven ton. Although the absolute preva lance of perforated diverticu li ti compli cated by generalized perito ni ti is low, its importance lies in the signi?cant postoper ative mortal iv, ranging from 4–26%, regard loss of selected surgical strategy The optimal treatment for perforated diverticulitis has been always a matter of debate, changing the "gold standard" several times in the last decades. Primary resection has become the standard practice, but fear of an astomotic leakage often deterred many surgeons from performing primary anastomosis. Therefore, for many surgeons Hartmann's procedure has remained the favored option. We share our 10 years departmental experience in complicated diverticular disease of the colon studying 146 cases with diverticular disease treated in our clinic between 2000-2010. The indi ations for opera tim were diverticu li ti compli ations - perfora tion, obstructiuon and bleeding, demonstrated on clinically by generalized peritonitis - 21, acute obstruction - 4 and rectorrhagia - 2. Operation was performed in 29 patients in urgent setting. Primary resection with anastomosis was done in 12 patients (41.38%). Manual anastomoses were performed in 4 cases, while mechanical anastomoses with staplers were accomplished in 8 c ases. In 6/50%/ of the latter we used our standardized technique for linear stapler latero-lateral/functional end-to-end anasto mosis, formerly implemented by as for colonic cancer resections and anastomoses. We had have 2 /6.9%/ anastomosis dehiscenses. Hartmann's procedure was performed in 17 patients (58.62%). We did not have any complications or death with standardized stapler resections and anastomo so. Hospital oper aive mortal iv was 13.79% /4 cases/. We advo cat the primary anastomo sisas the standard procedure, especially for older patients. Using a standardized technique with linear stapler for primary colon resection and anastomosis in complicated diverticular disease we favor the patient, s outcome with safety, effi dency and effectiveness.

Key words Perforated Diverticulitis /PD/, Primary Resection /PR/, Hartmann's procedure/HP/

INTRODUCTION

Diverticular disease of the colon is a common disease in developed countries, rising from 10% in patients under 40, up to 50-66% of those above 80./8,13/.

While most people with diverticular disease remain asymptomatic, approximately 15% develop symptoms, and 15% of these, will develop significant complications, such as perforation. In most cases perforation is the ?rst manifestation of the disease. Perforation with generalized peritonitis is the most common life-threatening emergency requiring surgical intervention. Although the absolute prevalence of perforated diverticulitis complicated by generalized peritonitis is low, its importance lies in the signi?cant postoperative mortality, ranging from 4–26%, regardless of selected surgical strategy/18,19/.

The optimal treatment for perforated diverticulitis has been always a matter of debate, changing the "gold standard" several times in the last decades. Primary resection has become the standard practice, but fear of anastomotic leakage often deterred many surgeons from performing primary anastomosis. Therefore, for many surgeons Hartmann's procedure has remained the favored option. Nevertheless, improvements in surgical techniques, radiological intervention techniques, anesthesia, advances in intensive care medicine, and progress in the management of peritoneal sepsis have led to an increasing interest in resection with primary anastomosis with or without diverting stoma or colonic lavage/17/. Recently, laparoscopic lavage and drainage without resection has been successfully used for patients who have generalized peritonitis caused by perforated diverticulitis. Because this nonresectional mini-invasive surgical strategy was associated with a reduction in morbidity and mortality, it might be a promising alternative to the standard open resectional practice/8,19/..

In 80% it is asymptomatic, 10-25% of patients have acute attack, further 30 % develop complicated diverticulitis/8//Fig. 1/.

A quarter of patients with complicated diverticulitis develop life-threatening complications like perforation, obstruction or stricture, bleeding /Fig 2/, abscesses or phlegmon and fistulae where morbidity could reach 44% and mortality -16%./2,5,6,7,11,12/

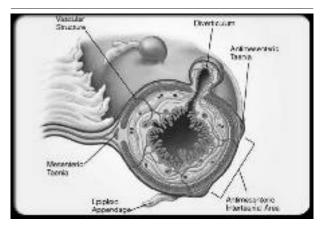

Fig.1 Diverticular disease of the colon

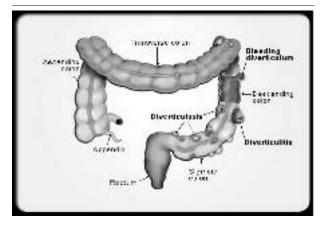

Fig. 2 Sygma Diverticulus

Hinchey's classification of CDDC is including a phlegmon(stage Ia), localized abscesses (stages Ib and II), free perforation with purulent (stage III) or feculent peritonitis/Fig 3,/(stage IV)/3,10/.



Fig 3. Feculent Peritonitis from Perforated Colon Diverticulitis treated with Laparostomy.

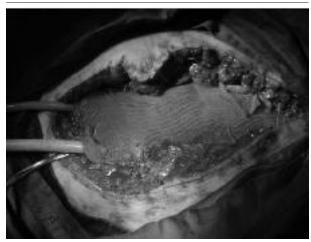

Fig 4. Feculent Peritonitis from Perforated Colon Diverticulitis treated with Laparostomy.

Acute diverticular bleeding affects 3% to 15% of individuals with perforated diverticulitis and increases its severity with age/7/. One in four of the patients with complicated diverticulitis require emergency operation because of perforation, peritonitis, or systemic complications/19//Fig 4/. At present, diverticulitis is the associated diagnosis for one third of all colostomies and/or colon resections. Hartmann's operation or primary resection with anastomosis is most commonly performed /4/.

AIM

To analyze 10 years departmental experience in complicated diverticular disease of the colon and optimize treatment modalities.

MATERIALS AND METHODS

We studied 146 cases with diverticular disease treated in our clinic between 2000-2010.

Patients were treated conservatively with combination of antibiotics, intravenous infusions of colloids and crystalloids, plasma or haemotransfusion. The indications for operation were diverticulitis complications - perforation, obstructiuon and bleeding, demonstrated on clinically by generalized peritonitis - 21, acute obstruction - 4 and rectorrhagia – 2.

Operation was performed through a laparotomy in 29 patients in urgent setting. The operation method was selected on the basis of local conventions: operations were carried out in a unit in which laparoscopic procedures are not routinely performed.

The primary resections and anastomoses in 6 cases were performed by an original standardized technique with a linear stapler, formerly implemented by as for colonic cancer resections and anastomoses. The study was approved by the local ethics committee and a written informed consent was obtained from all patients.

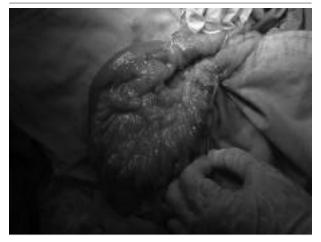

Fig 5. Standardized technique for Sigma resection/ anastomosis with L cutter 55

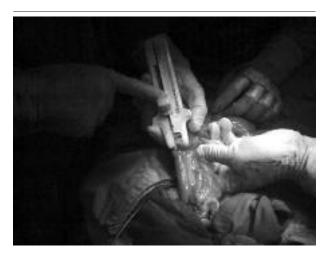

Fig 6. Standardized technique for Sigma resection/ anastomosis with L cutter 55

RESULTS

Epidemiological data showed sex ratio M: F (1:1.22) and medium age of 66.4/49 - 88/ years were recorded.

Diagnosis relayed on irrigography, fibrocolonoscopy and CT-scan.

Admission diagnosis were Colorrhagia, Ileus, Peritonitis, Colonic Cancer, Acute appendicitis. Diverticulosis as primary diagnosis was assumed only in 10%/14 cases/. Sigma was affected in 95/65%/.

Perforation/Fig 3/, bleeding and obstructiuon were the main complications.

Causes for interventions were acute generalized peritonitis and failure of conservative measures.

Time from admission to operation varied from 6 hours to 3 days, depending on the severity of the clinical signs, symptoms and diagnostic findings of an acute abdomen.

Hartmann's procedure was performed in 17 patients (58.62%).

Primary resection with anastomosis was done in 12 patients (41.38%). Manual anastomoses were performed in 4 cases, while mechanical anastomoses with staplers were accomplished in 8 cases. In 6/50%/ of the latter we used our standardized technique for linear stapler latero-lateral/functional end-to-end anastomosis.

We had have 2 /6.9%/ anastomosis dehiscenses, requiring relaparotomy and laparostomy/Fig 4/. In both of those patients anastomoses were hand-sewn.

Hospital operative mortality was 13.79% /4 cases/. One death was in a patient with primary anastomosis, due to sepsis after anastomosis insufficiency, relaprotomy and laparostomy.

The other three deaths were after Hartmann's procedure: in 1 - polyorganic insufficiency, 1 - pulmonary embolism and 1 - decompensated heart insufficiency.

DISCUSSION

Some authors state that diverticulitis in younger patients has more aggressive course than in older patients and shows an increased risk of complications. Therefore, most physicians recommended elective resection after a single attack in such patients./16/. Conversely, some recent reports highlight that the clinical course and complications are similar in both age groups./14, 16/. We did not find in our series any substantial difference in the clinical course of complicated diverticular colon disease dependent on age or sex.

On principle surgery is reserved for patients with complicated disease/10/, but the indication for colectomy should not be based on the potential risk of free perforation./15, 21/.The variety of surgical approaches and techniques for complicated colon diverticulitis in the first decade of 21st century has been the prerequisite for us to have a short glimpse on this matter in the last 100 years.

The first report of surgical treatment for complicated diverticulitis was by Mayo in 1907. The classic three-stage operation includes an initial diverting colostomy and drainage followed by resection of the involved colon and ?nally, a colostomy closure as the third stage. This nonresectional surgery strategy was reaf?rmed and advocated by the experiences at the Mayo Clinic, which presented the results in 1924, to be the safest. Smithwick reported a postoperative mortality after a three-stage procedure of nearby 12% compared with 17% if the involved colon segment was resected during initial surgery. Considering that antibiotics were not discovered yet, these results can be regarded as remarkable/19/.

Until the late 1960, combinations of antibiotics against gram-negative bacteria and anaerobic bacteria had shown better survival in septic patients. The basic cause of the remaining high mortality was that the source of infection left in the peritoneal cavity. Clinical observations and new understanding of pathophysiology of diverticulitis led to the conviction that the colonic perforation had to be removed primarily /18,19/.

Since the 1980s and 1990s, the standard practice of perforated diverticulitis has changed from non-resection surgery toward primary resection of the involved sigmoid. A two-stage operation with resection of the diseased segment, construction of a proximal colostomy and suture closure of the distal rectal stump became the preferred surgical strategy. The second stage was the colostomy closure. Among surgeons this operation has been known since as Hartmann's procedure (HP), although Hartmann himself only performed such a procedure for rectum carcinoma and had advocated that the patient should not undergo restoration of bowel continuity/1,19/.

The American Society of Colon and Rectal Surgeons in 2000 has published practice guidelines in which the three-stage operative approach strategy was no longer recommended for most patients because of high associated morbidity and mortality. As a result of improvements in radiological intervention techniques, postoperative complications and ongoing abdominal sepsis could be treated percutaneously, which made more radical resections during initial surgery possible. Hartmann's procedure had become mandatory for emergency indications in perforated diverticulitis. But skepticism about primary resection remained through the years/2, 19 /.

Although Hartmann's procedure is considered a two-stage procedure, the second stage (reversal of colostomy) will never be performed in a large number of patients. Restoration of bowel continuity after Hartmann's procedure is a technically challenging operation and is associated with signi?cant morbidity and mortality. These rates can be as high as 25% and 14%, respectively, after colostomy reversal in patients who had undergone Hartmann's procedure for perforated diverticulitis/16, 19/.

Type of surgery seems no longer signi?cantly related with postoperative mortality, although many recent studies favor primary anastomosis, with or without loop ileostomy, instead of Hartmann's procedure in purulent of fecal perforated diverticulitis. These statements were con?rmed by a systematic review by Salem and Flum in which mortality rates after Hartmann's procedure and primary anastomosis of 19% and 10% respectively, were reported.

Our study supports this experience and policy, where death ratio is 3 to 1 in favor of Hartmann's procedure. Our standardized technique for linear stapler resection anastomosis used in 6 patients turned out to be safe, fast and not very expensive. We did not have any complications after performing it in emergency cases. Although quite small in number these cases encourage us to use it with preference and to recommend it to others.

Until now primary resection remains the standard treatment for perforated diverticulitis, although the European Association for Endoscopic Surgery Evidence-based Guidelines stated that laparoscopic nonresectional surgery may be considered in selected patients/19/

Advances in postoperative and critical care have significantly reduced the mortality from all forms of complicated diverticulitis except for perforation. Patients selected for primary resection and anastomosis have a lower mortality than those treated by Hartmann's procedure in the emergency setting and comparable mortality under conditions of generalized peritonitis/1,6,7,9,18/.

The current situation in which both conventional and laparoscopic approaches are used, conventional sigmoid resection may be used as an alternative/18/. Resection and radiological drainage remain widely used in managing perforated sigmoid diverticulitis./20/.

CONCLUSION

During the last century, mortality rates after emergency surgery for perforated colon diverticulitis have remained high - nearly 20%. Although progress in antibiotic sepsis management has led to more radical surgical procedures, survival did not improve signi?cantly.

There is debate whether laparoscopic nonresectional surgery in combination with modern sepsis management is the key to success. Performed by an experienced surgeon it might be a good alternative in case of purulent peritonitis. Percutaneous drainage of abdominal abscesses will not play a leading role in the initial treatment of perforated diverticulitis in the near future.

We advocate the gaining popularity opinion, that the treatment of perforated diverticular disease with generalized peritonitis by resection and primary anastomosis should be the standard applied procedure. It must be considered as the surgical procedure of choice for older patients with multiple comorbidities, realizing that restoration of bowel continuity is not an issue.

Using a standardized technique with linear stapler for primary colon resection and anastomosis in complicated diverticular disease we favor the patient, s outcome with safety, efficiency and effectiveness. Although quite small in number these cases encourage us to use this technique with preference and to recommend it to others.

REFFERENCES

- 1. Abbas S. Resection and primary anastomosis in acute complicated diverticulitis, a systematic review of the literature. Int J Colorectal Dis 2007 22: 351–357
- 2. Antolovic D.. Reissfelder C. Koch M. Surgical treatment of sigmoid diverticulitis—analysis of predictive risk factors for postoperative infections, surgical complications, and mortality. Int J Colorectal Dis (2009) 24:577–584
- Aydin H., Tekkis P., Remzi F. Evaluation of the Risk of a Nonrestorative Resection for the Treatment of Diverticular Disease: The Cleveland Clinic Diverticular Disease Propensity Score. Dis Colon Rectum 2006; 49: 629–639
- 4. Beuran M, Iordache F, Chiotoroiu A, Complicated diverticular disease—our recent experience. Chirurgia (Bucur). 2009 Jan-Feb;104(1):25-9

- Bordeianou L., Hodin R. Controversies in the Surgical Management of Sigmoid Diverticulitis. J Gastrointest Surg (2007) 11:542–548
- 6. Chandra V. Nelson H., Larson D. Impact of Primary Resection on the Outcome of Patients With Perforated Diverticulitis.Arch Surg. 2004;139:1221-1224
- Chapman J, Davies M., Wolff B. Complicated Diverticulitis. Is It Time to Rethink the Rules? Annals of Surgery, Volume 242, Number 4, October 2005
- Collins D. Winter D., Elective Resection for Diverticular Disease: An Evidence-Based Review.World J Surg (2008) 32:2429–2433
- Constantinides V., Tekkis, P., Athanasiou T. Primary Resection With Anastomosis vs. Hartmann's Procedure in Nonelective Surgery for Acute Colonic Diverticulitis: A Systematic Review. Dis Colon Rectum 2006; 49: 966–981
- Hemming J, Floch M.Features and management of colonic diverticular disease. Curr Gastroenterol Rep. 2010 Oct;12(5):399-407.
- Hussain A., Mahmood H. Subhas G. Complicated diverticular disease of the colon, do we need to change the classical approach, a retrospective study of 110 patients in southeast England World Journal of Emergency Surgery 2008, 3:5
- Janes S, Meagher A, Frizelle FA. Elective surgery after acute diverticulitis. Br J Surg. 2005 Feb;92(2):133-42
- 13. Jansen A., Harenberg S., Grenda U. Risk factors for colonic diverticular bleeding: A Westernized commu-

nity based hospital study. World J Gastr 2009 January 28; 15(4): 457-461

- Mäkelä JT, Kiviniemi HO, Laitinen STSpectrum of disease and outcome among patients with acute diverticulitis. Dig Surg. 2010 Aug;27(3):190-6. Epub 2010 Jun 22.
- Ritz J, Lehmann K, Frericks B, Stroux A, Buhr H, Holmer C. Outcome of patients with acute sigmoid diverticulitis: multivariate analysis of risk factors for free perforation. Surgery. 2011 May;149(5):606-13. Epub 2010 Dec 10.
- Rodr guez W Santamar a A , Cruz R , Garc a A. Complicated diverticular colon disease in patients younger than 35 years: report of two cases and literature review. Cir Cir. 2010 Mar-Apr;78(2):167-71.
- Salem T, Molloy R, O'Dwyer P. Prospective study on the management of patients with complicated diverticular disease. Colorectal Dis. 2006 Mar;8(3):173-6
- van de WallB., Draaisma1 W., Consten E., et aut. DIRECT trial. Diverticulitis recurrences or continuing symptoms: Operative versus conservative treatment. BMC Surgery, 2010, 10:25
- Vermeulen J., Lang J. Treatment of Perforated Diverticulitis with Generalized Peritonitis: Past, Present, and Future. World J Surg (2010) 34:587–593.
- 20. White S, Frenkiel B, Martin P. A ten-year audit of perforated sigmoid diverticulitis: highlighting the outcomes of laparoscopic lavage.Dis Col. Rectum.2010 Nov;53(11)1537-41.