



The University of Manchester Research

Amyloid-PET Positive Patient with bvFTD: Wrong Diagnosis, False Positive Scan, or Co-pathology?

DOI: 10.1212/CPJ.00000000001049

Document Version

Accepted author manuscript

Link to publication record in Manchester Research Explorer

Citation for published version (APA):

Langheinrich, T., Kobylecki, C., Jones, M., Thompson, J. C., Snowden, J. S., Hinz, R., Pickering-Brown, S., Mann, D., Roncaroli, F., Herholz, K., & Gerhard, A. (2021). Amyloid-PET Positive Patient with bvFTD: Wrong Diagnosis, False Positive Scan, or Co-pathology? *Neurology: Clinical Practice*, *11*(6), e952-e955. https://doi.org/10.1212/CPJ.00000000001049

Published in: Neurology: Clinical Practice

Citing this paper

Please note that where the full-text provided on Manchester Research Explorer is the Author Accepted Manuscript or Proof version this may differ from the final Published version. If citing, it is advised that you check and use the publisher's definitive version.

General rights

Copyright and moral rights for the publications made accessible in the Research Explorer are retained by the authors and/or other copyright owners and it is a condition of accessing publications that users recognise and abide by the legal requirements associated with these rights.

Takedown policy

If you believe that this document breaches copyright please refer to the University of Manchester's Takedown Procedures [http://man.ac.uk/04Y6Bo] or contact uml.scholarlycommunications@manchester.ac.uk providing relevant details, so we can investigate your claim.



Amyloid-PET positive patient with bvFTD: wrong diagnosis, false positive scan, or co-pathology?

Tobias Langheinrich MD^{1,2}, Christopher Kobylecki PhD^{2,3}, Matthew Jones MD^{1,2}, Jennifer C Thompson PhD^{1,2}, Julie S Snowden PhD^{1,2}, Rainer Hinz PhD², Stuart Pickering-Brown PhD², David Mann PhD², Federico Roncaroli PhD², Karl Herholz MD², Alex Gerhard MD^{2, 4}

¹Cerebral Function Unit, Manchester Centre for Clinical Neurosciences, Salford Royal NHS Foundation Trust, Salford, UK
²Division of Neuroscience and Experimental Psychology, School of Biological Sciences, University of Manchester, Manchester, UK and Manchester Centre for Clinical Neuroscience, Salford Royal NHS Foundation Trust, Salford, UK.
³Department of Neurology, Manchester Centre for Clinical Neurosciences, Salford Royal NHS Foundation Trust, Salford, UK
⁴Departments of Geriatric Medicine and Nuclear Medicine, University of Duisburg-Essen, Germany

Search terms: [26] Alzheimer's disease, [29] Frontotemporal dementia, [38] Assessment of cognitive disorders/dementia, [122] PET, [111] Diagnostic test assessment

Submission Type: Clinical/Scientific Note

Title character count: 95 Number of Tables: 1 Number of Figures: 1 Word Count of Paper: 822 Number of references: 8

Corresponding Author:

Dr Tobias Langheinrich Cerebral Function Unit Manchester Centre for Clinical Neurosciences Salford Royal NHS Foundation Trust Salford M6 8HD Email: tobias.langheinrich@manchester.ac.uk

Tel. 44-(0)161-206-2561 Fax 44-(0)161-206-0388

Christopher Kobylecki <u>Christopher.Kobylecki@manchester.nhs.uk</u> Matthew Jones <u>Matthew.Jones@manchester.nhs.uk</u> Jennifer Thompson <u>Jennifer.Thompson@manchester.ac.uk</u> Julie Snowden <u>Julie.Snowden@manchester.ac.uk</u> Rainer Hinz <u>Rainer.Hinz@manchester.ac.uk</u> Stuart Pickering-Brown <u>SPB@manchester.ac.uk</u> David Mann <u>davidmann1948@hotmail.com</u> Federico Roncaroli <u>Federico.Roncaroli@manchester.ac.uk</u> Karl Herholz <u>Karl.Herholz@manchester.ac.uk</u> Alex Gerhard <u>Alex.Gerhard@manchester.ac.uk</u>

Financial disclosures:

- Dr Langheinrich reports no disclosures.
- Dr Kobylecki reports no disclosures.
- Dr Jones reports no disclosures.
- Dr Thompson reports no disclosures.
- Dr Snowden reports no disclosures.
- Dr Hinz reports no disclosures.
- Dr Pickering-Brown reports no disclosures.
- Dr Mann reports no disclosures.
- Dr Roncaroli reports no disclosures.
- Dr Herholz reports no disclosures.
- Dr Gerhard reports no disclosures.

Practical Implications

"Positive amyloid PET does not exclude FTD pathology in the diagnostic workup of dementia patients"

CASE REPORT

A 65-year-old man was referred to a local memory clinic with memory complaints but clinical assessment found no abnormalities. When he presented two years later to our clinic social disinhibition, reduced empathy, poor judgment and hoarding had become obvious. He showed no insight. He had ischemic heart disease and was on preventive treatment. His mother died aged 97 suffering from dementia. Neurological examination was normal. During neuropsychological examination he exhibited verbal and behavioral disinhibition, inattention, emotional blunting and unconcern. He had prominent difficulties in abstraction, set shifting and sequencing with significant impact on memory tests (table1). A clinical diagnosis of behavioral variant FTD (bvFTD) was made. MRI (figure A) showed right more than left-sided temporal atrophy, bilateral frontal and milder parietal atrophy. Fluorodeoxyglucose (FDG)-PET (figure B) demonstrated fronto-temporal hypometabolism. Metabolism in the posterior cingulate was normal. He was homozygous for the *APOE* ε 4 allele and negative for the *C9orf72* expansion and mutations in *MAPT*, *GRN*, *PSEN1*, and *APP*. [18F]-Florbetapir PET (figure C) revealed increased tracer binding in all cortical regions corresponding to a centiloid value of 74%.

Over the subsequent 3 years his behavior deteriorated (table1) and formal neuropsychological assessment was no longer possible. He became incontinent without concern, developed grasp reflexes, and parkinsonism. He died aged 74 years, 9 years after clinical onset.

The brain showed considerable atrophy, neuronal loss and gliosis in the temporal neocortex and amygdala with sparing of the hippocampus. Features were less prominent in the frontal cortex. The basal ganglia showed severe compromise of perforating arteries with calcification. The globus pallidus showed a lacunar infarct. All neocortical regions and subcortical grey matter contained diffuse subpial and perivascular amyloid plaques but fewer neuritic and cored plaques. The occipital cortex showed a few cored plaques and severe amyloid angiopathy which was mild elsewhere, affecting mostly leptomeningeal vessels. Tau-related pathology was severe in CA1 and CA2 sectors and entorhinal cortex; the neocortex only showed few pre-tangles and tangles, scattered threads and deposits in a few neuritic plaques with more prominent changes in the temporal and parietal lobes. A few tau deposits in neurons and subpial astrocytes were seen in the basal ganglia. Abnormal TDP-43 deposits consisted of neuronal cytoplasmic inclusions and dystrophic neurites (DN), which showed similar density in the hippocampus (dentate gyrus) and amygdala while DN were more prominent in the temporal neocortex. TDP-43 related pathology was noticeable but milder in the frontal neocortex (figures 1D-H). Pathological features were in keeping with FTLD-TDP type A, Braak neurofibrillary tangle stage 2, (0-6) [1], CERAD neuritic plaque score B (sparse) [1], Thal phase 5 (Aβ plaque score 0-5) [1], Braak synuclein stage 0 and severe small vessel disease in the basal ganglia. LATE-NC stage 3 was considered in the differential diagnosis but felt to be unlikely given, the extent of TDP-43 in the temporal and frontal neocortex, mild AD changes, absence of hippocampal sclerosis and lacunar infarcts being uncommon.

DISCUSSION

As we previously reported [2], this patient presented with a clinical and neuropsychological syndrome of bvFTD, but further investigations revealed conflicting results (MRI brain and FDG-PET in support, Florbetapir-PET against). We now report autopsy findings showing co-existent TDP-43 type A and AD pathologies and cerebrovascular disease in the context of *APOE* ϵ 4 homozygosity.

Amyloid-PET imaging is becoming a standard clinical investigation. Recent studies [3] document a frequent change of the clinical diagnosis when PET findings and clinical diagnosis appear to be incongruent. A diagnosis of bvFTD may be changed to AD when amyloid-PET is positive, a decision supported by cases diagnosed with bvFTD but found to have AD at post-mortem [4]. There may, however, be coexistent-pathology or the scan report could be wrong (e.g. incorrect interpretation of off-target binding [5]). Patients with genetic or autopsy proven FTD are often "amyloid-positive" in CSF or PET or show amyloid pathology at post-mortem [6]. In patients with a clinical diagnosis of FTD who are APOE ε4 carriers, amyloid-PET scan is positive in 19% at age 60 and 43% at age 80 [7]. Using an evidence-based approach [4] our patient's probability of having AD given a positive amyloid-PET, low pre-PET clinical probability of AD, his age and APOE £4 positivity is only 0.2. Our patient's load of AD neuropathological change was associated in 60% of patients in the National Alzheimer's Coordinating Center Data Set with a CDR sum of boxes score=0 but 12% had a CDR sum of boxes score>12 [1] demonstrating the variable clinicopathological relationships. According to the Vascular cognitive impairment neuropathology guidelines [8] there was <45% predictive probability that vascular pathology contributed to his cognitive impairment given his age. Whilst the finding of TDP-43 type A pathology raises the question of LATE-NC, his clinical phenotype, age, MRI brain, FTD-PET and distribution and severity of TDP-43 pathology were in keeping with FTLD. This case emphasizes the importance of integrating clinical evaluation, patterns of brain atrophy and FDG-PET hypometabolism, potential genetic etiologies, pre-test probability of amyloid positivity and variability of clinico-pathological relationships before final diagnosis.

Appendix 1 – Authors

Name	Location	Role	Contribution		
Tobias Langheinrich,	Cerebral Function	Consultant	Design and		
MD	Unit, Manchester	neurologist	conceptualization of		
			case report, data		
			collection and		
			analysis, drafted the		
			manuscript for		
			intellectual content		
Dr Kobylecki, PhD	Manchester Centre	Consultant	Acquisition and		
	for Clinical	neurologist	interpretation of data;		
	Neurosciences		drafting and revision		
			of manuscript		
Dr Jones, MD	Cerebral Function	Consultant	Interpreted the data;		
	Unit, Manchester	neurologist	revised the		
			manuscript for		
			intellectual content		
Dr Thompson, PhD	Cerebral Function	Consultant	Interpreted the data;		
	Unit, Manchester	neuropsychologist	revised the		
			manuscript for		
			intellectual content		
Dr Snowden, PhD	Cerebral Function	Professor of	Acquisition and		
	Unit, Manchester	neuropsychology	interpretation of data;		
			drafting and revision		
			of manuscript		
Dr Hinz, PhD	University of	Senior lecturer in	Acquisition and		
	Manchester	functional imaging	interpretation of data;		
			revised the		
			manuscript for		
			intellectual content		
Dr Pickering-Brown,	University of	Professor of	Acquisition and		
PhD	Manchester	neurogenetics	interpretation of data;		
			revised the		
			manuscript for		
			intellectual content		

Dr Mann, PhD	University of	Professor of	Acquisition and	
	Manchester	neuropathology	interpretation of data;	
			drafting and revision	
			of manuscript	
Dr Roncaroli, PhD	University of	Clinical chair in	Acquisition and	
	Manchester	neuropathology	interpretation of data;	
			drafting and revision	
			of manuscript	
Dr Herholz, MD	University of	Professor in clinical	Acquisition and	
	Manchester	neuroscience	interpretation of data;	
			drafting and revision	
			of manuscript	
Dr Gerhard, MD	University of	Consultant	Acquisition and	
	Duisburg- Essen,	neurologist	interpretation of data;	
	Germany		drafting and revision	
			of manuscript	

Acknowledgements: This case is held by The Manchester Brain Bank, which is part of the Brains for Dementia Research program, jointly funded by Alzheimer's Research UK and Alzheimer's Society.

We are grateful to the family for the decision to donate the patient's brain.

References

- Hyman BT, Phelps CH, Beach TG, et al. National Institute on Aging-Alzheimer's Association guidelines for the neuropathologic assessment of Alzheimer's disease. Alzheimers Dement. 2012 Jan;8(1):1-13.
- Kobylecki C, Langheinrich T, Hinz R, et al. 18F-florbetapir PET in patients with frontotemporal dementia and Alzheimer disease. J Nucl Med. 2015 Mar;56(3):386-391
- de Wilde A, van der Flier WM, Pelkmans W. Association of Amyloid Positron Emission Tomography With Changes in Diagnosis and Patient Treatment in an Unselected Memory Clinic Cohort: The ABIDE Project. JAMA Neurol. 2018 Jun 11. E1-9
- 4. Perry DC, Brown JA, Possin KL, et al. Clinicopathological correlations in behavioural variant frontotemporal dementia. Brain. 2017 Dec 1;140(12):3329-3345
- Bergeron D, Ossenkoppele R, Jr Laforce R. Evidence-based Interpretation of Amyloid-β PET Results: A Clinician's Tool. Alzheimer Dis Assoc Disord. 2018 Jan-Mar;32(1):28-34
- Tan RH, Kril JJ, Yang Y, et al. Assessment of amyloid β in pathologically confirmed frontotemporal dementia syndromes. Alzheimers Dement (Amst). 2017 May 29;9:10-20
- Ossenkoppele R, Jansen WJ, Rabinovici GD, et al. Prevalence of amyloid PET positivity in dementia syndromes: a meta-analysis. JAMA. 2015 May 19;313(19):1939-1949
- Skrobot OA, Attems J, Esiri M, et al. Vascular cognitive impairment neuropathology guidelines (VCING): the contribution of cerebrovascular pathology to cognitive impairment. Brain. 2016;139(11):2957-2969

9 Langheinrich

Figure

MRI brain, FDG-PET brain, Florbetapir PET, and histological slides with amyloid, tau and TDP pathology

A: MR and PET scans were obtained 3 years after clinical diagnosis. Coronal T1 MRI (in radiological orientation) showing right more than left temporal, bilateral frontal and milder parietal atrophy. B: color coded 3-dimensional stereotactic surface projection (3D-SSP) maps of FDG-PET demonstrating fronto-temporal hypometabolism and preservation of posterior cingulate/precuneus (color bar indicating z-values of hypometabolism,top: medial projection, bottom: lateral projection; R: right hemisphere, L: left hemisphere). C: standardized uptake value ratios (SUVR) compared to cerebellum of Florbetapir PET revealing increased tracer binding in all cortical regions. D: the fusiform gyrus shows severe atrophy (haematoxylin-eosin, x20); E: Aβ peptide positive diffuse and neuritic plaques are shown in the occipital grey matter (immunoperoxidase, x20). F: neurofibrillary tangles and neuropil threads in the entorhinal cortex (immunoperoxidase, phosphorylated tau, x20). G: TDP43 inclusions are documented in the dentate gyrus of hippocampus (immunoperoxidase, x40) and H: frontal lobe (immunoperoxidase, x40).

Table

Time points in months and age of patient when neuropsychological tests were performed; raw scores and z-scores of forward and reverse digit span, MMSE, animal and FAS fluency; note decline in fluency, MMSE and reverse digit span with maintained forward digit span; ¹https://doi.org/10.4306/pi.2014.11.1.39; ²https://doi.org/10.1186/1471-2318-5-7; ³https://doi.org/10.1093/arclin/14.2.167; ⁴locally developed visual episodic memory test: mean (SD): Immediate recall: 10(0.8); Immediate recognition: 18(1); Delayed recall: 9(1.6); Delayed recognition: 18(0.7); note superior but not normal recognition performance; ⁵locally developed delayed face recall and recognition test; superior but not normal recognition; of note patient was distracted by 'choice' figures and made frequent references to his personal relationship to them; also patient had difficulty recognizing faces on the face identification part of the test; ⁶locally developed verbal episodic memory test; striking features of patient's recall included misconstruction errors, intrusion errors, interference between the stories and a tendency to relate the story to his personal experience; note better cued than free recall; following a delay cued recall was similar; of note during the delayed performance the patient was distracted by his mobile phone, making comments about his mobile phone throughout.

Time point (age)	0 months (67)	14 months (68)	19 months (68)	27 months (69)	39 months (70)
Digit span forward (f)	f 7 (-0.23)	f 7 (-0.23)	f 6 (-0.63)	f 6 (-0.63)	f 6 (-0.63)
Digit span reverse (r) ¹	r 3 (-1.56)	r 4 (-0.92)	r 4 (-0.92)	r unable	r unable
Raw score (z-score)					
MMSE ²	26/30 (-1.3)	27/30 (-0.8)	20/30 (-4.3)	14/30 (-7.3)	17/30 (-5.7)
Raw score (z-score)					
Category (animals) fluency	Animals 14 (-0.6)	Animals 11 (-1.3)	Animals 3 (-3.1)		
Letter (FAS) fluency ³	FAS 21 (-1.2)	FAS 20 (-1.3)	FAS 7 (-2.3)		
Raw score (z-score)					
Visual object memory ⁴	Immediate recall 7/20 (-3.8)				
Raw score (z-score)	Immediate recognition 16/20 (-2)				
	Delayed recall 2/20 (-4.4)				
	Delayed recognition 15/20 (-4.3)				
Memory for faces ⁵	Delayed recall 1/10 (7/5-9)				
Raw score (median/range)	Delayed recognition 6/10 (9/9-10)				
Story memory ⁶	Immediate free recall 1/10 (9/9-10)				
Raw score (median/range)	Immediate cued recall 5/10 (10/9-10)				

Delayed free recall 3/10 (9/6-10)		
Delayed cued recall 4/10 (10/8-10)		

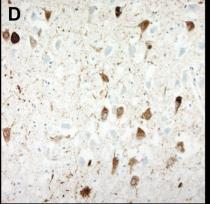

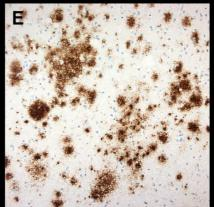

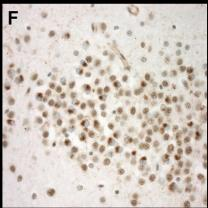

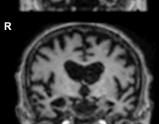

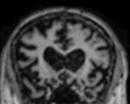

A

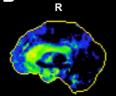

Β





