312450_p001_p010 23-05-2005 14:16 Pagina 1

Soft tissue tumors:

perfusion and diffusion-weighted MR imaging



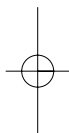

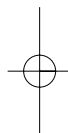

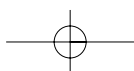

Soft tissue tumors: perfusion and diffusion-weighted MR imaging

PROEFSCHRIFT

ter verkrijging van
de graad Doctor aan de Universiteit Leiden,
op gezag van de Rector Magnificus Dr. D.D. Breimer,
hoogleraar in de faculteit der Wiskunde en
Natuurwetenschappen en die der Geneeskunde,
volgens besluit van het College voor Promoties
te verdedigen op donderdag 30 juni 2005
te klokke 14:15 uur

door

Catharina Stoffelina Pieterella van Rijswijk
geboren te Haarlem
in 1973

PROMOTIECOMMISSIE

Promotores: Prof. dr. J.L. Bloem
Prof. dr. A.H.M. Taminiau

Referent: Prof. dr. A.M. De Schepper (Universiteit Antwerpen, België)

Overige leden: Prof. dr. P.C.W. Hogendoorn
Prof. dr. R.A.E.M. Tollenaar
Dr. F. van Coevorden
Prof. dr. B.B.R. Kroon
Dr. M.J.A. Smid-Geirnaardt

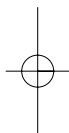

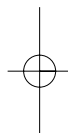

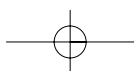

© C.S.P. van Rijswijk, Leiden, The Netherlands. All rights preserved. No parts of this publication may be reproduced or transmitted in any form or by any means, electronic or mechanical, including photocopy, recording, or any information storage and retrieval system, without prior written permission of the author.

Printed by De Kempenaer, Oegstgeest.

ISBN 9-9019576-9

Publication of this thesis was financially supported by Stichting Imago and Schering Nederland B.V.



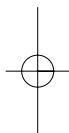

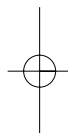

Aan mijn ouders





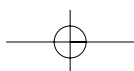

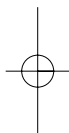

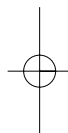

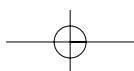

CONTENTS

Chapter 1	General introduction	11
Chapter 2	Imaging techniques for soft tissue sarcomas: emphasis on the role in differential diagnosis, tumor grading and monitoring therapy effects	17
Chapter 3	Synovial sarcoma: dynamic contrast-enhanced MR imaging features	29
Chapter 4	Value of dynamic contrast-enhanced MR imaging in diagnosing and classifying peripheral vascular malformations	41
Chapter 5	Soft tissue tumors: value of static and dynamic Gd-DTPA-enhanced MR imaging in predicting malignancy	59
Chapter 6	Diffusion-weighted MR imaging in the characterization of soft tissue tumors	85
Chapter 7	Dynamic contrast-enhanced MR imaging in monitoring response to isolated limb perfusion in high-grade soft tissue sarcoma - preliminary results	99
Chapter 8	Surveillance imaging of soft tissue sarcoma and aggressive fibromatosis	118
Chapter 9	Summary and General conclusion Samenvatting en Algemene conclusie Curriculum Vitae	135

