

## Review

C D Andela and others

MRI studies in Cushing's syndrome

173:1

R1–R14

## MECHANISMS IN ENDOCRINOLOGY

# Cushing's syndrome causes irreversible effects on the human brain: a systematic review of structural and functional magnetic resonance imaging studies

Cornelie D Andela<sup>1,2</sup>, Femke M van Haalen<sup>1</sup>, Oskar Ragnarsson<sup>3</sup>,  
Eleni Papakokkinou<sup>3</sup>, Gudmundur Johannsson<sup>3</sup>, Alicia Santos<sup>4</sup>, Susan M Webb<sup>4</sup>,  
Nienke R Biermasz<sup>1,2</sup>, Nic J A van der Wee<sup>2,5</sup> and Alberto M Pereira<sup>1,2</sup>

<sup>1</sup>Department of Medicine, Division of Endocrinology and Center for Endocrine Tumors, Leiden University Medical Center, Leiden, The Netherlands, <sup>2</sup>Leiden Institute for Brain and Cognition, Leiden, The Netherlands, <sup>3</sup>Department of Endocrinology Diabetes and Metabolism, Sahlgrenska University Hospital and Sahlgrenska Academy, University of Gothenburg, Gothenburg, Sweden, <sup>4</sup>Endocrinology/Medicine Departments, Hospital Sant Pau, Centro de Investigación Biomédica en Red de Enfermedades Raras (CIBER-ER, Unidad 747), ISCIII, IIB-Sant Pau, Universitat Autònoma de Barcelona (UAB), Barcelona, Spain, <sup>5</sup>Department of Psychiatry, Leiden University Medical Center, Leiden, The Netherlands

Correspondence  
should be addressed  
to C D Andela  
**Email**  
[c.d.andela@lumc.nl](mailto:c.d.andela@lumc.nl)

## Abstract

**Background:** Cushing's syndrome (CS) is characterized by excessive exposure to cortisol, and is associated with both metabolic and behavioral abnormalities. Symptoms improve substantially after biochemical cure, but may persist during long-term remission. The causes for persistent morbidity are probably multi-factorial, including a profound effect of cortisol excess on the brain, a major target area for glucocorticoids.

**Objective:** To review publications evaluating brain characteristics in patients with CS using magnetic resonance imaging (MRI).

**Methods:** Systematic review of literature published in PubMed, Embase, Web of Knowledge, and Cochrane databases.

**Results:** Nineteen studies using MRI in patients with CS were selected, including studies in patients with active disease, patients in long-term remission, and longitudinal studies, covering a total of 339 unique patients. Patients with active disease showed smaller hippocampal volumes, enlarged ventricles, and cerebral atrophy as well as alterations in neurochemical concentrations and functional activity. After abrogation of cortisol excess, the reversibility of structural and neurochemical alterations was incomplete after long-term remission. MRI findings were related to clinical characteristics (i.e., cortisol levels, duration of exposure to hypercortisolism, current age, age at diagnosis, and triglyceride levels) and behavioral outcome (i.e., cognitive and emotional functioning, mood, and quality of life).

**Conclusion:** Patients with active CS demonstrate brain abnormalities, which only partly recover after biochemical cure, because these still occur even after long-term remission. CS might be considered as a human model of nature that provides a keyhole perspective of the neurotoxic effects of exogenous glucocorticoids on the brain.

*European Journal of  
Endocrinology*  
(2015) **173**, R1–R14

## Introduction

Cushing's syndrome (CS) is a rare clinical syndrome characterized by excessive endogenous exposure to cortisol due to various etiologies. The majority of patients have adrenocorticotropin (ACTH)-producing pituitary tumors (i.e., Cushing's disease (CD)); other causes include adrenal tumors or ectopic ACTH-secreting tumors. CS manifests all characteristic features of excessive stress hormone exposure, i.e. psychopathology, gonadal dysfunction, hirsutism, abnormal (central) fat distribution, thin skin with easy bruisability, hypertension, muscle weakness, and osteoporosis (1). Patients are treated with surgery, and in case surgical remission is not obtained, radiotherapy and/or with medical treatment (2). Although symptoms improve substantially after biochemical cure, cardiovascular morbidity and mortality remained elevated (3, 4, 5). Furthermore, despite long-term remission, patients with CS report impaired quality of life (6), higher prevalence of psychopathology, and demonstrated impairments in cognitive functioning (7, 8). It is likely that the causes for persistent morbidity are multi-factorial, including intrinsic imperfections of surgical or endocrine replacement therapy; the impact of living with a chronic disease in addition to the irreversible effects of cortisol excess on the CNS during remission may affect personality, behavior, and metabolism, which cannot be neglected. Although the attention for the presence of psychopathology and impairments in cognitive functioning in patients with active, as well as remitted CS is self-evident, the number of studies evaluating brain structures and activity in patients with CS has been rather limited.

The detrimental effects of hypercortisolism, such as in CS, on the human brain were first highlighted in autopsy reports, describing a lighter brain and enlarged ventricles in deceased CS patients (9). The first *in vivo* studies in the human evaluating these brain characteristics were performed in patients with CS using pneumoencephalography. Momose *et al.* (10) used pneumoencephalography in 31 patients with CD, and demonstrated cerebral cortical atrophy in 90% of the patients and cerebellar cortical atrophy in 74% of the patients compared with normal references derived from the literature. The introduction of the magnetic resonance imaging (MRI) scanner in 1977 enabled the assessment of brain volumes and brain structures more accurately and in more detail. Starkman *et al.* (11) were the first to report on hippocampal volumes obtained from routine pituitary MRI diagnostics of patients with active CS, and compared these with healthy control data derived from the literature. Hippocampal volume was

decreased during active CS, but a partial recovery could be observed after successful treatment (12, 13). However, new imaging techniques are emerging that enable to better evaluate brain structures and functioning.

The aim of this study was to systematically review the literature on structural and functional changes in the brain identified with (MRI) in patients with CS. The secondary aim was to review potential associations between brain characteristics and disease status, cognitive functioning, psychopathology, and general well-being.

## Methods

### Search strategy and data extraction

The following electronic databases were searched: PubMed, Embase, Web of Knowledge, and Cochrane. The search was performed on August 5, 2014. We composed a search strategy focusing on MRI studies in patients with CD and CS (see Supplement 1 for the complete search strategy, see section on supplementary data given at the end of this article). Studies on patients with CS due to the use of exogenous corticosteroids were excluded. Data extraction and eligibility were assessed by two independent investigators (C D Andela and A M Pereira). Inconsistencies were resolved by consensus. All references were checked for additional papers. The following data were extracted: i) sample size, ii) gender distribution, iii) mean age of included patients, iv) disease status (active/remission), v) estimated duration of exposure to hypercortisolism, vi) methods used, and vii) results.

### Quality assessment

Due to different designs and methods in the studies that were identified, it was not possible to use a pre-existing quality assessment tool. Therefore, we formulated a quality assessment list adapted from the list used in a systematic review on neuroimaging studies in patients with multiple sclerosis (14). Sixteen items were defined: clear study objective, inclusion/exclusion criteria, population demographics, diagnostic criteria and/or remission criteria, estimation of disease duration, composition of patient group (i.e., heterogeneous or homogenous regarding to origin of CS (pituitary-adrenal) and disease status (active-remission)), sample size, design (retrospective assessment based on scans obtained from routine pituitary evaluation, or prospective or cross-sectional), inclusion of a control group assessed in the same

|        |                       |                                   |       |    |
|--------|-----------------------|-----------------------------------|-------|----|
| Review | C D Andela and others | MRI studies in Cushing's syndrome | 173:1 | R3 |
|--------|-----------------------|-----------------------------------|-------|----|

**Table 1** List of criteria used for the quality assessment.

|    |   |   |
|----|---|---|
| 1  | Research objective  | Yes = 1/no = 0  |
| 2  | Inclusion/exclusion criteria  | Yes = 1/no = 0  |
| 3  | Population demographics (at least gender, age, and education <sup>a</sup> ) | Yes = 1/no = 0  |
| 4  | Diagnostic criteria and/or remission criteria                               | Yes = 1/no = 0  |
| 5  | Estimation of disease duration  | Yes = 1/no = 0  |
| 6  | Composition of patient groups   | Heterogeneous (CS/CD) = 0<br>Homogenous CS-CD = 1                         |
| 7  |   | Heterogeneous (active/remission) = 0<br>Homogenous (active-remission) = 1 |
| 8  | Sample size   | $n < 20 = 0$<br>$n > 20 = 1$  |
| 9  | Design  | Retrospective = 0<br>Prospective = 1<br>Cross-sectional = 1               |
| 10 | Control group included  | No control group = 0<br>Control group = 1<br>Matched control group = 2    |
| 11 | Cognitive measures (including cognitive tasks during fMRI)                  | Yes = 1/no = 0  |
| 12 | Psychological measures  | Yes = 1/no = 0  |
| 13 | Imaging protocol  | Yes = 1/no = 0  |
| 14 | Scanner   | 1T = 1/1.5T = 2/3T = 3  |
| 15 | Strength of effect  | Yes = 1/no = 0  |
| 16 | Multivariate analysis   | Yes = 1/no = 0  |
| 17 | Limitations discussed   | Yes = 1/no = 0  |

<sup>a</sup>Or IQ in case of studies in children.

manner as the patient group, assessment of cognitive and psychological functioning, imaging protocol, scanner type (1T, 1.5T or 3T), strength of effect reported, multivariate analysis, and discussion of limitations. Total individual quality scores ranged from 0 to 20 points (see [Table 1](#)). The quality of each study was assessed by two independent reviewers (C D Andela and A M Pereira) and discrepancies were discussed and resolved by consensus. Total scores were calculated as percentages ('individual total score'/20×100%). The median of the quality scores was 75% and was used as cut-off point, with papers with quality scores ≥75% being considered as high quality papers. Given the low number of studies, studies were not excluded based on the quality assessment ([Table 2](#)).

## Results

### Literature overview

The literature search identified 142 publications, of which 16 were eligible for inclusion. By scanning references of included articles, three articles were added to the selection. Therefore, the final selection consisted of 19 articles including a total number of 339 unique patients ([Table 3](#) and [Fig. 1](#)). This selection consisted of six longitudinal studies, 11 cross-sectional studies, and

two studies using both designs. The majority of the studies used structural MRI ( $n=14$ ), three studies used proton magnetic resonance spectroscopy (H-MRS), and two studies used functional MRI (fMRI). Nine studies combined MRI outcome with the assessment of cognitive functioning. Further information on the MRI techniques, neuropsychological tests, and behavioral measures are provided in the [Supplementary file 2](#), see section on [supplementary data](#) given at the end of this article.

### Quality assessment

The individual quality scores of the studies ranged from 30 to 100%, with a median of 75%. Overall, the more recent articles had higher quality scores, which can partly be explained by the transition from using 1.5T scanners to 3T scanners, and the absence of applying multivariate analysis in the earlier studies. Furthermore, 53% of the studies ( $n=10$ ) included patients with CS of both pituitary and adrenal origin, and approximately half of the studies did not include psychological ( $n=11$ ) and/or cognitive measures ( $n=9$ ).

### Endocrine evaluation

Diagnostic criteria for CS were clearly defined in 13 studies (68%). Five studies (26%) did not describe diagnostic

|               |                       |                                   |       |           |
|---------------|-----------------------|-----------------------------------|-------|-----------|
| <b>Review</b> | C D Andela and others | MRI studies in Cushing's syndrome | 173:1 | <b>R4</b> |
|---------------|-----------------------|-----------------------------------|-------|-----------|

**Table 2** Quality assessment.

|      | 1 | 2 | 3 | 4 | 5 | 6 | 7 | 8 | 9 | 10 | 11 | 12 | 13 | 14 | 15 | 16 | 17 | Individual score | Quality score (%) |
|------|---|---|---|---|---|---|---|---|---|----|----|----|----|----|----|----|----|------------------|-------------------|
| (11) | 1 | 1 | 1 | 1 | 1 | 0 | 1 | 0 | 0 | 0  | 1  | 0  | 1  | 2  | 1  | 0  | 1  | 12               | 60                |
| (12) | 1 | 1 | 0 | 1 | 1 | 1 | 1 | 1 | 1 | 0  | 0  | 0  | 1  | 2  | 1  | 1  | 1  | 14               | 70                |
| (23) | 1 | 1 | 0 | 1 | 0 | 0 | 1 | 0 | 1 | 1  | 0  | 0  | 1  | 2  | 1  | 0  | 1  | 11               | 55                |
| (24) | 1 | 1 | 0 | 1 | 0 | 0 | 1 | 0 | 1 | 1  | 0  | 0  | 1  | 2  | 1  | 0  | 0  | 10               | 50                |
| (20) | 1 | 0 | 0 | 0 | 0 | 1 | 1 | 1 | 0 | 1  | 0  | 0  | 0  | 0  | 1  | 0  | 0  | 6                | 30                |
| (15) | 1 | 1 | 0 | 1 | 0 | 1 | 1 | 1 | 1 | 1  | 0  | 0  | 1  | 2  | 1  | 0  | 1  | 13               | 65                |
| (13) | 1 | 1 | 0 | 1 | 1 | 1 | 1 | 1 | 1 | 0  | 1  | 1  | 1  | 2  | 1  | 1  | 0  | 15               | 75                |
| (27) | 1 | 1 | 1 | 1 | 1 | 0 | 1 | 0 | 1 | 2  | 1  | 1  | 1  | 2  | 1  | 0  | 1  | 16               | 80                |
| (30) | 1 | 1 | 1 | 1 | 1 | 1 | 1 | 1 | 1 | 0  | 1  | 1  | 1  | 2  | 1  | 1  | 1  | 17               | 85                |
| (21) | 1 | 1 | 0 | 1 | 1 | 1 | 1 | 1 | 1 | 0  | 0  | 1  | 1  | 2  | 1  | 1  | 1  | 15               | 75                |
| (26) | 1 | 1 | 1 | 1 | 1 | 0 | 1 | 0 | 1 | 1  | 1  | 0  | 1  | 3  | 1  | 1  | 1  | 16               | 80                |
| (17) | 1 | 1 | 1 | 1 | 1 | 0 | 0 | 1 | 1 | 2  | 1  | 0  | 1  | 3  | 1  | 1  | 1  | 17               | 85                |
| (33) | 1 | 1 | 1 | 1 | 1 | 1 | 1 | 0 | 1 | 0  | 0  | 0  | 1  | 1  | 1  | 1  | 1  | 13               | 65                |
| (25) | 1 | 1 | 1 | 1 | 1 | 0 | 1 | 1 | 1 | 1  | 0  | 1  | 1  | 3  | 1  | 1  | 1  | 17               | 85                |
| (22) | 1 | 1 | 1 | 1 | 1 | 1 | 1 | 1 | 1 | 2  | 1  | 1  | 1  | 3  | 1  | 1  | 1  | 20               | 100               |
| (18) | 1 | 1 | 1 | 1 | 1 | 0 | 1 | 0 | 1 | 2  | 0  | 0  | 1  | 3  | 1  | 0  | 1  | 15               | 75                |
| (16) | 1 | 1 | 1 | 1 | 1 | 0 | 0 | 1 | 1 | 2  | 1  | 0  | 1  | 3  | 1  | 1  | 1  | 17               | 85                |
| (19) | 1 | 1 | 1 | 1 | 1 | 0 | 1 | 1 | 1 | 2  | 1  | 1  | 1  | 3  | 1  | 0  | 1  | 18               | 90                |
| (29) | 1 | 1 | 1 | 1 | 1 | 1 | 1 | 1 | 1 | 2  | 1  | 1  | 1  | 3  | 1  | 1  | 1  | 20               | 100               |

The 17 quality items were scored following the criteria listed in Table 1. Bold, quality score  $\geq 75\%$ .

criteria, but mentioned criteria of remission (15, 16, 17, 18, 19). One study did neither describe diagnostic nor remission criteria (20).

Described diagnostic criteria were clinical features (truncal obesity, skin and muscle arthropathy, moon facies) (11, 12, 13, 21), elevated urinary free cortisol (UFC) (11, 12, 13, 21, 22, 23, 24, 25, 26, 27, 28, 29), elevated cortisol secretion rates (11, 12, 13, 21, 23, 24, 25, 30), elevated midnight salivary cortisol (29, 31), absence of blunted circadian rhythm of cortisol secretion (11, 12, 13, 21, 26, 27, 30, 32, 33), elevated ACTH levels (in CD only) (12, 13, 21, 23, 24), lack of suppression after low dose dexamethasone ((1 mg) (22, 25, 29, 33), (2 mg) (12, 13, 21), dose not mentioned (23, 24)) or 50% suppression after high dose (8 mg) (12, 13, 21), and abnormal response to corticotropin releasing hormone (CRH) (30).

Described remission criteria were normal UFC (15, 16, 17, 18, 19), adrenal insufficiency, morning cortisol suppression after low dose dexamethasone overnight (1 mg) (17, 18, 19), or  $<30$  mg hydrocortisone/day (15).

All studies (except four (15, 20, 23, 24)) reported on the estimated duration of hypercortisolism, which was based on patient's history and old photographs. In studies that included pediatric patients with CS, the onset of decreased growth velocity was used (26, 27). The mean estimated duration of hypercortisolism ranged from 2.6 to 7.9 years.

### MRI outcome in patients with active CS

The first studies evaluating brain volume with MRI in patients with active CS used MRI scans obtained from routine pituitary evaluation. In 1992, Starkman *et al.* (11) reported hippocampal volume to be outside the 95% CI of healthy control data derived from the literature in 27% of the patients (total sample size  $n=12$ ). In a larger cohort ( $n=63$ ), patients with CS were reported to have more brain atrophy compared with controls (Fig. 2) (20). In agreement, Bourdeau *et al.* (15) demonstrated that patients with active CS had increased third ventricle diameter, bicaudate diameter, and cerebral atrophy, compared with control patients with no sellar tumors. A recent study has found smaller grey matter volumes of the bilateral cerebellum in patients with active CS compared with controls (19). When investigating the effect of CS on the developing brain, children with CS were found to have smaller cerebral volumes, larger ventricles and smaller amygdala than controls (27).

Khia *et al.* (23) used H-MRS, a non-invasive tool that can be used to evaluate changes in cerebral metabolites. The patients with active CS had decreased ratios of creatine and phosphocreatine ratios (markers of energy metabolism) and decreased choline-containing compounds (a membrane marker) in frontal and thalamic areas, indicating persistent alterations in the cholinergic system (23).

**Table 3** Study characteristics of MRI studies in patients with CS.

| References              | n                 | Gender<br>(m/f) | Age<br>(mean $\pm$ s.d.) | Active/<br>treated   | Estimated<br>duration of<br>hypercortisolism | Procedure<br>and method  | Evaluated<br>brain areas  | Outcomes  |
|-------------------------|-------------------|-----------------|--------------------------|--|--|--|---|---|
| Cross-sectional<br>(11) | 12                | 2/10            | 37.3 $\pm$ 13.95         | 9 active CD<br>3 active CS<br>1 healthy control  | Range 1–4 years                              | 1.5T MRI scans obtained from routine pituitary MRI<br>Volumes were manually traced and digitally calculated<br>Neuropsychological tests: WMS, WAIS   | Dentate gyrus.<br>Hippocampus proper, subiculum   | HFV of 27% of the patients fell outside the 95% CI for normal subjects. An association was found between reduced HFV and verbal learning and memory tasks. HFV was negatively correlated with plasma cortisol levels.   |
| (23)                    | 13                | 0/13            | Mean: 42.0 (range 21–64) | 6 active CD<br>7 active CS<br>40 healthy controls  | NA   | 1.5T MRI<br>H-MRS<br>Metabolites were quantified   | 2 cm <sup>3</sup> localized in the thalamic, frontal and temporal area of the left hemisphere | Patients demonstrated a decrease in Cho/Cr ratio in frontal and thalamic areas. Patients with CS demonstrated a larger reduction, compared with patients with CD.   |
| (20)                    | 63                | 48/15           | NA                       | 63 active CD<br>63 controls with non-ACTH producing sellar pathology, age and gender matched                           | NA   | CT/MRI obtained during treatment period<br>Atrophy was rated   | Whole brain   | CD patients demonstrated more atrophy than controls. After stratifying for age and years of disease, no differences were found between patients and control when they were older than 60 years, or when disease duration was shorter than 1 years or between 4 and 5 years. |
| (15) <sup>a</sup>       | 36/2 <sup>b</sup> | 9/29            | 41.3 $\pm$ 12.0          | 21 active CD<br>17 active CS<br>18 controls with non-ACTH producing sellar tumors<br>20 controls with no sellar tumors | NA   | CT and/or MRI obtained from routine pituitary evaluation<br>Measurement of diameters and subjective estimation of degree of cerebral atrophy   | Third ventricle<br>Bicaudate<br>Whole brain   | Third ventricle diameter, bicaudate diameter, and the subjective evaluation of brain atrophy were increased in patients compared with controls.   |
| (27) <sup>a</sup>       | 11                | 5/6             | 12.1 $\pm$ 3.4           | 10 active CD<br>1 active CS<br>10 healthy age- and gender-matched controls   | 4.4 $\pm$ 1.2                                | 1.5T MRI<br>Volumes were manually traced and quantified<br>Total cerebral volume was quantified automatically<br>Neuropsychological tests: PANESS, WISC, WAIS, CVLT-C, Woodstock-Johnson Psychoeducational Battery-R: test achievement<br>Psychological assessment: BASC<br>3T fMRI<br>Face Memory Task<br>BOLD signal | Cerebrum, ventricles, temporal lobe, hippocampus, amygdala                                    | CS had smaller total cerebral volumes, larger ventricles and smaller amygdala volumes, HV was smaller, but not significant compared with controls.  |
| (26)                    | 12                | 4/8             | 13.5 $\pm$ 2.9           | 10 active CD<br>2 active CS<br>22 healthy controls   | Mean 2.6 years (range 1–4.5)                 |  | Amygdala<br>Anterior<br>hippocampus   | Patients demonstrated increased activation in the left amygdala and right anterior hippocampus in response to successful encoding compared to controls.   |

Table 3 Continued

| References | n               | Gender (m/f) | Age (mean $\pm$ s.d.) | Active/<br>treated  | Estimated<br>duration of<br>hypercortisolism | Procedure<br>and method   | Evaluated<br>brain areas   | Outcomes   |
|------------|-----------------|--------------|-----------------------|---|--|---|--|--|
| (25)       | 21              | 4/17         | 34.4 $\pm$ 14.9       | 20 active CD<br>1 active CS<br>21 healthy controls  | 32.4 $\pm$ 23.7 months                       | 3T fMRI<br>Facial emotion perception test<br>BOLD signal  | Hippocampus<br>Amygdala<br>Whole brain   | Patients had less activation in the left anterior superior temporal gyrus, and higher activation in the frontal, medial, and subcortical regions. Elevated activation of the left middle frontal and lateral posterior pulvinar areas was positively correlated with accuracy in emotion identification. |
| (17)       | 33              | 6/27         | 44.8 $\pm$ 11.8       | 7 active CD<br>4 active CS<br>18 remission CD<br>4 remission CS<br>Average duration of remission: 7.3 $\pm$ 2.4 years<br>34 healthy age-, gender-, education-matched controls | 5.5 $\pm$ 3.7 years                          | 3T MRI<br>Volumes were automatically segmented and measured<br>Neuropsychological tests: RAVLT, ROCF  | Hippocampus<br>Cortical GM<br>Subcortical GM   | No differences in HV between CS and controls. Patients with severe memory impairment showed smaller HV than controls. Total GM and cortical GM were decreased in CS patients. Subcortical GM was only reduced in patients with severe memory impairment.   |
| (22)       | 25              | 4/21         | 45 $\pm$ 8            | 25 CD remission, Average duration of remission: 11.2 $\pm$ 8.2 year<br>25 healthy age-, gender-, education-matched controls   | 7.9 $\pm$ 7.9 years                          | 3T MRI<br>Harvard-oxford cortical and sub-cortical structural atlases were used to create a mask<br>Psychological and cognitive measures: MADRS, IDS, BAI, FQ, AS, IS, CFQ<br>Physical questionnaire: CSI | Hippocampus, amygdala, ACC<br>Whole brain  | Patients demonstrated smaller GM volumes of the ACC and greater GM volumes of the left posterior lobe, compared with controls. Differences in GM were not associated with psychological-, cognitive-, or clinical measures.  |
| (18)       | 18 <sup>c</sup> | 3/15         | 44.8 $\pm$ 12.5       | 15 remission CD<br>3 remission CS<br>Average duration of remission: 8.5 $\pm$ 3.2 years<br>18 age-, education matched healthy controls  | 4.7 $\pm$ 2.6 years                          | 3T MRI<br>H-MRS<br>Measurement of metabolic peaks   | Hippocampus head   | Patients showed decreased NAA levels in the hippocampi, and increased levels of Glx.   |
| (29)       | 22 <sup>d</sup> | 4/18         | 42.42 $\pm$ 7.33      | 22 remission CD<br>Average duration of remission: 11.9 $\pm$ 8.5 year<br>22 healthy age-, gender, education matched controls  | 6.73 $\pm$ 5.39 years                        | 3T MRI<br>Johns Hopkins University WM atlas was used to create a mask<br>Psychological and cognitive measures: MADRS, IDS, BAI, FQ, AS, IS, CFQ<br>Physical questionnaire: CSI                            | Bilateral cingulate<br>cingulum<br>Bilateral hippocampal<br>cingulum<br>Bilateral uncinated fasciculus<br>Corpus callosum<br>Whole brain | Patients demonstrated widespread changes in WM integrity of the whole brain. Reduced WM integrity in the uncinated fasciculus was associated with severity of depressive symptoms.   |



Table 3 Continued

| References           | n                 | Gender<br>(m/f) | Age<br>(mean $\pm$ s.d.)  | Active/<br>treated  | Estimated<br>duration of<br>hypercortisolism  | Procedure<br>and method  | Evaluated<br>brain areas   | Outcomes   |
|----------------------|-------------------|-----------------|---|---|---|--|--|--|
| (19)                 | 36                | 6/30            | Active<br>44.2 $\pm$ 9.3<br>Remission<br>41.9 $\pm$ 10.4            | 10 active CD<br>5 active CS<br>18 remission CD<br>3 remission CS<br>Average duration of<br>remission: NA<br>36 healthy controls<br>matched for age,<br>gender, and<br>education | Active 62.2 $\pm$ 59.1<br>months<br>Remission 61.8 $\pm$<br>32.2 months             | 3T MRI<br>Volumes were automatically segmented and measured<br>Neuropsychological tests: Animals, WAIS, BNT, FAS, Grooved Pegboard, ROCF, SDMT, TMT, WCST<br>QoL: CushingQoL   | Cerebellum   | Patients had smaller GM volumes of the bilateral cerebellum, compared with controls. GM of the cerebellum negatively correlated with triglyceride levels and age at diagnosis. Left GM volumes correlated positively with visual memory performance, and right GM volume was positively correlated with QoL. |
| (16)                 | 35                | 5/30            | Medically<br>treated:<br>41.4 $\pm$ 12.3<br>Cured:<br>44.5 $\pm$ 10 | 4 medically<br>treated CD<br>4 medically<br>treated CS<br>24 remission CD<br>3 remission CS<br>Average duration of<br>remission: 41<br>months (6–288)<br>35 healthy controls    | Medically treated:<br>46.5 $\pm$ 32.5<br>months<br>Cured: 57.6 $\pm$ 34.5<br>months | 3T MRI<br>GM/WM boundary was constructed by classifying all white matter voxels in a MRI volume<br>Cortical thickness estimates were obtained with the shortest distance between the WM and the pial surfaces at each location of the cortex<br>Neuropsychological tests: IGT, RAVLT | Whole brain  | Patients showed decreased cortical thickness. Decision making did not correlate with cortical thickness.   |
| Longitudinal<br>(24) | 10 <sup>e</sup>   | 0/10            | Mean: 41.3<br>(range<br>21–64)                                      | 5 active CD<br>5 active CS  | NA  | 1.5T MRI<br>H-MRS<br>Metabolites in ROI were quantified<br>Before and 6 months after<br>correction of hypercortisolism   | 2 cm <sup>3</sup> localized in<br>the thalamic,<br>frontal and<br>temporal area of<br>the left<br>hemisphere<br>Hippocampus<br>Caudate head<br>ICV | Patients demonstrated recovery of Cho levels in thalamic and frontal areas after correction of hypercortisolism.   |
| (12)                 | 18/4 <sup>b</sup> | 5/17            | 38.7 $\pm$ 14.8   | 22 active CD  | 2.6 $\pm$ 2.3 years   | 1.5T MRI<br>Manually tracing, volumes within tracing were digitally calculated<br>Before and after surgery<br>(16 $\pm$ 9.3 months)  | With remission of CD, HFV increased in individual patients up to 10%. This percentage is correlated with the change in UFC.                        |  |
| (15) <sup>a</sup>    | 22                | NA              | 40.9 $\pm$ 10.7   | 14 active CD<br>8 active CS   | NA  | CT and/or MRI obtained from routine pituitary evaluation<br>Measurement of diameters and subjective estimation of degree of cerebral atrophy<br>Before correction of hypercortisolism and after correction<br>(39.7 $\pm$ 34.1 months)   | Third ventricle<br>Bicaudate<br>Whole brain  | After correction of hypercortisolism patients showed a decrease in third ventricle diameter, bicaudate diameter, and subjective evaluation of brain atrophy.   |
| (13)                 | 5/19 <sup>f</sup> | 4/20            | 33.7 $\pm$ 13.1   | 24 active CD  | 2.7 $\pm$ 2.1 years   | 1.5T MRI<br>Manually tracing, volumes within tracing were digitally calculated<br>Neuropsychological tests: WMS, SRT<br>Psychological assessment: SCL-90-R<br>Before and after surgery (15.7 $\pm$ 8.8 months)   | Hippocampus<br>Caudate head  | Decrease in UFC was correlated with increase in HFV, which was associated with improvement in af learning task.  |

Table 3 Continued

| References        | n                 | Gender<br>(m/f) | Age<br>(mean $\pm$ s.d.) | Active/<br>treated          | Estimated<br>duration of<br>hypercortisolism | Procedure<br>and method  | Evaluated<br>brain areas  | Outcomes  |
|-------------------|-------------------|-----------------|--------------------------|-----------------------------|--|--|---|---|
| (30)              | 5/22 <sup>f</sup> | 4/23            | 38.74 $\pm$ 13.24        | 27 active CD                | 3.64 $\pm$ 3.09 years                        | 1.5T MRI<br>Manually tracing, volumes within<br>tracing were digitally calculated<br>Volumes were corrected for intra-<br>cranial volume and controlled<br>for age<br>Neuropsychological tests: SRT,<br>WAIS, Verbal fluency (D)<br>Psychological measures: SCL-90-R<br>Before successful<br>surgical treatment and after<br>(3–5, 6–12, 13–18 months) | Hippocampus<br>Caudate head   | Controlling for age, HFV<br>increased from baseline to<br>one-year after treatment,<br>whereas CHV did not<br>increase.<br>Increase in HFV was associated<br>with a decrease in cortisol<br>levels up to 1 year after<br>treatment. |
| (27) <sup>a</sup> | 11                | 5/6             | 12.1 $\pm$ 3.4           | 10 active CD<br>1 active CS | 4.4 $\pm$ 1.2 years                          | 1.5T MRI<br>Manually tracing, volumes were<br>quantified by two independent<br>raters<br>Total cerebral volume was<br>quantified automatically<br>Neuropsychological tests: WISC<br>Psychological assessment:<br>KSADS-PL<br>Before and 1 year after surgery   | Cerebrum, ventri-<br>cles, temporal<br>lobe, hippo-<br>campus<br>Amygdala | After surgery patients demon-<br>strated an increase in total<br>cerebral brain volume and a<br>decrease in ventricular size.<br>No significant changes were<br>observed in amygdala size or<br>HV.                                 |
| (21)              | 4/19 <sup>f</sup> | 4/19            | 34.0 $\pm$ 13.3          | 23 active CD                | 2.7 $\pm$ 2.1 years                          | 1.5T MRI<br>Manually tracing, volumes within<br>tracing were digitally calculated<br>Volumes were corrected for intra-<br>cranial volume<br>Psychological assessment: SCL-90-R<br>Before and ~ 1 year after surgery  | Hippocampus<br>caudate head   | Increased HFV and right CHV<br>were associated with lower<br>UFC. Change in right CHV was<br>associated with mood and<br>ideation.  |
| (33)              | 10                | 2/8             | 38.2 $\pm$ 13.1          | Ten active CD               | 3.5 $\pm$ 1.1 years                          | 1T MRI<br>Manually outlined, volumes were<br>automatically calculated<br>Before and 12 months after surgery  | Hippocampus<br>whole brain  | Patients demonstrated an<br>increase in right and left<br>hippocampus head volumes<br>after surgery.  |

HV, hippocampal volume; HFV, hippocampal formation volume; CHV, caudate head volume; ICV, intracranial volume; GM, grey matter; WM, white matter; VBM, Voxel-based morphometry; ACC, anterior cingulate cortex; H-MRS, Proton magnetic resonance spectroscopy; Cr, creatine and phosphocreatine; Cho, choline-containing compounds; NAA, N-Acetyl-Aspartate; Glx, Glutamate + Glutamine; QoL, quality of life.

<sup>a</sup>Cross-sectional and longitudinal design.

<sup>b</sup>Patients from study of (11).

<sup>c</sup>Patients from study of (17).

<sup>d</sup>Patients from study of (22).

<sup>e</sup>Patients from study of (23).

<sup>f</sup>Patients from study of (12).



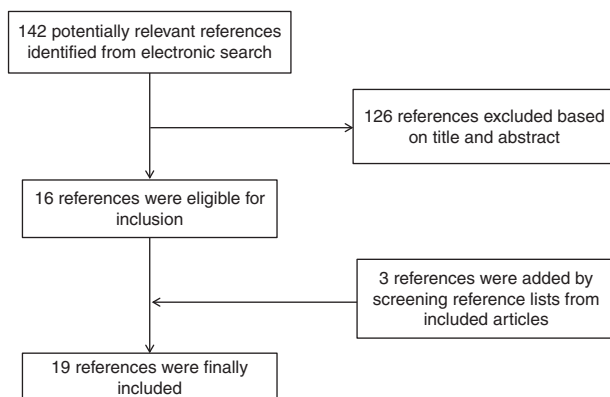

**Figure 1**

Flow diagram of selection and exclusion stages.

Only two studies have investigated patients with active CS with fMRI. Using an emotional faces task, adult patients demonstrated less activation in the left anterior superior temporal gyrus, and higher activation in the frontal, medial, and subcortical regions during the identification of emotional faces. These findings indicated alterations in brain activity in regions used for emotion processing (25). Furthermore, adolescents with active CS demonstrated increased activation in the left amygdala and right anterior hippocampus in response to successful encoding during the performance of a facial memory task. These results point toward alterations in brain activity in substrates related to depressive symptoms and emotional memory. Interestingly, none of the adolescents suffered from psychiatric disease, therefore the authors postulated that the exaggerated amygdala activity and exposure to elevated cortisol levels are not sufficient for initiating depression in adolescents (26).

### Longitudinal studies assessing the potential reversibility of brain abnormalities

Eight studies evaluated the potential reversibility of alterations in the brain after correction of hypercortisolism (mean duration of follow-up between 6 and 40 months).

Correction of hypercortisolism increased hippocampal volume (12), and decreased third ventricle- and bicaudate diameter, and regressed brain atrophy (15). Toffanin *et al.* (33) reported a significant increase in right and left hippocampus head volumes in CD patients after transsphenoidal surgery, with no significant increase in the body and tail of the hippocampus, suggesting that the head of the hippocampus is more sensitive to excessive

cortisol exposure. Recovery in metabolite concentrations was also accompanied by an increase in thalamic and frontal choline levels up to 6 months after correction of hypercortisolism, indicating improvement in cholinergic system function (23). Children with CS demonstrated an increase in cerebral volumes and a decrease in ventricular volumes after surgery, and total cerebral volume and ventricular size after 1-year follow-up were comparable with age-matched controls (27).

### MRI outcome in patients in long-term remission of CS

Six studies evaluated patients in remission of CS using a cross-sectional design and identified structural, functional, and biochemical abnormalities. The average duration of remission ranged from 3.4 to 11.9 years.

Resmini *et al.* (17) found no differences between patients with active disease and patients in remission, and therefore analyzed these patients as one group. They found no differences in hippocampal volume between patients and healthy-matched controls, but total grey matter (cortical and subcortical) and cortical grey matter were smaller in patients compared with controls. Andela *et al.* (22) found smaller grey matter volumes of the anterior cingulate cortex (ACC) and larger grey matter volumes of the left posterior lobe of the cerebellum in CD patients in long-term remission compared with healthy-matched controls (Fig. 3), whereas Santos *et al.* (19) found no differences in cerebellar volumes between patients in remission and controls. Recently, Crespo *et al.* (16) have evaluated cortical thickness in medically treated eucortisolemic patients and patients in remission and demonstrated that patients with CS had decreased cortical thickness when compared with controls.

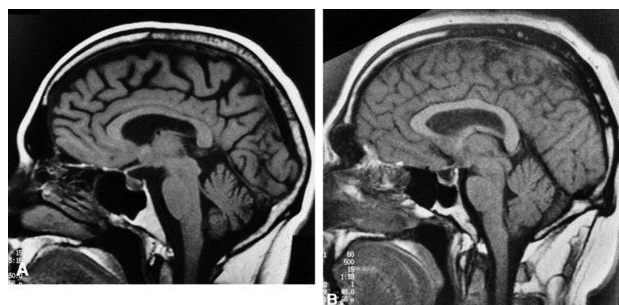

**Figure 2**

Brain atrophy in a patient with active CD vs healthy control. (A) T1-weighted sagittal MRIs of a 32-year-old patient with CD and (B) age- and sex-matched control (20).



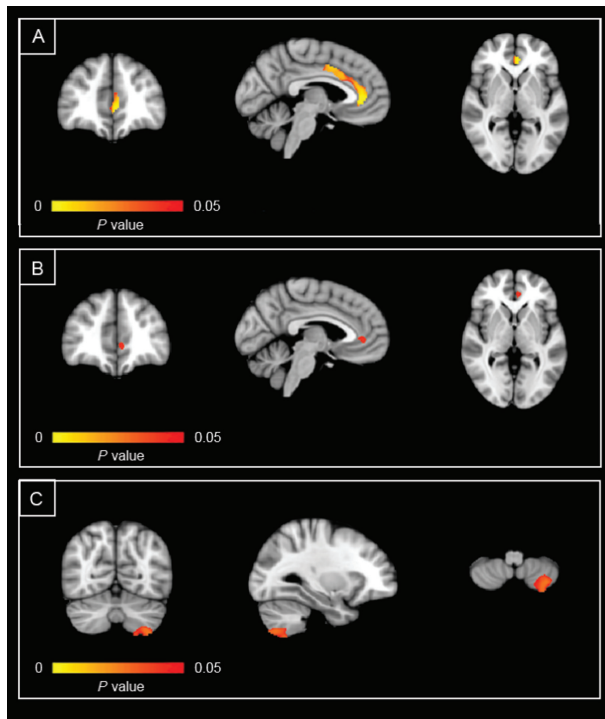

**Figure 3**

Grey matter volumes in patients after long-term remission of CD. (A) Results of regions of interest analysis, with lesser grey matter volumes in patients than that in controls ( $P < 0.05$ ; 617 voxels, 2-mm isotropic). (B) Results of whole brain analysis with lesser grey matter volumes in patients than that in controls ( $P < 0.05$ ; 37 voxels, 2-mm isotropic). (C) Results of whole brain analysis with greater grey matter volumes in patients than that in controls ( $P < 0.05$ ; 323 voxels, 2-mm isotropic). The left hemisphere corresponds with the right side of the image (22).

At present, only one study has evaluated white matter integrity in patients with long-term remission of CD and demonstrated widespread reductions of integrity in white matter tracts throughout the brain (29).

Finally, using H-MRS, Resmini *et al.* demonstrated lower *N*-acetyl-aspartate (NAA) ratios (marker of neuronal density, integrity, and variability) in the bilateral hippocampus in patients in remission of CS compared with controls, reflecting neuronal damage. Furthermore, patients demonstrated higher glutamate (excitatory neurotransmitter) and glutamine (glial marker) levels in both hippocampi, indicating proliferation as a repair mechanism. The authors postulated that these persisted alteration in biochemical markers in the brain could be related to glucocorticoid neurotoxicity (18).

### Associations between brain abnormalities and clinical characteristics

Several studies found associations between structural and functional brain abnormalities and clinical and laboratory characteristics in patients with CS.

In patients with active disease, hippocampal volumes were negatively correlated with plasma cortisol levels, but not with UFC, current age, and cortisol levels multiplied by the estimated duration of disease (11). In fMRI studies in active disease, dorsal anterior cingulate activation during emotional task was positively associated with percent decline in ACTH from morning peak to afternoon nadir, but not with percent cortisol decline from morning peak to afternoon nadir (25). On the other hand, in adolescents with active disease left amygdala activation and right anterior hippocampal activation during a facial memory task was not correlated with 24-h UFC levels (26). Bicaudate diameter was correlated with UFC in patients with active CD, whereas no associations were found with degree of cerebral atrophy. In patients with adrenal CS, UFC did correlate with the degree of cerebral atrophy (15). Duration of hypercortisolism was negatively associated with subcortical grey matter volume (17), and significant differences in brain atrophy were found between subsets of patients with a long disease duration compared with patients with shorter disease duration (20). Furthermore, grey matter volume of the bilateral cerebellum was negatively associated with age at diagnosis and triglyceride levels, but not with current age, level of cholesterol, glucose, UFC, duration of exposure to hypercortisolism (19). Furthermore, cortical thickness was not associated with duration of eucortisolism, duration of prior hypercortisolism, and UFC (16).

Increase in hippocampal volume after correction of hypercortisolism was negatively associated with current age (12), and significant differences in the degree of brain atrophy were found between subsets of patients of different age (20). In contrast, Bourdeau *et al.* (15) found no correlation between brain volume and current age, although this could be related to the relatively young sample of patients included. An increase in hippocampal volume was associated with a decrease in UFC after treatment (12, 13, 21), but not with reduction in plasma cortisol, duration of disease, or the number of months relapsed since treatment (21, 30). Increase in right caudate head volume (CHV) was also associated with decrease in UFC, while increase in left CHV and right and left CHV together were not associated with change in UFC (13, 21).

|        |                       |                                   |       |     |
|--------|-----------------------|-----------------------------------|-------|-----|
| Review | C D Andela and others | MRI studies in Cushing's syndrome | 173:1 | R11 |
|--------|-----------------------|-----------------------------------|-------|-----|

In patients with long-term remission, no correlations were found between grey matter volumes of the ACC and cerebellum and white matter integrity, and estimated duration of hypercortisolism, duration of remission and clinical severity (22, 29), nor between NAA and GLX ratios and duration of hypercortisolism and duration of remission (18).

### Associations between brain abnormalities and behavioral outcome/measures

In several studies, associations between structural and functional brain abnormalities and behavioral measures, especially in memory and mood domains, were found.

In patients with active disease, hippocampal volumes were positively associated with verbal learning and verbal recall (11). Increased activation of the left lateral posterior/pulvinar nuclei of the thalamus and the left middle frontal gyrus was positively correlated with accuracy of emotion identification in patients with active disease, whereas activation in the left superior parietal lobule was not significantly correlated with accuracy of emotion identification (25). In adolescents with active CS, left amygdala activation and right anterior hippocampal activation did not correlate with the performance of a facial memory task (26). Increase in hippocampal volume after correction of hypercortisolism was positively associated with improvement in learning (13, 30), but change in CHV was not (13, 30). An increase in right caudate volume was associated with improvement in mood (depression and anxiety) and related ideation (obsessive-compulsive and paranoid ideation), whereas change in left CHV and hippocampal volume were not correlated with mood or ideation (21).

Recently, Crespo *et al.* have demonstrated that cortical thickness was not associated with decision-making in medically treated eucortisolemic patients and patients in remission (16). Furthermore, in a group of patients with active disease, as well as patients in remission, patients with severe memory impairment showed smaller hippocampal volumes than controls (17), and grey matter volumes of the left lobe of the cerebellum were positively associated with visual memory and grey matter volumes of the right lobe of the cerebellum were positively associated with reported disease-specific quality of life (19).

In patients with long-term remission, reductions in white matter integrity in the left uncinate fasciculus were associated with severity of depressive symptoms, whereas no correlations were found between white matter integrity in other brain regions, grey matter volumes in the ACC

and cerebellum, and behavioral outcome (i.e., depressive symptoms, anxiety, apathy, irritability, and cognitive failure) (22, 29).

### Discussion

This systematic review shows that endogenous glucocorticoid excess in CS has profound effects on the human brain. This includes structural grey matter, possibly white matter abnormalities and neurochemical and functional alterations. After correction of hypercortisolism, the structural and neurochemical alterations improve substantially and correlate with improvements in clinical and behavioral outcomes. Nevertheless, abnormalities in both grey- and white matter are not completely reversible at long-term remission and are accompanied by psychological symptoms and impairments in cognitive functioning (7, 22, 29, 34).

The brain, and in particular the limbic system, is a major target area for cortisol, considering the high density of both the mineralocorticoid and glucocorticoid receptors (35). The neurotoxic effects of corticosteroid excess on the CNS are well-recognized in experimental animal studies: i.e. reduction in apical dendrites of hippocampal pyramidal neurons (36), hippocampal volume reduction (37), and reduction volume of the left anterior cingulate gyrus (38). Furthermore, experimental models of chronic stress have clearly shown neurotoxic effects that appeared to be reversible by anti-glucocorticoid treatment (39). However, long-term experimental histopathological data after abrogation of corticosteroid overexposure are not available to our knowledge. It is tempting to speculate that the observed psychological morbidity and cognitive impairment in patients with active CS (40, 41) could be explained, at least in part, by the findings of MRI studies. In support of this, brain abnormalities and behavioral outcomes are clearly correlated. The ACC, hippocampus, and amygdala together constitute the neurocircuitry of stress (42). Therefore, psychopathology and cognitive impairment in patients with active CS might be related to structural alterations within this circuitry, in addition to alterations in functional activity and connectivity within it. In accordance, changes in functional activity were reported during a facial emotion task in adult patients (25) and a facial memory task in adolescents (26). fMRI studies on other emotional and cognitive tasks (e.g., executive function, and memory) in adult patients with CS, or studies assessing functional connectivity during rest have not been reported. Also, there were no fMRI studies in patients

|        |                       |                                   |       |     |
|--------|-----------------------|-----------------------------------|-------|-----|
| Review | C D Andela and others | MRI studies in Cushing's syndrome | 173:1 | R12 |
|--------|-----------------------|-----------------------------------|-------|-----|

in remission of CS published in the time window of our literature search.

At present, brain characteristics in CS patients who are in long-term remission have been reported in only six cross-sectional MRI studies, with an average duration of remission ranging from 3.4 to 11.9 years. These studies showed smaller grey matter volumes in the ACC, larger grey matter volumes in the cerebellum, widespread reductions in white matter integrity (22, 29), and alterations in specific neuronal metabolites in the hippocampus (18). The behavioral phenotype of patients in remission of CS (7, 34) might also be, at least in part, explained by these findings. This is supported by the observed correlations between reductions in white matter integrity in the left uncinate fasciculus and severity of depressive symptoms in one diffusion tensor imaging (DTI) study. However, no other correlations were identified between the structural brain abnormalities and behavioral outcomes in patients in remission of CS, which might be due to a limited power or to the fact that behavioral outcomes may show stronger associations with functional brain abnormalities (22, 29).

The actual course of the residual alterations in patients in long-term remission is hard to capture, because longitudinal studies with long-term follow-up are lacking (i.e., mean duration of follow-up in available studies ranging from 6 to 40 months). Furthermore, previous studies in patients with active CS mainly evaluated the hippocampus, and the first MRI studies in patients with CS did not have access to modern and more sophisticated analytical tools. Therefore, it is plausible to assume that previous studies have been unable to document abnormalities at least in active patients. For instance, white matter integrity as assessed with diffusion tensor imaging (29) has not been evaluated in patients with active disease, which retains us from drawing conclusions about the development of these reductions in white matter integrity.

It is tempting to speculate that the brain abnormalities found in patients with CS during active disease, as well as during remission, also apply for patients with iatrogenic CS due to glucocorticoid treatment. This is supported by findings of similar brain abnormalities in patients while on long-term corticosteroid therapy as in patients with CS (smaller hippocampal, amygdala volumes, cerebral atrophy, and alterations in neurochemical concentrations) (43, 44, 45, 46).

A considerable amount of between-study heterogeneity was observed. First of all, heterogeneity was present regarding sample composition, with some studies analyzing homogenous groups of patients with pituitary CD or

patients with adrenal CS, whereas other studies analyzed a more heterogeneous group of patients with pituitary as well as adrenal CS. In addition, some studies analyzed homogenous groups of patients with active disease or patients in remission, whereas other studies analyzed patients with active, as well as with remitted disease. Secondly, studies demonstrated a great variety in analyzed brain regions of interest and in the methodology used. Consequently, no meta-analysis could be performed. Furthermore, it should be acknowledged that CS is associated with multisystem morbidity (5) and pituitary hormone deficiencies, which all can affect the brain (47, 48, 49, 50, 51).

In conclusion, patients with CS demonstrate structural brain abnormalities, as well as neurochemical and functional abnormalities, which only partly recover during long-term remission, because these still occur even after long-term remission. CS might be considered as a human model of nature that provides a keyhole perspective of the neurotoxic effects of exogenous glucocorticoids on the brain.

#### Supplementary data

This is linked to the online version of the paper at <http://dx.doi.org/10.1530/EJE-14-1101>.

#### Declaration of interest

The authors declare that there is no conflict of interest that could be perceived as prejudicing the impartiality of the review.

#### Funding

This review did not receive any specific grant from any funding agency in the public, commercial or not-for-profit sector.

## References

- 1 Carroll TB, Aron DC, Findling JW & Tyrrell JB. Glucocorticoids and Adrenal Androgens. In *Basic and clinical endocrinology*, edn 9, ch. 9, pp 317–318. Eds Gardner D & Shoback D. Singapore: McGrawHill, 2011.
- 2 Newell-Price J, Bertagna X, Grossman AB & Nieman LK. Cushing's syndrome. *Lancet* 2006 **367** 1605–1617. (doi:10.1016/S0140-6736(06)68699-6)
- 3 Colao A, Pivonello R, Spiezia S, Faggiano A, Ferone D, Filippella M, Marzullo P, Cerbone G, Siciliani M & Lombardi G. Persistence of increased cardiovascular risk in patients with Cushing's disease after five years of successful cure. *Journal of Clinical Endocrinology and Metabolism* 1999 **84** 2664–2672. (doi:10.1210/jcem.84.8.5896)
- 4 Dekkers OM, Biermasz NR, Pereira AM, Roelfsema F, van Aken MO, Voormolen JH & Romijn JA. Mortality in patients treated for Cushing's disease is increased, compared with patients treated for nonfunctioning pituitary macroadenoma. *Journal of Clinical Endocrinology and Metabolism* 2007 **92** 976–981. (doi:10.1210/jc.2006-2112)



|        |                       |                                   |       |     |
|--------|-----------------------|-----------------------------------|-------|-----|
| Review | C D Andela and others | MRI studies in Cushing's syndrome | 173:1 | R13 |
|--------|-----------------------|-----------------------------------|-------|-----|

- 5 Dekkers OM, Horvath-Puho E, Jorgensen JO, Cannegieter SC, Ehrenstein V, Vandenbroucke JP, Pereira AM & Sorensen HT. Multisystem morbidity and mortality in Cushing's syndrome: a cohort study. *Journal of Clinical Endocrinology and Metabolism* 2013 **98** 2277–2284. (doi:10.1210/jc.2012-3582)
- 6 van Aken MO, Pereira AM, Biermasz NR, van Thiel SW, Hoftijzer HC, Smit JW, Roelfsema F, Lamberts SW & Romijn JA. Quality of life in patients after long-term biochemical cure of Cushing's disease. *Journal of Clinical Endocrinology and Metabolism* 2005 **90** 3279–3286. (doi:10.1210/jc.2004-1375)
- 7 Tiemensma J, Kokshoorn NE, Biermasz NR, Keijser BJ, Wassenaar MJ, Middelkoop HA, Pereira AM & Romijn JA. Subtle cognitive impairments in patients with long-term cure of Cushing's disease. *Journal of Clinical Endocrinology and Metabolism* 2010 **95** 2699–2714. (doi:10.1210/jc.2009-2032)
- 8 Peace KA, Orme SM, Thompson AR, Padayatty S, Ellis AW & Belchetz PE. Cognitive dysfunction in patients treated for pituitary tumours. *Journal of Clinical and Experimental Neuropsychology* 1997 **19** 1–6. (doi:10.1080/01688639708403831)
- 9 Trethowan WH & Cobb S. Neuropsychiatric aspects of Cushing's syndrome. *A.M.A. Archives of Neurology and Psychiatry* 1952 **67** 283–309. (doi:10.1001/archneurpsyc.1952.02320150016002)
- 10 Momose KJ, Kjellberg RN & Kliman B. High incidence of cortical atrophy of the cerebral and cerebellar hemispheres in Cushing's disease. *Radiology* 1971 **99** 341–348. (doi:10.1148/99.2.341)
- 11 Starkman MN, Gebarski SS, Berent S & Schteingart DE. Hippocampal formation volume, memory dysfunction, and cortisol levels in patients with Cushing's syndrome. *Biological Psychiatry* 1992 **32** 756–765. (doi:10.1016/0006-3223(92)90079-F)
- 12 Starkman MN, Giordani B, Gebarski SS, Berent S, Schork MA & Schteingart DE. Decrease in cortisol reverses human hippocampal atrophy following treatment of Cushing's disease. *Biological Psychiatry* 1999 **46** 1595–1602. (doi:10.1016/S0006-3223(99)00203-6)
- 13 Starkman MN, Giordani B, Gebarski SS & Schteingart DE. Improvement in learning associated with increase in hippocampal formation volume. *Biological Psychiatry* 2003 **53** 233–238. (doi:10.1016/S0006-3223(02)01750-X)
- 14 Seixas D, Foley P, Palace J, Lima D, Ramos I & Tracey I. Pain in multiple sclerosis: a systematic review of neuroimaging studies. *NeuroImage. Clinical* 2014 **5** 322–331. (doi:10.1016/j.nicl.2014.06.014)
- 15 Bourdeau I, Bard C, Noel B, Leclerc I, Cordeau MP, Belair M, Lesage J, Lafontaine L & Lacroix A. Loss of brain volume in endogenous Cushing's syndrome and its reversibility after correction of hypercortisolism. *Journal of Clinical Endocrinology and Metabolism* 2002 **87** 1949–1954. (doi:10.1210/jcem.87.5.8493)
- 16 Crespo I, Granell-Moreno E, Santos A, Valassi E, Vives-Gilabert Y, de Juan-Delago M, Webb SM, Gomez-Anson B & Resmini E. Impaired decision-making and selective cortical frontal thinning in Cushing's syndrome. *Clinical Endocrinology* 2014 **81** 826–833. (doi:10.1111/cen.12564)
- 17 Resmini E, Santos A, Gomez-Anson B, Vives Y, Pires P, Crespo I, Portella MJ, de Juan-Delago M, Barahona MJ & Webb SM. Verbal and visual memory performance and hippocampal volumes, measured by 3-Tesla magnetic resonance imaging, in patients with Cushing's syndrome. *Journal of Clinical Endocrinology and Metabolism* 2012 **97** 663–671. (doi:10.1210/jc.2011-2231)
- 18 Resmini E, Santos A, Gomez-Anson B, Lopez-Mourello O, Pires P, Vives-Gilabert Y, Crespo I, Portella MJ, de Juan-Delago M & Webb SM. Hippocampal dysfunction in cured Cushing's syndrome patients, detected by 1H-MR-spectroscopy. *Clinical Endocrinology* 2013 **79** 700–707. (doi:10.1111/cen.12224)
- 19 Santos A, Resmini E, Crespo I, Pires P, Vives-Gilabert Y, Granell E, Valassi E, Gomez-Anson B, Martinez-Momblan MA, Mataro M *et al.* Small cerebellar cortex volume in patients with active Cushing's syndrome. *European Journal of Endocrinology* 2014 **171** 461–469. (doi:10.1530/EJE-14-0371)
- 20 Simmons NE, Do HM, Lipper MH & Laws ER Jr. Cerebral atrophy in Cushing's disease. *Surgical Neurology* 2000 **53** 72–76. (doi:10.1016/S0090-3019(99)00197-4)
- 21 Starkman MN, Giordani B, Gebarski SS & Schteingart DE. Improvement in mood and ideation associated with increase in right caudate volume. *Journal of Affective Disorders* 2007 **101** 139–147. (doi:10.1016/j.jad.2006.11.007)
- 22 Andela CD, van der Werff SJ, Pannekoek JN, van den Berg SM, Meijer OC, van Buchem MA, Rombouts SA, van der Mast RC, Romijn JA, Tiemensma J *et al.* Smaller grey matter volumes in the anterior cingulate cortex and greater cerebellar volumes in patients with long-term remission of Cushing's disease: a case-control study. *European Journal of Endocrinology* 2013 **169** 811–819. (doi:10.1530/EJE-13-0471)
- 23 Khiat A, Bard C, Lacroix A, Rousseau J & Boulanger Y. Brain metabolic alterations in Cushing's syndrome as monitored by proton magnetic resonance spectroscopy. *NMR in Biomedicine* 1999 **12** 357–363. (doi:10.1002/(SICI)1099-1492(199910)12:6<357::AID-NBM584>3.0.CO;2-U)
- 24 Khiat A, Bard C, Lacroix A & Boulanger Y. Recovery of the brain choline level in treated Cushing's patients as monitored by proton magnetic resonance spectroscopy. *Brain Research* 2000 **862** 301–307. (doi:10.1016/S0006-8993(00)02147-8)
- 25 Langenecker SA, Weisenbach SL, Giordani B, Briceno EM, Guidotti Breting LM, Schallmo MP, Leon HM, Noll DC, Zubieta JK, Schteingart DE *et al.* Impact of chronic hypercortisolemia on affective processing. *Neuropharmacology* 2012 **62** 217–225. (doi:10.1016/j.neuropharm.2011.07.006)
- 26 Maheu FS, Mazzone L, Merke DP, Keil MF, Stratakis CA, Pine DS & Ernst M. Altered amygdala and hippocampus function in adolescents with hypercortisolemia: a functional magnetic resonance imaging study of Cushing syndrome. *Development and Psychopathology* 2008 **20** 1177–1189. (doi:10.1017/S0954579408000564)
- 27 Merke DP, Giedd JN, Keil MF, Mehlinger SL, Wiggs EA, Holzer S, Rawson E, Vaituzis AC, Stratakis CA & Chrousos GP. Children experience cognitive decline despite reversal of brain atrophy one year after resolution of Cushing syndrome. *Journal of Clinical Endocrinology and Metabolism* 2005 **90** 2531–2536. (doi:10.1210/jc.2004-2488)
- 28 Dias-Ferreira E, Sousa JC, Melo I, Morgado P, Mesquita AR, Cerqueira JJ, Costa RM & Sousa N. Chronic stress causes frontostriatal reorganization and affects decision-making. *Science* 2009 **325** 621–625. (doi:10.1126/science.1171203)
- 29 van der Werff SJ, Andela CD, Nienke PJ, Meijer OC, van Buchem MA, Rombouts SA, van der Mast RC, Biermasz NR, Pereira AM & van der Wee NJ. Widespread reductions of white matter integrity in patients with long-term remission of Cushing's disease. *NeuroImage. Clinical* 2014 **4** 659–667. (doi:10.1016/j.nicl.2014.01.017)
- 30 Hook JN, Giordani B, Schteingart DE, Guire K, Giles J, Ryan K, Gebarski SS, Langenecker SA & Starkman MN. Patterns of cognitive change over time and relationship to age following successful treatment of Cushing's disease. *Journal of the International Neuropsychological Society* 2007 **13** 21–29. (doi:10.1017/S1355617707070051)
- 31 Paisley AN, Rowles SV, Roberts ME, Webb SM, Badia X, Prieto L, Shalet SM & Trainer PJ. Treatment of acromegaly improves quality of life, measured by AcroQoL. *Clinical Endocrinology* 2007 **67** 358–362. (doi:10.1111/j.1365-2265.2007.02891.x)
- 32 Martignoni E, Costa A, Sinforiani E, Liuzzi A, Chiodini P, Mauri M, Bono G & Nappi G. The brain as a target for adrenocortical steroids: cognitive implications. *Psychoneuroendocrinology* 1992 **17** 343–354. (doi:10.1016/0306-4530(92)90040-E)
- 33 Toffanin T, Nifosi F, Follador H, Passamani A, Zonta F, Ferri G, Scanarini M, Amista P, Pigato G, Scaroni C *et al.* Volumetric MRI analysis of hippocampal subregions in Cushing's disease: a model for glucocorticoid neural modulation. *European Psychiatry* 2011 **26** 64–67. (doi:10.1016/j.eurpsy.2010.09.003)
- 34 Tiemensma J, Biermasz NR, Middelkoop HA, van der Mast RC, Romijn JA & Pereira AM. Increased prevalence of psychopathology

|        |                       |                                   |       |     |
|--------|-----------------------|-----------------------------------|-------|-----|
| Review | C D Andela and others | MRI studies in Cushing's syndrome | 173:1 | R14 |
|--------|-----------------------|-----------------------------------|-------|-----|

- and maladaptive personality traits after long-term cure of Cushing's disease. *Journal of Clinical Endocrinology and Metabolism* 2010 **95** E129–E141. (doi:10.1210/jc.2010-0512)
- 35 De Kloet ER, Joels M & Holsboer F. Stress and the brain: from adaptation to disease. *Nature Reviews. Neuroscience* 2005 **6** 463–475. (doi:10.1038/nrn1683)
- 36 De Kloet ER, Vreugdenhil E, Oitzl MS & Joels M. Brain corticosteroid receptor balance in health and disease. *Endocrine Reviews* 1998 **19** 269–301. (doi:10.1210/edrv.19.3.0331)
- 37 Schubert MI, Kalisch R, Sotiropoulos I, Catania C, Sousa N, Almeida OF & Auer DP. Effects of altered corticosteroid milieu on rat hippocampal neurochemistry and structure – an *in vivo* magnetic resonance spectroscopy and imaging study. *Journal of Psychosomatic Research* 2008 **42** 902–912. (doi:10.1016/j.jpsychires.2007.10.003)
- 38 Cerqueira JJ, Catania C, Sotiropoulos I, Schubert M, Kalisch R, Almeida OF, Auer DP & Sousa N. Corticosteroid status influences the volume of the rat cingulate cortex - a magnetic resonance imaging study. *Journal of Psychosomatic Research* 2005 **39** 451–460. (doi:10.1016/j.jpsychires.2005.01.003)
- 39 Oomen CA, Mayer JL, De Kloet ER, Joels M & Lucassen PJ. Brief treatment with the glucocorticoid receptor antagonist mifepristone normalizes the reduction in neurogenesis after chronic stress. *European Journal of Neuroscience* 2007 **26** 3395–3401. (doi:10.1111/j.1460-9568.2007.05972.x)
- 40 Leon-Carrion J, Atutxa AM, Mangas MA, Soto-Moreno A, Pumar A, Leon-Justel A, Martin-Rodriguez JF, Venegas E, Dominguez-Morales MR & Leal-Cerro A. A clinical profile of memory impairment in humans due to endogenous glucocorticoid excess. *Clinical Endocrinology* 2009 **70** 192–200. (doi:10.1111/j.1365-2265.2008.03355.x)
- 41 Michaud K, Forget H & Cohen H. Chronic glucocorticoid hypersecretion in Cushing's syndrome exacerbates cognitive aging. *Brain and Cognition* 2009 **71** 1–8. (doi:10.1016/j.bandc.2009.02.013)
- 42 Shin LM & Liberzon I. The neurocircuitry of fear, stress, and anxiety disorders. *Neuropsychopharmacology* 2010 **35** 169–191. (doi:10.1038/npp.2009.83)
- 43 Brown ES, Woolston J, Frol A, Bobadilla L, Khan DA, Hanczyc M, Rush AJ, Fleckenstein J, Babcock E & Cullum CM. Hippocampal volume, spectroscopy, cognition, and mood in patients receiving corticosteroid therapy. *Biological Psychiatry* 2004 **55** 538–545. (doi:10.1016/j.biopsych.2003.09.010)
- 44 Brown ES, Woolston DJ & Frol AB. Amygdala volume in patients receiving chronic corticosteroid therapy. *Biological Psychiatry* 2008 **63** 705–709. (doi:10.1016/j.biopsych.2007.09.014)
- 45 Bentson J, Reza M, Winter J & Wilson G. Steroids and apparent cerebral atrophy on computed tomography scans. *Journal of Computer Assisted Tomography* 1978 **2** 16–23. (doi:10.1097/00004728-197801000-00003)
- 46 Khat A, Yared Z, Bard C, Lacroix A & Boulanger Y. Long-term brain metabolic alterations in exogenous Cushing's syndrome as monitored by proton magnetic resonance spectroscopy. *Brain Research* 2001 **911** 134–140. (doi:10.1016/S0006-8993(01)02697-X)
- 47 Cherrier MM. Testosterone effects on cognition in health and disease. *Frontiers of Hormone Research* 2009 **37** 150–162. (doi:10.1159/000176051)
- 48 Amin Z, Gueorgieva R, Cappiello A, Czarkowski KA, Stiklus S, Anderson GM, Naftolin F & Epperson CN. Estradiol and tryptophan depletion interact to modulate cognition in menopausal women. *Neuropsychopharmacology* 2006 **31** 2489–2497. (doi:10.1038/sj.npp.1301114)
- 49 Bauer M, Goetz T, Glenn T & Whybrow PC. The thyroid-brain interaction in thyroid disorders and mood disorders. *Journal of Neuroendocrinology* 2008 **20** 1101–1114. (doi:10.1111/j.1365-2826.2008.01774.x)
- 50 Geijselaers SL, Sep SJ, Stehouwer CD & Biessels GJ. Glucose regulation, cognition, and brain MRI in type 2 diabetes: a systematic review. *Lancet. Diabetes & Endocrinology* 2015 **3** 75–89. (doi:10.1016/S2213-8587(14)70148-2)
- 51 Hajjar I, Quach L, Yang F, Chaves PH, Newman AB, Mukamal K, Longstreth W Jr, Inzitari M & Lipsitz LA. Hypertension, white matter hyperintensities, and concurrent impairments in mobility, cognition, and mood: the Cardiovascular Health Study. *Circulation* 2011 **123** 858–865. (doi:10.1161/CIRCULATIONAHA.110.978114)

Received 11 December 2014

Revised version received 27 January 2015

Accepted 3 February 2015