

Wayne State University

Medical Student Research Symposium

School of Medicine

January 2021

Sex-Based Differences in Depth of Soft Tissue and Bone Diameter at the Sternal Intraosseous Catheter Insertion Site

Tristan Lemon Wayne State University, gm2996@wayne.edu

Ryan Kelly Wayne State University, ryan.kelly4@med.wayne.edu

Revelle Gappy Wayne State University, revelle.gappy@wayne.edu

Sarah Meram Wayne State University, smera@med.wayne.edu

James Paxton Wayne State University, jpaxton@med.wayne.edu

Follow this and additional works at: https://digitalcommons.wayne.edu/som_srs

Part of the Emergency Medicine Commons

Recommended Citation

Lemon, Tristan; Kelly, Ryan; Gappy, Revelle; Meram, Sarah; and Paxton, James, "Sex-Based Differences in Depth of Soft Tissue and Bone Diameter at the Sternal Intraosseous Catheter Insertion Site" (2021). *Medical Student Research Symposium*. 70. https://digitalcommons.wayne.edu/som_srs/70

This Research Abstract is brought to you for free and open access by the School of Medicine at DigitalCommons@WayneState. It has been accepted for inclusion in Medical Student Research Symposium by an authorized administrator of DigitalCommons@WayneState.

WAYNE STATE Sex-Based Differences in Depth of Soft Tissue and Bone Diameter at the Sternal Intraosseous Catheter Insertion Site

Tristan Lemon BS, Ryan Kelly BS, Revelle Gappy BS, Sarah Meram MS, James H. Paxton MD, MBA.

ABSTRACT

Background

Intrasseous (IO) catheters are commonly used to rapidly obtain vascular access for critically-ill patients in the emergency department (ED). While the sternum is a common IO insertion site for adult subjects, little is known about sex-based variation in the proper depth of insertion.

Methods

A retrospective cohort study was performed, utilizing CT scans obtained from DMC over a ten-year period (2009-2018) to estimate soft issue depth overlying the recommended sternal IO insertion site. Depths of soft issue from skin surface to bone surface (Measurement A) and from skin surface to the opposite bony cortex (Measurement B) were measured using standard radiologic software.

Results

Our data includes 32 male and 21 female subjects with a body mass index (BMI) between 18.5 and 25. Measurement A for males (x=1.789 mm, $\sigma=8.91$) was significantly larger than for females (x=1.289 mm, $\sigma=5.96$) (p=0.0308). Sternal diameter (Measurement P Measurement A Meas 125-mm m, $\sigma=4.20$) (p=0.0138). Measurement A was also significantly larger in males (x=1.715 mm, $\sigma=5.06$) compared to females ($\dot{x}=1.375$ mm, $\sigma=4.20$) (p=0.0138). Measurement A was 225-mm in 78% of males and 90% of females.

Conclusions

Our results suggest that sex-based differences exist in soft tissue depth and bone diameter at the sternal site, despite similar BMI values. Since common IO needle lengths are 25-mm and 45-mm, these results suggest that 25-mm needles are sufficient for most patients in this BMI category; however, 22% of males and 10% of females studied would have required the longer 45mm needle. Future studies with larger cohorts are needed to further validate these findings.

INTRODUCTION

- Intraosseous (IO) catheterization is widely used to administer fluids or medications in emergencies when veins are difficult or impossible to access (1).
- The IO needle is inserted into the medullary cavity of a specified bone, where the site can then be used for infusion.
- The sternum is one site of IO insertion; however, overlying soft tissue can affect insertion depth, and thereby affect necessary IO needle length (2,3).
- This study compares the soft tissue depth overlying the sternal IO insertion site between sexes to determine if the current standard 25cm and 45cm needle lengths are appropriate for all cases.

METHODS

- Cross-sectional computed tomography (CT) images of the torso obtained from 2009-2018 DMC electronic records (Fig. 1) were used to measure soft tissue depth overlying the standardized sternal IO insertion site (insertion site: 1.5cm inferior to the sternal notch).
 - Measurement A: soft tissue surface to cortical surface.
 - Measurement B: soft tissue surface to deep cortex.
- · Images with fracture, hardware, or edema were excluded.

METHODS

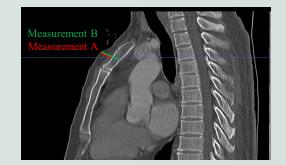

Figure 1: CT cross-sectional image of sternum.

RESULTS

- CT images from 32 male patients and 21 female patients with BMI ranging from 18.5 to 24.9 were measured. No significant differences in BMI were noted between sexes (p=0.7484).
- An independent-samples t-test showed Measurement A (soft tissue depth) to be significantly greater in males than females (t(51)=2.2207, *p=0.0308) (Fig. 2).
- An independent-samples t-test showed that sternal diameter (Measurement B – Measurement A) was significantly larger in males than females (t(51)=2.5492, *p=0.0138) (Fig. 3).
- A Fisher's exact test showed no significant differences in the number of males that had soft tissue measurements greater than 25mm compared to females (p=0.2910).

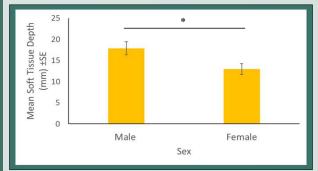

Figure 2: Comparison of mean soft tissue depth (Measurement A)

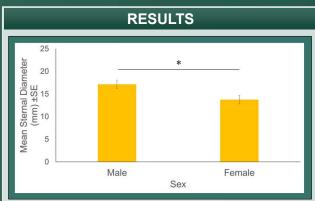

Figure 3: Comparison of mean sternal diameter between sexes (Measurement B – Measurement A)

CONCLUSIONS

- These results showed that males had a greater thickness of soft tissue overlying the sternal IO insertion site, indicating a greater minimal threshold for IO needle length than for females.
- Measurement A was larger than 25mm in 22% of males and 10% of females, indicating the standard 25mm IO needle would not be long enough for these patients.
- These results provide evidence that BMI alone is not sufficient to guide selection of appropriate IO needle length.
- Males also showed a larger sternal diameter compared to females, indicating a larger cavity in which to successfully insert an IO needle.
- Future studies should also evaluate larger cohorts with a broader range of BMI to determine if these sex differences are found in a wider variety of patients.

REFERENCES

- Leidel, B. A., Kirchhoff, C., Bogner, V., Braunstein, V., Biberthaler, P., & Kanz, K. (2012). Comparison of intraosseous versus central venous vascular access in adults under resuscitation in the emergency department with inaccessible peripheral veins. *Resuscitation*. 83(1), 40-45. doi:10.1016/j.resuscitation.2011.08.017
- Kehrl T, Becker BA, Simmons DE, Broderick EK, Jones RA. Intraosseous access in the obese patient: assessing the need for extended needle length. *Am J Emerg Med.* 2016;34(9):1831-1834. doi:10.1016/j.ajem.2016.06.055
- Teleflex (2017). The science and fundamentals of intraosseous vascular access. 3rd edition. Available from: https://www.teleflex.com/usa/en/clinical-resources/ez-io/documents/EZ-IO_Science_Fundamentals_MC-003266-Rev1-1.pdf