# A Cotton Swab in Male Urethra: A Case Report of an Unusual Urethral Foreign Body

Erkek Üretrası İçinde Kulak Temizleme Çubuğu: Alışılmadık Üretral Yabancı Cisme Ait Vaka Raporu

Fatih Bıçaklıoğlu<sup>1</sup>, Sasan Eminferzane<sup>1</sup>, Murat Yavuz Koparal<sup>2</sup>, Ender Cem Bulut<sup>3</sup>

#### **ABSTRACT**

Urethral foreign bodies are rare urological emergencies and early management is vital. Mostly, the patient with a psychiatric disorder inserts the foreign body himself for erotic satisfaction. In this paper, we reported a case of a 22-year-old male patient who inserted a cotton swab into his urethra.

Key Words: Urethra, cotton swab, foreign body

**Received:** 04.17.2018 **Accepted:** 05.08.2018

### ÖZET

Üretral yabancı cisimler, az rastlanan fakat erken müdahalenin hayati olduğu ürolojik acillerdendir. Çoğunlukla, psikiyatrik bir sorunu olan hasta erotik tatmın amacıyla yabancı cismi kendi yerleştirmektedir. Biz bu yazıda, kendi üretrasına kulak temizleme çubuğu yerleştiren 22 yaşındaki erkek hastaya ait bir vakayı raporladık.

Anahtar Sözcükler: Üretra, kulak temizleme çubuğu, yabancı cisim

Geliş Tarihi: 17.04.2018 Kabul Tarihi:08.05.2018

## INTRODUCTION

A urethral foreign body is a rare reason for adults to apply medical assistance. The presence of a foreign body in the genitourinary tract is mainly related to psyhiatric or sexual behavioural and mental disorders(1). Mostly, the patient with a psychiatric disorder inserts the foreign body himself for erotic satisfaction(2). This situation is generally limited to the urethra in men because of its length whereas it may be found in the urinary bladder in women because of female urethral shortness(3).

In this paper, we present a 22-year-old male patient who implanted a cotton swab into his urethra.

### CASE REPORT

A 22-year-old male patient admitted to the emergency service with pain in the genitourinary tract after he had implanted a cotton swab into his urethra on July 2017. The patient stated that he had implanted the foreign body into his urethra with help of his partner's encouragement in his anamnesis. The physical examination of urethra was normal and a foreign body was not palpated. Pelvic X-ray and pelvic computed tomography (CT) were performed respectively. The foreign body could not be detected on pelvic X-ray (Fig.1). Pelvic CT examination revealed some non-spesific findings. (Fig.2). Afterwards, the patient was consulted to urology .

Address for Correspondence / Yazışma Adresi: Murat Yavuz Koparal, MD Recep Tayyip Erdoğan University Training and Research Hospital, Rize, Turkey E-mail: drkoparal@yahoo.com

©Telif Hakkı 2018 Gazi Üniversitesi Tıp Fakültesi - Makale metnine http://medicaljournal.gazi.edu.tr/ web adresinden ulaşılabilir. ©Copyright 2018 by Gazi University Medical Faculty - Available on-line at web site http://medicaljournal.gazi.edu.tr/

<sup>&</sup>lt;sup>1</sup>Urology Clinic, Izmit SEKA State Hospital, Kocaeli, Turkey

<sup>&</sup>lt;sup>2</sup>Department of Urology, Recep Tayyip Erdoğan University Training and Research Hospital, Rize, Turkey

<sup>&</sup>lt;sup>3</sup>Department of Urology, Van Training and Research Hospital, Van, Turkey

Urethroscopy was performed and the foreign body was seen in the posterior urethra (Fig.3). The foreign body was taken out in one piece using a forceps (Fig.4).

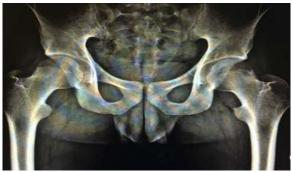

Subsequently, cytoscopy was performed and no other foreign bodies or serious injuries except from local erythematous appearence was seen. The procedure was finished by placing 18 Fr urethral catheter. The patient was discharged from the hospital after removing urethral catheter next day. Antibiotic and antiinflamatory therapy was given. Psychiatric consultation was recommended but was refused by the patient and his partner.

Figure 1. The foreign body could not be detected on pelvic X-ray due to the radiolucency.

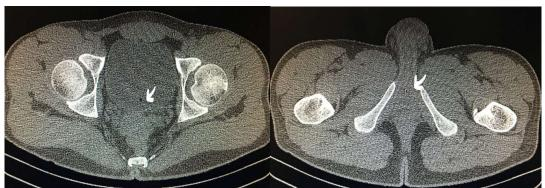

Figure 2. Pelvic computed tomography revealed non-spesific findings like circular structures in air density (white arrows).

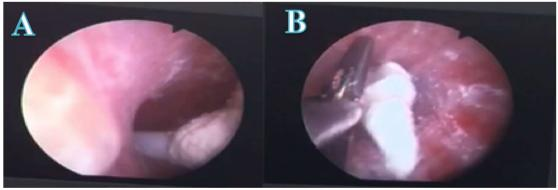

Figure 3. (A) Endoscopic appearance of urethral foreign body. (B) Endoscopic extraction of urethral foreign body with forceps.

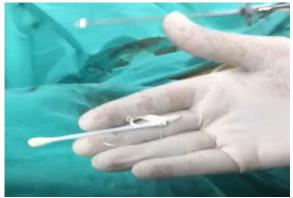

Figure 4. Endoscopically extracted cotton swab.

### DISCUSSION

There are many cases in the literature on urethral foreign bodies including hair clip, tweezer, fastener, paperclip, straw, small balls, pin, cable or cotton swab (4,5) Patients usually admit to the hospital with complaints of urinary retantion, dysuria, pollakuria, hematuria, painful erection and genital pain (3,6). A detailed anamnesis is very important and helpful for diagnosis but it is sometimes hard to get true information because of cultural and social structures. Physical examination should be performed on every patient as palpation of the foreign body in the anterior urethra is an important sign.

Pelvic X-ray, ultrasonography or CT can be performed to identify foreign bodies in the genitourinary tract (1,5,7). Radiographic examination should begin with a pelvic X-ray which is a quick and easy method to apply. However, radiolucent foreign bodies are not able to be seen in pelvic X-ray like in our case. Computed tomography may be used to identify a foreign body with gap inside because it can be seen in air density at the CT examination like in our case. It was possible to view the foreign body, a pen, in the anterior urethra because of the air gap inside in a similar case reported by Sahin et al. (8).

Urethral foreign bodies which are smaller than 1 cm, mobile, distally located, and causing no hematuria may be manually extracted. For the foreign bodies bigger than 1 centimeter and If the foreign body is bigger than 1cm or there is some kind of relationship with urinary bladder, the extraction may be performed by open cystotomy.

**GMJ** 263 Urethral foreign body 2018; 29: 261-263

Cystouretroscopy and extraction with forceps endoscopically, like in our case, may be useful for the foreign bodies which are mobile, bigger than 1 cm and totally located in the urethra . However, endoscopic extraction of urethral foreign bodies may not always be possible open urethrotomy may be needed

If the foreign body was implanted by the patient or his/her sexual partner, psychiatric consultation should be performed for both. Almost every couple, like in our case, refuses the psyhiatric examination and treatment (10).

Urethral foreign bodies are rare urological emergencies and early management is vital. Another important aspect of this situation is that recurrence is possible because of psyhiatric disorders. Psychiatric consultation must be performed in these patients.

### **Conflict of interest**

No conflict of interest was declared by the authors.

### **REFERENCES**

van Ophoven A, deKernion JB. Clinical management of foreign bodies of the genitourinary tract. J Urol. 2000;164:274-87.

Akkuş E, Çetinel B, Talat Z, Solok V. Üretraya Sokulan Yabancı Cisimler. Endoskopi Dergisi 1996: 4: 180-182.

- Akgül T, Huri E, Bağcıoğlu M, Ersoy E, Germiyanoğlu C. Üretral Yabancı Cisim: Bir Olgu. Yeni Tıp Dergisi 2008; 25:121-3.
- Osca JM, Broseta E, Server G, Ruiz JL, Gallego J, Jimenez-Cruz JF. Unusual foreign bodies in the urethra and bladder. Br J Urol. 1991;68:510-2.
- 5. Rahman NU(1), Elliott SP, McAninch JW. Self-inflicted male urethral foreign body insertion: endoscopic management and complications. BJU Int. 2004 94:1051-3.
- Trehan RK, Haroon A, Memon S, Turner D. Successful removal of a telephone cable, a foreign body through the urethra into the bladder: a case report. J Med Case Rep. 2007;1:153.
- Barzilai M, Cohen I, Stein A. Sonographic detection of a foreign body in the urethra and urinary bladder. Urol Int. 2000;64:178-80.
- Sahin C, Demirkol MK, Narter F, Eryildirim B, Sarca K. Urethral Foreign Body: Evaluation of an Interesting Case Guided by the Literature. J Kartal TR 2016;27:158-160
- Palmer CJ, Houlihan M., Psutka SP, Ellis KA, Vidal P, Hollowell Clinical Presentation CMP. . Urethral Foreign Bodies: Management. Urology. 2016;97:257-60.
- Forde JC, Casey RG, Grainger R. An unusual penpal: case report and literature review ofposterior urethral injuries secondary to foreign body insertion. Can J Urol. 2009;16:4757-9.