

# Priapism following a juvenile Russell's viper bite: an unusual case report

Article

Published Version

Creative Commons: Attribution 4.0 (CC-BY)

Open Access

Senthilkumaran, S., Williams, H. F., Patel, K., Trim, S. A., Thirumalaikolundusubramanian, P. and Vaiyapuri, S. ORCID: https://orcid.org/0000-0002-6006-6517 (2021) Priapism following a juvenile Russell's viper bite: an unusual case report. PLoS Neglected Tropical Diseases, 15 (3). ISSN 1935-2735 doi: https://doi.org/10.1371/journal.pntd.0009242 Available at http://centaur.reading.ac.uk/96277/

It is advisable to refer to the publisher's version if you intend to cite from the work. See <u>Guidance on citing</u>.

To link to this article DOI: http://dx.doi.org/10.1371/journal.pntd.0009242

Publisher: Public Library of Science

All outputs in CentAUR are protected by Intellectual Property Rights law, including copyright law. Copyright and IPR is retained by the creators or other copyright holders. Terms and conditions for use of this material are defined in the <u>End User Agreement</u>.



# www.reading.ac.uk/centaur

### CentAUR

Central Archive at the University of Reading

Reading's research outputs online

SYMPOSIUM

# Priapism following a juvenile Russell's viper bite: An unusual case report

## Subramanian Senthilkumaran<sup>1</sup>\*, Harry F. Williams<sup>2</sup>, Ketan Patel<sup>3</sup>, Steven A. Trim<sup>4</sup>, Ponniah Thirumalaikolundusubramanian<sup>5</sup>, Sakthivel Vaiyapuri<sup>6</sup>\*

1 Manian Medical Centre, Erode, Tamil Nadu, India, 2 Toxiven Biotech Private Limited, Coimbatore, Tamil Nadu, India, 3 School of Biological Sciences, University of Reading, Reading, United Kingdom, 4 Venomtech Limited, Sandwich, United Kingdom, 5 Trichy SRM Medical College Hospital & Research Centre, Trichy, Tamil Nadu, India, 6 School of Pharmacy, University of Reading, Reading, United Kingdom

\* maniansenthil76@gmail.com (SS); s.vaiyapuri@reading.ac.uk (SV)

#### Abstract

Following a bite from a juvenile Russell's viper (*Daboia russelii*), a priapism (painful erection) developed rapidly in a 16-year-old male and only subsided after administration of antivenom 3 hours later. Potential mechanisms for this snakebite-induced priapism are unclear but likely due to venom toxins causing nitric oxide (NO) release and subsequent vasodilation of endothelium in the corpus cavernosum, although the possible involvement of other mechanisms cannot be ruled out. We strongly believe that this unusual case report may lead to further scientific research in order to improve the clinical understanding of the pathophysiology of envenomation due to Russell's viper bites. Although it is too early to speculate, further research may also discover the possibilities of developing venom-based candidate molecules to treat sexual dysfunction in males and females.

#### Introduction

Snakebite envenomation (SBE) results in around 140,000 deaths and over 500,000 permanent disabilities globally every year [1,2]. There are over 600 species of venomous snakes worldwide, and they are classified in to 4 major families [3]. Such a wide range of species are associated with a broad spectrum of envenomation effects such as myonecrosis, coagulopathy, flaccid paralysis, acute kidney injury, and post-traumatic stress disorder [4,5]. These pathologies are generally attributed to the functions of diverse venom components from different families of snakes. Here, we report an unusual case of an adolescent male suffering a priapism following a bite from a juvenile Russell's viper (*Daboia russelii*). The history of priapism following venomous bites is primarily limited to spiders, particularly, the Brazilian wandering spider (*Phoneutria nigriventer*), where injection of the venom in male mice caused a sustained priapism, frequently before death [6], although examples involving other spiders as well as various other venomous invertebrates are available [7–9]. To our knowledge, priapism following bites from vertebrates (specifically snakes) currently appears to be not documented in the literature. Hence, we report this unusual case of priapism following a Russell's viper bite and propose the possible mechanisms behind this issue.



#### OPEN ACCESS

**Citation:** Senthilkumaran S, Williams HF, Patel K, Trim SA, Thirumalaikolundusubramanian P, Vaiyapuri S (2021) Priapism following a juvenile Russell's viper bite: An unusual case report. PLoS Negl Trop Dis 15(3): e0009242. https://doi.org/ 10.1371/journal.pntd.0009242

Editor: Elda Eliza Sanchez, Texas A&M University Kingsville, UNITED STATES

Published: March 25, 2021

**Copyright:** © 2021 Senthilkumaran et al. This is an open access article distributed under the terms of the Creative Commons Attribution License, which permits unrestricted use, distribution, and reproduction in any medium, provided the original author and source are credited.

**Funding:** The author(s) received no specific funding for this work.

**Competing interests:** The authors have declared that no competing interests exist.

#### **Case presentation**

A 16-year-old male was brought to the emergency department at around 9:00 pm India Standard Time (IST) presenting a snakebite which he received on his right foot while walking in his garden at around 6:30 pm IST. The offending snake was killed and presented to a qualified herpetologist, who identified it as a juvenile Russell's viper (Fig 1A). On examination, the victim's vital signs were within the normal limits. He was conscious, well oriented, anxious, afebrile, and hemodynamically stable. His systemic examination was unremarkable, and local examination revealed swelling of the foot with fang marks, blistering (Fig 1B), and palpable tender right inguinal lymph nodes. Genital examination revealed an engorged, oedematous, and erect penis with tense and tender corpus cavernosa sparing the corpus spongiosum and glans. There was no colour change to the penis. The testis and the prostate were appeared to be normal. The patient stated that he developed spontaneous penile erection within 15 minutes following the snakebite, and the penis had become unusually erect in a way unfamiliar to the victim. He also stated that he had noticed some discomfort during this erection. He denied any history of genital stimulation or desire for sex or similar experience earlier. His erection has continued for the next 2 hours until he received the antivenom. He has no comorbidities and was not on any medication or an abuser of drugs. There was no history of injury to his perineal area, and he had not used any traditional medicines. There were no markers of autonomic manifestations such as excessive sweating, postural hypotension, or piloerection. His prothrombin time and activated partial thromboplastin time were prolonged. The other haematological, metabolic, and biochemical parameters were within the normal limits (Table 1). The results of urinalysis were found to be not related to this condition. There were no dysmorphic red blood cells observed on microscopic examination (Fig 1C). A screening examination for malaria parasite and sickle solubility test were both negative. The victim has received 100 mL of polyvalent (against the "Big Four" snakes of India; Russell's viper, cobra, saw-scaled

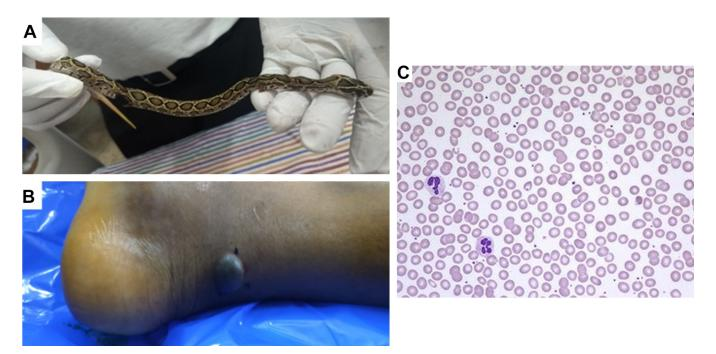

**Fig 1.** (A) The offending snake identified as a juvenile Russell's viper (*Daboia russelii*) by a herpetologist. (**B**) Blistering below the bite site on the right foot of the victim. (**C**) Microscopic examination of blood smear of the victim shows no significant changes in red blood cells.

https://doi.org/10.1371/journal.pntd.0009242.g001

Investigation	Results	Unit	Normal range
Haemoglobin	14.1	gms%	13.0-16.0
Total RBC count	4.61	millions/µL	4.00-5.00
HCT	42.3	%	41.00-50.00
MCV	91.8	fl	81.10-96.00
MCH	30.6	pg	27.20-33.20
MCHC	33.3	%	32-36
Total WBC count	19.6	×10 <sup>3</sup> cells/µL	4.00-11.00
Neutrophils	16.13	×10 <sup>3</sup> cells/µL	2.0-7.0
Lymphocytes	2.17	×10 <sup>3</sup> cells/µL	1.0-3.0
Monocytes	1.09	×10 <sup>3</sup> cells/µL	0.1-08
Eosinophils	0.16	×10 <sup>3</sup> cells/µL	0.02-0.5
Basophils	0.05	×10 <sup>3</sup> cells/µL	0.02-0.1
Platelet count	316	×10 <sup>3</sup> cells/µL	150-450
MPV	9.7	fl	6.5-12.0
PDW	10.2	fl	9.0-13.0
Prothrombin time	19.0	Seconds	11.5-16.0

Table 1.	Basic laboratory	v examination	results of the victim.
----------	------------------	---------------	------------------------

HCT, haematocrit; MCH, mean corpuscular haemoglobin; MCHC, mean corpuscular haemoglobin concentration; MCV, mean corpuscular volume; MPV, mean platelet volume; PDW, platelet distribution width; RBC, red blood cell; WBC, white blood cell.

https://doi.org/10.1371/journal.pntd.0009242.t001

viper, and krait) antivenom (Bharat Serums and Vaccines, India) according to the standard protocol, due to his pathological coagulation profile. His priapism gradually resolved, and total detumescence occurred within 60 minutes following initial administration of antivenom. Overall, the priapism lasted for around 3 hours. He received further 100 mL of antivenom to normalise his coagulation profile over the next 24 hours. During the rest of his stay in the hospital, he had normal early morning erections with no further episodes of priapism. He was discharged on the fifth day following snakebite in a stable condition with normal vital signs and coagulation profile. During the weekly follow-up over a period of 4 weeks, he was found to be stable, and his early morning erections were normal. There was no evidence of post-traumatic stress disorder or any other psychiatric morbidity on this patient.

#### **Case discussion**

Priapism is unpredictable and rarely encountered in clinical practice due to increased (nonischaemic) or decreased (ischaemic) blood flow to penis [10]. Development of penile erection following envenomation and its gradual detumescence following antivenom administration clinically denote that 1 or more components of the venom is likely to have caused the priapism in this victim. Penile erections following exposure to scorpion, widow spider, and box jellyfish venoms have been documented in clinical cases and experimental models, where mechanisms are being investigated [9]. Arachnid envenomation appears to be due to delayed inactivation of sodium channels and downstream calcium flux in corpus cavernosum tissue leading to activation of nitric oxide (NO) synthase (NOS) [9,11,12]. The possible mechanism for penile erection following Russell's viper envenomation may be due to 1 or more toxins of this venom having an effect on molecules such as NO [13], phosphodiesterases (PDE) [14], ion channels, and/or N-methyl-D-aspartate (NMDA) [15] receptors in penile nitrergic nerves present in human corpus cavernosa as they have been shown to play significant roles in the regulation of erection. However, as venoms from juvenile Russell's vipers display reduced expression of proteins [16] and defibrinating enzymes such as ancrod and batroxobin from other vipers have been proposed to treat priapism in humans [17,18], it might be possible that the toxins responsible for this effect may be counteracted in older snakes or only expressed in venoms of juvenile snakes. An imbalance of polyamines in snake venoms [19] might also be responsible for priapism if this effect is mediated through NMDA receptors. Hypopituitarism is also a rare, but well documented, complication of Russell's viper envenomation affecting the sexual organs via pituitary insufficiency [20]. Since Russell's viper venom has neurotoxic manifestations, it is worth considering the action of this venom via brain synaptosomes to demonstrate if this unusual event may be linked with the rare effects on the pituitary gland or peripheral tissues. It is noteworthy that the venom proteins may largely act on the peripheral tissues as they don't usually penetrate the blood-brain barrier [21] except some toxins (e.g., apamin from bee venom) that were reported to pass through this barrier [21,22]. Other lines of enquiry resulting from some priapism case studies suggest  $\alpha 2\delta 1$  subunits of voltage-gated calcium channels [23], the target of pregabalin as responsible for this condition. An equine veterinary case suggests a molecular link between the pituitary pars intermedia and sexual dysfunction [24]. Description of a protein complex within the venom of Russell's viper with reproductive toxicity has been described, and increased NO was noted in the testis of dosed mice, although priapism was absent [25]. NO has long been known to cause relaxation of the corpus cavernosa and is proposed as the mechanism of priapism following envenomation from Tityus serrulatus [26]. Further studies into the action of venoms on pathways such as NO and ion channels might also lead to insights into female sexual dysfunction as the mechanisms are largely shared [27], but so far, this has not been reported in SBE victims. Indeed, female sexual dysfunction is an underdiagnosed and therefore, an undertreated condition which needs significant attention in scientific research [28]. Hence, investigating the impact of venom toxins in this context may not only demonstrate the pharmacological actions behind this unusual envenomation effect of Russell's viper bite but may also reveal potential therapeutic avenues for sexual dysfunction in both males and females.

Although it is too early to speculate the impact of specific venom toxins on sexual dysfunction, this rare case of priapism following a snakebite may point towards further research to determine the beneficial effects of Russell's viper venom toxins for erectile dysfunction (ED). Given that 90% of men over the age of 80 experience dissatisfaction with their sexual function, ED treatments such as PDE5 inhibitors [sildenafil citrate (e.g., viagra, taladafil, and vardenafil)] are highly commercially viable with ongoing research for better alternatives. When NO is released from endothelial cells, as a result of sexual stimulation, it activates soluble guanylate cyclase and consequently causes an increase in cyclic guanosine monophosphate (cGMP), which relaxes smooth muscle, leading to vasodilation and increased blood flow: an erection. These treatments for ED protect cGMP from degradation by inhibiting PDE5 [9] and therefore rely on NO-relaxing nerve fibres as well as corpus cavernous endothelium which limits the number of patients who are able to benefit from such drugs [10]. Therefore, the use of naturally evolved venom toxins might provide better alternatives for sexual dysfunction without undesired side effects. For example, studies involving toxins from the venom of *P. nigriventer* have shown these molecules to provide a promising alternative, and synthetic analogues of the PnTx2-6 have removed side effects such as pain and brain edema [29]. Moreover, these molecules act via a decrease in voltage-gated Na+ channel ( $Na_v$ ) inactivation rates [30] could provide an alternative to PDE5 inhibitors. Currently, there are no known relationships between the venom of Russell's viper and  $Na_V$  channel activation. However,  $Na_V$  channel activators are known from other snake venoms [31]. Interestingly, Russell's viper venom causes vasodilation through voltage and calcium activated potassium channels  $K_v$  and  $K_{Ca}$  [32], hence this possible mechanism can be further investigated for novel ED treatments. In addition, many snake venoms including from Russell's viper contain PDEs [33]. The presence of both venom enzymes and their inhibitors are known from the same venom, and this may potentially to protect the host from their own venom. It is therefore possible that PDE inhibitors are present in Russell's viper venom in addition to PDEs, and these may be out of balance in juvenile snakes.

Unusual cases, such as this, are starting points for unique research to determine the unprecedented mechanisms of venom toxins which may lead to better understanding of the envenomation pathology. At this stage, it is unclear what the causative agent is from Russell's viper venom to induce priapism and what the evolutionary benefit of such a toxin or if it is a rare response from the patient's own physiology. Indeed, priapism is known to be induced by various factors such as sickle cell disease in men [34], the long-term use of certain drugs [35], vasculitis [36], and trauma (e.g., due to rigorous bicycle riding) [37]. Therefore, further research is required to determine the effects of venoms specifically from Russell's viper in inducing priapism. Although this case report does not answer plethora of questions concerning the molecular relationships between snake venom toxins and priapism, the data presented here initiate a new line of research in this highly significant area. Notably, as SBE is common in rural tropical areas, medical practitioners have to be primed to look for unusual complications such as this that can be used both diagnostically and in leading future research. This report also reinforces the need to report unusual clinical cases of both SBE and SBE-induced priapism to determine if this effect is an anomaly or connected with a particular subpopulation of Russell's viper. This clinical case may provide novel platforms for the discovery of new therapeutic agents, research tools, or diagnostics and also demonstrate the importance of attaining a full understanding of envenomation effects to develop improved treatment strategies for SBE.

#### **Ethical statement**

The data collection, consent form, and information sheets were approved by the Institutional Ethics Committee at Toxiven Biotech, Tamil Nadu, India (Reference number: ICMR-Toxiven Ethics 2019–001/002). A written consent was obtained from the victim's parents (as the victim was a minor) to collect and publish the data presented in this article.

#### References

- Kasturiratne A, Wickremasinghe AR, de Silva N, Gunawardena NK, Pathmeswaran A, Premaratna R, et al. The global burden of snakebite: a literature analysis and modelling based on regional estimates of envenoming and deaths. PLoS Med. 2008; 5(11):e218. https://doi.org/10.1371/journal.pmed.0050218 PMID: 18986210
- Chippaux JP. Snake-bites: appraisal of the global situation. Bull World Health Organ. 1998; 76(5):515– 24. PMID: <u>9868843</u>
- Williams HF, Layfield HJ, Vallance T, Patel K, Bicknell AB, Trim SA, et al. The Urgent Need to Develop Novel Strategies for the Diagnosis and Treatment of Snakebites. Toxins (Basel). 2019; 11(6). https:// doi.org/10.3390/toxins11060363 PMID: 31226842
- Gutiérrez JM, Calvete JJ, Habib AG, Harrison RA, Williams DJ, Warrell DA. Snakebite envenoming. Nat Rev Dis Primers. 2017; 3:17063. https://doi.org/10.1038/nrdp.2017.63 PMID: 28905944
- Williams SS, Wijesinghe CA, Jayamanne SF, Buckley NA, Dawson AH, Lalloo DG, et al. Delayed psychological morbidity associated with snakebite envenoming. PLoS Negl Trop Dis. 2011; 5(8):e1255. https://doi.org/10.1371/journal.pntd.0001255 PMID: 21829741
- Leite KR, Andrade E, Ramos AT, Magnoli FC, Srougi M, Troncone LR. Phoneutria nigriventer spider toxin Tx2-6 causes priapism and death: a histopathological investigation in mice. Toxicon. 2012; 60 (5):797–801. https://doi.org/10.1016/j.toxicon.2012.06.006 PMID: 22750220
- Goel SC, Yabrodi M, Fortenberry J. Recognition and successful treatment of priapism and suspected black widow spider bite with antivenin. Pediatr Emerg Care. 2014; 30(10):723–4. <u>https://doi.org/10.1097/PEC.00000000000235</u> PMID: 25275351

- Nickson CP, Currie BJ, Fenner PJ. Priapism and Irukandji syndrome. Ann Emerg Med. 2010; 55 (6):581–2. https://doi.org/10.1016/j.annemergmed.2010.01.006 PMID: 20494230
- Nunes KP, Torres FS, Borges MH, Matavel A, Pimenta AM, De Lima ME. New insights on arthropod toxins that potentiate erectile function. Toxicon. 2013; 69:152–9. https://doi.org/10.1016/j.toxicon.2013. 03.017 PMID: 23583324
- Gratzke C, Angulo J, Chitaley K, Dai YT, Kim NN, Paick JS, et al. Anatomy, physiology, and pathophysiology of erectile dysfunction. J Sex Med. 2010; 7(1 Pt 2):445–75. https://doi.org/10.1111/j.1743-6109. 2009.01624.x PMID: 20092448
- Nunes KP, Cordeiro MN, Richardson M, Borges MN, Diniz SO, Cardoso VN, et al. Nitric oxide-induced vasorelaxation in response to PnTx2-6 toxin from Phoneutria nigriventer spider in rat cavernosal tissue. J Sex Med. 2010; 7(12):3879–88. https://doi.org/10.1111/j.1743-6109.2010.01978.x PMID: 20722794
- Yonamine CM, Troncone LR, Camillo MA. Blockade of neuronal nitric oxide synthase abolishes the toxic effects of Tx2-5, a lethal Phoneutria nigriventer spider toxin. Toxicon. 2004; 44(2):169–72. <a href="https://doi.org/10.1016/j.toxicon.2004.05.016">https://doi.org/10.1016/j.toxicon.2004.05.016</a> PMID: 15246765
- **13.** Xavier FE. Nitrergic perivascular innervation in health and diseases: Focus on vascular tone regulation. Acta Physiol (Oxf). 2020; 230(1):e13484. https://doi.org/10.1111/apha.13484 PMID: 32336027
- Hallén K, Wiklund NP, Gustafsson LE. Inhibitors of phosphodiesterase 5 (PDE 5) inhibit the nerveinduced release of nitric oxide from the rabbit corpus cavernosum. Br J Pharmacol. 2007; 150(3):353– 60. https://doi.org/10.1038/sj.bjp.0706991 PMID: 17179943
- Staudt MD, de Oliveira CV, Lehman MN, McKenna KE, Coolen LM. Activation of NMDA receptors in lumbar spinothalamic cells is required for ejaculation. J Sex Med. 2011; 8(4):1015–26. <u>https://doi.org/</u> 10.1111/j.1743-6109.2010.02168.x PMID: 21235717
- Tun P, Nu Nu L, Aye Aye M, Kyi May H, Khin Aung C. Biochemical and biological properties of the venom from Russell's viper (Daboia russelli siamensis) of varying ages. Toxicon. 1995; 33(6):817–21. https://doi.org/10.1016/0041-0101(95)00032-h PMID: 7676473
- Bell WR Jr. Defibrinogenating enzymes. Drugs. 1997; 54 Suppl 3:18–30; Discussion -1. https://doi.org/ 10.2165/00003495-199700543-00005 PMID: 9360849
- Bell WR, Pitney WR. Management of priapism by therapeutic defibrination. N Engl J Med. 1969; 280 (12):649–50. https://doi.org/10.1056/NEJM196903202801207 PMID: 5764844
- Aird SD, Villar Briones A, Roy MC, Mikheyev AS. Polyamines as Snake Toxins and Their Probable Pharmacological Functions in Envenomation. Toxins (Basel). 2016; 8(10). https://doi.org/10.3390/ toxins8100279 PMID: 27681740
- Antonypillai CN, Wass JA, Warrell DA, Rajaratnam HN. Hypopituitarism following envenoming by Russell's vipers (Daboia siamensis and D. russelii) resembling Sheehan's syndrome: first case report from Sri Lanka, a review of the literature and recommendations for endocrine management. QJM. 2011; 104 (2):97–108. https://doi.org/10.1093/qjmed/hcq214 PMID: 21115460
- Osipov A, Utkin Y. Effects of snake venom polypeptides on central nervous system. Cent Nerv Syst Agents Med Chem. 2012; 12(4):315–28. https://doi.org/10.2174/187152412803760618 PMID: 23270323
- Oller-Salvia B, Teixidó M, Giralt E. From venoms to BBB shuttles: Synthesis and blood-brain barrier transport assessment of apamin and a nontoxic analog. Biopolymers. 2013; 100(6):675–86. https://doi. org/10.1002/bip.22257 PMID: 24281722
- Alsulihem AA, Rabah DM. Priapism associated with pregabalin. Urol Ann. 2014; 6(4):366–8. <u>https://doi.org/10.4103/0974-7796.141012 PMID: 25371619</u>
- Shepard MK, Lee WL, Eggleston RB. Perianesthetic development of diaphragmatic hernia in a horse with equine pituitary pars intermedia dysfunction (PPID). Can Vet J. 2015; 56(1):48–52. PMID: 25565714
- 25. Kumar JR, Basavarajappa BS, Arancio O, Aranha I, Gangadhara NS, Yajurvedi HN, et al. Isolation and characterization of "Reprotoxin", a novel protein complex from Daboia russelii snake venom. Biochimie. 2008; 90(10):1545–59. https://doi.org/10.1016/j.biochi.2008.05.018 PMID: 18573307
- Teixeira CE, de Oliveira JF, Baracat JS, Priviero FB, Okuyama CE, Rodrigues Netto N Jr., et al. Nitric oxide release from human corpus cavernosum induced by a purified scorpion toxin. Urology. 2004; 63 (1):184–9. https://doi.org/10.1016/s0090-4295(03)00785-4 PMID: 14751389
- Musicki B, Liu T, Lagoda GA, Bivalacqua TJ, Strong TD, Burnett AL. Endothelial nitric oxide synthase regulation in female genital tract structures. J Sex Med. 2009; 6 Suppl 3(S3proceedings):247–53. https://doi.org/10.1111/j.1743-6109.2008.01122.x PMID: 19138376
- Clayton AH, Valladares Juarez EM. Female Sexual Dysfunction. Psychiatr Clin North Am. 2017; 40 (2):267–84. https://doi.org/10.1016/j.psc.2017.01.004 PMID: 28477652

- Silva CN, Nunes KP, Torres FS, Cassoli JS, Santos DM, Almeida Fde M, et al. PnPP-19, a Synthetic and Nontoxic Peptide Designed from a Phoneutria nigriventer Toxin, Potentiates Erectile Function via NO/cGMP. J Urol. 2015; 194(5):1481–90. https://doi.org/10.1016/j.juro.2015.06.081 PMID: 26119670
- Matavel A, Fleury C, Oliveira LC, Molina F, de Lima ME, Cruz JS, et al. Structure and activity analysis of two spider toxins that alter sodium channel inactivation kinetics. Biochemistry. 2009; 48(14):3078–88. https://doi.org/10.1021/bi802158p PMID: 19231838
- Deuis JR, Mueller A, Israel MR, Vetter I. The pharmacology of voltage-gated sodium channel activators. Neuropharmacology. 2017; 127:87–108. https://doi.org/10.1016/j.neuropharm.2017.04.014 PMID: 28416444
- Kakumanu R, Kuruppu S, Rash LD, Isbister GK, Hodgson WC, Kemp-Harper BK. D. russelii Venom Mediates Vasodilatation of Resistance Like Arteries via Activation of K(v) and K(Ca) Channels. Toxins (Basel). 2019; 11(4).
- Mitra J, Bhattacharyya D. Phosphodiesterase from Daboia russelli russelli venom: purification, partial characterization and inhibition of platelet aggregation. Toxicon. 2014; 88:1–10. <u>https://doi.org/10.1016/j.toxicon.2014.06.004</u> PMID: 24932740
- Arduini GAO, Trovó de Marqui AB. Prevalence and Characteristics of Priapism in Sickle Cell Disease. Hemoglobin. 2018; 42(2):73–7. https://doi.org/10.1080/03630269.2018.1452760 PMID: 29745276
- Scherzer ND, Reddy AG, Le TV, Chernobylsky D, Hellstrom WJG. Unintended Consequences: A Review of Pharmacologically-Induced Priapism. Sex Med Rev. 2019; 7(2):283–92. <u>https://doi.org/10.1016/j.sxmr.2018.09.002</u> PMID: 30503727
- Lakhanpal S, Lie JT, Karper RE, Anderson LE, Cohen SB, Fleischmann RM. Priapism as a manifestation of isolated genital vasculitis. J Rheumatol. 1991; 18(6):902–3. PMID: 1895273
- De Rose AF, Paraboschi I, Mantica G, Szpytko A, Ackermann H, De Caro G, et al. Cycling Trauma as a Cause of Arterial Priapism in Children and Teenagers. Rev Urol. 2017; 19(4):273–7. https://doi.org/10. 3909/riu0768 PMID: 29472833