

Providence St. Joseph Health

Providence St. Joseph Health Digital Commons

Articles, Abstracts, and Reports

2-1-2021

Immune checkpoint inhibitor therapy in HIV-associated Merkel cell carcinoma: A case series of 3 patients.

Song Y Park

Candice Church

Nora A Alexander

Michi M Shinohara

Kelly G Paulson

Swedish Cancer Institute, Seattle/Edmonds, Washington.

See next page for additional authors

Follow this and additional works at: <https://digitalcommons.psjhealth.org/publications>



Part of the [Immunotherapy Commons](#), and the [Oncology Commons](#)

Recommended Citation

Park, Song Y; Church, Candice; Alexander, Nora A; Shinohara, Michi M; Paulson, Kelly G; Lewis, Karl D; Lee, Nancy S; and Nghiem, Paul, "Immune checkpoint inhibitor therapy in HIV-associated Merkel cell carcinoma: A case series of 3 patients." (2021). *Articles, Abstracts, and Reports*. 4337.
<https://digitalcommons.psjhealth.org/publications/4337>

This Article is brought to you for free and open access by Providence St. Joseph Health Digital Commons. It has been accepted for inclusion in Articles, Abstracts, and Reports by an authorized administrator of Providence St. Joseph Health Digital Commons. For more information, please contact digitalcommons@providence.org.

Authors

Song Y Park, Candice Church, Nora A Alexander, Michi M Shinohara, Kelly G Paulson, Karl D Lewis, Nancy S Lee, and Paul Nghiem

Immune checkpoint inhibitor therapy in HIV-associated Merkel cell carcinoma: A case series of 3 patients



Song Y. Park, MD,^a Candice Church, PhD,^a Nora A. Alexander, BS,^a Michi M. Shinohara, MD,^a Kelly G. Paulson, MD, PhD,^b Karl D. Lewis, MD,^c Nancy S. Lee, MD,^d and Paul Nghiem, MD, PhD^a
Seattle/Edmonds, Washington; Aurora, Colorado; and San Diego, California

Key words: AIDS; anti-PD-(L)1 agent; HIV; immunotherapy; MCC; Merkel cell carcinoma.

INTRODUCTION

Merkel cell carcinoma (MCC) is an aggressive skin cancer, which is about twice as likely to metastasize as compared with melanoma.¹ There are 2 distinct biological pathways for developing MCC: Merkel cell polyomavirus (MCPyV)-induced and ultraviolet light-induced.² In individuals immunosuppressed by HIV infection, the risk of developing MCC is 13-fold higher than for the general population.¹ Historically, outcomes have been dismal, with a 2-year disease-specific survival rate of 0% in 1 published case series.³

Recently, anti-programmed cell death 1 (PD-1) and anti-programmed death ligand 1 (PD-L1) agents in immunocompetent patients with advanced MCC (aMCC) demonstrated a ~60% response rate and a durable benefit in the majority of responding patients.⁴ Based on these data, these agents have emerged as the treatment of choice for aMCC. However, immunosuppressed individuals, including those who are HIV-positive, have been excluded from clinical trials with anti-PD-(L)1 agents due to concerns about efficacy and potential for inadvertent augmentation of infectious and/or inflammatory activity.⁵ It is, therefore, unknown whether immune checkpoint inhibitors (ICI), including anti-PD-(L)1 treatment, are effective for HIV-positive patients with aMCC.

Abbreviations used:

aMCC:	advanced Merkel cell carcinoma
CR:	complete response
ICI:	immune checkpoint inhibitors
IHC:	immunohistochemistry
MCC:	Merkel cell carcinoma
MCPyV:	Merkel cell polyomavirus
PD-1:	anti-programmed cell death-1
PD-L1:	anti-programmed death ligand-1
PET:	positron emission tomography
RT:	radiation treatment

To better understand the clinical and biological features of HIV-positive aMCC patients treated with ICI, we performed a comprehensive review of our Seattle-based IRB-approved repository of MCC patient data and specimens. We have also described biomarker analyses, including immune cell infiltration, tumor MCPyV status, and intratumoral expression of PD-1 and PD-L1.

CASE REPORT

Among the ~1500 MCC patients diagnosed between 1980 and 2020, we identified 10 patients with a history of HIV at the time of their MCC diagnosis. Distant metastatic disease eventually developed in all the 10 patients. Among these patients, 3 were treated with ICI therapy.

From the University of Washington^a; Swedish Cancer Institute, Seattle/Edmonds^b; University of Colorado Cancer Center, Aurora^c; and Kaiser Permanente, Hematology and Oncology, San Diego.^d

Drs Lee and Nghiem are co-corresponding authors.

Funding sources: Supported by NIH grants 1P01CA-225517, K24-CA139052. This research was funded in part through the NIH/NCI Cancer Center Support Grant P30-CA015704, the MCC Patient Gift Fund, and the Kelsey Dickson Team Science Courage Research Team Award Prostate Cancer Foundation.

IRB approval status: All studies were performed in accordance with the Helsinki principles and were approved by the Institutional Review Board at the Fred Hutchinson Cancer Research Center (IRB #6585). All patients included in this study provided

informed consent for their clinical data to be analyzed for research purposes.

Correspondence to: Paul Nghiem, MD, PhD, University of Washington Dermatology/Medicine, 850 Republican Street, Brotman Building, Room 242, Seattle, WA 98109. E-mail: pnghiem@uw.edu.

JAAD Case Reports 2021;8:28-33.
 2352-5126

© 2020 by the American Academy of Dermatology, Inc. Published by Elsevier, Inc. This is an open access article under the CC BY-NC-ND license (<http://creativecommons.org/licenses/by-nc-nd/4.0/>).

<https://doi.org/10.1016/j.jdcrr.2020.11.020>

Patient 1

Patient 1 was a 55-year-old man who was initially diagnosed with MCC involving the right neck and parotid gland. The patient underwent a parotidectomy and neck dissection, followed by adjuvant radiation treatment (RT) of both the right parotid and right side of the neck. Ten months after diagnosis, metastatic disease developed in the patient's abdomen and peritoneum.

The patient was diagnosed with HIV 30 years earlier. Over this period, he had been treated with an antiretroviral regimen consisting of ritonavir, darunavir, raltegravir, emtricitabine, tenofovir, and alafenamide. His HIV viral load was consistently undetectable; however, his CD4 count persistently remained in the AIDS-defining range of 150–200 cells/mm³. He had a history of oral candidiasis but no other recent AIDS-defining illnesses.

The patient was offered pembrolizumab every 3 weeks. A positron emission tomography/computed tomography (PET/CT) scan following 4 cycles showed a complete response (CR) with resolution of PET-avid disease (Fig 1, A, B). Besides grade 1 fatigue, the patient tolerated immunotherapy well without any major side effects. After 26 months of treatment and maintaining a CR, the patient decided to stop infusions. Three months later, the patient restarted pembrolizumab, when he developed a minimally fluorodeoxyglucose-PET-avid lesion in the right aspect of the neck. The patient's previous MCC was highly fluorodeoxyglucose-avid at diagnosis (typical for MCC in general), but pembrolizumab was restarted for possible disease recurrence. Biopsy was not performed as per the patient's wish. In the PET/CT 4 months later, the right neck lesion remained stable, but it resolved 1 year later. Since resuming pembrolizumab, he has remained without clinically detectable disease at 45 months from the initial diagnosis of metastasis. His HIV status and CD4 levels are stable, and his viral load remained undetectable throughout his treatment course.

Biomarker and immunohistochemistry (IHC) analysis of the pretreatment, formalin-fixed, paraffin-embedded tumor biopsy samples of the patient's metastatic MCC were performed at the Fred Hutchinson Cancer Research Center Histopathology Lab and assessed by a dermatopathologist (M.M.S.). Despite low peripheral CD4+ counts (128 cell/mm³ on the day of biopsy), intratumoral CD8+ (infiltration score of 3; 434–582 cells/mm³)⁶ and CD4+ T cells were observed (12 cells/mm² intratumorally) (Fig 1, C, D). Furthermore, tumor biopsy sections were positive for PD-1 and PD-L1 expression (Fig 2, D, E).^{7,8} IHC expression of MCPyV large T antigen

(Santa Cruz Biotechnology clone CM2B4) was negative, which suggests that the patient's MCC tumor was virus-negative MCC (Fig 2, C').

Patient 2

Patient 2 was a 64-year-old man who was initially diagnosed with MCC involving a 6-cm tumor of the left buttock, which spread to the ipsilateral inguinal lymph nodes. The patient underwent removal of the involved lymph nodes, followed by RT. Nine months after the initial diagnosis, metastatic disease developed in the left leg muscles and adenopathy along the left iliac chain and retroperitoneum.

The patient's HIV infection had been diagnosed >30 years earlier. Antiretroviral therapy included darunavir, dolutegravir, and raltegravir. The HIV viral load was consistently undetectable, with a stable CD4 count between 1500 and 1600 cells/mm³. The patient experienced a decrease in the CD4 count to 500 cells/mm³ after RT, which gradually recovered to about 700 cells/mm³.

The patient received pembrolizumab every 3 weeks. A CT scan following 5 cycles of immunotherapy showed CR (Fig 1, E, F). The patient tolerated the treatment well without any major side effects. He continues to have no detectable disease after 22 months of pembrolizumab treatment. His HIV status and CD4 levels are stable, and his viral load remained undetectable throughout the treatment course.

Biomarker and IHC analyses of the pretreatment tumor biopsy samples of his aMCC were performed in the same manner as for patient 1. Intratumoral CD8+ (infiltration score of 2; 180–433 cells/mm³) and CD4+ T cells were observed (7 cells/mm² intratumorally) (Fig 1, G, H). Tumor biopsy sections were positive for expression of PD-1 and PD-L1 (Fig 2, H, I). IHC expression of MCPyV large T antigen was positive (Fig 2, G).

Patient 3

Patient 3 was a 64-year-old man who was initially diagnosed with MCC of the posterior scalp with microscopic involvement of the ipsilateral neck lymph nodes. The patient underwent wide local excision of the primary lesion, sentinel lymph node biopsy, and RT of the scalp and neck. However, his disease continued, and multiple lesions developed on his scalp, liver, and bone lesions. He received an 8-Grey single-fraction RT to the skin lesions, followed by 2 cycles of chemotherapy with carboplatin and etoposide with short-term benefit.

The patient's HIV infection had been diagnosed 9 years before and was treated with

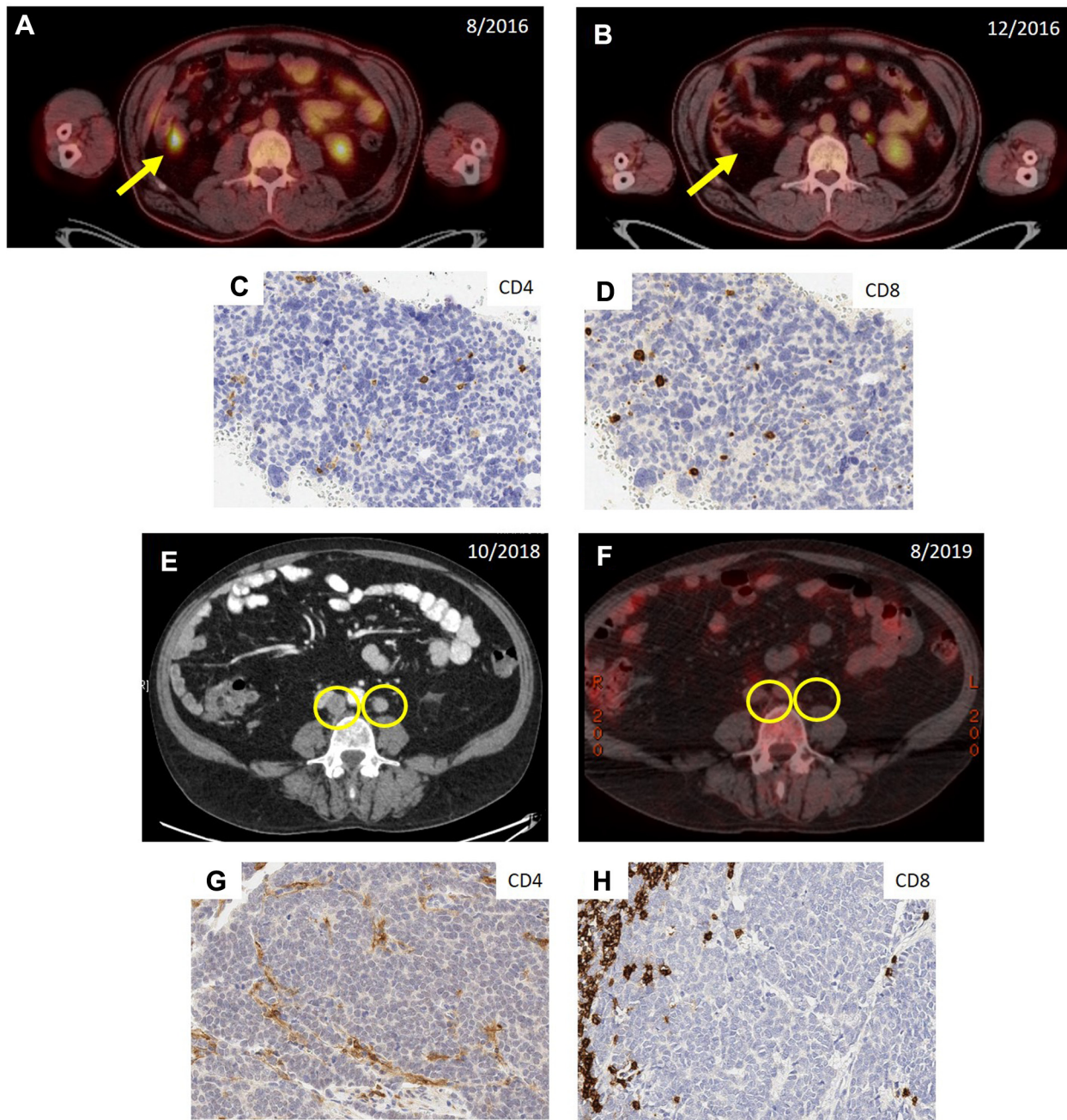

Fig 1. Changes in patient 1 MCC tumor size in the right aspect of the mid-abdomen (2.6×1.7 cm), which resolved after 4 doses of pembrolizumab treatment (**A**, **B**), and IHC of pretreatment tissue demonstrating moderate intratumoral CD4+ and CD8+ immune infiltrate (**C**, **D**). Changes in patient 2 MCC tumors near the aortoiliac bifurcation (L, 2.9×1.5 cm; R, 2.5×2.2 cm), which resolved after 10 months of pembrolizumab treatment (**E**, **F**), and IHC stains demonstrating intratumoral CD4+ and CD8+ immune infiltrate (**G**, **H**). IHC, Immunohistochemistry; MCC, Merkel cell carcinoma.

efavirenz-emtricitabine-tenofovir. His HIV viral load remained consistently undetectable, with a stable CD4 count between 500 and 700 cells/mm³.

Within 2 months of completion of chemotherapy, the patient's disease progressed, and he started pembrolizumab. The patient's MCC

continued progressing, despite the addition 1 dose of ipilimumab. Radioactive sphere embolization of the liver was added one month later, with continued infusion of pembrolizumab every 3 weeks. Despite multiple lines of immunotherapy, the patient's MCC progressed. Unfortunately, his disease did not

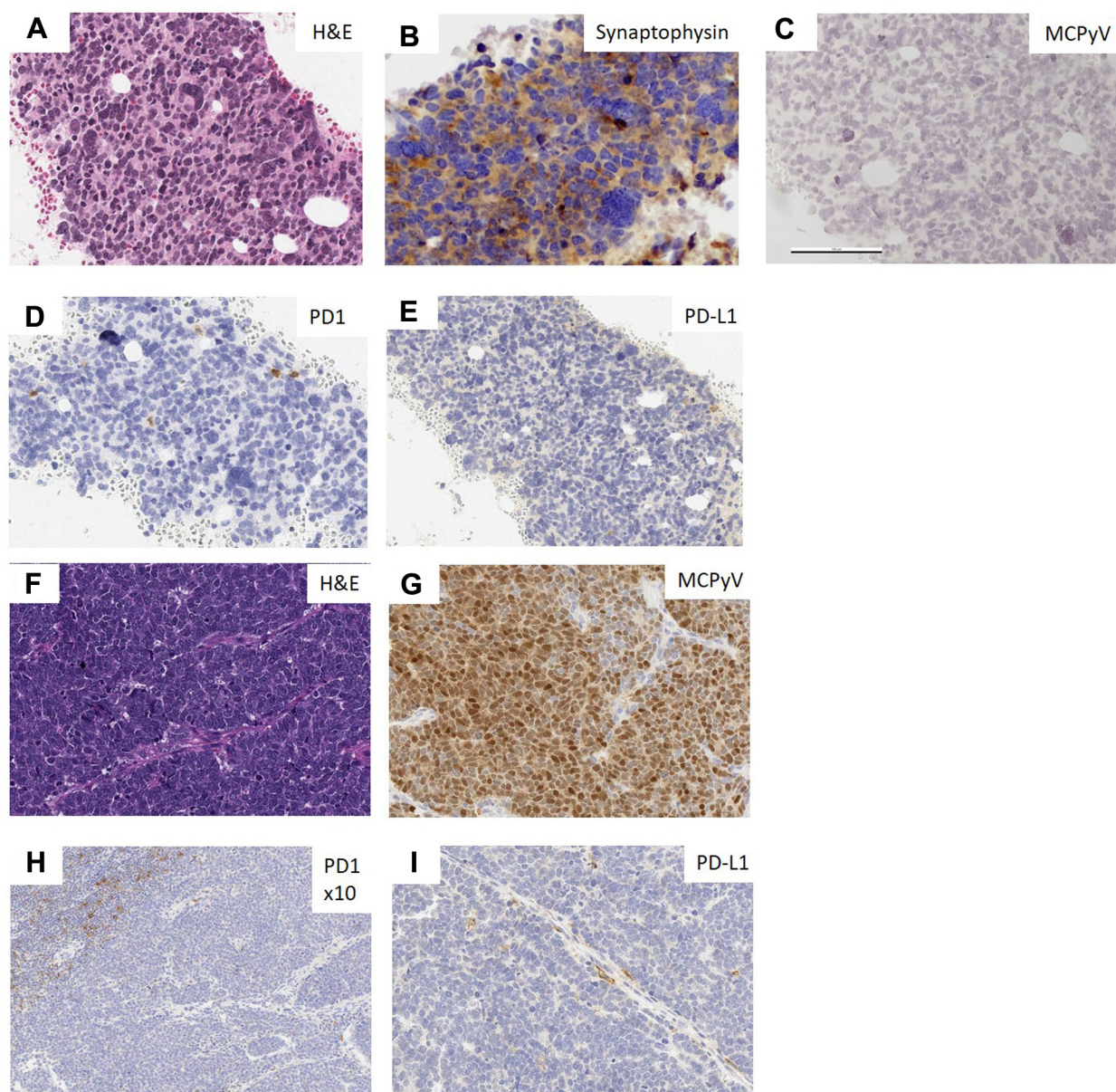

Fig 2. IHC of pretreatment tissue. Patient 1 (**A-E**). **A**, Hematoxylin-eosin staining of the tumor tissue demonstrating a poorly differentiated, pleomorphic neuroendocrine carcinoma (original magnification: $\times 20$). **B**, Positive synaptophysin. **C**, Negative Merkel cell polyomavirus large T antigen expression (clone CM2B4). **D**, Positive PD-1 expression. **E**, Positive PD-L1 expression (original magnification: $\times 20$). Positivity for PD-L1 was defined as $>1\%$ expression by tumor or immune cells⁷ and positivity for PD-1 defined as any expression observed in the tumor infiltrating lymphocytes.⁸ Patient 2 (**F-I**). **F**, Hematoxylin-eosin staining of the tumor tissue demonstrating a poorly differentiated, pleomorphic neuroendocrine carcinoma (original magnification: $\times 20$). **G**, Positive Merkel cell polyomavirus large T antigen expression within the tumor. **H**, Positive PD-1 expression. **I**, Positive PD-L1 expression (original magnification: $\times 20$, except for PD1 expression to show junction between the inflammation and the tumor in a lymph node). *IHC*, Immunohistochemistry; *PD-1*, anti-programmed cell death 1; *PD-L1*, anti-programmed death ligand 1.

respond to subsequent therapies, and the patient succumbed to disease 4 months after initiating pembrolizumab. His MCC was MCPyV-positive,

which was confirmed by an MCPyV-specific oncoprotein antibody test.⁹ Tumor tissue was not available for analysis.

Table I. Comparison of case reports describing the use of anti-PD-(L)1 for metastatic MCC in patients with HIV

References	Age (y)	Sex	ECOG	Treatment	Prior systemic therapy	Viral load at start of treatment (copies/mL)	CD4 counts at start of treatment (cells mm ³)	First diagnosis of HIV	Antiretroviral therapy	Viral load during ICI (copies/mL)	IRAEs	Best response	PFS (mo)	OS (mo)
Patient 1	55	M	0	Pembrolizumab 2 mg/kg q3w	None	Undetectable	150-200 (remained stable during ICI)	30 years before ICI	Ritonavir, darunavir, raltegravir, emtricitabine, tenofovir, alafenamide	Undetectable	Grade 1 fatigue	CR	26*	45
Patient 2	64	M	0	Pembrolizumab 2 mg/kg q3w	None	Undetectable	500-700 (remained stable during ICI)	30 years before ICI	Darunavir, dolutegravir, raltegravir	Undetectable	None	CR	22	22
Patient 3	64	M	0	Pembrolizumab 2 mg/kg q3w, ipilimumab 50 mg, 1 dose	cisplatin and etoposide	Undetectable	500-700 (remained stable during ICI)	9 years before ICI	Efavirenz-emtricitabine-tenofovir	Undetectable	None	PD	0	3
Heppt et al, 2017 ¹⁰	58	M	0	Pembrolizumab 2 mg/kg q3w	liposomal doxorubicin	20	76 (increased to 223 during ICI)	6 months before ICI	Emtricitabine, tenofovir, dolutegravir	54 at 3 mo, 102 at 6 months, and <20 at 12 mo from ICI	Grade 1 pneumonitis	CR	8	10
Homs et al, 2018 ⁸	39	M	0	Avelumab 10 mg/kg q 2w	cisplatin and etoposide	>110,000, decreased to 2000 after antiretroviral therapy	Unknown	1 year before ICI (during work-up for MCC diagnosis)	Details unknown	unknown	Grade 2 thyroiditis and hypothyroidism	CR	5	5
Linge et al, 2018 ⁹	60	M	0-1	Pembrolizumab 2 mg/kg q3w, followed by avelumab 10 mg/kg q2w	adjuvant doxorubicin	127,000	174 (increased to 238 during ICI)	6 months before initial ICI (during screening for a trial)	Emtricitabine, tenofovir, dolutegravir	42 at 18 mo from ICI	Unknown	PD on pembrolizumab, avelumab was in adjuvant	3	24

CR, Complete response; ECOG, Eastern Cooperative Oncology Group; F, female; ICI, immune checkpoint inhibitor; IRAEs, immune-related adverse events; M, male; MCC, Merkel cell carcinoma; OS, overall survival; PD, progressive disease; PFS, progression-free survival.

*After 26 months of pembrolizumab treatment and maintaining a CR, the patient stopped infusions. A fluorodeoxyglucose-PET-avid lesion developed in the right side of his neck 3 months later. The lesion was not biopsied, and patient resumed pembrolizumab. The neck lesion in the right side remained stable in the subsequent PET/CT scans and had resolved 1 year later. The patient remains with no clinically detectable disease at 45 months from the initial diagnosis of metastatic disease.

DISCUSSION

While anti-PD-(L)1 agents have become a standard treatment for aMCC, HIV-positive patients have been excluded from most previous trials. Therefore, limited data exist in terms of ICI use for HIV-positive patients with aMCC.

In our cohort of ~1500 MCC patients, we identified 3 individuals with chronic HIV infection treated with ICIs for aMCC. Despite a chronic AIDS-defining low CD4+ count, patient 1 experienced a durable CR without any HIV or immune-related complications. Interestingly, despite the HIV status, the patients whose MCC disease responded to ICIs both had an immune-favorable MCC tumor microenvironment, including a CD8+ infiltrated pattern of T cells and PD-L1 expression of greater than 1%.

Unfortunately, one individual's disease (patient 3) progressed on multiple lines of ICI. It is possible that bone marrow suppression, caused by 2 initial cycles of chemotherapy, may have affected his response to ICI. Multiple studies have shown that the response rate to anti-PD-(L)1 agents after chemotherapy is lower than for first-line systemic treatment in immunocompetent patients.⁴ It is therefore plausible that HIV-positive patients have a more beneficial response to anti-PD-(L)1 for their aMCC, if it is used as a first-line treatment.

Three other case reports in the literature describe anti-PD-(L)1 responses for aMCC in patients with HIV (Table 1).¹⁰⁻¹² To the best of our knowledge, the cases reported here represent the longest follow-up to date.

While we cannot estimate the overall response rate based on our small number of cases, our data do support that HIV-positive MCC patients can experience favorable responses to anti-PD-(L)1 agents. This is further supported by a recent systematic review of case reports of ICI use across different malignancies, which found that ICIs had similar objective responses in HIV-positive patients when compared with HIV-negative patients.¹³

Pembrolizumab has been used for the treatment of other cancers in individuals with HIV, and early reports from the CITN-12 trial suggest that toxicity is tolerable in those with HIV.¹⁴ Given the rarity of both HIV and MCC, very few cases are observed in the US, and a large prospective trial is not feasible. However, given the demonstrated 0% MCC-specific 2-year survival among 7 patients with HIV treated with prior approaches,³ we believe that these findings provide support for the use of PD-(L)1 inhibitors in the first-line in patients with HIV and aMCC.

Conflicts of interest

Dr Nghiem has received consulting fees from EMD Serono, Pfizer, Sanofi/Regeneron, and 4SC and research grant support from Bristol-Meyers Squibb. Dr Paulson has received research grant support from EMD Serono, Bluebird Biosciences, and Merck. Dr Lewis has received consulting fees from Merck and Regeneron and research grant support from Bristol-Meyers Squibb, Merck, Regeneron, and EMD Serono. Author Alexander and Drs Park, Church, Shinohara, Lewis, and Lee have no conflicts of interest to declare.

REFERENCES

1. Becker JC, Stang A, DeCaprio JA, et al. Merkel cell carcinoma. *Nat Rev Dis Primers*. 2017;3(1):17077.
2. Eid M, Nguyen J, Brownell I. Seeking standards for the detection of Merkel cell polyomavirus and its clinical significance. *J Invest Dermatol*. 2017;137(4):797-799.
3. Cook M, Baker K, Redman M, et al. Differential outcomes among immunosuppressed patients with Merkel cell carcinoma: impact of immunosuppression type on cancer-specific and overall survival. *Am J Clin Oncol*. 2019;42(1):82-88.
4. Nghiem P, Bhatia S, Lipson EJ, et al. Durable tumor regression and overall survival in patients with advanced Merkel cell carcinoma receiving pembrolizumab as first-line therapy. *J Clin Oncol*. 2019;37(9):693-702.
5. Barber DL, Sakai S, Kudchadkar RR, et al. Tuberculosis following PD-1 blockade for cancer immunotherapy. *Sci Transl Med*. 2019;11(475):eaat2702.
6. Paulson KG, Iyer JG, Tegeder AR, et al. Transcriptome-wide studies of merkel cell carcinoma and validation of intratumoral CD8+ lymphocyte invasion as an independent predictor of survival. *J Clin Oncol*. 2011;29(12):1539-1546.
7. Nghiem PT, Bhatia S, Lipson EJ, et al. PD-1 blockade with pembrolizumab in advanced Merkel cell carcinoma. *N Engl J Med*. 2016;374(26):2542-2552.
8. Taube JM, Klein A, Brahmer JR, et al. Association of PD-1, PD-1 ligands, and other features of the tumor immune microenvironment with response to anti-PD-1 therapy. *Clin Cancer Res*. 2014;20(19):5064-5074.
9. Paulson KG, Lewis CW, Redman MW, et al. Viral oncoprotein antibodies as a marker for recurrence of Merkel cell carcinoma: A prospective validation study. *Cancer*. 2017;123(8):1464-1474.
10. Al Homsy MU, Mostafa M, Fahim K. Favorable response to treatment with avelumab in an HIV-positive patient with advanced Merkel cell carcinoma previously refractory to chemotherapy. *Case Rep Oncol*. 2018;11(2):467-475.
11. Linge A, Rauschenberg R, Blum S. Successful immunotherapy and irradiation in a HIV-positive patient with metastatic Merkel cell carcinoma. *Clin Transl Radiat Oncol*. 2018;15:42-45.
12. Heppt MV, Schlaak M, Eigentler TK, et al. Checkpoint blockade for metastatic melanoma and Merkel cell carcinoma in HIV-positive patients. *Ann Oncol*. 2017;28(12):3104-3106.
13. Shah NJ, Al-Shbool G, Blackburn M, et al. Safety and efficacy of immune checkpoint inhibitors (ICIs) in cancer patients with HIV, hepatitis B, or hepatitis C viral infection. *J Immunother Cancer*. 2019;7(1):1-8.
14. Uldrick TS, Gonçalves PH, Fling S, Emu B, Ernstoff MS, Kaiser J. Interim safety analysis of CITN-12: pembrolizumab in patients with HIV and cancer. *CROI Meeting*. 2018:4-7.