



Title	Subcapsular hematoma after ureteroscopy and laser lithotripsy
Author(s)	Chiu, PK; Chan, CK; Ma, WK; To, KC; Cheung, FK; Yiu, MK
Citation	Journal of Endourology, 2013, v. 27 n. 9, p. 1115-1119
Issued Date	2013
URL	http://hdl.handle.net/10722/186336
Rights	Creative Commons: Attribution 3.0 Hong Kong License

Subcapsular Hematoma After Ureteroscopy and Laser Lithotripsy

Peter Ka-Fung Chiu, MRCSEd, Chun-Ki Chan, MRCSEd, Wai-kit Ma, FRCSEd(urol),
Kim-Chung To, FRCSEd(urol), Fu-Keung Cheung, FRCSEd(urol), and Ming-kwong Yiu, FRCSEd(urol)

Abstract

Background and Purpose: Renal hematoma after ureteroscopic lithotripsy (URSL) using holmium:yttrium-aluminum-garnet (Ho:YAG) laser is a rare complication. We aimed to review our center's experience of post-URSL subcapsular hematoma.

Patients and Methods: From 2007 to 2012, 1114 URSLs using 7.5F semi-rigid ureteroscopes were performed. Patients with post-URSL symptomatic renal hematoma were reviewed. Perioperative information on patients' preoperative morbidity, renal function, stone characteristics, and degree of hydronephrosis were reviewed. Operative information, postoperative presentation of symptoms, changes in blood parameters, CT findings, and subsequent management were documented.

Results: Post-URSL subcapsular hematoma was diagnosed in 4 of 1114 (0.36%) patients, who ranged in age from 43 to 63 years. Preoperative imaging showed that all four patients had obstructing proximal ureteral stones ranging in size from 0.7 to 2.1 cm, and three of them had thin renal cortices. Pressure bags were not used, and Double-J ureteral stents were inserted in all cases. All four patients had the triad of loin pain, fever, and significant hemoglobin drop necessitating transfusion. Three patients presented within 2 days of URSL, and one patient presented on day 20. One patient was treated conservatively and recovered with bed rest and antibiotics. Urgent angiography was performed on one patient in view of a significant drop in hemoglobin, but no embolization was needed. One patient underwent ultrasonography-guided drainage of the hematoma, and another had an emergency open clot evacuation because of significant compression on the kidney by the hematoma. Follow-up CT scans confirmed the resolution of the hematoma in all cases.

Conclusions: Post-URSL subcapsular hematoma is a rare but potentially serious complication. A high index of suspicion is needed when patients present with significant loin pain and fever after URSL for obstructing proximal ureteral stones with thin renal cortices. The management of post-URSL subcapsular hematomas needs to be customized for each patient.

Introduction

URETEROSCOPIC LITHOTRIPSY (URSL) with holmium:yttrium-aluminum-garnet (Ho:YAG) laser is effective and safe for managing ureteral stones,¹ and is one of the most common procedures in urology. Given the development of smaller caliber ureteroscopes and the refinement of endoscopic techniques, complication rates are generally regarded as low. Major complications occur in fewer than 0.1% of cases.² Among the major complications, renal hematoma after URSL has only been reported in two case reports and one case series.^{3–5} Nuttall and associates² reviewed 48 studies on URSL complications that covered 4454 URSLs and found only one case of perinephric hematoma.

We believe that more attention to this rare but potentially serious complication is warranted. Consequently, we con-

ducted a detailed analysis of our cases of subcapsular and perinephric hematoma after URSL with Ho:YAG laser. The presentation, common characteristics, and customized management of each case are discussed.

Patients and Methods

All URSLs performed in our center from January 2007 to March 2012 were retrospectively reviewed, and cases with post-URSL subcapsular hematoma were identified and studied in detail. Patient demographics, stone characteristics on CT or intravenous urography (IVU), the presence of hydronephrosis, intraoperative findings, presentation of renal hematoma, and treatment of each patient were documented and compared.

URSL was performed with a 7.5F semi-rigid nonirrigating ureteroscope under general anesthesia. A 0.035-inch Terumo

safety guidewire and an 8F infant feeding tube for bladder drainage were used in every case. The ureteroscope was introduced into the ureter without dilation under direct vision and/or fluoroscopic guidance. The irrigating saline solution was positioned 80 cm above the patient. A 0.365 μm Ho:YAG laser fiber was used for lithotripsy, and the energy setting was set at 0.6 to 1.0 J at a rate of 6 to 10 Hz. Laser fragmentation of stones was performed until they were in 1-2 mm fragments. A 6F or 7F Double-J stent was inserted and kept in for 4 to 6 weeks most of the time, according to the decision of the surgeon. Patients without fever or loin pain were usually discharged within 24 to 36 hours after the procedure.

For patients with persistent fever or loin pain or necessitating readmission, continued antibiotic therapy and close monitoring were enforced. If accompanied by a concomitant drop in hemoglobin not attributable to other causes, the pain and fever were suspected to be procedure-related and CT urography with contrast was performed to confirm the diagnosis of renal hematoma. Individualized treatment was

adopted according to the patient's vital signs and response to medical therapy.

Results

Of the 1114 URSLs performed in the 5-year period, 4 (0.36%) cases of subcapsular hematoma were identified (Table 1). The four patients were two men and two women between 43 and 63 years of age. Three of the patients were obese with a body mass index (BMI) $>25 \text{ kg/m}^2$. The serum creatinine level before URSL was normal in three patients and mildly impaired in one (158 $\mu\text{mol/L}$). Preoperative serum platelet level and International Normalized Ratio were all normal. No patient was receiving antiplatelet or anticoagulant medication. Regarding the stone characteristics, all were radiopaque obstructive upper ureter stones ranging from 0.7 to 2.1 cm, associated with mild to severe hydronephrosis. Fever, loin pain, and a significant drop in hemoglobin level (3–5 g/dL) were the presenting symptoms in all four patients, and all of

TABLE 1. CLINICAL DETAILS OF THE FOUR PATIENTS WITH POSTURETEROSCOPIC LITHOTRIPSY RENAL HEMATOMAS

	Patient 1	Patient 2	Patient 3	Patient 4
Age/sex	63/M	50/F	63/F	43/F
BMI	27.3	22.7	27.2	39.3
Medical history	Hypertension, bilateral renal stones, prostate cancer pending prostatectomy	Good past health	Hypertension, diabetes	Hyperlipidemia, asthma, endometriosis
Baseline serum creatinine ($\mu\text{mol/L}$)	66	158	70	69
Location	Proximal (left)	Proximal (right)	Proximal (right)	Proximal (right)
Size	1.5 cm	2.1 cm	2.1 cm	0.7 cm
Hydronephrosis	Severe	Severe	Severe	Mild
Renal cortex	Thin	Thin 1 cm	Thin 1 cm	Normal 2.8 cm
Procedure duration	150 min	95 min	66 min	30 min
Double-J stent size	F 7	F 7	F 6	F 6
Residual stone	Stone clearance	1 cm renal stone	Multiple renal stones	5 mm renal stone
Intraoperative findings	Tight ureteral orifice and tortuous ureter	Tightly impacted stone	Tortuous ureter and tightly impacted stone	Tortuous ureter, o ureteral stone seen
Presentation day	Day 1	Day 2	Day 2	Day 20
Postoperative presentation	Hematuria, loin pain, fever	Fever, loin pain	Fever, loin pain	Fever, loin pain
CT findings	10.5 \times 5.5 \times 18 cm subcapsular hematoma	2.6 \times 8.2 \times 10 cm subcapsular hematoma	7 \times 9.5 \times 11 cm subcapsular hematoma	20 \times 10 \times 10 cm subcapsular hematoma
Hb drop from baseline	4.4 g/dL	3 g/dL	5 g/dL	5 g/dL
Packed cells transfusion	2 units	2 units	2 units	2 units
Progress	Fever and symptom subside	Persistent fever	Further drop of Hb	Potential Page kidney
Management	Conservative	Ultrasonography guided drainage of 10 mL hematoma	Angiogram: No significant contrast extravasation; no embolization done	Open evacuation of 500 mL hematoma
Hospital stay	14 days	13 days	12 days	59 days
Creatinine on FU	70	182	66	71

BMI=body mass index; CT=computed tomography; Hb=hemoglobin; FU=follow-up.

them needed blood transfusion and continued antibiotic therapy. Three patients presented early, within 2 days after URSL, while one had a delayed presentation on day 20. The three patients who presented early all had a thin renal cortex, impacted ureteral stone, tortuous ureter, and prolonged operation lasting more than 60 minutes. A flexible ureteroscope was used in one patient because of the tortuosity of the ureter.

The treatment plan for all patients differed according to their clinical situation. Patient 1 was treated conservatively with antibiotics and bed rest because he remained hemodynamically stable with a static hemoglobin level after the initial drop, and no active contrast extravasation was depicted on CT. Patient 2 (Fig. 1) had persistent fever, and a pigtail drain was inserted to drain the subcapsular hematoma under ultrasonography guidance on day 8. Her fever subsided soon after drainage, and she was discharged on day 12. A follow-up CT scan at 5 weeks showed complete resolution of the hematoma. Patient 3 had a further drop in hemoglobin level after confirmation of the subcapsular hematoma on CT. Urgent angiography was performed, which revealed no significant contrast extravasation, and embolization was not performed.

Patient 4 had delayed presentation and was readmitted for fever and loin pain on day 20. Blood tests revealed a 5 g/dL drop in serum hemoglobin level compared with the preoperative level. A CT scan showed significant compression of the kidney by a hematoma measuring 20×10×10 cm (Fig. 2). With the concern of a Page kidney, open evacuation of the hematoma was performed, and 500 mL of blood clots were evacuated. Follow-up CT after 3 weeks showed a small perinephric abscess, and ultrasonography-guided aspiration was performed. A subsequent CT 2 months later confirmed the resolution of perinephric collection.

The three patients without need of open surgery were discharged within 2 weeks, while the patient with open

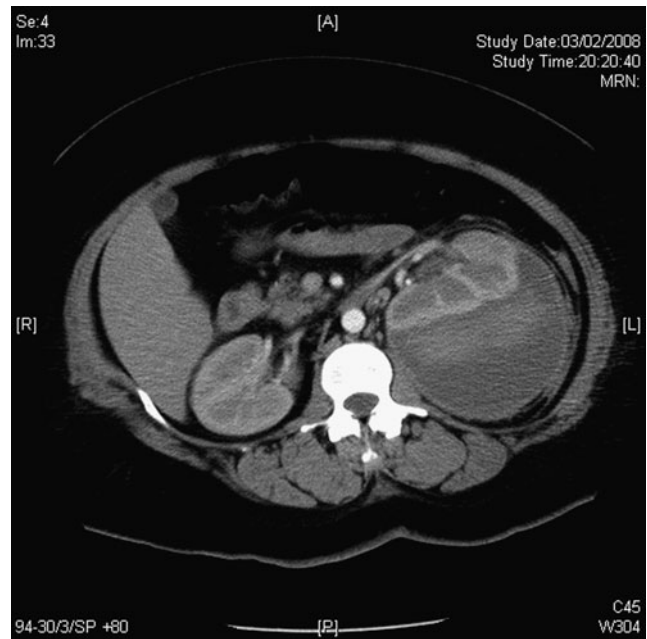

FIG. 2. Patient with open evacuation of hematoma for potential Page kidney

evacuation stayed for almost 2 months. All four patients recovered well with no significant deterioration in renal function, and all hematomas had resolved by the time of the follow-up scans.

Discussion

While subcapsular hematoma has been thoroughly studied and reported as a complication after extracorporeal shock-wave lithotripsy (SWL), its occurrence is far less common after URSL. Despite its rare occurrence, this disease warrants particular attention because it has potentially serious sequelae for kidney function and can easily be missed if a high index of suspicion is not maintained. This article describes the presentation and management of our series of four rare cases of renal hematoma after URSL. The overall incidence of 0.36% in our series was very similar to the other case series recently reported in Wuhan, China.³ In their series, Bai and colleagues³ reported 11 (0.4%) subcapsular hematomas after 2848 URSLs using the Ho:YAG laser, and described the risk factors for the development of hematoma. To the best of our knowledge, ours is the second series in the English-language literature after that of Bai and colleagues.³ Table 2 summarizes the published reports on subcapsular hematoma after URSL.

The presentation of subcapsular hematoma after URSL is similar to that after SWL. All four of our patients presented with loin pain and fever. In the two single case reports^{4,5} and the series by Bai and coworkers,³ the chief complaint was loin pain. Most patients also presented with fever and a palpable loin mass. Other associated symptoms included hematuria, diffuse abdominal pain, and hypotension. Because patients undergoing uneventful URSL are expected to recover quickly and become ambulatory within a day of the procedure, these signs and symptoms should alert the attending physician to look for any signs of serious complications. Differential diagnoses would include sepsis, incomplete stone

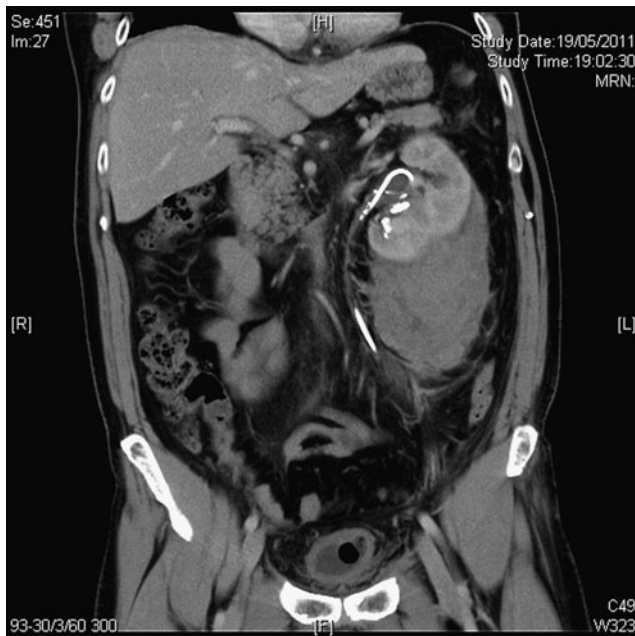

FIG. 1. Patient with ultrasonography-guided drainage of hematoma performed.

TABLE 2. SUMMARY OF PUBLISHED REPORTS ON SUBCAPSULAR HEMATOMA AFTER URETEROSCOPIC LITHOTRIPSY

	<i>Duffey 2008</i> ⁵	<i>Bansal 2010</i> ⁴	<i>Bai 2011</i> ³	<i>Current study</i>
Number of patients	1	1	11	4
Age/sex	19/male	35/male	Mean 44/82% male	Mean 55/25% male
BMI	/	/	Median 24.7	Mean 29.1
Ureteral stone location	Proximal	Proximal	Proximal 21% Middle: 29% Distal: 50%	Proximal 100%
Mean stone size (range)	0.5 cm	1.0 cm	1.4 cm	1.6 cm
Hydronephrosis	Moderate	Moderate	8% mild 25% moderate 67% severe	25% mild 75% severe
Operative time range	/	/	Range 32–50 min	Range 30–150 min
Irrigation pressure	/	/	239 cmH ₂ O	80 cmH ₂ O
Presentation time	< 12 hours	12 hours	4–10 hours	3 patients from day 1–2 1 patient on day 20
Presenting symptoms	Loin pain, vomiting	Loin pain, fever	Loin pain, hematuria, fever, hypotension	Loin pain, fever, hematuria
Hb drop from baseline	2.2 g/dL	/	/	3–5g/dL
Packed cells transfusion	0 unit	0 unit	Mean 2.8 units (range 2–4)	2 units in all patients
Management	Conservative	Percutaneous nephrostomy and percutaneous drainage of hematoma	3 conservative 6 percutaneous drainage 2 open drainage	1 Conservative 1 Angiogram 1 Percutaneous drainage 1 Open drainage
Hospital stay	2 days	9 days	10–35 days	12–59 days

BMI=body mass index; Hb=hemoglobin.

fragmentation with persistent obstruction, or subcapsular hematoma. The presence of a significant hemoglobin drop would strongly suggest the diagnosis of subcapsular hematoma.

The etiology underlying the complication of subcapsular hematoma has not been well defined. Bansal and associates⁴ suggested that the most probable explanation for the development of hematoma could be trauma to the pelvicaliceal system during guidewire manipulation, or raised intrarenal pressure leading to forniceal rupture and separation of the capsule from the parenchyma and hematoma. Bai and coworkers³ showed that larger stone size (1.4 vs 0.9 cm), more severe ipsilateral hydronephrosis, longer operation duration (41 vs 33 min), and higher perfusion pressure of hydraulic irrigation (176.8 vs 170.2 mm Hg) were risks factors associated with subcapsular hematoma formation.

Although our small case number rendered statistical correlation unsound, some extra clues can be provided. All of our patients had obstructing proximal upper ureteral stones and three of the affected kidneys were associated with thin renal cortices. Long-term obstruction from the stone can result in several technical challenges to the operation: (1) A more tortuous ureter distal to the obstruction site, making it difficult to advance the guidewire and increasing the risk of injury; (2) the angulation of the ureter at the stone obstruction site can hinder the advancement of the ureteroscope, and a higher perfusion pressure through manual or mechanical pumping is often needed to visualize the lumen; (3) a dilated pelvicaliceal system with a reduced cortical thickness reduces the resistance to raised intrarenal pressure and renders the capsule more susceptible to injury.

This echoes the postulation of forniceal rupture by Bansal and colleagues,⁴ and the observation of a forniceal rupture during open exploration by Bai and associates.³ Bai and associates³ proposed that the post-URSL release of intrarenal pressure could lead to sudden expansion and rupture of the compressed renal parenchyma and vessels, causing bleeding and hematoma formation within the renal capsule.³ This effect may be more prominent when the capillaries are thin or even torn off to varying degrees in hydronephrotic kidneys.⁶ In our series, the same hydrostatic pressure of 80 cm H₂O was adopted for all patients, and no machine pumps were applied, although there were variations in the irrigating pressure provided by manual pressure. The current evidence suggests that maintaining a steady and low intrarenal pressure is a prerequisite to avoid intrarenal reflux and injury to the fornices. From our series, we suggest that extra care should be taken to prevent high irrigating pressure in patients with proximal ureteral stones with significant hydronephrosis and a thin renal cortex.

Three of our four patients were obese, with a BMI > 25 kg/m². This may cause increased difficulty in guidewire placement and ureteroscope advancement, thus increasing the chance of injury to the system. Although the study by Bai and coworkers³ did not show BMI as a risk factor for subcapsular hematoma formation, we propose that caution should be taken in handling ureteroscopes in obese patients.

There is no standardized management of subcapsular hematoma after URSL, as there is for hematomas occurring after SWL. Management was tailored according to each patient's clinical condition, mass effect of the hematoma, and clinical progress with medical therapy, which were different in all

patients in our series. In the 11 patients in the series by Bai and colleagues,³ 3 patients were treated conservatively, 6 patients were treated with percutaneous drainage, and 2 patients had open evacuation of the hematoma and repair of the ruptured calix within a day of presenting with subcapsular hematoma. There is no available protocol for the ideal timing of surgical intervention, because the indication varies with the individual condition. We suggest that for patients who present with significant loin pain with or without fever after URSL, the serum hemoglobin level should be monitored for any significant drop, and CT urograph should be performed if there is any suspicion of hematoma development. Management of post-URSL hematoma should include conservative, image-guided drainage of the hematoma, angiography, embolization, and finally open drainage as a last resort.

Conclusions

Post-URSL subcapsular hematoma is a rare but potentially serious complication. A high index of suspicion is needed when patients present with significant loin pain and fever after URSL for obstructing proximal ureteral stones with thin renal cortices. Management of post-URSL subcapsular hematomas needs to be customized for each patient.

Disclosure Statement

No competing financial interests exist.

References

- Seitz C, Tanovic E, Kikic Z, Fajkovic H. Impact of stone size, location, composition, impaction, and hydronephrosis on the efficacy of holmium:YAG-laser ureterolithotripsy. *Eur Urol* 2007;52:1751–1757.
- Nuttall MC, Abbaraju J, Dickinson IK, et al. A review of studies reporting on complications of upper urinary tract stone ablation using the holmium:YAG laser. *Br J Med Surg Urol* 2010;3:151–159.
- Bai J, Li C, Wang S, et al. Subcapsular renal haematoma after holmium:yttrium-aluminum-garnet laser ureterolithotripsy. *BJU Int* 2012;109:1230–1234.
- Bansal U, Sawant A, Dhabalia J. Subcapsular renal hematoma after ureterorenoscopy: An unknown complication of a known procedure. *Urol Ann* 2010;2:119–121.
- Duffey BG, Lee JY, Monga M. Perinephric hematoma following ureteroscopy and holmium laser lithotripsy. *Open Urol Nephrol J* 2008;1:36–37.
- Ninomiya H, Inomata T, Ogihara K. Microvasculature of hydronephrotic kidneys in KK-A(Y) mice. *J Vet Med Sci* 2000; 62:1093–1098.

Address correspondence to:

Wai-kit Ma, FRCSEd(urol)

Department of Surgery

Princess Margaret Hospital

Hong Kong

E-mail: kitkitma@yahoo.com

Abbreviations Used

BMI = body mass index

CT = computed tomography

Ho:YAG = holmium: yttrium-aluminum-garnet

IVU = intravenous urography

SWL = shockwave lithotripsy

URSL = ureteroscopic lithotripsy