

RESEARCH

Open Access

Airway-centered interstitial fibrosis: etiology, clinical findings and prognosis

Lilian Tiemi Kuranishi^{1*}, Kevin O Leslie², Rimarcs Gomes Ferreira³, Ester Aparecida Ney Coletta³, Karin Mueller Storrer¹, Maria Raquel Soares¹ and Carlos Alberto de Castro Pereira¹

Abstract

Background: Airway-centered Interstitial Fibrosis (ACIF) is a common pathologic pattern observed in our practice.

Objectives: The objectives of this study are to describe the causes associated with ACIF in a large sample of patients and its effect on survival.

Methods: A retrospective study in three centers of interstitial lung disease in São Paulo, between January of 1995 and December of 2012. The surgical lung biopsy specimens were reviewed by three pathologists. The clinical, functional and tomographic findings were analyzed by a standardized protocol.

Results: There were 68 cases of ACIF, most of them women. The mean age was 57 ± 12 yr. Dyspnea, cough, restrictive pattern at spirometry and oxygen desaturation at exercise were common. A reticular pattern with peribronchovascular infiltrates was found in 79% of the cases. The etiologies of ACIF were hypersensitivity pneumonitis in 29 (42.6%), gastroesophageal reflux disease in 17 (25.0%), collagen vascular disease in 4 (5.9%), a combination of them in 15 cases and idiopathic in 3 (4.4%). The median survival was 116 months (95% CI = 58.5 – 173.5). Lower values of oxygen saturation at rest, presence of cough and some histological findings - organizing tissue in the airways, fibroblastic foci and microscopic honeycombing - were predictors of worse survival.

Conclusions: ACIF is an interstitial lung disease with a better survival when compared with IPF. The main etiologies are HP and GERD. The oxygen saturation at rest, the presence of cough and some histological findings are predictors of survival.

Keywords: Interstitial lung disease, Hypersensitivity pneumonia, Gastroesophageal reflux, Pulmonary fibrosis

Introduction

Since 2002 a new interstitial pneumonia centered on small airways and no granulomas has been described in small series [1-4]. This entity has been variably called centrilobular fibrosis, bronchiolocentric interstitial pneumonia, airway-centered interstitial fibrosis, and peribronchiolar metaplasia [3-6]. Lung biopsies from these cases showed a distinctive pattern of interstitial fibrosis centered and extending around the bronchioles, often with bronchiolar metaplasia of the epithelium. Due to involvement of small as well large airways [5,7], the best name seems to be airway-centered interstitial fibrosis (ACIF). The prognosis is unknown due to small number of cases described [2-4]. The etiology in these series was unclear. Similar pathologic

findings have been described in hypersensitivity pneumonitis (HP) [8-15] or be secondary to gastroesophageal reflux disease (GERD), isolated or associated with connective tissue diseases [16,17]. In our clinical practice this pathologic pattern is common in multidisciplinary case discussions.

The objectives of the present study were to describe the causes, the clinical, tomographic, functional and pathologic findings and their influence on survival in a large number of patients with histologic diagnosis of airway-centered interstitial fibrosis.

Material and methods

Selection of cases

A retrospective cohort of 68 adult patients with ACIF was evaluated. The medical records of 2716 patients with interstitial lung diseases, seen between January of 1995 and December of 2012 at three facilities in the city

* Correspondence: liliankuranishi@hotmail.com

¹Pulmonary Department, Federal University of São Paulo, Sao Paulo, Brazil
Full list of author information is available at the end of the article

of São Paulo, Brazil, were reviewed. From this register 600 patients were submitted to surgical lung biopsies. Cases with any findings of possible ACIF or describing bronchiolar involvement without a specific diagnosis of bronchiolitis were reevaluated. In this database, 115 patients had a diagnosis of possible ACIF by surgical lung biopsy. From this sample, 36 cases were excluded due to a another diagnosis after a review of the slides (mainly bronchiolitis, characterized by bronchiolar inflammation and/or fibrosis in the absence of peribronchiolar involvement as well absence of reticular pattern on HRCT); six cases were excluded due to incomplete data and five due to honeycombing (an exclusion criteria due to possible non representative biopsies in advanced disease) observed on a HRCT scan. None of the patients died after lung biopsy. Biopsies were done by small thorcotomies or VATS, involving one or more sites, but this information was not available in final analysis. The final sample comprised 68 patients.

This study was approved by ethics committee of the Federal University of São Paulo (register number 2079-09).

Histological findings

Patients were selected primarily by a revision of lung biopsies by two pathologists dedicated to lung pathology, and with a large experience in interstitial lung disease (ILD). The cases were selected initially by one of them and 48 of them were sent to KOL for confirmation. He agreed with diagnoses and described and classified the findings in each case. The remaining twenty cases were diagnosed by consensus between our two pathologists, who also followed the same classification of findings. Concordance by kappa was not calculated. The diagnosis was based on previously suggested criteria [4-6]. The main diagnostic criteria included a fibrosis predominantly bronchiolocentric associated with bronchiolar or peribronchiolar inflammation and peribronchiolar metaplasia. Cases with granulomas and foreign material were excluded. Incidental findings like such as fibromyxoid tissue foci in airways, fibroblastic foci, honeycombing, giant cells, cholesterol clefts, respiratory bronchiolitis, features of acute injury (tissue edema and the presence of fibrin), and focal areas of heterogeneous or homogeneous fibrosis (usual interstitial pneumonia (UIP) and nod-specific interstitial pneumonia (NSIP) like, respectively) were recorded.

Clinical analysis and HRCT

A standardized protocol for investigation of interstitial lung diseases was used for all patients. Dyspnoea was assessed by Magnitude of Task of Basal Dyspnea Index (BDI) [18]. Total BDI score was not considered because functional impairment and magnitude of effort do not involve the same activities in different patients. The data

related to environmental exposures were recorded. A diagnosis of HP was based on the exposure and the absence of other potential causes of ACIF. Precipitins tests and cellular analysis of bronchoalveolar lavage were not available. Possible connective tissue disease (CTD) was investigated by clinical and complementary tests in all cases. The diagnostic criteria for CTD were those previously described [19].

Symptoms of GERD (heartburn, regurgitation) were recorded in all cases. An ambulatory 24-hour esophageal pH measurement with a dual sensor was performed according to standardized techniques [20]. The diagnostic criteria for an abnormal proximal [21] and distal [22] reflux have been previously described.

After biopsies selection, the final clinical diagnoses were retrospectively determined by multidisciplinary discussion. The diagnoses were classified as HP, GERD, CTD, a combination of two or more categories or idiopathic.

Pulmonary function tests were conducted according to the American Thoracic Society guidelines [23]. The normal values for spirometry were recalculated according 2007 values derived for the Brazilian population [24]. Normal values for DLco were from Crapo [25]. The peripheral oxygen saturation was evaluated at rest and after a 4-minute self-paced step test [26].

All CT scans were read by experienced radiologists and pulmonologists through a systematic analysis of the findings. The final findings were selected by consensus. Scores for extension of disease were not calculated. Expiratory views were not done systematically.

The drugs used for at least three months for ACIF and GERD treatment were recorded. Antigen avoidance and abatement procedures were recommended when exposure was present.

Survival

Survival was assessed from the day of the biopsy through December 2012. Deaths were identified by a follow-up contact or through telephone notification by relatives. Deaths were considered ACIF-related if they were due to respiratory failure, pneumonia or pulmonary fibrosis. One patient was censored at the time of lung transplantation.

Statistical analysis

All of the data analyses were performed using the SPSS program, version 19. According distribution, data were expressed as mean \pm SD, or as median and range. The continuous data with a normal distribution were compared using t-tests. A chi-square test was used for comparisons of proportions. The impact of clinical, functional, tomographic and pathologic data on survival was calculated by univariate Cox regression and by Kaplan-Meier curves. Two-sided p values <0.05 were considered to be statistically

significant. The study design was approved by the ethics committees of the hospitals involved.

Results

The study sample comprised 68 cases, with a predominance of non-smokers, and females. The baseline characteristics are shown in Table 1. The main clinical features were cough (in 78%) and dyspnea (100%). The functional profile was typical of diffuse restrictive lung disease, with reduced FVC, FEV₁, DL_{CO} and a decrease of SaO₂ upon

Table 1 Baseline characteristics of patients with airway-centered interstitial fibrosis (n = 68)

Characteristic	Number
Sex, male/female	29/39
Age, years (mean ± SD)	57 ± 12
Duration of symptoms, in months, median (range)	24 (3–132)
Smoking	
Never/ex-smoker/current smoker, n	39/28/1
Dyspnea	
Major/moderate/light tasks, n	22/33/13
Coughing, n (%)	53 (78%)
Clubbing, n (%)	12 (18%)
Velcro crackles, n (%)	29 (43%)
Exposure to organic particles, n (%)	42 (62%)
Molds/birds/both	24/ 4/ 14
Gastroesophageal reflux (GERD) symptoms	
None/past/current	30/ 12/ 26
Connective tissue disease (CTD), n (%) [†]	12 (17%)
Lung function tests	
FVC, % predicted (mean ± SD)	66 ± 18
FEV ₁ , % predicted (mean ± SD)	69 ± 18
FEV ₁ /FVC, (mean ± SD)	0.85 ± 0.08
DL _{CO} , % predicted (mean ± SD) (n = 43)	59 ± 17
Oxygen saturation at rest, % (mean ± SD)	94 ± 4
Oxygen saturation during exercise, % (mean ± SD) (n = 59)	87 ± 7
HRCT findings	
Reticular infiltrate, n (%)	68 (100%)
Predominance: Upper lobe/lower lobe/diffuse, n	10/38/20
Predominance: Central/peripheral/both, n	9/14/45
Ground-glass opacities, n (%)	57 (84%)
Peribronchovascular, n (%)	54 (79%)
Bronchiectasis, n (%)	43 (63%)
Mosaic pattern/airtrapping, n (%)	25 (37%)
Centrilobular nodules, n (%)	14 (21%)

[†]Systemic sclerosis (2), Rheumatoid arthritis (3), Mixed connective tissue disease (3), Dermatomyositis (2), Antisynthetase syndrome (1), Systemic sclerosis and Sjögren's syndrome (1), FEV₁ = forced expiratory volume in 1 s; FVC = forced vital capacity; DL_{CO} = monoxide carbon lung diffusion. HRCT = high resolution chest tomography.

exercise. A reticular pattern, suggesting fibrosis, was present in all of the cases. Central and peribronchovascular distributions were seen in 79% of the cases, but an associated peripheral distribution was common.

Exposure to birds, molds or both was present in 42 (62%) of the cases. Current or past gastroesophageal reflux symptoms were reported by 56% of the cases. Ambulatory esophageal pH monitoring was carried on in 38 cases, and showed abnormal reflux (distal, proximal or both), in 28 (74%). In these 28 cases, past or present GERD symptoms were absent in 6 (21.4%). There was an association between order for ambulatory pH monitoring and reflux symptoms. Of the 30 patients not submitted to ambulatory pH monitoring, only 5 (16.7%) had current symptoms of GERD, compared with 21 (55.3%) of 38 patients submitted to pH monitoring ($\chi^2 = 10.58$, $p = 0.005$). Esophageal manometry was performed in 32 patients and showed hypotonia of the upper esophageal sphincter, esophageal body or lower esophageal sphincter in 16 (50%).

The final clinical diagnoses are shown in Figure 1. Hypersensitivity pneumonitis, GERD and CTD were the most common diagnoses. In only two cases an etiology was not apparent. The frequency of HRCT findings, including air trapping and centrilobular nodules did not differ between HP and GERD.

The histological findings observed are shown in Table 2. Peribronchiolar metaplasia was present in nearly 90% of the cases. Fibroblastic foci were observed in half of the cases. Microscopic honeycombing was found in 29% of the cases.

Images and histologic features in a representative case of ACIF are shown in Figures 2 and 3 respectively.

The median post-biopsy follow-up period was 43.5 months. Kaplan-Meier survival curve for all cases is shown in Figure 4. The median survival was 116 months (95% CI = 58.5 – 173.5). Mortality after 5 years was 32.5%. By Cox analysis, survival was not influenced by sex, age, dyspnea, clubbing, crackles, FVC, DL_{CO}, exercise SaO₂, etiology and HRCT findings. Significant predictors of greater mortality by univariate analysis ($p \leq 0.10$) were as follows: cough, lower SaO₂ at rest and the presence of organizing tissue in airways, fibroblastic foci and microscopic honeycombing in lung biopsies (Table 3).

The patients with cough (n = 53) had a median survival of 86 months; in those without cough (n = 15), the median survival was undetermined (log-rank = 4.30, $p = 0.039$). At the end of the follow-up, 1 of 15 (7%) patients without cough had died compared to 19 out of 53 (36%) patients with cough. The presence of cough was not associated with reflux symptoms or abnormal reflux by pH monitoring (data not shown). The patients with cough had a lower SaO₂ at rest (93.7 ± 4.4 vs 96.0 ± 2.4 , $t = 1.93$, $p = 0.058$) and at the end of exercise (85.6 ± 6.8 vs 91.3 ± 4.6 , $t = 3.00$, $p = 0.004$). The FVC was lower in the patients with

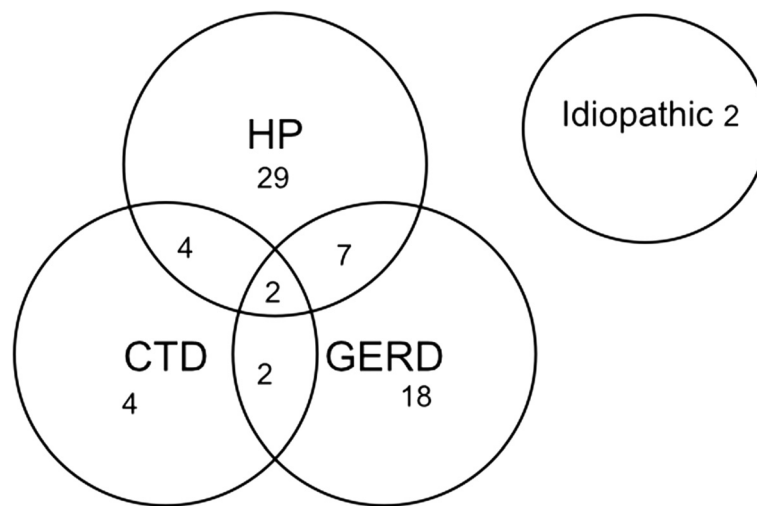

Figure 1 Clinical diagnoses of patients with airway-centered interstitial fibrosis (n = 68).

cough, but the difference was not significant (64.6 ± 18.2 vs 69.9 ± 20.2 , $p = 0.338$). The patients with cough more commonly had fibroblastic foci in lung biopsies (58%), when compared with those without cough (20%) ($\chi^2 = 6.93$, $p = 0.008$).

The rest SaO₂ had an influence on survival (HR for decreasing values 1.14, 95% CI = 1.05-1.24, $p = 0.003$). For lung biopsies, the patients with microscopic honeycombing had an unfavorable prognosis. The median survival time was 45.0 (95% CI = 30.5-59.5) months in the 20 patients with microscopic honeycombing, in comparison to 116.0 (95% CI = 64.6-167.4) months for the 48 patients without honeycombing (log rank = 4.80, $p = 0.028$).

In the lung biopsies, a significant difference in survival was also observed when the patients with fibroblastic foci were compared with those without such findings. The median survival time was 74.0 (95% CI = 41.2-106.7) months in 34 patients with fibroblastic foci, compared with

116.0 months (95% CI = 58.5-173.5) in the 34 patients without fibroblastic foci (log rank = 5.98, $p = 0.014$).

The patients who had organizing tissue present in the airways had also a worse prognosis. The median survival time was 74.0 (95% CI = 23.8-124.1) months in 25 patients with organizing tissue in the airways, compared with 116.0 months (95% CI = 59.6-172.4) in the 43 patients without organizing tissue in airways (log rank = 4.80, $p = 0.028$).

Isolated giant cells were found in 12 cases - 4 with HP, 5 with aspiration, 2 with CTD and 1 with a combination of etiologies. Antigen avoidance and abatement procedures were recommended for all cases exposed to organic particles. GERD treatment was prescribed for all patients with abnormal in pH monitoring results or with current reflux symptoms. Pharmacological treatment was prescribed in 53 cases - corticosteroids in 23, isolated immunosuppressor in 1, and both corticosteroids and immunosuppressors in 29. The effect of these treatments on survival was uncertain.

Table 2 Histological findings in surgical lung biopsies from patients with airway-centered interstitial fibrosis (n = 68)

Major findings	n (%)
Airway-centered interstitial fibrosis, n (%)	68 (100%)
Airway inflammation, n (%)	67 (98.5%)
Peribronchiolar metaplasia, n (%)	60 (88.2%)
Other findings (focal)	n (%)
Organizing tissue in airways, n (%)	25 (36.8%)
Giant cells, n (%)	12 (17.6%)
Interstitial heterogeneous fibrosis, n (%)	18 (26.5%)
Interstitial homogeneous fibrosis, n (%)	32 (47.1%)
Fibroblastic foci, n (%)	34 (50.0%)
Microscopic honeycombing, n (%)	20 (29.4%)

Discussion

The present study describes 68 patients with bronchiolocentric interstitial fibrosis. Hypersensitivity pneumonitis and GERD were the most common etiologies. The median survival was approximately 10 years but could be better predicted by histological findings.

In 2002 Yousem and Dacic [4] reported 10 patients with fibrosis and inflammatory process centered in small airways. In 2004, Churg et al. [5] described 12 patients with a more severe small bronchiolocentric interstitial fibrosis. Metaplastic bronchiolar epithelium extending around the bronchioles was described in both studies [4,5]. Because there was radiographic evidence of fibrosis around the large airways and microscopic evidence



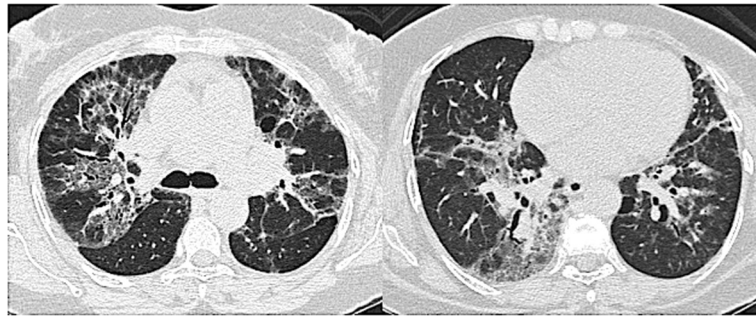

Figure 2 Radiologic findings of a patient with ACIF, showing diffuse ground glass opacities on peribronchovascular region, reticular infiltrates and traction bronchiectasias.

of fibrosis around the small airways, Churg et al. called this condition “Airway-centered Interstitial Fibrosis. Fukuoka et al. [6] described a histological pattern characterized essentially by the presence of peribronchiolar metaplasia in 15 patients.

Based on these studies, we selected the presence of bronchiolar-centered interstitial fibrosis, bronchiolar/peribronchiolar inflammation and peribronchiolar metaplasia as the major criteria for ACIF diagnosis. Peribronchiolar metaplasia is an incidental finding observed in a variety of

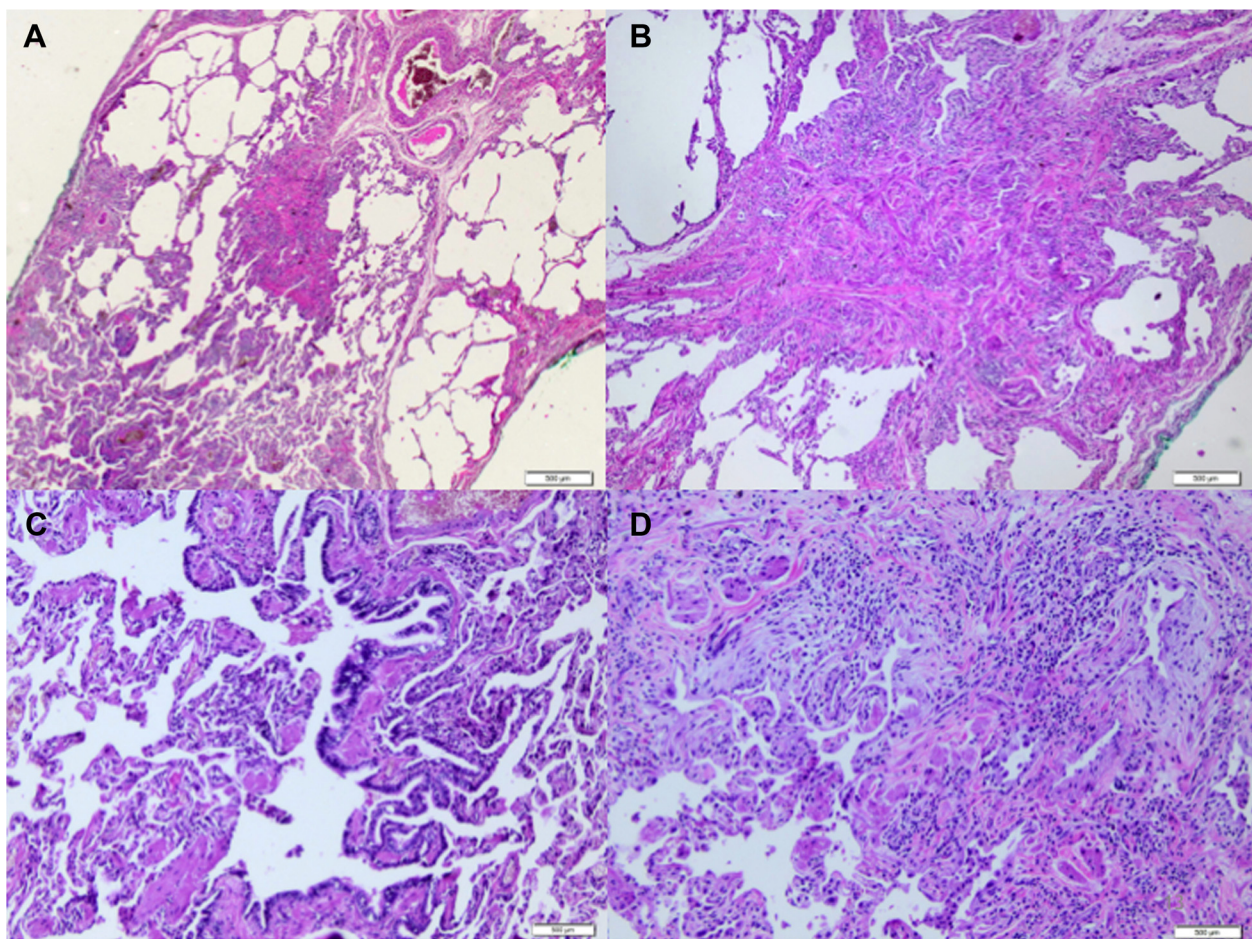

Figure 3 Histologic features of airway-centered interstitial fibrosis. **(A)** Airway-centered fibrosis with obliteration of bronchioles, **(B)** a detailed centrilobular fibrosis from figure a. **(C)** Peribronchiolar alveolar metaplasia. **(D)** Inflammatory peribronchiolar infiltration, obliterative focal organization on airways.

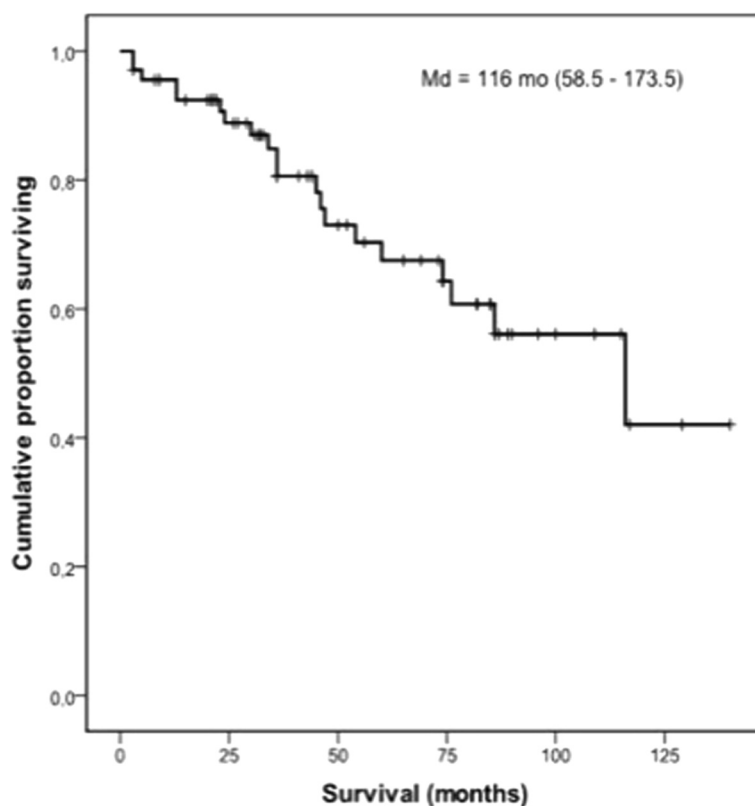

Figure 4 Kaplan-Meier survival curve for patients with airway-centered interstitial fibrosis (n = 68); median survival = 116 months (95% CI = 58.5 - 173.5).

ILDs, but in ACIF, the lesions are very conspicuous and findings indicative of other interstitial lung diseases are absent. There was no association between peribronchiolar metaplasia and smoking (data not shown).

The lesions centered in the airways suggest an injury due to inhalation or aspiration. In HRCT, peribronchial interstitial thickening and signs of bronchiolar involvement are consistent with this hypothesis. In our series, exposure to birds, molds or both at home, were common. Chronic interstitial pneumonia, bronchiolitis and a distinctive form of peribronchiolar granulomatous inflammation is the most frequent combination of findings in surgical lung biopsies from patients with a clinical diagnosis of HP [27], but granulomas can be absent, especially in chronic disease [8,9]. ACIF has been described in a subset of patients in

small series and case reports of HP [7-10] and in case reports in which birds and molds have been well documented as the etiology [7,12-14]. Studies made in Japan have clearly shown that bronchiolocentric interstitial fibrosis is a common pathologic expression of chronic hypersensitivity pneumonitis [28-30]. Fibroblastic foci, honeycombing and organizing pneumonia were common. Granulomas were absent in many cases [28,29]. Bridging fibrosis between respiratory bronchioles and adjacent subpleural or intralobular septa seems to be a distinctive feature [28,29], but in our study this was not evaluated.

The aspiration of large volumes of gastric content to the lungs can result in several patterns of injury [31]. Inflammation, scarring and bronchiolar metaplasia in the centrilobular zones of the lung were identified in cases of chronic aspiration in humans [16] and in an experimental model [32]. Microaspiration of the gastric contents has been extensively evaluated in patients with IPF and in systemic sclerosis and other CTDs [31]. In scleroderma, a disease in which GERD is common, centrilobular fibrosis was described in 21% of 28 lung biopsies [17].

Chronic HP can result several histological patterns, including NSIP and an UIP-like pattern [8,9,15,28,33]. The findings of giant cells or granulomas in these cases could suggest the presence of HP. The presence of giant cells

Table 3 Univariate Cox analysis for significant survival predictor variables (p < 0.10) in patients with airway-centered interstitial fibrosis (n = 68)

Variable	HR	95% CI	p
Cough	6.45	0.85-47.6	0.071
Oxygen saturation at rest	1.14	1.04-1.24	0.003
Organizing airway tissue	2.71	1.10-6.67	0.029
Fibroblastic foci	3.32	1.19-9.26	0.021
Microscopic honeycombing	2.76	1.07-7.14	0.036

was observed in 18% of our cases, but was not specific to HP. Patients with granulomas were excluded from our study. Fibroblastic foci and honeycombing are both common in UIP, but can also be found in chronic HP [15,28,29,10,11]. IPF is a disease of older males, whereas ACIF predominates in women with a lower mean age. The prognosis of IPF is dire, with a median survival of 4 years after the diagnosis [34]. In our study, the median survival was 10 years, but when honeycomb changes were present in biopsies, the median survival was 45 months. The presence of fibroblastic foci was also predictive of worse survival, a finding similar to IPF [35].

Some conditions can result in bronchiolocentric lesions associated with fibrosis. A smoking-related fibrosis has been described under different names and a bronchiolocentric fibrosis can be observed [36,37]. In our study, as expected, focal respiratory bronchiolitis was found in some smokers, but other findings of smoking-related interstitial fibrosis were absent. ACIF could represent a late stage of a preexisting obliterans organizing pneumonia. Organizing tissue in airways was seen in 37% of our cases, but focal organizing pneumonia was seen in only one case, diagnosed as chronic hypersensitivity pneumonitis.

From a morphologic perspective, bronchiolocentric interstitial pneumonia needs to be separated from bronchiolitis [4]. In fact, several cases diagnosed as possible ACIF were excluded after review of slides and HRCT. Absence of peribronchiolar parenchymal lesions in biopsies and presence of diffuse reticular opacities on HRCT were major findings in differential diagnosis. Katzenstein *et al.* reported cases of nonspecific interstitial pneumonia with a bronchiolocentric distribution; however, several cases had relevant exposure and giant cells in biopsies [38]. Bronchiolocentricity of inflammation or fibrosis was seen in 9 (13.4%) cases in Travis *et al.* series of non-specific interstitial pneumonia, but when present it was not a dominant feature [39]. In the present study, bronchiolocentric lesions were dominant, and when present, areas of uniform fibrosis were focal.

In the recent ATS/ERS update on IIP classification, ACIF was not included because of questions concerning whether they are variants of existing IIPs or exist only in association with other conditions such as HP or CTD [40]. In our series, only two were considered to be idiopathic.

There are several limitations in our study. It was retrospective; although gold standards tests for the diagnosis of aspiration are not available, esophageal pH measurements were not performed in all cases. The diagnosis of HP was based on environmental exposures only. BAL cell count and precipitins were not available. A recent study from Japan on chronic HP found centrilobular fibrosis as the major pathologic finding in

chronic HP. Elevated lymphocytes in BAL were absent in many cases [30].

In our study, agreement between readers of pathologic slides and HRCT scans was not examined. Five patients with honeycombing at HRCT were excluded, but 29% of cases had microscopic honeycombing. The cases excluded had etiology similar to those included. Extent of lung fibrosis on the baseline CT is predictive of survival in chronic HP [41], but extent of fibrosis on HRCT in our study was not evaluated. Finally, the influence of antigen avoidance, reflux treatment, and use of anti-inflammatory drugs on survival is unknown.

In conclusion, ACIF is common in HP, but can be found in other settings, especially microaspiration. Idiopathic disease is rare. The prognosis is more favorable than that published for IPF, but is reduced in patients with cough and in those patients with biopsies showing fibroblastic foci or organizing tissue in the airways, and especially when microscopic honeycombing is present.

Abbreviation

ACIF: Airway-centered interstitial fibrosis; IPF: Idiopathic pulmonary fibrosis; HP: Hypersensitivity pneumonia; GERD: Gastroesophageal reflux disease; HRCT: High resolution computerized tomography; VATS: Video-assisted thoracic surgery; ILD: Interstitial lung disease; UIP: Usual interstitial pneumonia; NSIP: Non-specific interstitial pneumonia; BDI: Basal dyspnea index; CTD: Connective tissue disease; BAL: Bronchoalveolar lavage.

Competing interests

The authors declare that they have no competing interests.

Authors' contributions

KOL, RGF and EANC collaborated with the histological analysis of the study. KMS and MRS participated in study design and helped to draft the manuscript. CACP coordinated the study, performed the statistical analysis and also helped to draft the manuscript. All authors read and approved the final manuscript.

Acknowledgments

To CAPES for financial support for this study.

Author details

¹Pulmonary Department, Federal University of São Paulo, Sao Paulo, Brazil. ²Pathology Department, Mayo Clinic, Scottsdale, USA. ³Pathology Department, Federal University of São Paulo, Sao Paulo, Brazil.

Received: 20 December 2014 Accepted: 17 April 2015

Published online: 09 May 2015

References

1. American Thoracic Society; European Respiratory Society. American Thoracic Society/European Respiratory Society international multidisciplinary consensus classification of the idiopathic interstitial pneumonias. *Am J Respir Crit Care Med.* 2002;165:277–304.
2. Colby TV. Pathological approach to idiopathic interstitial pneumonias: useful points for clinicians. *Breathe.* 2004;1(1):43–9.
3. De Carvalho ME, Kairalla RA, Capelozzi VL, Deheinzelin D, Do Nascimento Saldiva PH, Carvalho CR. Centrilobular fibrosis: a novel histological pattern of idiopathic interstitial pneumonia. *Pathol Res Pract.* 2002;198(9):577–83.
4. Yousem SA, Dacic S. Idiopathic bronchiolocentric interstitial pneumonia. *Mod Pathol.* 2002;15(11):1148–53.
5. Chung A, Myers J, Suarez T, Gaxiola M, Estrada A, Mejia M, et al. Airway-centered Interstitial Fibrosis: a distinct form of aggressive diffuse lung disease. *Am J Surg Pathol.* 2004;28(1):62–8.

6. Fukuoka J, Franks TJ, Colby TV, Flaherty KR, Galvin JR, Hayden D, et al. Peribronchiolar metaplasia: a common histologic lesion in diffuse lung disease and a rare cause of interstitial lung disease: clinicopathologic features of 15 cases. *Am J Surg Pathol*. 2005;29(7):948–54.
7. Colombat M, Groussard O, Taillé C, Marrash-Chahla R, Brugière O, Mal H, et al. Lung transplantation in a patient with bronchiolocentric fibrosis. *Am J Surg Pathol*. 2004;28(11):1540–2.
8. Lima MS, Coletta EN, Ferreira RG, Jasinowdolinski D, Arakaki JS, Rodrigues SC, et al. Subacute and chronic hypersensitivity pneumonitis: histopathological patterns and survival. *Respir Med*. 2009;103(4):508–15.
9. Takemura T, Akashi T, Ohtani Y, Inase N, Yoshizawa Y. Pathology of hypersensitivity pneumonitis. *Curr Opin Pulm Med*. 2008;14(5):440–54.
10. Churg A, Sin DD, Everett D, Brown K, Cool C. Pathologic patterns and survival in chronic hypersensitivity pneumonitis. *Am J Surg Pathol*. 2009;33(12):1765–70.
11. Gaxiola M, Buendía-Roldán I, Mejía M, Carrillo G, Estrada A, Navarro MC, et al. Morphologic diversity of chronic pigeon breeder's disease: clinical features and survival. *Respir Med*. 2011;105(4):608–14.
12. Muñoz A, Aranda I, Pascual J, Ferrando C. Idiopathic bronchiolocentric interstitial pneumonia: a new idiopathic interstitial pneumonia. *Arch Bronconeumol*. 2007;43(8):464–6.
13. Fenton ME, Cockcroft DW, Wright JL, Churg A. Hypersensitivity pneumonitis as a cause of bronchiolocentric interstitial fibrosis. *Ann Allergy Asthma Immunol*. 2007;99(5):465–6.
14. Blanc AL, Delhaes L, Copin MC, Stach B, Favière JB, Wallaert B. Interstitial lung disease due to domestic moulds. *Rev Mal Respir*. 2011;28(7):913–8.
15. Trahan S, Hanak V, Ryu JH, Myers JL. Role of surgical lung biopsy in separating chronic hypersensitivity pneumonia from usual interstitial pneumonia/idiopathic pulmonary fibrosis: analysis of 31 biopsies from 15 patients. *Chest*. 2008;134(1):126–32.
16. Yousem SA, Faber C. Histopathology of aspiration pneumonia not associated with food or other particulate matter: a clinicopathologic study of 10 cases diagnosed on biopsy. *Am J Surg Pathol*. 2011;35(3):426–31.
17. De Souza RB, Borges CT, Capelozzi VL, Parra ER, Jatene FB, Kavakama J, et al. Centrilobular fibrosis: an underrecognized pattern in systemic sclerosis. *Respiration*. 2009;77(4):389–97.
18. Mahler DA, Weinberg DH, Wells CK, Feinstein AR. The measurement of dyspnea. Contents, interobserver agreement, and physiologic correlates of two new clinical indexes. *Chest*. 1984;85(6):751–8.
19. De Lauretis A, Veeraraghavan S, Renzoni E. Aspects of interstitial lung disease: connective tissue disease-associated interstitial lung disease: how does it differ from IPF? How should the clinical approach differ? *Chron Respir Dis*. 2011;8(1):53–82.
20. Dhiman RK, Saraswat VA, Naik SR. Ambulatory esophageal pH monitoring: technique, interpretations, and clinical indications. *Dig Dis Sci*. 2002;47(2):241–50.
21. Dobhan R, Castell DO. Normal and abnormal proximal esophageal acid exposure: results of ambulatory dual-probe pH monitoring. *Am J Gastroenterol*. 1993;88(1):25–9.
22. Johnson LF, Demeester TR. Twenty-four-hour pH monitoring of the distal esophagus. A quantitative measure of gastroesophageal reflux. *Am J Gastroenterol*. 1974;62(4):325–32.
23. Standardization of Spirometry. 1994 Update. American Thoracic Society. *Am J Respir Crit Care Med*. 1995;152:1107–36.
24. Pereira CA, Sato T, Rodrigues SC. New reference values for forced spirometry in white adults in Brazil. *J Bras Pneumol*. 2007;33(4):397–406.
25. Crapo RO, Morris AH. Standardized single breath normal values for carbon monoxide diffusing capacity. *Am Rev Respir Dis*. 1981;123:185–9.
26. Corso SD, Duarte SR, Neder JA, Malaguti C, de Fuccio MB, de Castro Pereira CA, et al. A step test to assess exercise-related oxygen desaturation in interstitial lung disease. *Eur Respir J*. 2006;29:330–6.
27. Coleman A, Colby TV. Histologic diagnosis of extrinsic allergic alveolitis. *Am J Surg Pathol*. 1988;12(7):514–8.
28. Akashi T, Takemura T, Ando N, Eishi Y, Kitagawa M, Takizawa T, et al. Histopathologic analysis of sixteen autopsy cases of chronic hypersensitivity pneumonitis and comparison with idiopathic pulmonary fibrosis/usual interstitial pneumonia. *Am J Clin Pathol*. 2009;131(3):405–15.
29. Takemura T, Akashi T, Kamiya H, Ikushima S, Ando T, Oritsu M, et al. Pathological differentiation of chronic hypersensitivity pneumonitis from idiopathic pulmonary fibrosis/usual interstitial pneumonia. *Histopathology*. 2012;61(6):1026–35.
30. Okamoto T, Miyazaki Y, Ogura T, Chida K, Kohno N, Kohno S, et al. A nationwide epidemiological survey of chronic hypersensitivity pneumonitis in Japan. *Respir Investig*. 2013;51(3):191–9.
31. Meyer KC, Raghu G. GER and aspiration in interstitial lung disease. In: Meyer KC, Raghu G, editors. *Gastroesophageal reflux and lung, respiratory medicine series*. New York: Springer; 2013. p. 175–98.
32. Appel 3rd JZ, Lee SM, Hartwig MG, Li B, Hsieh CC, Cantu 3rd E, et al. Characterization of the innate immune response to chronic aspiration in a novel rodent model. *Respir Res*. 2007;8:87.
33. Ohtani Y, Saiki S, Kitaichi M. Chronic bird fancier's lung: histopathological and clinical correlation: an application of the 2002 ATS/ERS consensus classification of the idiopathic interstitial pneumonias. *Thorax*. 2005;60(8):665–71.
34. Raghu G, Collard HR, Egan JJ, Martinez FJ, Behr J, Brown KK, et al. ATS/ERS/JRS/ALAT Committee on Idiopathic Pulmonary Fibrosis. An official ATS/ERS/JRS/ALAT statement: idiopathic pulmonary fibrosis: evidence-based guidelines for diagnosis and management. *Am J Respir Crit Care Med*. 2011;183:788–824.
35. King Jr TE, Schwarz MI, Brown K, Toozee JA, Colby TV, Waldron Jr JA, et al. Idiopathic pulmonary fibrosis: relationship between histopathologic features and mortality. *Am J Respir Crit Care Med*. 2001;164(6):1025–32.
36. Katzenstein AL. Smoking-related interstitial fibrosis (SRIF): pathologic findings and distinction from other chronic fibrosing lung diseases. *J Clin Pathol*. 2013;66(10):882–7.
37. Reddy TL, Mayo J, Churg A. Respiratory bronchiolitis with fibrosis. High-resolution computed tomography findings and correlation with pathology. *Ann Am Thorac Soc*. 2013;10(6):590–601.
38. Katzenstein AL, Fiorelli RF. Nonspecific interstitial pneumonia/fibrosis. Histologic features and clinical significance. *Am J Surg Pathol*. 1994;18(2):136–47.
39. Travis WD, Hunninghake G, King Jr TE, Lynch DA, Colby TV, Galvin JR, et al. Idiopathic nonspecific interstitial pneumonia: report of an American Thoracic Society project. *Am J Respir Crit Care Med*. 2008;177(12):1338–47.
40. Travis WD, Costabel U, Hansell DM, King Jr TE, Lynch DA, Nicholson AG, et al. An official American Thoracic Society/European Respiratory Society statement: update of the international multidisciplinary classification of the idiopathic interstitial pneumonias. *Am J Respir Crit Care Med*. 2013;188(6):733–48.
41. Walsh SL, Sverzellati N, Devaraj A, Wells AU, Hansell DM. Chronic hypersensitivity pneumonitis: high resolution computed tomography patterns and pulmonary function indices as prognostic determinants. *Eur Radiol*. 2012;22(8):1672–9.

Submit your next manuscript to BioMed Central and take full advantage of:

- Convenient online submission
- Thorough peer review
- No space constraints or color figure charges
- Immediate publication on acceptance
- Inclusion in PubMed, CAS, Scopus and Google Scholar
- Research which is freely available for redistribution

Submit your manuscript at
www.biomedcentral.com/submit

