

Association of optic atrophy and type 1 diabetes: clinical hallmarks for the diagnosis of Wolfram syndrome

Associação de atrofia óptica e diabetes tipo 1: marcadores clínicos para o diagnóstico da síndrome de Wolfram

José Luiz Pedroso¹, Leandro Tavares Lucato^{2,3}, Fernando Kok⁴, Juliana Sallum⁵, Orlando G. P. Barsottini¹, Acary Souza Bulle Oliveira¹

A 25-year-old woman presented with a 3-year history of progressive visual loss. She had type 1 diabetes mellitus (DM1) since 18-year-old. Fundoscopy showed atrophic optic discs (Figure 1). MRI disclosed bilateral optic nerve atrophy (Figure 2). Optic coherence tomography demonstrated disease progression (Figure 3). Exome sequencing disclosed two deleterious mutations in *WFS* gene [the novel variant c.1228_1231delCTCT (p.Leu410Leufs*31) and the already reported mutation¹ c.472 G>A (p.Glu158Lys)], confirming

Wolfram syndrome (WFS). Full consent was obtained from the patient for the case publication

WFS is a rare autosomal recessive disease characterized by DM1, optic atrophy, deafness, and diabetes insipidus^{2,3}. The coexistence of DM1 and optic atrophy suggest WFS but molecular confirmation is mandatory⁴. Besides optic atrophy, MRI findings in WFS may include hyperintense signal in pons and in optic tracts, brainstem atrophy and absence of neurohypophyseal “bright signal”⁵.

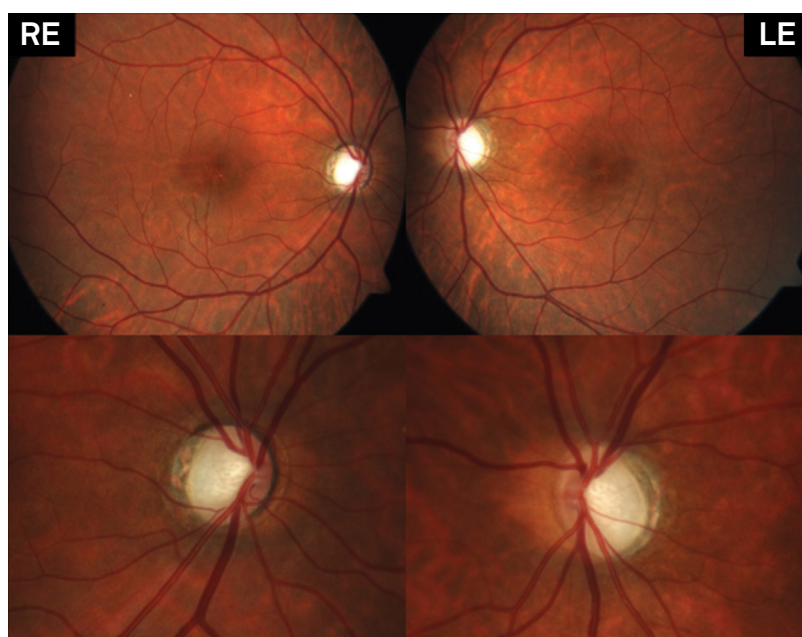

Figure 1. Fundus image discloses marked bilateral atrophic optic discs with temporal pallor.

¹Universidade Federal de São Paulo, Departamento de Neurologia, São Paulo SP, Brazil;

²Universidade de São Paulo, Faculdade de Medicina, Hospital das Clínicas, Departamento de Neuroradiologia, São Paulo SP, Brazil;

³Centro de Diagnósticos Brasil, São Paulo SP, Brazil;

⁴Mendelics Análises Genômicas, São Paulo SP, Brazil;

⁵Universidade Federal de São Paulo, Departamento de Oftalmologia, São Paulo SP, Brazil.

Correspondence: José Luiz Pedroso; Avenida Onze de Junho, 582 / ap. 131; 04041-002 São Paulo SP, Brazil; E-mail: jlpedroso.neuro@gmail.com

Conflict of interests: There is no conflict of interest to declare.

Received 20 November 2014; Received in final form 02 January 2015; Accepted 22 January 2015.

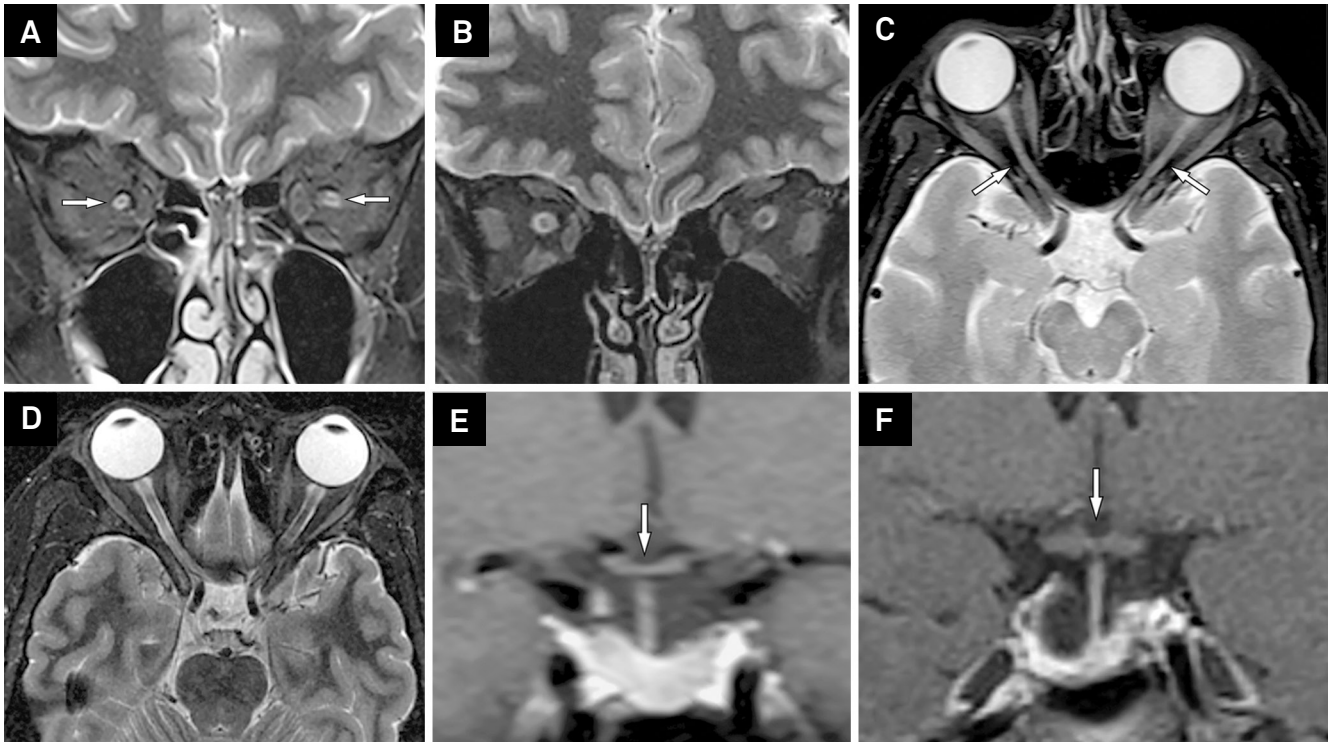

Figure 2. MRI of Wolfram patient (A, C, E) compared with an age-matched healthy subject (B, D, F). Coronal T2-weighted image using fat saturation (A) demonstrates striking hypoplasia of both optic nerves in the orbits (arrows); note the normal appearance in the healthy subject (B). The same sequence in the axial plane shows the same finding in the patient (C - arrows), compared to the normal aspect (D). Optic chiasm is also hypoplastic in Wolfram patient, demonstrated in a coronal post-contrast T1-weighted image (E - arrow), while a normal optic chiasm is appreciated in the healthy subject (F - arrow).

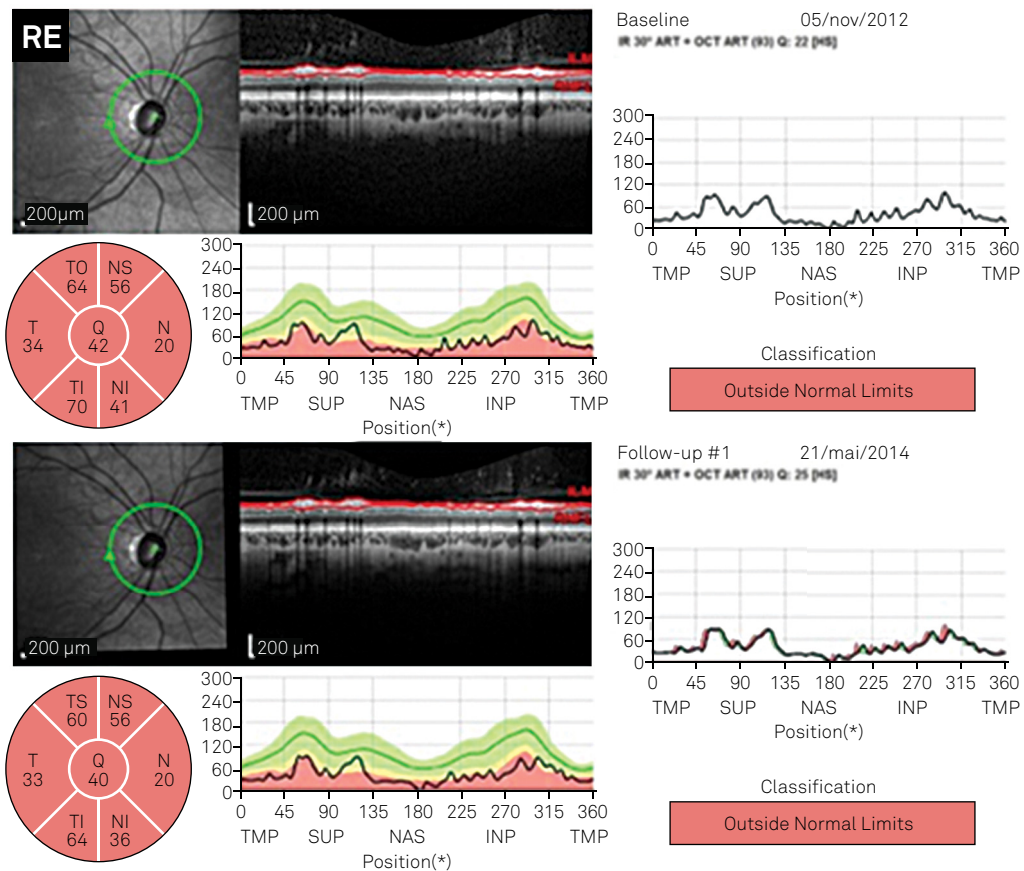

Figure 3. Optic coherence tomography measure around the disc showing thin retina, mainly thin nerve fiber layer performed at two dates (Nov 05th 2012 and May 21st 2014). Comparing both exams one can see progressive decrease on the retina thickness (Continua).

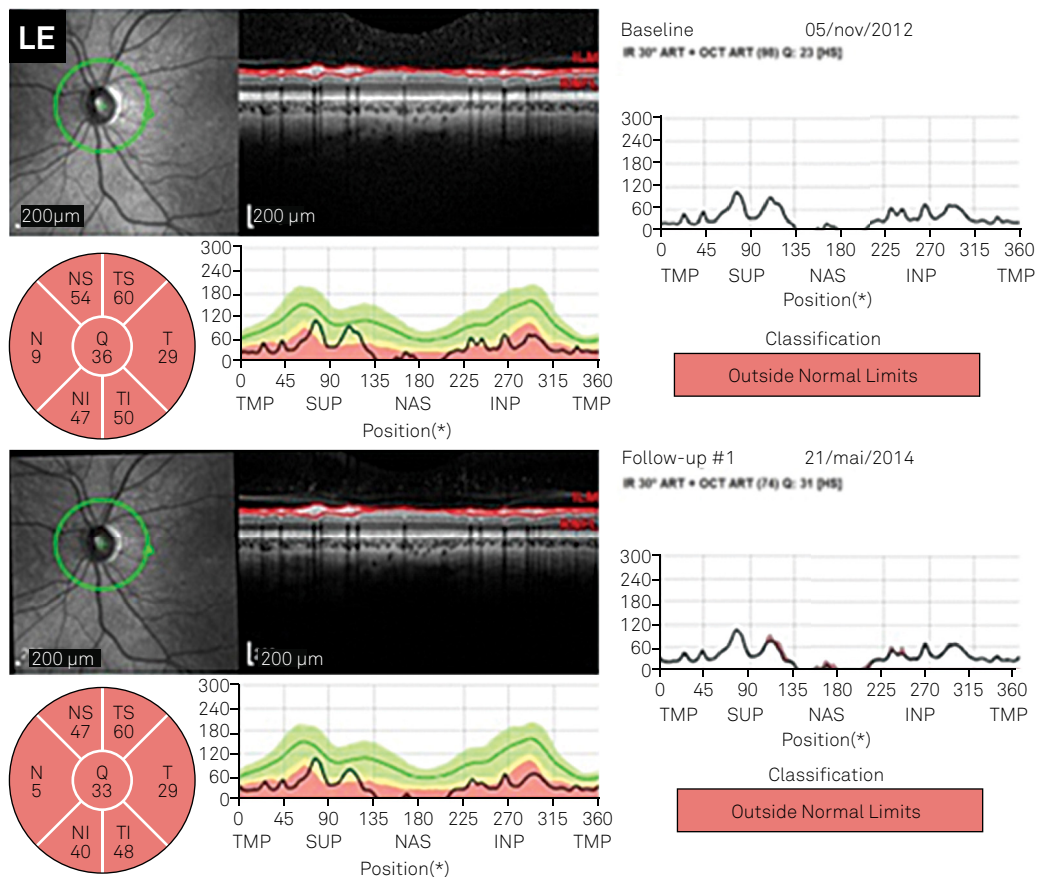

Figure 3. (Continuação) Optic coherence tomography measure around the disc showing thin retina, mainly thin nerve fiber layer performed at two dates (Nov 05th 2012 and May 21st 2014). Comparing both exams one can see progressive decrease on the retina thickness.

References

1. Gasparin MR, Crispim F, Paula SL, Freire MBS, Dalbosco IS, Manna TD et al. Identification of novel mutations of the *WFS1* gene in Brazilian patients with Wolfram syndrome. *Eur J Endocrinol*. 2009;160(2):309-16. <http://dx.doi.org/10.1530/EJE-08-0698>
2. Marshall BA, Permutt MA, Paciorkowski AR, Hoekel J, Karzon R, Wasson J et al. Phenotypic characteristics of early Wolfram syndrome. *Orphanet J Rare Dis*. 2013;8:64. <http://dx.doi.org/10.1186/1750-1172-8-64>
3. Zmysłowska A, Borowiec M, Fendler W, Jarosz-Chobot P, Myśliwiec M, Szadkowska A et al. The prevalence of Wolfram syndrome in a paediatric population with diabetes. *Endokrynol Pol*. 2014;65(4):295-7. <http://dx.doi.org/10.5603/EP.2014.0040>
4. Zmysłowska A, Borowiec M, Fichna P, et al. Delayed recognition of Wolfram syndrome frequently misdiagnosed as type 1 diabetes with early chronic complications. *Exp Clin Endocrinol Diabetes*. 2014;122(1):35-8. <http://dx.doi.org/10.1055/s-0033-1357160>
5. Gocmen R, Guler E. Teaching *NeuroImages*: MRI of brain findings of Wolfram (DIDMOAD) syndrome. *Neurology*. 2014;83(24):e213-4. <http://dx.doi.org/10.1212/WNL.0000000000001082>