Radiological Diagnosis

We ask: What is the diagnosis?

DANY JASINOWODOLINSKI¹, ANA PAULA KLAUTAU LEITE², NESTOR L MÜLLER³

64-year-old patient with history of emaciation and progressive dyspnea for 6 months.
Also reports adynamia and intermittent fever of 38°C in this period



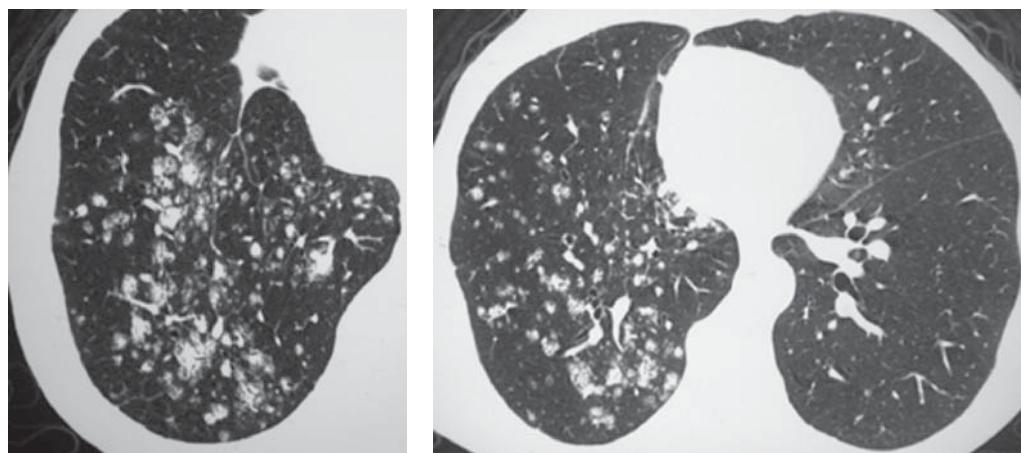

This section is intended to encourage a diagnostic approach based on clinical and radiographic findings. We invite all of our readers to participate.

Submit your diagnosis by completing the form you will find on our website (www.jornaldepneumologia.com.br) or by sending an e-mail to jpneumo@terra.com.br. Remember to include the full name of your institution. The images shown here are those that were most relevant in making the final diagnosis. The diagnosis for this case, along with the names of readers who submitted correct responses, will be published in the next issue of the journal.

-
1. Attending Radiologist at the Fleury Center for Diagnostic Medicine, São Paulo, Brazil
 2. Resident in the Diagnostic Imaging Department of the Universidade Federal de São Paulo (UNIFESP - Federal University of São Paulo), São Paulo, Brazil.
 3. Full Professor of Radiology at the University of British Columbia, Vancouver, British Columbia, Canada.