# Radiological Diagnosis

## We ask: What is the diagnosis?

DANY JASINOWODOLINSKI<sup>1</sup>, GILBERTO SZARF<sup>2</sup>, NESTOR L MÜLLER<sup>3</sup>

A 41-year-old male patient, with a history of a left pneumonectomy for the removal of a cystadenocarcinoma 3 years prior and surgery to remove metastases in the right lung 6 months prior. The patient reported back pain in the right dorsal region, with no other symptoms.



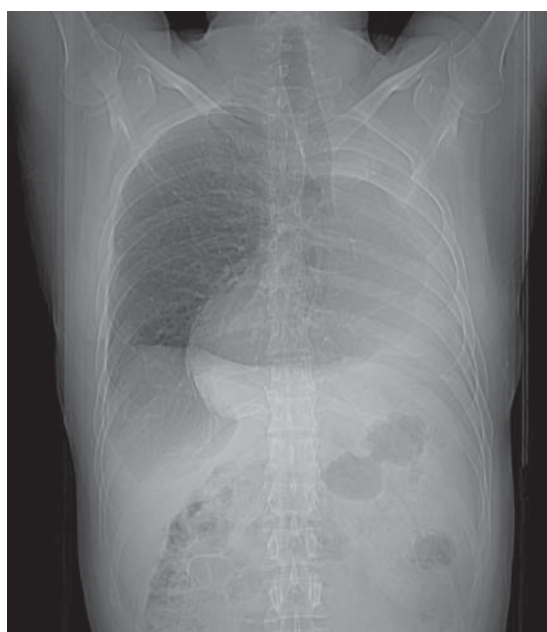

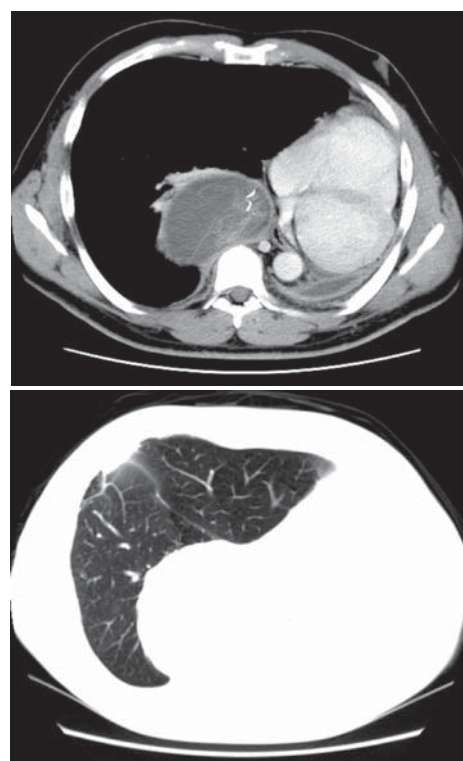

This section is intended to encourage a diagnostic approach based on clinical and radiographic findings. We invite all of our readers to participate.

Submit your diagnosis by completing the form you will find on our website ([www.jornaldepneumologia.com.br](http://www.jornaldepneumologia.com.br)) or by sending an e-mail to [jpneumo@terra.com.br](mailto:jpneumo@terra.com.br). Remember to include the full name of your institution. The images shown here are those that were most relevant in making the final diagnosis. The diagnosis for this case, along with the names of readers who submitted correct responses, will be published in the next issue of the journal.

---

1. Attending Radiologist at the Fleury Center for Diagnostic Medicine, São Paulo, São Paulo, Brazil.

2. PhD in Radiology at the Universidade Federal de São Paulo (UNIFESP, Federal University of São Paulo), São Paulo, São Paulo, Brazil.

3. Full Professor of Radiology at the University of British Columbia, Vancouver, British Columbia, Canada.