More about...

Emergency point-ofcare ultrasound training, credentialing and accreditation

Hein Lamprecht, MB ChB, D Anaes (UK), FCEM (SA), FCEM (UK) Division of Emergency Medicine, Stellenbosch University, Cape Town

Emergency point-of-care ultrasound (EP-CUS), performed by doctors, has recently become a popular skill that is used to enhance the accuracy of physical examination of patients. EPCUS provides additional, real-time, patient data which would not have been otherwise available. The effect is improved diagnostic accuracy and reduction in procedural error rates. Ultrasound technology is rapidly evolving. Machines are now more compact, portable, durable, and simpler to use, and provide improved image quality.

Unfortunately training, credentialing and accreditation of EPCUS skills in South Africa have not kept up with the technology. Many poor-quality courses currently exist, with no follow-up formal training, which does not provide the clinician with any form of accreditation.

Current evidence shows that best outcomes are achieved when doctors complete a formal ultrasound course (quality assured by a recognised accreditation body), immediately followed by a formal EPCUS training programme (supervised by experienced trainers) and finally pass a formal skills assessment test.

During the formal training programme, the candidate needs to perform a minimum number of trainer-reviewed ultrasound scans to become competent. Accredited trainers should review all scans as candidates progress in logging their minimum required scans, and provide formal feedback to each candidate. This can be done in real time during practical training sessions with patients, by discussion of previously saved scans (print-outs or saved images) or with the aid of interactive website formats (www. physiciansonographers.org). Upon completion of the training programme the candidates need to be formally tested and formally accredited when showing minimum requirement competence.

Only one such a national EPCUS training programme (Fig. 1) currently exists, which is accredited and hosted within the Emergency Medicine Society of South Africa (EMSSA) and recommended by the

College of Emergency Medicine of South Africa (CEMSA). Once the candidates achieve competency their new EPCUS provider status is registered on-line (www. emssa.org.za/ultrasound-professionals/) for transparency reasons. The demand for formal EPCUS training currently far exceeds both trainer and facility capacity.

The current EMSSA EPCUS training programme is shown in Fig. 1.

The EPCUS training programme is accessible to all doctors including general practitioners, hospital-based doctors and specialists. For more information, please contact: emssa.org.za OR www.eci-sa.org/ epcus OR www.physiciansonographers.org

More about...

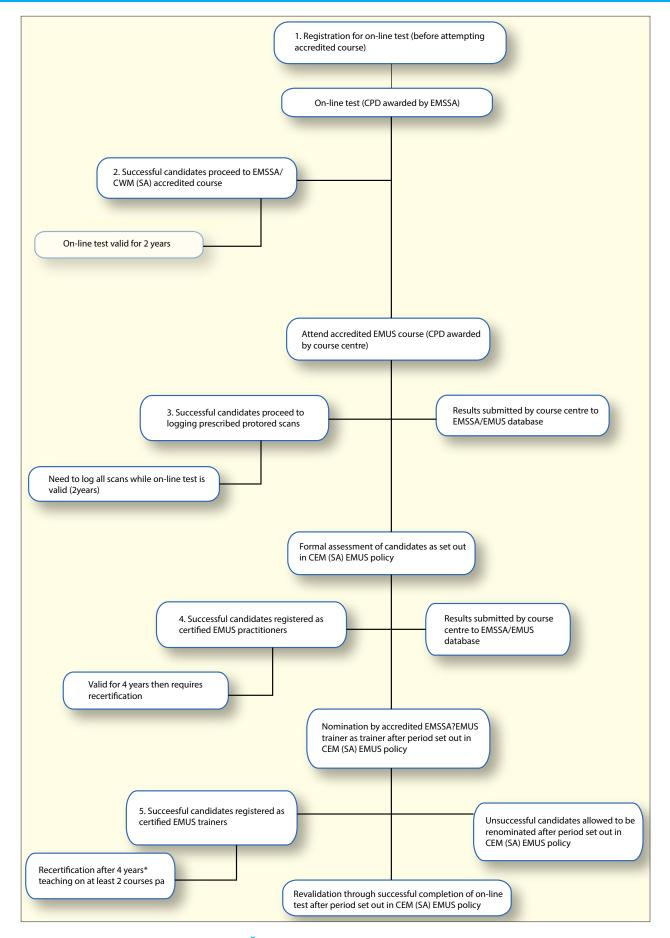

More about...

Further reading

Ahmed K, Ashrafian H, Hanna GB, Darzi A, Athanasiou T. Assessment of specialists in cardiovascular practice. Nat Rev Cardiol 2009;6(10):659-667. Ahmed K, Ashrafian H, Hanna GB, Darzi A, Athanasiou T. Assessment of specialists in cardiovascular practice. Nat Rev Cardiol 2009;6(10):659-667

2009;6(10):659-667. Andreatta P, Chen Y, Marsh M, Cho K. Simulationbased training improves applied clinical placement of ultrasound-guided PICCs. Support Care Cancer 2011;19(4):539-543.

Blaivas M. Video analysis of accidental arterial cannulation with dynamic ultrasound guidance for central venous access. J Ultrasound Med 2009;28(9):1239-1244.

Fox JC, Cusick S, Scruggs W, et al. Educational assessment of medical student rotation in emergency

ultrasound. West J Emerg Med 2007;8(3):84-87. Goudie AM. Credentialing a new skill: what should the standard be for emergency department ultrasound in Australasia? Emerg Med Australas 2010;22(4):263-264.

Hoffmann B, Bessman ES, Um P, Ding R, McCarthy ML. Successful sonographic visualisation of the abdominal aorta differs significantly among a diverse group of credentialed emergency department providers. Em Med J 2011;28(6):472-476.

Ma OJ, Mateer JR, Ogata M, Kefer MP, Wittmann D, Aprahamian C. Prospective analysis of a rapid trauma ultrasound examination performed by emergency physicians. J Trauma 1995;38(6):879-885. Rozycki GS, Ochsner MG, Schmidt JA, et al. A prospective study of surgeon-performed ultrasound as the primary adjuvant modality for injured patient assessment. J Trauma 1995;39(3):492-498; discussion 8-500.

Scheiermann P, Seeger FH, Breitkreutz R. Ultrasound-

guided central venous access in adults and children: Procedure and pathological findings. Anaesthesist 2010;59(1):53-61.

Sisley AC, Johnson SB, Erickson W, Fortune JB. Use of an Objective Structured Clinical Examination (OSCE) for the assessment of physician performance in the ultrasound evaluation of trauma. J Trauma 1999;47(4):627-631.

Sultan SF, Johom G, Saunders J, Shorten G. A clinical assessment tool for ultrasound-guided axillary brachial plexus block. Acta Anaesthesiol Scand 2012;56(5):616-623.

Wells M, Bruijns S. College of Emergency Medicine of South Africa Use of Bedside Emergency Ultrasound in South African Emergency Departments Part 2– Emergency Ultrasound Resource Document2009 27 September 2011. http://www.emergencymed. co.za/documents/CEM(SA)%20Emergency%20 Ultrasound%20RESOURCE%20v3.pdf (accessed August 2012).