

X-linked hypophosphatemic rickets: a new mutation

Raquitismo hipofosfatêmico ligado ao X: uma nova mutação

Authors

Patrícia Maio¹ 


Lia Mano²

Sara Rocha³ 

Rute Baeta Baptista⁴ 

Telma Francisco¹ 

Helena Sousa⁵ 

João Parente Freixo⁶ 

Margarida Abranches⁴

¹Hospital do Espírito Santo de Évora, Évora, Portugal.

²Centro Hospitalar e Universitário de Lisboa Central, Hospital Dona Estefânia, Lisboa, Portugal.

³Hospital de Santarém, Santarém, Portugal.

⁴Centro Hospitalar e Universitário de Lisboa Central, Hospital Dona Estefânia, Unidade de Nefrologia Pediátrica, Lisboa, Portugal.

⁵Hospital de Vila Franca de Xira, Vila Franca de Xira, Lisboa, Portugal.

⁶Centro Hospitalar e Universitário de Lisboa Central, Hospital Dona Estefânia, Departamento de Genética Médica, Lisboa, Portugal.

ABSTRACT

Phosphopenic rickets may be caused by mutations in the *PHEX* gene (phosphate regulating endopeptidase homolog X-linked). Presently, more than 500 mutations in the *PHEX* gene have been found to cause hypophosphatemic rickets. The authors report a clinical case of a 4-year-old girl with unremarkable family history, who presented with failure to thrive and bowing of the legs. Laboratory tests showed hypophosphatemia, elevated alkaline phosphatase, normal calcium, mildly elevated PTH and normal levels of 25(OH)D and 1,25(OH)D. The radiological study showed bone deformities of the radius and femur. Clinical diagnosis of phosphopenic rickets was made and the genetic study detected a heterozygous likely pathogenic variant of the *PHEX* gene: c.767_768del (p.Thr256Serfs*7). This variant was not previously described in the literature or databases. Knowledge about new mutations can improve patient's outcome. Genetic analysis can help to establish a genotype-phenotype correlation.

Keywords: Rickets, Hypophosphatemic; Mutation; *PHEX*.

RESUMO

O raquitismo fosfopênico pode ser causado por mutações no gene *PHEX* (ligado ao X do homólogo da endopeptidase que regula o fosfato). Atualmente, mais de 500 mutações no gene *PHEX* causam raquitismo hipofosfatêmico. Os autores relatam um caso clínico de uma menina de 4 anos com histórico familiar sem relevância, que apresentou falha no crescimento e arqueamento das pernas. Os exames laboratoriais mostraram hipofosfatemia, fosfatase alcalina elevada, cálcio normal, PTH levemente elevado e níveis normais de 25(OH)D e 1,25(OH)D. O estudo radiológico mostrou deformidades ósseas no rádio e no fêmur. O diagnóstico clínico do raquitismo fosfopênico foi realizado e o estudo genético detectou uma provável variante patogênica heterozigótica do gene *PHEX*: c.767_768del (p.Thr256Serfs*7). Esta variante não foi descrita anteriormente na literatura ou nas bases de dados. O conhecimento sobre novas mutações pode melhorar o desfecho de pacientes. A análise genética pode ajudar a estabelecer uma correlação genótipo-fenótipo.

Descritores: Raquitismo hipofosfatêmico; Mutação; *PHEX*.

INTRODUCTION

Phosphopenic rickets occurs as a result of inherited or acquired abnormalities in the proximal tubular handling of phosphorus¹. X-linked hypophosphatemic rickets (XLH) is the most common inherited form of rickets with an incidence of 1:20,000 individuals²⁻⁵. This disorder is caused by inactivating pathogenic variants in *PHEX* gene (Phosphate regulating Endopeptidase homolog X-linked), which is located on chromosome locus Xp22.1 and contains 22 exons⁶.

These inactivating variants result in excess circulating FGF-23 (fibroblast growth factor 23), that impairs renal phosphate reabsorption on proximal tubule cells via FGFR1 (fibroblast growth receptor 1) and its co-receptor KLOTHO.

Although XLH rickets is inherited in an X-linked dominant way, the severity of its manifestations is variable. The diagnosis of XLH is suspected based on clinical manifestations, laboratory abnormalities, and X-ray findings.

Submitted on: 02/10/2020.

Approved on: 06/10/2020.

Correspondence to:

Patrícia Maio.

E-mail: patriciaspmaio@gmail.com

DOI: <https://doi.org/10.1590/2175-8239-JBN-2020-0027>



It can be confirmed by the identification of a hemizygous (in males) or heterozygous (in females) pathogenic variant in *PHEX* by molecular genetic testing^{7,8}. A positive family history can facilitate the diagnosis, but *de novo* mutations occur frequently⁸.

Clinical manifestations include growth retardation, abnormal bone mineralization, osteomalacia, bone pain, and deformity of the lower limbs (*genu varum* or *valgus*)^{7,9}. Usually the birth length is normal, but the growth rate slows in infancy⁷. The clinical manifestations often become apparent in the first two years of life, especially when the child begins to walk, causing bowing of the legs and short stature.

Affected individuals may present dental malposition and periradicular abscesses due to defective dentin or enlarged pulp chambers and root canals¹⁰. Premature cranial synostosis can occur with dolichocephaly, parietal flattening, and frontal bossing^{8,11,12}. Adults may present pseudofractures, osteoarthritis, osteophytes, or enthesopathy.

Laboratory findings include hypophosphatemia with hyperphosphaturia, normal serum calcium levels, normal or reduced calciuria, and normal 25 - (OH) - vitamin D levels. The serum levels of PTH are normal or mildly elevated, and plasmatic alkaline phosphatase is increased. There is resistance to high doses of vitamin D¹³. High serum levels of FGF-23 can be found¹⁰.

X-ray findings include deformities of the lower limb and widened, frayed, or cupped metaphyses⁷. In adult patients, calcifications of the tendons or ligaments can be present⁷.

In this report, we describe a patient with hypophosphatemic rickets as result of a novel likely pathogenic variant in *PHEX* gene.

CASE DESCRIPTION

A 4-year-old female, with unremarkable family history, born at full term with adequate weight and length, presented with failure to thrive since the first year of life (height at the 5th centile until 2 years old, and at the age of four below 5th centile). Leg bowing was noted by the age of 18 months. On physical examination, she had frontal bossing, hyperlordosis, bowed legs (bilateral *genu varum*),

thickened wrists, normal teeth and hair (Figure 1). No complaints of muscle pain were referred.



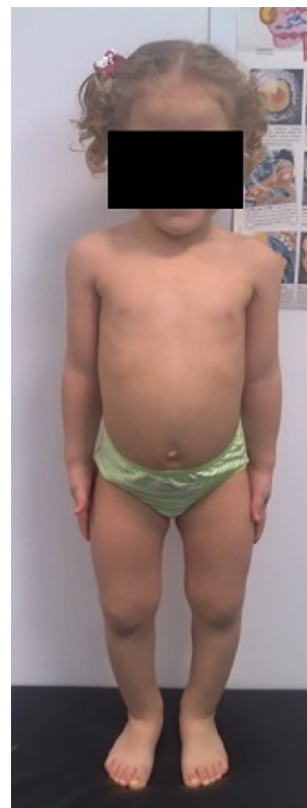

Figure 1. Proband at 4 years of age, presenting with bowed legs, bilateral *genu varum*, and enlarged wrists.

Blood workup showed hypophosphatemia (2.4 mg/dL), elevated alkaline phosphatase (495 U/L), normal calcemia, mildly elevated PTH (97.2 pg/mL; RR <68.3), and normal levels of 25-(OH)-vitamin D and 1.25-(OH)-vitamin D. The radiological evaluation showed bone deformities of the radius and femur.

As the diagnosis of phosphopenic rickets was made, she started treatment with calcitriol 125 mcg/day and phosphorus 2500 mg/day.

Currently, at 11 years old, the patient has no clinical or radiographic signs of rickets. Bone age is in agreement with the chronological age and there was a considerable increase in growth rate (15th centile), which corresponds to her target height (Figure 2). Renal ultrasound shows incipient signs of nephrocalcinosis since the age of nine. Blood workup shows PTH 53.20 pg/mL, alkaline phosphatase 291 U/L, phosphatemia 2.7 mg/dL, and calcemia 10.2 mg/dL.

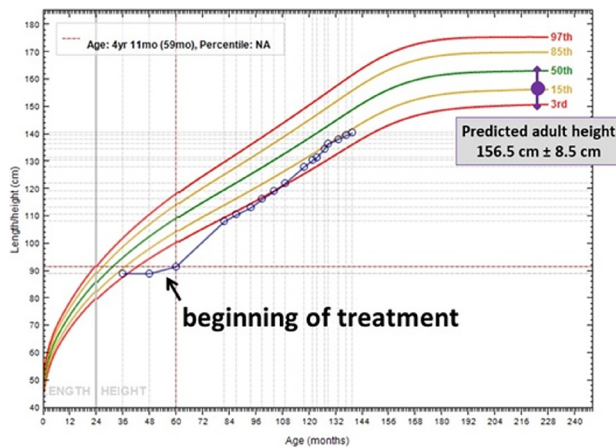

Figure 2. Evolution of the patient's height.

The genetic analysis detected a heterozygous likely pathogenic variant of the *PHEX* gene: variant c.767_768del (p.Thr256Serfs*7). This variant was not previously described in literature or databases. However, since it introduces a premature stop codon resulting in a truncated protein, which is a known mutational mechanism of XLH, this is very likely to be a pathogenic variant. The parent's genetic study is still in progress.

DISCUSSION

The authors report the case of a girl with clinical, biochemical, and radiologic findings of phosphopenic rickets. The patient received treatment with phosphorus and calcitriol with growth improvement. The genetic study identified a novel likely pathogenic variant in *PHEX* gene, which produces a premature stop codon, resulting in a truncated protein.

A *PHEX* gene pathogenic variant was first described in 1995¹⁴. Presently, more than 500 pathogenic variants in this gene have been reported to cause XLH (HGMD professional 2019.4). Different gene defects including missense, nonsense, splice site, small and gross deletions, and insertions have been described in the literature, in the Human Gene Mutation Database, and in the *PHEX* mutation database¹⁵.

The *PHEX* gene encodes a membrane-bound endopeptidase that is expressed at the cell-surface membrane of osteoblast, osteocytes, odontoblasts, lung, liver, muscle and gonads^{7,10}. *PHEX* pathogenic variants increase the production of FGF-23, which promotes a phosphaturic effect, leading to hypophosphatemia. Despite that, the pathophysiologic mechanism through

which the *PHEX* loss of function variants increase the levels of FGF-23 is not fully understood⁷.

In patients with XLH, the renal phosphate wasting should be evaluated by calculating the tubular maximum reabsorption of phosphate per glomerular filtration rate (TmP/GFR)¹³.

Conventional treatment of children with hypophosphatemic rickets includes a combination of oral doses of phosphate preparations (four to five times a day) and active vitamin D analogs (calcitriol or alfacalcidol)¹⁰. Goals of treatment also include normalization of alkaline phosphatase and trying to maintain calciuria in the normal range, to avoid calcium deposition in the renal parenchyma; however, normalization of serum levels of phosphate is not a goal of conventional therapy, as it would be difficult to achieve and would also promote nephrocalcinosis^{10,13}.

In this report, the patient present incipient signs of nephrocalcinosis since the age of nine. This adverse effect of treatment has been controlled with kidney ultrasonography and adjustments of therapy avoiding large doses of phosphate supplements and keeping normal calciuria levels. If necessary, the use of potassium citrate can help to prevent calcium precipitation, but it increases the risk of phosphate precipitation. Therefore, potassium citrate should be used with caution¹³. The therapy with burosumab should be considered if nephrocalcinosis worsens.

burosumab (Crysvita®), a fully human recombinant IgG1 monoclonal antibody directed at fibroblast growth factor 23 (FGF23) was approved by the European Medicines Agency (EMA) in February 2018 for the treatment of XLH with radiologic bone disease in children ≥ 1 year of age and in adolescents with a growing skeleton. It has also been approved by the US Food and Drug Administration (FDA) in April 2018 for the treatment of XLH in adults and children ≥ 1 year^{13,16}. The starting dose is 0.4 mg/kg, with a maintenance dose of 0.8 mg/kg (up to a maximum dose of 90 mg) administered as a subcutaneous therapy once every 2 weeks¹⁶.

The decision to approve burosumab to treat XLH in adults and children were based in the results of several trials. Two open-label uncontrolled trials testing burosumab in 65 children aged 1–12 years with severe XLH demonstrated that in 12–16 months burosumab resulted in a statistically significant increase in TmP/GFR, with subsequent higher serum phosphate levels, higher

1,25(OH)₂ vitamin D levels, a significant reduction in the severity of rickets, a remarkable improvement in physical ability, and a significant reduction in patient-reported pain and functional disability¹³.

In this case, burosumab was considered but postponed due to the successful response to conventional therapy.

In conclusion we report a novel, likely pathogenic, variant in *PHEX* gene in a girl with clinical, laboratory, and radiological findings of rickets. Genetic diagnosis is extremely important as it may determine precise treatment decisions and enable genetic counselling and genetic prenatal diagnosis¹⁷. Knowledge about the mutational spectrum of genetic diseases is important for better genotypic characterization and can improve the patient's outcome. Genetic analysis can help to establish a genotype-phenotype correlation¹³.

ACKNOWLEDGEMENTS

The authors would like to acknowledge the Medical Genetics Department of Hospital Dona Estefânia, CHULC – Lisbon, Portugal.

AUTHOR'S CONTRIBUTION

All authors participated in the writing of the manuscript and final approval of the version to be published. The authors Telma Francisco, Helena Sousa, João Parente Freixo and Margarida Abranches were responsible for the diagnosis and follow-up of the patient.

CONFLICT OF INTEREST

The authors declare that they have no conflict of interest.

REFERENCES

1. Carpenter T. Overview of rickets in children. UpToDate [Internet]. 2020 Apr; [access in 2018 Mar 03]. Available from: <https://www.uptodate.com/contents/overview-of-rickets-in-children>
2. Acar S, Demir K, Shi Y. Genetic causes of rickets. *J Clin Res Pediatr Endocrinol*. 2017 Dec;9(Suppl 2):88-105.
3. Chandran M, Chng CL, Zhao Y, Bee YM, Phua LY, Clarke BL. Novel *PHEX* gene mutation associated with X linked hypophosphatemic rickets. *Nephron Physiol*. 2010;116(3):17-21.
4. Tenenhouse HS. X-linked hypophosphataemia: a homologous disorder in humans and mice. *Nephrol Dial Transplant*. 1999 Feb;14(2):333-41.
5. Beck-Nielsen SS, Brock-Jacobsen B, Gram J, Brixen K, Jensen TK. Incidence and prevalence of nutritional and hereditary rickets in southern Denmark. *Eur J Endocrinol*. 2009 Mar;160(3):491-7.
6. Rowe PS, Goulding JN, Francis F, Oudet C, Econs MJ, Hanauer A, et al. The gene for X-linked hypophosphatemic rickets maps to 200-300 kb region in Xp22.1, and is located on a single YAC containing a putative vitamin D response element (VDRE). *Hum Genet*. 1996;97:345-52.
7. Sako S, Niida Y, Shima KR, Takeshita Y, Ishii K, Takamura T. A novel *PHEX* mutation associated with vitamin D-resistant rickets. *Hum Genome Var*. 2019;6:9.
8. Emma F, Cappa M, Antoniazzi F, Bianchi ML, Chiodini I, Vainicher CE, et al. X-linked hypophosphatemic rickets: an Italian experts' opinion survey. *Ital J Pediatr*. 2019 May;45(1):67.
9. Christov M, Jüppner H. Phosphate homeostasis disorders. *Best Pract Res Clin Endocrinol Metab*. 2018 Oct;32(5):685-706.
10. Penido MG, Alon US. Hypophosphatemic rickets due to perturbations in renal tubular function. *Pediatr Nephrol*. 2014 Mar;29(3):361-73.
11. Connor J, Olear EA, Insogna KL, Katz L, Baker S, Kaur R, et al. Conventional therapy in adults with x-linked hypophosphatemia: effects on enthesopathy and dental disease. *J Clin Endocrinol Metab*. 2015 Oct;100(10):3625-32.
12. Murthy AS. X-linked hypophosphatemic rickets and craniosynostosis. *J Craniofac Surg*. 2009 Mar;20(2):439-42.
13. Haffner D, Emma F, Eastwood DM, Duplan MB, Bacchetta J, Schnabel D, et al. Clinical practice recommendations for the diagnosis and management of X-linked hypophosphataemia. *Nat Rev Nephrol*. 2019 Jul;15(7):435-55.
14. HYP Consortium. A gene (*PEX*) with homologies to endopeptidases is mutated in patients with X-linked hypophosphatemic rickets. *Nat Genet*. 1995 Oct;11(2):130-6.
15. Francis F, Strom TM, Hennig S, Böddrich A, Lorenz B, Brandau O, et al. Genomic organization of the human *PEX* gene mutated in X-linked dominant hypophosphatemic rickets. *Genome Res*. 1997 Jun;7(6):573-85.
16. European Medicines Agency. CRYSVITA® (burosumab): summary of product characteristics [Internet]. Tokyo, Japan: Kyowa Kirin Co., Ltd.; 2019 Nov; [access in 2018 Apr 04]. Available from: <http://ec.europa.eu/>
17. Liao H, Zhu HM, Liu HQ, Li LP, Liu SL, Wang H. Two novel variants of the *PHEX* gene in patients with X-linked dominant hypophosphatemic rickets and prenatal diagnosis for fetuses in these families. *Int J Mol Med*. 2018;41(4):2012-20.