

CASE REPORT OPEN ACCESS

Portal vein thrombosis after robot-assisted laparoscopic Roux-en-Y gastric bypass

Ranjodh Singh, Randeep Badwal, Hassan Shahid, Elliot J Fegelmen

ABSTRACT

Introduction: Portal vein thrombosis after gastric bypass has been rarely described in medical literature. It is a multifactorial occurrence, one related to surgical technique as well as predispositions to thrombosis in the patient. Nonetheless, it is one with deadly consequences if not diagnosed and treated promptly. The patient exhibited vague abdominal symptoms at presentation and was diagnosed with portal vein thrombosisvia abdominal computed tomography. Case Report: Herein, we discuss a case of a 40-year-old female, with an undiscovered Leiden V mutation and positive lupus anticoagulant, presented with portal vein thrombosis two weeks after robot-assisted laparoscopic gastric bypass and successful discharge. Conclusion: A clinician managing a postoperative laparoscopic Rouxen-Y gastric bypass patient should be aware of the possibility of portal vein thrombosis, and the precipitating factors predisposing patients to this condition.

Keywords: Portal vein thrombosis, Gastric bypass, Laparoscopic bypass

Ranjodh Singh¹, Randeep Badwal², Hassan Shahid³, Elliot J Fegelmen4

Affiliations: 1MD, Surgery Resident, Surgery Department, The Jewish Hospital, Cincinnati, Ohio, USA; 2MD, Medical Student, Surgery Department, The Jewish Hospital, Cincinnati, Ohio, USA; 3MD, Medical Student, Surgery Department, The Jewish Hospital, Cincinnati, Ohio, USA; 4MD, Attending Surgeon, Surgery Department, The Jewish Hospital, Cincinnati, Ohio, USA.

Corresponding Author: Ranjodh Singh, 230 Macenroe Drive, Blacklick, Ohio-43004, USA; Ph: +1513 319 6167, Fax: +1513 686 5469; Email: travis287@yahoo.com

Received: 12 February 2014 Accepted: 01 March 2014 Published: 06 May 2014

How to cite this article

Singh R, Badwal R, Shahid H, Fegelmen EJ. Portal vein thrombosis after robot-assisted laparoscopic Roux-en-Y gastric bypass. Edorium J Gastrointest Surg 2014;1:1-4.

Article ID: 100001G02RS2014

doi:10.5348/g02-2014-1-CR-1

INTRODUCTION

Patients who undergo laparoscopic Roux-en-Y gastric bypass (LRYGB) usually have shorter length of stay and lower complication rates compared to open procedures. These advantages have also been clinically demonstrated in robot-assisted LRYGB, with non-inferior results [1-3]. Usually, complications of laparoscopy are minimal compared to their open counterparts, mainly associated with trocar insertion and abdominal insufflation [2, 3].

Portal vein thrombosis (PVT) is an extremely rare but potentially fatal complication of LRYGB. As of 2009, there were a total of seven reported cases [1, 4, 5]. We are reporting our first case of PVT after robot assisted LRYGB. Features of the laparoscopic procedure itself may be responsible for this occurrence, in addition to pre-existing risk factors in the patient.

CASE REPORT

A 43-year-old female with a body mass index 36 kg/m² and a history of hypothyroidism and migraine headaches, presented to our institution to undergo robotic-assisted LRYGB. Preoperative INR was 1.1 and institution standard coagulation prophylaxis of subcutaneous 5000 IU

heparin was administered. During the procedure access to the abdominal cavity was gained using long shaft (150 mm) port for camera visualization. After access standard port placement for robotic assist proceeded under direct visualization. The Roux limb was created using GIAstaple for division. The jejunum-jejunal anastomosis was created using side-to-side stapling technique and gastric-jejunum anastomosis was sewn using 3-0 vicryl sutures. Gastric end was also sewn using 3-0 vicryl line. No injuries to any structures were noted and no unusual findings were noted during the procedure. Total operative time was 2 hours and 10 minutes including robot docking and skin closure. Subcutaneous heparin (5000 IU every 8 hours) was continued for the duration of her stay. She tolerated the procedure without complication and the patient was discharged postoperative day after successful oral intake.

Postoperative day 14, the patient presented to our emergency department with a 6-day history of right upper quadrant tenderness and emesis. She denied dysuria, hematuria, diarrhea or bloody bowel movements and reported normal fluid intake until the onset of symptoms. Physical examination revealed right upper quadrant abdominal tenderness and hypoactive bowel sounds, without peritoneal signs or distension. The trocar incision sites were well healed. The rest of the examination were unremarkable. Laboratory studies showed an elevated leukocyte count of 12.4 mm3 (normal range: 4500-11,000 mm³) and a lipase of 761 U/L (normal range: 18-180 U/L). Electrolytes, liver function tests, and urine analysis were normal. A diagnosis of acute pancreatitis was made and a confirmatory abdominal computed tomography (CT) scan (Figure 1) was done, which showed possible thrombosis of the portal vein, later confirmed with a venogram (Figure 2). Coagulation disorder workup revealed that the patient possessed a heterozygote factor V Leiden mutation and also positive for lupus anticoagulant. Directed tissue plasminogen activator thrombolysis was initiated by interventional radiology with continued anticoagulation on heparin drip bridged to coumadin, with complete resolution. She was conservatively managed for concomitant pancreatitis over 21 days, and discharged upon a therapeutic INR and oral intake toleration.

DISCUSSION

The development of PVT can be simplified to Virchow's triad consisting of stasis, trauma and hypercoagulability. Reduced venous flow in large vessels due to pneumoperitoneum, a decrease in surface area and hence reduced endothelial cell surface-to-blood volume ratio, and intrinsic trauma secondary to manual manipulation and surgical technique, are contributors to this triad [6, 7].

Abdominal insufflation with carbon dioxide is routinely employed in laparoscopy as standard procedure. Studies

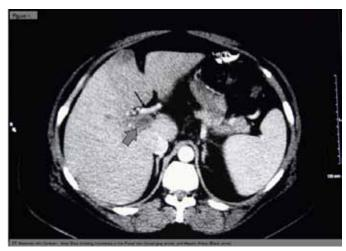

Figure 1: Contrast-enhanced computed tomography scan of the abdomen. Axial Slice showing thrombosis of portal vein (broad grey arrow) and normal appearance of adjacent hepatic artery (narrow black arrow).

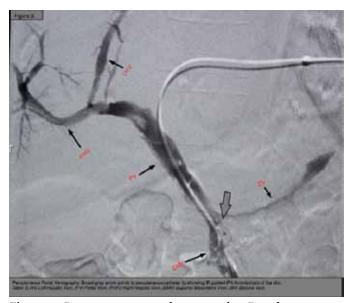

Figure 2: Percutaneous portal venography. Broad grey arrow points to catheter tip showing interventional radiology guided tPA of clot.

Abbreviations: LHV Left hepatic vein, RHV Right hepatic vein, PV Portal vein, SMV Superior mesenteric vein, SV Splenic vein

have demonstrated that portal blood flow decreases as much as 53% from baseline with 14 mmHg of insufflation pressure. In addition, mesenteric vasoconstriction results from hypercapnia related to intraperitoneal carbon dioxide absorption, described in experimental animal models [4, 5]. Lesser factors that favor thrombosis by interrupting flow include the reverse Trendelenburg position [8]. In our patient, a standardized 15 mm/Hg of carbon dioxide insufflation in combination with reverse Trendelenburg position were utilized.

Repair of the Petersen defect created after anastomosis of the roux limb is specific to gastric bypass. Here, surgical



technique can initiate a thrombotic event. In repairing the Petersen defect or jejunal Roux limb mesentery defect, a misplaced suture may inadvertently interrupt the venous outflow forming a nidus for thrombosis [5]. Goitein et al. eluded to a compression or contact of the splenic vein causing intimal damage as a precipitant of portomesenteric thrombosis following LRYGB in their retrospective review of 17 cases of portomesenteric thrombosis [9]. However, venous flow interruption is not readily verifiable during surgery. They further postulated a reduced fluid intake (<2 L/day) and change in blood flow due to interruption of short gastric vessels as a possible cause for portomesenteric thrombosis [9]. In this case, a specific fluid intake was not calculated by the patient and thus a comment cannot be made on whether this was an additional cause for thrombus formation in our patient.

Predisposition to hypercoagulability in our patient consisted of morbid obesity, heterozygous factor V Leiden mutation, positive lupus anticoagulants, and pancreatitis. Obesity promotes thrombosis through a variety of mechanisms, including adipocytokines, depression of the fibrinolytic cascade and augmentation of the coagulation cascade, increased inflammation, and endothelial dysfunction [8-10]. Factor V Leiden, a gain-of-function mutation, has been shown to increase the relative risk of thrombosis to 7.9, for heterozygous mutants [11]. In addition, lupus anticoagulants antibodies targets apolipoprotein H, prothrombin, and annexin V; which are natural inhibitors of thrombosis [12]. Finally, it is unclear how PVT and pancreatitis may be related in this patient. Gonzalez et al. report a 1-2% incidence of splanchnic vein thrombosis in severe acute pancreatitis, postulating direct compression of the portal vein by and inflamed pancreas [13]. There were no clear indications of such and entity on imaging, in our patient.

CONCLUSION

This case offers multiple points of interest in improving patient care. Portal vein thrombosis (PVT) is an uncommon differential of this presentation, and was diagnosed incidentally on computed tomography (CT) scan. Further investigation revealed a multifactorial predisposition to hypercoagulability, including heterozygous Leiden V, and lupus anticoagulant. The patient later revealed a family history of a sister with a Leiden V diagnosis and multiple failed pregnancies in a follow-up interview. Specific questions about family history in preoperative work-up may have been overlooked. This patient's condition resulted from an accumulation of multiple constituents contributing to hypercoagulability. An in-depth detailed history with specific questions regarding coagulation disorder in patient's and familial history may help prevent a repeat occurrence. Patients should be thoroughly educated about postoperative red flag symptoms. Furthermore, a clinician managing a postoperative laparoscopic Roux-en-Y gastric bypass patient should be aware of the possibility of PVT, and the precipitating factors predisposing patients to this condition.

Author Contributions

Ranjodh Singh - Conception and design, Acquisition of data, Analysis and interpretation of data, Drafting the article, Critical revision of the article, Final approval of the version to be published

Randeep Badwal - Analysis and interpretation of data, Drafting the article, Final approval of the version to be published

Hassan Shahid - Acquisition of data, Drafting the article, Critical revision of the article, Final approval of the version to be published

Elliot J Fegelmen - Analysis and interpretation of data, Critical revision of the article, Final approval of the version to be published

Guarantor

The corresponding author is the guarantor of submission.

Conflict of Interest

Authors declare no conflict of interest.

Copyright

© 2014 Ranjodh Singh et al. This article is distributed under the terms of Creative Commons Attribution License which permits unrestricted use, distribution and reproduction in any medium provided the original author(s) and original publisher are properly credited. Please see the copyright policy on the journal website for more information.

REFERENCES

- James AW, Rabl C, Westphalen AC, Fogarty PF, Posselt AM, Campos GM. Portomesenteric venous thrombosis after laparoscopic surgery: A systematic literature review. Arch Surg 2009;144(6):520-6.
- Agaba EA, Shamseddeen H, Gentles CV, Sasthakonar V, Gellman L, Gadaleta D. Laparoscopic vs open gastric bypass in the management of morbid obesity: A 7-year retrospective study of 1,364 patients from a single center. Obes Surg 2008;18(11):1359-63.
- Ayloo SM, Addeo P, Buchs NC, Shah G, Giulianotti PC. Robot-assisted versus laparoscopic Roux-en-Y gastric bypass: Is there a difference in outcomes? World J Surg 2011;35(3):637-42.
- Preventza OA, Habib FA, Young SC, Penney D, Oppat W, Mittal VK. Portal Vein Thrombosis: An Unusual Complication of Laparoscopic Cholecystectomy. JSLS 2005;9(1):87-90.
- Denne JL, Kowalski C. Portal Vein Thrombosis after Laparoscopic Gastric Bypass. Obes Surg 2005;15(6):886-9.



- Esmon CT. Basic Mechanisms and Pathogenesis of Venous Thrombosis. Blood Rev 2009;23(5):225-9.
- Abdelrazeq AS, Dwaik MA, Aldoori MI, Lund JN, Leveson SH. Laparoscopy-Associated Portal Vein Thrombosis: Description of an Evolving Clinical Syndrome. J Laparoendosc Adv Surg Tech A 2006;16(1):9-14.
- Darvall KA, Sam RC, Silverman SH, Bradbury AW, Adam DJ. Obesity and Thrombosis. Eur J Vasc Endovasc Surg 2007;33(2):223-3.
- Goitein D, Matter I, Raziel A, et al. Portomesenteric thrombosis following laparoscopic bariatric surgery: Incidence, patterns of clinical presentation, and etiology in a bariatric patient population. JAMA Surg 2013;148(4):340-6.
- 10. Berthet B, Bollon E, Valero R, Ouaissi M, Sielezneff I, Sastre B. Portal Vein Thrombosis Due to Factor 2 Leiden in the Post-operative Course of a Laparoscopic Sleeve Gastrectomy for Morbid Obesity. Obes Surg 2009;19(10):1464-7.
- Mahmoud AE, Elias E, Beauchamp N, Wilde JT. Prevalence of the factor V Leiden mutation in hepatic and portal vein thrombosis. Gut 1997;40(6):798-800.
- 12. Anglés-Cano E, Guillin MC. Antiphospholipid Antibodies and the coagulation cascade. Rheum Dis Clin North Am 2001;27(3):573-86.
- Gonzelez HJ, Sahay SJ, Samadi B, Davidson BR, Rahman SH. Splanchnic Vein Thrombosis in Severe Acute Pancreatitis: A 2-year, Single Institution experience. HPB (Oxford) 2011;13(12):860-4.

Access full text article on other devices



Access PDF of article on other devices

