2046-1690

Article ID: WMC001606



Correct Placement Nasogastric Tube In Intensive Care Unit. A Brief Case Report

Corresponding Author:

Dr. Gian Domenico Giusti, RN, MSN - Nurse, Azienda Ospedaliera di Perugia - ACUTI (Intensive Care Unit) - Italy

Submitting Author:

Dr. Gian Domenico Giusti, RN, MSN - Nurse, Azienda Ospedaliera di Perugia - ACUTI (Intensive Care Unit) - Italy

Article ID: WMC001606 Article Type: Case Report

Submitted on:24-Feb-2011, 12:48:41 PM GMT Published on: 25-Feb-2011, 10:17:02 PM GMT

Article URL: http://www.webmedcentral.com/article_view/1606

Subject Categories:CRITICAL CARE

Keywords: Nasogastric Tube, Critical Care, Nurse

How to cite the article: Giusti G, Piergentili F, Sansolino S, Marinelli N. Correct Placement Nasogastric Tube In Intensive Care Unit. A Brief Case Report. WebmedCentral CRITICAL CARE 2011;2(2):WMC001606

Source(s) of Funding:

Not assisted any financial support

Competing Interests:

No Competiting interests among authors

Correct Placement Nasogastric Tube In Intensive Care Unit. A Brief Case Report

Author(s): Giusti G , Piergentili F , Sansolino S , Marinelli N

Introduction

Nasogastric intubation is the placement of a marked tube into the stomach through the nose or mouth.

This is an usually Intensive Care Unit (ICU) personnel procedure with the following purposes:

-to drainage and analyse stomach's contents

- -continuous drainage
- -to decompress the gastrointestinal tract
- -to administer drugs and other oral agents
- -for diagnostic reasons
- -for continuous feeding [1]

To ensure proper placement performing the whoosh test is recommended (though not unequivocally confirmed). The "whoosh test" is the air injection trough the tube, if the air is heard in the stomach with a stethoscope, we assume the tube is in the correct position. Gurgling is heard when air enters the stomach, whilst its absence suggests the tip of the NGT is elsewhere (lung, esophagus, pharynx, and so on) [2].

Case Report(s)

A female, 55 years old, was at home when a cerebral bleeding occur. She arrives by ambulance at the Azienda Ospedaliera di Perugia (a 900-bed University Urban Hospital), in the Emergency Department. She breathes from the Venti-mask with 100% flow rate and sats 100% SO2, 100 bfm CF, ABP 160/100. The neurological test is G.C.S. 6 (E1; V1; M4), anysocoria right-to-left. The team places a bladder catheter, tracheal tube (OTT - Murphy n° 7), a *Poly Vinyl Chlorur* (PVC) NGT (Levin's tube 16 FG). The cerebral CT showing an *intraparenchimal* bleeding so the patient is addressed in ICU.

Discussion

In ICU, the Central Venous Catheter is indwelled in the right internal jugular vein, it is necessary the CXR test to confirm the correct placement of the OTT and CVC

but the NGT is maybe folded up in a loop at D7 level[Fig.1]. .

There's no evidences about the use of the "whoosh test" to assess the correct placement of the NGT as unique technique; in this patient actually the NGT wrong position it was proved by chance.

The gold standard test to value the right procedure it's the CXR. Weak points are the high costs, the timing between the NGT placement and the X-Ray test results, the X-Ray exposure.

Another more reliable method is to aspirate some fluid from the tube; this fluid is then tested with pH paper to determine the acidity of the fluid. If the pH is 5.5 or below then the tube is in the correct position. Is possible to verify with this test at the bed of the patient and it is a very cheap procedure but the results maybe can be inaccurate due to anti-acid drugs, Proton pump inhibitors and a disphagy problem[3].

Moreover, the right placement of the NGT can be confirmed by using capnometry and sonography. The first one requires thesampling tube of the capnograph be attached to the open endof the nasogastric tube and obtain an end-tidal carbon dioxidewave form. Sonography, consists an ultrasound-based diagnostic imaging technique by use of a specialty transducer on the surface of the abdomen[4]. These tests (in alternative for "whoosh test" and X-Ray test) required a well trained staff and sometimes not much reliable because it's up to the operator ability.

We need to find another reliable method like CXR test in case of accidental removal of the device that requires to perform the placement of a NGT even several times a week (i.e. in case of ICU delirium)[5]. Further studies can show which is the correct practice to perform at bedside and with the best relate cost-result.

Abbreviations(s)

ICU = intensive care unit; CXR = chest radiograph; NGT = nasogastric tube; OTT = orotracheal tube

References

1. Elpern EH, Killeen K, Talla E, Perez G, Gurka D (2007) Capnometry and air insufflation for assessing

initial placement of gastric tubes Am J Crit Care 16:544-549;

2. Dawson J (2007) Nasogastric tube incidents and the use of the 'whoosh test' Crit Care 11: 419.

3. Peter S, Gill F (2009) Development of a clinical practice guideline for testing nasogastric tube placement J Spec Pediatr Nurs 14:3-11.

4. Vigneau C, Baudel JL, Guidet B, Offenstadt G, Maury E (2005) Sonography as an alternative to radiography for nasogastric feeding tube location. Intensive Care Med 31:1570-1572.

5. Carrión MI, Ayuso D, Marcos M, Paz Robles M, De la Cal MA, Alía I, Esteban A (2000) Accidental removal of endotracheal and nasogastric tubes and intravascular catheters Crit Care Med 28:63-66.

Illustrations

Illustration 1

CRX NGT position

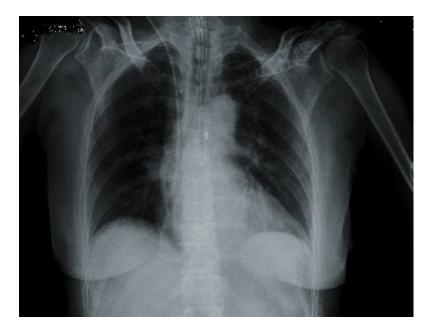

Disclaimer

This article has been downloaded from WebmedCentral. With our unique author driven post publication peer review, contents posted on this web portal do not undergo any prepublication peer or editorial review. It is completely the responsibility of the authors to ensure not only scientific and ethical standards of the manuscript but also its grammatical accuracy. Authors must ensure that they obtain all the necessary permissions before submitting any information that requires obtaining a consent or approval from a third party. Authors should also ensure not to submit any information which they do not have the copyright of or of which they have transferred the copyrights to a third party.

Contents on WebmedCentral are purely for biomedical researchers and scientists. They are not meant to cater to the needs of an individual patient. The web portal or any content(s) therein is neither designed to support, nor replace, the relationship that exists between a patient/site visitor and his/her physician. Your use of the WebmedCentral site and its contents is entirely at your own risk. We do not take any responsibility for any harm that you may suffer or inflict on a third person by following the contents of this website.