

Case Report

Pulmonary Cement Embolism following Percutaneous Vertebroplasty

Ümran Toru,¹ Tuba Coşkun,² Murat Acat,³ Hilal Onaran,⁴
Şule Gül,⁵ and Erdoğan Çetinkaya⁵

¹Department of Chest Diseases, Faculty of Medicine, Dumlupınar University, 43100 Kütahya, Turkey

²Department of Chest Diseases, İstanbul Florence Nightingale Hospital, 34381 İstanbul, Turkey

³Department of Chest Diseases, Faculty of Medicine, Karabük University, 78100 Karabük, Turkey

⁴Department of Chest Diseases, Merzifon Karamustafa Paşa State Hospital, 05300 Amasya, Turkey

⁵Department of Chest Diseases, Yedikule Chest Diseases and Thoracic Surgery Training and Research Hospital, 34020 İstanbul, Turkey

Correspondence should be addressed to Ümran Toru; umran_toru.81@hotmail.com

Received 6 September 2014; Accepted 28 November 2014; Published 14 December 2014

Academic Editor: John Murchison

Copyright © 2014 Ümran Toru et al. This is an open access article distributed under the Creative Commons Attribution License, which permits unrestricted use, distribution, and reproduction in any medium, provided the original work is properly cited.

Percutaneous vertebroplasty is a minimal invasive procedure that is applied for the treatment of osteoporotic vertebral fractures. During vertebroplasty, the leakage of bone cement outside the vertebral body leads to pulmonary cement embolism, which is a serious complication of this procedure. Here we report a 48-year-old man who was admitted to our hospital with dyspnea after percutaneous vertebroplasty and diagnosed as pulmonary cement embolism.

1. Introduction

Percutaneous vertebroplasty (PV) is an interventional radiologic procedure that involves injection of polymethylmethacrylate (PMMA) bone cement into a cervical, thoracic, or lumbar vertebral body lesion for the relief of pain and the strengthening of bone in symptomatic vertebral compression fractures [1].

Passage of bone cement into the venous system and then inferior vena cava, subsequently, into the lungs is one of the rare and serious complications of PV [1, 2].

We present a case of a 48-year-old man who was admitted to our hospital with dyspnea on postoperative first day of PV and diagnosed as pulmonary cement embolism (PCE).

2. Case Report

A 48-year-old man was admitted to our hospital with a complaint of dyspnea, which occurred within the first 24

hours after vertebroplasty. His anamnesis revealed the use of corticosteroids for six months with the diagnosis of chorioretinitis. Because of iatrogenic osteoporosis, he underwent vertebroplasty with the diagnosis of an osteoporotic vertebral fracture in another hospital. Posteroanterior (PA) chest radiography showed linear densities that are consistent with linear atelectasis in the left lower zone and elevation of the left diaphragm (Figure 1). Consecutively, computed tomography (CT) of thorax was performed with a prediagnosis of pulmonary embolism. Thorax CT revealed the cement leakage to the azygos vein (Figure 2) and also multiple bilateral, linear hyperdensities within the lobar pulmonary artery branches are detected in axial and coronal views of CT (Figures 3 and 4). Size and function of the right ventricle were within normal limits in echocardiography (ECO). Considering the patient's recent vertebroplasty, we attributed these clinical and radiological findings to pulmonary embolization of the bone cement, which was used during the procedure. The patient was treated with low molecular weight heparin (LMWH) and antibiotherapy. We did not observe any problems in clinical

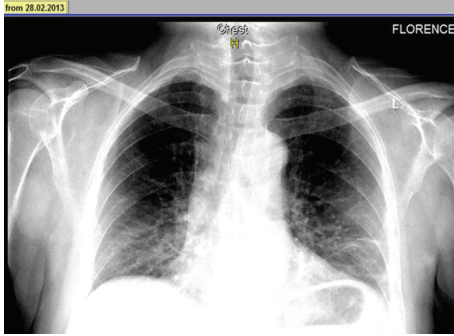

FIGURE 1: PA radiography showed linear densities in the left lower zone and elevation of the left diaphragm.

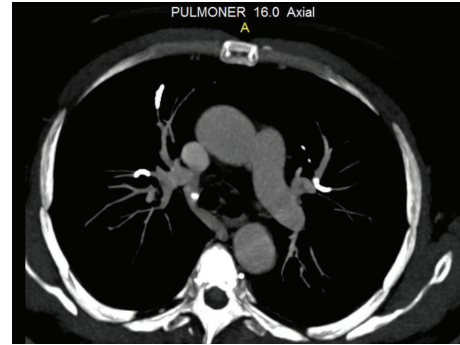

FIGURE 3: Axial view of thorax CT showing multiple, linear hyperdensities in bilateral lobar pulmonary artery branches.

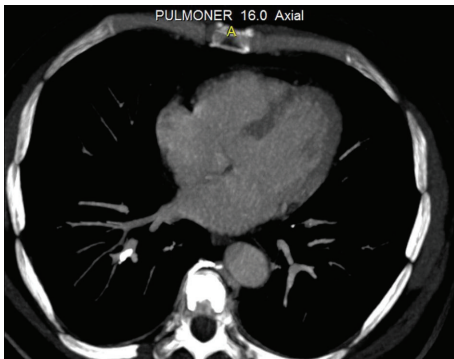

FIGURE 2: Cement leakage to the azygos vein was detected in thorax CT.

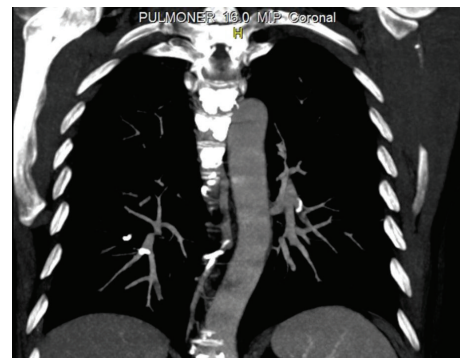

FIGURE 4: Coronal view of thorax CT.

follow-up of the patient who continued LMWH treatment for 3 months.

3. Discussion

PV is a widely applied therapeutic approach for symptomatic vertebral compression fractures, especially those of osteoporotic origin, and for osteolytic vertebral tumors [3, 4]. During this procedure, PMMA bone cement is injected into the vertebral body transcatheterly under CT or image guidance [4]. Potential complications of PV include bleeding at the puncture site, pain, fever following injection, bone infection or fracture, nerve or spinal cord damage, radiculopathy or paralysis, leakage of bone cement into the epidural or paravertebral spaces, and passage of cement into the venous system with embolization to the pulmonary vasculature [1].

The only risk factor identified for the development of PCE is fluoroscopic evidence of cement leakage to the azygos vein or vena cava during vertebroplasty [5, 6]. Bone cement extravasates toward the vertebral venous plexus, which is connected to the azygos system. By this way, cement reaches the inferior vena cava and then the pulmonary arterial system, which results in PCE [2, 7].

In 38 to 73% of cases, cement leaks into the perivertebral tissue but remains silent in most cases [2, 8, 9]. Only in 1% of osteoporotic fractures, this leakage causes clinical symptoms [8]. Clinical indicators of PCE are sudden occurrence of

symptoms such as dyspnea, tachypnea, tachycardia, cyanosis, chest pain, cough, hemoptysis, and sweating after vertebroplasty [10]. The only symptom of our patient was dyspnea, which occurred within the first 24 hours of PV.

Since most cases are initially asymptomatic, many cement emboli are found incidentally on subsequent imaging. That is why routine chest radiography is recommended after vertebroplasty [3, 11, 12]. In X-rays, cement emboli may be seen as multiple tubular or branched radiopacities [13]. Thorax CT confirms the presence of bone cement in the branches of pulmonary arteries. Thus, performance of CT scans for early detection of cement emboli in the pulmonary circulation is recommended too [13]. ECO is a useful method for assessing the development of pulmonary hypertension in patients with symptomatic or multiple emboli [13]. In our case, we primarily performed PA radiography and then CT to reveal the etiology of dyspnea. PA chest radiography showed linear densities in the left lower zone and thorax CT confirmed the presence of multiple linear hyperdensities in bilateral lobar pulmonary artery branches. Also, we performed ECO to observe the right ventricular function and pulmonary arterial pressure. According to these clinical and radiological findings, our diagnosis was PCE following PV.

Treatment of PCE reduces the risk of thrombus formation, pulmonary embolism, pulmonary infarction, and respiratory failure. In the literature, treatment is recommended based on the severity of symptoms, location, and size of the pulmonary embolism [13, 14]. From this point of

view, the patients with PCE can be divided into 4 groups: (1) asymptomatic peripheral embolism, (2) symptomatic peripheral embolism, (3) asymptomatic central embolism, and (4) symptomatic central embolism [15]. No treatment is recommended for asymptomatic patients with peripheral embolisms [10]. Conservative treatment and regular clinical follow-up are the therapy choices for this group [15]. In cases of symptomatic peripheral or asymptomatic central embolisms, it is recommended to follow standard treatment guidelines for pulmonary thromboembolism, which include initial heparinization (i.v. or s.c.) followed by 3 to 6 months of warfarin therapy [10, 15]. In those patients with symptomatic central embolisms, surgical treatment with embolectomy is suggested [11, 16]. Our case was consistent with the symptomatic peripheral embolism group. We started treatment with LMWH and continued for 3 months. Although we did not use warfarin, there were not any problems in our clinical follow-up.

4. Conclusion

Patients with respiratory symptoms after vertebroplasty should be evaluated carefully in terms of pulmonary cement embolism.

Conflict of Interests

The authors declare that there is no conflict of interests regarding the publication of this paper.

References

- [1] S. A. Levine, L. A. Perin, D. Hayes, and W. S. Hayes, "An evidence-based evaluation of percutaneous vertebroplasty," *Managed Care*, vol. 9, no. 3, pp. 56–63, 2000.
- [2] J. Bernhardt, P. F. Heini, and P. M. Villiger, "Asymptomatic diffuse pulmonary embolism caused by acrylic cement: an unusual complication of percutaneous vertebroplasty," *Annals of the Rheumatic Diseases*, vol. 62, no. 1, pp. 85–86, 2003.
- [3] M. T. Luetmer, B. J. Bartholmai, A. E. Rad, and D. F. Kallmes, "Asymptomatic and unrecognized cement pulmonary embolism commonly occurs with vertebroplasty," *AJNR American Journal of Neuroradiology*, vol. 32, pp. 654–657, 2011.
- [4] A. Baumann, J. Tauss, G. Baumann, M. Tomka, M. Hessinger, and K. Tiesenhausen, "Cement embolization into the vena cava and pulmonary arteries after vertebroplasty: interdisciplinary management," *European Journal of Vascular and Endovascular Surgery*, vol. 31, no. 5, pp. 558–561, 2006.
- [5] A. Venmans, C. A. H. Klazen, P. N. M. Lohle et al., "Percutaneous vertebroplasty and pulmonary cement embolism: results from VERTOS II," *The American Journal of Neuroradiology*, vol. 31, no. 8, pp. 1451–1453, 2010.
- [6] H. M. Barragán-Campos, J.-N. Vallée, D. Lo et al., "Percutaneous vertebroplasty for spinal metastases: complications," *Radiology*, vol. 238, no. 1, pp. 354–362, 2006.
- [7] R. J. Groen, D. F. du Toit, F. M. Phillips et al., "Anatomical and pathological considerations in percutaneous vertebroplasty and kyphoplasty: a reappraisal of the vertebral venous system," *Spine*, vol. 29, no. 13, pp. 1465–1471, 2004.
- [8] J. M. Mathis, "Percutaneous vertebroplasty: complication avoidance and technique optimization," *American Journal of Neuroradiology*, vol. 24, no. 8, pp. 1697–1706, 2003.
- [9] K. François, Y. Taeymans, B. Poffyn, and G. van Nooten, "Successful management of a large pulmonary cement embolus after percutaneous vertebroplasty: a case report," *Spine*, vol. 28, no. 20, pp. E424–E425, 2003.
- [10] A. Krueger, C. Bliemel, R. Zettl, and S. Ruchholtz, "Management of pulmonary cement embolism after percutaneous vertebroplasty and kyphoplasty: a systematic review of the literature," *European Spine Journal*, vol. 18, no. 9, pp. 1257–1265, 2009.
- [11] P. Tozzi, Y. Abdelmoumene, A. F. Corno, P. A. Gersbach, H.-M. Hoogewoud, and L. K. von Segesser, "Management of pulmonary embolism during acrylic vertebroplasty," *Annals of Thoracic Surgery*, vol. 74, no. 5, pp. 1706–1708, 2002.
- [12] B. Padovani, O. Kasriel, P. Brunner, and P. Peretti-Viton, "Pulmonary embolism caused by acrylic cement: a rare complication of percutaneous vertebroplasty," *American Journal of Neuroradiology*, vol. 20, no. 3, pp. 375–377, 1999.
- [13] N. Habib, T. Maniatis, S. Ahmed et al., "Cement pulmonary embolism after percutaneous vertebroplasty and kyphoplasty: an overview," *Heart and Lung: Journal of Acute and Critical Care*, vol. 41, no. 5, pp. 509–511, 2012.
- [14] D. Kollmann, K. Hoetzenecker, H. Prosch et al., "Removal of a large cement embolus from the right pulmonary artery 4 years after kyphoplasty: consideration of thrombogenicity," *Journal of Thoracic and Cardiovascular Surgery*, vol. 143, no. 4, pp. e22–e24, 2012.
- [15] S. Bopparaju, J. Varon, and S. Surani, "Pulmonary Embolism with vertebral augmentation procedures," *Case Reports in Pulmonology*, vol. 2013, Article ID 785307, 4 pages, 2013.
- [16] M. Pleser, R. Roth, O. Wörsdörfer, and C. Manke, "Pulmonary embolism caused by PMMA in percutaneous vertebroplasty. Case report and review of the literature," *Unfallchirurg*, vol. 107, no. 9, pp. 807–811, 2004.



Hindawi
Submit your manuscripts at
<http://www.hindawi.com>

