

We are IntechOpen, the world's leading publisher of Open Access books Built by scientists, for scientists

5,300

Open access books available

130,000

International authors and editors

155M

Downloads

Our authors are among the

154

Countries delivered to

TOP 1%

most cited scientists

12.2%

Contributors from top 500 universities



WEB OF SCIENCE™

Selection of our books indexed in the Book Citation Index
in Web of Science™ Core Collection (BKCI)

Interested in publishing with us?
Contact book.department@intechopen.com

Numbers displayed above are based on latest data collected.
For more information visit www.intechopen.com



Radial Artery Access

Carmelo Panetta and Johnny Chahine

Abstract

Radial artery access for angiography has matured over the past two decades and is now the preferred point of access for most patients. Lower bleeding rates in clinical randomized trials have translated into lower mortality prompting change in the guidelines. Advances in technique with use of ultrasound for access to properly size the sheath, proper dosing of anticoagulation and new techniques for sheath removal have dramatically lowered radial artery occlusion rates. Radial artery spasm has improved with vasodilators and proper sedation. Advances in support boards and sheath extension have opened up left radial access. Advances in lower profile sheaths and sheathless systems allow larger catheters in smaller arteries. Advances in longer balloons and sheaths have opened up radial access for peripheral interventions. Areas of clinical research include use of ulnar artery compared to radial, left versus right radial access, use of radial artery for a surgical conduit after angiography, radiation exposure and advantage of radial approach in the elderly.

Keywords: radial artery, ulnar artery, radial artery occlusion, sheathless guide, left radial support

1. Introduction

Radial artery access for angiography was first described in 1948 via cut down and direct insertion into either right or left radial artery [1], and in 1989 direct coronary angiography with percutaneous access via left radial artery [2]. Since then, radial artery access has advanced catheterization for patients by reducing vascular site bleeding which translated into both lower mortality and lower costs [3, 4]. Lesser known advantages include opening up both femoral arteries for larger sheaths for both hemodynamic support, complex coronary, peripheral or structural cases, as well as patient satisfaction. Acceptance has been slow by operators given the artery is smaller, orthopedic concerns of the operator with left radial and navigating catheters thru tortuous vascular anatomy, resulting in longer cases and higher radiation exposure [5, 6]. Advances in both techniques and medical devices have overcome many of the concerns opening up the wrist arteries for a far greater number than the past, translating into benefits for patients, hospitals and physicians.

2. Outline for the chapter

1. Bleeding reduction and impact on mortality
2. Ultrasound access

3. RAO: prevention/therapy
4. Radial Access Support
5. Thin walled sheaths and Sheathless guides
6. Peripheral interventions via radial approach
7. Areas of research: ulnar vs. radial; use of radial for graft; radiation exposure; elderly

3. Bleeding reduction and impact on mortality

Radial access found a niche initially by patient preference and potential benefit given the complications with femoral or brachial access [1]. Radial artery access for coronary angiography and percutaneous intervention is deemed safer than femoral access, positively impacting mortality, and bleeding risk.

A multicenter randomized controlled trial involving 8404 participants with acute coronary syndrome found that using radial access decreases major bleeding [RR 0.67 (0.49–0.92), $p = 0.01$] and all-cause mortality [RR 0.72 (0.53–0.99), $p = 0.045$] compared to femoral access [7]. The RIFLE-STEACS trial involved only patients with ST-elevation myocardial infarction (STEMI) ($n = 1001$), and found lower bleeding rates (7.8% vs. 12.2%, $p = 0.026$) and cardiac mortality in the radial access group (5.2% vs. 9.2%, $p = 0.02$), and decreased median length of stay [5 [4–7] days vs. 6 [5–8], $p = 0.03$] [8]. The RIVAL trial separately studied the outcomes of STEMI ($n = 1958$) and non-ST elevation acute coronary syndrome ($n = 5063$) patients. Survival benefit and decreased bleeding risk with radial access was seen in the STEMI group [9]. A comparative study of STEMI patients in cardiogenic shock after PCI ($n = 2663$) showed that 1-year mortality was lower using the transradial approach compared to transfemoral (44% vs. 64%, $p = 0.004$), with radial artery access being an independent predictor of 1-year mortality [HR 0.65 (0.42–0.98), $p = 0.041$] [10]. The rate of TIMI 3 flow was identical in both groups. Major bleeding was higher in the femoral group (25% vs. 13%, $p = 0.04$) as well as bleeding related to access site (9 vs. 0.9%, $p = 0.01$) [10]. The STEMI-RADIAL trial also involved STEMI patients ($n = 707$), and found decreased composite endpoint of death, myocardial infarction, stroke, major bleeding, and vascular complications (4.6% vs. 11%, $p = 0.003$) but similar mortality rates at 30 days (2.3% vs. 3.1%, $p = 0.64$) and 6 months (2.3% vs. 3.6%, $p = 0.31$) [11]. The SAFARI-STEMI trial enrolled 2292 out of 4800 patients, halted prematurely because of futility finding 30-day mortality was similar between the radial and femoral access groups (RR 1.15 (0.58–2.30), $p = 0.69$). There was no difference in bleeding risk [RR 0.71 (0.38–1.33), $p = 0.28$] [12]. These findings can be explained by the fact that the proceduralists were experienced cardiologists at high-volume centers, a closure device was used in 68% of patients in the femoral group, less 2b3a inhibitor was used and bivalirudin was favored in 92% of those patients, which is known to cause less bleeding than heparin. [12].

Yet the totality of data from 12 randomized clinical trials over the past decade found particularly in those with acute coronary syndrome, a lower bleeding rate translated into lower mortality [3]. This prompted a radial first approach by the American Heart Association for those with acute coronary syndrome [3].

4. Ultrasound access

Ultrasound (US) for radial access from several smaller studies implied a benefit in time to access [13, 14]. The RAUST trial included 698 patients and showed that an ultrasound-guided approach decreased the number of attempts (mean 1.65 ± 1.2 vs. 3.05 ± 3.4 , $p < 0.0001$) and the time to getting access (88 ± 78 seconds vs. 108 ± 112 seconds, $p = 0.006$) [15]. In another randomized controlled trial performed in Australia that enrolled 1388 patients, ultrasound use decreased time to getting access (93 vs. 11 seconds, $p = 0.009$), the number of attempts (1.47 vs. 1.9, $p < 0.0001$) with increased chances of success from the first try (73% vs. 59.7%, $p < 0.0001$) [16]. Besides the faster and higher success rate, pre-puncture ultrasound can prevent vascular complications by properly sizing the radial artery to sheath diameter [17].

5. RAO: prevention/therapy

Radial artery occlusion (RAO) is common and is seen in up to 10% of patients early after the procedure, although the more recent trials (after 2018) showed an RAO rate of less than 3.7% [18].

Multiple preventive techniques have been described including importance of anticoagulation, proper sizing of the radial artery to sheath/guide, patent hemostasis, prophylactic ulnar compression and shorten duration of compression [18]. A meta-analysis that included 31,345 patients and 66 studies concluded that high dose heparin (5000 IU) administration decreased the risk of RAO by 64%, and reducing compression times decreased this risk by 72% [19]. A recent study of high dose (100 IU/kg body weight) versus (50 IU/kg/body weight) lowered RAO [20]. That is why it has been recommended to administer at 5000 U or 50 or higher IU/kg body weight unfractionated heparin for all procedures with radial artery access [18, 21]. Importance of having sheath to radial artery diameter < 1.0 is considered best for reducing RAO [18, 21], pushing industry to provide sheaths with thinner walls or sheathless guide systems. The 6.5 F sheathless Eaucath appeared to have lower RAO compared to thin walled 6F sheath, 0.0% vs. 2.0%, $p = 0.031$ with sample size of 600 randomized patients [22]. Although thinner, the RAP and BEAT (Radial Artery Patency and Bleeding, Efficacy, Adverse eventT) trial found thin walled 6French (F) sheath failed noninferiority to 5F sheath, (3.7% vs. 1.7%, $p_{\text{non-inferiority}} = 0.150$) [23]. Even a difference of 0.24 mm (5F standard with 2.22 mm vs. thin-walled 6F with 2.44 mm) may have lower RAO, implying smaller is better. Reduction of RAO rates have been reported after subcutaneous injection of nitroglycerin at the radial access site before the procedure (5% vs. 14%, $P = 0.04$) and the use of intraarterial nitroglycerin after the procedure (8% vs. 12%, $p = 0.006$) [24]. Maintaining radial artery patency during hemostasis is proven to reduce RAO rates, or patent hemostasis. [18, 21]. This can be achieved by periodically monitoring oximetry-plethysmography after the procedure to ensure radial flow [25] Pneumatic radial compression based on the patient's mean arterial pressure and concomitant ulnar compression to increase radial flow have also been shown to be beneficial [26].

6. Radial access support

Support for access in the wrist has advanced over the past decade, with a focus on left arm support, radiation protection and having a board to hold equipment.

There has been a surge in the last several years to use the left wrist to circumvent challenges with access to the left internal mammary artery post coronary artery bypass surgery (CABG), those older than 75 years, short stature less than 5 foot five inches (1.65meters), and long term hypertension [5, 27]. Wrist access requires support for: access in the artery, management of equipment, radiation exposure along with comfort of the patient and the operator. Right arm support has advanced with arm extension boards to help with access, for example Radial Runway (TZ Medical), Rad Rest (Merit) or STAR system (Adept Medical) to help with access of the artery, especially useful if not using ultrasound (**Figure 1**). Right boards include the Cardiotrap (Radial Solutions) (**Figure 2a**), EGGNEST from EGG medical (**Figure 2b**), STARSYSTEM by Adept Medical, Rad Board from Merit provides both arm support and radiation protection. The left arm support for both access and arm support across the abdomen is the Left Arm Support System by LP Medical (**Figure 2c**) and Cardiotrap from Radial Solutions. Other options for arm support alone include STARSYSTEM by Adept Medical, Cobra Board by TZ medical (**Figure 2d**), left radial support sling by Academic Health Science Network and Tesslagra sterile sleeve by Tesslagra Design Solutions. Once access is made for the left wrist and arm is placed across the abdomen, use of sheath extension such as the StandTall by



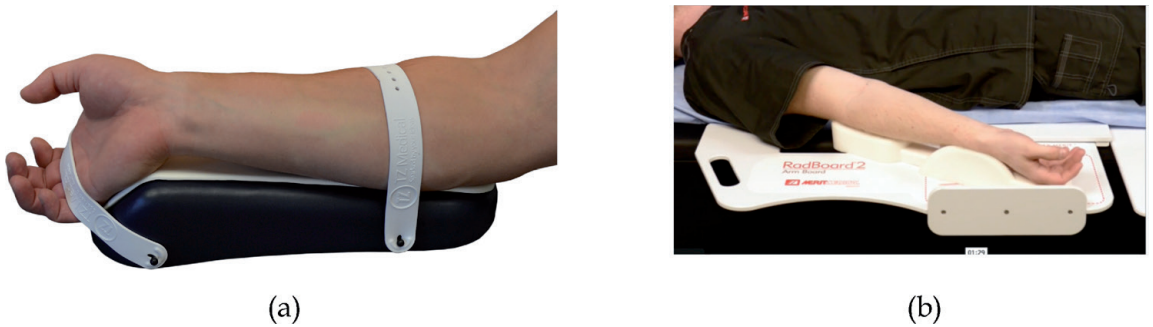

Figure 1.
Devices to hold the wrist out to assist in accessing the radial artery. a. Radial Runway©, TZ medical. b. Rad Board© and Rad Rest©, Merit Medical.

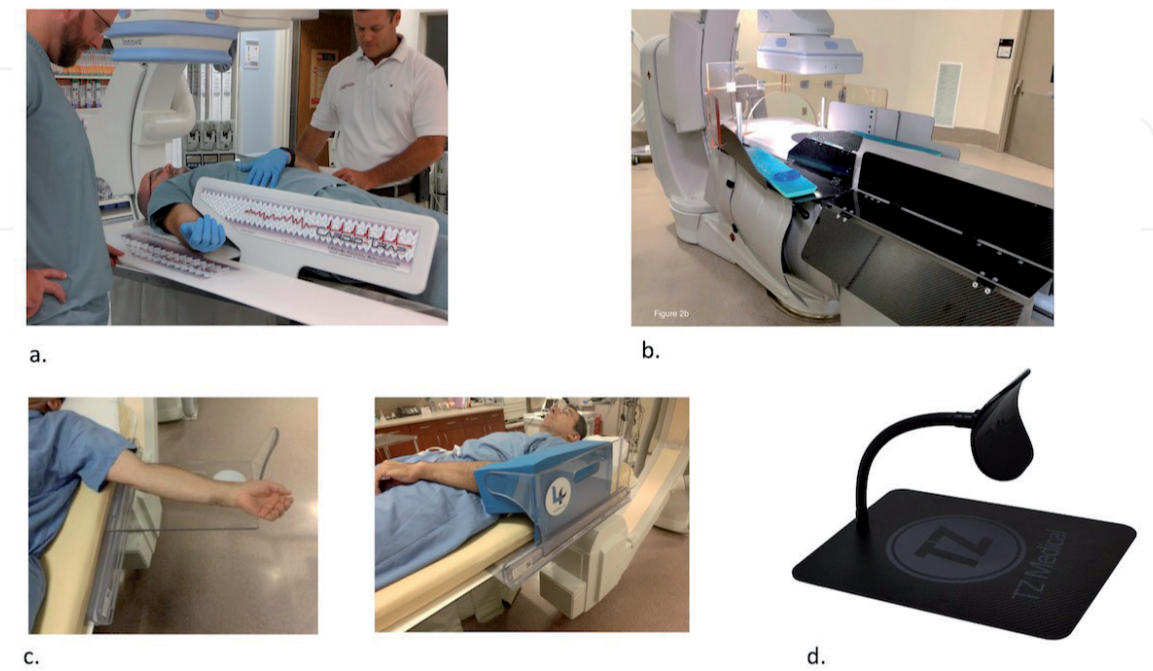

Figure 2.
Arm support systems. Right arm: a. Cardiotrap® (Transradial solutions, SC) b. EGG Nest® (EGG Medical, MN) c. Left arm support system (LASS) (LP Medical, MN) d. Cobra Board® (TZ Medical, OR).

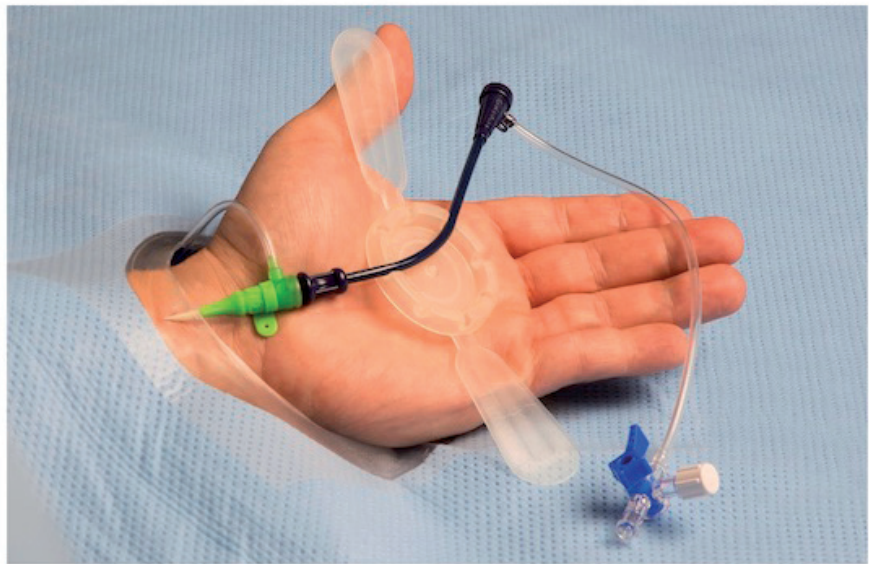

Figure 3.
Sheath Extension Standtall® (Radux Devices, MN).

Radux (**Figure 3**), distal radial approach or having a long sheath partly extended out (although risk for kinking of the sheath) will allow the physician to have an upright position on the right side of the patient while manipulating the catheter or guide.

7. Thin walled sheaths and Sheathless guides

Small diameter of the radial or ulnar artery has been overcome with thinner sheaths. For example the Slender (Terumo) (**Figure 4**) 6F outer diameter is 2.46 mm versus 2.62 mm for standard sheath outer diameter and the Slender 7F drops the outer diameter from 2.95 down to 2.79 mm. The downside is kinking of the thinner walled sheaths especially if partly inserted into the artery.



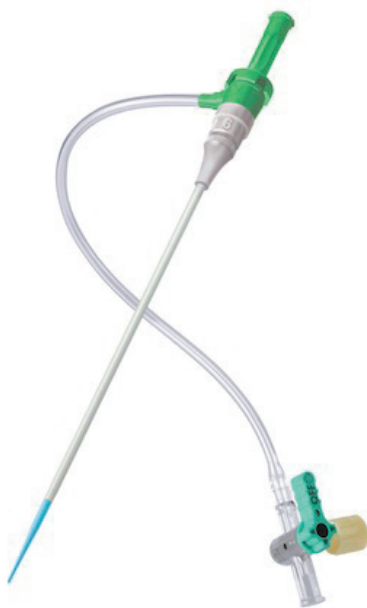

Figure 4.
Thin walled sheath, GLIDESHEATH SLENDER® Introducer Sheath – ©2020 Terumo Medical Corporation. All rights reserved.

Sheathless guides (Eaucath system from Asahi Intecc Co Ltd. or Railway system from Cordis) have opened up radial access for smaller arteries. The OD of the 6.5Fr SheathLess Eaucath is 2.16 mm, similar to the OD of the 4Fr sheath at 2.00 mm. The OD of the 7.5Fr SheathLess Eaucath is 2.49 mm, similar to the OD of the 5Fr sheath at 2.29 mm. The passing of the sheathless guide requires special attention to withdrawing the dilator before entry into the aorta from the subclavian. One other option is the use of an inflated balloon in the tip of the guide prior to passing into the artery referred to balloon-assisted sheathless transradial intervention (BASTI) [28]. The challenge is the use of 0.014 wire for support versus 0.021 or 0.035 and, as with sheathless guides one other issue is over manipulation of the guide without a sheath could induce spasm.

8. Peripheral interventions via radial approach

Peripheral interventions have adopted radial access to lower bleeding or due to hostile femoral artery anatomy [29]. Peripheral interventions include aorta, visceral, iliac/femoral and, rarely, popliteal [29, 30]. The learning curve for radial approach for peripheral interventions [29] may account for an increase in radiation [31]. Distance from the wrist to the site of percutaneous intervention is a limitation. Longer sheaths such as destination sheath by Terumo (**Figure 5a**) have allowed improved positioning for equipment. As with the sheathless guide, careful attention should be placed on pulling back the dilator before entering the aorta. Longer catheters have been developed by Terumo under the radial to peripheral program, (R2P) with shafts upto 200 cm including both balloons and self expanding peripheral stents (**Figure 5b**). Other companies have 170 cm catheter lengths including: Ultraverse RX (Bard); the Advance 14LP low Profile balloon (Cook); and the Armada 14 (Abbott), Mini Ghost (B.Braun), Steriling SL Monorail (Boston Scientific), Sleep OTW (Cordis) and Amphirion Deep OTW (Medtronic) all with catheters upto 150 cm in length. The longer shafts have furthered the use of radial access, along with left arm support and sheath extension but limited length of catheters with covered stents or drug coated balloons for infrainguinal disease [32].

Figure 5.
Long sheath R2PTM DESTINATION SLENDERTM Guiding Sheath b. 200 cm Long shaft R2PTM METACROSS® RX PTA Balloon Dilatation Catheter - ©2020 Terumo Medical Corporation. All rights reserved.

9. Areas of research

With an increase in clinical studies showing the advantages of radial access also came insight into complications including radial loops, high take off of radial artery,

spasm, dissection [5]. The ulnar artery became another option, initially avoided due to location, as the ulnar artery is often deeper beneath the skin and concern for ulnar nerve damage or hand ischemia but reports for both coronary and peripheral angiography and interventions raise doubts regarding those concerns [33–35]. A meta analysis of five trials found similar complications between radial vs. ulnar approach [36], crossover was higher with ulnar versus radial approach but this was driven by one trial [37]. This trial was to enroll 2286 patients but was stopped early with 902 enrolled after finding cross over to another site was 26% more likely with ulnar approach compared to radial, with the caveat that ultrasound was not used for access. Further studies are warranted in comparing radial versus ulnar using ultrasound.

Radial artery is being reinvestigated as a favored coronary artery bypass graft (CABG) over veins with recent meta analysis of 1036 patients having lower mortality with arterial grafts over venous grafts [38]. This has prompted the ROMA prospective randomized trial comparing vein to arterial grafts for CABG. One study from 2003 found radial grafts that were previously cannulated had a lower patency rate [39]. Several other studies have found changes in the radial artery including arterial tears, radial intimal hyperplasia and loss of reactivity after sheath insertion [40–42]. This has prompted some surgeons to request interventional cardiologists not to use nondominant radial artery for angiography. Further studies investigating radial or ulnar access prior to CABG are recommended.

Radiation exposure is a constant worry in the catheterization laboratory [43]. Advances in technology have lowered radiation exposure including improved shielding. Clinical data have shown radial, particularly right radial, to have more radiation exposure compared to femoral approach [6]. Comparison of left radial to femoral approach in one randomized trial [44] found higher radiation compared in radial approach, although this was done prior to newer technology to assist in left radial such as sheath extension (eg. Stand Tall, Radux Devices) and left arm support systems. Multiple randomized trials found less radiation with left versus right radial [45–49] although one trial found more radiation with left radial [50]. Avoiding steep angles, particularly LAO -Caudal, lower magnification, lower frame rate with fluoroscopy, and distance is recommended [51, 52]. Further research comparing access sites is warranted to better understand with current technology the risks of radiation exposure.

Elderly have higher risk for CV procedures [53, 54] and benefits of radial approach for reduction in bleeding complications is a valid concern. Age appears to be a predictor of failure or cross over to another site [5, 19]. Yet studies in the elderly including a retrospective analysis have not shown increased time to treat ST elevation myocardial infarction [55]. A review of patients enrolled in randomized Rival trial found less complications but higher cross over rates in the elderly [56]. Further studies are warranted in those 75 years and older to compare radial (left versus right) and femoral access points in examining cross over rates, radiation, bleeding and success.

Radial access has dramatically changed over the past twenty years with advances in both technology and technique to bring this approach to the forefront in both the acute setting as well as for complex procedures.

Conflict of interest

Carmelo Panetta is co-owner of LP Medical LLC. Johnny Chahine has no conflict of interest.

IntechOpen

IntechOpen

Author details

Carmelo Panetta* and Johnny Chahine
University of Minnesota, Minneapolis, USA

*Address all correspondence to: panet002@umn.edu

IntechOpen

© 2020 The Author(s). Licensee IntechOpen. This chapter is distributed under the terms of the Creative Commons Attribution License (<http://creativecommons.org/licenses/by/3.0>), which permits unrestricted use, distribution, and reproduction in any medium, provided the original work is properly cited. 

References

- [1] Radner S. 1948. "Thoracal aortaography by catheterization from the radial artery; preliminary report of a new technique." *Acta radiol* 29 (2): 178-80.
- [2] Campeau L 1989. "Percutaneous Radial Artery Approach for Coroanry Angiography." *Catheter Cardiovasc Interv* 16: 3-7.
- [3] Mason PJ, Shah B, Tamis-Holland JE et al. 2018. "An Update on Radial Artery Access and Best Practices for Transradial Coronary Angiography and Intervention in Acute Coronary elevation." *Circ Cardiovasc interv* 2018 Sept; 11(9):e000035.
- [4] Mitchell MD, Hong JA, Lee BY et al. 2012. "Systematic Review and Cost-Benefit Analysis of Radial Artery Access for Coronary Angiography and Intervention." *Circ Cardiovasc Qual Outcomes* 5: 454-62.
- [5] Dehghani P et al. 2009. "Mechanism and predictors of failed trasnradi al approach for percutaneous coronary interventions." *J Am Coll Cardiol Intv* 2: 1057-64.
- [6] Sciahbasi A, Frigoli E, Sarandrea A et al. 2017. "Radiation Exposure and Vascular Accss in Acute Coronary Syndromes: The RAD-Matrix Trial." *J Am Coll Cardiol.* 69 (20): 2530-37.
- [7] Valgimigli M, Gagnor A, Calabro P et al. 2015. "Radial versus femoral access in patients with acute coronary syndromes undergoing invasive management: A randomized multicentre trial." *Lancet* 385 (9986): 2465-76.
- [8] Romagnoli E, Biondi-Zoccai G, Sciahbasi A et al. 2012. "Radial versus femoral randomized investigation in ST-segment elevation acute coronary syndrome. The RIFLE-STEACS (radial versus femoral randomzied intrvesitatein ST_elevation Acute coronary syndrome) study." *J Am Coll Cardiol* 60 (24): 2481-89.
- [9] Mehta ST, Joll SS, Claimes J, et al. 2012. "RIVAL Investitagors. Effects ofradial versus femoral artery access in patients iwth acute coronary syndrome with or without ST-Segment elevation." *J Am Coll Cardiol* 60: 2490-99
- [10] Bernat I, Abdelaal E, Plourde G, Bataille Y, Cech J, Pesek J, et al. Early and late outcomes after primary percutaneous coronary intervention by radial or femoral approach in patients presenting in acute ST-elevation myocardial infarction and cardiogenic shock. *Am Heart J* [Internet]. 2013 Mar [cited 2020 Sep 22];165(3):338-43. Available from: <https://pubmed.ncbi.nlm.nih.gov/23453102/>
- [11] Bernat I, Horak D, Stasek J. et al. 2014. "ST-segment elevation myocardial infarction treated by radial or femoral approach in a multicenter randomized clinical trial: The STEMI-RADIAL trial." *J Am Coll Cardio* 63 (10): 964-72
- [12] Le May, M, Wells, G, So D et al. 2020. "Safety and Efficacy of Femoral Access vs Radial Access in ST-Segment Elevation Myocardial Infarction: The SAFARI-STEMI Randomized Clinical ." *JAMA Cardiol* 5 (2): 126-34.
- [13] Shiloh AL, Savel RH, Paulin LM, Eisen LA. 2011. "Ultrasound-guided catheterization of the radial artery: a systematic review and meta-analysis of randomized controlled trials." *CHEST* 139 (3): 524-29
- [14] Kumar CS, Chugh S, Chugh Y et al. 2013. ". Feasibility and utility of pre-procedure ultrasound imaging of the arm to facilitate transradial coronary diagnostic and interventional procedures (PRIMAFACIE-TRI)." *Catheter Cardiiovasc Interv* 82 (1): 64-73.

- [15] Seto AH, Roberts JS, Abu-Fadel MS et al. 2015. "Real-time ultrasound guidance facilitates transradial access: RAUST (Radial Artery Access with Ultrasound Trial)." *JACC Cardiovasc Interv* 8 (2): 283-91.
- [16] Nguyen P, Makris A, Hennessy A et al. 2019. "Standard versus ultrasound-guided radial and femoral access in coronary angiography and intervention (SURF): a randomised controlled trial." *EuroIntervention* 15 (6): e522-30.
- [17] Abazid RM, Sm=ettie OA, Mohamed MZ et al. 2017. "Radial artery ultrasound predicts the success of transradial coronary angiography." *Cardiol J* 24 (1): 9-14.
- [18] Bernat I, Aminian A, Pancholy S et al. 2019. "Best Practices for the Prevention of Radial Artery Occlusion After Transradial Diagnostic Angiography and Intervention: An International Consensus Paper." *JACC: Cardio Interv* 12: 235-46.
- [19] Rashid M, Kwok CS, Pancholy S, Chugh S, Kedev SA, Bernat I, et al. Radial artery occlusion after transradial interventions: A systematic review and meta-analysis. *J Am Heart Assoc* [Internet]. 2016 Jan 1 [cited 2020 Sep 27];5(1). Available from: <https://www.ahajournals.org/doi/10.1161/JAHA.115.002686>
- [20] Hahalis GN, Leopoulou M, Tsigkas G et al. 2018. "Multicenter Randomized Evaluation of High Versus Standard Heparin Dose on Incident Radial Arterial Occlusion After Transradial Coronary Angiography: The SPIRIT OF ARTEMIS Study." *JACC Cardiovasc Interv* 26 (11): 2241-50.
- [21] Shroff AR, Gulatis R, Drachmann DE et al. 2020. "SCAI expert consensus statement update on best practices for transradial angiography and intervention." *Catheter Cardiovasc Interv* 95 (2): 245-52.
- [22] Horie K, Tada N, Isawa T et al. 2018. "A randomised comparison of incidence of radial artery occlusion and symptomatic radial artery spasm associated with elective transradial coronary intervention using 6.5 Fr SheathLess Eaucath Guiding Catheter vs. 6.0 Fr Glidesheath Slender." *EuroInterv* 17: 2018-25
- [23] Amianian A, Saito S, Takahashi A et al. 2017. "Comparison of a new slender 6F sheath with a standard 5F sheath for transradial coronary angiography and intervention: RAP and BEAT (Radial Artery Patency and Bleeding, Efficacy, Adverse eventT), a randomized multicentre trial." *Eurointervention* 13 (5): e549-56.
- [24] Chen Y, Ke Z, Xiao J et al. Subcutaneous Injection of Nitroglycerin at the Radial Artery Puncture Site Reduces the Risk of Early Radial Artery Occlusion After Transradial Coronary Catheterization 2018. *Circ Cardiovasc Interv* 11 (7): e006571.
- [25] Pancholy S, Coppola J, Patel T et al. 2008. "Prevention of radial artery occlusion - Patent Hemostasis Evaluation Trial (PROPHET study): A randomized comparison of traditional versus patency documented hemostasis after transradial catheterization." *Catheter Cardiovasc Interv* 72 (3): 335-40.
- [26] Pancholy S, Bernat I, Bertrand OF. 2016. "Prevention of Radial Artery Occlusion After Transradial Catheterization: The PROPHET-II Randomized Trial." *JACC: Cardiovasc Interv* 9 (19): 1992-99.
- [27] Abdelaal E, Brousseau-Provencher C, Montiminy S, et al. 2013. "Risk Score, Causes and Clinical Impact of Failure of Transrdial Approach for Percutaneous Coroanry Interventions." *JACC: Cardiovasc Interv* 6 (11): 1129-37.
- [28] Kwan TW, Ratcliffe JA, Huang Y et al. 2012. "Balloon-assisted sheathless

transradial intervention (BASTI) using 5Fr guiding catheters." *J Invasive Cardiol* 24 (5): 231-33.

[29] Coscas R, de Blic, R, Capdevila C et al. 2015. "Percutaneous radial access for peripheral transluminal angioplasty." *J Vasc Surg* 61 (2): 463-68.

[30] Kumar AJ, Johnes LE, Kollmeyer KR et al. 2017. "Radial artery access for peripheral endovascular procedures." *J Vasc Surg* 66 (3): 820-25.

[31] Hung ML, Lee EW, McWilliams JP et al. 2019. "A reality check in transradial access: a single-centre comparison of transradial and transfemoral access for abdominal and peripheral intervention." *European Radiology* 29: 68-74.

[32] Posham R, Young LB, Lookstein RA et al. 2018. "Radial Access for Lower Extremity Peripheral Arterial Interventions: Do we Have the Tools?" *Semin Intervent Radiol* 35 (5): 427-34.

[33] Terashima M, Meguro Taiichiro, Takeda H et al. 2001. "Percutaneous ulnar artery approach for coronary angiography: A preliminary report in nine patients." *Cathet Cardiovasc Interv* 53 (3): 410-14.

[34] Dashkoff N, Dashkoff PT, Zizzi JA et al. 2002. "Ulnar artery cannulation for coronary angiography and percutaneous coronary intervention: Case reports and anatomic considerations." *Catheter Cardiovasc Interv* 55 (1): 93-96.

[35] Layton KF, Kallmes DF and Kaufmann TJ. 2006. "Use of the Ulnar Artery as an Alternative Access Site for Cerebral Angiography." *ANJR* 27 (10): 2073-74.

[36] Daal K, Rijal J, Lee J et al. 2016. "Transulnar versus transradial access for coronary angiography or percutaneous coronary intervention: A meta-analysis of randomized controlled trials." *Catheter Cardiovasc Interv* 87 (5): 857-65.

[37] Hahalis G, Tsigkas G, Xanthopoulou I et al. 2013. "Transulnar Compared with Transradial Artery Approach as a Default Strategy for Coronary Procedure." *Circulation: Cardiovasc Interv* 6 (3): 252-61.

[38] Gaudino M, Benedetto U, Fremez S et al. 2020. "Association of Radial Artery Graft vs Saphenous Vein Graft with Long-Term Cardiovascular Outcomes among Patients Undergoing Coronary Artery Bypass Grafting: A systematic Review and Meta-Analysis." *JAMA* 324 (2): 179-87.

[39] Kamiya H, Ushijima T, Kanamori T et al. 2003. "Use of the radial artery graft after transradial catheterization: is it suitable as a bypass conduit?" *Ann Thorac Surg* 76 (5): 1505-09.

[40] Burstein JM, Gidrewicz D, Hutchison SJ et al. 2007. "Impact of radial artery cannulation for coronary angiography and angioplasty on radial artery function." *Am J Cardiol* 99 (4): 457-59.

[41] Dawson EA, Rathore S, Cable NT et al. 2010. "Impact of Introducer Sheath Coating on endothelial Function in Humans After Transradial Coronary Procedures." *Circ Cardiovasc Interv* 3: 148-56.

[42] Di Vito L, Burzotta F, Trani C et al. 2014. "Radial artery complications occurring after transradial coronary procedures using long hydrophilic-coated introducer sheath: a frequency domain-optical coherence tomography study." *Int J Cardiovasc Imaging* 30: 21-29.

[43] Klein LW, Goldstein JA, Haines D et al. 2020. "SCAI Multi-Society Position Statement on Occupational Health Hazards of the Catheterization Laboratory: Shifting the Paradigm for Healthcare Workers' Protection." *JACC* 75 (14): 1718-24.

[44] Tesfaldet MT, Mohammed A, Aristotelis P et al. 2013. "A Randomized

Comparison of the Transradial and Transfemoral Approaches for Coronary Artery Bypass Graft Angiography and Intervention: The RADIAL-CABG Trial (RADIAL Versus Femoral Access for Coronary Artery Bypass Graft Angiography and Intervention)." *JACC* 6 (11): 1138-44.

[45] Sciahbasi A, Romagnoli E, Burzotta R et al. 2011. "Transradial approach (left vs right) and procedural times during percutaneous coronary procedures: TALENT study." *Am Heart J* 161 (1): 172-79.

[46] Shah B, Burdowski J, Guo Y et al. 2016. "Effect of Left Versus Right Radial Artery Approach for Coronary Angiography on Radiation Parameters in Patients With Predictors of Transradial Access Failure." *Am J Cardiol* 118 (4): 447-81.

[47] Dominici M, Diletti R, Milici C et al. 2013. "Operator exposure to x-ray in left and right radial access during percutaneous coronary procedures: OPERA randomised study." *Heart* 99: 480-84.

[48] Norgas T, Gorgulu S and Dagdelen S. 2012. "A randomized study comparing the effectiveness of right and left radial approach for coronary angiography." *Catheter Cardiovasc Interv* 80 (2): 260-64.

[49] Kado H, Patel AM, Suryadevera S et al "Operator Radiation Exposure and Physical Discomfort During a Right Versus Left Radial Approach for Coronary Interventions A Randomized Evaluation" *JACC: Cardiovasc Interv* 2014: 810-14

[50] Pancholy S, Joshi P, Shah S et al. 2015. "Effect of Vascular Access Site Choice on Radiation Exposure During Coronary Angiography." *JACC: Cardiovasc Interv* 8 (9): 1189-96.

[51] Fiorilli PN, Kobayashi T, Giri J, Hirshfield JW. 2019. "Strategies

for radiation exposure-sparing in fluoroscopically guided invasive cardiovascular procedures." *Catheter Cardiovasc Interv* 95 (1): 118-127.

[52] Panetta CJ, Galbraith EM, Yanavitski M et al. 2020. "Reduced radiation exposure in the cardiac catheterization laboratory with a novel vertical radiation shield." *Catheter Cardiovasc Interv* 95 (1): 7-12.

[53] Mehta SK, Frutkin AD, Lindsey JB et al. 2009. "Bleeding in patients undergoing percutaneous coronary intervention: the development of a clinical risk algorithm from the National Cardiovascular Data Registry." *Circ Cardiovasc Interv* 2 (3): 222-29.

[54] Piper WD, Malenka DJ, Ryan TJ et al. 2003. "Predicting vascular complications in percutaneous coronary interventions." *Am Heart J* 145 (6): 1022-29.

[55] Secco GG, Marinucci L, Uguccioni L et al. 2013. "Transradial versus transfemoral approach for primary percutaneous coronary interventions in elderly patients." *Am Heart J* 166 (5): 254-46.

[56] Cantor WJ, Mehta SR, MMath FY et al. 2015. "Radial versus femoral access for elderly patients with acute coronary syndrome undergoing coronary angiography and intervention: insights from the RIVAL trial." *Am Heart J* 170 (5): 880-86.