CARDIOVASCULAR FLASHLIGHT

doi:10.1093/eurheartj/ehaa402 Online publish-ahead-of-print 6 May 2020

Large saddle pulmonary embolism in a woman infected by COVID-19 pneumonia

Ramezan Jafari^{1,2}, Luca Cegolon^{3,4}, Atefeh Jafari⁵, Mandana Kashaki⁶, Babak Otoukesh^{7,8}, Bahareh Heshmat Ghahderijani⁹, Morteza Izadi², Seyed Hassan Saadat^{10,11}, Behzad Einollahi¹¹, and Mohammad Javanbakht¹¹*

¹Department of Radiology, Baqiyatallah University of Medical Sciences, Tehran, Iran; ²Health Research Center, Baqiyatallah University of Medical Sciences, Tehran, Iran; ³Local Health Unit N. 2 'Marca Trevigiana' Public Health Department, Treviso, Italy; ⁴Institute for Maternal & Child Health, IRCCS 'Burlo Garofolo', Trieste, Italy; ⁵Department of Clinical Pharmacy, School of Pharmacy, Guilan University of Medical Sciences, Rasht, Iran; ⁶Shahid Akbarabadi Clinical Research Development Unit (ShACRDU), Iran University of Medical Sciences (IUMS), Tehran, Iran; ⁷Bone and Joint Reconstruction Research Center, Iran University of Medical Sciences, Tehran, Iran; ⁸Department of Orthopedic and Traumatology, Universitätsklinikum Bonn, Bonn, Germany; ⁹MD, Radiologist; ¹⁰Behavioral Science Research Center, Lifestyle Institute, Baqiyatallah University of Medical Sciences, Tehran, Iran; and ¹¹Nephrology and Urology Research Center, Baqiyatallah University of Medical Sciences, Tehran, Iran

* Corresponding author: Email: mhmjvbt81@yahoo.com

A 50-year-old woman was admitted to the Accident & Emergency department of Baqiyatallah hospital in Tehran (Iran), with symptoms of fever, dyspnoea, dry cough, and fatigue for the past 4 days.

At physical examination, she had enhanced body temperature (38.1 °C), a heart rate of 100 b.p.m., a respiratory rate of 22 breaths/min, and O_2 saturation of 92%. Labor atory tests revealed an increased white blood cell count (WBC = $13.5 \times 10^{3}/\mu$ L), increased platelets (PLT = $475 \times 10^3/\mu$ L), polynuclear (80%); partial thromboplastin time $(PTT = 5 s), PT_{Lab}/INR_{Lab} (=1.31 s);$ prothrombin test (PT = 18.2 s); and D-dimer (10 ng/mL). Further elevated values were found for C-reactive protein (CRP = 30.3 mg/L), erythrocyte sedimentation rate (ESR = 57 mm/h); serum glutamicpyruvic transaminase (SGPT = 108 μ L); lactate dehydrogenase (LDH = 983µL); and amylase serum (278 μL). Reverse transcription–PCR for COVID-19 was positive and the patient was given oxygen and treated with hydroxychloroquine, dimenhydrinate, and naproxen.

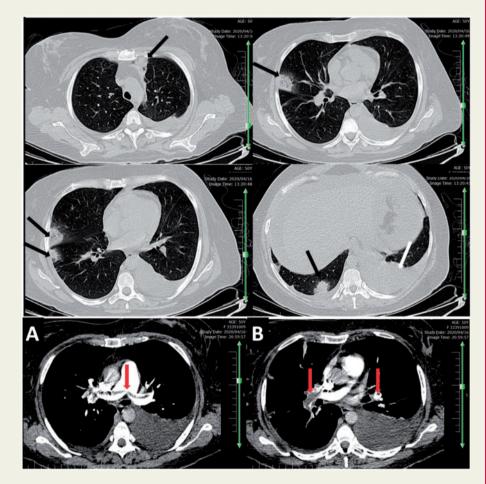

On day 2 after admission, a chest CT scan without contrast evidenced bilateral diffuse multiple patchy and subpleural consolidations with left pleural effusion—radiological findings consistent with COVID-19 pneumonia (*Panel A*). On day 3 following admission, the patient suddenly developed severe dyspnoea, with O_2 saturation decreasing to 74%. A chest computed tomography angiography (CTA) was performed, which revealed a large saddle pulmonary embolism in the main pulmonary artery (MPA), right pulmonary artery (RPA), and left pulmonary artery (LPA) (*Panel B*). From day 3 of hospitalization, the patient received anticoagulation therapy with heparin and antithrombotic treatment.

The patient remained in hospital for a further 7 days before being discharged in stable condition, with O₂ saturation increased to 98%, body temperature of 37.2 °C, negative PCR, and normal laboratory tests.

Published on behalf of the European Society of Cardiology. All rights reserved. © The Author(s) 2020. For permissions, please email: journals.permissions@oup.com.