

CASE REPORT

Open Access

Acute osteomyelitis of the humerus mimicking malignancy: *Streptococcus pneumoniae* as exceptional pathogen in an immunocompetent adult

Peter M Prodinge^{1*}, Hakan Pilge², Ingo J Banke¹, Dominik Bürklein³, Reiner Gradinge¹, Thomas Miethke⁴ and Boris M Holzapfel^{3*}

Abstract

Background: Chronic osteomyelitis due to direct bone trauma or vascular insufficiency is a frequent problem in orthopaedic surgery. In contrast, acute haematogenous osteomyelitis represents a rare entity that almost exclusively affects prepubescent children or immunodeficient adults.

Case Presentation: In this article, we report the case of acute pneumococcal osteomyelitis of the humerus in an immunocompetent and otherwise healthy 44-year-old male patient presenting with minor inflammation signs and misleading clinical features.

Conclusions: The diagnosis had to be confirmed by open biopsy which allowed the initiation of a targeted therapy. A case of pneumococcal osteomyelitis of a long bone, lacking predisposing factors or trauma, is unique in adults and has not been reported previously.

Keywords: Acute osteomyelitis, Haematogenous, *S. pneumoniae*, Long bones, Immunodeficiency, Osteomyelitis of the humerus

Background

S. pneumoniae, or pneumococcus, is a Gram-positive, alpha-haemolytic and bile soluble diplococcus. This bacteria is facultative anaerobe and a member of the genus *Streptococcus*. *S. pneumoniae*, it's the most common cause of bacterial meningitis in adults and children, and is one of the top two isolates found in otitis media [1]. Bacteremia rarely leads to pneumococcal osteomyelitis or septic arthritis in premature infants and neonates [2] or in immunodeficient adults [3]. *S. pneumoniae* has never been associated to acute osteomyelitis in immunocompetent patients so far.

In the following we present the case of acute osteomyelitis caused by pneumococci in a healthy adult patient. Due to the nonspecific nature of the clinical and radiological features presented, diagnosis had to be secured by open biopsy. This enabled us to initiate targeted antibiotic treatment. In this article we furthermore review the recent literature and discuss actual therapeutic strategies for acute, haematogenous osteomyelitis.

Case presentation

A 44-year-old otherwise healthy male was referred to the orthopaedic unit with a four week history of minor pain in the right upper arm. The onset of pain was accompanied by an episode of flu-like symptoms that subsided immediately. Later, an indolent swelling was noted on the lateral side of the upper arm. Increasing numbness in the lateral forearm and hand finally encouraged the patient to consult his practitioner.

* Correspondence: prodinge@ortho.med.tu-muenchen.de;
holzapfel@orthopaedic-oncology.net

¹Clinic for Orthopaedics and Sports Orthopaedics, Klinikum Rechts der Isar, Technical University Munich, Ismaninger Straße 22, D-81675, Munich, Germany

³Department of Orthopaedic Surgery, Koenig-Ludwig Haus, Julius-Maximilians-University of Wuerzburg, Brettreichstr. 11, D-97074, Wuerzburg, Germany

Full list of author information is available at the end of the article

The physical examination indicated a palpable, indolent soft tissue tumour located at the dorso-lateral, distal side of the right humerus. The localisation of the numb area reported by the patient corresponded to area of the radial nerve's sensible innervation. A blood sample was taken and revealed mild anaemia (Hb 13,0 mg/dl [norm: 14–18 mg/dl]), moderate leucocytosis (11,46 G/l [norm: 4,0–9,0 G/l]) and slightly elevated CRP (1,8 mg/dl [norm: <0,5 mg/dl]) and CK (232 U/l [norm: <174 U/l]). Subsequently, X-rays of the right humerus showed cortical disaggregation and extraosseal soft tissue swelling (Figure 1) and were highly indicative for malignancy. MRI of the right upper arm revealed an inhomogenous tumour affecting the dia- and metaphysis of the right humerus (normal marrow displaced, T1 and T2 hyperintense noduli). The corticalis was infiltrated and permeated, leading to a small extraosseal tumour mass (15 × 6 mm) on the dorsolateral side of the bone. This tumour mass led to a compression of the radial nerve (Figure 2).

Therefore, an open biopsy of the proximal diaphysis of the right humerus was performed. After drilling into the bone, spontaneous extrusion of purulence was evident. Microbiological samples were taken and the marrow space rinsed and drained (Figure 3). Calculated antibiotic treatment with Cefuroxim (4,5 g/d i.v.) was initiated and switched to Ceftriaxone (2 g/d i.v.) after *Streptococcus pneumoniae* was identified. Screening for infections causing immunodeficiency (HIV, Hep. B, Hep. C, EBV, CMV, Mycobacteria) was negative. Congenital asplenia was ruled out by a routine ultrasound check-up. A pharyngeal swab did not show local colonisation with *S. pneumoniae* and pathologies of the lungs including clinical unapparent pneumonia were excluded by chest X-ray.

The patient was discharged on the 10th postoperative day showing no signs of infection. Antimicrobial treatment was changed to Cefuroxim 1000 mg/d p.o. and continued for four weeks. Following check-ups after 30 days, 3 months and 9 months did not result in any pathological finding. Clinically, the scar tissue showed no signs of persistent infection, the patient did not report any pain in the shoulder or arm and the function of the limb was normal. The white blood cell count was normal at discharge and stayed normal during the whole follow up. CRP at discharge was slightly elevated (1,1 mg/dl [norm: <0,5 mg/dl]), at 30 days it decreased to 0,3 mg/dl and stayed below 0,5 mg/dl thereafter. We performed X-rays of the humerus after 30 days and a control MRI-scan after 3 months. Both revealed no signs of osteonecrosis complicating the infection.

Acute osteomyelitis in adults is rare and generally linked to immunodeficiency, diabetes, vasculopathy, precedent trauma or surgery [4]. A haematogenous spread of bacteria leading to osteomyelitis is mostly seen in prepubescent children or elderly patients and is characterised by



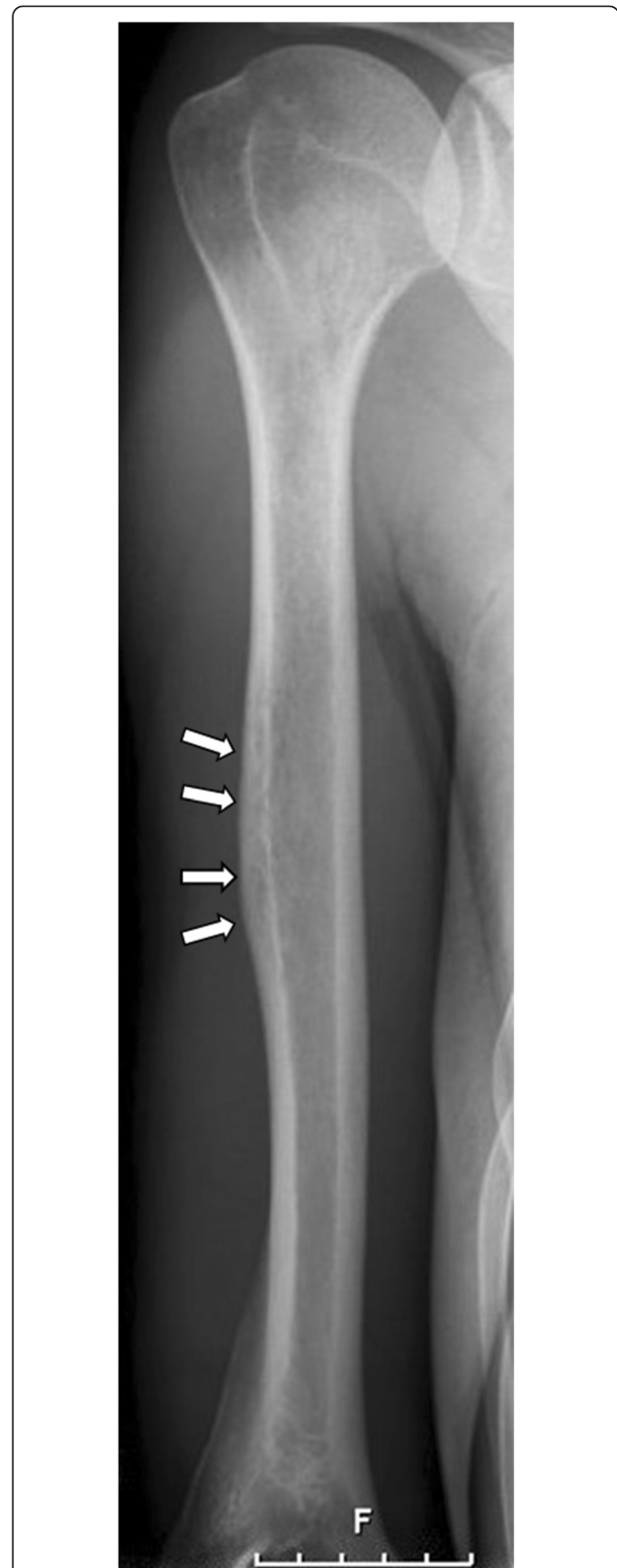

Figure 1 Radiograph of the right humerus: cortical disaggregation suggesting a permeative process which can be seen at the lateral, diaphyseal corticalis (arrows).



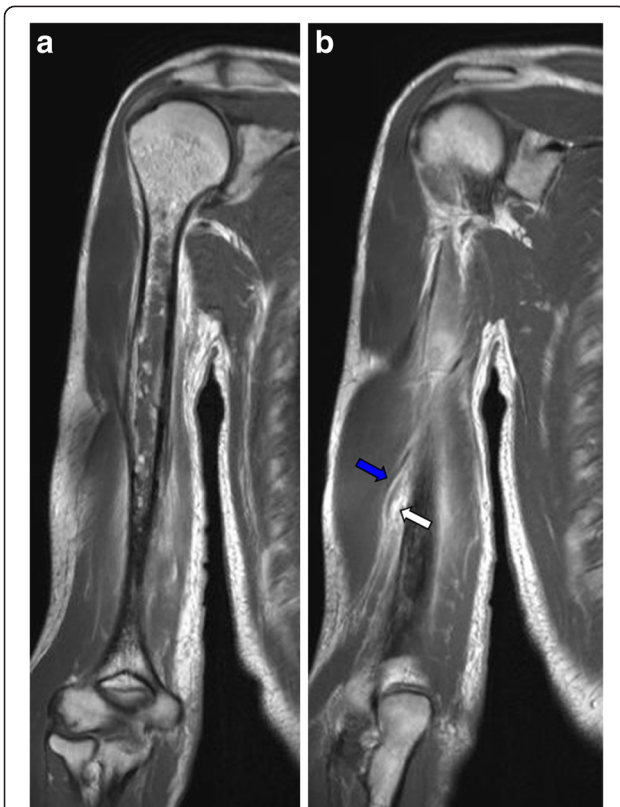

Figure 2 MRT of the right humerus: T1 with Gadolinium (*tse2d1rs3), coronar views. **a:** Cortical infiltration of the middle third of the diaphysis. The marrow is replaced by extensive edema, only few hyperintense nodules are left. **b:** Extraosseal soft tissue reaction (white arrow) affecting the radial nerve (blue arrow). The differential diagnoses are: acute osteomyelitis, Ewing sarcoma or osteosarcoma.



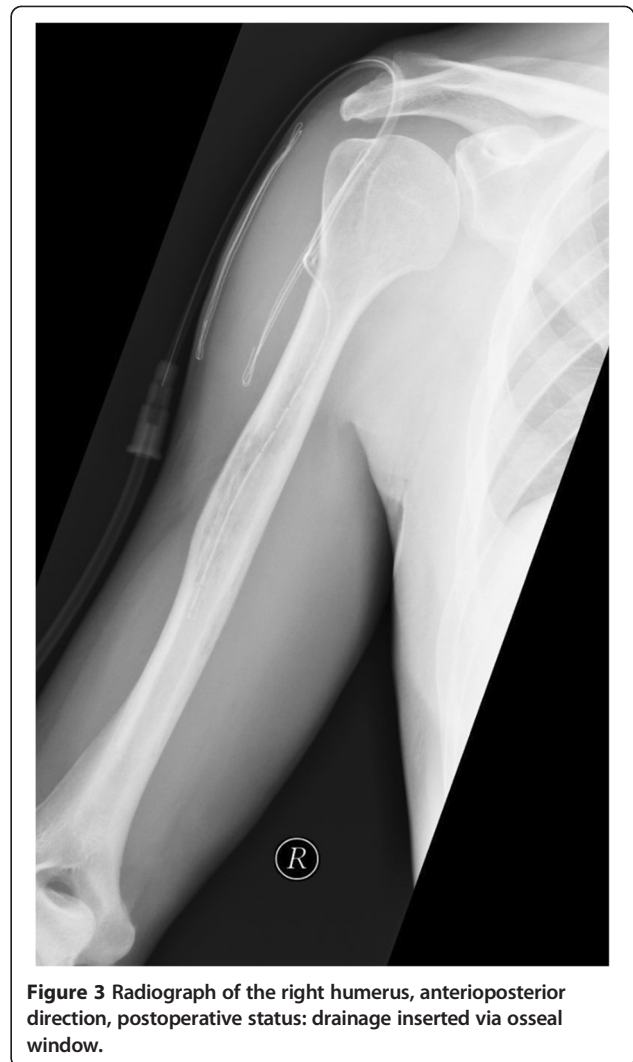

Figure 3 Radiograph of the right humerus, anterioposterior direction, postoperative status: drainage inserted via osseal window.

nidation of bacteria within bones without direct trauma or open wound [4]. Haematogenous osteomyelitis is well known as being the most common musculoskeletal complication in patients with HIV or AIDS [5]. However, in the literature there is not one single case of acute, haematogenous pneumococcal osteomyelitis affecting long bones in an otherwise healthy adult patient who lacks trauma history or immunodeficiency.

Bacteria causing haematogenous osteomyelitis reflect their frequency in the blood as a function of age [6,7]. Thus, organisms most commonly encountered in infants and neonates include *Staphylococcus aureus*, group B streptococci, coagulase-negative staphylococci and different other streptococci [7-10]. With age, *S. aureus* dominates. In elderly people, commonly subject to gram-negative bacteremia, osteomyelitis - especially vertebral osteomyelitis - can also be caused by this group of microorganisms [11]. Pneumococci as uncommon infectious agent of the bone are rarely known to cause vertebral osteomyelitis [4,12-14]. Pneumococcal bone manifestations are generally linked to clinically

apparent upper and lower respiratory tract infections caused by *S. pneumoniae*, sickle cell anemia [4] or direct bone trauma [12,13]. Asplenia is also associated with an increased risk of severe pneumococcal infections, thus predisposing for affecting the bone via haematogenous spread [15]. All mentioned co-factors were missing in this particular case.

The clinical features of haematogenous, acute osteomyelitis in long bones are typical: chills, fever, and malaise reflect the bacteremic spread of microorganisms as shown by positive blood cultures. Strong pain and local swelling are hallmarks of the local infectious process. The clinical examination should include a search for bone tenderness on palpitation [4]. By contrast, in our case the clinical symptoms were a painless swelling and nerve dysfunction, being strongly suggestive for a continuously growing process commonly found in primary bone tumours or metastases.

Distinguishing between subclinical haematogenous osteomyelitis and primary or metastatic bone tumours by imaging can be challenging [16,17]. The earliest radiographic changes in osteomyelitis are swelling of soft tissue, periosteal thickening or focal osteopenia, which is frequently observed in malignant bone tumours as well [17,18]. The typical appearance of acute osteomyelitis in MRI is a localized area of abnormal marrow with decreased signal intensity in T1-weighted images and increased signal intensity in T2-weighted images [16], as shown in our case. MRI is highly sensitive in the detection of pathologic changes in bone marrow and can give precise information about the localization and extent of an infection, but it has not yet provided pathognomonic findings for osteomyelitis [17]. Thus, the presence of a primary or metastatic bone tumour had to be excluded by open biopsy.

Recommendations concerning antibiotic treatment of hematogenous osteomyelitis differ regionally according to the local type and resistance-pattern of the causing bacteria. In Germany, the Paul-Ehrlich society would favour a combination of 2nd generation cephalosporin with clindamycin as first-line calculated therapy in adults, assuming that the infection is most likely be caused by *S. aureus* or β -haemolysing streptococci [19]. In pediatric osteomyelitis, up to 5% of all cases were identified to be caused by *S. pneumoniae* [20]. *S. aureus* as the top-isolate and also pneumococci do respond to a first line antibiotic treatment with a 1st generation cephalosporin, clindamycin or high-dose penicillin G according to most authors [20-22]. Notably, *S. pneumoniae* has been shown to have a lower minimal inhibitory concentration (MIC) to penicillin than other streptococci (e.g. *S. pyogenes*), though the clinical impact is questionable and depends on the breakpoint used. Altogether, resistant strains are not frequent and account for only 0.24% [23]. Unlike in adult osteomyelitis, no extensive surgical therapy is required in children. However, it is also important to gain representative tissue samples from the bone to be able to initiate targeted therapy after culture [18]. The duration of the antibiotic treatment should be 1–3 months. Recent studies challenged this approach and suggest that 20 days of treatment including an initial i.v. period of 2–4 days should be sufficient to control the infection [22].

Invasive pneumococcal infections in adults are rare and generally affect immunodeficient patients. Resistance-patterns to antibiotics vary regionally and depend on the breakpoint of the MIC-definition used. In most countries high-dose parenteral penicillin G or cefuroxim are recommended as first-line therapy. Ceftriaxone has been shown to have one of the lowest MICs making this substance effective, especially in the treatment of severe pneumococcal infections [24,25]. Specific treatment recommendations for pneumococcal osteomyelitis in adults are completely

missing. On the basis that ceftriaxone is a very effective substance against other severe pneumococcal infections in pediatric and adult patients [2,25] we adopted this substance once the bacteria was identified and were able to control the symptoms within a short period. Retrospectively, one can assume that high-dose penicillin G would have had the same efficacy. In addition, the continuation of cefuroxime, probably combined with clindamycin would have been another reasonable alternative.

According to recent treatment guidelines, the initial i.v. therapy of hematogenous osteomyelitis should last for 1–4 weeks and should be continued by p.o. therapy for 2–6 weeks [19]. Since our patient received i.v. therapy for only 10 days, the total duration of therapy was rather short. However, since all inflammatory parameters were within the normal range and clinical inspection did also not reveal symptoms of infection 30 days after discharge, we stopped therapy at this time point. As given above, therapy for uncomplicated cases of osteomyelitis in children is even shorter [26,27]. 2nd and 3rd generation cephalosporins were identified as major risk factors for developing pseudomembranotic colitis, especially in combination with clindamycin [28,29]. We therefore decided to use the 2nd generation cephalosporin alone for ambulatory treatment.

Conclusions

Haematogenous spreading of bacteria can cause acute osteomyelitis in prepubescent children and immunodeficient adults. Frequently, the vertebral bodies are affected. Manifestations in long bones seem to be exceptional in immunocompetent patients but should be considered. *S. pneumoniae* is an unexpected bacterial agent in mature patients showing absence of respiratory tract infections or pharyngeal colonisation. Non-specific clinical and imaging findings necessitate open biopsy. Microbiological and pathologic evaluation of the material obtained should be performed to isolate the causative pathogen and achieve appropriate treatment.

To summarize, not one of the mentioned etiological aspects for developing acute, haematogenous osteomyelitis matches the case described and the clinical symptoms were misleading. Nevertheless, close workup of clinical and radiological findings led to the suspicion of acute osteomyelitis, which was confirmed and completed by the microbiological results. Therefore, this case approves the surgical principle: “Biopsy what you culture and culture what you biopsy!”

Consent

Written informed consent was obtained from the patient for publication of this Case report and any accompanying images. A copy of the written consent is available for review by the Editor-in-Chief of this journal.

Competing interests

The authors declare that they have no competing interests.

Authors' contributions

PMP and BMH drafted and wrote the manuscript and provided surgical guidance of the patient. HP, IJB and DB were involved in the clinical guidance of the patient and contributed to figures and discussion. TM performed the microbiological examinations and participated in the conception of the manuscript. RG provided surgical guidance and coordinated the work. All authors read and approved the final manuscript.

Acknowledgements

This publication was funded by the German Research Foundation (DFG) and the University of Wuerzburg in the funding programme Open Access Publishing.

Author details

¹Clinic for Orthopaedics and Sports Orthopaedics, Klinikum Rechts der Isar, Technical University Munich, Ismaninger Straße 22, D-81675, Munich, Germany. ²Department of Orthopaedics, University Clinic Duesseldorf, Moorenstr. 5, D-40225, Duesseldorf, Germany. ³Department of Orthopaedic Surgery, Koenig-Ludwig Haus, Julius-Maximilians-University of Wuerzburg, Brettreichstr. 11, D-97074, Wuerzburg, Germany. ⁴Institut für medizinische Mikrobiologie, Immunologie und Hygiene, Klinikum Rechts der Isar, Technische Universität München, Ismaninger Straße 22, D-81675, Munich Germany.

Received: 13 July 2012 Accepted: 27 May 2013

Published: 5 June 2013

References

- Casey JR, Pichichero ME: **Changes in frequency and pathogens causing acute otitis media in 1995–2003.** *Pediatr Infect Dis J* 2004, **23**(9):824–828.
- Hoffman JA, Mason EO, Schutze GE, Tan TQ, Barson WJ, Givner LB, Wald ER, Bradley JS, Yogev R, Kaplan SL: **Streptococcus pneumoniae infections in the neonate.** *Pediatrics* 2003, **112**(5):1095–1102.
- Oliver R, Cunha BA: **Streptococcus pneumoniae septic arthritis and osteomyelitis in an HIV-seropositive patient.** *Heart Lung* 1999, **28**(1):74–76.
- Lew DP, Waldvogel FA: **Osteomyelitis.** *Lancet* 2004, **364**(9431):369–379.
- Biviji AA, Paiement GD, Steinbach LS: **Musculoskeletal manifestations of human immunodeficiency virus infection.** *J Am Acad Orthop Surg* 2002, **10**(5):312–320.
- Bonhoeffer J, Haerberle B, Schaad UB, Heininger U: **Diagnosis of acute haematogenous osteomyelitis and septic arthritis: 20 years experience at the University Children's Hospital Basel.** *Swiss Med Wkly* 2001, **131**(39–40):575–581.
- Wong M, Isaacs D, Howman-Giles R, Uren R: **Clinical and diagnostic features of osteomyelitis occurring in the first three months of life.** *Pediatr Infect Dis J* 1995, **14**(12):1047–1053.
- Eggink BH, Rowen JL: **Primary osteomyelitis and suppurative arthritis caused by coagulase-negative staphylococci in a preterm neonate.** *Pediatr Infect Dis J* 2003, **22**(6):572–573.
- Narang A, Mukhopadhyay K, Kumar P, Bhakoo ON: **Bone and joint infection in neonates.** *Indian J Pediatr* 1998, **65**(3):461–464.
- Parsch K, Sawvidis E: **[Coxitis in the newborn infant and infant. Diagnosis and therapy].** *Orthopade* 1997, **26**(10):838–847.
- Nolla JM, Ariza J, Gomez-Vaquero C, Fiter J, Bermejo J, Valverde J, Escofet DR, Gudiol F: **Spontaneous pyogenic vertebral osteomyelitis in nondrug users.** *Semin Arthritis Rheum* 2002, **31**(4):271–278.
- Kutas LM, Duggan JM, Kauffman CA: **Pneumococcal vertebral osteomyelitis.** *Clin Infect Dis* 1995, **20**(2):286–290.
- Poyanli A, Poyanli O, Akan K, Sencer S: **Pneumococcal vertebral osteomyelitis: a unique case with atypical clinical course.** *Spine (Phila Pa 1976)* 2001, **26**(21):2397–2399.
- Schleiter G, Gantz NM: **Vertebral osteomyelitis secondary to Streptococcus pneumoniae: a pathophysiological understanding.** *Diagn Microbiol Infect Dis* 1986, **5**(1):77–80.
- Schutze GE, Mason EO Jr, Barson WJ, Kim KS, Wald ER, Givner LB, Tan TQ, Bradley JS, Yogev R, Kaplan SL: **Invasive pneumococcal infections in children with asplenia.** *Pediatr Infect Dis J* 2002, **21**(4):278–282.
- Lazzarini L, Mader JT, Calhoun JH: **Osteomyelitis in long bones.** *J Bone Joint Surg Am* 2004, **86-A**(10):2305–2318.

- Shimose S, Sugita T, Kubo T, Matsuo T, Nobuto H, Ochi M: **Differential diagnosis between osteomyelitis and bone tumors.** *Acta Radiol* 2008, **49**(8):928–933.
- Holzappel BM, Ludemann M, Holzappel DE, Rechl H, Rudert M: **[Open biopsy of bone and soft tissue tumors: guidelines for precise surgical procedures].** *Oper Orthop Traumatol* 2012, **24**(4–5):403–415. quiz 416–407.
- Bodemann KF GB: **[Empfehlungen zur kalkulierten parenteralen Initialtherapie bakterieller Erkrankungen bei Erwachsenen - Update 2010. Paul-Ehrlich-Gesellschaft für Chemotherapie].** *Chemother J* 2010, **19**:179–255.
- Peltola H, Paakkonen M, Kallio P, Kallio MJ: **Clindamycin vs. first-generation cephalosporins for acute osteoarticular infections of childhood—a prospective quasi-randomized controlled trial.** *Clin Microbiol Infect* 2012, **18**(6):582–589.
- Jaber FM, Shahcheraghi GH, Ahadzadeh M: **Short-term intravenous antibiotic treatment of acute hematogenous bone and joint infection in children: a prospective randomized trial.** *J Pediatr Orthop* 2002, **22**(3):317–320.
- Paakkonen M, Peltola H: **Antibiotic treatment for acute haematogenous osteomyelitis of childhood: moving towards shorter courses and oral administration.** *Int J Antimicrob Agents* 2011, **38**(4):273–280.
- Mera RM, Miller LA, Amrine-Madsen H, Sahn DF: **Impact of new Clinical Laboratory Standards Institute Streptococcus pneumoniae penicillin susceptibility testing breakpoints on reported resistance changes over time.** *Microb Drug Resist* 2011, **17**(1):47–52.
- Oncu S, Erdem H, Pahsa A: **Therapeutic options for pneumococcal pneumonia in Turkey.** *Clin Ther* 2005, **27**(6):674–683.
- Yu VL, Baddour LM: **Infection by drug-resistant Streptococcus pneumoniae is not linked to increased mortality.** *Clin Infect Dis* 2004, **39**(7):1086–1087. author reply 1087–1088.
- Dodwell ER: **Osteomyelitis and septic arthritis in children: current concepts.** *Curr Opin Pediatr* 2013, **25**(1):58–63.
- Jagodzinski NA, Kanwar R, Graham K, Bache CE: **Prospective evaluation of a shortened regimen of treatment for acute osteomyelitis and septic arthritis in children.** *J Pediatr Orthop* 2009, **29**(5):518–525.
- Al-Eidan FA, McElroy JC, Scott MG, Kearney MP: **Clostridium difficile-associated diarrhoea in hospitalised patients.** *J Clin Pharm Ther* 2000, **25**(2):101–109.
- Kee VR: **Clostridium difficile infection in older adults: a review and update on its management.** *Am J Geriatr Pharmacother* 2012, **10**(1):14–24.

doi:10.1186/1471-2334-13-266

Cite this article as: Prodinge et al.: Acute osteomyelitis of the humerus mimicking malignancy: *Streptococcus pneumoniae* as exceptional pathogen in an immunocompetent adult. *BMC Infectious Diseases* 2013 **13**:266.

Submit your next manuscript to BioMed Central and take full advantage of:

- Convenient online submission
- Thorough peer review
- No space constraints or color figure charges
- Immediate publication on acceptance
- Inclusion in PubMed, CAS, Scopus and Google Scholar
- Research which is freely available for redistribution

Submit your manuscript at
www.biomedcentral.com/submit

