

Published in final edited form as:

*Oral Dis.* 2009 April ; 15(3): 196–205. doi:10.1111/j.1601-0825.2008.01509.x.

## Enamel Defects and Salivary Methylmalonate in Methylmalonic Acidemia

CW Bassim<sup>1</sup>, JT Wright<sup>3</sup>, JP Guadagnini<sup>1</sup>, R Muralidharan<sup>1</sup>, J Sloan<sup>2</sup>, DL Domingo<sup>1</sup>, CP Venditti<sup>2</sup>, and TC Hart<sup>1</sup>

<sup>1</sup>National Institute of Dental and Craniofacial Research, National Institutes of Health, Bethesda, MD

<sup>2</sup>National Human Genome Research Institute, National Institutes of Health, Bethesda, MD

<sup>3</sup>Department of Pediatric Dentistry, School of Dentistry, The University of North Carolina at Chapel Hill, Chapel Hill, NC

### Abstract

**Introduction and Objective**—To characterize enamel defects in patients with methylmalonic acidemia (MMA) and cobalamin metabolic disorders and to examine salivary methylmalonate levels in MMA.

**Subjects and Methods**—Teeth from patients (n=32) were evaluated for enamel defects and compared with age- and gender-matched controls (n=55). Complementation class (*mut*, *cblA*, *cblB*, *cblC*) and serum methylmalonate levels were examined. Primary teeth from two patients were examined by light and scanning electron microscopy and salivary methylmalonate levels from two patients were analyzed.

**Results**—Enamel defects were significantly more prevalent per tooth in the affected group than the control group, across complementation types ( $p < 0.0001$ ). The *mut* MMA subgroup had a significantly higher prevalence per individual of severe enamel defects than controls ( $p = 0.021$ ), and those with enamel defects exhibited higher serum methylmalonate levels than those without ( $p = 0.017$ ). Salivary methylmalonate levels were extremely elevated and were significantly higher than controls ( $p = 0.002$ ). Primary teeth were free of enamel defects except for two *cblC* patients who exhibited severe enamel hypoplasia. One primary tooth from a *cblC* patient manifested markedly altered crystal microstructure.

**Conclusion**—Enamel anomalies represent a phenotypic manifestation of MMA and cobalamin metabolic disorders. These findings suggest an association between enamel developmental pathology and disordered metabolism.

### Keywords

Enamel; methylmalonic acidemia; enamel hypoplasia; enamel microstructure; salivary biomarker

### Introduction

The hereditary methylmalonic acidemias comprise a group of autosomal recessive enzymopathies characterized by massive accumulation of methylmalonate and propionate-

derived metabolites in the bodily fluids (Fenton et al., 2001). The collective incidence of isolated methylmalonic acidemia in the population is unknown but likely lies between 1 in 50,000 to 100,000 births (Chase et al., 2001). Deficient activity of the methylmalonyl-coenzyme A mutase (MUT) enzyme accounts for approximately half of all cases (Horster et al., 2007) and over one hundred disease causing mutations have been identified at the MUT locus (Acquaviva et al., 2005; Worgan et al., 2006). Impaired intracellular metabolism of cobalamin (cbl) define another group of hereditary defects designated by the cellular complementation status (*cblA–F*) (Fenton and Rosenblatt, 2001). These disorders can feature isolated methylmalonic acidemia (*cblA*, *cblB*, *cblD variant 2*) caused by a functional impairment of the methylmalonyl-CoA mutase reaction, combined methylmalonic acidemia/aciduria-hyperhomocysteinemia/homocystinuria (*cblC*, *cblD*, *cblF*) or isolated hyperhomocystinemia (*cblD variant 1*, *cblE*, *cblG*) (Adams and Venditti, 2008; Venditti, 2005). Figure 1 depicts the general steps of cobalamin metabolism and the location of the main enzyme defects in this pathway (Chandler and Venditti, 2005).

The elevated metabolites universally present in individuals with isolated or combined methylmalonic acidemia derive from endogenous catabolism of certain essential amino acids (isoleucine, methionine, threonine, valine), odd chain fatty acids, and cholesterol, as well as gut bacterial derived propionate (Leonard, 1997). These compounds are metabolized to methylmalonyl-CoA, and then into succinyl-CoA, a Krebs cycle intermediate, via the methylmalonyl-CoA mutase reaction. When this reaction is impaired, methylmalonic acid as well as propionyl-CoA derived metabolites, such as 2-methylcitrate and 3-hydroxypropionate, begin to accumulate in the body with detrimental effects (Ando et al., 1972a; Ando et al., 1972b; Cheema-Dhadli et al., 1975).

Collectively, patients affected with these conditions display clinical and biochemical heterogeneity. Those with MUT deficiency can exhibit failure-to-thrive, strokes, kidney disease, pancreatitis, and early mortality (Baumgater and Viardot, 1995; deBaulny et al., 2005; Horster et al., 2007; Matsui et al., 1983; Nicolaides et al., 1998; vanderMeer et al., 1994). Extreme elevations of blood and urinary methylmalonic acid are typical and can rise to the millimolar range (compared with normal nanomolar range) in the setting of crisis or renal insufficiency (Walter et al., 1989). The mainstay of treatment includes protein restriction to reduce the metabolite load as well as cofactor and carnitine supplementation (deBaulny et al., 2005). Despite conventional medical management, mortality has remained substantial and some severely affected patients have been treated using liver and/or combined liver-kidney transplantation (Leonard et al., 2004). Disordered intracellular metabolism of cobalamin produces another group of disorders named after the corresponding cellular complementation class – cobalamin C (*cblC*), D and F. These conditions are also heterogenous (Fenton and Rosenblatt, 2001; Rosenblatt et al., 1997), clinically and biochemically, and present a spectrum of clinical phenotypes, ranging from intrauterine growth retardation (Andersson et al., 1999) to adult onset neurodegeneration (Powers et al., 2001). The dental phenotypes in all these disorders have remained uninvestigated, even though bone demineralization, osteopenia, or osteoporosis, is often observed (Baumgater and Viardot, 1995). The abnormalities of hard tissue mineralization led us to begin observing the dental manifestations of these diseases.

Enamel is the most mineralized tissue in the body, with approximately 97% by weight mineral content, and is made up of small calcium phosphate crystallites oriented in a specific pattern to form enamel prisms (Robinson et al., 2003). Enamel formation is a complex and highly regulated process involving the secretion and processing of a protein extracellular matrix and the regulation of ion flow and crystal growth (Fincham et al., 1999; Simmer and Fincham, 1995). Initial calcification of a primary human anterior tooth begins at 14–17 weeks *in utero* and enamel formation is completed at 1–9 months after birth. Permanent

human anterior teeth begin calcification at 3–12 months and complete enamel formation at 4–7 years of age (Ash and Nelson, 2003). Once developed, enamel remains fairly inert, biologically non-responsive to internal stimuli, and functions without further remodeling (Hu et al., 2007). The presence of enamel defects, therefore, may be highly dependent on conditions occurring during the critical time of enamel formation and mineralization.

Enamel defects have been associated with pediatric systemic illnesses during the critical period of enamel formation (Bhat and Nelson, 1989; Kusiak et al., 2007; Lucas and Roberts, 2005; Pindborg, 1982; Russell et al., 1996). Enamel anomalies have also been described in patients with specific metabolic disorders, such as phenylketonuria, an amino acid disorder (Lucas et al., 2001; Myers et al., 1968), and in those with mucopolysaccharidoses, a group of lysosomal storage diseases (Barker and Welbury, 2000; Guven et al., 2008; Rølling et al., 1999). However, the consequences of the effects of inborn errors of organic acid metabolism on enamel development have not been examined.

The objective of the current study was to characterize enamel defects in a group of patients with methylmalonic acidemia and cobalamin metabolic disorders. These findings were then investigated for association with complementation status and serum methylmalonate concentrations. Microstructural analysis of two deciduous teeth and salivary methylmalonate level analysis from two *mut* deficient patients was also performed.

## Materials and Methods

Thirty-two individuals with methylmalonic acidemia or cobalamin metabolic disorders, designated the affected group, were evaluated as part of the National Institutes of Health study 04-HG-0127 “Clinical and Basic Investigations of Methylmalonic Acidemia and Related Disorders” after informed consent was obtained. Patient studies were conducted in compliance with the Helsinki Declaration and were approved by the Institutional Review Boards of the National Human Genome Research Institute and the National Institute of Dental and Craniofacial Research. Fifty-five age- and gender-matched individuals enrolled in other NIH protocols, but not diagnosed with an inborn error of metabolism and transport, received dental evaluation and comprised the control group. Exclusion criteria for the control group included hereditary diseases that have enamel or dentin defects associated with its phenotype, such as osteogenesis imperfecta, amelogenesis imperfecta, Turner syndrome, cystic fibrosis, hypoparathyroidism, and rickets.

All patients with methylmalonic acidemia and cobalamin metabolic defects had diagnoses confirmed by cellular biochemical studies and/or mutation analysis (Chandler et al., 2007; Lerner-Ellis et al., 2005; Worgan et al., 2006). Affected individuals were divided into two groups based on whether they possessed permanent (n=22 subjects) or primary (n=10 subjects) maxillary anterior incisors. Table 1 shows the affected groups and the control group characteristics. Serum or salivary methylmalonic acid was determined for the affected group by either electrospray tandem mass spectrometry (Magera et al., 2000) or by gas chromatography-mass spectrometry with stable isotopic internal calibration (Allen et al., 1993). The serum methylmalonate levels were determined near the time of dental evaluation. Ten study subjects had received combined liver-kidney or kidney transplants.

All subjects (affected and control groups) received a comprehensive dental evaluation, including an examination for developmental anomalies of tooth number and dental structural defects. Radiographic evaluation included a panoramic and intraoral radiographs. Intraoral photographs of the anterior teeth were taken on all subjects. Facial aspects of index maxillary anterior index teeth (#7, 8, 9, 10) were reviewed by the same dentist and assigned enamel defect scores using the Modified Developmental Defects of Enamel (DDE) Index

(Clarkson, 1989). In this Index, both a coding score (0–9) indicating type of enamel defect (with a higher number indicating a more severe type of defect) and an extent (0–3) of enamel defect (indicating the area of tooth surface affected) is determined. A score of 0 indicates normal enamel, a score of 1–2 indicates demarcated opacities, a score of 3–6 indicates diffuse opacities or lining, and a score of 7–9 indicates hypoplasia in the form of pitting or missing enamel. A second dentist, blinded to the study subject's diagnosis, reviewed the photographs and also assigned DDE scores to the index teeth. The average of the two scorers was used for analysis.

The prevalence of the types of enamel defect between groups was then compared to determine differences of DDE types for index teeth. The prevalence of an individual having at least one index tooth with severe enamel defects was then compared across groups, with a severe enamel defect defined as a DDE score of  $\geq 3$ . The difference in extents between groups was also compared.

Microstructural analysis was performed on exfoliated deciduous teeth from two affected patients, a 10 year-old Caucasian female with *mut* MMA (tooth L) and a 9 year-old Caucasian female diagnosed with *cbfC* (tooth N). Each tooth was sectioned and analyzed with light microscopy (LM) and with scanning electron microscopy (SEM). Thin sections approximately 100 microns thick were cut with a diamond disc for LM examination. Using SEM, fractured enamel samples were examined after removal of organic material using NaOCl as described previously (Wright et al., 1993).

Further, two of the patients with *mut* methylmalonic acidemia provided unstimulated, whole saliva samples that were collected concurrently with blood samples for determination of methylmalonic acid concentrations. The levels were compared to two healthy control saliva and blood samples collected in an identical fashion.

Statistical analyses were performed using the R statistical analysis package (R Development Core Team, 2006). Normally distributed continuous variables were expressed as means  $\pm$  SD. Student's t tests were used to analyze continuous differences in groups. A Chi-Square test with Fisher's exact test for significance was used to examine frequency differences between groups. A multivariate regression analysis was used to determine the associations between groups while accounting for the influence of confounders. Two-tailed *p* values  $< 0.05$  were considered statistically significant.

## Results

No significant difference was found between the first and second scorers for DDE score or DDE extents for each index tooth, indicating intra-scorer reliability ( $p > 0.75$ ). For affected subjects with permanent maxillary central incisors, no significant differences in age ( $p = 0.664$ ) or gender ( $p = 0.803$ ) were found between the affected ( $n = 22$ ) and control ( $n = 45$ ) groups (Table 1). The prevalence of severe enamel defects in the teeth of affected subjects was significantly higher when compared with controls, for both diffuse opacities ( $p < 0.0001$ ) and for hypoplasia ( $p < 0.0001$ ). The prevalence of the number of subjects who had at least one tooth with a severe enamel defect, of at least a diffuse opacity, was significantly higher in the affected group than controls ( $p = 0.010$ ). The extents of the defects were also significantly greater in the affected group when compared with the control group ( $p < 0.0001$ , Table 2).

An analysis of the enamel defects in teeth between various complementation types for affected patients with permanent index teeth ( $n=22$ ) showed no significant association between the specific metabolic defect and type of enamel defect. All the metabolic subtypes examined demonstrated severe enamel defects (diffuse opacities or hypoplasia) on teeth with

a significantly higher prevalence when compared to controls ( $p < 0.0001$ ). However, the prevalence of the number of subjects who had at least one tooth with a severe enamel defect, of at least a diffuse opacity, was significantly higher only in the *mut* MMA subgroup when compared with the control group ( $p = 0.021$ ).

Figure 2 shows a clinical photo of the teeth of a control subject with normal enamel and several affected subjects with a spectrum of severe enamel defects, demonstrating diffuse opacities and enamel pitting.

For subjects with permanent index teeth ( $n=22$ ), those who demonstrated severe enamel defects (diffuse opacities or enamel hypoplasia,  $n = 12$ ) had significantly higher serum methylmalonic acid levels than those without ( $n=10$ ) ( $1467.33 \pm 1662.78$  vs.  $150.42 \pm 209.28$   $\mu\text{mol/L}$ ,  $p=0.022$ ). Within the *mut* MMA subgroup ( $n=15$ ), where serum methylmalonate levels can be expected to be elevated, the subjects who had severe enamel defects ( $n = 8$ , 5 transplant subjects (62%),  $2050.50 \pm 620.48$   $\mu\text{mol/L}$ ) had significantly higher serum levels of methylmalonic acid than those without ( $n = 7$ , 2 transplant subjects (29%),  $209.57 \pm 86.24$   $\mu\text{mol/L}$ ,  $p = 0.017$ ) (Figure 3). This association of DDE scores with serum levels of methylmalonic acid remains significant, even when adjusted for transplant status ( $p = 0.040$ ). No trend towards congenitally missing or supernumerary teeth was found in the affected group.

For subjects with primary maxillary central incisors, no significant differences in age ( $p = 0.075$ ) or gender ( $p = 0.656$ ) were found between the affected ( $n = 10$ ) and control ( $n = 10$ ) groups (Table 1). The prevalence of severe enamel defects in the teeth of affected subjects were significantly higher when compared with controls ( $p = 0.044$ ), wholly due to two *cb1C* subjects who exhibited very severe enamel defects of generalized missing enamel (Table 2). For this *cb1C* subgroup, the prevalence of the number of subjects who had at least one tooth with a severe enamel defect, here severe enamel hypoplasia, was significantly higher than the control group ( $p = 0.038$ ). Figure 4 shows a control subject with primary teeth covered with normal enamel and the two *cb1C* affected subjects with cone-shaped, severely dysmorphic primary teeth and radiographic evidence of enamel hypoplasia.

Both primary teeth provided by the affected subjects for microstructural analysis were grossly normal morphologically (Figure 5A and B). Microstructurally, the tooth sample from the *mut* patient (molar) was found to have normal enamel thickness and regular crystalline structure. In contrast, the tooth sample from the *cb1C* patient (incisor) was found to have normal enamel thickness but markedly altered microstructure. As seen by light microscopy of thin sections, the incisor sample had altered enamel opacity indicative of increased porosity as compared with the molar sample (Figure 5C and D). Also, when viewed with SEM, the incisor enamel showed flat, plate-like crystallites that were intermixed with the more classically normal appearing hexagonal enamel crystal that were seen throughout in the normal appearing molar sample (Figure 5E and F).

Salivary levels of methylmalonic acid were massively elevated in the two *mut* patients whose saliva was tested ( $21,904 \pm 1438$  nmol/L) when compared to two control salivary concentrations ( $427 \pm 142$  nmol/L,  $p=0.002$ ). This finding parallels the difference in the serum levels of MMA in the patients ( $191,887 \pm 103,538$  nmol/L) and controls ( $121 \pm 18$  nmol/L,  $p=0.120$ ).

## Discussion

This study demonstrated that enamel defects were significantly more prevalent and more extensive in the permanent teeth of the affected group, comprised of isolated and combined forms of methylmalonic acidemia, when compared to the control group ( $p<0.0001$ , Table 2).



The DDE scores found in this study can be compared to the reported normal prevalence of enamel defects of the facial surfaces of anterior teeth using the DDE Index: up to 5% of teeth with diffuse opacities and 1% of teeth with hypoplasia (Clarkson and O'Mullane, 1989). Compared with this reported prevalence, the affected group is found to have a significantly higher prevalence of severe enamel defects than the normal population ( $p < 0.0001$ ). The presentation of the severe forms of enamel defects, seen as diffuse opacities of enamel or as enamel hypoplasia (Figure 2), at a highly significant greater prevalence in the study group compared to the controls suggests that these types of enamel defects are a clinical expression of methylmalonic acidemia. Although only index teeth were analysed for DDE, the finding of severe enamel defects in the maxillary anterior incisor teeth for affected subjects can be generalized for all smooth surfaces of all teeth, in contrast to the isolated enamel defects found on one or two teeth of the control group.

Affected subjects with *mut* MMA and adult index teeth had a significantly higher prevalence of having at least one index tooth with a severe enamel defect ( $p = 0.021$ ). Affected subjects in this sub-group with a severe enamel defect also had higher serum methylmalonic acid levels compared to those without enamel defects ( $p = 0.017$ , Figure 3). Assuming that a current elevated MMA level can be associated with a past history of difficult metabolic control, this difference suggests that dysregulated metabolism during enamel development may lead to developmental defects of enamel which are then permanent. Though kidney transplant may influence serum methylmalonic acid levels, the association between enamel defect score and serum methylmalonic acid remained when adjusted for transplant status ( $p = 0.040$ ).

Markedly elevated levels of methylmalonate can also be indicative of renal involvement (Walter et al., 1989). In pediatric populations, systemic disturbances that occur during enamel development have been associated with enamel anomalies (Bhat and Nelson, 1989; Pindborg, 1982), and renal dysfunction in particular has been linked with enamel hypoplasia (Lucas and Roberts, 2005). Our results suggest that the current enamel defects may retrospectively reflect pediatric disease, possibly renal insufficiency or a local influence of MMA related biochemical malfunction at the site of tooth agenesis, which interfered with normal enamel development. Enamel defects seen in permanent teeth of our study subjects would then represent the permanent sequela of disturbed enamel formation during the first seven years of life. The possible influence of renal disease is supported by our finding of severe defects in the *mut* type subgroup (where renal disease is a significant complication) and the association of severe defects with elevated serum methylmalonate levels.

Our analysis of affected subjects with primary index teeth suggests that primary teeth are generally spared developmental defects of enamel in these disorders. However, the finding of two *cblC* type MMA patients with severely dysmorphic primary teeth and extreme hypoplastic enamel development (Figure 4), suggests that this subgroup may have dental developmental problems in-utero, when these teeth begin calcification. This is supported by the clinical observation of intrauterine growth retardation, and occasionally congenital microcephaly, in this disease (Andersson et al., 1999).

These findings highlight the potential role of dental evaluation in the clinical assessment of patients with methylmalonic acidemia and cobalamin metabolic disorders. In addition to significant esthetic concerns, enamel defects may affect the caries status of the patient. An association between enamel defects and a higher caries risk has been suggested (William et al., 2006). For renal failure patients, however, there may be an association between enamel defects and a lower incidence of caries, either secondary to the dental changes or to the protective influence of altered salivary composition or influence on oral microflora (Lucas et al., 2001; Lucas and Roberts, 2005).

The identification of microstructural abnormalities seen in the primary tooth of an affected patient with *cbfC* deficiency further enhances our findings. Developmental defects of enamel would be expected to manifest equally on both the incisor and molar sample since the enamel of both types of teeth are expected to have the same microstructure of enamel. Although limited to one tooth sample, the analysis shows ultrastructural anomalies that appear to have occurred during enamel development, rather than post-formation attrition or erosion of existing enamel. This suggests an alteration in the control of mineralization during the mineralization and maturation phase of enamel formation (Wright et al., 1993). This type of defect in enamel mineralization is indicative of a decreased mineral content that could occur due to alterations in the formation and processing of the enamel matrix proteins or changes in the control of the microenvironment during formation (Bartlett et al., 2006; Hart et al., 2003; Phakey et al., 1995). Since this finding was in the primary dentition of a *cbfC* subject, it may reinforce our findings of severe enamel defects only in the primary dentition of *cbfC* patients. Also, the *mut* type patient who provided the primary molar for microstructural analysis had only moderate levels of serum MMA (167 μmol/L).

Analysis of salivary methylmalonic acid levels expands our clinical observations. Methylmalonic acid levels were extremely elevated in the saliva from the two affected *mut* subjects studied compared to controls (21,904 vs. 427 nmol/L), reflecting the subject's matched serum levels (191,886 vs. 121 nmol/L). This raises the possibility of the use of saliva as a non-invasive medium (Kaufman and Lamster, 2002; Tabak, 2001) for metabolic monitoring in these disorders. Elevation of salivary methylmalonic acid may lead to alterations in the oral microflora and salivary pH, which, in addition to the developmental microstructural changes described, may further affect caries risk.

## Conclusion

To date, this is the only study that has examined dental manifestations of patients with methylmalonic acidemia and cobalamin disorders. Most US states now screen all newborns using tandem mass spectrometry based methods that detect many inborn errors of metabolism, including the disorders examined here (Therrell et al., 2006). It is certain that more individuals will be diagnosed with a wide array of organic acidemias in the future, and a better understanding of dental development in this group will be necessary for comprehensive and interdisciplinary treatment.

This study presents the novel findings of enamel defects in a population of methylmalonic acidemia and cobalamin disorder patients and the demonstration of massively elevated levels of methylmalonate in the saliva of two *mut* subjects. Additionally, the enamel anomalies documented here by clinical and microstructural analysis expands the phenotypic manifestations of these inborn errors of metabolism and suggests that enamel development may be altered in these disorders.

## Acknowledgments

This study was supported through the Divisions of Intramural Research of the NHGRI and NIDCR/ IRP, NIH, DHHS.

## REFERENCES

- Acquaviva C, Benoist JF, Pereira S, Callebaut I, Koskas T, Porquet D, et al. Molecular basis of methylmalonyl-CoA mutase apoenzyme defect in 40 European patients affected by *mut(o)* and *mut-* forms of methylmalonic acidemia: identification of 29 novel mutations in the MUT gene. *Hum Mutat.* 2005; 2:167–176. [PubMed: 15643616]

- Adams, D.; Venditti, CP. Disorders of Intracellular Cobalamin Metabolism GeneReviews at GeneTests: Medical Genetics Information Resource. 2008. database online at [www.genetests.org](http://www.genetests.org)
- Allen RH, Stabler SP, Savage DG, Lindenbaum J. Elevation of 2-methylcitric acid I and II levels in serum, urine, and cerebrospinal fluid of patients with cobalamin deficiency. *Metabolism*. 1993; 42:978–988. [PubMed: 8345822]
- Andersson HC, Marble M, Shapira E. Long-term outcome in treated combined methylmalonic acidemia and homocystinemia. *Genet Med*. 1999; 1:146–152. [PubMed: 11258350]
- Ando T, Rasmussen K, Nyhan WL, Hull D. 3-hydroxypropionate: significance of -oxidation of propionate in patients with propionic acidemia and methylmalonic acidemia. *Proceedings of the National Academy of Sciences of the United States of America*. 1972a; 69(10):2807–2811. [PubMed: 4507604]
- Ando T, Rasmussen K, Wright JM, Nyhan WL. Isolation and identification of methylcitrate, a major metabolic product of propionate in patients with propionic acidemia. *The Journal of Biological Chemistry*. 1972b; 247:2200–2204. [PubMed: 5016650]
- Ash, M.; Nelson, SJ. Dental anatomy, physiology, and occlusion. 8th ed.. W.B. Saunders; Philadelphia: 2003.
- Barker D, Welbury RR. Dental findings in Morquio syndrome (mucopolysaccharidoses type IVa). *ASDC J Dent Child*. 2000; 67:431–433. [PubMed: 11204070]
- Bartlett JD, Skobe Z, Lee DH, Wright JT, Li Y, Kulkarni AB, et al. A developmental comparison of matrix metalloproteinase-20 and amelogenin null mouse enamel. *Eur J Oral Sci*. 2006; 114:39–41.
- Baumgater ER, Viardot C. Long-term follow-up of 77 patients with isolated methylmalonic acidemia. *J Inherit Metab Dis*. 1995; 18:138–142. [PubMed: 7564229]
- Bhat M, Nelson KB. Developmental enamel defects in primary teeth in children with cerebral palsy, mental retardation, or hearing defects: a review. *Adv Dent Res*. 1989; 3:132–142. [PubMed: 2701156]
- Chandler RJ, Venditti CP. Genetic and genomic systems to study methylmalonic acidemia. *Mol Genet Metab*. 2005; 86:34–43. [PubMed: 16182581]
- Chandler RJ, Sloan J, Fu H, Tsai M, Allen SSR, Kaestner KH, et al. Metabolic phenotype of methylmalonic acidemia in mice and humans: the role of skeletal muscle. *BMC Med Genet*. 2007; 15:64. [PubMed: 17937813]
- Chase DH, Perna JC, Kalas TA, et al. Rapid diagnosis of methylmalonic and propionic acidemias: quantitative tandem mass spectrometric analysis of propionylcarnitine in filter-paper blood specimens obtained from newborns. *Clin Chem*. 2001; 47:2040–2044. [PubMed: 11673377]
- Cheema-Dhadli S, Leznoff CC, Halperin ML. Effect of 2-methylcitrate on citrate metabolism: implications for the management of patients with propionic acidemia and methylmalonic aciduria. *Pediatr Res*. 1975; 9(12):905–8. [PubMed: 127973]
- Clarkson J. Review of terminology, classifications, and indices of developmental defects of enamel. *Adv Dent Res*. 1989; 3:104–109. [PubMed: 2701155]
- Clarkson J, O'Mullane D. A modified DDE Index for use in epidemiological studies of enamel defects. *J Dent Res*. 1989 Mar;68(3):445–50. 1989; 68:445–450.
- deBaulny HO, Benoist JF, Rigal O, et al. Methylmalonic and propionic acidemias: management and outcome. *J Inherit Metab Dis*. 2005; 28:415–423. [PubMed: 15868474]
- Fenton, WA.; Gravel, RA.; Rosenblatt, DS. Disorders of Propionate and Methylalonnate Metabolism. In: Scriver, C.; Beaudet, A.; Sly, W.; Valle, D.; Childs, B.; Kinzler, K., et al., editors. *The Metabolic and Molecular Bases for Inherited Disease*. McGraw-Hill; 2001. p. 3897–3933.
- Fenton, WA.; Rosenblatt, DS. Inherited Disorders of Folate and Cobalamin Transport and Metabolism. In: Scriver, C.; Beaudet, A.; Sly, W.; Valle, D.; Childs, B.; Kinzler, K., et al., editors. *The Metabolic and Molecular Bases of Inherited Disease*. McGraw-Hill; 2001. p. 3897–3933.
- Fincham AG, Moradian-Oldak J, Simmer JP. The structural biology of the developing dental enamel matrix. *J Struct Biol*. 1999; 126:270–299. [PubMed: 10441532]
- Güven G, Cehreli ZC, Altun C, Sençimen M, Ide S, Bayari S, et al. Mucopolysaccharidosis type I (Hurler syndrome): oral and radiographic findings and ultrastructural/chemical features of enamel and dentin. *Oral Surg Oral Med Oral Pathol Oral Radiol Endod*. 2008; 105:72–78. [PubMed: 17604658]

- Hart PS, Michalec MD, Seow WK, Hart TC, Wright JT. Identification of the enamelin (g.8344delG) mutation in a new kindred and presentation of a standardized ENAM nomenclature. *Arch Oral Biol.* 2003; 48:589–596. [PubMed: 12828988]
- Horster F, Baumgartner MR, Viardot C, et al. Long-term outcome in methylmalonic acidurias is influenced by the underlying defect (mut0, mut-, cblA, cblB). *Pediatric research.* 2007; 62(2):225–230. [PubMed: 17597648]
- Hu JC, Chun YH, Hazzazzi TA, Simmer JP. Enamel formation and amelogenesis imperfecta. *Cells Tissues Organs.* 2007; 186:78–85. [PubMed: 17627121]
- Kaufman E, Lamster IB. The diagnostic applications of saliva: a review. *Crit Rev Oral Biol Med.* 2002; 13:197–212. [PubMed: 12097361]
- Kusiak A, Sadlak-Nowicka J, Limon J, Kochanska B. The frequency of occurrence of abnormal frenal attachment of lips and enamel defects in Turner syndrome. *Oral Diseases.* 2007; 14:158–162. [PubMed: 18302676]
- Leonard JV. Stable isotope studies in propionic and methylmalonic acidemia. *Eur J Pediatr.* 1997; 156(Suppl 1):S67–69. [PubMed: 9266219]
- Leonard JV, Walter JH, McKiernan PJ. The management of organic acidemias: the role of transplantation. *J Inher Metab Dis.* 2004; 24(2):309–311. [PubMed: 11405351]
- Lerner-Ellis JP, Tirone JC, Pawelek PD, et al. Identification of the gene responsible for methylmalonic acidemia and homocystinuria, cblC type. *Nat Genet.* 2005; 38:93–1000. [PubMed: 16311595]
- Lucas VS, Contretas A, M L, Roberts GJ. Dental disease indices and caries related oral microflora in children with phenylketonuria. *ASDC J Dent Child.* 2001; 68:263–267. [PubMed: 11862879]
- Lucas VS, Roberts GJ. Oro-dental health in children with chronic renal failure and after renal transplantation: a clinical review. *Pediatr Nephrol.* 2005; 20:1388–1394. [PubMed: 15947987]
- Magera MJ, Helegson JK, Matern D, et al. Methylmalonic acid measured in plasma and urine by stable-isotope dilution and electrospray tandem mass spectrometry. *Clin Chem.* 2000; 46:1804–1810. [PubMed: 11067816]
- Matsui SM, Mahoney MJ, Rosenberg LE. The natural history of the inherited methylmalonic acidemias. *N Engl J Med.* 1983; 308:857–861. [PubMed: 6132336]
- Myers HM, Dumas M, Ballhorn HB. Dental manifestations of phenylketonuria. *J of Am Dent Assoc.* 1968; 77:586–588.
- Nicolaides P, Leonard J, Surtees R. Neurological outcome of methylmalonic acidemia. *Arch Dis Child.* 1998; 78:508–512. [PubMed: 9713004]
- Phakey P, Palamara J, Hall RK, McCredie DA. Ultrastructural study of tooth enamel with amelogenesis imperfecta in AI-nephrocalcinosis syndrome. *Connect Tissue Res.* 1995; 32:253–259. [PubMed: 7554924]
- Pindborg JJ. Aetiology of developmental enamel defects not related to fluorosis. *Int Dent J.* 1982; 32:123–134. [PubMed: 6749692]
- Powers JM, Rosenblatt DS, Schmidt RE, et al. Neurological and neuropathologic heterogeneity in two brothers with cobalamin C deficiency. *Ann Neurol.* 2001; 49(3):396–400. [PubMed: 11261516]
- Robinson C, Shore RC, Wood SR, Brookes SJ, Smith DA, Wright JT, et al. Subunit structures in hydroxyapatite crystal development in enamel: implications for amelogenesis imperfecta. *Connect Tissue Res.* 2003; 44:65–71. [PubMed: 12952176]
- Rosenblatt DS, Aspler AL, Shevell MI, et al. Clinical heterogeneity and prognosis in combined methylmalonic aciduria and homocystinuria (cblC). *J Inher Metab Dis.* 1997; 20(4):528–538. [PubMed: 9266389]
- Rølling I, Clausen N, Nyvad B, Sindet-Pedersen S. Dental findings in three siblings with Morquio's syndrome. *Int J Paediatr Dent.* 1999; 9:219–224. [PubMed: 10815580]
- Russell BG, Russell MB, Praetorius F, Russell CA. Deciduous teeth in tuberous sclerosis. *Clin Genet.* 1996; 50:36–40. [PubMed: 8891384]
- Simmer JP, Fincham AG. Molecular mechanisms of dental enamel formation. *Crit Rev Oral Biol Med.* 1995; 6:84–108. [PubMed: 7548623]
- Tabak LA. A revolution in biomedical assesment: the development of salivary diagnostics. *J Dent Educ.* 2001; 65:1335–1339. [PubMed: 11780651]

- Therrell BL, Johnson A, Williams D. Status of newborn screening programs in the United States. *Pediatrics*. 2006; 117:S212–52. [PubMed: 16735250]
- vanderMeer SB, Poggi F, Spada M, et al. Clinical outcome of long-term management of patients with vitamin B12-unresponsive methylmalonic acidemia. *J Pediatr*. 1994; 125:903–908. [PubMed: 7996362]
- Venditti, CP. GeneReviews at GeneTests: Medical Genetics Information Resource. 2005. Methylmalonic Acidemia. database online at [www.genetests.org](http://www.genetests.org)
- Walter JH, Michalski A, Wilson WM, et al. Chronic renal failure in methylmalonic acidemia. *Eur J Pediatr*. 1989; 148(4):344–348. [PubMed: 2707280]
- William V, Messer LB, Burrow MF. Molar incisor hypomineralization: review and recommendations for clinical management. *Pediatr Dent*. 2006; 28:224–232. [PubMed: 16805354]
- Worgan LC, Niles K, Tirone JC, Hofmann A, Verner A, Sammak A, et al. Spectrum of mutations in mut methylmalonic acidemia and identification of a common Hispanic mutation and haplotype. *Hum Mutat*. 2006; 27:31–43. [PubMed: 16281286]
- Wright JT, Duggal MS, Robinson C, Kirkham J, Shore R. The mineral composition and enamel ultrastructure of hypocalcified amelogenesis imperfecta. *J Craniofac Genet Dev Biol*. 1993; 13:117–126. [PubMed: 8325967]



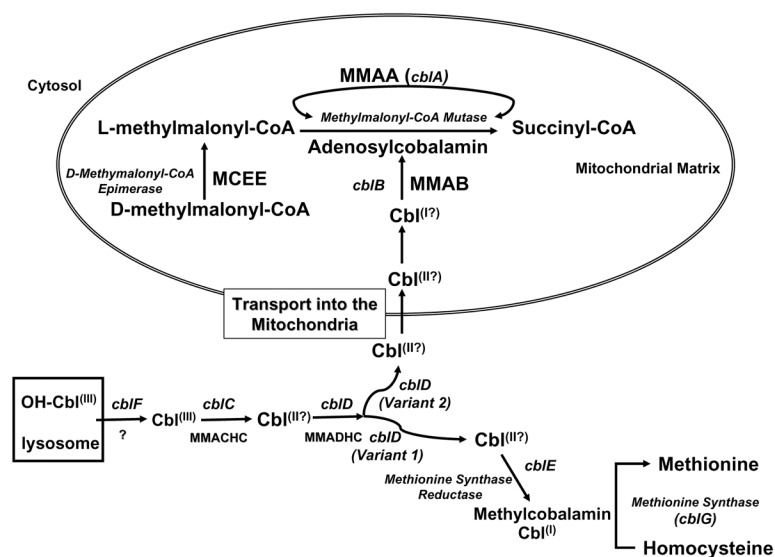

**Figure 1.** Pathway of cellular processing of cobalamin (OH-cbl) and location of main enzyme defects in the pathway leading to methylmalonic acidemias and cobalamin metabolic disorders.



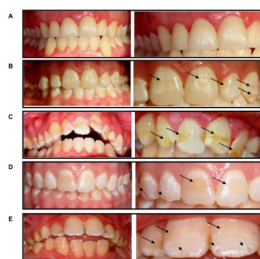

**Figure 2.** Control patient (row A) with normal enamel. Affected patients (row B – row E) showing Developmental Defects of Enamel (right panel shows detail of the enamel defects of left panel with arrows pointing to specific diffuse opacities and arrowheads pointing to hypoplasia).



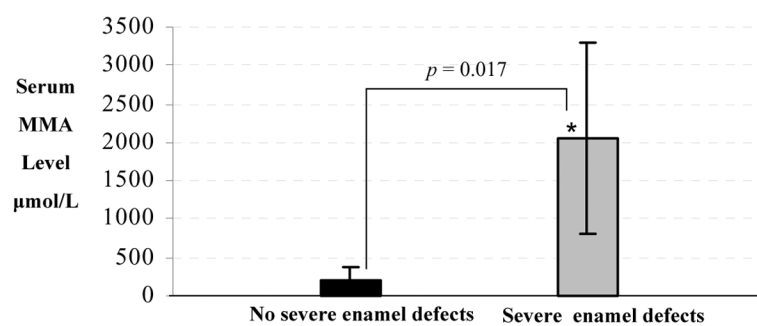

**Figure 3.**

Affected patients with *mut* type MMA and severe enamel defects, ■, have significantly\* higher serum levels of methylmalonic acid than those with normal enamel, ■.

\*graph bars are mean  $\pm$  2 times the standard deviation





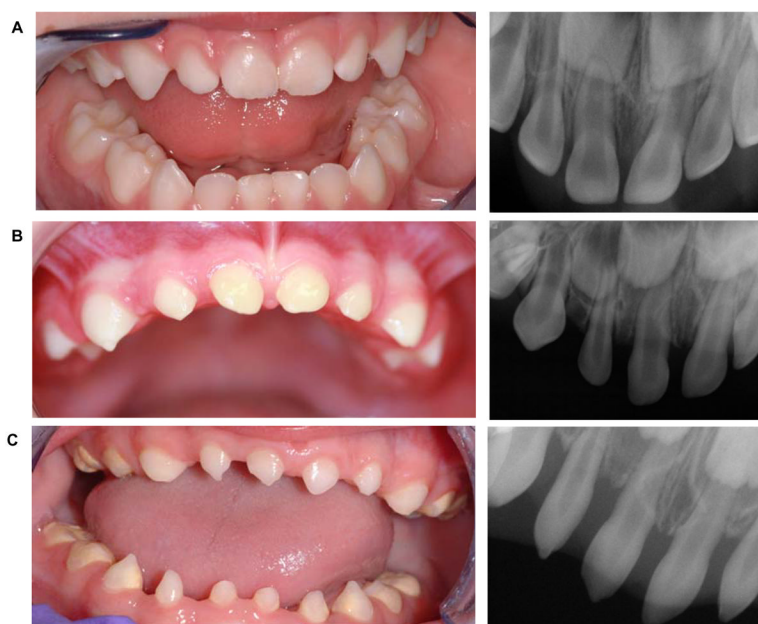

**Figure 4.** Primary teeth from control subject and radiograph (row A). Severely dysmorphic, cone shaped primary teeth and radiographic evidence of enamel hypoplasia in two affected patient with *cb1C* disorders (row B and C).



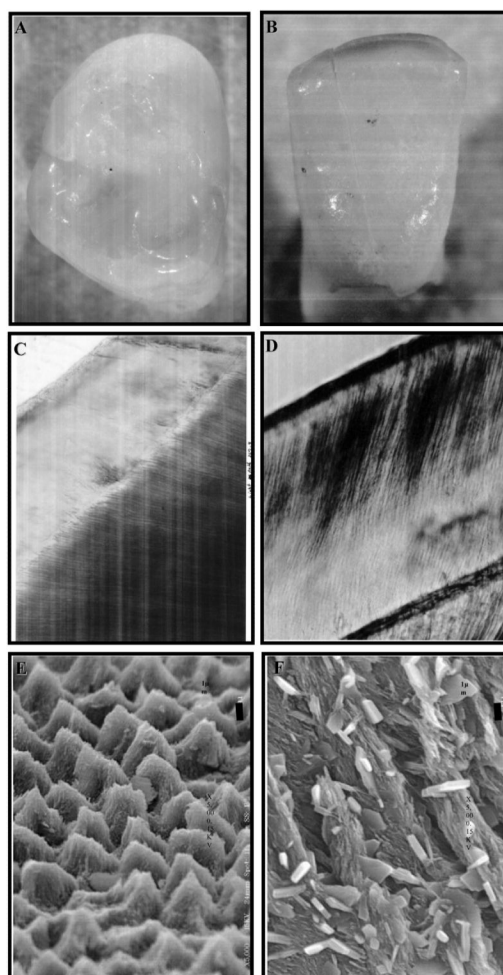

**Figure 5.**

Structural analyses of two affected patient's primary teeth. Tooth picture A, light microscopy section C, and SEM picture E is of a primary molar donated by a *mut* type MMA patient. Tooth picture B, light microscopy section D, and SEM picture F is of primary incisor donated by a *cb1C* patient.

**Top row:** Both teeth (A, B) demonstrated normal clinical morphology.

**Middle row:** Thin sections viewed with light microscope. Normal prismatic enamel (C) compared with increased enamel opacity (D).

**Bottom row:** Sections viewed with SEM. Normal prism morphology (E) compared with altered crystal structure (F).

**Table 1**

Summary statistics comparing affected group with control group.

		Number of Subjects	Age range (years old)	Mean age $\pm$ SD (years old)	Mean age of diagnosis $\pm$ SD (months)	Number of subjects with kidney transplant	Males	Females
<b>Permanent Incisors Teeth</b>	MMA	22	8 – 34	17.50 $\pm$ 7.88	6.11 $\pm$ 8.92	8	10	12
	<i>cbIA</i>	2	32 – 34	33.00 $\pm$ 1.41	24.75 $\pm$ 16.62	1	1	1
	<i>cbIB</i>	1	-	9	11	0	0	1
	<i>cbIC</i> <sup>†</sup>	4	9 – 21	14.75 $\pm$ 5.31	3.60 $\pm$ 1.74	0	2	2
	<i>mut</i>	15	8 – 25	16.73 $\pm$ 6.69	3.82 $\pm$ 6.14	7	7	8
	Controls	45	8 – 29	18.29 $\pm$ 6.16	NA	NA	23	22
	MMA	10	2 – 6	4.30 $\pm$ 1.42	0.65 $\pm$ 0.93	2	6	4
<b>Primary Incisors Teeth</b>	<i>cbIA</i>	1	6	-	0.10	0	1	0
	<i>cbIB</i>	1	4	-	0.17	0	1	0
	<i>cbIC</i> <sup>†</sup>	3	2 – 4	3.33 $\pm$ 1.15	1.60 $\pm$ 1.35	0	2	1
	<i>mut</i>	5	3 – 6	4.60 $\pm$ 1.52	0.29 $\pm$ 0.25	2	2	3
	Controls	10	4 – 7	5.40 $\pm$ 1.17	NA	NA	4	6

Table 2

Enamel defect prevalence between affected and control groups.

		Number of Subjects	Number of Teeth	Number of teeth (Percentage) DEE < 3	Number of teeth (Percentage) Diffuse Opacity (DEE 3–5)	Number of teeth (Percentage) Hypoplasia (DDE ≥ 6)	Enamel Defect Extent	Number of subjects (Percentage) with a tooth DDE ≥ 3
Permanent Incisors Teeth	MMA	22	86	40 (47%)	32 (37%)**	14 (16%)**	1.85±1.35***	12 (55%)*
	<i>cbIA</i>	2	8	4 (50%)	1 (12%)	3 (38%)**	2.75±0.46***	1 (50%)
	<i>cbIB</i>	1	4	2 (50%)	0 (0%)	2 (50%)*	2.50±0.58***	1 (100%)
	<i>cbIC</i> †	4	16	8 (50%)	8 (50%)**	0 (0%)	1.50±1.55***	2 (50%)
	<i>mut</i>	15	58	26 (45%)	23 (40%)**	9 (15%)**	1.75±1.35***	8 (53%)*
	Controls	45	179	162 (90%)	16 (9%)	1 (1%)	0.57±0.05	9 (20%)
Primary Incisors Teeth	MMA	10	38	30 (79%)	0 (0%)	8 (21%)*	0.72±1.21*	2 (20%)
	<i>cbIA</i>	1	4	4 (100%)	0 (0%)	0 (0%)	0±0	0 (0%)
	<i>cbIB</i>	1	4	4 (100%)	0 (0%)	0 (0%)	0±0	0 (0%)
	<i>cbIC</i> †	3	12	4 (33%)	0 (0%)	8 (67%)**	3.00±0***	2 (67%)*
	<i>mut</i>	5	18	18 (100%)	0 (0%)	0 (0%)	0.14±0.35	0 (0%)
	Controls	10	40	40 (100%)	0 (0%)	0 (0%)	0.15±0.37	0 (0%)

\* Significantly higher prevalence in affected group than controls,  $p < 0.050$

\*\* Significantly higher prevalence in affected group than controls,  $p < 0.001$

† Combined MMA and Homocystinuria