

University of Nebraska - Lincoln DigitalCommons@University of Nebraska - Lincoln

The Prairie Naturalist

Great Plains Natural Science Society

6-2015

WEST NILE VIRUS AND FERRUGINOUS HAWKS (BUTEO REGALIS) IN THE NORTHERN GREAT PLAINS

Shubham Datta

Jonathan A. Jenks

David E. Knudsen

Kent C. Jensen

Will M. Inselman

See next page for additional authors

Follow this and additional works at: https://digitalcommons.unl.edu/tpn

Part of the Biodiversity Commons, Botany Commons, Ecology and Evolutionary Biology Commons, Natural Resources and Conservation Commons, Systems Biology Commons, and the Weed Science Commons

This Article is brought to you for free and open access by the Great Plains Natural Science Society at DigitalCommons@University of Nebraska - Lincoln. It has been accepted for inclusion in The Prairie Naturalist by an authorized administrator of DigitalCommons@University of Nebraska - Lincoln.

Authors

Shubham Datta, Jonathan A. Jenks, David E. Knudsen, Kent C. Jensen, Will M. Inselman, Christopher C. Swanson, and Troy W. Grovenburg

WEST NILE VIRUS AND FERRUGINOUS HAWKS (*BUTEO REGALIS*) IN THE NORTHERN GREAT

PLAINS—Emerging infectious diseases (EID) present significant threats to the conservation of global biodiversity (Daszak et al. 2000). Evaluating impacts (spatial, temporal and demographic) of EIDs on sensitive and declining wildlife populations is challenging because quantitative information is usually dependent on estimates rather than counts (Wobeser 2007) and mortality rates are seldom quantified with conventional monitoring (Naugle et al. 2005).

West Nile virus (WNv), a mosquito-borne Flavivirus (family Flaviviridae; Komar 2001), was discovered in northwest Uganda in 1937 (Smithburn et al. 1940). First encountered in the western hemisphere in New York in 1999 (Nash et al. 2001), WNv has become enzootic in all 48 contiguous states, and has been reported from 96% of counties to date (Centers for Disease Control and Prevention [CDC] 2013). West Nile virus has been detected in 65 species of mosquito in the United States (CDC 2012) and its ability to establish and persist across ecosystems and hosts is illustrated by its extensive distribution (CDC 2013). West Nile virus infection has been reported in 326 avian species (CDC 2013). Among a more scarcely occurring avian guild like the raptors, the CDC Arbornet Surveillance System (1999 to 2004) have documented infection in 36 species (Nemeth et al. 2006), approximately 70% of all raptor species occurring in North America.

In free-ranging raptors, WNv can be transmitted by a vector (e.g., mosquito), through oral exposure (infected food; after Root 2013), or direct contact with infected animals (e.g., in a nest; Komar et al. 2003). In in situ and controlled experiments, most passerines infected with WNv developed abnormal behavior, including neurologic signs such as lethargy, ataxia, disorientation, and weight loss (Komar et al. 2003). Clinical signs of adult raptors infected with WNv ranged from absent, mild and nonspecific, to acute and varied among species (Nemeth et al. 2006, 2008). Most adult raptors experimentally exposed to WNv were found to develop viremia within five days post-inoculation (Nemeth et al. 2006) and once seroconverted, WNv-induced humoral antibodies were found to persist throughout life (>4 years; Nemeth et al. 2008). Population and ecosystem-level impacts of WNv infection on declining populations of grassland obligate raptors (e.g., ferruginous hawk [Buteo regalis]) have not been documented.

In July 2013, while monitoring active ferruginous hawk nests in McPherson County, South Dakota (14T 5071049 N, 493014 W), we recovered five dead ferruginous hawk fledg-lings with estimated ages of 25 (n = 3) and 40 (n = 2) days from two tree nests. Remote camera footage indicated disorientation and ataxia in fledglings approximately three days prior to death. Carcasses were submitted to the Animal Disease Research and Diagnostic Laboratory at South Dakota State University, Brookings, South Dakota, for examination.

All recovered carcasses underwent necropsy and microscopic examination of routine tissues by histopathology. All five birds had histologic evidence of subacute multifocal nonsuppurative encephalitis, with mononuclear cell cuffing around vessels (Fig. 1A) and diffuse nonsuppurative inflammatory infiltrates throughout the parenchyma. Occasional microglial gitter cells surrounded neuronal cell bodies. Immunohistochemistry (Smedley et al. 2007) revealed WNv antigen in numerous cerebral neurons (Fig. 1B). To confirm histologic findings, frozen brain samples were pooled within nests and submitted (National Veterinary Service Laboratory, Ames, IA) for reverse transcriptase polymerase chain reaction (RT-PCR; Shi 2001); WNv RNA was detected in both samples. Concurrent acute heterophilic myocarditis was present in younger fledglings (n = 3), while older fledglings (n = 2)from the second nest had concurrent lesions in multiple tissues related to Escherichia coli septicemia, as well as enteric coccidiosis. No other gross or histologic lesions were noted.

Old world data indicate that susceptibility to fatal infection with WNv varies markedly for birds, with high death rates in juveniles and incidence of circulating antibodies in adults (Work et al. 1955, Hull et al. 2006). Innate immunity is believed to play a role in protection against primary infection; however, humoral immunity is an essential component of immune control over primary infection and protection against subsequent infections (Diamond et al. 2003). Hahn et al. (2006) showed evidence of passive transfer of antibodies from seropositive females to nestlings; however, observed susceptibility of fledglings to WNv infection in the present scenario indicates a lack of adequate immune response (effective levels of neutralizing antibody) irrespective of the protective mechanism. Why clinical manifestation of WNv infection might occur in a small percentage of infected individuals is not well understood but has been attributed to host-dependent genetic factors like point mutation-dependent susceptibility (Mashimo et al. 2002). Ability of virus strains to modify virulence through mutation makes it even more capricious and difficult to control, rendering these already declining grassland populations highly vulnerable to infection and mortality. Antibody duration in WNv pre-exposed adult raptors might contribute to long-term survival and reproductive output (Nemeth et al. 2008) but fledgling susceptibility to WNv infection is detrimental to recruitment and nesting success.

Ferruginous hawks are a grassland/shrubland obligate nesting raptor (Woffinden and Murphy 1989) and prefer to nest in lightly grazed pasture or idle areas (Lokemoen and Duebbert 1976, Blair 1978, Blair and Schitoskey 1982). In the Great Plains, breeding range, local abundance, and productivity of several populations of ferruginous hawk have declined (Woffinden and Murphy 1989, Houston and Schmutz 1999); they have vacated close to half of their reproductive range on the northern prairies (Houston and Bechard 1984, Schmutz 1984, Houston and Schmutz 1999). Within the northern prairie, landscapes with \geq 50% agricultural crop production are only marginally suitable for ferruginous hawks (Schmutz 1987, 1989), which has been attributed to the availability of Sciurid prey (Schumtz 1989, Zelenak and Rotella 1997). Impacts of anthropogenic habitat modifications and reduced prey availability on ferruginous hawks are compounded by WNv-caused mortality; an EID that demands coordinated long-term surveillance, monitoring, and research examining the prevalence and ecology of the virus among reservoir hosts (Naugle et al. 2005). Though susceptibility and reservoir competence decreases with increasing accumulation of adult survivors of WNv infection in a population (Nemeth et al. 2008), evidence and understanding of passive transfer of protective antibodies to nestlings is limited.

We thank D. Naugle for reviewing an earlier draft of this manuscript. We thank S. Kempema and R. Johnson for technical assistance. Our study was supported by State Wildlife Grant (SD #T-58-R-1) administered through South Dakota Department of Game, Fish and Parks. We appreciated the support provided by the Department of Natural Resource Management and the Agricultural Experiment Station at South Dakota State University. The findings and conclusions in this article are those of the author(s) and do not necessarily represent the views of the U.S. Fish and Wildlife Service.-Shubham Datta^{1, 4}, Jonathan A. Jenks¹, David E. Knudsen², Kent. C. Jensen¹, Will M. Inselman¹, Christopher C. Swanson³, and Troy. W. Grovenburg¹. ¹ Department of Natural Resource Management, South Dakota State University, Box 2140B SNP 138, Brookings, SD 57007, USA; ²Animal Disease Research & Diagnostic Lab, South Dakota State University, Brookings, SD 57007, USA; ³U.S. Fish and Wildlife Service, 1 First Street SW, Kulm, ND 58546, USA; 4 Corresponding author e-mail address: shubham.datta@sdstate. edu.

LITERATURE CITED

- Blair, C. L. 1978. Breeding biology and prey selection of ferruginous hawks in northwestern South Dakota. Thesis, South Dakota State University, Brookings, USA.
- Blair, C. L., and F. Schitoskey, Jr. 1982. Breeding biology and diet of the Ferruginous Hawk in South Dakota. Wilson Bulletin 94:46–54.
- Centers for Disease Control and Prevention. 2012. West Nile Virus. http://www.cdc.gov/ncidod/dvbid/westnile/index.htm>. Accessed 11 September 2013.
- Centers for Disease Control and Prevention. 2013. West Nile Virus in the United States: guidelines for surveillance, prevention, and control. http://www.cdc.gov/westnile/ resources/pdfs/wnvGuidelines.pdf>. Accessed 11 September 2013.
- Daszak, P., A. A. Cunningham, and A. D. Hyatt. 2000. Emerging infectious diseases of wildlife – threats to biodiversity and human health. Science 287:443–449.

- Diamond, M. S., B. Shrestha, E. Mehlhop, E. Sitati, and M. Engle. 2003. Innate and adaptive immune responses determine protection against disseminated infection by West Nile encephalitis virus. Viral Immunology 16:259– 278.
- Hahn, D. C., N. M. Nemeth, E. Edwards, P. R. Bright, and N. Komar. 2006. Passive West Nile virus antibody transfer from maternal Eastern screech owls (*Megascops asio*) to progeny. Avian Diseases 50:454–455.
- Houston, C. S., and M. J. Bechard. 1984. Decline of the ferruginous hawk in Saskatchewan. American Birds 38:166–170.
- Houston, C. S., and J. K. Schmutz. 1999. Changes in bird populations on Canadian grasslands. Studies in Avian Biology 19:87–94.
- Hull, J. A. Hull, W. Reisen, Y. Fang, H. Ernest. 2006. Variation of West Nile virus antibody prevalence in migrating and wintering hawks in central California. Condor 108:435–439.
- Komar, N. 2001. West Nile virus surveillance using sentinel birds. Annals of the New York Academy of Sciences 951:58–73.
- Komar, N., S. Langevin, S. Hinten, N. Nemeth, E. Edwards, D. Hettler, B. Davis, R. Bowen, and M. Bunning. 2003. Experimental infection of North American birds with the New York 1999 strain of West Nile virus. Emerging Infectious Diseases 9:311–322.
- Lokemoen, J. T., and H. F. Duebbert. 1976. Ferruginous Hawk nesting ecology and raptor populations in northern South Dakota. The Condor 78:464–470.
- Mashimo, T., M. Lucas, D. Simon-Chazottes, M. P. Frenkiel, X. Montaqutelli, P. E. Ceccaldi, V. Deubel, J. L. Guenet, and P. Despres. 2002. A nonsense mutation in the gene encoding 2'-5'-ologoadenylate synthetase/L1 isoform is associated with West Nile virus susceptibility in laboratory mice. Proceedings of the National Academy of Sciences USA 99:11311–11316.
- Nash, D., F. Mostashari, A. Fine, J. Miller, D. O'leary, K. Murray, A. Huang, A. Rosenburg, A. Greenburg, M. Sherman, S. Wong, G. Campbell, J. Roehig, D. Gubler, W. Sheih, P. Smith, and M. Layton. 2001. The outbreak of West Nile virus infection in the New York City area in 1999. New England Journal of Medicine 344:1807– 1814.
- Naugle, D. E., C. L. Alridge, B. L. Walker, K. E. Doherty, M. R. Matchett, J. Mcintosh, T. E. Cornish, and M. S. Boyce. 2005. West Nile virus and sage-grouse: what more have we learned? Wildlife Society Bulletin 33:616–623.
- Nemeth, N., D. Gould, R. Bowen, and N. Komar. 2006. Natural and experimental West Nile virus infection in five raptor species. Journal of Wildlife Diseases 42:1–13.
- Nemeth, N. M., G. E. Kratz, R. Bates, J. A. Scherpelz, R. A. Bowen, and N. Komar. 2008. Naturally induced humoral immunity to West Nile virus infection in raptors. EcoHealth 5:298–304.

- Root, J. J. 2013. West Nile virus associations in wild mammals: a synthesis. Archives of virology 158:735–752.
- Schmutz, J. K. 1984. Ferruginous and Swainson's hawk abundance and distribution in relation to land use in southeastern Alberta. Journal of Wildlife Management 48:1180–1187.
- Schmutz, J. K. 1987. The effect of agricultural practices on ferruginous and Swainson's hawks. Journal of Range Management 40:438–440.
- Schmutz, J. K. 1989. Hawk occupancy of disturbed grasslands in relation to models of habitat selection. The Condor 91:362–371.
- Shi, P. 2001. High-throughput detection of West Nile virus RNA. Journal of Clinical Microbiology 39:1264–1271.
- Smedley, R., J. S. Patterson, R. Miller, J. P. Massey, A. G. Wise, R. K. Maes, P. Wu, J. B. Kaneene, and M. Kiupel. 2007. Sensitivity and specificity of monoclonal and polyclonal immunohistochemical staining for West Nile virus in various organs from American Crows (*Corvus brachyrhynchos*). BMC Infectious Diseases 7:49.

- Smithburn, K. C., T. P. Hughes, A. W. Burke, and J. H. Paul. 1940. A neurotropic virus isolated from the blood of a native of Uganda. American Journal of Tropical Medicine and Hygiene 20:471–492.
- Wobeser, G. A. 2007. Disease in wild animals. Springer, Berlin, Germany.
- Woffinden, N. D., and J. R. Murphy. 1983. Ferruginous hawk nest site selection. Journal of Wildlife Management 47:216–219.
- Work, T. H., H. S. Hurbult, and R. M. Taylor. 1955. Indigenous wild birds of the Nile Delta as potential West Nile virus circulating reservoirs. American Journal of Tropical Medicine and Hygiene 4:872–878.
- Zelenak, J. R., and J. J. Rotella. 1997. Nest success and productivity of ferruginous hawks in northern Montana. Canadian Journal of Zoology 75:1035–1041.
- Submitted 1 December 2014. Accepted 15 May 2015. Associate Editor was M. Virtiska.

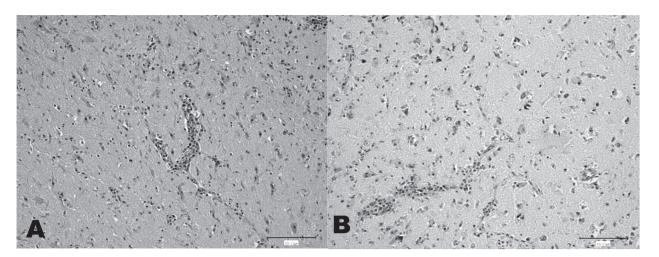

Figure 1. Photomicrographs of brain tissue from ferruginous hawk fledgling with West Nile virus infection. A) Cerebrum, Mononuclear cell cuffing around intracerebral vessels and diffuse nonsuppurative encephalitis HE. Bar = $100 \mu m$, and B) Cerebrum, Immunohistochemical demonstration of WNV antigen within cerebral neurons. Toluidine blue. Bar = $100 \mu m$.