

8-20-2020

## Evaluation and Management of Common Anorectal Complaints

Krys Foster, MD, MPH  
*Thomas Jefferson University*

Follow this and additional works at: <https://jdc.jefferson.edu/fmlectures>

 Part of the [Family Medicine Commons](#), and the [Primary Care Commons](#)

[Let us know how access to this document benefits you](#)

---

### Recommended Citation

Foster, MD, MPH, Krys, "Evaluation and Management of Common Anorectal Complaints" (2020).  
*Department of Family & Community Medicine Presentations and Grand Rounds*. Paper 438.  
<https://jdc.jefferson.edu/fmlectures/438>

This Article is brought to you for free and open access by the Jefferson Digital Commons. The Jefferson Digital Commons is a service of Thomas Jefferson University's [Center for Teaching and Learning \(CTL\)](#). The Commons is a showcase for Jefferson books and journals, peer-reviewed scholarly publications, unique historical collections from the University archives, and teaching tools. The Jefferson Digital Commons allows researchers and interested readers anywhere in the world to learn about and keep up to date with Jefferson scholarship. This article has been accepted for inclusion in Department of Family & Community Medicine Presentations and Grand Rounds by an authorized administrator of the Jefferson Digital Commons. For more information, please contact: [JeffersonDigitalCommons@jefferson.edu](mailto:JeffersonDigitalCommons@jefferson.edu).

# Evaluation and Management of Common Anorectal Complaints

Krys E. Foster, MD, MPH, FAAFP  
Associate Program Director  
Department of Family & Community Medicine  
Thomas Jefferson University Hospital  
August 2020

Let's try to  
make this  
interactive!



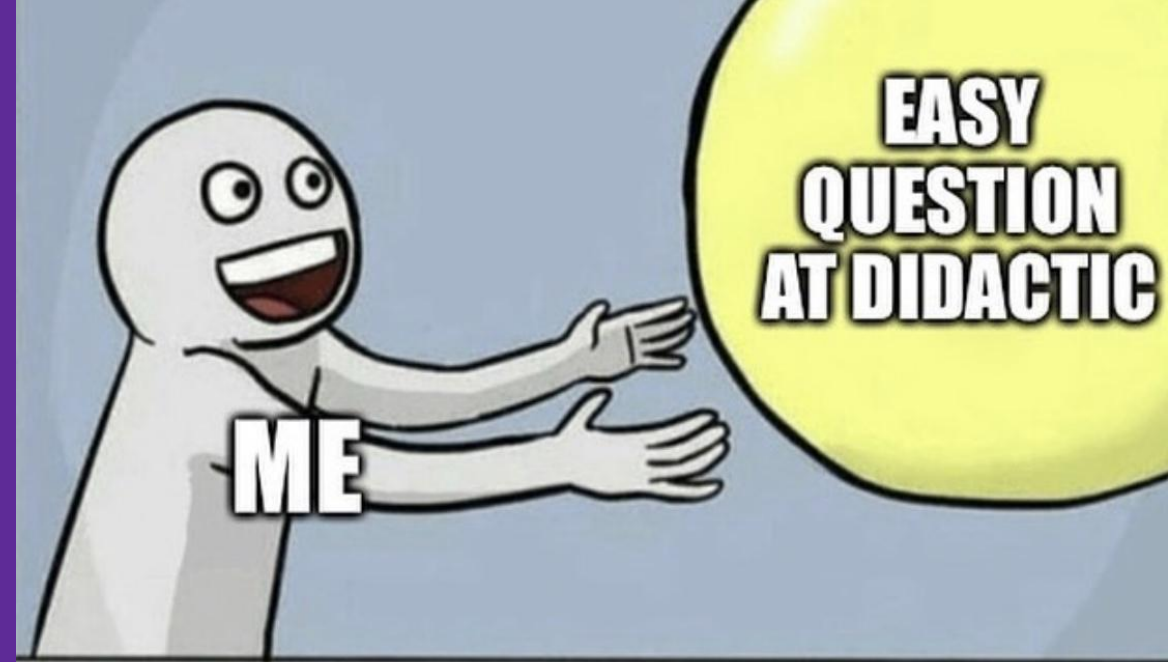

@residentlifemd



# Introduction

- The prevalence of benign anorectal conditions in primary care settings is high
- It is important for PCPs to be able to recognize and confidently assess anorectal symptoms in order to treat or appropriately refer
- Differential for anorectal pain or lesions is broad; clinicians must maintain a high index of suspicion for inflammatory or malignant conditions

# Objectives

- Review the anatomy of the rectum and anus
- Learn skills to perform an appropriate H&P for anorectal complaints
- Appreciate key diagnostic features to common anorectal diagnoses
- Recognize risk factors and red flag signs/symptoms that prompt further evaluation and possible referral

# Disclosures/Disclaimers

- The diagnoses presented in this lecture are not comprehensive
- Treatment options for all diagnoses presented may not be covered
- I am not offering to perform DRE's on all of your patients
- I have no stock in anosscopes

**Let's start with a  
case!**

# Case #1

CC: Rectal bleeding

HPI: 44y/o F w/ complaint of **BRBPR x 2 days**. New patient of the practice. She also had abdominal pain and cramping. The **blood is not mixed into stool**. She no longer has bleeding. Wants to know if her symptoms are in relation to eating cheesy lasagna.

PMH: Hypothyroidism, Iron deficiency anemia, depression, obesity, NSVD x3, uterine prolapse

PSH: Bilateral tubal ligation, Hysterectomy

Meds: Recently started on iron and colace, levothyroxine, vitamin D, miralax prn



## Case #1 (cont)

Family Hx:      Colon Ca (mother and maternal aunt in age 60s, maternal  
                         grandfather  
   in 70s)

Social Hx:      Never smoker, no alcohol or illicit drug use, never married,  
                         employed

Next steps?








## Step 1: Get a detailed history



# Step 1: Get a detailed history

- **Bleeding:**
  - with or without bowel movements
  - on the stool or mixed in
  - large or small amount
  - blood in liquid or in clots
  - associated with passage of mucous or pus
  - duration of bleeding
- **Pain:**
  - tearing pain w/ BM vs constant, nagging pain vs irritation
- **Stool:**
  - change in stool caliber?
- **Duration?**
- **Trial of Therapy?**
- **Systemic Symptoms? Red Flags???**

## Bristol Stool Chart

Type 1		Separate hard lumps, like nuts (hard to pass)
Type 2		Sausage-shaped but lumpy
Type 3		Like a sausage but with cracks on its surface
Type 4		Like a sausage or snake, smooth and soft
Type 5		Soft blobs with clear cut edges (passed easily)
Type 6		Fluffy pieces with ragged edges, mushy stool
Type 7		Watery, no solid pieces, ENTIRELY LIQUID

# Anatomy of Anal Canal and Rectum

Anal rectal anatomy, lateral view

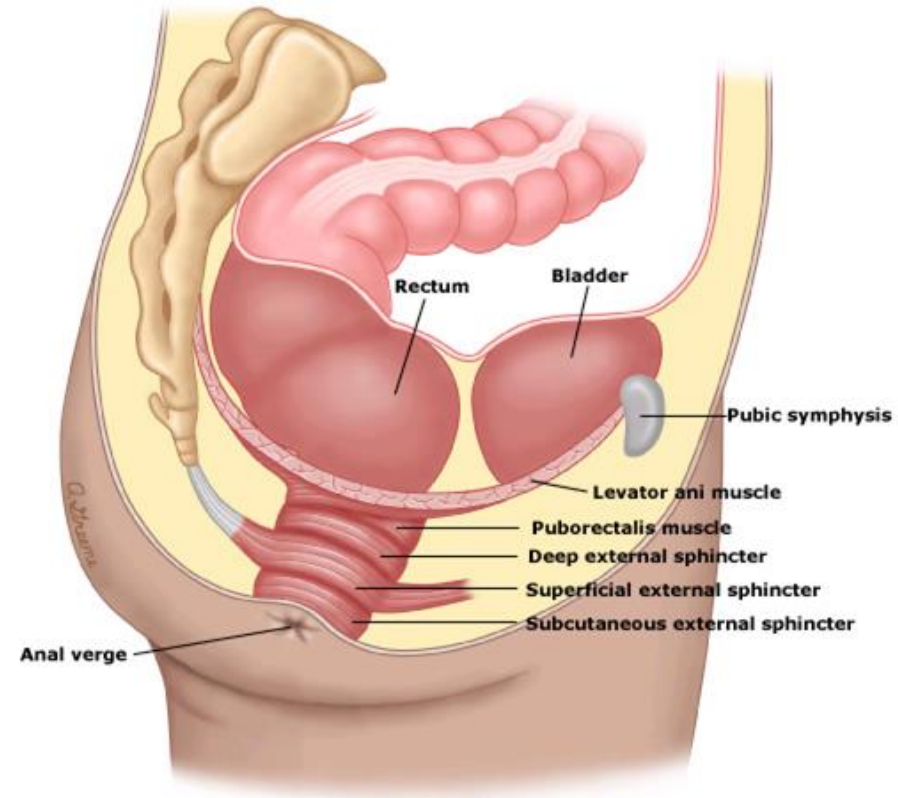

# Anatomy (cont)

## Anatomy of the anus



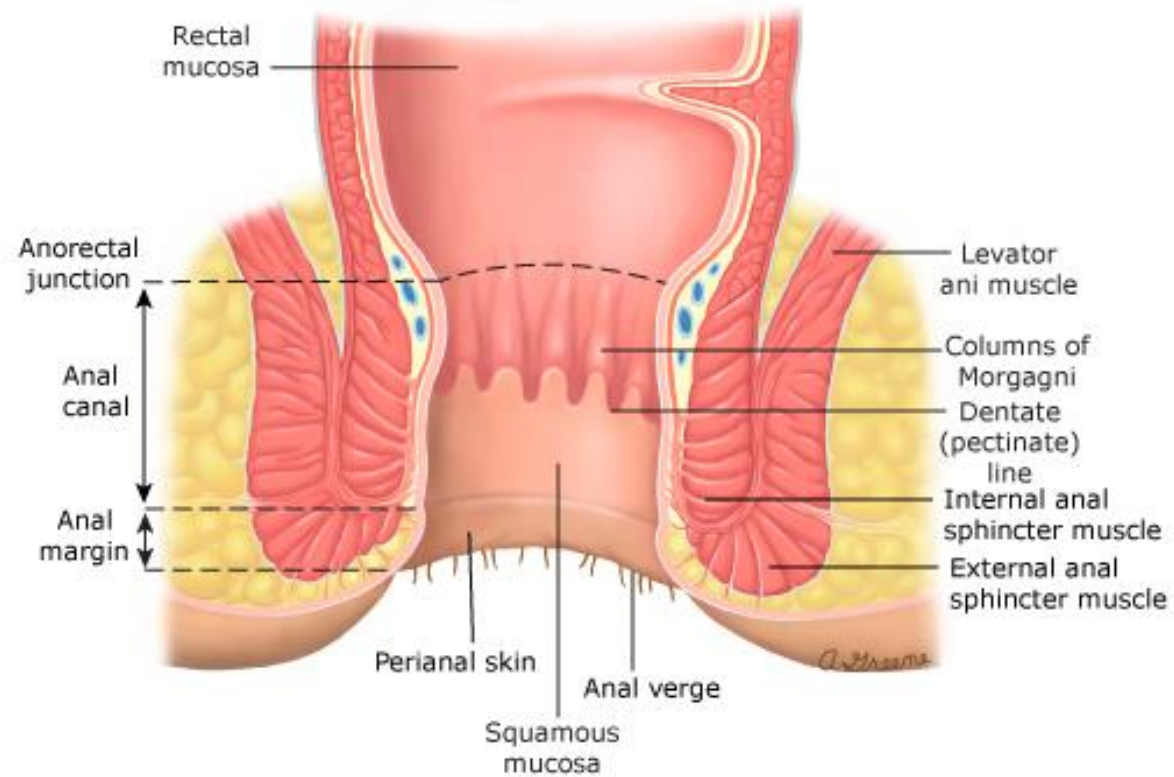

# Anatomy (cont)



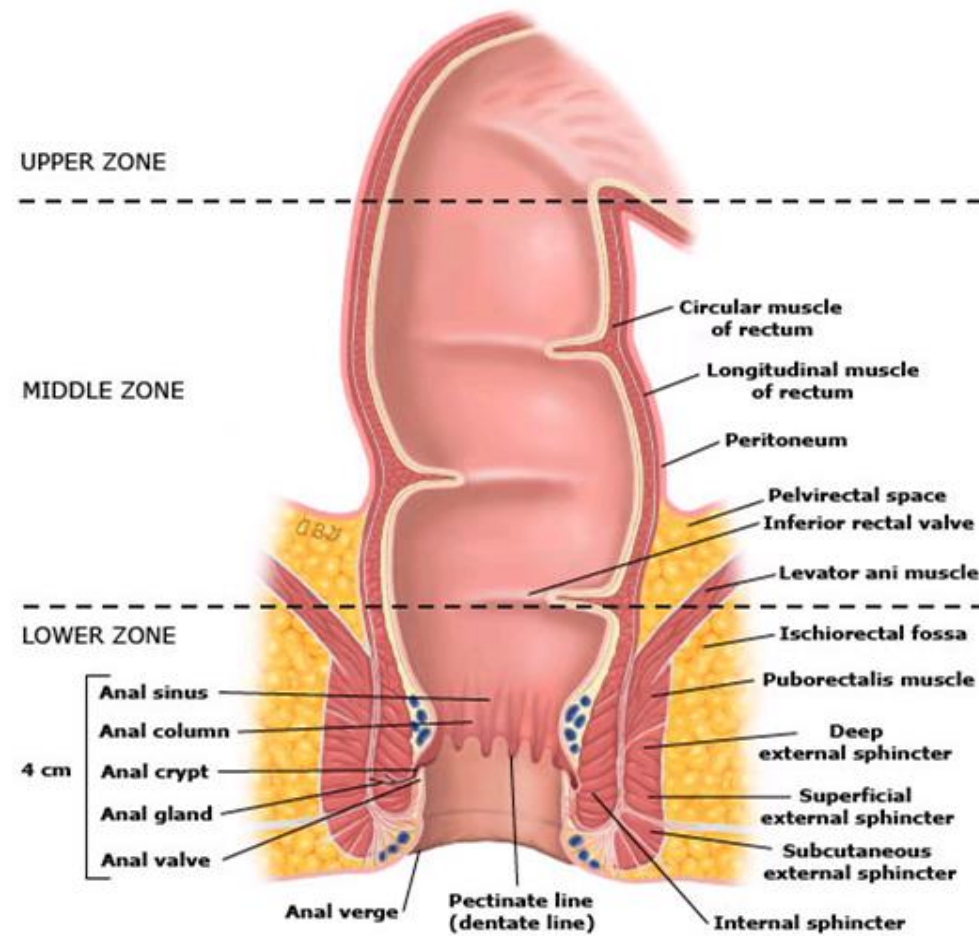

## Step 2: Performing the Physical Exam

- Have a chaperone/assistant
- Positioning
  - prone jack-knife (knee to chest) or standing is preferred vs left lateral decubitus (Sim's position) or lithotomy, but position as appropriate for pt comfort
- External Inspection
  - gently spread the buttocks
  - inspect for dermatologic conditions of the perianal region
  - have patient bear-down/strain
- Palpation/Digital Rectal Exam w/ gloved and lubricated finger
  - may require topical anesthetic
- Anoscopy

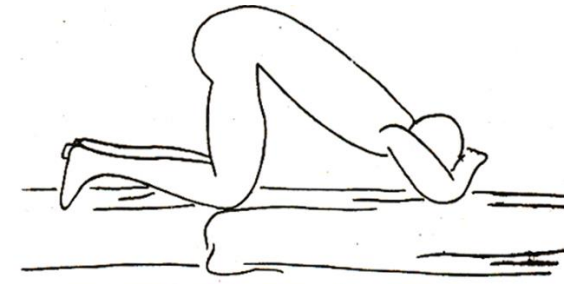

Figure 2. Knee chest position on a straight table.

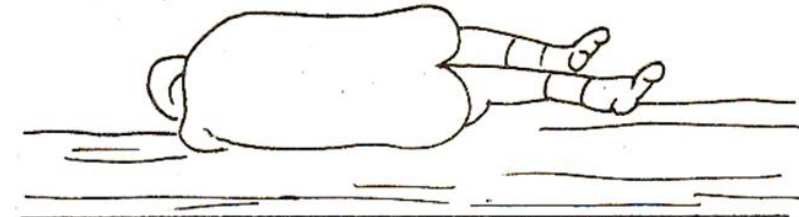

Figure 1. Left Lateral (SIM'S) Position.

# Digital Rectal Exam

- Using a small amount of lubricant on the index finger, ask the patient to take a deep breath and insert the finger facing down (6 o'clock position)
- Appreciate the external sphincter tone then ask the patient to bear down and feel for tightening of the sphincter
- Palpate the rectal wall starting from the 6 o'clock position clockwise to the 12 o'clock position. Then return to the 6 o'clock position and palpate the other half of the rectal wall feeling for masses, nodules and tenderness
- Examine stool remaining on the glove for the presence of visible or occult blood



# Anoscopy





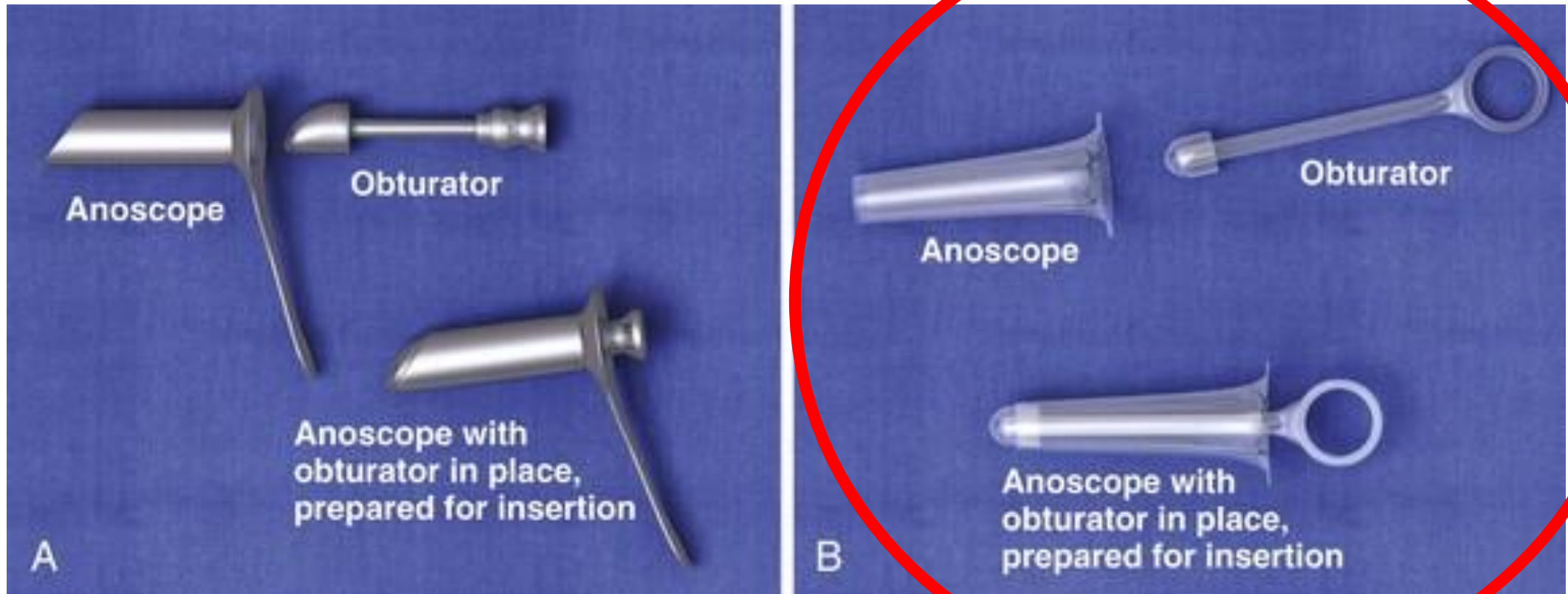

<https://www.nejm.org/doi/full/10.1056/NEJMvcm1510280>

# Benign Anorectal Conditions

TABLE 1

## Differential Diagnosis and Key Points About Symptoms of Common Benign Anorectal Conditions

Symptom	Differential diagnosis	Key points
Anal bleeding	Anal fissures Anal polyps Hemorrhoids Upper or lower gastrointestinal tract bleeding	Hemorrhoids are the most common cause and often resolve with fiber supplementation; grade III and IV hemorrhoids are more likely to benefit from surgical therapies  Evaluate for malignancy in patients 50 years and older who have not had screening per U.S. Preventive Services Task Force guidelines <sup>2-4</sup>
Incontinence	Fecal impaction Fistula Neurologic disease Rectal prolapse Sphincter defect	If etiology is unknown after history and examination, anal sphincter imaging may aid with the diagnosis; biofeedback is an effective treatment <sup>5,6</sup>

Mass	Abscess Anal polyps Condyloma Hemorrhoids Pilonidal cysts Rectal prolapse	Topical therapies are often effective for condyloma, but patients with large condylomata or those not initially responsive to treatment should be referred for surgical removal <sup>7,8</sup>
Pain	Abscess Anal fissures Fistula Proctalgia fugax Proctitis Rectal prolapse Thrombosed external hemorrhoids Unspecified functional rectal pain	Surgery is generally recommended for abscesses, fistulas, prolapse, and thrombosed hemorrhoids (within 72 hours of symptoms); anal fissures may benefit from conservative treatment in the first 12 months <sup>2,3,9-12</sup>
Pruritus	Dermatologic condition Excessive hygiene External hemorrhoids Infection Medication Pruritus ani	Topical hydrocortisone can be effective for pruritus ani; skin biopsy should be considered for patients without a clear etiology <sup>13-15</sup>

**Note:** Anorectal cancer can present with any of these symptoms.

Information from references 2-15.

# Internal and External Hemorrhoids

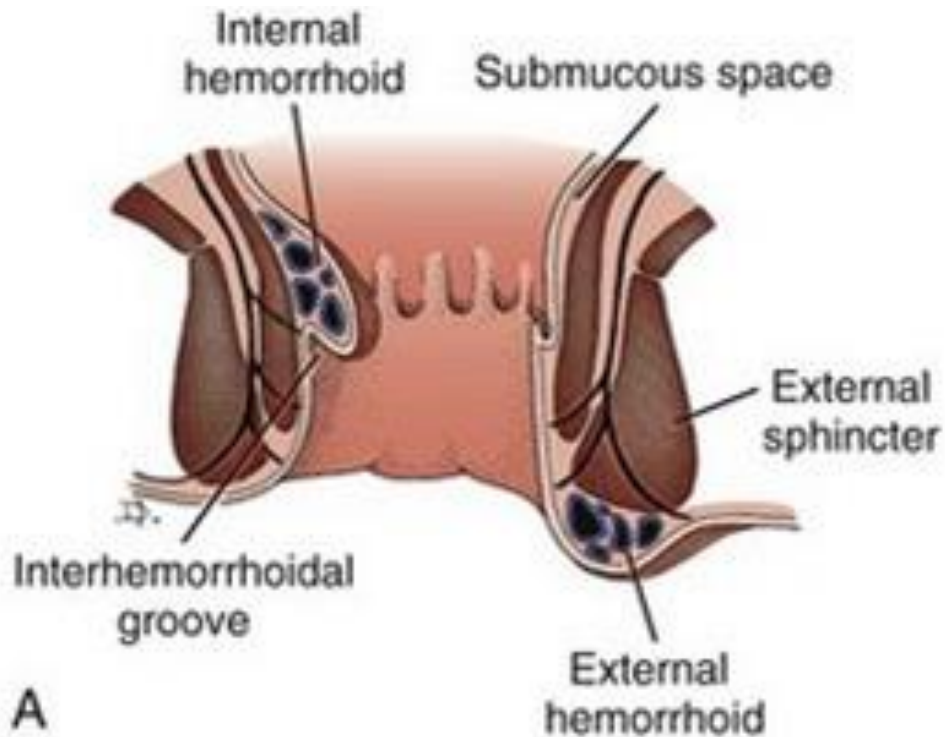

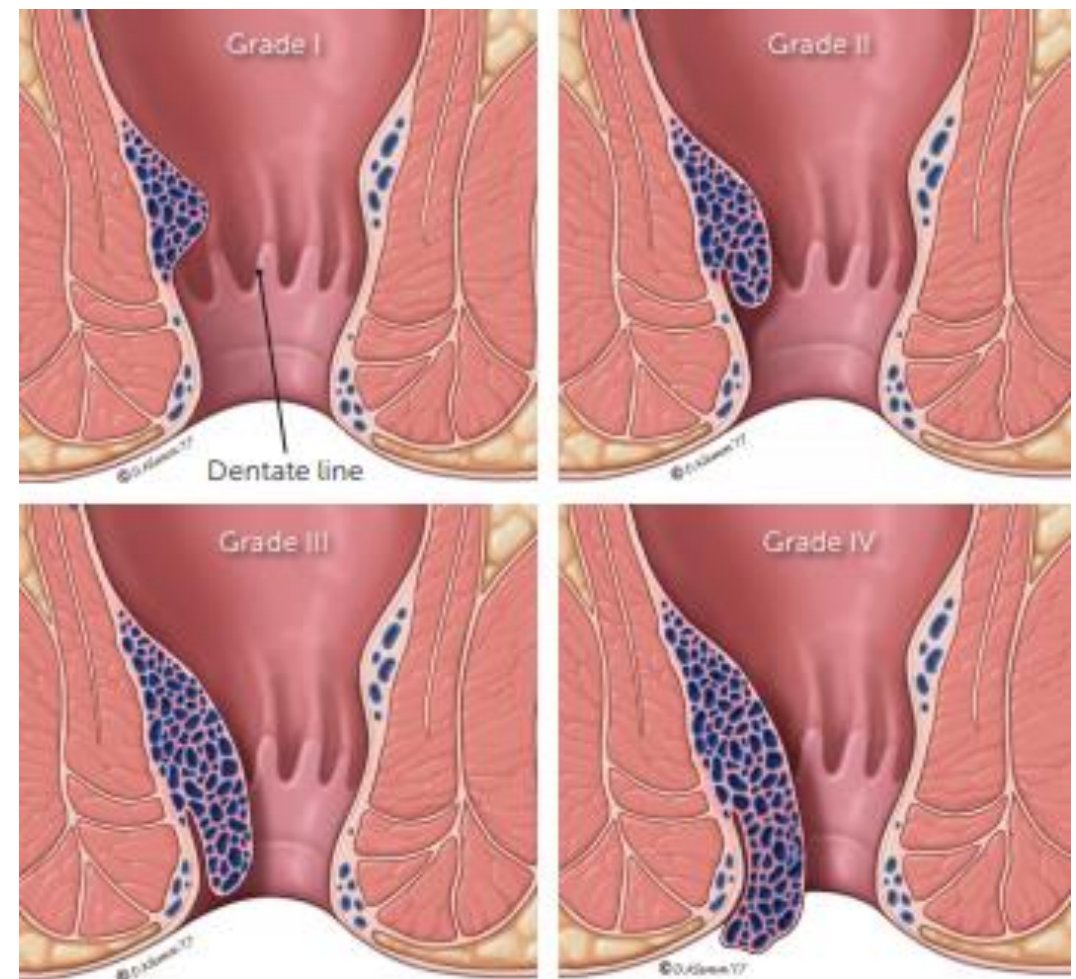

**Grading of internal hemorrhoids. (Patients may experience painless bleeding with any grade.)**

Grade I = asymptomatic outgrowth of anal mucosa caused by engorgement of underlying venous plexus and connective tissue; grade II = hemorrhoid prolapses but spontaneously reduces; grade III = hemorrhoid prolapses and must be manually reduced; often accompanied by pruritus and soilage; grade IV = hemorrhoid prolapse that cannot be reduced; often accompanied by chronic local inflammatory changes.



# Internal and External Hemorrhoids



	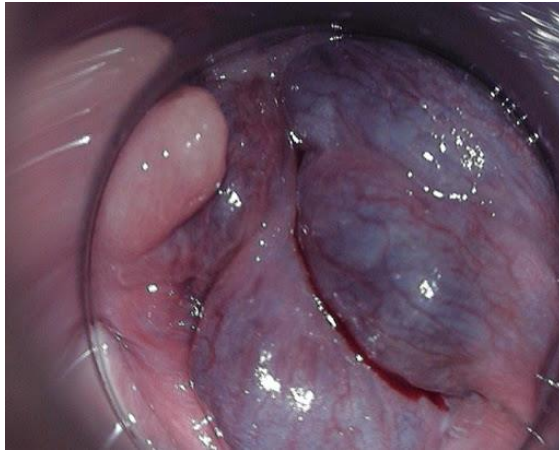 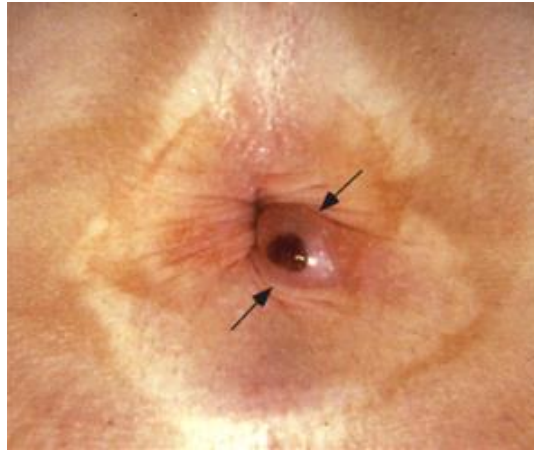 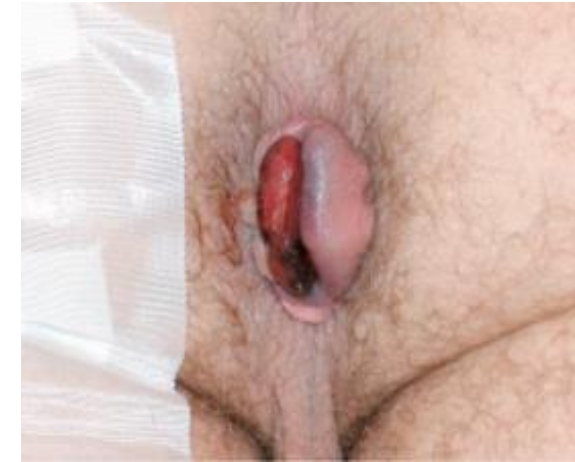 Medical Treatment	Office-Based Procedures			Surgical Hemorrhoidectomy		
Internal Hemorrhoid Grade	Diet Modification	Rubber Band Ligation	Sclero-Therapy	Infrared Coagulation	Surgical Excision	Stapled Hemorrhoidopexy	Doppler Guided Ligation
I: No prolapse	X	X	X	X			
II: Prolapse, spontaneous reduction	X	X	X	X			X
III: Prolapse, manual reduction	X	X	X		X	X	X
IV: Chronically prolapsed					X	X	

“Management of Hemorrhoids: Mainstay of Treatment Remains Diet Modification and Office-Based Procedures” Russell et al.

<http://www.guideline.gov/expert/expert-commentary.aspx?id=37828>

# Pruritus Ani

TABLE 1  
Conditions Associated with Pruritus Ani

<b>Systemic illness</b>	<b>Mechanical factors</b> <i>(continued)</i>	<b>Dermatologic factors</b> <i>(continued)</i>
Diabetes mellitus	Anal fistula	Atopic dermatitis
Hyperbilirubinemia	Tight-fitting clothes	Lichen planus
Leukemia	Allergy to dyes in toilet paper	Lichen sclerosis
Aplastic anemia	Intolerance to fabric softener	Contact dermatitis
Thyroid disease	<b>Skin sensitivity from foods</b>	<b>Infections</b>
<b>Mechanical factors</b>	Tomatoes	Erythrasma ( <i>Corynebacterium</i> )
Chronic diarrhea	Caffeinated beverages	Intertrigo ( <i>Candida</i> )
Chronic constipation	Beer	Herpes simplex virus
Anal incontinence	Citrus products	Human papillomavirus
Soaps, deodorants, perfumes	Milk products	Pinworms ( <i>Enterobius</i> )
Over-vigorous cleansing	<b>Dermatologic conditions</b>	Scabies
Hemorrhoids producing leakage	Psoriasis	Local bacterial abscess
Prolapsed hemorrhoids	Seborrheic dermatitis	Gonorrhea
Alcohol-based anal wipes	Intertrigo	Syphilis
Rectal prolapse	Neurodermatitis	<b>Medications</b>
Anal papilloma	Bowen's disease	Colchicine
Anal fissure	Various squamous disorders	Quinidine

*Adapted with permission from Zuber TJ. Diseases of the rectum and anus. In: Taylor RB, ed. Family medicine: principles and practice. 5th ed. New York: Springer-Verlag, 1998:792.*



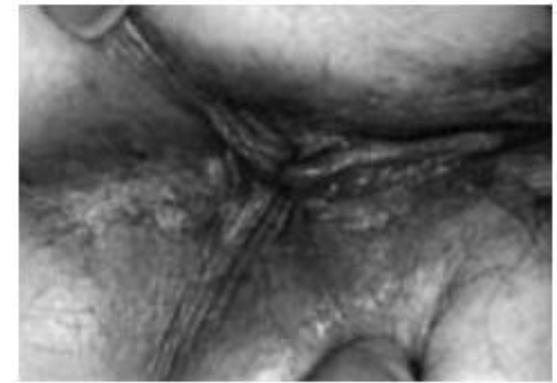

FIGURE 3. Perianal dermatitis caused by chronic pruritus ani.

*Used with permission from the National Procedures Institute, Midland, Mich. All rights reserved, 2001.*

# Anal Fissures



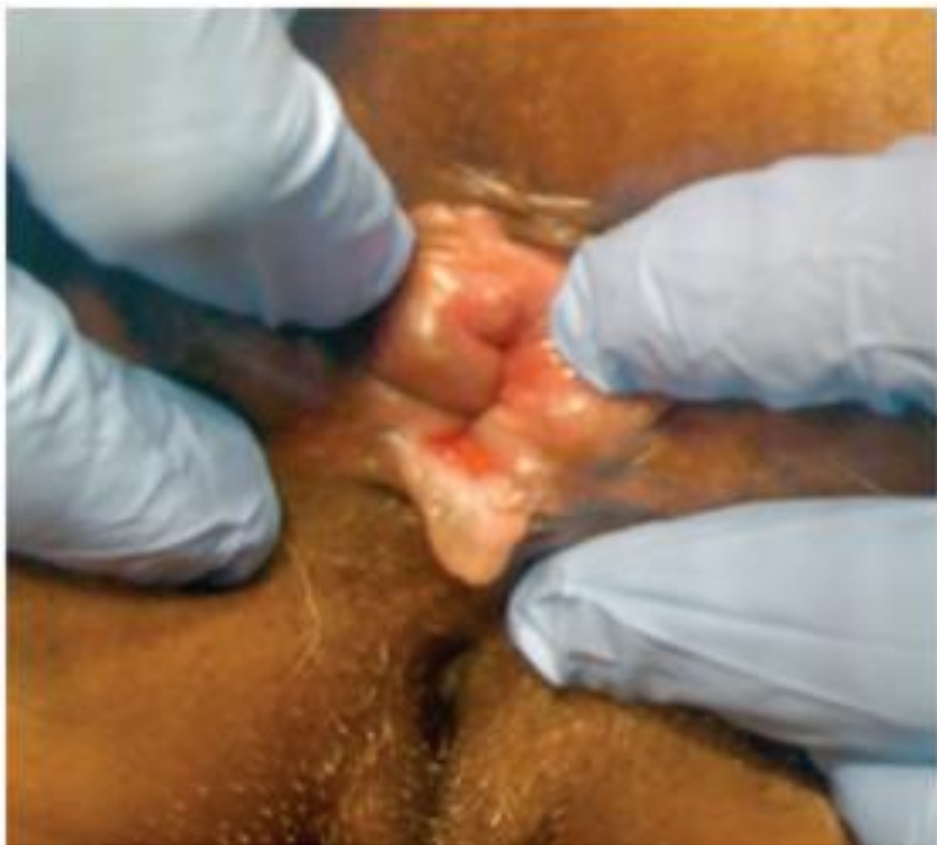

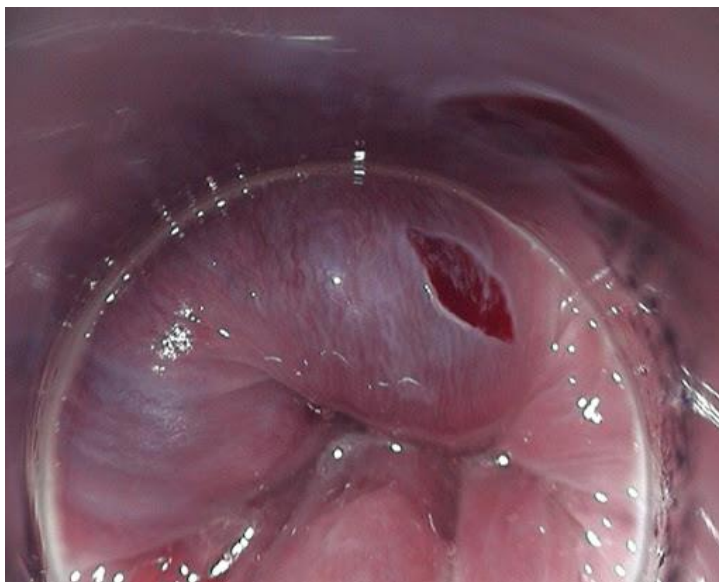

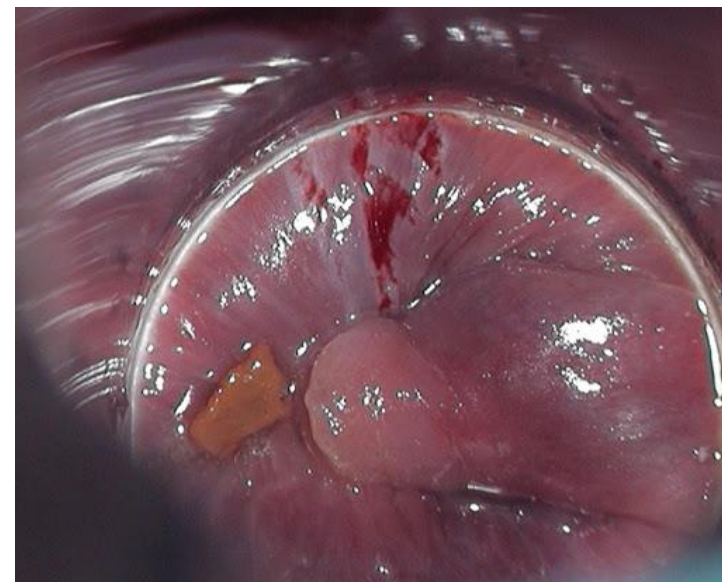

# Case #1 (cont)

Focused PEx:

Vitals wnl

Overweight female, NAD

Abdomen soft, nontender, nondistended, +

BS

Perianal zone w/ mildly tender prolapsed anal tissue; no visible blood or fissures





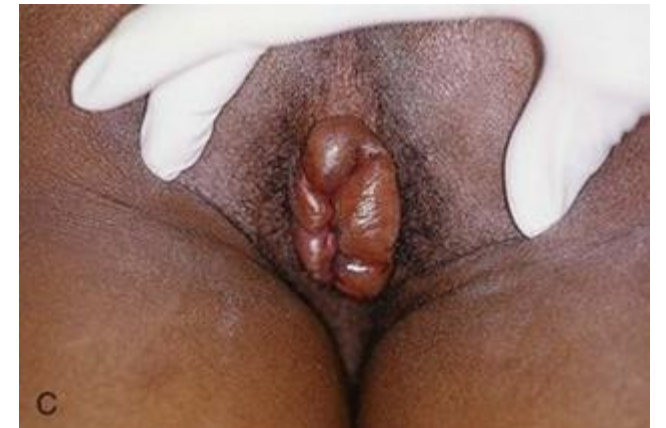

## Case #1 End



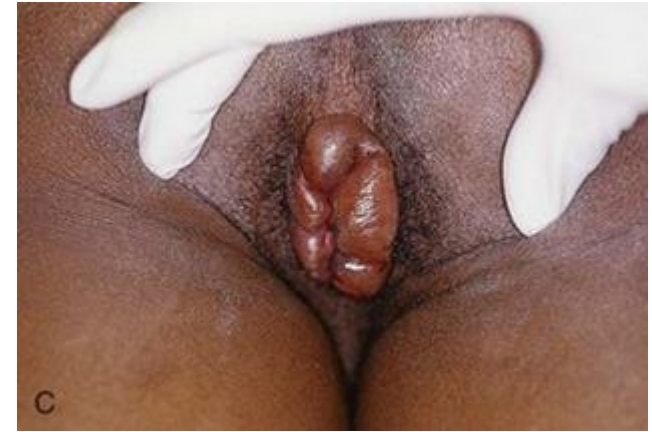

- Pt referred to colorectal surgery for grade III-IV hemorrhoidal disease
- Colorectal Surgery planned for hemorrhoidectomy
- EBM: "Practice Parameters for the Management of Hemorrhoids"
  - *Surgical hemorrhoidectomy reserved for patients who are:*
    - refractory to office procedures
    - unable to tolerate office procedures
    - have large external hemorrhoids
    - *have combined internal and external hemorrhoids with significant prolapse*



# Summary (so far...)

- Anorectal complaints are common in primary care clinics
- Broad differentials for anorectal complaints can be narrowed by careful history taking
- Complete Physical Exam may include digital rectal exam and anoscopy
- Anorectal complaints can be a sign of other medical conditions, so be aware of medical history, identified risk factors and exam findings



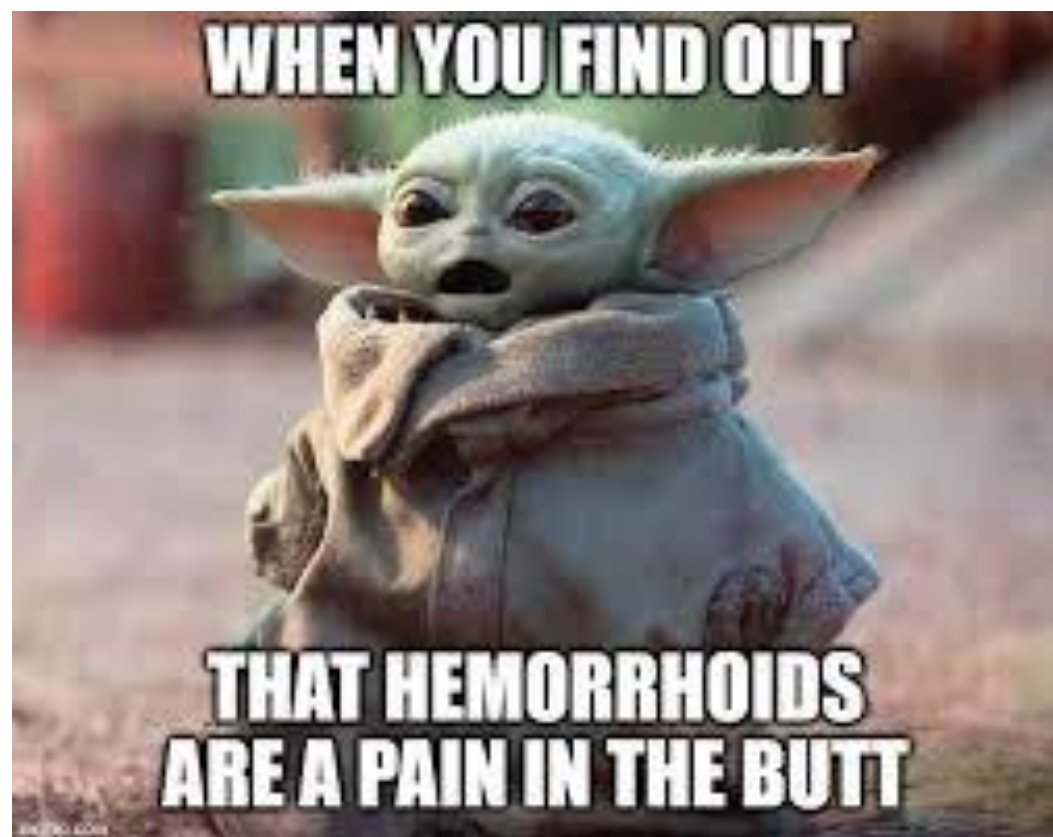

**WHEN YOU FIND OUT**

**THAT HEMORRHOIDS  
ARE A PAIN IN THE BUTT**

## Case #2

CC: Rectal Pressure

HPI: 52y/o M who presents to ED w/ complaint of **rectal pain and pressure w/ BMs and blood in his stool x several weeks**. He also had a 3 week history of **fevers, night sweats**.

PMH: HIV on HAART, vit D deficiency, hyperlipidemia, major depressive disorder

PSH: Negative

Meds: Ritonavir, Atazanavir, Emtricitabine/Tenofovir; 1 week ago, recently started on **doxycycline and s/p IM ceftriaxone for empiric therapy for GC/CT** per PCP concern for rectal infection

## Case #2 (cont)

Fam HX: Noncontributory

Social Hx: Works full time at airport; denies alcohol, IV drug use or substance abuse.  
**Sexually active with men only.**

PEx: Afebrile on admission, vital signs otherwise within normal limits  
Abdomen exam benign  
Rectal exam: DRE and anoscopy were deferred as pt had intense  
pain; **external**  
**exam was significant for tender external mass w/ a small amount of blood**  
1+ B/L LE edema

## Case #2 (cont)

- Work up:
  - CXR
  - DOPPLERS
  - CT PE
  - CT ABD/PEL w/ contrast
  - Colorectal Surgery Consulted

# Anorectal Masses

- Rectal Polyps
- Rectal Prolapse
- Anal/Rectal Abscess
- Condyloma
- Malignancy

# Polyps

- Hyperplastic polyps vs inflammatory pseudopolyps vs adenomatous polyps (neoplastic)
- Biopsy is required to distinguish diagnosis
- If adenomatous, full colonoscopy required to rule out proximal lesions



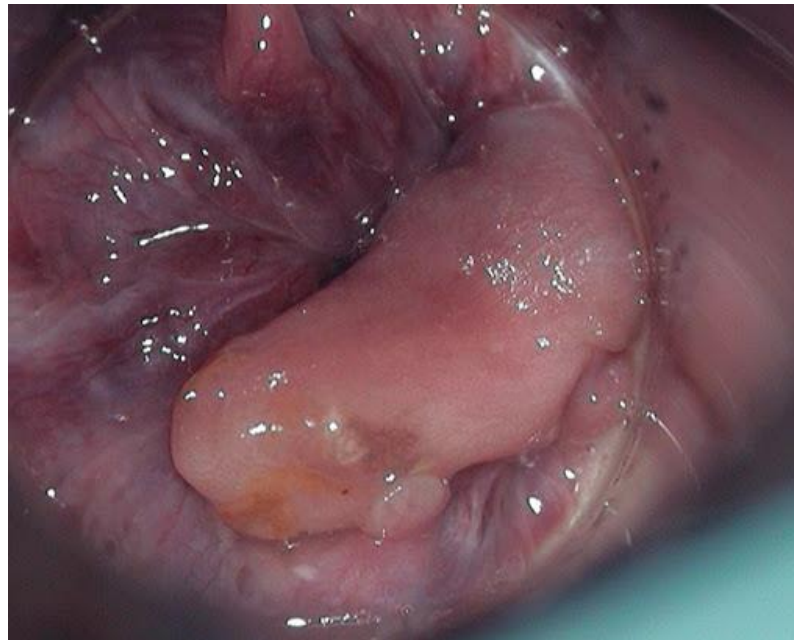

Mucosal Polyps



# Rectal Prolapse

- Mucosal Prolapse vs Full-Thickness Rectal Prolapse (Procidentia)
- Often results in fecal incontinence
- Treatment is surgical
- Look for concomitant rectocele, cystocele or other pelvic organ prolapse

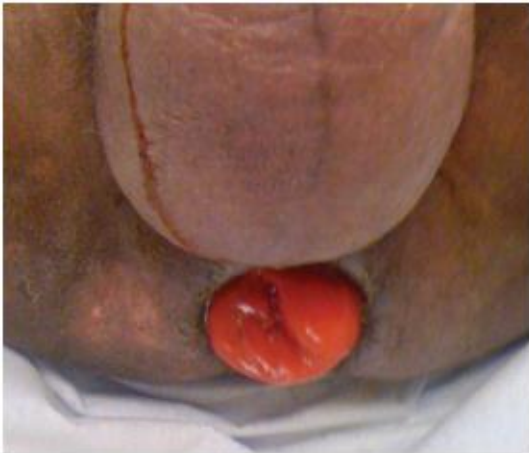

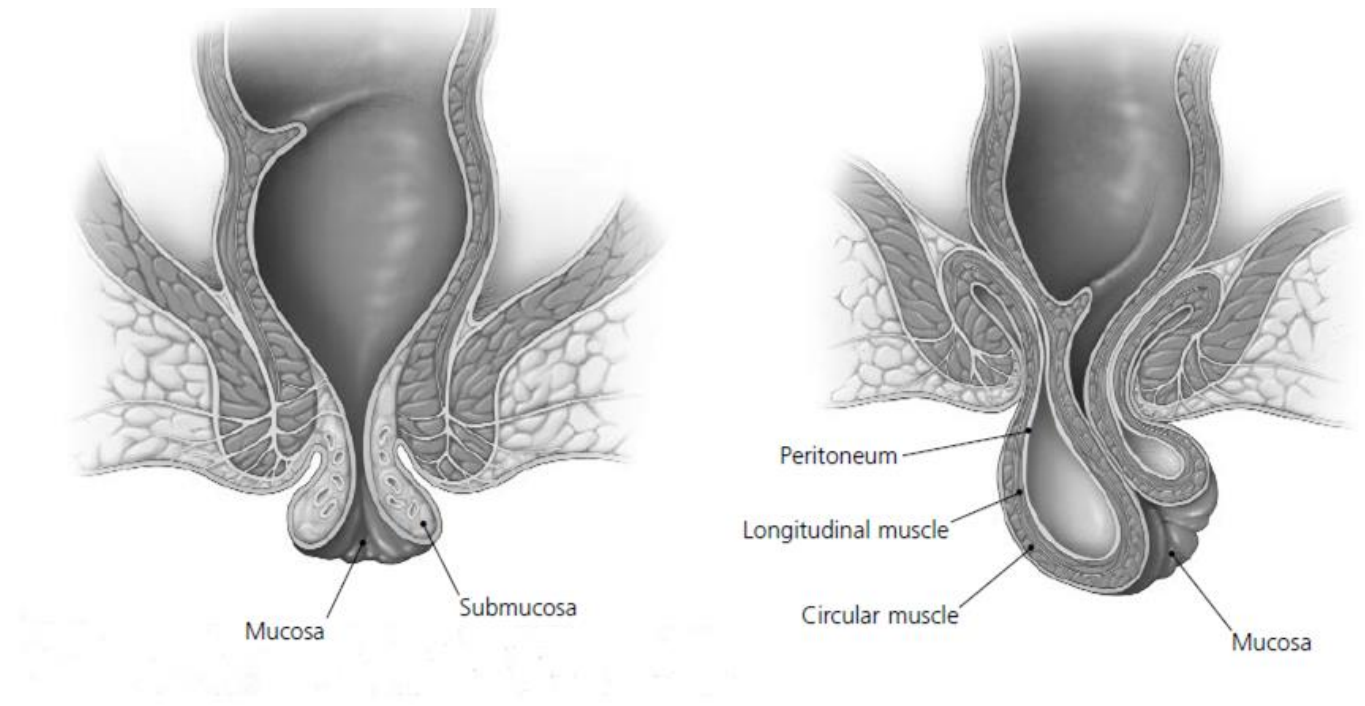

FIGURE 10. Anal mucosal prolapse (*left*) and full-thickness rectal prolapse (*right*).

# Anorectal Abscesses

## Location of anorectal abscesses



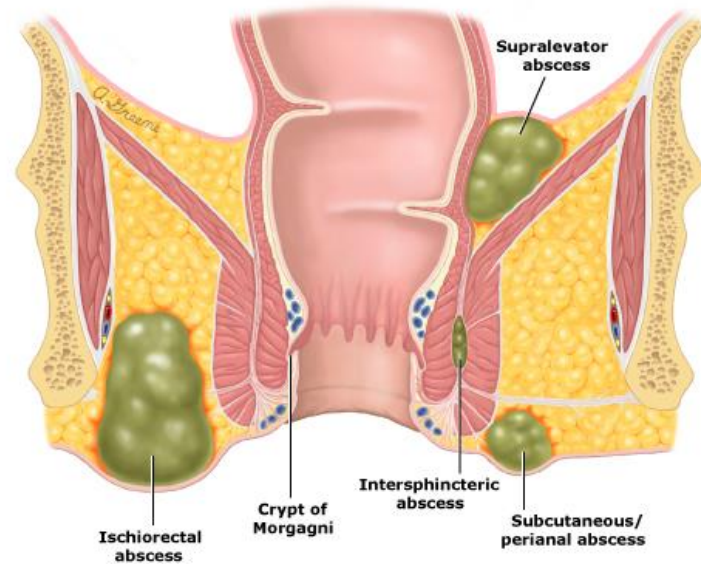

UpToDate®



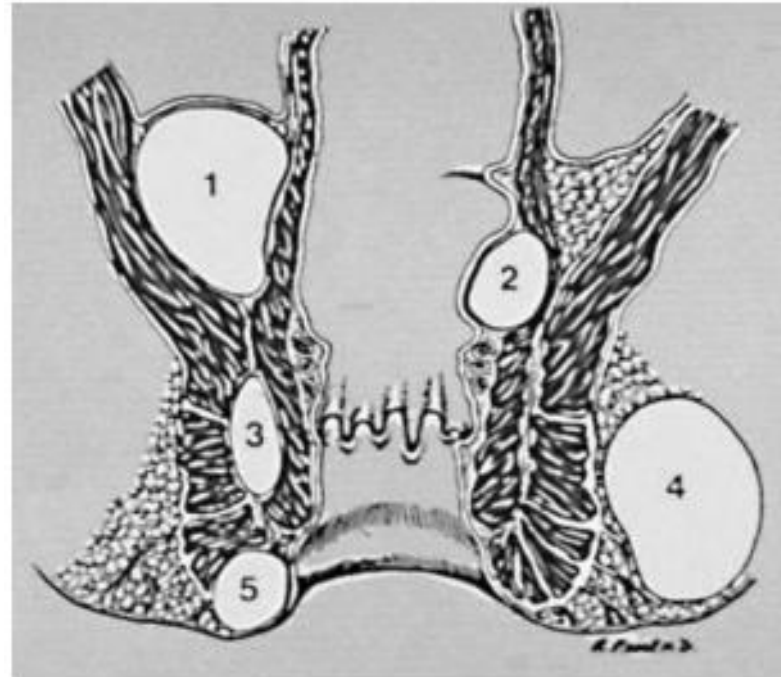

**Figure 2** High abscesses. 1, supralelevator; 2, submucosal/intermuscular. Low abscesses. 3, intersphincteric; 4, ischio-rectal; 5, perianal. (Illustration provided by Russell K. Pearl, M.D., Department of Surgery, University of Illinois at Chicago.)

# Perianal Abscess

**Perianal abscess**



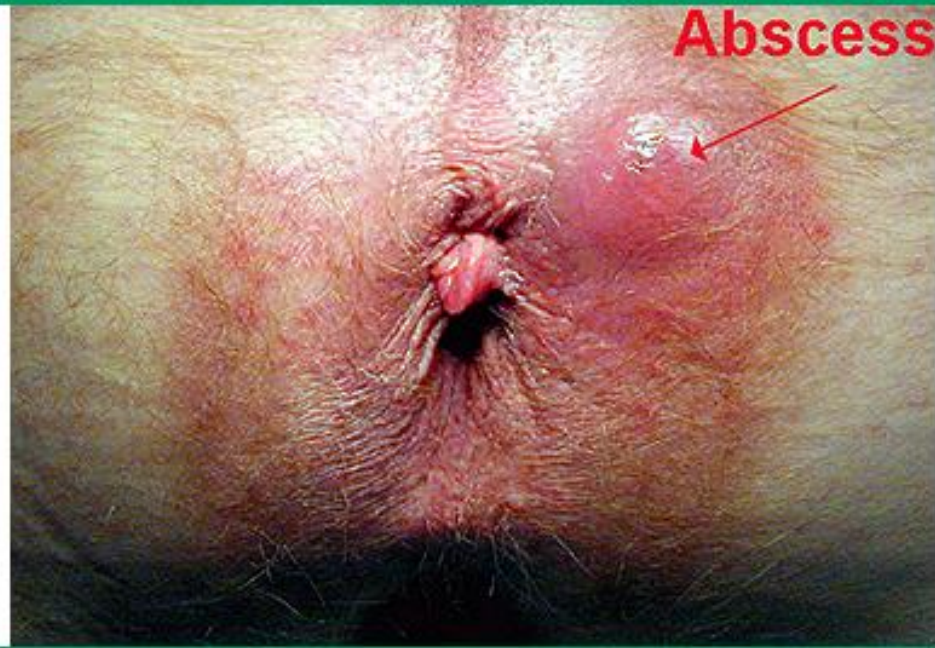

A perianal abscess is apparent as an erythematous, fluctuant bulge with surrounding edema.

*Courtesy of David A Schwartz, MD and Maurits J Wiersema, MD.*

# Other inflammatory conditions: Diverticular Disease, Colitis, Proctitis, etc...

- DDx includes:
  - Infectious (STI related [chlamydia, gonorrhea, syphilis], GI organisms...)
  - Chronic Inflammatory disorders (e.g. Inflammatory Bowel Disease)

## Case #2 (cont)



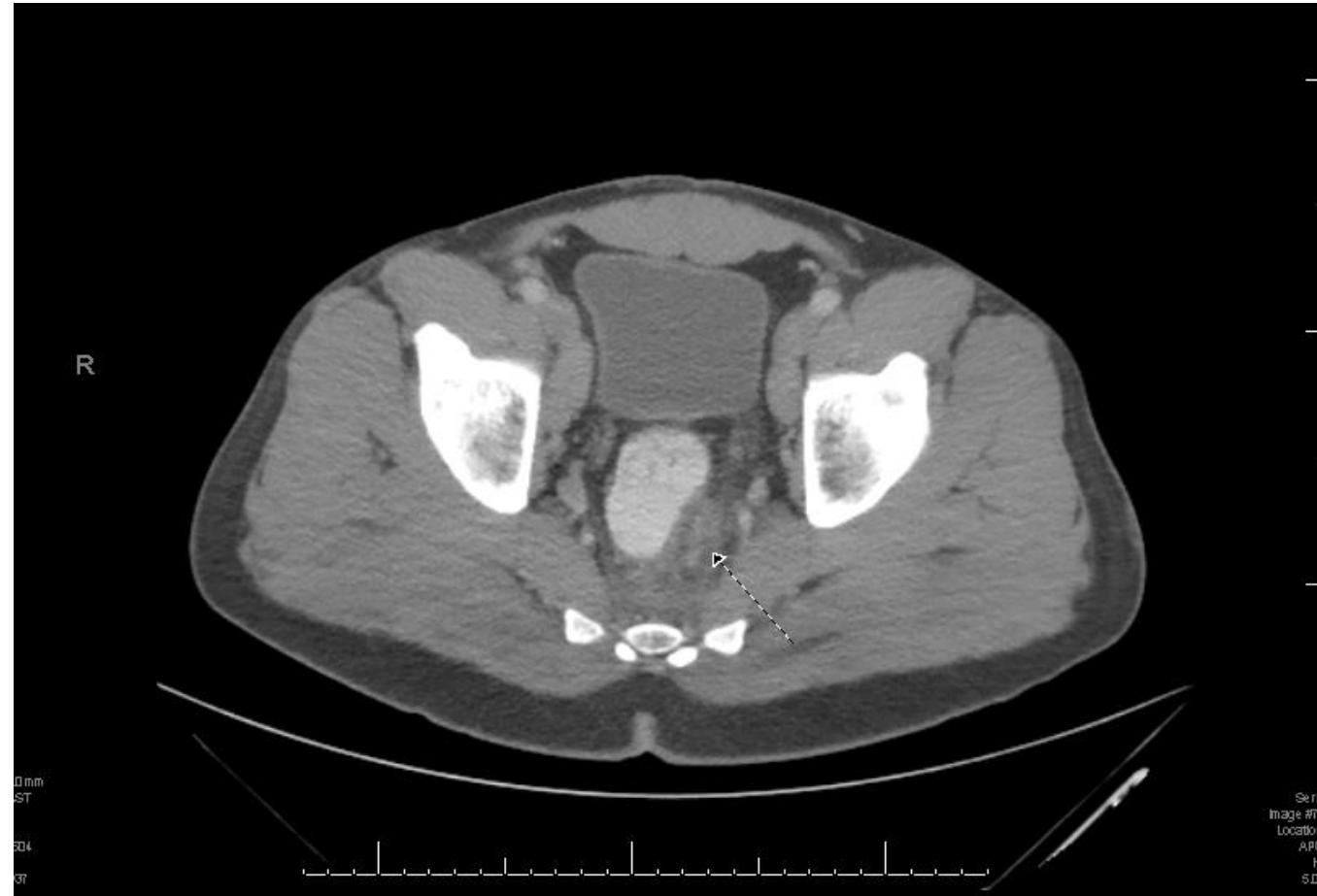

## Case #2 (cont)



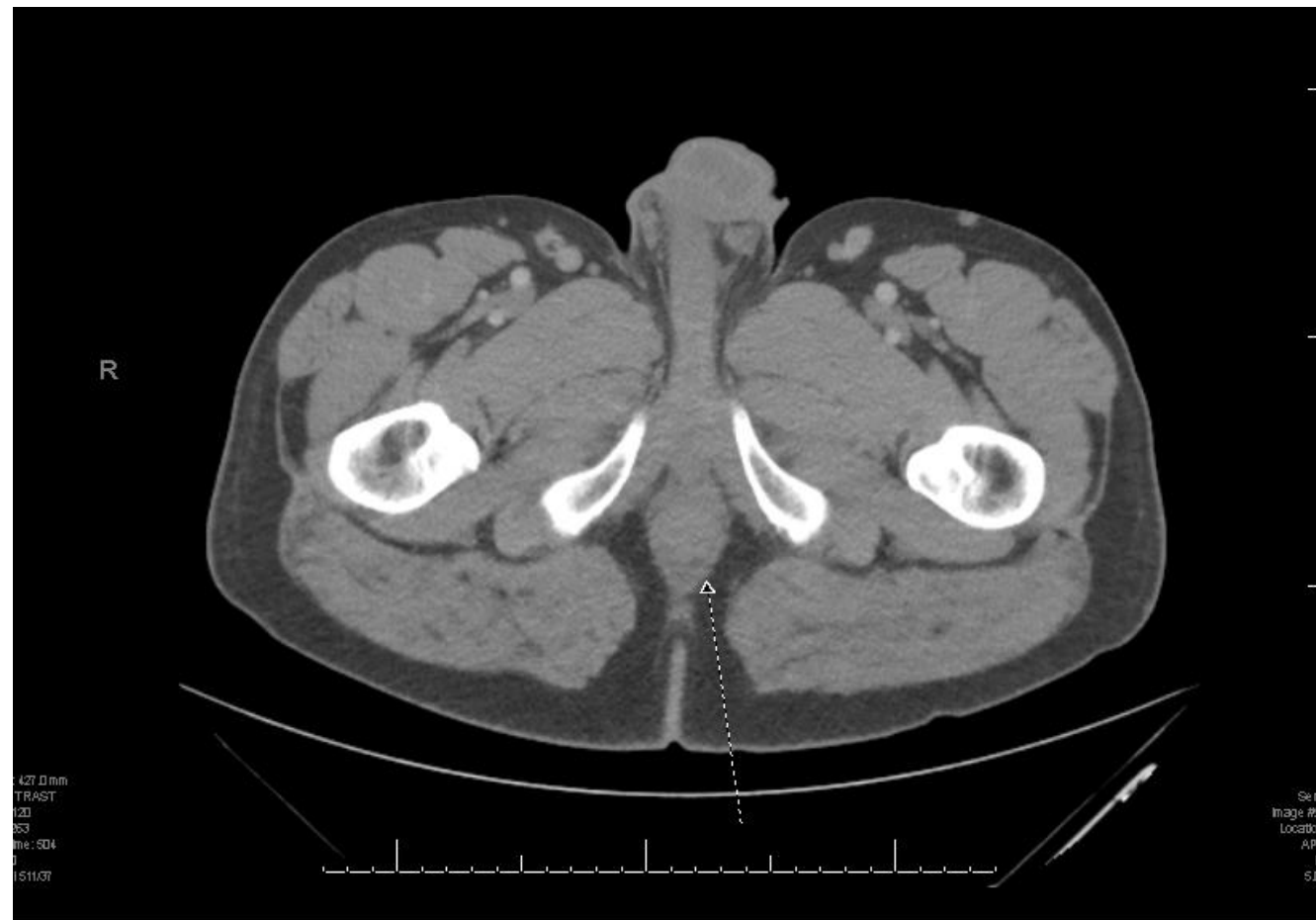

**Amoebic Colitis**

## Case #2 End

- The radiologist called this diagnosis!
  - Recommended we get stool studies to assess for amebiasis...and it was (+)
- Patient was discharged on Flagyl
- On follow up, pt symptoms resolved
- Colonoscopy completed 4 weeks later was a normal study

## Summary from Case #2

- Use specific history and ROS to narrow differential diagnosis
- Must consider Medical History of the patient
  - Pay attention to high-risk patients and patients with significant co-morbidities that can predispose them to specific diagnoses
- In some scenarios, imaging is necessary to solidify a diagnosis



HANG IN  
THERE



## Case #3

CC: Intermittent blood in stool

HPI: 61y/o F presents with complaint of **intermittent bright red blood in stool or when she wipes** and **anal pain**. Dx of hemorrhoids w/ fissure, and initially tried to increase fiber and stool softeners, but still having **symptoms x2 months**. Denies symptoms of straining or constipation. **Nitroglycerin also didn't help for her anal pain**. ROS otherwise negative.

PMH: Arthritis, Attention Deficit Disorder without Hyperactivity, Anxiety, Depression

PSH: Colonoscopy w/ polypectomy 2 years ago (patient reports that pathology was benign); hysterectomy, finger surgery, bunion surgery

## Case #3

Meds:	None
Family Hx:	Breast Ca (mother), Diabetes (paternal), CAD/heart disease
Social Hx:	Denies tobacco, alcohol, drug use
PEx:	Vitals wnl, nml BMI Well appearing woman NAD Abdominal exam benign Rectal exam: inspection of perianal zone w/ acute on chronic anal fissure

## Case #3

What do you do next:

- A.) Rx for hydrocortisone rectal suppository
- B.) Try to get records from prior colonoscopy
- C.) Anoscopy in the office
- D.) Send for colonoscopy
- E.) Referral to colorectal surgery

## Case #3

Case continued:

- pt referred to colorectal surgery given persistence of symptoms and no improvement on “appropriate therapy”
- seen by colorectal 3 weeks later, who did anoscopy under anesthesia. Exam significant for left anterior atypical ulcer, concerning for neoplasm. Biopsy with frozen section collected at that time.

## Case #3

Case continued:

- pt referred to colorectal surgery given persistence of symptoms and no improvement on supposedly appropriate therapy
- seen by colorectal 3 weeks later, who did anoscopy under anesthesia. Exam significant for left anterior atypical ulcer, concerning for neoplasm. Biopsy with frozen section collected at that time.
- Frozen section concerning for cloacogenic carcinoma.
- Final pathology: *anal cancer tumor; glandular mucosa showing a focus of infiltrating poorly differentiated squamous cell carcinoma*

# Anal Cancer

- Anal cancer is fairly uncommon, and accounts for about 1-2% of cancers affecting the intestinal tract
- Have a high index of suspicion in patients not responding to “appropriate therapy”
- Be particularly attentive in specific high-risk groups
- Anal cancer, like cervical cancer, is potentially preventable.
  - Screening and treating precursor lesions such as high-grade AIN may lead to a reduction in the incidence of anal cancer.

# AIN

## Squamous intraepithelial lesions

### Spectrum of HPV disease



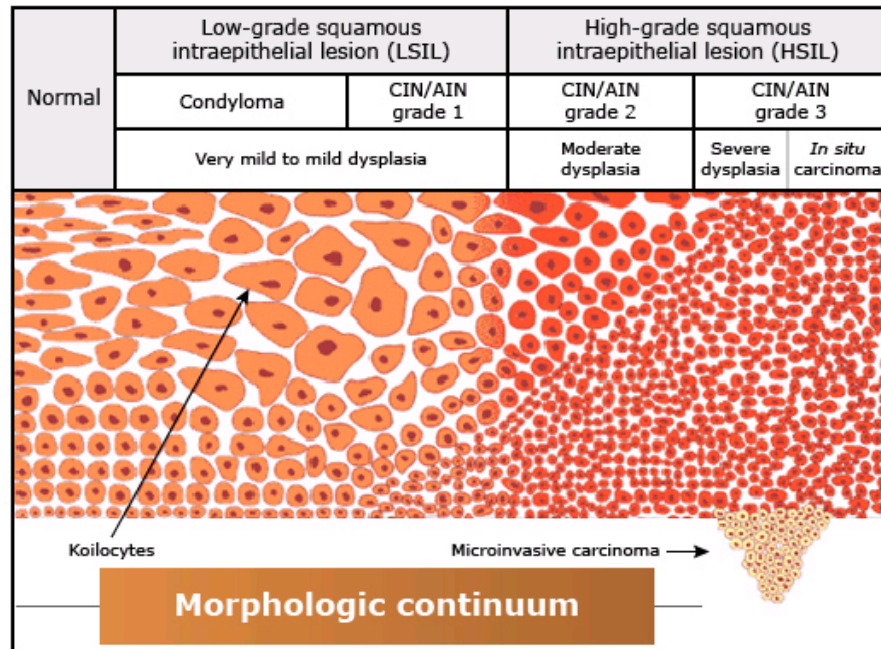

CIN: cervical intraepithelial neoplasia; AIN: anal intraepithelial neoplasia.  
Adapted from: Bonnez W. Papilloma virus. In: Clinical Virology, Richman DD, Whitley RJ, Hayden FG (Eds), 3rd Edition, ASM Press, Washington DC 2009, page 623.

## Anal squamous intraepithelia neoplasia



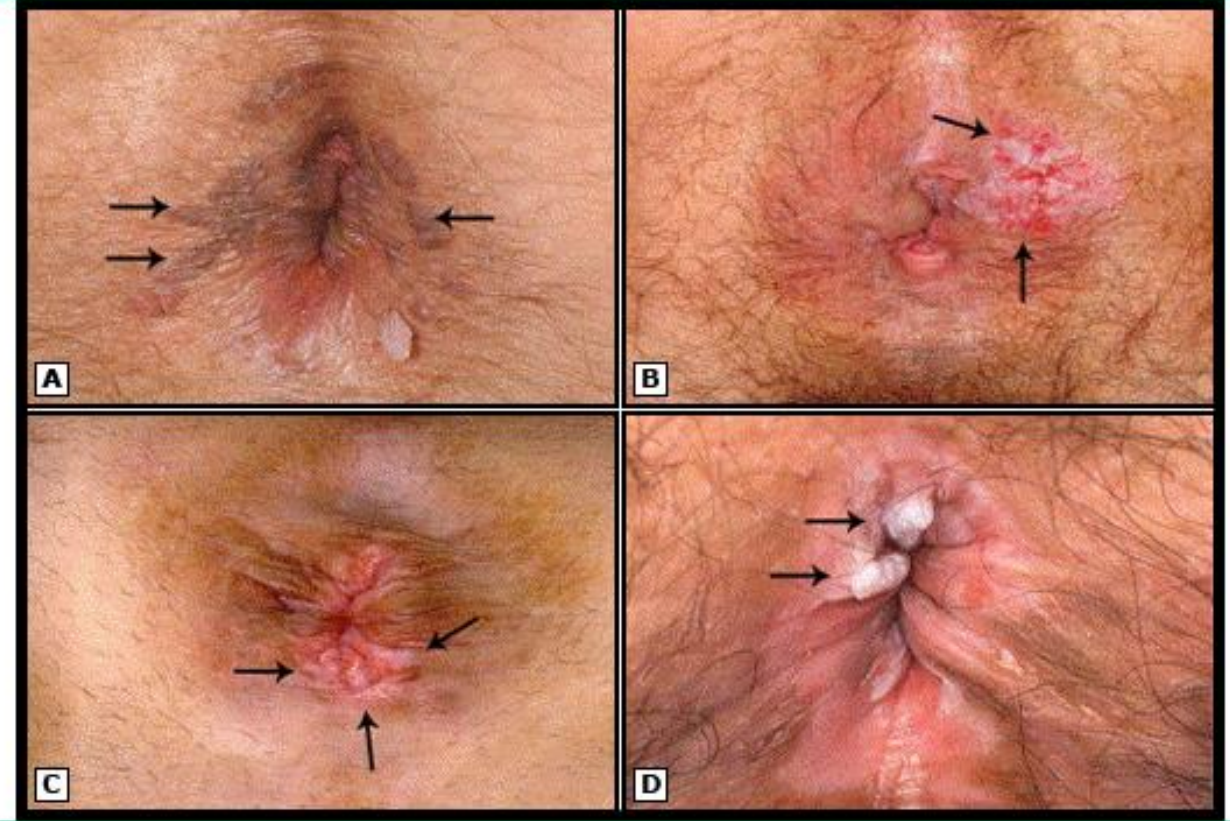

- (A) Bowenoid anal intraepithelial neoplasia.
- (B) Erythroplakic anal intraepithelial neoplasia.
- (C) Leukoplakic anal intraepithelial neoplasia.
- (D) Verrucous anal intraepithelial neoplasia.

Reproduced with permission from: Kreuter A, Brockmeyer NH, Hochdorfer B, et al. Clinical spectrum and virologic characteristics of anal intraepithelial neoplasia in HIV. *J Am Acad Dermatol* 2005; 52:603. Copyright © 2005 The American Academy of Dermatology.



# High Risk Conditions

## **Populations at increased risk of anal cancer**

HIV-positive men and women
Men who have sex with men
Iatrogenic immunosuppression (eg, solid organ transplant recipients, long term oral corticosteroids)
Women with a history of high-grade cervical, vulvar, vaginal dysplasia or cancer
Individuals with a history of anal warts

# Case #3

Follow up:

- pt referred given persistence of symptoms and now improvement on supposedly appropriate therapy
- pt seen by colorectal 3 weeks later, who did anoscopy under anesthesia. Exam significant for Left anterior atypical ulcer, concerning for neoplasm. Biopsy with frozen section collected.
- Frozen section concerning for cloacogenic carcinoma.
- Final pathology: anal cancer tumor; glandular mucosa showing a focus of infiltrating poorly differentiated squamous cell carcinoma
- **Staging: cT2N0M0, stage II**
- **Port placed for patient to receive chemo (5FU and mitocycin C) and started radiation**
- **4 months s/p therapy, imaging w/o evidence of previously seen anal mass; postradiation changes**
- **rectal pain and bleeding improved**

## Case #3 Summary

- Research conducted during the last decades has shown that HPV related disease is more closely related to genital rather than to gastrointestinal malignancies
- As many cases of anal cancer occur in identifiable high-risk populations, targeting these populations for screening may be cost-effective
  - Such populations include MSM, HIV+, and Immunocompetent women w/ CIN, VIN or vaginal intraepithelial neoplasia
  - However, there are no current national guidelines formally supporting screening
- HPV vaccines can significantly decrease the incidence of infection with the HPV types associated with cervical and anal neoplasia! Vaccinate!

# Summary

- Anorectal complaints are common in the primary care setting
- The differential diagnosis can be broad, but effectively narrowed by performing a thorough history and physical exam
- Family Physicians can and should perform DRE and anoscopy
- Once cancer is ruled out, approximately 90% of anorectal complaints can be managed in the primary care physician's office
- Have a high index of suspicion in patients not responding to "appropriate therapy"
- It is important to recognize patient-specific risk factors that may place them at higher risk for malignant disease
- In certain populations, screening for anal cancer may be beneficial and there is a role for primary prevention through vaccination w/ HPV vaccine



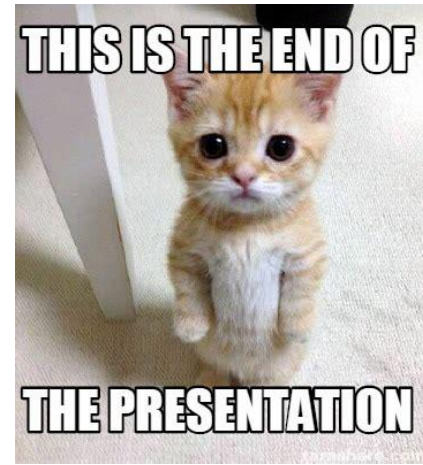

“Evaluation and Management of Common Anorectal Conditions”

QUESTIONS?



# References

- Abcarian, Herand. "Anorectal Infection: Abscess-Fistula." *Clinics in Colon and Rectal Surgery* 24.01 (2011): 014-21..
- Breen, Elizabeth, and Ronald Bleday. "Perianal Abscess: Clinical Manifestations, Diagnosis, Treatment." *Uptodate*.
- Breen, Elizabeth, and Ronald Bleday. "Anal fissure: Clinical manifestations, diagnosis, prevention." *Uptodate*.
- "Chapter 2. Evaluation Tools." McGraw-Hill Manual: Colorectal Surgery Ed. Andreas M. Kaiser. New York, NY: McGraw-Hill, 2009, <http://accesssurgery.mhmedical.com/content.aspx?bookid=425&sectionid=39889015>.
- Cohee, Mark W, et al. "Benign Anorectal Conditions: Evaluation and Management." *American Family Physician*, vol. 101, no. 1, 1 Jan. 2020, pp. 24-33.
- Fargo, Matthew V, and Kelly M Latimer. "Evaluation and Management of Common Anorectal Conditions." *American Family Physician*, vol. 85, no. 6, 15 Mar. 2012, pp. 624-630.
- Ferguson, Martha A. "Office Evaluation of Rectal Bleeding." *Clinics in Colon and Rectal Surgery* 18.04 (2005): 249-54.
- High Resolution Anoscopy Atlas <http://www.anoscopyhighresolution.com>
- Howard, Kirsten. "The Cost-effectiveness of Screening for Anal Cancer in Men Who Have Sex with Men: A Systematic Review." *Sexual Health* 9.6 (2012): 610.
- Palefsky, Joel M., and Ross D. Cranston. "Anal Squamous Intraepithelial Lesions: Diagnosis, Screening, Prevention, and Treatment." *Uptodate*.
- Pfenninger, et al. "Common Anorectal Conditions: Part I. Symptoms and Complaints" *American Family Physician*, vol. 65, no. 12, 15 June 2001, pp. 2391-2398
- Pfenninger, et al. "Common Anorectal Conditions: Part II. Lesions." *American Family Physician*, vol. 64, no. 1, 1 July 2001, pp. 77-88
- Rajab, T. K., et al. (2018). "Digital Rectal Examination and Anoscopy." *New England Journal of Medicine* 378(22): e30.
- "Rectal Exam." Rectal Exam | Stanford Medicine 25 | Stanford Medicine, <http://stanfordmedicine25.stanford.edu/the25/rectal.html>.
- Rivadeneira, David E., Scott R. Steele, Charles Ternent, Sridhar Chalasani, W. Donald Buie, and Janice L. Rafferty. "Practice Parameters for the Management of Hemorrhoids (Revised 2010)." *Diseases of the Colon & Rectum* 54.9 (2011): 1059-064. Web.
- Russell, Marcia M., and Clifford Y. Ko. "Expert Commentaries: Management of Hemorrhoids: Mainstay of Treatment Remains Diet Modification and Office-Based Procedures." *National Guideline Clearinghouse*. <<http://www.guideline.gov/expert/expert-commentary.aspx?id=37828>>
- Tatti, Silvio, Veronica Suzuki, Laura Fleider, Veronica Maldonado, Ricardo Caruso, and Maria De Los Angeles Tinnirello. "Anal Intraepithelial Lesions in Women With Human Papillomavirus-Related Disease." *Journal of Lower Genital Tract Disease* 16.4 (2012): 454-59.
- Wilcox, C Mel, MD. "Evaluation of the HIV-infected Patient with Anorectal Symptoms." *Uptodate*.

