

University of Massachusetts Medical School

eScholarship@UMMS

PEER Liberia Project

UMass Medical School Collaborations in Liberia

2020-10-29

Introduction to Normal and Abnormal Fetal Anatomy

Brian Loe

RAD-AID

Let us know how access to this document benefits you.

Follow this and additional works at: https://escholarship.umassmed.edu/liberia_peer



Part of the Analytical, Diagnostic and Therapeutic Techniques and Equipment Commons, Anatomy Commons, Family Medicine Commons, Maternal and Child Health Commons, Medical Education Commons, and the Radiology Commons

Repository Citation

Loe B. (2020). Introduction to Normal and Abnormal Fetal Anatomy. PEER Liberia Project. <https://doi.org/10.13028/8fh8-zr39>. Retrieved from https://escholarship.umassmed.edu/liberia_peer/58

This material is brought to you by eScholarship@UMMS. It has been accepted for inclusion in PEER Liberia Project by an authorized administrator of eScholarship@UMMS. For more information, please contact Lisa.Palmer@umassmed.edu.

Introduction to Normal and Abnormal Fetal Anatomy

Brian Loe, MD FRCP(C)
RAD-AID

Adapted from ISUOG Basic training lecture

Learning Objective

At the end of the lecture you will be able to:

- Compare the differences between the ultrasound appearances of normal fetal anatomy and of the more common structural fetal abnormalities.

Key Questions

- Which abnormalities can be excluded by obtaining normal HC and AC sections in the 2nd or 3rd trimester fetus?
- What are principal differences in ultrasound appearances between a structurally normal fetus and a fetus with open spina bifida?
- How can the AC section be used to exclude the most common abdominal wall and gastrointestinal defects?
- What are the typical ultrasound features of lower urinary tract obstruction?

Key Anatomic Planes



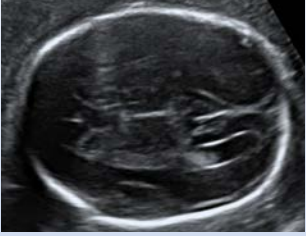

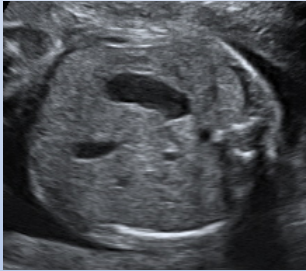

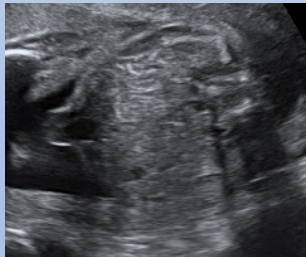

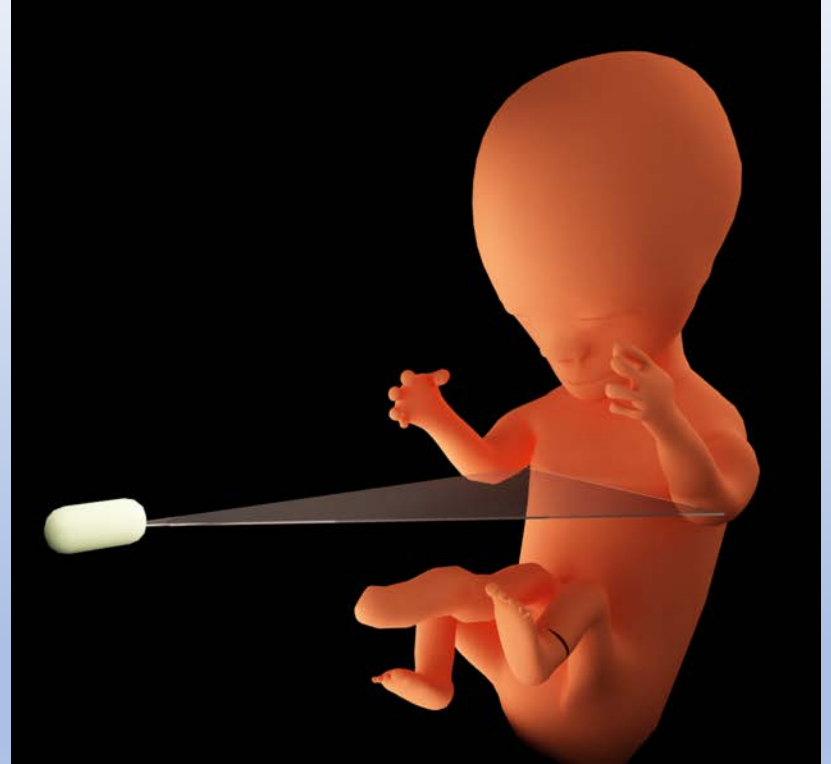

Scanning Planes



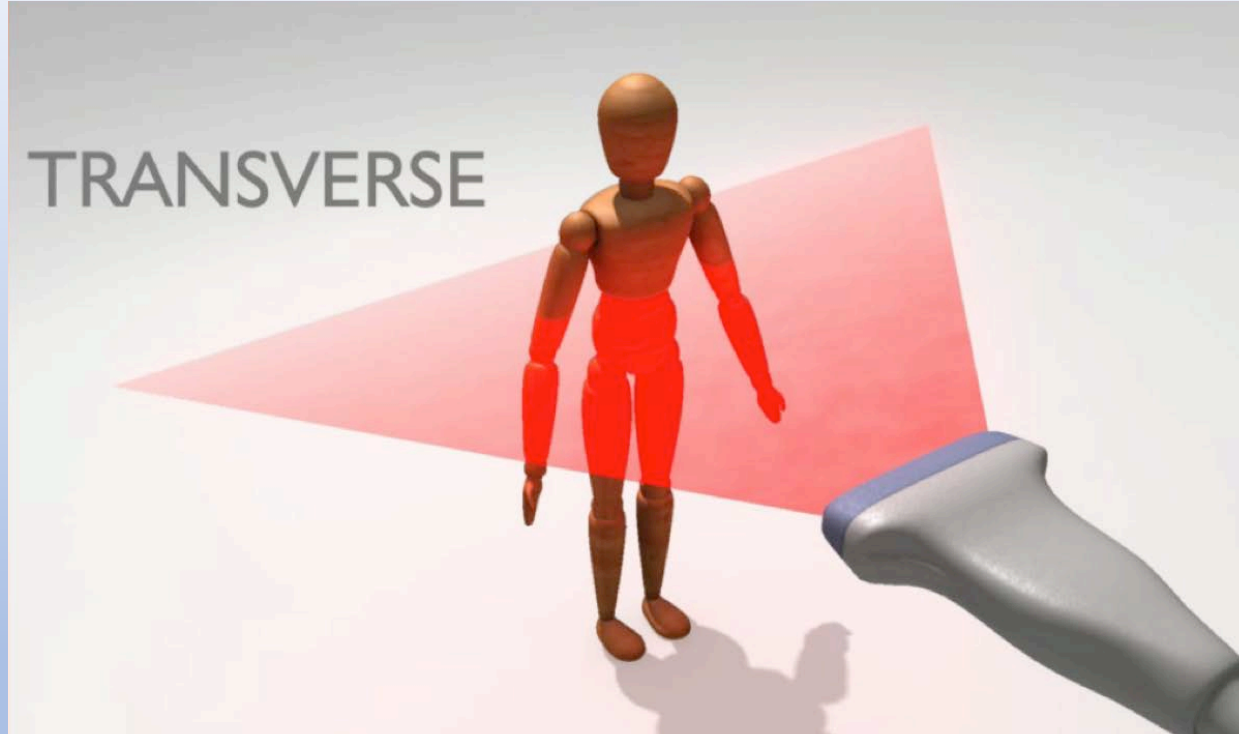

Scanning Planes



Scanning Planes

Image Orientation

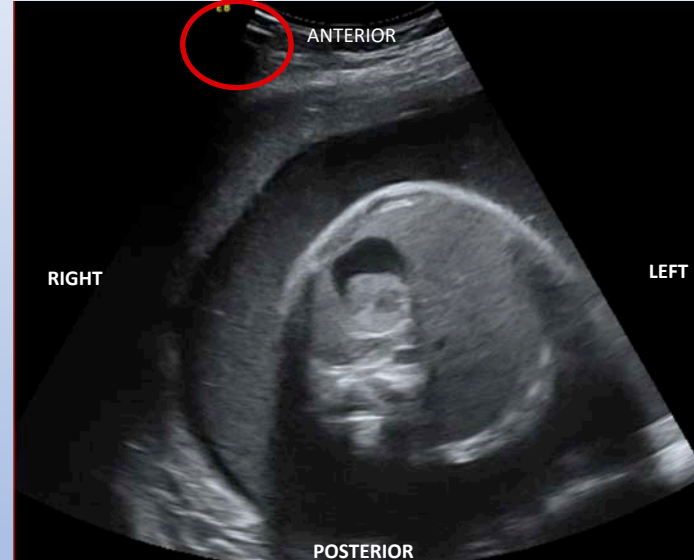

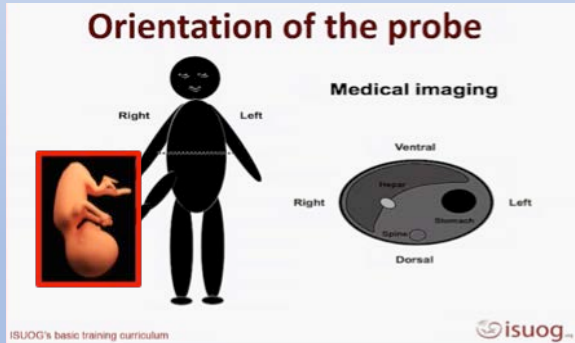

Image Orientation



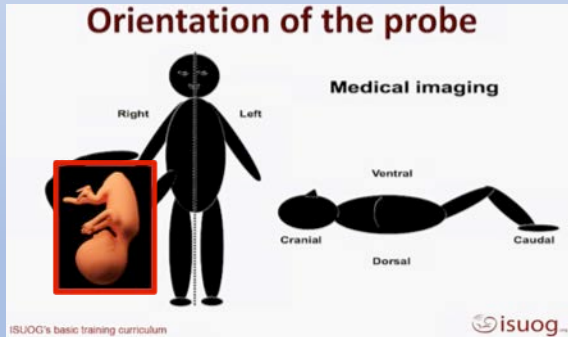

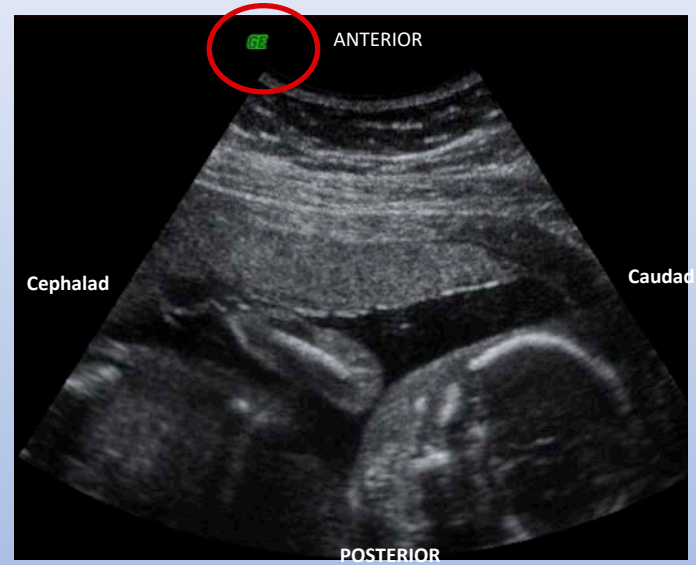

Determining Fetal Lie

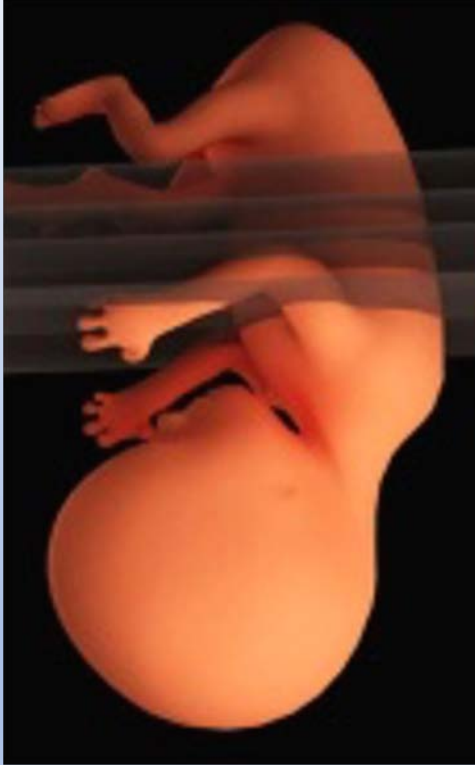

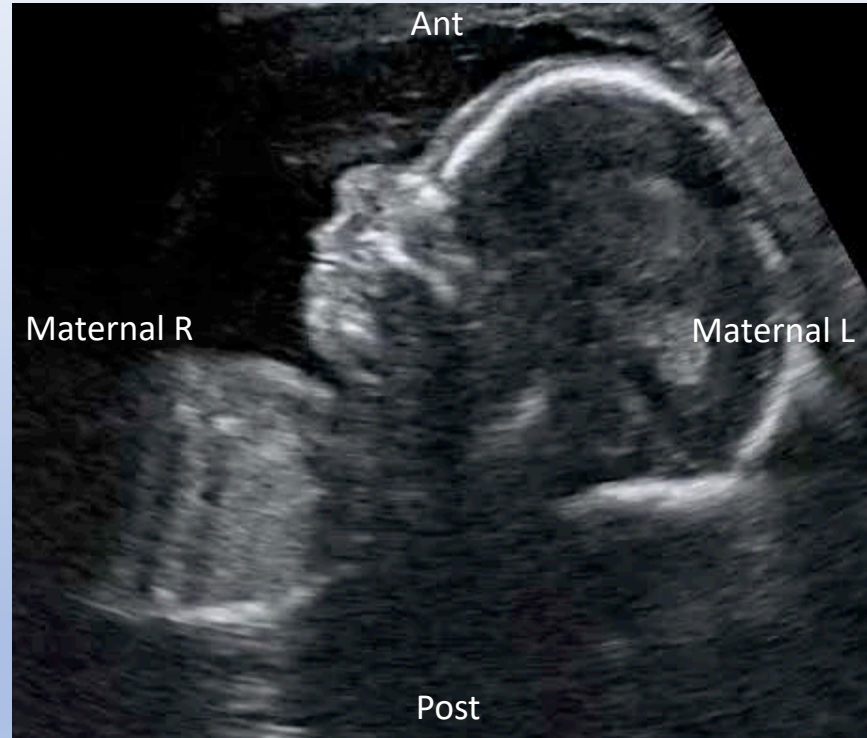

Key Features of HC Section



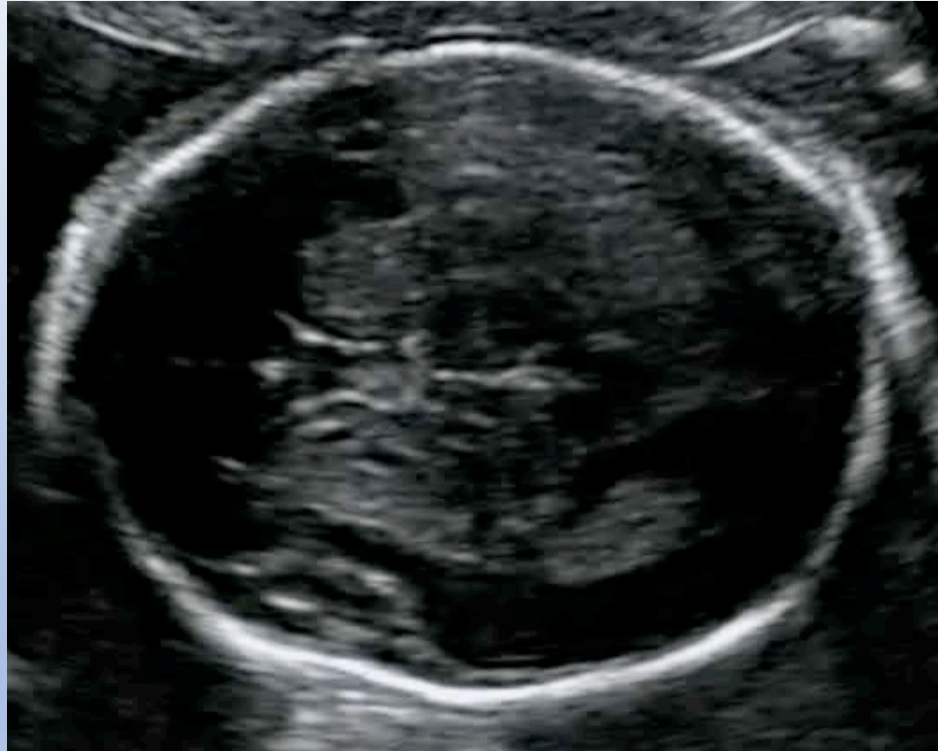

Key Features of HC Section

1. Midline (**falx** cerebri)
2. **Cavum septum pellucidum**
3. Rugby football shape, rounded back, more pointed at front
4. Skull contour regular
5. **Posterior horn** <10.0mm
6. **Anterior horn(s)** slit-like



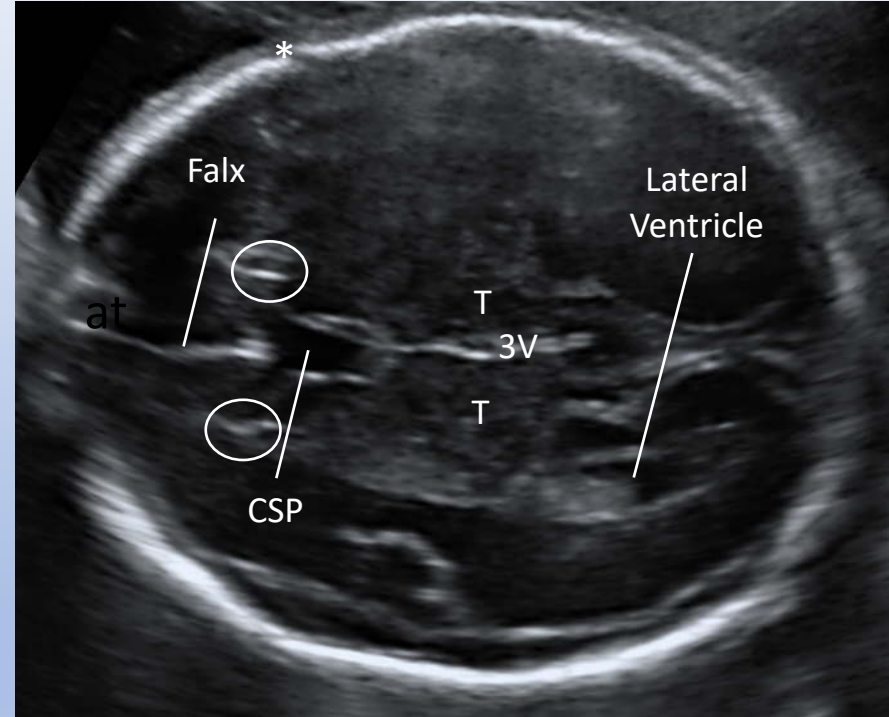

Measure BPD & HC



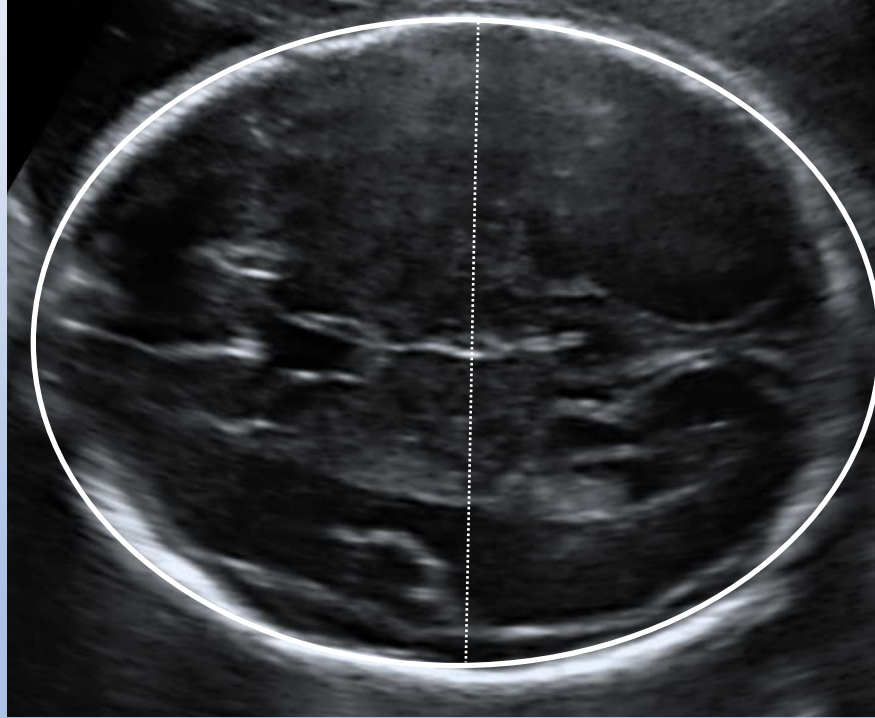

Posterior Fossa



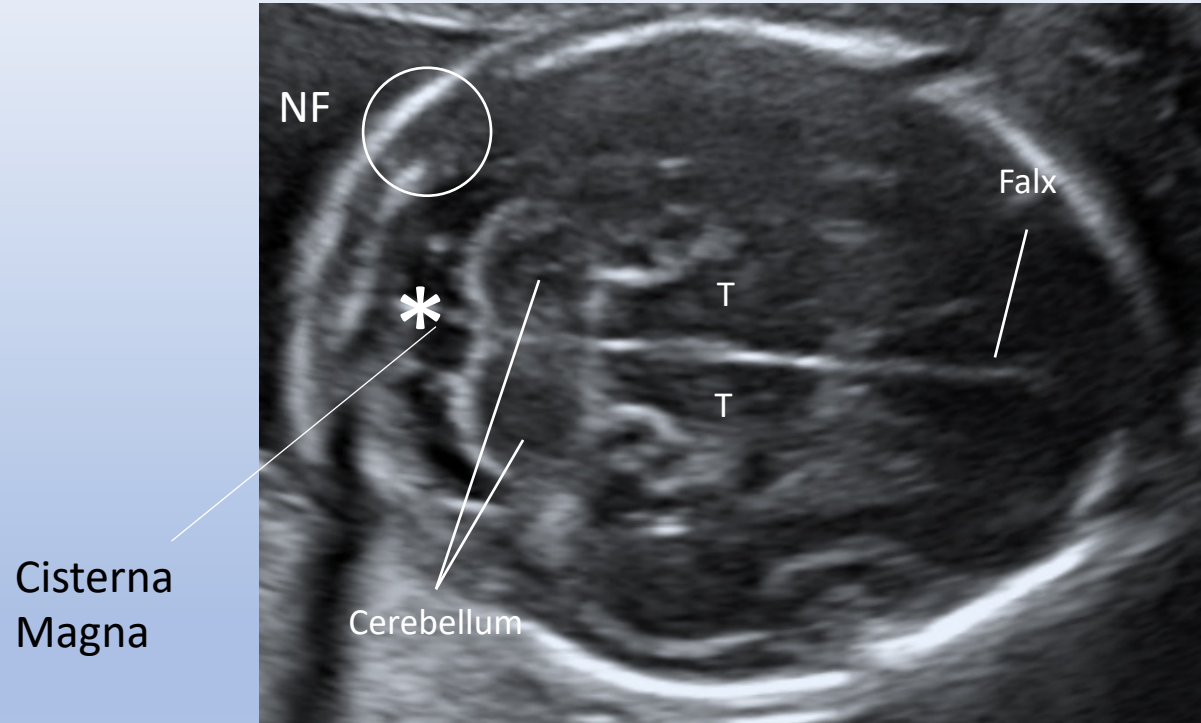

Posterior Fossa Optimal Imaging Plane



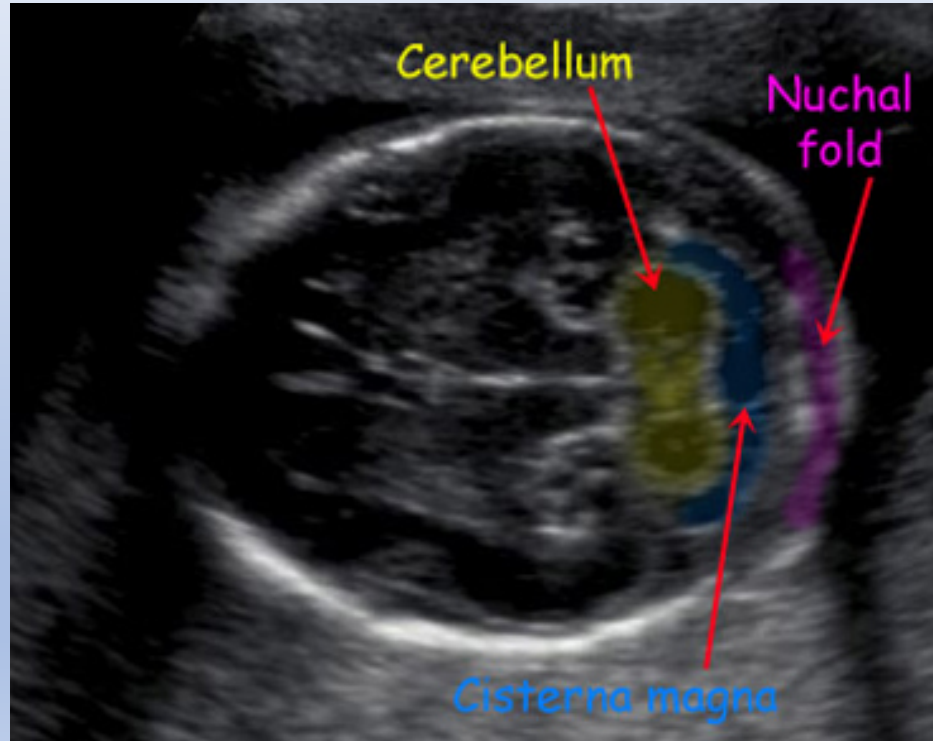

Key Features of AC Section



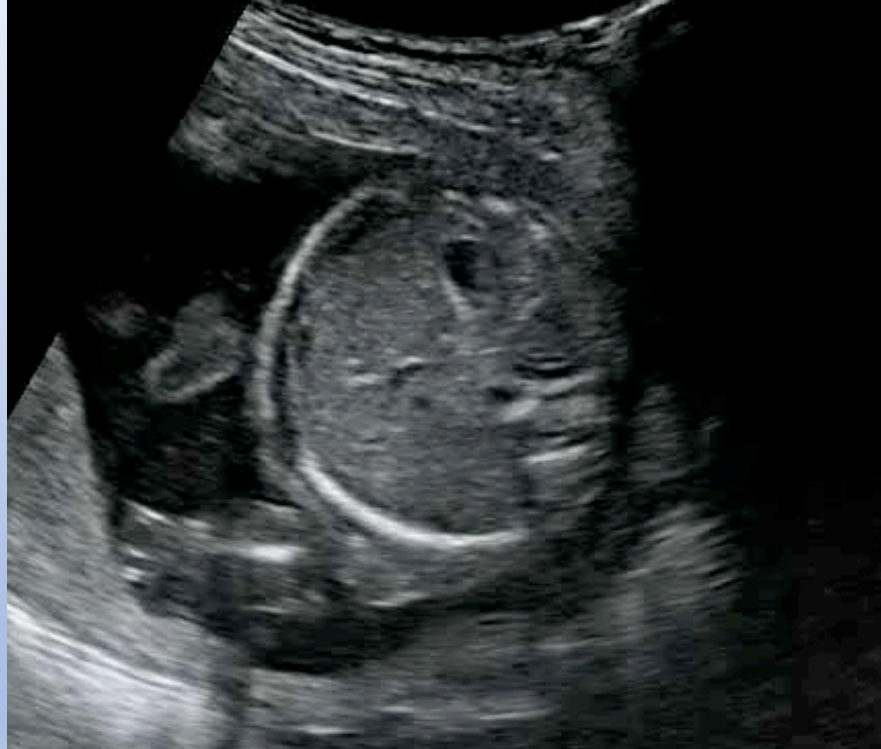

Key Features of AC Section

1. Short length of **umbilical vein**, spine
2. Single **stomach** 'bubble', on left side
3. Remaining echotexture homogeneous
4. (Gall bladder to right of UV)
5. No fetal kidneys seen in this plane

opposite

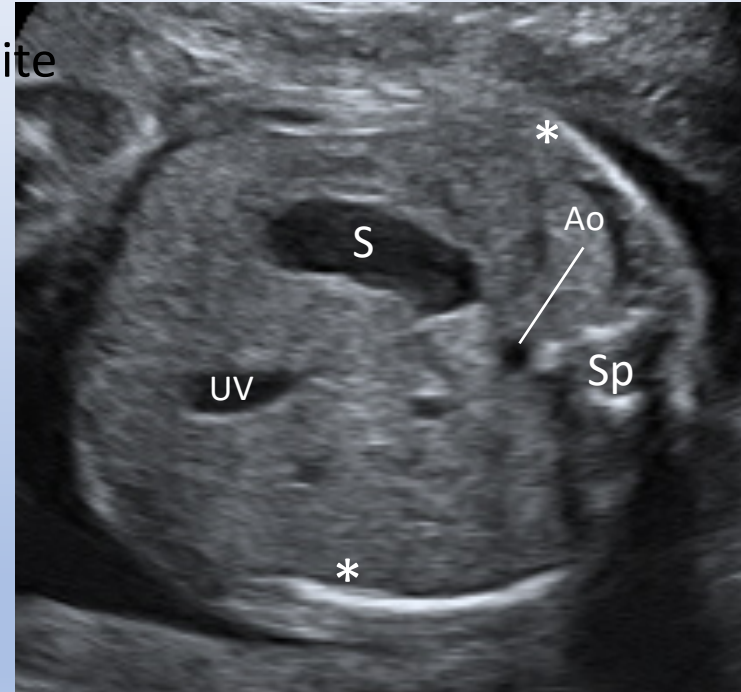

Measure AC

- Stomach
- Umbilical Vein
- True cross section of spine – 3 ossification centers



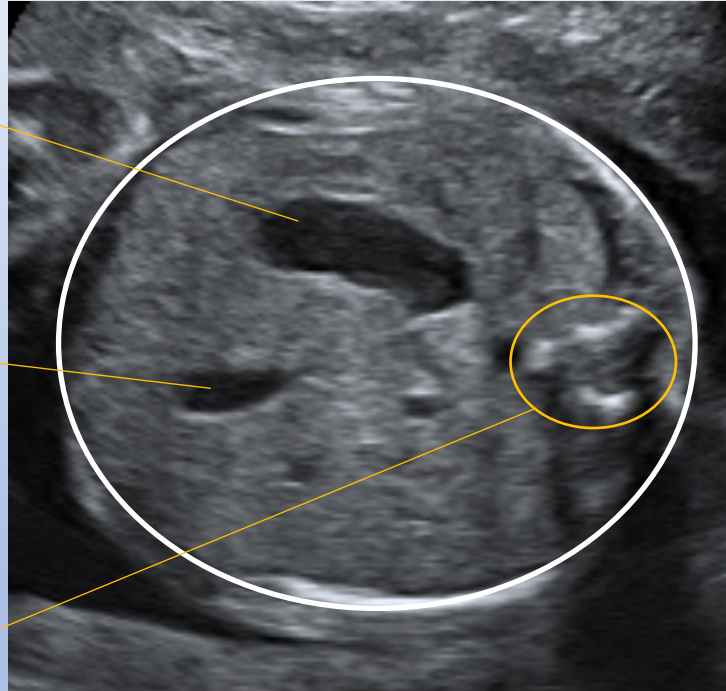

Establishing Situs



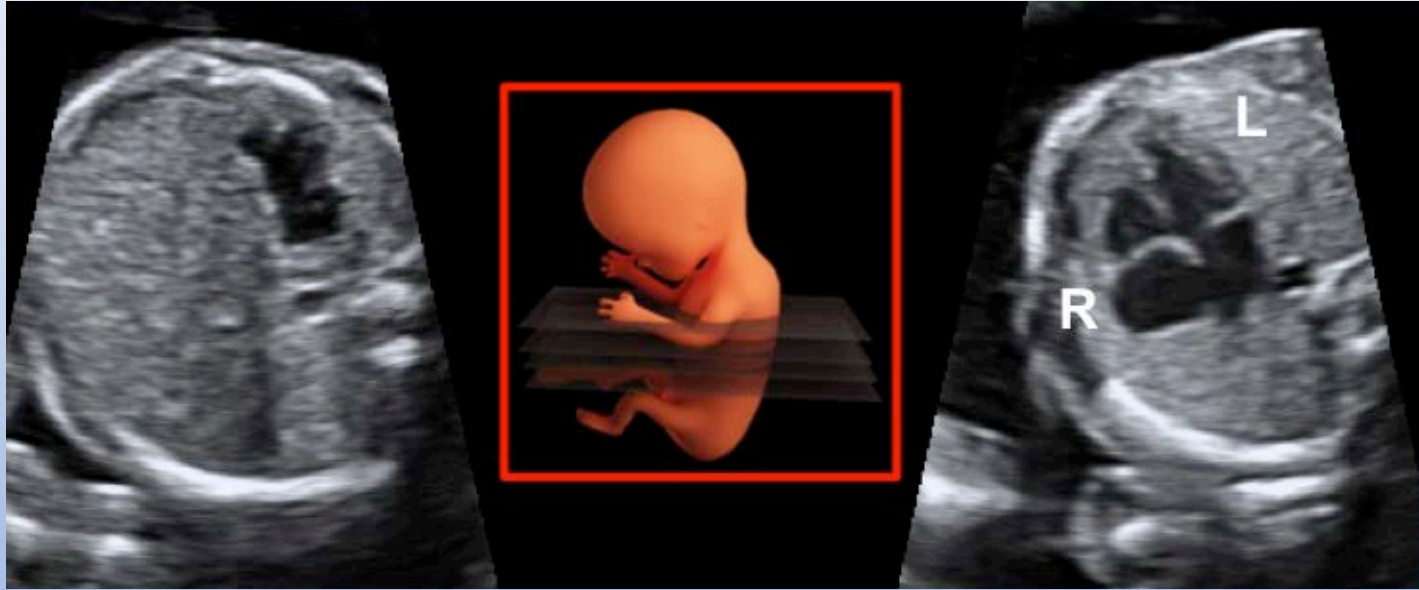

Establishing Situs



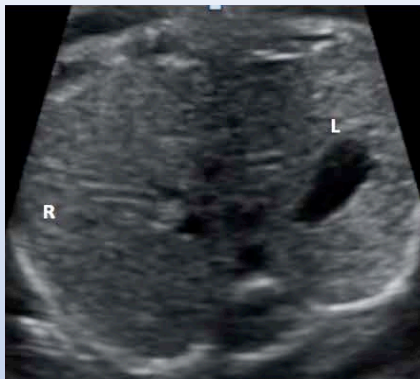

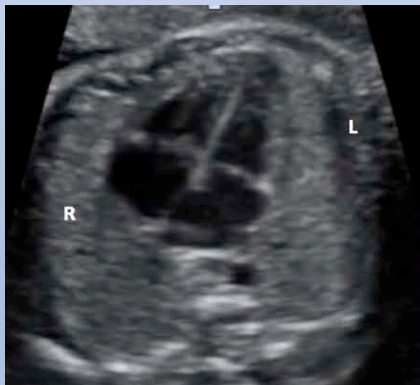

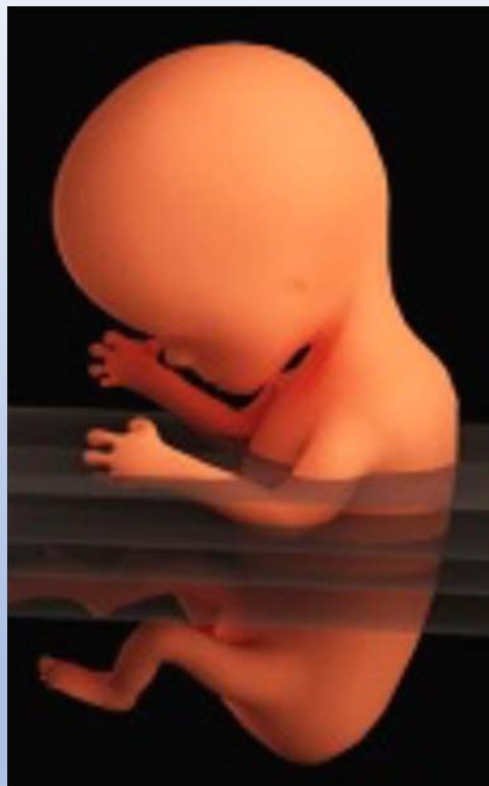

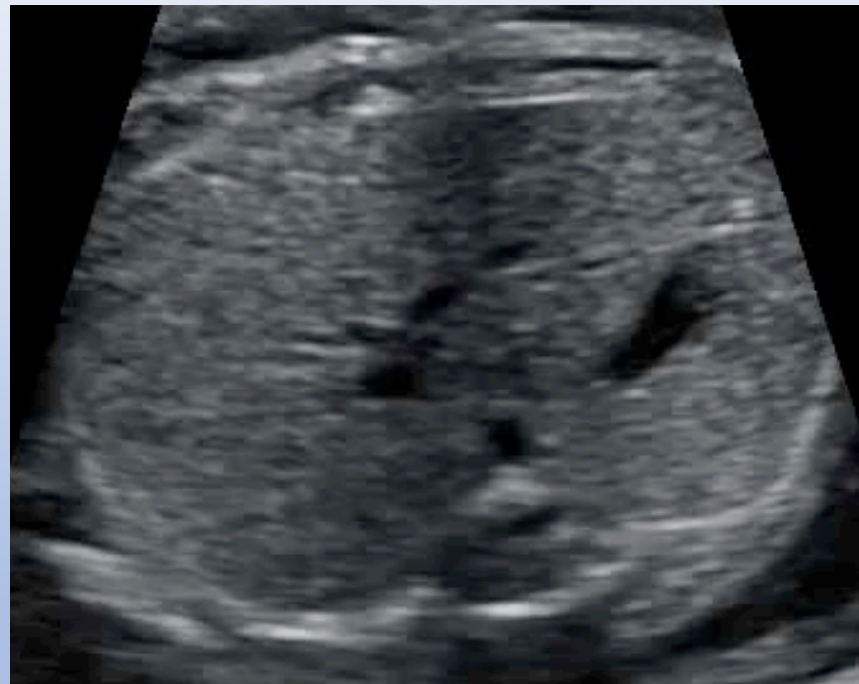

First Establish Fetal Position



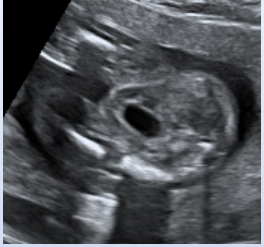

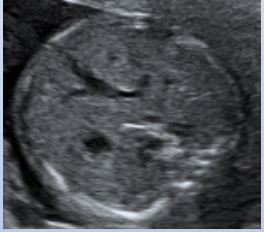

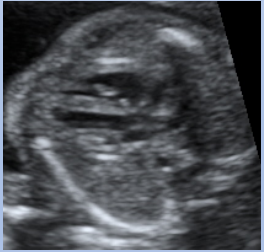

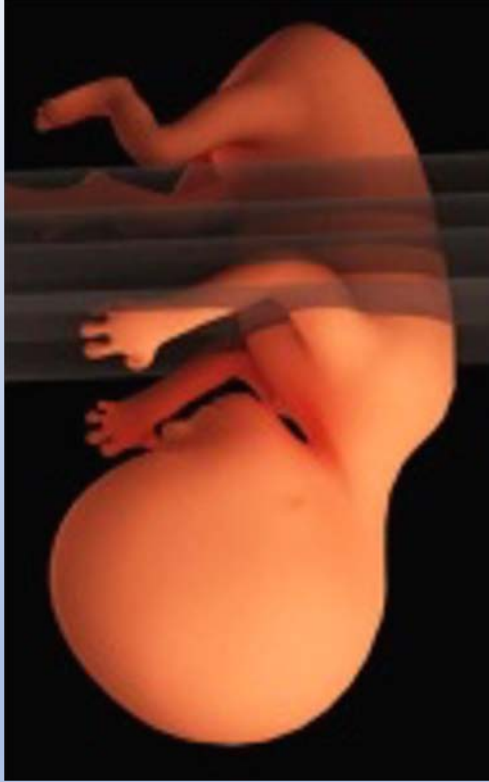

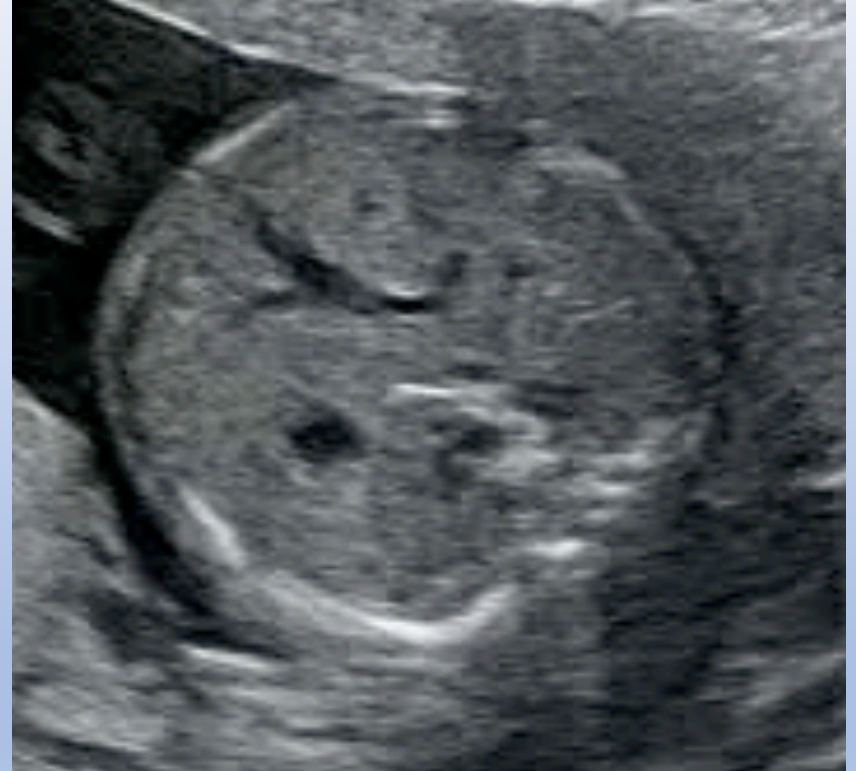

4 Chamber View

- **Easy** view to obtain
- **No specialized skill** needed
- Obtainable in **all fetal positions**
- Rules **out 60% CHD**
- Easy **slide up from AC** with full rib
- **Starting point** for the sweep

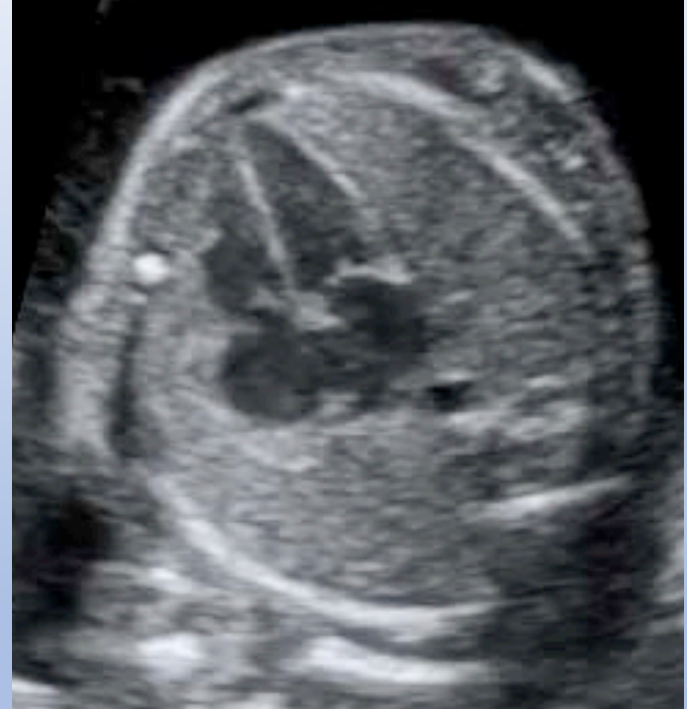

4 Chamber View – Normal Appearance

- **Right ventricle** is the most anterior, below the sternum
- **Left atrium** is closest to the spine and the most central structure in the chest
- **Tricuspid valve** is more apical than the mitral valve
- Flap of the **foramen ovale** is in the left atrium
- **Moderator band** is in the right ventricle
- **Crux** seen



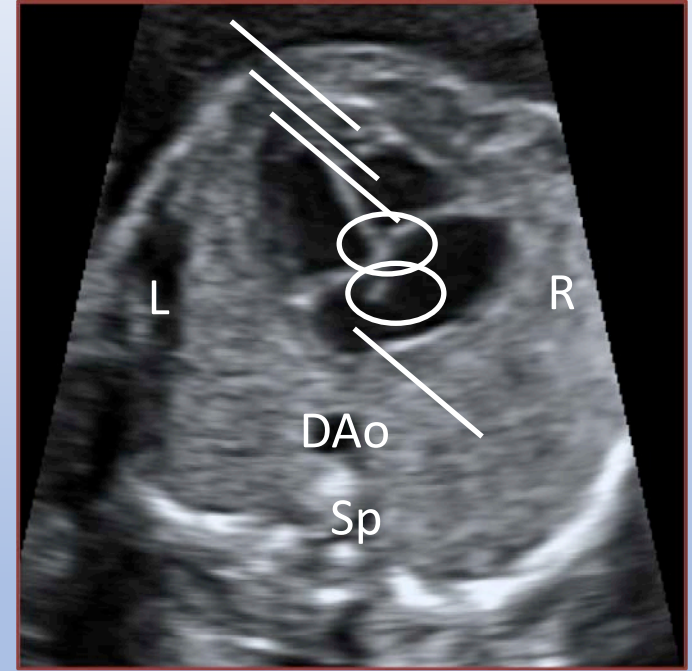

Kidneys – Normal Appearance



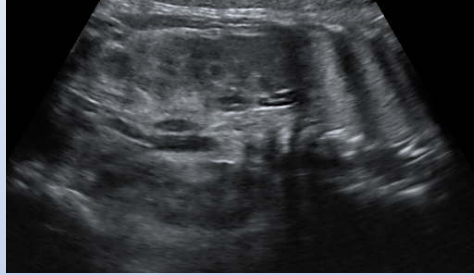

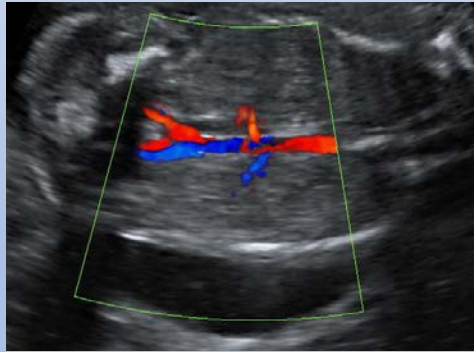

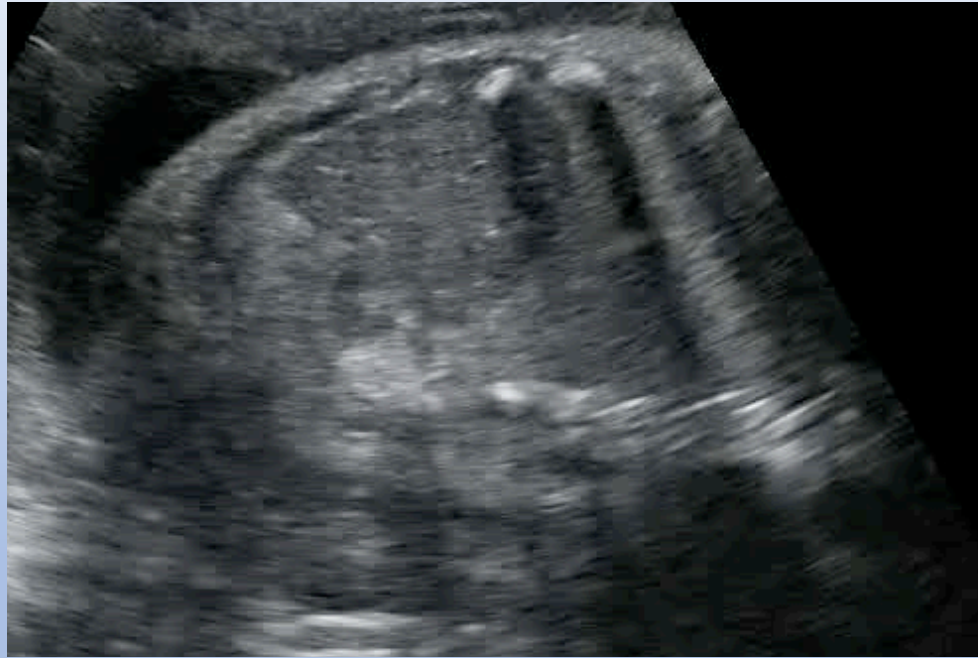

Kidneys – Normal Appearance

- **Lateral to spine**
- Posterior to stomach
- Normal renal tissue similar echogenicity bowel, liver etc
- (Coronal view allows easier comparison)
- Cortex homogenous echopattern
- **Renal pelvis**, centrally positioned, <5.0mm A



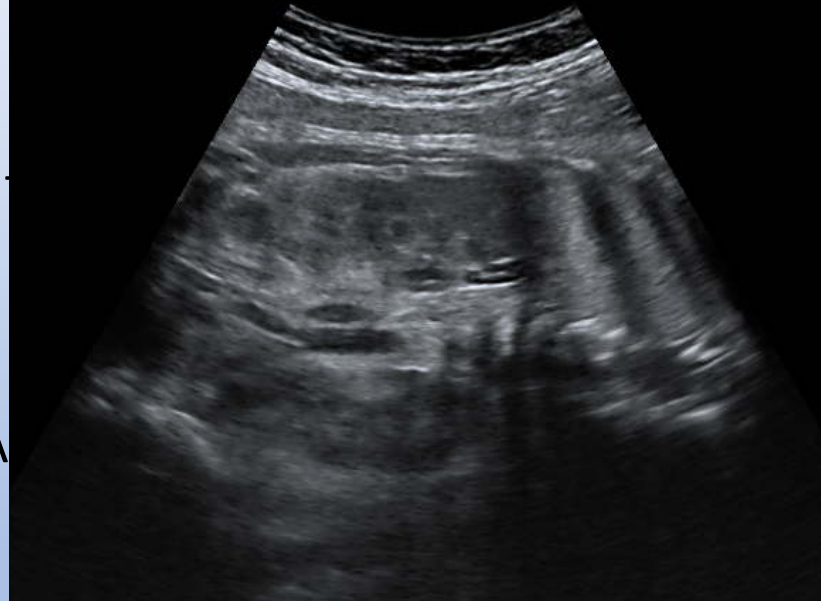

Cord Insertion – Normal Appearance

1. Slide inferiorly from AC to sacrum
2. Maintain cross sectional approach
3. Cord inserts superior to bladder



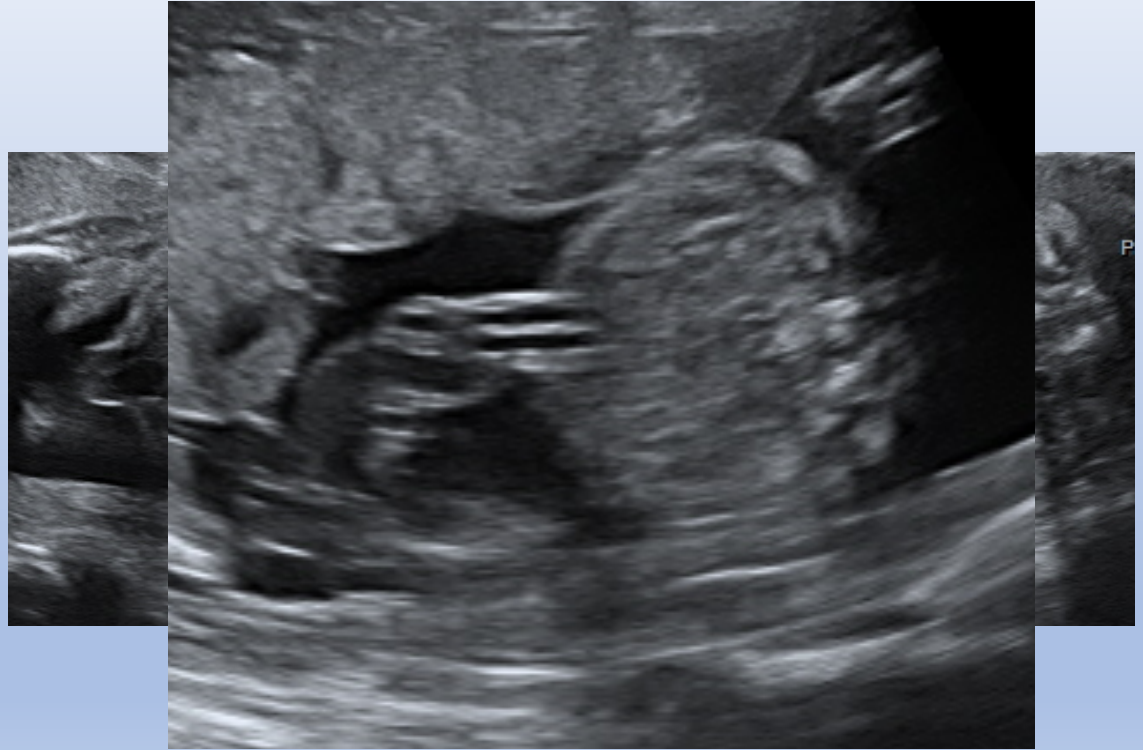

Bladder – Normal Appearance

- **Central** position in fetal pelvis
- **Anterior to rectum**
- Thin walled
- No internal content
- Size varies (~30 minute cycle)
- **Umbilical artery** on each side



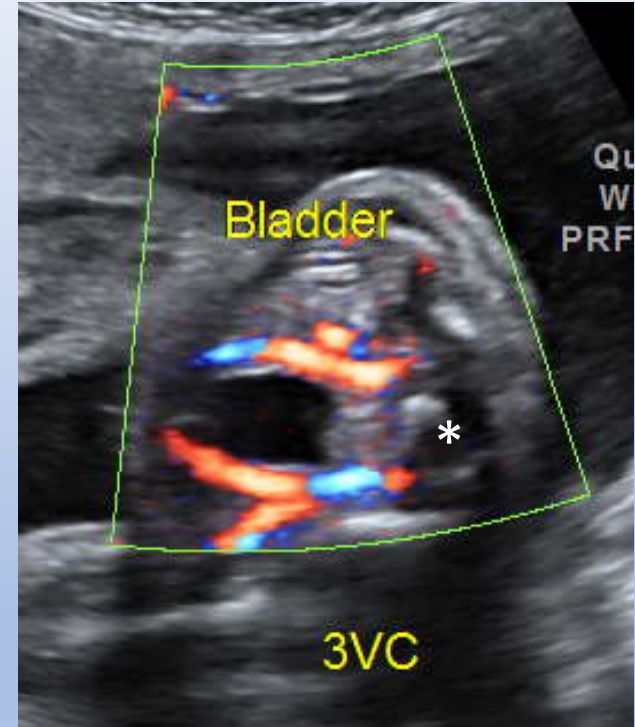

Key Features to Measure FL



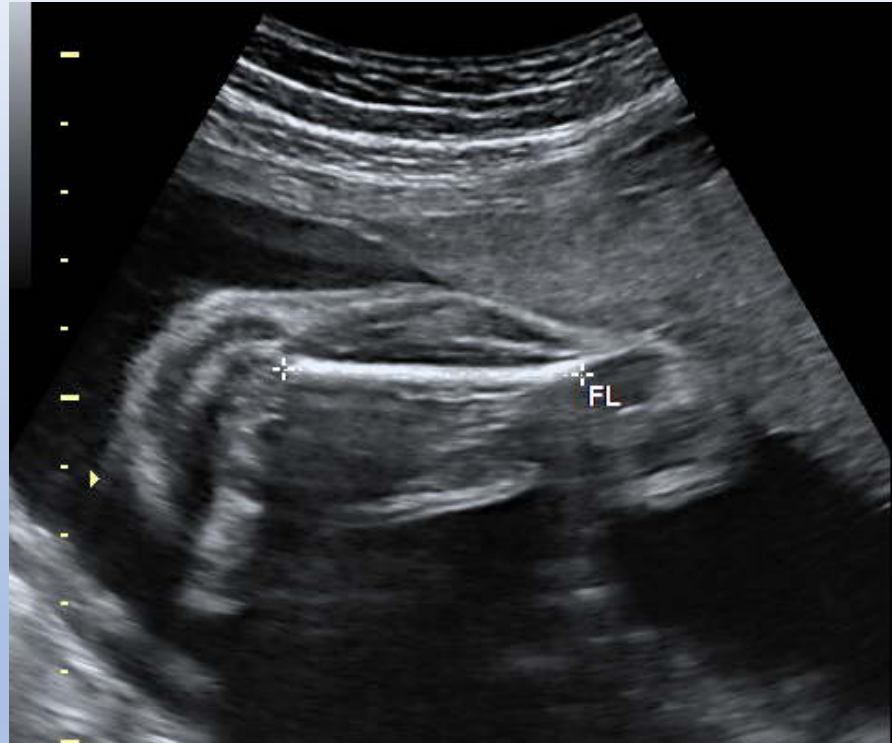

Key Features of Amniotic Fluid

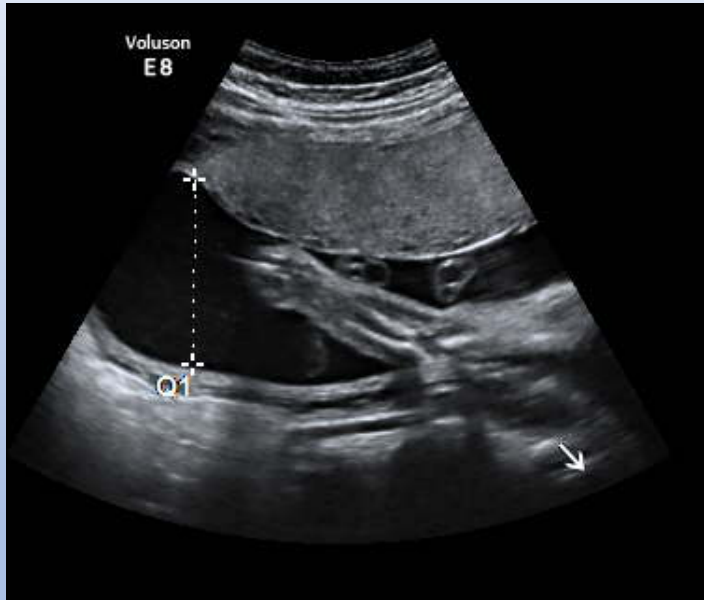

AFI: 5 – 25 cm
SDVP: 2 – 8 cm



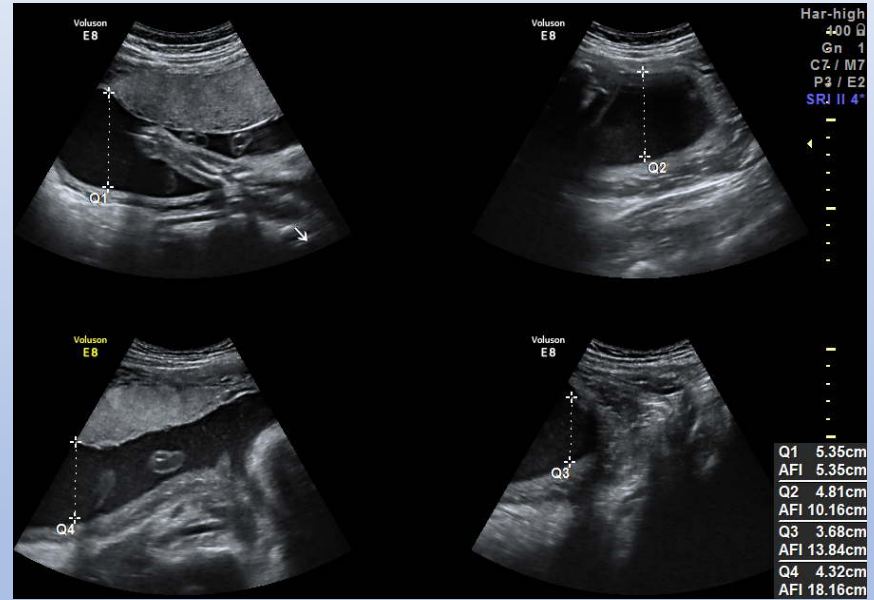

Do not include fetal parts or
umbilical cord (check with Color
Doppler if unsure)

Axial Anatomic Planes



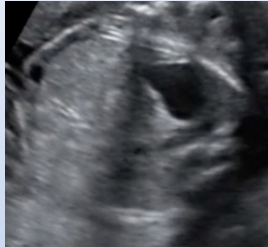

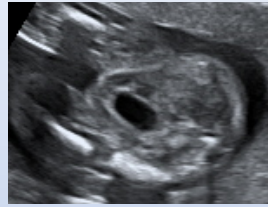

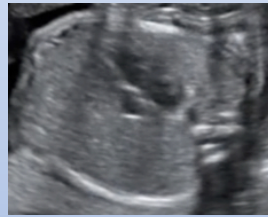

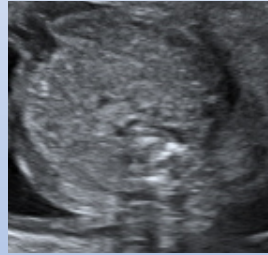

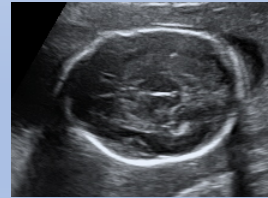

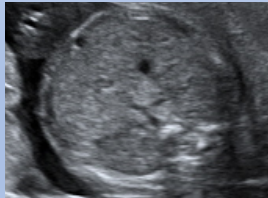

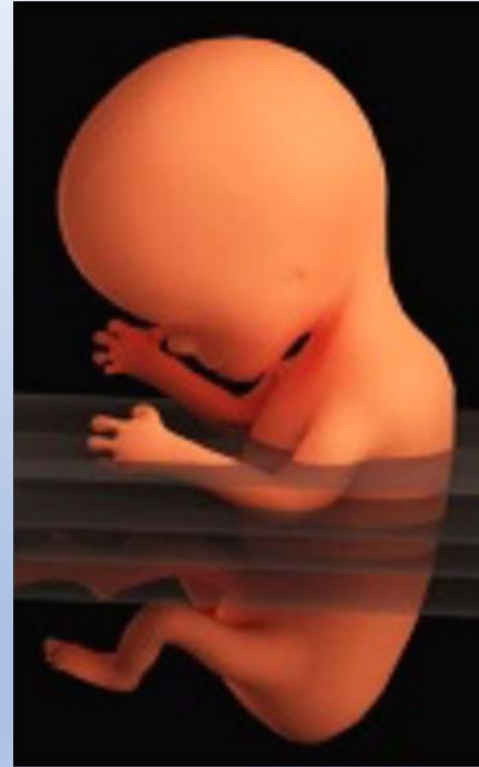

Normal or Abnormal Appearances?

Skull

1. Brain, level of ventricles
2. Brain, post fossa
3. Chest – 4 chamber view
4. Abdomen – stomach
5. Cord insertion/abdominal wall
6. Kidneys and bladder
7. Amniotic fluid
8. Size and relative size



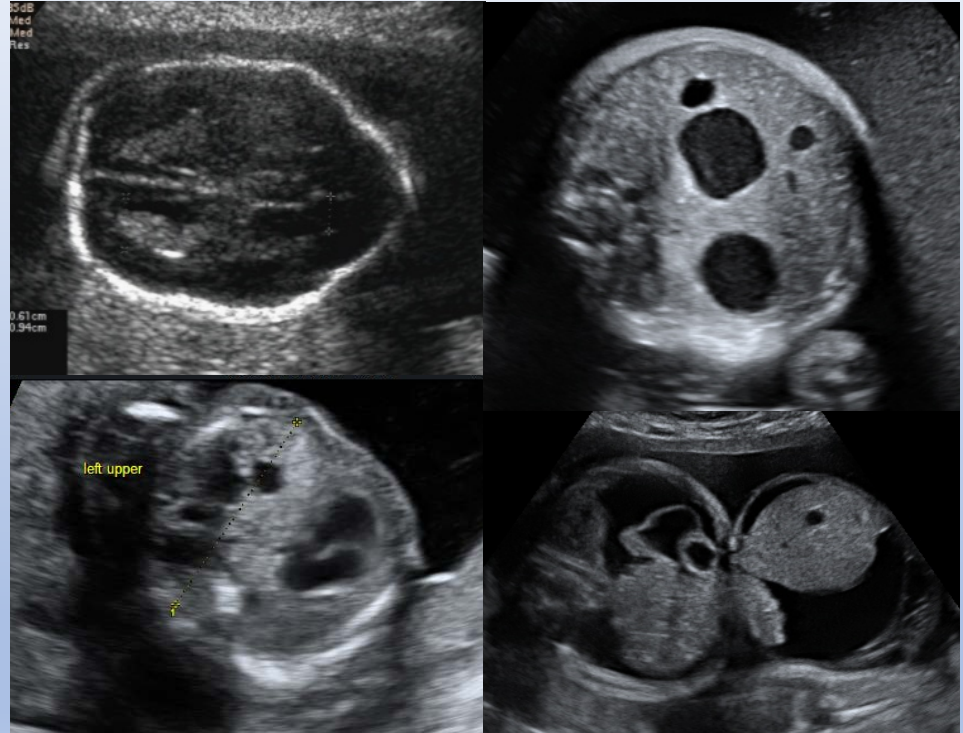

Normal or Abnormal Appearances?

1. Skull

2. Brain, level of ventricles
3. Brain, post fossa
4. Chest – 4 chamber view
5. Abdomen – stomach
6. Cord insertion/abdominal wall
7. Kidneys and bladder
8. Amniotic fluid

Finding the HC - Shape

1. Dolichocephaly
2. Brachycephaly
3. Anencephaly
4. Encephalocele
5. Lemon sign
6. Cystic hygroma
7. Craniocynostosis

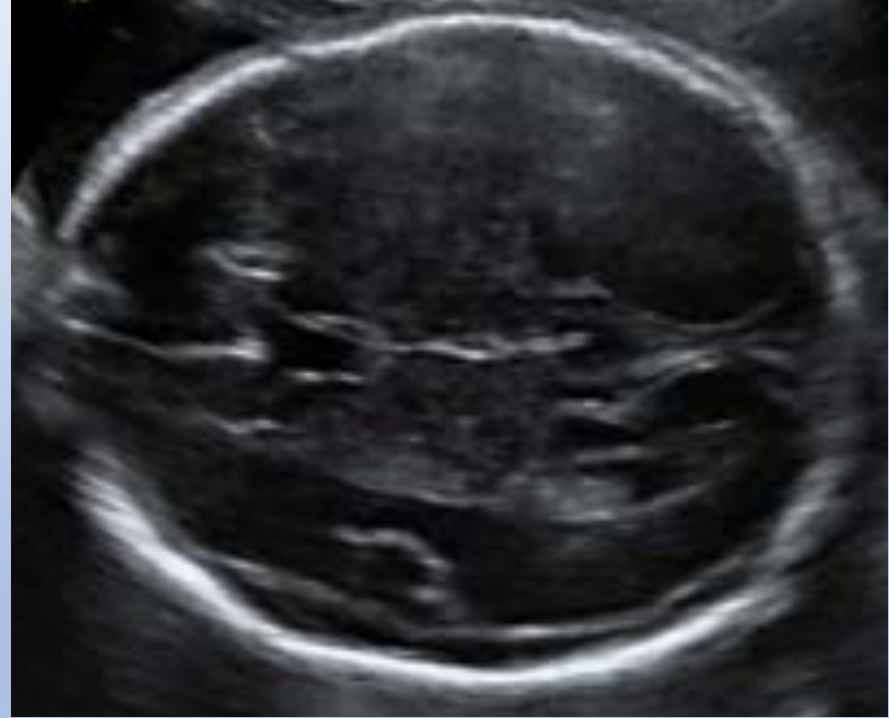

Dolichocephaly



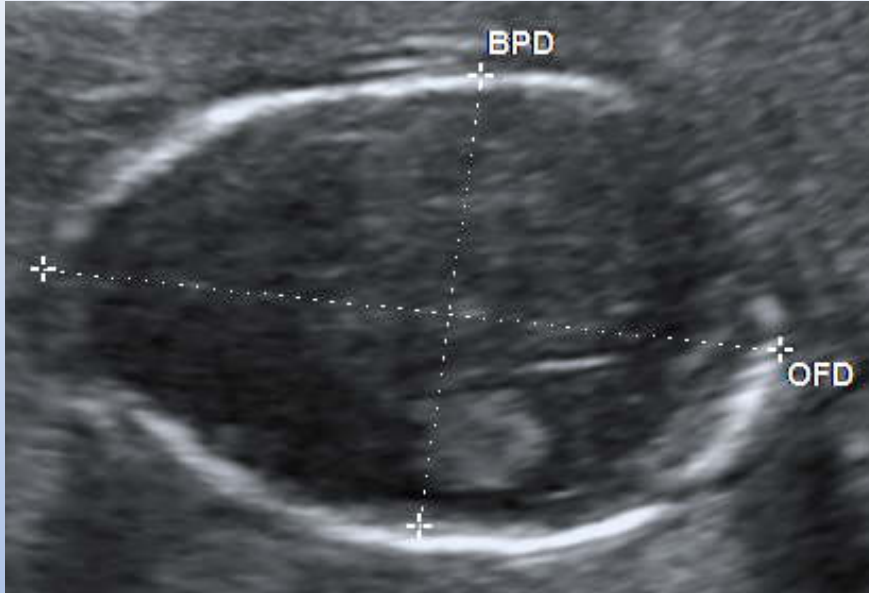

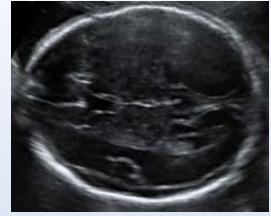

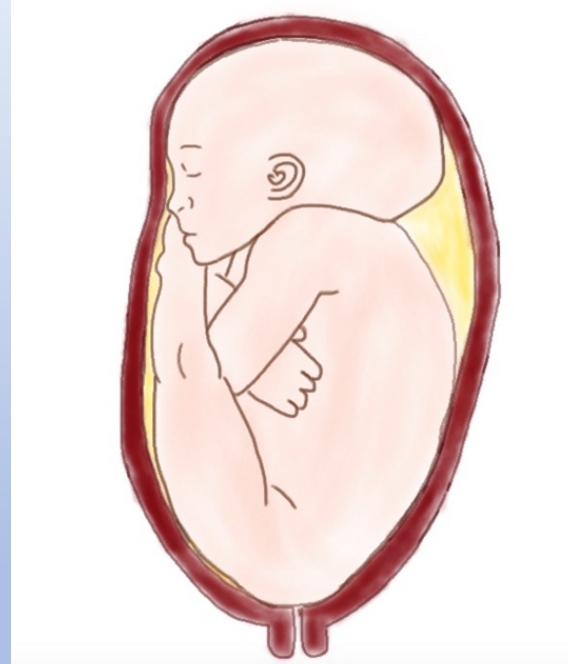

Schematic adapted from: <http://breechbirth.org.uk/2014/04/dolichocephaly-understanding-breech-head-molding/>

Brachycephaly



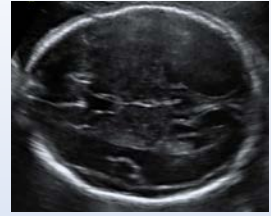

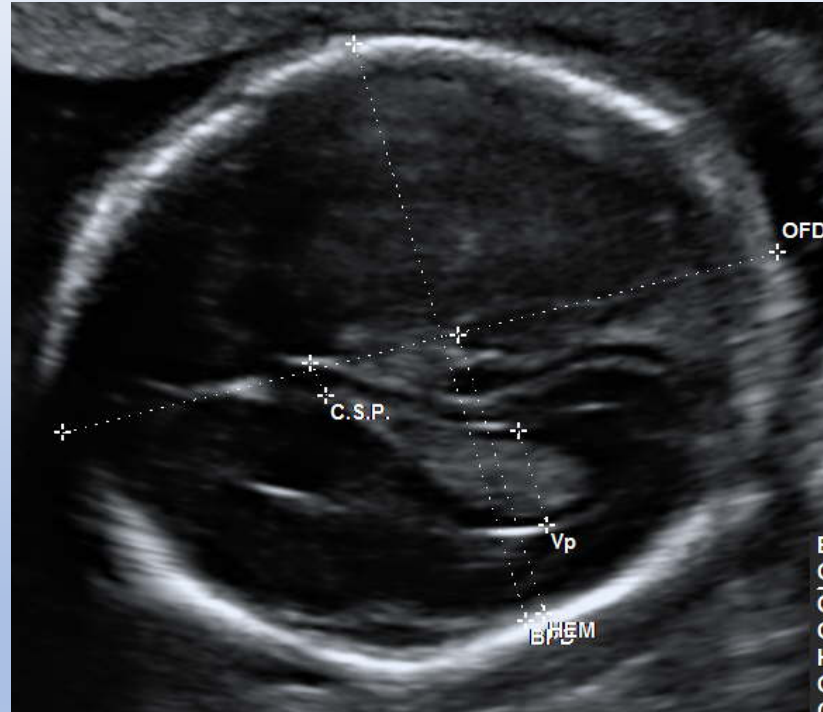

Anencephaly



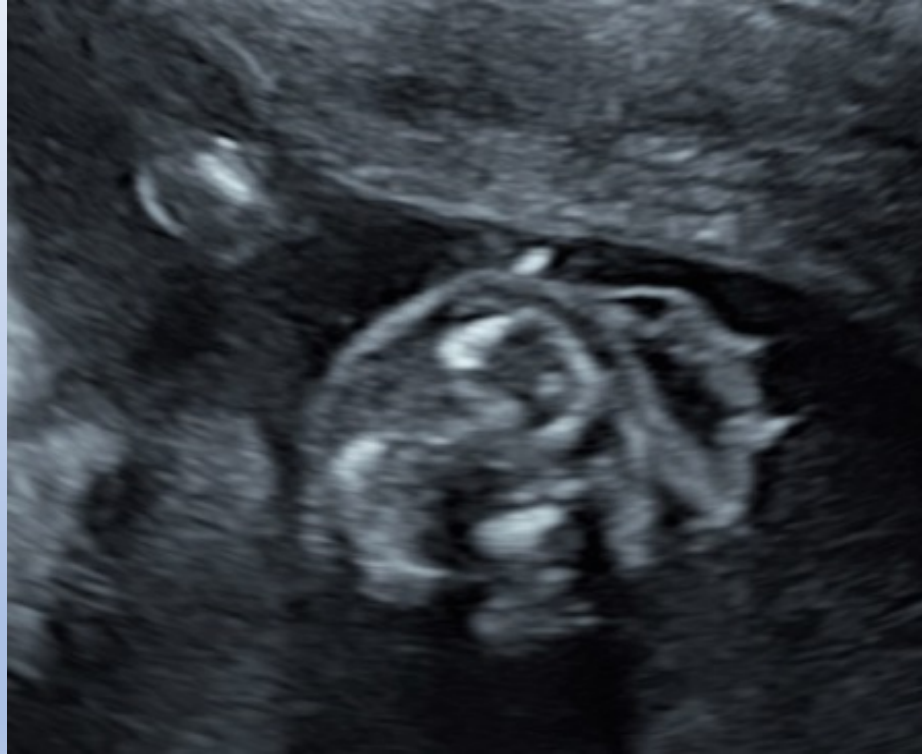

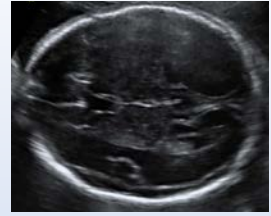

Anencephaly

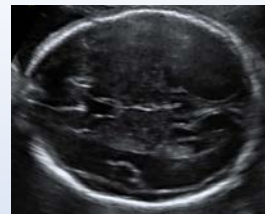

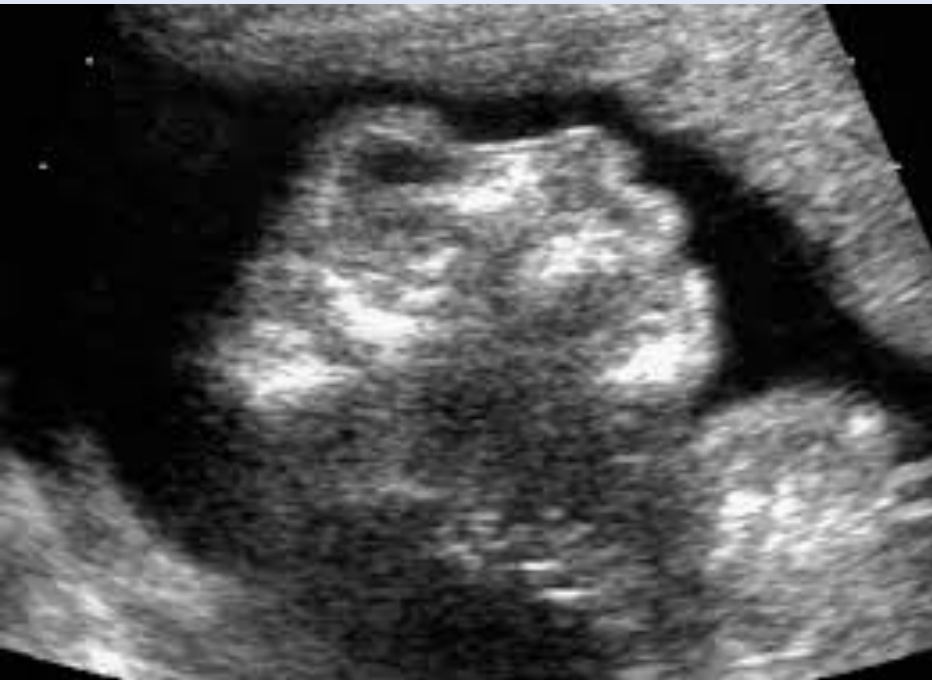

Sagittal

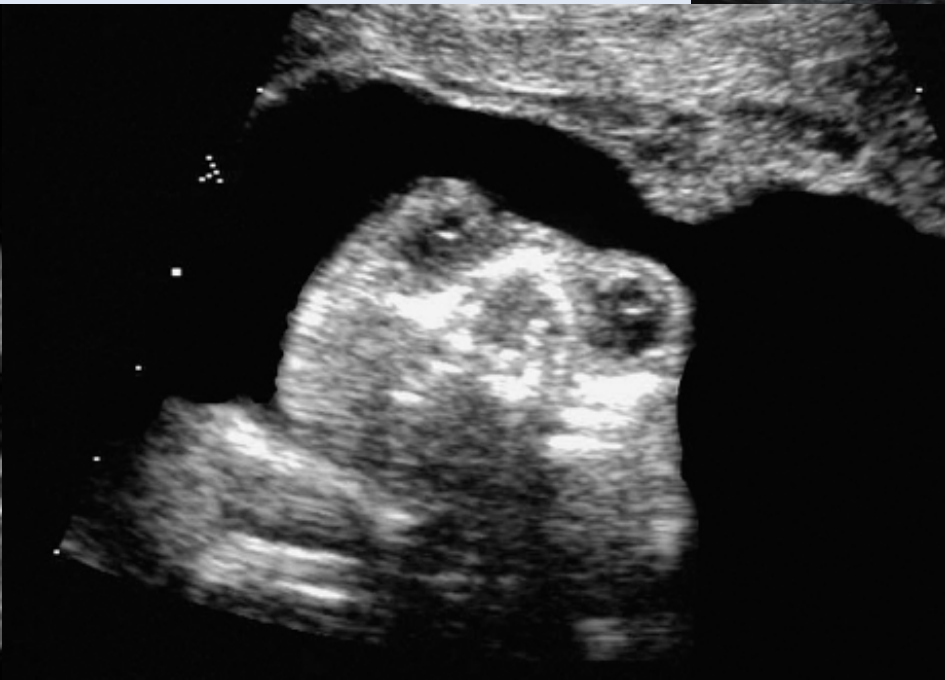

Coronal

Encephalocele



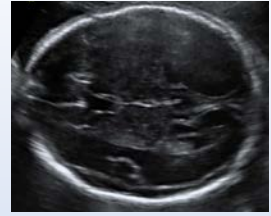

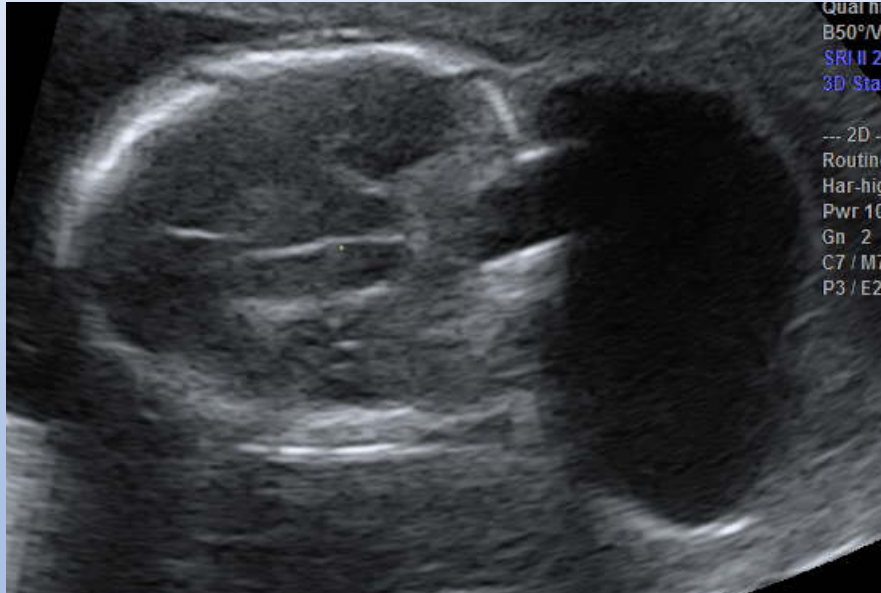

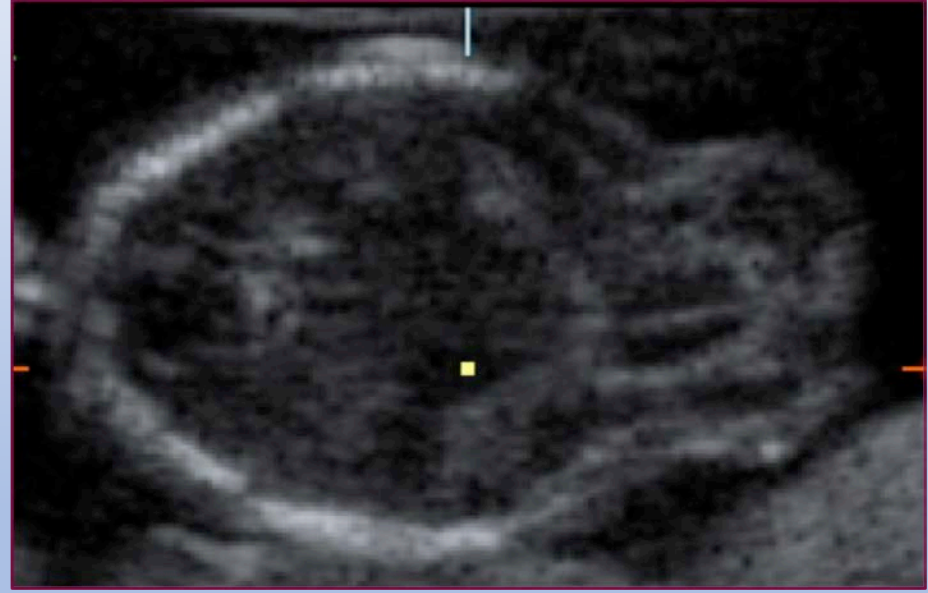

Lemon Sign



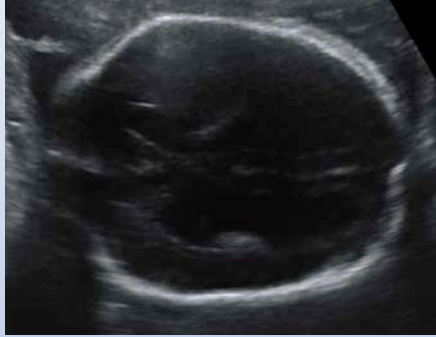

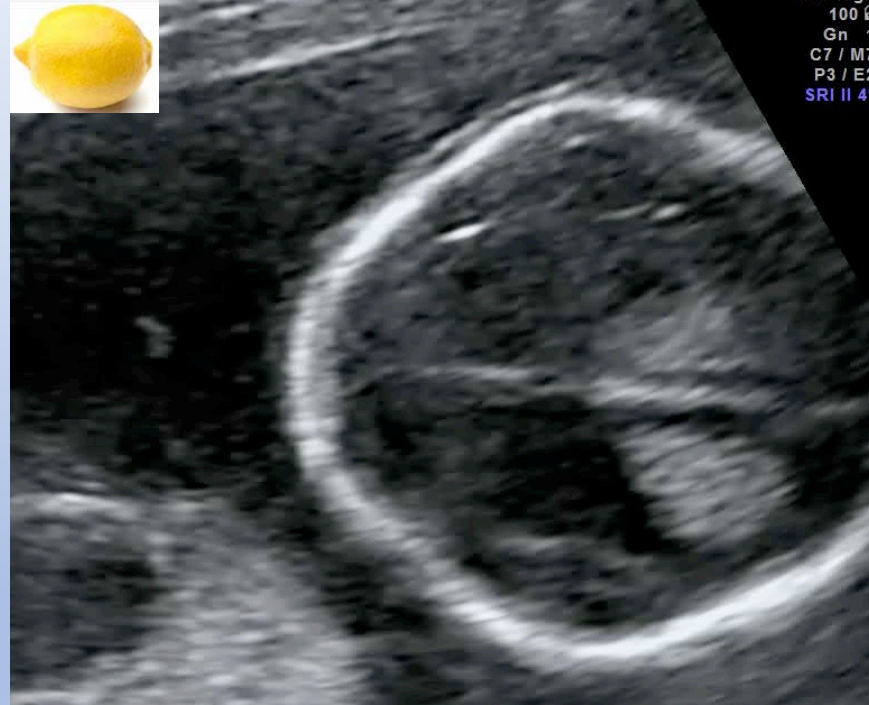

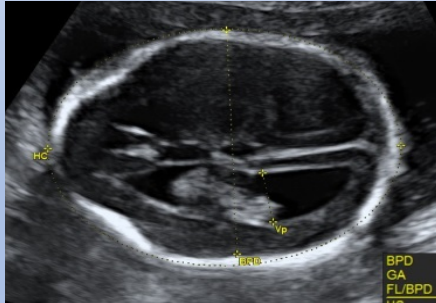

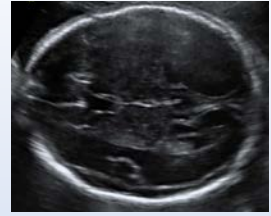

Cystic Hygroma



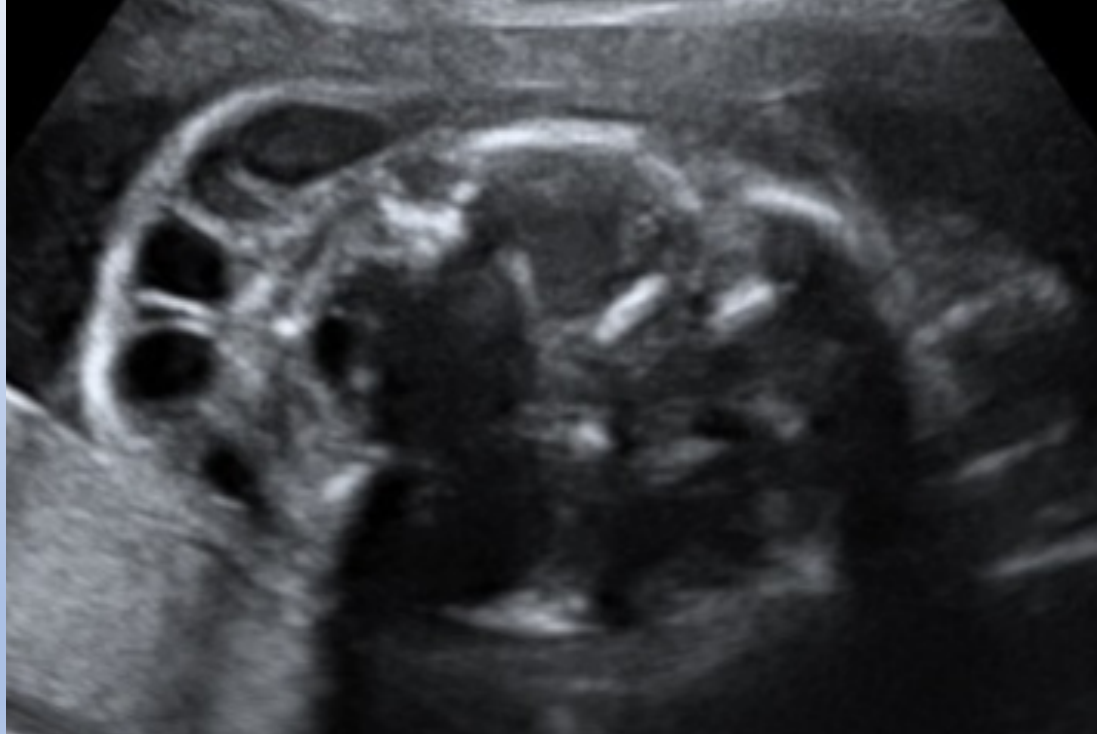

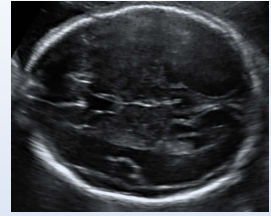

Craniocynostosis



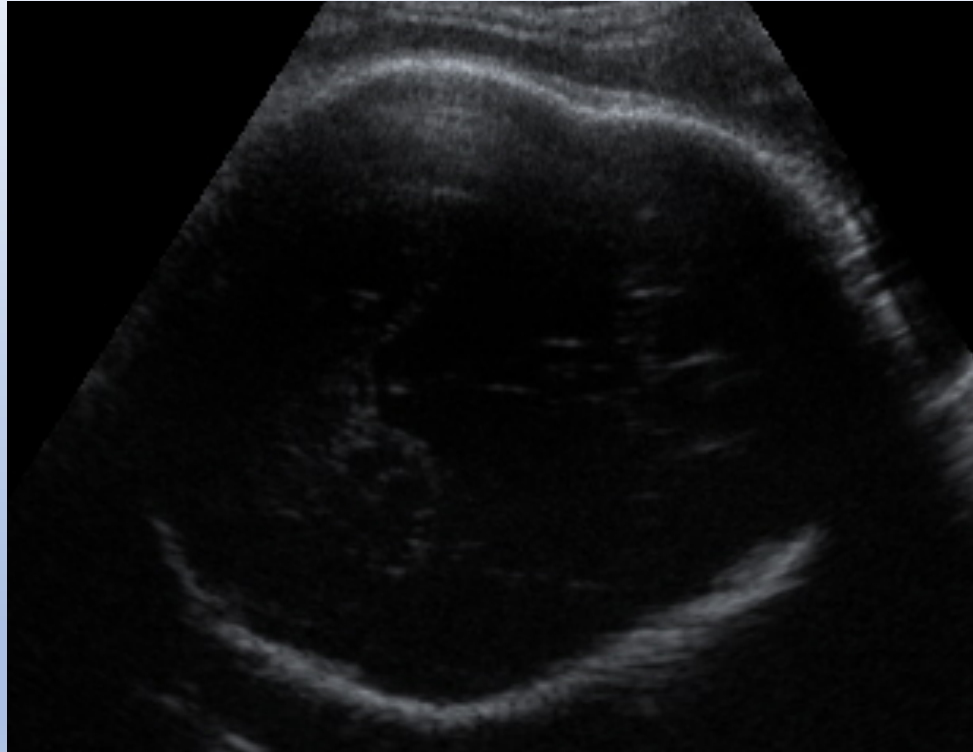

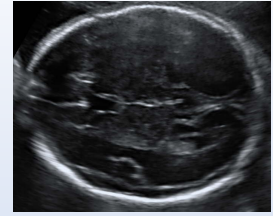

Normal or Abnormal Appearances?

1. Skull

2. Brain, level of ventricles

3. Brain, post fossa

4. Chest – 4 chamber view

5. Abdomen – stomach

6. Cord insertion/abdominal wall

7. Kidneys and bladder

8. Amniotic fluid

Finding the HC – Intracranial Structures

1. Ventriculomegaly
2. Holoprosencephaly



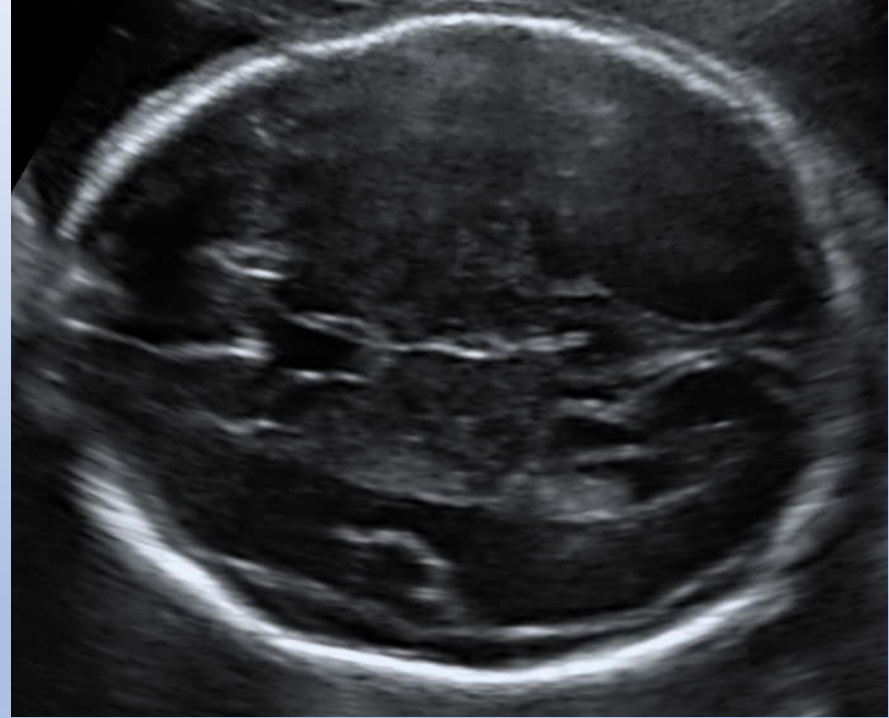

Ventriculomegaly

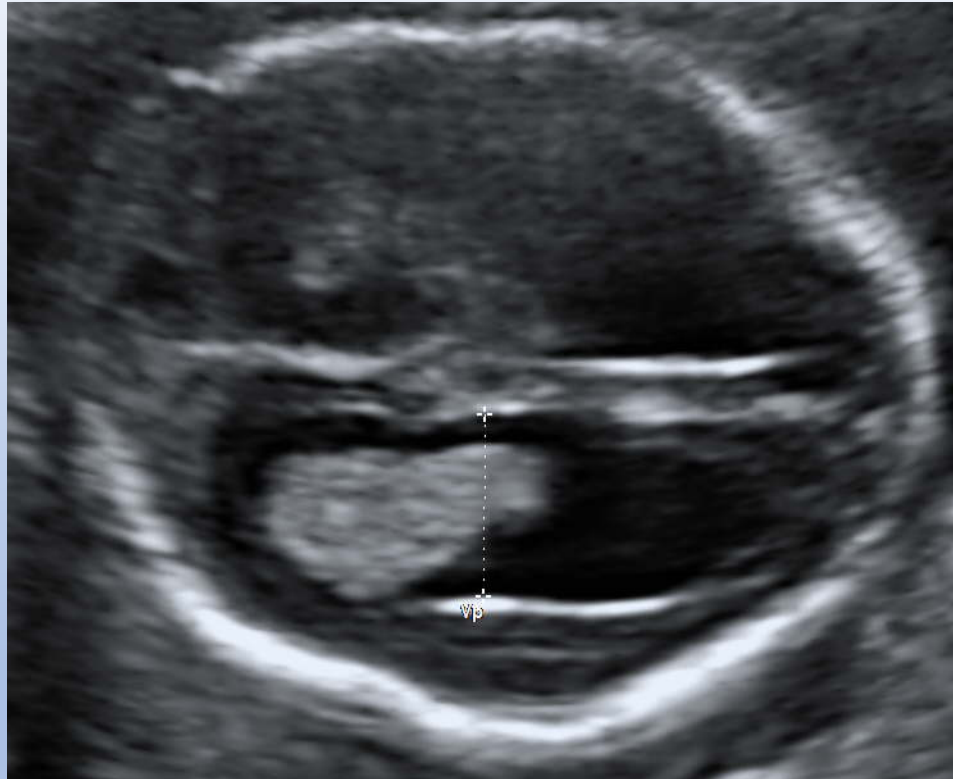

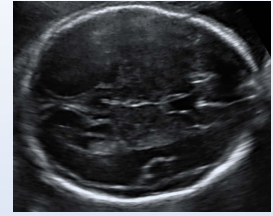

Holoprosencephaly

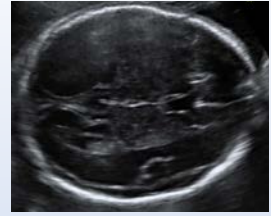

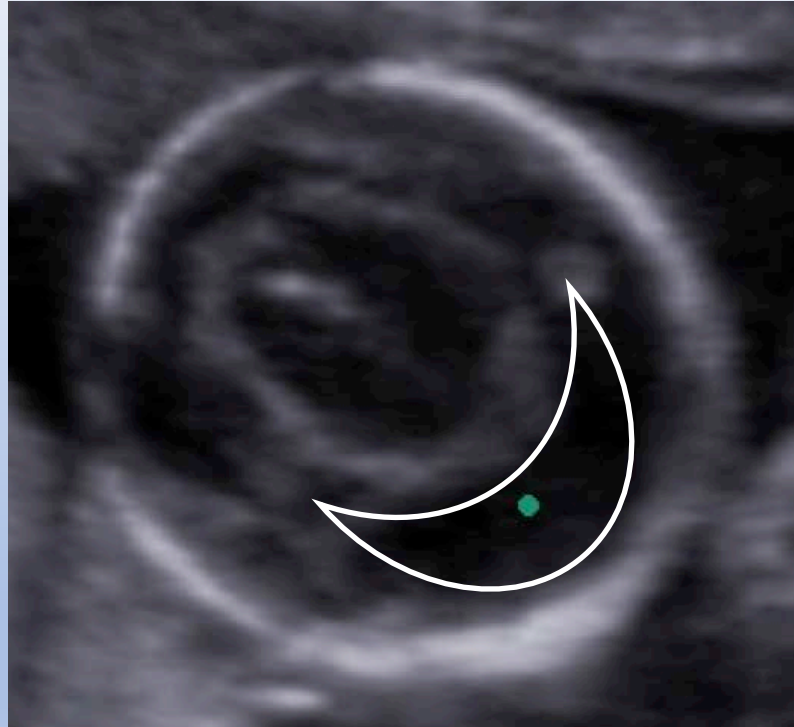

Finding the Posterior Fossa – Intracranial Structures

1. Banana sign
2. Vermian agenesis



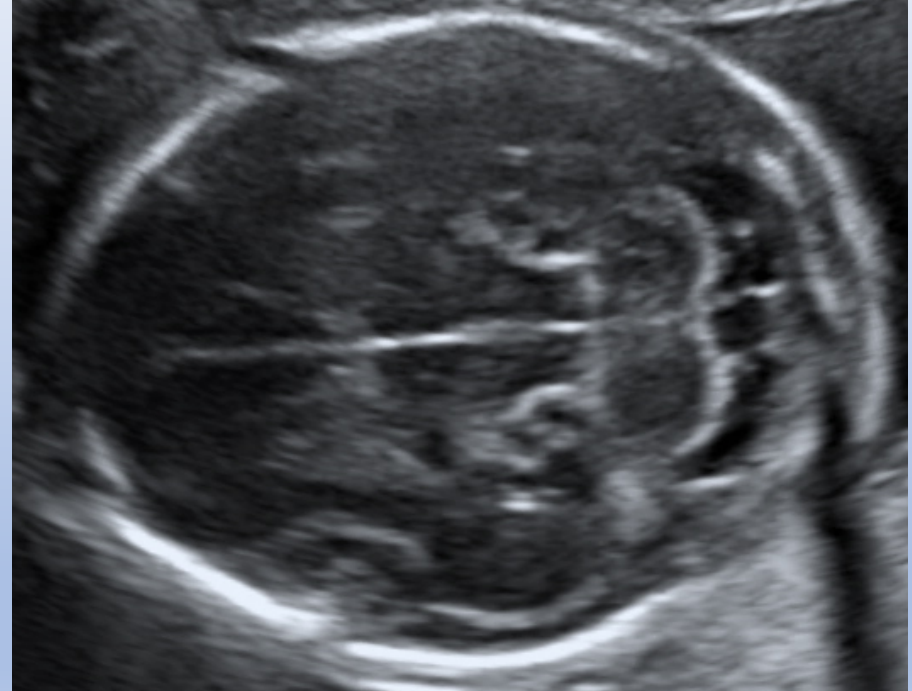

Banana Sign



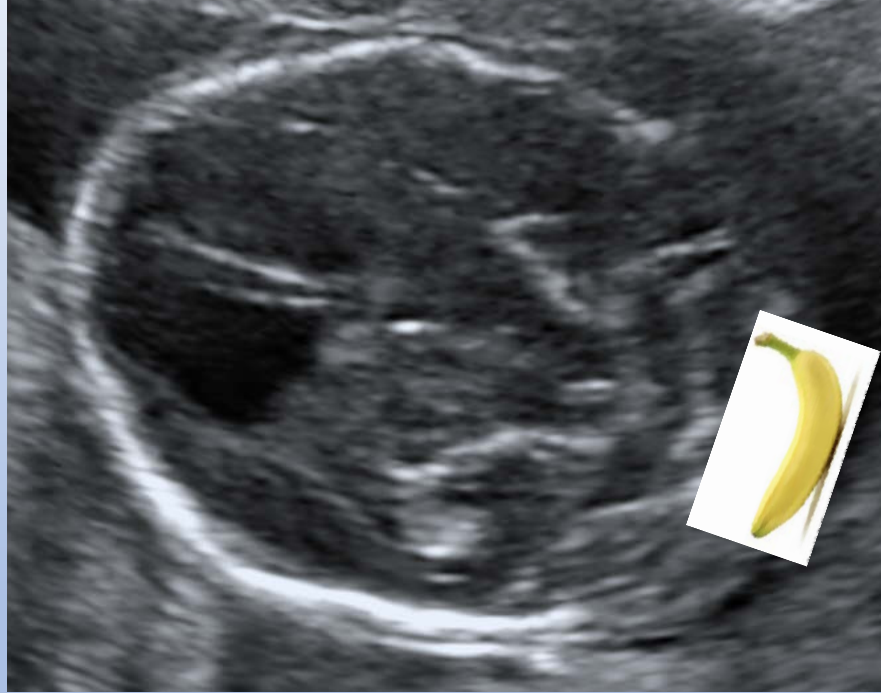

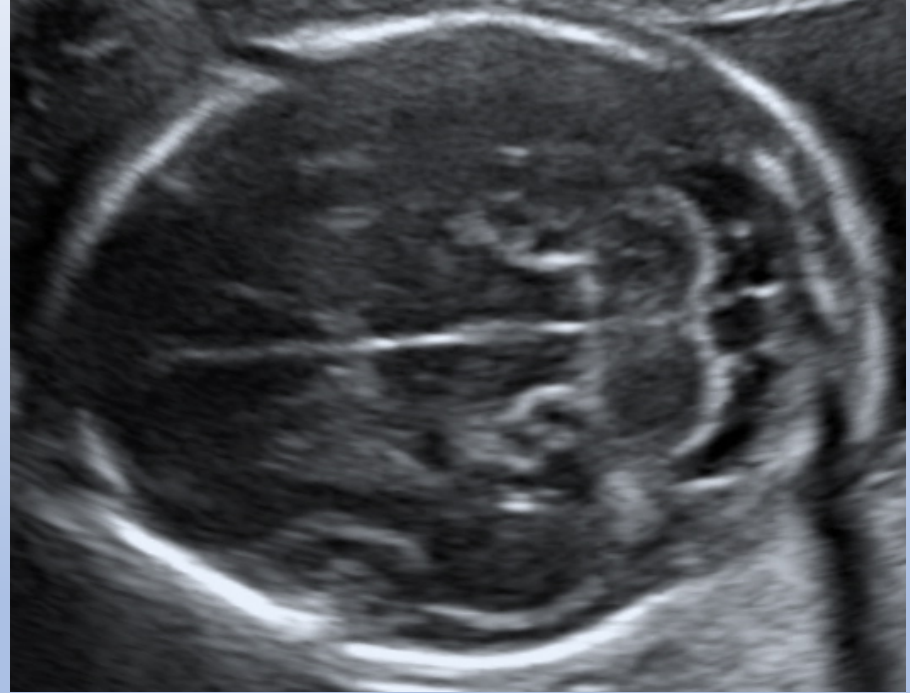

Vermian Agenesis



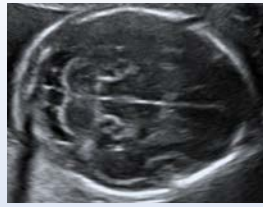

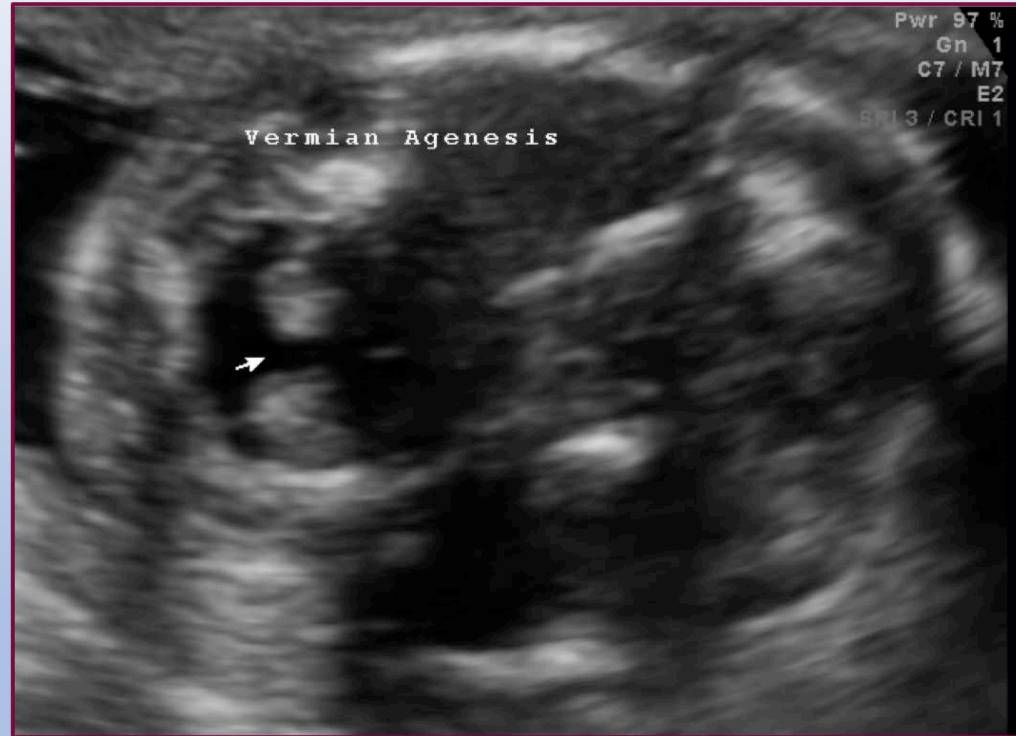

The Spine



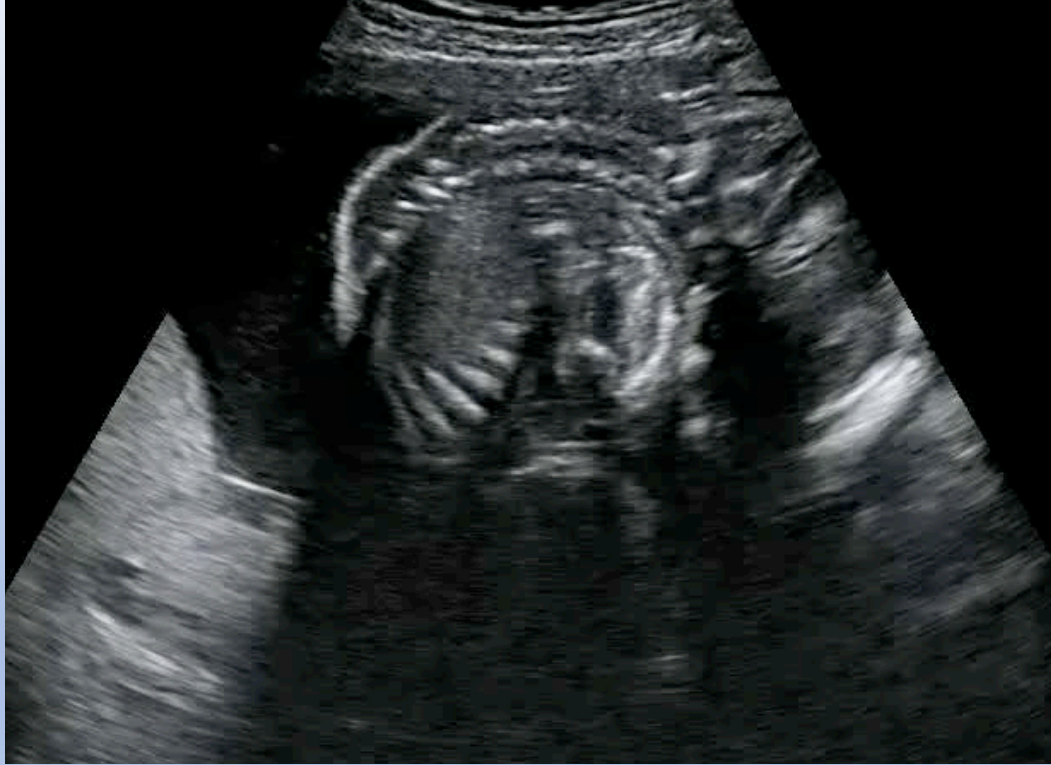

Open Spina Bifida Typical Appearances



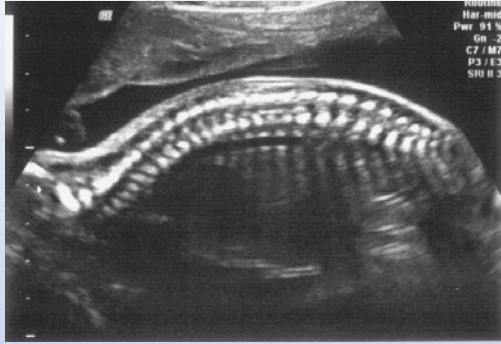

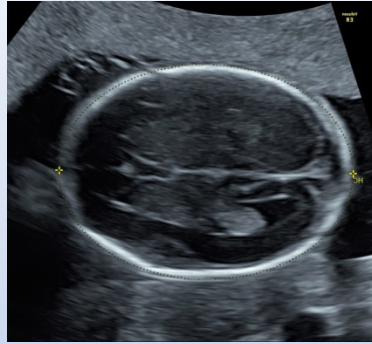

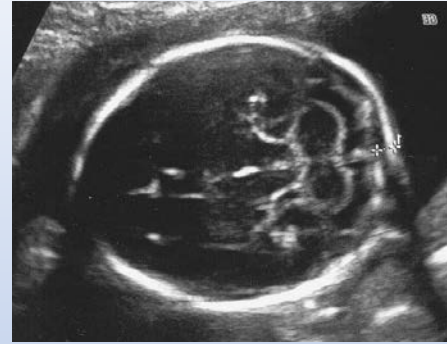

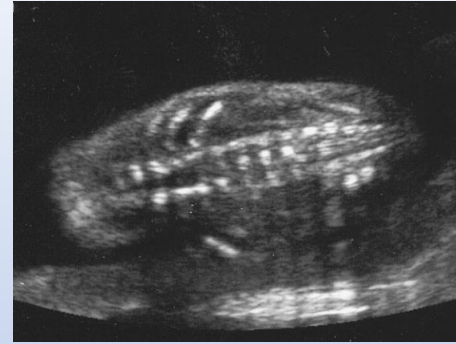

Normal appearances



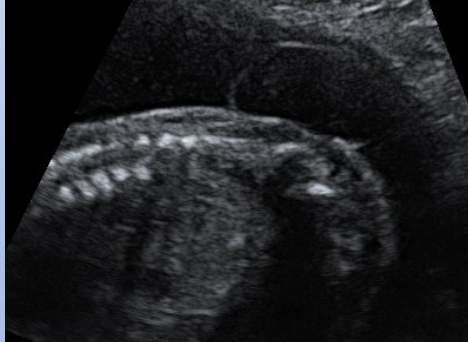

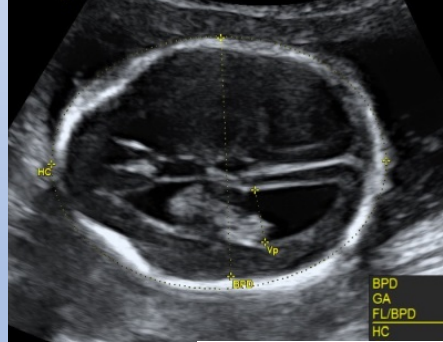

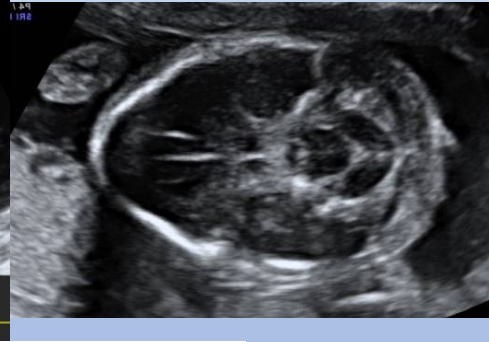

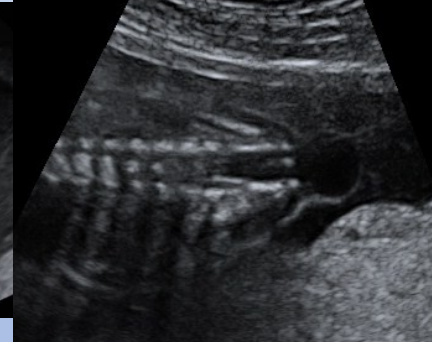

Abnormal appearances

Normal or Abnormal Appearances?

1. Skull
2. Brain, level of ventricles
3. Brain, post fossa
- 4. Chest – 4 chamber view**
5. Abdomen – stomach
6. Cord insertion/abdominal wall
7. Kidneys and bladder
8. Amniotic fluid

Finding the 4 Chamber View

1. Situs abnormalities
2. Ectopia cordis
3. Univentricle
4. AV canal
5. CDH



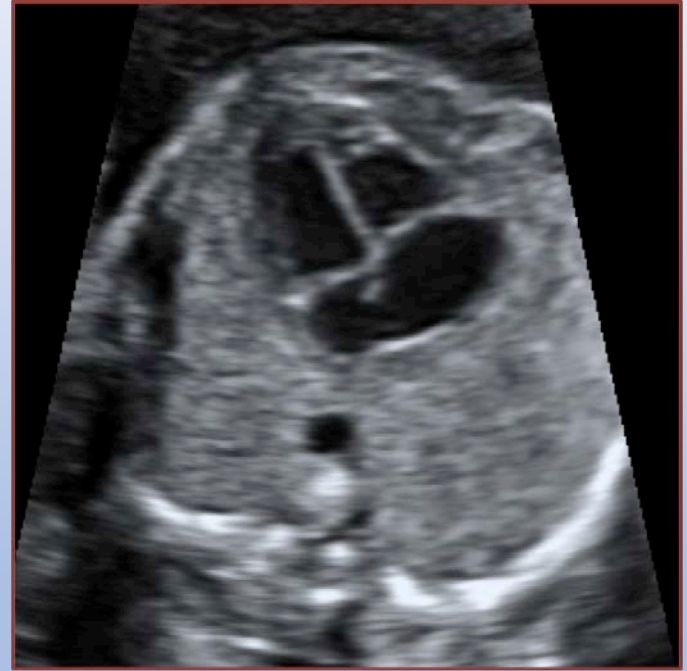

Abnormal Situs



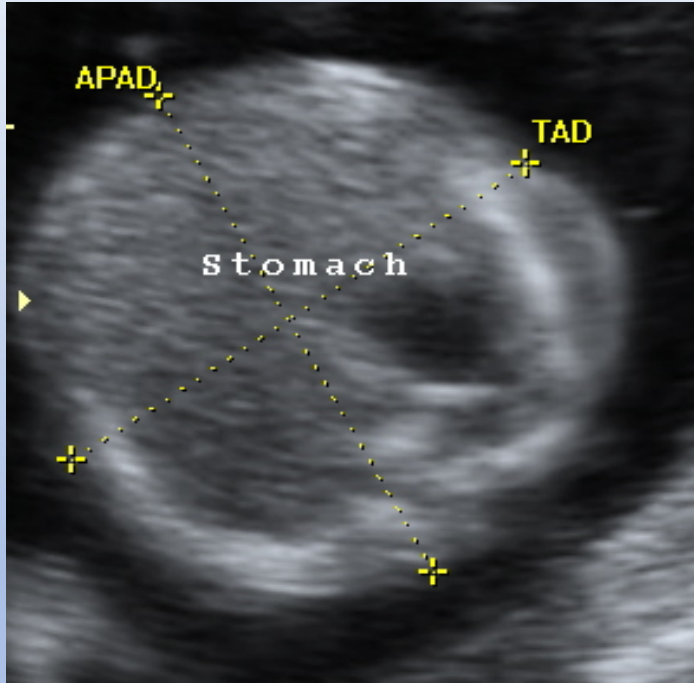

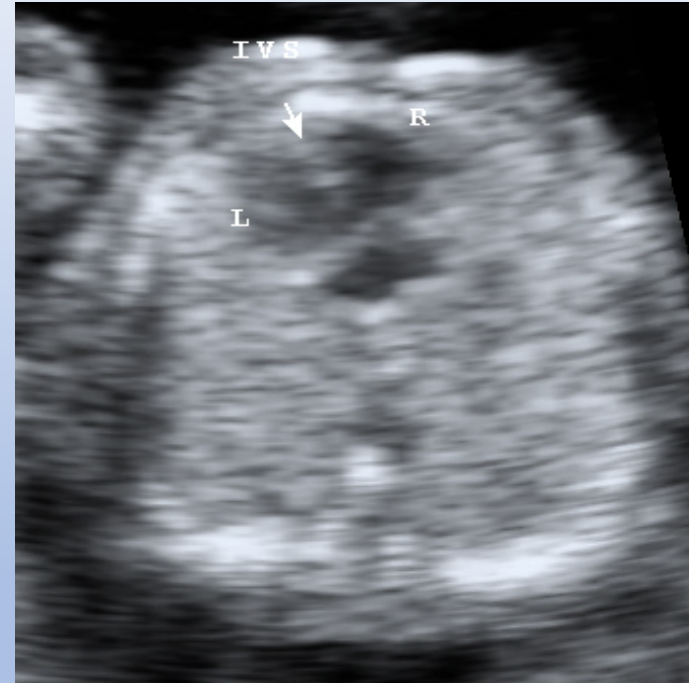

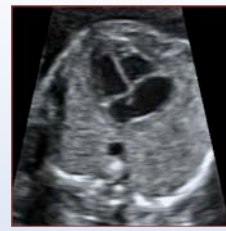

Ectopia Cordis



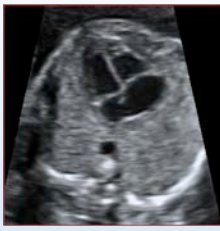

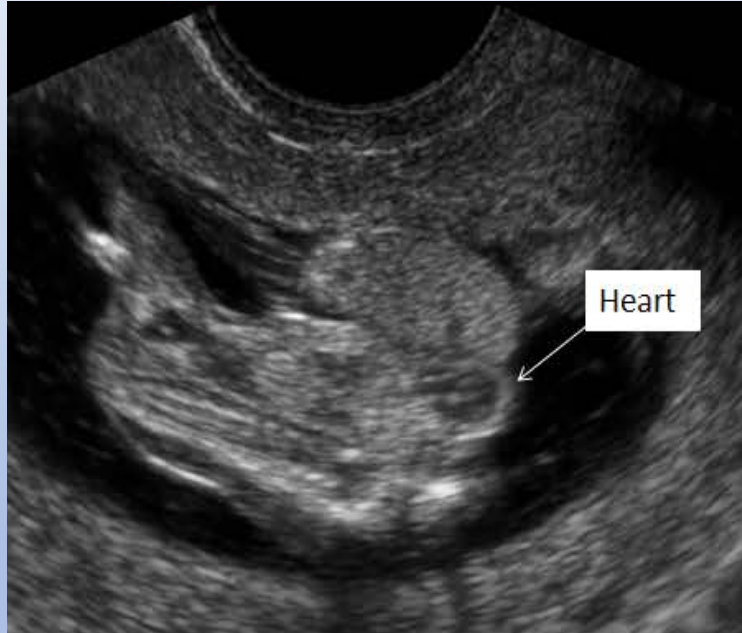

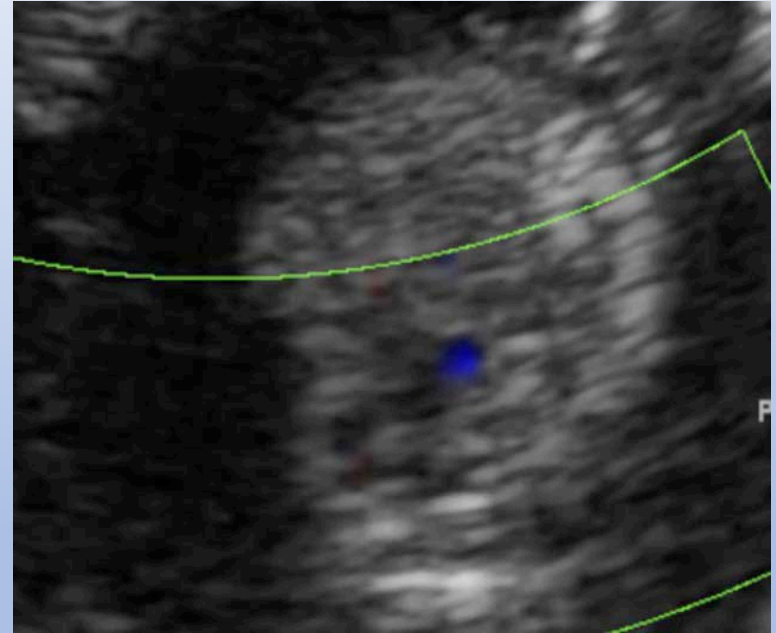

Univentricle



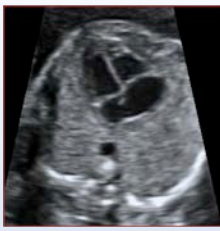

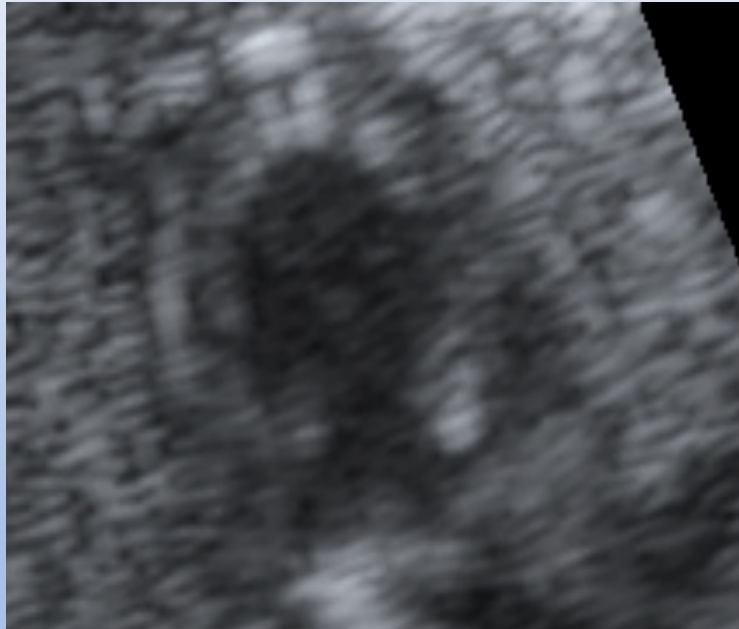

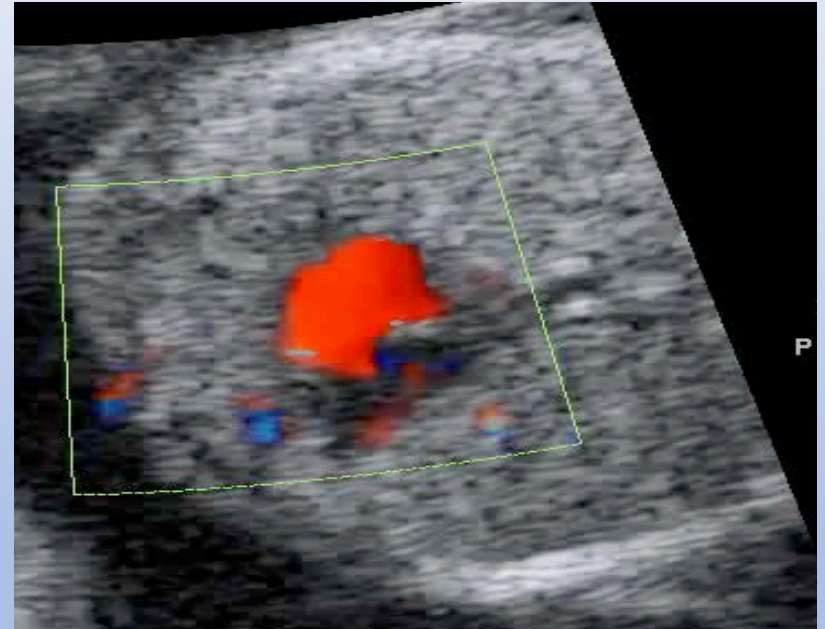

Atrioventricular Septal Defect



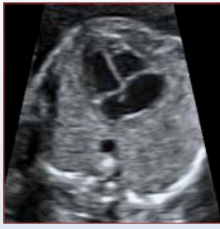

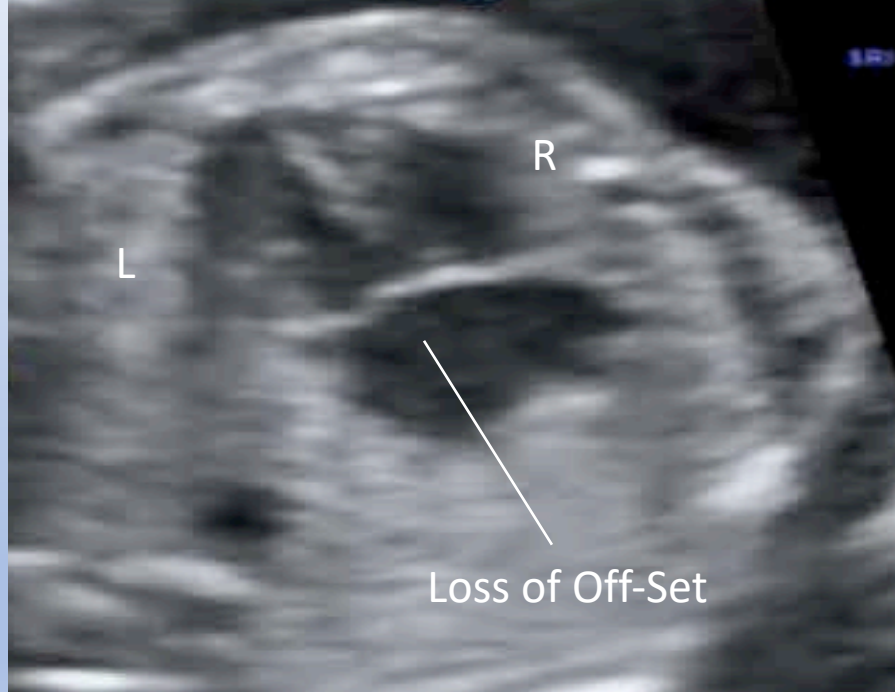

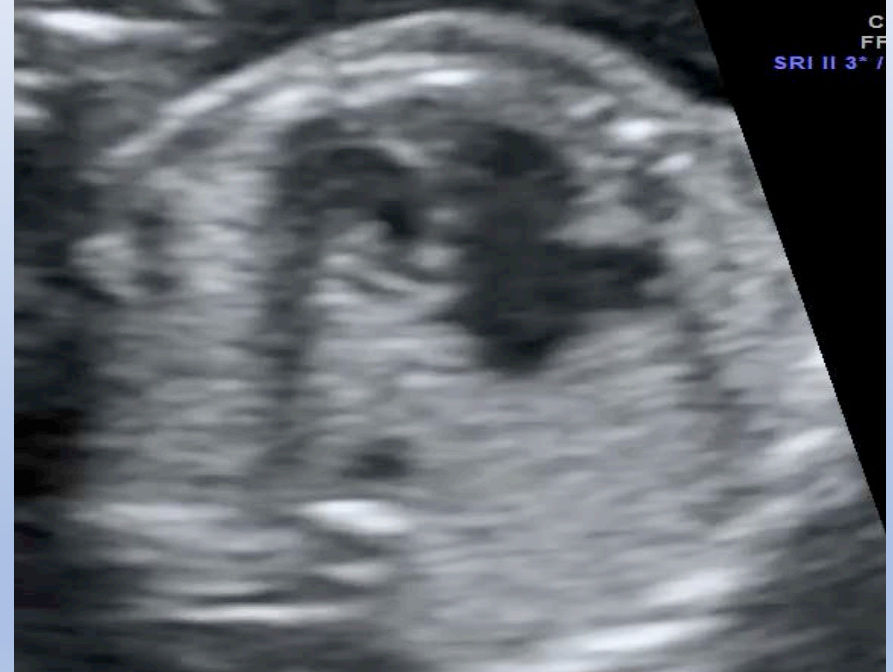

Congenital Diaphragmatic Hernia



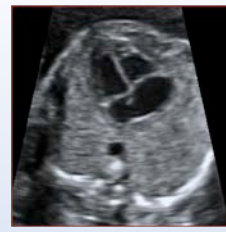

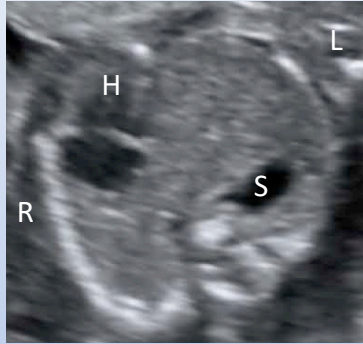

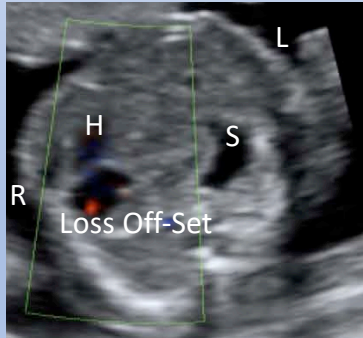

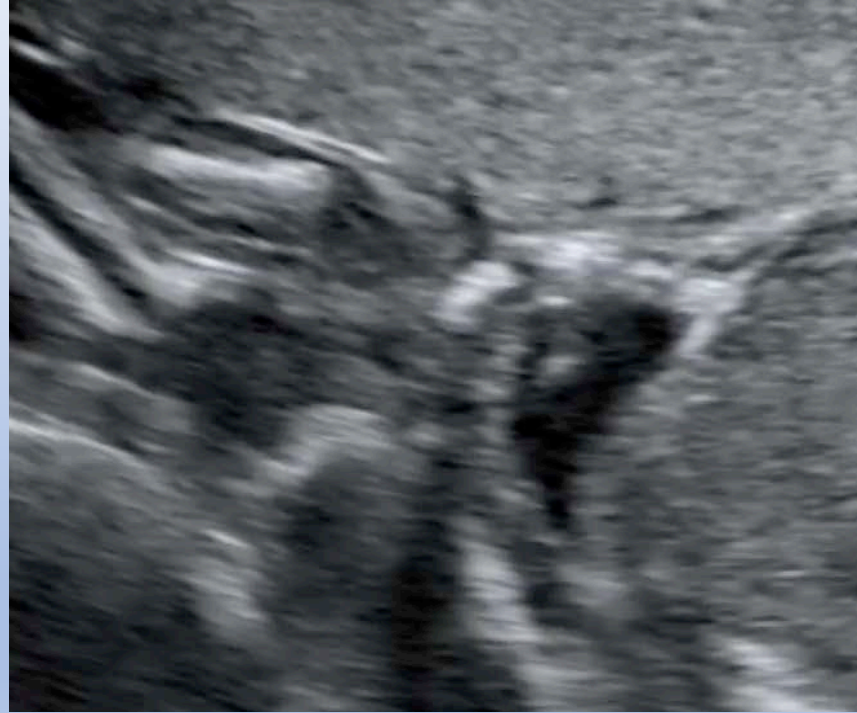

Normal or Abnormal Appearances?

1. Skull
2. Brain, level of ventricles
3. Brain, post fossa
4. Chest – 4 chamber view
- 5. Abdomen – stomach**
6. Cord insertion/abdominal wall
7. Kidneys and bladder
8. Amniotic fluid

Finding the AC

1. Establishing situs
2. Absent stomach: esophageal atresia
3. Double bubble: duodenal atresia



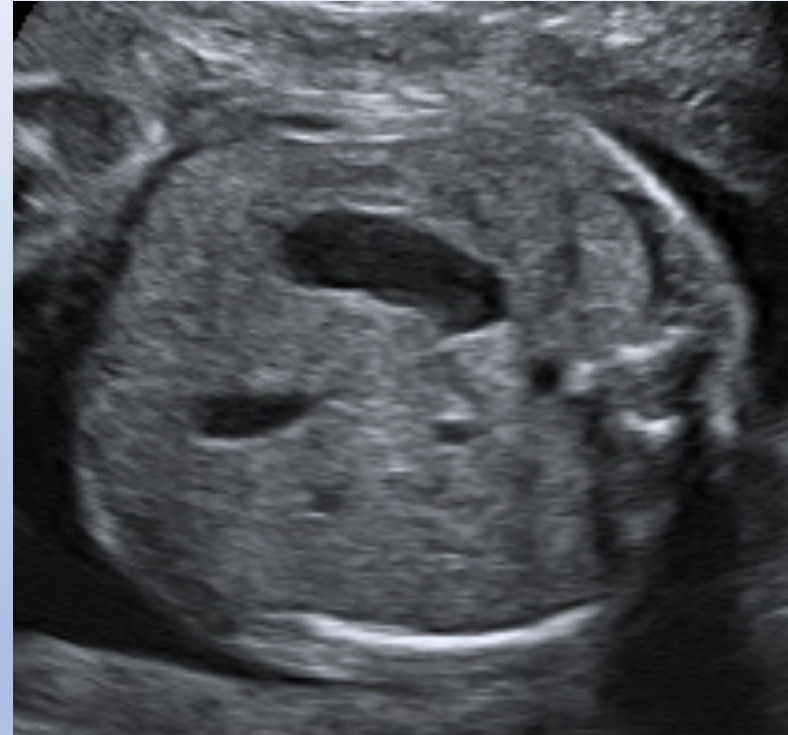

Establishing Situs



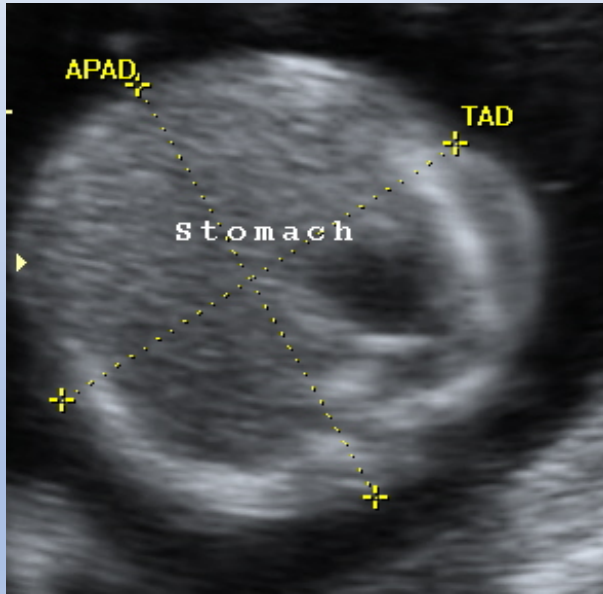

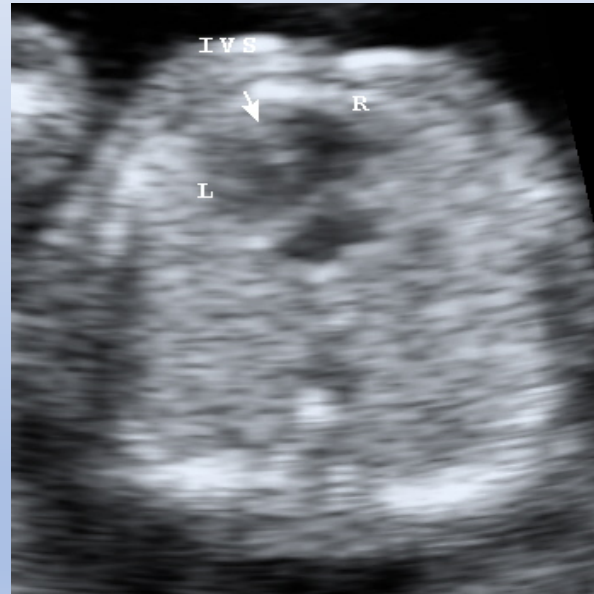

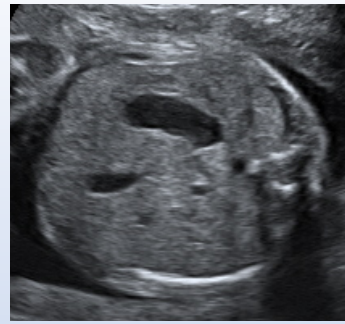

Absent Stomach



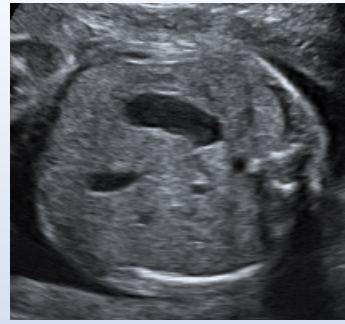

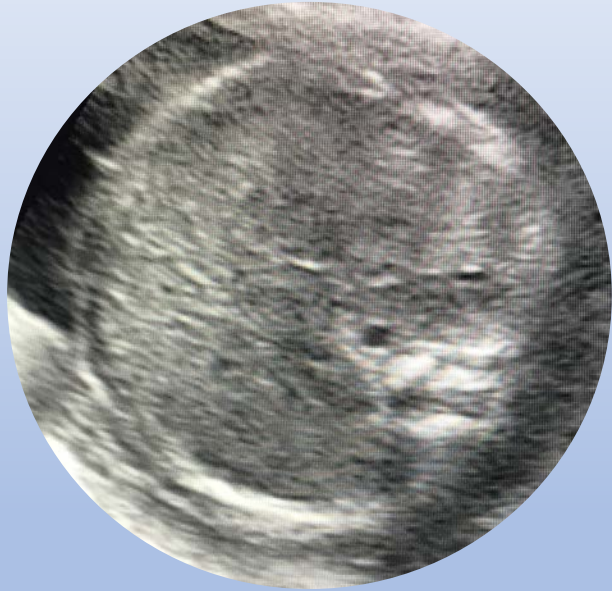

15 Mins Later



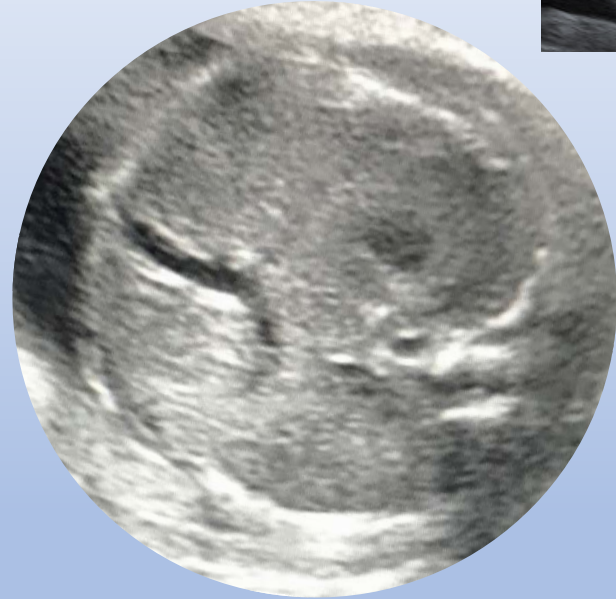

Absent Stomach



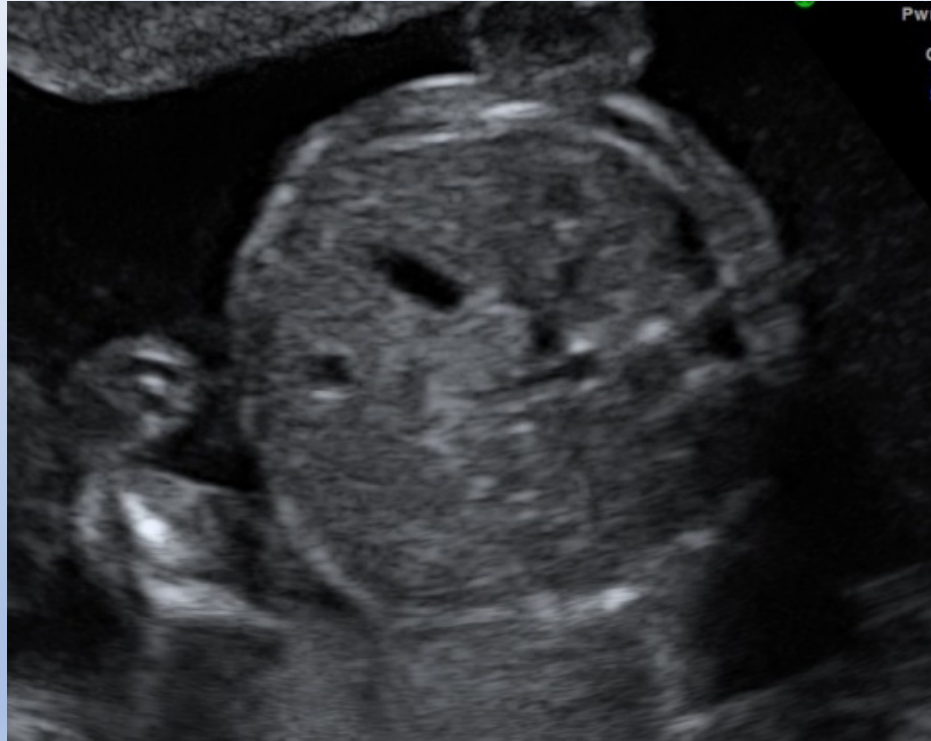

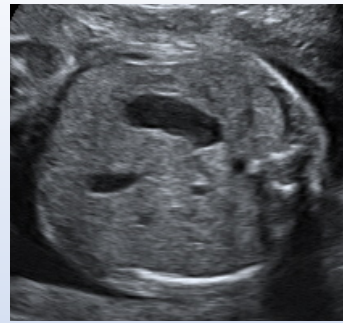

Double Bubble Sign



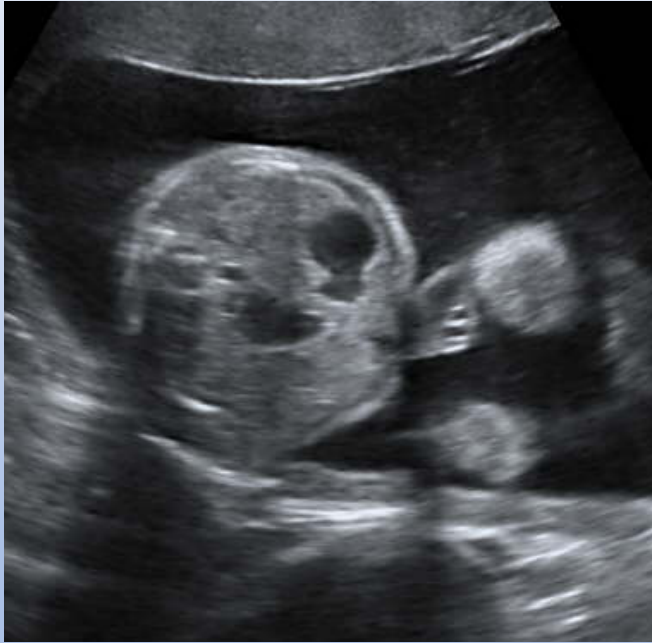

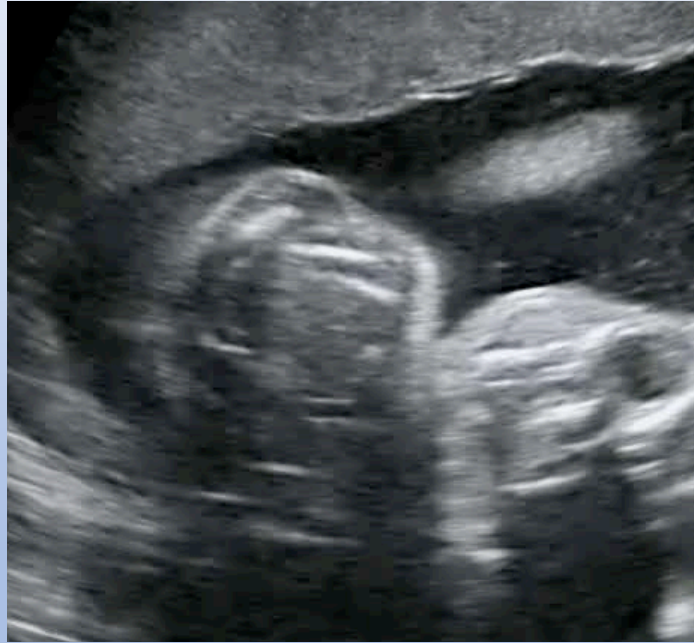

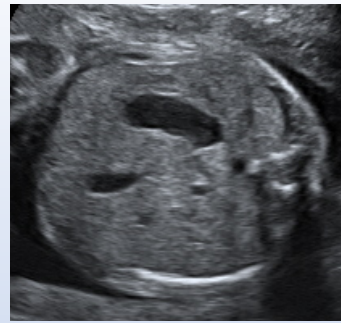

Normal or Abnormal Appearances?

1. Skull
2. Brain, level of ventricles
3. Brain, post fossa
4. Chest – 4 chamber view
5. Abdomen – stomach
- 6. Cord insertion/abdominal wall**
7. Kidneys and bladder
8. Amniotic fluid

Cord Insertion/Abdominal Wall

1. Normal gut herniation
2. Omphalocele
3. Gastroschisis



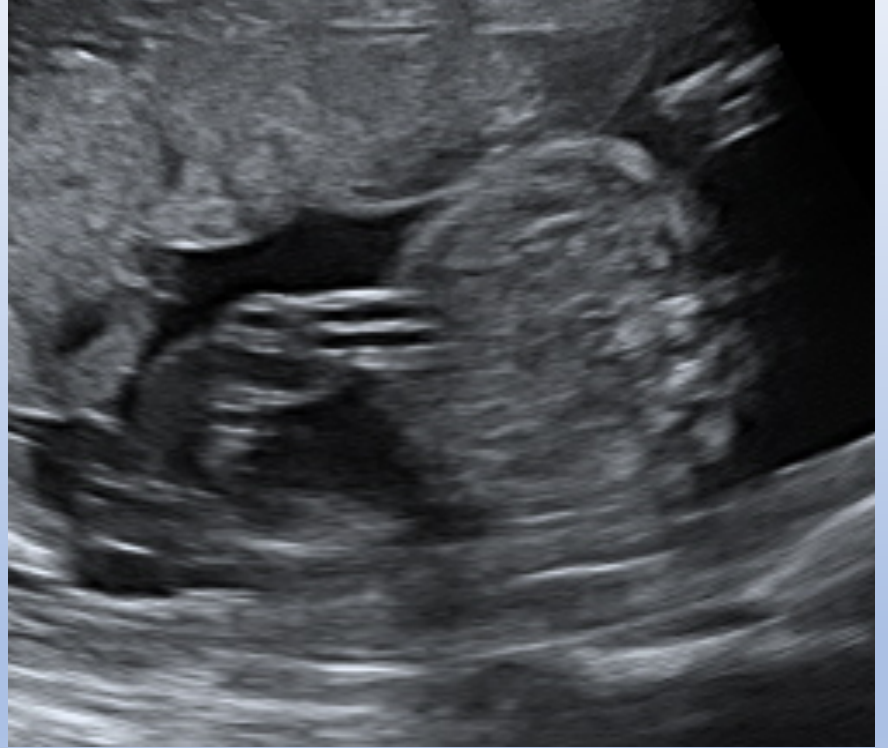

Normal Gut Herniation



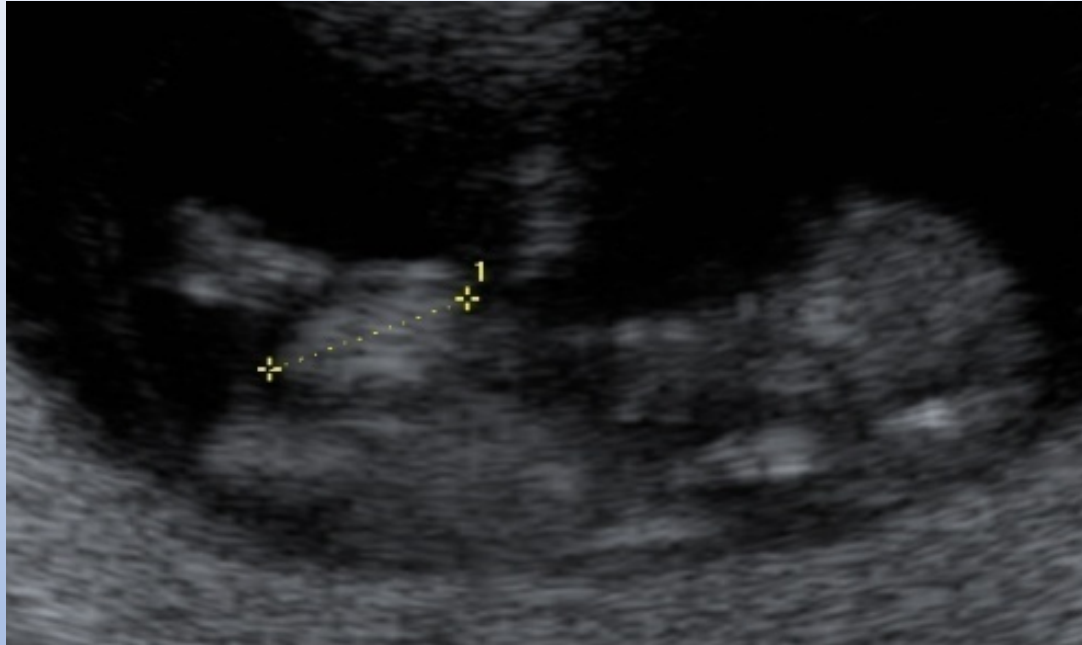

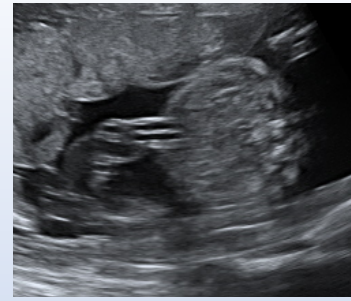

Fetuses have exomphalos at 9-10 weeks that resolves by 12 weeks

Omphalocele



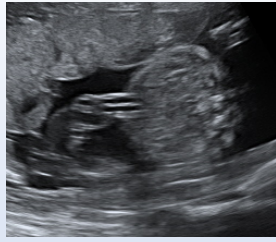

Abnormal cord insertion

- Cord inserts into apex of defect
- Contains liver +/- bowel etc
- Membrane covered

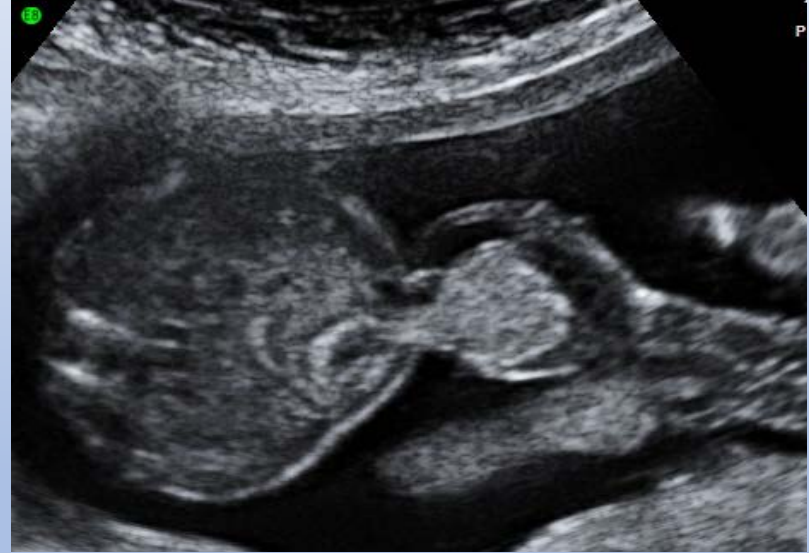

Gastroschisis



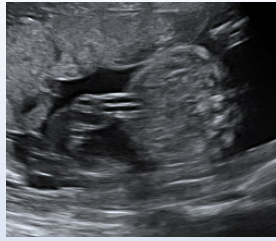

Normal cord insertion

- Defect below and to right of cord insertion
- Contains bowel only
- Free floating – no covering membrane



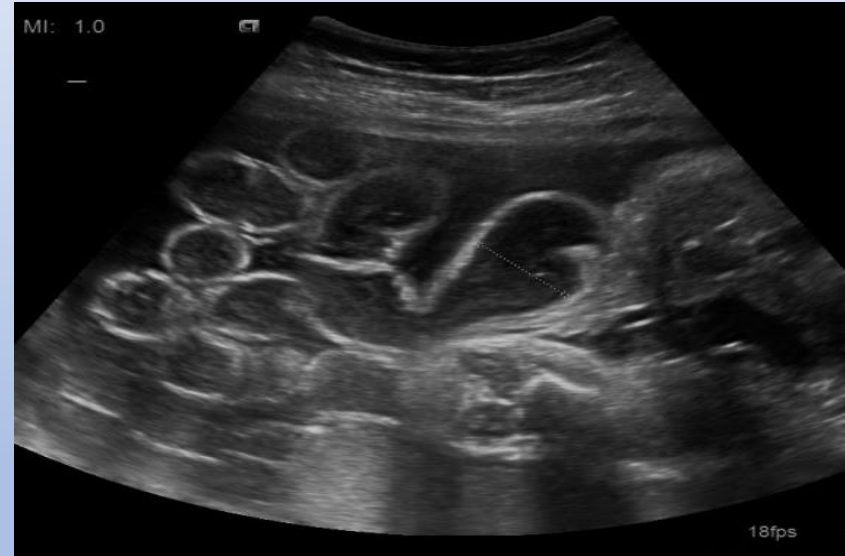

Normal or Abnormal Appearances?

1. Skull
2. Brain, level of ventricles
3. Brain, post fossa
4. Chest – 4 chamber view
5. Abdomen – stomach
6. Cord insertion/abdominal wall
- 7. Kidneys and bladder**
8. Amniotic fluid

Kidneys and Bladder



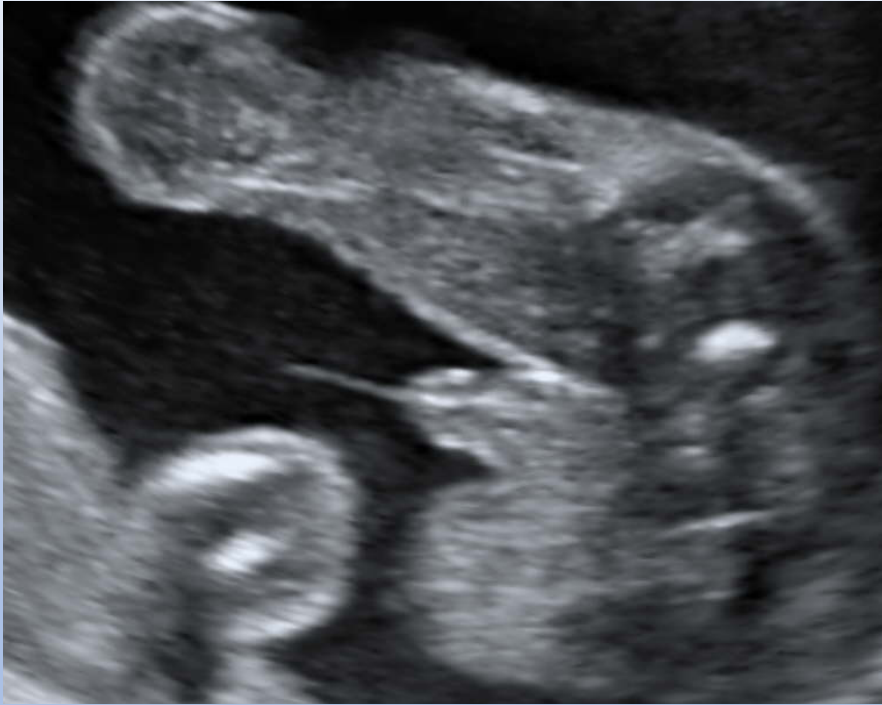

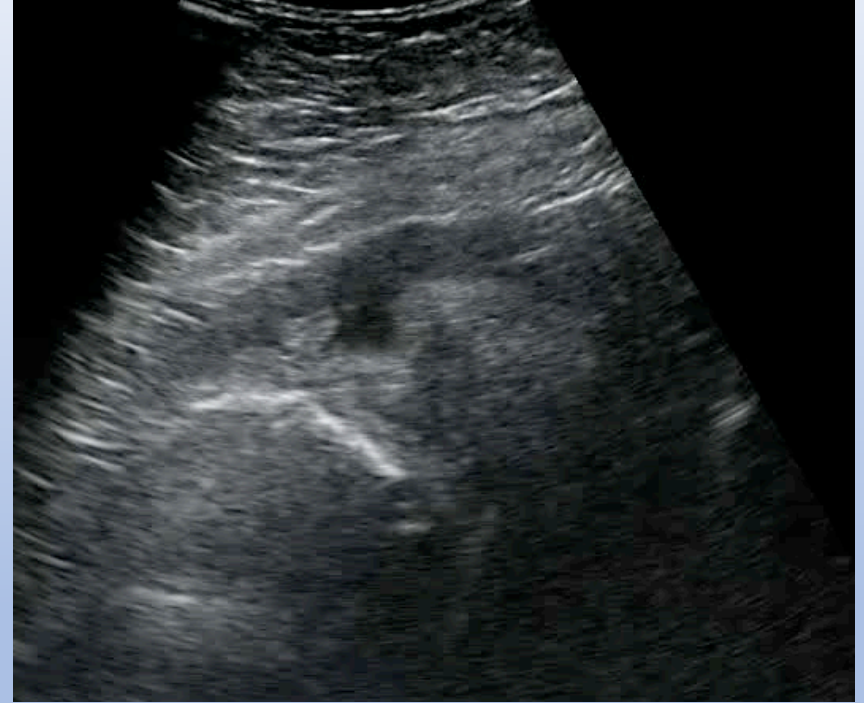

Kidneys and Bladder

1. Renal agenesis
2. Hydronephrosis
3. Bladder outlet obstruction



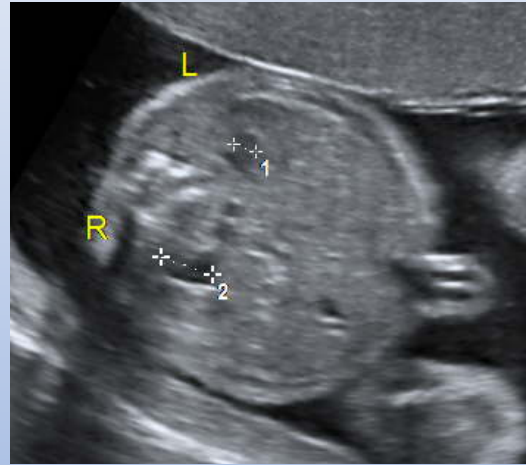

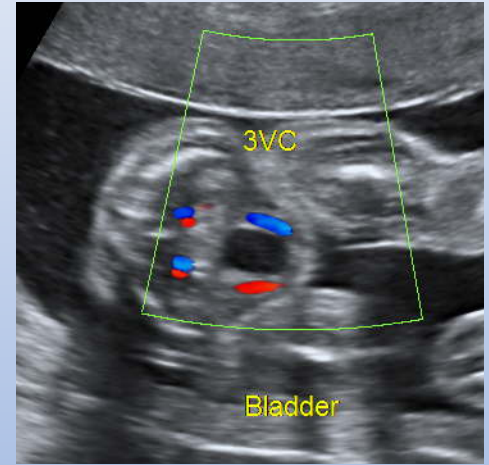

Urinary Tract Obstruction

1. Appearances dependent on

- Site of obstruction
- Unilateral or bilateral

2. Amniotic fluid volume

- Oligo/anhydramnios – bilateral and/or low (bladder outlet)
- Normal fluid - unilateral



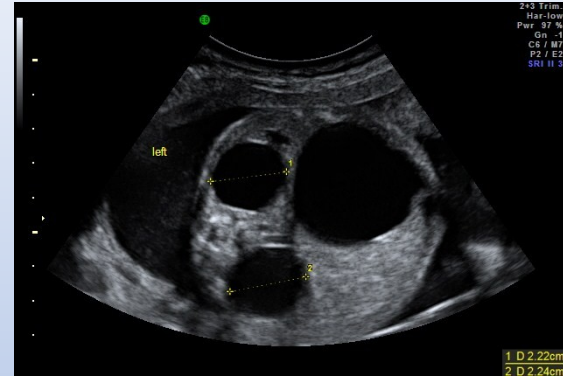

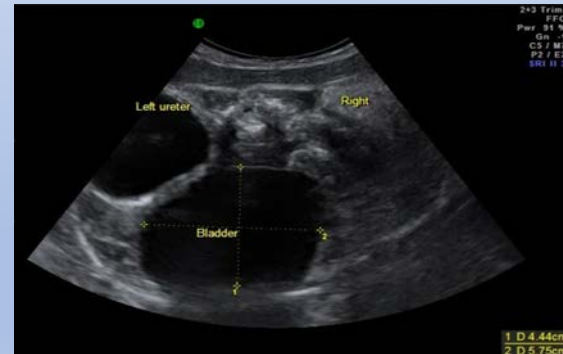

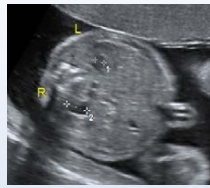

Renal Agenesis



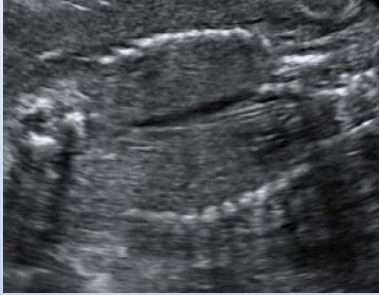

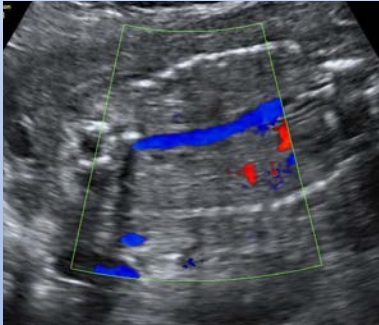

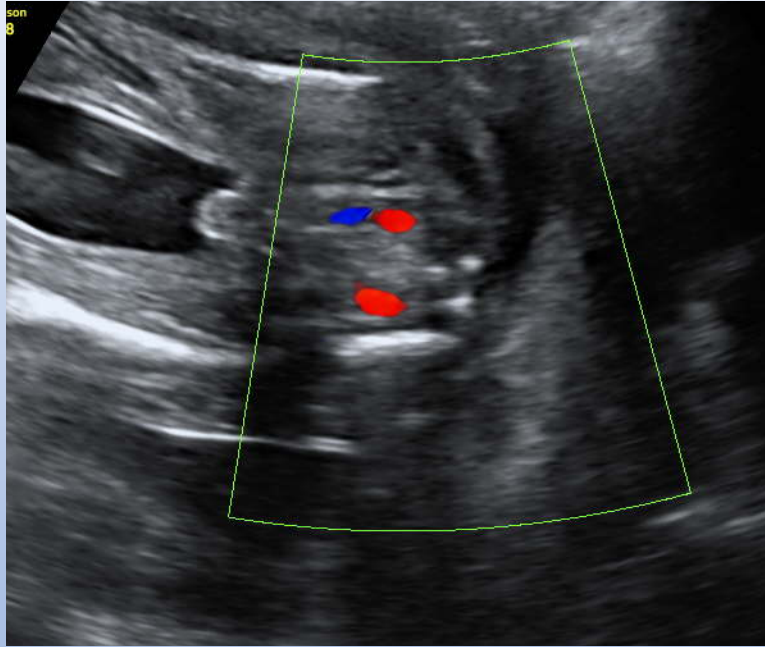

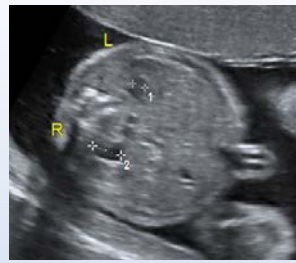

Hydronephrosis



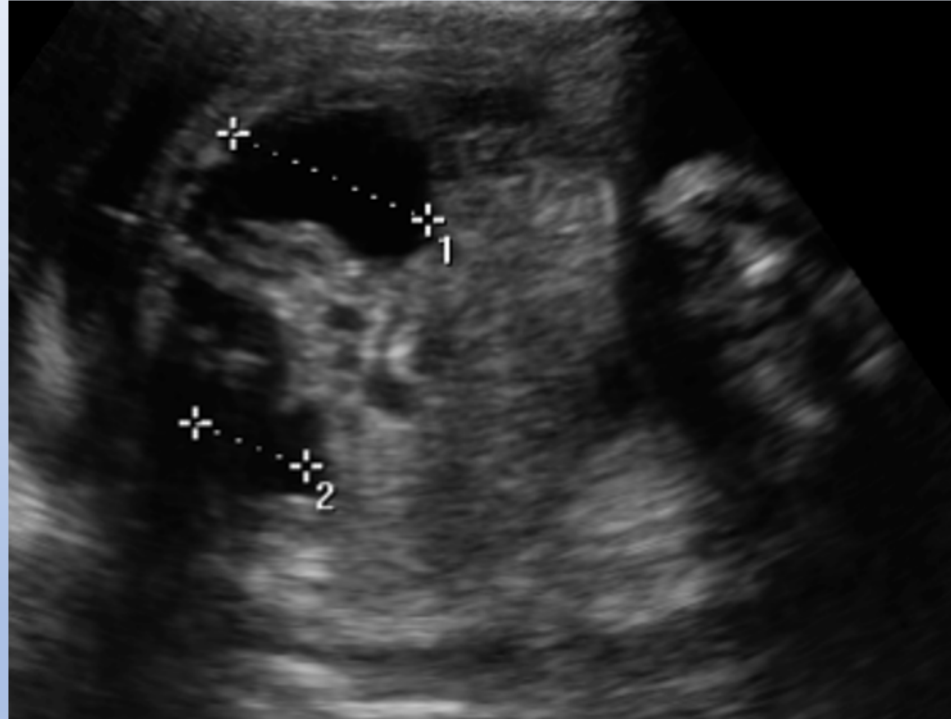

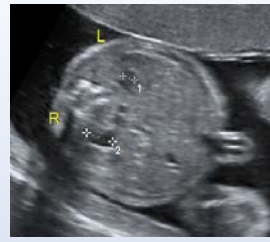

Bladder Outlet Obstruction



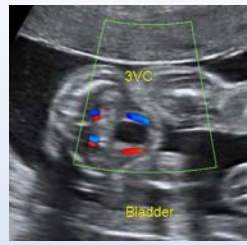

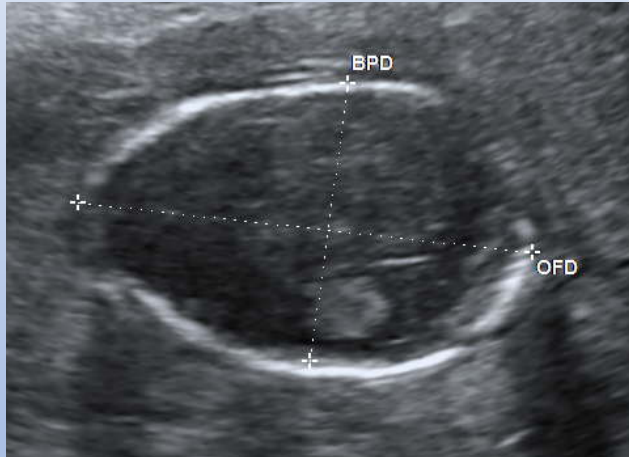

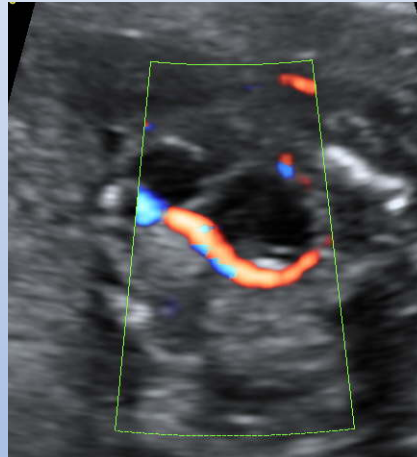

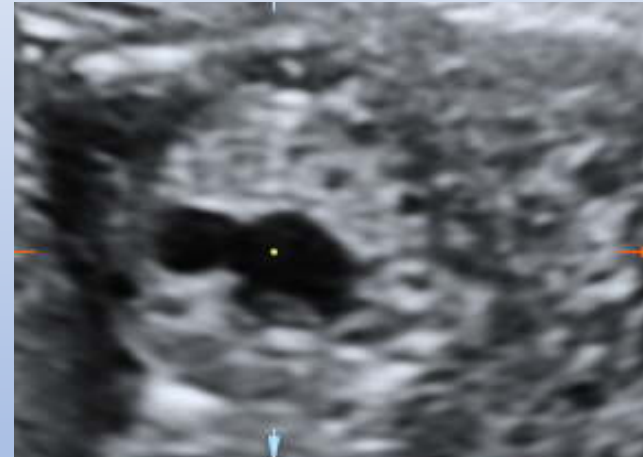

Bladder Outlet Obstruction



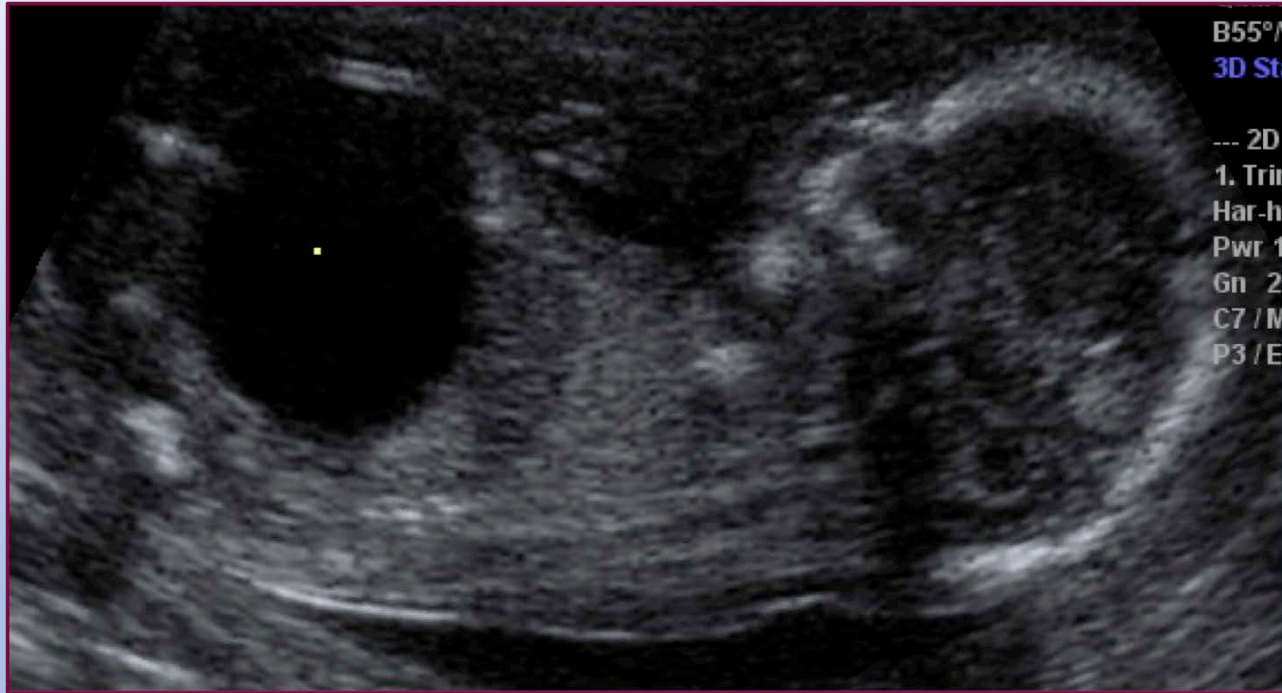

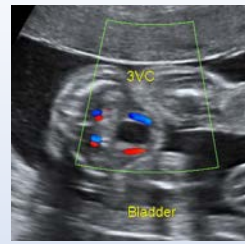

Normal or Abnormal Appearances?

1. Skull
2. Brain, level of ventricles
3. Brain, post fossa
4. Chest – 4 chamber view
5. Abdomen – stomach
6. Cord insertion/abdominal wall
7. Kidneys and bladder
- 8. Amniotic fluid**

Oligohydramnios: Causes

TABLE 9.1

Common Causes of Oligohydramnios

- Premature rupture of membranes
- Genitourinary abnormalities
- Uteroplacental insufficiency
- Postdates pregnancies

Polyhydramnios: Causes

TABLE 9.2

Common Causes of Polyhydramnios

- Gestational and pregestational diabetes
- Isoimmunization
- Fetal structural and chromosomal abnormalities
- Fetal infections
- Multiple pregnancies with Twin-Twin Transfusion Syndrome
- Idiopathic

Relative Sizes



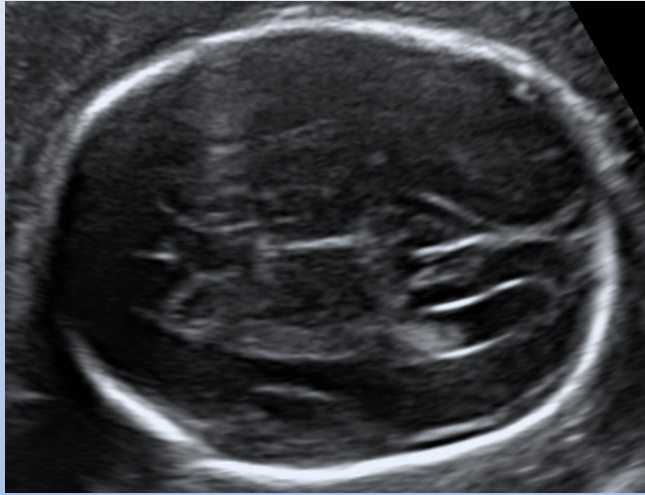

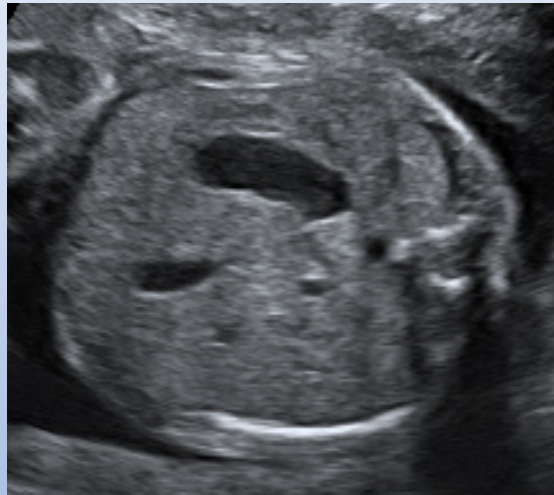

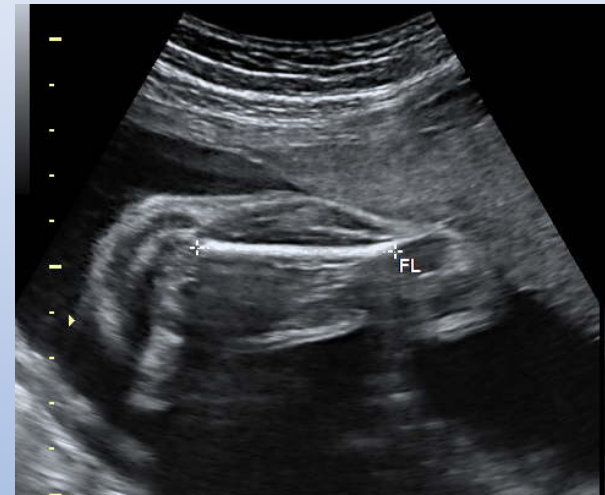

Key points

1. The key to identifying abnormalities is understanding the range of normal appearances at differing gestations
2. It is important to develop a consistent approach to each scan, rather than scanning randomly
3. Find the long axis of the fetus first and assess the appearances

Key points

4. Then assess the fetal anatomy in cross section starting with the head, assess skull and intracranial anatomy, measure the HC
5. Slide through the chest to the abdomen, assess situs, chest contents and upper abdomen, measure AC
6. Find FL by continuing to slide through lower abdomen and pelvis, assess abdominal wall, cord insertion, kidneys, bladder, spine and skin covering

Conclusions

Distinguishing between normal and abnormal ultrasound appearances requires:

- The development of a consistent scanning technique
- Paying rigorous attention to the quality of sections obtained
- Understanding how to manipulate the probe to improve poor sections
- Appreciating how the range of normal appearances, and therefore potentially abnormal appearances, changes with gestation

Questions?

- bloer@rad-aid.org