



## "Eosinophilic fasciitis: typical abnormalities, variants and differential diagnosis of fasciae abnormalities using MR imaging."

Kirchgesner, Thomas ; Dallaudière, Benjamin ; Omoumi, Patrick ; Malghem, Jacques ; Vande Berg, Bruno ; Lecouvet, Frédéric ; Houssiau, Frédéric ; Galant, Christine ; Larbi, Ahmed

### Abstract

Eosinophilic fasciitis is a rare condition. It is generally limited to the distal parts of the arms and legs. MRI is the ideal imaging modality for diagnosing and monitoring this condition. MRI findings typically evidence only fascial involvement but on a less regular basis signal abnormalities may be observed in neighboring muscle tissue and hypodermic fat. Differential diagnosis of eosinophilic fasciitis by MRI requires the exclusion of several other superficial and deep soft tissue disorders.

Document type : *Article de périodique (Journal article)*

## Référence bibliographique

Kirchgesner, Thomas ; Dallaudière, Benjamin ; Omoumi, Patrick ; Malghem, Jacques ; Vande Berg, Bruno ; et. al. *Eosinophilic fasciitis: typical abnormalities, variants and differential diagnosis of fasciae abnormalities using MR imaging..* In: *Diagnostic & Interventional Imaging*, Vol. 96, no. 4, p. 341-348 (2015)

DOI : 10.1016/j.diii.2014.06.018



REVIEW / *Muskuloskeletal imaging*

# Eosinophilic fasciitis: Typical abnormalities, variants and differential diagnosis of fasciae abnormalities using MR imaging



T. Kirchgesner<sup>a,\*</sup>, B. Dallaudière<sup>b,c</sup>, P. Omoumi<sup>a</sup>,  
J. Malghem<sup>a</sup>, B. Vande Berg<sup>a</sup>, F. Lecouvet<sup>a</sup>,  
F. Houssiau<sup>d</sup>, C. Galant<sup>e</sup>, A. Larbi<sup>a</sup>

<sup>a</sup> Service de radiologie, Département d'imagerie musculo-squelettique, Cliniques Universitaires Saint-Luc, avenue Hippocrate 10-1200, Brussels, Belgium

<sup>b</sup> Département d'imagerie, centre hospitalier universitaire Pellegrin, place Amélie-Léon-Rabat, 33000 Bordeaux, France

<sup>c</sup> Clinique du sport de Bordeaux-Mérignac, 2, rue Négrevergne, 33700 Mérignac, France

<sup>d</sup> Service de Rhumatologie, Cliniques Universitaires Saint-Luc, avenue Hippocrate 10-1200 Brussels, Belgium

<sup>e</sup> Service d'anatomo-pathologie, Cliniques Universitaires Saint-Luc, avenue Hippocrate 10-1200, Brussels, Belgium

## KEYWORDS

Fascia;  
Fasciitis;  
Eosinophilic;  
Shulman;  
MRI

**Abstract** Eosinophilic fasciitis is a rare condition. It is generally limited to the distal parts of the arms and legs. MRI is the ideal imaging modality for diagnosing and monitoring this condition. MRI findings typically evidence only fascial involvement but on a less regular basis signal abnormalities may be observed in neighboring muscle tissue and hypodermic fat. Differential diagnosis of eosinophilic fasciitis by MRI requires the exclusion of several other superficial and deep soft tissue disorders.

© 2015 Éditions françaises de radiologie. Published by Elsevier Masson SAS. All rights reserved.

Eosinophilic fasciitis is a rare condition that was first described by Shulman in 1974 [1]. Magnetic resonance imaging (MRI) is the ideal imaging modality both for diagnosing and monitoring this condition. MRI examination typically evidences only fascial involvement but on a less regular basis signal abnormalities may be observed in neighboring muscle tissue and hypodermic fat. Such abnormalities further complicate the differential diagnosis of eosinophilic fasciitis over other candidate superficial and deep soft tissue conditions such

\* Corresponding author. Tel.: +0032 495 79 41 67.

E-mail address: [thomas.kirchgesner@uclouvain.be](mailto:thomas.kirchgesner@uclouvain.be) (T. Kirchgesner).

as scleroderma, necrotizing fasciitis or myositis. Following an overview of fasciae anatomy, we will describe the clinical and biological specifics of eosinophilic fasciitis before detailing its typical MRI features, variants and differential diagnosis.

## Fasciae anatomy and physiology

In the limbs, fasciae consist of a continuous sheet or band of fibrous tissue that entirely covers a group of muscles to form a muscle compartment [2]. Superficial fasciae are underlying to the dermis. Fat may accumulate in this region and form a hypodermic layer of adipose tissue of varying thickness that contains nerves and vessels. Deep fascia, a more compact layer than superficial fascia formed by a dense array of collagen fibers, often cannot be distinguished from the muscle aponeurosis. Intermuscular septa extend from the deep fascia and separate various muscle groups into compartments. Although commonly used, the terms “superficial fascia” and “deep fascia” are considered as incorrect by the FICAT (Federative International Committee on Anatomical Terminology) due to the lack of international consensus on the histological terms used to refer to the different layers of connective tissue [3]. In addition, these terms do not always refer to the same structure when used by an anatomical pathologist, a surgeon or a radiologist.

To maintain consistency and avoid any confusion, it is recommended to use the international terminology that distinguishes cutaneous (superficial) fascia for the hypodermic vascular connective tissue, deep peripheral fascia for the fascia surrounding whole muscle groups and deep intermuscular fascia for intermuscular septa and aponeuroses [2–4].

## Eosinophilic fasciitis (Shulman’s syndrome)

Eosinophilic fasciitis, also known as Shulman’s syndrome, is characterized by sclerotic skin lesions associated with an increased sedimentation rate, hypergammaglobulinemia and eosinophilia [1,5]. Since the first description, no international consensus has been reached regarding official diagnostic criteria for this condition [6].

Eosinophilic fasciitis is a rare disease, the exact incidence of which is still unknown. Since Shulman’s first description, over 300 cases have been reported in the literature [6]. The average age of onset is approximately 40–50 years [7,8]. Depending on the studies, gender prevalence differences tend to vary, suggesting that the disorder is not sex-related [7–9]. Strenuous physical effort or trauma preceding the onset of symptoms is often among the main causal factors reported [7,8,10]. Some cases have been reported to occur after taking medication (statins, phenytoin, ramipril, subcutaneous heparin) or bacterial infection (borreliosis, mycoplasma) [6]. In one case the condition was found to be associated with lupus [11].

At least 10% of patients with eosinophilic fasciitis show some kind of blood disorder: thrombocytopenia, myelomonocytic leukemia, chronic lymphocytic leukemia and other myeloproliferative disorders [6]. However, it is still not clear whether these blood disorders cause the

fasciitis (paraneoplastic syndrome) or if, on the contrary, fasciitis triggers the blood disorder.

The pathophysiology of eosinophilic fasciitis is still unknown. Some authors have suggested that eosinophilia and tissue lesions could be caused by circulating T-cell clones and increased interleukin-5 production [12]. This hypothesis is supported by the fact that the contents of the vacuoles of polymorphonuclear leukocytes and related neurotoxins are involved in fascia fibrosis [6]. Other authors have suggested that mast cells and cytokines cause eosinophilia which is observed in eosinophilic fasciitis patients [13].

Clinical manifestations serve as a guide for diagnosis. Up to 90% of patients present with cutaneous manifestations, which include edema, skin induration or so-called orange peel or cobblestone skin with hyperpigmentation [7]. The condition usually comprises two phases: the early phase, characterized by non-specific symptoms such as edema of the limbs that becomes tender and sometimes painful, gradually gives way to the established stage during the course of which edema disappears and is replaced by painless skin induration. Venous furrowing along the veins within the infiltrated area, also called the “groove sign”, is observed in nearly half of the patients and is highly evocative of fasciitis or deep fibrosis [6]. The condition predominately affects the distal parts of the limbs and more rarely the front of the neck and trunk. It is generally symmetric and patients are more likely to have symptoms on the arms (88%) than on the legs (70%) [10,14]. The head is generally not affected, and the hands and feet are rarely involved [15,16]. Typically Raynaud’s phenomenon is not present and normal findings are observed with capillaroscopy [6]. Skin manifestations are often associated with myalgia (67–86% of patients) and joint contractures or inflammatory arthralgia (up to 40% of patients) [10,14].

Eosinophilia is observed in 63 to 93% of patients and, although important in nature, tends to decrease or even disappear as the condition becomes established. Therefore, although highly evocative, eosinophilia is not indispensable for diagnosis [10,14,17]. No relationship has been found between the degree of eosinophilia and the severity of the disease [7,8,17].

An inflammatory syndrome is common with increased C-reactive protein levels (55%), a greater erythrocyte sedimentation rate (up to 63%) and generally polyclonal hypergammaglobulinemia (more than 50% of patients) [6].

Autoimmune screening for ANCA and anti-DNA/ENA antibodies is negative, although anti-nuclear antibodies may be detected in 15–20% of cases [6].

In practice, diagnosis is made based on deep skin biopsy (skin and muscle) of skin abnormalities, which evidences a thickening of the fascia due to lymphocyte and plasma cell infiltration with a varying percentage of eosinophil granulocytes. Eosinophils can actually be absent in fascia biopsies although eosinophilia is observed in blood samples. For this reason, it seems preferable to designate the condition as “fasciitis with eosinophilia” rather than “eosinophilic fasciitis” [18].

In the same way as for diagnostic criteria, there is no general consensus with regard to therapy and assessment of the patients’ response to treatment. In practice, high doses of corticosteroids are given as first-line treatment (0.5–1 mg per kg and per day). The dose is gradually

decreased over a period of several months to several years depending on the clinical course of the condition [6]. Numerous alternatives have been advanced in cases of persistent eosinophilic fasciitis, notably immunosuppressive drugs such as methotrexate. When the prognosis is not determined by the presence of a blood disorder, corticosteroid therapy generally leads to a favorable outcome with partial or complete remission in 70–90% of cases [7,10]. In the patient population studied by Lebeaux et al., corticosteroid therapy was continued on average for 45 months  $\pm$  31 months and adjunctive immunosuppressive therapy was required in 44% of cases and lasted on average 24.7 months ( $\pm$  23.3 months) [10]. Complete remission was observed in 36% of patients who received this combination treatment.

Prognosis factors associated with a risk of poor response to treatment and a greater risk of residual fibrosis are skin lesions with morphea, onset of symptoms before age 12, spread of lesions to the trunk and dermal fibrosclerosis evidenced by histology [17]. Poor prognosis was also associated with an absence of high doses of corticosteroid therapy as first-line treatment and a delay of more than 6 months between the onset of symptoms and diagnosis [6].

## MRI findings in eosinophilic fasciitis

### Typical form

Although not strictly required for diagnosis, MRI is carried out on a regular basis as part of the initial assessment of eosinophilic fasciitis. It is the ideal imaging modality both for diagnosing and monitoring the course of this condition [16].

In accordance with published data, the minimal acquisition protocol consists in T1-weighted SE images and short tau inversion recovery (STIR) images in the axial plane. Injection of a gadolinium-based contrast agent is not performed systematically. However when performed, it is followed by a fat-saturated T1-weighted SE sequence in the axial plane. The condition is generally bilateral so both limbs should be studied on a comparative basis.

Prior to the injection of contrast agent, MR images typically show a thickening of deep fasciae (peripheral deep fasciae and more rarely intermuscular fasciae) on T1-weighted sequences that appears with a relatively higher signal intensity than that of muscle tissue on fat-suppressed or fat-saturated T2-weighted sequences [16]. Following injection of a gadolinium-based contrast agent, thickened fasciae appear with markedly enhanced signal intensity (Fig. 1). Abnormalities are typically limited to the fasciae, sparing muscles and hypodermic fat. MRI also helps to identify the most affected regions where biopsies should be collected [19]. MRI is also useful to follow the course of the disease in treated patients. Although the evolution of laboratory abnormalities following treatment was variable, Baumann et al. found that MRI findings were closely correlated with the disease's clinical evolution with complete disappearance of imaging abnormalities in fully remitted patients and incomplete regression in patients who responded only partially to treatment (Fig. 2) [16]. Nevertheless, no strict



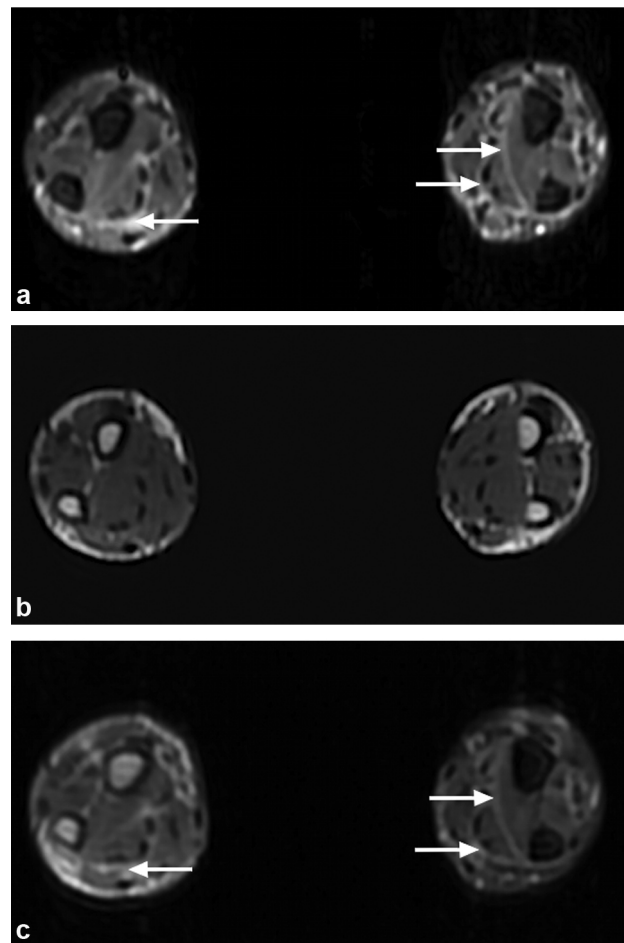

**Figure 1.** Typical MRI features of eosinophilic fasciitis in a 37-year-old man. Axial STIR-weighted (a) and T1SE-weighted sequences before (b) and after (c) injection of gadolinium-based contrast agent. Symmetric bilateral involvement in the forearms with thickening and high signal intensity (STIR-weighted sequence) of the deep fasciae with enhancement (arrows).

criteria have been defined to assess the response to treatment using MRI, the response to treatment being simply referred to as partial or complete depending on whether fascia abnormalities persist following treatment [16]. In the absence of a prospective study, the optimal or recommended timing between starting treatment and MRI follow-up has yet to be determined for eosinophilic fasciitis. Kissin et al. recently evaluated whether the thickness and compressibility of subcutaneous tissue measured by ultrasound examination could be of help in diagnosing eosinophilic fasciitis. However, the usefulness of this technique seemed limited when compared with magnetic resonance [20].

### Variants

On a less regular basis, abnormalities of both the fasciae and neighboring tissues are observed on MRI. In some cases, the hyperintense signal intensity on T2-weighted images and enhancement have been reported to extend to the muscle fibers and subcutaneous fat adjacent to the affected fasciae (Fig. 3) [16,21,22]. In a group of eight patients studied



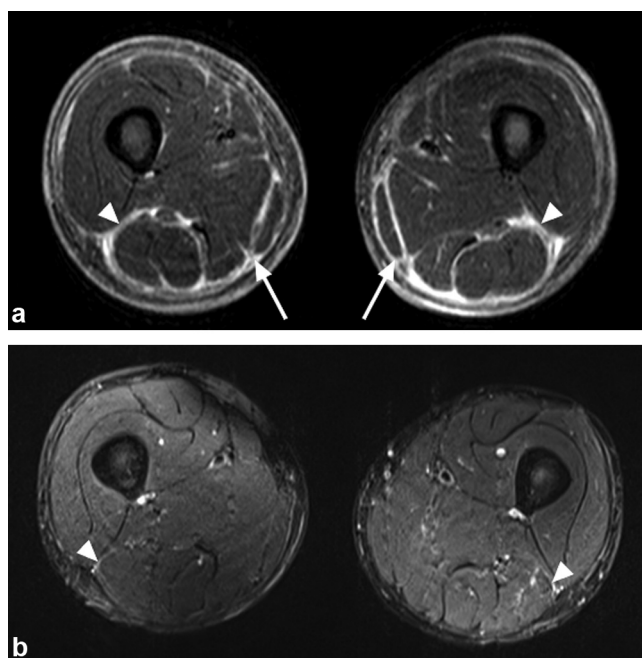

**Figure 2.** Typical MRI features of eosinophilic fasciitis in a 52-year-old man before and after treatment. a. Axial STIR-weighted sequence showing bilateral symmetric thickening and high signal intensity in peripheral deep fasciae (arrows) and intermuscular fasciae (arrowheads), mainly in the posterior muscle compartments of the thigh. b. Identical sequence performed 12 months later following long-term corticosteroid therapy showing clear regression of the lesions. The latter are barely visible with only very mild focal high signal intensity in the deep intermuscular fasciae (arrowheads).

by Baumann et al., such abnormalities were visible in the muscles adjacent to the fasciae in 3 cases (37.5%) and in subcutaneous tissue in 2 cases (25%) [16]. In the series by Moulton et al., the abnormalities extended to muscle fibers adjacent to the fasciae in the 12 cases assessed during the acute phase (less than 6 months) and in 2 out of 3 cases assessed following implementation of corticosteroid therapy during the subacute phase (between 6 and 12 months after the onset of symptoms) [23]. Nonetheless, such signal abnormalities in muscle or hypodermic tissue remain of lesser importance and fasciae abnormalities are still the main MRI finding. In addition, these secondary abnormalities are always limited to neighboring tissues and therefore probably reflect the extension of inflammation to the muscles directly next to the fascia, as can be observed at histological analysis [16,24]. As for the hypodermic signal abnormalities observed in the report by Baumann et al., they could be explained by panniculitis-like sclerotic and fibrous changes [16]. The exact frequency of these atypical presentations of eosinophilic fasciitis has yet to be determined and no relationship has been reported up to date between the severity of the condition and extended MRI abnormalities.

## MRI and differential diagnosis

The main differential diagnoses for eosinophilic fasciitis using MRI include superficial and deep tissue (dermis, hypodermis, muscle) conditions such as the following.



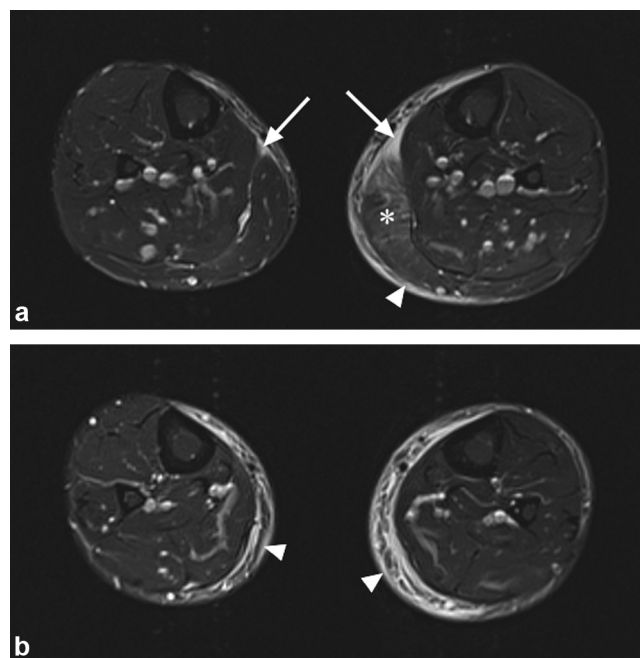

**Figure 3.** MRI variant of eosinophilic fasciitis in a 36-year-old man. STIR-weighted axial sequence of the upper (a) and medium (b) thirds of the legs showing asymmetric predominantly left-sided involvement with moderate thickening (high signal intensity) of the deep intermuscular fasciae (arrows) associated with infiltration (high signal intensity on STIR-weighted sequence) of the anterior portion of the left medial gastrocnemius muscle (asterisk) and hypodermic tissue (arrowheads).

## Cutaneous scleroderma or morphea

The MRI findings of cutaneous scleroderma or morphea are generally limited to the skin and subcutaneous fat but can however frequently extend to the deep fasciae and muscles, and rarely to bone marrow and joints (Figs. 4, 5) [25]. During the inflammatory phase of these conditions, lesions consist of a thickening of the dermis and a variable degree of subcutaneous tissue infiltration that appears as a hypointense signal on T1-weighted sequences and a hyperintense signal on T2-weighted STIR sequences or T1-weighted sequences following administration of a gadolinium chelate. Fascia thickening is however limited compared to that observed in the typical form of eosinophilic fasciitis [25]. Calcifications (calcinosis) may be observed in soft tissue, but are not disease-specific [26].

Other connective tissue diseases may show abnormalities of deep soft tissues. For example, systemic lupus erythematosus and Sjögren's syndrome are sometimes associated with myositis-like abnormal MRI muscle signal intensities [27]. The distribution of such abnormalities can be variable, focal or diffuse [27,28] and may be associated with bone abnormalities [29].

## Stasis edema

Stasis edema is characterized by an infiltration of hypodermic tissue that appears as a hyperintense signal on T2-weighted images, of generally diffuse and symmetric distribution, that is not enhanced after injection



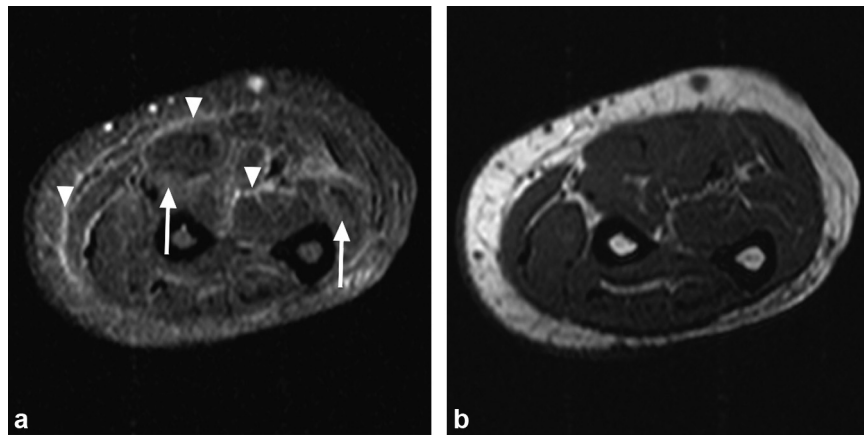

**Figure 4.** Fasciitis of the right forearm of a 39-year-old woman with systemic sclerosis. Axial STIR and T1SE-weighted sequences. Diffuse fascial thickening (high signal intensity on STIR-weighted sequence) (arrowheads) with adjacent muscle infiltration (arrows).



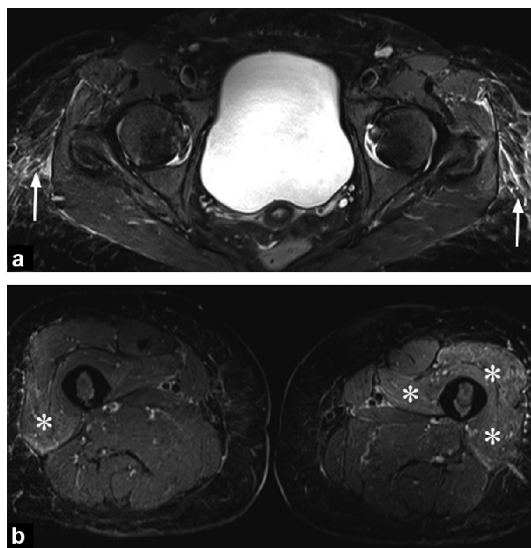

**Figure 5.** Myositis of the lower limb in a 54-year-old woman with systemic sclerosis. Axial STIR-weighted sequences clearly reveal edematous infiltrated hypodermic fat next to the gluteus maximus (a: arrows) associated with edema-like signal abnormalities of the muscles of the anterior compartments of the left, and to a lesser extent right, thighs (b: asterisks).

of gadolinium-based contrast agent ('cold edema') [4] (Fig. 6).

### Erysipelas

Erysipelas is a common dermo-hypodermis caused by bacterial infection that is clinically diagnosed. MRI is not indicated for its typical form, but if performed, reveals subcutaneous infiltration of high intensity on T2-weighted images extending to the fasciae, of typically asymmetric and more or less localized distribution, that is enhanced following injection of gadolinium-based contrast agent ('hot edema') [4] (Fig. 7).

### Necrotizing fasciitis

Necrotizing fasciitis is a rare but potentially lethal infection. MRI assessment is used to evaluate the depth of the lesions, localize abscesses in soft tissues and guide surgical management. Although in theory easy, it is often more difficult in practice to differentiate between superficial lesions that can be managed medically and deep lesions that require surgical management [4]. Necrotizing fasciitis is characterized by deep intermuscular fasciae involvement, a sensitive but fairly non-specific sign that can be associated



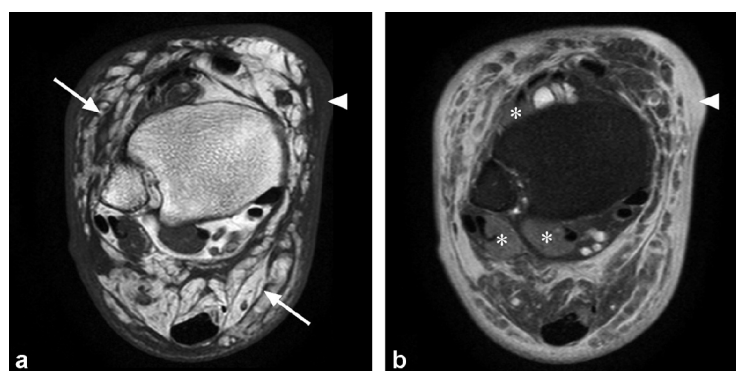

**Figure 6.** Stasis edema from the ankle of a 79-year-old woman with heart failure. Axial T1 (a) and STIR-weighted (b) sequences of the distal third of the right leg. Diffuse fluid infiltration of dermal (arrowheads) and hypodermal (arrows) tissue is visible (low signal intensity on T1-weighted and high signal intensity on STIR-weighted sequences). No muscle involvement (asterisks) was observed.



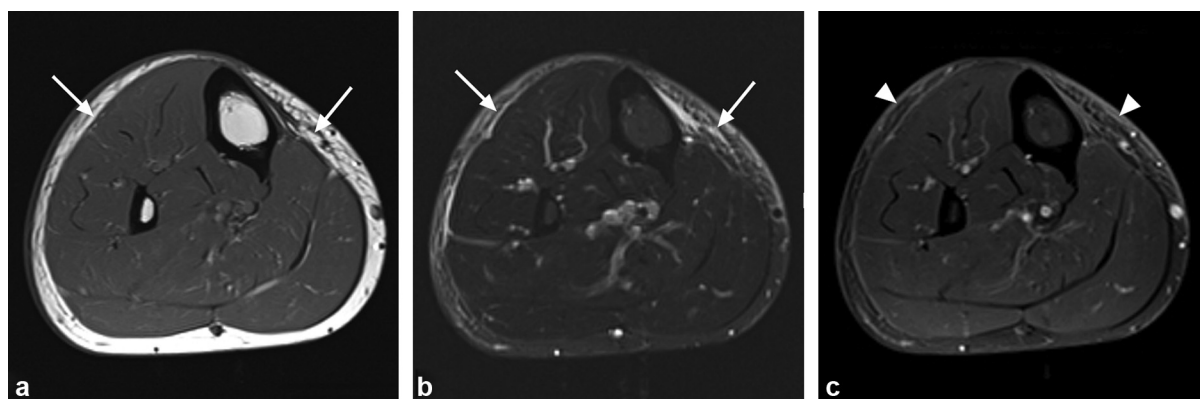

**Figure 7.** Bacterial dermo-hypodermis (erysipelas) of the anteromedial aspect of the right lower leg in a 66-year-old woman. Fluid infiltration of hypodermic tissue (low signal intensity on T1-weighted sequence; a: arrows). The STIR sequence provides improved visibility (b: arrows) with enhancement (c: arrowheads) and no involvement of muscles or deep fasciae.

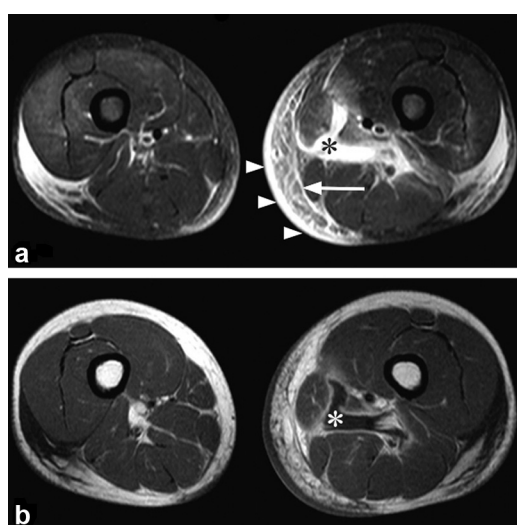

**Figure 8.** Necrotizing fasciitis in the left thigh of a 34-year-old man with *Staphylococcus aureus* septicemia. a. Axial STIR-weighted sequence showing thickening of the skin and infiltrated hypodermic fat on the medial thigh (arrowheads), as well as thickening of deep peripheral fasciae (arrow) and, to a greater extent, deep intermuscular fasciae (black asterisk). b. Axial T1SE-weighted sequence after injection of gadolinium-based contrast agent highlighting non-enhanced fluid collection (white asterisk) within thickened enhanced deep intermuscular fasciae.

with abscesses that are generally better visualized following injection of gadolinium-based contrast agent (Fig. 8) [4]. Diffuse muscular edema is often observed [28]. An additional but inconsistent feature is the presence of gas (a hypointense signal whatever the sequence) that is strongly evocative of necrosis.

### Myositis or inflammatory myopathies

Myositis or inflammatory myopathies are general terms used to qualify several conditions, the main subcategories being dermatomyositis, polymyositis and inclusion body myositis [30]. The MRI findings for these myopathies are hyperintense muscle signal on fat-suppressed T2-weighted sequences with contrast enhancement. Bilateral



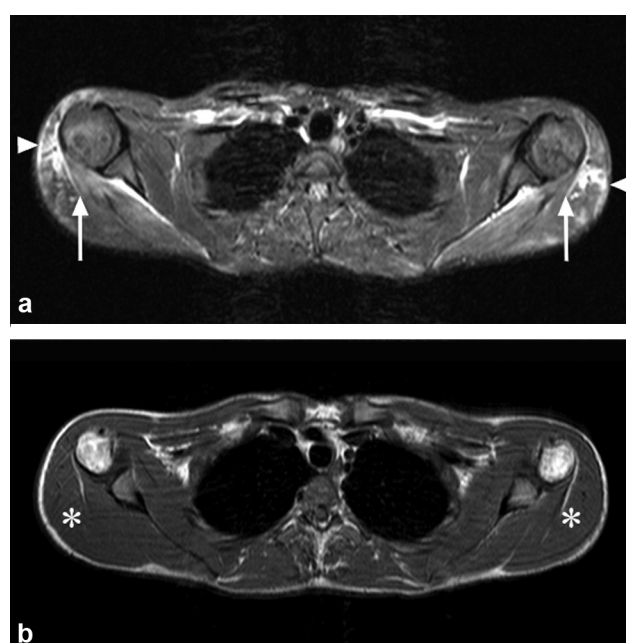

**Figure 9.** Dermatomyositis in a 19-year-old man with symmetric multifocal skin rash and inflammatory-like joint pain predominating in the upper limbs. a. Axial STIR-weighted sequence showing symmetric involvement with high signal infiltrated cutaneous tissues (arrowheads) and thickening (high signal intensity) of the deep peripheral fasciae of the deltoids (arrows). b. Axial T1-weighted sequence showing neither amyotrophy nor fatty involution of affected muscle groups (asterisks).

and symmetric involvement is generally observed in dermatomyositis and polymyositis, less frequently in inclusion body myositis and the condition is generally localized within a muscle in patients with focal myositis [27]. T1-weighted sequences are used to evaluate the chronic manifestation of the disease, i.e. amyotrophy and fatty involution of affected muscle groups. Dermatomyositis is characterized clinically by the presence of skin lesions which were, in the 14 cases described by Yoshida *et al.*, systematically associated with fascia involvement (Fig. 9) [31]. In the population of 25 patients with progressive polymyositis studied by Dion *et al.*, muscle signal abnormalities predominated along the fasciae





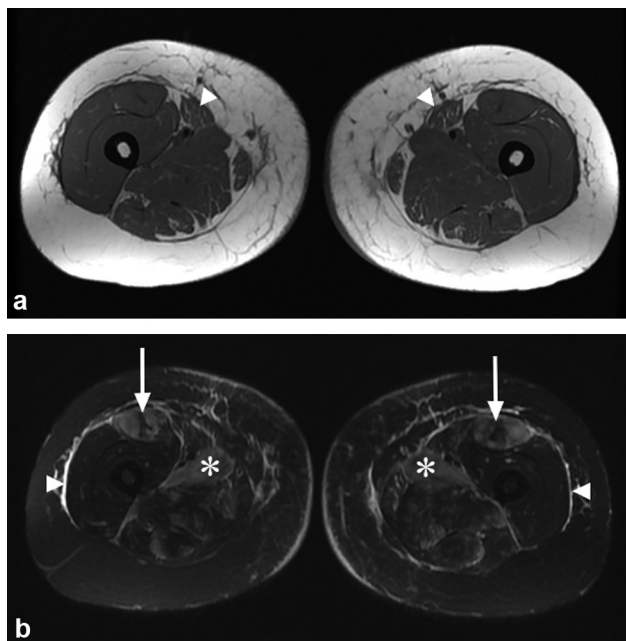

**Figure 10.** Polymyositis in a 33-year-old woman with muscle pain in all four limbs. MRI of the thighs: a. Axial T1-weighted sequence showing discrete symmetric fatty involution of the antero-medial and posterior compartments (arrowheads). b. Axial T2 STIR-weighted sequence showing symmetric muscle infiltration (high signal intensity) especially in the rectus femoris (arrows) and adductor longus (stars) muscles. Symmetric infiltration (high signal intensity) of the deep peripheral fasciae was also observed (arrowheads).

(usually global involvement) or the posterior compartments of the thigh (Fig. 10) [32].

The signal abnormalities of deep fasciae observed on T2-weighted MR images are therefore not specific and can be observed in various conditions such as from ruptured popliteal cyst or necrotizing fasciitis [33]. It is therefore essential that imaging results be combined with clinical, laboratory and if necessary anatomical pathology data before making diagnosis.

## Conclusion

Eosinophilic fasciitis is a rare disease. Diagnosis is guided by its clinical manifestations and then further confirmed by anatomical pathology examination of deep skin biopsies. MRI is the ideal imaging modality both for selecting the best site for biopsy and monitoring the course of the disease following initiation of treatment. MRI findings for the typical form generally evidence only fasciae involvement, but less frequently MRI signal abnormalities may be observed in the muscle and hypodermic tissue adjacent to the fascia. Differential diagnosis of eosinophilic fasciitis by MRI requires the exclusion of other superficial and deep subcutaneous tissue conditions that produce abnormal signal intensities for the fascia. It is therefore crucial that imaging be combined with all other data (clinical, laboratory and anatomical pathology) if eosinophilic fasciitis is suspected.

## Disclosure of interest

The authors declare that they have no conflicts of interest concerning this article.

## References

- [1] Shulman LE. Diffuse fasciitis with eosinophilia: a new syndrome? *Trans Assoc Am Physicians* 1975;88:70–86.
- [2] Benjamin M. The fascia of the limbs and back—a review. *J Anat* 2009;214:1–18.
- [3] Kumka M, Bonar J. Fascia: a morphological description and classification system based on a literature review. *J Can Chiropr Assoc* 2012;56:179–91.
- [4] Malghem J, Lecouvet FE, Omoumi P, Maldague BE, Vande Berg BC. Necrotizing fasciitis: contribution and limitations of diagnostic imaging. *Joint Bone Spine* 2013;80:146–54.
- [5] Shulman LE. Diffuse fasciitis with hypergammaglobulinemia and eosinophilia: a new syndrome? *J Rheumatol* 1984;11:569–70.
- [6] Lebeaux D, Sène D. Eosinophilic fasciitis (shulman disease). *Best Pract Res Clin Rheumatol* 2012;26:449–58.
- [7] Lakhanpal S, Ginsburg WW, Michet CJ, Doyle JA, Moore SB. Eosinophilic fasciitis: clinical spectrum and therapeutic response in 52 cases. *Semin Arthritis Rheum* 1988;17:221–31.
- [8] Bischoff L, Derk CT. Eosinophilic fasciitis: demographics, disease pattern and response to treatment: report of 12 cases and review of the literature. *Int J Dermatol* 2008;47:29–35.
- [9] Antic M, Lautenschlager S, Itin PH. Eosinophilic fasciitis 30 years after - what do we really know? Report of 11 patients and review of the literature. *Dermatology* 2006;213:93–101.
- [10] Lebeaux D, Francès C, Barete S, Wechsler B, Dubourg O, Renoux J, et al. Eosinophilic fasciitis (shulman disease): new insights into the therapeutic management from a series of 34 patients. *Rheumatology (Oxford)* 2012;51:557–61.
- [11] Mrabet D, Saadi F, Chelly I, Trojet S, Zaraq I, Sahli H, et al. A case of shulman disease in a patient with systemic lupus erythematosus. *Lupus* 2010;19:1674–5.
- [12] French LE, Shapiro M, Junkins-Hopkins JM, Wolfe JT, Rook AH. Eosinophilic fasciitis and eosinophilic cellulitis in a patient with abnormal circulating clonal T cells: increased production of interleukin 5 and inhibition by interferon alfa. *J Am Acad Dermatol* 2003;49:1170–4.
- [13] Shakoory B, Fitzgerald SM, Lee SA, Chi DS, Krishnaswamy G. The role of human mast cell-derived cytokines in eosinophil biology. *J Interferon Cytokine Res* 2004;24:271–81.
- [14] Daniel RS, Lavery S, Maize JC, Brown AN, Bolster MB. Unilateral eosinophilic fasciitis: an under-recognized subtype? *J Clin Rheumatol* 2009;15:247–9.
- [15] Spinner RJ, Ginsburg WW, Lie JT, Kumta SM, Leung PC. Atypical eosinophilic fasciitis localized to the hands and feet: a report of four cases. *J Rheumatol* 1992;19:1141–6.
- [16] Baumann F, Brühlmann P, Andreisek G, Michel BA, Marincek B, Weishaupt D. MRI for diagnosis and monitoring of patients with eosinophilic fasciitis. *AJR Am J Roentgenol* 2005;184:169–74.
- [17] Endo Y, Tamura A, Matsushima Y, Iwasaki T, Hasegawa M, Nagai Y, et al. Eosinophilic fasciitis: report of two cases and a systematic review of the literature dealing with clinical variables that predict outcome. *Clin Rheumatol* 2007;26:1445–51.
- [18] Naoui A, Bouslama K, Abdallah M, Hamzaoui S, Arbi T, Bahri F, et al. Eosinophilic fasciitis (shulman's disease): a case series of 11 patients. *Rev Med Interne* 2010;31:535–9.
- [19] Desvignes-Engelbert A, Saulière N, Loeuille D, Blum A, Chary-Valkenaere I. Polymyalgia revealing eosinophilic fasciitis in a young male: contribution of magnetic resonance imaging. *Joint Bone Spine* 2010;77:367–8.



- [20] Kissin EY, Garg A, Grayson PC, Dubreuil M, Vradii D, York M, et al. Ultrasound assessment of subcutaneous compressibility: a potential adjunctive diagnostic tool in eosinophilic fasciitis. *J Clin Rheumatol* 2013;19:382–5.
- [21] Le Tallec Y, Arlet P, De La Roque PM, et al. Magnetic resonance imaging in eosinophilic fasciitis. *J Rheumatol* 1991;18:636–7.
- [22] Al-Shaikh A, Freeman C, Avruch L, McKendry RJ. Use of magnetic resonance imaging in diagnosing eosinophilic fasciitis. Report of two cases. *Arthritis Rheum* 1994;37:1602–8.
- [23] Moulton SJ, Kransdorf MJ, Ginsburg WW, Abril A, Persellin S. Eosinophilic fasciitis: spectrum of MRI findings. *AJR Am J Roentgenol* 2005;184:975–8.
- [24] Michet CJ, Doyle JA, Ginsburg WW. Eosinophilic fasciitis: report of 15 cases. *Mayo Clin Proc* 1981;56:27–34.
- [25] Horger M, Fierlbeck G, Kuemmerle-Deschner J, Tzaribachev N, Wehrmann M, Claussen CD, et al. MRI findings in deep and generalized morphea (localized scleroderma). *AJR Am J Roentgenol* 2008;190:32–9.
- [26] Freire V, Becce F, Feydy A, Guérini H, Campagna R, Allanore Y, et al. MDCT imaging of calcinosis in systemic sclerosis. *Clin Radiol* 2013;68:302–9.
- [27] Schulze M, Kötter I, Ernemann U, Fenchel M, Tzaribatchev N, Claussen CD, et al. MRI findings in inflammatory muscle diseases and their noninflammatory mimics. *AJR Am J Roentgenol* 2009;192:1708–16.
- [28] McMahon CJ, Wu JS, Eisenberg RL. Muscle edema. *AJR Am J Roentgenol* 2010;194:W284–92.
- [29] Fechner A, Hummel V, Moustarhif M, Manelfe J, Schouman-Claeys E, Dallaudière B. Systemic lupus erythematosus with polyarthralgias due to myelofibrosis in a 49-year-old female. *Diagn Interv Imaging* 2014;95:323–4.
- [30] Dion E, Chérin P. Use of muscular MRI in inflammatory myopathies. *Rev Med Interne* 2004;25:435–41.
- [31] Yoshida K, Kurosaka D, Joh K, Matsushima S, Takahashi E, Hirai K, et al. Fasciitis as a common lesion of dermatomyositis, demonstrated early after disease onset by en bloc biopsy combined with magnetic resonance imaging. *Arthritis Rheum* 2010;62:3751–9.
- [32] Dion E, Cherin P, Payan C, Fournet JC, Papo T, Maisonnobe T, et al. Magnetic resonance imaging criteria for distinguishing between inclusion body myositis and polymyositis. *J Rheumatol* 2002;29:1897–906.
- [33] Loh NN, Ch'en IY, Cheung LP, Li KC. Deep fascial hyperintensity in soft-tissue abnormalities as revealed by t2-weighted MR imaging. *AJR Am J Roentgenol* 1997;168:1301–4.