

Immunohistochemical Expression of Somatostatin Receptor Subtypes in a Panel of Neuroendocrine Neoplasias

Satu M. Remes, Helena L. Leijon, Tiina J. Vesterinen, Johanna T. Arola*,
and Caj H. Haglund*

HUSLAB, Department of Pathology (SMR, HLL, TJV, JTA) and Department of Surgery (CHH), University of Helsinki and Helsinki University Hospital, Helsinki, Finland, and Institute for Molecular Medicine Finland, HiLIFE (TJV) and Translational Cancer Medicine Research Program, Faculty of Medicine (CHH), University of Helsinki, Helsinki, Finland

Summary

Neuroendocrine neoplasias (NENs) are known to express somatostatin receptors (SSTRs) 1–5, which are G-protein-coupled cell membrane receptors. Somatostatin receptor imaging and therapy utilizes the SSTR expression. Synthetic somatostatin analogs with radioligands are used to detect primary tumors, metastases, and recurrent disease. Receptor analogs are also used for treating NENs. Furthermore, commercially available SSTR antibodies can be used for the immunohistochemical (IHC) detection of SSTRs. We investigated different SSTR antibody clones applying diverse IHC protocol settings to identify reliable clones and feasible protocols for NENs. A tissue microarray including NENs from 12 different primary sites were stained. Only UMB clones were able to localize SSTR on the cell membranes of NENs. SSTR2 (UMB1) emerged as the most common subtype followed by SSTR5 (UMB4) and SSTR1 (UMB7). SSTR3 (UMB5) expression was mainly cytoplasmic. Yet, SSTR4 expression was weak and located primarily in the cytoplasm. Thus, appropriate IHC protocols, including proper positive and negative controls, represent requirements for high-quality NEN diagnostics and for planning personalized therapy. (J Histochem Cytochem 67: 735–743, 2019)

Keywords

immunohistochemistry; neuroendocrine tumor; somatostatin receptor

Introduction

Somatostatin receptors (SSTRs) are located on the plasma membrane and activated by an extracellular pan-inhibitor ligand, the 14- or 28-amino acid peptide hormone somatostatin. Binding of the ligand changes the receptor morphology and leads to the dissociation of the G-protein molecule. Cytoplasmic subunits ($G\alpha$ and $\beta\gamma$) activate multiple intracellular signaling pathways with a broad range of physiological actions, including hormone production, cell proliferation, and angiogenesis.¹

In humans, five different SSTRs (SSTR1–5) are widely expressed, although that expression varies in the central nervous system and peripheral tissues. For example, pancreatic islet cells^{2–6} and dispersed

neuroendocrine (NE) cells of the gastrointestinal tract express different SSTR subtypes.^{4–7} In addition, lymphoid cells and blood vessels have shown positivity for SSTRs.^{7,8}

Neuroendocrine neoplasias (NENs), comprising neuroendocrine tumors (NETs) and neuroendocrine

Received for publication February 21, 2019; accepted May 14, 2019.

*Indicates shared senior authorship.

Corresponding Author:

Satu M. Remes, HUSLAB, Department of Pathology, University of Helsinki and Helsinki University Hospital, P.O. Box 400, Haartmaninkatu 3, 00029 Helsinki, Finland.
E-mail: satu.remes@hus.fi

carcinomas (NECs), represent a rare and varying group of tumors showing characteristic neuroendocrine-specific histomorphology and immunoprofile.⁹ NENs arise from diffusely distributed or clustered NE cells. Furthermore, several NENs express SSTRs.^{10–}

¹² The expression profile and coexpression of various SSTR subtypes differ according to the NEN location, histological differentiation, and tumor grade.^{11,12}

Somatostatin radioligands are used for tumor imaging, playing a major role in localizing primary tumors and in the identification of metastases. Moreover, somatostatin analog-based therapies of NENs utilize the expression of SSTRs.¹³ The effect of SSTR targeting depends on the presence of appropriate SSTR subtypes. Positron emission tomography (PET) imaging with DOTA-coupled peptides is a sensitive and specific method to select patients for peptide receptor radionuclide therapy when an NEN diagnosis is confirmed.¹³ An *in vitro* method, autoradiography, requires frozen tissues and a specialized laboratory setting for radioactive material and is, thus, not feasible for the SSTR subtype characterization in routine diagnostics.

Alternatively, immunohistochemistry (IHC) represents an ideal *in vitro* method for determining the SSTR expression in formalin-fixed, paraffin-embedded tissues since the tissue staining of NENs shows a good correlation with imaging and *in vitro* autoradiography.^{14–16} However, the IHC methodology has thus far proved problematic. Commercially available monoclonal antibodies against SSTRs exist, but the quality of such stainings remains variable and partly unreliable. Therefore, IHC protocols need to be optimized and verified. Here, we aimed to identify and verify suitable IHC protocols for studying the different SSTR subtypes by using different primary antibody clones and staining instruments coupled with high-quality polymer-based detection kits on a multi-NEN tissue microarray (TMA) platform.

Materials and Methods

Tissue Material

Tumor material from 2002 to 2010, except one rectum NET G2 from 1997, were retrieved from the Department of Pathology (HUSLAB, Helsinki University Hospital, Helsinki, Finland).¹⁷ Tumors were re-evaluated by an experienced endocrine pathologist (JA) on hematoxylin-eosin slides and their NE differentiation was confirmed through immunohistochemical chromogranin A and synaptophysin stainings. A multi-NEN TMA consisting of 12 different primary NENs (lung, thymus, gastric

mucosa, pancreas, appendix, small intestine, rectum, thyroid, parathyroid, adrenal gland, paraganglia, and skin; *n* = 91) was constructed as previously described.¹⁷ Tumor material as well as control tissues (normal colon, small intestine, pancreas, pituitary, adrenal gland, and thyroid including C cells) were dissected from surgical material. All the tissues were fixed in 10% formalin for 24–48 h followed by routine tissue processing, microtomy cutting and hematoxylin-eosin staining. The study protocol followed the principles of the Helsinki Declaration of 1975 and was approved by the Ethics Committee of Helsinki University Hospital (3990/04/046/07).

Immunohistochemistry

Table 1 summarizes the details of the antibodies and protocols tested. Briefly, normal tissue and multi-NEN TMA sections (3 μ m) were cut onto TOMO® hydrophilic adhesion slides (Matsunami Glass, Osaka, Japan) and dewaxed. The expression of SSTR subtypes 1–5 was studied using nine different commercially available monoclonal antibodies applying different pre-treatment protocols and antibody dilutions. Polymer-based detection kits (Envision, Agilent, Santa Clara, CA, and UltraVIEW DAB and OptiVIEW DAB, Ventana, Tucson, AZ) eliminating cross-reactions to endogenous biotin were used. Staining was performed using two different staining instruments (LabVision Autostainer 480; Thermo Scientific, Fremont CA, and BechMark XT; Ventana, Tucson, AZ).

Standard protocol for Envision included blocking of endogenous peroxidase for 5 min before primary antibody, incubation of secondary antibody for 30 min and DAB for 10 min in room temperature. Washes were done with 1XPBS with 0.5% Tween 20 (Acros; Geel, Antwerp, Belgium) after incubation steps. With UltraVIEW and OptiVIEW DAB, standard protocols included inhibition of endogenous peroxidase for 4 min, incubation of secondary antibody for 8 min in UltraVIEW DAB protocol or 8–12 min in OptiVIEW DAB protocol, incubation of DAB chromogen with substrate and copper for 8 and 4 min, respectively. Washes were done with Reaction Buffer (Ventana, Tucson, AZ) according to instruments programming.

The quality assessment of the protocol settings and the clones used were based on normal tissues known to express SSTRs (the pancreas and the small intestine), as well as on an internal negative control. The parameters of the protocol were adequate when the maximum staining was in the correct tissue localization with none or a minimal amount of non-specific background staining.¹⁸

Table 1. Primary Antibodies and Staining Settings in the Verification of Immunohistochemical Somatostatin Receptor 1–5 Staining Protocols.

SSTR Subtype	Supplier	Clone	Specificity	Tests for Clones	Species	Pre-treatment	Dilution	Incubation Time	Detection Kit	Staining Instrument	Adequate Protocol For
SSTR1	AbD Serotec (MCA5924)	sstr1	Western blot/transfected HEK-293 cell line ¹¹	HEK-293	Mouse	Tris-EDTA pH 9.0	1:100	30 min	Envision	LabVision	clone sstr1 Citrate pH 6.0 1:500 30 min/RT Envision
						Citrate pH 6.0	1:500	30 min	Envision	LabVision	
						Standard CCI	1:250	32 min	UltraVIEW DAB	BenchMark XT	
						CCI 64 min	1:500	32 min	OptiVIEW DAB	BenchMark XT	
SSTR2	Abcam (ab137083)	UMB7	Western blot/pancreatic tumor BON-1 cells ⁶	Western blot/sstr2A-transfected HEK-293 cell line ³	Rabbit	Tris-EDTA pH 9.0	1:100	30 min	Envision	LabVision	clone UMB7 Tris-EDTA pH 9.0 1:500 45 min/RT Envision
						Citrate pH 6.0	1:500	45 min	Envision	LabVision	
						CCI 64 min	1:100	30 min	Envision	LabVision	
						CCI 64 min	1:500	30 min	Envision	LabVision	
SSTR3	Bio-RAD (MCA5921)	sstr3	Western blot/transfected HEK-293 cell line ¹¹	HEK-293	Mouse	Tris-EDTA pH 9.0	1:100	30 min	Envision	LabVision	clone UMB1 CCI 64 min 1:300 32 min/no heat OptiVIEW DAB
						Citrate pH 6.0	1:500	32 min	OptiVIEW DAB	BenchMark XT	
						CCI 64 min	1:100	30 min	Envision	LabVision	
						CCI 64 min	1:500	30 min	Envision	LabVision	
SSTR4	Proteintech Europe (20696-1-AP)	Polyclonal	Antigen affinity purification and Western blot by the supplier. No reference data available.	HEK-293	Rabbit	Tris-EDTA pH 9.0	1:100	30 min	Envision	LabVision	clone UMB5 Citrate pH 6.0 1:7000 60 min/RT Envision
						Citrate pH 6.0	1:500	32 min	OptiVIEW DAB	BenchMark XT	
						CCI 64 min	1:100	30 min	Envision	LabVision	
						CCI 64 min	1:500	30 min	Envision	LabVision	
SSTR5	Abcam (ab137026)	UMB5	Western blot/sstr3-transfected HEK-293 cell line ⁵	Western blot/transfected HEK-293 cell line ¹¹	Rabbit	Citrate pH 6.0	1:7000	60 min	Envision	LabVision	clone sstr4 Citrate pH 6.0 1:500 30 min/RT Envision
						Tris-EDTA pH 9.0	1:500	30 min	Envision	LabVision	
						Citrate pH 6.0	1:500	30 min	Envision	LabVision	
						Standard CCI	1:250	32 min	UltraVIEW DAB	BenchMark XT	
SSTR5	Bio-RAD (MCA5923)	sstr5	Western blot/transfected HEK-293 cell line ¹¹	HEK-293	Mouse	Tris-EDTA pH 9.0	1:100	30 min	Envision	LabVision	clone sstr5 Citrate pH 6.0 1:1000 30 min/RT Envision
						Citrate pH 6.0	1:500	30 min	Envision	LabVision	
						CCI 64 min	1:100	32 min	OptiVIEW DAB	BenchMark XT	
						CCI 64 min	1:500	32 min	OptiVIEW DAB	BenchMark XT	
SSTR5	Abcam (ab109495)	UMB4	Western blot/sstr5-transfected HEK-293 cell line ⁴	HEK-293	Rabbit	Tris-EDTA pH 9.0	1:100	30 min	Envision	LabVision	clone UMB4 Citrate pH 6.0 1:1000 30 min/RT Envision
						Citrate pH 6.0	1:500	30 min	Envision	LabVision	
						CCI 64 min	1:100	30 min	Envision	LabVision	
						CCI 64 min	1:500	30 min	Envision	LabVision	

Abbreviations: SSTR, somatostatin receptors.

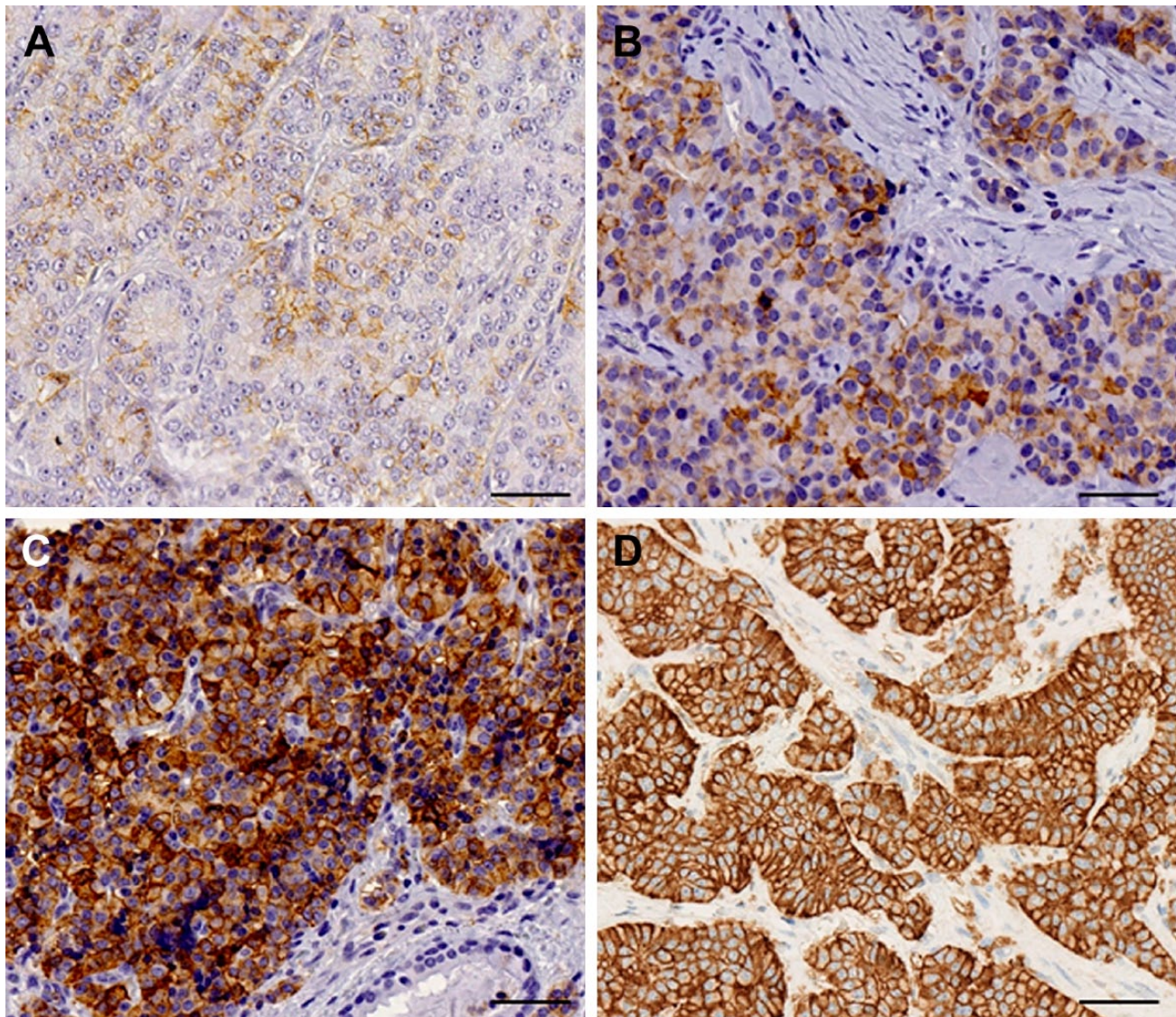

Figure 1. Scoring criteria for membranous staining. Score 1, weak partial membranous positivity in less than 10% of tumor cells (A). Score 2, weak to moderate partial membranous positivity in more than 10% of the tumor cells (B). Score 3, moderate to strong circumferential membranous positivity (C). Score 4, strong circumferential membranous positivity in more than 95% of the tumor cells (D). Scale bar: 50 μ m; magnification: 40 \times .

IHC Scoring

SSTRs were scored independently by two researchers (SR and HL). Both membranous and cytoplasmic staining were observed and scored according to the criteria adapted from Elston et al.¹⁹ and Körner et al.¹⁵ Membranous staining was scored as 0 = no staining, 1 = weak membrane positivity of <10%, 2 = weak to moderate membrane positivity of \geq 10%, 3 = moderate to strong complete circumferential membrane positivity, and 4 = strong membrane complete circumferential positivity >95% (Fig. 1). Cytoplasmic staining was scored as 0 = negative, 1 = weak, 2 = moderate, and 3

= strong. Figure 2 visualizes the different SSTR stainings. The highest consensus score for a membranous pattern (scores 2–4) and cytoplasmic staining, intensity levels 2 and 3, were considered appropriate.

Results

SSTR Expression in Normal Tissues

Overall, we found that different tissues expressed SSTR subtypes differently, where SSTR2 represented the most common receptor type, using preferable clones and protocols. The staining pattern

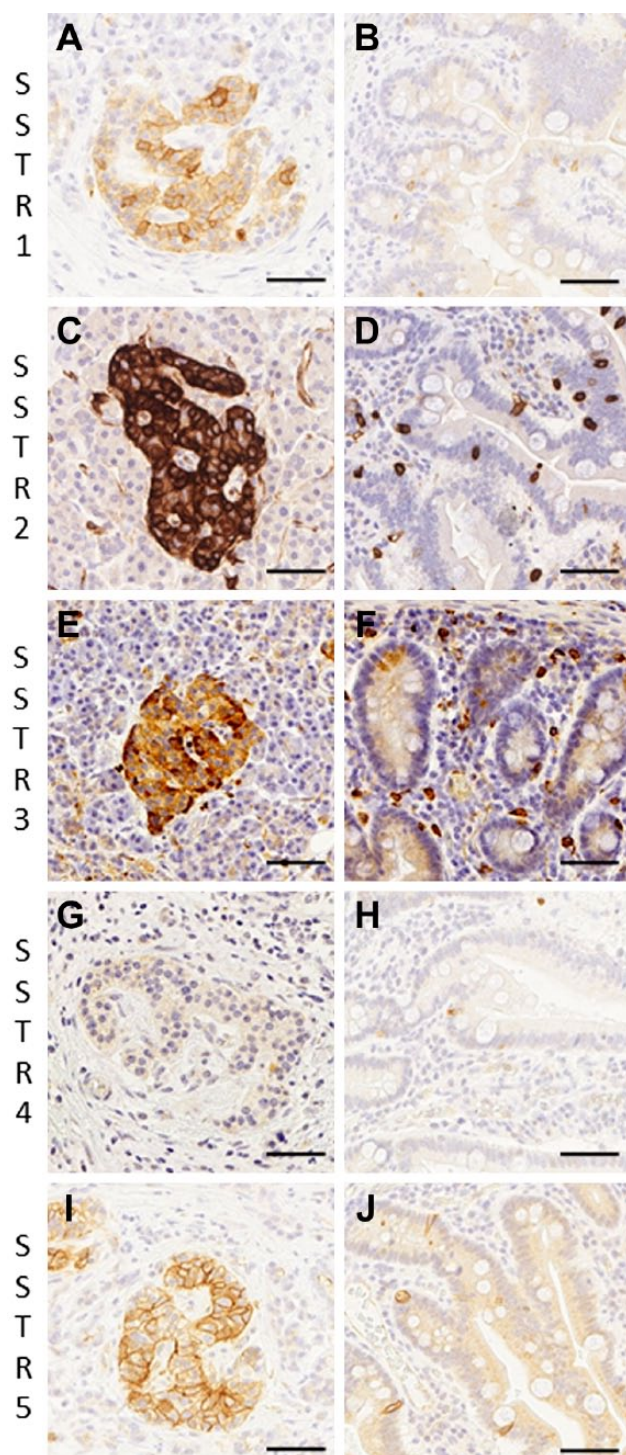

Figure 2. Somatostatin receptor 1–5 expression in pancreatic (A, C, E, G, I) and small intestine (B, D, F, H, J) neuroendocrine cells. Scale bar: 50 μ m; magnification: 40 \times .

was membranous and/or cytoplasmic depending on the receptor subtype. NE cells in the large intestine expressed SSTR2 and SSTR5, while NE cells in the

small intestine expressed SSTR1, SSTR2, SSTR4, and SSTR5. SSTR3 expression was largely absent. The pituitary gland expressed SSTR2, SSTR3, and SSTR5, while SSTR1 and SSTR4 expression was absent. The adrenal medulla stained positively for SSTR2 and SSTR3, while some adrenocortical cells were also positive for SSTR subtypes 2, 3, and 5. SSTR1 showed a nuclear positivity in the adrenal medulla and cortex. Furthermore, the thyroid C cells were weakly positive for SSTR2, SSTR3, and SSTR5. The pancreatic islet cells were positive with varying intensities for SSTR1, SSTR2, SSTR3, and SSTR5, while SSTR4 was found mainly in the exocrine pancreas. Depending on the receptor subtype and tissue, we found that the nerves, ganglion cells, the luminal site of ducts or mucosal surface, as well as mast cells or endothelial cells were also stained. Figure 2 shows the SSTR subtype distribution in pancreatic and small intestine NE cells.

Expression of SSTRs in NENs

The expression profile and pattern of different SSTRs depended of the antibody clone used: both membranous and cytoplasmic staining were seen as summarized in Table 2. The preferable clone showing membranous staining for SSTR1 was clone UMB7, for SSTR2 clone UMB1, for SSTR3 clone UMB5, and for SSTR5 clone UMB4. SSTR4 clone sstr4 yielded cytoplasmic staining.

Briefly, SSTR2 (UMB1) was found in the majority of NENs. SSTR5 (UMB4) and SSTR1 (UMB7) were the next most common subtypes expressed, although at a weaker level than SSTR2. In addition, SSTR3 was negative in most NENs. However, the thymus, pheochromocytoma, and paraganglioma showed mainly cytoplasmic staining (Table 2). Furthermore, SSTR expressions decreased in high-grade tumors with a poor differentiation (small-cell lung cancer, large-cell NEC, gastric mucosa, pancreas, and colorectum; Table 2).

Discussion

The present study compared several commercial primary antibody clones for SSTR subtypes, revealing the IHC expression profiles in normal tissues and in a large NEN material from different primary sites. IHC protocols for each SSTR clone were verified based on the use of positive control tissues known *a priori* to express SSTRs. We found that different SSTR clones exhibit different staining patterns, thereby affecting the overall staining results. Overall, SSTR2 represented the most universal receptor subtype in NENs. In

Table 2. Somatostatin Receptor 1–5 Expression in Neuroendocrine Tumors.

Primary Site	Diagnosis	n	Score	SSTR1 (UMB7)		SSTR2 (UMB1)		SSTR3 (UMB5)		SSTR4 (sstr4)		SSTR5 (UMB4)	
				Membrane	Cytoplasm	Membrane	Cytoplasm	Membrane	Cytoplasm	Membrane	Cytoplasm	Membrane	Cytoplasm
Lung	Carcinoid tumors	8	score %	2–3	2–3+	3–4	2–3+	None	2+	None	2+	2	0–1+
				3 (37.5%)	3 (37.5%)	6 (75%)	6 (75%)	8 (100%)	3 (37.5%)	8 (100%)	2 (25%)	1 (12.5%)	8 (100%)
Thymus	SCLC, LCNEC	6	score %	None	0+	2–3	2–3+	None	0–1+	None	2–3+	None	0+
				6 (100%)	6 (100%)	4 (66.6%)	2 (33.3%)	6 (100%)	6 (100%)	6 (100%)	3 (50%)	6 (100%)	6 (100%)
Gastric mucosa	Atypical carcinoid	1	score %	None	0+	None	1+	2	2+	None	1+	None	0+
				1 (100%)	1 (100%)	1 (100%)	1 (100%)	1 (100%)	1 (100%)	1 (100%)	1 (100%)	1 (100%)	1 (100%)
Pancreas	NET G2	3	score %	1	2+	2,4	2–3+	None	1+	None	1+	1	2+
				1 (33.3%)	1 (33.3%)	3 (100%)	3 (100%)	3 (100%)	3 (100%)	3 (100%)	3 (100%)	1 (33.3%)	1 (33.3%)
Pancreas	NET G3	3	score %	None	0–1+	2,4	3+	None	0–1+	None	2+	1	2+
				3 (100%)	3 (100%)	2 (66.7%)	2 (66.7%)	3 (100%)	3 (100%)	3 (100%)	2 (66.7%)	2 (66.7%)	1 (33.3%)
Pancreas	NET G1	3	score %	2–3	2+	4	3+	None	3+	None	1+	2	0–1+
				2 (66.7%)	3 (100%)	3 (100%)	3 (100%)	3 (100%)	2 (66.7%)	3 (100%)	3 (100%)	1 (33.3%)	3 (100%)
Appendix	NET G2	7	score %	2–3	2–3+	3–4	2–3+	3	2+	None	2+	2	2+
				2 (28.6%)	4 (57.1%)	5 (71.4%)	5 (71.4%)	1 (14.3%)	3 (42.9%)	7 (100%)	5 (71.4%)	2 (28.6%)	2 (28.6%)
Small intestine	NET G3	1	score %	None	1+	None	1+	None	0+	None	1+	None	0+
				1 (100%)	1 (100%)	1 (100%)	1 (100%)	1 (100%)	1 (100%)	1 (100%)	1 (100%)	1 (100%)	1 (100%)
Appendix	NET G1	3	score %	None	0+	4	2–3+	None	2+	None	3+	None	0–1+
				3 (100%)	3 (100%)	3 (100%)	3 (100%)	3 (100%)	1 (33.3%)	3 (100%)	3 (100%)	3 (100%)	3 (100%)
Small intestine	NET G2	2	score %	1	2+	3–4	2+	None	2+	None	2–3+	4	3+
				1 (50%)	1 (50%)	2 (100%)	2 (100%)	2 (100%)	1 (50%)	2 (100%)	2 (100%)	1 (50%)	1 (50%)
Large intestine	NET G1	2	score %	None	1+	4	2+	None	2+	None	0–1+	1	1+
				2 (100%)	2 (100%)	2 (100%)	2 (100%)	2 (100%)	2 (100%)	2 (100%)	2 (100%)	1 (50%)	2 (100%)
Large intestine	NET G2	3	score %	1	0–1+	3–4	2+	None	2+	None	1+	3	0–1+
				1 (33.3%)	3 (100%)	3 (100%)	3 (100%)	3 (100%)	2 (66.7%)	3 (100%)	3 (100%)	1 (33.3%)	3 (100%)
Thyroid gland	Medullary carcinoma	5	score %	None	0–1+	3–4	2–3+	None	2+	None	0–1+	2–3	2+
				4 (100%)	4 (100%)	4 (100%)	4 (100%)	4 (100%)	3 (75%)	4 (100%)	4 (100%)	2 (50%)	3 (75%)
Parathyroid gland	Adenoma	1	score %	1	2+	2	1+	None	0+	None	1+	None	0+
				1 (100%)	1 (100%)	1 (100%)	1 (100%)	1 (100%)	1 (100%)	1 (100%)	1 (100%)	1 (100%)	1 (100%)
Thyroid gland	Carcinoma	5	score %	3	2+	2	2+	None	2–3+	None	0–1+	2	2+
				1 (20%)	3 (60%)	1 (20%)	1 (20%)	5 (100%)	3 (60%)	5 (100%)	5 (100%)	1 (20%)	2 (40%)
Parathyroid gland	Adenoma	3	score %	None	0+	None	0–1+	None	1+	None	0+	None	0+
				3 (100%)	3 (100%)	3 (100%)	3 (100%)	3 (100%)	3 (100%)	3 (100%)	3 (100%)	3 (100%)	3 (100%)
Adrenal gland	Pheochromocytoma	2	score %	None	0+	1	1+	None	1+	None	2+	None	1+
				2 (100%)	2 (100%)	1 (50%)	2 (100%)	2 (100%)	2 (100%)	2 (100%)	1 (50%)	2 (100%)	2 (100%)
Paraganglia	Paraganglioma	5	score %	None	0–1+	2–4	2–3+	2	2–3+	None	0–1+	None	2+
				5 (100%)	5 (100%)	3 (60%)	2 (40%)	5 (100%)	5 (100%)	5 (100%)	5 (100%)	5 (100%)	1 (20%)
Skin	Merkel cell carcinoma	4	score %	3	2+	3–4	2–3+	2	2–3+	None	0–1+	None	0–1+
				1 (20%)	1 (20%)	4 (80%)	4 (80%)	1 (20%)	5 (100%)	5 (100%)	5 (100%)	5 (100%)	5 (100%)
Skin		4	score %	None	0+	2–3	2+	None	0–1+	None	2+	None	0+
				4 (100%)	4 (100%)	4 (100%)	2 (50%)	4 (100%)	4 (100%)	4 (100%)	1 (25%)	4 (100%)	4 (100%)

Abbreviations: SSTR, somatostatin receptors.

addition, tumors from different primary origins exhibit different SSTR profiles.

SSTRs are located on cell membranes containing seven transmembrane-spanning alpha helical regions, the extracellular C-terminal, and the intracellular N-terminal. In our normal tissue and NEN material, we found both membranous and cytoplasmic staining, supporting previous observations.^{11,19,20} The staining result depended on the choice of clone; UMB clones showed mostly membranous staining, as shown in earlier studies.^{10,19–21} Interestingly, clone sstr5 stained cell membranes in normal tissues, but in tumor cells the staining pattern was only cytoplasmic despite using the same staining protocol. The cytoplasmic staining pattern was also common in certain UMB clones, particularly in UMB5 (SSTR3), which showed mostly cytoplasmic staining in our normal tissue and tumor material. Other antibodies for SSTR3 yielded too strong background staining without a proper IHC expression profile. The clone sstr4 used in this study was not suitable for a demonstration of SSTR4 given our staining location requirements.

The SSTR expression profiles vary according to the NEN origin, differentiation, and tumor grade, an observation supported in our studies.^{10–12,22} Cytoplasmic staining has been accepted as sufficiently specific in previous reports on SSTR expressions, although we considered only membranous positivity as the correct and reliable staining pattern for SSTRs,²³ even though we also scored the cytoplasmic staining. Furthermore, SSTR2 (UMB1) was the most frequently detected membranous receptor subtype followed by SSTR5 (UMB4) and SSTR1 (UMB7). SSTR3 (UMB5) showed membrane positivity only in NENs of the thymus and the pancreas as well as in pheochromocytomas and paragangliomas. No NENs showed a membrane positivity for SSTR4. After binding the receptors to a natural ligand or an agonist, SSTRs are internalized to the cytoplasm.²⁴ Thus, the cytoplasmic staining seen in our tumor material might result from the biological SSTR internalization or from features of the available antibodies. It is also possible that a somatostatin analog therapy given to some patients before surgery affected the tissue expression of SSTRs.

SSTR antagonist therapy and tumor load imaging rely on the membranous expression of the corresponding receptor. Patients suitable for radionuclide and/or SSTR-analog treatment are selected using scintigraphy or PET/computed tomography scanning.¹³ Treatment outcomes depend on the SSTR expression profile and the intensity of the tumor. Unfortunately, some NENs, such as insulinomas,

remain difficult to detect through imaging. The expression of SSTRs may also decrease as the disease progresses.¹³ Several studies found a correlation between IHC and autoradiography,^{15,25} scintigraphy,¹⁶ and PET/CT.¹⁴ These methods rely on the tumor receptor density on the cell membranes. IHC demonstrating the membranous SSTR-staining intensity and distribution in resected NEN specimens appears to represent a convenient method predicting treatment success.

A high-quality setting for an IHC protocol is advisable. Because SSTRs are membranous receptor proteins, only membranous positivity can be considered useful for predictive purposes.²³ We found that all tested clones, except for sstr4 for SSTR4 and the polyclonal SSTR3s, could localize to the correct cell types, although not all clones could stain the cell membranes. Using proper IHC protocol methods and clones, together with the appropriate quality control and interpretation,^{18,23} we argue that analysis of SSTR status using IHC is a useful method to identify the NEN receptor profiles.

One strength of our study lies in the well-characterized NEN TMA panel used.¹⁷ However, the number of each tumor type remained quite limited and the results with standardized IHC settings need to be confirmed in a larger series of primary organ specific tumors. Furthermore, our group has extensive experience in IHC and the optimization of staining protocols supporting our results and conclusions on the staining specificity.

In conclusion, NENs exhibit different and variable SSTR profiles depending on their differentiation as well as site of origin. The verification of protocols and the choice of clones together with proper control tissue are mandatory for the standardization of SSTR IHC analyses. Further research aimed at determining the role of SSTR IHC positivity in predicting treatment responses to different SSTR analogs is needed.

Acknowledgments

We gratefully acknowledge Eija Heiliö and Päivi Peltokangas for their technical assistance.

Competing Interests

The author(s) declared no potential conflicts of interest with respect to the research, authorship, and/or publication of this article.

Author Contributions

SR performed the immunohistochemistry. SR, HL, and TV interpreted the staining results. JA and CH

designed the study. SR and TV wrote the manuscript. All authors read and approved the final manuscript.

Funding

The author(s) disclosed receipt of the following financial support for the research, authorship, and/or publication of this article: This study was funded by the Finnish Cancer Foundation (no grant number available) and the Helsinki University Hospital Research Fund (grant number TYH2017204).

Literature Cited

1. Theodoropoulou M, Stalla GK. Somatostatin receptors: from signaling to clinical practice. *Front Neuroendocrinol*. 2013;34(3):228–52.
2. Kumar U, Sasi R, Suresh S, Patel A, Thangaraju M, Metrakos P, Patel SC, Patel YC. Subtype-selective expression of the five somatostatin receptors (hSSTR1-5) in human pancreatic islet cells: a quantitative double-label immunohistochemical analysis. *Diabetes*. 1999;48(1):77–85.
3. Fischer T, Doll C, Jacobs S, Kolodziej A, Stumm R, Schulz S. Reassessment of sst2 somatostatin receptor expression in human normal and neoplastic tissues using the novel rabbit monoclonal antibody UMB-1. *J Clin Endocrinol Metab*. 2008;93(11):4519–4524.
4. Lupp A, Hunder A, Petrich A, Nagel F, Doll C, Schulz S. Reassessment of sst(5) somatostatin receptor expression in normal and neoplastic human tissues using the novel rabbit monoclonal antibody UMB-4. *Neuroendocrinology*. 2011;94(3):255–264.
5. Lupp A, Nagel F, Doll C, Rocken C, Evert M, Mawrin C, Saeger W, Schulz S. Reassessment of sst3 somatostatin receptor expression in human normal and neoplastic tissues using the novel rabbit monoclonal antibody UMB-5. *Neuroendocrinology*. 2012;96(4):301–310.
6. Lupp A, Nagel F, Schulz S. Reevaluation of sst(1) somatostatin receptor expression in human normal and neoplastic tissues using the novel rabbit monoclonal antibody UMB-7. *Regul Pept*. 2013;183:1–6.
7. Taniyama Y, Suzuki T, Mikami Y, Moriya T, Satomi S, Sasano H. Systemic distribution of somatostatin receptor subtypes in human: an immunohistochemical study. *Endocr J*. 2005;52(5):605–611.
8. Reubi JC, Waser B, Schaer JC, Laissue JA. Somatostatin receptor sst1-sst5 expression in normal and neoplastic human tissues using receptor autoradiography with subtype-selective ligands. *Eur J Nucl Med*. 2001;28(7):836–846.
9. Rindi G, Klimstra DS, Abedi-Ardekani B, Asa SL, Bosman FT, Brambilla E, Busam KJ, de Krijger RR, Dietel M, El-Naggar AK, Fernandez-Cuesta L, Kloppel G, McCluggage WG, Moch H, Ohgaki H, Rakha EA, Reed NS, Rous BA, Sasano H, Scarpa A, Scoazec JY, Travis WD, Tallini G, Trouillas J, van Krieken JH, Cree IA. A common classification framework for neuroendocrine neoplasms: An international agency for research on cancer (IARC) and world health organization (WHO) expert consensus proposal. *Mod Pathol*. 2018;31(12):1770–1786.
10. Kulaksiz H, Eissele R, Rossler D, Schulz S, Holtt V, Cetin Y, Arnold R. Identification of somatostatin receptor subtypes 1, 2A, 3, and 5 in neuroendocrine tumours with subtype specific antibodies. *Gut*. 2002;50(1):52–60.
11. Schmid HA, Lambertini C, van Vugt HH, Barzaghi-Rinaudo P, Schafer J, Hillenbrand R, Sailer AW, Kaufmann M, Nuciforo P. Monoclonal antibodies against the human somatostatin receptor subtypes 1-5: Development and immunohistochemical application in neuroendocrine tumors. *Neuroendocrinology*. 2012;95(3):232–247.
12. Hankus J, Tomaszewska R. Neuroendocrine neoplasms and somatostatin receptor subtypes expression. *Nucl Med Rev Cent East Eur*. 2016;19(2):111–117.
13. Pencharz D, Gnanasegaran G, Navalkisoor S. Theranostics in neuroendocrine tumours: Somatostatin receptor imaging and therapy. *Br J Radiol*. 2018;91(1091):20180108.
14. Kaemmerer D, Peter L, Lupp A, Schulz S, Sanger J, Prasad V, Kulkarni H, Haugvik SP, Hommann M, Baum RP. Molecular imaging with (6)(8)ga-SSTR PET/CT and correlation to immunohistochemistry of somatostatin receptors in neuroendocrine tumours. *Eur J Nucl Med Mol Imaging*. 2011;38(9):1659–1668.
15. Körner M, Waser B, Schonbrunn A, Perren A, Reubi JC. Somatostatin receptor subtype 2A immunohistochemistry using a new monoclonal antibody selects tumors suitable for in vivo somatostatin receptor targeting. *Am J Surg Pathol*. 2012;36(2):242–252.
16. Diakou E, Alexandraki KI, Tsolakis AV, Kontogeorgos G, Chatzellis E, Leonti A, Kaltsas GA. Somatostatin and dopamine receptor expression in neuroendocrine neoplasms: Correlation of immunohistochemical findings with somatostatin receptor scintigraphy visual scores. *Clin Endocrinol (Oxf)*. 2015;83(3):420–428.
17. Pulkkinen V, Ezer S, Sundman L, Hagstrom J, Remes S, Soderhall C, Greco D, Haglund C, Kere J, Arola J. Neuropeptide S receptor 1 (NPSR1) activates cancer-related pathways and is widely expressed in neuroendocrine tumors. *Virchows Arch*. 2014;465(2):173–183.
18. Hewitt SM, Baskin DG, Frevert CW, Stahl WL, Rosa-Molinar E. Controls for immunohistochemistry: The histochemical society's standards of practice for validation of immunohistochemical assays. *J Histochem Cytochem*. 2014;62(10):693–697.
19. Elston MS, Meyer-Rochow GY, Conaglen HM, Clarkson A, Clifton-Bligh RJ, Conaglen JV, Gill AJ. Increased SSTR2A and SSTR3 expression in succinate dehydrogenase-deficient pheochromocytomas and paragangliomas. *Hum Pathol*. 2015;46(3):390–396.
20. Kaemmerer D, Specht E, Sanger J, Wirtz RM, Sayeg M, Schulz S, Lupp A. Somatostatin receptors in broncho-

- pulmonary neuroendocrine neoplasms: new diagnostic, prognostic, and therapeutic markers. *J Clin Endocrinol Metab.* 2015;100(3):831–840.
21. Casar-Borota O, Heck A, Schulz S, Nesland JM, Ramm-Petersen J, Lekva T, Alafuzoff I, Bollerslev J. Expression of SSTR2a, but not of SSTRs 1, 3, or 5 in somatotroph adenomas assessed by monoclonal antibodies was reduced by octreotide and correlated with the acute and long-term effects of octreotide. *J Clin Endocrinol Metab.* 2013;98(11):E1730–E1779.
 22. Qian ZR, Li T, Ter-Minassian M, Yang J, Chan JA, Brais LK, Masugi Y, Thiagalingam A, Brooks N, Nishihara R, Bonnemarie M, Masuda A, Inamura K, Kim SA, Mima K, Sukawa Y, Dou R, Lin X, Christiani DC, Schmidlin F, Fuchs CS, Mahmood U, Ogino S, Kulke MH. Association between somatostatin receptor expression and clinical outcomes in neuroendocrine tumors. *Pancreas.* 2016;45(10):1386–1393.
 23. Reubi JC. Strict rules are needed for validation of G-protein-coupled receptor immunohistochemical studies in human tissues. *Endocrine.* 2014;47(3):659–661.
 24. Reubi JC, Waser B, Cescato R, Gloor B, Stettler C, Christ E. Internalized somatostatin receptor subtype 2 in neuroendocrine tumors of octreotide-treated patients. *J Clin Endocrinol Metab.* 2010;95(5):2343–2350.
 25. Korner M, Eltschinger V, Waser B, Schonbrunn A, Reubi JC. Value of immunohistochemistry for somatostatin receptor subtype sst2A in cancer tissues: Lessons from the comparison of anti-sst2A antibodies with somatostatin receptor autoradiography. *Am J Surg Pathol.* 2005;29(12):1642–1651.

