ORIGINAL COMMUNICATION



¹⁸F-AV1451 PET imaging and multimodal MRI changes in progressive supranuclear palsy

Nicolas Nicastro^{1,2} · Patricia Vazquez Rodriguez³ · Maura Malpetti³ · William Richard Bevan-Jones³ · P. Simon Jones³ · Luca Passamonti^{3,4} · Franklin I. Aigbirhio⁵ · John T. O'Brien¹ · James B. Rowe^{3,6}

Received: 6 September 2019 / Revised: 27 September 2019 / Accepted: 30 September 2019 / Published online: 22 October 2019 © The Author(s) 2019

Abstract

Objectives Progressive supranuclear palsy (PSP) is characterized by deposition of straight filament tau aggregates in the grey matter (GM) of deep nuclei and cerebellum. We examined the relationship between tau pathology (assessed via ¹⁸F-AV1451 PET) and multimodal MRI imaging using GM volume, cortical thickness (CTh), and diffusion tensor imaging (DTI).

Methods Twenty-three people with clinically probable PSP-Richardson's syndrome (age 68.8 ± 5.8 years, 39% female) and 23 controls underwent structural 3 T brain MRI including DTI. Twenty-one patients also had ¹⁸F-AV1451 PET imaging. Voxelwise volume-based morphometry, surface-based morphometry, and DTI correlations were performed with ¹⁸F-AV1451 binding in typical PSP regions of interest (putamen, thalamus and dentate cerebellum). Clinical impairment was also assessed in relation to the different imaging modalities.

Results PSP subjects showed GM volume loss in frontotemporal regions, basal ganglia, midbrain, and cerebellum (FDRcorrected p < 0.05), reduced CTh in the left entorhinal and fusiform gyrus (p < 0.001) as well as DTI changes in the corpus callosum, internal capsule, and superior longitudinal fasciculus (FWE-corrected p < 0.05). In PSP, higher ¹⁸F-AV1451 binding correlated with GM volume loss in frontal regions, DTI changes in motor tracts, and cortical thinning in parietooccipital areas. Cognitive impairment was related to decreased GM volume in frontotemporal regions, thalamus and pallidum, as well as DTI alteration in corpus callosum and cingulum.

Conclusion This cross-sectional study demonstrates an association between in vivo proxy measures of tau pathology and grey and white matter degeneration in PSP. This adds to the present literature about the complex interplay between structural changes and protein deposition.

Keywords Tau · PET · MRI · Diffusion tensor imaging · Progressive supranuclear palsy

Introduction

Progressive supranuclear palsy (PSP) encompasses a broad spectrum of motor, cognitive, and behavioural impairments. These include akinesia, postural instability with early falls,

John T. O'Brien and James B. Rowe co-senior authors

James B. Rowe james.rowe@mrc-cbu.cam.ac.uk

- ¹ Department of Psychiatry, University of Cambridge, Cambridge, UK
- ² Department of Clinical Neurosciences, Geneva University Hospitals, Geneva, Switzerland
- ³ Department of Clinical Neurosciences, University of Cambridge, Herchel Smith Building, Forvie Site,

oculomotor deficits, fronto-executive dysfunction, and neuropsychiatric features such as apathy and impulsivity [1, 2]. Neuropathological studies have shown that PSP is characterized by intra-neuronal and astrocytic aggregation of toxic microtubule-associated protein tau (of four-repeat tau isoforms, with straight filaments) [3, 4]. Using ¹⁸F-AV1451 positron emission tomography (PET) allows to quantify and

Robinson Way, Cambridge Biomedical Campus, Cambridge CB2 0SZ, UK

- ⁴ Consiglio Nazionale Delle Ricerche (CNR), Istituto Di Bioimmagini E Fisiologia Molecolare (IBFM), Milano, Italy
- ⁵ Wolfson Brain Imaging Center, University of Cambridge, Cambridge, UK
- ⁶ Medical Research Council Cognition and Brain Sciences Unit, Cambridge, UK

localise in vivo tau burden. ¹⁸F-AV1451 binding is consistently increased in the basal ganglia, thalamus, and dentate cerebellum in patients with PSP relative to controls [5–7], mirroring its neuropathological distribution [4]. Albeit ¹⁸F-AV1451 affinity for tau inclusions in non-AD tauopathies is less than in AD [8–10] and is not specific to tau [11], the distribution of ¹⁸F-AV1451 shows distinctive features in PSP [6]. Therefore, where high clinic-pathological correlations indicate likely PSP tau pathology, ¹⁸F-AV1451 can be used to quantify it and compare to other disease processes such as white matter pathology.

Multimodal structural imaging in PSP usually shows grey matter (GM) volume loss in midbrain, striatum and frontal cortex, cortical thickness (CTh) reduction in frontal areas, and white matter damage in cerebellar peduncles, thalamic radiations and corpus callosum [12–18].

Despite the separate insights from ¹⁸F-AV1451 PET and structural imaging, the relationship between tau burden and grey/white matter degeneration in PSP has remained unknown. The aim of the study was, therefore, to assess GM volume, CTh, and diffusion tensor imaging (DTI) changes in PSP compared to Controls; second, to perform correlation analyses of structural MRI/DTI changes with ¹⁸F-AV1451 in high-binding regions previously shown to be involved in PSP [6]. In addition, we assessed motor and cognitive clinical correlations of both ¹⁸F-AV1451 binding and structural MRI/DTI imaging. Considering the atrophy and extensive white matter damage observed in PSP in the previous studies, we predicted a GM volume loss and microstructural disruption related to higher ¹⁸F-AV1451 binding and that the severity of these changes is related to clinical impairment.

Methods

Participants

The present study is part of the Neuroimaging of Inflammation in MemoRy and Other Disorders (NIMROD) protocol [19]. We included 23 participants with probable PSP (PSP-Richardson syndrome) who were recruited according to NINDS-SPSP 1996 criteria [3] but reconfirmed as meeting the current clinical diagnostic criteria of probable PSP-RS [2]. 23 similarly aged healthy controls were also recruited, with MMSE > 26/30, absence of regular memory complaints, and no history of major neurological, psychiatric, or significant medical illness. Patients were identified from the regional specialist PSP-clinic at the Cambridge University Hospitals NHS Trust. Healthy controls were recruited via the Dementias and Neurodegenerative Diseases Research Network volunteer register. Informed written consent was obtained in accordance with the Declaration of Helsinki. The study received a favourable opinion from the East of England Ethics Committee (Cambridge Central Research, Ref. 13/ EE/0104). Clinical and cognitive assessment included minimental state examination (MMSE), revised Addenbrooke's Cognitive Examination (ACER), and the PSP rating scale (PSP-RS) for PSP subjects [20].

MRI acquisition and preprocessing

Participants underwent MRI imaging acquired on a 3 T scanner (Siemens Magnetom Tim Trio) using a magnetization-prepared rapid gradient echo (MPRAGE) T1-weighted sequence (repetition time = 2300 ms, echo time = 2.98 ms, field of view = 240×256 mm², 176 slices, flip angle = 9°, isotropic 1 mm voxels).

GM volume and CTh were assessed using Computational Anatomy Toolbox 12 (CAT12, Structural Brain Imaging Group, University of Jena, Germany) running in Matlab R2018b version 9.5 (MathWorks Inc., Sherborn, MA, USA). CAT12 allows volume-based morphometry (VBM) evaluation by providing the voxelwise estimation of the local amount or volume of a specific tissue compartment [21]. The automated pipeline incorporates different preprocessing steps, including spatial registration to a reference brain, tissue segmentation into GM, white matter and CSF, and bias correction of intensity non-uniformities. Smoothing was performed using a full-width at half maximum (FWHM) of 8 mm as recommended. CAT12 can additionally assess CTh and central surface of the left and right hemispheres based on the projection-based thickness method [22]. Using a tissue segmentation to estimate the white matter distance, it then projects the local maxima (which is equal to the CTh) to other GM voxels by using a neighbour relationship described by the white matter distance. Projection-based thickness allows the handling of partial volume information, sulcal blurring, and sulcal asymmetries without explicit sulcus reconstruction [22]. Topological correction, spherical mapping, and spherical registration are performed to obtain vertexwise CTh. Finally, surface maps are smoothed using a 15 mm-FWMH for group comparisons and clinical/imaging correlations.

Diffusion-weighted images were acquired with a 65-direction encoding scheme, 2 mm thickness, TE = 106 ms, TR = 11,700 ms, field of view = 192×192 mm². 64 volumes were acquired with a *b* value of 1000 s/ mm² following an initial volume with a *b* value of 0 s/ mm². The data were preprocessed with the FSL 6.0 software package (https://www.fmrib.ox.ac.uk/fsl) using FSL Diffusion Toolbox. First, the series was adjusted for head movement and eddy currents using eddy and realigned to the b0 image. A brain mask was then produced by applying the Brain Extraction Tool (*BET*) to the (mean) b0 image. *DTIfit* was next used to independently fit the diffusion tensor at each voxel, resulting in the derivation of fractional

anisotropy (FA), mean (MD) and radial diffusivity (RD) maps. Tract-based spatial statistics (TBSS) was then used to align each subject's FA image to a pre-identified target FA image (FMRIB_58) [23], followed by affine registration into the Montreal Neurological Institute (MNI) MNI152 space. A mean FA image and skeleton were created from all subjects and each individual's FA image was then projected onto the skeleton, with a threshold of 0.2applied to the mean skeleton to include white matter tracts that were common across all subjects and to exclude voxels that may contain GM or CSF. The aligned DTI parameter map of each subject was then back-projected onto the mean skeleton. In addition, other DTI parameters (i.e., MD and RD) were aligned by applying the original FA nonlinear spatial transformations to the corresponding datasets and projecting them onto the mean FA skeleton.

¹⁸F-AV1451 PET acquisition and preprocessing

21 PSP participants underwent ¹⁸F-AV-1451 PET imaging. The radioligand was prepared at the Wolfson Brain Imaging Centre, University of Cambridge, UK. PET scanning was performed on a GE Advance or a GE Discovery 690 PET/CT (General Electric Healthcare, Chicago, Illinois, USA). A 15-min ⁶⁸Ge/⁶⁸ Ga transmission scan was used for attenuation correction. The emission protocol was as follows: 90 min dynamic imaging following a 370 MBq ¹⁸F-AV1451 injection. Each emission image series was aligned using SPM8 to correct for patient motion during data acquisition (www.fil.ion.ucl.ac.uk/spm/software/ spm8). The mean aligned PET images were rigidly registered to the T1-weighted image to extract values from both the Hammers atlas regions of interest (ROIs) and those in a reference tissue defined in the superior cerebellar GM using a 90% GM threshold on the GM probability map produced by SPM8 smoothed to PET resolution [24]. Regional PET data were corrected for CSF partial volumes. ¹⁸F-AV1451 non-displaceable binding potential (BP_{ND}) was determined for each ROI using a basis function implementation of the simplified reference tissue model [25]. As shown in a previous publication [6], our PSP cohort had significantly higher ¹⁸F-AV1451 BP_{ND} in the putamen, pallidum, thalamus, midbrain, and cerebellar dentate gyrus (all p < 0.02). Considering the high collinearity between some of these respective BP_{ND} values, we included for the present study the individual ¹⁸F-AV1451 binding of thalamus, putamen and cerebellar dentate gyrus for correlational analyses with multimodal MRI imaging. However, as tau deposition is prominent in other PSPspecific regions, we performed the same correlational analyses using ¹⁸F-AV1451 binding in the midbrain, frontal lobe, and the average of all cortical ROIs.

Statistical analyses

Demographic data were analyzed with Stata software Version 14.2 (College Station, TX). Assessment of distribution for continuous variables was performed with Shapiro–Wilk test and visualization of histogram plots, followed by t test or Mann–Whitney U, accordingly. Categorical variables were compared with Chi-Square test. Statistical significance was considered when p < 0.05.

GM volume and CTh comparisons between PSP subjects and controls were performed in CAT12 with a 2-sample *t* test using age and gender as covariates. For VBM, total intracranial volume (TIV) was also added as a covariate. Correlation of voxelwise GM volume/CTh maps with regional ¹⁸F-AV1451 BP_{ND} was performed using multiple regressions with individual ¹⁸F-AV1451 binding in the thalamus, putamen, and dentate gyrus as the variable of interest, and age, gender, PSP-RS, and TIV (only for VBM) as covariates. A significant statistical threshold of *p* < 0.05 false discovery rate (FDR)-corrected was considered. As the present study involves relatively modest groups of subjects, we also showed uncorrected *p* < 0.001 results using an extent threshold (k) of the expected voxels/vertices per cluster.

Regarding DTI, the randomise function in FSL was implemented to identify group differences in DTI metrics between PSP and controls, using an independent sample *t* test, with age and gender as covariates. Similarly, voxelwise correlational models between DTI measures and average ¹⁸F-AV1451 binding in specific ROIs for PSP subjects included age, gender, PSP-RS as covariates. Statistical significance was determined using non-parametric permutation testing (n = 10'000 permutations), applying threshold-free cluster enhancement (TFCE) and adjusting for multiple comparisons with familywise error (FWE) p < 0.05. Anatomical labelling of significant TBSS white matter clusters was facilitated using the John Hopkins—ICBM white matter atlas, available as part of the FSL package.

For PSP subjects, correlation analyses between clinical scales (ACER and PSP-RS) and regional ¹⁸F-AV1451 BP_{ND} or GM/CTh/DTI maps were performed using multiple linear regressions using the same covariates as above (age and gender + TIV for VBM). We also performed Spearman correlation between clinical scores and regional ¹⁸F-AV1451 binding.

Results

Demographics

Demographic and clinical characteristics of PSP and controls are shown in Table 1. Both groups were comparable in terms of age, gender, and education attainment. As

 Table 1
 Clinical characteristics

 of included subjects
 Included subjects

	PSP(n=23)	Controls $(n=23)$	P value
Age, years	68.8±5.8 (52–79)	68.7±7.3 (55–81)	0.95*
Female participants	39% (9/23)	48% (11/23)	0.55 [§]
Education, years	12.2±2.1 (10–17)	13.5±2.5 (9–17)	0.06*
MMSE	26.0±4.5 (13-30)	28.7±1.1 (26-30)	$0.01^{#}$
ACER	78.2±16.5 (36–95)	91.3±6.3 (75–99)	< 0.001*
PSP-RS	48.0±16.3 (25–77)	_	NA
Disease duration at scan, years	$4.6 \pm 2.1 (1.5 - 9)$	_	NA

Values are mean±standard deviation (range) *Student *t* test [§]Chi-square test [#]Mann–Whitney *U* test *NA* not applicable

expected, cognitive scores (i.e., MMSE and ACER) were lower in the PSP group (p = 0.01 and p < 0.001, respectively). Average disease duration at scan for the PSP group was 4.6 ± 2.1 years (range 1.5-9).

GM/CTh/DTI group comparisons

Comparisons between groups revealed GM volume loss for PSP subjects in both cortical and subcortical regions, including right medial frontal, right temporal pole, left supplementary motor area (SMA), as well as bilateral caudate nucleus, putamen, thalamus, midbrain, and cerebellum (FDR-corrected p < 0.05). In addition, we observed reduced CTh for PSP subjects in the left entorhinal and fusiform gyri (uncorrected p < 0.001, k=41 vertices). DTI analyses confirmed that relative to controls, PSP subjects had diffuse white matter damage in the corpus callosum (genu, body, and splenium), bilateral internal capsule, corona radiata, posterior thalamic radiations, cingulate white matter, superior longitudinal fasciculus (SLF), sagittal stratum, and uncinate fasciculus (FWE-corrected p < 0.05). These abnormalities were consistent across the three DTI metrics (i.e., decreased FA, increased MD and RD for PSP) (Fig. 1).

Voxelwise correlation of structural MRI/DTI imaging and ¹⁸F-AV1451 binding

Higher thalamic, putaminal, and cerebellar dentate ¹⁸F-AV1451 BP_{ND} were correlated with lower GM volume (all uncorrected p < 0.001, k = 20 voxels) (Fig. 2), more pronounced cortical thinning (all uncorrected p < 0.001, k = 36 vertices) (Fig. 3) and altered white matter metrics

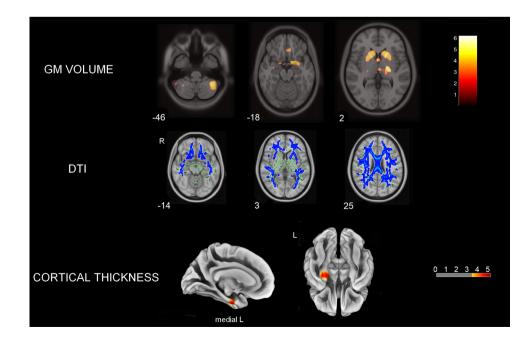

Fig. 1 Multimodal MRI/DTI group comparisons between PSP and controls showing GM volume loss (red), DTI changes (increased RD, blue), and cortical thinning (yellow–red) for PSP subjects. Color bars represent T-scores **Fig. 2** GM volume loss (grey) in relation to thalamic, putaminal and dentate ¹⁸F-AV1451 BP_{ND} in PSP subjects (p < 0.001, k = 20 voxels). Color bars are T-scores

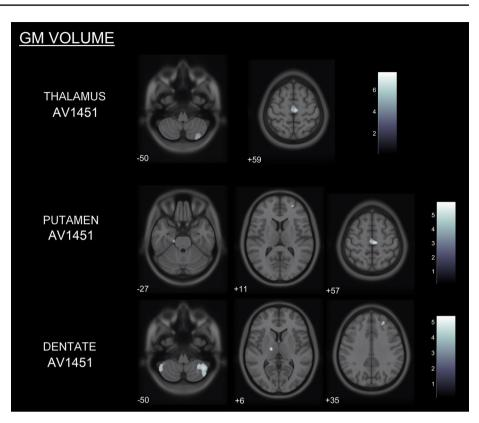

Fig. 3 CTh reduction (yellow-red) related to thalamic, putaminal and dentate ¹⁸F-AV1451 BP_{ND} in PSP subjects (p < 0.001, k = 36 vertices). Color bars are T-scores

CORTICAL THICKNESS $THALAMUS
<math>\Delta'1451$ \widetilde{U} \widetilde{U}

(e.g., increased MD/RD or decreased FA) (FWE-corrected p < 0.05) (Fig. 4). More specifically, higher thalamic ¹⁸F-AV1451 BP_{ND} was associated with GM volume reduction in bilateral SMA, precentral gyrus, and right cerebellum; decreased CTh in right latero-occipital, fusiform, and inferior parietal gyri; and DTI alterations in bilateral internal capsule, corona radiata, posterior thalamic radiations, SLF, body of corpus callosum, cingulate white matter, and superior fronto-occipital fasciculus.

Higher putaminal ¹⁸F-AV1451 BP_{ND} was correlated with lower GM volume in bilateral precentral gyrus, left SMA and parahippocampal gyrus, as well as right superior and middle frontal gyri; reduced CTh in the right precuneus and DTI alterations in bilateral internal capsule, corona radiata, cingulate white matter, and SLF.

Finally, higher ¹⁸F-AV1451 BP_{ND} in the cerebellar dentate gyrus was correlated with GM volume loss in bilateral cerebellum and precentral gyrus, right superior and middle frontal gyri, and left thalamus; CTh reduction in left superior and middle frontal gyri; and DTI alterations in genu and body of corpus callosum, bilateral corona radiata, SLF and superior fronto-occipital fasciculus, right internal capsule, posterior thalamic radiations, and cingulate white matter.

Correlational analyses were additionally performed using ¹⁸F-AV1451 binding in the midbrain, frontal lobe, and global cortical level to assess whether these PSP-prone regions in terms of tau pathology had specific structural impairment related to their ¹⁸F-AV1451 binding. Higher midbrain ¹⁸F-AV1451 was related to right temporal GM reduction, whereas frontal and global binding was negatively correlated with bilateral superior frontal and precentral GM reduction (p < 0.001, k = 20 voxels). No significant correlation was

observed between these three ROI's ¹⁸F-AV1451 and cortical thinning (p > 0.001), whereas their ¹⁸F-AV1451 binding was associated with altered DTI (increased RD) in body of corpus callosum and motor tracts (FWE p < 0.05).

Clinical correlations with ¹⁸F-AV1451 and MRI imaging

Higher PSP-RS score correlated with GM volume loss in bilateral middle cingulate gyrus, right middle temporal gyrus, left fusiform and middle occipital gyri, bilateral cuneus, and left cerebellum (p < 0.001, k = 21 voxels). A higher PSP-RS score was also associated with increased RD in white matter facing bilateral middle temporal gyrus, right lateral occipital gyrus and cuneus (p < 0.001, k = 25 voxels). There was no significant correlation with CTh and ¹⁸F-AV1451 BP_{ND}. Using Spearman correlation of ¹⁸F-AV1451 and PSP-RS, we observed a trend between higher PSP-RS and higher midbrain ¹⁸F-AV1451 binding (rho = 0.34, p = 0.13).

Lower ACER score was correlated with lower GM volume in bilateral medial temporal regions (hippocampus, amygdala, and entorhinal cortex), bilateral temporal poles, right superior frontal gyrus, thalamus, and pallidum (p < 0.001, k = 20 voxels). A lower ACER was also related to CTh reduction in left superior and middle temporal gyrus (p < 0.001, k = 37 vertices), as well as white matter deficits (increased RD) in the genu and body of corpus callosum, bilateral internal capsule and corona radiata, right cingulate white matter and SLF (FWE-corrected p < 0.05). We found a trend between higher ACER score and lower

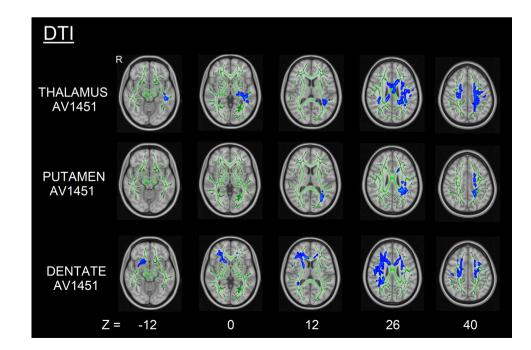

Fig. 4 DTI changes (increased RD, blue) correlated with thalamic, putaminal, and dentate 18 F-AV1451 BP_{ND} in PSP subjects (FWE-corrected p < 0.05)

¹⁸F-AV1451 binding in dentate gyrus using Spearman correlation (rho = -0.32, p = 0.16).

Discussion

Using multimodal MRI imaging with VBM, SBM and DTI, we demonstrate that higher ¹⁸F-AV1451 binding in tau-prone regions affected by PSP was correlated with changes in grey and white matter. We interpret these findings in terms of a correlation between tau pathology and structural integrity while recognizing important caveats below.

In comparing PSP patients with controls independently of ¹⁸F-AV1451 binding, extensive structural impairment was observed, with GM volume loss affecting frontotemporal regions, basal ganglia, midbrain and cerebellum, CTh reduction in left entorhinal and fusiform gyri, and DTI changes in the corpus callosum, internal capsule, corona radiata, and posterior thalamic radiations, among others. These results are in keeping with the previous observations [12–14, 17, 18], suggesting a key role of grey and white matter changes in the pathophysiology of PSP, especially the PSP-Richardson syndrome [26].

We also observed that ¹⁸F-AV1451 in high-binding regions for PSP (i.e., thalamus, putamen, and cerebellar dentate gyrus) was correlated with GM volume loss mainly in anterior regions, i.e., SMA, superior and middle frontal and precentral gyri, while increased PET binding was related to cortical thinning in posterior regions (e.g., lateraloccipital, fusiform gyrus and precuneus). In addition, ¹⁸F-AV1451 BP_{ND} was associated with altered DTI in motor tracts (corona radiata, internal capsule), posterior thalamic radiations and SLF, the latter being particularly involved in spatial attention, oculomotor function, and motor behaviour [27]. Higher ¹⁸F-AV1451 binding in the thalamus and dentate gyrus was also related to white matter disruption in the body of corpus callosum, whose fibres pass through the corona radiata to reach the brain surface, the cingulum (which is densely connected to the thalamus and spinothalamic tract) and superior fronto-occipital fasciculus. These cross-modal association shed light onto the intricate in vivo relationship between the integrity of connecting fibres and ¹⁸F-AV1451 binding. Due to the cross-sectional design of our study, it is still unclear whether microstructural damage is a direct consequence of tau pathology in the white matter (as observed post mortem) or consecutive to Wallerian degeneration [28]. However, considering the GM volume loss and DTI signal impairment taking place in similar anterior regions in relation to higher ¹⁸F-AV1451 binding, our results suggest that white matter degeneration is at least partly secondary to GM volume loss. Using a sparse canonical correlation analysis between DTI and ¹⁸F-AV1451 PET imaging, Sintini et al. recently demonstrated that higher ¹⁸F-AV1451 binding in cerebellar dentate, red nucleus and subthalamic nucleus was associated with altered DTI in sagittal stratum, corona radiata and superior cerebellar peduncle [29].

At variance with GM volume and DTI changes observed in anterior brain regions, increased ¹⁸F-AV1451 binding was associated with cortical thinning in more posterior (parietooccipital) areas. These findings are of particular interest as CTh reduction in PSP is usually described in frontal regions, with little changes observed in longitudinal studies [16]. Therefore, with the present correlational analyses, we were able to tackle more subtle posterior cortical changes in relationship to a PET proxy assessing tau deposition.

In addition to these three regions (i.e., putamen, thalamus, and dentate gyrus), we performed correlational analyses of MRI changes with midbrain, frontal lobe, and global cortical ¹⁸F-AV1451 binding, as they are PSP-prone regions for tau deposition. Although unspecific white matter changes involving corpus callosum and motor tracts were related to higher ¹⁸F-AV1451 uptake in these ROIs, there was no significant cortical thinning in relationship to it. In addition, higher frontal and global ¹⁸F-AV1451 was negatively correlated with frontal GM volume loss. This highlights the fact that the three high-binding ¹⁸F-AV1451 regions we initially selected (i.e. thalamus, putamen, and dentate gyrus) have specific relationships with structural GM loss, as remote effects on GM involving both cortical thinning and volume loss are specifically related to higher ¹⁸F-AV1451 binding in diencephalic and cerebellar regions. One must insist that these are spatiotemporal relationships using a cross-sectional approach and that it does not necessarily involves causality. However, considering our modest cohort and a relatively stringent significance threshold, we believe that this brings novel insights into the complex relationship of a tau PET proxy with structural changes.

With regard to multimodal imaging correlates of clinical motor (PSP-RS) or cognitive (ACER) impairment, our results pointed out to a lack of correlation with ¹⁸F-AV1451 binding. This is in accordance with Schonhaut et al. [7] but contrasts with Smith et al. [9], who found a correlation between pallidal ¹⁸F-AV1451 binding and PSP-RS using Spearman correlations. One explanation could be the relatively small sample sizes or early disease stage of our patients. In addition, we assessed correlation using linear regressions adjusting for age and gender. In fact, when performing a Spearman correlation instead, we observed a trend between higher midbrain AV1451 and higher PSPRS score (rho = 0.34, p = 0.13). In addition, lower ¹⁸F-AV1451 binding in the dentate gyrus was associated at the trend level with higher ACER (rho = -0.32, p = 0.16). In AD, ¹⁸F-AV1451 binding in the temporal cortex was negatively related to temporal (especially its medial portion) CTh change [30]. In addition, Bejanin et al. [31] showed that tau deposition was related in a region-specific manner to cognitive decline. That ¹⁸F-AV1451 is a more sensitive marker of paired helical filaments than straight filamentous might also play a role.

Conversely, we did find that lower cognitive performance according to ACER score was significantly associated with reduced GM volume in mediotemporal regions, right superior frontal gyrus, thalamus, and pallidum. In addition, lower ACER correlated with impaired diffusion metrics in the corpus callosum, cingulum, motor tracts, and SLF. These highlight the prominent role of frontal dysfunction in PSP [32, 33], as these white matter tracts are densely connected to the frontal lobe [34]. In a previous study, Piattella et al. showed that MMSE score in PSP was correlated with whole white matter mean FA [18].

While PSP-RS score was not associated with specific cortical thinning, we observed altered GM and DTI in bilateral temporal and right occipital regions, highlighting the close relationship between atrophy and white matter degeneration according to motor impairment.

Our study is not without limitations. First, our results would require confirmation in larger and independent samples. Second, the present relationship between ¹⁸F-AV1451 and structural imaging is based on a cross-sectional design: longitudinal studies are, therefore, required to fully assess the spatial and temporal interplay between grey/white matter integrity and ¹⁸F-AV1451 in PSP, and test causal models of pathology in humans. Moreover, due to the relatively modest sample size, most of our correlational results were uncorrected for multiple comparisons. We, however, used a stringent significance threshold (p < 0.001) and extent cluster threshold. In addition, ¹⁸F-AV1451 off-target binding is a caveat to our interpretation. Neuromelanin-containing cells in the substantia nigra and monoamine oxidase in the striatum are bound by this ligand [35, 36]. However, we recently showed that off-target binding in basal ganglia, cortex or adjacent white matter is not sufficient an explanation, as postmortem data did not show relevant neuromelanincontaining cells [6]. The very high clinic-pathological correlations in PSP-Richardson syndrome preclude TDP43 [11] or concurrent AD pathology as an alternative explanation, noting that the six patients in our study who have come to post-mortem examination were confirmed as PSP without significant dual pathology.

In conclusion, we present evidence of the in vivo association between structural brain integrity and ¹⁸F-AV1451 in PSP. Longitudinal studies would be helpful to determine the dynamic changes occurring for both tau deposition and grey/ white matter changes. Tau PET probes more specific and sensitive for straight filaments would also enable confirmation of the complex interplay between cortical tau aggregation, grey/white matter degeneration and disease progression in PSP. Acknowledgements Thanks to our volunteers for participating in this study and to the radiographers at the Wolfson Brain Imaging Centre and PET/CT Unit, Addenbrooke's Hospital, for their invaluable support in data acquisition. We thank the NIHR Dementias and Neurodegenerative. Diseases Research Network for help with subject recruitment. We also thank Dr Istvan Boros, Joong-Hyun Chun, and WBIC RPU for the manufacture of 18F-AV-1451. We thank Avid (Lilly) for supplying the precursor for the manufacturing of AV-1451 for use in this study.

Funding This study was funded by the National Institute for Health Research (NIHR, RG64473) Cambridge Biomedical Research Centre and Biomedical Research Unit in Dementia, PSP Association, the Wellcome Trust (JBR 103838), the Medical Research Council of Cognition and Brain Sciences Unit, Cambridge (MC-A060-5PQ30) and Cambridge Center for Parkinson Plus.

Compliance with ethical standards

Conflicts of interest N. Nicastro, P. Vazquez-Rodriguez, M. Malpetti, W.R. Bevan-Jones, P. Simon Jones, L. Passamonti report no disclosures relevant to the present manuscript. F. I. Aigbirhio has served as review editor for *Journal of Labelled Compounds and Radiopharmaceuticals*, received academic grant support from GE Healthcare, and served as a consultant for Avid and Cantabio, all for matters not related to the current study. J. T. O'Brien has served as deputy editor of *International Psychogeriatrics*, received grant support from Avid (Lilly), and served as a consultant for Avid and GE Healthcare, all for matters not related to the current study. J. B. Rowe serves as editor to *Brain*, has been a consultant for Asceneuron and Syncona, and has received academic grant funding from AZ-MedImmune, Janssen, and Lilly, unrelated to this study.

Ethical approval The present study was performed in agreement with the Declaration of Helsinki and its further amendments. Approval was obtained from Ethics Committee from East of England (Cambridge Central Research, Ref. 13/EE/0104).

Informed consent Informed consent has been obtained from all participants in the present study.

Open Access This article is distributed under the terms of the Creative Commons Attribution 4.0 International License (http://creativecommons.org/licenses/by/4.0/), which permits unrestricted use, distribution, and reproduction in any medium, provided you give appropriate credit to the original author(s) and the source, provide a link to the Creative Commons license, and indicate if changes were made.

References

- Boxer AL, Yu JT, Golbe LI, Litvan I, Lang AE, Hoglinger GU (2017) Advances in progressive supranuclear palsy: new diagnostic criteria, biomarkers, and therapeutic approaches. Lancet Neurol 16(7):552–563
- Hoglinger GU, Respondek G, Stamelou M, Kurz C, Josephs KA, Lang AE et al (2017) Clinical diagnosis of progressive supranuclear palsy: the movement disorder society criteria. Mov Disord 32(6):853–864
- Litvan I, Hauw JJ, Bartko JJ, Lantos PL, Daniel SE, Horoupian DS et al (1996) Validity and reliability of the preliminary NINDS neuropathologic criteria for progressive supranuclear palsy and related disorders. J Neuropathol Exp Neurol 55(1):97–105

- Dickson DW (1999) Neuropathologic differentiation of progressive supranuclear palsy and corticobasal degeneration. J Neurol246(Suppl 2):6–15
- Hall B, Mak E, Cervenka S, Aigbirhio FI, Rowe JB, O'Brien JT (2017) In vivo tau PET imaging in dementia: pathophysiology, radiotracer quantification, and a systematic review of clinical findings. Ageing Res Rev 36:50–63
- Passamonti L, Vazquez Rodriguez P, Hong YT, Allinson KS, Williamson D, Borchert RJ et al ((2017)) 18F-AV-1451 positron emission tomography in Alzheimer's disease and progressive supranuclear palsy. Brain 140(3):(3):781–86–791
- Schonhaut DR, McMillan CT, Spina S, Dickerson BC, Siderowf A, Devous MD Sr et al. (1990) 82(4):622–634
- 8. Chien DT, Bahri S, Szardenings AK, Walsh JC, Mu F, Su MY et al (2013) Early clinical PET imaging results with the novel PHF-tau radioligand [F-18]-T807. J Alzheimers Dis 34(2):457–468
- Smith R, Schain M, Nilsson C, Strandberg O, Olsson T, Hagerstrom D et al (2017) Increased basal ganglia binding of (18) F-AV-1451 in patients with progressive supranuclear palsy. Mov Disord 32(1):108–114
- Ossenkoppele R, Rabinovici GD, Smith R, Cho H, Scholl M, Strandberg O et al (2018) Discriminative accuracy of [18F]flortaucipir positron emission tomography for alzheimer disease vs other neurodegenerative disorders. JAMA 320(11):1151–1162
- Bevan-Jones WR, Cope TE, Jones PS, Passamonti L, Hong YT, Fryer TD et al (2018) [(18)F]AV-1451 binding in vivo mirrors the expected distribution of TDP-43 pathology in the semantic variant of primary progressive aphasia. J Neurol Neurosurg Psychiatry 89(10):1032–1037
- Padovani A, Borroni B, Brambati SM, Agosti C, Broli M, Alonso R et al (2006) Diffusion tensor imaging and voxel based morphometry study in early progressive supranuclear palsy. J Neurol Neurosurg Psychiatry 77(4):457–463
- Whitwell JL, Avula R, Master A, Vemuri P, Senjem ML, Jones DT et al (2011) Disrupted thalamocortical connectivity in PSP: a resting-state fMRI, DTI, and VBM study. Parkinsonism Relat Disord 17(8):599–605
- Rosskopf J, Muller HP, Huppertz HJ, Ludolph AC, Pinkhardt EH, Kassubek J (2014) Frontal corpus callosum alterations in progressive supranuclear palsy but not in Parkinson's disease. Neurodegener Dis 14(4):184–193
- Saini J, Bagepally BS, Sandhya M, Pasha SA, Yadav R, Pal PK (2012) In vivo evaluation of white matter pathology in patients of progressive supranuclear palsy using TBSS. Neuroradiology 54(7):771–780
- Agosta F, Caso F, Jecmenica-Lukic M, Petrovic IN, Valsasina P, Meani A et al (2018) Tracking brain damage in progressive supranuclear palsy: a longitudinal MRI study. J Neurol Neurosurg Psychiatry 89(7):696–701
- Upadhyay N, Suppa A, Piattella MC, Bologna M, Di Stasio F, Formica A et al (2016) MRI gray and white matter measures in progressive supranuclear palsy and corticobasal syndrome. J Neurol 263(10):2022–2031
- Piattella MC, Upadhyay N, Bologna M, Sbardella E, Tona F, Formica A et al (2015) Neuroimaging evidence of gray and white matter damage and clinical correlates in progressive supranuclear palsy. J Neurol 262(8):1850–1858
- Bevan-Jones WR, Surendranathan A, Passamonti L, Vazquez Rodriguez P, Arnold R, Mak E et al (2017) Neuroimaging of inflammation in memory and related other disorders (NIMROD) study

protocol: a deep phenotyping cohort study of the role of brain inflammation in dementia, depression and other neurological illnesses. BMJ Open 7(1):e013187

- Golbe LI, Ohman-Strickland PA (2007) A clinical rating scale for progressive supranuclear palsy. Brain 130(Pt 6):1552–1565
- Ashburner J, Friston KJ (2009) Cell proliferation and migration in silk fibroin 3D scaffolds. Biomaterials 30(3):2956–851
- 22. Dahnke R, Yotter RA, Gaser C (2013) Cortical thickness and central surface estimation. Neuroimage 65:336–348
- Smith SM, Jenkinson M, Woolrich MW, Beckmann CF, Behrens TE, Johansen-Berg H et al (2004) Advances in functional and structural MR image analysis and implementation as FSL. Neuroimage 23(Suppl 1):S208–S219
- 24. Hammers A, Allom R, Koepp MJ, Free SL, Myers R, Lemieux L et al (2003) Three-dimensional maximum probability atlas of the human brain, with particular reference to the temporal lobe. Hum Brain Mapp 19(4):224–247
- Gunn RN, Lammertsma AA, Hume SP, Cunningham VJ (1997) Parametric imaging of ligand-receptor binding in PET using a simplified reference region model. Neuroimage 6(4):279–287
- 26. Stezin A, Lenka A, Jhunjhunwala K, Saini J, Pal PK (2017) Advanced structural neuroimaging in progressive supranuclear palsy: where do we stand? Parkinsonism Relat Disord 36:19–32
- 27. Makris N, Kennedy DN, McInerney S, Sorensen AG, Wang R, Caviness VS Jr et al (2005) Segmentation of subcomponents within the superior longitudinal fascicle in humans: a quantitative, in vivo. DT-MRI study Cereb Cortex 15(6):854–869
- Amlien IK, Fjell AM (2014) Diffusion tensor imaging of white matter degeneration in Alzheimer's disease and mild cognitive impairment. Neuroscience 276:206–215
- 29. Sintini I, Schwarz CG, Senjem ML, Reid RI, Botha H, Ali F et al (2019) Multimodal neuroimaging relationships in progressive supranuclear palsy. Parkinsonism Relat Disord
- Das SR, Xie L, Wisse LEM, Ittyerah R, Tustison NJ, Dickerson BC et al (2018) Longitudinal and cross-sectional structural magnetic resonance imaging correlates of AV-1451 uptake. Neurobiol Aging 66:49–58
- Bejanin A, Schonhaut DR, La Joie R, Kramer JH, Baker SL, Sosa N et al (2017) Tau pathology and neurodegeneration contribute to cognitive impairment in Alzheimer's disease. Brain 140(12):3286–3300
- Coyle-Gilchrist IT, Dick KM, Patterson K, Vazquez Rodriquez P, Wehmann E, Wilcox A et al (2016) Prevalence, characteristics, and survival of frontotemporal lobar degeneration syndromes. Neurology 86(18):1736–1743
- Lansdall CJ, Coyle-Gilchrist ITS, Jones PS, Vazquez Rodriguez P, Wilcox A, Wehmann E et al (2018) White matter change with apathy and impulsivity in frontotemporal lobar degeneration syndromes. Neurology 90(12):e1066–e1076
- Bubb EJ, Metzler-Baddeley C, Aggleton JP (2018) The cingulum bundle: anatomy, function, and dysfunction. Neurosci Biobehav Rev 92:104–127
- 35. Marquie M, Normandin MD, Vanderburg CR, Costantino IM, Bien EA, Rycyna LG et al (2015) Validating novel tau positron emission tomography tracer [F-18]-AV-1451 (T807) on postmortem brain tissue. Ann Neurol 78(5):787–800
- 36. Hansen AK, Knudsen K, Lillethorup TP, Landau AM, Parbo P, Fedorova T et al (2016) In vivo imaging of neuromelanin in Parkinson's disease using 18F-AV-1451 PET. Brain 139(Pt 7):2039–2049