



Schwannoma of the hard palate: A case report and a systematic review of literature

Bacem A. Khalele

Ministry of Health, Cairo, Egypt

ARTICLE INFO

Article history:

Received 3 August 2017

Received in revised form

14 January 2018

Accepted 18 January 2018

Available online 3 February 2018

Keywords:

Schwannoma

Intraoral lesions

Palate

Neurilemoma

Benign neural tumors

ABSTRACT

Schwannomas are relatively slow-growing benign tumors of the nerve sheath. Schwannomas are relatively rare in occurrence. The head and neck region is the least affected site. The clinical features of intraoral schwannoma are not adequately tackled in the literature. The paper underpins the literature for similar cases. This manuscript reports also a rare case of a palatal schwannoma in a 33-year-old female and reviews the challenges of diagnosis and prognosis of hard palate schwannoma.

© 2018 Faculty of Oral & Dental Medicine, Future University. Production and hosting by Elsevier B.V. This is an open access article under the CC BY-NC-ND license (<http://creativecommons.org/licenses/by-nc-nd/4.0/>).

1. Introduction

Schwannoma, or neurilemmoma, is a benign tumor originating from differentiated or neoplastic Schwann cells [1,2]. Being the least common intraoral neoplasm of neural origin, intraoral schwannoma (IOSW) is not commonly seen in the hard palate. IOSWs are encountered at any age but are most commonly observed in the third and fourth decades of life. Rare as they seem to be, extracranial schwannomas reveal diverse histologic phenotypes on affecting the oral and paraoral structure –causing a diagnostic dilemma [2–6]. IOSWs may show several phenotypes, including conventional, plexiform, ancient and cellular histologic variants [5–8]. Unlike neurofibroma and neuromas, syndromic association has been rarely linked to IOSWs. Given that IOSWs arise from the branches of the trigeminal nerve and autonomic nervous system, it may be noteworthy that schwannomas of oral and paraoral structures are frequently observed in intraglandular topographic sites. These sites correlate to minor and major salivary glands [7–10]. This paper aims at reviewing the literature on previously reported cases of hard palate schwannomas and at investigating any possible connection, should there be a glandular

element in the reviewed photomicrographs, that might suggest a glandular etiology.

2. Case presentation

A 33-year-old female developed a slowly growing palatal swelling. Although the onset of this swelling could not be exactly defined, the patient stressed the persistence of this lesion, at least, for two years. The patient was medically free from serious and chronic diseases and she did not report a history of smoking or alcohol consumption. No genetic or syndromic abnormalities were identified in her family. The hard palate swelling was initially asymptomatic. Her lab investigations were unremarkable. However, the patient has recently experienced discomfort during mastication. On intra-oral examination, a single swelling on the right posterior palatal region, approximately $2 \times 3 \times 2$ cm in size, with defined borders was noticed. The overlying mucosa was normal in color and texture. Neither ulceration nor discharge could be observed. The swelling was firm in consistency. Aspirating it turned negative. The related molars were sound (Fig. 1). The radiological examinations, orthopantomographic and occlusal views, were negative for any significant bone resorption or saucerization.

Based on the clinico-radiological findings, the differential diagnosis included benign salivary gland tumors, mucoepidermoid carcinoma and lipoma. Surgical excision of the lesion was

E-mail address: bacemottoman@gmail.com.

Peer review under responsibility of Faculty of Oral & Dental Medicine, Future University.

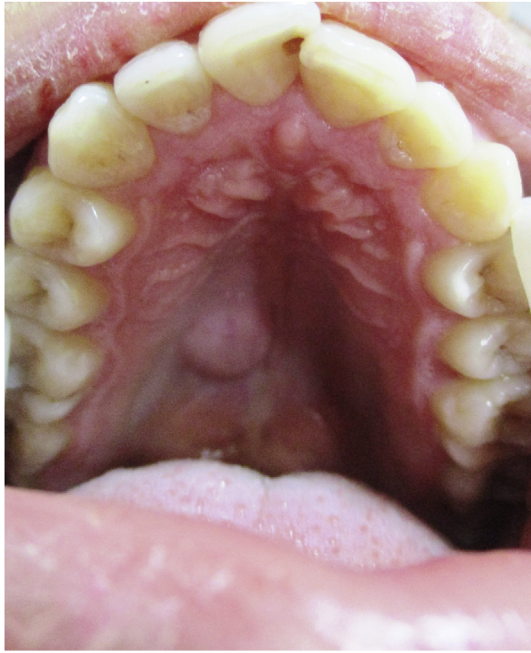

Fig. 1. Clinical appearance of the swelling on the right posterior palatal region.

performed under local ring-block anesthesia (1.2 ml Lidocaine with a vasoconstrictor). The gross specimen appeared pinkish white. The excisional biopsy was immersed immediately in 10% formalin and was sent for microscopic examination.

Histopathologic haematoxylin and eosin examination revealed numerous slender spindle shaped cells, arranged in biphasic tissue architecture. There, areas of hypercellularity as well as areas of relative hypocellularity were appreciated. The hypercellular area demonstrated numerous broad interlacing ribbons of extended spindle cells with elongated nuclei arranged in waves. Occasional nuclear palisading and Verocay body formation were conspicuous—Antoni A pattern (Fig. 2). However, the hypocellular areas demonstrated abundant acellular material punctuated by bland cigar-shaped nuclei (Antoni B architecture). The arrangement of Antoni B displayed, partly, a fibromyxoid stroma, microcystic degenerative changes and several xanthoma cells (Fig. 3). Nonetheless, there were no reticular formations, lymphoid aggregations, peripheral entrapped ducts or cytological atypia. Mitotic figures and necrosis were also absent. The immunohistochemical staining for S-100 revealed a strong immunopositivity. However, staining

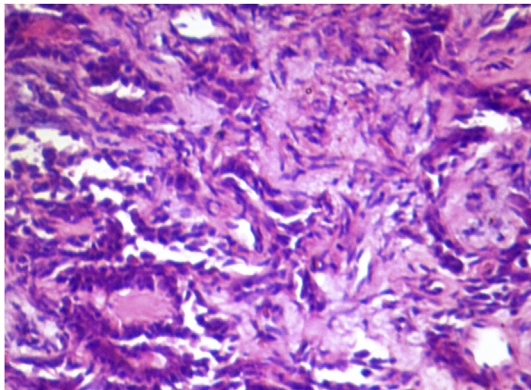

Fig. 2. Photomicrograph demonstrating nuclear palisading and Verocay bodies formation were conspicuous—Antoni A pattern.

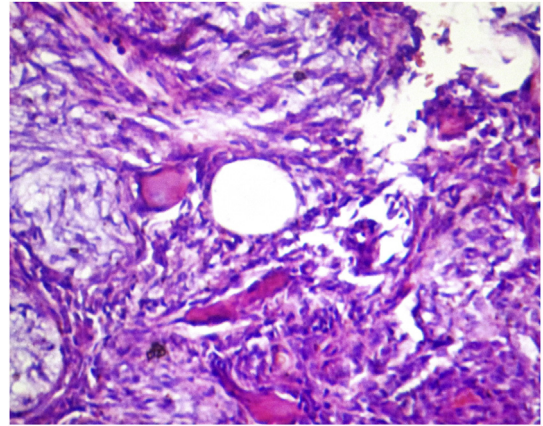

Fig. 3. Photomicrograph displaying a fibromyxoid stroma, microcystic degenerative changes and several xanthoma cells.

for neurofilament protein was negative. The case was signed out as a benign palatal schwannoma.

3. Methodology

A review of medical literature of palatal schwannomas/neurilemmomas, including all published reports, was conducted. No chronological settings or certain language were specified. Scopus*,¹ Google Scholar, PubMed and SciELO were searched. The search Medical Subject Headings, MeSH, included “palate,” AND “schwannoma,” AND/OR “neurilemoma,” AND/OR “neurilemmoma” AND “hard” AND/OR “intraoral” MINUS “soft palate”, “Tongue”, “vestibule” and other intraoral anatomical locations. Synonymous terms were included. Clinical parameters, radiographic findings, histopathologic observations and treatment modalities were charted.

Indicated statistical tests were calculated to measure the statistical significance level. The significance level was considered significant when p -value < 0.05.

4. Results

The search resulted in 59 articles of which 39 articles were accepted [1,11–49]. Fourteen articles reported IOSWs of the soft palate. Four manuscripts were review papers whose cases were previously recorded. Two hard palate IOSWs could not be retrieved. Their citation information was available with no accessibility to the original paper. From the included articles, clinical, histologic and radiological findings were charted (Table 1).

All the submitted articles agreed on the rarity of incidence of IOSWs. However, none of them has reported an accurate number of such a rare lesion. No research papers have tackled the etiopathogenesis or the preference of ISWO to be encountered in the tongue and palate. Of the compiled cases, the mean age was 31.0698 (Range = 3–79, SD = 18.215). Most of patients could not determine precisely the date of onset. So, approximate values were given as regards the lesional age. There, the mean duration was 30.2 months (Range = 3–240, SD = 48.7). IOSW of the hard palate (IOSW_{HP}) showed a slight predilection to females. Male to female ration was approximately 1: 1.7. However, Pearson correlation coefficient

¹ The used SCOPUS string to retrieve the relevant articles systematically is (TITLE-ABS-KEY (schwannoma) AND (neurilemoma) AND (intraoral) OR (palate) AND (LIMIT-TO (SUBJAREA , "MEDI") OR LIMIT-TO (SUBJAREA , "DENT")).

Table 1
Review of previously reported palatal schwannomas.

Case	Authors	Age	G	SITE	Size (cm)	Duration (months)	Variant	Year	Country	Ref
Benign cases										
1	Hatziotis and coll.	39	F	JP	1 × 1	84	CV	1967	Greece	[11]
2	Hatziotis and coll.	12	F	PP	0.5 × 0.5	10	CV	1967	Greece	[11]
3	Hatziotis and coll.	19	M	PP	1 × 1	24	CV	1967	Greece	[11]
5	Chen and coll.	28	F	PP	NI	NI	CV	1979	USA	[12]
6	Kitamura and coll.	12	M	PLP	1 × 2	NI	CV	1987	India	[13]
7	Jones and coll.	29	F	JP	2.5 × 2	24	CV	1987	UK	[14]
8	Hieda and coll.	44	M	NI	1.5 × 1.2	4	CV	1987	Japan	[15]
9	Yamada	40	M	PRP	2.7 × 2.2	32	CV	1989	Japan	[16]
10	Chiapasco and coll.	36	F	PRP	2 × 2	3	CV	1991	Italy	[17]
11	Krolls and coll.	21	M	PP	NI	12	CV	1994	USA	[18]
12	Amir and coll.	40	M	ENTIRE	4 × 5	3	PLX	2002	USA	[19]
13	Rabbels and coll.	11	F	PRP	1 × 2	3	CV	2005	India	[20]
14	López-Carriches and coll.	15	M	NI	1 × 1.5	3	CV	2009	Spain	[21]
15	Murthy and coll.	28	F	PLP	1.5 × 1.5	4	CV	2009	India	[22]
16	Lollar and coll.	33	M	MP	2 × 2	3	CV	2010	Japan	[23]
17	de Andrade Santos and coll.	41	F	PRP	3 × 1	60	CV	2010	Brazil	[24]
18	de Andrade Santos and coll.	53	F	PP	1 × 3	6	CV	2010	Brazil	[24]
19	Isildak and coll.	45	F	PLP	2 × 4	180	NFLA	2010	Turkey	[25]
20	Parikh and coll.	64	F	ANTP	2 × 2	36	Cellular	2010	India	[26]
21	dos Santo and coll.	3	F	PRP	1 × 1.6	6	PLX	2011	Brazil	[27]
22	Dhupar and coll.	10	M	PLP	2 × 3	5	PLX	2011	India	[28]
23	Kumar and coll.	18	M	PLP	3 × 2.5	22	CV	2012	India	[29]
24	Shetty and coll.	70	F	RPP	1 × 2	24	CV	2012	India	[30]
25	Handscheil and coll.	32	M	PRP	1 × 2	24	PLX	2012	Germany	[1]
26	Agrawal and coll.	14	M	PP	1.5 × 1	12	CV	2013	India	[31]
27	Sanchis and coll.	20	F	NLA	3 × 1	10	CV	2013	Spain	[32]
28	Chikhale and coll.	24	F	PLP	2 × 2	NI	CV	2013	India	[33]
29	Gainza- Craqui and coll.	35	F	PLP	2 × 1.5	60	PLX	2013	Spain	[34]
30	Tibbetts and coll.	11	F	PRP	2 × 3	12	CV	2014	USA	[35]
31	Couto and coll.	14	F	PP	1 × 3	NI	Ancient	2014	Brazil	[36]
32	Khiavi and coll.	21	M	JP	2 × 2	NI	CV	2014	India	[37]
33	Sahoo and coll.	28	M	PP	3 × 3	48	CV	2014	India	[38]
34	Parhar and coll.	34	F	PLP	2 × 1.5	12	CV	2014	India	[39]
35	Aboh and coll.	44	F	PLP	4 × 3	240	CV	2014	Italy	[40]
36	Tippu and coll.	61	M	PRP	2 × 1.6	36	CV	2014	India	[41]
37	Shivam and coll.	28	F	PLP	1.5 × 1.5	4	CV	2014	India	[42]
38	De Faria and coll.	26	M	PP	2 × 2	NI	CV	2015	Brazil	[43]
39	Devi and coll.	19	F	PP	4 × 3	24	CV	2015	India	[44]
40	Morgan and coll.	16	F	ANTP	2 × 3	12	CV	2015	India	[45]
41	Eroglu and coll.	29	M	PRP	2 × 2	NI	CV	2017	Turkey	[46]
42	Present case	33	F	PRP	2 × 3	28	CV to NFLA	2017	Egypt	
Malignant reported cases										
1	Shirasuna and coll.	76	F	ENTIRE	5 × 4.5	8	Sarcomatous	1986	Japan	[47]
2	Grätz and coll.	79	F	PLP	NI	NI	Sarcomatous	1991	Switzerland	[48]
3	DiCerbo and coll.	13	F	MP	1 × 1.5	3	Sarcomatous	1992	USA	[49]

Abbreviations: **ANTP**: Anterior palate; **CV**: Conventional subtype; **F**: Female; **JP**: Junction between hard and soft palate; **M**: Male; **MP**: Midpalate; **NFLA**: Neurofibroma-like area; **NI**: Not informed; **PLP**: Posterior left palate; **PLX**: Plexiform subtype; **PRP**: Posterior right palate.

showed a weak positive correlation between age and gender ($r = 0.175$). However, the correlation was statistically significant (p -value < 0.05). Malignant IOSW_{HP} was strongly correlated to old ages. Interestingly, all the published cases of IOSW_{HP} are reported from twelve countries worldwide (Fig. 4). IOSW_{HP} are usually of a medium size and they rarely reach a grotesque size. Most of the case reports have recorded the width and length dimensions of the lesion but the depth is rarely mentioned. Bone resorption or saucerization of the underlying bone was exceedingly rare. This explains the negative radiological picture of IOSW_{HP} on the orthopantomographic and occlusal views.

The corresponding p -value of One-Way ANOVA calculated between the clinical variables was less than 0.05. Post-hoc Tukey HSD tests revealed a statistical significance on comparing age versus gender (p -value = 0.0010053). Similarly, comparing the reported age of cases of IOSW_{HP} to the age of their lesions duration was statistically significant (p -value = 0.0048131).

Histologically, there were 40 benign cases of IOSW_{HP} [1,11–46] while malignancy was reported thrice [47–49]. Of the benign

lesions, the conventional phenotype, where Verocay bodies exist and areas of Antoni A is greater than Antoni B, was dominant. This histologic subtype was followed by the plexiform variant (30 and 5 cases respectively). Table 2 summarizes the clinicopathological features of the reviewed cases of IOSW_{HP}. Histologic features, such as hyalinization, necrosis, vascularity could not have been traced because several reports have clipped the histologic presentation of the submitted case(s). Isildak et al. [25] have reported a case of IOSW_{HP} where neurofibroma-like areas were predominant. Gainza Cirauqui et al. [34] have reported a case of ancient schwannoma. Although this designation denotes long-standing schwannomas where areas of myxoid changes and microcytic degeneration developed, this subclassification is not applauded among pathologists. Unlike nasal schwannomas, IOSW_{HP} in the midline did not show a predilection for the cellular subtype [18,23]. However, clinical behavior of IOSW_{HP} did not vary according to the diverse subtypes of schwannoma.

The immunohistochemical profile was not drawn with certainty because of the paucity of the available information. Therefore, the

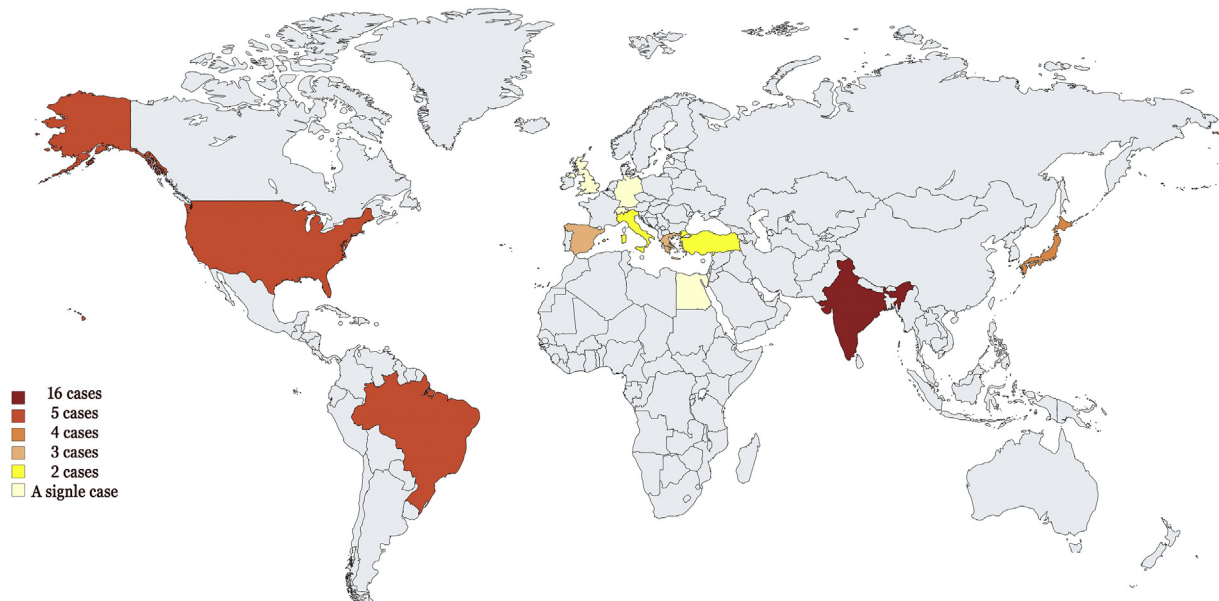

Fig. 4. Demographic distribution of the reported cases of IOSWs worldwide.

Table 2
Updated clinicopathological profile of cases of IOSW_{HP}.

Parameters	No.	Percentage	p-value
Age			
0–9	1	2%	(1F)
10–19	13	30%	(7F – 6M)
20–29	11	25%	(6F – 5M)
30–39	7	16%	(5F – 2M)
40–49	6	14%	(3F – 3M)
50–59	1	2%	(1F)
60–69	2	5%	(1F – 1M)
70–79	3	7%	(3F)
Gender			
Male	17	39%	
Female	27	61%	Significant
Not given	1	2%	
Site			
Anterior palate	2	5%	
Posterior right palate	10	23%	
Posterior left palate	11	25%	Insignificant
entire palate	4	9%	
Juncture between hard and soft palate	2	5%	
Not given	6	14%	
Size (in centimeter)			
<2 in greater dimension	12	27%	
<4 in greater dimension	22	50%	Insignificant
>4 in any dimension	5	11%	
Not given	6	14%	
Duration (in months)			
0–40	30	68%	
40–80	3	7%	Significant
80–120	1	2%	
>120	2	5%	
Not given	9	20%	
Histology			
Benign			
Conventional	34	77%	
Plexiform	5	11%	Insignificant
Cellular	1	2%	
Melanotic	0	0%	
Others	2	5%	
Malignant	3	7%	

exact, or even suggested, mechanisms of differentiating IOSW_{HP} into several phenotype could not have been investigated. Reported malignant cases of IOSW_{HP} were too few to suggest any statistical

correlations.

Differential diagnosis included mostly minor salivary gland tumors and, in few reports, lipoma. For management and treatment,

all lesions were treated by simple surgical excision, either with or without running an incisional biopsy earlier, except for a single case. This case was treated by *en bloc* resection [15]. Malignant cases were treated by surgical excision and radiotherapy. However, distant metastases were reported in a short interval after excising the lesion. The malignant lesions were seen in three geriatric patients [47–49].

5. Discussion

Cases of IOSW have been reviewed in several studies [1,7,21,24,29,33]; however, none of them have conducted a review of all published cases rigorously. This study aimed at underpinning all the reported cases of IOSW_{HP} because statistics of IOSW should be revisited. Handschel et al. [1] and Salehinejad et al. [7] have reviewed IOSW in the medical literature to conclude that oral tongue and vestibule are the most affected intraoral sites. Our study reviews 44 benign cases of IOSW_{HP}. This number should promote reconsidering the predilection of IOSW.

The exported clinical picture about IOSW suggested its preference to the tongue of middle aged individuals with no sex predilection [6,13,18,23,31,33,34]. However, there is a slight predilection of IOSW_{HP} to females. Fifty-five percent of IOSW_{HP} cases occurred in the second and third decades of life. Fifty percent of cases are of medium size (2–4 cm in the lesional greatest dimension).

Histologically, 77% of cases displayed the conventional subtype where Antoni A, Antoni B, Verocay bodies, microcystic degeneration and myxoid changes were conspicuous in diverse quantities. However, the striking predilection of IOSW_{HP} to the conventional subtype could not be confirmed given the paucity and absence of low-power-magnification photomicrographs in the majority of the published reports. Schwannomas have been observed, with characteristic phenotypes, in the cheek [50]. Yet, this has never been reported in the underpinned intraoral cases. Malignancy was rarely recorded (7% of all IOSW_{HP}). The differential diagnosis includes classically benign salivary gland tumors and lipoma. Simple surgical excision is the mainstay treatment for managing IOSW_{HP}.

The presented case showed an atypical phenotype that was not in agreement with that in the reviewed literature. The histologic picture demonstrated areas that recapitulate the appearance of neurofibroma and other areas that displayed myxoid changes and microcystic degeneration, along with typical Verocay bodies. The systematic review has tabulated the exact clinico-pathological profile of IOSW_{HP}. The diverse histologic phenotypes have not been tethered to any atypical clinical behavior. Most patients did seek medical intervention because of the evinced difficulty in chewing and swallowing.

6. Conclusion

Underpinning medical literature, palatal schwannomas are concluded to be as frequent as tongue and gnathic (intraosseous) ones. IOSW_{HP} prefers females slightly greater than males and is usually of an average size. Although conventional phenotype is the commonest in IOSW_{HP}, several phenotypes can be demonstrated in long-standing lesions without affecting the clinical course.

Conflicts of interest

The author declares that there is no conflict of interest.

Funding sources

None.

Ethical approval

Not required.

Informed consent

Written informed consent was obtained from the patient for publication of this case report and any accompanying images. A copy of the written consent was sent to the Editor-in-Chief of this journal.

Acknowledgments

None.

References

- [1] Handschel J, Heikaus S, Depprich R, Kübler NR, Yekta SS, Smeets R, et al. Intraoral schwannoma: review of the literature and presentation of a rare case. *Cranio* 2012;30(2):150–3.
- [2] Janzer RC, Makek M. Intraoral malignant melanotic schwannoma. Ultrastructural evidence for melanogenesis by Schwann's cells. *Arch Pathol Lab Med* 1983;107(6):298–301.
- [3] Jones AV, Franklin CD. An analysis of oral and maxillofacial pathology found in adults over a 30-year period. *J Oral Pathol Med* 2006;35:392–401.
- [4] Fu JH, Hasso DG, Yeh CY, Leong DJ, Chan HL, Wang HL. The accuracy of identifying the greater palatine neurovascular bundle: a cadaver study. *J Periodontol* 2011;82(7):1000–6. <https://doi.org/10.1902/jop.2011.100619>.
- [5] Liu J, Li X, Ma L, Pan J, Tang X, Wu Y, et al. A hypothesis and pilot study of age-related sensory innervation of the hard palate: sensory disorder after nasopalatine nerve division. *Med Sci Monit* 2017 Jan 29;23:528–34.
- [6] Aydil U, Kizil Y, Bakkal FK, Köybaşıoğlu A, Uslu S. Neoplasms of the hard palate. *J Oral Maxillofac Surg* 2014;72(3):619–26.
- [7] Salehinejad J, Sahebhasagh Z, Zare-Mahmoodabadi R, Sahebhasagh Z, Ebrahimi S. Oral schwannoma: a systematic review of the case reports. *J Den Mater Tech* 2016;5(2):99–111.
- [8] Leu Y-S, Chang KC. Extracranial head and neck Schwannomas: a review of 8 year experience. *Acta Otolaryngol* 2002;122:435–7.
- [9] Khalele BA. Intraparotid facial nerve schwannoma: a case report. *Future Dent J* 2016;2(2):102–5.
- [10] Wu AJ, Jarzembowski J, Morag Y, Lucas DR, Wagner-Meissner neurilemmoma of the right cheek. *Ann Diagn Pathol* 2008;12(3):204–7.
- [11] Hatziotis JC, Asprides H. Neurilemmoma (schwannoma) of the oral cavity. *Oral Surg Oral Med Oral Pathol* 1967 Oct 1;24(4):510–26.
- [12] Chen SY, Miller AS. Neurofibroma and schwannoma of the oral cavity: a clinical and ultrastructural study. *Oral Surg Oral Med Oral Pathol* 1979;47(6):522–8.
- [13] Kitamura A, Inokuchi T, Takahashi H. Neurilemmoma at the hard palate: report of a case. *Jpn J Oral Maxillofac Surg* 1987;33(2):428–31.
- [14] Jones JA, McWilliam LJ. Intraoral neurilemmoma (schwannoma): an unusual palatal swelling. *Oral Surg Oral Med Oral Pathol* 1987 Mar 1;63(3):351–3.
- [15] Hieda T, Okina T, Wakae H, Hashimoto S, Goto F, Miyamoto T, et al. A case of neurilemmoma of the palate. *Kurume Med J* 1987;34(2):75–81.
- [16] Yamada Y. Schwannoma of the palate: report of a case. *Jpn. J Oral Maxillofac Surg* 1989;35(6):239.
- [17] Krolls SO, McGinnis JP, Quon D. Multinodular versus plexiform Neurilemmoma of the hard palate: report of a case. *Oral Surg Oral Med Oral Pathol* 1994;77(2):154–7.
- [18] Amir R, Altman KW, Zaheer S. Neurilemmoma of the hard palate. *J Oral Maxillofac Surg* 2002;60(9):1069–71.
- [19] Chiapasco M, Ronchi P, Scola G. Neurilemmoma (schwannoma) of the oral cavity. A report of 2 clinical cases. *Minerva Stomatol* 1993;42(4):173–8.
- [20] Rabbels J, Scheer M, Heibel H, Wickenhauser C, Kübler AC. Neurinoma of the hard palate in an 11-year-old girl. Case report. *Mund-, Kiefer-und Gesichtschirurgie: MKG* 2005;9(6):400–3.
- [21] López-Carriches C, Baca-Pérez-Bryan R, Montalvo-Montero S. Schwannoma located in the palate: clinical case and literature review. *Med Oral Patol Oral Cir Bucal* 2009 Sep 1;14(9):e465–8.
- [22] Murthy VA, Ramaswamy S, Sunita M. Schwannoma of the hard palate. *Indian J Otolaryngol Head Neck Surg* 2009 Jan 1;61(1):52–4.
- [23] Lollar KW, Pollak N, Liess BD, Miick R, Zitsch RP. Schwannoma of the hard palate. *Am J Otol* 2010 Apr 30;31(2):139–40.
- [24] de Andrade Santos PP, Freitas VS, Pinto LP, de Almeida Freitas R, de Souza LB. Clinicopathologic analysis of 7 cases of oral schwannoma and review of the literature. *Ann Diagn Pathol* 2010 Aug 31;14(4):235–9.
- [25] Isildak H, Yilmaz M, Ibrahimov M, Aslan M, Karaman E, Enver O. Schwannoma of the hard palate. *J Craniofac Surg* 2010 Jan 1;21(1):276–8.
- [26] Parikh NR, Desai N. Intraoral schwannoma (neurilemmoma): an unusual anterior palatal swelling—A case report. *J Int Oral Health* 2010;2(4):87–91.
- [27] dos Santos JN, Gurgel CA, Ramos EA, Júnior FB, Crusóe-Rebello IM,

- Oliveira MC. Plexiform schwannoma mimicking a salivary gland tumor: an unusual case report diagnosed in pediatric patient. *Int J Pediatr Otorhinolaryngol Extra* 2011;6(4):317–21.
- [28] Dhupar A, Yadav S, Dhupar V. Schwannoma of the hard palate: a rare case. *Internet J Head Neck Surg* 2011:4.
- [29] Kumar P, Meghashri K. Schwannoma of the hard palate: a case report and review of literature. *J Adv Oral Res* 2012 Jan 1;3(1):23–7.
- [30] Shetty SR, Mishra C, Shetty P, Kaur A, Babu S. Palatal schwannoma in an elderly woman. *Gerodontology* 2012 Jun 1;29(2):e1133–5.
- [31] Agrawal R, Kumar P. Schwannoma of the hard palate: a rare extracranial site. *Int J Basic Appl Med Sci* 2013;3(3):110–3.
- [32] Sanchis JM, Navarro CM, Bagán JV, Onofre MA, Murillo J, De-Andrade CR, et al. Intraoral schwannomas: presentation of a series of 12 cases. *J Clin Exp Dent* 2013;5(4):e192–6.
- [33] Chikhale NP, Mishra A, Patel RD, Chaturvedi UP, Jayalakshmi V, Cherian S. Neurilemmoma of the hard palate: report of a case and review of literature. *Int J Head Neck Surg* 2013;4:123–5.
- [34] Gainza Cirauqui ML, Eguía Del Valle A, Martínez-Conde Llamas R, Coca Meneses JC, Aguirre Urizar JM. Ancient Schwannoma of the hard palate: an uncommon case report and review. *J Clin Exp Dent [Internet]* 2013:e62–5.
- [35] Tibbetts KM, Cheng J. Pediatric palate schwannoma. *Int J Pediatr Otorhinolaryngol* 2014 Sep 30;9(3):122–4.
- [36] Couto LA, Dos Santos JN, Xavier FC, Ramalho LM, Melo LD, Gurgel CA, et al. Plexiform schwannoma in hard palate: case report. *Oral Surg Oral Med Oral Pathol Oral Radiol* 2014;117(2):e186.
- [37] Khiavi MM, Zenouz AT, Mesgarzadeh AH, Sabetmehr O, Mahmoudi SM, Kouhsoltani M. Schwannoma in the midline of hard palate: a case report and review of literature. *J Dent Res Dent Clin Dent Prospects* 2014;8(2):114.
- [38] Sahoo PK, Mandal PK, Ghosh S. Schwannoma of the hard palate. *Natl J Maxillofac Surg* 2014;5(1):39.
- [39] Parhar S, Singh HP, Nayyar A, Manchanda AS. Intra-oral schwannoma-A case report. *J Clin Diagn Res: JCDR* 2014;8(3):264.
- [40] Aboh IV, Chisci G, Cascino F, Parigi S, Gennaro P, Gabriele G, et al. Giant palatal schwannoma. *J Craniofac Surg* 2014;25(5):e418–20.
- [41] Tippu SR, Rahman F, Sharma N, Srivastava S. Collision tumor of the palate: a rare case report. *Contemp Clin Dent* 2014;5(1):102.
- [42] Shivam AK, Ahuja P, Thanuja R, Rathore AS. Neurilemmoma of the palate-case report of a rare lesion. *Baba Farid University Dent J* 2014;5(3):38–40.
- [43] De Faria AB, Silva IH, Zarzar AM, Carvalho AA, Gueiros LA, Leão JC. Schwannoma in hard palate: clinical presentation and differential diagnosis. *Oral Surg Oral Med Oral Pathol Oral Radiol* 2015;120(2):e31.
- [44] Devi RS, Kiresur MA, Anuradha A, Bhavana SB. Schwannoma involving the palate: a case report. *Dent Chronicle* 2015;7(1):23–8.
- [45] Morgan GK, Packiaraj I, Rajan A, Rahman A. Rare case of schwannoma in anterior palate. *J Indian Acad Dent Spec* 2015;2(1):30.
- [46] Eroglu CN, Keskin Tunc S, Gunhan O. Soft tissue schwannomas of the hard palate and the mandibular mentum. *Case Rep Dent* 2017:2017.
- [47] Shirasuna K, Fukuda Y, Kitamura R, Ogawa Y, Ishida T, Yagi T, et al. Malignant schwannoma of the mandible. *Int J Oral Maxillofac Surg* 1986;15(6):772–6.
- [48] Grätz KW, Makek M, Sailer HF. Malignant melanotic schwannoma of the oral cavity. *Int J Oral Maxillofac Surg* 1991;20(4):236–8.
- [49] DiCerbo M, Sciubba JJ, Sordill WC, DeLuke DM. Malignant schwannoma of the palate: a case report and review of the literature. *J Oral Maxillofac Surg* 1992;50(11):1217–21.
- [50] Wu AJ, Jarzembowski J, Morag Y, Lucas DR. Wagner-Meissner neurilemmoma of the right cheek. *Ann Diagn Pathol* 2008;12(3):204–7.