



**University of
Zurich**^{UZH}

**Zurich Open Repository and
Archive**

University of Zurich
Main Library
Strickhofstrasse 39
CH-8057 Zurich
www.zora.uzh.ch

Year: 2020

Direct evidence of SARS-CoV-2 in gut endothelium

Stahl, Klaus ; Bräsen, Jan Hinrich ; Hoepfer, Marius M ; David, Sascha

DOI: <https://doi.org/10.1007/s00134-020-06237-6>

Posted at the Zurich Open Repository and Archive, University of Zurich

ZORA URL: <https://doi.org/10.5167/uzh-190980>

Journal Article

Published Version



The following work is licensed under a Creative Commons: Attribution-NonCommercial 4.0 International (CC BY-NC 4.0) License.

Originally published at:

Stahl, Klaus; Bräsen, Jan Hinrich; Hoepfer, Marius M; David, Sascha (2020). Direct evidence of SARS-CoV-2 in gut endothelium. *Intensive Care Medicine*, 46(11):2081-2082.

DOI: <https://doi.org/10.1007/s00134-020-06237-6>



Direct evidence of SARS-CoV-2 in gut endothelium

Klaus Stahl¹, Jan Hinrich Bräsen², Marius M. Hoeper³ and Sascha David^{4*} 

© 2020 The Author(s)

The clinical observation that Coronavirus disease (COVID)-19 can affect various organs has recently been attributed to SARS-CoV-2 infection of endothelial cells leading to endothelialitis and microvascular coagulation. We extend this knowledge by showing pathological findings from a bowel specimen. A previously healthy, 43-year-old male developed flu-like symptoms after SARS-CoV-2 contact. Two weeks later, he presented with respiratory failure requiring endotracheal intubation, mechanical ventilation and extracorporeal membrane oxygenation. The clinical course was protracted with slow recovery of pulmonary function and persistent signs of systemic inflammation. Four weeks after intubation, he developed acute non-obstructive mesenteric

ischemia and emergency hemicolectomy was required. Histological examination revealed severe endothelialitis and multiple microthrombi in particular in the venous vascular bed (arrows in Fig. 1a). Electron microscopy showed multiple SARS-CoV-2 viral particles in the large bowel endothelium (Fig. 1b)—which is well-known for its higher than average expression of the entry receptor ACE-2. Of note, non-obstructive bowel necrosis has been increasingly recognized as an emerging complication of severe COVID-19. It strikes us that we found abundant and seemingly intact viral particles in the bowel endothelium about 8 weeks after initial infection when the virus was already undetectable in respiratory and blood specimens.

*Correspondence: david.sascha@mh-hannover.de

⁴ Institute for Intensive Care Medicine, University Hospital Zurich, Zurich, Switzerland

Full author information is available at the end of the article

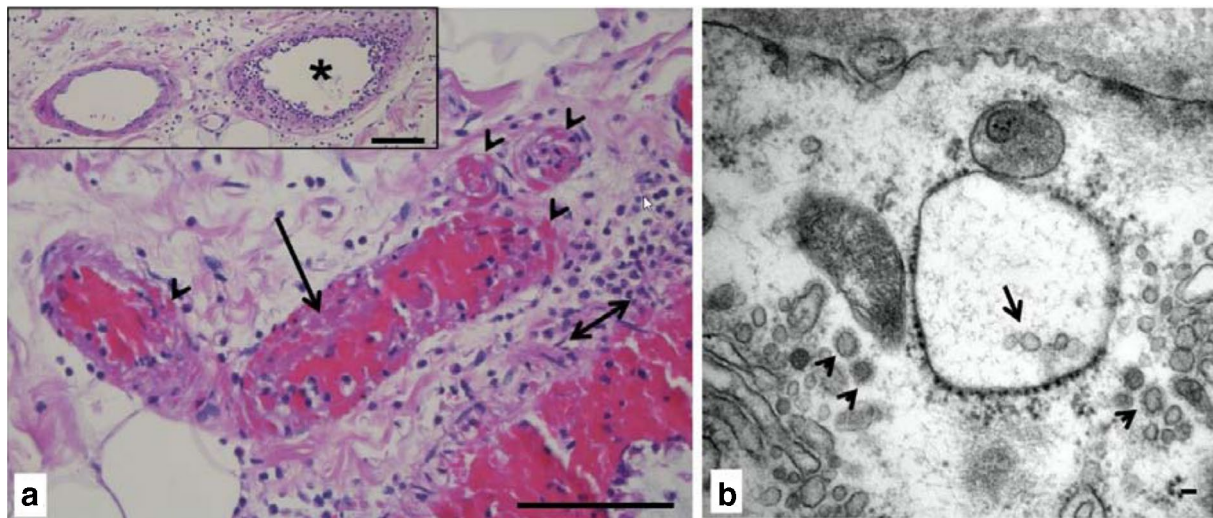

Fig. 1 **a** Submucosal vessels of the hemicolectomy specimen show severe endothelialitis predominantly in venous vessels (asterisk in inset) with thrombus formation (long arrow) and bleeding into vessel wall (arrowheads). H&E stain, double arrow denotes lamina muscularis mucosae, bars represent 100 μ m. **b** Electron microscopy of a venous endothelial cell reveals coronaviruses (small arrows) and vesicles containing virion particles (arrow). Tannic acid contrasted epon embedded specimen, bar represents 50 nm

Author details

¹ Department of Gastroenterology, Hepatology and Endocrinology, Medical School Hannover, Hannover, Germany. ² Institute of Pathology, Medical School Hannover, Hannover, Germany. ³ Department of Respiratory Medicine and German Centre of Lung Research (DZL), Medical School Hannover, Hannover, Germany. ⁴ Institute for Intensive Care Medicine, University Hospital Zurich, Zurich, Switzerland.

Acknowledgements

SD is supported by Deutsche Forschungsgemeinschaft (DE) (Grant number DA 1209/4-3).

Funding

Open access funding provided by University of Zurich.

Compliance with ethical standards

Conflicts of interest

The authors declare they have no conflicts of interest.

Open Access

This article is licensed under a Creative Commons Attribution-NonCommercial 4.0 International License, which permits any non-commercial use, sharing, adaptation, distribution and reproduction in any medium or format, as long as you give appropriate credit to the original author(s) and the source, provide a

link to the Creative Commons licence, and indicate if changes were made. The images or other third party material in this article are included in the article's Creative Commons licence, unless indicated otherwise in a credit line to the material. If material is not included in the article's Creative Commons licence and your intended use is not permitted by statutory regulation or exceeds the permitted use, you will need to obtain permission directly from the copyright holder. To view a copy of this licence, visit <http://creativecommons.org/licenses/by-nc/4.0/>.

Publisher's Note

Springer Nature remains neutral with regard to jurisdictional claims in published maps and institutional affiliations.

Received: 24 August 2020 Accepted: 31 August 2020

Published online: 11 September 2020