

# A Workshop on Measuring the Progression of Atrophy Secondary to Stargardt Disease in the ProgStar Studies: Findings and Lessons Learned

Ann-Margret Ervin<sup>1,2</sup>, Rupert W. Strauss<sup>1,3,4,5</sup>, Mohamed I. Ahmed<sup>1</sup>, David Birch<sup>6</sup>, Janet Cheetham<sup>7</sup>, Frederick L. Ferris III<sup>8</sup>, Michael S. Ip<sup>9</sup>, Glenn J. Jaffe<sup>10</sup>, Maureen G. Maguire<sup>11</sup>, Etienne M. Schönbach<sup>1,12</sup>, Srinivas R. Sadda<sup>9</sup>, Sheila K. West<sup>1</sup>, and Hendrik P.N. Scholl<sup>1,13,14</sup>; for the ProgStar Study Group

<sup>1</sup> Wilmer Eye Institute, The Johns Hopkins School of Medicine, Johns Hopkins University, Baltimore, MD, USA

<sup>2</sup> Department of Epidemiology, Johns Hopkins Bloomberg School of Public Health, Johns Hopkins University, Baltimore, MD, USA

<sup>3</sup> Moorfields Eye Hospital NHS Foundation Trust, and UCL Institute of Ophthalmology, University College London, London, UK

<sup>4</sup> Department of Ophthalmology, Kepler University Clinic, Linz, Austria

<sup>5</sup> Department of Ophthalmology, Medical University Graz, Graz, Austria

<sup>6</sup> Retina Foundation of the Southwest, Dallas, TX, USA

<sup>7</sup> Foundation Fighting Blindness Clinical Research Institute, Columbia, MD, USA

<sup>8</sup> National Eye Institute, National Institutes of Health, Bethesda, MD, USA

<sup>9</sup> Doheny Imaging Reading Center, Doheny Eye Institute, David Geffen School of Medicine at University of California Los Angeles, CA, USA

<sup>10</sup> Department of Ophthalmology, Duke University School of Medicine, Durham, NC, USA

<sup>11</sup> Department of Ophthalmology, Perelman School of Medicine, University of Pennsylvania, Philadelphia, PA, USA

<sup>12</sup> Case Western Reserve University, Cleveland, OH, USA

<sup>13</sup> Department of Ophthalmology, University of Basel, Basel, Switzerland

<sup>14</sup> Institute of Molecular and Clinical Ophthalmology Basel, Basel, Switzerland

**Correspondence:** Ann-Margret Ervin, Johns Hopkins Bloomberg School of Public Health, The Johns Hopkins School of Medicine, Epidemiology and Ophthalmology, 615 N Wolfe St, E6146 Baltimore, MD 21205, USA. e-mail: aervin@jhu.edu

**Received:** 28 January 2019

**Accepted:** 12 February 2019

**Published:** 12 April 2019

**Keywords:** Stargardt; natural history; optical coherence tomography; fundus autofluorescence; microperimetry

**Citation:** Ervin A-M, Strauss RW, Ahmed MI, Birch D, Cheetham J, Ferris FL, Ip MS, Jaffe GJ, Maguire MG, Schönbach EM, Sadda SR, West SK, Scholl HPN, the ProgStar Study Group. A workshop on measuring the progression of atrophy secondary to Stargardt Disease in the ProgStar Studies: findings and lessons learned. *Trans Vis Sci Tech.* 2019;8(2):16, <https://doi.org/10.1167/tvst.8.2.16>  
Copyright 2019 The Authors

The Progression of Atrophy Secondary to Stargardt Disease (ProgStar) studies were designed to measure the progression of Stargardt disease through the use of fundus autofluorescence imaging, optical coherence tomography, and microperimetry. The overarching objectives of the studies were to document the natural course of Stargardt disease and identify the most appropriate clinical outcome measures for clinical trials assessing the efficacy and safety of upcoming treatments for Stargardt disease.

A workshop organized by the Foundation Fighting Blindness Clinical Research Institute was held on June 11, 2018, in Baltimore, MD, USA. Invited speakers discussed spectral-domain optical coherence tomography, fundus autofluorescence, and microperimetry methods and findings in the ProgStar prospective study. The workshop concluded with a panel discussion of optimal endpoints for measuring treatment efficacy in Stargardt disease. We summarize the workshop presentations in light of the most current literature on Stargardt disease and discuss potential clinical outcome measures and endpoints for future treatment trials.

## Introduction

Stargardt disease (STGD1, OMIM: 248200) is an autosomal recessive inherited disorder associated with mutations in the *ABCA4* gene and, despite being a rare disease, is considered the most prevalent juvenile retinal dystrophy affecting 1 in 8000 to 10,000 persons.<sup>1,2</sup> The initial presentation and progression of Stargardt disease is highly variable, though bilateral visual impairment with accompanying macular atrophy and lesions (flecks) at the level of the retinal pigment epithelium (RPE) are most consistently seen in affected patients. Advanced retinal imaging techniques, such as fundus autofluorescence (FAF) and spectral-domain optical coherence tomography (SD-OCT) are crucial to monitor the progression of STGD1, as more commonly used techniques such as ophthalmoscopy may be less sensitive to detect mild retinal abnormalities.<sup>3</sup> Currently, there are no approved treatments for STGD1, but investigational treatments, including gene therapy, pharmacotherapy, and stem cell therapy have been examined in preclinical studies and phase I/II clinical trials.<sup>2,4,5</sup>

The Natural History of the Progression of Atrophy Secondary to Stargardt Disease (ProgStar) studies were landmark retrospective and prospective observational studies of the natural progression of STGD1 in a large international cohort (NCT019778465). ProgStar investigators aimed to not only characterize the natural history of STGD1 but also to assess candidate outcomes for inclusion as primary or secondary endpoints in future treatment trials. In the ProgStar studies, progression of STGD1 was assessed via multimodal imaging including FAF imaging, SD-OCT, and functional testing including scotopic microperimetry (MP), mesopic MP, and changes in best-corrected visual acuity (BCVA).<sup>6,7</sup>

The design and methods of the ProgStar studies and baseline characteristics of the participants have been previously reported.<sup>7</sup> Briefly, in the retrospective study, FAF images and clinical examination findings from a minimum of two, up to four visits at least 24 months apart were obtained from the medical records of patients who met prespecified criteria including the presence of greater than or equal to two disease-causing mutations in the *ABCA4* gene or one *ABCA4* mutation with at least one eye with flecks at the level of the RPE typical for STGD1.<sup>7</sup> In the prospective study, patients who also met prespecified criteria including the presence of greater than or equal to two disease-causing mutations in the *ABCA4* gene or one

*ABCA4* mutation with one or both eyes with flecks at the level of the RPE typical for STGD1 completed clinical examinations, retinal imaging by FAF and SD-OCT, and mesopic MP every 6 months for 24 months. In a subset of patients, an ancillary study (the Scotopic Microperimetric Assessment of Rod Function in Stargardt Disease [SMART] study) was conducted to determine rod function.<sup>6</sup>

There were 259 participants (488 eyes) enrolled in the ProgStar prospective study between October 21, 2013, and January 30, 2015, and participants were followed through March 2017.

In June 2018, ProgStar investigators, retinal specialists, clinical trialists, industry representatives, and other stakeholders participated in a workshop to review the progression of STGD1 in the ProgStar prospective study. Participants reviewed SD-OCT, FAF, and MP methods and findings with commentary on the feasibility of these potential modalities for future STGD1 treatment trials. Stakeholders participated in a discussion of future directions to acquire and grade retinal images and a panel discussion of optimal endpoints for treatment trials. The objectives of the workshop are highlighted in Table 1. The scientific content of this meeting, selected by Hendrik Scholl from the University of Basel and FFBCRI, is summarized in light of the published literature on Stargardt and other retinal dystrophies.

## SD-OCT Methods and Findings in the ProgStar Prospective Study

### ProgStar OCT Acquisition and Grading Methods—Michael Ip

Michael Ip described the grading protocol for OCT images acquired during the ProgStar prospective study. SD-OCT images were graded at the Doheny Image Reading Center (DIRC) by two graders and consensus reached via adjudication or review by a DIRC investigator. Proprietary software was used to provide manual/semiautomated segmentation of the OCT scans into six boundaries: the inner limiting membrane (ILM), outer plexiform layer (OPL), the external limiting membrane (ELM), the photoreceptor inner segment (IS)—outer segment (OS) junction (ellipsoid zone [EZ]), the RPE inner, and inner choroid.

The grading variables included both qualitative and quantitative analysis of OCT imaging. Graders assessed the presence and/or foveal involvement of intraretinal and subretinal fluid, intraretinal hyper-

**Table 1.** ProgStar Workshop Objectives

1. Review the methods used to measure the progression of Stargardt disease.
2. Review ProgStar prospective study results, including longitudinal changes from OCT imaging and the replicate OCT grading project.
3. Compare Stargardt OCT findings with other inherited retinal diseases.
4. Compare OCT findings to FAF and MP results.
5. Discuss future enhancements to SD-OCT image acquisition and grading methods.
6. Discuss methods of analyzing functional deficits subsequent to changes in OCT.
7. Discuss the utility of endpoints for future Stargardt treatment trials.

reflectivity, epiretinal membrane, vitreomacular traction, and choroidal thickness under the foveal center point (qualitative). From the segmentation of the six boundaries, graders assessed mean thickness and preserved area measurements for three Early Treatment Diabetic Retinopathy Study (ETDRS) rings (foveal central subfield, inner ring, and outer ring):

- Total Retinal thickness—from the ILM to the choroid inner layer
- Inner retinal thickness—from the ILM to OPL inner layer
- Outer nuclear layer complex—from the OPL inner layer to the ELM
- Photoreceptor IS—from the ELM to the posterior side of the EZ (IS-OS junction)
- Photoreceptor OS—from the posterior EZ to the photoreceptor segment outer layer
- RPE—from the RPE inner boundary to the choroid inner boundary

There were several challenges encountered when grading images. Continuous segmentation of the photoreceptor IS and OS layer boundaries was

challenging due to EZ layer disruption, or difficulties in demarcating the EZ band (Fig. 1). The ProgStar grading protocol for demarcating boundaries in the presence of EZ band disruption was to join or “snap up” the ELM, EZ, and the photoreceptor outer layer (Fig. 1); hence, the resulting thickness and area measurements for the inner and outer photoreceptor segments at the disrupted area was zero. While some IS and OS tissue may be lost, this approach maximized grader reproducibility in determining IS and OS layer thickness and area measurements.

The presence of flecks may also impair the ability to demarcate the EZ band. In ProgStar, if the fleck was present in all layers, the “snap up” protocol was used as described above. If the EZ band was adjacent to the fleck, then the EZ line was drawn over the fleck. With the EZ drawn over the fleck, the IS was preserved, and depending on the size of the fleck, the OS layer may be preserved (smaller fleck) or absent (larger fleck). There were also areas where the RPE was preserved or absent but others where the presence or absence was not clear. DIRC investigators established criteria to assess RPE atrophy that were adapted from the Classification of Atrophy Meetings program<sup>8</sup>:

- Presence of thinning or absence of a hyper-reflective layer corresponding with RPE
- Collapse of outer retinal layers
- Hypertransmission into the choroid

Another obstacle was the need for manual correction of software algorithm failures, especially in the area of atrophy.<sup>9,10</sup> In STGD1, there is very high reflectivity, and significant work is required to manually correct the segmentation of individual retinal layers. The segmentation protocol was amended, and at least 25 B-scans were graded instead of all 49 B-scans as originally proposed, without any loss of information. Even with this modification, the ProgStar OCT grading protocol required approximately 6 to 8 hours per eye.

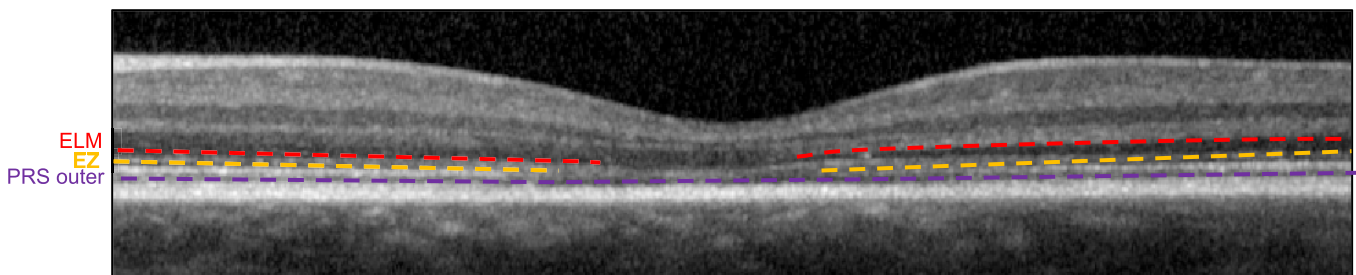

**Figure 1.** EZ layer disruption. PRS outer, photoreceptor segment layer – outer.



Michael Ip concluded with suggestions and considerations for future studies that include SD-OCT. The ProgStar prospective study results will help identify the most promising potential outcome measures. Especially the combination of several layers (e.g., IS and OS) or the outer retina may increase the reliability of grading and also facilitate the grading process. As imaging technology is further improved, better resolution may also increase the benefit of this high-resolution imaging technology. Technical improvements may also help pave the way toward fully automated segmentation algorithms and overcome the need for manual segmentation.

### Replicate OCT Grading Project—Sheila West

Sheila West discussed a ProgStar ancillary project to assess the degree of variability in the grading of SD-OCT images in the ProgStar prospective study. The objectives of the project were to:

- Determine the degree of grading variability for thickness and area of various retinal layers within discrete areas of OCT images
- Relate the grading variability to the baseline thickness and area measurements and assess the potential change over time
- Determine if the mean difference between grades was greater than 0 microns and calculate the intraclass correlation coefficient

The challenges of the OCT grading process in ProgStar and conceivably in other longitudinal studies include use of multiple graders, grader turnover, an extensive manual grading protocol for segmentation and grading, and modifications to the grading protocol over time. In ProgStar, DIRC graders conducting the initial segmentation and grading had access to previous segmentation and grades when determining the grade for an image under review. For the replicate grading project (Table 2), the initial segmentation and grading of the OCT image conducted by the DIRC was compared to an independent second grading of the image by DIRC where the second grading was masked to all grades for that eye.

Thirty images with an inner ring layer thickness  $> 0$  microns and an outer ring scan area  $\geq 20$  mm<sup>2</sup> were selected for review. Duplicate images from the same eye were excluded.

The investigators of the Replicate OCT Grading Project concluded that grading reproducibility was poor for the RPE layer for the presence or absence of layers in the central subfield, as well as the thickness

and area of the central subfield, inner and outer rings. Since ProgStar required atrophy as an inclusion criterion, most eyes could only have the total retinal thickness evaluated for the central subfield because the IS/OS were already absent; hence and not surprisingly, there were insufficient IS and OS layers to assess reproducibility in grading area or thickness of the central subfield. There was fair reproducibility for grading thickness of the OS layer and evidence of a secular trend in thickness grading for the IS layer with a higher thickness reported for the first grading than the second grading. For the outer nuclear layer (ONL), there was poor reproducibility for grading the inner ring, but fair for grading the outer ring. There was also fair reproducibility for grading the area for inner retina (IR) and total retinal thickness in the outer ring.

### Summary of ProgStar SD-OCT Findings—Hendrik Scholl

Hendrik Scholl presented a summary of the ProgStar prospective study SD-OCT findings that were previously presented (Strauss et al. *IOVS*. 2018;59:ARVO E-Abstract 1568). The ProgStar SD-OCT imaging acquisition protocol using the Heidelberg Spectralis (HS) has been previously published.<sup>7</sup>

Qualitative grading parameters with a potentially significant impact on the results of the study were excluded from the analysis; these included ungradable images, eyes with subretinal fluid, epiretinal membrane, and/or vitreo-macular traction. A challenge when analyzing the SD-OCT results was changes in the “scanned area.” The expected scan area was 22.23 mm<sup>2</sup>. However, in most of the participants, the fovea was already affected (if not a foveal-sparing phenotype), and foveal centration of the cube scan was difficult if not impossible in a few cases. The preferred retinal locus (PRL) changed during the 24-month follow-up period. As a result, the follow-up function of the HS software could not be applied, and a new “baseline” visit with different resulting “scanned area” might have been necessary. Although the grading protocol required graders to align the grid according to previous visits after grading and before extracting measurement results, this alignment could not always be achieved for the previous corresponding visit(s). Such difficulties especially affected the outer ring of the ETDRS grid. For analysis, cube scans were excluded as were images where the scanned area of the outer ring was less than 20.00 mm<sup>2</sup>.

Age at first visit, age of symptom onset, gender,

**Table 2.** Measures and Grading Outcomes in the ProgStar OCT Replicate Grading Project

Area	Measure Compared	Layers	Grading Outcome
Central Subfield	Layer thickness (microns)	IS, OS, RPE	0 microns vs. > 0 microns Kappa – Agreement of first vs. second grading
Central Subfield	Intact area of central circle (mm <sup>2</sup> )	IR, ONL, IS, OS, RPE, Retina	Mean difference Mean of absolute difference Intraclass correlation (ICC) – agreement of first vs. second grading
Inner Ring and Outer Ring	Layer thickness (microns)	IR, ONL, IS, OS, RPE, Retina	Mean difference Mean of absolute difference ICC – agreement of first vs. second grading
Outer Ring	Intact area of outer ring (mm <sup>2</sup> )	IR, ONL, IS, OS, RPE, Retina	Mean difference Mean of absolute difference ICC – agreement of first vs. second grading

and race did not significantly differ among enrolled participants versus those enrolled and included in the analyses (data not shown). Due to the inclusion criteria for ProgStar,<sup>7</sup> participants at baseline had a mean thickness of 0 for the ONL (22 eyes; 7%), for the IS and/or OS (273 eyes; 87.5%), or for the RPE (121 eyes; 38.8%).

The mean total retinal thickness was 129.7  $\mu\text{m}$  at baseline and decreased 3.1  $\mu\text{m}/\text{year}$  over 24 months. Hendrik Scholl presented thickness and intact area summary estimates for baseline, 6, 12, and 24 months. On average there was an increase in the trajectory of IR thickness change, while the ONL, IS, OS, and total retina thickness decreased over the 24 months. All of these findings were statistically significant ( $P < 0.0001$ ). There was no change in the intact area for IR ( $P = 0.73$ ), while the ONL, IS, and OS intact area trajectory showed a decrease per year over 24 months ( $P < 0.0001$ ).

Based on the analysis of the ProgStar SD-OCT images, Hendrik Scholl concluded that:

- Semiautomated segmentation is essential due to limitations in grading STGD1 atrophic lesions with current software algorithms. Additional manual segmentation is currently still necessary.
- Scanning the entire outer ETDRS ring proved to be difficult in patients with STGD1
- Focusing on a selected set of outcome variables may help offset some challenges

• OCT-derived variables were found to significantly change over 24 months

1. The total retinal thickness decreased in all fields
2. The ONL and IS/OS thickness decreased especially the loss of intact area in the inner ring
3. The inner retina increased in thickness, and this is compatible with inner retinal laminar abnormalities as in other human photoreceptor diseases. This is likely due to the retinal remodeling that accompanies photoreceptor loss as described previously.<sup>11</sup>

SD-OCT provides some of the most promising outcome measures for clinical trials that aim to slow the disease particularly in patients with early stage disease where photoreceptors may still be rescuable by gene-augmentation or pharmacotherapy.

### Lessons Learned From Grading SD-OCT Images in the ProgStar Study–Mohamed Ibrahim-Ahmed

Mohamed Ibrahim-Ahmed discussed several challenges of grading SD-OCT images in ProgStar.

#### Manual Segmentation

One of the greatest challenges was the use of manual segmentation. Fully automated segmentation was initially planned, but the protocol was modified to include manual segmentation only as the software

algorithm could not account for abnormal retinal structures especially in the areas of atrophy. Manual segmentation, however, is time consuming, costly, and not practical for a clinical trial. Limiting segmentation to one or two boundaries instead of seven boundaries selected in ProgStar may be considered to reduce segmentation time and related costs if using manual or semiautomated segmentation. An evidence-based approach is required, however, to determine which clinically meaningful boundaries should be included. The EZ line provides information on the integrity of the photoreceptors and may be very important in early disease. The outer versus inner retina (ILM) may be meaningful for moderate disease and the OPL (integrity of the outer retina) may be important for identifying geographic atrophy (GA). Another consideration was to measure total retinal thickness only; however, the US Food and Drug Administration (FDA) currently does not accept total retinal thickness as a surrogate endpoint.

### Segmentation Protocol

One grader selected the sections to be segmented according to guidelines in the protocol and completed the segmentation. There is some subjectivity in the placement of the boundary lines with manual segmentation that may limit the precision of the measurements. Abnormal retinal structures and pathologies such as scar tissue and disruptions of the boundary lines can further influence the precision of the measurements. Michael Ip discussed the protocol used to account for layer boundary disruptions, and future clinical trial investigators should address how to account for disruptions in intact boundaries due to abnormal retinal structures and other pathologies.

### Masking

Grading was not conducted independently by the two graders, as the second grader was not masked to the findings of the first grader. Neither grader was masked to images from prior ProgStar study visits. This may have biased the assessments; however, this approach has been used to reflect the clinical circumstances in which physicians are able to compare the status with previous ones and will have rather increased the reliability.

It is difficult to assess reproducibility of OCT findings for retinal pathologies due to the diversity of segmentation protocols as well as the myriad of SD-OCT devices used in clinical research though the latter was overcome by the use of a HS SD-OCT device in ProgStar. However, Mohamed Ibrahim-

Ahmed suggested that investigators incorporate reproducibility studies into grading protocols and report findings in the published literature.

## Findings From the Macular Telangiectasia Type 2 (MacTel) OCT Project—Glenn Jaffe

Glenn Jaffe discussed the findings from the MacTel OCT Project and future directions for use of SD-OCT to monitor retinal defects.<sup>12</sup> The MacTel Project is a natural history and interventional study of macular telangiectasia type 2.<sup>13</sup> The goals of the MacTel OCT project were to automate segmentation of EZ loss, register OCT defects with functional measures using MP images, overlay the EZ loss area with the MP sensitivity map, enhance the process of automated segmentation using deep learning, and assess the suitability of automated segmentation for clinical trials.<sup>12,14</sup>

Custom-designed software, the Duke OCT Retinal Analysis Program (DOCTRAP), was used to identify retinal boundaries from the OCT images. High resolution OCT images with dense B-scans were acquired with eye tracking to achieve optimal automated segmentation and to avoid registration artifact complications, problems with resolution, and inadequate scan density.

Using a structure-function correlation approach to segmentation using MacTel OCT, the investigators reconstructed an en face OCT image to reveal the EZ defect area with semiautomatic EZ loss area segmentation. EZ zone thickness was derived from B-scan cross sections. A threshold for the area of EZ zone disruption was estimated and displayed in a 2D or 3D map. This allowed the investigators to monitor EZ zone area loss over time. The OCT image was registered to the MP image using semiautomatic custom registration software.<sup>12</sup> The OCT defect area was then overlaid onto the MP sensitivity map.

Deep learning was applied to automatic segmentation of EZ defects in MacTel.<sup>14</sup> A convolutional neural network (CNN) protocol termed “Deep OCT atrophy detection (DOCTAD),” was developed to classify volume clusters centered at OCT A-scans as normal or defective (scan includes a EZ defect). The data were used to generate an en face probability map of EZ defects. The DOCTAD method was compared to manual segmentation (gold standard), DOCTRAP, and a different CNN protocol (CNN-GS) in 134 eyes of 67 participants in the phase II MacTel Project.<sup>14</sup> The DOCTAD mean EZ defect area ( $0.71 \text{ mm}^2 \pm 0.66$ ) was similar to the manual segmentation method



( $0.68 \text{ mm}^2 \pm 0.69$ ), and unlike the DOCTRAP ( $0.03 \text{ mm}^2 \pm 0.04$ ) and CNN-GS ( $0.32 \text{ mm}^2 \pm 0.40$ ) methods. The Dice similarity coefficient (DSC), a measure of reproducibility that ranges from 0 (no overlap of segmentation results) to 1 (perfect overlap), was  $0.79 \pm 0.22$  for DOCTAD when compared to manual segmentation. The DSC for DOCTRAP was  $0.06 \pm 0.15$  and  $0.50 \pm 0.23$  for CNN-GS.

Glenn Jaffe concluded that automated segmentation of the EZ is possible in MacTel2 and deep learning methods greatly improve the reliability of automated segmentation when compared to manual segmentation. Deep learning could provide new tools to facilitate to the analysis of OCT images for clinical trials, including Stargardt disease natural history and interventional trials.

### Innovations in OCT: Relevance to Stargardt Disease and Beyond—Srinivas Sadda

Srinivas Sadda reviewed innovations in OCT technology and image analysis that may be used to identify and monitor Stargardt-related atrophy.

#### Swept Source OCT

En face visualization of OCT data has emerged as a viable technique, but the resolution of en face images has been limited by the scanning speed of OCT. Swept source OCT, which is a Fourier domain OCT technology, is 10 times faster than existing SD-OCT instruments and produces very dense images that are higher resolution and resemble fundus images.<sup>15</sup>

#### Adaptive Optics (AO) OCT/Scanning Laser Ophthalmoscopy (SLO)

AO-assisted retinal imaging includes a deformable mirror and wavefront sensor to detect any aberrations in the eye and allow high resolution images down to the cellular level, that is, imaging cones, and with some devices even rods. For STGD1, AO-OCT may assist with the quantification of the photoreceptors at the atrophic margin and also assist with the ability to distinguish debris from intact photoreceptors.<sup>2,16</sup>

#### OCT Angiography

OCT angiography incorporates the use of motion contrast whereby scans are repeated in the same location, and the differences between scans are identified and plotted.<sup>17</sup> OCT angiography allows visualization of the choriocapillaris. Pellegrini et al.<sup>18</sup> assessed the loss of choriocapillaris in 10 patients with STGD1 (20 eyes) compared to 14 patients (20 eyes) with GA. All STGD1 eyes showed complete loss of

choriocapillaris in contrast to dry AMD. Srinivas Sadda noted that the choriocapillaris might be considered as an outcome for STGD1, but at present there are limited data to support this and these data are not available in ProgStar.

#### Functional OCT (Optophysiology)

The functional OCT approach utilizes dual lasers. A high speed long wavelength laser is used to acquire repeated scans in the same location but with no stimulation of the photoreceptors.<sup>19</sup> A second visible light laser stimulates the photoreceptors within a localized region and changes in reflectance in retinal layers over time within stimulated regions may provide evidence of function.

#### Automated Image Analysis/Artificial Intelligence

A deep learning approach as discussed by Glenn Jaffe may be considered where the computer is “trained” with retinal images with and without atrophy and is then able to distinguish atrophic lesions from images without atrophy based on the prior training. This can also be applied to the assessment of fast or slow disease progressors. Images are fed to the computer, and the computer distinguishes what features to use to identify eyes that rapidly progress. This method has been well established in GA due to age-related macular degeneration (AMD), and preliminary results of the use of automated segmentation using deep CNNs in FAF segmentation shows promise.<sup>20</sup> Preliminary results are positive with FAF segmentation in STGD1.<sup>21</sup> These are currently being applied to en face OCT EZ band segmentation and STGD1 atrophy progression prediction.

## Fundus Autofluorescence

### Progression of Atrophic Lesions Determined by FAF—Rupert Strauss

The primary outcome of ProgStar was to estimate the yearly progression of STGD1 via the growth of atrophic lesions via FAF imaging.<sup>7</sup> The concept of short-wavelength reduced-illumination autofluorescence imaging (SW-RAFI) method as described by Cideciyan et al.<sup>22</sup> was applied with the first image taken at 25% laser power and a total sensitivity of 87, a second image taken with 25% laser power but the total sensitivity was not fixed. If the images were not of sufficient quality, a third image was acquired with 100% laser power (sensitivity not fixed). The grading protocols applied in ProgStar have been previously

described and evaluated.<sup>7,23–25</sup> Briefly, a semiautomated software tool (Heidelberg Engineering Region-Finder) was used for grading atrophic lesions on FAF images, and two distinct types of decreased autofluorescence (DAF) were quantified: the level of darkness of an area of DAF was defined qualitatively as “definite” or “questionable” based on its appearance in comparison to blood vessels or the optic nerve head (reference point for “100% level of darkness”) and the retinal background seen in the periphery as the opposite reference point (0% blackness). The term “definitely decreased autofluorescence” (DDAF) was defined for areas in which the level of darkness was at least 90% in reference to the optic nerve head, while regions with levels between 50% and 90% darkness were defined as “questionably decreased” AF (QDAF). There were 488 gradable FAF images at baseline. Qualitative parameters were also graded including the presence/absence of a homogeneous or heterogeneous background, presence/absence of an increased hyperfluorescence at the edge of a DDAF lesion, and presence or absence of flecks beyond the arcades.

In ProgStar growth rates could be estimated both for DDAF and QDAF lesions.<sup>26,27</sup> The rate of progression of DDAF and QDAF was dependent on the size of the lesion at baseline with larger lesions progressing faster than smaller ones. After adjusting for the initial lesion size, only the comparison of multifocal lesions and unifocal lesions was significantly different with initial multifocal lesions progressing more rapidly than unifocal lesions ( $P < 0.0001$ ).

A higher rate of progression (larger average change in the area of DDAF) was seen for eyes with flecks outside the arcades versus those without flecks outside of the arcades, for lesions with a heterogeneous background compared to those with a homogeneous background and for lesions with an initial multifocal lesion compared to those with a unifocal lesion; however, after adjusting for initial lesion size, flecks and background characteristics were not significantly different, but multifocal versus unifocal lesions were significantly different with a higher rate of progression when the lesions were initially multifocal.<sup>26,27</sup>

There were no differences in the progression of lesion size for eyes with increased hyperfluorescence at the lesion edge versus those that did not have increased hyperfluorescence.

Compared with AMD, STGD1 atrophic lesions progress at a slower rate,<sup>28</sup> but higher progression

rates are seen in eyes with larger and multifocal lesions. Based on the findings from the ProgStar study, the SW-RAFI appears to be an appropriate method for monitoring DDAF lesions in STGD1, and measuring DDAF lesion size is a promising outcome measure for clinical trials that aim to slow the progression of the disease.<sup>7,23,26,27</sup>

## Microperimetry

### Measuring Progression in the ProgStar Study With MP–Etienne Schönbach

Etienne Schönbach described the methods and results for MP in the prospective ProgStar study. The Nidek MP-1 (Nidek Inc., Japan) was used to measure fixation parameters and macular sensitivity over 24 months.<sup>29</sup> Fixation location was describing using the PRL distance as a quantitative measure. The PRL distance was the distance from the barycenter of all recorded fixation events to the center of the anatomical fovea (degrees) during one test session. Fixation stability was measured via the bivariate contour ellipse area (BCEA)—the area of the ellipse containing 95% (or 2 SDs) of fixation events in square degrees.<sup>29–31</sup>

The analysis of fixation parameters demonstrated that both fixation location and stability are complex parameters that may improve or deteriorate over time; the discussion concluded that both parameters may largely depend on the baseline status of the fovea, baseline fixation, and baseline BCVA. Finally, a total of 12 months may not have been long enough to detect any changes in STGD1 participants.

To examine longitudinal changes in sensitivity, the average sensitivity of all 68 test locations in the entire cohort was measured and compared from baseline to 24 months. Among 444 eyes, there was a yearly decrease of 0.69 dB over 24 months (95% confidence interval [CI]  $-0.87$  to  $-0.66$  dB). The overall mean sensitivity decreased in the cohort over 24 months, but the data are very heterogeneous with eyes with improved sensitivity. Pattern placement and use of Nidek’s follow-up function only in part of the population were considered additional reasons for differences seen in the mean sensitivity data, but the change in mean sensitivity did not differ by use of the follow-up function at 1 year.<sup>32</sup> Similarly the change in mean sensitivity of eyes with good or fair pattern placement at baseline and 12 months did not differ from the change in mean sensitivity among eyes with



**Table 3.** Summary of Differences in Test Settings Between Scotopic and Mesopic Testing in ProgStar

	Scotopic	Mesopic
Dark adaptation	30 minutes	n/a
Test pattern used	40 test points custom pattern	Humphrey 10-2 (68 test points)
Tested field	2–10 degrees radius centered on the fovea	1β degrees radius centered on the fovea
Test background color	Red	White
Test stimulus color	White	White
Filters used	Blue filter + 1 Neutral density filter	No filters used
Fixation target color	White	Red
Fixation target size and shape	Circle	Cross

pattern placement graded as poor during at least one visit.<sup>32</sup>

ProgStar investigators also discussed the longitudinal changes in the scotoma edge as a potentially more sensitive measure than overall mean sensitivity. Due to the centrifugal expansion of STGD1, the investigators believed that the disease progression may be more measurable at the edge of the atrophic lesion. A computer program automatically identified the test locations defining the edge of the dense scotoma and calculated its average sensitivity. This analysis was limited to only eyes and visits in which follow-up mode of the Nidek MP-1 could be applied. At baseline ( $N = 368$  eyes) the scotoma edge mean sensitivity was  $9.36 \pm 4.7$  dB (SD). At 12 months ( $N = 352$  eyes) the scotoma edge mean sensitivity was  $6.52 \pm 5.0$  dB, and the mean change in sensitivity after 12 months was higher in the scotoma edge (2.84 dB) than the average of the mean sensitivity of the entire test field (0.69 dB).

Fixation parameters revealed to be complex measures as in the ProgStar studies there were eyes with deterioration as well as eyes with improvement, so some eyes were stable while others were unstable over time. Clinically, fixation may be used to explain otherwise unexplained changes to an eye's functionality. Etienne Schönbach also suggested fixation as a meaningful secondary outcome in clinical trials.

Overall, mean sensitivity and deep scotoma count appear to be important longitudinal outcome measures, and the scotoma edge may be an even more sensitive measure in detecting changes over time. Optimal pattern placement and use of the follow-up function may further improve the quality of measurements.

### Scotopic Macular Functions as Assessed With MP 1 in Patients With Stargardt Disease Type 1: The SMART Study—Mohamed Ibrahim-Ahmed

Mohamed Ibrahim-Ahmed described the SMART Study, an ancillary study conducted in the ProgStar prospective cohort. The methods and baseline characteristics have been previously reported.<sup>6</sup> The aim of the SMART Study was to characterize and assess changes in scotopic macular function and compare them to structural changes as determined by SD-OCT and FAF, as well as to mesopic macular function. The outcomes for the SMART study were mean sensitivity, fixation stability, and fixation location. The test settings and differences for mesopic and scotopic MP are described in Table 3.

Of the 488 eyes enrolled, 136 eyes received at least one set of mesopic and scotopic MP tests. Of these 136 eyes, 18 eyes were excluded from the SMART study analysis (11 due to a mislabeled filter and 7 with ungradable tests). Participants included in SMART were predominately female (52.5%), Caucasian (83.1%), with a mean age of 34.5 years. The duration of Stargardt symptoms was on average 10.2 years. The mean BCVA at baseline was approximately 20/100.

The mean sensitivity loss with scotopic MP was  $-1.42$  dB/year over 24 months ( $P < 0.001$ ) and mesopic MP mean sensitivity loss was  $-0.63$  dB/year ( $P < 0.001$ ).

The proportion of dense and relative scotomas increased over 24 months. The change in the proportion of dense scotoma points over 2 years was 4.2%/year for scotopic MP ( $P < 0.001$ ) and 1.8%/year with mesopic MP ( $P < 0.01$ ). For relative

scotomas, the change was 6.6%/year for scotopic MP ( $P < 0.001$ ) and 2.3%/year for mesopic MP ( $P = 0.063$ ). Normal sensitivity points decreased over 24 months for mesopic MP ( $-4.3\%/year$ ;  $P < 0.001$ ) and scotopic MP ( $-10.9\%/year$ ;  $P < 0.001$ ).

There were no differences in the fixation location over 24 months for mesopic MP (0.16 degrees/year;  $P = 0.308$ ) or scotopic MP ( $-0.12$  degrees/year;  $P = 0.467$ ).

Both mesopic and scotopic MP detected changes in mean sensitivity and the proportion of scotomas. The trend was toward a more progressive decline in scotopic function than with mesopic function suggesting a more severe compromise of rods compared to cones. Scotopic MP may be more sensitive to detecting early functional changes consistent with STGD1.

### The Role of Reliability and Sensitivity in an Endpoint—Maureen Maguire

Maureen Maguire discussed the challenges in identifying endpoints with the focus on the importance of reliability and sensitivity of an endpoint. Desirable properties for outcome measures:

- Are objective
- Have scores on an interval scale to allow evaluation of progression
- Have known and low test-retest and interexaminer variability, that is, high reliability
- Are sensitive to change
- Have no floor or ceiling effects

Furthermore, there are additional challenges and requirements regarding the logistics of clinical trials in inherited retinal degenerations. The protocols must be standardized and accepted across participating clinical centers. Applied tests should have a reasonable testing time, especially in respect to possible fatigue and patient burden. Equally, the task difficulty for the patient and the required examiner skills should not be high. Overall, the costs should not exceed a reasonable limit.

During 2016 National Eye Institute (NEI) and FDA symposium on inherited retinal diseases a speaker from the FDA noted a strong preference for functional over anatomic endpoints and for outcomes that are clinically significant.<sup>33</sup>

There is a need to minimize the amount of time to assess whether a treatment is efficacious in the confines of a clinical trial. The key is to maximize the amount of progression while minimizing the

sources of variability. When considering the mean change in an outcome over time, there are specific factors that increase the likelihood of detecting change in a shorter period. A larger sample size is desirable, but since STGD1 is a rare disease, the possibility of recruiting large samples of participants is low. Selecting fast progressors or patients with more homogeneous progression rates may result in a larger change in the placebo group (versus the treatment group), but these methods decrease the number of available patients who may be recruited and jeopardizes the generalizability of the trial. As well, faster progressing anatomic features may lack clinical significance. Ways to decrease measurement error include choosing measurements with less day-to-day variation (such as OCT measures versus visual acuity), with less variation and subjectivity introduced by the examiner, and decreasing image grading error. Side-by-side assessment of images that allow graders to examine images over many visits may enhance the ability to detect change more accurately when compared to grading of images from each imaging session independently. The result of side-by-side grading of images taken over time usually is increased accuracy in detecting change.

### Panel Discussion: What's the Best Endpoint for Measuring Treatment Efficacy in Stargardt Disease: OCT Versus FAF Versus MP

A panel discussion on the optimal endpoints for measuring treatment efficacy in STGD1 moderated by Neil Bressler concluded the meeting. Key points and conclusions are outlined in this section.

Retrospective data can provide some insight into the risk factors associated with fast progressors over a longer period of time, and this was the case for FAF.<sup>26,27</sup> The limitations of selection bias and missing data may not make this the most informative source when compared to additional prospectively acquired data in the ProgStar cohort. Inconsistency in acquisition protocols at the participating clinical centers, for example, for MP, made such an approach not feasible for certain outcomes in ProgStar. Also, the low resolution of OCT images (usually taken with the “high-speed mode” rather the “high resolution mode” as used in ProgStar) was another limitation in grading retrospective data.

However, the findings of the retrospective chart review regarding changes in visual acuity could be confirmed by the prospective study as follows: (1) eyes

with baseline VA better than or equal to 20/25 ( $N = 53$ ) declined at a rate of  $\sim 1.0$  line per year; (2) eyes with VA between 20/25 and 20/70 ( $N = 65$ ) declined at a rate of  $\sim 0.9$  lines per year; (3) eyes with VA between 20/70 and 20/200 ( $N = 163$ ) declined at a rate of 0.2 lines per year; and (4) eyes with VA worse than 20/200 ( $n = 49$ ), improved at a rate of 0.5 lines per year.<sup>34</sup> Similarly in the prospective study, overall the rate of BCVA loss was 0.55 (95% CI, 0.20–0.90) letters/year over the 2 years. Eyes with baseline BCVA worse than 20/200 showed an improvement of 0.65 (95% CI, 0.1–1.2) letters/year. At baseline, the mean BCVA for eyes without a foveal lesion was 20/32, and their BCVA change rate over time was 0.1 (95% CI: –1.2 to 1.35) letters/year ( $P = 0.89$ ). Eyes with a foveal lesion but having BCVA of 20/70 or better at baseline lost BCVA at a rate of 3 (95% CI, 1.5–4.4) letters/year ( $P < 0.001$ ).<sup>35,36</sup> Therefore, VA is not a suitable outcome measure except for distinct subgroups, and alternative functional testing is necessary.

David Birch discussed repeatability and variability in MP. MP requires more time and expertise from the examiner than other tests that were performed in ProgStar. The initial difficulty in centering the pattern on the anatomical fovea was solved by the application of an OCT-guided software tool.<sup>7</sup> Occasionally though, examiners faced the challenge that patients developed a new PRL during follow-up, moving some of the test loci out of the field of view. The inherent variability in MP is such that the significant change may not be achievable with 1 to 2 years of follow-up. As Etienne Schönbach described, MP may be useful for detecting sensitivity changes in transition zones (perilesional change versus overall mean sensitivity change) where patients might be expected to have the greatest rate of disease progression. Evolving technology should enhance the reliability of MP, as the next generation (MP3, Nidek) seems to be more reliable regarding frequency tracking and auto-calibrating. Scotopic MP—though with promising preliminary results in STGD1—is subject to additional confounding factors such as the degree of light shielding within the test room and length of dark adaptation, that must be carefully controlled.

SriniVas Sadda focused on the validity of FAF as a monitoring tool for disease progression. It was previously applied and validated in dry AMD<sup>37</sup> and especially DDAF lesions had excellent reproducibility.<sup>23,24</sup> In contrast, lesions of QDAF, and here especially the poorly demarcated ones, turned out to have much lower reproducibility rates.<sup>23,24</sup> However, these were intentionally graded and integrated into

the ProgStar grading scheme, as these may represent earlier disease stages in which photoreceptors and RPE might be still amenable to rescue by gene augmentation or pharmacotherapy.<sup>26,27</sup> The information gained from fundus photos are close enough to FAF to allow the acquisition of additional follow-up data at low cost and with minimal intervention (as it could be collected by smartphone) thereby lowering costs.<sup>38</sup> SriniVas Sadda noted that the complexities of interpreting FAF lesions in STGD1 participants may be even more difficult with color fundus photos; indeed, FAF turned out to be helpful in distinguishing between dead/nonfunctioning RPE, living but depigmented RPE (RPE often release melanin granules upon injury), and yellowish coloration caused by flecks.<sup>7,39</sup>

It was concluded that the best structural outcomes are those that can be correlated with function. RPE thickness turned out not to be helpful, but looking at ISs and OSs (EZ zone) may be reasonable targets, especially if the FDA accepts these as surrogate endpoints.

Hendrik Scholl discussed the need to tailor endpoints for clinical trials to the target of the intervention. If the objective of the trial is to test a compound that is hypothesized to slow neurodegeneration, then there will be a different set of endpoints than if the objective was to assess improvement in visual function.<sup>5</sup> If the treatment is hypothesized to slow progression but not necessarily improve visual function, then FAF may be suitable as a primary endpoint. If the treatment aims to improve visual function, then there is a need for functional endpoints. Structural changes as determined by OCT may result in changes in sensitivity determined by mesopic or scotopic MP. For a compound hypothesized to improve visual function and slow progression after successful phase II studies, FAF would be a suitable endpoint for phase III trials. With shorter follow-up time, OCT may be preferred, and MP would also be included. However, in a clinical trial there will be likely a single primary outcome, but when assessing the evidence for determining the efficacy of a treatment, it will be the totality of the evidence that weighs heavily on the assessment of efficacy and the decision to approve the candidate compound. With that in mind, including MP, functional outcomes and retinal imaging outcomes and their correlation would be important. There is the need to carefully look at imaging outcomes and to consider which combination of factors is important. It



seems critical to have the best information, and so limiting to one outcome may not be necessary.

At the conclusion, Frederick Ferris noted that factors associated with deleterious outcomes 3 or more years after the last follow-up in ProgStar would be helpful for selecting optimal outcomes, for instance, how EZ changes translate into functional changes over time. Hendrik Scholl also mentioned extrapolating evidence from other retinal disorders like AMD or from glaucoma as well, as slowing down neurodegeneration is important and this is not different from glaucoma.

In summary, the ProgStar workshop helped to identify key points and challenges in identifying potential endpoints for the upcoming clinical trials for treatment approaches in STGD1, but also potentially other macular and retinal dystrophies.

## Acknowledgments

Workshop organized and sponsored by the Foundation Fighting Blindness Clinical Research Institute (FFBCRI).

The authors thank Neil Bressler, MD, for his contributions as the moderator of the ProgStar workshop panel discussion.

The ProgStar Study Group consists of the Chair's Office, nine clinics, two resource centers, and two affiliated centers with the following members:

### Chair's Office

Hendrik P.N. Scholl, MD  
Rupert W. Strauss, MD  
Yulia Wolfson, MD  
Millena Bittencourt, MD  
Syed Mahmood Shah, MD  
Mohamed Ahmed, MD  
Etienne Schönbach, MD  
Kaoru Fujinami, MD, PhD

### Cole Eye Institute, Cleveland, Ohio

Elias Traboulsi, MD  
Justis Ehlers, MD  
Meghan Marino, MS  
Susan Crowe, BS  
Rachael Briggs, COA  
Angela Borer, BS  
Anne Pinter, CRA  
Tami Fecko  
Nikki Burgnoni, MS

### Greater Baltimore Medical Center, Towson, Maryland

Janet S. Sunness, MD  
Carol Applegate, MLA, COT  
Leslie Russell, MAC

### Moorfields Eye Hospital, London, England

Michel Michaelides, MD  
Simona Degli Esposti, MD  
Anthony Moore  
Andrew Webster, MD  
Sophie Connor, BSc  
Jade Barnfield, BA  
Zaid Salchi, MD  
Clara Alfigeme, MD  
Victoria McCudden  
Maria Pefkianaki, MD  
Jonathan Aboshiha, MA, MB  
Gerald Liew  
Graham Holder, PhD  
Anthony Robson, PhD  
Alexa King, BA  
Daniela Ivanova Cajas Narvaez, MSc  
Katy Barnard, BS  
Catherine Grigg, BSc  
Hannah Dunbar, PhD  
Yetunde Obadeyi  
Karine Girard-Claudon, MST  
Hilary Swann, BSc  
Avani Rughani, BSc  
Charles Amoah, NVQ  
Dominic Carrington  
Kanom Bibi, BSc  
Emerson Ting Co, DMD  
Mohamed Nafaz Illiyas  
Hamida Begum, BSc  
Andrew Carter, BSc  
Anne Georgiou, PhD  
Selma Lewism BSc  
Saddaf Shaheen, PGDip, BSc  
Harpreet Shinmar, MSc  
Linda Burton, BSc

### Moran Eye Center, Salt Lake City, Utah

Paul Bernstein, MD, PhD  
Kimberley Wegner, BS  
Briana Lauren Sawyer, MS  
Bonnie Carlstrom, COA  
Kellian Farnsworth, COA  
Cyrie Fry, AS, CRA, OCT-C  
Melissa Chandler, BS, CRC, OCT-a  
Glen Jenkins, BS, COA, CRC, OCT-a  
Donnel Creel, PhD

**Retina Foundation of the Southwest, Dallas, Texas**

David Birch, PhD  
 Yi-Zhong Wang, PhD  
 Luis Rodriguez, BS  
 Kirsten Locke, BS  
 Martin Klein, MS  
 Paulina Mejia, BS

**Scheie Eye Institute, Philadelphia, Pennsylvania**

Artur V. Cideciyan, PhD  
 Samuel G. Jacobson, MD, PhD  
 Sharon B. Schwartz, MS, CGC  
 Rodrigo Matsui, MD  
 Michaela Gruzensky, MD  
 Jason Charng, OD, PhD  
 Alejandro J. Roman, MS

**University of Tübingen, Tübingen, Germany**

Eberhart Zrenner, PhD  
 Fadi Nasser, MD  
 Gesa Astrid Hahn, MD  
 Barbara Wilhelm, MD  
 Tobias Peters, MD  
 Benjamin Beier, BSc  
 Tilman Koenig  
 Susanne Kramer, Dipl. Biol.

**The Vision Institute, Paris, France**

José-Alain Sahel, MD  
 Saddek Mohand-Said, MD, PhD  
 Isabelle Audo, MD, PhD  
 Caroline Laurent-Coriat, MD  
 Ieva Sliesoraityte, MD, PhD  
 Christina Zeitz, PhD  
 Fiona Boyard, BS  
 Minh Ha Tran, BS  
 Mathias Chapon, COT  
 Céline Chaumette, COT  
 Juliette Amaudruz, COT  
 Victoria Ganem, COT  
 Serge Sancho, COT  
 Aurore Girmens, COT

**The Wilmer Eye Institute, Baltimore, Maryland**

Hendrik P.N. Scholl, MD  
 Rupert W. Strauss, MD  
 Yulia Wolfson, MD  
 Syed Mahmood Shah, MD  
 Mohamed Ahmed, MD  
 Etienne Schönbach, MD  
 Robert Wojciechowski, PhD  
 Shazia Khan, MD  
 David G. Emmert, BA  
 Dennis Cain, CRA

Mark Herring, CRA  
 Jennifer Bassinger, COA  
 Lisa Liberto, COA

**Dana Center Data Coordinating Center**

Sheila West, PhD  
 Ann-Margret Ervin, PhD  
 Beatriz Munoz, MS  
 Xiangrong Kong, PhD  
 Kurt Dreger, BS  
 Jennifer Jones, BA

**Doheny Image Reading Center**

Srinivas Satta, MD  
 Michael S. Ip, MD  
 Anamika Jha, MBS  
 Alex Ho, BS  
 Brendan Kramer, BA  
 Ngoc Lam, BA  
 Rita Tawdros, BS  
 Yong Dong Zhou, MD, PhD  
 Johana Carmona, HS  
 Akihito Uji, MD, PhD  
 Amirhossein Hariri, MD  
 Amy Lock, BS  
 Anthony Elshafei, BS  
 Anushika Ganegoda, BS  
 Christine Petrossian, BS  
 Dennis Jenkins, MPH  
 Edward Strnad, BS  
 Elmira Baghdasaryan, MD  
 Eric Ito, OD  
 Feliz Samson, BS  
 Gloria Blanquel, BS  
 Handan Akil, MD, FEBOpt  
 Jhanisus Melendez, MS  
 Jianqin Lei, MD  
 Jianyan Huang, MD, PhD  
 Jonathan Chau, BS  
 Khalil G. Falavarjani, MD  
 Kristina Espino, BS  
 Manfred Li, BS  
 Maria Mendoza, BS  
 Muneeswar Gupta Nittala, MPhil Opt  
 Netali Roded, BS  
 Nizar Saleh, MD  
 Ping Huang, MD, PhD  
 Sean Pitetta, BS  
 Siva Balasubramanian, MD, PhD  
 Sophie Leahy, BA  
 Sowmya J. Srinivas, MBBS  
 Swetha B. Velaga, B Opt  
 Teresa Margaryan, BA

Tudor Tepelus, PhD  
 Tyler Brown, BS  
 Wenying Fan, MD  
 Yamileth Murillo, BA  
 Yue Shi, MD, PhD  
 Katherine Aguilar, BS  
 Cynthia Chan, BS  
 Lisa Santos, HS  
 Brian Seo, BA  
 Christopher Sison, BS  
 Silvia Perez, BS  
 Stephanie Chao, HS  
 Kelly Miyasato, MPH  
 Julia Higgins, MS  
 Zoila Luna, MHA  
 Anita Menchaca, BS  
 Norma Gonzalez, MA  
 Vicky Robledo, BS  
 Karen Carig, BS  
 Kirstie Baker, HS  
 David Ellenbogen, BS  
 Daniel Bluemel, AA  
 Theo Sanford, BS  
 Daisy Linares, HS  
 Mei Tran, BA  
 Lorane Nava, HS  
 Michelle Oberoi, BS  
 Mark Romero, HS  
 Vivian Chiguil, HS  
 Grantley Bynum-Bain, BA  
 Monica Kim, BS  
 Carolina Mendiguren, MEM  
 Xiwen Huang, MPH  
 Monika Smith, HS

Disclosure: **A.-M. Ervin, R.W. Strauss, M.I. Ahmed, D. Birch**, Nightstar, Allergan, Applied Genetic Technologies Corporation, 4D Molecular Therapeutics, Inc., ProQR Therapeutics (F), Nightstar, Inc., Applied Genetic Technologies Corporation, Nacuity Pharmaceuticals, Editas Medicine, Inc., Acucela (C); **J. Cheetham, F.L. Ferris, M.S. Ip, G.J. Jaffe, M.G. Maguire, E.M. Schönbach**, Leopoldina Fellowship Program Grant (F); **S.R. Sadda, S.K. West, H.P.N. Scholl**, Pharma Research & Early Development of F. Hoffmann-La Roche Ltd, Vision Medicines, Inc., Acucela Inc.; Aegerion Pharmaceuticals (Novelion Therapeutics), Kinarus AG, NightstarRx Ltd., Ophthotech Corporation, Spark Therapeutics England, Ltd. (F). H.P.N. Scholl is co-director of the Institute of Molecular and Clinical Ophthalmology Basel (IOB), which is constituted as a

nonprofit foundation and receives funding from the University of Basel, the University Hospital Basel, Novartis, and the government of Basel-Stadt (F), Shulsky Foundation, National Centre of Competence in Research Molecular Systems Engineering (University of Basel and ETH Zürich), Swiss National Science Foundation, Wellcome Trust, Boehringer Ingelheim Pharma GmbH & Co. KG; Gerson Lehrman Group, Guidepoint, Astellas Institute for Regenerative Medicine, Gensight Biologics, Intellia Therapeutics, Inc., Ionis Pharmaceuticals, Inc., ReNeuron Group Plc/Ora Inc; Genentech Inc./F. Hoffmann-La Roche Ltd, ReNeuron Group Plc/Ora Inc., Novo Nordisk (C)

## References

1. Allikmets R, Singh N, Sun H, et al. A photoreceptor cell-specific ATP-binding transporter gene (ABCR) is mutated in recessive Stargardt macular dystrophy. *Nat Genet.* 1997;15:236–246.
2. Tanna P, Strauss RW, Fujinami K, Michaelides M. Stargardt disease: clinical features, molecular genetics, animal models and therapeutic options. *Br J Ophthalmol.* 2017;101:25–30.
3. Khan KN, Kasilian M, Mahroo OAR, et al. Early patterns of macular degeneration in ABCA4-associated retinopathy. *Ophthalmology.* 2018;125:735–746.
4. Hussain RM, Ciulla TA, Berrocal AM, Gregori NZ, Flynn HW Jr, Lam BL. Stargardt macular dystrophy and evolving therapies. *Expert Opin Biol Ther.* 2018;18:1049–1059.
5. Scholl HP, Strauss RW, Singh MS, et al. Emerging therapies for inherited retinal degeneration. *Sci Transl Med.* 2016;8:368rv366.
6. Strauss RW, Kong X, Bittencourt MG, et al. Scotopic Microperimetric Assessment of Rod Function in Stargardt Disease (SMART) Study: design and baseline characteristics (report no. 1). *Ophthalmic Res.* 2018;1–8.
7. Strauss RW, Ho A, Munoz B, et al. The Natural History of the Progression of Atrophy Secondary to Stargardt Disease (ProgStar) Studies: design and baseline characteristics: ProgStar report no. 1. *Ophthalmology.* 2016;123:817–828.
8. Sadda SR, Guymer R, Holz FG, et al. Consensus definition for atrophy associated with age-related macular degeneration on OCT: classification of atrophy report 3. *Ophthalmology.* 2018;125:537–548.
9. Strauss RW, Munoz B, Wolfson Y, et al. Assessment of estimated retinal atrophy progres-



- sion in Stargardt macular dystrophy using spectral-domain optical coherence tomography. *Br J Ophthalmol*. 2016;100:956–962.
10. Han IC, Jaffe GJ. Evaluation of artifacts associated with macular spectral-domain optical coherence tomography. *Ophthalmology*. 2010; 117:1177–1189.
  11. Huang WC, Cideciyan AV, Roman AJ, et al. Inner and outer retinal changes in retinal degenerations associated with ABCA4 mutations. *Invest Ophthalmol Vis Sci*. 2014;55:1810–1822.
  12. Mukherjee D, Lad EM, Vann RR, et al. Correlation between macular integrity assessment and optical coherence tomography imaging of ellipsoid zone in macular telangiectasia type 2. *Invest Ophthalmol Vis Sci*. 2017;58:BIO291–BIO299.
  13. Chew EY, Clemons TE, Jaffe GJ; Macular Telangiectasia Type 2-Phase 2 CNTF Research Group, et al. Effect of ciliary neurotrophic factor on retinal neurodegeneration in patients with macular telangiectasia type 2: a randomized clinical trial. *Ophthalmology*. 2019;126:540–549.
  14. Loo J, Fang L, Cunefare D, Jaffe GJ, Farsiu S. Deep longitudinal transfer learning-based automatic segmentation of photoreceptor ellipsoid zone defects on optical coherence tomography images of macular telangiectasia type 2. *Biomed Opt Express*. 2018;9:2681–2698.
  15. Murthy RK, Haji S, Sambhav K, Grover S, Chalam KV. Clinical applications of spectral domain optical coherence tomography in retinal diseases. *Biomed J*. 2016;39:107–120.
  16. Georgiou M, Kalitzeos A, Patterson EJ, Dubra A, Carroll J, Michaelides M. Adaptive optics imaging of inherited retinal diseases. *Br J Ophthalmol*. 2018;102:1028–1035.
  17. Spaide RF, Fujimoto JG, Waheed NK, Sadda SR, Staurengi G. Optical coherence tomography angiography. *Prog Retin Eye Res*. 2018;64:1–55.
  18. Pellegrini M, Acquistapace A, Oldani M, et al. Dark atrophy: an optical coherence tomography angiography study. *Ophthalmology*. 2016;123: 1879–1886.
  19. Cense B, Chen TC, Nassif N, et al. Ultra-high speed and ultra-high resolution spectral-domain optical coherence tomography and optical Doppler tomography in ophthalmology. *Bull Soc Belge Ophthalmol*. 2006;123–132.
  20. Ji Z, Chen Q, Niu S, Leng T, Rubin DL. Beyond retinal layers: a deep voting model for automated geographic atrophy segmentation in SD-OCT images. *Transl Vis Sci Technol*. 2018;7:1.
  21. Treder M, Lauermann JL, Eter N. Deep learning-based detection and classification of geographic atrophy using a deep convolutional neural network classifier. *Graefes Arch Clin Exp Ophthalmol*. 2018;256:2053–2060.
  22. Cideciyan AV, Swider M, Aleman TS, et al. Reduced-illuminance autofluorescence imaging in ABCA4-associated retinal degenerations. *J Opt Soc Am A Opt Image Sci Vis*. 2007;24:1457–1467.
  23. Strauss RW, Munoz B, Jha A, et al. Comparison of short-wavelength reduced-illuminance and conventional autofluorescence imaging in Stargardt macular dystrophy. *Am J Ophthalmol*. 2016;168:269–278.
  24. Kuehlewein L, Hariri AH, Ho A, et al. Comparison of manual and semiautomated fundus autofluorescence analysis of macular atrophy in Stargardt disease phenotype. *Retina*. 2016;36: 1216–1221.
  25. Strauss RW, Munoz B, Ahmed MI, et al. The Progression of the Stargardt Disease Type 4 (ProgStar-4) Study: design and baseline characteristics (ProgStar-4 report no. 1). *Ophthalmic Res*. 2018;1–10.
  26. Strauss RW, Munoz B, Ho A, et al. Progression of Stargardt disease as determined by fundus autofluorescence in the retrospective progression of Stargardt Disease Study (ProgStar report no. 9). *JAMA Ophthalmol*. 2017;135:1232–1241.
  27. Strauss RW, Munoz B, Ho A, et al. Incidence of atrophic lesions in Stargardt Disease in the Progression of Atrophy Secondary to Stargardt Disease (ProgStar) Study: report no. 5. *JAMA Ophthalmol*. 2017;135:687–695.
  28. Lindner M, Lambertus S, Mauschwitz MM, et al. Differential disease progression in atrophic age-related macular degeneration and late-onset Stargardt disease. *Invest Ophthalmol Vis Sci*. 2017;58:1001–1007.
  29. Schönbach EM, Ibrahim MA, Strauss RW, et al. Fixation location and stability using the MP-1 microperimeter in Stargardt disease. ProgStar report no. 3. *Ophthalmol Retina*. 2016;1:68–76.
  30. Schönbach EM, Ibrahim MA, Kong X, et al. Metrics and acquisition modes for fixation stability as a visual function biomarker. *Invest Ophthalmol Vis Sci*. 2017;58:BIO268–BIO276.
  31. Schönbach EM, Wolfson Y, Strauss RW, et al. Macular sensitivity measured with microperimetry in Stargardt disease in the Progression of Atrophy Secondary to Stargardt Disease (ProgStar) Study: report no. 7. *JAMA Ophthalmol*. 2017;135:696–703.

32. Schonbach EM, Strauss RW, Kong X, et al. Longitudinal changes of fixation location and stability within 12 months in Stargardt disease: ProgStar report no. 12. *Am J Ophthalmol.* 2018; 193:54–61.
33. Csaky K, Ferris F III, Chew EY, Nair P, Cheetham JK, Duncan JL. Report from the NEI/FDA endpoints workshop on age-related macular degeneration and inherited retinal diseases. *Invest Ophthalmol Vis Sci.* 2017;58:3456–3463.
34. Kong X, Strauss RW, Michaelides M, et al. Visual acuity loss and associated risk factors in the retrospective Progression of Stargardt Disease Study (ProgStar report no. 2). *Ophthalmology.* 2016;123:1887–1897.
35. Kong X, Fujinami K, Strauss RW, et al. Visual acuity change over 24 months and its association with foveal phenotype and genotype in individuals with Stargardt disease: ProgStar study report no. 10. *JAMA Ophthalmol.* 2018;136:920–928.
36. Kong X, Strauss RW, Cideciyan AV, et al. Visual acuity change over 12 months in the prospective Progression of Atrophy Secondary to Stargardt Disease (ProgStar) Study: ProgStar report number 6. *Ophthalmology.* 2017;124:1640–1651.
37. Schmitz-Valckenberg S, Sahel JA, Danis R, et al. Natural history of geographic atrophy progression secondary to age-related macular degeneration (Geographic Atrophy Progression Study). *Ophthalmology.* 2016;123:361–368.
38. Kim TN, Myers F, Reber C, et al. A smartphone-based tool for rapid, portable, and automated wide-field retinal imaging. *Transl Vis Sci Technol.* 2018;7:21.
39. Bearely S, Cousins SW. Fundus autofluorescence imaging in age-related macular degeneration and geographic atrophy. *Adv Exp Med Biol.* 2010;664: 395–402.