

## Zurich Open Repository and Archive

University of Zurich Main Library Strickhofstrasse 39 CH-8057 Zurich www.zora.uzh.ch

Year: 2020

## Coronavirus disease 2019 (COVID-19) in children: a systematic review of imaging findings

Shelmerdine, Susan C; Lovrenski, Jovan; Caro-Domínguez, Pablo; Toso, Seema; et al; Kellenberger, Christian J

Abstract: BACKGROUND COVID-19 is a novel coronavirus infection that can cause a severe respiratory illness and has been declared a pandemic by the World Health Organization (WHO). Because children appear to be less severely affected than adults, their imaging appearances have not been extensively reported. OBJECTIVE To systematically review available literature regarding imaging findings in paediatric cases of COVID-19. MATERIALS AND METHODS We searched four databases (Medline, Embase, Cochrane, Google Scholar) for articles describing imaging findings in children with COVID-19. We included all modalities, age <18 years, and foreign language articles, using descriptive statistics to identify patterns and locations of imaging findings, and their association with outcomes. RESULTS Twenty-two articles were included, reporting chest imaging findings in 431 children, of whom 421 (97.7%) underwent CT. Criteria for imaging were lacking. At diagnosis, 143/421 (34.0%) had a normal CT. Abnormalities were more common in the lower lobes and were predominantly unilateral. The most common imaging pattern was ground-glass opacification (159/255, 62.4%). None of the studies described lymphadenopathy, while pleural effusions were rare (three cases). Improvement at follow-up CT imaging (3-15 days later) was seen in 29/100 (29%), remained normal in 25/100 (25%) and progressed in 9/100 (9%). CON-CLUSION CT chest findings in children with COVID-19 are frequently normal or mild. Lower lobes are predominantly affected by patchy ground-glass opacification. Appearances at follow-up remain normal or improve in the majority of children. Chest CT imaging adds little to the further management of the patient and should be reserved for severe cases or for identifying alternative diagnoses.

DOI: https://doi.org/10.1007/s00247-020-04726-w

Posted at the Zurich Open Repository and Archive, University of Zurich ZORA URL: https://doi.org/10.5167/uzh-188622 Journal Article

Published Version



The following work is licensed under a Creative Commons: Attribution 4.0 International (CC BY 4.0) License.

## Originally published at:

Shelmerdine, Susan C; Lovrenski, Jovan; Caro-Domínguez, Pablo; Toso, Seema; et al; Kellenberger, Christian J (2020). Coronavirus disease 2019 (COVID-19) in children: a systematic review of imaging findings. Pediatric Radiology, 50(9):1217-1230.

 $DOI: \ https://doi.org/10.1007/s00247-020-04726-w$ 

#### **ORIGINAL ARTICLE**



# Coronavirus disease 2019 (COVID-19) in children: a systematic review of imaging findings

Susan C. Shelmerdine <sup>1,2,3</sup> • Jovan Lovrenski <sup>4,5</sup> • Pablo Caro-Domínguez <sup>6</sup> • Seema Toso <sup>7</sup> • Collaborators of the European Society of Paediatric Radiology Cardiothoracic Imaging Taskforce

Received: 30 March 2020 / Revised: 4 May 2020 / Accepted: 18 May 2020 © The Author(s) 2020

#### **Abstract**

**Background** COVID-19 is a novel coronavirus infection that can cause a severe respiratory illness and has been declared a pandemic by the World Health Organization (WHO). Because children appear to be less severely affected than adults, their imaging appearances have not been extensively reported.

Objective To systematically review available literature regarding imaging findings in paediatric cases of COVID-19.

**Materials and methods** We searched four databases (Medline, Embase, Cochrane, Google Scholar) for articles describing imaging findings in children with COVID-19. We included all modalities, age <18 years, and foreign language articles, using descriptive statistics to identify patterns and locations of imaging findings, and their association with outcomes.

Results Twenty-two articles were included, reporting chest imaging findings in 431 children, of whom 421 (97.7%) underwent CT. Criteria for imaging were lacking. At diagnosis, 143/421 (34.0%) had a normal CT. Abnormalities were more common in the lower lobes and were predominantly unilateral. The most common imaging pattern was ground-glass opacification (159/255, 62.4%). None of the studies described lymphadenopathy, while pleural effusions were rare (three cases). Improvement at follow-up CT imaging (3–15 days later) was seen in 29/100 (29%), remained normal in 25/100 (25%) and progressed in 9/100 (9%). Conclusion CT chest findings in children with COVID-19 are frequently normal or mild. Lower lobes are predominantly affected by patchy ground-glass opacification. Appearances at follow-up remain normal or improve in the majority of children. Chest CT imaging adds little to the further management of the patient and should be reserved for severe cases or for identifying alternative diagnoses.

Keywords Adolescents · Children · Computed tomography · Coronavirus · COVID-19 · Imaging · Radiology · Systematic review

## Introduction

A novel strain of coronavirus (referred to as 2019-nCoV or SARS-CoV-2), which causes the sometimes severe

respiratory infection COVID-19, was first identified in Wuhan city, China, toward the end of 2019 [1]. By 12 March 2020, COVID-19 was declared a global pandemic by the World Health Organization (WHO), and at the time of

**Electronic supplementary material** The online version of this article (https://doi.org/10.1007/s00247-020-04726-w) contains supplementary material, which is available to authorized users.

Susan C. Shelmerdine susan.shelmerdine@gosh.nhs.uk

Published online: 18 June 2020

- Department of Radiology, Great Ormond Street Hospital for Children, Great Ormond Street, London WC1N 3JH, UK
- UCL Great Ormond Street Institute of Child Health, Great Ormond Street Hospital for Children, London, UK
- <sup>3</sup> Great Ormond Street Hospital NIHR Biomedical Research Centre, London, UK

- Faculty of Medicine, University of Novi Sad, Novi Sad, Serbia
- Institute for Children and Adolescents Health Care of Vojvodina, Novi Sad, Serbia
- <sup>6</sup> Unidad de Radiología Pediátrica, Servicio de Radiodiagnóstico, Hospital Universitario Virgen del Rocío, Sevilla, Spain
- Department of Diagnostics, Pediatric Radiology, Geneva Children's Hospitals, Geneva, Switzerland



writing it had spread to 187 countries, with almost 3.5 million confirmed cases, and had claimed more than 244,000 lives [2].

Epidemiological studies originating from China have shown that children are less likely to be clinically affected than older adults, with one study finding only 0.9% of those affected being younger than 15 years old [3]. A different Chinese study, which included 731 confirmed paediatric cases, found that the majority (84.1%) sustained either mild or moderate symptoms, with <3% described as being severely or critically affected [4]. Only one study reported a death in a child, a 10-month-old with multiorgan failure and intussusception [5]. In the United States, data published on 2 April 2020 [6] showed that only 1.7% (n=2,572) of people affected by COVID-19 were younger than 18 years, with 0.58–2% of children requiring intensive care admission. Given the low number of paediatric cases, keeping abreast of the latest information and assimilating the combined knowledge of radiographic findings in infected children is challenging. Whilst several systematic reviews of imaging findings in COVID-19 cases have been performed for adults [7, 8], none has specifically focused on children.

The overall objective of this study was therefore to assimilate the available information on imaging features of COVID-19 disease in children. Particular points of interest include identifying typical imaging findings during diagnosis and follow-up stages of the infection, and whether any features might be used as prognostic markers to determine patient outcome. Where knowledge gaps exist, we intend to highlight these and suggest potential future avenues for research.

### Materials and methods

Ethics approval was not required for this retrospective review of published data. We followed Preferred Reporting Items for Systematic reviews and Meta-Analyses (PRISMA) guidelines for transparent reporting of systematic reviews. This study was registered in PROSPERO, an international prospective register of systematic reviews (Registration ID: CRD42020175945 [9]).

## Literature review

A systematic literature search was performed of Medline (Ovid), Embase and the Cochrane Library databases for the latest articles published between 1 January 2015 and 17 March 2020 (5-year range), using database-specific Boolean search strategies with key terms and word variations relating to all three categories:

(1) "coronavirus", "COVID-19", "SARS-CoV-2" or "2019-nCoV";

Springer

- (2) "paediatrics", "children", "neonate", "infant" or "adolescent";
- (3) "radiology", "imaging", "ultrasound", "CT", "MRI" or "radiography."

Full search terms are shown in the supplementary material (Tables S1, S2 and S3). To include as many recent articles as possible, we also performed a grey literature search (i.e. literature not formally published in sources such as books or journal articles [10], such as government white paper articles and guidelines) using the same keywords on Google Scholar and for any WHO Global Library publications. Additional articles were retrieved by manual screening of the reference lists of included studies and relevant review articles/editorial pieces. The initial search was conducted on 17 March 2020. A repeat search was conducted on 23 March 2020, and again on 30 April 2020 for any further eligible manuscripts.

## **Eligibility criteria**

Inclusion criteria encompassed all studies investigating and describing imaging findings of confirmed COVID-19 infection in children, using reverse transcriptase polymerase chain reaction (RT-PCR) testing. Studies were limited to human subjects, including foetuses (any gestation) and children (ages 0–18 years). No restrictions were placed on type of imaging modality, number of cases described or type of clinical setting. To widen our search and include as many cases as possible, we included case reports. No language restrictions were used given that many early articles on imaging findings have been published in Chinese. Where this was the case, we sought online translation services and advice from native-speaking colleagues to interpret reported findings.

Exclusion criteria included studies reported as editorials, opinion articles or multimedia files (online videos, podcasts). Suspected but unconfirmed cases of COVID-19 were not included. Studies relating to other coronavirus-related illnesses, such as Middle East respiratory syndrome (MERS) or severe acute respiratory syndrome (SARS) were excluded. We also excluded any articles reporting on a mixed adult and paediatric cohort where imaging results for the paediatric cohort could not be extracted.

## Data extraction and quantitative data synthesis

All articles were independently searched by two reviewers (S.C.S. and S.T. with 7 years and 10 years of paediatric radiology experience, respectively). They examined abstracts of suitable studies and obtained full papers according to the eligibility criteria. Disagreements were resolved by consensus.

The same two reviewers (S.C.S., S.T.) independently extracted data from the full articles into a database (Excel; Microsoft, Redmond, WA), which included the following

factors: study design, study setting/country, population demographics (e.g., gender, age, underlying comorbidities), sample size, patient outcomes (number of mortalities), imaging modality and imaging findings (pattern and location of involvement of disease) and results of any follow-up imaging.

Missing data were recorded as "not recorded" or "not stated". Authors of published studies were not contacted because of the tight time constraints involved in the completion of the systematic review during the unprecedented time of need for this information.

## Methodological quality

The quality for each included study was assessed using the National Institutes of Health Quality Assessment Tool for Case Series Studies [11] by two reviewers (S.T. and J.L, with 17 years of paediatric radiology experience). Disagreements were resolved by consensus review. Any that could not be resolved by consensus was arbitrated by a third reviewer (S.C.S.).

## Statistical analysis

We planned a meta-analysis to assess association of imaging findings with patient outcomes and demographic data; however, we omitted this because of a lack of sufficient data, with many cases being incompletely reported. Therefore, we used descriptive statistics to determine frequency and percentages of imaging appearances across different articles.

#### Results

#### **Included studies**

During the initial literature search, after removing duplicates, we identified 146 unique records. After screening titles and abstracts, we excluded 100 studies and checked 46 full-text articles. Reasons for exclusions included insufficient description regarding imaging results (n=8), opinion pieces (n=7), adult population only (n=5), no confirmed (only suspected) COVID-19 cases (n=3), retracted article (n=2) and no full text available (n=1). After the second and third searches of the databases, we found eight more records that met our inclusion criteria and reviewed them.

Although it was not explicitly stated in the articles, we found that a small case series of 8 children [12] and a larger one of 115 children [13] appeared to describe a subset of a larger case series already published of 171 children with COVID-19 [5] (included in our review). All three articles originated from Wuhan city, China. We therefore excluded the two smaller studies from further qualitative or quantitative analysis. We have provided

the reference and summary results from the smaller articles in our supplementary appendix (Tables S4 and S5; [5, 12–34]) to alert readers to this overlap and show why we reached this conclusion.

## Methodological quality

Most articles were given an overall scoring of "fair" (17/26, 65.4%), with 5/26 (19.2%) described as "good". Four of 26 (15.4%) articles were scored as "poor"; these were excluded from further analysis, mainly for poor descriptions of radiographic findings in non-representative cohorts [35–38]. Methodological quality assessment of the studies is presented in Table 1 [5, 13–22, 24–34, 36–38].

We therefore analysed 22 studies overall in this systematic review (19 case series, 3 case reports), including 431 children with imaging (241 male, or 55.9%) [5, 12, 14, 15, 17–34, 39]. Two (2/22, 9.1%) articles were in Chinese [18, 34], the remainder in English. All articles were published in 2020, over a 4-month period from January to April.

## **Patient demographics**

The demographics of the children and their presenting complaints are summarised in Table 2 [5, 14–34] and expanded upon in the supplementary material (Table S4). All children were confirmed COVID-19 cases on RT-PCR testing. The studies mainly originated from China (20/22, 91.0%), with 1/22 (4.5%) from South Korea [25] and 1/22 (4.5%) from Iran [29]. Of the Chinese studies, 4/22 (18.2%) described cases from Wuhan city [5, 23, 27, 28]. The youngest child in our cohort was 36 h old; the oldest was 17 years old.

Ninety-eight (98/431, 22.7%) children were asymptomatic upon admission to hospital, being assessed for having recent travel to a COVID-19 endemic area or close contact with an infected individual. Of those with symptoms, fever (120/333, 36.0%) and coughing (139/333, 41.7%) were the more common presenting complaints.

## **Imaging modality and parameters**

The majority of the imaging modalities described in the studies were chest CT (21/22, 95.5%), of which only 1/21 (4.8%) utilised intravenous contrast agent for imaging [25]. In one study (1/22, 4.5%) only chest radiography findings were described [14]. In 5/22 (22.7%) studies, a combination of both chest radiography and CT imaging findings were described [25–27, 29, 32]. None of the studies described MRI, nuclear medicine or chest ultrasound findings (see supplementary material for full details, Table S5 [5, 12–34]).

In only 5/22 (22.7%) studies were the CT vendor and scanner model described [18, 22, 23, 28, 34]. Of these, four articles provided detailed imaging acquisition parameters [18, 22, 28,



 Table 1
 Quality ratings of included studies according to the National Institutes of Health (NIH) Quality Assessment Tool for Case Series Studies [11]

Author [reference]	Question <sup>a</sup>	Final consensu										
	Reviewer	1	2	3	4	5	6	7	8	9	Overall rating	
Cai J et al. [14]	1 2	N Y	Y Y	N Y	CD NA	NA N	Y Y	CD CD	NA Y	Y Y	Fair Fair	Fair
Chan JF et al. [15]	1 2	Y Y	Y Y	NR Y	CD Y	NA N	Y Y	CD CD	NA Y	Y Y	Fair Fair	Fair
Chen C et al. [16]	1 2	Y Y	Y Y	NR Y	NA CD	N N	Y Y	N CD	Y Y	Y Y	Fair Fair	Fair
Chen F et al. [35]	1 2	N N	NA Y	NA NA	NA NA	N N	Y NA	CD CD	NA NA	N Y	Fair Poor	Poor
Cui Y et al. [17]	1 2	Y Y	NA Y	NA NA	CD CD	Y Y	Y NA	Y Y	NA NA	Y Y	Good Good	Good
Feng K et al. [18]	1 2	Y Y	Y Y	NR CD	CD CD	Y Y	Y Y	Y CD	N N	Y Y	Fair Fair	Fair
Hu Z et al. [19]	1 2	Y Y	Y Y	NR CD	CD Y	N N	Y Y	Y Y	Y Y	Y Y	Fair Good	Fair
Ji LN et al. [20]	1 2	Y Y	Y Y	NR NA	CD CD	N N	Y Y	CD CD	NA NA	Y Y	Fair Good	Fair
Li W et al. [21]	1 2	Y Y	Y Y	NR CD	CD CD	N N	Y Y	Y Y	NA NA	Y Y	Fair Good	Fair
Liu H et al. [22]	1 2	Y Y	Y Y	NR CD	Y CD	Y Y	Y Y	N CD	Y Y	Y Y	Good Good	Good
Liu M et al. [31]	1 2	Y Y	N Y	NR NR	CD Y	N Y	Y N	CD Y	NA NA	Y N	Fair Poor	Fair
Lu X et al. [5]	1 2	Y Y	Y Y	NR CD	CD CD	N N	Y Y	N CD	N N	Y Y	Fair Good	Fair
Ma H et al. [23]	1 2	Y Y	Y Y	NR CD	CD CD	Y Y	Y Y	Y Y	Y Y	Y Y	Good Good	Good
Pan X et al. [24]	1 2	N N	Y Y	NA Y	CD Y	N N	NA Y	N Y	NA NA	Y Y	Fair Fair	Fair
Park JY et al. [25]	1 2	Y Y	NA NA	NA NA	NA NA	N N	Y Y	N Y	NA NA	Y Y	Fair Fair	Fair
Qiu H et al. [30]	1 2	Y N	Y Y	Y NR	NA Y	N Y	Y Y	CD NR	Y NA	Y N	Fair Poor	Fair
Rahimzadeh G et al. [29]	1 2	N Y	Y Y	NR CD	CD CD	Y N	Y Y	Y CD	N N	Y Y	Fair Fair	Fair
Shen Q et al. [32]	1 2	Y Y	Y Y	NA NR	Y Y	Y Y	Y Y	Y Y	NA NA	Y Y	Fair Fair	Fair
Tang A et al. [26]	1 2	Y Y	Y Y	NR CD	CD CD	N N	Y Y	CD CD	Y Y	Y Y	Fair Fair	Fair
Wang D et al. [36]	1 2	Y Y	Y N	NR CD	CD CD	N N	Y N	CD CD	N N	N N	Fair Poor	Poor



Table 1 (continued)

Author [reference]	Question <sup>a</sup>	Final consensus										
	Reviewer	1	2	3	4	5	6	7	8	9	Overall rating	
Wang S et al. [27]	1	Y	NA	NA	NA	N	Y	Y	NA	Y	Good	Good
5 1	2	Y	NA	NA	NA	N	NA	Y	NA	Y	Good	
Xia W et al. [28]	1	Y	Y	NR	CD	Y	Y	Y	N	Y	Good	Good
	2	Y	Y	Y	CD	Y	Y	CD	N	Y	Good	
Zeng LK et al. [37]	1	N	NA	NA	NA	N	Y	CD	NA	N	Fair	Poor
	2	N	NA	NA	NA	N	Y	CD	NA	N	Poor	
Zhang Y et al. [38]	1	N	NA	NA	NA	N	Y	Y	NA	N	Poor	Poor
	2	N	Y	NA	NA	N	Y	CD	NA	N	Poor	
Zheng F et al. [33]	1	N	Y	Y	Y	Y	Y	N	NA	Y	Fair	Fair
	2	N	Y	Y	Y	Y	Y	N	Y	Y	Fair	
Zhou Y et al. [34]	1	Y	Y	NR	NA	Y	Y	Y	NA	Y	Fair	Fair
	2	Y	Y	NR	Y	Y	Y	Y	NA	N	Fair	

CD cannot determine, N no, NA not applicable, NR not reported, Y yes

34]. One study did not report on the CT scanner model but did report upon the imaging parameters [17]. Details on imaging protocols and parameters are provided in the supplementary material, Table S6 [5, 15–34]. In only 10/22 (45.5%) articles was a radiologist identified as a co-author. Detailed indications for performing CT imaging were lacking in all studies.

## **Initial imaging findings**

Where CT imaging was used, 143/421 (34.0%) cases did not have any radiographic findings despite being COVID-19 positive. In the one study where only chest radiography was used, 6/10 (60%) of the imaged cases were normal [14]. In a case report from South Korea, the admission chest radiography was normal, although the CT demonstrated patchy nodular consolidation with ground-glass opacification [25].

Throughout all studies, there was significant heterogeneity in terminologies used with reference to radiographic findings, many of which included well-known terms (e.g., ground-glass opacifications) as well as non-standard descriptive terminologies (e.g., "thickened lung texture" [27]). In addition, missing information regarding imaging findings made summarising these difficult. Despite this, available findings are summated Tables 3 and 4 [5, 14–34]. It should be acknowledged that the percentage of cases for the various descriptors is less important than their relative frequencies to one another, given the missing information.

From the reports where location of pathology was stated, this was identified in the upper lobe in 31/90 (34.4%), middle lobe in 15/90 (16.7%) and the lower lobe of the lung in 40/90 (44.4%) children. Diffuse/multifocal disease was described in 4 patients (4.4%).

Pathology was unilateral in 78/146 (53.4%) and bilateral in 68/146 (46.6%) children. Subpleural disease (i.e. peripheral in location) was specifically described in 13 cases across three studies [19, 25, 26].

Where a specific pattern was described, the most characteristic pattern on CT was ground-glass opacity, reported in 159/255 (62.3%) children. Patchy consolidations were seen in 14/255 (5.5%) patients. A so-called halo sign (of ground-glass opacification) around areas of consolidation was reported in 24/255 (9.4%) children across four studies [18, 28, 29, 34]. Nonspecific terminologies of "lung infiltrates/shadows" were reported in 111/255 (43.5%) and interstitial lesions in 5/255 (1.9%) children. Not all articles had case-specific individual descriptions of chest radiography and CT findings, which were frequently described together.

Several findings were either not reported or only rarely reported. For example, none of the articles described significant mediastinal lymphadenopathy or cavitation on imaging, although only one study performed a contrast-enhanced CT. In only 3/255 (1.2%) children there were pleural effusions. Of these, one was a neonate also infected with respiratory



<sup>&</sup>lt;sup>a</sup> The NIH Quality Assessment Tool for Case Series Studies questions include the following nine questions: (1) Was the study question or objective clearly stated?; (2) Was the study population clearly and fully described, including a case definition?; (3) Were the cases consecutive?; (4) Were the subjects comparable?; (5) Was the intervention (i.e. imaging modality) clearly described?; (6) Were the outcome measures clearly defined, valid, reliable, and implemented consistently across all study participants?; (7) Was the length of follow-up adequate?; (8) Were the statistical methods well-described?; and (9) Were the results well-described?

Table 2 Initial imaging characteristics of children with COVID-19 Author Sample size Imaging Initial imaging timing<sup>a</sup> Initial imaging findings<sup>b</sup> (children) modality Cai J et al. [14] 10 CXR Admission 6 (60%) normal 4 (40%) unilateral patchy infiltrates (1 retrocardiac opacity, left lung; 3 right lung opacification) Chan JF et al. [15] 1 Chest CT NS CT showed GGO (location and laterality not mentioned) Chen C et al. [16] 31 Chest CT Admission 20 (64.5%) normal 8 (25.8%) unilateral pneumonia 3 (9.7%) bilateral pneumonia Example imaging in 4 cases all demonstrated patchy peripheral GGO in middle or lower lobes Cui Y et al. [17] 1 Chest CT Admission (Day 6 post symptoms) Mild perihilar GGO in RUL and RLL 6 (40%) normal Feng K et al. [18] 15 Chest CT Admission 9 (60) inflammatory infiltrations — patchy nodular, GGO, visible halo sign (4 in single lobar segment; 4 in at least two lobar segments; 1 in more than two lobar segments) Chest CT 4 (66.7%) normal Hu Z et al. [19] 6 Admission 1 (16.7%) right basal subpleural ground-glass opacification 1 (16.7%) ground-glass opacification/patchy shadowing 2 Chest CT Ji LN et al. [20] 2 (100%) normal 5 Chest CT 2 (40%) normal Li W et al. [21] 4 days post admission (range 2–9 days) 3 (60%) patchy GGO (2 LLL, 1 RUL) Liu H et al. [22] 4 Chest CT NS, presumed on admission 1 (25%) normal 1 (25%) single area of consolidative change, RLL 1 (25%) single area of GGO, RML 1 (25%) multifocal consolidation + pleural effusion Liu M et al. [31] 5 Chest CT Admission 1 (20%) normal 2 (40%) unilateral GGO 1 (204%) unilateral GGO and consolidation 1 (20%) bilateral GGO Lu X et al. [5] 171 Chest CT NS 60 (35%) none 56 (32.7%) ground-glass opacification 32 (18.7%) local patchy shadowing 21 (12.3%) bilateral patchy shadowing 2 (1.2%) interstitial abnormalities

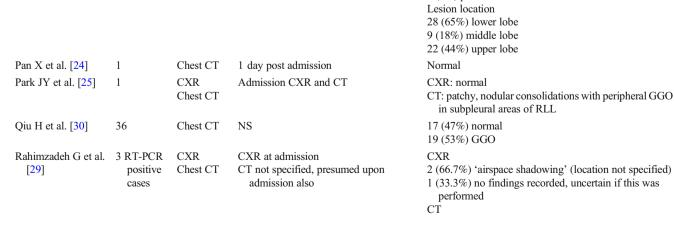

NS, presumed on admission

29 (67%) ground-glass opacities 16 (37%) localized patchy shadowing 9 (21%) bilateral patchy shadows 3 (7%) interstitial lesions 1 (2%) pleural effusion



Ma H et al. [23]

50

Chest CT

Table 2 (continued)

Author	Sample size (children)	Imaging modality	Initial imaging timing <sup>a</sup>	Initial imaging findings <sup>b</sup>
				2 (66.7%) patchy consolidation with halo sign, and GGO in both lungs 1 (33.3%) normal
Shen Q et al. [32]	9	CXR Chest CT	NS — both modalities reported together in report	7 (77.8%) normal 2 (22.2%) unilateral GGO
Tang A et al. [26]	26	CXR Chest CT	NS	11 (42%) lateral pulmonary infiltrates 7 (27%) bilateral pulmonary infiltrates
Wang S et al. [27]	1	CXR Chest CT	CXR at Day 2 post admission CT at Day 4 post admission	Initial CXR showed thickened lung texture Initial CT showed high-density nodular shadow at posterior segment of LUL
Xia W et al. [28]	20	Chest CT	NS, presumed on admission	4 (20%) normal 6 (30%) unilateral pulmonary lesion 10 (50%) bilateral lung lesions Of these, 16 (80%) subpleural ground-glass opacities 10 (50%) central consolidation with surrounding ground-glass halo 12 (60%) ground-glass opacities 4 (20%) fine mesh shadow 3 (15%) micronodules
Zheng F et al. [33]	25	Chest CT (in 24/25, 96% cases)	NS, presumed on admission	8 (33%) normal 5 (21%) unilateral findings 11 (46%) bilateral findings Number of cases with different pattern of abnormalities not stated, although typical findings of bilateral patchy shadows or consolidations were mentioned
Zhou Y et al. [34]	9	Chest CT	CT within 3 days of admission	Pattern 1 (11.1%) normal (incidental bullae noted in LLL) 8 (88.9%) inflammatory changes (6 GGO with consolidation; 1 consolidation only; 1 GGO only) 1 (11.1%) pleural effusion 3 (33.3%) halo sign Distribution 4 (50%) bilateral 4 (50%) unilateral Location 6 (75%) upper lobe 6 (75%) lower lobe 5 (62.5%) middle lobe

<sup>&</sup>lt;sup>a</sup> Initial timing of imaging might be days since onset of symptoms or days since admission to hospital

CT computed tomography, CXR chest radiography, GGO ground-glass opacification, LLL left lower lobe, LUL left upper lobe, NC non-contrast, NS not stated, RLL right lower lobe, RML right middle lobe, RT-PCR reverse transcriptase polymerase chain reaction, RUL right upper lobe, US ultrasound

syncytial virus (RSV) [22]. The underlying conditions of the other cases were not reported [23].

## Follow-up imaging findings

In 11/22 (50%) studies, repeat CT imaging results were described, representing a total of 100 children. The CT was performed 3–15 days after admission, with a quarter of imaging studies remaining normal (25/100, 25%) or showing some

improvement from previously detected abnormalities (29/100, 29%). In a minority of cases the abnormalities had progressed (9/100, 9%) or new findings developed (4/100, 4%). Findings were stable in 18/100 (18%) cases, and a complete resolution of previous abnormalities was seen in 15/100 (15%) (Table 5) [16–19, 21–23, 27, 28, 31, 34]. For one study where only chest radiography follow-up was performed, findings remained normal [25].



<sup>&</sup>lt;sup>b</sup> Imaging patterns described are as written in the publications

 Table 3
 Summarised initial imaging characteristics of children with COVID-19

Author [reference]	Sample	Imaging	Abnormalities		Lobe aff	ected		Laterality		Segments		Subpleural	
	size	modality	None	Present	UL	ML/ lingula/ hilar	LL	Multi- lobar/ diffuse	Unilateral	Bilateral	One	Two	
Cai J et al. [14]	10	CXR	6	4					4				
Chan JF et al. [15]	1	Chest CT	0	1									
Chen C et al. [16]	31	Chest CT	20	11					8	3			
Cui Y et al. [17]	1	Chest CT	0	1	1		1		1				
Feng K et al. [18]	15	Chest CT	6	9				1			4	4	
Hu Z et al. [19]	6	Chest CT	4	2			1		1				1
Ji LN et al. [20]	2	Chest CT	2	0									
Li W et al. [21]	5	Chest CT	2	3	1		2						
Liu H et al. [22]	4	Chest CT	1	3		1	1	1					
Liu M et al. [31]	5	Chest CT	1	4					3	1			
Lu X et al. [5]	171	Chest CT	60	111					32	21			
Ma H et al. [23]	50	Chest CT	0	50	22	9	28			9			
Pan X et al. [24]	1	Chest CT	1	0									
Park JY et al. [25]	1	CXR Chest CT	0	1			1		1				1
Qiu H et al. [30]	36	Chest CT	17	19									
Rahimzadeh G. et al. [29]	3	CXR Chest CT	1	2				2		2			
Shen Q et al. [32]	9	CXR Chest CT	7	2					2				
Tang A et al. [26]	26	CXR Chest CT	8	18					11	7			11
Wang S et al. [27]	1	CXR Chest CT	0	1	1								
Xia W et al. [28]	20	Chest CT	4	16					6	10			
Zheng F et al. [33]	25 (24 had CT)	Chest CT	8	16					5	11			
Zhou Y et al. [34]	9	Chest CT	1	8	6	5	6		4	4			
Total	431	-	149/431 (34.6%)	282/431 (65.4%)	31/90 (34.4%)	15/90 (16.7%)	40/90 (44.4%)	4/90 (4.4%)	78/146 (53.4%)	68/146 (46.6%)	4	4	13

The findings correspond to readily available reported imaging findings within the relevant publications. Only COVID-19 confirmed cases by reverse transcriptase polymerase chain reaction (RT-PCR) are included. Because of the heterogeneous and occasionally incomplete reporting of these findings (e.g., some without pathology location, some using different terminologies), not all features are mutually exclusive, nor total to the combined number of patients; therefore, percentages are not provided for features that were only reported by a small number of publications (e.g., segmental involvement and subpleural distribution), and the denominator for lobe affected and laterality is derived for total number of studies where these findings were stated *CT* computed tomography, *CXR* chest radiograph, *LL* lower lobe, *ML* middle lobe, *UL* upper lobe

## **Imaging findings and demographics**

Given the small number of cases and the heterogeneous nature of case reporting, we could not to determine whether differences in imaging presentations varied significantly with patient age group, gender or presenting symptoms.

Given the lack of available RT-PCR testing kits in many countries, there has been interest in using CT to identify early pulmonary findings suggestive of COVID-19, particularly where children are asymptomatic but at risk of disease

because of infected co-habitants. In a subset of 30 children across 10 publications, we extracted imaging findings from asymptomatic children (Table S7) [5, 15, 16, 18, 19, 21, 23–27, 30–32, 34]. Of these, 11/30 (36.7%) had normal CT findings, 14/30 (46.7%) reported the more typical pattern of ground-glass opacification and 4/30 (13.3%) described non-specific, consolidative changes, or "patchy shadowing".

Regarding differences with adults, Ma et al. [23] found that children in their cohort (compared to a published adult cohort of 1,099 cases [3]), were more likely to demonstrate



Table 4 Patterns of imaging findings on initial CT study in children with COVID-19

Author [reference]	Abnormal	Pattern	Pattern										
	CT (n)	described (n)	GGO	Consolidation	"Halo sign"	Pulmonary "infiltrates/ shadows"	Interstitial lesions	Nodular appearances	Pleural effusion				
Chan JF et al. [15]	1	1	1										
Chen C et al. [16]	11	4	4										
Cui Y et al. [17]	1	1	1										
Feng K et al. [18]	9	9	9		9	9							
Hu Z et al. [19]	2	2	2			1							
Li W et al. [21]	3	3	3										
Liu H et al. [22]	3	3	1	2					1				
Liu M et al. [31]	4	4	4	1									
Lu X et al. [5]	111	111	56			53	2						
Ma H et al. [23]	50	50	29			25	3		1				
Park JY et al. [25]	1	1	1	1									
Qiu H et al. [30]	19	19	19										
Rahimzadeh G et al. [29]	2	2	2	2	2								
Shen Q et al. [32]	2	2	2										
Tang A et al. [26]	18	18				18							
Wang S et al. [27]	1	1	1			1							
Xia W et al. [28]	16	16	16	1	10	4		3					
Zhou Y et al. [34]	8	8	8	7	3				1				
Total	262	255	159 (62.3%)	14 (5.5%)	24 (9.4%)	111 (43.5%)	5 (1.9%)	4 (1.6%)	3 (1.2%)				

Descriptors refer to those stated within the relevant publications. Because of the heterogeneous, non-standard terminologies, we included descriptions of "shadows/infiltrates" together and interpret these to mean nonspecific opacities. In many articles, there was incomplete reporting of findings; therefore, not all features are mutually exclusive, nor total to the combined number of children within the study. The column titled "pattern described" is therefore included to demonstrate how many of the reported abnormal CT cases for which the study provided the abnormalities. The relative frequencies of findings are provided (with the "total pattern described" as denominator, rather than total abnormal CT), which is the more important indicator than the absolute numbers summated

CT computed tomography, GGO ground-glass opacification

abnormalities on chest CT (86% [43/50] vs. 76% [840/1,099]), although these were less likely to be bilateral (18% [9/50] vs. 46% [505/1,099]) and less likely to demonstrate interstitial abnormalities (6% [3/50] vs. 13% [143/1,099]). The presence of ground-glass opacification (58% [29/50] vs. 50% [550/1,099]) and local patchy "shadowing" (32% [16/50] vs. 37% [409/1,099]) was similar between children and adults.

## **Patient outcomes**

At time of publication, 296/431 (68.7%) children had been discharged from the hospital, 72/431 (16.7%) were in a stable condition in a hospital, 3/431 (0.7%) had been admitted to intensive care units. One child admitted to intensive care reportedly later died at 4 weeks post hospital admission; this was a 10-month-old with multiorgan failure, septic shock and intussusception [5]. The outcome of the remainder of cases was unclear from the published reports (60/431, 13.9%).

One study performed subgroup analysis to determine the relationship between patient outcomes and CT imaging results [23]. The authors reviewed a subset of 23/50 (46.0%) children in their cohort who had been discharged, whose symptoms had resolved and who had negative RT-PCR testing on two separate occasions. The majority of these children 17/23 (73.9%) still demonstrated lung abnormalities, and in 2 cases these had progressed. A Cox regression analysis did not find any statistically significant association between differences in imaging findings during treatment and likelihood of discharge. This was supported in part by findings by Xia et al. [28], who stated that CT findings appeared to lag behind resolution of clinical symptoms and two sets of negative nucleic acid testing.

## **Discussion**

Chest CT imaging findings in children with COVID-19 are frequently normal or mild, with lower lobes most commonly



 Table 5
 Follow-up CT imaging findings in children with COVID-19

Author [reference]	Cases with follow-up imaging	Timing post admission (days)	Remained normal	Complete resolution of abnormalities		Abnormalities unchanged	New abnormalities (previously normal)	Progressive changes
Chen C et al. [16]	28	NS	19			7	1	1
Cui Y et al. [17]	1	11			1			
Feng K et al. [18]	15	3–5	3	2		7	3	
Hu Z et al. [19]	1	13		1				
Li W et al. [21]	3	5–7		3				
Liu H et al. [22]	3	7	1		2			
Liu M et al. [31]	5	4–14	1	4				
Ma H et al. [23]	29	NS		2	17	2		8
Wang S et al. [27]	1	15			1			
Xia W et al. [28]	6	NS		2	4			
Zhou Y et al. [34]	8	3–5 ( <i>n</i> =7) 10 ( <i>n</i> =1)	1	1	4	2		
Total	100	3–15	25 (25%)	15 (15%)	29 (29%)	18 (18%)	4 (4%)	9 (9%)

Only articles detailing follow-up CT imaging are included in this table. The fzindings correspond to readily available reported findings within the relevant publications

CT computed tomography, NS not stated

affected, demonstrating patchy ground-glass opacification or, less frequently, areas of consolidation. Imaging appearances at follow-up remain normal or improve in the majority of children.

These findings raise important clinical implications for paediatricians and radiologists. Given the mild and sometimes absent findings on chest radiography and CT, it is unlikely that imaging will provide an increased confidence in the diagnosis for COVID-19, nor can it provide reassurance for the absence of infection if imaging is normal. This finding is supported by a recent study of 24 asymptomatic carriers of COVID-19, of whom 6 were children (5–15 years old) and all had normal chest CT findings [19]. Similar results have also been supported by work in adults [40, 41]. Whilst it is well known that chest radiography can underplay the chest CT findings, the identification of mild to moderately severe imaging appearances in the majority of children, with little subsequent change in management, is unlikely to justify the CT imaging.

Conversely, even when CT findings are present, we have found that these can be heterogeneous and nonspecific, and in the adult literature it has been reported that differentiation between COVID-19 and other viral infections based on imaging findings is difficult [42]. Research on this topic in paediatric radiology is currently unavailable, although Qiu et al. [30] compared clinical findings between children with COVID-19, H1N1 influenza and severe acute respiratory syndrome (SARS) and found that children with COVID-19 had a much milder course of illness than with SARS, but were more

likely to develop pneumonia than those with H1N1 influenza. Future studies that focus on attempting to differentiate imaging findings among these viral illnesses in children should be mindful to account for co-existing viral infections given that one publication in this study demonstrated COVID-19 in a child with co-infection of RSV [22].

In recent publications, it has been shown that some paediatric patients might be "super spreaders" (i.e. high viral shedding) [43] and more likely to demonstrate early symptoms. Whether they also display earlier CT changes, which could be used to screen for individuals prior to available RT-PCR testing, remains unknown. Therefore, given the lower severity of disease and additional radiation burden, CT imaging should not be routinely conducted for diagnosis, but rather reserved for those with severe or deteriorating symptoms, or in the search for an alternative diagnosis to aid management.

The fact that imaging appearances frequently resolve, improve or remain normal at follow-up imaging is reassuring because it suggests that long-term pulmonary damage is unlikely, although at present there is insufficient evidence to confirm this. It is also important to bear in mind that the persistence of pulmonary findings does not necessarily imply ongoing infection, given that one study found persisting CT findings in 17/23 (73.9%) children who had been treated, with resolution of their symptoms and two negative RT-PCR tests. Therefore, follow-up CT imaging would also be better guided by clinical symptoms rather than being performed as a matter of routine. These recommendations have recently been incorporated into newly published guidelines for imaging in



children with COVID-19 by the Radiological Society of North America (RSNA) [44], which encourages a pragmatic approach based on patient symptom severity using chest radiography for initial workup and only for follow-up in moderate to severe cases, reserving an initial chest CT only where a clinical change in management is anticipated and for the post-recovery stages. Useful advice regarding general staff protection and departmental organisation for imaging of COVID-19 cases has also been recently provided by the European Societies of Radiology (ESR) and Thoracic Imaging (ESTI) [45].

It is worth noting that although our inclusion criteria were not set to review infected pregnant women, there was one case in this review of an infected newborn, diagnosed at 36 h of age from a COVID-19-positive mother [27]. The authors proposed the possibility for vertical transmission as a route of infection; however, several subsequent articles reviewing outcomes of infected pregnant women have now suggested this to be unlikely [39, 46–48]. A recently published rapid review of coronavirus in pregnancy [49] found that of the 32 infected women identified in the literature, there was 1 stillbirth (34 weeks of gestation) and 15/32 (47%) pre-term deliveries. In the 15/32 (47%) neonates who were tested for COVID-19, all were negative. The latest guidance from the Royal College of Obstetricians and Gynaecologists [50] has therefore recommended against routine separation of affected mothers and their babies and has not found any evidence to suggest intrauterine fetal infection or teratogenic effects from the novel coronavirus. Clinicians should thus remain alert to alternative, more common diagnoses in newborns presenting with respiratory symptoms (e.g., respiratory distress syndrome, aspiration, pneumonia from alternative organisms), even if the mother is COVID-19 positive [48].

Although we performed a comprehensive systematic review, there are still several gaps in our radiologic knowledge regarding COVID-19 in children. In this article we included manuscripts relating to radiographic or CT appearances of lung pathologies in children, although information on other modalities is lacking. There is sparse literature on the use of portable point-of-care ultrasound (POCUS) for adult COVID-19 patients in Italy [51] and in children [52, 53]. In adults, POCUS has been reportedly used to triage more severe cases for urgent management by helping to identify areas of groundglass opacification (so-called B lines) as well as areas of necrotic lung — a marker of the more advanced stages of infection [54]. Nevertheless, given that severe disease in children is less likely, the extent to which POCUS might be helpful is questionable, although it has been recommended as one of several potential options for lung assessment by a Chinese expert consensus review for neonatal management in COVID-19 [55]. Two adult publications have reported the use of [F-18]2-fluoro-2-deoxyglucose (FDG) positron emission tomography (PET)/CT in COVID-19 [56, 57], and

suggested that it could help monitor disease progression and treatment outcomes, particularly by detecting residual activity in mediastinal lymph nodes. This modality has not been reported in infected children, and adult studies have only included a small number of cases (4 patients or fewer). The added value is thus still undetermined [58] and should not be first studied in children, particularly given the increased radiation burden.

Our review also did not find many articles reporting imaging findings in immunocompromised children, so it is undetermined whether these features might differ from those without health conditions. It has been well documented that more severe infections are found in immunocompromised children with other strains of coronavirus [59] and that these infections can spread to other parts of the body, such as the brain, causing encephalitis [60]. Whether this also occurs with COVID-19 remains to be seen. It is interesting that the only child death reported in this review was also suffering from an intussusception. Whether this was triggered by the underlying viral infection is unclear, but it is worth noting that gastrointestinal complaints can be the first and more prominent symptom of COVID-19 in some people and has been reported in an adult series [61].

There are several limitations to this work. Given the widespread public health interest, several manuscripts on the topic of COVID-19 are emerging each week, many bypassing usual peer review processes. It is likely that some information might be missing but later included, or in certain cases articles retracted (as for two articles during our screening process). Nevertheless, where possible, we have tried to mitigate this by conducting our literature review thrice in order to provide the most up-to-date information from reliable sources. Whilst not all imaging findings in all cases were reported in the studies, we described all available findings to give a general overview of the imaging pathology. Future works on the study of COVID-19 imaging findings could be improved by the use of standardised detailed descriptors for imaging findings (i.e. stating both the pattern and localisation of findings), in line with RSNA guidance [44], with clearly stated indications for imaging where possible.

Second, because of the origin of the virus in China, some articles have been published in a language other than English, or in English by non-native speakers. This might have hampered our understanding and interpretation of the data, although we used online translation services where required. Whilst other systematic reviews on the topic of COVID-19 have excluded articles not written in English, we thought it was important to review as many foreign-language articles where possible to increase our collective knowledge base, particularly given the few reported paediatric cases.

Finally, the majority of articles have included children from China, in particular Wuhan city. It is unclear whether some of these paediatric cohorts overlap, although we did identify three papers where there was clear similarity in many of the patients



described, and we avoided repetition of findings in summary results. It is also important to highlight that differences in indications for CT imaging in children might also exist (which could explain why Ma et al. [23] found slightly more abnormalities on CT in children than adults), but unfortunately these indications were not made clear in the publications.

## **Conclusion**

Chest imaging findings in children with COVID-19 are frequently normal or mild, with unilateral changes that include patchy ground-glass opacification, commonly affecting the lower lobes. Imaging appearances at follow-up frequently remain normal or improve in the majority of children. Chest CT imaging adds little to the further management of the child and should be reserved for severe cases or for identifying alternative diagnoses. Further areas of research should include information on imaging and clinical characteristics in immunocompromised children with COVID-19, and information on long-term follow-up, particularly in the more severely affected children. We should therefore be prudent with the usage of CT, particularly at a time where resources are stretched, and only use it in the more vulnerable populations.

## **Compliance with ethical standards**

Conflicts of interest None

**Collaborators** Collaborators of the European Society of Paediatric Radiology Cardiothoracic Imaging Taskforce (listed in alphabetical surname order):

Efi Alexopoulou, National and Kapodistrian University of Athens, Greece

Judith Almanza, Radiología Pediátrica, Hospital Infantil de México Federico Gomez, Ciudad de México, México

Alistair D. Calder, Department of Clinical Radiology, Great Ormond Street Hospital for Children, London, United Kingdom

Pierluigi Ciet, Department of Radiology and Nuclear Medicine, Erasmus Medical Center, Sophia Children's Hospital, Rotterdam, the Netherlands

Beatrice Damasio, U.O.C. Radiologia, Istituto Giannina Gaslini, Genoa, Italy

Sarah M. Desoky, University of Arizona College of Medicine, Tucson, AZ, USA

David Gomez-Pastrana, Pediatric Pulmonology, Jerez Hospital, Cadiz, Spain

Hyun Woo Goo, Asan Medical Center, University of Ulsan College of Medicine, Seoul, South Korea

Sureyya Burcu Gorkem, Erciyes University School of Medicine, Children's Hospital, Radiology Department, Kayseri, Turkey

Franz Wolfgang Hirsch, Department of Pediatric Radiology, University of Leipzig, Germany

Christian Kellenberger, Department of Diagnostic Imaging, University Children's Hospital Zürich, Zürich, Switzerland

Maryam Ghadimi Mahani, Department of Radiology, University of Michigan, Ann Arbor, MI, USA

Maria Navallas, Radiologia Pediatrica, Hospital 12 de Octubre, Madrid, Spain



Catherine M. Owens, Department of Diagnostic Imaging, Sidra Medicine, Doha, Qatar

Maria Raissaki, Department of Radiology, University Hospital of Heraklion, University of Crete, Heraklion, Crete, Greece

Lucia Riaza, Radiologia Pediatrica, Hospital Vall d'Hebron, Barcelona, Spain

Rick R. van Rijn, Department of Radiology and Nuclear Medicine, Amsterdam UMC, University of Amsterdam, the Netherlands

Joost van Schuppen, Department of Radiology and Nuclear Medicine, Amsterdam UMC, University of Amsterdam, the Netherlands

Aurelio Secinaro, Department of Diagnostic Imaging, Bambino Gesù Children Hospital, Rome, Italy

Paolo Toma, Department of Diagnostic Imaging, Bambino Gesù Children Hospital, Rome, Italy

Carlos S. Ugas Charcape, Radiólogo Pediátrico, Instituto del Niño San Borja, Lima, Perú

Open Access This article is licensed under a Creative Commons Attribution 4.0 International License, which permits use, sharing, adaptation, distribution and reproduction in any medium or format, as long as you give appropriate credit to the original author(s) and the source, provide a link to the Creative Commons licence, and indicate if changes were made. The images or other third party material in this article are included in the article's Creative Commons licence, unless indicated otherwise in a credit line to the material. If material is not included in the article's Creative Commons licence and your intended use is not permitted by statutory regulation or exceeds the permitted use, you will need to obtain permission directly from the copyright holder. To view a copy of this licence, visit http://creativecommons.org/licenses/by/4.0/.

#### References

- Zhu N, Zhang D, Wang W et al (2020) A novel coronavirus from patients with pneumonia in China, 2019. N Engl J Med 382:727– 733
- Johns Hopkins University Center for Systems and Engineering (2020) COVID-19 dashboard. https://gisanddata.maps.arcgis.com/apps/ opsdashboard/index.html#/bda7594740fd40299423467b48e9ecf6. Accessed 1 May 2020
- Guan WJ, Ni ZY, Hu Y et al (2020) Clinical characteristics of coronavirus disease 2019 in China. N Engl J Med. https://doi.org/ 10.1056/NEJMoa2002032
- Dong Y, Mo X, Hu Y et al (2020) Epidemiological characteristics of 2,143 pediatric patients with 2019 coronavirus disease in China. Pediatrics. https://doi.org/10.1542/peds.2020-0702
- Lu X, Zhang L, Du H et al (2020) SARS-CoV-2 infection in children. N Engl J Med. https://doi.org/10.1056/NEJMc2005073
- Centers for Disease Control and Prevention (2020) Coronavirus disease 2019 in children — United States, February 12–April 2, 2020. https://www.cdc.gov/mmwr/volumes/69/wr/mm6914e4. htm. Accessed 1 May 2020
- Fang Z, Yi F, Wu K et al (2020) Clinical characteristics of 2019 coronavirus pneumonia (COVID-19): an updated systematic review. https://www.medrxiv.org/content/10.1101/2020.03.07. 20032573v2. Accessed 14 May 2020
- Rodriguez-Morales AJ, Cardona-Ospina JA, Gutiérrez-Ocampo E et al (2020) Clinical, laboratory and imaging features of COVID-19: a systematic review and meta-analysis. Travel Med Infect Dis 34:101623
- Shelmerdine SC, Toso S, Lovrenski J (2020) Coronavirus disease 2019 (COVID-19) in children: a systematic review of imaging findings. https://www.crd.york.ac.uk/prospero/display\_record. php?ID=CRD42020175945. Accessed 24 March 2020

- Higgins JPT, Thomas J, Chandler J et al (2019) Cochrane handbook for systematic reviews of interventions version 6.0. Cochrane. www.training.cochrane.org/handbook. Accessed 1 May 2020
- National Heart, Lung, and Blood Institute (2020) Study quality assessment tools. https://www.nhlbi.nih.gov/health-topics/studyquality-assessment-tools. Accessed 14 May 2020
- Sun D, Li H, Lu XX et al (2020) Clinical features of severe pediatric patients with coronavirus disease 2019 in Wuhan: a single center's observational study. World J Pediatr. https://doi.org/10.1007/ s12519-020-00354-4
- Ma YL, Xia SY, Wang M et al (2020) Clinical features of children with SARS-CoV-2 infection: an analysis of 115 cases. Zhongguo Dang Dai Er Ke Za Zhi 22:290–293
- Cai J, Xu J, Lin D et al (2020) A case series of children with 2019 novel coronavirus infection: clinical and epidemiological features. Clin Infect Dis. https://doi.org/10.1093/cid/ciaa198
- Chan JF, Yuan S, Kok KH et al (2020) A familial cluster of pneumonia associated with the 2019 novel coronavirus indicating person-to-person transmission: a study of a family cluster. Lancet 395:514–523
- Chen C, Cao M, Peng L et al (2020) Coronavirus disease-19 among children outside Wuhan, China. SSRN. https://doi.org/10.2139/ ssrn.3546071
- Cui Y, Tian M, Huang D et al (2020) A 55-day-old female infant infected with COVID 19: presenting with pneumonia, liver injury, and heart damage. J Infect Dis. https://doi.org/10.1093/infdis/ jiaa113
- Feng K, Yun YX, Wang XF et al (2020) Analysis of CT features of 15 children with 2019 novel coronavirus infection. Zhonghua Er Ke Za Zhi 58:275–278
- Hu Z, Song C, Xu C et al (2020) Clinical characteristics of 24 asymptomatic infections with COVID-19 screened among close contacts in Nanjing, China. Sci China Life Sci 63:706–711
- Ji LN, Chao S, Wang YJ et al (2020) Clinical features of pediatric patients with COVID-19: a report of two family cluster cases. World J Pediatr. https://doi.org/10.1007/s12519-020-00356-2
- Li W, Cui H, Li K et al (2020) Chest computed tomography in children with COVID-19 respiratory infection. Pediatr Radiol. https://doi.org/10.1007/s00247-020-04656-7
- Liu H, Liu F, Li J et al (2020) Clinical and CT imaging features of the COVID-19 pneumonia: focus on pregnant women and children. J Inf Secur 80:e7–e13
- Ma H, Hu J, Tian J et al (2020) Visualizing the novel coronavirus (COVID-19) in children: what we learn from patients at Wuhan Children's Hospital. Available at SSRN 3550012
- Pan X, Chen D, Xia Y et al (2020) Asymptomatic cases in a family cluster with SARS-CoV-2 infection. Lancet Infect Dis. https://doi. org/10.1016/s1473-3099(20)30114-6
- Park JY, Han MS, Park KU et al (2020) First pediatric case of coronavirus disease 2019 in Korea. J Korean Med Sci 35:e124
- Tang A, Xu W, Chen P et al (2020) A retrospective study of the clinical characteristics of COVID-19 infection in 26 children. https://www.medrxiv.org/content/10.1101/2020.03.08. 20029710v1. Accessed 14 May 2020
- Wang S, Guo L, Chen L et al (2020) A case report of neonatal COVID-19 infection in China. Clin Infect Dis. https://doi.org/10. 1093/cid/ciaa225
- Xia W, Shao J, Guo Y et al (2020) Clinical and CT features in pediatric patients with COVID-19 infection: different points from adults. Pediatr Pulmonol. https://doi.org/10.1002/ppul.24718
- Rahimzadeh G, Ekrami Noghabi M, Kadkhodaei Elyaderani F et al (2020) COVID-19 infection in Iranian children: a case series of 9 patients. J Pediatr Rev 8:139–144
- Qiu H, Wu J, Hong L et al (2020) Clinical and epidemiological features of 36 children with coronavirus disease 2019 (COVID-

- 19) in Zhejiang, China: an observational cohort study. Lancet Infect Dis. https://doi.org/10.1016/s1473-3099(20)30198-5
- Liu M, Song Z, Xiao K (2020) High-resolution computed tomography manifestations of 5 pediatric patients with 2019 novel coronavirus. J Comput Assist Tomogr. https://doi.org/10.1097/rct. 0000000000001023
- Shen Q, Guo W, Guo T et al (2020) Novel coronavirus infection in children outside of Wuhan, China. Pediatr Pulmonol. https://doi. org/10.1002/ppul.24762
- Zheng F, Liao C, Fan QH et al (2020) Clinical characteristics of children with coronavirus disease 2019 in Hubei, China. Curr Med Sci 40:275–280
- Zhou Y, Yang GD, Feng K et al (2020) Clinical features and chest CT findings of coronavirus disease 2019 in infants and young children. Zhongguo Dang Dai Er Ke Za Zhi 22:215–220
- Chen F, Liu ZS, Zhang FR et al (2020) First case of severe childhood novel coronavirus pneumonia in China. Zhonghua Er Ke Za Zhi 58:179–182
- Wang D, Ju X, Xie F et al (2020) Clinical analysis of 31 cases of 2019 novel coronavirus infection in children from six provinces (autonomous region) of northern China. Zhonghua er Ke Za Zhi 58-F011
- Zeng LK, Tao XW, Yuan WH et al (2020) First case of neonate infected with novel coronavirus pneumonia in China. Zhonghua Er Ke Za Zhi 58:E009
- Zhang YH, Lin DJ, Xiao MF et al (2020) 2019 novel coronavirus infection in a three-month-old baby. Zhonghua Er Ke Za Zhi 58: 182–184
- Liu W, Wang Q, Zhang Q et al (2020) Coronavirus disease 2019 (COVID-19) during pregnancy: a case series. https://www. preprints.org/manuscript/202002.0373/v1. Accessed 14 May 2020
- Bernheim A, Mei X, Huang M et al (2020) Chest CT findings in coronavirus disease-19 (COVID-19): relationship to duration of infection. Radiology 20:200463
- Chung M, Bernheim A, Mei X et al (2020) CT imaging features of 2019 novel coronavirus (2019-nCoV). Radiology 295:202–207
- Li Y, Xia L (2020) Coronavirus disease 2019 (COVID-19): role of chest CT in diagnosis and management. AJR Am J Roentgenol. https://doi.org/10.2214/ajr.20.22954
- Schwierzeck V, Konig JC, Kuhn J et al (2020) First reported nosocomial outbreak of severe acute respiratory syndrome coronavirus 2 (SARS-CoV-2) in a pediatric dialysis unit. Clin Infect Dis. https:// doi.org/10.1093/cid/ciaa491
- Foust AM, Phillips GS, Chu WC et al (2020) International expert consensus statement on chest imaging in pediatric COVID-19 patient management: imaging findings, imaging study reporting and imaging study recommendations. Radiol Cardiothorac Imaging. https://doi.org/10.1148/ryct.2020200214
- Revel MP, Parkar AP, Prosch H et al (2020) COVID-19 patients and the radiology department — advice from the European Society of Radiology (ESR) and the European Society of Thoracic Imaging (ESTI). Eur Radiol. https://doi.org/10.1007/s00330-020-06865-y
- Liu D, Li L, Wu X et al (2020) Pregnancy and perinatal outcomes of women with coronavirus disease (COVID-19) pneumonia: a preliminary analysis. AJR Am J Roentgenol. https://doi.org/10.2214/ ajr.20.23072
- Chen H, Guo J, Wang C et al (2020) Clinical characteristics and intrauterine vertical transmission potential of COVID-19 infection in nine pregnant women: a retrospective review of medical records. Lancet 395:809–815
- Zhu H, Wang L, Fang C et al (2020) Clinical analysis of 10 neonates born to mothers with 2019-nCoV pneumonia. Transl Pediatr 9:51–60
- Mullins E, Evans D, Viner RM et al (2020) Coronavirus in pregnancy and delivery: rapid review. Ultrasound Obstet Gynecol. https://doi.org/10.1002/uog.22014



- Royal College of Obstetricians and Gynaecologists (2020)
   Coronavirus (COVID-19) infection and pregnancy. https://www.rcog.org.uk/coronavirus-pregnancy. Accessed 23 March 2020
- Buonsenso D, Piano A, Raffaelli F et al (2020) Point-of-care lung ultrasound findings in novel coronavirus disease-19 pneumoniae: a case report and potential applications during COVID-19 outbreak. Eur Rev Med Pharmacol Sci 24:2776–2780
- Buonsenso D, Pata D, Antonio C (2020) COVID-19 outbreak: less stethoscope, more ultrasound. Lancet Respir Med. https://doi.org/ 10.1016/S2213-2600(20)30120-X
- Denina M, Scolfaro C, Silvestro E et al (2020) Lung ultrasound in children with COVID-19. Pediatrics. https://doi.org/10.1542/peds. 2020-1157
- Xu YH, Dong JH, An WM et al (2020) Clinical and computed tomographic imaging features of novel coronavirus pneumonia caused by SARS-CoV-2. J Inf Secur. https://doi.org/10.1016/j. jinf.2020.02.017
- Wang L, Shi Y, Xiao T et al (2020) Chinese expert consensus on the perinatal and neonatal management for the prevention and control of the 2019 novel coronavirus infection (first edition). Ann Transl Med 8:47

- Qin C, Liu F, Yen TC, Lan X (2020) (18)F-FDG PET/CT findings of COVID-19: a series of four highly suspected cases. Eur J Nucl Med Mol Imaging. https://doi.org/10.1007/s00259-020-04734-w
- Zou S, Zhu X (2020) FDG PET/CT of COVID-19. Radiology. https://doi.org/10.1148/radiol.20202s00247-020-04726-w70
- Deng Y, Lei L, Chen Y, Zhang W (2020) The potential added value of FDG PET/CT for COVID-19 pneumonia. Eur J Nucl Med Mol Imaging. https://doi.org/10.1007/s00259-020-04767-1
- Ogimi C, Englund JA, Bradford MC et al (2019) Characteristics and outcomes of coronavirus infection in children: the role of viral factors and an immunocompromised state. J Pediatr Infect Dis Soc 8:21–28
- Nilsson A, Edner N, Albert J, Ternhag A (2020) Fatal encephalitis associated with coronavirus OC43 in an immunocompromised child. Infect Dis Ther. https://doi.org/10.1080/23744235.2020. 1729403
- Gu J, Han B, Wang J (2020) COVID-19: gastrointestinal manifestations and potential fecal-oral transmission. Gastroenterology. https://doi.org/10.1053/j.gastro.2020.02.054

**Publisher's note** Springer Nature remains neutral with regard to jurisdictional claims in published maps and institutional affiliations.

