

CASE REPORT

Open Access



Ventricular fibrillation treated by cryotherapy to the right ventricular outflow tract: a case report

Paramdeep S. Dhillon^{2,1}, Giulia Domenichini¹, Hanney Gonna¹, Anthony Li¹, Nadia Sunni¹, Michael Mahmoudi² and Mark M. Gallagher^{1,2,3*}

Abstract

Background: Arrhythmias originating from the right ventricular outflow tract are generally considered benign but cases of cardiac arrest have been described, usually associated with polymorphic ventricular tachycardia or extrasystoles with short coupling intervals.

Case presentation: We report the case of a 54-year-old Caucasian woman with symptomatic right ventricular outflow tract arrhythmias without structural heart disease who suffered a ventricular fibrillation arrest without prior malignant clinical features. Cryoablation was performed and an implantable cardioverter defibrillator was implanted. She has since been free of arrhythmia for 7 years and has asked that the implantable cardioverter defibrillator not be replaced when the battery becomes depleted.

Conclusions: Although usually benign, right ventricular outflow tract tachycardia can be life-threatening. Even the most malignant cases can be cured by ablation.

Keywords: Ventricular extrasystole, Right ventricular outflow tract, Cardiac arrest, Cryoablation, Case report

Abbreviations: ICD, Implanted cardioverter defibrillator; NSVT, Nonsustained ventricular tachycardia; RVOT, Right ventricular outflow tract; VEB, Ventricular ectopic beat; VEQSI, Ventricular ectopic QRS interval; VF, Ventricular fibrillation; VT, Ventricular tachycardia

Background

The right ventricular outflow tract (RVOT) is the commonest site of origin of frequent ventricular ectopic beats (VEB) and nonsustained ventricular tachycardia (NSVT) in patients with a structurally normal heart. These arrhythmias are generally benign. Cases of cardiac arrest have been described, but almost always in association with polymorphic ventricular tachycardia or extrasystoles with short coupling intervals.

We describe a case in which RVOT ectopy was complicated by ventricular fibrillation (VF) arrest despite the absence of any of the recognized risk factor for cardiac arrest and despite an apparently positive response to

pharmacological therapy. At 7 years after cryoablation for the ventricular arrhythmia and implantation of an implanted cardioverter defibrillator (ICD), our patient has had no further significant ventricular arrhythmia. This case illustrates the limitation of current methods for predicting serious arrhythmias and for treating them pharmacologically.

Case presentation

A 54-year-old Caucasian woman therapist with no past history of serious illness was referred for Holter monitoring in September 2008 after complaining of episodic palpitations over 4 years, resulting in disruption of daily activities. There was no history of syncope and no family history of arrhythmia or sudden death. At the time of presentation, she was taking no medication. Routine biochemistry and hematological analysis proved normal. A physical examination was normal.

* Correspondence: mark_m_gallagher@hotmail.com

¹Cardiology Clinical Academic Group, St. George's University Hospitals NHS Foundation Trust, Blackshaw Road, London SW17 0QT, UK

²St Peter's Hospital, Guildford Road, Chertsey KT16 0PZ, UK

Full list of author information is available at the end of the article

A 24-hour Holter electrocardiogram (ECG) demonstrated frequent VEB, couplets and frequent runs of 3–5 beats of monomorphic NSVT. In total 2448 ectopic beats were present, all of the same morphology, with a relatively narrow ventricular ectopic QRS interval (VEQSI) of 160 ms. Transthoracic echocardiography demonstrated a structurally normal heart, confirmed by cardiac magnetic resonance scan. Our patient declined curative ablation. Because of a history of suspected asthma, beta-blocking drugs were relatively contraindicated. She was discharged on a slow-release preparation of verapamil 240 mg daily for control of symptoms. This reduced the frequency of ventricular ectopy and diminished the symptoms to a tolerable level.

One month later, our patient was readmitted after suffering an out-of-hospital VF cardiac arrest from which she was successfully resuscitated (Fig. 1). Coronary angiography demonstrated normal coronary arteries. On recovery, our patient accepted our recommendation that she undergo ablation of the focus of ventricular ectopy but she refused implantable cardioverter defibrillator (ICD) therapy.

At electrophysiology study, a decapolar diagnostic electrophysiological catheter (Bard, Electrophysiology Division, Lowell, MA, USA) and a cryoablation catheter (Freezor Extra™, Medtronic, Minneapolis, MN, USA) were used. We found electrogram amplitude to be normal throughout the right ventricle. Frequent ventricular ectopy was present; activation mapping traced the site of origin to the anterior aspect of the RVOT approximately 1 cm below the pulmonary valve.

Cryotherapy to -80°C for 3 minutes was delivered at this site with complete suppression of ectopy during delivery but recurrence on rewarming. A second delivery at an adjacent site resulted in persistent elimination of ectopy (Fig. 2). No further ventricular ectopy occurred during 40 minutes of observation in

the electrophysiology laboratory or during the 4 days of that hospital admission.

Holter recordings 1 day and 1 week after ablation recorded only three ectopic beats on each occasion, none of which appeared to be of the clinical morphology. After reflection, our patient decided to accept ICD therapy. A single-lead ICD was implanted 10 days post-ablation. At 7.5 years post-ablation, interrogation of her ICD shows no record of any sustained ventricular arrhythmia. Our patient has requested that the device not be replaced when the battery becomes depleted.

Discussion

We report a case of cardiac arrest in a patient with frequent VEB and NSVT originating in the RVOT of a structurally normal heart. This was an unusual presentation in that no high-risk feature was present such as preceding symptoms of syncope [1], short coupling interval of the VEB [2], or rapid ventricular tachycardia (VT) [2], which have been previously reported, nor did the extrasystoles fall within the preceding T wave [3]. The coupling interval of our patient's extrasystole was 448 ± 22 ms in comparison with a mean of 340 ± 30 ms reported for patients developing polymorphic VT in a series reported by Viskin *et al.* [2]; the cycle length during episodes of nonsustained VT was approximately 280 ms in comparison with a mean of 245 ± 28 ms reported for patients with polymorphic VT and VF by Noda *et al.* [1].

The fact that we suppressed ectopy and sustained ventricular arrhythmia using ablation at a single site suggests that her heart is otherwise normal. Similar results have been described in the series of Noda *et al.*, where 16 patients with RVOT extrasystole-related polymorphic VT or VF underwent successful radiofrequency ablation targeting the initiating extrasystoles which eliminated

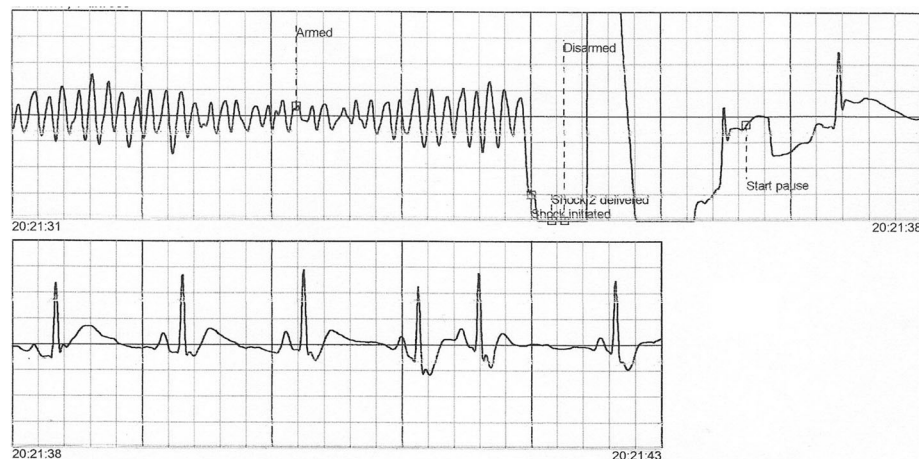

Fig. 1 Electrographic traces showing the successful defibrillation of ventricular fibrillation

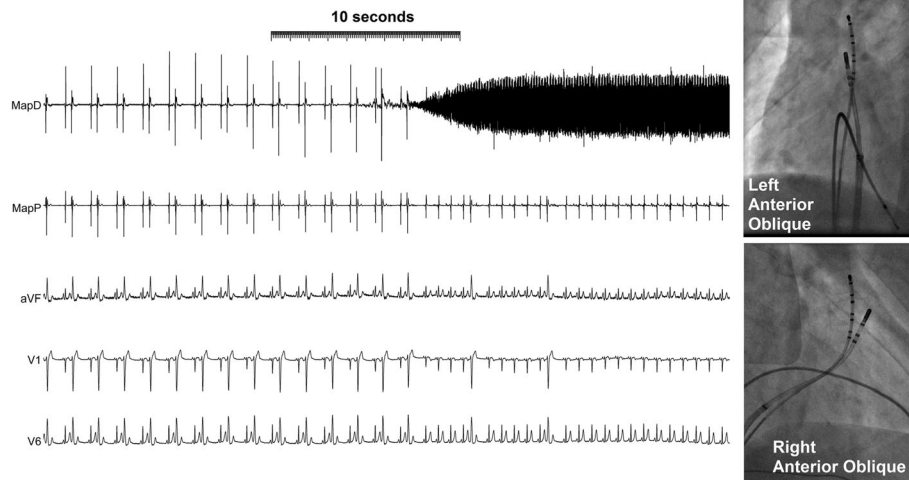

Fig. 2 Elimination of ventricular ectopy by cryoablation. Ectopic beats occurring consistently every second beat are eliminated within 10 seconds of the cooling of the ablation catheter to -80°C as demonstrated by the cooling artefact on the ablation D bipolar electrogram. Radiological images of the cryoablation catheter at the site of successful ablation are shown on the *right*

syncope and cardiac arrest during follow-up of 54 ± 39 months [1].

In this case we used cryoablation to avoid the pain associated with radiofrequency delivery and hence the possibility of suppression of ectopy by the autonomic activation arising from that pain or from the medications needed to control it. The complete and persistent elimination of previously very frequent VEB by cryoablation at a single site in the absence of sedation provided compelling evidence that the electrophysiological abnormality was limited to that site.

We recommended ICD therapy in this case in accordance with most guidelines following the AVID study [4]. This trial showed that ICD therapy is clearly superior to medical therapy alone in patients who have survived a cardiac arrest. We have attributed this patient's cardiac arrest to the underlying arrhythmia because of the lack of any evidence of any other cardiac condition after the extensive investigations listed and the short VEQSI recorded [5, 6]. We consider it extremely unlikely to have been due to pro-arrhythmia related to the use of verapamil based on the lack of clinical evidence of such a pro-arrhythmic effect, the laboratory evidence against the existence of such an effect [7], and the lack of any pro-arrhythmic effect on the Holter monitoring of this patient between the time of initiation of verapamil therapy and the occurrence of the cardiac arrest.

Although the superiority of ICD therapy over medical therapy alone is clearly demonstrated, the relative efficacy of ablation compared to ICD therapy has not been quantified accurately. In the series of Noda *et al.*, ICD therapy was not used and no patient died, but the total follow-up time in that cohort was less than 75 patient-

years. Other studies have demonstrated the ability of ablation to prevent recurrence of VF in patients with a structurally normal heart [8], but these studies also have been of small patient cohorts followed only for a few years. Until the effectiveness of ablation for the prevention of VF has been confirmed in a large cohort of such patients followed for a substantial duration, we will continue to recommend ICD therapy for most survivors of VF arrest even if ablation is also performed.

Conclusions

Arrhythmias originating in the RVOT, although benign in most patients, may result in cardiac arrest. The absence of a history of syncope, and the presence of long-coupled extrasystoles and a long cycle of nonsustained VT, does not exclude the possibility of life-threatening ventricular arrhythmias. Even malignant forms of RVOT arrhythmia are amenable to successful catheter ablation.

Acknowledgements

We are grateful to Sue Jones and all of the staff of the pacing clinic at St George's Hospital and to Alex Grimster and the Catheter Laboratory staff for help in the collection of data required for the preparation of this manuscript.

Funding

Dr Domenichini was supported by a fellowship from the European Heart Rhythm Association.

Availability of data and materials

No additional data are available.

Authors' contributions

PSD prepared the initial manuscript and the illustrations. GD prepared the final draft. HG, AL, MM and NS helped to gather data and write the manuscript. MMG oversaw all parts of the work and helped with data collection and writing. All authors read and approved the final manuscript.

Competing interests

Dr Gallagher has acted as a consultant for Medtronic and has received research funding from Medtronic.

Consent for publication

Written informed consent was obtained from the patient for publication of this case report and any accompanying images. A copy of the written consent is available for review by the Editor-in-Chief of this journal.

Author details

¹Cardiology Clinical Academic Group, St. George's University Hospitals NHS Foundation Trust, Blackshaw Road, London SW17 0QT, UK. ²St Peter's Hospital, Guildford Road, Chertsey KT16 0PZ, UK. ³Department of Cardiology, St. Georges Hospital, Blackshaw Road, London SW17 0QT, UK.

Received: 23 March 2016 Accepted: 10 August 2016

Published online: 15 September 2016

References

1. Noda T, Shimizu W, Taguchi A, Aiba T, Satomi K, Suyama K, et al. Malignant entity of idiopathic ventricular fibrillation and polymorphic ventricular tachycardia initiated by premature extrasystoles originating from the right ventricular outflow tract. *J Am Coll Cardiol*. 2005;46:1288–94.
2. Viskin S, Rosso R, Rogowski O, Belhassen B. The "short-coupled" variant of right ventricular outflow ventricular tachycardia: a not-so-benign form of benign ventricular tachycardia? *J Cardiovasc Electrophysiol*. 2005;16:912–6.
3. Leenhardt A, Glaser E, Burguera M, Nurnberg M, Maison-Blanche P, Coumel P. Short-coupled variant of torsade de pointes. A new electrocardiographic entity in the spectrum of idiopathic ventricular tachyarrhythmias. *Circulation*. 1994;89:206–15.
4. The Antiarrhythmics versus Implantable Defibrillators (AVID) Investigators. A comparison of antiarrhythmic-drug therapy with implantable defibrillators in patients resuscitated from near-fatal ventricular arrhythmias. *N Engl J Med*. 1997;337:1576–83.
5. Bastiaenen R, Pantazis A, Gonna H, Chis-Ster I, Castelletti S, Batchvarov VN, et al. The ventricular ectopic QRS interval (VEQSI): diagnosis of arrhythmogenic right ventricular cardiomyopathy in patients with incomplete disease expression. *Heart Rhythm*. 2016;13:1504–12.
6. Bastiaenen R, Gonna H, Merghani A, Valencia O, Camm AJ, Gallagher MM. The ventricular ectopic QS interval (VEQSI): a potential marker for ventricular arrhythmia in ischaemic heart disease. *JACC Clin Electrophysiol*. 2016; in press. doi.org/10.1016/j.jacep.2016.04.005.
7. Kitaguchi T, Moriyama Y, Taniguchi T, Ojima A, Ando H, Uda T, et al. CSAHI study: Evaluation of multi-electrode array in combination with human iPS cell-derived cardiomyocytes to predict drug-induced QT prolongation and arrhythmia—effects of 7 reference compounds at 10 facilities. *J Pharmacol Toxicol Methods*. 2016;78:93–102.
8. Haissaguerre M, Shoda M, Jais P, Nogami A, Shah DC, Kautzner J, et al. Mapping and ablation of idiopathic ventricular fibrillation. *Circulation*. 2002;106:962–7.

Submit your next manuscript to BioMed Central and we will help you at every step:

- We accept pre-submission inquiries
- Our selector tool helps you to find the most relevant journal
- We provide round the clock customer support
- Convenient online submission
- Thorough peer review
- Inclusion in PubMed and all major indexing services
- Maximum visibility for your research

Submit your manuscript at
www.biomedcentral.com/submit

