



Queensland University of Technology
Brisbane Australia

This is the author's version of a work that was submitted/accepted for publication in the following source:

Du, Zhibin, Steck, Roland, Doan, Nghiem, Woodruff, Maria Ann, Ivanovski, Saso, & Xiao, Yin

(2015)

Estrogen deficiency-associated bone loss in the maxilla: A methodology to quantify the changes in the maxillary intra-radicular alveolar bone in an ovariectomized rat osteoporosis model.

Tissue Engineering Part C: Methods, 21(5), pp. 458-466.

This file was downloaded from: <http://eprints.qut.edu.au/76467/>

© Copyright 2015 Mary Ann Liebert, Inc.

Final publication is available from Mary Ann Liebert, Inc., publishers
<http://dx.doi.org/10.1089/ten.TEC.2014.0268>

Notice: *Changes introduced as a result of publishing processes such as copy-editing and formatting may not be reflected in this document. For a definitive version of this work, please refer to the published source:*

<http://doi.org/10.1089/ten.TEC.2014.0268>

Estrogen deficiency associated bone loss in the maxilla: a methodology to quantify the changes in the maxillary intra-radicular alveolar bone in an ovariectomized rat osteoporosis model

Zhibin Du¹, MDSc; Roland Steck¹, PhD; Nghiem Doan¹, PhD; Maria Ann Woodruff¹, PhD; Saso Ivanovski², PhD; Yin Xiao¹, PhD

¹, Institute of Health & Biomedical Innovation, Queensland University of Technology, Brisbane, QLD

²School of Dentistry and Oral Health, Griffith University, Gold Coast, QLD

Short title: Estrogen deficiency and maxilla bone loss

Corresponding Author: Professor Yin Xiao

Professor Yin Xiao

Institute of Health and Biomedical Innovation, Queensland University of Technology,

Kelvin Grove Campus, Brisbane, QLD 4059 Australia

Tel: +61 7 31386240

Fax: +61 7 31386030

Email: yin.xiao@qut.edu.au

Mr Zhibin Du: Institute of Health and Biomedical Innovation, Queensland University of Technology, Kelvin Grove Campus, Brisbane, QLD 4059 Australia

Tel: +61731386135

Fax: +61731386030

Email: zhibin.du@qut.edu.au

Dr Roland Steck: Institute of Health and Biomedical Innovation, Queensland University of Technology, Kelvin Grove Campus, Brisbane, QLD 4059 Australia

Tel: +61731386950

Fax: +61731386030

Email: r.steck@qut.edu.au

Dr Nghiem Doan: Institute of Health and Biomedical Innovation, Queensland University of Technology, Kelvin Grove Campus, Brisbane, QLD 4059 Australia

Tel: +61731386420

Fax: +61731386030

Email: doanco@bigpond.com.au

A/Prof Maria Ann Woodruff: Institute of Health and Biomedical Innovation,

Queensland University of Technology, Kelvin Grove Campus, Brisbane, QLD 4059

Australia

Tel: +61731386168

Fax:+61731386030

Email: mia.woodruff@qut.edu.au

Prof Saso Ivanovski: Griffith University, Gold Coast Campus, Griffith Centre,

G40_7.81, Parkland Drive, QLD 4222 Australia

Tel: +61756780741

Fax:+61756780708

Email: s.ivanovski@griffith.edu.au

Abstract

The effects of estrogen deficiency on bone characteristics are site-dependent, with the most commonly studied sites being appendicular long bones (proximal femur and tibia) and axial bones (vertebra). The effect on the maxillary and mandibular bones is still inconsistent and requires further investigation. This study was designed to evaluate bone quality in the posterior maxilla of ovariectomized rats in order to validate this site as an appropriate model to study the effect of osteoporotic changes.

Methods: Forty-eight 3-month-old female Sprague-Dawley rats were randomly divided into two groups: an ovariectomized group (OVX, n=24) and Sham-operated group (SHAM, n=24). Six rats were randomly sacrificed from both groups at time points 8, 12, 16 and 20 weeks. The samples from tibia and maxilla were collected for Micro CT and histological analysis. For the maxilla, the volume of interest (VOI) area focused on the furcation areas of the first and second molar. Trabecular bone volume fraction (BV/TV, %), trabecular thickness (Tb.Th.), trabecular number (Tb.N.), trabecular separation (Tb.Sp.), and connectivity density (Conn.Dens) were analysed after Micro CT scanning.

Results: At 8 weeks the indices BV/TV, Tb.Sp, Tb.N and Conn.Dens showed significant differences ($P < 0.05$) between the OVX and SHAM groups in the tibia. Compared with the tibia, the maxilla developed osteoporosis at a later stage, with significant changes in maxillary bone density only occurring after 12 weeks. Compared with the SHAM group, both the first and second molars of the OVX group

showed significantly decreased BV/TV values from 12 weeks, and these changes were sustained through 16 and 20 weeks. For Tb.Sp, there were significant increases in bone values for the OVX group compared with the SHAM group at 12, 16 and 20 weeks. Histological changes were highly consistent with Micro CT results.

Conclusion: This study established a method to quantify the changes of intra-radicular alveolar bone in the posterior maxilla in an accepted rat osteoporosis model. The degree of the osteoporotic changes to trabecular bone architecture is site-dependent and at least 3 months are required for the osteoporotic effects to be apparent in the posterior maxilla following rat OVX.

Keywords: Osteoporosis, Maxilla, Micro CT, Tibia, Ovariectomy

Background

Osteoporosis (OP) is a systemic disease that affects over 200 million people worldwide (1, 2). It is characterized by a decrease in bone mass and strength that predisposes the bone to fracture, and negatively influences the bone healing process (3, 4). In order to better understand the biological mechanism associated with osteoporosis, ovariectomized rats have been widely used as a model to simulate human postmenopausal osteoporosis. Ovariectomized rat and osteoporotic human bone share many characteristics, including an increased rate of bone turnover with resorption exceeding formation, an initial rapid phase of bone loss followed by a much slower phase; greater loss of cancellous bone than cortical bone; and similar skeletal response to therapy with pharmaceuticals (5). Other important reasons for utilisation of a rat model include cost-effectiveness, as well as ease of handling and housing, when compared with other models of osteoporosis, especially those involving large animals(6).

The healing of fractures of long and axial bones has been shown to be negatively affected by osteoporosis (4). In relation to oro-dental conditions, clinical studies have revealed positive correlations between periodontitis and estrogen deficiency (7-10), tooth loss and osteoporosis (8, 11, 12), delayed alveolar bone wound healing and increased severity of residual alveolar ridge resorption caused by estrogen deficiency. (13, 14).

The effects of estrogen deficiency on bone parameters such as size, mass and density are site-dependent (15). The most widely investigated sites for osteoporotic bone loss are appendicular long bones (proximal femur and tibia) and axial bones (vertebra), and the changes reflected in bone morphometric parameters are well characterized in these areas (15, 16). It appears that there is an inherent genetic difference between bones of cranial and non-cranial origin (17), which is not surprising given the differences in embryological origin and mechanisms of ossification. According to Ishihara *et al*, bone loss following ovariectomy predominantly occurs in those areas formed by endochondral ossification, such as the distal femur, rather than in areas formed by intramembranous ossification, such as the maxilla (18). Mavropoulos *et al*. also reported a reduced response in the mandibular to estrogen deficiency in rats, when compared to other skeletal sites (19), and other animal clinical studies have produced similar results (20, 21). However, some animal studies have reported positive correlation of osteoporosis and alveolar bone changes, as well as periodontal bone loss (7, 9, 10, 14). Therefore, there is a clear need to clarify the effect of estrogen deficiency on maxillary and mandibular alveolar bones. Given trabecular bone is believed to be more susceptible to be affected by estrogen deficiency than cortical bone (22), maxillary bone, especially the porous, posterior maxillary region may be regarded as a more sensitive location for estrogen deficiency, compared with mandibular bone (23). However, most researchers have used the rat mandible rather

than the maxilla as the site of choice to study estrogen related bone loss following ovariectomy (19, 20, 24-26). This may be due to the simpler geometry of the mandible, which makes it easier to determine bone volume when compared with the maxilla, which is characterized by irregular, more complicated roots and the presence of the maxillary sinus.

Traditionally, the main methods used for analysing bone characteristics are histomorphometry and/or 2 dimensional (2D) radiography (including Dual Energy X-Ray Absorptiometry, DEXA). DEXA mainly focuses on bone density (BMD) and is not an optimal tool when used in the presence of excess adipose tissue (27) and is also a challenge with growing animals (6). On the other hand, histological assessment has the inherent limitation of only reflecting an isolated site, rather than whole bone changes (6). 3D micro CT analysis has been used to overcome these limitations to obtain conclusive research outcomes (1, 28-30). Although 3D Micro CT has been used by a few researchers to analyse mandibular bone (31, 32), it has not been used for analysis of maxillary bone changes due to the lack of method to extract the volume of interest (VOI) areas in maxilla. Therefore, this study was undertaken to compare maxillary and tibial bone morphometric parameter changes resulting from estrogen deficiency induced by ovariectomy. Micro CT and histological analysis were used to evaluate bone changes at different time points over a period from 8 to 20 weeks post-ovariectomy.

Materials and Methods

Animals

Forty-eight 3-month-old female Sprague-Dawley rats, weighing 232–267g, were obtained from an animal resource centre (SLAC Laboratory Animal Co. Ltd, Shanghai, China). The animals were randomly divided into two groups: an ovariectomized group (OVX, n=24) and Sham-operated group (SHAM, n=24). The ovariectomy operation was performed according to methods described in our previous study (33). Briefly, the ovaries of the rats were exteriorized safely after ligature was placed at the end of fallopian tube; for the SHAM group, the same size of fats tissue near the ovaries was removed. The muscle and skin were sutured in layers. Six rats per group at different time point were sacrificed at 8, 12, 16 and 20 weeks, after ovariectomy or sham operation. One tibia and one maxilla from each animal were randomly selected for Micro CT analyses, while the contralateral bones were prepared for histological analysis. All animal research protocols were approved by the Animal Care and Use Committee of Fujian Medical University and are similar to our previous studies (33). (Fig.1)

Micro CT evaluation

Bone histomorphometric parameters and the microarchitectural properties of maxilla and tibia were evaluated using a micro-CT system ((μ CT 40; Scanco Medical AG,

Bassersdorf, Switzerland)). The bones were scanned at an energy of 70 kV and intensity of 114 μ A, with 300 ms integration time, resulting in 16- μ m isotropic voxel size. For the scanned tibia, the volume of interest for evaluation of bone morphometric parameters was chosen over 200 slices, starting 25 slices distal from the growth plate. The trabecular bone compartment was determined using a semi-automatic algorithm.

For the posterior maxilla, the scanned area of interest included three molars. The volume of interest (VOI) region focused on the furcation areas of the first molar and second molars. Initially, a circle with 40 pixel (0.64 mm) diameter was selected at the most coronal aspect of the root furcation, and after a further 40 slices apically a circle was selected with 60 pixel (0.96 mm) diameter. A third circle with the same diameter was then selected after another 60 slices and eventually, the VOI was defined by morphing across the slices between these three circles, forming an irregular, conical cylinder. Trabecular bone volume fraction (BV/TV, %), trabecular thicknesses (Tb.Th.), trabecular number (Tb.N.), trabecular separation (Tb.Sp.), and connectivity density (Conn.Dens) were determined for VOI using the micro CT evaluation software SCANCO (Scanco Medical AG, Bassersdorf, Switzerland) provided with the micro-CT system (34). (Fig.2)

Histology

Samples for histological evaluation were fixed after sacrifice in 70% alcohol. Further

processing of the samples was carried out according to routine methods. Briefly, the samples were dehydrated in a series of graded alcohol, then embedded in methylmethacrylate (MMA) (Merck, Darmstadt, Germany) according to the manufacturer's instructions. Slices of 10 to 15µm thickness were obtained using an Exakt cutting- grinding system (EXAKT Apparatebau,. Norderstedt, Germany). Sections were stained using toluidine blue or Methylene Blue – Alizarin Red and scanned using Aperio microscope (Aperio, Vista, CA, USA). Trabecular bone volume fraction (BV/TV, %) at 12 weeks was analysed by the system's image analysis software (Aperio, Vista, CA, USA).

Statistical analysis

Data are expressed as means \pm standard deviations. One-Way ANOVA was used to compare body weights and identify significant differences between tibia and maxilla at different time points in the OVX and SHAM groups. p values of <0.05 were considered significant.

Results

Body Weight

Generally, ovariectomy resulted in weight gain. At baseline, there were no differences in weight between the two experimental groups. However, after ovariectomy, the body weights changed significantly. The weight of the animals from the OVX group was

higher compared with the SHAM group at all evaluated time points (8, 12, 16 and 20 weeks respectively) (Fig.3).

Micro CT Assessment

For the tibia, OVX rats had reduced quality trabecular bone structures compared with SHAM operated rats at both 8 and 12 weeks (Fig.4 a, b). After 8 weeks, BV/TV (Fig.5 a) was significantly decreased compared with the SHAM group. The same trends were seen for Tb.N (Fig.5 d) and Conn.Dens (Fig.5 e), as trabecular bone of the OVX group was significantly declined, compared with that of the SHAM group. For Tb.Sp (Fig.5 b), the OVX group achieved significantly higher values than the SHAM group, while no differences were found between the two groups for Tb.Th (Fig.5 c).

In the maxilla, significant changes in bone density only occurred after 12 weeks, in contrast to the tibia where these changes were already evident at 8 weeks. The 3D images of the first (Fig.6a, b) and second (Fig.6 c, d) molar furcation areas at 12 weeks showed more porous structure in the OVX group (Fig.6 a, c) compared with the SHAM group (Fig.6 b, d). Compared with the SHAM group, both the first and second molars of the OVX group showed significantly decreased BV/TV (Fig.7a, 8a) from 12 weeks, and these changes were sustained through 16 and 20 weeks. For Tb.Sp (Fig.7b, 8b), the ovariectomy caused significant increases in bone morphometric values for the OVX group compared with the SHAM group at 12, 16 and 20 weeks. For the other parameters (Tb.Th, Tb.N, Conn.dens), the changes were not always

consistent between the two molars at the same time points. For Tb.Th, at the first molar, the ovariectomy caused statistically significant reductions of trabecular numbers at 12, 16 and 20 weeks (Fig.7c), but for the second molar, significant changes were only observed at 16 and 20 weeks (Fig.8c). For Tb.N, there were significant differences at 12 and 16 weeks in the first molar (Fig.7d), but only at 12 and 20 weeks for the second molar (Fig.8d). For Conn.dens, the findings were more variable. At the first molar site, the OVX group had a higher value compared with the SHAM group at weeks 8 and 16 weeks (Fig.7e). These inconsistent changes were also measured at the second molar site, where OVX group had a statistically significant increase in Conn.dens at week 16 and 20 (Fig.8e). The detailed evaluation of micro CT results was in supplemental data Table 1-3.

Histological Assessment

The histology images of tibia at 8 weeks showed significantly more sparse trabecular bone in OVX rats compared with the sham group (Fig.4 c,d), which is consistent with the 3D micro CT results (Fig.4 a, b). In summary, these results provide evidence that bone loss due to estrogen deficiency induced by ovariectomy surgery affected long bone as early as 8 weeks.

The evaluation of the histology images from the maxilla showed that the trabecular bone was affected by the overiectomy operation at week 12, with the OVX group having increased bone marrow volume (Fig.9a) compared with the SHAM group

(Fig.9b), which was consistent with the micro CT's longitudinal sections (Fig.9c=OVX, 9d=SHAM) and the 3D micro CT results (Fig.6). The analysis of trabecular bone area showed higher values for the SHAM group compared to the OVX group (Fig.9e, $P<0.05$). The microscopic evaluation of histological sections highly supported the findings from micro CT.

Discussion

The impacts of osteoporosis on the dental health of patients are not clear-cut. However, the negative impacts on the dental health of patients undergoing certain treatments for osteoporosis are known. The ovariectomised rat is a frequently used model for osteoporosis recommended by the U.S. Food and Drug Administration (FDA) (35) owing to advantages including similar changes in bone metabolism during estrogen deficiency compared with humans (5), easy and safe handling and a low cost of acquisition (6). However, the question of whether the rat's maxillary and/or mandibular bone can be used to study osteoporotic bone loss compared with the routinely used long bones or vertebrae is still a controversial issue (36). In the present study, we examined the effects of ovariectomy induced estrogen deficiency on the bone of the posterior maxilla, with the aim of validating its suitability as a model for studying the effects of osteoporosis on oro-dental conditions and procedures.

Methods used for the analysis of bone density can be divided into destructive and non-destructive methods. Compared with the well-established method of

histomorphometry, the newer non-destructive micro CT method is based on building full three-dimensional structures of the sample (37). The use of this method effectively avoids potential variability by observers (38) and accounts for bone parameters varying within a given specimen (39). Dual energy X-ray absorptiometry (DEXA) is another method that is regularly used to investigate bone density. But due to the low resolution and the limitation of 2 dimensional imaging, DEXA is not able to determine microstructural parameters (21). Theoretically, the ideal way to analyse maxillary bone using micro CT would be to include the whole bone and exclude the tooth roots. However, this is very difficult to implement because of the irregular shape of maxilla and tooth roots, as well as the presence of the sinus and nose cavities. These difficulties may explain the lack of studies evaluating maxillary bone changes resulting from osteoporosis in the literature. The furcation area, which is entirely made up of trabecular bone, is an important site to reflect the impact of osteoporosis on bone quality. The furcation areas are also involved in periodontal disease and act as a recipient site in dental implant placement. Therefore, the furcation areas of the first molar and second molars were selected for micro CT analysis, assuming that any changes to the trabecular bone in the area would be representative of changes in the remainder of the maxilla. The third molar was not included because of the large variation of roots between animals and the difficulties to generate consistent and reproducible evaluation.

From our results, both animal weights and the trabecular bone content of the tibia in

the OVX group were significantly different at the first observation time point of 8 weeks. Ovariectomy caused accelerated food intake which resulted in body weight increase, which is consistent with other reports in the literatures (21). Ovariectomy also caused significant tibial trabecular bone loss in the OVX group compared with the SHAM group from 8 weeks. Bone volume fraction (BV/TV), Tb.N, and Conn.Dens were significantly decreased compared with the SHAM group. This meant that at 8 weeks, induction of the osteoporosis model in the tibia could be deemed as being successfully achieved, as has been described previously (40).

However, in maxilla, the decrease in bone density did not emerge until 12 weeks, as opposed to 8 weeks in the tibia. From 12 weeks in the maxillary groups, BV/TV showed a significant decrease and Tb.Sp increased significantly in the OVX group compared with the SHAM group. The furcation areas of the first molar and second molar in the OVX group showed more porous compared with the SHAM group. Histological analysis and micro CT results also showed the same trend. The apparent difference of osteoporotic effect on maxilla and tibia following ovariectomy can be explained by the different embryological origins and different ossification processes between the two anatomic locations (19). Additionally, the asynchronism may be explained by inherent genetic differences between bone of cranial origin and bone of non-cranial origin (17). Our research clearly demonstrated that an osteoporotic state was reached in the maxilla, albeit at a delayed rate concurrently, in the long bone.

Another interesting finding is that the parameters used for the analysis of bone tissue architecture did not reveal the same changes between tibia and maxilla. In the tibia, the trabecular bone thickness (Tb.Th) showed no obvious differences between the two groups. However, in the maxilla, OVX caused bone trabeculae to become significantly thinner than in the SHAM group and the differences did not emerge at the same time point in the two regions evaluated in the maxilla (between first and second molar furcation areas). Connectivity density (Conn.Dens) in the tibia of OVX animal decreased from 8 weeks, but in the maxilla, there was no regular pattern for either the first or second molar. We speculate that this could be due to the different endochondral and membranous bone formation between long bones and maxillar/mandibular bones (19). The complexity of the masticatory force distribution between the different teeth could also result in subtle structural differences between the first and second molars.

The maxilla is an irregularly shaped bone due to the presence of the sinus and nasal cavity in the molar area, which makes the micro CT analysis challenging, because it is almost impossible to acquire a standard reproducible shape of VOI for all specimens to be analysed. Before we chose the furcation areas for analysis, we tried to assess the entire maxilla, except for the teeth. But we found that either tissue from the VOI was incorrectly omitted, or it was otherwise very challenging to obtain a consistent shape between different rats. Consequently we selected the furcation area for the analysis. Initially we wanted to include the molar furcation areas from all three molars, but the

roots of the third molar have significantly different shapes between animals, so we only selected the first molar and second molar for our analysis. By choosing a conical cylindrical shape for our VOI in the furcation area, defined by three circles with diameters of 40, 60, and 60 pixels respectively, we were able to completely exclude the roots. However, it should be noted that this method may result in the exclusion of some trabecular bone from the analysis. While this represents a limitation of our research, it is positively comparable with limitations faced by other researchers who have previously attempted to identify the changes of mandibular bone as a result of osteoporosis, whether it was based on 2D X-ray (41-43) or 3D CT (44-46). All of these studies were challenged by the difficulty of acquiring a standard VOI for comparison between animals and between experimental groups. We believe that the creative method developed in this study for defining the VOI's in the maxilla may also be used for other applications in bones of irregular shape.

Conclusion

It appears that the trabecular bone compartment in the tibia is more sensitive than the maxilla to changes in estrogen levels as induced in rats by ovariectomy, demonstrating that the effects of estrogen deficiency on trabecular bone architecture are site-dependent and at least 3 months are required for the osteoporotic effects to be apparent in the posterior maxilla following rat OVX. A key outcome of this study is the establishment of a method to reproducibly define a standardised VOI in the

posterior maxilla for the evaluation of trabecular bone morphology, which may also
be used for bones with irregular shape.

References

1. Cooper C., and Melton L.J., 3rd. Epidemiology of osteoporosis. *Trends Endocrinol Metab* 3, 224, 1992.
2. Johnell O., and Kanis J.A. An estimate of the worldwide prevalence and disability associated with osteoporotic fractures. *Osteoporos Int* 17, 1726, 2006.
3. Augat P., Simon U., Liedert A., and Claes L. Mechanics and mechano-biology of fracture healing in normal and osteoporotic bone. *Osteoporos Int* 16 Suppl 2, S36, 2005.
4. Tarantino U., Cerocchi I., Scialdoni A., Saturnino L., Feola M., Celi M., Liuni F.M., Iolascon G., and Gasbarra E. Bone healing and osteoporosis. *Aging Clin Exp Res* 23, 62, 2011.
5. Kalu D.N. The ovariectomized rat model of postmenopausal bone loss. *Bone Miner* 15, 175, 1991.
6. Lelovas P.P., Xanthos T.T., Thoma S.E., Lyritis G.P., and Dontas I.A. The laboratory rat as an animal model for osteoporosis research. *Comp Med* 58, 424, 2008.
7. Passos J.S., Vianna M.I., Gomes-Filho I.S., Cruz S.S., Barreto M.L., Adan L., Rosing C.K., Cerqueira E.M., Trindade S.C., and Coelho J.M. Osteoporosis/osteopenia as an independent factor associated with periodontitis in postmenopausal women: a case-control study. *Osteoporos Int* 24, 1275, 2013.

-
8. Darcey J., Horner K., Walsh T., Southern H., Marjanovic E.J., and Devlin H. Tooth loss and osteoporosis: to assess the association between osteoporosis status and tooth number. *Br Dent J* 214, E10, 2013.
 9. Darcey J., Devlin H., Lai D., Walsh T., Southern H., Marjanovic E., and Horner K. An observational study to assess the association between osteoporosis and periodontal disease. *Br Dent J* 215, 617, 2013.
 10. Guiglia R., Di Fede O., Lo Russo L., Sprini D., Rini G.B., and Campisi G. Osteoporosis, jawbones and periodontal disease. *Med Oral Patol Oral Cir Bucal*. 18, e93, 2013.
 11. Yoshihara A., Seida Y., Hanada N., Nakashima K., and Miyazaki H. The relationship between bone mineral density and the number of remaining teeth in community-dwelling older adults. *J Oral Rehabil* 32, 735, 2005.
 12. Nicopoulou-Karayianni K., Tzoutzoukos P., Mitsea A., Karayiannis A., Tsiklakis K., Jacobs R., Lindh C., van der Stelt P., Allen P., Graham J., Horner K., Devlin H., Pavitt S., and Yuan J. Tooth loss and osteoporosis: the OSTEODENT Study. *J Clin Periodontol* 36, 190, 2009.
 13. von Wöhrn N., and Kollerup G. Symptomatic osteoporosis: a risk factor for residual ridge reduction of the jaws. *J Prosthet Dent* 67, 656, 1992.
 14. Jonasson G., and Kiliaridis S. Changes in the bucco-lingual thickness of the mandibular alveolar process and skeletal bone mineral density in dentate women: a 5-yr prospective study. *Eur J Oral Sci* 113, 114, 2005.

-
15. Teofilo J.M., Azevedo A.C., Petenusci S.O., Mazaro R., and Lamano-Carvalho T.L. Comparison between two experimental protocols to promote osteoporosis in the maxilla and proximal tibia of female rats. *Pesqui Odontol Bras* 17, 302, 2003.
 16. Olsen B.R., Reginato A.M., and Wang W. Bone development. *Annu Rev Cell Dev Biol* 16, 191, 2000.
 17. Rawlinson S.C., McKay I.J., Ghuman M., Wellmann C., Ryan P., Prajane S., Zaman G., Hughes F.J., and Kingsmill V.J. Adult rat bones maintain distinct regionalized expression of markers associated with their development. *PLoS One* 4, e8358, 2009.
 18. Ishihara A., Sasaki T., Debari K., Furuya R., Kawawa T., Ramamurthy N.S., and Golub L.M. Effects of ovariectomy on bone morphology in maxillae of mature rats. *J Electron Microsc (Tokyo)* 48, 465, 1999.
 19. Mavropoulos A., Rizzoli R., and Ammann P. Different responsiveness of alveolar and tibial bone to bone loss stimuli. *J Bone Miner Res* 22, 403, 2007.
 20. Prado R.F., Silveira V.A., Rocha R.F., Vasconcellos L.M., and Carvalho Y.R. Effects of experimental osteoporosis and low calcium intake on postextraction sockets of rats. *Int J Exp Pathol* 93, 139, 2012.
 21. Kuroda S., Mukohyama H., Kondo H., Aoki K., Ohya K., Ohyama T., and Kasugai S. Bone mineral density of the mandible in ovariectomized rats: analyses using dual energy X-ray absorptiometry and peripheral quantitative computed tomography. *Oral Dis* 9, 24, 2003.

-
22. Westerlind K.C., Wronski T.J., Ritman E.L., Luo Z.P., An K.N., Bell N.H., and Turner R.T. Estrogen regulates the rate of bone turnover but bone balance in ovariectomized rats is modulated by prevailing mechanical strain. *Proc Natl Acad Sci U S A* 94, 4199, 1997.
23. Hohlweg-Majert B., Schmelzeisen R., Pfeiffer B.M., and Schneider E. Significance of osteoporosis in craniomaxillofacial surgery: a review of the literature. *Osteoporos Int* 17, 167, 2006.
24. Yang J., Pham S., and Crabbe D. Effects of oestrogen deficiency on rat mandibular and tibial microarchitecture. *Dentomaxillofac Radiol* 32, 247, 2003.
25. Ejiri S., Tanaka M., Watanabe N., Anwar R.B., Yamashita E., Yamada K., and Ikegame M. Estrogen deficiency and its effect on the jaw bones. *J Bone Miner Metab* 26, 409, 2008.
26. Mavropoulos A., Kiliaridis S., Rizzoli R., and Ammann P. Normal masticatory function partially protects the rat mandibular bone from estrogen-deficiency induced osteoporosis. *J Biomech* 2014.
27. Wong W.W., Hergenroeder A.C., Stuff J.E., Butte N.F., Smith E.O.B., and Ellis K.J. Evaluating body fat in girls and female adolescents: advantages and disadvantages of dual-energy X-ray absorptiometry. *Am J Clin Nutr* 76, 384, 2002.
28. Bernhardt R., van den Dolder J., Bierbaum S., Beutner R., Scharnweber D., Jansen J., Beckmann F., and Worch H. Osteoconductive modifications of Ti-implants in a goat defect model: characterization of bone growth with SR μ CT and histology.

Biomaterials 26, 3009, 2005.

29. Gasser J.A., Ingold P., Grosios K., Laib A., Hammerle S., and Koller B. Noninvasive monitoring of changes in structural cancellous bone parameters with a novel prototype micro-CT. *J Bone Miner Metab* 23 Suppl, 90, 2005.

30. Rawlinson A., Elcock C., Cheung A., Al-Buhairi A., Khanna S., Walsh T.F., and Ellwood R.P. An in-vitro and in-vivo methodology study of alveolar bone measurement using extra-oral radiographic alignment apparatus, Image Pro-Plus software and a subtraction programme. *J Dent* 33, 781, 2005.

31. Tanaka M., Kohno S., and Ejiri S. Effects of ovariectomy on trabecular structures of rat alveolar bone. *Clin Calcium* 13, 604, 2003.

32. Binte Anwar R., Tanaka M., Kohno S., Ikegame M., Watanabe N., Nowazesh Ali M., and Ejiri S. Relationship between porotic changes in alveolar bone and spinal osteoporosis. *J Dent Res* 86, 52, 2007.

33. Hua Y., Nackaerts O., Duyck J., Maes F., and Jacobs R. Bone quality assessment based on cone beam computed tomography imaging. *Clin Oral Implants Res* 20, 767, 2009.

34. Bouxsein M.L., Boyd S.K., Christiansen B.A., Guldberg R.E., Jepsen K.J., and Müller R. Guidelines for assessment of bone microstructure in rodents using micro-computed tomography. *JBone Miner Res* 25, 1468, 2010.

35. Thompson D.D., Simmons H.A., Pirie C.M., and Ke H.Z. FDA Guidelines and animal models for osteoporosis. *Bone* 17, 125S, 1995.

-
36. Dervis E. Oral implications of osteoporosis. *Oral Surg Oral Med Oral Pathol Oral Radiol Endod* 100, 349, 2005.
37. Jiang Y., Zhao J., Liao E.Y., Dai R.C., Wu X.P., and Genant H.K. Application of micro-CT assessment of 3-D bone microstructure in preclinical and clinical studies. *J Bone Miner Metab* 23 Suppl, 122, 2005.
38. Podenphant J., Gotfredsen A., Nilas L., Norgard H., Braendstrup O., and Christiansen C. Iliac crest biopsy: an investigation on certain aspects of precision and accuracy. *Bone Miner* 1, 279, 1986.
39. Parisien M.V., McMahon D., Pushparaj N., and Dempster D.W. Trabecular architecture in iliac crest bone biopsies: infra-individual variability in structural parameters and changes with age. *Bone* 9, 289, 1988.
40. Du Z.B., Chen J., Yan F.H., and Xiao Y. Effects of Simvastatin on bone healing around titanium implants in osteoporotic rats. *Clin Oral Implants Res* 20, 145, 2009.
41. Goes P., Lima A., Melo I.M., Rêgo R., and Lima V. Effect of Atorvastatin in radiographic density on alveolar bone loss in wistar rats. *Braz Dent J* 21, 193, 2010.
42. Anbinder A.L., Prado F.d.A., Prado M.d.A., Balducci I., and Rocha R.F.d. The influence of ovariectomy, simvastatin and sodium alendronate on alveolar bone in rats. *Braz Oral Res* 21, 247, 2007.
43. Jacobs R., Ghyselen J., Koninckx P., and Steenberghe D. Long-term bone mass evaluation of mandible and lumbar spine in a group of women receiving hormone replacement therapy. *Eur J Oral Sci* 104, 10, 1996.

-
44. Soardi C.M., Zaffe D., Motroni A., and Wang H.L. Quantitative Comparison of Cone Beam Computed Tomography and Microradiography in the Evaluation of Bone Density after Maxillary Sinus Augmentation: A Preliminary Study. Clin Implant Dent Relat Res doi: 10.1111/cid.12016. [Epub ahead of print] 2012.
45. Parsa A., Ibrahim N., Hassan B., Motroni A., van der Stelt P., and Wismeijer D. Reliability of voxel gray values in cone beam computed tomography for preoperative implant planning assessment. Int J Oral Maxillofac Implants 27, 1438, 2011.
46. Hua Y., Nackaerts O., Duyck J., Maes F., and Jacobs R. Bone quality assessment based on cone beam computed tomography imaging. Clin Oral Implants Res 20, 767, 2009.

Legends:

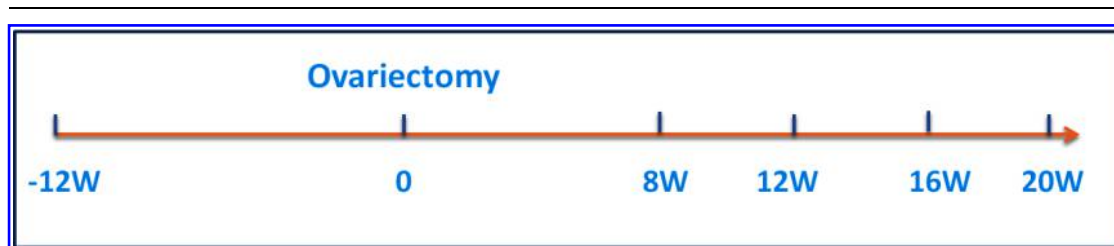

Figure 1: The research timeline.

Animals were subjected to ovariectomy or sham surgery at the age of 12 weeks and sacrificed at 8, 12 16 or 20 weeks after surgery.

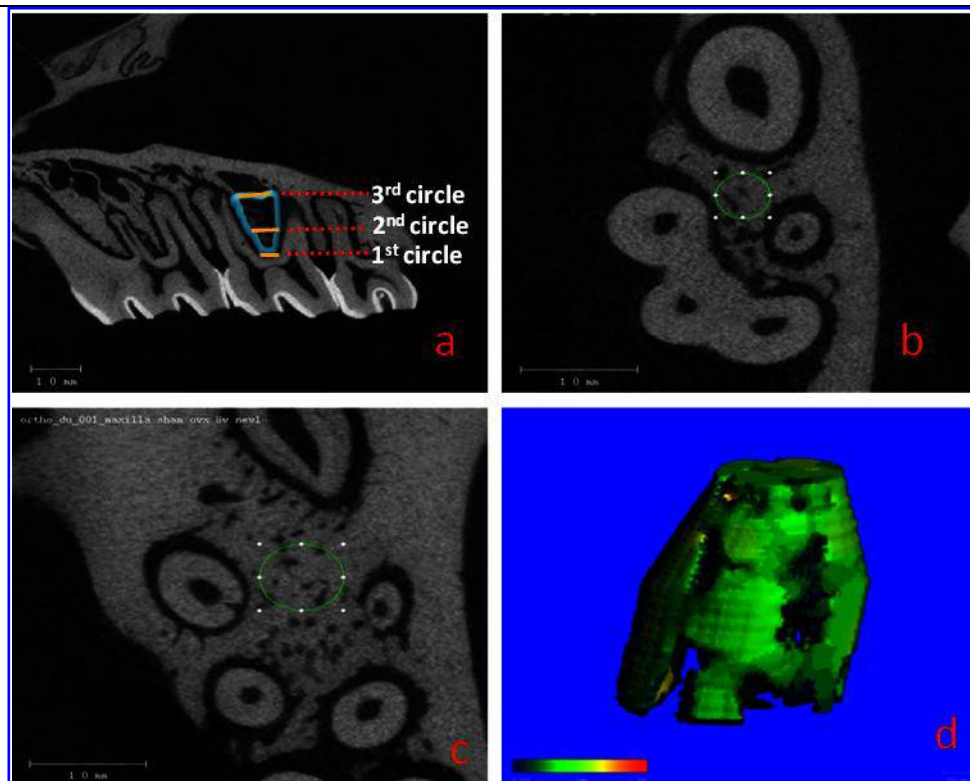

Figure 2: (a) shows the definition of VOI from microCT scans; (b) shows first (1st) circle with 40 pixel diameter from the beginning of furcation area underneath the molar (first circle); (c) shows second circle (2nd circle) with 60 pixel diameter after 40 sections from the first circle in furcation area; (d) is the trabecular bone fraction underneath this molar after the slices between these circles were morphed, resulting in an irregular, conical cylinder as VOI .

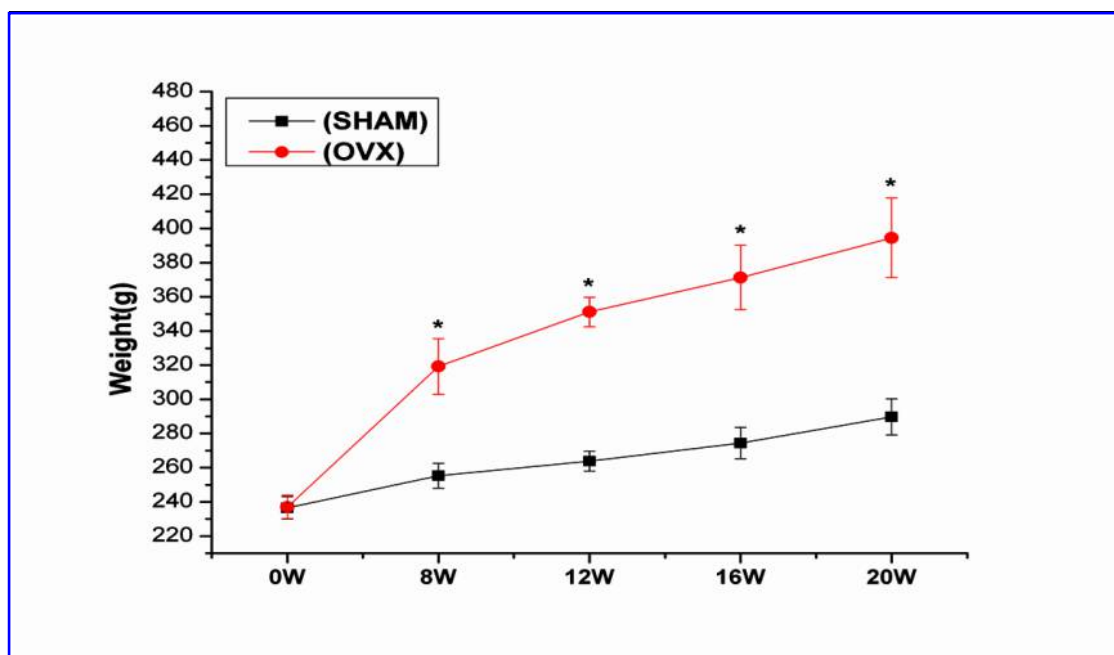

Figure 3: Analysis of body weights showed significantly higher body weights in OVX treated rats from 8 weeks throughout entire experimentation period.

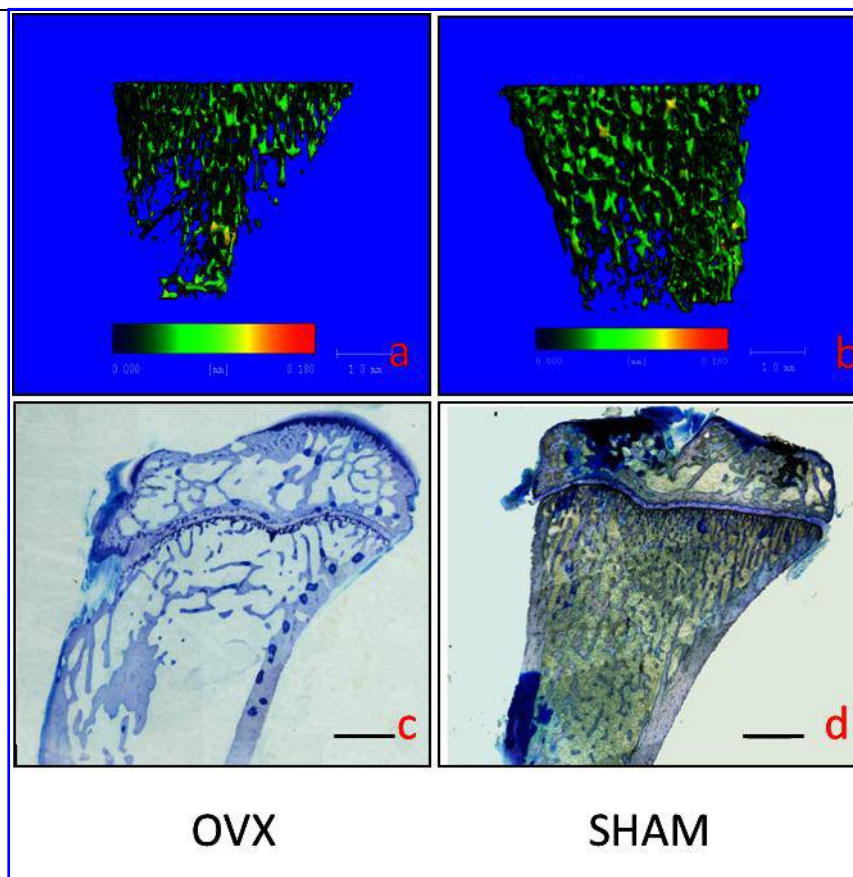

Figure 4: 3D micro CT (a, b) and histology images (c, d) of tibia at 8 weeks. Compared with SHAM group (b, d), OVX treated rats (a, c) had significantly less trabecular bone. Rats' trabecular bone of tibia has significantly decreased (Scale bar=1mm).

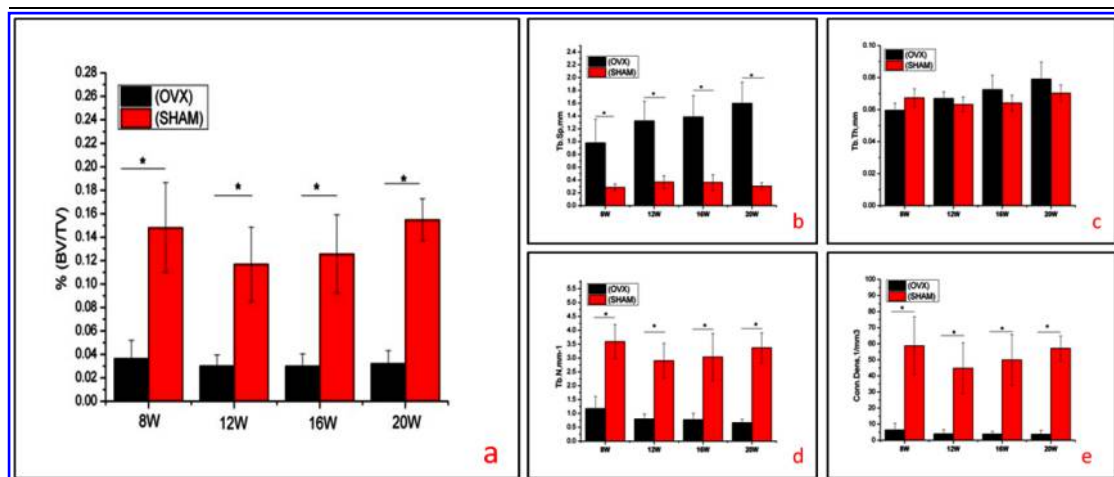

Figure 5: Micro CT results of tibia showed significant differences from 8 weeks for the parameters BV/TV (a), TbSp. (b), Tb.N.(d), and Conn.dens (e), but no differences could be determined for the parameter Tb.Th. (c)

Figure 6: 3D micro CT images of the first molar (a, b) and second molar (c, d). Compared with SHAM group (b, d), the bone in OVX group (a, c) is more porous at 12 weeks.

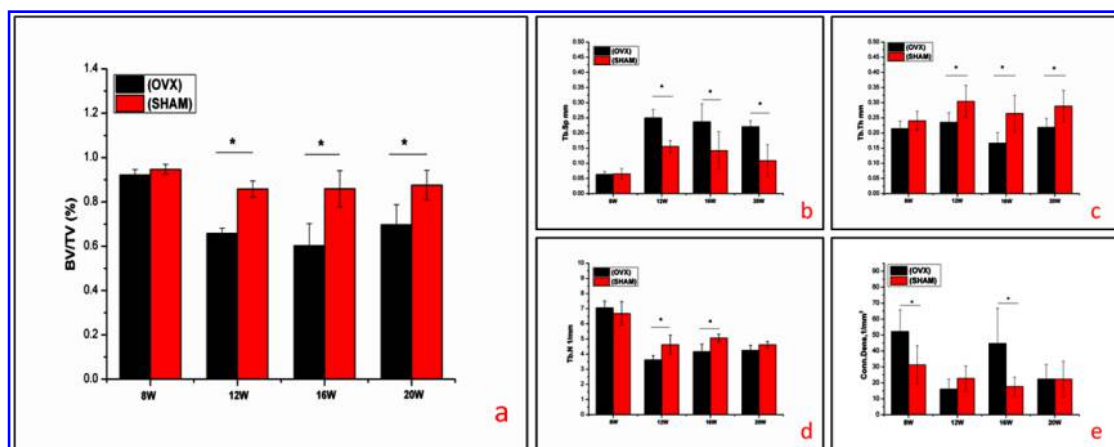

Figure 7: Micro CT results of first molar showed significant differences from 12 weeks for the parameters BV/TV (a), Tb.Sp (b), Tb.Th (c) and Tb.N (d). However, for the parameter Conn.Dens (e), the differences between the two experimental groups were not consistent across the examined time points. Note the difference between the results for Tb.Th (c) between the maxilla here and the tibia (Fig.4c).

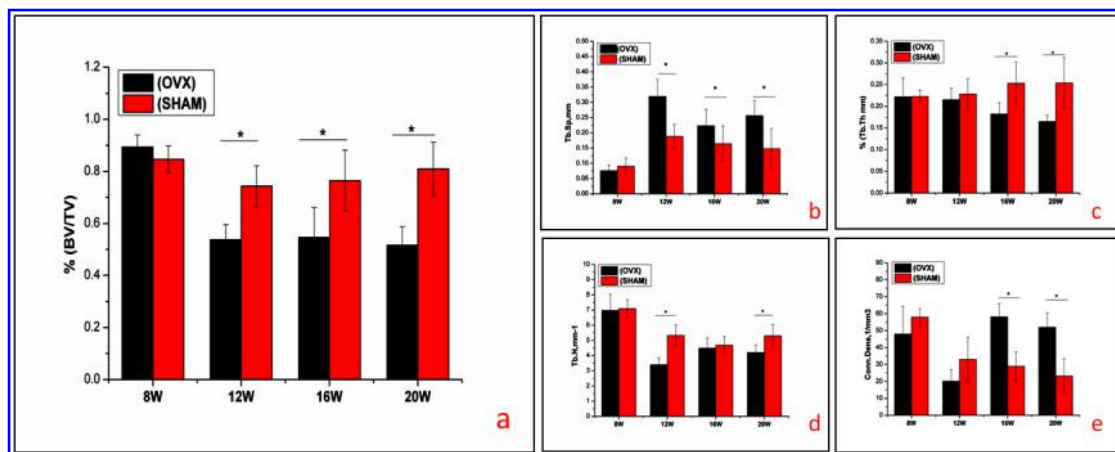

Figure 8: Micro CT results of second molar showed significant differences between the groups for the parameters BV/TV, Tb.Sp, and Tb.N. from 12 weeks after surgery. For Tn.Th, the difference between the groups was statistically significant from 16 weeks. Also for the parameter Conn.Dens, the differences between the two experimental groups were not consistent across the examined time points. Note the difference of index Tb.Th compared with tibia (Fig.4c).

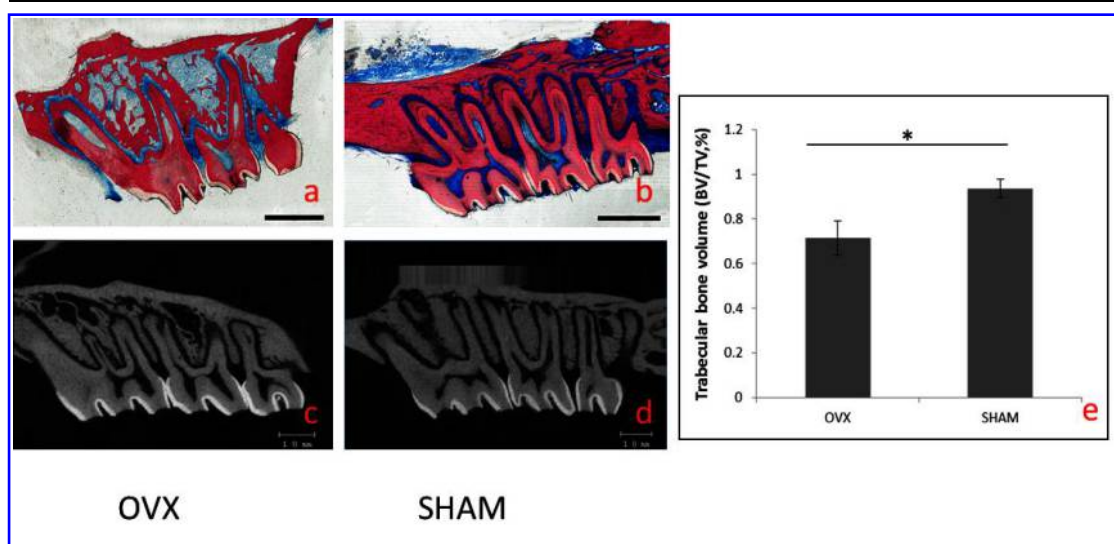

Figure 9: Histology images (a, b) and micro CT longitudinal sections (c, d) of Maxilla at 12 weeks showed similar changes. Compared with SHAM group, OVX group has been significantly lower bone volume ($P < 0.05$), with less trabecular bone and more bone marrow (e). (Scale bar=2mm)

	OVX					SHAM				
	BV/TV (%)	Tb.Th (mm)	Tb.Sp (mm)	Tb.N (mm ⁻¹)	Conn.Dens	BV/TV (%)	Tb.Th (mm)	Tb.Sp (mm)	Tb.N	Conn.Dens
				(1/mm ³)					(mm ⁻¹)	(1/mm ³)
8W	0.036±0.060 [*]	0.060±0.004	0.980±0.368 [*]	1.174±0.439 [*]	6.413±4.126 [*]	0.148±0.038	0.067±0.006	0.284±0.054	3.592±0.611	58.787±17.926
12W	0.031±0.010 [*]	0.067±0.004	1.324±0.307 [*]	0.801±0.178 [*]	3.970±2.668 [*]	0.117±0.032	0.063±0.005	0.368±0.098	2.903±0.620	44.853±15.711
16W	0.030±0.010 [*]	0.073±0.009	1.385±0.331 [*]	0.776±0.228 [*]	3.849±1.741 [*]	0.126±0.033	0.064±0.005	0.362±0.121	3.036±0.847	50.022±15.735
20W	0.032±0.011 [*]	0.079±0.011	1.598±0.330 [*]	0.667±0.118 [*]	3.782±2.359 [*]	0.155±0.018	0.070±0.005	0.305±0.053	3.368±0.538	57.221±7.618

Table 1. Micro CT results of tibia: Micro CT results of tibia showed significant differences from 8 weeks between OVX and SHAM for the parameters BV/TV , TbSp. , Tb.N., and Conn.dens separately. (* P< 0.05)

	OVX					SHAM				
	BV/TV (%)	Tb.Th (mm)	Tb.Sp (mm)	Tb.N (mm ⁻¹)	Conn.Dens	BV/TV (%)	Tb.Th (mm)	Tb.Sp (mm)	Tb.N	Conn.Dens
					(1/mm ³)				(mm ⁻¹)	(1/mm ³)
8W	0.921±0.024	0.214±0.025	0.063±0.009	7.057±0.447	52.219±13.486	0.947±0.02	0.241±0.03	0.065±0.01	6.681±0.77	31.317±11.95
					*	3	1	8	6	8
12W	0.658±0.024	0.235±0.032	0.250±0.027	3.625±0.277	16.051±6.246	0.867±0.038	0.272±0.02	0.131±0.02	5.160±0.48	21.449±8.023
	*	*	*	*			8	7	3	
16W	0.602±0.100	0.166±0.035	0.237±0.059	4.163±0.492	44.745±22.034	0.817±0.10	0.250±0.04	0.172±0.06	4.790±0.48	17.649±5.835
	*	*	*	*	*	6	5	8	6	
20W	0.672±0.082	0.209±0.024	0.220±0.022	4.296±0.357	22.343±9.126	0.798±0.09	0.257±0.03	0.172±0.06	4.363±0.46	22.331±11.117
	*	*	*			8	4	9	7	

Table 2. Micro CT results of first molar: Micro CT results of first molar showed significant differences from 12 weeks between OVX and SHAM for the parameters BV/TV , Tb.Sp , Tb.Th and Tb.N . (* $P < 0.05$) Note the difference between the results for Tb.Th between the maxilla here and the tibia (table 1).

	OVX					SHAM				
	BV/TV (%)	Tb.Th (mm)	Tb.Sp (mm)	Tb.N (mm ⁻¹)	Conn.Dens	BV/TV (%)	Tb.Th (mm)	Tb.Sp (mm)	Tb.N	Conn.Dens
				(1/mm ³)					(mm ⁻¹)	(1/mm ³)
8W	0.894±0.046	0.223±0.014	0.076±0.018	6.977±1.063	47.969±16.390	0.847±0.051	0.215±0.026	0.090±0.027	7.099±0.583	57.912±4.937
12W	0.539±0.057 [*]	0.215±0.026	0.319±0.056 [*]	3.393±0.446 [*]	20.077±6.906	0.724±0.063	0.228±0.035	0.188±0.040	5.330±0.696	32.967±13.171
16W	0.547±0.114 [*]	0.182±0.026 [*]	0.223±0.053 [*]	4.498±0.653	58.075±7.955 [*]	0.971±0.765	0.253±0.049	0.164±0.058	4.683±0.579	28.934±9.401
20W	0.517±0.712 [*]	0.165±0.015 [*]	0.256±0.050 [*]	4.206±0.509 [*]	51.926±8.467 [*]	0.810±0.103	0.254±0.058	0.148±0.066	5.303±0.758	23.155±10.145

Table 3. Micro CT results of second molar: Micro CT results of second molar showed significant differences between OVX and SHAM for the parameters BV/TV, Tb.Sp, and Tb.N. from 12 weeks after surgery. For Tn.Th , the difference between the groups was statistically significant from 16 weeks.

Note the difference of index Tb.Th compared with tibia (table 1). (* P< 0.05).

