

**Case Study****TREATMENT OF BURN SCAR CONTRACTURE WITH AGNIKARMA: A CASE REPORT****Mahesh Kumar**

Assistant Professor, Department of Shalya Tantra, Ch.Brahm Prakash Ayurved Charak Sansthan, Khera Dabar, New Delhi, India.

KEYWORDS: *Agnikarma*,
Ayurveda, Burn contracture,
Dahakarma, Heat therapy.**ABSTRACT**

The burn scar and contracture cases are highly common. The burn scar is inevitable even after best effort and contracture is common complication after burn which restrict the movement of injured area. The healed burn scar cases lead to varying degrees of functional and aesthetic components. Many treatment modalities are available for their treatment. The occupational therapy, physiotherapy and surgical release of burn contracture are in practice but not cured easily. Ayurveda have different treatment modality for the treatment of wound and their complications one of them is *Agnikarma*. The *Agnikarma* is simply intentional therapeutic heat burn therapy and is in practice to reduce the *Stabdhta* (stiffness) in disease condition. The *Agnikarma* is indicated in diseases caused by *Vata* and *Kapha doshas*. The purpose of case report is to show the role of *Agnikarma* in releasing burn contracture and to make painless hand movement. The traditional *Bindu* type linear *Agnikarma* with the help of *Tamra shalaka* (copper rod) performed at the stiffness site followed by *Ghrithkumari* (*Aloevera* Linn.) paste and *Yastimadhu* (*Glycirriza glabra* Linn.) powder application. The *Agnikarma* have effect in loosening and releasing of burn contracture. Finally, the patient got benefited.

Address for correspondence*Dr Mahesh Kumar**Assistant Professor,
Department of Shalya Tantra,
Ch.Brahm Prakash Ayurved
Charak Sansthan, Khera Dabar,
New Delhi, India.

Email:

drmkguptabhu@gmail.com

Mobile: 08287794020

INTRODUCTION

The Ayurveda have description of various preventive, conservative, surgical and parasurgical methods to promote health and cure the diseases^[1,2,3] The parasurgical procedures include *Agnikarma*, a type of heat therapy (thermotherapy).^[4,5] The *Agnikarma* broadly described by Sushruta in a separate chapter and in whole text.^[6] Charak, Vagbhatta and later on writers also mentioned the scope and importance of *Agnikarma* (*Dagdhakarma* or *Dahakarma*).^[7,8] The *Agnikarma* is intentional therapeutic heat burn therapy (ITHBT), indicated in diseases of *Vataja* and *Kaphaja* origin^[9]. The *Stambha* (stricture, contracture) can be managed with the help of heat of therapeutic burn. It is helpful in loosening the contracture and easing the movement.

The burn is a type of *Aagantuja* injury that affects the skin, muscle, tendon etc. The moist burn is due to heat from hot water or oil.^[10] Depending on severity of burn, the various nominal to life

threatening and late complication seen in burn cases.^[11] The burn may causes bone and joint problems, scars, shortening and tightening of skin, muscles, tendons (contracture). Each burn scar contractures causes general problem of quite debilitating and interfering with a patient's daily functional activities. The skin tightening in contracture occurs when second or third degree burn happens. The surrounding skin pulls together and contracted mediated by myofibroblasts. These problems runs lifelong and causes difficulty in movement. Many muscle relaxants drugs, local applicant drugs and procedure adopted to cure it^[12]. But still no satisfactory result seems. Ayurveda also have role in treating the condition with *Agnikarma*^[13].

Case Report

A 26-year-old female patient complains of movement restriction, mild pain and itching at dorsal site of right hand in the last eighteen months.

Patient has no history of diabetes mellitus, tuberculosis and hypertension. Patient has history of epilepsy in the past four year and last episodic attack happen in December 2016. The patient also has significant history of burn (scald) locally before eighteen months. The accidental hot liquid (moist burn, refined oil) burn at right hand occurs during cooking act in a festival. After taking first aid treatment it converted in contracture at right hand site. The colour of hand skin changes into whitish, blackish, spotted with hard band like contracture of approximate ten-centimetre length. The patient feels difficulty in hand movement, itching and pain at local site. Previously the patient took treatment from many health centres but not cured. Then patient attended the Shalya OPD for consultation and treatment. After proper history and examination, patient finally plan for local site *Agnikarma* (ITHBT, intentional therapeutic heat burns therapy) with Ayurvedic drugs.

Treatment Plan

The treatment modality adopted is local *Agnikarma* by copper made *Agnikarma shalaka* and Ayurvedic medicine. The first sitting of *Agnikarma*

was done on 8th January 2019. The total eight sitting of *Agnikarma* performed in approximate seven days interval after each sitting. The *Kaishore Guggulu* two tablet (500 mg each tablet) twice a day with lukewarm water and *Jaatyadi tail* for local application three time in a day was advised.^[14,15] The cleaning of local part by *Dashmool kwatha* (decoction of *Dashmoola* drug) and aseptic precautions taken before therapy. The *Agnikarma* was done with the help of copper *Shalaka* at weekly interval. The *Bindu* type *Agnikarma* made and after that fresh *Ghrithkumari* (*Aloe vera* Linn.) gel and *Yastimadhu* (*Glycyrrhiza glabra* Linn.) powder applied^[16]. Soft bandaging was done after procedure with precautionary advice to protect it from soak and trauma up to 24 hours. After that dressing was removed and advised to use the *Jaatyadi tail* thrice in a day.

Time line

The timeline of the case with duration and particular intervention placed at Annexure Table 1.

Table 1: Timeline of events

Duration	Particular and intervention
July 2017	The burn by warm oil happened at home. Patient takes first aid treatment at their home. Later the burn contracture developed
08 January 2019	First time came in OPD for consultation First sitting of <i>Agnikarma</i> done
17 January 2019	2 nd sitting of <i>Agnikarma</i>
25 January 2019	3 rd sitting of <i>Agnikarma</i>
01 February 2019	4 th sitting of <i>Agnikarma</i>
08 February 2019	5 th sitting of <i>Agnikarma</i>
15 February 2019	6 th sitting of <i>Agnikarma</i>
22 February 2019	7 th sitting of <i>Agnikarma</i>
12 March 2019	8 th sitting of <i>Agnikarma</i>
23 April 2019	First Follow up care
09 May 2019	Second Follow up care

Outcome: After therapy the painless restriction free hand movement achieved. The patient has no complain of itching. The stricture softens but the scar of scald burns still present. The same benefits also seen in follow up period. The detail of outcome measure and follow up placed at Annexure Table 2.

Table 2: Outcome measure and follow up

Sign & symptoms	Before therapy	After therapy	In follow up (after 42 days)
Pain	Present	No	No
Hand movement	Restricted	Free movement	Free movement
Itching	Present	No	No
Stricture	Present	No	No
Scar	Present	Present	Present

Figure 1: Burn scar contracture before, during and after *Agnikarma*



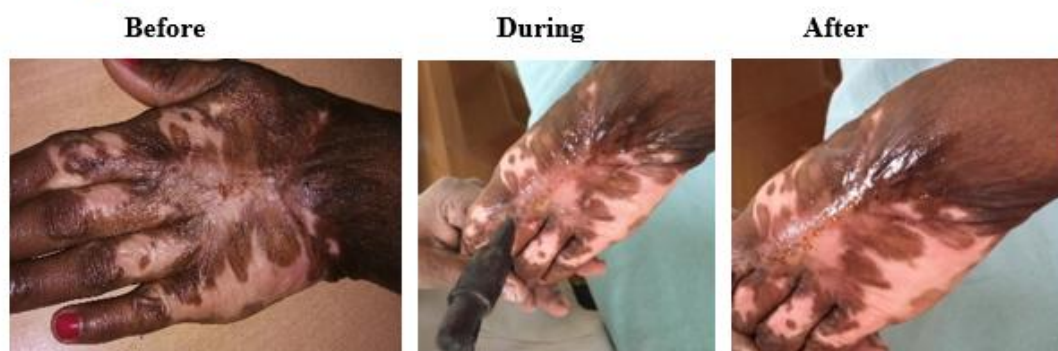

Result and Discussion

In each sitting of *Agnikarma* the burn contracture starts peeling off, going to become soft and gradually start constraint free movement. Initially some spots of *Agnikarma* were seen at procedure site but lastly the spots faded. The whitish patches of earlier scald burn still present. The burn contracture releases gradually. The repeated *Agnikarma* results in painless free hand movement without restriction. The image of consequence events are listed in figure number 1. The deeper burns (2nd degree deep dermal and full thickness) heal by scarring.^[17] This causes local restriction of movement. The facts favouring in treating the burn contracture with the help of *Agnikarma* are mentioned below.

The *Agnikarma* have its historical journey and described in heads of parasurgical procedure in ancient Ayurvedic text. It is indicated in *Karkashsthir-prithu-kathin* (rough-firm-thick-hard ones) type of conditions in context of *Arsha (pile)*.^[18] Simply the *Agnikarma* is a therapeutic heat burn therapy means that a type of heat therapy, which helps in releasing contracture. The action on muscle is that the heat provides the extensibility of collagen fibres so muscle contracture decreased.

The *Agnikarma* was able to reduce the *Stambha* with the help of *Agni*.^[19,20] It burns the unwanted fibrosed tissue, so release the contracture gradually in their consecutive sittings. The pain and itching at local site reduced after loosening in contracture.

The *Kaishore guggulu* act as *Vrana* (wound) healer and complexion promoter.^[21] The *Jaatyadi tail* used as a *Vrana ropaka* (wound healer) in *Dagdha* (burn).^[22] The lubricating nature of oil subsiding pain and ease hand movement. The application of *Ghrithkumari* paste after *Agnikarma* acts as a cooling agent, as it has quality of *Guru* (heaviness), *Snigdha* (unctuousness), *Picchila* (sliminess), *Tikta rasa* (bitter taste), *Katu vipaak* (pungent post digestion effect), *Sheet veerya* (cold potency). The *Yastimadhu* (*Glycirriza glabra* Linn.)

have quality of *Guru* (heaviness), *Snigdha* (unctuousness), *Madhur* (sweet) *Sheet* (cold). The *Yastimadhu* have merits of *Varnya* (complexion promoters) and *Ropaka* (wound healing), so it is useful in soothing of *Dagdha vrana* (burn wound) after *Agnikarma*.^[23]

CONCLUSION

The sufferer of burn complication (burn contracture) is commonly seen in society. The *Agnikarma* is a traditional treatment method and is helpful in treating such condition. The patient was finally cured and able to perform normal routine work. The Ayurvedic parasurgical treatment modalities along with medication may able to face such challenges and strengthening the science.

REFERENCES

1. Tripathi Brahmanand, editor, Charak Chandrika Hindi commentary on Charak Samhita, Sutrasthana; chapter 5,6,7,8, all verse, Reprint edition 2003. Varanasi: Chaukhambha Surbharti Prakashan: p- 101-206.
2. Shastri Ambikadatta, editor, Ayurveda Tattava sandeepika Hindi commentary on Sushruta Samhita (part I), Sutrasthana: Ashtavidhashastra karma adhyaya; chapter 25, verse 1-46), 2005 edition, Varanasi: Chaukhambha Sanskrit Sansthan: p-103-107. reprint edition 2005
3. Shastri Ambikadatta, editor, Ayurveda Tattava sandeepika Hindi commentary on Sushruta Samhita (part I), Sutrasthana: Shastrava Charaneeya adhyaya; chapter 08, verse 15-18), reprint edition 2005, Varanasi: Chaukhambha Sanskrit Sansthan: p-29.
4. Mahanta V.D., A practical hand book on Ayurveda parasurgical methods, chapter 8, first edition, Vyasdev M: 2014. p- 107-118.
5. Thermotherapy. Physiopedia. 4 Aug 2019, 23:20 UTC. 12 Apr 2020, 14:01 <https://www.physiopedia.com/index.php?title=Thermotherapy&oldid=218362>.
6. Shastri Ambikadatta, editor, Ayurveda Tattava sandeepika Hindi commentary on Sushruta

- Samhita (part I), Sutrasthana: Agnikarma vidhi adhyaya; chapter 12, verse 1-38), 2005 edition, Varanasi: Chaukhambha Sanskrit Sansthan : p-38-42. reprint edition 2005
7. Tripathi Brahmanand, editor, Charak Chandrika Hindi commentary on Charak Samhita, Chikitsa sthana; Yajjahapurushheeya adhyaya: chapter 25, verse 101-106, reprint edition 2003, Varanasi: Chaukhambha Surbharti Prakashan: p-858.
 8. Tripathi Ravidatta, editor, Saroj hindi commentary of Astanga Samgraha, Sutrasthana; Agnikarmavidhi adhyaya: chapter 40, verse 1-40, 5th edition, Reprint 2001: Chaukhambha Sanskrit Pratisthaan: 2001. p- 666-671.
 9. Pandey M, Shukla M. Agni karma intentional systematic therapeutic burns. BMJ Case Rep. 2010; 10:2009-2354. Last assess on 22-05-2020 7.30 AM.
 10. Evers LH, Bhavsar D, Mailänder P. The biology of burn injury. Exp Dermatol. 2010;19(9):777-783. Last assess on 22-05-2020 7.35 AM.
 11. Masood R, Wain Z, Tariq R, Ullah M, Bashir I. Burn Cases, Their Management and Complications: A Review. ICPJ. 2016, 5(12): 103-105.
 12. Atiyeh, B.S., Gunn, S.W. & Hayek, S.N. State of the Art in Burn Treatment. World J. Surg. 2005; 29:131-148.
 13. Kumar Mahesh & Singh Lakshman. Application of Agnikarma in surgical practices (book), chapter six (Agnikarma: indication & contraindication), first edition, Varanasi: Chaukhambha Orientalia; 2017, p- 36-44.
 14. Amit Lather et.al. An Ayurvedic Polyherbal Formulation Kaishore Guggulu: A Review, International Journal of Pharmaceutical & Biological Archives 2011; 2(1):497-503.
 15. Shailaian Sunita et.al, Wound healing efficacy of Jatyadi Taila: In vivo evaluation in rat using excision wound model, Journal of Ethnopharmacology 2011; 138(1): 99-104 last assess on 20 May 2020 9 AM.
 16. Kumar Mahesh & Singh Lakshman. Application of Agnikarma in surgical practices (book), chapter 7 (Procedure of Agnikarma), first edition, Varanasi: Chaukhambha Orientalia; 2017. p- 60.
 17. Goel A, Shrivastava P. Post-burn scars and scar contractures. Indian J Plast Surg. 2010 Sep; 43 (Suppl):S63-71. doi: 10.4103/0970-0358.70724.
 18. Shastri Ambikadatta, editor, Ayurveda Tattava sandeepika hindi commentary on Sushruta Samhita (part I), Chikitsa sthana: Arsha chikitsa adhyaya; chapter 05, verse 3), 2005 edition, Varanasi: Chaukhambha Sanskrit Sansthan: p-35.
 19. Tripathi Brahmanand, editor, Charak Chandrika Hindi commentary on Charak Samhita, Sutrasthana; Yajjahapurushheeya adhyaya: chapter 25, verse 40, 2003 edition, Varanasi: Chaukhambha Surbharti Prakashan: reprint edition 2003. P. 454.
 20. Tripathi Ravidatta, editor, Saroj Hindi commentary of Astanga Samgraha, Sutrasthana; Agrysamgraha adhyaya: chapter 13, verse 3, 5th edition, Delhi: Chaukhambha Sanskrit Pratisthaan; 2001. p- 271.
 21. Srivastava Shailja, editor, Jeevanprada Hindi commentary on Sharangadhara Samhita, Madhya khanda: Vatak Kalpana Adhyaya: third edition 2003. Chapter 07, verse 70-81, Varanasi: Chaukhambha Orientalia: p-204-205.
 22. Srivastava Shailja, editor, Jeevanprada Hindi commentary on Sharangadhara Samhita, third edition 2003. Madhya khanda: Snehakalpana Adhyaya: chapter 09, verse 161-172, third edition, Varanasi: Chaukhambha Orientalia: p-237-238.
 23. Tripathi Brahmanand, editor, Charak Chandrika Hindi commentary on Charak Samhita, Sutrasthana; Yajjahapurushheeya Adhyaya: chapter 25, verse 40, 2003 edition, Varanasi: Chaukhambha Surbharti Prakashan: p- 454.

Cite this article as:

Mahesh Kumar. Treatment of Burn Scar Contracture with Agnikarma: A Case Report. AYUSHDHARA, 2020;7(2): 2685-2688.

Source of support: Nil, Conflict of interest: None Declared

Disclaimer: AYUSHDHARA is solely owned by Mahadev Publications - A non-profit publications, dedicated to publish quality research, while every effort has been taken to verify the accuracy of the content published in our Journal. AYUSHDHARA cannot accept any responsibility or liability for the articles content which are published. The views expressed in articles by our contributing authors are not necessarily those of AYUSHDHARA editor or editorial board members.