

Drug-induced gingival hyperplasia: An in vitro study using amlodipine and human gingival fibroblasts

Dorina Lauritano¹ , Marcella Martinelli², Alessandro Baj^{3,4},
Giada Beltramini⁴, Valentina Candotto³, Francesco Ruggiero⁵
and Annalisa Palmieri²

International Journal of
Immunopathology and Pharmacology
Volume 33: 1–7
© The Author(s) 2019
Article reuse guidelines:
sagepub.com/journals-permissions
DOI: 10.1177/2058738419827746
journals.sagepub.com/home/iji



Abstract

Gingival overgrowth is a serious side effect that accompanies the use of amlodipine. Several conflicting theories have been proposed to explain the fibroblast's function in gingival overgrowth. To determine whether amlodipine alters the inflammatory responses, we investigated its effects on gingival fibroblast gene expression as compared with untreated cells. Fragments of gingival tissue of healthy volunteers (11 years old boy, 68 years old woman, and 20 years old men) were collected during operation. Gene expression of 29 genes was investigated in gingival fibroblast cell culture treated with amlodipine, compared with untreated cells. Among the studied genes, only 15 (*CCL1*, *CCL2D*, *CCL5*, *CCL8*, *CXCL5*, *CXCL10*, *CCR1*, *CCR10*, *IL1A*, *IL1B*, *IL5*, *IL7*, *IL8*, *SPPI*, and *TNFSF10*) were significantly deregulated. In particular, the most evident overexpressed genes in treated cells were *CCR10* and *IL1A*. These results seem to indicate a possible role of amlodipine in the inflammatory response of treated human gingival fibroblasts.

Keywords

amlodipine, fibroblast, gene expression, gingival overgrowth

Date received: 25 September 2018; accepted: 9 January 2019

Introduction

There are many drugs, which may induce gingival overgrowth, although a large range of clinical manifestations can also result in gingival overgrowth. The drug-induced gingival overgrowth is a side effect of drugs used mainly for non-dental treatment for which the gingival tissue is not the intended target organ.^{1,2}

The term gingival overgrowth indicates histopathological diagnosis of gum enlargement and has multiple causes. Drugs are among the most common culprit. Their effects have been associated with a patient's genetic predisposition.^{3,4}

More than 20 drugs are associated with gingival overgrowth.^{3,5} The three main classes of drugs are anticonvulsants, immunosuppressive agents, and

antihypertensive agents.³⁻⁷ The first report about gingival overgrowth by administration of amlodipine was reported by Seymour et al.⁸ Subsequently,

¹Department of Medicine and Surgery, Centre of Neuroscience of Milan, University of Milano-Bicocca, Milan, Italy

²Department of Experimental, Diagnostic and Specialty Medicine, University of Bologna, Bologna, Italy

³Department of Biomedical, Surgical and Dental Sciences, University of Milan, Milan, Italy

⁴Maxillofacial and Dental Unit, Fondazione IRCCS Cà Granda Ospedale Maggiore Policlinico, Milan, Italy

⁵Military Policlinic of Rome, Medical Department, Cardiological Unit, Rome, Italy

Corresponding author:

Marcella Martinelli, Department of Experimental, Diagnostic and Specialty Medicine, University of Bologna, Via Belmeloro 8, 40126 Bologna, Italy.
Email: marcella.martinelli@unibo.it



Creative Commons Non Commercial CC BY-NC: This article is distributed under the terms of the Creative Commons

Attribution-NonCommercial 4.0 License (<http://www.creativecommons.org/licenses/by-nc/4.0/>) which permits non-commercial use, reproduction and distribution of the work without further permission provided the original work is attributed as specified on the SAGE and Open Access pages (<https://us.sagepub.com/en-us/nam/open-access-at-sage>).

Lafzi et al.⁹ reported the onset of gingival overgrowth as side effect in patients who received 10 mg per day of amlodipine within 2 months. Gingival overgrowth manifests as side effect within 1 to 3 months after amlodipine administration.^{7,10} Amlodipine shows pharmacological profile as follows: long-acting dihydropyridine, coronary and peripheral arterial vasodilatation, headaches, facial flushing, dizziness, and edema. The main oral side effect is amlodipine-induced gingival overgrowth (AIGO).^{11,12}

To determine whether amlodipine can alter the inflammatory responses, we investigated its effects on gingival fibroblast cell culture, analyzing the gene expression profile of treated cells.

Materials and methods

Primary human fibroblast cell culture

Fragments of gingival tissue of healthy volunteers (11 years old boy, 68 years old woman, and 20 years old men) were collected during operation. The pieces were transferred in 75 cm² culture flasks containing Dulbecco Modified Eagle Medium (DMEM) (Sigma-Aldrich, Inc., St. Louis, MO, USA) supplemented with 20% fetal calf serum (FBS) and antibiotics (Penicillin 100 U/mL and Streptomycin 100 µg/mL: Sigma-Aldrich, Inc.).

Cells were incubated at 37°C in a humidified atmosphere with 5% CO₂. The medium was changed the next day and twice a week. After 15 days, the pieces of gingival tissue were removed from the culture flask. Cells were harvested after additional 24 h of incubation.

Cell viability test

A stock solution of amlodipine 1 mg/mL was prepared. Further dilutions were made with the culture medium to the desired concentrations just before use.

Cell lines were seeded into 96-well plates at a density of 10⁴ cells per well containing 100 µL of cell culture medium and incubated for 24 h to allow cell adherence.

Serial dilutions of amlodipine (5000, 2000, 1000, 500, and 100 ng/mL) were added (three wells for each concentration). The cell culture medium alone was used as a negative control.

After 24 h of incubation, cell viability was measured using PrestoBlue™ Reagent Protocol (Invitrogen, Carlsbad, CA, USA) according to the manufacturer's instructions. Briefly, the PrestoBlue™

solution (10 µL) was added into each well containing 90 µL of treatment solution. Plates were then placed back into the incubator for 1 h, after which absorbance was measured at wavelengths of 570 nm excitation and 620 nm emission by an automated microplate reader (Sunrise™, Tecan Trading AG, Männedorf, Switzerland). The percentage of viable cells was determined by comparing the average absorbance in drug treated wells with average absorbance in control wells exposed to vehicle alone. The results were presented as the mean ± standard deviation of three measures.

Cell treatment

Cell lines were seeded at a density of 10⁵ cells/mL into 9 cm² (3 mL) wells and subjected to serum starvation for 16 h at 37°C.

Cells were treated with 1000 ng/mL amlodipine solution for 24 h. This solution was obtained in DMEM supplemented with 2% FBS, antibiotics, and aminoacids. Cell medium alone was used as a negative control.

The cells were maintained in a humidified atmosphere of 5% CO₂ at 37°C. After the end of the exposure, time cells were trypsinized and processed for RNA extraction.

RNA isolation, reverse transcription, and quantitative real-time polymerase chain reaction

Total RNA was isolated from cell lines using GenElute Mammalian Total RNA Purification Miniprep Kit (Sigma-Aldrich, Inc.), according to manufacturer's instructions. Pure RNA was quantified at NanoDrop 2000 spectrophotometer (Thermo Fisher Scientific, Wilmington, DE, USA).

Complementary DNA (cDNA) synthesis was performed starting from 500 ng of total RNA, using PrimeScript RT Master Mix (Takara Bio, Inc., Kusatsu, Japan). The reaction was incubated at 37°C for 15 min and inactivated by heating at 70°C for 10 s. cDNA was amplified by real-time quantitative polymerase chain reaction (PCR) using the ViiA™ 7 System (Applied Biosystems, Foster City, CA, USA).

All PCR reactions were performed in a 20 µL volume. Each reaction contained 10 µL of 2× qPCRBIO SYGreen Mix Lo-ROX (PCR Biosystems, Ltd, London, UK), 400 nM concentration of each primer, and cDNA.

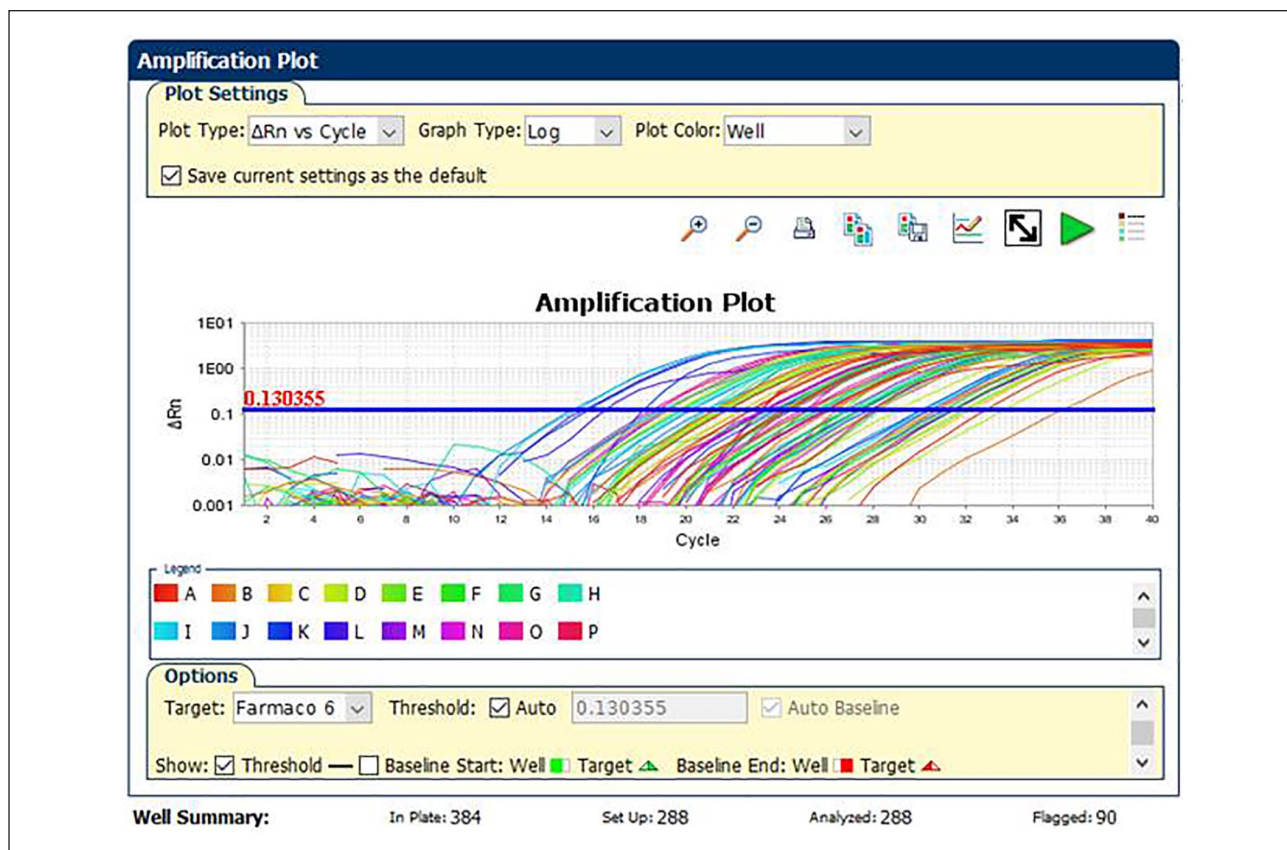

Figure 1. Amplification plot curves of the 29 genes belonging to the “Inflammatory Cytokines and Receptors” pathway analyzed using real-time PCR.

Custom primers belonging to the “Inflammatory Cytokines and Receptors” pathway were purchased from Sigma-Aldrich, Inc. All experiments were performed including non-template controls to exclude reagents contamination. PCR was performed including two analytical replicates.

The amplification profile was initiated by 10 min incubation at 95°C, followed by two-step amplification of 15 s at 95°C and 60 s at 60°C for 40 cycles. As final step, a melt curve dissociation analysis, was performed.

Statistical analysis

The gene expression levels were normalized to the expression of the reference gene (*RPL13*) and were expressed as fold changes relative to the expression of the untreated cells. Quantification was done with the delta/delta Ct (threshold cycle) calculation method.¹³

Results

PrestoBlue™ cell viability test was conducted to determine the optimal concentration of amlodipine

to be used for cell treatment that did not significantly affect cell viability. Basing on this test, the concentration used for the treatment was 1000 ng/mL.

The gene expression profile of 29 genes belonging to the “Inflammatory Cytokines and Receptors” pathway was analyzed using real-time PCR (Figure 1). Table 1 reported the list of the investigated genes and their fold change.

Bold font indicates significant variation of gene expression level: fold change ≥ 2 and P value ≤ 0.05 for upregulated genes, and fold change ≤ 0.5 and P value ≤ 0.05 for significantly down-regulated genes. Table 2 reported the only significantly deregulated genes.

In particular, the following genes were significantly down-regulated: *CCL1*, *CCL2D*, *CCL5*, *CCL8*, *CXCL5*, *CXCL10*, *CCR1*, and *IL8* (Table 2, Figure 2).

Amlodipine treatment seems to increase the expression of *CCR10* and of many genes coding for interleukins such as *IL1A*, *IL1B*, *IL5*, and *IL7*. Other significantly up-regulated genes are *SPP1* and *TNFSF10*. In particular, the most significant results were obtained for the *CCR10* and *IL1A* genes, fold change of which is, respectively, 4.59 and 9.61.

Table 1. Selected genes tested in real-time PCR and belonging to “Inflammatory Cytokines and Receptors” pathway.

Gene	Fold change	Gene function
<i>CCL1</i>	0.41	Chemokine
<i>CCL2</i>	0.67	Chemokine
<i>CCL2D</i>	0.26	Chemokine
<i>CCL5</i>	0.50	Chemokine
<i>CCL8</i>	0.33	Chemokine
<i>CXCL5</i>	0.24	Chemokine
<i>CXCL10</i>	0.31	Chemokine
<i>CCR1</i>	0.16	Chemokine receptor
<i>CCR4</i>	1.77	Chemokine receptor
<i>CCR5</i>	0.72	Chemokine receptor
<i>CCR6</i>	1.00	Chemokine receptor
<i>CCR10</i>	4.59	Chemokine receptor
<i>CXCR5</i>	0.74	Chemokine receptor
<i>IL1A</i>	9.61	Interleukin
<i>IL1B</i>	2.80	Interleukin
<i>IL5</i>	2.55	Interleukin
<i>IL6</i>	0.67	Interleukin
<i>IL7</i>	2.91	Interleukin
<i>IL8</i>	0.37	Interleukin
<i>ILR1</i>	0.76	Interleukin receptor
<i>IL1RN</i>	0.56	Interleukin receptor
<i>IL6R</i>	1.23	Interleukin receptor
<i>IL1ORB</i>	0.77	Interleukin receptor
<i>BMP2</i>	0.82	Cytokine
<i>SPP1</i>	2.97	Cytokine
<i>TNFRSF</i>	0.81	Cytokine
<i>TNFSF10</i>	2.65	Cytokine
<i>VEGFA</i>	0.65	Cytokine
<i>RPL13</i>	1.00	Reference gene

PCR: polymerase chain reaction.

In bold the fold change of significant gene expression level.

Discussion

The prevalence of AIGO might be as high as 38%. AIGO is 3.3 times more common in men than in women.¹⁴ Since the mechanisms of action may be different for different drugs, the oral manifestation of AIGO is similar. AIGO starts as an enlargement of the interdental papilla of keratinized portions of the gingiva, followed by the increase of connective tissue components and gingival inflammation. This suggests that AIGO is a consequence of the interaction between gingival fibroblasts, cellular and biochemical mediators of inflammation, and drug metabolites.^{15,16}

Gingival overgrowth is a more frequent side effect of anticonvulsant such as nifedipine and also of drugs such as amlodipine, verapamil, nifedipine, nitrendipine, oxodipine, felodipine, and

Table 2. Significant gene expression levels after 24 h treatment with amlodipine, as compared with untreated cells.

Gene	Fold change	SD (\pm)	Gene function
<i>CCL1</i>	0.41	0.11	Chemokine
<i>CCL2D</i>	0.26	0.01	Chemokine
<i>CCL5</i>	0.50	0.02	Chemokine
<i>CCL8</i>	0.33	0.03	Chemokine
<i>CXCL5</i>	0.24	0.00	Chemokine
<i>CXCL10</i>	0.31	0.03	Chemokine
<i>CCR1</i>	0.16	0.04	Chemokine receptor
<i>CCR10</i>	4.59	0.91	Chemokine receptor
<i>IL1A</i>	9.61	0.29	Interleukin
<i>IL1B</i>	2.80	0.12	Interleukin
<i>IL5</i>	2.55	0.04	Interleukin
<i>IL7</i>	2.91	0.38	Interleukin
<i>IL8</i>	0.37	0.01	Interleukin
<i>SPP1</i>	2.97	0.65	Cytokine
<i>TNFSF10</i>	2.65	0.57	Cytokine

SD: standard deviation.

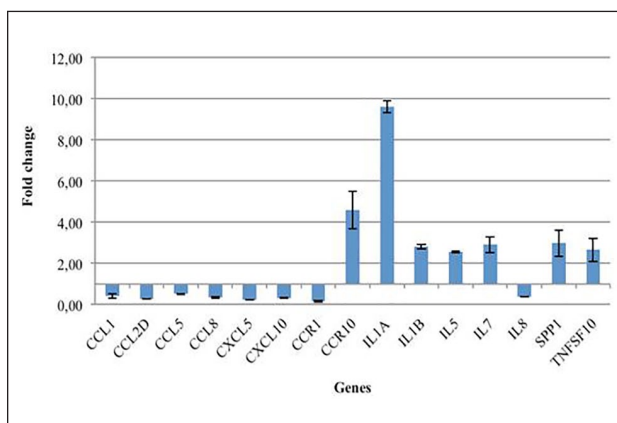

**Figure 2.** Gene expression profile of fibroblasts treated with amlodipine 1000 ng/mL.

diltiazem.¹⁵ Furthermore poor oral hygiene is indicated as an important risk factor for the expression of AIGO.^{17,18}

The underlying mechanism of AIGO still remains to be fully understood; however, two main inflammatory and non-inflammatory pathways have already been suggested.^{19,20} One hypothesis of pathogenesis of AIGO is referred to alteration of collagenase activity as a consequence of decreased uptake of folic acid, blockage of aldosterone synthesis in adrenal cortex, and consequent feedback increase in the adrenocorticotrophic hormone level and upregulation of keratinocyte growth factor. Besides, inflammation may be as a consequence of toxic effect of

amlodipine in periodontal pocket associated with periodontal pathogens leading to the upregulation of several cytokine factors such as transforming growth factor- β 1 (TGF- β 1).^{9,19,21} Current studies on the pathogenetic mechanism of AIGO are focusing on the direct and indirect effects of these drugs on gingival fibroblast metabolism. Only a subgroup of patients treated with amlodipine will develop AIGO, so it has been hypothesized that these individuals show an abnormal susceptibility to the drug. In fact, elevated levels of protein synthesis, most of which is collagen, characterize fibroblast of AIGO in these patients.

To determine whether amlodipine alters the inflammatory responses, we investigated its effects on gingival fibroblast gene expression as compared with untreated cells.

The genes analyzed belong to the pathway of “Inflammatory Cytokines and Receptors.” Fibroblasts derived from gingiva of healthy volunteers were treated for 24h with a solution of amlodipine 1000 ng/mL.

The most significantly deregulated genes indicating an inflammatory action of amlodipine are *IL1A*, *IL1B*, *IL5*, *IL7*, and *CCR10* that turned out to be upregulated in treated cells respect to control.

In particular, the most significant results were obtained for the *CCR10* and *IL1A* genes, fold change of which is, respectively, 4.59 and 9.61.

CCR10 is normally expressed by melanocytes, plasma cells, and skin-homing T cells. Its ligand *CCL27*, synthesized by keratinocytes, is induced by tumor necrosis factor- α and *IL1B*. *CCR10*–*CCL27* interaction is involved in T-cell migration during skin inflammation and is overexpressed in patients with psoriasis and atopic and allergic dermatitis.^{22,23}

Another gene significantly upregulated in fibroblast treated with amlodipine was *IL1A*.

IL-1 is a proinflammatory cytokine that regulates several genes that amplify or support inflammation, such as prostaglandins, metalloproteinases, adhesion molecules on leukocytes, and chemokines which are needed to recruit circulating leukocytes.

The inflammatory activity of *IL1A* has been widely demonstrated in vivo experiments conducted on mice, in which the deletion of the gene leads to a reduction of the inflammatory response exposing them to many types of infections.^{24,25}

The results obtained in this study seem to indicate a possible role of amlodipine in the inflammatory response of treated human gingival fibroblasts.

Treatment of AIGO is generally targeted on drug substitution and preventive protocols.^{12,26,27} When these measures fail to cause resolution of AIGO, surgical intervention is recommended.

Finally, the emphasis is that AIGO could be a side effect even with a very short-term and low-dose administration.¹⁸

Gingival overgrowth is associated with periodontal disease also, and periodontal disease is of underestimated importance for global health.^{28,29} A thorough and early diagnosis of periodontal disease allows a more accurate risk calculation for developing systemic pathologies.^{30–32} If a causative relationship is established between periodontal disease and these pathologies, therapeutic management of periodontal disease will become part of their prevention.^{33–35}

Dentists should be able to identify the changes in the oral cavity related to the general health of their patients. Patients must be informed of the tendency of certain drugs to cause gingival overgrowth and the associated oral changes, and the importance of effective oral hygiene.

Declaration of conflicting interests

The author(s) declared no potential conflicts of interest with respect to the research, authorship, and/or publication of this article.

Funding

The author(s) received no financial support for the research, authorship, and/or publication of this article.

ORCID iD

Dorina Lauritano  <https://orcid.org/0000-0002-3550-1812>

References

1. Amit B and Shalu BV (2012) Gingival enlargement induced by anticonvulsants, calcium channel blockers and immunosuppressants: A review. *International Research Journal of Pharmacy* 3: 116–119.
2. Ellis JS, Seymour RA, Steele JG, et al. (1999) Prevalence of gingival overgrowth induced by calcium channel blockers: A community-based study. *Journal of Periodontology* 70: 63–67.
3. Madi M, Shetty SR, Babu SG, et al. (2015) Amlodipine-induced gingival hyperplasia—A case report and review. *The West Indian Medical Journal* 64: 279–282.

4. Newman MG, Takei HH, Klokkevold PR, et al. (2006) *Carranza's Clinical Periodontology*. St. Louis, MO: Saunders.
5. Dongari-Bagtzoglou A, Research, Science and Therapy Committee and American Academy of Periodontology (2004) Drug-associated gingival enlargement. *Journal of Periodontology* 75: 1424–1431.
6. Jorgensen MG (1997) Prevalence of amlodipine-related gingival hyperplasia. *Journal of Periodontology* 68: 676–678.
7. Jose J, Santhosh YL, Naveen MR, et al. (2011) Case report of amlodipine induced gingival hyperplasia—Late onset at a low use. *Asian Journal of Pharmaceutical and Clinical Research* 4: 65–66.
8. Seymour RA, Ellis JS, Thomason JM, et al. (1994) Amlodipine-induced gingival overgrowth. *Journal of Clinical Periodontology* 21: 281–283.
9. Lafzi A, Farahani RM and Shoja MA (2006) Amlodipine-induced gingival hyperplasia. *Medicina Oral, Patología Oral y Cirugía Bucal* 11: E480–E482.
10. Meraw SJ and Sheridan PJ (1998) Medically induced gingival hyperplasia. *Mayo Clinic Proceedings* 73: 1196–1199.
11. Ellis JS, Seymour RA, Monkman SC, et al. (1992) Gingival sequestration of nifedipine in nifedipine-induced gingival overgrowth. *Lancet* 339: 1382–1383.
12. Grover V, Kapoor A and Marya CM (2007) Amlodipine induced gingival hyperplasia. *Journal of Oral Health and Community Dentistry* 1: 19–22.
13. Livak KJ and Schmittgen TD (2001) Analysis of relative gene expression data using real-time quantitative PCR and the 2(-Delta Delta C(T)) method. *Methods* 25: 402–408.
14. Sucu M, Yuce M and Davutoglu V (2011) Amlodipine-induced massive gingival hypertrophy. *Canadian Family Physician* 57: 436–437.
15. Pradhan S and Mishra P (2009) Gingival enlargement in antihypertensive medication. *JNMA; Journal of the Nepal Medical Association* 48: 149–152.
16. Angelopoulos AP and Goaz PW (1972) Incidence of diphenylhydantoin gingival hyperplasia. *Oral Surgery, Oral Medicine, Oral Pathology, and Oral Radiology* 34: 898–906.
17. Hegde R, Kale R and Jain AS (2012) Cyclosporine and amlodipine induced severe gingival overgrowth—Etiopathogenesis and management of a case with electrocautery and carbon-dioxide (CO₂) laser. *Journal of Oral Health and Community Dentistry* 6: 34–42.
18. Banthia R, Jain P, Banthia P, et al. (2012) Amlodipine-induced gingival overgrowth: A case report. *The Journal of the Michigan Dental Association* 94: 48–51.
19. Srivastava AK, Kundu D, Bandyopadhyay P, et al. (2010) Management of amlodipine-induced gingival enlargement: Series of three cases. *Journal of Indian Society of Periodontology* 14: 279–281.
20. Routray SN, Mishra TK, Pattnaik UK, et al. (2003) Amlodipine-induced gingival hyperplasia. *Journal of the Association of Physicians of India* 51: 818–819.
21. Sharma S and Sharma A (2012) Amlodipine-induced gingival enlargement—A clinical report. *Compendium of Continuing Education in Dentistry* 33: e78–e82.
22. Reiss Y, Proudfoot AE, Power CA, et al. (2001) CC chemokine receptor (CCR)4 and the CCR10 ligand cutaneous T cell-attracting chemokine (CTACK) in lymphocyte trafficking to inflamed skin. *Journal of Experimental Medicine* 194: 1541–1547.
23. Homey B, Alenius H, Muller A, et al. (2002) CCL27-CCR10 interactions regulate T cell-mediated skin inflammation. *Nature Medicine* 8: 157–165.
24. Dinarello CA (1996) Biologic basis for interleukin-1 in disease. *Blood* 87: 2095–2147.
25. Labow M, Shuster D, Zetterstrom M, et al. (1997) Absence of IL-1 signaling and reduced inflammatory response in IL-1 type I receptor-deficient mice. *Journal of Immunology* 159: 2452–2461.
26. Triveni MG, Rudrakshi C and Mehta DS (2009) Amlodipine-induced gingival overgrowth. *Journal of Indian Society of Periodontology* 13: 160–163.
27. Marshall RI and Bartold PM (1999) A clinical review of drug-induced gingival overgrowths. *Australian Dental Journal* 44: 219–232.
28. Lauritano D, Scapoli L, Mucchi D, et al. (2016) Infectogenomics: Lack of association between VDR, IL6, IL10 polymorphisms and “red complex” bacterial load in a group of Italian adults with chronic periodontal disease. *Journal of Biological Regulators and Homeostatic Agents* 30: 155–160.
29. Lauritano D, Martinelli M, Mucchi D, et al. (2016) Bacterial load of periodontal pathogens among Italian patients with chronic periodontitis: A comparative study of three different areas. *Journal of Biological Regulators and Homeostatic Agents* 30: 149–154.
30. Lauritano D, Cura F, Candotto V, et al. (2015) Periodontal pockets as a reservoir of helicobacter pylori causing relapse of gastric ulcer: A review of the literature. *Journal of Biological Regulators and Homeostatic Agents* 29: 123–126.
31. Scapoli L, Girardi A, Palmieri A, et al. (2015) Interleukin-6 gene polymorphism modulates the risk of periodontal diseases. *Journal of Biological Regulators and Homeostatic Agents* 29: 111–116.
32. Scapoli L, Girardi A, Palmieri A, et al. (2015) Quantitative analysis of periodontal pathogens in periodontitis and gingivitis. *Journal of Biological Regulators and Homeostatic Agents* 29: 101–110.

33. Carinci F, Martinelli M, Contaldo M, et al. (2018) Focus on periodontal disease and development of endocarditis. *Journal of Biological Regulators and Homeostatic Agents* 32: 143–147.
34. Silvestre FJ, Lauritano D, Carinci F, et al. (2017) Neuroinflammation, Alzheimer's disease and periodontal disease: Is there an association between the two processes? *Journal of Biological Regulators and Homeostatic Agents* 31: 189–196.
35. Carramolino-Cuellar E, Lauritano D, Carinci F, et al. (2017) Salivary glucose as a metabolic control marker in patients with type 2 diabetes. *Journal of Biological Regulators and Homeostatic Agents* 31: 181–187.